
DEMONSTRATIONS

OF

ANATOMY.

DEMONSTRATIONS

OF

ANATOMY;

BEING A

GUIDE TO THE KNOWLEDGE OF THE HUMAN BODY

BY

DISSECTION.

BY

GEORGE VINER ELLIS,

EMERITUS PROFESSOR OF ANATOMY IN UNIVERSITY COLLEGE, LONDON.

NINTH EDITION, REVISED.

ILLUSTRATED BY 248 ENGRAVINGS ON WOOD.

LONDON:

SMITH, ELDER, & CO., 15, WATERLOO PLACE.

1882.

[*All rights reserved.*]

165. e. 92.

LONDON:
BRADBURY, AGNEW, & CO., PRINTERS, WHITEFRIARS.

PREFACE.

THE plan of this work is designed to teach the Anatomy of the Human Body by dissection in successive stages after the following manner:—

In the dissection of a Part of the Body the attention of the Student is directed first to the superficial prominences of bone and muscle, and to the hollows that point out the situation of the subjacent vessels. Next the cutaneous structures, and the different layers of muscles with their appertaining vessels and nerves are examined in succession, so that the several objects between the surface and the bones may be observed in much the same order as they would be met with in a Surgical operation. And, lastly, the joints and ligaments receive due notice.

In the dissection also of the viscera and the organs of the senses the manner in which the composition of each may be shown, is fully indicated for the guidance of the Student.

The Anatomical description of the Part under examination is arranged in conformity with the dissection in regions, and each muscle, bloodvessel, nerve, or other structure, is described only to such an extent as it may be laid bare.

And as the chief purpose of this book is to treat of the characters and connections of the component parts of the Body which are visible to the naked eye, I have not thought it necessary to add to the short account of the microscopic structure of the different organs in the former edition.

In this, as in the preceding editions, I have endeavoured to make the work more efficient as a guide to practical knowledge.

G. V. ELLIS.

January, 1882.

CONTENTS.

CHAPTER I.

DISSECTION OF THE HEAD AND NECK.

		PAGE
SECTION 1.	External Parts of the Head	1
2.	Internal Parts of the Head	9
3.	The Face	20
4.	The Orbit	39
5.	The Neck, right side	51
	Posterior triangular space	53
	Front of the Neck	58
	Anterior triangular space	60
6.	Pterygo-maxillary Region	81
7.	Submaxillary Region	93
8.	Superior Maxillary Nerve and Vessels	100
9.	Deep Vessels and Nerves of the Neck	102
10.	Left side of the Neck	116
11.	The Pharynx	121
12.	The Mouth	132
13.	Cavity of the Nose	134
14.	Spheno-palatine and Otic Ganglia, Facial and Nasal Nerves, and Internal Maxillary Artery	139
15.	The Tongue	148
16.	The Larynx	154
17.	Hyoid Bone, Cartilages and Ligaments of the Larynx, Structure of the Trachea	162
18.	Prevertebral Muscles and the Vertebral Vessels	168
19.	Ligaments of the first two Cervical Vertebræ, and of the Clavicle	171

CHAPTER II.

DISSECTION OF THE BRAIN.

SECTION 1.	Membranes and Vessels	178
2.	Origin of the Cranial Nerves	184
3.	Medulla Oblongata and Pons Varolii	189

		PAGE
SECTION 4.	The Cerebrum, or Great Brain	198
	The under Surface, or the Base	198
	The upper Surface and Lobes	201
	Convolutions	203
	The Interior	208
	Ventricles of the Brain	210
	Floor of the lateral Ventricle	213
	Central Parts of Cerebrum	215
	Structure of the Cerebrum	219
5.	The Cerebellum, or little Brain	222
	Surfaces and Lobes	223
	Structure of the Mass	226
	Fourth Ventricle	227

CHAPTER III.

DISSECTION OF THE UPPER LIMB.

SECTION 1.	The Wall of the Thorax	236
	The Axillary Space	240
2.	Scapular Muscles, Vessels, Nerves, and Ligaments	254
3.	The Front of the Arm	263
	Back of the Arm	273
4.	The Front of the Forearm	276
5.	The Palm of the Hand	289
6.	The Back of the Forearm	301
7.	Ligaments of the Shoulder, Elbow, Wrist, and Hand	309

CHAPTER IV.

DISSECTION OF THE THORAX.

SECTION 1.	Cavity of the Thorax	326
	The Pleuræ	328
	Connections of the Lungs	330
	The Pericardium	332
	The Heart and its large Vessels	333
	Nerves of the Thorax	353
	The Trachea, and the Characters and Structure of the Lung	357
	Parts in Front of the Spine, and the Cord of the Sympathetic	361
	Parietes of the Thorax	368
2.	Ligaments of the Trunk	369
	Articulation of the Ribs to the Vertebræ	370
	Articulation of the Ribs to the Sternum	372
	Articulations of the Sternum	372
	Articulations of the Vertebræ	372

CHAPTER V.

DISSECTION OF THE BACK.

PAGE
First Layer of Muscles 381
Second Layer of Muscles 385
Third Layer of Muscles 388
Fourth Layer of Muscles with Vessels and Nerves 389
Fifth Muscular Layer, and the Sacral Nerves 398

CHAPTER VI.

DISSECTION OF THE SPINAL CORD.

Membranes of the Cord 404
Roots of the Spinal Nerves 408
Vessels of the Cord 410
Form and Divisions of the Cord 411
Structure of the Cord, and the deep origin of the Nerves 413
Intraspinal Vessels 415

CHAPTER VII.

DISSECTION OF THE PERINÆUM.

SECTION 1. Perinæum of the Male 417
Posterior Half of the Space 418
Anterior Half of the Space 423
Lateral Operation of Lithotomy 432
2. Perinæum of the Female. 433

CHAPTER VIII.

DISSECTION OF THE ABDOMEN.

SECTION 1. Wall of the Abdomen 436
2. Hernia of the Abdomen 455
3. Cavity of the Abdomen 466
Connections of the Viscera 467
Peritoneum and its Folds 472
Mesenteric Vessels, and Part of the Sympathetic Nerve 476
Connections of the Aorta and Vena Cava 482
Connections of the Duodenum and Pancreas 483
Cœliac Axis and Vena Portæ 484
Sympathetic and Vagus Nerves 489
4. Anatomy of the Abdominal Viscera 491
The Stomach 491
The Small Intestine. 495
The Large Intestine 501
The Pancreas 505

SECTION 4—*continued.* PAGE
The Spleen 506
The Liver 507
The Gall Bladder 514
The Kidney and the Ureter 515
The Suprarenal Body 521
The Testis and the Vas Deferens 522
5. Diaphragm with Aorta and Vena Cava 528
Deep Muscles of the Abdomen 537
6. Lumbar Plexus and the Cord of the Sympathetic Nerve . 540

DISSECTION OF THE PELVIS.

SECTION 1. Fascia of the Cavity and the Muscles of the Pelvic Outlet . 545
2. Connections of the Viscera in the Male 550
3. Connections of the Viscera in the Female 556
4. Vessels and Nerves of the Pelvis 560
5. Anatomy of the Viscera of the Male 569
The Prostate Gland and the Seminal Vesicles . . 569
The Urinary Bladder 572
The Urethra and the Penis 575
The Rectum 582
6. Anatomy of the Viscera of the Female 583
Genital Organs 584
The Vagina 586
The Uterus 588
Ovaries and Fallopian Tubes 590
Bladder, Urethra, and Rectum 593
7. Internal Muscles of the Pelvis 594
Articulations of the Pelvis 595

CHAPTER IX.

DISSECTION OF THE LOWER LIMB.

SECTION 1. The Front of the Thigh 604
Femoral Hernia 612
Scarpa's Space 616
Deep Muscles, Vessels, and Nerves on the Front of the Thigh 620
Deep parts on the inner Side of the Thigh . . . 629
2. The Buttock, or the Gluteal Region 637
3. The Back of the Thigh 650
The Popliteal Space 651
Hamstring Muscles and Vessels 656
The Hip Joint 659
4. The Back of the Leg 665
5. The Sole of the Foot 675
6. The Front of the Leg and the Dorsum of the Foot . . 688
7. Ligaments of the Knee, Ankle, and Foot 697

CHAPTER X.

DISSECTION OF THE EYE.

PAGE
Sclerotic Coat and Cornea 723
Choroid Coat and Ciliary Processes 726
Ciliary Muscle 728
The Iris 729
Ciliary Vessels and Nerves 730
Chamber of the Aqueous Humour 731
The Retina and Jacob's Membrane 731
Vitreous Body, and Hyaloid Membrane, with the Suspensory Ligament, and the Canal of Petit 735
Crystalline Lens and its Capsule 737

CHAPTER XI.

DISSECTION OF THE EAR.

The Auditory Canal 739
The Tympanum, with its Vessels and Nerves 741
Ossicles of the Tympanum, and their Muscles and Ligaments . . . 744
The Osseous Labyrinth of the Inner Ear 749
Vestibule 749
Semicircular Canals 750
Cochlea, its Septum and Passages 751
Organ of Corti 755
The Membranous Sacs, or Labyrinth 756
Utricle 756
Saccule 756
Bloodvessels of the Labyrinth 758
Nerves of the Cochlea and Membranous Sacs 758

DEMONSTRATIONS OF ANATOMY.

CHAPTER I.

DISSECTION OF THE HEAD AND NECK.

SECTION I.

EXTERNAL PARTS OF THE HEAD.

Directions. In the dissection of the head and neck, the student should endeavour to learn the parts described in the first fifty-eight pages, before the position of the body is changed; but if want of time necessitates an omission of some part, the examination of the facial nerve (p. 35) can be best deferred till a subsequent stage. The exterior and the interior of the head, the orbit on one side, and the posterior triangular space on both sides of the neck, should be examined whilst the body lies in its first position on the Back.

Parts to be learnt before the body is turned.

The student begins with the dissection of the muscles of the scalp and ear. On the left side the muscles are to be seen, and on the opposite half the vessels and nerves are to be displayed.

Position. The body lying on the Back, raise the head to a suitable height, and turn the face to the right side.

Position of the body.

Extrinsic muscles of the Ear. Three muscles attach the ear to the side of the head. Two are above it,—one elevating, the other drawing it forwards; and the third, a retrahent muscle, is behind the ear. There are other special or intrinsic muscles of the cartilage of the ear, which will be afterwards noticed, p. 34.

Muscles of the ear.

Dissection. When the ear has been drawn down by hooks, the position of the upper muscle will be indicated by a slight prominence between it and the head; and the muscular fibres may be laid bare by means of the two following incisions, made no deeper than the skin;—One is to be carried upwards on the side of the head, for about three inches, along the cutaneous ridge before mentioned; and the other, about the same length, is to be directed from before backwards close above the ear, so that the two may join at a right angle. On carefully raising the flaps of skin from below

Dissection of upper muscles,

upwards, and removing the subjacent tissue, a thin fan-shaped muscular layer will come into view—the more anterior fibres constituting the attrahens, and the posterior the attollens aurem muscle.

of posterior muscle.

On drawing forwards the ear, a ridge marks the situation of the posterior muscle. To remove the integuments, let the scalpel be drawn about an inch behind the ear, from the transverse cut above as far as to a level with the lobule of the ear, and then forwards below the lobule. After the piece of skin included by those cuts has been reflected towards the ear, the retrahent muscle must be sought beneath the subcutaneous tissue ; it consists of rounded bundles of fibres, and is stronger and deeper than the others.

Attrahens aurem muscle.

The ATTRAHENS AUREM (fig. 1, [16]) is a small fan-shaped muscle, and *arises* from the fore part of the aponeurosis of the occipito-frontalis. Its fibres are directed backwards, and are *inserted* into a projection on the front of the rim of the ear. Beneath it are the superficial temporal vessels and nerve.

Attollens aurem muscle.

The ATTOLLENS AUREM (fig. 1, [15]) has the same form as the preceding, though its fibres are longer and better marked. *Arising* also from the tendon of the occipito-frontalis, the fibres converge to their *insertion* into the inner or cranial surface of the pinna of the ear,—into an eminence corresponding with a fossa (that of the anti-helix) on the opposite aspect.

Retrahens aurem consists of two or three bundles.

The RETRAHENS AUREM (musculi retrahentes, Alb., fig. 1, [17]) consists of two or three roundish but separate bundles of fibres, which are stronger than those of the other muscles. The bundles *arise* from the root of the mastoid process, and pass almost transversely forwards to be *inserted* by aponeurotic fibres into the lower part of the ear (concha) at its cranial aspect. The posterior auricular artery and nerve are in contact with this muscle.

Use of ear muscles.

Action. The three preceding muscles will move the outer ear slightly in the directions indicated by their names : the anterior drawing it upwards and forwards, the middle one upwards, and the posterior backwards.

Occipito-frontalis,

The OCCIPITO-FRONTALIS MUSCLE (fig. 1, [1]) covers the arch of the skull, and consists of an anterior and a posterior fleshy part, with an intervening tendon.

how seen :

Dissection. On the same side of the head (the left) the occipito-frontalis is to be dissected. To bring this muscle into view, a cut may be made along the middle line of the skull, from the root of the nose to the occipital protuberance ; and it may be connected in front with the transverse incision on the side of the head. The flap of skin, thus marked out, is to be raised from before back with the subjacent fat ; whilst doing this the dissector will meet first with the anterior fleshy part of the muscle, next with a white shining thin aponeurosis, and lastly with the posterior fleshy belly towards the lateral aspect of the cranium. The aponeurosis of the muscle is easily taken away with the granular fat superficial to it ; and if the under surface of the flap of integuments presents a white instead of a yellow appearance, the student may suspect he is removing that aponeurosis.

take care not to cut it away.

The *anterior* or *frontal* part (1) is a thin muscular layer over the os frontis, which is said to take its origin below. Along the line of the eyebrow the fibres are blended with the following muscles, orbicularis palpebrarum, corrugator supercilii, and pyramidalis nasi; and they are also fixed to the subjacent bone, viz., to the os nasi

Frontal part: Origin.

Fig. 1.*

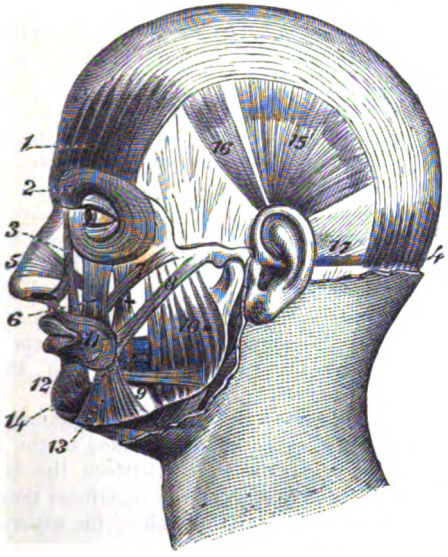

internally, and to the outer angular process of the frontal bone externally (Theile). From these attachments the fibres are directed upwards to the aponeurosis, and end in it rather below the level of the coronal suture.

Ending.

The *posterior* or *occipital* part (4) is stronger than the anterior; it *arises* from the outer half or two thirds of the upper curved line of the occipital bone, and from the mastoid portion of the temporal bone. The fibres are about one inch and a half in length, and ascend to the aponeurosis.

Occipital part, how attached.

The *tendon*, or *epicranial aponeurosis*, extends over the upper part of the cranium, and is continuous across the middle line with the like structure of the opposite half of the head. On the side it gives origin to the auricular muscles; and a thin membrane is here prolonged from it, over the fascia covering the temporal muscle, to be fixed to the side of the head. Posteriorly, the aponeurosis is attached to the superior curved ridge of the occipital bone between the fleshy parts of the muscles of opposite sides. The aponeurotic expansion is closely united to the skin; but it is connected to the

Aponeurosis, its attachment,

* Extrinsic muscles of the ear. 15, Attollens aurem. 16, Attrahens aurem. 17, Retrahens aurem only partly seen.

pericranium only by a loose areolar tissue devoid of fat, so that it moves freely over the skull.

and connections. Superficial to the occipito-frontalis are the cutaneous vessels and nerves of the scalp. In front the fleshy fibres of opposite sides are joined above the root of the nose.

Use of anterior and posterior belly. *Action.* When the anterior belly contracts it elevates the eyebrow, making smooth the skin at the root of the nose, and wrinkling transversely that of the forehead ; and continuing to contract, it draws forward the scalp. The posterior belly will move back the scalp ; and the bellies acting in succession can carry the hairy scalp forwards and backwards.

How to see temporal fascia. *Dissection.* After the removal of the upper auricular muscles and the temporal vessels, together with the epicranial aponeurosis and its lateral prolongation, the attachment of the temporal fascia on the side of the head may be seen.

Temporal fascia. The *temporal fascia* is a white, shining membrane, which is stronger than the epicranial aponeurosis, and gives attachment to

Attachments, the subjacent temporal muscle. Superiorly it is inserted into the curved line that limits the temporal fossa on the side of the skull ; and inferiorly, where it is narrower and thicker, it is fixed to the

connections, zygomatic arch. By its cutaneous surface the fascia is in contact with the muscles already examined, and with the superficial temporal vessels and nerves.

and layers. An incision in the fascia, a little above the zygoma, will show it to consist there of two layers, which are fixed to the edges of the upper border of the zygomatic arch. Between the layers is some fatty tissue, with a small branch of the superficial temporal artery, and a slender twig of the orbital branch of the superior maxillary nerve with its artery.

To see temporal muscle. *Dissection.* The temporal fascia is now to be detached from the skull, and to be thrown down to the zygomatic arch, in order that the origin of the underlying temporal muscle may be examined. A soft areolar tissue which lies beneath it near the zygoma is to be taken away. The difference in thickness of parts of the fascia will be evident.

Temporal muscle. The TEMPORAL MUSCLE is laid bare only in part. Wide and thin above, it becomes narrower and thicker at the lower end. The

Origin. muscle *arises* from the temporal fascia, and from all the surface of the impression on the side of the skull, which is named the temporal fossa. From this origin the fibres descend, converging

Insertion and to a tendon, which is *inserted* into the under surface and fore part of the coronoid process of the lower jaw (p. 82).

connections. On the cutaneous surface is the temporal fascia, with the parts superficial to that membrane ; and concealed by the muscle are the deep temporal vessels and nerves which ramify in it. The insertion of the muscle underneath the zygomatic arch will be afterwards followed.

Use. The temporal belongs to the group of masticatory muscles ; and its action will be referred to with the description of the pterygoid region.

Dissection. For the dissection of the vessels and nerves, let the face be now turned to the left side, and let an incision be carried along the eyebrow and the zygomatic arch to a little behind the ear, so as to allow the skin on the right half of the head to be reflected. The flap of the skin is to be raised from before backwards, but the subcutaneous fat should be left till the nerves are found. How to reflect skin on right side.

Behind the ear the skin should be raised as on the other side, to uncover the posterior auricular vessels and nerve.

Along the eyebrow seek the branches of vessels and nerves which come from the orbit (fig. 2), viz., the supra-orbital vessels and nerve opposite the middle, and the supra-trochlear nerve and frontal vessels near the inner angle of the orbit; they lie at first beneath the occipito-frontalis, and the muscular fibres must be cut through to find them. Seek nerves and vessels on the front;

On the side of the head, in front of the ear, the superficial temporal vessels and nerve are to be traced to the vertex; and above the zygomatic arch the branches of the facial which join an offset ([10]) of the superior maxillary nerve, are to be sought. on the side of the head

Behind the ear the posterior auricular vessels and nerve, and below it branches from the great auricular nerve to the tip and back of the ear, are to be found; one or more offsets of the last should be followed to the junction with the posterior auricular nerve. behind ear,

At the back of the head the ramifications of the occipital vessels, also the large and small occipital nerves, should be denuded; the former nerve lies by the side of the artery, and the latter about midway between this vessel and the ear. at the back of the head.

CUTANEOUS ARTERIES. The arteries of the scalp (fig. 2), are furnished by the internal and external carotid trunks, and anastomose freely over the side of the head. Only two small branches, the supra-orbital and frontal, come from the former; whilst three, viz., the temporal, occipital, and posterior auricular, are derived from the latter. Vessels of the scalp.

The *supra-orbital artery* (*c*) leaves the orbit through the notch in the margin of the orbit, and is distributed on the forehead. Some of its branches are superficial to the occipito-frontalis, and ascend to the top of the head; whilst others lie beneath the muscle, and supply it, the pericranium, and the bone. Supra-orbital artery.

The *frontal branch* (*b*) is close to the inner angle of the orbit, and is much smaller than the preceding. It ends in branches for the supply of the muscles, integuments, and pericranium. Frontal artery.

The *superficial temporal artery* (*d*) is one of the terminal branches of the external carotid. After ascending above the zygomatic arch for about two inches, the vessel divides on the temporal fascia into anterior and posterior:— Superficial temporal has

The *anterior branch* runs forwards with a serpentine course to the forehead, supplying muscular, cutaneous, and pericranial offsets, and anastomoses with the supra-orbital artery: this is the branch that is opened when blood is taken from the temporal artery. anterior and

posterior branch. The *posterior branch* is larger than the other, and arches backwards above the ear towards the occipital artery, with which it anastomoses. Its offsets to the parts around are similar to those of the anterior, and it communicates with the artery of the opposite side over the top of the head.

Occipital artery. *Occipital artery* (*a*). The terminal part of this artery, after perforating the trapezius, divides into large and tortuous branches, which spread over the back of the head and the occipito-frontalis muscle. Communications take place with the artery of the opposite side, with the posterior part of the temporal, and with the following artery. Some offsets pass deeply to supply the occipito-frontalis muscle, the pericranium, and the bone.

Posterior auricular. The *posterior auricular artery* (*f*) appears in front of the mastoid process, and divides into two branches. One (mastoid) is directed backwards to supply the occipito-frontalis, and anastomose with the occipital artery. The other (auricular) is furnished to the retrahent muscle and the back of the pinna of the ear; and an offset from this pierces the pinna to be distributed on the opposite surface.

Veins of the scalp; The VEINS of the exterior of the head are so similar to the arteries, that a full notice of each is not required. All the veins corresponding with branches of the internal carotid artery enter the facial vein, whilst the rest open into the jugular veins. These superficial veins communicate both with the sinuses in the interior of the skull by means of small branches named *emissary*, and with the veins occupying the spongy substance (diploë) of the cranial bones.

how they join other veins. The *frontal vein* is directed towards the inner angle of the orbit, where it receives the *supra-orbital* vein, the two giving rise to the *angular* vein of the face: near its ending it receives small veins from the eyebrow, and from the upper eyelid and the nose. Both the *superficial temporal* and *posterior auricular* veins open into the external jugular; and the *occipital* joins the internal jugular vein.

Nerves of the scalp are: CUTANEOUS NERVES (fig. 2). The nerves of the scalp are furnished from cutaneous offsets of both cranial and spinal nerves. The half of the head anterior to the ear receives branches from three trunks of the fifth cranial nerve, and a few twigs from the facial nerve. All the rest of the head is supplied by spinal nerves (anterior and posterior primary branches), except close behind the ear, where there is an offset of the facial or seventh cranial nerve.

Supra-orbital nerve; The *supra-orbital nerve* (fig. 2, [6]) comes from the first trunk of the fifth nerve, and escapes from the orbit with its companion artery; whilst beneath the occipito-frontalis muscle, the nerve gives offsets to it and the orbicularis palpebrarum, as well as to the pericranium. In the orbicularis a communication is established between this and the facial nerve. Finally the nerve ends in two cutaneous branches, which ramify in the teguments:—

its two cutaneous and One of these (inner) soon pierces the occipito-frontalis, and reaches upwards as high as the parietal bone. The other branch

(outer) is of larger size, and perforating the muscle higher up, extends over the arch of the head as far as the ear.

As the nerve escapes from the supra-orbital notch it furnishes some *palpebral* filaments to the upper eyelid. palpebral branches.

Fig. 2.*

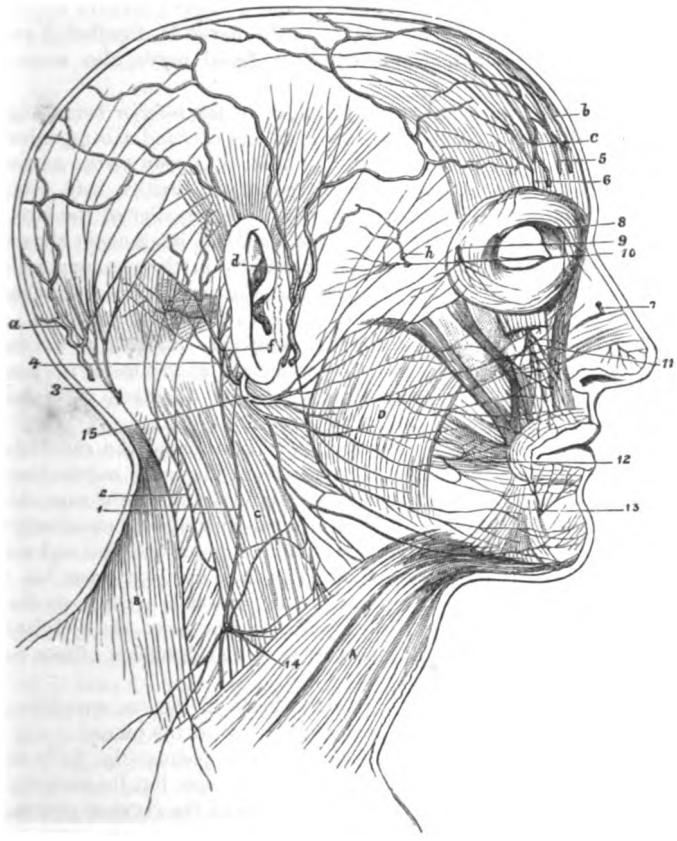

At the inner angle of the orbit is the small *supra-trochlear branch* (fig. 2, 5) of the same nerve. It ascends to the forehead close to the bone, and piercing the muscular fibres ends in the Supra-trochlear branch,

* Cutaneous *nerves* of the scalp. 1. Great auricular nerve. 2. Small occipital. 3. Great occipital. 4. Posterior auricular of the facial. Auriculo-temporal (not numbered) in front of the ear, by the side of the temporal artery, *d*. 5. Supra-trochlear. 6. Supra-orbital. 10. Superficial temporal of the upper maxillary, and crossing it are the superficial temporal branches of the facial nerve. Cutaneous *arteries* of the scalp. *a*. Occipital artery. *b*. Frontal. *c*. Supra-orbital. *d*. Superficial temporal. *f*. Posterior auricular. *h*. Lateral superficial temporal.

integument. Branches are given from it to the orbicularis and corrugator supercilii, and some *palpebral* twigs enter the eyelid.

palpebral branch.

Temporal nerves;

The *superficial temporal nerves* are derived from the second and third trunks of the fifth nerve, and from the facial nerve.

of superior maxillary;

The *temporal branch* of the *superior maxillary nerve* (second trunk of the fifth) is usually a slender twig (fig. 2, [10]), which perforates the temporal aponeurosis about a finger's breadth above the zygomatic arch. When cutaneous, the nerve is distributed on the temple, and communicates with the facial nerve, also sometimes with the next.

of inferior maxillary,

The *auriculo-temporal branch* (fig. 2, *d*) of the *inferior maxillary nerve* (third trunk of the fifth) lies near the ear, and accompanies the temporal artery to the top of the head. As soon as the nerve emerges from beneath the parotid gland, it divides into two terminal branches :—The more posterior is the smaller of the two, and supplies the attrahens aurem muscle and the integument above the ear. The other branch ascends vertically in the teguments to

its auricular branch;

the top of the head. The nerve also furnishes an *auricular* branch (upper) to the anterior part of the ear above the auditory meatus.

and of facial nerve.

The *temporal branches* of the *facial nerve* are directed upwards over the zygomatic arch and the temporal aponeurosis to the orbicularis palpebrarum muscle : they will be described with the dissection of the trunk of the facial nerve.

Posterior auricular nerve has

The *posterior auricular nerve* (fig. 2, [4]) lies behind the ear with the artery of the same name. It arises from the facial nerve close to the stylo-mastoid foramen, and ascends in front of the mastoid process. Soon after the nerve becomes superficial it communicates with the great auricular nerve, and divides into an occipital and an auricular branch, which are distributed as their names express :—

occipital branch,

The *occipital branch* is long and slender, and ends in the posterior belly of the occipito-frontalis muscle. It lies near the occipital bone, enveloped in dense fibrous structure, and furnishes offsets to the integuments.

and auricular.

The *auricular branch* ascends to the back of the ear, supplying the retrahent muscle and the posterior surface of the pinna.

Great auricular nerve.

The *great auricular nerve* of the cervical plexus (fig. 2, [1]) is seen to some extent at the lower part of the ear, but its anatomy will be afterwards given with the description of the cervical plexus.

Great occipital nerve :

The *great occipital* (fig 2, [3]) is the largest cutaneous nerve at the back of the head, and is recognised by its proximity to the occipital artery. Springing from the posterior primary branch of the second cervical nerve, it perforates the muscles of the back of the neck, and divides on the occiput into numerous large offsets ; these spread over the posterior part of the occipito-frontalis muscle, ending mostly in the integument. As soon as the nerve pierces

junctions.

the trapezius, it is joined by an offset from the third cervical nerve ; and on the back of the head it communicates with the small occipital nerve.

Small occipital nerve

The *small occipital nerve* of the cervical plexus (fig. 2, [2]) lies midway between the ear and the preceding nerve, and is continued

upwards in the integuments higher than the level of the ear. It communicates with the nerve on each side, viz., the posterior auricular and the great occipital. Usually this nerve furnishes an *auricular* branch to the upper part of the ear at the cranial aspect, which supplies also the attollens aurem muscle.

has an auricular branch.

Section II.

INTERNAL PARTS OF THE HEAD.

Dissection. The skull is now to be opened, but before sawing the bone the dissector should detach, on the right side, the temporal muscle nearly down to the zygoma, without separating the fascia of the same name from the fleshy fibres; and all the remaining soft parts are to be divided by an incision carried around the skull, about one inch above the margin of the orbit at the forehead, and as low as the protuberance of the occiput behind.

Dissection to open the skull.

The cranium is to be sawn in the same line as the incision through the soft parts, but the saw is to cut only through the outer osseous plate. The inner plate is to be broken through with a chisel, in order that the subjacent membrane of the brain (dura mater) may not be injured. The skull cap is next to be forcibly detached by inserting the fingers between the cut surfaces in front, and the dura mater will then come into view.

Precautions in cutting through the bone.

The DURA MATER is the most external of the membranes investing the brain. It is a strong, fibrous structure, which serves as an endosteum to the bones, and supports the cerebral mass. Its outer surface is rough, and presents, now the bone is separated from it, numerous small fibrous and vascular processes; but these are most marked along the line of the sutures, where the attachment of the dura mater to the bone is the most intimate. Ramifying on the upper part of the membrane are branches of the large meningeal vessels.

Dura mater.

Appearance of outer surface.

Small granular bodies, glands of Pacchioni, are also seen along the middle line. The number of these bodies is very variable; they are found but seldom before the third year, but generally after the seventh, and they increase with age. Occasionally the surface of the skull is indented by these so-called glands.

Glands of Pacchioni.

Dissection. For the purpose of seeing the interior of the dura mater, divide this membrane with a scissors close to the margin of the skull, except in the middle line before and behind where the superior longitudinal sinus lies. The cut membrane is then to be raised on the right side towards the top of the head; and the veins connecting it with the brain may be broken through.

Cut through the dura mater.

The inner surface of the dura mater is smooth and polished; and this appearance is due to an epithelial layer similar to that lining serous membranes.

Inner surface.

This external envelope of the brain consists of white fibrous and

Structure,

elastic tissues so disposed as to give rise to two strata, viz. an external or endosteal, and an internal or supporting. At certain spots those layers are slightly separated, and form thereby the spaces or sinuses for the passage of the venous blood. Moreover the innermost layer sends processes between different parts of the brain, forming the falx, tentorium, &c.

and processes.

Falx.

The *falx cerebri* (fig. 3) is the process of the dura mater, in shape like a sickle, which dips in the middle line between the hemispheres of the large brain. Its form and extent will be evident if the right half of the brain is gently separated from it. Narrow and pointed in front, where it is attached to the crista galli of the ethmoid bone, it widens posteriorly, and joins a horizontal piece of the dura mater named the tentorium cerebelli. The upper border is convex, and is fixed to the middle line of the skull as far backwards as the occipital protuberance; and the lower or free border, concave, is turned towards the central piece of the brain (corpus callosum), with which it is in contact posteriorly.

Form and attachments.

Borders.

Sinuses in it.

In this fold of the dura mater are contained the following sinuses:—the superior longitudinal along the convex border, the inferior longitudinal in the hinder part of the lower edge, and the straight sinus at the line of junction between it and the tentorium.

Superior longitudinal sinus.

The *superior longitudinal sinus* (fig. 3, *b*) extends from the ethmoid bone to the occipital protuberance. Its position in the convex border of the falx will be made manifest by the escape of blood through numerous small veins, when pressure is made from before back with the finger along the middle line of the brain.

Situation and ending; its interior.

When the sinus is opened it is seen to be narrow in front, and to widen behind, where it ends in a common point of union of certain sinuses (torcular Herophili) at the centre of the occipital bone. Its cavity is triangular in form, with the apex of the space turned to the falx; and across it are stretched small tendinous cords —chordæ Willisii—near the openings of some of the cerebral veins. Occasionally small glandulæ Pacchioni are present in the sinus.

Veins opening into it.

The sinus receives small veins from the substance and exterior of the skull, and larger ones from the brain; and the blood flows backwards in it. The cerebral veins open chiefly at the posterior part of the brain, and lie for some distance against the wall of the sinus before they perforate the dura mater; their course is directed from behind forwards, so that the current of the blood in them is evidently opposed to that in the sinus: this disposition of the veins may be seen on the left side of the brain, where the parts are undisturbed.

Current of blood in it.

Directions for removal of brain.

Directions. Before the rest of the dura mater can be examined, the brain must be taken from the head. To facilitate its removal, let the head incline backwards, whilst the shoulders are raised on a block, so that the brain may be separated somewhat from the base of the skull. For the division of the cranial nerves a sharp scalpel will be necessary; and the nerves are to be cut longer on the one side than the other.

Mode of pro-

Removal of the brain. As a first step cut across the anterior part

of the falx cerebri, and the different cerebral veins entering the longitudinal sinus; rise and throw backwards the falx, but leave it uncut in the middle line behind. Gently raise with the fingers the frontal lobes and the olfactory bulbs of the large brain. Next cut through the internal carotid artery and the second and third nerves, which then appear; the large second nerve is placed on the inner, and the round third nerve on the outer side of the artery. A small branch of artery to the orbit should likewise be divided at this time.

ceeding, and parts cut in succession.

Anterior vessels and nerves;

The brain is now to be supported in the left hand, and the pituitary body to be dislodged with the knife from the hollow in the centre of the sphenoid bone. A strong horizontal process of the dura mater (tentorium cerebelli) comes into view at the back of the cranium. Along its free margin lies the small fourth nerve, which is to be cut at this stage of the proceeding. Make an incision through the tentorium on each side, close to its attachment to the temporal bone, without injuring the parts underneath: the following nerves, which will be then visible, are to be divided in succession. Near the inner margin of the tentorium is the fifth nerve, consisting of a large and small root; whilst towards the middle line of the skull is the long slender sixth nerve. Below the fifth, and somewhat external to it, is the seventh nerve with its facial and auditory parts, the former being anterior and the smaller of the two. Directly below the seventh are the three trunks of the eighth nerve in one line:—of these, the upper small piece is the glosso-pharyngeal; the flat band next below, the pneumo-gastric; and the long round nerve ascending from the spinal canal, the spinal accessory. The remaining nerve nearer the middle line is the ninth, which consists of two small pieces.

next the tent;

posterior nerves, and

After dividing the nerves, cut through the vertebral arteries as they wind round the upper end of the spinal cord. Lastly, cut across the spinal cord as low as possible, as well as the roots of the spinal nerves that are attached on each side. Then on placing the first two fingers of the right hand in the spinal canal, the cord may be raised, and the whole brain may be taken readily from the skull in the left hand.

vessels, and

lastly, the spinal cord.

Preservation of the brain. After removing some of the membranes from the upper part, and making a few apertures through them on the under surface, the brain may be immersed in spirit to harden the texture; and methylated spirit may be used on account of its cheapness. Placing the brain upside down on a piece of calico long enough to wrap over it, put it in the spirit.

How to preserve the brain.

Examination of the brain. At the end of two or three days the dissector should examine the other membranes, and the vessels. As soon as the vessels have been learnt, the membranes are to be carefully removed from the surface of the brain, without detaching the different cranial nerves at the under surface. The brain may remain in the spirit till the dissection of the head and neck has been completed, but it should be turned over occasionally to allow the spirit to penetrate its substance.

Examination of it.

The description of the brain and its vessels will be found after that of the head and neck (p. 178).

Directions. *Directions.* After setting aside the brain, the anatomy of the dura mater, and the vessels and nerves in the base of the skull should be proceeded with. For this purpose raise the head to a convenient height, and fasten the tentorium in its natural position with a few stitches. The dissector should be furnished with the base of a skull while studying the following parts.

Dura mater in base of skull; *Dura mater.* At the base of the cranium the dura mater is much more closely united to the bones than it is at the top of the skull. Here it dips into the different inequalities of the osseous surfaces; and it sends processes through the several foramina, which join for the most part the pericranium, and furnish sheaths to the nerves.

its prolongations Beginning the examination in front, the membrane will be found to send a prolongation into the foramen cæcum, as well as a series of tubes through the apertures in the cribriform plate of the ethmoid bone. Through the sphenoidal fissure it joins the periosteum of the orbit; and through the optic foramen a covering is

and connections to bone. continued on the optic nerve to the eyeball. Behind the sella Turcica, the dura mater adheres closely to the basilar process of the occipital bone; and it may be traced into the spinal canal through the foramen magnum, to the margin of which it is very firmly united.

Tentorium cerebelli; The *tentorium cerebelli* is the piece of the dura mater which is interposed in a somewhat horizontal position between the small brain (cerebellum), and the posterior part of the large brain (cerebrum).

surfaces, Its upper surface is raised along the middle, where it is joined by the falx cerebri, and is hollowed laterally for the reception of the back part of the cerebral hemispheres. Its under surface touches the little brain, and is joined by the falx cerebelli.

edges, The anterior concave margin is free, except at the ends where it is fixed by a narrow slip to each anterior clinoid process. The posterior or convex edge is connected to the following bones:—occipital (transverse groove), inferior angle of the parietal, petrous portion of the temporal (upper border), and posterior clinoid process of the sphenoid.

and the sinuse in it. Along the centre of the tentorium is the straight sinus: and in the attached edge are the lateral and the superior petrosal sinus on each side.

Falx cerebri. *Falx cerebri.* The characters of this fold have been given in page 10.

Falx cerebelli The *Falx cerebelli* has the same position below the tentorium as the falx cerebri above that fold. It is much smaller than the falx of the cerebrum, and will appear on detaching the tentorium. Triangular in form, this fold is adherent to the middle ridge of the occipital bone below the protuberance, and projects between the hemispheres of the small brain. Its base is directed to the tentorium; and the apex reaches the foramen magnum, to each side

of which it gives a small slip. In it is contained the occipital sinus. contains occipital sinus.

The SINUSES are venous spaces between the layers of the dura mater, into which blood is received. All the sinuses open either into a large space named torcular Herophili, opposite the occipital protuberance; or into the two cavernous sinuses on the sides of the body of the sphenoid bone. Sinuses of the skull.

A. The TORCULAR HEROPHILI (fig. 3, *a*) is placed in the tentorium, opposite the centre of the occipital bone. It is of an irregular Occipital centre.

Fig. 3.*

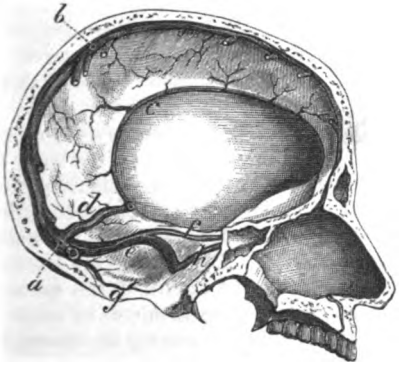

shape, and numerous sinuses open into it, viz., the superior longitudinal above, and the occipital below; the straight in front, and the lateral sinus on each side.

The *superior longitudinal sinus* has been already described (see p. 10). Superior and

The *inferior longitudinal sinus* (fig. 3, *c*) resembles a small vein, and is contained in the lower border of the falx cerebri at the posterior part. This vein receives blood from the falx and the larger brain, and ends in the straight sinus (*d*) at the edge of the tentorium. Inferior longitudinal.

The *straight sinus* (fig. 3, *d*) lies along the middle of the tentorium, and seems to continue the preceding sinus to the common point of union. Its form is triangular, like the superior longitudinal. Joining it are the inferior longitudinal sinus, the veins of Galen from the interior of the large brain, and some small veins from the upper surface of the cerebellum. Straight sinus.

The *occipital sinus* (fig. 3, *g*) is a small space in the falx cerebelli, which reaches to the foramen magnum, and collects the blood from the occipital fossæ. This sinus may be double. Occipital sinus.

The *lateral sinus* (fig. 3, *e*) is the channel by which most of the Lateral sinus,

* Some of the sinuses of the skull. *a*. Torcular Herophili. *b*. Superior longitudinal sinus. *c*. Inferior longitudinal. *d*. Straight sinus. *e*. Lateral sinus. *g*. Occipital sinus. *f*. Superior, and *h*, inferior petrosal sinus.

blood passes from the skull. There is one on each side, right and left, which extends from the occipital protuberance to the foramen jugulare, where it ends in the internal jugular vein. In this extent the sinus occupies the winding groove in the interior of the skull between the two points of bone before mentioned: and the right is frequently larger than the left.

position to bone,

Besides small veins from the brain, it is joined by the superior petrosal sinus (*f*), opposite the upper edge of the petrous portion of the temporal bone; and by the inferior petrosal (*h*) at the foramen jugulare. Oftentimes it communicates with the occipital vein through the mastoid foramen, and sometimes with veins of the diploë of the skull.

and sinuses joining it:

The foramen jugulare is divided into three compartments by bands of the dura mater. Through the posterior interval the lateral sinus passes; through the anterior the inferior petrosal sinus; and through the central one the pieces of the eighth nerve.

situation in the foramen jugulare.

Dissection. To examine the cavernous sinus on the left side, cut through the dura mater by the side of the body of the sphenoid bone from the anterior to the posterior clinoid process, and internal to the position of the third nerve: behind the clinoid process, let the knife be directed inwards for about half the width of the basilar part of the occipital bone. By placing the handle of the scalpel in the opening thus made, the extent of the space will be defined. A probe or a blow-pipe will be required, in order that it may be passed into the different sinuses joining the cavernous centre.

Dissection.

B. The CAVERNOUS SINUS, which has been so named from the reticulate structure in its interior, is situate on the side of the body of the sphenoid bone. This space, resulting from the separation of the two layers of the dura mater, is of an irregular shape, and extends from the sphenoidal fissure to the tip of the petrous portion of the temporal bone.

Cavernous sinus

The piece of dura mater bounding the sinus externally is of some thickness, and contains in its substance the third and fourth nerves, with the ophthalmic trunk of the fifth nerve; these lie in their numerical order from above down.

has nerves in outer wall;

The cavity of the sinus is larger behind than before, and in it are shreds of fibrous tissue with small vessels. Through the space winds the trunk of the internal carotid artery surrounded by the sympathetic, with the sixth nerve on the outer side of the vessel; but all these are shut out from the blood in the space by a thin lining membrane.

contains carotid artery and sixth nerve;

The cavernous sinus receives the ophthalmic vein of the orbit, some inferior cerebral veins, and twigs from the pterygoid veins outside the skull. It communicates with its fellow on the opposite side by the circular and transverse sinuses; and its blood is transmitted to the lateral sinus by the superior and inferior petrosal channels.

and is joined by the following sinuses, viz.

The *circular sinus* lies around the pituitary body, and reaches from the one cavernous sinus to the other across the middle line. Besides serving as the means of communication between those

Circular sinus,

sinuses, it receives small veins from the pituitary body. This sinus is usually destroyed by the removal of the pituitary body.

The *transverse* or *basilar sinus* crosses the basilar process of the occipital bone, on a level with the petrous part of the temporal bone, and unites the opposite cavernous sinuses. A second transverse sinus is sometimes found nearer the foramen magnum. Transverse sinus,

The *superior petrosal sinus* (fig. 3, *f*) lies in a groove in the upper edge of the petrous part of the temporal bone, and extends between the cavernous and lateral sinuses. A small vein from the cerebellum, and another from the internal ear, are received into it. Superior petrosal,

The *inferior petrosal sinus* (fig. 3, *h*) extends between the same sinuses as the preceding, and lies in a groove along the line of junction of the petrous part of the temporal with the basilar process of the occipital bone; it is joined by a small vein from the outside of the skull, through the foramen lacerum in the base of the cranium. This sinus passes through the anterior compartment of the jugular foramen, and ends in the internal jugular vein. Inferior petrosal.

MENINGEAL ARTERIES. These arteries supplying the cranium and the dura mater come through the base of the skull; they have been named from their situation in the three fossæ, anterior, middle, and posterior meningeal. Arteries of dura mater are;—

The *anterior meningeal* are very small branches of the ethmoidal arteries (p. 46), which enter the skull by apertures between the frontal and ethmoid bones: they are distributed to the dura mater over and near the ethmoid bone. Anterior meningeal,

The *middle meningeal* arteries are three in number: two, named large and small, are derived from the internal maxillary trunk; and the third is an offset of the ascending pharyngeal artery. Middle meningeal,

a. The *large meningeal branch* of the internal maxillary artery appears through the foramen spinosum of the sphenoid bone, and ascends towards the anterior inferior angle of the parietal bone. At this spot the vessel enters a deep groove in the cranium, and ends in ramifications which spread over the side of the head, some of them reaching to the top and the occiput, whilst others perforate the bone, and end on the exterior of the head. Two *veins* accompany the artery. from internal maxillary; its veins,

Branches. As soon as the artery comes into the cranial cavity, it furnishes branches to the dura mater and osseous structure, and to the ganglion of the fifth nerve. One small offset, *petrosal*, enters the hiatus Fallopii, and supplies the surrounding bone (Hyrtl). One or two branches pass into the orbit, and anastomose with the ophthalmic artery. gives branches to dura mater and bone.

b. The *small meningeal* branch is an offset of the large one outside the skull, and is transmitted through the foramen ovale to the membrane lining the middle cranial fossa. Small meningeal.

c. Another *meningeal branch* from the ascending pharyngeal artery comes through the foramen lacerum (basis cranii). This is seldom injected, and is not often visible. One of ascending pharyngeal.

The *posterior meningeal branches* are small, and are furnished by the occipital and vertebral arteries. Posterior meningeal,

from occipital and vertebral.

That from the occipital, one on each side, enters the skull by the jugular foramen; and that from the vertebral arises opposite the foramen magnum. Both vessels ramify in the posterior fossa of the skull.

Nerves of dura mater.

MENINGEAL NERVES. Offsets to the dura mater are said to be derived from the fourth, fifth, glosso-pharyngeal, and vagus, cranial nerves; and from the sympathetic nerve. To make these nerves apparent, it would be necessary to steep the dura mater in diluted nitric acid.

Cranial nerves in the base of the skull:

CRANIAL NERVES (fig. 4). The cranial nerves pass from the encephalon through apertures in the base of the skull. As each leaves the cranium it is invested by processes of the membranes of the brain, which are thus disposed:—those of the dura mater and pia mater are lost on the nerve; whilst that of the arachnoid membrane is reflected back, after a short distance, to the interior of the skull. Some of the nerves, those in the middle fossa of the skull for instance, receive sheaths of the dura mater before they approach the foramina of transmission. The nerves will be referred to now as nine pairs, but notice will be subsequently taken of a different mode of enumerating them. Only part of the course of each nerve will be seen at this stage, the rest will be learnt in the dissection of the base of the brain.

only partly seen.

Olfactory nerve,

The FIRST NERVE (fig. 33) ends anteriorly in the enlargement of the olfactory bulb. This swelling lies on the cribriform plate of the ethmoid bone, and supplies about twenty branches to the nose through the small foramina in the subjacent bone. These delicate nerves are surrounded by prolongations of the membranes of the brain, and their arrangement will be noted in the dissection of the nose.

ends in the nose.

Optic nerve enters the eye.

The SECOND NERVE (fig. 4, 2) diverging to the eyeball from its commissure, enters the orbit through the optic foramen; accompanying the nerve is the ophthalmic artery.

Dissection of third and fourth nerves;

Dissection. The third and fourth nerves, and the ophthalmic trunk of the fifth nerve, lie in the outer wall of the cavernous sinus; and to see them, it will be necessary to trace them through the dura mater towards the orbit.

of fifth nerve.

Afterwards the student should follow outwards the roots of the fifth nerve into the middle fossa of the skull, as in fig. 4, taking away the dura mater from them, and from the surface of the large Gasserian ganglion which lies on the point of the petrous portion of the temporal bone. From the front of the ganglion arise other two large trunks besides the ophthalmic, viz., superior and inferior maxillary, and these should also be traced to their apertures of exit from the skull. If the dura mater is removed entirely from the bone near the nerves a better dissection will be obtained.

Motor oculi nerve

The THIRD NERVE (fig. 4, 3) is destined for the muscles of the orbit. It enters the wall of the cavernous sinus near the anterior clinoid process, and is deprived at that spot of its tube of arachnoid membrane. In the wall of the sinus it is placed above the

other nerves ; but when it is about to enter the orbit through the sphenoidal fissure, it sinks below the fourth and a part of the fifth, and divides into two branches.

Near the orbit the nerve is joined by one or two delicate filaments of the cavernous plexus (p. 20). passes to orbit.

The FOURTH NERVE (fig. 4, 4) courses forwards, like the preceding, to one muscle in the orbit. It is the smallest of the Trochlear nerve

Fig. 4.*

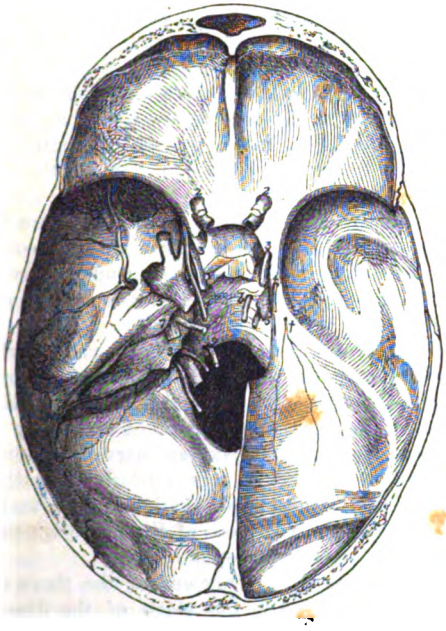

nerves in the wall of the sinus, and is placed below the third ; but as it is about to pass through the sphenoidal fissure it rises higher than all the other nerves.

In the wall of the sinus the fourth nerve is joined by twigs of the sympathetic ; and it is sometimes united with the ophthalmic trunk of the fifth. in the wall of sinus.

FIFTH NERVE (fig. 4, 5). This nerve is distributed to the face and head, and consists of two parts or roots—a large or sensory, and a small or motory. Trifacial nerve has two roots.

The *large root* of the nerve passes through an aperture in the Large root, and

* Cranial nerves in the base of the skull. The dura mater has been removed in the middle fossa, on the left side, to show the nerves in the wall of the cavernous sinus, and especially the ganglion, and the three trunks of the fifth nerve. Each nerve, except the first which is absent, is marked by its corresponding numeral. On the right side the dura mater is untouched.
† Offsets to the dura mater from the fifth nerve.

dura mater into the middle fossa of the base of the skull, where it enters immediately the Gasserian ganglion.

Gasserian ganglion on it;

The *ganglion of the root of the fifth nerve* (Gasserian ganglion), placed in a depression on the point of the petrous part of the temporal bone, is flattened, and is nearly as wide as the thumb-nail. The upper surface of the ganglion is closely united to the dura mater, and presents a semilunar elevation, whose convexity looks forwards. Some filaments from the plexus of the sympathetic on the carotid artery join its inner side.

gives three branches.

Branches. From the front of the ganglion proceed the three following trunks:—The ophthalmic nerve, the first and highest, is destined for the orbit and forehead. Next in order is the superior maxillary nerve, which leaves the skull by the foramen rotundum, and ends in the face below the orbit. And the last, or the inferior maxillary nerve, passes through the foramen ovale to reach the lower jaw, the lower part of the face, and the tongue.

Small root.

The *smaller root* lying in the same tube of the dura mater as the large one, passes beneath the ganglion, without communicating with it, and joins only one of the three trunks derived from the ganglion: if the ganglion be raised, this root will be seen to enter the inferior maxillary nerve.

Difference in the use of the roots.

Those branches of the ganglion which are unconnected with the smaller or motor root, viz. the ophthalmic and superior maxillary, are solely nerves of sensibility; but the inferior maxillary, which is compounded of both roots, is a nerve of sensibility and motion. But the whole of the inferior maxillary nerve has not this double function, for the motor root is mixed nearly altogether with the part which supplies the muscles of the lower jaw; and it is, therefore, chiefly that small mixed piece of the nerve which possesses a twofold action, and resembles a spinal nerve.

Ophthalmic nerve enters orbit,

The *ophthalmic nerve* is the only one of the three trunks which needs a more special notice in this stage of the dissection. It is continued through the sphenoidal fissure and the orbit to the forehead. In form it is a flat band, and is contained in the wall of the cavernous sinus below the third and fourth nerves. Near the orbit it divides into three branches (p. 40).

supplies dura mater in its course.

In this situation it is joined by filaments of the cavernous plexus of the sympathetic, and gives a small *recurrent* filament (fig. 4, †) to that part of the dura mater forming the tentorium cerebelli (Arnold).

Abducens nerve is in cavernous sinus;

The SIXTH NERVE (fig. 4, [6]) enters the orbit through the sphenoidal fissure, and supplies one of the orbital muscles. It pierces the dura mater behind the body of the sphenoid bone, and crosses the space of the cavernous sinus, instead of lying in the outer wall with the other nerves.

joins sympathetic.

In the sinus the nerve is placed close against the outer side of the carotid artery; and it is joined by one or two large branches of the sympathetic nerve surrounding that vessel.

Seventh

SEVENTH NERVE according to Willis (fig. 4, [7]). This cranial

nerve consists of two trunks, facial and auditory, and both enter the meatus auditorius internus. In the bottom of the meatus they separate; the facial nerve courses through the aqueduct of Fallopius to the face, and the auditory nerve is distributed to the internal ear. nerve has two parts.

EIGHTH NERVE (fig. 4, [8]). Three trunks are combined in the eighth cranial nerve of Willis, viz. glosso-pharyngeal, pneumo-gastric, and spinal accessory. All three pass through the central compartment of the foramen jugulare, but all are not contained in one tube of the membranes of the brain. The glosso-pharyngeal nerve is external to the other two, being separated from them by the inferior petrosal sinus, and has distinct sheaths of the dura mater and the arachnoid membrane; but the pneumo-gastric and spinal accessory nerves are inclosed in the same tube of the dura mater, only the sheaths of the arachnoid intervening between them. Eighth nerve has three parts; their passage through foramen jugulare.

The NINTH NERVE (fig. 4, [9]) is the motor nerve of the tongue, and consists of two small pieces, which pierce separately the dura mater opposite the anterior condyloid foramen; these unite after passing through that aperture. Ninth nerve.

Dissection. The dissector may now return to the examination of the trunk of the carotid artery as it winds through the cavernous sinus. Dissection of carotid,

On the opposite side of the head, viz. that on which the nerves in the wall of the cavernous sinus are untouched, an attempt may be made to find two small plexuses of the sympathetic on the carotid artery, though in an injected body this dissection is scarcely possible. of sympathetic plexuses:

One of these (cavernous) is near the root of the anterior clinoid process; and to bring it into view it will be necessary to cut off that piece of bone, and to dissect out with care the third, fourth, fifth, and sixth nerves, looking for filaments between them and the plexus. Another plexus (carotid), joining the fifth and sixth nerves, surrounds the artery as this enters the sinus. cavernous carotid.

The INTERNAL CAROTID ARTERY appears in the base of the skull at the apex of the petrous part of the temporal bone. In its ascent to the brain the vessel lies in the space of the cavernous sinus, along the side of the body of the sphenoid bone, and makes two remarkable bends, so as to look like the letter S reclined. At first the artery ascends to the posterior clinoid process; it is then directed forwards to the root of the anterior process of the same name; and lastly it turns upwards internal to this last point of bone, perforates the dura mater bounding the sinus, and divides into cerebral arteries at the base of the brain. In this course the artery is enveloped by nerves derived from the sympathetic in the neck (p. 115). Internal carotid artery winds through cavernous sinus.

The *branches* of the artery here are few. In the sinus there are some small arteries (arteriæ receptaculi) for the supply of the dura mater and the bone, the nerves, and the pituitary body; and at the anterior clinoid process the ophthalmic branch arises. Branches to dura mater.

The terminal branches of the carotid will be seen in the dissection of the base of the brain (p. 182).

Sympathetic forms

SYMPATHETIC NERVE. Around the carotid artery is a prolongation of the sympathetic nerve of the neck, which forms the following plexuses :—

carotid plexus,

The *carotid plexus* is situate on the outer side of the vessel, at its entrance into the cavernous sinus, and communicates with the sixth nerve and the Gasserian ganglion.

cavernous plexus;

The small *cavernous plexus* is placed below the bend of the artery which is close to the anterior clinoid process, and is connected with that offset of the upper cervical ganglion which courses along the inner side of the carotid artery. Filaments from the plexus unite with the third, fourth, and ophthalmic nerves. One filament is also furnished to the lenticular ganglion in the orbit, either separately from, or in conjunction with the nasal nerve.

union with cranial nerves.

Distribution.

After forming those plexuses, the nerves surround the trunk of the carotid, and are lost chiefly in the cerebral membrane named pia mater; but some ascend on the cerebral and ophthalmic branches of that vessel, and one offset is said to enter the eyeball with the central artery of the retina.

Three petrosal nerves.

Petrosal nerves (fig. 35). Beneath the Gasserian ganglion is the *large superficial petrosal nerve* (fig. 35, [2]) entering the hiatus Fallopii to join the facial nerve. External to this is occasionally seen another small *petrosal* nerve (fig. 35, [4]) (*external superficial*), which springs from the sympathetic on the large meningeal artery, and enters the bone to join the facial nerve. A third, the *small petrosal* nerve (fig. 35, [3]), is contained in the substance of the temporal bone. The source, and the destination of those three small nerves will be afterwards learnt. It will suffice now for the student to note the two first, and to see that they are kept moist and fit for examination at a future time.

Two seen in base of skull.

Directions for preserving parts.

Directions. Now the base of the skull has been completed a preservative fluid or salt should be applied, and the flaps of the teguments should be stitched together over all.

SECTION III.

DISSECTION OF THE FACE.

Directions.

Directions. The left side of the face may be used for learning the muscles and vessels, and the right side is to be reserved for the nerves.

Position of body.

Position. The previous position of the head for the examination of the base of the skull will require to be changed :—the head is to be lowered, and the side of the face to be dissected is to be put upwards and fixed with hooks.

Dissection.

Dissection. As a preparatory step, the muscular fibres of the apertures may be made slightly tense by inserting a small quantity

of tow or cotton wool between the eyelids and the eyeball, and between the lips and the teeth.

How to raise the skin from muscle of eyelids,

First lay bare the sphincter muscle of the eyelids by a skin-deep circular incision over the margin of the orbit, and by raising the skin of the lids towards the aperture of the eye. Much care must be taken in detaching the skin from the thin, and oftentimes pale fibres of the orbicular muscle in the lids, else they will be cut away in consequence of the little areolar tissue between the two.

from the face,

Next the integument is to be removed from the side of the face by one incision in front of the ear, from above the zygomatic arch to the angle of the jaw, and then along the base of the jaw to the chin; and by another cut carried backwards horizontally from the corner of the mouth into the first. The flaps of skin are to be raised from behind forwards, and left adherent along the middle line.

from the side of nose,

On the side of the nose the skin is closely united to the subjacent parts, and must be detached with caution. Around the mouth are many fleshy slips extending both upwards and downwards from the orbicular muscle, but they are all marked so distinctly as to escape injury, with the exception of the small risorius muscle which goes from the corner of the mouth towards the ramus of the lower jaw. Whilst removing the fat from the muscles, each fleshy slip may be tightened with hooks.

and around mouth.

Facial vessels

The facial vessels and their branches will come into view as the muscles are cleaned; but the nerves may be disregarded on this side.

and parotid gland.

In front of the ear is the parotid gland, whose duct is to be preserved; this is on a level with the meatus auditorius, and pierces the middle of the cheek.

In the face the muscles surround the apertures.

MUSCLES OF THE FACE (fig. 6). The superficial muscles of the face are gathered around the apertures of the nose, eye, and mouth. An orbicular or sphincter muscle encircles the apertures of the eye and mouth; and other muscles are blended with each to enlarge the opening in the centre of the fibres. There are three distinct groups of muscles: one of the eyelids; another of the nostril; and a third of the aperture of the mouth. One of the muscles of mastication, viz. the masseter, is seen between the jaws.

Muscles of nose.

MUSCLES OF THE NOSE. These muscles are the following: pyramidalis nasi, compressor naris, levator alæ nasi, dilator naris, and depressor alæ nasi.

Pyramidalis nasi.

The PYRAMIDALIS NASI (fig. 5, [1]) is a small fleshy slip that covers the nasal bone, and is continuous above with the occipito-frontalis muscle. Over the cartilaginous part of the nose its fibres end in an aponeurosis, which joins that of the compressor naris. Along its inner border is the muscle of the opposite side.

Use.

Action. This muscle makes tight the skin over the nasal cartilages, but renders lax, and sometimes wrinkles transversely the skin towards the root of the nose.

Compressor naris.

COMPRESSOR NARIS. This muscle (fig. 5, [3]) is not well seen till after the examination of the following one. Triangular in shape, it *arises* by its apex from the canine fossa of the upper maxillary

bone. The fibres are directed inwards, spreading out at the same time, and end in an aponeurosis, which covers the cartilaginous part of the nose, and joins the tendon of the opposite muscle. This muscle is partly concealed by the next—the common elevator of the ala of the nose and the upper lip.

Use. *Action.* It stretches the skin over the cartilaginous part of the nose.

Elevator of wing of nose. The LEVATOR LABII SUPERIORIS ALÆQUE NASI (fig. 5, [2]) is placed by the side of the nose, and *arises* from the top of the nasal process of the upper maxillary bone, internal to the attachment of the orbicularis. As the fibres descend from the inner part of the orbit, the most internal are attached by a narrow slip to the wing of the nose, whilst the rest are blended inferiorly with the orbicularis oris. Near its origin the muscle is partly concealed by the orbicularis palpebrarum, but in the rest of its extent it is subcutaneous. Its outer border joins the elevator of the upper lip.

Fig. 5.*

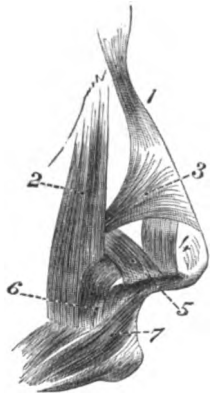

Use. *Action.* As the name expresses, it can raise the upper lip, and draw outwards the wing of the nose, dilating the aperture; but when the mouth is shut it can enlarge the nostril independently of the lip.

Dilator of nostril; anterior and posterior parts. *Dilatator Naris.* In the dense tissue on the outer side of the nostril are a few muscular fibres, both at the fore and back part of that aperture (fig. 5, [4], and [5]), to which the above name has been given by Theile: they are seldom visible without a lens. The *anterior* slip, [4], passes from the cartilage of the aperture to the integument of the margin of the nostril; and the *posterior*, [5], arising from the upper jawbone and the small sesamoid cartilages, ends also in the integuments of the nostril.

Use. *Action.* The fibres enlarge the nasal opening by raising and everting the outer edge.

Depressor of wing. The DEPRESSOR ALÆ NASI (fig. 5, [6]) will be seen if the upper lip is everted, and the mucous membrane is removed from the side of the frænum of the lip. It *arises* below the nose from a depression of the upper jawbone above the roots of the second incisor and canine teeth; and ascends to be *inserted* into the septum nasi and the posterior part of the ala of the nose.

Use. *Action.* By drawing down and turning in the edge of the dilated nostril, it restores the aperture to its usual size.

Four muscles of eyelids. MUSCLES OF THE EYELIDS. The muscles of the eyelids and eyebrow are four in number, viz. orbicularis palpebrarum, corrugator

* Muscles of the nose. 1. Pyramidalis nasi. 2. Common elevator of the nose and lip. 3. Compressor naris. 4 and 5. The two slips of the dilatator naris. 6. Depressor alæ nasi. 7. Orbicularis oris, attached to the septum nasi.

supercilii, levator palpebræ superioris, and tensor tarsi [o]: the two latter are dissected in the orbit, and will be described with it.

The ORBICULARIS PALPEBRARUM (fig. 6, [2]) is the sphincter muscle closing the opening between the eyelids. It is a flat and thin layer, which extends from the margin of the lids beyond the circumference of the orbit. From a difference in the characters of the fibres, a division has been made of them into two parts—outer and inner. Orbicularis palpebrarum: two parts.

The *external fibres* (orbital part), the best marked, are fixed only at one point, viz., the inner angle of the orbit. This attachment (origin) is connected with the surface and borders of the small tendo palpebrarum; above the tendon with the nasal process of the upper maxillary, and the internal angular process of the frontal bone; and below the tendon with the superior maxillary bone, and the margin of the orbit. From this origin the fibres are directed outwards, giving rise to ovals, which lie side by side, and increase in size towards the outer edge of the muscle where they project beyond the margin of the orbit. Orbital or external attached internally

The *internal fibres* (palpebral part), paler and finer than the outer, occupy the eyelids, and are fixed at both the outer and inner angles of the orbit. Internally (origin) they are united with the tendo palpebrarum, and externally (insertion) with the external tarsal ligament and the malar bone, and some few may blend with the orbital part. Close to the cilia or eyelashes the fibres form a small pale bundle, which is sometimes called *ciliary*. Internal or palpebral part, attached at the ends. Ciliary bundle.

The muscle is subcutaneous; and its circumference is blended above with the occipito-frontalis. Beneath the upper half of the orbicularis, as it lies on the margin of the orbit, is the corrugator supercilii muscle with the supra-orbital vessels and nerve; and beneath the lower half is part of the elevator of the upper lip. The outer fibres are joined occasionally by slips to other contiguous muscles below the orbit. Connection with parts.

Action. The inner fibres cause the lids to approach each other, shutting the eye; and in forced contraction the outer commissure is drawn inwards. In closure of the eye the lids move unequally —the upper being much depressed, and the lower slightly elevated and moved horizontally inwards. Use of inner and outer fibres.

When the outer fibres contract, the eyebrow is depressed, and the skin over the edge of the orbit is raised around the eye, so as to protect the ball. Elevation of the upper lip follows contraction of the outer part of the orbicularis, in consequence of fibres being prolonged to the levator labii superioris.

The CORRUGATOR SUPERCILII is beneath the orbicularis, near the inner angle of the orbit. Its fibres *arise* from the inner part of the superciliary ridge of the frontal bone, and are directed outwards to join the orbicular muscle about the middle of the orbital arch. It is a short muscle, and is distinguished by the closeness of its fibres. Corrugator supercilii blends with orbicularis.

Action. It draws inwards and downwards the mid-part of the Use.

[o] The tensor tarsi muscle (p. 49) is sometimes described as a part of the orbicularis.

eyebrow, wrinkling vertically the skin near the nose, and stretching that outside its point of insertion.

Muscles of the mouth.

MUSCLES OF THE MOUTH. The muscles of the aperture of the mouth consist of a sphincter; an elevator of the upper lip and angle of the mouth; an elevator and depressor of the lower lip and angle of the mouth; and retractors of the corner. Lastly, a wide muscle of the cheek closes the space between the jaws.

Fig. 6.*

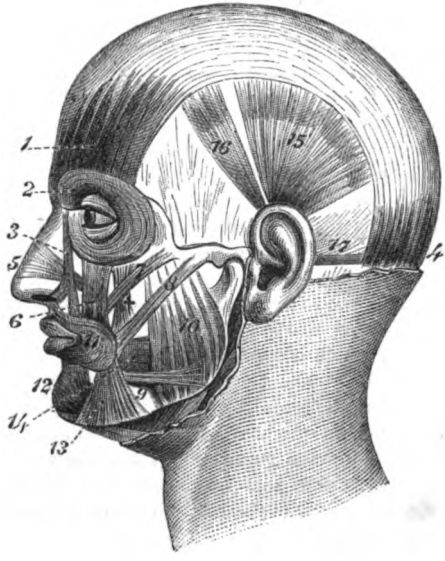

Sphincter of the mouth

The ORBICULARIS ORIS MUSCLE (fig. 6, [11]) surrounds the opening of the mouth, and is united with the several muscles acting on that aperture. It consists of two parts, inner and outer, which differ in the appearance and arrangement of the fibres, like the sphincter muscle of the eyelids.

consists of two parts,

inner or circular,

The *inner part* (fig. 5, [7]), whose fibres are pale in colour and fine in texture, forms a rounded thick fasciculus, which corresponds with the red margin of the lip. The fibres of this portion of the muscle, unattached to bone, blend with the buccinator at the corner of the mouth, and some pass from lip to lip.

not fixed to bone.

Outer, irregular,

The *outer part* is thin, wide, and more irregular in form, and is connected with the subjacent bone, besides its union with the

* 1. Occipito-frontalis, anterior belly; 4. Posterior belly. 2. Orbicularis palpebrarum. 3. Levator labii superioris alæque nasi. 5. Compressor nasi. 6. Levator labii superioris. 7. Zygomaticus minor (too large). 8. Zygomaticus major. 9. Risorius. 10. Masseter. 11. Orbicularis oris. 12. Depressor labii inferioris. 13. Depressor anguli oris. 14. Buccinator. † Levator anguli oris.

adjacent muscles. In the upper lip it is attached, on each side of the middle line, by one slip (naso-labial) to the back of the septum of the nose (fig. 5, 7) ; and by a thin stratum to the outer surface of the upper jaw, opposite the canine tooth, and external to the depressor of the wing of the nose. In the lower lip it is fixed on each side into the inferior jawbone, opposite the canine tooth, external to the levator labii inferioris muscle. To see these attachments the lip must be everted, and the mucous membrane carefully raised.

fixed to nose and to jaw-bones.

The inner margin of the muscle is free, and bounds the aperture of the mouth; while the outer edge blends with the different muscles that elevate or depress the lips and the angle of the mouth. Beneath the orbicularis in each lip is the coronary artery, with the mucous membrane and the labial glands.

Connections.

Action. Both parts of the muscle contracting, the lips are pressed together and projected forwards, and the aperture of the mouth is diminished transversely by the approximation of the corners towards each other.

Use of both parts.

The inner fibres acting alone will turn inwards the red part of the lip, and diminish the width of the buccal opening.

Inner alone.

The outer fibres press the lips against the dental arches, the free edges being protruded and somewhat everted. At the same time the centre part of the nose is depressed and the chin raised by means of the fleshy slips connected with those parts.

Outer alone

The LEVATOR LABII SUPERIORIS (fig. 6, 6) extends vertically from the lower margin of the orbit to the orbicularis oris. It *arises* from the upper maxillary and malar bones above the infra-orbital foramen, and blends inferiorly with the orbicularis oris. Near the orbit the muscle is overlapped by the orbicularis palpebrarum, but below that spot it is subcutaneous. By its inner side it joins the common elevator of the ala of the nose and upper lip ; and to its outer side lie the zygomatic muscles, the small one joining it. Beneath it are the infra-orbital vessels and nerve.

Elevator of upper lip.

Connections.

Action. By the action of this muscle the upper lip is raised, and the skin of the cheek is bulged below the eye.

Use.

The DEPRESSOR LABII INFERIORIS (fig. 6, 12) is opposite the elevator of the upper lip, and has much yellow fat mixed with its fibres. The muscle has a wide *origin* from a depression on the front of the lower jaw, reaching backwards from near the symphysis to a little beyond the hole for the labial vessels and nerve ; ascending thence it is united with the orbicularis in the lower lip. Its inner border joins in the lip the muscle of the opposite side ; and its outer is overlapped below by the depressor anguli oris.

Depressor of lower lip

is in the middle of chin.

Action. If one muscle contracts, the half of the lip of the same side is depressed and everted ; but by the use of both muscles, the whole lip is lowered and turned outwards, and rendered tense at the centre.

Use.

The LEVATOR LABII INFERIORIS (levator menti) is a small muscle on the side of the frænum of the lower lip, which is opposite the depressor of the ala of the nose in the upper lip. When the lip

Elevator of chin.

has been everted and the mucous membrane removed, the muscle will be seen to *arise* from a fossa near the symphysis of the lower jaw, and to descend to its *insertion* into the integument of the chin. Its position is internal to the depressor of the lip and the attachment of the orbicularis.

Use. *Action.* It indents the skin of the chin opposite its insertion, and assists in raising the lower lip.

Elevator of the angle. THE LEVATOR ANGULI ORIS (fig. 6, †) has well-marked fibres, and is partly concealed by the levator labii superioris. *Arising* from the canine fossa beneath the infra-orbital foramen, its fibres spread out towards the angle of the mouth where they are superficial to the buccinator, and mix with the rest of the muscles, but the greater number are continued into the depressor anguli oris and the lower lip.

Joins depressor.

Use. *Action.* This muscle elevates the corner of the mouth, and acts as an antagonist to the depressor.

Depressor of angle. The DEPRESSOR ANGULI ORIS (fig. 6, [13]) is triangular in shape ; it *arises* from the oblique line on the outer surface of the lower jaw ; and ascending to the angle of the mouth, its fibres are prolonged into the elevator of the angle. The muscle conceals the labial branches of the inferior dental vessels and nerve. At its origin the depressor is united with the platysma myoides, and near its insertion with the risorius muscle.

Use. *Action.* The angle of the mouth is drawn downwards and backwards by it, as is exemplified in a sorrowful countenance.

Zygomatic muscles; The ZYGOMATIC MUSCLES (fig. 6) are directed obliquely from the arch of the same name towards the angle of the mouth and the upper lip. One is longer and larger than the other ; they are therefore named major and minor.

large and The *zygomaticus major*,[1] arises from the outer part of the malar bone, and is inserted into the angle of the mouth.

small. The *zygomaticus minor*,[7] is attached to the malar bone anterior to the other, and blends with the fibres of the special elevator of the upper lip.

Use. *Action.* The large muscle inclines upwards and backwards the corner of the mouth ; and the small one assists the levator labii superioris in raising the upper lip.

Risorius muscle. The RISORIUS MUSCLE (Santorini) (fig. 6, [9]) is a thin and narrow bundle of fibres, sometimes divided into two or more parts, which arises externally from the fascia over the masseter muscle, and is connected internally with the apex of the depressor anguli oris.

Use. *Action.* The use of this muscle is indicated by its name, as it retracts the corner of the mouth in laughing.

Buccinator muscle. The BUCCINATOR (fig. 6, [14]) is the flat and thin muscle of the cheek, and occupies the interval between the jaws. The muscle *arises* from

Origin. the outer surface of the alveolar borders of the upper and lower maxillæ, as far forwards in each as the first molar tooth ; and in the interval between the jaws behind it is attached to a band of

Insertion at corners of the mouth. fascia—the pterygo-maxillary ligament. From the origin the fibres are directed forwards to the angle of the mouth, where they mix

with the other muscles and with both parts of the orbicularis; and as some of the central fibres descend to the lower lip whilst others ascend to the upper lip, a decussation takes place at the corner of the mouth.

On the cutaneous surface of the buccinator are the different muscles converging to the angle of the mouth; and crossing the upper part is the duct of the parotid gland, which perforates the muscle opposite the second upper molar tooth. Internally the muscle is lined by the mucous membrane of the mouth, and externally it is covered by a fascia (bucco-pharyngeal) that is continued to the pharynx. By its intermaxillary origin the buccinator corresponds with the attachment of the superior constrictor of the pharynx. Parts in contact with it.

Action. By one muscle the corner of the mouth is retracted, and the cheek wrinkled. By the action of both the aperture of the mouth is widened transversely. Use on aperture,

In mastication the cheek is pressed by the muscular contraction against the dental arches, when the corner of the mouth is fixed by the sphincter. on cheek,

In the expulsion of air from the mouth, as in whistling, the muscle is contracted so as to prevent bulging of the cheek; but in the use of a blow-pipe it is distended over the volume of air contained in the mouth, and drives out a continuous stream of air by its contraction. In expelling air.

The VESSELS OF THE FACE (fig. 17) are the facial and transverse facial arteries with their accompanying veins. The arteries are branches of the external carotid; and the facial vein is received into the internal jugular trunk. Arteries of the face.

The *facial artery* (fig. 17, *f*), a branch of the carotid, emerges from the neck, and appears on the lower jaw anterior to the masseter muscle. From this point the artery ascends in a tortuous manner, near the angle of the mouth and the side of the nose, to the inner angle of the orbit, where it anastomoses with the ophthalmic artery. The course of the vessel is comparatively superficial in the mass of fat of the inner part of the cheek. At first it is concealed by the platysma whilst crossing the jaw, but this thin muscle does not prevent pulsation being recognised during life; and near the mouth the large zygomatic muscle is superficial to it. The vessel rests successively on the lower jaw, buccinator muscle, elevator of the angle of the mouth, and elevator of the upper lip. Accompanying the artery is the facial vein, which is nearly a straight tube, and lies to the outer side. Facial artery: course, and connections.

Branches. From the outer side of the vessel unnamed branches are furnished to the muscles and integuments, some of which anastomose with the transverse facial artery. From the inner side are given the following branches:— Plan of the branches.

The *inferior labial branch* (*t*) runs inwards beneath the depressor anguli oris muscle, and is distributed between the lower lip and chin; it communicates with the inferior coronary, and with the labial branch of the inferior dental artery. Inferior labial.

Coronary branches (*r and s*). There is one for each lip (superior Two coronary

form an arch in each lip.

and inferior), which arise together or separately from the facial, and are directed inwards between the orbicular muscle and the mucous membrane of the lip, till they inosculate with the corresponding branches of the opposite side. From the arterial arches thus formed, offsets are supplied to the lips and labial glands. From

Branch to septum.

the arch in the upper lip a branch is given to each side of the septum of the nose,—*artery of the septum.*

Lateral nasal branch.

The *lateral nasal branch* (*p*) arises opposite the ala nasi, and passes beneath the levator labii superioris alæque nasi to the side of the nose, where it anastomoses with the internal nasal branch of the ophthalmic artery.

Angular branch.

The *angular branch* (*o*) is the terminal twig of the facial artery at the inner angle of the orbit, and joins with a branch (external nasal) of the ophthalmic artery.

Facial vein

The *facial vein* commences at the root of the nose in a small vein named angular (p. 6). It then crosses over the elevator of the

away from artery;

upper lip, and separating from the artery, courses beneath the large zygomatic muscle to the side of the jaw. Afterwards it has a short course in the neck to join the internal jugular vein.

joined by branches.

Branches. At the inner side of the orbit it receives veins from the lower eyelid, (*inferior palpebral*) and from the side of the nose. Below the orbit it is joined by the *infra-orbital vein*, also by a large branch, *anterior internal maxillary*, that comes from the pterygoid region; and thence to its termination by veins corresponding with the branches of the artery in the face and neck.

Transverse facial artery.

The *transverse facial artery* (fig. 17) is a branch of the temporal, and appears in the face at the anterior border of the parotid gland. It lies by the side of the parotid duct, with branches of the facial nerve, and distributes offsets to the muscles and integuments; some branches anastomose with the facial artery.

Lay bare the parotid.

Dissection. The parotid gland in front of the ear may be next displayed. To see the gland, raise the skin from the surface towards the ear by means of a cut from the base of the jaw to the anterior border of the sterno-mastoid muscle; this cut may be united with that made for the dissection of the posterior muscle of the ear. A strong fascia covers the gland, and is connected above and behind to the zygomatic arch and the cartilage of the ear, but is continued in front over the face; this is to be removed, so that the gland may be detached slightly from the parts around. The great auricular nerve will be seen ascending to the lobe of the ear; and one or two small glands rest on the surface of the parotid.

Parotid gland.

The PAROTID (fig. 16, [10]) is the largest of the salivary glands. It occupies the space between the ear and the lower jaw, and is named from its position. Its excretory duct enters the mouth through the middle of the cheek.

Irregular in shape:

The shape of the gland is irregular, and is determined somewhat by the bounding parts. Thus inferiorly, where there is not any resisting structure, the parotid projects into the neck, and comes into close proximity with the sub-maxillary gland, though separated

connections;

from it by a process of the cervical fascia; a line from the angle

of the jaw to the sterno-mastoid muscle marks usually the extent of the gland in this direction. Above the parotid is limited by the zygomatic arch and the temporal bone. Along the posterior part the sterno-mastoid muscle extends; but anteriorly the gland projects somewhat on the face, and in this direction a small accessory part, *socia parotidis*, is prolonged over the masseter. accessory part.

Connected with the anterior border is the excretory duct—duct of Stenson (*ductus Stenonis*, fig. 17), which crosses the masseter below the *socia parotidis*, and perforates the cheek obliquely opposite the second molar tooth of the upper jaw. The duct lies between the transverse facial artery and some branches of the facial nerve, the latter being below it. A line drawn from the meatus auditorius to a little below the nostril would mark the level of the duct in the face; and the central point of the line would be opposite the opening into the mouth. The length of the duct is about two inches and a half; and its capacity is large enough to allow a small probe to pass, but the opening into the mouth is much less. The duct reaches mouth: its length and size.

The cutaneous surface of the parotid is smooth, and one or two lymphatic glands are seated on it; but from the deep part processes are sent into the inequalities of the space between the jaw and the mastoid process. Surface of gland.

Dissection. By removing with caution the parotid gland, the hollows that it fills will come into view: at the same time the dissector will see the vessels and nerves that pass through it. An examination of the processes of the gland, and of the number of important vessels and nerves in relation with it, will demonstrate the dangers attending any operation on it. The duct may be opened, and a pin may be passed along it to the mouth, to show the diminished size of the aperture. Dissection to see deep parts.

Two large processes of the gland extend deeply into the neck. One dips behind the styloid process, and projects beneath the mastoid process and sterno-mastoid muscle, whilst it reaches also the deep vessels and nerves of the neck. The other piece is situate in front of the styloid process; it passes into the glenoid hollow behind the articulation of the lower jaw, and sinks beneath the ramus of that bone along the internal maxillary artery. Deep part sinks behind jaw.

Coursing through the middle of the gland is the external carotid artery, which ascends behind the ramus of the jaw, and furnishes the auricular, superficial temporal, and internal maxillary branches. Superficial to the artery lies the trunk formed by the junction of the temporal and internal maxillary veins, from which the external jugular vein springs; and this common trunk, receiving some veins from the parotid, is connected with the internal jugular vein by a branch through the gland.* Crossing the gland from behind Vessels and nerves in the gland

* Oftentimes there is a different arrangement of these veins. In such case the external jugular is continued from the occipital (half or all) and posterior auricular veins; whilst the temporal and internal maxillary veins unite to form a trunk (temporo-maxillary), which receives the facial below the jaw, and opens into the internal jugular vein opposite the upper border of the thyroid cartilage. When this condition exists, the temporo-maxillary vein accompanies the external carotid artery.

forwards is the trunk of the facial nerve, which passes over the artery, and distributes its branches through the parotid. The superficial temporal branch of the inferior maxillary nerve lies above the upper part of the glandular mass; and offsets of the great auricular nerve pierce the gland at the lower part, and join the facial.

Structure of gland.

The *structure* of the parotid resembles that of the other salivary glands. The glandular mass is divided into numerous small lobules by intervening processes of fascia; and each lobule consists of a set of the fine closed saccular extremities of the branched excretory duct, which are lined by flattened and nucleated epithelium, and surrounded by capillary vessels. These little sacs form by their aggregation the mass of each lobule.

From the lobules issue small ducts, which unite to form larger tubes, and finally all the ducts of the gland are collected into one. The common duct (duct of Stenson) is composed of an external fibrous coat, consisting of white and elastic fibres; and of an internal mucous coat which is clothed with columnar epithelium.

The duct has two coats.

Vessels and nerves.

The parotid receives its *arteries* from the external carotid; and its *nerves* from the sympathetic, auriculo-temporal of the fifth, facial, and great auricular. Its *lymphatics* join those of the neck.

Molar glands.

Two or three small *molar glands* lie along the origin of the buccinator, and open into the mouth near the last molar tooth by separate ducts.

Nasal cartilages.

CARTILAGES OF THE NOSE (fig. 7). These close the anterior nasal aperture in the skeleton, and form part of the outer nose and the septum. They are five in number, two on each side—lateral cartilage and cartilage of the aperture; together with a central one, or the cartilage of the septum of the nose. Only the lateral cartilages are learnt in this stage of the dissection.

Fig. 7.*

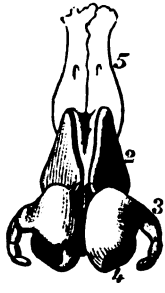

Take away tissue from surface.

Dissection. The lateral cartilages will be seen when the muscular and fibrous structure of the left side of the nose, and the skin of the lower part of the nostril of the same side, have been taken away. By turning aside the lateral cartilages the septal one will appear in the middle line.

The upper cartilage touches its fellow.

The *upper lateral cartilage* (fig. 7, 2) is flattened, and is somewhat triangular in form. Posteriorly it is attached to the nasal and upper maxillary bones; and anteriorly it meets the one of the opposite side for a short distance above, but the two are separated below by an interval, in which the cartilage of the septum appears. Inferiorly the lateral cartilage is contiguous to the cartilage of the aperture, and is connected to it by fibrous tissue.

* Lateral cartilages of the nose. 1. Triangular septal cartilage. 2. Upper lateral cartilage. 3. Lower lateral, or the cartilage of the aperture, the outer part. 4. Inner part of the cartilage of the aperture. 5. Nasal bone.

The *cartilage of the aperture* (fig. 7) forms a ring around the opening of the nose except behind. It has not any attachment directly to bone ; but it is united above to the lateral cartilage by fibrous tissue, and below with the dense teguments forming the margin of the aperture of the nostril. The lower surrounds aperture ; not inserted into bone.

The *part* of the cartilage (3) which bounds the opening externally, is narrow and pointed behind, where it ends in two or three small pieces of cartilage—*cartilagines minores* vel *sesamoideæ ;* but swells out in front where it touches its fellow, and forms the apex of the nose. One part outside ; accessory cartilages ;

The *inner part* (4) projects backwards along the septum of the nose nearly to the superior maxillary bone ; it assists in the formation of the partition between the nostrils, and extends below the level of the septum nasi. another inside nostril.

The APPENDAGES OF THE EYE include the eyebrow, the eyelid, and the lachrymal apparatus. Some of these can be examined now on the opposite side of the face. The apparatus for the tears will be dissected after the orbit has been completed. Appendages of the eye.

The *eyebrow* (supercilium) is a curved eminence just above the eye which is placed over the orbital arch of the frontal bone. It consists of thickened integuments, and its prominence is in part due to the subjacent orbicularis palpebrarum. It is furnished with long coarse hairs, which are directed outwards, and towards one another. Eyebrow.

The *eyelids* are two moveable semilunar parts in front of the eye, which can be approached or separated over the eyeball. The upper lid is the largest and the most moveable, and descends below the middle of the eyeball when the two meet ; it is also provided with a special muscle to raise it. The interval between the open lids is named *fissura palpebrarum.* Externally and internally they are united by a commissure or *canthus.* Eyelids. Upper largest :

The free margin is thicker than the rest of the lid, and is semilunar in form ; but towards the inner side, about a quarter of an inch from the commissure, it becomes straighter. At the spot where the two parts join is a small white eminence (fig. 13, 1), the *papilla lachrymalis ;* and in this is the *punctum lachrymale,* or the opening of the canal for the tears. shape of margin. Papilla. Punctum.

This margin is provided anteriorly with the eyelashes, and near the posterior edge with a row of small openings of the Meibomian glands : but both the cilia and the glands are absent from the part of the lid which is internal to the opening of the punctum lachrymale. The free margin of each lid is sharp at the anterior edge where it touches its fellow ; but is sloped at the posterior, so as to leave an interval between it and the eyeball for the passage inwards of fluid. Hairs and apertures. Edge sloped.

The *eyelashes* (cilia) are two or more rows of curved hairs, which are fixed into the anterior edge of the free border of the lid ; they are largest in the upper lid, and diminish in length from the centre to the sides. The cilia are convex towards one another, and cross when the lids are shut. Eyelashes.

The STRUCTURE OF THE EYELIDS. Each lid consists fundamentally of a piece of cartilage attached to the bone by ligaments. Different parts in eyelids.

Superficial to this framework are the integuments with a layer of fibres of the orbicularis palpebrarum, and beneath it the mucous lining of the conjunctiva. The upper lid includes also the tendon of the levator palpebræ. Vessels and nerves are contained in the lids.

Examine structure of lids.

Dissection. The student may learn the structure of the lids on the left side, on which the muscles are dissected. The bit of tow or wool may remain beneath the lids; and the palpebral part of the orbicularis muscle is to be thrown inwards by an incision around the margin of the orbit. In raising the muscle care must be taken of the thin membranous palpebral ligament beneath, and of vessels and nerves of the lid.

Layer of orbicularis.

Orbicularis palpebrarum. The palpebral fibres of this muscle form a pale layer which reaches the free edge of the eyelids (p. 23). A thin stratum of areolar tissue without fat unites the muscle with the skin.

A fibrous layer.

The *palpebral ligament* is a stratum of fibrous membrane, which is continued from the margin of the orbit to join the free edge of each tarsal cartilage. At the inner part of the orbit the ligament is thin and loose, but at the outer part it is somewhat thicker and stronger.

Cartilage forms part of the lid:

The *tarsal cartilages*, one for each eyelid, are elongated transversely, and give strength to the lids. Each is fixed internally by the ligament of the eyelids; and externally by a fibrous band—external *tarsal ligament*, to the outer side of the orbit. The margin corresponding with the edge of the lid is free, and thicker than the rest of the cartilage. On the inner surface each cartilage is lined by the mucous membrane or conjunctiva.

difference in the two lids.

The cartilages are not alike in the two lids. In the upper eyelid, where the cartilage is largest, it is crescentic in shape, and is about half an inch wide in the centre; and to its fore part the tendon of the levator palpebræ is attached. In the lower lid the cartilage is a narrow band, about two lines broad, with borders nearly straight.

Ligament of eyelids attaches cartilages.

Ligament of the eyelids (tendo palpebrarum, internal tarsal ligament) is a small fibrous band at the inner side of the orbit, which serves to fix the lids, and is attached to the anterior margin of the lachrymal groove in the upper jaw. It is about a quarter of an inch long, and divides into two processes, which are united with the tarsal cartilages one to each. This ligament crosses the lachrymal sac, to which it gives a fibrous expansion; and the fleshy fibres of the orbicularis palpebrarum arise from it.

Sebaceous tubes beneath cartilage,

The *Meibomian glands* or follicles are placed in grooves on the ocular surface of the tarsal cartilages. They extend, parallel to one another, from the thick towards the opposite margin of the cartilage; and their number is about thirty in the upper, and twenty in the lower lid. The apertures of the glands open in a line at the free border of the lid near the posterior edge.

their structure.

Each gland is a small yellowish tube, closed at one end, and having minute lateral cæcal appendages connected with it. Each contains a sebaceous secretion, and is lined by flattened epithelium.

Tendon of

If the palpebral ligament be cut through in the upper lid, the

tendon of the *levator palpebræ* will be seen to be inserted into the fore part of the tarsal cartilage by a wide aponeurotic expansion. levator palpebræ.

The *conjunctiva*, or the mucous membrane, lines the interior of the eyelids, and covers the anterior part of the eye-ball. Inside the lids it is inseparably united to the tarsal cartilages, and has numerous fine papillæ. At the free margin of the lids this membrane joins the common integuments. Through the lachrymal canals and sac it is continuous with the pituitary membrane of the nose. Mucous lining of lid

At the inner commissure of the eyelids the conjunctiva forms a prominent and fleshy-looking body — *caruncula lachrymalis*, (fig. 13, 4) which contains a group of mucous follicles, and has a few minute hairs on its surface. External to the caruncle is a small vertical fold of the mucous membrane—*plica semilunaris;* this extends to the ball of the eye, and represents the membrana nictitans of birds. forms caruncle and contiguous fold.

Bloodvessels of the eyelids. The *arteries* of the eyelids are furnished by the palpebral and lachrymal branches of the ophthalmic artery :— Arteries of lids.

The *palpebral arteries*, one for each eyelid, run outwards from the inner canthus, lying between the tarsal cartilage and the tendon of the special elevator in the upper lid, and between the cartilage and the palpebral ligament in the lower lid ; and they anastomose externally with the lachrymal artery. From each arch branches are distributed to the lid. Palpebral

The *lachrymal artery* furnishes an offset to each lid to form arches with the palpebral arteries, and then perforates the palpebral ligament at the outer part of the orbit to end in the upper eye-lid. and lachrymal.

The *veins* of the lids open into the frontal and angular veins at the root of the nose (pp. 6, 28). Veins.

The *nerves* of the eyelids are supplied from the ophthalmic and facial nerves. Nerves of lids

The branches of the ophthalmic nerve (of the fifth) which give offsets to the upper lid, are the following : *lachrymal*, near the outer part ; *supra-orbital*, about the middle ; and *supra-trochlear* and *infra-trochlear* at the inner side (pp. 41, 44). In the lower eyelid, about its middle, is a *palpebral branch* of the superior maxillary trunk of the fifth nerve. from fifth

Branches of the facial nerve (p. 38) enter both lids at the outer angle, and supply the orbicularis muscle ; they communicate with the offsets of the fifth nerve. and seventh nerve.

External Ear. The outer ear consists of a trumpet-shaped structure, named pinna or auricle, which receives the undulations of the air ; and of a tube—meatus auditorius, which conveys them to the inner ear. The pinna may be now examined on the left side of the head ; but the anatomy of the meatus will be described with the ear (p. 739). Parts of external ear.

The *pinna*, or *auricle*, is an uneven piece of yellow fibro-cartilage, which is covered with integument, and is fixed to the margin of the meatus auditorius externus. It is of an oval form, with the margin folded and the larger end placed upwards. Texture and form of pinna.

Surfaces marked by fossæ and eminences

The surface next the head is generally convex; but the opposite is excavated, and presents the undermentioned elevations and depressions. In the centre is a deep hollow named *concha*, which is wide above but narrow below; it conducts to the meatus auditorius. In front of the narrowed part of the hollow is a projection of a triangular shape—the *tragus*, which has some hairs on the under surface; and on the opposite side of the same narrow end, rather below the level of the tragus, is placed another projection,—the *antitragus*.

Margin.

The round rim-like margin of the ear, which extends into the concha, is called the *helix;* and the depression internal to it is the groove or *fossa of the helix*. Within the helix, between it and the

Fig. 8.*

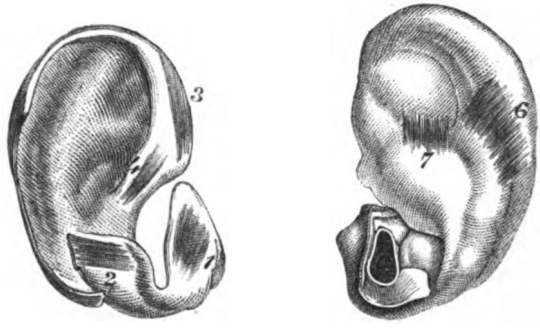

concha, is the large eminence of the *antihelix*, which presents at its upper part a well-marked depression, the *fossa of the antihelix*.

Lobule.

Inferiorly the external ear is terminated by a soft pendulous part, the *lobule*.

Five small muscles of external ear.

The *special muscles of the pinna*, which extend from one part of the cartilage to another, are very thin and pale. Five small muscles are to be recognised; and these receive their names for the most part from the several eminences of the external ear.

How to find the muscles.

Dissection. In seeking the small auricular muscles, let the integuments be removed only over the spot where each muscle is said to be placed. A sharp knife and a good light are necessary for the display of the muscular fibres. Occasionally the dissector will not find one or more of the number described below.

One muscle on tragus.

The *muscle of the tragus* (fig. 8 [1]) is always found on the external aspect of the process from which it takes its name. The fibres are short, oblique, or transverse, and extend from the outer to the inner part of the tragus.

One on antitragus.

The *muscle of the antitragus* (fig. 8 [2]) is the best marked of all.

* Muscles on the outer surface of the ear cartilage. 1. Muscle of the tragus. 2. Muscle of the antitragus. 3. Large muscle of the helix. 4. Small muscle of the helix.

Muscles on the inner surface of the ear cartilage. 6. Transverse muscle. 7. Oblique muscle (Tod) sometimes seen.

It *arises* from the outer part of the antitragus, and the fibres are directed upwards to be *inserted* into the pointed extremity of the antihelix.

The *small muscle of the helix* (fig. 8, [4]) is often indistinct or absent. It is placed on the part of the rim of the ear that extends into the concha. One on root of helix.

The *large muscle of the helix* (fig. 8, [3]) *arises* above the small muscle of the same part, and is *inserted* into the front of the helix, where this is about to curve backwards. It is usually present. Another on helix.

The *transverse muscle of the auricle* (fig. 8, [6]) forms a wide layer, which is situate at the back of the ear in the depression between the helix and the convexity of the concha. It *arises* from the convexity of the cartilage forming the concha, and is *inserted* into the back of the helix. The muscle is mixed with much fibrous tissue, but it is well seen when that tissue is removed. And one at back of concha.

Actions. These muscles are said to alter slightly the condition of the outer ear; the muscles of the helix assisting, and those of the tragus and antitragus retarding the passage of sonorous undulations to the meatus. Use.

Dissection. The pinna may now be detached by cutting it close to the bone. When the integuments are entirely taken off, the cartilage of the pinna will be apparent; but in removing the integuments, the lobule of the ear, which consists only of skin and fat, will disappear as in fig. 8. Clean the cartilage.

The *cartilage of the pinna* (fig. 8) resembles much the external ear in form, and presents nearly the same parts. The rim of the helix subsides posteriorly in the antihelix about the middle of the pinna; whilst anteriorly a small process projects from it, and there is a fissure near the projection. The antihelix is divided about two-thirds down into two pieces; one of these is pointed, and is joined by the helix, the other is continued into the antitragus. On the posterior aspect of the concha is a strong vertical process of cartilage. Cartilage forms part of external ear. Deficient inferiorly,

Inferiorly the cartilage is fixed to the margin of the external auditory aperture in the temporal bone, and forms a portion of the meatus auditorius; but it does not give rise to a complete tube, for at the upper and outer part that canal is closed by fibrous tissue. and at upper part of meatus.

In the piece of cartilage forming the outer end of the meatus are two *fissures* (Santorini): one is at the base of the tragus, the other passes from before backwards. Its fissures.

Some *ligaments* connect the pinna with the head, but others pass from one point to another of the cartilage. Ligaments:

The *external* ligaments are condensed bands of fibrous tissue, and are two in number, anterior and posterior. The anterior fixes the fore part of the helix to the root of the zygoma. The posterior passes from the back of the concha to the mastoid process. The chief *special* ligament crosses the interval between the tragus and the helix, and completes the tube of the auditory meatus. external; special.

The FACIAL NERVE (portio dura, fig. 9) or the seventh cranial nerve, confers contractility on the muscles of the face. Numerous Outline of facial nerve,

communications take place between it and the fifth nerve; the chief of these are found above and below the orbit, and over the side of the lower jaw.

Dissection of nerve

Dissection. The facial nerve is to be displayed on the right side of the face if there is time sufficient before the body is turned, otherwise it is to be omitted for the present (see p. 1). Some of the nerve is concealed by the parotid gland, but the greater part is anterior to the glandular mass.

beyond parotid,

To expose the ramifications of the nerve beyond the parotid gland, raise the skin from the face in the same manner as on the left side. The different branches are then to be sought as they escape from beneath the anterior border of the gland, and are to be followed forwards to their termination.

on temple,

The highest branches to the temple have been already partly dissected above the zygomatic arch; and their junction with the temporal branch of the superior maxillary and the supra-orbital

in eyelids

nerve has been seen. Other still smaller branches are to be traced to the outer part of the orbit, where they enter the eyelids and communicate with the other nerves in the lids; as these cross the malar bone, a junction is to be found with the subcutaneous malar nerve of the fifth.

in the face,

With the duct of the parotid are two or more large branches, which are to be followed below the orbit to their junction with the infra-orbital, nasal, and infra-trochlear nerves.

on lower jaw.

The remaining branches to the lower part of the face are smaller in size. One joins with the buccal nerve at the lower part of the buccinator muscle; and one or two others are to be traced forwards to the lower lip, and to the labial branch of the inferior dental nerve.

The nerve in the parotid,

To follow backwards the trunk of the nerve through the gland, the integuments should be taken from the surface of the parotid as on the other side, and the gland should be removed piece by piece. In this proceeding its small branches of communication with the great auricular nerve, and the deep branches from it to the auriculo-temporal nerve (of the fifth), are to be sought.

and muscular branches.

Lastly, the first small branches of the facial to the ear and the digastric and stylo-hyoid muscles, are to be looked for close to the base of the skull before the nerve enters the parotid.

Branches outside the skull.

THE NERVE OUTSIDE THE SKULL (fig. 9, [15]). The nerve issues from the stylo-mastoid foramen, after traversing the aqueduct of Fallopius, and furnishes immediately the three following small branches:—

Posterior auricular branch.

The *posterior auricular branch* (fig. 9, [4]) turns upwards in front of the mastoid process, where it communicates with an offset of the great auricular, and is said to be joined by a branch to the ear from the pneumo-gastric (cranial) nerve; it ends in auricular and mastoid offsets (p. 8).

Branch to digastric.

The *branch to the digastric muscle* arises generally in common with the next. It is distributed by many offsets to the posterior belly of the muscle near the skull.

The *branch to the stylo-hyoideus* is a long slender nerve, which is directed inwards, and enters its muscle about the middle. This branch communicates with the sympathetic nerve on the external carotid artery. Branch to stylo-hyoideus.

As soon as the facial nerve has given off those branches, it is directed forwards through the gland, and divides near the ramus of the jaw into two large trunks—temporo-facial and cervico-facial. Division into two.

Fig. 9.*

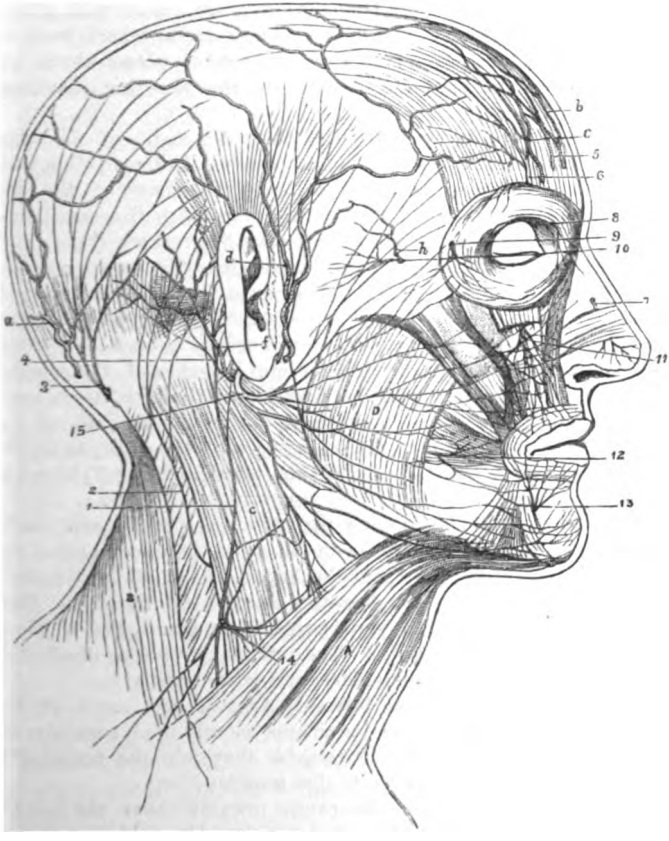

The TEMPORO-FACIAL TRUNK furnishes offsets to the side of the head and face, whose ramifications extend as low as the corner of the mouth. As this trunk crosses over the external carotid artery, The upper part of the trunk

* Cutaneous branches of the fifth nerve in the face. 7. Nasal nerve. 8. Infra-trochlear. 9. Sub-cutaneous malar. 11. Infra-orbital. 12. Buccal. 13. Labial of inferior dental. 15. Facial or seventh cranial nerve, sending back the posterior auricular branch, 4, and forwards its numerous offsets to join the branches of the fifth nerve above enumerated.

it sends downwards branches to join the auriculo-temporal portion of the inferior maxillary nerve; and in front of the ear it gives some filaments to the tragus of the pinna. Three sets of terminal branches, temporal, malar, and infra-orbital, are derived from the temporo-facial piece.

has three sets of branches.

Temporal branches to side of head.

The *temporal branches* ascend obliquely over the zygomatic arch to enter the orbicular muscle, the corrugator supercilii, and the anterior belly of the occipito-frontalis; they are united with offsets of the supra-orbital nerve (6). The attrahens aurem muscle receives a branch from this set; and a junction takes place above the zygoma with the temporal branch of the superior maxillary nerve (10).

Malar branches to eyelids.

The *malar branches* are directed to the outer angle of the orbit, and are distributed to the orbicularis muscle. In the eyelids communications take place with the palpebral filaments of the fifth nerve; and near the outer part of the orbit, with the small subcutaneous malar branch of the superior maxillary nerve (9).

Branches between eye and mouth.

The *infra-orbital branches* are larger than the rest, and are furnished to the muscles and the integument between the eye and mouth. Close to the orbit, and beneath the elevator of the upper lip, a remarkable communication—*infra-orbital plexus*, is formed between these nerves and the infra-orbital branches of the superior maxillary (11). After crossing the branches of the fifth nerve, some small offsets of the facial nerve pass inwards to the side of the nose, and others upwards to the inner angle of the orbit, to supply the muscles, and to join the nasal (7) and infra-trochlear (8) branches of the ophthalmic nerve.

Lower part of the trunk

The CERVICO-FACIAL is smaller than the other trunk, and distributes nerves to the lower part of the face and the upper part of the neck. Its highest branches join the lowest offsets of the temporo-facial nerve, and thus complete the network on the face. This trunk, whilst in the parotid, gives twigs to the gland, and is united with the great auricular nerve. The terminal branches distributed from it are, buccal, supra-maxillary, and infra-maxillary.

three sets of branches.

Buccal to corner of mouth.

The *buccal branches* pass forwards towards the angle of the mouth, giving offsets to the buccinator muscle, and terminate in the orbicularis oris. On the buccinator they join the branch (12) of the inferior maxillary nerve to that muscle.

Supra-maxillary between mouth and chin.

The *supra-maxillary branches* course inwards above the base of the lower jaw to the middle line of the chin, and supply the muscles and the integument between the chin and mouth. In their course to the middle line the branches of the facial join beneath the depressor anguli oris offsets of the labial branch of the inferior dental nerve (13).

Infra-maxillary to neck.

The *infra-maxillary branches* lie below the jaw, and are distributed to the upper part of the neck. The anatomy of these nerves will be given with the dissection of the anterior triangle of the neck (p. 59).

SECTION IV.

DISSECTION OF THE ORBIT.

Directions. The orbit should be learnt on that side on which the muscles of the face have been seen.

Position. In the examination of that cavity the head is to be placed in the same position as for the dissection of the sinuses of the base of the skull. Position of the head.

Dissection. For the display of the contents of the orbit, it will be necessary to take away the cotton wool from beneath the eyelids. To remove the bones forming the roof of the space, two cuts may be made with a saw through the margin of the orbit, one being placed at the outer, the other near the inner angle of the cavity; and these should be continued backwards with a chisel, along the roof of the orbit, so as to meet near the optic foramen. The piece of bone included in the incisions is now to be tilted forwards, but is not to be taken away. How to open the orbit with saw, chisel,

Afterwards the rest of the roof of the orbit, which is formed by the small wing of the sphenoid bone, is to be cut away with the bone forceps, except a narrow ring around the optic foramen; and any overhanging bone on the outer side, which may interfere with the dissection, may be likewise removed. During the examination of the cavity the eye is to be pulled gently forwards. and bone forceps.

The *periosteum* of the orbit, which has been detached from the bone in the dissection, surrounds the contents of the orbital cavity, and joins the dura mater of the brain through the sphenoidal fissure. It encases the contents of the orbit like a sac, and adheres but loosely to the bones. Apertures exist posteriorly in the membrane for the entrance of the different nerves and vessels; and laterally prolongations of the periosteum accompany the vessels and nerves leaving the cavity. Periosteum of orbit. Apertures in it.

Dissection. The periosteum is next to be divided along the middle of the orbit, and to be taken away. After the removal of a little fat, the following nerves, vessels, and muscles come into view; but it is not needful to remove much of the fat in this stage of the dissection. Open periosteum.

The frontal nerve and the supra-orbital vessels lie in the centre; the lachrymal nerve and vessels close to the outer wall; and the small fourth nerve at the back of the orbit: all these nerves enter the cavity above the muscles. The superior oblique muscle is recognised by the fourth nerve entering it: the levator palpebræ and superior rectus lie beneath the frontal nerve; and the external rectus is partly seen below the lachrymal nerve. In the outer part of the orbit, near the front, is the lachrymal gland. Position of parts in the cavity.

The frontal and lachrymal nerves should be followed forwards to their exit from the orbit, and backwards with the fourth nerve, through the sphenoidal fissure, to the wall of the cavernous Trace superficial nerves.

sinus. In tracing them back, it will be expedient to remove the projecting clinoid process, should this still remain; and some care will be required to follow the lachrymal nerve to its commencement.

Orbit has seven muscles,

Contents of the orbit. The eyeball and the lachrymal gland, and a great quantity of granular fat, are lodged in the orbit. Connected with the eye are six muscles—four straight and two oblique; and there is also an elevator of the upper eyelid in the cavity.

several cranial nerves;

The nerves in this small space are numerous, viz. the second, third, fourth, ophthalmic of the fifth, and the sixth, together with the small temporo-malar branch of the superior maxillary nerve, and offsets of the sympathetic; their general distribution is as

their distribution;

follows:—The second nerve penetrates the eyeball; the third is furnished to all the muscles of the cavity but two; the fourth enters the superior oblique (one of the two excepted); and the sixth is spent in the external rectus muscle. The fifth nerve supplies some filaments to the eyeball with the sympathetic, but the greater number of its branches pass through the orbital cavity to the face. The ophthalmic vessels are also contained in the orbit.

and some vessels.

Lachrymal gland at outer part of orbit.

The *lachrymal gland* (fig. 10, F) secretes the tears, and is situate in the hollow on the inner side of the external angular process of the frontal bone. It is of a lengthened form, something like an almond, and lies across the eye. From its anterior part a thin accessory piece projects beneath the upper eyelid. The upper surface is convex, and in contact with the periosteum, to which it is connected by fibrous bands that constitute a ligament for the gland; the lower surface rests on the eyeball and the external rectus muscle.

Ducts open on upper eyelid.

In *structure* the lachrymal resembles the salivary glands; and its very fine ducts, from eight to twelve in number, open by as many apertures in a semicircular line on the inner aspect of the upper eyelid towards the outer canthus.

Fourth nerve

The FOURTH NERVE (fig. 10, [1]) is the most internal of the three nerves entering the orbit above the muscles. After reaching this

supplies superior oblique.

space, it is directed inwards to the superior oblique muscle, which it pierces at the orbital surface,—the rest of the nerves of the muscles except one entering the ocular surface.

Ophthalmic gives three branches.

The OPHTHALMIC TRUNK of the fifth nerve (fig. 10, p. 18), as it approaches the sphenoidal fissure, furnishes from its inner side the nasal branch, and then divides into the frontal and lachrymal branches; the former passes into the orbit between the heads of the external rectus, but the other two lie, as before said, above the muscles.

Frontal branch

The *frontal nerve* (fig. 10, [2]) is close to the outer side of the fourth as it enters the orbit, and is much larger than the lachrymal

supplies following:

branch. In its course to the forehead the nerve lies along the middle of the orbit, and supplying anteriorly a supra-trochlear branch ([4]), leaves that cavity by the supra-orbital notch. Taking

the name *supra-orbital*, it ascends on the forehead, and supplies the external part of the head (p. 6).

Palpebral filaments.

Whilst in the notch the nerve gives *palpebral* filaments to the upper lid.

Branch above the pulley:

The *supra-trochlear branch* (4) passes inwards above the pulley of the upper oblique muscle, and leaves the orbit to end in the eyelid and forehead (p. 7). Before the nerve turns round the

Fig. 10.*

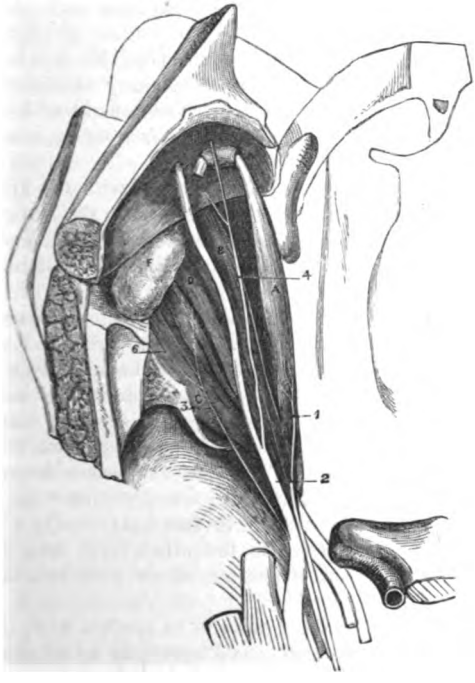

margin of the frontal bone, it sends downwards a branch of communication to the infra-trochlear branch of the nasal nerve. Frequently there are two supra-trochlear branches; in such instances one arises near the back of the orbit.

sometimes two.

Lachrymal nerve ends in eyelid;

The *lachrymal nerve* (fig. 10, 3) after entering the orbit in a separate tube of the dura mater, is directed forwards in the outer part of the cavity, and beneath the lachrymal gland to the upper eyelid, where it pierces the palpebral ligament, and is distributed to the structures of the lid.

offsets join superior maxillary.

The nerve furnishes *branches* to the lachrymal gland; and near

* First view of the orbit (Illustrations of Dissections). *Muscles*:—A. Superior oblique. B. Levator palpebræ. C. External rectus. D. Superior rectus. F. Lachrymal gland. *Nerves*:—1. Fourth. 2. Frontal. 3. Lachrymal. 4. Supra-trochlear. 6. Offset of lachrymal to join temporo-malar.

the gland it sends downwards one or two small filaments (6) to join the temporo-malar or orbital branch of the superior maxillary nerve. Occasionally it has a communicating filament behind with the fourth nerve.

Nasal, afterwards. The *nasal nerve* is not visible at this stage of the dissection : it will be noticed afterwards in p. 43.

Dissection. *Dissection.* Divide the frontal nerve about its middle, and throw the ends forwards and backwards : by raising the posterior piece of the nerve, the separate origin of the nasal branch from the ophthalmic trunk will appear. The lachrymal nerve may remain uncut.

Elevator of upper eyelid The LEVATOR PALPEBRÆ SUPERIORIS (fig. 10, B) is the most superficial muscle, and is *attached* posteriorly to the roof of the orbit in front of the optic foramen. The muscle widens in front,

attached to tarsal cartilage. and bends downwards in the eyelid to be *inserted* by a wide tendon into the front of the tarsal cartilage.

Connections. By one surface the muscle is in contact with the frontal nerve and the periosteum ; and by the other with the superior rectus muscle. If it is cut across about the centre a small branch of the third nerve will be seen entering the posterior half at the under surface.

Use. *Action.* The lid-cartilage is made to glide upwards over the ball by this muscle, so that the upper edge is directed back and the lower forwards, the teguments of the lid being drawn inwards at the same time. If the eyeball is directed down, the movement of the lid is less free, because the conjunctiva is put on the stretch.

Upper rectus muscle. The RECTUS SUPERIOR (fig. 10, D) is the upper of four muscles that lie around the globe of the eye. It *arises* from the upper

Origin. part of the optic foramen, and is connected with the other recti

Insertion. muscles around the optic nerve. In front the fleshy fibres end in a tendon, which is *inserted*, like the other recti, into the sclerotic coat of the eyeball about a quarter of an inch behind the transparent cornea.

Position to other parts. The under surface of the muscle is in contact with the globe of the eye, and with some vessels and nerves to be afterwards seen ; the other surface is covered by the preceding muscle. The action

Use. of the muscle will be given with the other recti (p. 47).

Upper oblique muscle The SUPERIOR OBLIQUE MUSCLE (fig. 10, A) is thin and narrow, and passes through a fibrous loop at the inner angle of the orbit before reaching the eyeball. The muscle *arises* behind from the inner part of the optic foramen, and ends anteriorly in a rounded tendon,

enters a loop. which, after passing through the loop referred to (fig. 11) is reflected backwards and outwards between the superior rectus and the globe

Insertion. of the eye, and is *inserted* into the sclerotic coat behind the middle of the ball.

Connections. The fourth nerve is supplied to the orbital surface of the muscle, and the nasal nerve lies below it. The thin insertion of the muscle lies between the superior and the external rectus, and near the tendon of the inferior oblique.

Pulley of the muscle. The *pulley*, or *trochlea* (fig. 11), is a fibro-cartilaginous ring

nearly a quarter of an inch wide, which is attached by fibrous tissue to the depression of the frontal bone at the inner angle of the orbit. A fibrous layer is prolonged from the margins of the pulley on the tendon ; and a synovial membrane lines the ring, to facilitate the movement of the tendon through it. To see the synovial membrane and the free motion of the tendon, this prolongation may be cut away.

For the use of the muscle, see the description of the inferior oblique, p. 49. Use.

Dissection. The superior rectus muscle is next to be divided about the middle and turned backwards (fig. 11), when a branch of the third nerve to its under surface will be found. At the same time the nasal nerve and the ophthalmic artery and vein will come into view as they cross inwards above the optic nerve: these should be traced forwards to the inner angle, and backwards to the posterior part of the orbit. Dissection.

By taking away the fat between the optic nerve and the external rectus, at the back of the orbit, the student will find easily fine nerve-threads (ciliary) with small arteries lying along the side of the optic nerve ; and by tracing these ciliary nerves backwards, they will guide to the small lenticular ganglion (the size of a pin's head) and its branches. The dissector should find then two branches from the nasal and third nerves to the ganglion ; the nasal branch is slender, and enters the ganglion behind, and that of the third nerve, short and thick, joins the lower part. To find lenticular ganglion, and offsets.

Lastly, the student should separate from one another the nasal, third, and sixth nerves, as they pass between the heads of the external rectus muscle into the orbit. Separate nerves.

The THIRD NERVE is placed highest in the wall of the cavernous sinus (fig. 4, [3]) ; but at the sphenoidal fissure it descends below the fourth, and the two superficial branches (frontal and lachrymal) of the ophthalmic nerve. It comes into the orbit between the heads of the outer rectus, having previously divided into two parts. Third nerve as it enters orbit:

The *upper piece* (fig. 11, [8]), the smallest in size, ends in the under surface of the levator palpebræ and superior rectus muscles. its upper branch,

The *lower piece* supplies some of the other muscles, and will be dissected afterwards (p. 47). lower branch.

The *nasal branch* of the ophthalmic nerve (fig. 11, [1]) enters the orbit between the heads of the rectus, lying between the two parts of the third nerve. In the orbit the nerve is directed obliquely inwards to reach the anterior of the two foramina in the inner wall. Passing through this aperture with the anterior ethmoidal (nasal) artery, the nerve appears in the cranium at the outer margin of the cribriform plate of the ethmoid bone. Finally, it enters the nasal cavity by an aperture at the front of the cribriform plate ; and after passing behind the nasal bone, it is directed outwards between that bone and the cartilage, to end on the outer side of the nose. Nasal nerve. General course to the face.

In the *orbit* the nasal crosses over the optic nerve, but beneath In the orbit.

the superior rectus and levator palpebræ muscles, and lies afterwards below the superior oblique; in this part of its course it furnishes the following *branches*:—

Branches.

Long root of lenticular ganglion.

The *branch to the lenticular ganglion* (5) is about half an inch long and very slender, and arises as soon as the nerve comes into the orbit: this is the long root of the lenticular ganglion.

Long ciliary branches.

Long ciliary branches. As the nasal crosses the optic nerve, it supplies two or more ciliary branches (fig. 11) to the eyeball.

Fig. 11.*

These lie on the inner side of the optic, and join the ciliary branches of the lenticular ganglion.

Infra-trochlear branch.

The *infra-trochlear branch* (2) arises as the nasal nerve is about to leave the cavity, and is directed forwards below the pulley of the superior oblique muscle, to end in the upper eyelid, the conjunctiva, and the side of the nose. Before this branch leaves the orbit it receives an offset of communication from the supra-trochlear nerve.

* Second view of the orbit (Illustrations of Dissections). *Muscles*:—A. Superior oblique. B. Levator palpebræ and upper rectus thrown back together. C. External rectus. D. Fore part of upper rectus. F. Lachrymal gland. *Nerves*:—1. Nasal nerve beginning outside the orbit. 2. Its infra-trochlear branch. 3. Lenticular ganglion:—4. its branch to the third nerve; 5. its branch (too large) to the nasal nerve. 7. Branch of third to inferior oblique muscle. 7. Ciliary branches of the nasal nerve. 8. Upper branch of the third. 9. Sixth nerve. 10. Third nerve, outside the orbit.

In the *nose* (fig. 34). Whilst in the nasal cavity the nerve furnishes branches to the lining membrane of the septum narium and outer wall; these will be subsequently referred to with the nerves of the nose (p. 143). Nasal nerve in the nose,

Termination of the nasal nerve (fig. 9). After the nerve becomes cutaneous on the side of the nose, as seen in the dissection of the facial nerve (p. 36), it descends beneath the compressor naris muscle, and ends in the integuments of the wing and tip of the nose. and in the face.

The OPHTHALMIC or LENTICULAR GANGLION of the sympathetic nerve (fig. 11, [3]) is a small round body, of the size of a pin's head, and of a slight red colour. It is placed at the back of the orbit between the optic nerve and the external rectus, and commonly on the outer side of, and close to the ophthalmic artery. By its posterior part the ganglion has branches of communication with other nerves (its roots); and from the anterior part proceed the ciliary nerves to the eyeball. The ganglion communicates with sensory, motory, and sympathetic nerves. Lenticular ganglion. Situation. Connections.

The *offsets of communication* are three in number. One, the *long root* ([5]), is the branch of the nasal nerve before noticed, which joins the superior angle. A second branch of considerable thickness (*short root* [4]) passes from the inferior angle to join the branch of the third nerve that supplies the inferior oblique muscle. And the third *root* is derived from the sympathetic (the cavernous plexus), either in union with the long root, or as a distinct branch to the posterior border of the ganglion. Three roots: long, short, and sympathetic.

Branches. The short *ciliary nerves* (fig. 11) are ten or twelve in number, and are collected into two bundles, which leave the upper and lower angles at the front of the ganglion. In the upper bundle are four or five, and in the lower, six or seven nerves. As they extend along the optic nerve to the eyeball they occupy the outer and under parts, and communicate with the long ciliary branches of the nasal nerve. Ciliary branches to eyeball.

The OPHTHALMIC ARTERY, a branch of the internal carotid, is transmitted into the orbit through the optic foramen. At first the vessel is outside the optic nerve, but it then courses inwards, over or under the nerve, to the inner angle of the orbit, where it ends in a *nasal* branch (external) on the side of the nose (fig. 17, [n]), and anastomoses with the angular and nasal branches of the facial. Ophthalmic artery, in the orbit.

The *branches* of the artery are numerous, though inconsiderable in size, and may be arranged in three sets:—one arising outside the optic nerve, another above it, and a third set on the inner side. Branches.

The *lachrymal artery* accompanies the nerve of the same name to the upper eyelid, where it ends by supplying that part, and anastomosing with the palpebral arches. It supplies branches, like the nerve, to the lachrymal gland and the conjunctiva; and it anastomoses with the large meningeal artery by an offset through the sphenoidal fissure. Lachrymal branch to gland:

At the front of the orbit it sends a small branch with each of offsets.

the terminal pieces of the temporo-malar nerve; and these join the temporal and transverse facial arteries.

Branch to retina. The *central artery of the retina* is a very small branch which pierces the optic nerve, and so reaches its destination in the eyeball.

Supra-orbital branch. The *supra-orbital branch* arises beneath the levator palpebræ and superior rectus muscles; it then takes the course of the nerve of the same name through the notch in the margin of the orbit, and ends in branches on the forehead (p. 5). As it winds round the margin of the orbit it supplies the eyelid and the orbicularis muscle.

Ciliary arteries are posterior— The *ciliary branches* are uncertain in their place of origin and enter the eyeball at the front and back :—

The *posterior ciliary*, about twelve in number, are continued to the eyeball around the optic nerve, and perforate the sclerotic coat at the posterior part. Two of this set (one on each side of the

two named long ciliary; optic nerve), named *long* ciliary, pierce the sclerotic farther out than the others, and lie along the middle of the eyeball.

and anterior. The *anterior ciliary* arteries arise from muscular branches of the ophthalmic, and perforate the sclerotic coat near the cornea: in the eyeball they anastomose with the posterior ciliary. For the ending of these vessels, see the eyeball (p. 730).

Muscular. The *muscular branches* are uncertain in their place of origin; and those to the lower muscles often arise together as one trunk.

Ethmoidal branches, The *ethmoidal branches* are two, anterior and posterior, and are directed through the foramina in the inner wall of the orbit :—

posterior The *posterior* is the smaller of the two, and furnishing small meningeal offsets (anterior) to the dura mater of the base of the skull, descends into the nose cavity, through the openings in the cribriform plate of the ethmoid.

and anterior. The *anterior* branch (internal nasal) accompanies the nasal nerve to the cavity of the nose (Section XIV.), and gives likewise meningeal offsets to the dura mater, and the fore part of the falx cerebri.

Branches to eyelids. The *palpebral branches*, one for each eyelid, generally arise together opposite the pulley of the superior oblique muscle, and then separate from one another. The arches they form have been dissected with the eyelids (p. 33).

Frontal branch. The *frontal branch* turns round the margin of the orbit, and is distributed on the forehead (p. 5).

Ophthalmic vein The *ophthalmic vein* corresponds in its course and most of its branches with the artery of the same name. It begins at the inner angle of the orbit, where it joins the facial vein, and receives tributary branches in its progress to the back of the cavity. Posteriorly

ends in cavernous sinus. it leaves the artery, and escapes from the orbit by the sphenoidal fissure, between the heads of the external rectus, to end in the cavernous sinus.

Optic nerve The OPTIC NERVE in the orbit extends from the optic foramen to the back of the eyeball. As the nerve leaves the foramen it is surrounded by the recti muscles; and beyond that spot the ciliary

arteries and nerves entwine around it. It terminates in the retinal expansion of the eye. ends in retina.

Dissection (fig. 12). Take away the ophthalmic vessels, and divide the optic nerve about its middle, together with the small ciliary vessels and nerves. Turn forwards the eyeball, and fasten it in that position with hooks. On removing some fat the three recti muscles—inner, inferior, and outer, will appear; and lying on the two first, are the offsets of the lower branch of the third nerve. Dissection.

The *lower branch of the third nerve* (fig. 12) supplies three muscles in the orbit. Whilst entering this space between the heads of the external rectus, it lies below the nasal, and rather above the sixth nerve. Almost immediately afterwards the nerve divides into three branches. One (5) enters the internal rectus; another (4), the inferior rectus; and the third (3), the longest and most external, is continued forwards to the inferior oblique muscle which it pierces at the hinder border. Lower branch of third nerve supplies muscles,

Soon after its origin the last branch communicates with the lenticular ganglion, forming the short root (fig. 11, 3) of that body: and it furnishes two or more filaments to the inferior rectus muscle. and joins ganglion.

The SIXTH NERVE (fig. 12, 2) lies below the other nerves, and above the ophthalmic vein, in the interval between the heads of the external rectus. In the orbit it is distributed to the external rectus muscle. Sixth nerve.

RECTI MUSCLES. The *internal* D, *inferior* C, and *external rectus* B (fig. 12) are placed with reference to the eyeball as their names express. They *arise* posteriorly from the circumference of the optic foramen by a common attachment, which partly surrounds the optic nerve. But the external rectus differs from the others in having two heads:—The upper joins the superior rectus in the common origin. The lower and larger head blends on the one side with the inferior rectus in the common origin; it is attached in addition to a bony point on the lower border of the sphenoidal fissure, near the inner end, whilst some of its muscular fibres are connected with a tendinous band between the heads. All the muscles are directed forwards, but the lower obliquely outwards, and have a tendinous *insertion* into the ball of the eye about a quarter of an inch from the cornea, and in front of the transverse diameter of the ball. Straight muscles of eyeball. Origin. Insertion.

Between the heads of origin of the external rectus, the different nerves before mentioned are transmitted into the orbit, viz. the third, the nasal branch of the fifth, and the sixth, together with the ophthalmic vein. Between heads of outer rectus.

Action. The four recti muscles, attached to the eyeball at opposite sides in front of the transverse diameter, are able to turn the pupil in opposite directions. Use of all.

The inner and the outer rectus move the ball horizontally around a vertical axis, the former directing the pupil towards the nose and the latter towards the temple. Inner and outer.

Upper and lower,

The upper and the lower rectus elevate and depress the fore part of the ball around a transverse axis; but as their fibres are directed obliquely outwards, the upper muscle turns the pupil up and in, and the lower muscle turns it down and in.

and two contiguous

By the simultaneous action of two contiguous recti, the ball will be moved to a point intermediate to that to which it would be directed by either muscle singly.

ssect inferior oblique.

Dissection. By opening the optic foramen, the attachment of the recti muscles will be more fully laid bare. To dissect out the

Fig. 12.*

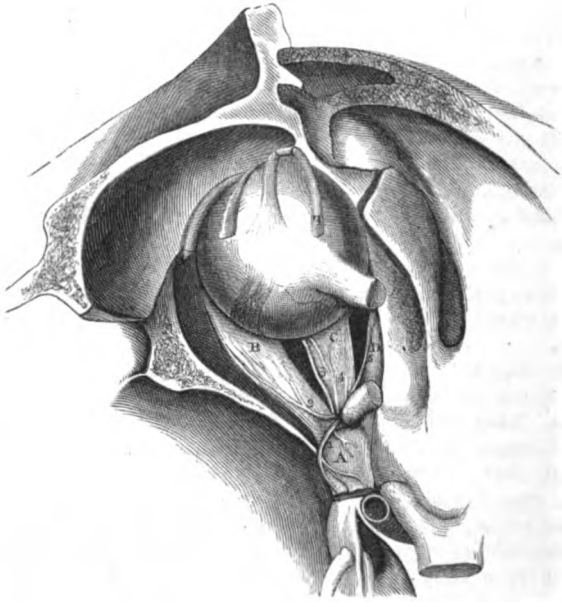

inferior oblique muscle, let the eyeball be replaced in its natural position; then by taking away the conjunctival lining of the lower eyelid near the inner part of the orbit, and removing some fat, the muscle will appear beneath the eyeball, bending from the inner to the outer side: it may be followed outwards to its insertion into the ball.

Lower oblique muscle.

The INFERIOR OBLIQUE MUSCLE (fig. 12, H) is situate near the anterior margin of the orbit, and differs from the other muscles in being directed across, instead of parallel to the axis of the orbit.

* Third view of the orbit (Illustrations of Dissections). *Muscles*:—A. Upper rectus and levator palpebræ thrown back together. F. External rectus. C. Inferior rectus. D. Internal rectus. F. Upper oblique cut, showing the insertion. H. Insertion of inferior oblique. *Nerves*:—1. Upper branch of the third. 2. Sixth nerve. 3. Inferior oblique branch of the third. 4. Branch of third to inferior rectus. 5. Branch of third to internal rectus.

It *arises* from the superior maxillary bone betwixt the margin of the orbit and the groove for the lachrymal sac. From this spot the muscle passes outwards between the inferior rectus and the bone, then between the eyeball and the external rectus, to be *inserted* into the sclerotic coat between the outer and upper recti. Origin. Course. Insertion.

The borders of the muscle look forwards and backwards, and the posterior receives its branch of the third nerve. The tendon of insertion is near that of the superior oblique muscle, but rather closer to the optic nerve. Connections.

Action. The oblique muscles rotate the eyeball around an antero-posterior axis, and are supposed to be used in maintaining the parallelism of the axes of the two eyes. Use of

The upper muscle, acting on the eye by itself, would rotate the ball in such a way as to cause the inner end of the transverse axis to sink, and the pupil to be directed down and out, as in looking to the shoulder. upper

The lower muscle would produce by itself rotation of the ball in the opposite direction, viz. the inner end of the transverse axis would be raised, and the pupil would be inclined up and out, as in looking to the outer part of the orbit. and lower muscles

During life the rotary movement is supposed to be chiefly employed in controlling the oblique action of the upper and lower recti. For instance, as the upper rectus alone would turn the pupil upwards and too much inwards, its inner movement will be counteracted by the rotation out of the inferior oblique. And as the lower rectus will incline the pupil down and too much in, the motion inwards will be checked by the rotation out of the superior oblique. with recti.

Dissection. To expose the small tensor tarsi muscle, the palpebral ligament uniting the eyelids to the margin of the orbit is to be cut through, where this has not been done ; but the lids must be left attached at the inner commissure by means of the tendo palpebrarum. By looking to the posterior aspect of the tendo palpebrarum, after the lids have been placed across the nose, the pale fibres of the tensor tarsi will be recognised. Seek tensor tarsi.

The TENSOR TARSI MUSCLE *arises* from the ridge on the os unguis, and slightly from the bone behind the ridge. Its fibres are pale, and form a very small flat band, behind the ligamentum palpebrarum, which divides like that structure into a slip for each eyelid. In each lid the slip lies by the side of the lachrymal canal, and blends with the fibres of the orbicularis along the free margin of the tarsal cartilage. Tensor tarsi muscle. Insertion.

Action. By its contraction the muscle draws inwards and backwards the puncta of the lids, so as to favour the reception and passage of the tears. Use.

Dissection. A small nerve, the temporo-malar or orbital branch of the superior maxillary trunk, lies along the outer angle of the floor of the orbit, and may be brought into view after the removal of the eyeball and its muscles. This nerve is very soft and easily broken, and is covered by pale fleshy fibres (orbitalis muscle). Trace offset of superior maxillary nerve.

Two branches, temporal and malar, are to be traced forwards from it: and the junction of a filament of the lachrymal nerve with the former is to be sought in the bone. The outer wall of the orbit may be cut away, bit by bit, to follow the temporal branch to the surface of the head.

Orbital branch of superior maxillary nerve:

The *temporo-malar* or *orbital branch* of the superior maxillary nerve (fig. 26) arises in the spheno-maxillary fossa, and divides at the back of the orbit into malar and temporal branches, which ramify in the face and the side of the head with companion vessels.

its malar

The *malar branch* (r. subcutaneus malæ) is directed forwards through a foramen in the malar bone: after emerging from its foramen, this branch supplies the orbicularis, and communicates with the facial nerve (p. 38).

and temporal offsets.

The *temporal branch* ascends in a groove in the bone on the outer wall of the orbit; and being joined by a filament from the lachrymal nerve, passes into the temporal fossa through a foramen in the malar bone: it is then directed upwards between the temporal muscle and the skull, and perforates the temporal fascia near the orbit (p. 8).

Orbitalis muscle

Orbitalis muscle. At the lower and outer angle of the orbit a thin fleshy layer is sometimes well seen. The fibres cross the

attachments.

spheno-maxillary fissure, being attached to the edges, and are pierced by the malar branch of the temporo-malar nerve.

Apparatus for the tears.

LACHRYMAL APPARATUS (fig. 13). The lachrymal gland, puncta, canals, and sac, constitute the apparatus by which the tears are formed and conveyed to the nose. The gland has been already described (p. 40).

Dissection.

Dissection. A bristle should be introduced into each lachrymal canal through the punctum of the eyelid. The lachrymal sac will appear by removing the tensor tarsi and the areolar tissue from its surface, as it lies on the os unguis. The prolongation from the ligamentum palpebrarum over the sac should be defined.

Apertures in eyelids.

The *puncta lachrymalia* (1) are two small apertures, one for each lid, by which the lachrymal canals receive the tears. Each is situate in the free margin of the lid, about a quarter of an inch from the inner canthus, and in the elevation of the papilla lachrymalis,

Canals for the tears:

The *lachrymal canals* (fig. 13, 2 and 3) lead from the puncta, and convey the tears to the lachrymal sac; their situation is marked by the bristles inserted in them. In their course inwards the canals lie along the ligamentum palpebrarum, one (2) above and the other (3) below it, and they are somewhat arched with the concavity towards each other. Internally they open near together

difference in the two lids.

into the lachrymal sac rather above its middle. The canal in the upper eyelid is longer and more arched than that in the lower lid.

Receptacle of the tears.

The *lachrymal sac* and *duct* (fig. 13) extend from the inner side of the orbit to the nose, and convey the tears into the latter cavity. They form one tube, of which the upper dilated part is the sac, and the lower constricted end the duct.

The *sac* [5], is situate in the hollow formed by the os unguis and the nasal process of the superior maxillary bone. Externally it is crossed by the ligament of the eyelids, and is covered by an expansion derived from that band, which is fixed to the margin of the bony groove. If the aponeurotic covering be removed, the mucous membrane lining the interior will appear. Into the outer side of the sac the lachrymal canals open. Situation of the sac, or dilated part.

The *duct*, [6] (ductus ad nasum), is the narrow part of the tube, and is about half an inch long. It is entirely encased by bone, and corresponds with the ductus ad nasum in the dried skull. In the nasal cavity it opens into the front of the inferior meatus, where its opening is guarded by a piece of the mucous membrane. A bent probe introduced through the nostril may be passed into the duct from the meatus, but only with destruction of the valve. Canal leading to the nose. Its opening.

Fig. 13.*

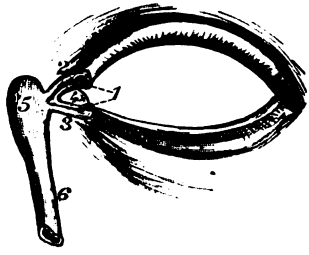

As the duct is continuous with the mucous membrane of the nose it has the same structure, viz. a fibrous external layer with a mucous lining. The epithelium of the sac and duct is ciliated as in the nose, but in the lachrymal canals it is scaly. Structure of the duct.

Directions. The examination of the eyeball may be omitted with more advantage to the student till the dissection of the head and neck has been completed. The description of the eye will be found at page 722. Anatomy of eyeball afterwards.

Section V.

DISSECTION OF THE NECK.

Position. For the dissection of the right side of the neck let the head be supported on a block of a moderate height, and let the face be turned to the left side and fastened in that position with hooks. To obtain a good view of the region, the right arm may be drawn tightly under the body, with the object of depressing the point of the shoulder, and putting the neck on the stretch. In some bodies, owing to a difference in the form of the neck, the best position will be obtained by placing the upper limb over, instead of under the chest. Position of the part.

Surface-marking. The side of the neck presents a somewhat square outline, and is limited in the following way :—Below is the Boundaries of the side of the neck.

* The eyelids and lachrymal apparatus. 1. Puncta lachrymalia. 2. Upper, and 3, lower lachrymal canal. 4. Caruncula lachrymalis. 5. Lachrymal sac. 6. Lachrymal duct.

prominence of the clavicle; and above is the base of the lower jaw with the skull. In front the boundary is a line from the chin to the sternum; and behind, another line from the occiput to the acromial end of the clavicle. The part thus included is divided into two triangular spaces (anterior and posterior) by the diagonal line of the projecting sterno-mastoid muscle. And in consequence of the position of that muscle the base of the anterior space is at the jaw, and the apex at the sternum; whilst the base of the posterior one is at the clavicle, and the apex at the head.

Division into two triangles by sterno-mastoid.

Hollows.

The surface in front of the sterno-mastoid is depressed at the upper part of the neck, near the position of the carotid vessels; and behind the muscle, just above the clavicle, is another slight hollow which points to the situation of the subclavian artery.

Prominences in the middle line of neck, hyoid bone, thyroid,

Along the middle line of the neck the following parts can be recognised through the skin:—About two inches and a half from the base of the jaw is the eminence of the os hyoides, with its cornu extending laterally on each side. Below this may be felt the wide prominence of the thyroid cartilage, called pomum Adami, which is most marked in man; and between the cartilage and the hyoid bone is a slight interval, corresponding with the thyro-hyoid membrane.

cricoid cartilage,

Inferior to the thyroid, is the narrow prominent ring of the cricoid cartilage; and between the two the finger may distinguish another interval, which is opposite the crico-thyroid membrane.

and supra-sternal depression.

From the cricoid cartilage to the sternum, and between the sterno-mastoid muscles, is a depression, whose depth is much increased in emaciated persons, in which the tube of the trachea can be recognised. In some bodies, especially in women, the swelling of the thyroid gland may be felt by the side of the air tube.

Direction. As the time for turning the body will not allow the examination of the whole side of the neck, the student should lay bare now only the parts behind the sterno-mastoid muscle.

Dissection of the platysma.

Dissection. To raise the skin from the posterior triangle of the neck, make an incision along the sterno-mastoid muscle from the one end to the other, and afterwards along the clavicle as far as the acromion. The triangular flap of skin is to be reflected from before back towards the trapezius muscle. The superficial fascia which will then be brought into view, contains the platysma; and to see that muscle, it will be necessary to take the subcutaneous layer from the surface of the fibres.

Platysma muscle

The PLATYSMA MYOIDES is a thin subcutaneous muscular layer, which is now seen only in its lower half. The muscle is placed across the side of the neck, and extends from the top of the shoulder to the face. Its fleshy fibres take *origin* by fibrous bands from the clavicle and the acromion, and below those bones from the superficial fatty layer covering the pectoral and deltoid muscles; ascending through the neck, the fibres are *inserted* into the jaw.

arises at shoulder;

inserted into jaw;

The lower part of the muscle is more closely united to the skin than the upper, and covers the external jugular vein as well as the

lower part of the posterior triangle. At first the fibres of the muscle are thin and scattered, but they increase in strength as they ascend. The oblique direction of the fibres should be noted, because in venesection in the external jugular vein the incision is to be so made as to divide them across. covers triangle.

The use will be found with the description of the remainder of the muscle (p. 59). Use.

Dissection. The platysma is to be cut across near the clavicle, and to be reflected upwards as far as the incision over the sterno-mastoid muscle, but it is to be left attached at that spot. In raising the muscle the student must be careful of the deep fascia of the neck; and he should dissect out the external jugular vein, with the superficial descending branches of the cervical plexus, which are close beneath the platysma. Dissection.

The *external jugular vein* (fig. 14, [8]) commences in the parotid gland (p. 29), and is directed backwards beneath the platysma to the lower part of the neck, where it pierces the deep cervical fascia to open into the subclavian vein. Its course down the neck will be marked by a line from the angle of the jaw to the middle of the clavicle. Beyond the sterno-mastoid muscle the vein is dilated, and the swollen part (*sinus*) is limited by two pairs of valves,—one being situate below at the mouth of the vein, and the other near the muscle. Small superficial branches join the vein, and an offset connects it with the anterior jugular vein. Its size and the height at which it crosses the sterno-mastoid muscle, are very uncertain. External jugular vein. crosses side of neck to subclavian.

The *deep cervical fascia*, like the aponeuroses in other regions of the body, consists of a superficial layer which surrounds the neck continuously, and of processes that are prolonged inwards between the muscles. In some bodies this fascia is thin and indistinct. Cervical fascia.

In its extent round the neck the membrane incases the sterno-mastoideus, and presents a different disposition before and behind that muscle. As now seen passing backwards from the muscle, the fascia continues over the posterior triangular space, and encloses the trapezius in its progress to the spines of the vertebræ. At the lower part of the neck it is attached to the clavicle, and is perforated by the external jugular vein and the cutaneous nerves. Part behind sterno-mastoid muscle

After the superficial layer has been removed near the clavicle, a deep process may be observed to surround the small omo-hyoid muscle, to extend under the clavicle, and to be fixed to the back of that bone, and the inner end of the first rib. sends a process around omo-hyoid.

POSTERIOR TRIANGULAR SPACE.

This space (fig. 14), having the form and position before noted, is about eight inches in length. It contains the cervical and brachial plexuses, with the portion of the subclavian artery on which a ligature is usually placed, and some offsets of the vessel and the nerves. Posterior triangular space of the neck.

Dissection. By the removal of the cervical fascia and the fat Dissection of the space.

between the sterno-mastoid and trapezius muscles, the posterior triangle of the neck will be displayed. In the execution of this somewhat difficult task the student should proceed cautiously, to avoid injuring the small nerves and vessels in the space.

Find omo-hyoideus.

Seek first the small omo-hyoid muscle (fig. 14, 3), which crosses the space obliquely about an inch above the clavicle, and divides it into two. Close to or under the upper border of the muscle lie the small nerve and vessels to it: the nerve is to be traced to the descendens noni, and the artery to the supra-scapular.

Nerves above omo-hyoid;

Above the omo-hyoid muscle will be found the ramifications of the branches of the cervical plexus, together with the spinal accessory nerve; the latter will be recognised by its piercing the sterno-mastoid muscle. The greater number of the branches of the cervical plexus descend to the shoulder; but the small occipital and great auricular nerves ascend to the head, and the superficial cervical branch is directed forwards over the sterno-mastoid muscle.

vessels below,

Below the omo-hyoideus find the large subclavian artery and the brachial plexus, which have a deep position, and run down and out. Also the following vessels and nerve are to be sought, viz. the supra-scapular vessels behind the clavicle; the transverse cervical vessels, which are higher in the neck, but take an outward direction

and a small nerve.

beneath the omo-hyoid muscle; and, lastly, the small branch of nerve to the subclavius muscle, which lies about the middle of the space between the clavicle and the omo-hyoideus.

Define serratus,

Underneath the trapezius, where it is attached to the clavicle, define the serratus magnus muscle; and behind the large cervical nerves, towards the lower part of the space, the middle scalenus muscle appears. Through the scalenus issue two small muscular

and nerves piercing scalenus.

nerves; one, formed by two roots, for the serratus magnus; the other smaller, and higher up, for the rhomboidei.

Boundaries.

Limits of the space. The space is bounded in front by the sterno-mastoid muscle, [1]; and behind by the trapezius, [2]. Its base corresponds with the middle third of the clavicle, and its apex is at the skull. In its area are several muscles, which are placed in the following order from above down, viz. splenius capitis, levator anguli scapulæ [6]; and middle scalenus [5]; and at the lower and outer angle, somewhat beneath the trapezius, lies the upper part of the serratus magnus. Covering the space are the structures already examined, viz. the skin and superficial fascia, the platysma over the lower half or two thirds, and the deep fascia.

Is divided by omo-hyoideus.

The small omo-hyoid muscle, [3], crosses the lower part of the space, so as to divide it into two, a lower or clavicular, and an upper or occipital.

Part near clavicle.

The *clavicular part* is small in size and close to the clavicle, and contains the subclavian artery. It is triangular in form, with its base directed forwards; and is bounded in front by the sterno-mastoid, [1]; above by the omo-hyoid muscle, [3]; and below by the

Extent of the space.

clavicle. This small space measures commonly about one inch and a half from before backwards, and about half that in extent across at its base.

Crossing the area of this space, rather above the level of the clavicle, is the trunk of the subclavian artery, [7] (its third part), which issues from beneath the anterior scalenus muscle, and is directed over the first rib to the axilla. In the ordinary condition of the vessel the companion subclavian vein is seldom seen, owing Trunks of vessels and nerves,

Fig. 14.*

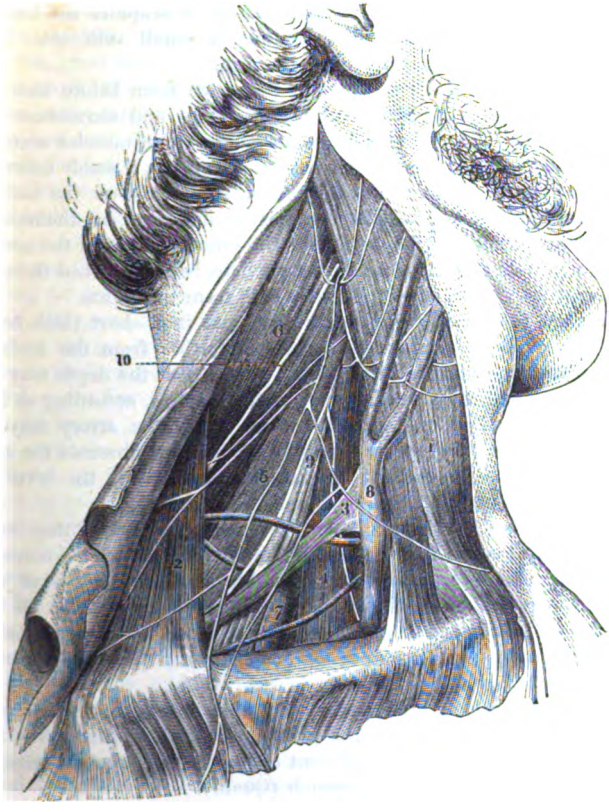

to its situation being lower down beneath the clavicle. Above the artery are the large cords of the brachial plexus, [9], which accompany the vessel, and become closely applied to it beneath the and their relative position.

* Part of the posterior triangle of the neck is here displayed, but the student should carry the dissection as high as the head, so as to lay bare the whole of that space. 1. Sterno-mastoideus. 2. Trapezius. 3. Posterior belly of the omo-hyoid muscle. 4. Anterior scalenus, with the phrenic nerve on it. 5. Middle scalenus muscle. 6. Elevator of the angle of the scapula. 7. Third part of the subclavian artery. 8. External jugular vein joining the subclavian below. 9. Nerves of the brachial plexus. 10. Spinal accessory nerve. (Blandin's Surgical Anatomy.)

clavicle. Behind the artery and the nerves is the middle scalenus muscle, [5]. And below the vessel is the first rib.

Branches of vessels.

Along the lower boundary of the space, and rather beneath the clavicle lie the supra-scapular vessels; and crossing the upper angle, at the meeting of the omo-hyoid and sterno-mastoid muscles, are the transverse cervical vessels. Entering the space from above is the external jugular vein, [6], which descends over or under the omo-hyoideus near the anterior part, and opens into the subclavian vein; in this spot the vein receives the supra-scapular and transverse cervical branches, and sometimes a small vein over the clavicle, from the cephalic vein of the arm.

Variations in the size of the space;

The size of the clavicular part of the space from before back is influenced by the attachment of the trapezius and sterno-mastoid muscles along the clavicle: in some bodies these muscles occupy nearly the whole length of that bone, leaving but a small interval between them; and in others they meet, so as to cover the underlying vessels. The space may be further increased or diminished from above down by the position of the omo-hyoideus in the neck; for this muscle may lie close to the clavicle, being attached thereto, or it may be distant one inch and a half from that bone.

also in the depth, both natural

In depth the space varies naturally; and in a short thick neck with a prominent clavicle, the artery is farther from the surface than in the opposite condition of the parts. But the depth may be altered much more by the position of the clavicle, according as the

and artificial.

limb may be raised or depressed. And lastly, the artery may be concealed entirely in its usual position by forcing upwards the arm and shoulder, as the collar bone can be raised above the level of the omo-hyoid muscle.

Departure from the ordinary state of the artery,

The situation of the trunk of the subclavian artery may vary much, for the vessel may be one inch and a half above the clavicle, or at any point intermediate between this and its usual level just above the prominence of that bone. Further, its position to the anterior scalenus may be changed; and instead of the vessel being beneath, it may be in front of, or even between the fibres of that muscle.

and its branches.

Commonly there is not any branch connected with the artery in this part of its course; but the posterior scapular branch (fig. 14) may take origin from it at different distances from the scalenus, or there may be more than one branch (Quain).

Position of veins.

The subclavian vein rises upwards not unfrequently as high as the artery; or it may even lie with the artery beneath the anterior scalenus in some rare instances. The position of the external jugular vein with regard to the subclavian artery is very uncertain; and the branches connected with its lower end may form a kind of plexus over the arterial trunk.

Occipital part of space

The *occipital part* of the posterior triangle is larger than the other. Its boundaries in front and behind are the sterno-mastoid and the trapezius; and it is separated from the clavicular portion by the omo-hyoid muscle.

contains

In it are contained chiefly the ramifications of the cervical plexus;

and a chain of lymphatic glands lies along the sterno-mastoid muscle. The spinal accessory nerve, [10], is directed obliquely across this interval from the sterno-mastoid muscle, which it pierces, to the under surface of the trapezius; and a communication takes place between it and the spinal nerves in the space. nerves and lymphatics; also spinal accessory nerve.

SUPERFICIAL BRANCHES OF THE CERVICAL PLEXUS. Behind the sterno-mastoid muscle appear the ramifications of the cervical nerves in the plexus of the same name; and superficial branches are furnished from these both upwards and downwards. Nerves of the cervical plexus

The ASCENDING SET (fig. 14) are three in number, viz. small occipital, great auricular, and superficial cervical. that ascend, viz.

The *small occipital branch* (fig. 2, [2]) comes from the second cervical nerve, and is directed upwards to the head along the posterior border of the sterno-mastoid muscle. At first the nerve is beneath the fascia; but near the occiput it becomes cutaneous, and is distributed between the ear and the great occipital nerve (p. 8). Occasionally there is a second cutaneous nerve to the head. Small occipital.

The *great auricular nerve* (fig. 2, [1]) is a branch of the part of the plexus formed by the second and third cervical nerves. Perforating the deep fascia at the posterior border of the sterno-mastoid muscle, the nerve is directed upwards beneath the platysma to the lobule of the ear, where it ends in the following branches:— Great auricular,

The *facial branches* are sent forwards to the integuments over the parotid, and a few slender filaments pass through the gland to join the facial nerve. supplies facial,

The *auricular branches* ascend to the external ear, and are chiefly distributed on its cranial aspect; one or more reach the opposite surface by piercing the pinna. On the ear they communicate with branches furnished from the facial and pneumogastric nerves. auricular,

The *mastoid branch* is directed backwards to the integuments between the ear and the mastoid process; and it joins the posterior auricular branch of the facial nerve (p. 8). and mastoid branches.

The *superficial cervical nerve* (fig. 2, [14]) springs from the same source as the preceding, and turns forwards round the sterno-mastoid muscle about the middle. Afterwards it pierces the fascia and platysma, and ramifies over the anterior triangular space (see p. 59). There may be more than one branch to represent this nerve. Superficial cervical nerve.

The DESCENDING SET of branches (fig. 2), (supra-clavicular) are derived from the third and fourth nerves of the plexus, and are directed towards the clavicle over the lower part of the triangular space. Their number is somewhat uncertain, but usually there are about three on the clavicle. Nerves that descend are

The most internal branch (sternal) crosses the clavicle near its inner end; the middle branch lies about the middle of that bone; and the posterior (acromial) turns over the attachment of the trapezius to the acromion. All are distributed in the integuments of the chest and shoulder. supra-clavicular.

Derived from the descending set are two or more *posterior cutaneous cervical* nerves, which ramify in the integument over the lower two thirds of the fore part of the trapezius. Posterior cutaneous of neck.

Lymphatic glands of neck.

The *lymphatic glands* (glandulæ concatenatæ) lie along the sterno-mastoid muscle, and are continuous at the lower part of the neck with the glands in the cavity of the thorax. There is also a superficial chain along the external jugular vein.

Directions.

Directions. The dissection of the posterior triangle should be repeated on the left side of the neck, in order that the difference in the vessels may be observed. Afterwards the reflected parts are to be replaced and carefully fastened in their natural position with a few stitches, preservative fluid or salt having been previously applied.

The back to be examined now.

The body now is to be turned on the fore part for the examination of the Back; and during the time allotted for this position the dissector of the head is to learn the posterior part of the neck. (DISSECTION OF THE BACK.)

Remove spinal cord.

After the completion of the Back, the student should take out the spinal cord, and then return to the dissection of the front of the neck, which is described below.

FRONT OF THE NECK.

Detach the head.

Directions. After the thorax and Back are finished, the head and neck may be detached from the trunk by dividing the spinal column between the second and third dorsal vertebræ, and cutting through the arch of the aorta beyond its large branches (if this is not done), so as to take that piece of the vessel with the head. The dissector continues his work on the remainder of the right side of the neck; but if the facial nerve has been omitted, it should be first learnt (p. 35).

Examine right side of neck.

Position of part.

Position. Supposing the facial nerve completed, a small narrow block is to be placed beneath the left side of the neck, and the face is to be turned from the dissector. Further, the neck is to be made tense by means of hooks, the chin being well raised at the same time.

Dissection to raise skin

Dissection. An incision along the base of the jaw on the right side (if it has not been made already) will readily allow the piece of integument in front of the sterno-mastoideus to be raised towards the middle line. Beneath the skin is the superficial fat, containing very fine offsets of the superficial cervical nerve.

to show platysma.

To define the platysma muscle, remove the fat which covers it, carrying the knife down and back in the direction of the fleshy fibres.

Anterior part of platysma.

Insertion into jaw.

PLATYSMA MYOIDES. The anterior part of the platysma, viz. from the sterno-mastoid muscle to the lower jaw, covers the greater portion of the anterior triangular space. At the base of the jaw it is *inserted* between the symphysis and the masseter muscle; while other and more posterior fibres are continued over the face, joining the depressor anguli oris and risorius, as far as the fascia covering the parotid gland, or even to the cheek bone.

Crossing of the fibres.

The fibres have the same appearance in this as in the lower half of the muscle (p. 52), but they are rather stronger. Below the chin

the inner fibres of opposite muscles cross for about an inch, but those which are superficial do not belong always to the same side in different bodies.

Action. The ordinary action of this muscle is confined to the skin of the neck, which it throws into longitudinal wrinkles ; but when acting strongly it can depress the corner of the mouth by the slip prolonged to the face. Through its attachment to the jaw it will assist in opening the mouth. Use on skin, mouth, jaw.

Dissection. Raise the platysma to the base of the jaw, and dissect out beneath it the branches of the superficial cervical nerve, and the cervical branches of the facial nerve. Clean also the deep fascia of the neck, and the anterior jugular vein which is placed near the middle line. Dissection.

The *superficial cervical nerve* has been traced from its origin in the cervical plexus to its position on the deep fascia of the neck (p. 57); the nerve may take origin from the plexus by two pieces. Beneath the platysma it divides into an ascending and a descending branch :— Superficial cervical nerve,

The *ascending branch* perforates the platysma, supplying it, and ends in the integuments over the anterior triangle, about half way down the neck. Whilst this branch is beneath the platysma it joins the facial nerve. ascending,

The *descending branch* likewise passes through the platysma, and is distributed to the teguments below the preceding, reaching as low as the sternum. descending branch.

The *infra-maxillary branches of the facial* or *seventh cranial nerve* (rami subcutanei colli) (p. 38) pierce the deep cervical fascia, and pass forwards beneath the platysma, forming arches across the side of the neck (fig. 9), which reach as low as the hyoid bone. Most of the branches end in the platysma, but a few filaments perforate it, and reach the integuments. Beneath the muscle there is a communication between the branches of the facial and the offsets of the superficial cervical nerve. Branches of facial nerve to the neck.

Dissection. Cut across the external jugular vein about the middle, and throw the ends up and down. Afterwards the superficial nerves of the neck may be divided in a line with the angle of the jaw, the anterior ends being removed, and the posterior reflected. The great auricular nerve may be cut through and the ends reflected. Dissection.

The part of the *deep cervical fascia* in front of the sterno-mastoideus is stronger than that behind the muscle (p. 53), and has the following arrangement. Near the sternum the fascia forms a white firm membrane, which is attached to that bone ; but higher in the neck it becomes thinner, and is fixed to the lower jaw and the zygoma, covering also the parotid gland. From the ramus of the jaw a piece is prolonged deeply, between the parotid and submaxillary glands, to join the styloid process ; this piece is named the *stylo-maxillary ligament.* And from the angle of the jaw a strong piece is continued to the sterno-mastoideus, which fixes forwards the anterior border of that muscle. Cervical fascia in front of sterno-mastoid forms stylo-maxillary ligament.

Intermuscular strata

Layers of the membrane are prolonged between the muscles; and that beneath the sterno-mastoideus is connected with the sheath of the cervical vessels. One of these, beneath the sterno-thyroid muscle, descends in front of the great vessels at the root of the neck to the arch of the aorta and the pericardium.

ANTERIOR TRIANGULAR SPACE.

Anterior triangular space.

This space (fig. 15) contains the carotid vessels and their branches, with many nerves; and it corresponds with the hollow on the surface of the neck in front of the sterno-mastoid muscle.

Dissection of anterior triangle.

Dissection. To define the anterior triangular space and its contents take away the deep fascia of the neck, and the fat, but without injuring or displacing the several parts. First clean the surface of the hyoid muscles that cover the windpipe, leaving untouched the anterior jugular vein.

Trace arteries.

The trunks into which the large carotid artery bifurcates are to be followed upwards, especially the more superficial one (external carotid), whose numerous branches are to be traced as far as they lie in the space. In removing the sheath from the vessels, as these

Seek longitudinal nerves,

appear from beneath the muscles at the lower part of the neck, the dissector should be careful of the small descending branch of the hypo-glossal nerve in front of it. In the sheath between the vessels (carotid artery and jugular vein) will be found the pneumo-gastric nerve, and behind the sheath lies the sympathetic nerve.

and transverse nerves.

Seek the digastric and stylo-hyoid muscles, which cross the space in the direction of a line from the mastoid process to the hyoid bone, with several nerves directed transversely. Thus lying below them is the hypo-glossal nerve, which gives one branch (descendens noni) in front of the sheath, and another (small) to the thyro-hyoid muscle. Above the muscles, and taking a similar direction between the two carotid arteries, are the glosso-pharyngeal nerve and the

Spinal accessory.

stylo-pharyngeus muscle. Directed downwards and backwards from beneath the same muscles to the sterno-mastoideus, is the spinal accessory nerve.

Laryngeal nerves.

On the inner side of the vessels, between the hyoid bone and the thyroid cartilage, the dissector will find the superior laryngeal nerve; and by the side of the larynx, with the descending part of the superior thyroid artery, the small external laryngeal branch.

Clean gland, seek nerve to mylo-hyoid.

Clean then the submaxillary gland close to the base of the jaw; and on partly displacing it from the surface of the mylo-hyoid muscle, the student will expose the small branch of nerve to that muscle with the submental artery.

The interval between the jaw and the mastoid process is supposed to be already cleaned by the removal of the parotid gland in the dissection of the facial nerve.

Boundaries.

Limits of the space. Behind, is the sterno-mastoid muscle, [1]; and in front, a line from the chin to the sternum, along the middle of

the neck. Above, at the base of the space, will be the lower jaw, the skull, and the ear; and below, at the apex, is the sternum. Over this space are placed the skin, the superficial fascia with the platysma, the deep fascia, and the ramifications of the facial and superficial cervical nerves.

Contents of the space.

Muscles in the space. In the area of the triangular interval, as it is above defined, are seen the larynx, and pharynx in part, and many muscles converging towards the hyoid bone as a centre, some being above and some below it. Below are the depressors of that bone, viz. omo-hyoid, sterno-hyoid, and sterno-thyroid, [2] to [4]; and above the os hyoides are the elevator muscles, viz. mylo-hyoid, digastric, and stylo-hyoid. Connected with the back of the hyoid bone and the larynx are some of the constrictor muscles of the gullet.

Carotid artery in space.

Vessels in the triangular space. The carotid blood-vessels, [6] and [7], occupy the hinder and deeper part of the space along the side of the sterno-mastoid muscle; and their course would be marked on the surface by a line from the sterno-clavicular articulation to a point midway between the jaw and the mastoid process. As high as the level of the cricoid cartilage they are buried beneath the depressor muscles of the os hyoides; but beyond that spot they are covered by the superficial layers over the space, and by the sterno-mastoid muscle which, before it is displaced, conceals the vessels as far as the parotid gland.

Course.

Coverings.

Bifurcation.

For a short distance after its exit from beneath the depressor muscles of the os hyoides, the common carotid artery remains a single trunk, [6]; but opposite the upper border of the thyroid cartilage it divides into two large vessels, external and internal carotid. From the place of division these trunks are continued onwards, beneath the digastric and stylo-hyoid muscles, to the interval between the jaw and the mastoid process.

Position of two trunks to one another.

Branches.

At first the trunks lie side by side, the vessel destined for the internal parts of the head (internal carotid) being the more posterior or external of the two; but above the digastric muscle it becomes deeper than the other. The more superficial artery (external carotid) furnishes many branches to the neck and the outer part of the head, viz. some forwards to the larynx, tongue, and face; others backwards to the occiput and the ear; and others upwards to the head.

Changes in the place of division of carotid.

But the common carotid does not always divide, as here said. For the point of branching of the vessel may be moved from the upper border of the thyroid cartilage, either upwards or downwards, so that the trunk may remain undivided till it is beyond the os hyoides, or end in branches opposite the cricoid cartilage. The division beyond the usual place is more frequent than the branching short of that spot. It may ascend as an undivided trunk (though very rarely), furnishing offsets to the neck and head.

Jugular vein

In close contact with the outer side of both the common and the internal carotid artery, and incased in a sheath of fascia with them, is the large internal jugular vein, which receives branches in the

alters position. neck corresponding with some of the branches of the superficial artery. In some bodies the vein may cover the artery; and the branches joining it above may form a kind of plexus over the upper end of the common carotid.

Nerves with the arteries, *Nerves in the space.* In connection, more or less intimate, with the large vessels, are the following nerves with a longitudinal direction:—In front of the sheath lies the descending branch of the hypo-glossal nerve; within the sheath between the carotid artery and jugular vein, is the pneumo-gastric nerve; and behind lying along the sheath is the sympathetic nerve. Along the outer side of the vessels the spinal accessory nerve extends for a short distance, till it pierces the sterno-mastoid muscle.

and crossing them. Several nerves are placed across the vessels:—thus, directed transversely over the two carotids, so as to form an arch below the digastric muscle, is the hypo-glossal nerve, which gives downwards its branch (descendens noni) most commonly in front of the sheath. Appearing on the inner side of the carotid arteries, close to the base of the space, is the glosso-pharyngeal nerve, which courses forwards between them. Inside the internal carotid artery, opposite the hyoid bone, the superior laryngeal nerve comes into sight; whilst a little lower down, with the descending branches of the thyroid artery, is the external laryngeal branch of that nerve.

Glands; submaxillary *Glands in the space.* Two glandular bodies, the submaxillary, [11], and thyroid, [12], have their seat in this triangular space of the neck. The submaxillary gland is situate altogether in front of the vessels, and is partly concealed by the jaw; and beneath it on the surface of the mylo-hyoideus is the small nerve to that muscle, with the and thyroid body. submental artery. By the side of the thyroid cartilage, between it and the common carotid artery, lies the thyroid body beneath the sterno-thyroid muscle: in the female this body is more largely developed than in the male.

Parotid gland. At the base of the space, if the parts were not disturbed, would be the parotid gland, which is wedged into the hollow between the jaw and the mastoid process, and projects somewhat below the level of the jaw. Its connections have been noticed at p. 28.

Directions. The student has to proceed next with the examination of the individual parts that have been referred to in the triangular spaces.

Anterior jugular vein *Anterior jugular vein.* This small vein occupies the middle line of the neck, and its size is dependent upon the degree of development of the external jugular. Beginning in some small branches below the chin, the vein descends to the sternum, and then bends outwards beneath the sterno-mastoid muscle, to open into the sub- joins subclavian vein, or into the external jugular. In the neck the vian vein. anterior and external jugular veins communicate. There are two anterior veins, one for each side, though one is usually larger than the other; and at the bottom of the neck they are joined by a transverse branch.

Sterno-mastoid muscle The STERNO-CLEIDO-MASTOID MUSCLE (fig. 15, [1]) forms the superficial prominence of the side of the neck. It is narrower in the

centre than at the ends, and is attached below by two heads of origin which are separated by an elongated interval. The inner head is fixed by a narrow tendon to the anterior surface of the first piece of the sternum; and the outer head has a wide fleshy attachment to the sternal third of the clavicle. From this origin the heads are directed upwards, the internal passing backwards,

has its origin at sternum, and clavicle,

Fig. 15*.

and the external almost vertically, and are blended about the middle of the neck in a roundish belly. Near the skull the muscle ends in a tendon, which is *inserted* into the mastoid process at the outer aspect from tip to base, and by a thin aponeurosis into a rough surface behind that process, and into the outer part of the upper curved line of the occipital bone.

and insertion at skull.

The muscle divides the lateral surface of the neck into two triangular spaces. On its cutaneous aspect the sterno-mastoid is

Position to other parts.

* View of the anterior triangular space of the neck (Quain's "Arteries"). 1. Sterno-mastoideus. 2. Sterno-hyoideus. 3. Anterior belly of the omo-hyoideus. 4. Thyro-hyoideus. 6. Common carotid artery dividing. 7. Internal jugular vein. 8. External jugular vein.—In the Drawing from which this woodcut is copied the sterno-mastoid is partly cut through.

covered by the common integuments, by the platysma and deep fascia, and by the external jugular vein and the superficial branches of the cervical plexus (across the middle). If the muscle be cut through below and raised, it will be seen to lie on the following parts :—The clavicular origin is superficial to the anterior scalenus and omo-hyoid muscles; and the sternal head conceals the depressors of the hyoid bone, and the common carotid artery with its vein and nerves. After the union of the heads, the muscle is placed over the cervical plexus, and the middle scalenus and the elevator of the angle of the scapula; and near the skull on the digastric and splenius muscles, the occipital artery, and part of the parotid gland. The spinal accessory nerve perforates the muscular fibres about the upper third.

Use. *Action.* Both muscles acting bend the head forwards; but one muscle will turn the face to the opposite side. In conjunction with the muscles attached to the mastoid process one sterno-mastoideus will incline the head towards the shoulder of the same side.

In laborious respiration the two muscles will assist in elevating the sternum.

Omo-hyoid muscle begins at the scapula, and ends at hyoid bone. The OMO-HYOID MUSCLE crosses beneath the sterno-mastoideus, and consists of two fleshy bellies united by a small round intermediate tendon (fig. 14, 3). The *origin* of the muscle from the scapula, and the connections of the posterior part, are to be studied in the dissection of the Back. From the intervening tendon the anterior fleshy belly (fig. 15, 3) is directed upwards along the outer border of the sterno-hyoid muscle, and is *inserted* into the lower border of the body of the hyoid bone, close to the great cornu.

Connections. The anterior belly is in contact with the fascia, after escaping from beneath the sterno-mastoid; and rests on the sterno-thyroideus. This part of the muscle crosses the common carotid artery and internal jugular vein on a level with the cricoid cartilage.

Use. *Action.* The anterior belly depresses the hyoid bone; and the posterior is said by Theile to make tense the deep fascia of the neck with which it is connected.

Sterno-hyoid muscle. The STERNO-HYOID MUSCLE (fig. 15, 2) is a flat thin band nearer the middle line than the preceding. It *arises* from the posterior surface of the sternum and the cartilage of the first rib. From this spot the fibres ascend, and are *inserted* into the lower border of the body of the os hyoides, internal to the preceding muscle.

Parts over and beneath. One surface is in contact with the fascia, and is often marked by a tendinous intersection near the clavicle. When the muscle is divided and turned aside, the deep surface will be found to touch the sterno-thyroideus, and the superior thyroid vessels. The muscles of opposite sides are separated by an interval which is largest below.

Use. *Action.* It draws the os hyoides downwards after swallowing; and in laborious respiration it will act as an elevator of the sternum.

Sterno-thyroid muscle The STERNO-THYROID MUSCLE is wider and shorter than the sterno-hyoid, beneath which it lies. Like the other hyoid muscle, it *arises*

from the posterior surface of the sternum, and from the cartilage of the first rib below the former; it is *inserted* into the oblique line on the side of the thyroid cartilage, where it is continuous with the thyro-hyoid muscle.

The inner border touches its fellow for about an inch, along the middle line of the neck, whilst the outer reaches over the carotid artery. The superficial surface is concealed by the preceding hyoid muscles; and the opposite surface is in contact with the lower part of the common carotid artery, the trachea, and the larynx and thyroid body. A transverse tendinous line crosses the muscle near the sternum. Parts over and beneath.

Action. Its chief use is to aid the preceding muscle in lowering rapidly the hyoid bone after deglutition; but it can draw down and forwards the thyroid cartilage, and assist in rendering tight the vocal cords. Use.

Like the sterno-hyoid it participates in the movement of the chest in laborious breathing.

The THYRO-HYOIDEUS (fig. 15, 4) is a continuation in direction of the last muscle. Beginning on the side of the thyroid cartilage, the fibres ascend to the inner half of the great cornu of the os hyoides, and to the outer part of the body of the bone. Thyro-hyoid muscle.

On the muscle lies the omo-hyoideus; and beneath it are the superior laryngeal nerve and vessels. It is sometimes considered one of the special muscles of the larynx.

Action. Raising the thyroid cartilage towards the os hyoides, it renders lax the vocal cords, and assists in placing the cartilage under the tongue preparatory to swallowing. Use.

Directions. The remaining parts included in this SECTION are the scaleni muscles and the subclavian blood-vessels, with the cervical nerves and the carotid blood-vessels. The student may examine them in the order here given.

Dissection (fig. 16). Supposing the sterno-mastoid cut, the fat and fascia are to be taken away from the lower part of the neck, so as to prepare the scaleni muscles with the subclavian vessels and their branches. By means of a little dissection the anterior scalenus muscle will be seen ascending from the first rib to the lower cervical vertebræ, having the phrenic nerve and subclavian vein in front of it, the latter crossing it near the rib. Dissection

The part of the subclavian artery on the inner side of the scalenus is then to be cleaned, care being taken not only of its branches, but of the branches of the sympathetic nerve which course over and along it from the neck to the chest. This dissection will be facilitated by the removal of a piece or the whole of the clavicle. of the subclavian artery

All the branches of the artery are in general easily found, except the superior intercostal, which may be sought in the thorax in front of the neck of the first rib. On the branch (inferior thyroid) ascending to the thyroid body, or near it, is the middle cervical ganglion of the sympathetic; and the dissector should follow downwards from it a small cardiac nerve to the thorax. and branches;

Only the origin and first part of the arterial branches can be now seen ; their termination is met with in other stages of this dissection, or in the dissection of other parts of the body.

of lymphatic duct :

Next the student should seek the small right lymphatic duct that opens into the subclavian vein near the junction of this with

Fig. 16.*

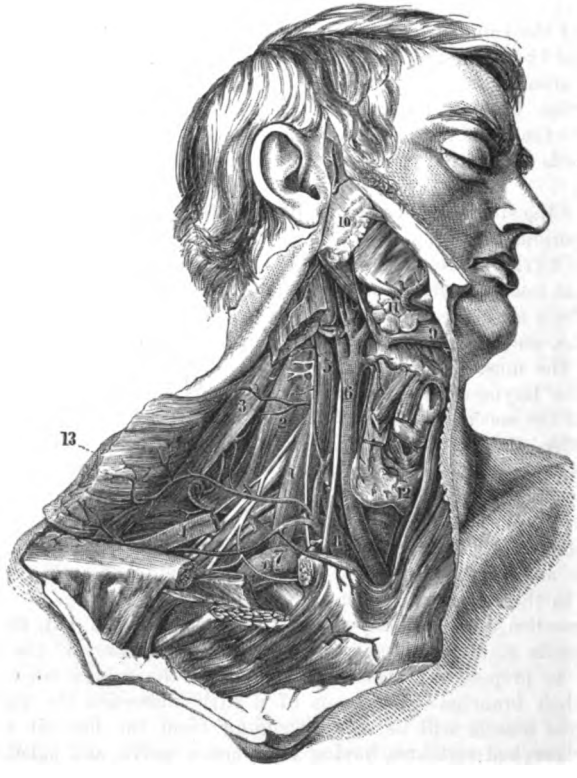

the jugular. A notice of it will be given with the lymphatics of the thorax (p. 366).

of brachial plexus ;

The outer part of the subclavian artery having been already prepared, let the dissector remove more completely the fibrous tissue from the nerves of the brachial plexus. From the plexus trace the small branch to the subclavius muscle ; and the branches to the rhomboid and serratus muscles, which pierce the middle scalenus.

* A view of the common carotid and subclavian arteries (Quain's "Arteries"). 1. Anterior scalenus, with the phrenic nerve on it. 2. Middle scalenus. 3. Levator anguli scapulæ. 4. Omohyoideus. 5. Rectus capitis anticus major. 6. Common carotid artery. 7. Subclavian vein. 8. Subclavian artery. 9. Digastric muscle. 10. Parotid gland. 11. Submaxillary gland. 12. Thyroid body. 13. Trapezius muscle, reflected.

If it is thought necessary, the anterior scalenus may be cut through after the artery has been studied.

Clean the cervical plexus, and seek its muscular branches, the small twigs to join the descendens noni, and the roots of the phrenic nerve. Lastly, let the middle scalenus muscle be defined, as it lies beneath the cervical nerves. of cervical plexus.

The SCALENI muscles are usually described as three in number, and are named from their relative position, anterior, middle, and posterior; they extend from the first two ribs to the transverse processes of the cervical vertebræ. Number of scaleni muscles.

The SCALENUS ANTICUS (fig. 16, [1]) extends from the first rib to the lower vertebræ of the neck, and is somewhat conical in shape. It is attached by its apex to the inner border and the upper surface of the first rib, so as to surround the rough surface or projection on this aspect of the bone; and by its base it is *inserted* into the anterior transverse processes of four of the cervical vertebræ, viz. sixth, fifth, fourth, and third (fig. 45 [C]). Scalenus anticus. Origin; insertion;

More deeply seated below than above, the muscle is concealed by the clavicle and the subclavius, and by the clavicular part of the sterno-mastoid: the phrenic nerve lies along its cutaneous surface, and the subclavian vein crosses over it near the rib. Along the inner border is the internal jugular vein. Beneath the scalenus are the pleura, the subclavian artery, and the nerves of the brachial plexus. The insertion into the vertebræ corresponds with the origin of the rectus capitis anticus major muscle. connections, with vessels, and nerves.

Action. The anterior muscle raises strongly the first rib, in consequence of its forward attachment. If the rib is fixed, it bends forwards the lower part of the neck. Use.

The SCALENUS MEDIUS MUSCLE (fig. 16, [2]) is larger than the anterior, and extends farthest of all on the vertebræ. Inferiorly it is attached to a groove on the upper surface of the first rib, extending obliquely forwards for one inch and a half from the tubercle to the outer border. The muscle ascends behind the spinal nerves, and is *inserted* into the tips of the posterior transverse processes of all the cervical vertebræ (fig. 45, [D]). Scalenus medius. Origin; insertion.

In contact with the anterior surface are the subclavian artery and the spinal nerves, together with the sterno-mastoid muscle; the posterior surface touches the posterior scalenus, and the deep lateral muscles of the back of the neck. The outer border is perforated by the nerves of the rhomboid and serratus muscles. Parts in contact with it.

Action. Usually it elevates the first rib. With the rib fixed, the cervical part of the spine can be inclined laterally by one muscle. Use.

The SCALENUS POSTICUS (fig. 45, [F]) is inconsiderable in size, and appears to be part of the preceding. It is attached below to the second rib, in front of the serratus posticus superior, by a slip about half an inch wide; and it is inserted above with the scalenus medius into two or three of the lower cervical transverse processes. Scalenus posticus. Attachments.

Action. It acts as an elevator of the second rib; and its fibres having the same direction as those of the medius, it will help to incline the neck in the same way. Use.

Subclavian artery; extends to upper limb, is divided into three parts.

The SUBCLAVIAN ARTERY (fig. 16) is the beginning of the large vessel supplying the upper limb with blood, which is thus designated from its position beneath the clavicle. This vessel, (8), is derived from the branching of the innominate artery behind the sterno-clavicular articulation, and the part of it named subclavian extends as far as the lower border of the first rib. To reach the limb the artery crosses the lower part of the neck, taking an arched course over the bag of the pleura and the first rib, and between the scaleni muscles. For the purpose of describing its numerous connections the vessel may be divided into three parts; the first extending from the sterno-clavicular articulation to the inner border of the anterior scalenus; the second, beneath the scalenus; and the third, from the outer border of that muscle to the lower edge of the first rib.

First part internal to scalenus is deep. In front, behind, below it.

First part. Internal to the anterior scalenus the artery lies deeply in the neck, and ascends slightly from its origin. Between the vessel and the surface will be found the common tegumentary coverings with the platysma and the deep fascia; the sterno-mastoid, sterno-hyoid, and sterno-thyroid muscles; and a strong deep process of fascia from the inner border of the scalenus muscle. This part of the subclavian lies over the longus colli muscle, though at some distance from it, and separated from it by fat and nerves. Below the artery is the pleura, which ascends into the arch formed by the vessel.

Veins with the artery.

Veins. The innominate vein, and the ending of the subclavian (7), form an arch below that of the artery. The large internal jugular vein crosses the arterial trunk close to the scalenus; and underneath this vein, with the same direction, lies the vertebral vein. Much more superficial, and separated from the artery by muscles, is the deep part of the anterior jugular vein.

Position of nerves before, and beneath.

Nerves. In front of the artery lies the pneumogastric nerve, near to the internal jugular vein; and inside this, the lower cardiac branch of the same nerve trunk. Beneath the subclavian artery winds the recurrent branch of the pneumogastric; and still deeper is the cord of the sympathetic nerve with its cardiac branches, one or more of its offsets entwining round the vessel.

Second part beneath scalenus. In front, behind, below.

Second part. Beneath the scalenus the vessel is less deep than when placed internal to that muscle, and at this spot it rises highest above the clavicle. The second part, like the first, is covered by the integuments, platysma, and deep fascia; then by the clavicular origin of the sterno-mastoideus; and lastly by the anterior scalenus. Behind the vessel is the middle scalenus. Below the artery is the bag of the pleura, which ascends between the scaleni.

Position of veins; of nerves to the artery.

Veins. Below the level of the artery, and separated from it by the anterior scalenus muscle, lies the arch of the subclavian vein.

Nerves. In front of the scalenus descends the phrenic nerve. Above the vessel, in the interval between the scaleni, are placed the large cervical nerves; and the trunk formed by the last cervical and first dorsal is interposed between the artery and the middle scalenus.

Third part. Beyond the scalenus the artery is contained in the clavicular part of the posterior triangular space (fig. 54), and is nearer the surface than in the rest of its course: this part of the vessel is enclosed in a tube of the deep cervical fascia, which it receives as it passes from between the scaleni. It is comparatively superficial whilst in the space before mentioned, for it is covered only by the integuments, the platysma, and deep fascia; but near its termination the vessel gets under cover of the suprascapular artery and vein, and the clavicle and subclavius muscle. In this part of its course the artery rests on the surface of the first rib, which is interposed between it and the pleura.

Third part is superficial. Parts covering it; and beneath.

Veins. The arch of the subclavian vein is close to the artery, not being separated by muscle, but lies commonly at a lower level. The external jugular vein crosses it near the scalenus muscle; and the suprascapular and transverse cervical branches, which enter the jugular, form sometimes a plexus over this part of the artery.

Position of veins;

Nerves. The large cords of the brachial plexus are placed above and close to the vessel; and the small nerve of the subclavius crosses it about the middle. Superficial to the cervical fascia lie the descending cutaneous branches of the cervical plexus.

of nerves to artery.

Peculiarities. The artery may spring as a separate trunk from the arch of the aorta; and in such a deviation the vessel takes a deeper place than usual to reach the scaleni muscles.

Peculiarities of origin,

It has been before said (p. 56) that the subclavian may be in front of the scalenus or in its fibres; and that it may be placed one inch and a half above the level of the clavicle.

course and level.

Branches of subclavian. Usually there are four chief branches on the subclavian artery. Three branches arise from the first part of the arterial trunk;—one (vertebral) ascends to the head; another (internal mammary) descends to the chest; and the remaining one (thyroid axis) is a short thick trunk, which furnishes branches inwards and outwards to the thyroid body and the shoulder. These arise commonly near the scalenus muscle, so as to leave an interval at the origin free from offsets. This interval varies in length from half an inch to an inch in the greater number of cases; and its extremes range from somewhat less than half an inch to an inch and three quarters. But in some instances the branches are scattered over the first part of the artery (Quain).*

Branches of subclavian. From first,

The fourth branch (superior intercostal) arises beneath the anterior scalenus from the second part of the artery, and gives off the deep cervical branch: a small spinal artery comes sometimes from this part of the trunk.

second,

If there is a branch present on the third part of the artery, it is commonly the posterior scapular: if more than one, this same branch with the external mammary; and if more than two, an offset belonging to the thyroid axis will be added.

and third part.

* The student is referred for fuller information respecting the peculiarities of the vessels, and the practical applications to be deduced from them, to the original and valuable work on the Anatomy of the Arteries of the Human Body, by Richard Quain, F.R.S.

Vertebral artery in the neck.

The *vertebral artery* is generally the first and largest branch of the subclavian, and arises from the upper and posterior part. Ascending between the contiguous borders of the scalenus and longus colli muscles, this branch enters the aperture in the lateral mass of the sixth cervical vertebra, and is continued upwards to the skull through the foramina in the other cervical vertebræ. Before the artery enters its aperture it is partly concealed by the internal jugular vein, and passes beneath the thyroid artery ; it is accompanied by branches of the sympathetic nerve, and supplies small muscular offsets. Its course and distribution will be given afterwards.

Small branches.

Vertebral vein, and branches.

The *vertebral vein* issues with its accompanying artery, to which it is superficial in the neck, and is directed over the subclavian artery to join the subclavian vein ; it receives the *deep cervical vein*, and the *branch* that accompanies the ascending cervical artery.

Internal mammary artery in the neck.

The *internal mammary branch* leaves the lower part of the subclavian artery, and coursing downwards beneath the clavicle, subclavius, and the right innominate vein, enters the thorax between the first rib and the bag of the pleura. As the artery disappears in the chest, it is crossed (superficially) by the phrenic nerve. The vessel is distributed to the walls of the chest and abdomen ; and its anatomy will be learnt with the dissection of those parts.

Thyroid axis

Thyroid axis. This is a short thick trunk (fig. 16) which arises from the front of the artery near the anterior scalenus muscle, and soon divides into three branches—one to the thyroid body, and two over the scapula.

divides into three.

Supra-scapular branch.

The *suprascapular branch* courses outwards across the lower part of the neck, behind the clavicle and subclavius muscle, to the superior costa of the scapula ; and entering the supraspinal fossa is distributed on the dorsum of that bone. The connections of this artery are more fully seen in the dissection of the Back (p. 387).

Transverse cervical branch.

The *transverse cervical branch*, usually larger than the preceding, takes a similar direction, though higher in the neck, and ends beneath the border of the trapezius muscle in the superficial cervical and posterior scapular arteries. ("DISSECTION OF THE BACK.") In its course outwards through the space containing the third part of the subclavian artery, this branch crosses the anterior scalenus, the phrenic nerve, and the brachial plexus. Some small offsets are supplied by it to the posterior triangular space of the neck.

Offsets.

Size and ending vary.

Though the transverse cervical artery supplies ordinarily the posterior scapular branch, there are many bodies in which it is too small to give origin to so large an offset. In such instances the diminished artery ends in the trapezius muscle ; whilst the posterior scapular branch arises separately from the third, or even the second part of the subclavian artery (fig. 16).

Inferior thyroid branch

The *inferior thyroid branch* is the largest offset of the thyroid axis. Directed inwards with a flexuous course to the thyroid body, the branch passes beneath the common carotid artery and the accompanying vein and nerves, and in front of the longus colli muscle and the recurrent nerve. At the lower part of the thyroid

body it divides into branches which ramify in the under surface, and communicate with the superior thyroid, and its fellow, forming a very free anastomosis between those vessels.

Near the larynx a *laryngeal branch* is distributed to that tube, and other offsets are furnished to the trachea. gives laryngeal offset,

The *ascending cervical branch* of the thyroid is directed upwards between the scalenus and rectus capitis anticus major, and ends in branches to those muscles and the posterior triangle of the neck. Some small spinal offsets are conveyed along the spinal nerves to the cord and its membranes. and ascending cervical branch.

The *veins* corresponding with the branches of the thyroid axis have the following destination :—those with the suprascapular and transverse cervical arteries open into the external jugular vein. But the inferior thyroid vein, beginning in the thyroid body, descends in front of the trachea, beneath the muscles covering this tube, to the innominate vein. Veins corresponding to arteries

The *superior intercostal artery* arises from the posterior part of the subclavian, and bends downwards over the neck of the first rib : its distribution to the first two intercostal spaces will be seen in the thorax (p. 363). Superior intercostal branch.

Arising in common with this branch is the *deep cervical artery* (art. profunda cervicis). Analogous to the dorsal branch of an intercostal artery (Quain), it passes backwards between the transverse process of the last cervical vertebra and the first rib, lying internal to the two hinder scaleni muscles and the fleshy slips continued upwards from the erector spinæ, to end beneath the complexus muscle at the posterior part of the neck. Deep cervical branch.

A *spinal branch* (Quain) is frequently given from the second part of the artery ; its offsets are continued into the spinal canal through the intervertebral foramina. Spinal branch.

The SUBCLAVIAN VEIN has not the same limits as the companion artery, reaching only from the lower edge of the first rib to the inner border of the anterior scalenus. It is a continuation of the axillary vein, and ends by joining the internal jugular in the innominate trunk. Its course is arched below the level of the artery, from which it is separated by the scalenus. Subclavian vein.

Branches. The anterior and external jugular join the subclavian vein outside the scalenus, and the vertebral vein enters it inside that muscle. Into the angle of union of the subclavian and jugular veins the right lymphatic duct opens (fig. 27, [9]) ; and at the like spot, on the left side, the large lymphatic or thoracic duct ends (fig. 27, [8]). The highest pair of valves in the subclavian trunk is placed outside the opening of the external jugular vein.* Its branches ; opening of lymphatic ducts. Valves.

It should be borne in mind that not unfrequently the vein is as high in the neck as the third part of its companion artery ; and that the vein has been seen twice with the artery beneath the anterior scalenus. Position may vary.

* See a paper on the Valves in the Veins of the Neck in the Edin. Med. Journal of Nov., 1856, by Dr. Struthers.

Cervical nerves. Position and number.

The ANTERIOR PRIMARY BRANCHES OF THE CERVICAL NERVES spring from the common trunks in the intervertebral foramina, and appear on the side of the neck between the intertransverse muscles. These nerves are eight in number, and are equally divided between the cervical and the brachial plexus; the highest four being combined in the former, and the remaining nerves in the latter plexus. The nerves receive offsets of communication from the sympathetic at their beginning, and intermix by means of numerous branches near the spine.

First two differ from rest.

To this general statement some addition is needed for the first two nerves; and their peculiarities will be noticed in SECTION 18.

Brachial plexus, formed by five nerves.

BRACHIAL PLEXUS. The four lower cervical nerves and part of the first intercostal are blended in this plexus; and a fasciculus is added to them from the lowest nerve entering the cervical plexus. Thus formed, the plexus reaches from the neck to the axilla, where it ends in nerves for the upper limb. Only the part of it above the clavicle can now be seen. In the neck the nerves have but little of a plexiform disposition: they lie at first between the scaleni muscles, opposite the four lower cervical vertebræ, and have the following arrangement:—

Disposition of nerves in the plexus.

The fifth and sixth nerves unite near the vertebræ; the seventh remains distinct as far as the outer border of the middle scalenus; and the last cervical and the piece of the first intercostal are blended in one trunk beneath the anterior scalenus; so that they make at first three cords. Near the attachment of the middle scalenus to the rib, the seventh nerve throws itself into the trunk of the united fifth and sixth, and then there result two cords to the plexus:—the one (upper) formed by the fifth, sixth, and seventh cervical nerves; and the other (lower) by the eighth cervical and the first intercostal nerve. These two trunks accompany the subclavian artery, lying to its acromial side, and are continued to the axilla where they are more intimately blended.

Branches: in the neck are:—

Branches. The branches of the plexus may be classed into those above the clavicle, and those below that bone. The highest set end mostly in muscles of the lower part of the neck and of the scapula; whilst the other set consist of the terminal branches, and are furnished to the upper limb, with which they will be referred to.

Nerve of subclavius.

BRANCHES ABOVE THE CLAVICLE. The *branch of the subclavius muscle* is a slender twig, which arises from the trunk formed by the fifth and sixth nerves, and is directed downwards over the subclavian artery to the under surface of the muscle; it is often united with the phrenic nerve at the lower part of the neck.

Nerve of rhomboideus.

The *branch of the rhomboid muscles* springs from the fifth nerve in the substance of the middle scalenus, and perforates the fibres of that muscle; it is directed backwards beneath the levator anguli scapulæ to its destination. Branches are given usually from this nerve to the levator anguli scapulæ.

Nerve of serratus.

The *nerve of the serratus* (posterior thoracic nerve) is contained in the scalenus, like the preceding, and arises from the fifth and

sixth nerves near the intervertebral foramina. Piercing the fibres of the scalenus lower than the preceding branch, the nerve is continued behind the brachial plexus, and enters the serratus magnus muscle on the axillary surface.

Nerves of scaleni and longus colli.

Branches of the scaleni and longus colli muscles. These small twigs are seen when the anterior scalenus is divided : they arise from the beginning of the trunks of the nerves.

Suprascapular nerve.

The *suprascapular nerve* is larger than either of the others. It arises near the subclavian branch from the cord of the plexus formed by the fifth and sixth nerves. Its destination is to the muscles on the dorsum of the scapula, and it will be dissected with the arm.

Offset to the phrenic.

Occasionally an offset from the fifth cervical trunk joins the phrenic nerve on the anterior scalenus muscle.

Cervical plexus

The CERVICAL PLEXUS is formed by the first four cervical nerves. Situate at the upper part of the neck, it lies beneath the sterno-mastoid muscle, and on the middle scalenus and the levator anguli scapulæ. It differs much from the brachial plexus, for it resembles a network more than a bundle of large cords. The following is the general arrangement of the nerves in the plexus :—Each nerve, except the first, divides into an ascending and a descending branch, and these unite with similar parts of the contiguous nerves, so as to give rise to a series of arches. From these loops or arches the different branches arise :—

forms a network.

Arrangement of the nerves.

Its offsets are superficial ;

The *branches* are superficial and deep. The superficial set has been described with the triangular space of the neck, as consisting of ascending and descending (p. 57). The ascending branches may be now seen to spring from the union of the second and third nerves ; and the descending, to take origin from the loop between the third and fourth nerves. The deep set of branches remains to be examined : they are muscular and communicating, and may be arranged into an internal and an external series.

and deep, which are :—

Phrenic nerve,

INTERNAL SERIES. The *phrenic* or muscular *nerve* of the diaphragm (fig. 16) is derived from the fourth, or third and fourth nerves of the plexus ; and it may be joined by a fasciculus from the fifth cervical nerve. Descending obliquely on the surface of the anterior scalenus from the outer to the inner edge, it enters the chest in front of the internal mammary artery, but behind the subclavian vein, and traverses that cavity to reach the diaphragm. At the lower part of the neck the phrenic nerve is joined by a filament of the sympathetic, and sometimes by an offset of the nerve to the subclavius muscle.

On the left side the nerve crosses over the first part of the subclavian artery.

Nerves to join descendens noni.

The *branches communicating with the descendens noni* are two in number. One arises from the second, and the other from the third cervical nerve ; they are directed inwards over the internal jugular vein, and communicate in front of the carotid sheath with the descending muscular branch (descendens noni) of the hypoglossal nerve. Sometimes these nerves pass under the jugular vein.

Branches to recti. *Muscular branches* are furnished to the anterior recti muscles; they arise from the loop between the first two nerves, and from the trunks of the other nerves close to the intervertebral foramina.

Branches to other nerves. Some *connecting branches* from the loop between the first two nerves unite with the sympathetic and some cranial nerves near the base of the skull: these will be afterwards described.

Branches to muscles. EXTERNAL OR POSTERIOR SERIES. *Muscular branches* are supplied from the second nerve to the sterno-mastoideus; from the third nerve to the levator anguli scapulæ; and from the third and fourth nerves to the trapezius. Further, some small branches enter the substance of the middle scalenus.

Branches joining spinal accessory. *Connecting branches with the spinal accessory nerve* exist in three places. First, in the sterno-mastoid muscle; next, in the posterior triangular space; and lastly, beneath the trapezius. The union with the branches distributed to the trapezius has the appearance of a plexus.

Common carotid artery. The COMMON CAROTID ARTERY is the leading vessel for the supply of blood to the neck and head (fig. 16, [6]). The origin of the vessel differs on opposite sides of the body, beginning at the lower part of the neck on the right side, and in the thorax on the left side.

Origin. The right vessel commences opposite the sterno-clavicular articulation in the bifurcation of the innominate artery, and ends at the upper border of the thyroid cartilage by dividing into external

Course. and internal carotids. The course of the artery is along the side of the trachea and larynx, gradually diverging from the vessel on the opposite side in consequence of the increasing size of the

Situation. larynx; and its position will be marked by a line from the sterno-clavicular articulation to a point midway between the angle of the jaw and the mastoid process.

Parts covering it, Contained in a sheath of cervical fascia with the internal jugular vein and the pneumo-gastric nerve, the carotid artery has the following connections with the surrounding parts:—As high as the cricoid cartilage the vessel is deeply placed, and is concealed by the common coverings of the skin, platysma, and fasciæ; and by the muscles at the lower part of the neck, viz., sterno-mastoid (sternal origin), sterno-hyoid, omo-hyoid, and sterno-thyroid. But above the cricoid cartilage to its termination the artery is less deep, being covered only by the sterno-mastoid with

beneath it, the common investments of the neck. The vessel rests mostly on the longus colli muscle, but close to its ending on the rectus

and on its sides. capitis anticus major. To the inner side of the carotid lie the trachea and larynx, the œsophagus and pharynx, and the thyroid body, the last overhanging the vessel by the side of the larynx. Along the outer side of the carotid sheath is a chain of lymphatic glands.

Position of veins; *Veins.* The large internal jugular lies on the outer side and close to the carotid at the upper end, but separated from it below by an interval of about half an inch: on the left side the vein is over the artery below, as will be afterwards seen. One or two

upper thyroid veins and their branches cross the upper end of the arterial trunk; and opposite the thyroid body another small vein (middle thyroid) is directed back over the vessel. Near the clavicle the anterior jugular vein passes out under the sterno-mastoideus: it is superficial to the artery, and separated from it by the sterno-hyoid and thyroid muscles.

Arteries. Offsets of the upper thyroid artery descend over the top of the sheath; and the inferior thyroid crosses under it below the level of the cricoid cartilage. of arteries.

Nerves. The descendens noni lies in front of the sheath, crossing from the outer to the inner side, and is joined there by the cervical nerves. The pneumogastric lies within the sheath, behind and between the artery and the vein. The sympathetic cord and branches rest on the spine behind the sheath. All the nerves above mentioned have a longitudinal direction; but the inferior laryngeal or recurrent crosses obliquely inwards beneath the sheath towards the lower end of the artery. of nerves to carotid.

Branches of carotid. As a rule, the common carotid artery does not furnish any collateral branch, though it is very common for the superior thyroid to spring from its upper end. At the terminal bifurcation into the two carotids the artery is slightly bulged. Branches none.

The INTERNAL JUGULAR VEIN extends upwards to the base of the skull, but only the part of it that accompanies the common carotid is now seen. Placed outside its artery, the vein ends below by uniting with the subclavian in the innominate vein. Its proximity to the carotid is not equally close throughout, for at the lower part of the neck the vein inclines backwards, leaving a space between it and the artery, in which the vagus nerve is seen about midway between the two. Sometimes the vein is superficial to the carotid, as on the left side. Internal jugular vein, is close to side of artery, except below.

The lower part of the vein is marked by a dilatation or sinus. Near its ending it becomes contracted, and is provided with a pair of valves (Struthers).

In this part of its course the vein receives the superior and middle thyroid branches. Branches.

Peculiarities of the carotid. The origin of the artery on the right side may be above or below the point stated. Mention has been made of the difference in the place of bifurcation, and of the fact that the common carotid may not be divided into two (p. 61). Instead of one, there may be two trunks issuing from beneath the hyoid muscles. Differences in origin of artery, in number.

Dissection. The dissector may next trace out completely the trunk of the external carotid (fig. 17), and follow its branches until they disappear beneath different parts. Afterwards he may separate from one another the digastric and stylo-hyoid muscles, which cross the carotid; and may define their origin and insertion. Dissection.

The DIGASTRIC MUSCLE (fig. 15, [9]) consists of two fleshy bellies, united by an intervening tendon, whence its name. The posterior, the larger of the two, *arises* from the groove beneath the mastoid process; whilst the anterior belly is fixed on the side of the sym- Digastric muscle has two bellies,

physis of the lower jaw. From these attachments the fibres are directed to the intervening tendon, which is surrounded by fibres of the stylo-hyoideus, and is united by an aponeurotic expansion to its fellow, and to the body and part of the great cornu of the os hyoides.

which are joined by a tendon.

Position to other parts.

The arch formed by the digastric is superficial, except at the outer end, where it is beneath the sterno-mastoid and splenius muscles. The posterior belly covers the carotid vessels and the accompanying veins and nerves; and is placed across the anterior triangular space of the neck in the position of a line from the mastoid process to a little above the hyoid bone. Along its lower border lie the occipital artery and the hypoglossal nerve; the former passing backwards, the latter forwards. The anterior belly rests on the mylo-hyoid muscle.

The muscle bounds a space containing glands.

The muscle forms the lower boundary of a space between it, the jaw, and the base of the skull, which is subdivided into two by the stylo-maxillary ligament. In the posterior portion are contained the parotid gland, (10), and the vessels and nerves in connection with it (p. 29); in the anterior, are the submaxillary gland, (11), with the facial and submental vessels, and deeper still, the muscles between the chin and the hyoid bone.

Use.

Action. The lower jaw being moveable, the muscle depresses that bone and opens the mouth. If the jaw is fixed, the two bellies acting will elevate the hyoid bone.

It is supposed that the posterior belly may assist in moving back the head when the jaw is fixed.

Stylo-hyoideus.

Origin.

Insertion.

The STYLO-HYOID MUSCLE is thin and slender, and has the same position as the posterior belly of the digastric. It *arises* from the outer surface of the styloid process, near the base, and is *inserted* into the body of the os hyoides.

Surrounds digastric tendon.

The muscle has the same connections as the posterior belly of the digastric; and its fleshy fibres are usually perforated by the tendon of that muscle. In some bodies the stylo-hyoideus is absent.

Use.

Action. This muscle elevates the os hyoides preparatory to swallowing; and checks, with the posterior belly of the digastric, the too forward movement of that bone by the other elevators.

Ninth nerve in the anterior triangle.

The HYPOGLOSSAL NERVE (ninth cranial) appears in the anterior triangle at the lower edge of the digastric muscle, where it hooks round the occipital artery; it is then directed forwards to the tongue below that muscle, and disappears in front beneath the mylo-hyoideus. In this course the nerve passes over the two carotids; and near the cornu of the os hyoides it crosses also the

Branches:

lingual artery, so as to become higher than the vessel. From this part arise the descendens noni branch, and a small muscular offset to the thyro-hyoideus.

to [illegible]

is joined

The *descending branch* (ram. descend. noni) leaves the trunk of the hypoglossal on the outer side of the carotid artery, and descends on the front of (sometimes in) the sheath of the vessel to about the middle of the neck, where it is joined by the communi-

cating branches of the cervical nerves. After the union of the spinal nerves, offsets are supplied to the depressor muscles of the os hyoides, viz., omo-hyoid (both bellies), sterno-hyoid, and sterno-thyroid: sometimes another offset is continued to the thorax, where it joins the phrenic and cardiac nerves. with cervical nerves

The connection between the descendens noni and the spinal nerves is formed by two or more cross filaments, so as to construct an arch with the concavity upwards; and an interchange of fibrils between the two nerves is supposed to take place. by fibrils.

The EXTERNAL CAROTID ARTERY (fig. 17, *d*) springs from the bifurcation of the common carotid at the upper border of the thyroid cartilage, and furnishes branches to the neck, the face, and the outer part of the head. External carotid vessel.

From the place of origin it ascends in front of the mastoid process, and ends near the condyle of the jaw in the internal maxillary and temporal branches. The artery lies at first to the inner side of the internal carotid, but it afterwards becomes superficial to that vessel; and its direction is somewhat arched forwards, though the position would be marked sufficiently by a line from the front of the meatus of the ear to the cricoid cartilage. Extent. Course and direction.

At first the external carotid is overlaid by the sterno-mastoideus, and by the common coverings of the anterior triangular space, viz. the skin, and the superficial and deep fasciæ with the platysma. But above the level of a line from the mastoid process to the hyoid bone, the artery is crossed by the digastric and stylo-hyoid muscles; and higher still it is concealed by the parotid gland. At its beginning the artery rests against the pharynx: but above the angle of the jaw it is placed over the styloid process and stylo-pharyngeus muscle, which separate it from the internal carotid. To the inner side of the vessel at first is the pharynx; and still higher, are the ramus of the jaw and the stylo-maxillary ligament. Parts superficial to it, beneath it, and on inner side.

Veins. There is not any companion vein with the external carotid, as with most arteries; but sometimes a vein, formed by the union of the temporal and internal maxillary branches (p. 29), will accompany it. Near the beginning it is crossed by the facial and lingual branches joining the internal jugular vein; and near the ending the external jugular vein lies over it. Veins in contact with the artery;

Nerves are directed from behind forwards over and under the artery. At the lower border of the digastric muscle the hypoglossal lies over the vessel, and near the ending the ramifications of the facial nerve are superficial to it. Three nerves lie beneath it:—beginning below, the small external laryngeal; a little higher, the superior laryngeal; and near the base of the jaw, the glosso-pharyngeal. and nerves

The *branches* of the external carotid are numerous, and are classed into an anterior, posterior, and ascending set. The anterior set comprise branches to the thyroid body, the tongue, and the face, viz., superior thyroid, lingual, and facial arteries. In the posterior set are the occipital and posterior auricular branches. And the ascending set include the ascending pharyn- Its branches are anterior, posterior, and ascending:

geal, temporal, and internal maxillary arteries. Besides these, the carotid gives other branches to the sterno-mastoid muscle and the parotid gland.

Change in origin and in number.

The origin of the branches of the carotid may be altered by their closer aggregation on the trunk. The usual number may be

Fig. 17.*

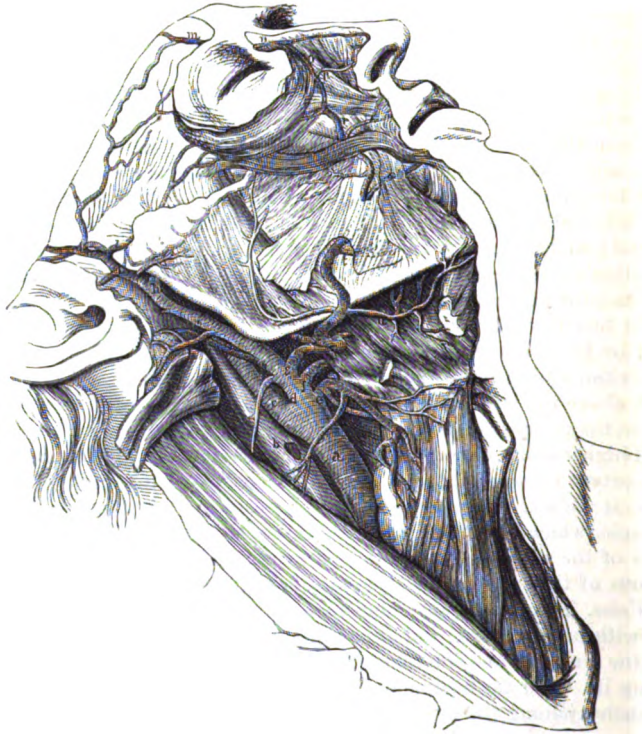

diminished by two or more uniting into one; or the number may be increased by some of the secondary offsets being transferred to the parent trunk.

Branches now seen are—

Directions. All the branches, except the ascending pharyngeal, lingual, and internal maxillary, may be now examined; but those three will be described afterwards with the regions they occupy.

Superior thyroid,

The *superior thyroid artery* (*e*) arises near the cornu of the os

* External carotid and its superficial branches ("Anatomy of the Arteries," Quain). *a.* Common carotid. *b.* Internal jugular vein. *c.* Internal carotid. *d.* External carotid. *e.* Upper thyroid branch. *f.* Lingual. *g.* Facial. *h.* Internal maxillary. *i.* Superficial temporal. *m.* Supra-orbital. *n.* External nasal. *o.* Angular branch of facial. *p.* Lateral nasal. *r.* Superior coronary. *s.* Inferior coronary. *t.* Inferior labial. *u.* Submental artery.

hyoides, and passes beneath the omo-hyoid, sterno-hyoid, and sterno-thyroid muscles to the thyroid body, to which it is distributed on the anterior aspect. This artery is superficial in the anterior triangle, and furnishes offsets to the lowest constrictor and the other muscles beneath which it lies, in addition to the following named branches :— has these offsets ;

a. The *hyoid branch* is very inconsiderable in size, and runs inwards below the hyoid bone : it supplies the muscles attached to that bone, and anastomoses with the vessel of the opposite side. the hyoid branch,

b. A branch for the *sterno-mastoid muscle* lies in front of the sheath of the common carotid artery, and is distributed chiefly to the muscle from which it takes its name. to sterno-mastoid muscle,

c. The *laryngeal branch* pierces the membrane between the hyoid bone and the thyroid cartilage, with the superior laryngeal nerve, and ends in the interior of the larynx. to larynx,

d. A small *crico-thyroid branch* is placed on the membrane between the cricoid and the thyroid cartilage, and communicates with the corresponding artery of the opposite side, forming an arch. to crico-thyroid membrane.

The *superior thyroid vein* commences in the larynx and the thyroid body, and crosses the end of the common carotid artery to open into the internal jugular vein. Accompanying vein.

The *facial artery* (*g*) arises above the lingual, and is directed upwards over the lower jaw to the face. In the neck the artery passes beneath the digastric and stylo-hyoid muscles, and is afterwards lodged on the submaxillary gland, on which it makes a sigmoid turn. Its anatomy in the face has been referred to (p. 27). From the cervical part branches are given to the pharynx, and to the structures below the jaw, viz. :— Facial artery supplies neck branches

a. The *inferior palatine branch* ascends to the pharynx beneath the jaw, passing between the stylo-glossus and stylo-pharyngeus muscles, and is distributed to the soft palate, after furnishing a branch to the tonsil. This branch frequently arises from the ascending pharyngeal artery. to the palate,

b. The *tonsillar branch* is smaller than the preceding, and passes between the internal pterygoid and stylo-glossus muscles. Opposite the tonsil it perforates the constrictor muscle, and ends in offsets to that body. tonsil,

c. *Glandular branches* are supplied to the submaxillary gland from the part of the artery in contact with it. submaxillary gland,

d. The *submental branch* arises near the inferior maxilla, and courses forwards on the mylo-hyoideus to the anterior belly of the digastric muscle, where it ends in offsets : some of these turn over the jaw to the chin and lower lip ; and the rest supply the muscles between the jaw and the hyoid bone,—one or two perforating the mylo-hyoideus and anastomosing with the sublingual artery. and mylo-hyoid muscle.

The *facial vein* (p. 28) joins the internal jugular. In the cervical part of its course it receives branches corresponding with the offsets of the artery. Not unfrequently it opens into the temporo-maxillary trunk. Facial vein.

The *occipital artery* is of considerable size, and is destined for Occipital artery

the back of the head. It springs from the carotid opposite the facial branch, near the lower border of the digastric muscle, and ascends to the inner side of the mastoid process of the temporal bone. Next it turns horizontally backwards on the occipital bone,

ends on occiput; passing above the transverse process of the atlas; and finally becomes cutaneous near the middle line (p. 6). In the neck this artery lies beneath the digastric muscle and the parotid gland; and crosses over the internal carotid artery, the jugular vein, and the spinal accessory and hypoglossal nerves.

offset to dura mater. The only offset from the artery in the front of the neck is a small *posterior meningeal branch:* this ascends along the internal jugular vein, and enters the skull by the foramen jugulare (p. 16). The branches at the back of the neck will be afterwards seen.

Occipital vein. The *occipital vein* begins at the back of the head (p. 6), and has the same course as the artery: it communicates with the lateral sinus through the mastoid foramen, also with the diploic veins, and coalesces with the internal (sometimes the external) jugular vein.

Posterior auricular; The *posterior auricular artery* is smaller than the preceding branch, and takes origin above the digastric muscle. Between the ear and the mastoid process, it divides into two branches for the ear and occiput (p. 6).

a branch to the ear. A small branch, *stylo-mastoid*, enters the foramen of the same name, and supplies the tympanum of the ear.

Vein with artery The *vein* with the artery receives a stylo-mastoid branch, and terminates in the trunk formed by the temporal and internal maxillary veins.

Temporal artery The *temporal artery* (i) is in direction the continuation of the external carotid trunk, and is one of the terminal branches of that artery. Ascending under the parotid gland it divides on the temporal fascia into anterior and posterior branches, about two inches

termination. above the zygoma; these are distributed to the front and side of the head (p. 5). The trunk of the artery gives offsets to the surrounding parts, viz.:—

Branches to parotid, to articulation, and ear. *a. Parotid branches* are furnished to the gland of the same name. *Articular* twigs are supplied to the articulation of the lower jaw; and other *muscular* branches enter the masseter. Some *anterior auricular* offsets are distributed to the pinna and meatus of the external ear.

Branch to face. *b.* The *transverse facial branch* quits the temporal artery opposite the condyle of the jaw, and is directed forwards over the masseter muscle (p. 28); on the side of the face it supplies the muscles and integuments, and anastomoses with the facial artery.

Branch to temporal muscle *c.* The *middle temporal branch* arises just above the zygoma, and pierces the temporal aponeurosis to enter the substance of the temporal muscle: it anastomoses with branches of the internal maxillary artery.

and fascia. *d.* A small branch of the temporal artery is likewise found between the layers of the temporal fascia; this anastomoses with an offset of the lachrymal (p. 45).

The *temporal vein* begins on the side of the head (p. 6) and is contiguous to its companion artery. Near the zygoma it is joined by the middle temporal vein; next it receives branches which are companions of the offsets of the artery; and it ends by uniting with the internal maxillary vein. Corresponding vein.

Directions. The lower part of the neck will not be used again for some days, so that the dissector may stitch together the flaps of skin, when he has applied salt to preserve it.

SECTION VI.

PTERYGO-MAXILLARY REGION.

In this region are included the muscles superficial to and beneath the ramus of the lower jaw, together with the articulation of that bone. In contact with the muscles (pterygoid) beneath the jaw, are the internal maxillary bloodvessels, and the inferior maxillary trunk of the fifth nerve. Contents of the region.

Dissection. The masseter muscle, which is superficial to the bones, has been partly laid bare in the dissection of the facial nerve. To see it more fully the branches of the facial nerve, and the transverse facial artery should be cut through, and turned backwards off the face. A little cleaning will suffice to define the origin and insertion of the muscle. Dissection.

Should there be any tow or cotton wool in the mouth let it be removed.

The MASSETER (fig. 6, [10]) is partly aponeurotic at the upper attachment. It *arises* from all the lower border of the zygomatic arch extending forwards to the upper jaw; and from the inner surface of the arch by fine fleshy fibres. Most of the fibres are inclined down and somewhat back, and are *inserted* into the outer surface of the coronoid process, ramus, and angle of the lower jaw; but a few are fixed into the contiguous part of the body of the bone as far as the second molar tooth. Some of the hinder and deeper fibres are inclined downwards and forwards across the others. Masseter. Origin. Insertion.

The lower part of the masseter is subcutaneous, but the upper is partly concealed by the parotid gland (socia parotidis), and is crossed by Stenson's duct, and by the transverse facial vessels and the facial nerve. The anterior border projects over the buccinator muscle, and a quantity of fat resembling that in the orbit is found beneath it. The muscle covers the ramus of the jaw, and the masseteric branches of nerve and artery entering it at the under surface. Muscle nearly subcutaneous; lies on the jaw.

Action. It raises the lower jaw with the internal pterygoid in the mastication of the food. Use.

Dissection. To lay bare the temporal muscle to its insertion, the following dissection may be made:—The temporal fascia is to be To see surface of temporal muscle.

poral muscle.

detached from the upper border of the zygomatic arch, and to be removed from the surface of the muscle. Next, the arch of the zygoma is to be sawn through in front and behind, so as to include all its length; and is to be thrown down (without being cut off) with the masseter muscle still attached to it, by separating the fibres of that muscle from the ramus of the jaw. In detaching the masseter muscle, its nerve and vessels, which pass through the sigmoid notch, will come into view.

To see the insertion.

The surface of the temporal muscle may be then cleaned. And to expose its insertion and deep origin, let the coronoid process be sawn off by a cut passing from the centre of the sigmoid notch nearly to the last molar tooth, so as to include the whole insertion of the muscle. Before sawing the bone let the student find and separate from the muscle the buccal vessels and nerve issuing from beneath it. Lastly, the coronoid process should be raised and the fat removed, in order that the lower fibres of the temporal muscle, and their contiguity to the external pterygoid below them, may be observed.

Origin of temporal muscle.

The *temporal muscle* (fig. 18, [1]) takes its *origin* from the whole of the temporal fossa (p. 4), reaching up to the semicircular line on the side of the skull, and downwards to the crest on the outer aspect of the great wing of the sphenoid bone. From this extensive attachment, as well as from the fascia over it, the fibres converge to a superficial tendon, which is *inserted* into the inner surface of the coronoid process, as well as into a groove on the same process which reaches from the apex to near the last molar tooth.

Insertion.

Connections.

Behind the posterior border of the tendon are the masseteric vessels and nerve, and in front of it the buccal vessels and nerve: the last nerve perforates occasionally some of the fibres of the muscle.

Use.

Action. All the fibres contracting the muscle will raise the mandible and press it forcibly against the upper jaw; but the hinder fibres may retract the lower jaw after it has been moved forwards by the external pterygoid.

To dissect pterygoid muscles,

Dissection. For the display of the pterygoid muscles (fig. 18), it will be necessary to remove a piece of the ramus of the jaw. But the greater part of the temporal muscle is to be first detached from the subjacent bone with the handle of the scalpel, and the deep temporal vessels and nerves are to be sought in its fibres.

saw through ramus of the jaw,

A piece of the ramus is next to be taken away by sawing across the bone close to the condyle, and again close above the dental foramen; and to make the dental vessels and nerve in contact with its inner surface secure from injury, the handle of the scalpel may be inserted between them and the bone, and carried downwards to their entrance into the foramen. The masseteric artery and nerve are liable to be cut in sawing the bone; should these be divided, turn them upwards for the present, and afterwards tie together the ends.

After the loose piece of bone has been removed, and the subjacent parts freed from much fat, the pterygoid muscles will appear,—the external (2) being directed outwards to the condyle of the jaw, and the internal (3), which is parallel in direction to the masseter, being inclined to the angle of the jaw. In removing the fatty tissue, the student must be careful not to take away the thin internal lateral ligament, which lies on the internal pterygoid muscle beneath the ramus. take it away and the fat.

Position of vessels. Crossing inwards over the external pterygoid muscle, is the internal maxillary artery, which distributes offsets Position of vessels.

Fig. 18.*

upwards and downwards: sometimes the artery will be placed beneath the muscle. The veins with the artery are large and plexiform: they may be taken away.

Position of nerves. Most of the branches of the inferior maxillary nerve appear in this dissection. Thus, issuing from beneath the lower border of the external pterygoid are the large dental and gustatory nerves, the latter being the more internal of the two; and coming out behind the joint of the jaw is the auriculo-temporal nerve. Appearing between the upper border of the muscle and the cranium, are the small masseteric and deep temporal nerves. The buccal branch of the nerve perforates the fibres of the same muscle near the inner attachment. Branches of the internal Nerves.

* Superficial view of the pterygoid region (Quain's "Arteries"). 1. Temporal muscle. 2. External pterygoid. 3. Internal pterygoid. 4. Buccinator. 5. Digastric and stylo-hyoid muscles cut and thrown back. 6. Common carotid dividing into external and internal trunks. 8. Internal maxillary artery (beneath the pterygoid instead of over it) and its branches.—The nerves are omitted in this woodcut.

maxillary artery accompany the nerves. Coursing along the posterior part of the upper jaw, is the small posterior dental nerve with an artery.

Intermaxillary band.

Between the jaws is the whitish narrow band of the pterygo-maxillary ligament, to which the buccinator and superior constrictor muscles are connected.

External pterygoid.

Attachments.

The EXTERNAL PTERYGOID MUSCLE (fig. 18, [2]) extends almost horizontally from the zygomatic fossa to the neck of the lower jaw. Its *origin* is from the outer surface of the great wing of the sphenoid bone below the crest, and from the outer surface of the external pterygoid plate. The fibres are directed outwards and somewhat backwards, those attached to the upper margin of the spheno-maxillary fissure forming at first a separate bundle, and are

Insertion.

inserted into the hollow in front of the neck of the lower jaw bone, and into the interarticular fibro-cartilage of the joint.

Contiguous parts.

Externally the pterygoid is concealed by the temporal muscle and the lower jaw; and the internal maxillary artery lies on it. By the deep surface it is in contact with the inferior maxillary nerve, with a plexus of veins, and with the internal lateral ligament of the joint of the jaw. The parts in contact with the borders of the muscle have been enumerated before.

A second head.

Sometimes the slip of the muscle, which is attached to the margin of the spheno-maxillary fissure and the root of the external pterygoid plate (fig. 18,) is described as a separate head with an insertion into the interarticular cartilage.

Use of both muscles,

Action. If both muscles act the jaw is moved forwards, so that the lower dental arch is placed in front of the upper, and the grinding teeth are rubbed together in an antero-posterior direction. In order that the lower front teeth may be able to pass the others the jaw is depressed.

of one muscle.

One muscle contracting (say the right), the condyle of the same side is drawn inwards and forwards, and the grinding teeth of the lower jaw are moved horizontally to the left across those of the upper. By the alternate action of the two muscles the trituration of the food is effected.

Internal pterygoid is beneath the ramus of the jaw.

The INTERNAL PTERYGOID MUSCLE (fig. 18, [3]) is nearly parallel to the ramus of the jaw, and its fibres are longer than those of the preceding muscle. *Arising* in the pterygoid fossa, and chiefly from the inner surface of the external pterygoid plate, the muscle is further attached below, outside the fossa, to the outer surface of the tuberosity of the palate bone, and to the tuberosity of the

Attachments.

upper jaw bone. The fibres descend to be *inserted* into the angle, and into the inner surface of the ramus of the jaw as high as the inferior dental foramen.

Vessels and nerves around.

On the muscle are placed the dental and gustatory nerves, the dental artery, and the internal lateral ligament of the jaw. The deep surface is in relation below with the superior constrictor, and at its origin with the tensor palati muscle.

Use.

Action. From the direction and attachment of the fibres the muscle will unite with the masseter in elevating the jaw.

Directions. Before proceeding further in the dissection, the student may learn the anatomy of the articulation of the lower jaw.

Joint of lower jaw.

TEMPORO-MAXILLARY ARTICULATION. In this articulation are combined the condyle of the jaw and the anterior part of the glenoid fossa of the temporal bone; but the osseous surfaces are not in contact, for a piece of fibro-cartilage with two synovial sacs is interposed between them. The bones are retained in apposition mostly by the strong muscles of the lower jaw; but the following ligaments serve to unite them.

Capsule of the joint.

Capsule. This is a thin fibrous tube enclosing the bones, and is wider above than below. By the upper end it is fixed around the articular surface of the temporal bone in front of the Glaserian fissure; and it is inserted below around the condyle of the lower jaw. The space in the interior is divided into two,—upper and lower, by a piece of fibro-cartilage, which is united to the capsule by the circumference.

External lateral and

The *external lateral* is a short ligamentous band, being but a piece of the capsule, which is attached above to the tubercle at the root of the zygoma, and below to the outer side of the neck of the inferior maxilla.

Internal lateral ligament.

The *internal lateral ligament* (fig. 19, [1]) is a long, thin, membranous band, which is not in contact with the joint. Superiorly it is connected to a projection inside the glenoid fossa, which consists of the spinous process of the sphenoid and the vaginal process of the temporal bone; and inferiorly it is inserted into the orifice of the dental canal in the lower jaw. The ligament lies between the jaw and the internal pterygoid; and its origin is concealed by the external pterygoid muscle. Between the ligament and the jaw the internal maxillary vessels intervene.

Dissection.

Dissection. After the external lateral ligament and the capsule of the joint have been examined, an interarticular fibro-cartilage, with a hollow above and below it, will be exposed by taking away the capsule on the outer side (fig. 20).

Fibro-cartilage; and attachments.

The *interarticular fibro-cartilage* (fig. 20, [4]) is adapted to the surfaces of the bones. It is elongated transversely, is thinner in the centre than at the margins; and an aperture is sometimes present in the middle. The upper surface fits into the glenoid fossa, being concavo-convex from before backwards, and the lower is moulded on the convexity of the condyle of the jaw. By the circumference it is connected with the capsule and the external lateral ligament; and in front the external pterygoid muscle is attached to it.

Use.

This interarticular pad allows greater freedom of movement in the joint without dislocation; diminishes the injurious effect of pressure; and deadens the sound of the jaw striking the skull.

Two synovial membranes.

Two *synovial membranes* are present in the articulation—one above, and one below the fibro-cartilage. The lower one is the smaller of the two.

Stylo-maxillary ligament.

Another structure—the *stylo-maxillary ligament* (fig. 20, [3]) is described as a uniting band to this articulation. It is a process of

the deep cervical fascia, which extends from the styloid process to the hinder border of the ramus of the jaw: it gives attachment to the stylo-glossus muscle, and separates the parotid and submaxillary glands.

Surface of jaw and temporal bone.

Articular surfaces of the bones. The lower jaw possesses a thin narrow condyle, which is elongated transversely, and directed backwards and inwards.

On the temporal bone is a narrow deep articular hollow (glenoid fossa), which is lengthened from without in, and is placed in front of

Fig. 19.*

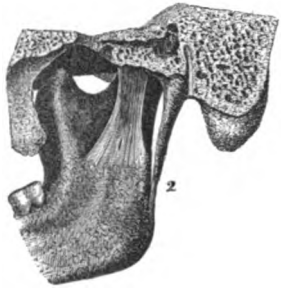

Fig. 20.†

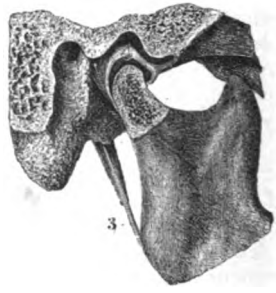

the Glaserian fissure. In front of this is a prominence of bone, (transverse root of the zygomatic process) which is convex from before back.

Kinds of movement.

Movements of the joint. This condyloid articulation is provided with an up and down, a to and fro, and a lateral movement.

In opening the mouth, how jaw moves.

In *depressing the jaw*, as in opening the mouth, the articular condyle moves forwards till it is placed under the convexity at the fore part of the articular hollow; but the interposed concave fibro-cartilage gives security to the joint. Even with this provision, a slight degree more of sudden motion throws the condyle off the prominence of the temporal bone into the zygomatic fossa, and gives rise to dislocation.

Dislocation.

State of ligaments.

In this movement the fore and lateral parts of the capsule are made tight; and the fibro-cartilage is drawn forwards with the condyle by the external pterygoid muscle.

Shutting mouth; condyle moves.

When the *jaw* is *elevated* and the mouth closed, the condyle and the fibro-cartilage glide back into the glenoid fossa. In this position the jaw is placed in the state of greatest security against dislocation.

State of ligaments.

The ligaments and the surrounding muscles, which were stretched in the previous movement, are then set at rest.

* Ligament of the jaw—an inner view (Bourgery and Jacob). 1. Internal lateral ligament. 2. Stylo-maxillary.

† A view of the interior of the compound temporo-maxillary joint (Bourgery and Jacob). 3. Stylo-maxillary ligament. 4. Interarticular fibro-cartilage—the dark intervals above and below show the hollows containing the synovial membranes.

During the *horizontal motion forwards* and *backwards* of the jaw the condyle is moved successively to the front and back of the temporal articular surface; and the lower jaw is slightly depressed, in order that the fore teeth in the upper dental arch should not impede those of the lower. Forward and backward movement, condyle moves.

By turns the front and back of the capsule will be stretched; and the fibro-cartilage always follows the condyle of the jaw, even in dislocation. State of ligaments.

Too great motion forwards will be prevented by the coronoid process of the jaw striking against the zygomatic arch; and that backwards, by the meeting of the condyle and the auditory process of the os temporis.

Lateral horizontal movement puts the jaw first to one side and then to the other. When the jaw is forced to the left side, the right condyle sinks into its articular hollow, whilst the left is projected; and the grinding teeth of the lower dental arch are moved to the left across those of the upper. By the alternate action to opposite sides the food is triturated. Lateral movement, condyle moves.

The inner part of the capsule on the right, and the outer part on the left side, will be put on the stretch when the jaw is carried to the left of the middle line; and the opposite. State of ligaments.

With old edentulous jaws the capsule is much enlarged, and permits the condyle to wander backwards behind the Glaserian fissure. Without this provision the altered lower jaw would not meet the upper to crush the food. Joint in old people.

Dissection. The condyle of the jaw is next to be disarticulated, the external pterygoid muscle being still uncut; and it with the attached muscle is to be drawn forwards so as to allow the fifth nerve to be seen. Whilst cutting through the joint capsule, the dissector must be careful of the auriculo-temporal nerve close beneath (fig. 21). Dissection of fifth nerve,

On drawing forwards the pterygoid muscle, and removing some fat, the dissector will find the trunk of the inferior maxillary nerve. All the small muscular branches of the nerve, before noted, should be traced to the trunk in the foramen ovale of the sphenoid bone. The auriculo-temporal branch should be followed backwards with care behind the articulation; and the dental and gustatory nerves beneath the muscle should be cleaned. The small chorda tympani may be found joining the posterior part of the gustatory nerve near the skull. chorda tympani,

The large meningeal artery and its branches are to be sought beneath the external pterygoid. Sometimes the trunk of the internal maxillary artery lies beneath that muscle, and in such case, it and its branches are to be traced out. and arteries.

The INTERNAL MAXILLARY ARTERY (fig. 18, [8]) is one of the terminal branches of the external carotid, and takes a winding course beneath the lower jaw and the temporal muscle to the spheno-maxillary fossa, where it ends in branches for the face, the interior of the nose, and the palate and pharynx. Internal maxillary artery.

At first the artery is directed inwards beneath the jaw, between Course and connections.

that bone and the internal lateral ligament of the joint, and crosses the dental nerve. Next, the vessel winds over the external pterygoid muscle, being placed between it and the temporal muscle. And lastly, the artery enters the spheno-maxillary fossa between the pieces of origin of the external pterygoid. The course of the artery is sometimes beneath, instead of over the external pterygoid: in such a state the artery gains the spheno-maxillary fossa by coming upwards through the origin of the muscle, as in the woodcut.

Varies in its position.

Branches are three sets.

The *branches* of this artery are very numerous, and are classed into three sets: thus one set arises beneath the jaw; another between the muscles; and another in the spheno-maxillary fossa.

Those beneath jaw,

Two branches, viz., the inferior dental and great meningeal, leave the internal maxillary artery whilst it is in contact with the ramus of the jaw.

Inferior dental;

The *inferior dental branch* descends between the internal lateral ligament and the jaw, and enters the foramen on the inner surface of the ramus, along with the dental nerve; it supplies the teeth, and ends in the lower part of the face.

has a branch to mylo-hyoid muscle.

As this artery is about to enter the foramen it furnishes a small twig, *mylo-hyoid branch*, to the muscle of that name; this is conducted by a groove on the inner surface of the bone, in company with a branch from the dental nerve, to the superficial surface of the mylo-hyoid muscle, where it anastomoses with the submental artery.

Great meningeal artery,

The *great meningeal artery* is the largest branch, and arises opposite the preceding. It ascends beneath the external pterygoid muscle, and (oftentimes) between the roots of the auriculo-temporal nerve; crossing the internal lateral ligament, it enters the skull through the foramen spinosum of the sphenoid bone. When in the skull the artery ascends to the vertex of the head, and supplies the bone and the dura mater (p. 15). Before the artery enters the skull, it furnishes the following small branches:—

ends in skull,

but gives

branch to tympanum,

a. The *tympanic branch* (inferior) passes into the tympanum through the Glaserian fissure, and is distributed to the membrana tympani and that cavity.

to meatus,

b. A *deep auricular branch* arises with the former or separately, enters the meatus through the cartilage, or between this and the bone, and ramifies in the meatus and on the membrana tympani.

to dura mater.

c. The *small meningeal branch* begins near the skull, and courses through the foramen ovale with the inferior maxillary nerve; it ramifies in the dura mater in the middle fossa of the skull.

Branch with gustatory.

Another small branch springs from the dental artery or the internal maxillary trunk, and accompanying the gustatory nerve, ends in the cheek and the mucous membrane of the mouth.

Branches of second part are

The branches from the second part of the artery, viz., whilst it is between the temporalis and pterygoideus externus are distributed to the temporal, masseteric, buccal, and pterygoid muscles.

to the temporal muscle;

The *deep temporal arteries* are two in number (anterior and posterior); and each occupies the part of the temporal fossa indicated by its name. They ascend beneath the temporal muscle, and anas-

tomose with the superficial temporal artery: the anterior communicates, through the malar bone, with branches of the lachrymal artery (p. 45).

When the parent trunk has the unusual position beneath the pterygoideus, the anterior branch lies under that muscle, instead of over it.

The *masseteric artery* is directed outwards with the nerve of the same name behind the tendon of the temporal muscle; and passing through the sigmoid notch, enters the under surface of the masseter muscle. Its branches anastomose with the other offsets to the muscle from the external carotid trunk. to the masseter;

The *buccal branch* quits the artery near the upper jaw, and in the unusual position of the artery it may perforate the fibres of the pterygoideus; it descends beneath the coronoid process with its companion nerve, and is distributed to the buccinator muscle and the cheek, joining branches of the facial artery. to the buccinator;

The *pterygoid branches* are uncertain in their position; whether derived from the trunk or some of the branches of the internal maxillary, they enter both pterygoid muscles. to pterygoid muscles.

Of the branches that arise from the artery when it enters the spheno-maxillary fossa, only one, the superior dental, will be now described. The remainder will be examined with the superior maxillary nerve, and Meckel's ganglion; they are infraorbital (p. 102), superior palatine, naso-palatine, vidian, and pterygo-palatine (SECTION 14). Branches of third part, only one now seen.

The *superior* or *posterior* dental branch takes origin near the top of the upper maxilla, and descends with a tortuous course on the outer surface of that bone, along with a small branch of the superior maxillary nerve. It sends twigs into the foramina in the bone, and supplies the upper molar and bicuspid teeth; but some external offsets are furnished to the gums. A few branches reach the lining membrane of the antrum. Superior dental.

The INTERNAL MAXILLARY VEINS receive the offsets accompanying the branches of the artery in the first two parts of its course: these veins form a plexus—*pterygoid*, between the two pterygoid muscles, and between the temporal and external pterygoid muscles. This anastomosis communicates with the alveolar plexus; with the facial vein by a large branch (anterior internal maxillary); and with the cavernous sinus in the interior of the skull, by veinules that pass through the base of the cranium. Internal maxillary vein begins in plexus,

Escaping from the plexus, the vein accompanies the artery to the parotid gland, and there joins the superficial temporal vein,—the union of the two giving rise to the external jugular. Sometimes this vessel enters the internal jugular vein (p. 29). and ends in external jugular.

The INFERIOR MAXILLARY NERVE (fig. 21) is the largest of the three trunks arising from the Gasserian ganglion (p. 18). It leaves the skull by the foramen ovale in the sphenoid bone, and divides beneath the external pterygoid muscle into two chief pieces, viz. an anterior, small, moto-sensory piece; and a large, posterior, chiefly sensory portion. Inferior maxillary nerve.

Directions. Should the internal maxillary artery obstruct the view of the nerve, it may be cut through.

Muscular piece

The SMALLER PART, formed mainly by its contribution from the trunk of the nerve, receives nearly all the fibrils of the motor root, and ends in branches for the muscles of the jaw, viz. temporal, masseter, and one pterygoid; and for the muscle of the cheek, the buccinator.

supplies two temporal;

The *deep temporal branches* (3) are furnished to the under surface of the temporal muscle. Like the arteries, they are two in number,

Fig. 21.*

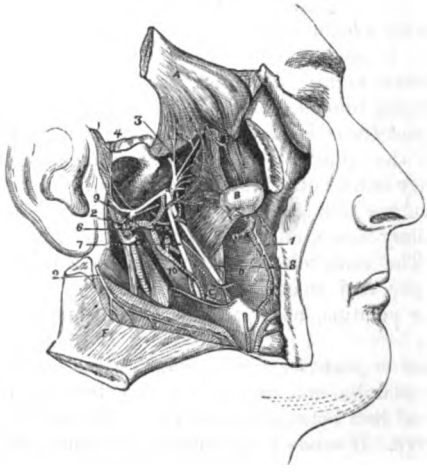

anterior and posterior, and course upwards beneath the external pterygoid muscle.

posterior and

The *posterior branch* is the smallest, and is often derived from the masseteric nerve; it is placed near the back of the temporal fossa.

anterior.

The *anterior branch* supplies the greater part of the muscle, and communicates sometimes with the buccal nerve.

Masseteric.

The *masseteric branch* (2) takes a backward course above the external pterygoid muscle, and through the sigmoid notch, to the under surface of the masseter muscle: in the masseter the nerve

Articular.

can be followed to near the anterior border. As this branch passes by the articulation of the jaw it gives one or more twigs to that joint.

* Deep view of the pterygoid region (Illustrations of Dissections). *Muscles:* A. Temporal reflected. B. Condyle of the jaw disarticulated, with the external pterygoid attached to it. C. Internal pterygoid. D. Buccinator. F. Masseter thrown down. *Nerves:* 1. Buccal. 2. Masseteric, cut. 3. Deep temporal. 4. Auriculo-temporal. 6. Chorda tympani. 7. Inferior dental. 8. Gustatory. 10. Internal lateral ligament of the lower jaw. The arteries are not figured, with the exception of the internal maxillary trunk which is marked with 9: the offsets of the artery accompany the nerves, being named like them.

The *pterygoid branches* come from both parts of the inferior maxillary nerve. Branches to pterygoid muscles:—

The branch or branches to the *external pterygoid* springs from the smaller piece of the trunk, or from the buccal nerve, and enters the under surface of the muscle. external

The nerve to the *internal pterygoid* arises from the large part of the maxillary trunk close to the skull, and may be followed beneath the upper border to the deep surface of its muscle; it will be learnt in the dissection of the otic ganglion (SECTION 14). internal.

The *buccal branch* (1), longer and larger than the others, perforates the external pterygoid, and is directed inwards, beneath the coronoid process to the surface of the buccinator, where it ends in terminal branches. As it perforates the pterygoid muscle filaments are given to the fleshy substance; and after it has passed through the fibres it furnishes a branch to the temporal muscle. The nerve is directed towards the angle of the mouth, supplying the integument, the buccinator muscle, and the lining mucous membrane. It is united freely with the facial nerve, the two forming a plexus. Buccinator nerve supplies muscles and mucous membrane.

The LARGER PART of the inferior maxillary nerve divides into three trunks—auriculo-temporal, dental, and gustatory. A few of the fibrils of the small (motor) root are applied to it, and are conveyed to certain muscles, viz. tensor tympani, circumflexus palati, pterygoideus internus, mylo-hyoideus, and digastricus. Sensory part of inferior maxillary.

The AURICULO-TEMPORAL NERVE (4) separates from the others near the base of the skull, and has commonly two roots. Its course to the surface of the head is directed first backwards beneath the external pterygoid muscle, as far as the articulation of the jaw; and then upwards with the temporal artery in front of the ear. The nerve furnishes branches to the surrounding parts, viz. the joint, the ear, and the parotid gland; and it communicates with the facial nerve. Its ramifications on the head are described at page 8. In the part now dissected its branches are the following:— Auriculo temporal lies beneath jaw, and supplies branches

a. Branches of the meatus auditorius. Two offsets are given to the meatus from the point of union of the branches of the facial with the auriculo-temporal nerve, and enter that tube between the cartilage and bone. to the meatus

b. Auricular branch. The branch to the joint of the jaw arises near the same spot as the preceding, or from the branches to the meatus. and joint of jaw;

c. The *inferior auricular branch* supplies the external ear below the meatus auditorius: it sends offsets along the internal maxillary artery, which communicate with the sympathetic nerve. the ear, and

d. Parotid branches. These small filaments ramify in the gland. parotid;

e. Communicating branches. Two or more branches around the external carotid artery communicate with the facial and sympathetic nerves. to join facial and sympathetic.

The INFERIOR DENTAL (7) is the largest of the three trunks of the inferior maxillary nerve. In its course to the canal in the lower jaw, the nerve is external to the gustatory, and lies at first beneath the external pterygoid muscle; it is afterwards placed on the in- Inferior dental is between pterygoid muscles,

ternal pterygoid, and on the internal lateral ligament near the dental foramen. After the nerve enters the bone, it is continued forwards beneath the teeth to the foramen in the side of the jaw, and ends at that spot by dividing into an incisor and a labial branch. Only one muscular offset (mylo-hyoid) leaves the dental nerve before it enters the bone. Its branches are :—

then in the jaw,

and supplies

branch to mylo-hyoideus.

a. The *mylo-hyoid branch* arises near the dental foramen, and is continued along a groove on the inner aspect of the ramus of the jaw to the cutaneous surface of the mylo-hyoideus, and to the anterior belly of the digastric muscle.

Dental branches to grinding

b. The *dental branches* arise in the bone, and supply the molar and bicuspid teeth. If the bone is soft, the canal containing the nerve may be laid open so as to expose these branches.

and cutting teeth.

c. The *incisor branch* continues the trunk of the nerve onwards to the middle line, and furnishes offsets to the canine and incisor teeth, beneath which it lies.

Branch to lower lip.

d. The *labial branch* (mental) (fig. 19, [13]) issues on the face beneath the depressor of the angle of the mouth. It gives offsets to the muscles below the aperture of the mouth, and communicates with the facial nerve; but the greater part of the branch is directed upwards beneath the depressor labii inferioris, and is distributed on the inner and outer surfaces of the lower lip.

Dental artery

The *inferior dental artery*, after entering the lower jaw, has a similar course and distribution to the nerve. Thus it supplies offsets to the bone, dental branches to the molar and bicuspid teeth,

has an

and ends anteriorly in an incisor and a labial branch.

incisor and

The *incisor branch* is continued to the symphysis of the jaw, where it ends in the bone; it lies beneath the canine and incisor teeth, to which it furnishes twigs.

labial branch.

The *labial branch*, issuing by the labial foramen, ramifies in the structures covering the lower jaw, and communicates with the branches of the facial artery.

Gustatory nerve

The GUSTATORY OR LINGUAL NERVE ([8]) is concealed at first, like the others, by the external pterygoid muscle. It is then inclined

courses to

inwards with a small artery over the internal pterygoid muscle, and

the tongue;

under cover of the side of the jaw to the tongue. The remainder of the nerve will be seen in the dissection of the submaxillary region (p. 97).

no branch here.

In its course under the jaw the nerve does not distribute any branch to the muscles around, but the following communicating nerve is received by it.

Chorda tympani

The *chorda tympani* is a branch of the facial nerve, and is distributed to the tongue. Escaping from the tympanum by the Glaserian fissure, this small branch ([6]) is applied to the gustatory

joins gustatory,

nerve at an acute angle. At the point of junction some fibrils communicate with the gustatory, but the greater part of the chorda

ends in tongue.

tympani is conducted along that nerve to the tongue.

The origin of this nerve, and its course across the tympanum to its position beneath the external pterygoid, are described in SECTION 14.

SECTION VII.

SUBMAXILLARY REGION.

The submaxillary region is situate between the lower jaw and the hyoid bone. In it are contained the muscles of the os hyoides and tongue, the vessels and nerves of the tongue, and the sublingual and submaxillary glands. Parts in it.

Position. In this dissection the position of the neck is the same as for the examination of the anterior triangle. Position of the neck.

Dissection. If any fatty tissue has been left on the submaxillary gland, or on the mylo-hyoid muscle, when the anterior triangular space was dissected, let it be taken away. Dissection.

The *submaxillary gland* (fig. 16, [11]) lies below the jaw in the anterior part of the space limited by that bone and the digastric muscle. Its shape is irregular, and the facial artery winds over the surface. It rests on the mylo-hyoideus, and sends a deep process round the posterior or free border of that muscle. In front of it is the anterior belly of the digastric; and behind is the stylo-maxillary ligament separating it from the parotid. Occupying a position somewhat below the side of the jaw, the gland is very near the surface, being covered only by the integuments and platysma, and the deep fascia. Situation and connections of submaxillary gland.

In structure the submaxillary resembles the parotid gland (p. 30); and its duct—duct of Wharton—issuing from the deep process, extends beneath the mylo-hyoid muscle to the mouth. Structure.

Dissection. To see the mylo-hyoid muscle, detach the anterior belly of the digastric from the jaw, and dislodge without injury the submaxillary gland from beneath the bone. Dissection.

The MYLO-HYOID MUSCLE (fig. 33, [3]) is triangular in shape, with the base at the jaw and the apex at the hyoid bone, and unites along the middle line with its fellow of the opposite side. It *arises* from the mylo-hyoid ridge on the inner surface of the lower jaw as far back as the last molar tooth; and is *inserted* into the middle of the body of the os hyoides, as well as into a central tendinous band between that bone and the jaw. Mylo-hyoideus arises from jaw; inserted into hyoid bone.

On the cutaneous surface lie the digastric muscle, and the submaxillary gland, the facial artery with the submental offset, and its own branch of nerve and artery. Its fibres are frequently deficient near the jaw, and allow the next muscle to be seen. Only the posterior border is unattached, and round it a piece of the submaxillary gland winds. The parts in contact with the deep surface of the muscle will be perceived after the undermentioned dissection has been made. Parts around it.

Action. The lower jaw being fixed the muscle approaches the os hyoides to the jaw, enlarging the pharynx preparatory to swallowing. Use: on os hyoides,

With the hyoid bone immoveable, the mylo-hyoideus can help in depressing the jaw, and opening the mouth. on jaw.

Dissection, to detach mylo-hyoid.

Dissection. To bring into view the muscles beneath the mylo-hyoid, and to trace the vessels and nerves to the substance of the tongue (as in fig. 23), the student should first divide the facial vessels on the jaw, and remove them with the superficial part of the submaxillary gland; but he should be careful to leave the deep part of the gland which turns beneath the mylo-hyoideus, because the small submaxillary ganglion is in contact with it. Next he should cut through the small branches of vessels and nerve on the surface of the mylo-hyoideus; and detaching that muscle from the jaw and its fellow, should throw it down to the os hyoides, but without injuring the genio-hyoid muscle beneath it.

To see deep muscles saw the jaw,

Afterwards the bone is to be sawn through on the right of, but close to the muscles attached to the symphysis, the soft parts covering the jaw having been previously cut. The loose side of the jaw (for the ramus of the bone has been sawn before) is to be raised to see the parts beneath, and it may be fastened up out of the way with a stitch; but it should not be detached from the mucous membrane of the mouth.

fasten tongue,

The apex of the tongue is to be now pulled well out of the mouth over the upper teeth, and fastened with a stitch to the septum of the nose, whilst the left half of the jaw is to be drawn down forcibly with hooks. The scalpel should be then passed from below upwards between the sawn surfaces of the bone, for the purpose of dividing a strong band of the mucous membrane of the mouth; and it should be carried onwards along the middle line of the tongue to the tip.

and cut mucous membrane.

Define nerves,

By means of a stitch the os hyoides may be fastened down, to make tight the muscular fibres. All the fat and areolar tissue are to be removed, and in doing this the student is to take care of the Whartonian duct; of the hypo-glossal nerve and its branches, which lie on the hyo-glossus muscle, and especially of its small offset ascending to the stylo-glossus muscle; also of the gustatory nerve nearer the jaw. Between the gustatory nerve and the deep part of the submaxillary gland the dissector should seek the small submaxillary ganglion (smaller than a pin's head), with its offsets; and should endeavour to separate from the trunk of the gustatory the small chorda tympani nerve (p. 92), and to define the offset from it to the submaxillary ganglion.

and vessels

At the hinder border of the hyo-glossus clean the lingual vessels, the stylo-hyoid ligament, and the glosso-pharyngeal nerve, all passing beneath that muscle; and at the anterior border find the issuing ranine vessels which, with the gustatory and hypo-glossal nerves, are to be traced on the under surface of the tongue to the tip.

Parts beneath mylo-hyoideus

Parts beneath mylo-hyoideus (fig. 23). The relative position of the objects brought into view by the steps of the previous dissection is now apparent:—Extending from the cornu of the hyoid bone to the side of the tongue is the hyo-glossus muscle, whose fibres are crossed superiorly by those of the stylo-glossus.

On the hyo-glossus are placed, from below upwards, the hypo-glossal nerve, the Whartonian duct, and the gustatory nerve, the latter crossing the duct; and near the inner border of the muscle the two nerves are united by branches. Beneath the same muscle lie, from below upwards, the lingual artery with its vein, the stylo-hyoid ligament, and the glosso-pharyngeal nerve. Above the hyo-glossus is the mucous membrane of the mouth, with the sublingual gland attached to it in front, and some fibres of the superior constrictor muscle covering it behind near the jaw. on side of neck,

Between the chin and the os hyoides, along the middle line, is situate the genio-hyoid muscle; and larger and deeper than it is a fan-shaped muscle, the genio-hyo-glossus. Along the outer side of the last muscle lie the ranine vessels; and a sublingual branch for the gland of the same name springs from the lingual artery at the inner border of the hyo-glossus. On the under surface of the tongue, near the margin, lies the gustatory nerve; and in the fibres of the genio-hyo-glossus runs the hypo-glossal nerve. and along middle line.

The HYO-GLOSSUS MUSCLE (fig. 22, [1]) is thin and somewhat square in shape. The muscle *arises* from the lateral part of the body of the os hyoides (basio-glossus), and from all the great cornu of the same bone (cerato-glossus). The two pieces form a thin sheet, and enter the hinder part and side of the tongue; they will be seen afterwards to mingle with fibres of the palato- and stylo-glossus.* Hyo-glossus named from attachment;

The parts in contact with the surfaces of the hyo-glossus have been already enumerated; and beneath the muscle also are portions of the genio-hyo-glossus and middle constrictor. Along the anterior border is the genio-hyo-glossus muscle. in contact with many parts.

Action. When the tongue is at rest the muscle can bring that organ to the floor of the mouth, drawing down the sides and giving a rounded form to the dorsum; but if the tongue is protruded from the mouth, the fibres will retract it into that cavity. Use: tongue free;

If the tongue is fixed against the roof of the mouth by other muscles, even though the lower jaw is depressed, this muscle with the genio-hyo-glossus will elevate the os hyoides, and allow swallowing to take place. tongue fixed.

The STYLO-GLOSSUS (fig. 22, [2]) is a slender muscle, whose attachments are expressed by its name. *Arising* from the styloid process near the apex, and from the stylo-maxillary ligament, the muscle is continued forwards to the side of the tongue. Here it gives fibres to the dorsum, and turning to the under surface, extends to the tip of the tongue. Beneath the jaw this muscle is crossed by the gustatory nerve. Stylo-glossus comes to side of tongue.

Action. Both muscles will raise the back of the tongue against Use of both

* A third part (chondro-glossus) is distinct from the others, and is not dissected; it ends on the upper surface of the tongue near the root. For further details respecting the anatomy of this and the other lingual muscles, reference is to be made to the dissection of the tongue, SECTION 15.

the roof of the mouth, but if the tongue is protruded they will restore it to the cavity.

of one. One muscle can direct the point of the tongue towards its own side of the mouth.

Genio-hyoideus. The GENIO-HYOID MUSCLE (fig. 22, [4]) *arises* from the lower of the two lateral tubercles on the inner aspect of the symphysis of the jaw, and is *inserted* into the middle of the hyoid bone.

Fig. 22.*

Connections. Covered by the mylo-hyoideus, this muscle rests on the genio-hyo-glossus ([3]). The inner border touches the muscle of the opposite side, and the two are often united.

Use. *Action.* As long as the mouth is shut it raises the hyoid bone; but acting from the os hyoides, and the closers of the mouth being relaxed, it can depress the jaw and open the mouth.

Genio-hyo-glossus. The GENIO-HYO-GLOSSUS (fig. 22, [3]) is the largest muscle of this region; it has a triangular form, with the apex at the jaw, and the base at the middle line of the tongue. It takes *origin* from the upper tubercle behind the symphysis of the jaw. From this spot the fibres radiate, the posterior passing downwards to their *insertion* into the body of the hyoid bone, the anterior forwards to the tip of the tongue, and the intermediate to the tongue from root to point.

Origin.

Insertion.

Contiguous parts. Lying along the middle of the tongue, it is in contact with its fellow. The lower border of the muscle corresponds with the genio-hyoideus, and the upper with the frænum linguæ. On its outer side are the ranine vessels, and the hyo-glossus muscle; and the hypoglossal nerve perforates the posterior fibres.

Use: the tongue free; *Action.* By the simultaneous action of all the fibres the tongue is depressed in the floor of the mouth, and hollowed along the middle. But different parts of the muscle are thought to have different uses when they act from the jaw:—Thus the fibres attached to the os hyoides advance and fix that bone before swallowing; the hinder tongue fibres raise the root of the tongue and protrude the tip; and the anterior turn down the tip of the tongue over the teeth.

tongue fixed. When the mouth is open swallowing can be performed if the tongue is fixed against the teeth and roof of the mouth, because this muscle and the hyo-glossus can then raise the hyoid bone.

* Muscles of the tongue. 1. Hyo-glossus. 2. Stylo-glossus. 3. Genio-hyo-glossus. 4. Genio-hyoideus. 5. Stylo-pharyngeus.

The *lingual artery* (fig. 17, *f*), arises from the external carotid between the superior thyroid and facial branches. At first it is directed inwards above the os hyoides, and then upwards beneath the hyo-glossus to the under part of the tongue (fig. 23); it ends at the anterior border of that muscle in the sublingual and ranine branches. Near the hyo-glossus the artery is crossed by the ninth nerve, and by the digastric and stylo-hyoid muscles. Beneath the hyo-glossus, the vessel rests on the middle constrictor and genio-hyo-glossus muscles, and is below the level of the glosso-pharyngeal nerve. Its *branches* are these:— Lingual artery ascends to the tongue beneath hyo-glossus.

a. A small *hyoid branch* is distributed on the upper border of the os hyoides, supplying the muscles; it anastomoses with its fellow of the opposite side, and with the hyoid branch of the superior thyroid artery of the same side. Its branches are— to hyoid bone;

b. A *branch to the dorsum of the tongue* arises beneath the hyo-glossus muscle, and ascends to supply the substance of the tongue and the tonsil. The fibres of the hyo-glossus must be divided to see it. to back of the tongue;

c. The *sublingual branch* springs from the final division of the artery at the edge of the hyo-glossus, and is directed outwards to the gland of the same name. Some offsets supply the gums and the contiguous muscles, and one continues behind the incisor teeth to join a similar artery from the other side. to the sublingual gland;

d. The *ranine branch* (9) is the terminal part of the lingual artery, and extends forwards along the outer side of the genio-hyo-glossus to the tip of the tongue where it ends. Muscular offsets are furnished to the substance of the tongue of the same side. This artery lies along the frænum linguæ, but is embedded in the muscular fibres. to the substance of tongue.

The *lingual vein* commences on both the upper and under surfaces of the tongue. It lies with its companion artery, and ends in the internal jugular vein. Lingual vein.

The GUSTATORY or LINGUAL NERVE (fig. 23, 1) has been followed in the pterygo-maxillary region to its passage between the ramus of the lower jaw and the internal pterygoid muscle (p. 92). In this region the nerve is inclined forwards to the side of the tongue, across the mucous membrane of the mouth and the origin of the superior constrictor muscle, and above the deep part of the sub-maxillary gland. Lastly, it is directed across the Whartonian duct, and along the side of the tongue to the apex. *Branches* are furnished to the surrounding parts, thus:— Lingual nerve along side of tongue. gives branches

Two or more offsets connect it with the submaxillary ganglion, near the gland of that name. to the ganglion,

Farther forwards branches descend on the hyo-glossus to unite in a kind of plexus with twigs of the hypoglossal nerve. to ninth nerve,

Other filaments are supplied to the mucous membrane of the mouth, the gums, and the sublingual gland. to mucous membrane,

Lastly, the *branches for the tongue* ascend through the muscular substance, and are distributed to the conical and fungiform papillæ. to the papillæ.

The *submaxillary ganglion* (fig. 23, 2) resembles the other ganglia

Submaxillary ganglion; nature;

connected with the three trunks of the fifth nerve, and communicates with sensory, motory, and sympathetic nerves. It is smaller in size than the lenticular ganglion, is sometimes rather red, and is placed above the deep process of the submaxillary gland. Offsets proceed upwards to connect it with other nerves; and from the lower part arise the branches to the adjacent structures.

joins gustatory, facial.

Connection with nerves—roots. Two or three branches, in the form of loops, pass from the ganglion to the gustatory nerve. At

Fig. 23.*

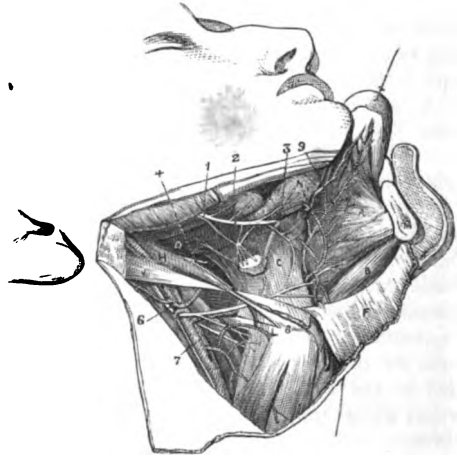

and sympathetic nerves.

the posterior part the ganglion is further joined by an offset from the chorda tympani (of the facial nerve) which lies in contact with the gustatory. And its sympathetic branch comes from the nerves around the facial artery.

Branches.

Branches. From the lower part of the ganglion five or six branches descend to the substance of the submaxillary gland; and from the fore part other filaments are furnished to the mucous membrane of the mouth and the Whartonian duct.

Chorda tympani; course.

Chorda tympani. Joining the gustatory above by fibrils (p. 92), it is applied to the back of that nerve till near the tongue, and can be easily separated from it; but beyond that point it enters amongst the fibres of the gustatory nerve and is conveyed to the tongue. Near the submaxillary gland an offset is sent to the submaxillary ganglion.

* Deep view of the submaxillary region (Illustrations of Dissections) *Muscles:* A. Genio-hyo-glossus. B. Genio-hyoideus. C. Hyo-glossus. D. Stylo-glossus. E. Mylo-hyoideus reflected. H. Stylo-hyoideus. J. Posterior belly of digastricus. *Nerves:* 1. Gustatory. 2. Submaxillary ganglion. 3. Wharton's duct. 4. Glosso-pharyngeal nerve. 6. Hypo-glossal. 7. Upper laryngeal. The lingual artery ramifies in this region, lying by the side of the hypoglossal nerve: the ranine offset is marked with 9.

The HYPO-GLOSSAL or NINTH NERVE (fig. 23, [6]) in the submaxillary region lies on the hyo-glossus muscle, being concealed by the mylo-hyoideus: but at the inner border of the hyo-glossus it enters the fibres of the genio-hyo-glossus, and is continued along the middle line of the tongue to the tip. Ninth nerve, between the chin and hyoid bone.

Branches. On the hyo-glossus the ninth nerve furnishes branches to the muscles of the submaxillary region, except the mylo-hyoid and the digastric, viz., to the hyo-glossus, stylo-glossus, genio-hyoideus, and genio-hyo-glossus. Further, some offsets communicate with the gustatory nerve on the hyo-glossus. Its branches supply muscles

Along the middle of the tongue the nerve sends upwards long filaments which supply the lingual structure, and communicate with the gustatory nerve. and the tongue.

The *glosso-pharyngeal* cranial nerve (fig. 23, [4]), crossing between the two carotid arteries, courses over the stylo-pharyngeus and the middle constrictor of the pharynx, and ends under the hyo-glossus in branches for the tongue. See DISSECTION OF THE TONGUE. Glosso-pharyngeal nerve.

The *duct of the submaxillary gland* (fig. 23, [3]), Wharton's duct, issues from the deep part of the glandular mass turning round the border of the mylo-hyoid muscle. It is about two inches in length, and is directed upwards on the hyo-glossus muscle, and beneath the gustatory nerve, to open on the side of the frænum linguæ in the centre of an eminence: its opening in the mouth will be seen if a bristle be passed along it. The duct has a thin wall, and consists externally of a fibrous layer with much elastic tissue and a few pale muscular fibres; and internally of a mucous lining with flattened epithelium. Wharton's duct opens by frænum linguæ.

The deep part of the submaxillary gland extends along the side of the duct, reaching, in some instances, the sublingual gland. Sublingual gland is beneath tongue.

The *sublingual gland* (fig. 23, [N]) is somewhat of the shape of an almond, and the longest measurement, which is about one inch and a half, is directed backwards. It is situate beneath the tip of the tongue, in contact with the inner surface of the lower jaw, and close to the symphysis. Separated from the cavity of the mouth by the mucous membrane, the gland is prolonged across the upper border of the genio-hyo-glossus muscle, so as to touch the one of the opposite side.

The sublingual is an aggregation of small glandular masses, each being provided with a separate duct (Henle). The ducts (ductus Riviniani) are from ten to eighteen in number. Some of them open beneath the tongue along a crescent-shaped fold of the mucous membrane, and others join the Whartonian duct; one or more form a larger tube, which either joins that duct or opens near it. Structure. Ducts open in mouth.

SECTION VIII.

SUPERIOR MAXILLARY NERVE AND VESSELS.

Directions. *Directions.* The student may examine next the right orbit, and the remaining trunk, superior maxillary, of the fifth nerve.

Learn right orbit. Supposing the right orbit to be untouched, the student may vary his former examination of the left cavity (p. 39) by dissecting it from the outer side.

Dissection of right orbit. *Dissection.* For this purpose divide the margin of the orbit with a saw through the supra-orbital notch; and the roof with a chisel back to the sphenoidal fissure. Cut also with a chisel (from the inside) along the middle fossa of the base of the skull from the sphenoidal fissure in front to the foramen spinosum behind, and outside the line of the foramen rotundum and foramen ovale. The side of the skull is next to be sawn vertically in front of the petrous part of the temporal bone, so that the incision shall end at the posterior extremity of the cut made in the base. Afterwards the outer wall of the orbit is to be sawn horizontally into the spheno-maxillary fissure. The piece of bone forming part of the cranium and orbit is now loose, and is to be removed with the temporal muscle. If the piece of the roof of the orbit, which is left, should interfere with the sight of the contents of the cavity, let it be taken away with a bone-forceps.

The description of the left orbit (p. 40) will serve in a general way for the right cavity.

Superior maxillary nerve. The superior maxillary division of the fifth nerve, in its course to the face, occupies successively the skull, the spheno-maxillary fossa, and the infra-orbital canal.

The beginning of the nerve in the cranium has been already demonstrated (p. 17).

Dissection in sph.max. fossa. *Dissection.* In the spheno-maxillary fossa the nerve can be partly seen by the dissection already made for the orbit, and its exposure here will be completed by removing the fat, and cutting away some of the wing of the sphenoid bone, so as to leave only an osseous ring round the nerve at its exit from the skull. In the fossa the student seeks the following offsets,—the orbital branch entering the cavity of the orbit: branches to Meckel's ganglion which descend in the fossa; and a dental branch along the back of the upper jaw.

In floor of the orbit. To follow onwards the nerve in the floor of the orbit, the contents of the cavity having been taken away, the bony canal in which it lies must be opened to the face. Near the front of the orbit the anterior dental branch is to be traced downwards for

Infra-orbital vessels. some distance in the bone. The infraorbital vessels are prepared with the nerve.

Upper maxillary nerve The SUPERIOR MAXILLARY NERVE (fig. 24) commences in the Gasserian ganglion (p. 18), and leaves the cranium by the foramen

rotundum. The course of the nerve is almost straight to the face, across the spheno-maxillary fossa, and through the infraorbital canal, along the orbital plate of the upper maxilla. Issuing from the canal by the infraorbital foramen, it is concealed by the elevator of the upper lip, and ends in branches to the eyelid, nose, and upper lip :— passes to face, through infraorbital canal.

a. The *orbital branch* (4) arises in the spheno-maxillary fossa, and entering the orbit, divides into malar and temporal branches as before said (p. 50). Its branches are, to orbit ;

b. The *spheno-palatine branches* (3) descend from the nerve in the fossa, and supply the nose and the palate ; they are connected with Meckel's ganglion, and will be dissected with it (SECTION 14). to the nose and palate :

c. A *posterior dental branch* (5) leaves the nerve near the upper jaw. It enters a canal in the maxilla, and supplies branches to to the teeth and buccinator ;

Fig. 24.*

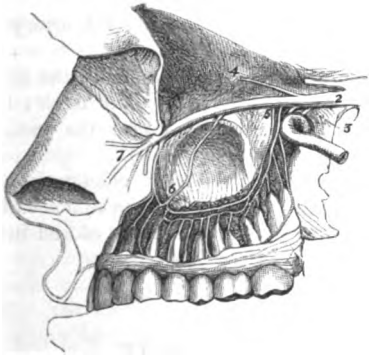

the molar teeth and the lining membrane of the antrum ; it joins the anterior dental branch near the teeth. Before entering the canal it furnishes one or more offsets to the gums and the buccinator muscle.

d. The *anterior dental branch* (6) quits the nerve trunk in the floor of the orbit, and descends to the anterior teeth in a special canal in front of the antrum : it is distributed by two branches. One (inner) gives nerves to the incisor and canine teeth, and furnishes one or two filaments to the lower meatus of the nose ; the other (outer) ends by supplying the bicuspid teeth. to anterior teeth.

e. Before the trunk ends in the facial branches, it supplies a small *palpebral* offset to the lower eyelid ; this is directed upwards to the lid in a groove in the margin of the orbit. Branch of eyelid.

f. Infraorbital or facial branches (7). These are larger than Infraorbital branches,

* Diagram of the upper maxillary nerve and its branches. 2. Trunk of the nerve leaving the Gasserian ganglion. 3. Spheno-palatine branches. 4. Temporo-malar branch. 5. Posterior dental nerves. 6. Anterior dental. 7. Facial branches.

the other offsets of the nerve, and form its terminal ramifications. Some incline inwards to the side of the nose, and the rest descend to the upper lip. Near the orbit they are crossed by branches of the facial nerve (fig. 9, [11]), with which they communicate, the whole forming the *infraorbital plexus* (p. 38).

join facial nerve, and supply the nose and upper lip.

g. The *branches for the side of the nose* supply the muscular and tegumentary structures.

h. The *branches for the upper lip* are three or four in number, which divide as they descend, and are distributed chiefly to the surfaces of the lip, though they supply as well the muscles and the labial glands.

Infraorbital artery

The *infraorbital artery* is a branch of the internal maxillary (p. 89). Taking the course of the nerve through the infraorbital canal, the vessel appears in the face beneath the elevator muscle of the upper lip ; and it ends in branches which are distributed, like those of the nerve, between the eye and mouth. In the face its branches anastomose with offsets of the facial and buccal arteries. In the canal in the maxilla the artery furnishes small branches to the orbit.

ends in face ; branches to orbit

and one to anterior teeth.

Another branch, *anterior dental*, runs with the nerve of the same name, and supplies the incisor and canine teeth : this gives offsets to the antrum of the maxilla, and near the teeth it anastomoses with the posterior dental artery (p. 89).

Infraorbital vein.

The *vein*, accompanying the artery, communicates in front with the facial vein ; and terminates behind in a plexus of veins (alveolar, p. 144) corresponding with the branches of the internal maxillary artery in the spheno-maxillary fossa.

SECTION IX.

DEEP VESSELS AND NERVES OF THE NECK.

Parts in this section.

In this SECTION are included the deepest styloid muscle, the internal carotid and ascending pharyngeal arteries, and some cranial and sympathetic nerves.

Position of head.

Position. The position of the part is to remain as before, viz., the neck is to be fixed over a small block.

Dissection of the stylo-pharyngeus,

Dissection. To see the stylo-pharyngeus muscle, the posterior belly of the digastric, and the stylo-hyoid muscle, should be detached from their origin and thrown down. The trunk of the external carotid artery is to be removed by cutting it through where the hypoglossal nerve crosses it, and by dividing those branches of it that have been already examined ; any veins accompanying the arteries are to be taken away. In cleaning the surface of the stylo-pharyngeus muscle, the glosso-pharyngeal nerve and its branches, and the stylo-hyoid ligament may be prepared. The side of the jaw is to be drawn forwards on the face.

and glosso-pharyngeal nerve.

Stylo-pharyngeus.

The STYLO-PHARYNGEUS MUSCLE (levator pharyngis externus) resembles the other styloid muscles in its elongated form. The

fibres *arise* from the root of the styloid process on the inner surface, and descend between the superior and middle constrictors to be *inserted* partly into the pharynx, and partly into the upper border (hinder border, Merkel*) of the thyroid cartilage. Origin. Insertion.

The muscle lies below the stylo-glossus, and between the carotid arteries; and the glosso-pharyngeal nerve turns over the lower end of its fleshy belly. Is between carotid arteries.

Action. It elevates and draws outwards the part of the pharynx above the hyoid bone, making the tube ready for the reception of the morsel to be swallowed. From its attachment to the thyroid cartilage it will assist in raising the larynx; and by its position it will control the movement forwards of the air tube. Use.

The *stylo-hyoid ligament* is a fibrous band, which extends from the tip of the styloid process to the small cornu of the os hyoides. Its position is between the stylo-glossus and stylo-pharyngeus muscles, and over the internal carotid artery; whilst the lower end is placed beneath the hyo-glossus muscle. To the posterior border, the middle constrictor muscle is attached below. It is frequently cartilaginous or osseous in part of, or in all its extent. Occasionally a slip of fleshy fibres is continued along it. Stylo-hyoid ligament, lies by side of preceding.

The INTERNAL CAROTID ARTERY supplies parts within the head, viz., the brain, the eye and orbit, and the nose; and takes a circuitous course through and along the base of the skull before it terminates in the brain. Internal carotid artery.

The arterial trunk in the cranium, and its offset to the orbit, have been already learnt; but the portions in the neck and the temporal bone remain to be dissected. The branches of the carotid to the brain are examined with the encephalon. Some parts already seen.

Dissection. For the display of the cervical part of the artery (fig. 25) there is now but little dissection required. By detaching the styloid process at the root, and throwing it with its muscles to the middle line, the internal carotid artery and the jugular vein may be followed upwards to the skull. Only a dense fascia conceals them, but this is to be taken away carefully, so that the branches of the nerves may not be injured. Dissection of carotid in the neck;

In the fascia, and directed inwards over the artery, seek the glosso-pharyngeal nerve and its branches near the skull, and the small pharyngeal branch of the vagus lower down; still lower, the superior laryngeal branch of the vagus, with its external laryngeal offset crossing beneath the carotid. Between the vein and artery, close to the skull, will be found the vagus, hypo-glossal, and sympathetic nerves; and crossing backwards, over or under the vein, the spinal accessory nerve. External to the vessels a loop of the first and second cervical nerves over the transverse process of the atlas is to be defined; and from it branches of communication are to be traced to the large ganglion of the sympathetic beneath the artery, and to the vagus and hypoglossal nerves. Ascending to and cranial nerves;

* Anatomie und Phisiologie des Menschlichen Stimm und Sprach Organs. Leipsig, 1857. Von Dr. Merkel.

the cranium, on the inner side of the carotid, the ascending pharyngeal artery will be met with.

in the temporal bone. To open the carotid canal in the temporal bone, and to follow the contained artery into the cranium, make a cut along the side of the skull in the following manner:—the saw being placed beneath the mastoid process, cut forwards to the foramen spinosum in the wing of the sphenoid bone.(to which spot the side of the skull has been already taken away), and let the instrument be directed through the stylo-mastoid foramen and the root of the styloid process, but rather external to the jugular foramen and the carotid canal. When the piece of bone has been detached, the carotid canal may be opened with the bone forceps.

Nerves on it. In cleaning the artery in the canal, large and rather red branches of the superior cervical ganglion of the sympathetic will be found on it; and in a fresh part two small filaments may be recognised with care,—one from Jacobson's nerve, joining the sympathetic at the posterior part of the canal; the other from the vidian nerve, at the front of the canal.

Tympanum obtained. On the piece of bone that has been cut off, the dissector may prepare very readily the tympanum with its membrane and chain of bones, and the chorda tympani nerve.

Internal carotid enters the skull. The *internal carotid artery* (fig. 25, *d*) springs from the bifurcation of the common carotid trunk. It extends from the upper border of the thyroid cartilage to the base of the skull; then through the petrous portion of the temporal bone; and lastly along the base of the skull to the anterior clinoid process, where it ends in branches for the brain. This winding course of the artery may be divided into three portions:—one in the neck, another in the temporal bone, and a third in the cranium.

Its course is first through the neck; *Cervical part.* In the neck the artery ascends almost vertically from its origin to the carotid canal, and is in contact with the pharynx on the inner side. The line of the common carotid artery would mark its position in the neck. Its depth from the surface varies like that of the external carotid; and the digastric muscle may be taken as the index of this difference. Thus, below that muscle, the internal carotid is overlapped by the sterno-mastoid and covered by the common teguments, fascia, and the platysma, and is on the same level as the external carotid, though farther back.

less deep below, but very deep above; But, above that muscle, the vessel is placed deeply beneath the external carotid artery and the parotid gland, and is crossed by the styloid process and the stylo-pharyngeus muscle. Whilst in the neck the internal corotid lies on the rectus capitis anticus major muscle, which separates it from the vertebræ.

rests on rectus.

Position of vein, *Vein.* The internal jugular vein accompanies the artery, being contained in a sheath with it, and placed on the outer side.

of vessels, *Small vessels.* Below the digastric muscle the occipital artery is directed back over the carotid; and the offset from it to the sterno-mastoideus may run down on the carotid trunk. Above the digastric the posterior auricular vessels cross the carotid.

of nerves. *Nerves.* The pneumogastric is contained in the sheath between

the artery and vein, being parallel to them; and the sympathetic, also running logitudinally, lies behind the sheath of the vessels. Crossing the artery superficially, from below up, is the hypoglossal,

Fig. 25.*

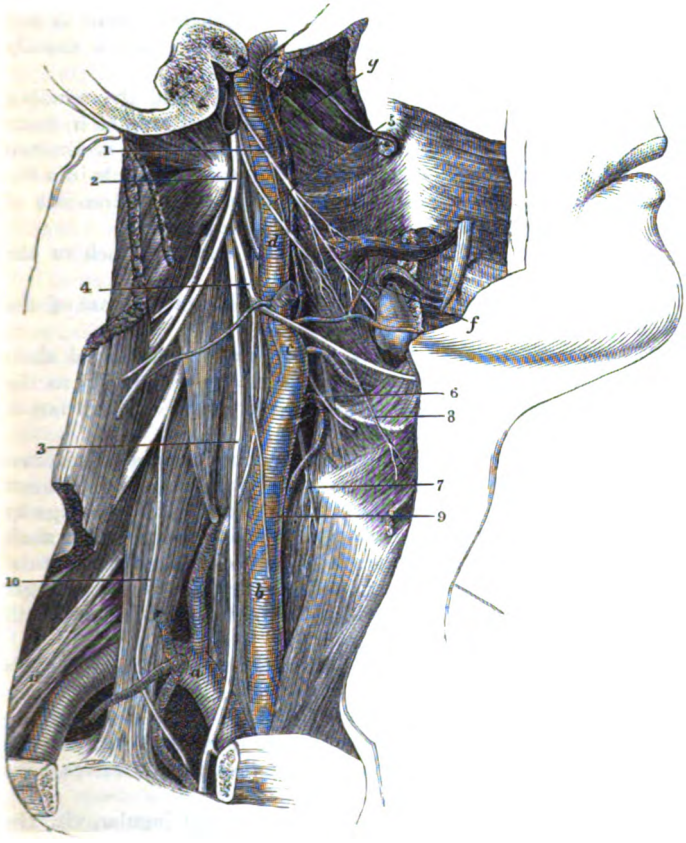

which sends the descendens noni along it; next the small pharyngeal branch of the vagus; and lastly the glosso pharyngeal. Directed inwards beneath the carotid is the superior laryngeal

* Deep vessels and Nerves of the Neck (Illustrations of Dissections). *Arteries:* *a.* Subclavian trunk. *b.* Common Carotid. *c.* External carotid, cut. *d.* Internal carotid. *f.* Inferior palatine branch of the facial. *g.* Ascending pharyngeal. *Nerves:* 1. Glosso-pharyngeal. 2. Spinal accessory. 3. Pneumo-gastric or vagus. 4. Hypoglossal. 5. Pharyngeal branch of the vagus. 6. Upper laryngeal branch of the vagus. 7. External laryngeal branch of the last. 8. Thyro-hyoid branch of the hypoglossal. 9. Descendens noni of hypo-glossal, cut. 10. Phrenic nerve of cervical plexus. 11. Brachial plexus. Recurrent of the vagus winds round the subclavian artery, *a.*

nerve, furnishing the external laryngeal branch; together with pharyngeal offsets of the upper ganglion of the sympathetic. Close to the skull the cranial nerves of the neck are interposed between the artery and the vein. Around the carotid entwine branches of the sympathetic, and offsets of the glosso-pharyngeal nerve.

The cervical portion of the artery remains much the same in size to the end, though it is sometimes very tortuous; and it usually does not furnish any branch.

Part in temporal bone.

Part in the temporal bone. In the carotid canal the winding course of the vessel commences. The artery first ascends in front of the inner ear (cochlea and tympanum); next it is directed forwards almost horizontally; and lastly it turns upwards into the cranium opposite the foramen lacerum (basis cranii). Branches of the sympathetic nerve surround the carotid in the bone.

Offset to the tympanum.

Whilst in the canal the artery supplies a small branch to the cavity of the tympanum.

Cranial part.

The *cranial part* of the artery is described with the base of the skull (p. 19).

Internal jugular vein.

The INTERNAL JUGULAR VEIN is continuous with the lateral sinus of the skull, and extends from the foramen jugulare nearly to the first rib. At the lower part of the neck it joins the subclavian to form the innominate vein (p. 71).

joins subclavian.

Is on outside of carotids.

As far as the thyroid cartilage the vein accompanies the internal carotid, but below that point it is the companion to the common carotid artery; and it lies on the outer side of each. Its contiguity to the artery is not equally close throughout, for near the skull there is a small interval between them, containing the cranial nerves; and at the lower part of the neck there is a still larger intervening space (p. 75), in which the pneumogastric nerve with its cardiac branch is found.

Size.

Below os hyoides,

The size of the upper part of the vein remains much the same till near the os hyoides, where it is suddenly increased by the addition of those branches of the head and neck, corresponding with branches of the external carotid artery, which do not join the external jugular vein.* Its lower dilatation and its valves have been before referred to (p. 75).

is joined by branches.

The following *branches* open into the internal jugular, viz., the facial, lingual, thyroid (superior), occipital, and pharyngeal; and at the lower part of the neck it receives the middle thyroid vein.

Ascending pharyngeal artery

The *ascending pharyngeal artery* (fig. 25, *g*) is a long slender branch of the external carotid, which arises near the commencement of that vessel. Directed upwards on the spinal column between the internal carotid and the pharynx, it becomes tortuous near the skull, and enters the pharynx above the upper constrictor to end in the soft palate. In the neck the artery gives some small offsets to

gives near skull

* Sometimes the term *internal cephalic* is applied to the vein between the skull and the hyoid bone; and the name *internal jugular*, to the part below that bone and the junction of its large branches.

the surrounding parts, viz., the muscles on the vertebræ, the nerves, and the lymphatic glands.

A *meningeal branch* enters the cranium through the foramen lacerum (basis cranii), and is distributed in the dura mater of the middle fossa of the skull (p. 15); this is seldom seen in the cranium because it is but rarely injected. a branch to meninges,

The *palatine branch*, which is larger than the preceding, divides in the pharynx into two main pieces, which are directed across the fore part of the palate beneath the mucous membrane, and form arches with like branches of the opposite side; one of these is near the upper, and the other near the lower edge of the soft palate.* The size of the palatine artery depends upon that of the inferior palatine branch of the facial artery. and ends in palate.

Pharyngeal branches. Other small arteries ramify in the upper constrictor, the Eustachian tube, the back of the soft palate, and the tonsil. Pharyngeal branches.

The *vein* accompanying the pharyngeal artery receives branches from the cranium, the palate, and the pharynx, and ends in the internal jugular vein. Its vein.

Dissection of the cranial nerves in the neck. By the time this stage of the dissection has been arrived at, the condition of the parts will not permit the tracing of the very minute filaments of the cranial nerves in the foramen jugulare of the skull; and all the paragraphs marked with an asterisk are therefore to be omitted for the present. Afterwards, if a fresh piece of the skull can be obtained, in which the bone has been softened by acid, and the nerves hardened in spirit, the examination of the branches, now passed over, may be made. Directions concerning eighth nerve.

* *In the foramen lacerum* (fig. 26). Supposing the dissection of the internal carotid to be carried out as it is described at page 104, let the student cut across with care the jugular vein near the skull. Let him then remove bit by bit with the bone forceps, or with a scalpel if the part has been softened, the ring of bone which bounds externally the jugular foramen, proceeding as far forwards as the osseous crest between that foramen and the carotid canal. Between the bone and the coat of the jugular vein, the small auricular branch of the pneumo-gastric nerve is to be found; it is directed backwards to an aperture near the styloid process. Dissection to open jugular foramen.

* Trace then the spinal accessory and pneumo-gastric nerves through the aperture, by opening the fibrous sheath around them. Two parts, large and small, of the spinal accessory nerve should be defined; the latter is to be shown joining a ganglion on the vagus, and applying itself to the trunk of that nerve. A communication between the two pieces of the spinal accessory is to be found. On the pneumo-gastric is a small well-marked ganglion, from which the auricular branch before referred to takes origin; and from the ganglion filaments are to be sought passing to the smaller portion of the spinal accessory nerve, and to the ascending branch of the upper cervical ganglion of the sympathetic. Follow spinal accessory and pneumo-gastric;

* The Anatomy of the Arteries. By R. Quain, F.R.S., p. 110.

afterwards glosso-pharyngeal

° Next follow the glosso-pharyngeal nerve through the fore part of the foramen, and take away any bone that overhangs it. This nerve presents two ganglia as it passes from the skull (fig. 26) : one (jugular), which is scarcely to be perceived, near the upper part of the tube of membrane containing it ; the other, much larger (petrous), is situate at the lower border of the petrous portion of the temporal bone. From the lower one, seek the small nerve of Jacobson, which enters an aperture in the crest of bone between the jugular foramen and the carotid canal ; and another filament of communication with the ganglion of the sympathetic. Sometimes the dissector will be able to find a filament from the lower ganglion to join the auricular branch of the pneumo-gastric ; and another to end in the upper ganglion of the pneumo-gastric nerve.

and its branches.

Dissection of the nerves in the neck :

Below the foramen of exit from the skull, the cranial nerves have been greatly denuded by the dissection of the internal carotid (fig. 25) ; but the intercommunications of the vagus, hypo-glossal, sympathetic, and first two spinal nerves near the skull, are to be traced out more completely.

of spinal accessory :

The larger part of the spinal accessory has been sufficiently laid bare already ; but its small piece is to be traced to the vagus, close to the skull, and onwards by the side of that trunk.

of glosso-pharyngeal ;

The chief part of the glosso-pharyngeal has been also dissected ; but the offsets on the carotid, and others to join the pharyngeal branch of the vagus and the pharyngeal plexus are to be displayed.

of vagus ;

On the pneumo-gastric trunk the student should define an enlargement close to the skull (ganglion of the trunk), to which the hypo-glossal nerve is intimately united. From the ganglion proceed two branches (pharyngeal and laryngeal), which are to be traced to the parts indicated by their names, especially the first which enters the pharyngeal plexus. The task of disentangling the ramifications of the branch of the vagus, and those of the glosso-pharyngeal and sympathetic in the plexus, is by no means easy, in consequence of the dense tissue in which they are contained. Two or more cardiac offsets of the vagus, one at the upper and another at the lower part of the neck, may be recognised readily. Lastly the dissector may prepare more fully the recurrent branch coursing up beneath the lower end of the common carotid : by removing the fat around it, offsets may be seen entering the chest and the windpipe.

pharyngeal plexus,

cardiac offsets,

and recurrent :

of hypo-glossal ;

Only the first, or the deep part of the hypo-glossal nerve remains to be made ready for learning ; its communications with the vagus, sympathetic, and the spinal nerves are to be shown.

of sympathetic in part.

A dissection for the sympathetic will be given farther on (p. 114) ; but its large ganglion near the skull (upper cervical) should be defined, and the branches from it to the pharyngeal plexus should be pursued beneath the carotid artery.

Eighth nerve

The *three cranial nerves*, glosso-pharyngeal, pneumo-gastric, and spinal accessory, which constitute the eighth nerve of Willis, leave the cranium by the foramen jugulare (p. 19). Outside the skull the nerves take different directions to their destination ; thus the glosso-pharyngeal is inclined inwards to the tongue and pharynx ;

the spinal accessory backwards to the sterno-mastoideus and trapezius muscles; and the pneumo-gastric nerve descends to the viscera of the thorax and abdomen. consists of three trunks:

The GLOSSO-PHARYNGEAL NERVE (fig. 25, [1]) is the smallest of the three trunks. In the jugular foramen it is placed somewhat in front of the other two, and lies in a groove in the lower border of the petrous part of the temporal bone. In the aperture of exit the nerve is marked by two ganglionic swellings, the upper one being the jugular, and the lower the petrous ganglion. Glosso-pharyngeal nerve: has two ganglia in foramen lacerum.

° *Ganglia.* The *jugular ganglion*, [4], (ganglion superius) is very small, and is situate at the upper end of the osseous groove containing the nerve. It is placed on the outer surface of the glosso-pharyngeal trunk, and includes only some fibrils of the nerve. The *petrosal ganglion*, [5], (gang. inferius) is much larger than the preceding, and encloses all the fibrils of the nerve. Ovalish in form, it is placed in a hollow in the lower border of the temporal bone; and from it spring the branches that unite the glosso-pharyngeal with other nerves. Its upper and lower ganglion.

After the nerve has quitted the foramen it comes forwards between the jugular vein and the carotid artery (fig. 25, [1]), and crossing inwards over the artery, reaches the lower border of the stylo-pharyngeus muscle. At this spot the nerve becomes almost transverse in direction in its course to the pharynx; it crosses over the stylo-pharyngeus, and forms an arch across the side of the neck above the superior laryngeal nerve. Finally it passes beneath the hyo-glossus muscle, and ends in branches to the pharynx, the tonsil, and the tongue. In the neck courses to the tongue and pharynx.

The *branches* of the glosso-pharyngeal may be classed into those connecting it with other nerves at the base of the skull, and those distributed in the neck. Branches to join

° *Connecting branches* arise chiefly from the petrosal ganglion; and in this set is the tympanic nerve. with others, viz.,

° A *filament* ascends from the *sympathetic nerve* in the neck to join the petrosal ganglion. Sometimes there is an offset from the ganglion to the auricular branch of the vagus, as well as to the upper ganglion of this nerve. sympathetic and vagus,

° The *tympanic branch* (fig. 26,°) (nerve of Jacobson) enters the aperture in the ridge of bone between the jugular and the carotid foramen, and ascends by a special canal to the inner wall of the tympanum, where it ends in branches: its distribution is given with the tympanum of the ear. facial and sympathetic.

Branches for Distribution. In the neck the branches are furnished chiefly to the pharynx and the tongue. Distributed to

a. Carotid branches surround the internal artery of that name, and communicate with the pharyngeal branch of the vagus, and with the sympathetic nerve. carotid artery,

b. Some *muscular branches* enter the stylo-pharyngeus, whilst the nerve is in contact with it. stylo-pharyngeus,

c. Branches to the pharynx form the pharyngeal plexus by uniting with nerves from the sympathetic and vagus. and pharyngeal plexus,

the tonsil, *d.* The *tonsillitic branches* supply the tonsil and the arches of the soft palate. On the former they end in a kind of plexus—circulus tonsillaris.

and the tongue. *e. Lingual branches.* The terminal branches of the nerve supply the root and posterior part of the tongue, as well as the lateral surface. The distribution of these is described with the tongue (SECTION 15).

Vagus nerve The PNEUMO-GASTRIC NERVE (fig. 26, [2], vagus nerve) is the largest of the cranial nerves in the neck, and escapes through the jugular foramen in the same sheath of dura mater as the spinal accessory. In the aperture of exit it has a distinct ganglion (gang. of the root), to which the smaller part of the spinal accessory nerve is connected.

in foramen jugulare,

Fig. 26.*

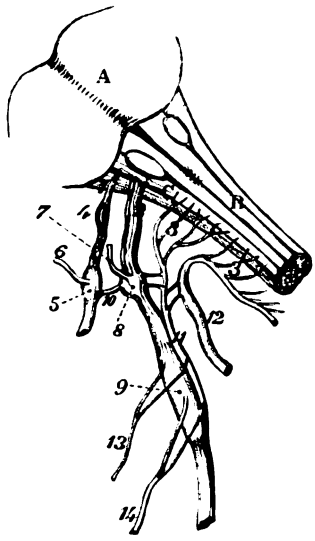

and in the neck, When the nerve has left the foramen, it receives the small part of the spinal accessory, and swells into a ganglion nearly an inch long (gang. of the trunk). Here the nerve lies between the internal carotid artery and jugular vein, and communicates with several nerves. To reach the thorax, the vagus descends almost vertically (fig. 25, [3]) between the internal jugular vein and the internal and common carotid arteries; and enters that cavity, on the right side, by crossing over the subclavian artery, but beneath the innominate vein.

courses to the thorax.

One ganglion in foramen, another below. * *Ganglia.* The *ganglion of the root* (gang. superius, fig. 26, [8]), is of a greyish colour, and in texture is like the ganglion on the large root of the fifth nerve. Small branches in the foramen jugulare come from this ganglion. The *ganglion of the trunk* (gang. inferius), ([9]) is cylindrical in form, is reddish in colour, and is nearly an inch in length; it communicates with the hypoglossal, spinal, and sympathetic nerves. All the intrinsic fibres of the trunk of the nerve are surrounded by the ganglionic substance, but those derived from the spinal accessory nerve ([11]) pass over the ganglion without being inclosed in it.

Branches The *branches* of the pneumo-gastric nerve may be arranged into

* Diagram of the eighth nerve. 1. Glosso-pharyngeal trunk. 2. Vagus. 3. Spinal accessory. 4. Jugular ganglion. 5. Petrosal ganglion. 6. Jacobson's nerve. 7. Auricular branch. 8. Root ganglion of vagus. 9. Trunk ganglion of vagus. 10. Branch joining the petrosal and upper ganglion of the vagus. 11. Small part of spinal accessory. 12. Chief part of spinal accessory. 13. Pharyngeal branch of vagus. 14. Superior laryngeal branch of vagus.

those uniting it with other nerves, and those distributed to parts around.

° *Connecting branches* (fig. 26) arise from the ganglia of the root and trunk of the vagus. — to unite with others;

° *From the ganglion of the root.* The *auricular branch* ([7]) is the chief offset, and crosses the jugular fossa to enter an aperture near the root of the styloid process: it traverses the substance of the temporal bone, and reaches the outer ear, on which it is distributed. Its farther course will be described with the anatomy of the ear. — auricular branch;

° One or two short filaments unite this ganglion with the spinal accessory nerve; and a branch of the sympathetic nerve in the neck enters it. Occasionally there is an offset, ([10]) to join the lower (petrosal) ganglion of the glosso-pharyngeal nerve. — with spinal accessory, sympathetic,

From the ganglion of the trunk. Communicating filaments connect it with the hypo-glossal nerve. Other branches pass between it and the upper ganglion of the sympathetic, and between it and the loop of the first two cervical nerves. — with ninth, sympathetic, spinal nerves.

Branches for Distribution (fig. 25). The cervical branches arise from the inner side of the nerve, and are directed inwards, to supply the pharynx, the larynx, and the heart. — Branches to supply

a. The *pharyngeal branch* (fig. 26, [13]) is an offset from the upper part of the ganglion of the trunk, and terminates in the pharynx. The nerve is directed inwards over the internal carotid artery (fig. 25, [5]), and joins the branches of the glosso-pharyngeal nerve on that vessel. Finally it courses to the side of the middle constrictor muscle, and communicates with branches of the glosso-pharyngeal, superior laryngeal, and sympathetic nerves, to form the *pharyngeal plexus.* From the plexus branches are furnished to the constrictors, and palato-glossus and pharyngeus, and to the pharyngeal mucous membrane between the tongue and the hyoid bone. — pharynx; and join glosso-pharyngeal; and pharyngeal plexus.

b. The *superior laryngeal nerve* (fig. 26, [14]) is much larger than the preceding branch, and comes from the middle of the ganglion of the trunk. From this point it inclines obliquely inwards beneath the internal carotid artery (fig. 25, [6]), and reaches the larynx opposite the interval between the hyoid bone and the thyroid cartilage. The nerve then perforates the thyro-hyoid membrane, and is distributed to the mucous lining of the larynx. (See "LARYNX.") In the neck it furnishes branches to the thyroid body, and the following offset to one laryngeal muscle and the pharynx:— — Upper branch to larynx, to supply it; and

The *external laryngeal branch* (fig. 25, [7]) arises beneath the internal carotid artery, and runs below the superior laryngeal nerve to the side of the larynx. Here it gives offsets to the pharyngeal plexus; and it is continued beneath the sterno-thyroideus to the crico-thyroid muscle and the inferior constrictor. Near its origin this branch communicates with the superficial cardiac branch of the sympathetic nerve. — a branch outside larynx; to crico-thyroid and pharynx.

c. Cardiac branches. Some small cardiac nerves spring from the pneumo-gastric at the upper part of the neck, and join cardiac branches of the sympathetic. At the lower part of the neck, on each side, there is a single cardiac nerve:—the right one enters the — Branches to the heart, upper and lower.

chest, and joins the deep nerves to the heart from the sympathetic; and the left nerve terminates in the superficial cardiac plexus in the thorax.

Lower branch to larynx, ends in muscles in interior,

d. The *inferior laryngeal* or recurrent nerve (fig. 25) leaves the pneumo-gastric trunk on the right side opposite the subclavian artery, and winding round that vessel, takes an upward course in the neck to the larynx, ascending beneath the common carotid and inferior thyroid arteries, and between the trachea and the œsophagus. At the larynx it enters beneath the ala of the thyroid cartilage, where it will be afterwards traced. The following branches arise from it:—

gives branches to heart,

Some *cardiac branches* leave the nerve as it turns round the subclavian artery; these enter the thorax, and join the cardiac nerves of the sympathetic.

to trachea œsophagus, and pharynx.

Muscular branches spring from it whilst it lies between the trachea and the œsophagus, and are distributed to both those tubes. Near the larynx some filaments are furnished to the inferior constrictor muscle.

Left recurrent nerve.

On the left side the recurrent nerve arises in the thorax, opposite the arch of the aorta, but lies between the trachea and œsophagus in the neck, as on the right side.

Spinal accessory has two parts.

The SPINAL ACCESSORY NERVE (fig. 26, [12]) courses through the foramen jugulare with the pneumo-gastric, but is not marked by any ganglion. The nerve is constructed of two parts, viz., accessory to the vagus, and spinal, which have a different origin and distribution. (Origin of the cranial nerves.)

Accessory to vagus in foramen: below foramen: how ends.

The part *accessory to the vagus*, ([11]) is the smaller of the two, and finally blends with the pneumo-gastric beyond the skull. In the foramen of exit it lies close to the vagus, and joins the upper ganglion of that nerve by one or two filaments. Below the foramen it is continued over the lower ganglion of the vagus, and blends with the trunk beyond the ganglion. It gives offsets to join the pharyngeal and upper laryngeal branches of the pneumo-gastric, and, according to Bendz, to many other branches of that nerve.

Spinal part in foramen: in the neck, crosses to trapezius:

The *spinal* part (fig. 26, [12]) is much larger, is round and cord-like, and is connected with the smaller piece whilst it is passing through the foramen jugulare. Beyond the foramen the nerve (fig. 25, [2]) takes a backward course through the sterno-mastoid muscle, and across the side of the neck to end in the trapezius muscle: at first it is concealed by the jugular vein, but it then passes either over or under that vessel. The connections of the nerve beyond the sterno-mastoideus have been already examined (p. 57).

supplies muscles.

The nerve furnishes muscular offsets to the sterno-mastoideus and the trapezius.

Ninth nerve

The HYPOGLOSSAL NERVE (ninth of Willis), issuing from the cranium by the anterior condyloid foramen, lies deeply between the internal carotid artery and the jugular vein (fig. 25, [4]). It next comes forwards between the vein and artery, turning round the outer side of the vagus to which it is united. The nerve now

descends in the neck, and becomes superficial below the digastric muscle in the anterior triangular space; from this spot it is directed inwards to the tongue and its muscles. crosses inwards to tongue;

Connecting branches. Near the skull the hypoglossal is united by branches with the vagus nerve, the two being inseparably joined. branches join the vagus,

Rather lower down the nerve is connected by offsets with the sympathetic, and with the loop of the first two spinal nerves. sympathetic, and spinal;

The *branches for distribution* have been met with in the foregoing dissections. Thus in the neck it supplies, in union with the spinal nerves, the depressors of the hyoid bone (p. 76). In the submaxillary region it furnishes branches to one elevator (geniohyoid) of the os hyoides, to the extrinsic muscles of the tongue except the palato- and pharyngeo-glossus (p. 99); and to all the intrinsic of the tongue. and supply muscles.

Dissection.—The small rectus capitis lateralis muscle, between the transverse process of the atlas and the base of the skull, is now to be cleaned and learnt. At its inner border the anterior branch of the first cervical nerve, which forms a loop on the atlas, is to be found. Dissection of rectus lateralis.

The RECTUS CAPITIS LATERALIS (fig. 25) is small and thin, and represents an intertransverse muscle. It *arises* from the anterior transverse process, and the tip of the united transverse processes of the atlas; and is *inserted* into the jugular eminence of the occipital bone. Rectus lateralis first intertransverse muscle.

On the anterior surface rests the jugular vein; and in contact with the posterior is the vertebral artery. To the inner side lies the anterior primary branch of the first cervical nerve. Parts around.

Action. It assists the muscles attached to the mastoid process in inclining the head laterally. Use.

Dissection. For the purpose of tracing backwards the anterior branch of the first cervical nerve divide the rectus lateralis muscle, and observe the offset to it; then cut off the end of the lateral mass of the atlas, and remove the vertebral artery, so as to bring into view the nerve as it lies on the first vertebra. Dissection of first nerve.

The *anterior* primary *branch* of the *first* or *sub-occipital nerve* is slender in size, and arises from the common trunk on the neural arch of the atlas. From that spot it is directed forwards on the arch, beneath the vertebral artery, to the inner side of the rectus lateralis: here it bends down in front of the lateral mass of the atlas and forms a loop with the second cervical nerve. As the nerve passes forwards it supplies the rectus lateralis muscle, and branches connect the loop with the vagus, hypoglossal, and sympathetic nerves. Sub-occipital nerve lies on atlas, forms a loop with second. Branches.

SYMPATHETIC NERVE. In the neck the sympathetic nerve consists, on each side, of a gangliated cord, which lies close to the vertebral column, and is continued into the thorax. On this portion of the nerve are thre ganglia:—One near the skull, another on the neck of the first rib, and a third somewhere between the two; these are named respectively superior, inferior, and middle ganglion. From Sympathetic nerve in neck has three ganglia.

the ganglia proceed connecting branches with the spinal and most of the cranial nerves in the neck; and branches for distribution to viscera and blood-vessels.

Other ganglia on fifth nerve.

Besides the ganglia above mentioned, there are other ganglia in the head and neck in connection with the three trunks of the fifth nerve.

Dissection of upper ganglion.

Dissection. To display the branches of the sympathetic nerve requires greater care than is necessary in tracing the white-fibred nerves, for they are softer, more easily torn, and generally of smaller size. In the neck the ganglia and their branches have been partly prepared, and only the following additional dissection will be required, to bring them into view:—The jugular vein having been cut through, the upper ganglion will be seen by raising the carotid artery, and the trunks of the vagus and hypoglossal nerves, and by cutting through the branches that unite these two to the loop between the first and second spinal nerves. The several branches of the ganglion are to be traced upwards on the carotid artery, inwards to the pharynx, down along the neck, and outwards to other nerves.

Middle

The dissector has already seen the middle ganglion on or near the inferior thyroid artery, and its branches to spinal nerves, and along the neck, are now to be traced.

and inferior ganglion.

To obtain a view of the inferior ganglion the greater part of the first rib is to be taken away, and the subclavian artery is to be cut through, inside the scalenus, and drawn aside, without however destroying the fine nerves that pass over it. The clavicle is supposed not to be in position. The ganglion is placed on the neck of the first rib; its branches are large, and are easily followed outwards to the vertebral artery and the spinal nerves, and downwards to the thorax.

Superior ganglion is near skull,

The SUPERIOR CERVICAL GANGLION is the largest of the three, and is of a reddish-grey colour. Of a fusiform shape, it is as long as the second and third cervical vertebræ, and is placed on the rectus

beneath carotid.

capitis anticus major muscle, beneath the internal carotid artery and the contiguous cranial nerves. Branches connect the ganglion with other nerves; and some are distributed to the blood-vessels, the pharynx, and the heart.

Branches

Connecting branches unite the sympathetic with both the spinal and the cranial nerves.

with spinal nerves,

With the spinal nerves. The four highest spinal nerves have branches of communication with the upper ganglion of the sympathetic; but the offset to the fourth nerve may come from the cord connecting the upper to the next ganglion.

with cranial outside skull,

and in jugular foramen;

With the cranial nerves. Near the skull the trunks of the vagus (its lower ganglion) and hypoglossal nerves are joined by branches of the sympathetic. In the foramen jugulare also, both the petrosal ganglion of the glosso-pharyngeal and the ganglion of the root of the vagus receive small filaments, one to each, from an ascending offset of the ganglion.

and with

Communications are formed with several other cranial nerves by

means of the ascending offset from the ganglion into the carotid canal (p. 20). some in the skull.

Branches for Distribution. This set of branchea is more numerous than the preceding, and the nerves are larger in size. Branches.

Branches for blood-vessels (nervi-molles). These nerves surround the external carotid artery, and ramify on its branches so as to form plexuses on the arteries with the same names as the vessels: some small ganglia are occasionally found on these ramifying nerves. By means of the plexus on the facial artery the sub-maxillary ganglion communicates with the sympathetic; and through the plexus on the internal maxillary artery the otic ganglion obtains a similar communication. To external carotid, forming plexuses and ganglia;

Another offset from the upper part of the ganglion accompanies the internal carotid artery and its branches. Near the skull it divides into two pieces, which enter the canal for the carotid, one on each side of that vessel: and are continued to the eyeball and the pia mater of the brain, forming secondary plexuses on the ophthalmic and cerebal arteries. In the carotid canal communications are formed with the tympanic nerve (p. 109) and with the spheno-palatine ganglion (p. 142); with the former near the lower end, and with the latter near the upper opening of the canal. The communications and plexuses which these nerves form in their course to the brain are described at p. 20. to internal carotid, which join cranial nerves;

The *pharyngeal nerves* pass inwards to the side of the pharynx, where they join with other branches of the cranial nerves in the pharyngeal plexus (p. 111). to pharyngeal plexus,

Cardiac nerves enter the thorax to join in the plexuses of the heart. There are three cardiac nerves on each side, viz. superior, middle, and inferior, each taking its name from the ganglion of which it is an offset. to cardiac plexuses;

The *superior cardiac nerve* (superficial) of the right side courses behind the sheath of the carotid vessels, and enters the thorax beneath the subclavian artery. In the neck the nerve is connected with the cardiac branch of the vagus, with the external laryngeal, and with the recurrent nerve. In some bodies it ends by joining one of the other cardiac nerves. superficial cardiac joins others in neck.

The MIDDLE CERVICAL GANGLION (gang. thyroideum) is of small size, and is situate opposite the fifth cervical vertebra, usually on or near the inferior thyroid artery. It has a roundish shape, and lies beneath the great vessels. Its *branches* are the following:— Middle ganglion. Situation.

Connecting branches with the spinal nerves sink between the borders of the longus colli and anterior scalenus, to join the fifth and sixth cervical nerves. Is joined to spinal nerves;

Branches for Distribution. These consist of nerves to the thyroid body, together with the middle cardiac nerve. offsets,

The *thyroid branches* ramify around the inferior thyroid artery, and end in the thyroid body; they join the external and recurrent laryngeal nerves. thyroid branches

The *middle* or great *cardiac nerve* descends to the thorax across the subclavian artery; its termination in the cardiac plexus will middle cardiac.

be learnt in the chest. In the neck it communicates with the upper cardiac and recurrent laryngeal nerves.

Inferior ganglion

The INFERIOR CERVICAL GANGLION is of large size but irregular in shape, and occupies the interval between the first rib and the lateral mass of the last cervical vertebra, its position being internal to the

on neck of first rib.

superior intercostal artery. Oftentimes it extends in front of the neck of the rib, and joins the first swelling of the knotted cord in the thorax. Its *branches* are similar to those of the other two ganglia.

Branches to blood-vessels,

One or two branches surround the trunk of the subclavian artery, and supply filaments to that blood-vessel.

and spinal nerves,

Connecting branches join the last two cervical nerves. Other nerves accompany the vertebral artery, forming a plexus—*vertebral*, around it, and communicate with the spinal nerves as high as the fourth.

and inferior cardiac.

Only one branch for distribution, the *inferior cardiac nerve*, issues from the lower ganglion. It lies beneath the subclavian artery, joining in that position the recurrent laryngeal nerve, and enters the thorax to terminate in the deep cardiac plexus behind the arch of the aorta.

Directions.

Directions. The student now proceeds to dissect the left side of the neck, but the remains of the right half should be carefully preserved during the time occupied in the examination of the left half.

SECTION X.

DISSECTION OF THE LEFT SIDE OF THE NECK.

Directions.

Directions. In the dissection of the left half of the neck, the differences observable between it and the right side are specially to be studied. When the description of the right side will suffice, reference will be only made to it.

Dissection of anterior triangle of neck;

After the neck has been made tense over a narrow block, the anterior part of it is to be prepared as on the opposite side. The description of the right side (p. 58 to 65) is to be used for the anterior triangular space, the sterno-mastoideus, and the depressor muscles of the hyoid bone.

of scaleni, and subclavian artery;

Next the scaleni-muscles and the subclavian vessels are to be learnt. The dissection, and description of the muscles on the right side (p. 65 to 67), will serve for those on the left, except that the student will meet on the left side with the thoracic duct.

of thoracic duct.

The thoracic duct is contiguous to the part of the subclavian artery inside the scalenus muscle. If it is uninjected it looks like a vein, rather flattened, and smaller than a crow-quill; and it will be found by separating the jugular vein from the carotid artery, about half an inch above the clavicle, coursing from beneath the artery to the end in the subclavian vein.

On this side the clavicle may remain articulated, in order that the joint may be learnt.

The LEFT SUBCLAVIAN ARTERY arises from the arch of the aorta, instead of from an innominate trunk, and ascends thence over the first rib in its course to the upper limb. With this difference on the two sides in the origin of the subclavian,—the one vessel beginning opposite the sterno-clavicular articulation, the other in the thorax,—it is evident that the length and connections of the part of the artery on the inner side of the scalenus must vary much on opposite sides. Left subclavian artery differs much from right subclavian

First part. The part of the artery internal to the anterior scalenus is much longer on the left than the right side, and is almost vertical in direction, instead of being horizontal like its fellow. After leaving the chest it is deeply placed in the neck, near the spine and the œsophagus, and does not rise usually so high above the first rib as the right subclavian. In the first part.

Between the artery and the surface are structures like those on the right side, viz. the common teguments with the platysma and deep fascia, and the sterno-mastoid, hyoid, and thyroid muscles. Behind the vessel is the longus colli muscle. To the inner side are the œsophagus and the thoracic duct; and the pleura is in contact with the outer and anterior surfaces. Its connections lower in the chest are described in the dissection of the thorax. Connections with surrounding parts.

Veins. The internal jugular vein is superficial to the artery and parallel to it. Veins.

Nerves. The pneumo-gastric nerve lies parallel to the vessel instead of across it as on the right side; and the phrenic nerve crosses over it close to the scalenus. Accompanying the artery are the cardiac branches of the sympathetic, which course along its inner side to the chest; and beneath it is the inferior cervical ganglion. Position of nerves.

The *second* and *third* parts of the artery, viz. beneath and beyond the scalenus, are nearly the same as on the right side (p. 68); but the student must note for himself the slight variations that may exist in the connections. Rest of artery.

The *branches* of this artery resemble so closely those of the right trunk, that one description will serve for both (p. 69 to 71). It may be remarked, that the superior intercostal of the left side is usually internal to, instead of beneath the scalenus as on the right side; in other words, this branch arises sooner. Branches resemble those of right vessel.

The *thoracic duct* (fig. 27, [8]) conveys the chyle and lymph of the greater part of the body into the venous circulation. Escaping from the thorax on the œsophagus, the duct ascends in the neck as high as the seventh or sixth cervical vertebra. At the spot mentioned it issues from beneath the carotid trunk, and arches outwards above or over the subclavian artery, and in front of the scalenus muscle and the phrenic nerve, to open into the subclavian close to the union with the internal jugular vein. Double valves, like those of the veins, are present in the interior of the tube; and a pair guards the opening into the posterior part of the vein, to prevent the passage of the blood into it. Frequently the upper part of the duct is divided; and there may be separate openings into the large vein, corresponding with those divisions. Thoracic duct comes from the thorax; and joins subclavian vein. Valves.

Branches.

Large lymphatic vessels from the left side of the head and neck, and from the left upper limb, open into the upper part of the duct, and sometimes separately into the vein ([10]).

Structure.

Structure. This tube is formed of three coats like the blood-vessels, viz. inner, middle, and outer. The inner is an elastic layer of longitudinal fibres covered by flattened epithelium; the middle is

Fig. 27.*

muscular and elastic with transverse fibres; and the outer is constructed chiefly of fibrous tissues arranged longitudinally and obliquely.

Spinal nerves.

Examine next the brachial and cervical plexuses, using the description of the right side (p. 72 to 74).

Difference in origin of right and left carotids.

COMMON CAROTIDS. On opposite sides these vessels have differences like those between the right and left subclavian arteries; for the left vessel arises from the arch of the aorta, and is therefore deep in the chest, and longer than the right. The description of the artery between its origin and the top of the sternum will be included in the dissection of the thorax.

In the neck

Beyond the sterno-clavicular articulation the vessels, on both sides, so nearly resemble one another that the same description may serve

difference in vein and nerve.

for the two (p. 74). On the left side, however, the jugular vein and the pneumo-gastric nerve are much nearer to the carotid than on the right side, and are placed over the artery in the lower third of the neck.†

Parts in the aperture of thorax.

PARTS IN THE UPPER APERTURE OF THE THORAX. The relative position of the several parts entering or leaving the thorax by the upper opening may be now observed.

* Diagram of the ending of the lymph duct and the thoracic duct in the veins. 1. Upper vena cava. 2. Right, and 3, left innominate vein. 4. Left, and 5, right internal jugular. 6. Left, and 7, right subclavian vein. 8. Thoracic duct. 9. A lymphatic vessel joining the right lymphatic duct, as this is about to end in the subclavian vein.

† Occasionally these differences will be reversed—the vein and nerve being over the artery on the right side, and away from it on the left.

In middle line.

In the middle line lie the remains of the thymus gland, and the trachea and œsophagus. In front of the trachea are the lower ends of the sterno-hyoid and sterno-thyroid muscles with layers of the cervical fascia, and the inferior thyroid veins; and behind the gullet and windpipe is the longus colli muscle. Between the two tubes is the recurrent nerve on the left side.

On each side.

On each side the bag of the pleura and the apex of the lung project into the neck; and in the interval between the pleura and the trachea and œsophagus, are placed the vessels and nerves passing between the thorax and the neck. Most anteriorly on both sides lie the innominate vein, the phrenic nerve, and the internal mammary artery; but the vessels and nerves next met with are different on the two sides:—On the right side come the innominate artery, with the vagus, the cardiac nerves, and the right lymphatic duct. On the left side are the left vagus, the left common carotid artery, the thoracic duct, and the left subclavian artery with the cardiac nerves. Lastly, altogether behind on each side are part of the first intercostal nerve, the cord of the sympathetic, and the superior intercostal vessels.

Partly the same on both sides, and partly not.

Thyroid body consists of two lobes and a cross piece.

The THYROID BODY (fig. 16, [12]) is a soft reddish mass, which is situate opposite the upper part of the trachea. It consists of two lobes, one on each side, which are united by a narrow piece across the front of the windpipe. The connecting piece, about half an inch in depth, is named the *isthmus*, and is placed opposite the second and third rings of the air tube.

Connections and extent of lobes.

Each lobe is somewhat conical in shape, with the smaller end upwards, and is about two inches in length. It is interposed between the windpipe and the sheath of the common carotid artery, and is covered by the sterno-thyroid, sterno-hyoid, and omo-hyoid muscles. The extent of the lobe varies; but usually it reaches as high as the middle of the thyroid cartilage, and as low as the sixth ring of the trachea.

Accessory piece or pyramid.

From the upper part of the thyroid body, and most commonly from the left lobe, a conical piece—*pyramid*, ascends towards the hyoid bone, to which it is connected by a fibrous band. Sometimes this part is attached to the os hyoides by a slip of muscle, the *levator glandulæ thyroideæ* of Sœmmerring.

Weight and size. No duct.

This body is of a brownish red or purple hue, is granular in texture, and weighs from one to two ounces. Its size is larger in the woman than in the man. On cutting into the gland a viscid yellowish fluid escapes. It has not any excretory tube or duct.

No distinct capsule.

Structure. The thyroid body is not provided with a distinct capsule; but it is surrounded by areolar and fine elastic tissues, which project into the substance and divide it into masses.

Consists of vesicles, with a yellow fluid, and special coat.

The substance of the gland consists of spherical or elongated vesicles, which vary in size, some being as large as the head of a small pin, and others only $\frac{1}{800}$th of an inch. These vesicles are simple sacs, distinct from one another, and contain a yellowish fluid with corpuscles. The wall of the vesicles consists of a thin proper membrane, with a nucleated epithelial lining. Fine vessels and

areolar tissue unite together the vesicles into small irregular masses or lobules of the size of the little finger nail.

Blood-vessels, superior, inferior,

The *arteries* of the thyroid body are two on each side—superior and inferior thyroid. The branches of the external carotids (superior thyroid) ramify chiefly on the anterior aspect; while those from the subclavians (inferior thyroid) pierce the under surface of the mass. A very free communication is established between all the vessels; and in the substance of the thyroid body the arteries form a capillary network around the vesicles.

and sometimes lowest thyroid.

Occasionally there is a third thyroid branch (*art. thyroid. ima*) which arises from the innominate artery in the thorax, and ascending in front of the trachea assists in supplying the thyroid body.

Veins. Superior. Inferior, form a plexus on trachea.

The *veins* are large and numerous; they are superior, middle, and inferior thyroid on each side. The first two enter the internal jugular vein (p. 75). The *inferior thyroid vein* issues from the lower part of the thyroid body, and descends on the trachea,—the two forming a plexus on that tube beneath the sterno-thyroid muscles; it enters finally the innominate vein of its own side.

Trachea lies in neck and thorax. Size. Form.

The TRACHEA, or air tube, is continued from the larynx to the thorax, and ends by dividing into two tubes (bronchi), one for each lung. It occupies the middle line of the body, and extends commonly from the fifth cervical to the fourth dorsal vertebra, measuring about four inches and a half in length, and nearly one in breadth. The front of the trachea is rounded in consequence of the existence of firm cartilaginous bands in the anterior wall; but at the posterior aspect the cartilages are absent, and the tube is flat and muscular.

Cervical part is amongst muscles and vessels.

The cervical part of the trachea is very moveable, and has the following relative position to the surrounding parts. Covering it in front are the small muscles reaching from the sternum to the hyoid bone, with the deep cervical fascia: beneath those muscles is the inferior thyroid plexus of veins; and near the larynx is the isthmus of the thyroid body. Behind the tube is the œsophagus, with the recurrent nerves. On each side are the common carotid artery and the thyroid body.

The structure of the trachea is described in Section XVII.

Œsophagus occupies neck and thorax. Length.

The ŒSOPHAGUS, or gullet, reaches from the pharynx to the stomach. It commences, like the trachea, opposite the fifth cervical vertebra, and ends opposite the tenth dorsal vertebra. The tube reaches through part of the neck, and through the whole of the thorax; and occupies the middle line of the body. In length it measures about nine inches.

Position in neck and connections.

In the neck its position is behind the trachea till near the thorax where it projects to the left side of the air tube, and touches the thyroid body and the thoracic duct. Behind the œsophagus is the longus colli muscle. On each side is the common carotid artery, the proximity of the left being greatest because of the projection of the œsophagus towards the same side.

The structure of the œsophagus will be examined in the dissection of the thorax.

Directions. The dissector may learn next the digastric and stylo-hyoid muscles, with the hypo-glossal nerve (p. 75). Afterwards he may take the trunk of the external carotid, with the following branches,—superior thyroid, facial, occipital, posterior auricular, and superficial temporal (p. 77 to 81). Muscles and vessels in anterior triangle.

The dissector is not to examine now the pterygo-maxillary or sub-maxillary regions on the left side because such a proceeding would interfere with the subsequent dissections. Before learning the pharynx he should lay bare, on this side, the middle and inferior ganglia of the sympathetic with their branches. Regions to be omitted.

Dissection. For the display of the two lower ganglia of the sympathetic and their branches, it will be necessary to take away the great blood-vessels by cutting them across at the lower part of the neck, and near the digastric muscle. In removing the vessels, care must be taken of the sympathetic beneath them. Dissection of sympathetic,

The middle ganglion must be sought in the fat and areolar tissue near the inferior thyroid artery; and the inferior one will be seen on the neck of the first rib, after the subclavian artery has been divided. The upper cardiac nerve may be found descending beneath the carotid sheath. viz., middle and lower ganglia.

The upper end of the sternum with its attached clavicle is to be taken away next, by cutting through the middle of the first rib; and the piece of bone is to be put aside for the subsequent examination of the sterno-clavicular articulation. Reserve sternal joint

The *middle* and *inferior cervical ganglia* of the sympathetic nerve are so similar to the corresponding ganglia of the right side, that the same description will suffice (p. 115). Ganglia of sympathetic nerve.

The *cardiac nerves* are three in number on the left as on the right side, viz. superior, middle, and inferior, but they present some differences. Cardiac nerves.

The *superior cardiac nerve* has a similar course in the neck on both sides; but the left in entering the chest lies between and parallel to the carotid and subclavian arteries. Upper.

The *middle cardiac nerve* unites frequently with the next, and passes beneath the subclavian artery to the deep cardiac plexus. Middle.

The *inferior cardiac nerve* is generally a small branch, which enters the thorax conjoined with the preceding, to end in the cardiac plexus. Lower.

Section XI.

DISSECTION OF THE PHARYNX.

The pharynx, or the commencement of the alimentary passage, can be examined only when it has been separated from the back of the head and the spinal column; and it will therefore be necessary to cut through the base of the skull in the manner mentioned below, so as to have the anterior half, with the pharynx connected to it, detached from the posterior half. Directions.

Dissection. The block being removed from beneath the neck, the To detach pharynx,

head is to be placed downwards, so that it may stand on the cut edge of the skull. Next the trachea and œsophagus, together with the vagus and sympathetic nerves, are to be cut near the first rib, and all are to be separated from the spine as high as the basilar process of the occipital bone; and without injuring, on the left side, the vessels and nerves near the skull.

For the division of the skull turn upwards the inner surface of the base, and make the following incisions in the posterior fossa.

cut base of the skull from inside.

On the right side a cut, with the chisel, is to be carried along the line of union of the petrous part of the temporal with the occipital bone. On the left side another cut with the chisel is to be made in the same direction, but through the occipital bone internal to the foramen jugulare and the inferior petrosal sinus: this is to begin rather behind that foramen, and to end opposite the one on the

Saw the side of skull,

other side. The skull is to be sawn through vertically on the left side close behind the mastoid part of the temporal bone, so that the incision shall meet the outer end of the cut made with the chisel.

and chisel through the base,

Finally placing the skull again upside down, let the student chisel through the basilar process of the occipital bone between the attachments of the pharynx and the muscles of the spinal column, the

then cut soft parts.

instrument being directed backwards. The base of the skull is now divided into two parts (one having the pharynx attached to it, the other articulating with the spine), which can be readily separated with a scalpel.

Preserve piece of spine.

The spinal column with the piece of the occipital bone connected with it should be set aside, and kept for after examination.

Fasten pharynx.

Dissection of the pharynx (fig. 28). Let the student take the anterior part of the divided skull, and, after moderately filling the pharynx with tow, fasten it with hooks on a block, so that the œsophagus may be pendent and towards him.

Dissect nerves on left side,

On the left side of the pharynx a different view, from that of the right side, may be obtained of the cranial and sympathetic nerves near the skull (p. 109), when some loose areolar tissue, and the styloid process with its muscles, have been removed: if the lower ends of the nerves are fixed with pieces of thread, a more satisfactory examination can be made of them.

then muscles, viz.,

Afterwards the dissector may proceed to remove the fascia from the constrictor muscles of the right side (fig. 28), in the direction of the fibres,—these radiating from the side to the middle line.

lower and middle constrictor,

The margins of the two lower constrictor muscles (middle and inferior) are to be defined. Beneath the lower one near the larynx, will be found the recurrent nerve with vessels; whilst intervening between the middle and superior, are the stylo-pharyngeus muscle and the glosso-pharyngeal nerve.

upper constrictor.

To see the attachment of the superior constrictor to the lower jaw and the pterygo-maxillary ligament, it will be necessary to cut through the internal pterygoid muscle of the right side. Above the upper fibres of this constrictor, and near the base of the skull, are two small muscles of the palate (F and H) entering the pharynx:—one,

—tensor palati, lies between the internal pterygoid plate and muscle; and the other,—levator palati, is farther in, and larger.

The PHARYNX is situate behind the nose, mouth, and larynx. Its extent is from the base of the skull to the cricoid cartilage of the larynx, where it ends in the œsophagus. In form it is somewhat conical, with the dilated part upwards; and in length it measures from five to six inches. Pharynx. Extent, form, length.

The tube of the pharynx is incomplete in front, where it communicates with the cavities above mentioned, but is quite closed behind. On each side of it are placed the trunks of the carotid arteries, with the internal jugular vein, and the accompanying cranial and sympathetic nerves. Behind it is the spinal column, covered by muscles, viz. longus colli and rectus capitis anticus major. Is an incomplete bag. Connections.

In front the pharynx is united to the larynx, the hyoid bone, and the tongue, and to the bony framework of the nasal cavity; but behind it is unattached, and is formed chiefly of thin, fleshy strata. In the posterior wall are contained elevator and constrictor muscles; and at the upper end the bag is further completed by an aponeurotic expansion which fixes it to the base of the skull. The whole is lined by mucous membrane. Attachments. Construction.

The *aponeurosis* of attachment is seen at the upper part of the pharynx, where the muscular fibres are absent, to connect the tube to the base of the skull, and to complete the posterior boundary. Superiorly it is fixed to the basilar process of the occipital, and the petrous part of the temporal bone, as well as to the cartilage between the two; but inferiorly it becomes thin, and extends between the muscular and mucous strata. On this membrane some of the fibres of the constrictor muscles terminate. Aponeurosis of pharynx.

The CONSTRICTORS are three thin muscles, which are arranged like scales, the lower partly overlaying the middle, and the middle the upper. Constrictors

The *inferior constrictor* (fig. 28, A), the most superficial and lowest, *arises* from the side of the cricoid cartilage; from the oblique line and upper and lower borders of the thyroid cartilage, and from the surface of the latter behind the oblique line. The origin is small when compared with the insertion, for the fibres are directed backwards, radiating, and are *inserted* into a *raphé* along the middle line, where the muscles of opposite sides meet. Lower muscle arises from larynx and ends in the middle line.

The outer surface of the muscle is in contact with the sheath of the carotid artery, and with the muscles covering the spinal column. The lower border is straight, and is continuous with the fibres of the œsophagus; whilst the upper border overlaps the fibres of the middle constrictor (B). The recurrent nerve and vessels (5) enter beneath the lower border. Parts in contact with it.

The *middle constrictor* (fig. 28, B), has nearly the same shape as the preceding, that is to say, it is narrowed in front and expanded behind. Its fibres *arise* from the great cornu of the os hyoides, from the small cornu of the same bone, and from the stylo-hyoid ligament. From this origin the fibres radiate, and are blended along the middle line with the opposite muscle. Middle constrictor. origin from hyoid bone.

Connections.

The surfaces have connections similar to those of the preceding constrictor. The upper border is separated from the superior constrictor by the stylo-pharyngeus muscle D, and ends on the aponeu-

Fig. 28.*

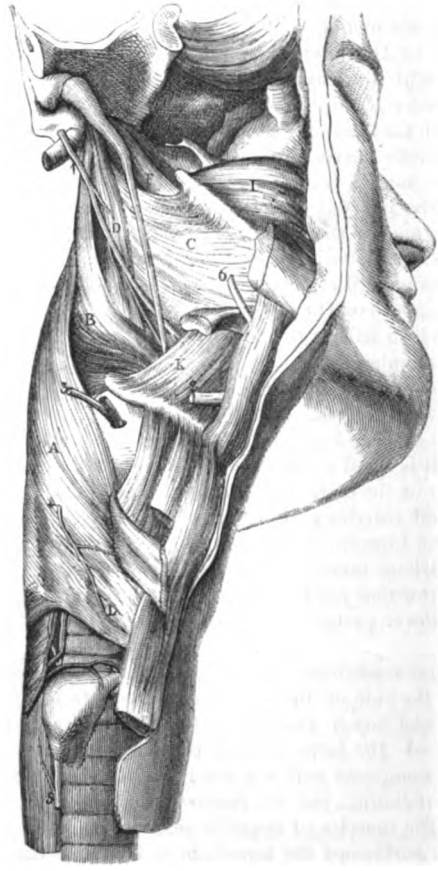

rosis of the pharynx, about an inch from the base of the skull. The lower border descends beneath the inferior constrictor ; and opposite the interval between the two is the upper laryngeal nerve (3).

Upper constrictor.

The *superior constrictor* (fig. 28, C) is the least strong of the three

* External view of the pharynx (Illustrations of Dissections). *Muscles :* A. Inferior constrictor. B. Middle constrictor. C. Upper constrictor. D. Stylo-pharyngeus. F, Levator palati. H. Tensor palati. I. Buccinator. K. Hyo-glossus. *Nerves :* 1. Glosso-pharyngeal. 2. Hypo-Glossal. 3. Superior laryngeal. 4. External laryngeal. 5. Recurrent laryngeal. 6. Gustatory nerve.

muscles, and wants the usual triangular form. Its *origin* is extensive, and is connected successively, from above down, with the inner surface of the internal pterygoid plate (the lower third or less), with the pterygo-maxillary ligament, with the posterior part of the mylo-hyoid ridge of the lower jaw, and with the mucous membrane of the mouth and the side of the tongue. The fleshy fibres pass backwards, and are *inserted* on the aponeurosis of the pharynx, as well as into a *raphé* along the middle line. Origin from head, jaw, and tongue. Insertion behind, as the others.

The parts in contact externally with this muscle are, the deep vessels and nerves of the neck; and internally it is lined by the aponeurosis and the mucous membrane. The upper border consists of arched fibres which are directed backwards from the pterygoid plate; and above it the levator palati muscle F is seen. The lower border is overlaid by the middle constrictor muscle. The attachment to the pterygo-maxillary ligament corresponds with the origin of the buccinator muscle I. Contiguous parts.

Action of constrictors. The muscles of both sides contracting at the same time will diminish the size of the pharynx; and as the anterior attachments of the lower muscles are nearer together than those of the upper, the tube will be contracted more behind the larynx than near the head. Use of constrictors,

In swallowing the morsel is seized first by the middle constrictor, and is delivered over to the inferior, by which it is conveyed to the œsophagus: both muscles act involuntarily. By the contraction of the upper muscle the space above the mouth will be narrowed, so that the soft palate being raised, the upper portion of the pharyngeal space can be shut off from the lower. in swallowing.

Dissection (fig. 29). Open the pharynx by an incision along its middle, and, after removing the tow from the interior, keep it open with hooks: a better view of the cavity will be obtained by partly dividing the occipital attachment on each side. The mucous membrane is to be carefully removed below the dilated extremity of the Eustachian tube on the right side, for the purpose of finding some pale muscular fibres, salpingo-pharyngeus C, which descend from it. Dissection.

The ELEVATORS of the pharynx are two in number on each side—an external (stylo-pharyngeus), and an internal (salpingo-pharyngeus). Elevators of pharynx.

The *stylo-pharyngeus* (external elevator) may be read again with the pharynx. Its description is given in p. 102. Stylo-pharyngeus.

Salpingo-pharyngeus, C (internal elevator). This little band is fixed by tendon to the lower border of the cartilage of the Eustachian tube near the orifice. Its fleshy fibres end below by joining those of the palato-pharyngeus Q. If the pharynx is not tolerably fresh the muscle may not be visible. Salpingo-pharyngeus. Attachments.

Action. This thin muscle elevates the upper and lateral part of the pharynx above the spot where the large external elevator enters the wall: but it is probably used chiefly in opening the Eustachian tube in swallowing. Use.

The *interior of the pharynx* (fig. 29) is wider from side to side than from before back, and its greatest width is opposite the hyoid Interior of pharynx.

bone ; from that spot it diminishes both upwards and downwards, but much more rapidly in the latter than in the former direction. Through the part of the passage above the mouth the air moves in respiration ; whilst through that below the mouth both air and food are transmitted—the air passing to the aperture of the wind-pipe, and the food to the œsophagus. In it the following objects are to be noticed.

Objects to be noted.

At the top are situate the posterior apertures, G, of the nasal cavity, which are separated by the septum nasi ; and below them hangs the soft palate, partly closing the cavity of the mouth. By the side of each nasal aperture is the trumpet-shaped end of the Eustachian tube, F.

Below the soft palate, the opening into the mouth—isthmus faucium, H, is to be recognised ; and on each side of this is the tonsil, K, which is placed in a hollow between two prominences named pillars of the soft palate,—the one, I, proceeding from the soft palate to the side of the tongue, and the other, L, from the palate to the side of the pharynx.

Next in order, below the mouth, comes the aperture of the larynx, N ; and close in front of it is the epiglottis, or the valve which assists to close that opening during deglutition. Lowest of all is the opening, O, from the pharynx into the œsophagus.

Seven apertures, viz.,

The *apertures* into the pharynx are seven in number, and have the following position and boundaries :—

Posterior naris.

The posterior *openings* of the *nasal fossæ*, G, are oval in form, and measure about an inch from above down, but only half an inch across. Each is constructed in the dried skull by the sphenoid and palate bones above, and by the palate below ; by the vomer inside, and by the internal pterygoid plate outside. It is lined by mucous membrane.

Eustachian tube ;

The *Eustachian tube*, F, is a canal, partly osseous, partly cartilaginous, by which the tympanic cavity of the ear communicates with the external air.

cartilaginous part

If the mucous membrane be removed from the tube on the right side, the cartilaginous part appears to be nearly an inch long. It is narrow superiorly, where it is fixed to the margins of a groove between the petrous part of the temporal and the sphenoid bone : but it increases in width as it is directed downwards to the pharynx, and ends by a wide aperture inside the internal pterygoid plate, on a level with the inferior meatus. Its opening in the pharynx is oval in form ; and the inner side, which is larger than the outer, projects forwards, giving rise to a trumpet-shaped mouth.

has a wide opening ;

is a bent piece of cartilage.

This part of the tube is constructed by a triangular piece of cartilage, whose margins are bent downwards so as to enclose a narrow space ; but at the under aspect the cartilage is deficient, and the wall is formed by fibrous membrane. Closely united to the pterygoid plate, the tube is covered by the mucous membrane ; and through it the mucous lining of the cavity of the tympanum is continuous with that of the pharynx.

Mucous membrane covers and lines it.

Fauces.

The space included between the root of the tongue and the arches

of the soft palate on opposite sides is called the *fauces*. It is wider below than above ; and on each side lies the tonsil.

The *isthmus faucium*, H, is the narrowed aperture of communication between the mouth and the pharynx, whose size is altered by Opening of the fauces.

Fig. 29.*

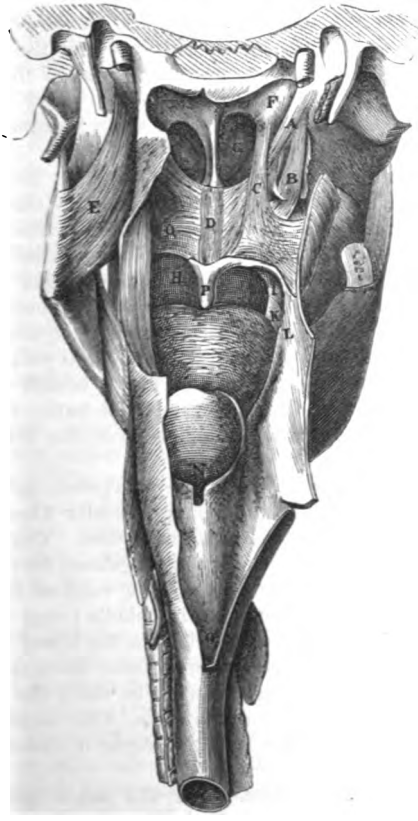

the elevated or pendent position of the soft palate. Laterally it is bounded by the anterior arches of the soft palate, which are named *pillars* of the *fauces*.

The *aperture of* the *larynx*, N, is wide in front, where it is bounded by the epiglottis, and pointed behind between the arytænoid carti- Upper opening of larynx.

* Internal view of the pharynx (Illustrations of Dissections). Muscles of the palate, and named parts. A. Levator palati. B. Tensor palati. C. Salpingo-pharyngeus. D. Azygos uvulæ. E. Internal pterygoid muscle. F. End of the Eustachian tube. G. Posterior naris. H. Mouth cavity. I. Anterior pillar of the fauces. K. Apertures of the tonsil. L. Posterior pillar of the fauces. N. Opening of the larynx. O. Opening of the œsophagus. P. Uvula. Q. Superficial part of Palato-pharyngeus.

lages. The sides are sloped from before back, and are formed by folds of the mucous membrane extending between the arytænoid cartilages and the epiglottis. Posteriorly it is limited by the cornicula laryngis, and by the arytænoideus muscle covered by mucous membrane. During respiration this aperture is unobstructed, but in the act of deglutition it is closed by the epiglottis.

Beginning of œsophagus.

The *opening into the œsophagus*, O, is the narrowest part of the pharynx, and is opposite the cricoid cartilage and the fifth cervical vertebra. At this spot the mucous membrane in the œsophagus becomes paler than in the pharynx; and the point at which the pharynx ends is marked externally by a slight contraction, and by a change in the direction of the muscular fibres.

Soft palate at back of mouth;

The SOFT PALATE, Q (velum pendulum palati) is a moveable structure between the mouth and the pharynx, which can either close the opening of the mouth, or cut off the passage to the nose, according as it is depressed or elevated. In the usual position of the soft palate (the state of relaxation) the anterior surface is somewhat curved, and is continuous with the roof of the mouth, whilst the opposite surface is convex and turned to the pharynx. The upper border is fixed to the posterior margin of the hard palate; and each lateral part joins the pharynx. The lower border is free, and presents in the centre a conical pendulous part—the *uvula*, P. Along its middle is a slight ridge, indicative of the original separation into two halves.

surfaces,

borders;

from it hangs uvula.

Arches or pillars

Springing from the lower part of the soft palate, near the uvula, are two folds on each side, containing muscular fibres, which are directed downwards on the sides of the fauces. These are named *arches* or *pillars* of the *palate*, and are distinguished from one another by their relative position. The *anterior*, I, reaches from the fore part to the side of the tongue near the middle; and the *posterior*, L, longer than the other, is continued from the lower border to the side of the pharynx. As they diverge from their origin to their termination, they limit a triangular space in which the tonsil lies.

anterior,

posterior.

Constituents of velum.

The velum consists of an aponeurosis, with muscles, vessels, nerves, and mucous glands; and the whole is enveloped by the mucous membrane.

Dissect

Dissection. Some of the muscles of the palate are readily displayed, but others require care in their dissection.

levator and tensor on right half.

On the right side the two principal muscles of the soft palate—the elevator and tensor, are very plain. These have been partly dissected on the right side; but to follow them to their termination, let the upper attachment of the pharynx on the same side, and the part of the superior constrictor which arises from the internal pterygoid plate, be cut through. The levator will be fully laid bare by the removal of the mucous membrane, and a few muscular fibres covering its lower end. The tendon of the tensor palati should be followed round the hamular process of the pterygoid plate; and its situation in the palate beneath the levator should be made evident. The position of the Eustachian tube with respect to those muscles should be ascertained.

On the left side, the mucous membrane is to be raised with great care from the posterior surface of the palate, to obtain a view of the superficial muscular fibres. Immediately beneath the mucous covering are some fine transverse fibres of the palato-pharyngeus muscle; and beneath them, in the middle line, are the longitudinal fibres of the azygos uvulæ. A deeper set of fibres of the palato-pharyngeus is to be followed, on the right side, beneath the levator and azygos muscles. On left palato-pharyngeus, azygos uvulæ,

The student should remove next the mucous membrane from the muscular fibres contained in the arches of the palate, and should follow these upwards and downwards. In order to see them in the anterior fold, it will be necessary to take the membrane from the anterior surface of the palate. If the part is not tolerably fresh, some of the paler fibres may not be visible. and palato-glossus.

Aponeurosis of the soft palate. Giving strength to the velum is a thin but firm aponeurosis, which is attached to the hard palate. This membrane becomes thinner as it descends in the velum; and it is joined by the tendon of the tensor palati muscle. Aponeuro of palate.

The MUSCLES of the soft palate are four on each side,—an elevator and tensor; with the palato-glossus and palato-pharyngeus, which act as depressors. In addition there is a small median azygos muscle. Nine muscles in it.

The LEVATOR PALATI (fig. 29, [A]) is a thick, roundish muscle, which is partly situate outside the pharynx. It *arises* from the under surface of the apex of the petrous portion of the temporal bone (fig. 30, [3]), and from the inner and hinder part of the cartilage of the Eustachian tube. The fibres enter the pharynx above the superior constrictor, and then spread out in the soft palate, where they join along the middle line with those of the muscle of the opposite side. Elevator muscle arises outside pharynx, and is lost in velum.

Outside the pharynx this muscle rests against the Eustachian tube. In the palate it forms a stratum that reaches the whole depth of that structure, and is embraced by two planes of fibres of the palato-pharyngeus ([4]). Connections.

Action. It tilts backwards the free edge of the soft palate towards the pharynx so as to enlarge the isthmus faucium, and to shut off with the contracted pharynx the nose openings. In swallowing the palate is raised, and is arched over the bolus passing from the mouth to the pharynx. For its action on the Eustachian tube, see Tensor palati. Use on palate, on tube.

The TENSOR vel CIRCUMFLEXUS PALATI (fig. 29, [B]) arises like the preceding outside the pharynx, and is a thin riband-like band, situate between the internal pterygoid plate and muscle. About one inch and a half wide at its origin, it is attached to the slight depression (scaphoid fossa) at the root of the internal pterygoid plate, to the outer and fore part of the Eustachian tube, and still farther out to the spinous process of the sphenoid, and the vaginal (tympanic) process of the temporal bone. Inferiorly the fleshy fibres end in a tendon which, entering the pharynx between the attachments of the buccinator muscle, is reflected round the Tensor muscle arises outside pharynx,

turns around hamular process

hamular process (fig. 30, 2) ; and is *inserted* into about one third of an inch of the posterior border of the palate, viz. from the central spine to a projecting point; and blends inferiorly with the aponeurosis of the velum.

is deeper than the other.

As the tendon winds round the bone, it is thrown into folds; and between the two is a bursa. In the soft palate it lies beneath the

Fig. 30.*

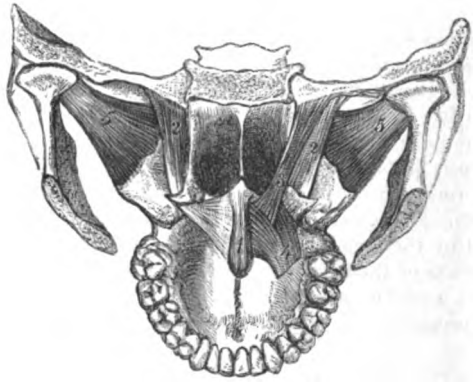

levator muscle. The Eustachian tube is directed inwards between this muscle and the preceding.

Use in palate,

Action. Acting from the skull the muscle will fix and make tense the lateral part of the soft palate; but its movements will be very limited, seeing that the tendon is inserted partly into the palate bone.

on tube.

If the soft palate is fixed by the depressor muscles, the levator and tensor, and the salpingo-pharyngeus, taking their fixed points below, open the Eustachian tube in swallowing.

Palato-glossus.

The PALATO-GLOSSUS MUSCLE (constrictor isthmi faucium) is a small, pale band of fibres, which is contained in the anterior arch, 1,

Attachments.

of the soft palate. It is connected inferiorly with the lateral surface and the dorsum of the tongue ; from this spot the fibres ascend before the tonsil to the anterior aspect of the soft palate, where they form a thin muscular stratum, and join those of the fellow muscle along the middle line.

Connections.

At its origin the muscle is blended with the glossal muscles, and at its insertion it is placed before the tensor palati.

Use:

Action. The palato-glossus narrows the isthmus of the fauces ; the muscles of opposite sides moving inwards towards each other, and separating from the mouth the morsel to be swallowed.

tongue fixed.

When the tongue is fixed the muscle will render tense and draw down the soft palate.

Palato-pha-

The PALATO-PHARYNGEUS is much larger in size than the preceding,

* 1. Azygos uvulæ. 2. Tensor palati. 3. Levator palati. 4. Palato-pharyngeus—upper end. 5. External pterygoid.

and gives rise to the eminence of the posterior pillar, L, of the soft palate. The muscle is attached below to the posterior border of the thyroid cartilage, some fibres blending with the contiguous portion of the pharynx; and it decussates across the middle line with corresponding fibres of the muscle of the opposite side (Merkel)* Ascending thence behind the tonsil, the fibres enter the side of the palate, and separate into layers (fig. 30, 4). The posterior, thin and in contact with the mucous membrane, joins at the middle line a like offset of its fellow. The deeper or anterior stratum, much the strongest, enters the substance of the palate between the levator and tensor, and joins at the middle line the corresponding part of the opposite muscle, whilst some of the upper fibres end on the aponeurosis of the palate.

ryngeus, in pillar of soft palate. Attachments. Strata in palate.

In the palate the muscle encloses the levator palati and azygos uvulæ between its two strata.

Action. Taking its fixed point at the thyroid cartilage the muscle depresses and makes tense the soft palate.

Use: on palate,

During the act of swallowing both muscles move back the lower edge of the velum towards the pharynx; and approaching each other form an oblique plane for the direction of the food: in that state the uvula lies in the interval between the two.

in swallowing.

The AZYGOS UVULÆ (fig. 29 D) is situate along the middle line of the velum near the posterior surface. The muscle consists of two narrow slips of pale fibres, which *arise* from the spine at the posterior border of the hard palate, or from the contiguous aponeurosis, and end inferiorly in the tip of the uvula. Behind this muscle, separating it from the mucous membrane, is the thin stratum of the palato-pharyngeus.

Azygos muscle is single along middle; attachments.

Action. Its fibres elevate the uvula, shortening the mid-part of the soft palate, and direct that process backwards.

Use.

The *tonsil*, K, is a collection of follicular capsules resembling those on the dorsum linguæ, which is placed close above the base of the tongue, and between the arches of the soft palate. Each is roundish in shape, but variable in size; and apertures are apparent on its surface. Externally the tonsil is situate opposite the superior constrictor muscle and the angle of the lower jaw; and when enlarged it may press against the internal carotid blood-vessel.

Tonsil is between pillars of palate.

The apertures on the surface lead to rounded terminal recesses or hollows which are lined by mucous membrane. Around each recess is a ring of small closed capsules, which are seated in the tissue beneath the mucous membrane, and are filled with a grayish substance containing cells and nuclear-looking bodies. No openings from the capsules are to be recognised in the recesses.

Formed of closed capsules.

Its *arteries* are numerous and are derived from the facial, lingual, ascending pharyngeal, and internal maxillary branches of the external carotid. Its *veins* have a plexiform arrangement on the outer

Vessels.

* Dr. Merkel, in the work before referred to, states that this muscle has no firm fixed attachment below, and that it ends altogether in the wall of the pharynx, decussating with the muscle of the opposite side. This assertion does not accord with my experience.

Nerves. side. *Nerves* are furnished to it from the fifth and glosso-pharyngeal nerves.

Mucous membrane of pharynx The *mucous membrane of the pharynx* is continuous anteriorly with the lining of the mouth, nose, and larynx. Covering the soft palate and its numerous small glands (palatine), the membrane is continued to the tonsils on each side, and is prolonged by the Eustachian tube to the tympanum. In front of each arytænoid cartilage it encloses a mass of muciparous glands (arytænoid). Inferiorly, it is continued by the œsophagus to the stomach.

superiorly has columnar, inferiorly scaly epithelium. The mucous membrane is provided with more glands in the upper, than in the lower part of the pharynx ; and its character, near the different apertures, resembles that of the membrane lining the cavities communicating with the pharynx. Its epithelium is scaly below the nares (Henle) ; but is columnar and ciliated above that spot, where only the air is transmitted.

Beginning of œsophagus. *Beginning of the œsophagus.* This tube is much smaller than the pharynx, and the walls are flaccid. For its commencement, and its connections in the neck, see p. 120.

Formed of two layers; outer or longitudinal, The gullet consists of two layers of muscular fibres, with a lining of mucous membrane. The *external layer*, is formed of longitudinal fibres, which begin opposite the cricoid cartilage by three bundles, anterior and two lateral ; the former is attached to the ridge at the back of the cartilage, and the others join the inferior constrictor.

and inner or circular. The *internal layer*, on the other hand, is formed of circular fibres, which are continuous with those of the inferior constrictor. The structure of the œsophagus is described more fully in the dissection of the thorax.

Section XII.

CAVITY OF THE MOUTH.

The cheeks, the lips, and the teeth, are to be examined with the mouth, as all may be considered accessory parts.

Mouth. The Mouth. The cavity of the mouth is situate below that of the nose, and extends from the lips in front to the isthmus of the

Situation, fauces behind. Its boundaries are partly osseous and partly muscular, and its size depends upon the position of the lower jaw

form, bone. When the lower jaw is moderately removed from the upper the mouth is an oval cavity with the following boundaries. The

and boundaries. *roof*, concave, is constituted by the hard and soft palate, and is limited anteriorly by the arch of the teeth. In the *floor* is the tongue, bounded by the arch of the lower teeth ; and beneath the tip of that body is the frænum linguæ, with the sublingual gland on each side. Each *lateral boundary* consists of the cheek and the ramus of the lower jaw ; and in it, near the second molar tooth in the upper jaw, is the opening of the parotid duct. The anterior opening of the mouth is bounded by the lips ; and the posterior corresponds with the anterior pillars of the soft palate.

The *mucous membrane* is less sensitive on the hard than the soft boundaries of the mouth; it lines the interior of the cavity, and is reflected over the tongue. Anteriorly it is continuous with the tegument, and posteriorly with the lining of the pharynx. The epithelium covering the membrane is of the scaly variety. Lining of the mouth, epithelium,

Between each lip and the front of the corresponding jaw the membrane forms a small fold—frænulum. On the bony part of the roof it blends with the dense tissue covering the vessels and nerves. On the soft palate it is smooth, and thinner; and along the middle of the roof is a ridge which ends in front in a small papilla. In the floor of the mouth the membrane forms the frænum linguæ beneath the tip of the tongue, and sends tubes into the openings of the Whartonian and sublingual ducts; whilst on each side of the frænum it is raised into a ridge by the sublingual gland. On the interior of the cheek and lips the mucous lining is smooth, and is separated from the muscles by small buccal and labial glands. differs in parts, on roof, floor, cheek, and lips.

Over the whole cavity, but especially on the lips, are papillæ for the purpose of touch. Papillæ.

The CHEEK extends from the commissure of the lips to the ramus of the lower jaw, and is attached above and below to the alveolar process of the jaw on the outer aspect. The chief constituent of the cheek is the fleshy part of the buccinator muscle, on the inner surface of this is the mucous membrane; and on the outer the integuments, with some muscles, vessels, and nerves. The parotid duct perforates the cheek near the second molar tooth of the upper jaw. Cheek; extent and structure.

The LIPS surround the opening of the mouth; they consist chiefly of the fleshy part of the orbicularis oris muscle, covered externally by integument, and internally by mucous membrane. The lower lip is the larger and more moveable of the two. Between the muscular structure and the mucous covering lie the labial glands; and in the substance of each lip, nearer the inner than the outer surface, and at the line of junction of the two portions of the orbicularis, is placed the arch of the coronary artery. Lips, formed by orbicularis; contains artery.

TEETH. In the adult there are sixteen teeth in the jaw, which are set in the alveolar borders in the form of an arch, and are surrounded by the gums. Each dental arch has its convexity turned forwards; and, commonly, the arch in the maxilla overhangs that in the mandible when the jaws are in contact. The teeth are similar in the half of each jaw, and have received the following names:—the most anterior two are incisors, and the one next behind is the canine tooth; two, still farther back, are the bicuspids; and the last three are molar teeth. Moreover, the last molar tooth has been called also "dens sapientiæ," from the late period of its appearance. The names applied to the teeth indicate very nearly the part they perform in mastication; thus the incisor and canine teeth act as dividers of the food, whilst the bicuspid and molar teeth serve to grind the aliment. Teeth, number and arrangement in jaw; different kinds. Use in mastication.

The several parts of the teeth, viz. the crown, fang, and neck; Fuller notice elsewhere.

the general and special characters of the different groups of teeth; and the structure of them must be referred to in some treatise on the anatomy of the textures.

SECTION XIII.

DISSECTION OF THE NOSE.

Directions. To obtain a view of the interior of the nose, it will be necessary to make a vertical longitudinal section through the nasal cavity. Whilst the student is examining the boundaries of the nose he will derive advantage from the use of a vertical section of a dried nasal cavity.

Dissection. *Dissection.* Before sawing the bone, the loose part of the lower jaw on the right side should be taken away; further, the tongue, hyoid bone, and larynx, all united, may be detached from the opposite half of the lower jaw, and laid aside till the dissector is ready to use them.

Cut through the bone with saw. On the right side of the middle line saw through the frontal and nasal bones, the cribriform plate of the ethmoid, and part of the body of the sphenoid bone, without letting the saw descend into the nasal cavity.

Next the roof of the mouth is to be turned upwards, and the soft parts are to be divided on the right of the median line opposite the cut in the roof of the nose. The saw is then to be carried through the floor of the nose and the body of the sphenoid bone in such a line as to join the incision above.

The piece of the skull is now separated into two parts, right and left; the right half will serve for the examination of the meatuses, and the left will show the septum nasi, after the mucous membrane has been removed.

Situation of nose. The CAVITY OF THE NOSE is placed in the centre of the bones of the face, being situate above the mouth, below the cranium, and

Division into two. between the orbits. This space is divided into two halves—nasal fossæ,—by a vertical partition.

Form. Each fossa is larger below than above; and is flattened in form, so that the measurement from before back or above down exceeds

Openings. much that from within out. It communicates with both the face and the pharynx by apertures named nares; and has also apertures of communication with the sinuses in the surrounding bones, viz. frontal, ethmoid, sphenoid, and superior maxillary. The student has to examine in each fossa a roof and floor, an inner and outer wall, and an anterior and posterior opening.

Roof. The *roof* is somewhat arched, and is formed by the cribriform plate of the ethmoid bone in the centre; by the frontal and nasal bones, and the cartilages in front; and by the body of the sphenoid, the sphenoidal spongy bone, and the os palati, at the posterior part. In the dried skull many apertures exist in it; most are in the

ethmoid bone for the branches of the olfactory nerve with vessels, and one for the nasal nerve and vessels ; in the front of the body of the sphenoid is the opening of its sinus.

The *floor* is slightly hollowed from side to side, and in it are the palate and superior maxillary bones—their palate processes. Near the front in the dry skull is the incisor foramen leading to the anterior palatine fossa. Floor.

The *inner boundary* (septum nasi) is partly osseous and partly cartilaginous. The osseous part is constructed by the vomer, by the perpendicular plate of the ethmoid bone, and by those parts of the frontal and nasal with which this last bone articulates. The irregular space in front in the prepared skull is filled in the recent state by the *triangular cartilage of the septum*, which forms part of the partition between the nostrils, and supports the cartilages of the anterior aperture. Fixed between the vomer, the ethmoid plate, and the nasal bones, this cartilage rests anteriorly on the median ridge between the superior maxillæ, and projects even between the cartilages of each nostril. The septum nasi is commonly bent to one side. Inner boundary partly osseous, partly cartilaginous.

The *outer boundary* has the greatest extent and the most irregular surface. Six bones enter into its formation, and they come in the following order from before backwards :—the nasal and superior maxillary : the small os unguis with the lateral mass of the ethmoid bone : and posteriorly the ascending part of the palate bone, with the internal pterygoid plate of the sphenoid bone : of these, the nasal, ungual, and ethmoidal reach only about half way from roof to floor, whilst the others extend the whole depth. Altogether in front of the bones, the lateral cartilages may be said to construct part of this boundary. Outer boundary, formed of many bones,

On this wall are three convoluted osseous pieces, named *spongy* or *turbinate bones* (fig. 31), which project into the cavity :—the two upper (1) and (2), are processes of the ethmoid, but the lower one (3), is a separate bone—the inferior spongy. The spongy bones are confined to a certain portion of the outer wall, and their extent would be limited by a line continued nearly vertically upwards to the roof of the cavity from both the front and back of the hard palate. Between each turbinate bone and the wall of the nose is a longitudinal hollow or meatus; and into these hollows the nasal duct and the sinuses of the surrounding bones open. is irregular on surface ; extent of spongy bones ; presents hollows.

The *meatuses* are the spaces arched over by the spongy bones; and as the bones are limited to a certain part of the outer wall, so are the spaces beneath them. Meatuses.

The *upper* one (fig. 31, 6) is the smallest and straightest of the three meatuses, and occupies the posterior half of the space included by the vertical lines before mentioned. Into it the posterior ethmoidal sinuses open at the front ; and at its posterior end, in the dried bone, is the spheno-palatine foramen by which nerves and vessels enter the nose. Upper meatus.

The *middle meatus* (fig. 31, 7) is longer than the preceding [illegible] curved upwards in front, and reaches all across the space [illegible]

to on the outer wall. Anteriorly it communicates by a funnel-shaped passage (infundibulum) with the frontal sinus and the anterior ethmoidal cells ; and near its middle is a small aperture, which leads into the hollow of the upper jaw.

Lower meatus.

The *inferior meatus* (fig. 31, [8]) is straighter than the middle one, and rather exceeds the width of the limited space on the outer wall ;

Fig. 31.*

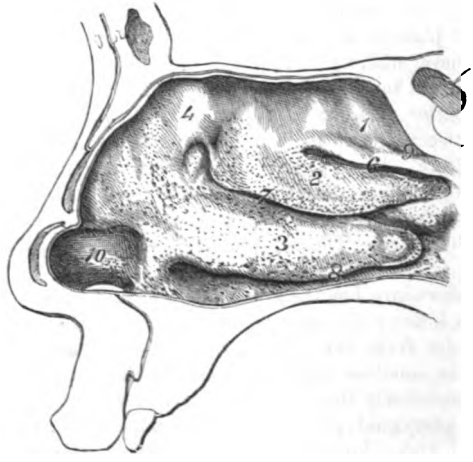

and when the bone is clothed by the mucous membrane it extends still farther forwards. In its front is the opening of the ductus ad nasum.

Fourth meatus.

Occasionally there is a small fourth or rudimentary meatus above the rest (fig. 31, [9]), which communicates with a posterior ethmoidal cell.

Nares.

The *nares*. In the recent condition of the nose each fossa has a distinct anterior opening in the face, and another in the pharynx ; but in the skeleton there is only one common opening in front for both sides. These apertures and the boundaries, have been before described (pp. 30 and 126).

Mucous lining of the nose.

The *mucous lining* of the nasal fossa is called the pituitary or Schneiderian membrane ; and from its blending with the periosteum it acquires much strength. It is continuous with the integument at the nostril, and with the membrane lining the pharynx through the posterior opening : moreover, it is also continuous with the mucous membrane of the eyeball, and with that of the different sinuses, viz., frontal, ethmoidal, sphenoidal, and maxillary.

Some foramina closed,

The foramina in the dry bones, which transmit nerves and vessels,

* Spongy bones and meatuses of the nasal cavity. 1. Upper spongy bone. 2. Middle spongy bone. 3. Inferior spongy bone. 4. Square part of the ethmoid bone. 6. Upper meatus. 7. Middle meatus. 8. Lower meatus. 9. Rudimentary fourth meatus. 10. Vestibule of the nasal cavity. The woodcut shows the apertures of the glands of the nose.

are entirely closed by the membrane, viz., incisor, the holes in the cribriform plate, spheno-palatine, and the foramen for the nasal nerve and vessels; but the apertures that lead to the sinuses and the orbit are only somewhat diminished by the lining they receive. The membrane is stretched over the opening of the ductus ad nasum, forming a flap or valve to close the aperture.

others diminished by it.

The characters of the membrane in the lower or respiratory portion of the nose differ greatly from those of the same layer in the olfactorial region near the roof.

Characters

In the lower region of the nose, through which the air passes to the lungs, the membrane is thick, and closely united to the subjacent periosteum and perichondrium; and on the margins of the two inferior spongy bones it is projected somewhat by the large submucous vessels, so as to increase the extent of surface. In the canals and sinuses it is very thin. Near the nostril it is furnished with papillæ, and small hairs (vibrissæ).

in lower part of nose, on bones and in sinuses.

The surface is covered by the apertures of branched mucous glands, which are in greatest abundance, and of largest size, about the middle and posterior parts of the nasal fossa. In this lower region of the nose, and in the sinuses, the epithelium is of the columnar ciliated kind; but it becomes laminated or scaly in the dilatation or vestibule inside the nostril (fig. 31, [10]).

Apertures of glands; and epithelium.

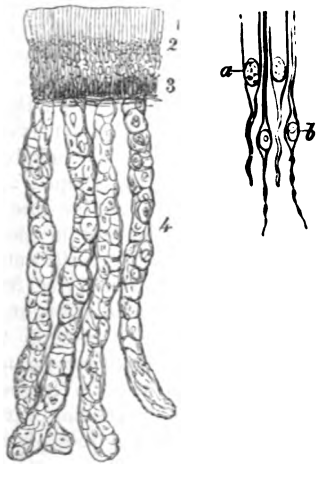

Fig. 32.*

The *olfactory region* (fig. 32) is situate at the top of the nasal cavity, and is confined to the surface of the roof formed by the cribriform plate of the ethmoid; to a portion of the outer wall constructed by the lateral mass of the ethmoid bone: and to a corresponding extent of the septum, viz., about one third.

Olfactory region. Extent.

The mucous membrane in the olfactory region receives the olfactory nerve, and is therefore the seat of the sense of smell. It differs much from that in the lower portion of the nose, for it is less strong and vascular; and is of a yellowish colour, which is due to pigment in the epithelium and the glands.

Mucous membrane.

The epithelium (fig. 32 A) is thicker but softer here than lower

Epithelium.

* Magnified vertical section of the mucous membrane of the nose (altered from Henle).

A. 1. Columnar epithelium at the free surface. 2. Granular or middle layer of the same. 3. Deepest layer of elongated cells placed vertically. 4. Secreting tubular glands.

B. *a*. Pieces of the columnar epithelium greatly enlarged. *b*. Olfactorial cells amongst the epithelium particles.

in the cavity, and it is columnar on the surface, but not ciliated. Beneath the surface layer are strata of granules and ovalish cells (z), amongst which sink the pointed or attached ends of the pieces of epithelium.

Olfactorial cells. Around the pieces of the columnar epithelium stand numerous bodies named *olfactorial cells* by Schultze (fig. 32 B. b). They consist of small spindle-shaped nucleated cells, with a rounded filament prolonged from each end towards the attached and free surfaces of the mucous membrane: that to the free surface, the larger, ends on a level with the pieces of the columnar epithelium. But the connections of the deeper threads or processes are unknown; they have been supposed to unite with the olfactory nerve.

Glands. The glands in the olfactory region are simple lengthened tubes (fig. 32 A. 4) like those in the stomach, but are slightly wavy, and end in the submucous tissue by closed extremities. A flattened epithelium, with coloured granular contents, lines the tubes.—(Henle.)

Dissection of nerves and vessels. *Dissection.* At this stage of the dissection, little will be seen of the distribution of the olfactory nerve. If the septum nasi be removed, so as to leave entire the membrane covering it on the opposite side (the left), the filaments of the nerve will appear on the surface, near the cribriform plate. In the membrane too, near the front of the septum, is an offset of the nasal nerve.

The naso-palatine nerve and artery (fig. 33, 3) are to be sought lower down, as they are directed from behind forwards, towards the anterior palatine fossa: the artery is readily seen, especially if it is injected, but the fine nerve, which is about as large as a coarse hair, is embedded in the membrane and will be found by scraping with the point of the scalpel.

By cutting through the fore and upper part of the membrane detached from the septum nasi, other branches of the olfactory nerve may be traced on the outer wall of the nasal fossa.

Olfactory nerve The OLFACTORY NERVE (fig. 33 1) forms a bulb on the cribriform plate of the ethmoid bone, and sends branches to the olfactory region of the nose through the apertures in the roof. These branches are about twenty in number, and are divisible into three sets. An inner set, the largest, descend in the grooves on the septum nasi, and branching, extend over the upper third. A middle set is confined to the roof of the nose. And an external set (fig. 34), is distributed on the upper spongy bone, on the anterior square surface of the os ethmoides, and on the anterior end of the middle spongy bone.

is distributed to olfactory region.

Ending. As the branches of the olfactory nerve leave the skull, they receive tubes from the dura mater and pia mater, which are lost in the tissue to which the nerves are distributed. The nerves ramify in the pituitary membrane in tufts of filaments which communicate freely with the contiguous twigs, forming a network, but their mode of termination in the tissue is unknown. It has been suggested by Schulze that they join the deep processes or ends of the so-called olfactorial cells.

The olfactory nerve differs in structure from the other cranial nerves; for its branches are deficient in the white substance of Schwann, and are nucleated and granular in texture. They resemble Structure.

Fig. 33.*

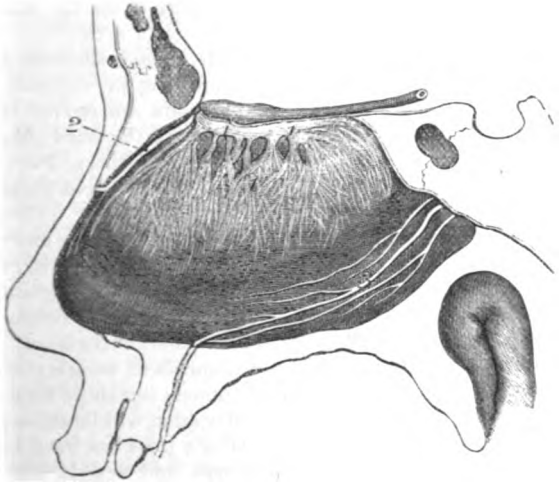

the ganglionic fibres: and seem to consist of an extension of the nerve substance of the olfactory bulb.

The other nerves in the nose will be described in the following section.

Blood vessels. For a statement of the different vessels of the nose, see p. 143. The *arteries* form a network in the pituitary membrane, and a large submucous plexus on the edge of each of the two lower spongy bones, especially on the inferior. The *veins* have a plexiform disposition like the arteries, and this is largest on the lower spongy bone and the septum nasi. Blood-vessels of nose, arteries, veins.

Section XIV.

SPHENO-PALATINE AND OTIC GANGLIA, FACIAL AND NASAL NERVES, AND FINAL BRANCHES OF THE INTERNAL MAXILLARY VESSELS.

The preparation of Meckel's ganglion and its branches (fig. 34), and of the terminal branches of the internal maxillary artery, is a difficult task, in consequence of the nerves and vessels being con- Branches of Meckel's ganglion.

* Nerves of the septum of the nose. 1. Olfactory bulb and its ramifications on the septum. 2. Nasal nerve of the ophthalmic trunk. 3. Naso-palatine nerve from Meckel's ganglion (too large in the cut).

tained in osseous canals which require to be opened. As is the case with other dissections, the student seeks first the branches, and traces these to the ganglion and main trunk.

Dissection

Dissection. The left half of the head is to be used for the display of the ganglion and its branches; but the student may previously acquire some skill by attempting the dissection on the remains of the right side.

of palatine and

To lay bare the branches of the palate, detach the soft parts in the roof of the mouth from the bone, until the nerves and vessels escaping from the posterior palatine foramina are arrived at. Cut off, with a bone forceps, the posterior part of the hard palate to a level with the vessels and nerves; and cleaning these, trace offsets behind into the soft palate, and follow the main pieces forwards to the front of the mouth.

nasal branches;

Take away without injury to the naso-palatine nerve and vessels (already found), the hinder portion of the loose piece of mucous membrane detached from the septum nasi; and separate the mucous membrane from the outer wall of the nasal fossa, behind the spongy bones, as high as the spheno-palatine foramen. In reflecting forwards the membrane many branches of vessels and nerves will be seen entering it through the foramen; but these may be left for the present, as directions for their dissection will be subsequently given. When the lining membrane of the nose has been removed behind the spongy bones, palatine nerves and vessels will appear through the thin translucent palate bone, and will be readily reached by breaking carefully through it with a chisel. Afterwards the tube of membrane containing the palatine vessels and nerves being opened, these are to be followed down to the soft palate and the roof of the mouth, and upwards to the ganglion which is close to the body of the sphenoid bone.

body of ganglion;

To bring the ganglion fully into view, it will be necessary to saw through the overhanging body of the sphenoid bone, to cut away pieces of the bones surrounding the hollow in which it lies, and to remove with care the enveloping fat and the periosteum. The ganglion then appears as a flattened reddish-looking body, from which the vidian and pharyngeal nerves pass backwards. Besides the branches referred to, the student should seek two large nerves from the top of the ganglion to join the upper maxillary; and smaller offsets to the floor of the orbit.

vidian nerve.

To trace backwards the vidian branch to the carotid plexus and the facial nerve, the student must lay open the canal which contains it and its artery in the root of the pterygoid process; and in doing this he must define the small pharyngeal branches of nerve and artery which are superficial to the vidian, and lie in the pterygo-palatine canal. At the back of the pterygoid canal, a small branch from the vidian to the plexus on the internal carotid artery is to be looked for. Lastly, the vidian nerve is to be followed into the skull through the cartilage in the foramen lacerum (basis cranii), after cutting away the point of the petrous portion of the temporal bone, and dividing the internal carotid artery; and it is to be pursued on

the surface of the temporal bone, beneath the ganglion of the fifth nerve, to the hiatus Fallopii: its junction with the facial nerve will be seen with the dissection of that nerve.

The branches of the ganglion to the nose will be found entering the outer surface of the detached mucous membrane opposite the spheno-palatine foramen, with corresponding arteries. One of these nerves (naso-palatine), dissected before in the membrane of the septum, is to be isolated, and to be followed forwards to where it enters the floor of the nose. The branches of the internal maxillary artery with the nerves are to be cleaned at the same time.

Seek branches to the nose.

Arteries.

The SPHENO-PALATINE GANGLION (fig. 34, [7], ganglion of Meckel) occupies the spheno-maxillary fossa, close to the spheno-palatine foramen, and is connected with the branches of the superior maxillary nerve to the palate. The ganglionic mass is somewhat triangular in form, and of a reddish grey colour. It is situate, for the most part, behind the branches (spheno-palatine) of the superior maxillary nerve to the palate, so as to surround only some of their fibres; and it is prolonged posteriorly into the vidian nerve. Meckel's ganglion resembles the other ganglia in connection with the fifth nerve in having sensory, motor, and sympathetic offsets or roots connected with it.

Ganglion of Meckel.

Situation and connection with fifth nerve.

Composition.

The *Branches* of the ganglion are distributed chiefly to the nose and palate, but small offsets are given to the pharynx and the orbit. Other offsets connect it with surrounding nerves.

Branches.

Branches of the nose. The nasal branches, from three to five in number, are very small and soft, and pass inwards, through the spheno-palatine foramen; they are distributed in the nose and the roof of the mouth.

Nasal branches are—

The *superior nasal branches* (††) ramify in the mucous membrane on the two upper spongy bones, and a few filaments reach the back part of the septum nasi.

Superior nasal,

The *naso-palatine nerve* (nerve of Cotunnius, fig. 33, [3]) crosses the roof of the nasal fossa to reach the septum nasi, and descends on that partition to near the front. In the floor of the nose it enters a special canal by the side of the septum, the left being anterior to the other, and is conveyed to the roof of the mouth, where it lies in the centre of the anterior palatine fossa. Finally, the nerves of opposite sides are distributed in the mucous membrane behind the incisor teeth, and communicate with one another. On the septum nasi filaments are supplied by the naso-palatine nerve to the mucous membrane. To follow the nerve to its termination, the canal in the roof of the mouth must be opened.

Naso-palatine.

Branches of the palate. The nerves of the palate, though connected in part with the ganglionic mass, are the continuation of the spheno-palatine branches of the superior maxillary nerve (p. 101). Below the ganglion they are divided into three—large, small, and external.

To the palate,

are three.

The *large palatine nerve* (anterior, fig. 34, [9]) reaches the roof of the mouth through the largest palatine canal, and courses forwards nearly to the incisor teeth, where it joins the naso-palatine nerve.

Large nerve has branches to nose;

Whilst in the canal, the nerve furnishes two or more filaments (*inferior nasal* †) to the membrane on the middle and lower spongy bones; in the roof of the mouth it supplies the mucous membrane and glands, and gives an offset to the soft palate.

small; and

The *small palatine nerve*, 10 (posterior), lies in the smaller canal, and ends inferiorly in the soft palate, and the levator palati and azygos uvulæ muscles; it supplies the uvula and tonsil.

external palatine.

The *external palatine nerve* is smaller than the other two, and descends in the canal of the same name. Leaving the canal, the nerve is distributed to the velum palati and the tonsil.

Pharyngeal branch.

The *pharyngeal branch* is very small, and is directed through the pterygo-palatine canal to the mucous membrane of the pharynx near the Eustachian tube, in which it ends.

Orbital branches.

Branches to the orbit. Two or three in number, these ascend through the spheno-maxillary fissure, and end in the fleshy layer of

Fig. 34.*

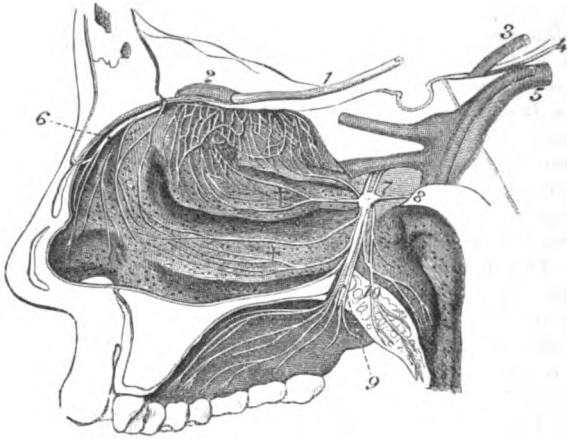

the *musculus orbitalis* (p. 50). It will be necessary to cut through the sphenoid bone to follow these nerves to their termination.

Uniting branches, to fifth,

Connecting branches. The ganglion is united, as before said, with the spheno-palatine branches of the fifth nerve (fig. 34, 7), receiving sensory nerve fibres through them; and through the medium of the vidian, which is described below, it communicates with a motor nerve (facial), and with the sympathetic nerve.

and to facial and sympathetic through the vidian.

The *vidian nerve* (8) passes backwards through the vidian canal, and sends some small filaments, through the bone, to the membrane at the back of the roof of the nose (*upper posterior nasal branches*).

* Nerves of the nose and palate. 1. Olfactory nerve. 2. Olfactory bulb giving branches to the nose. 3. Third nerve. 4. Fourth nerve. 5. Fifth nerve. 6. Nasal nerve of the ophthalmic trunk. 7. Meckel's ganglion. 8. Vidian nerve. 9. Larger palatine nerve. 10. Smaller palatine nerve. †† Nasal nerves.

At its exit from the canal, the nerve receives a soft reddish offset (*carotid branch*) from the sympathetic on the outer side of the carotid artery. The continuation of the nerve enters the cranium through the cartilaginous substance in the foramen lacerum (basis cranii), and is directed backwards in a groove on the surface of the petrous part of the temporal bone, where it takes the name of *large superficial petrosal nerve* (fig, 35, [2]). Lastly it is continued through the hiatus Fallopii, to join the gangliform enlargement on the facial nerve (p. 145). Whilst in the temporal bone, the vidian receives a twig from the tympanic nerve.

Vidian a compound nerve.

The vidian nerve is supposed to consist of motor and sympathetic fibres in the same sheath, as in the connecting branches between the sympathetic and spinal nerves.

Directions. The student may now give his attention to the remaining nerves in the nasal cavity.

Seek other nerves and vessels of nose.

Dissection. The nasal nerve is to be sought in the nose behind the nasal bone (fig. 34), by gently detaching the lining membrane, after having cut off the projecting bone. A branch is given from the nerve to the septum nasi, but probably this, and the trunk of the nerve, will be seen but imperfectly in the present condition of the nasal cavity.

The terminal branches of the internal maxillary artery in the spheno-maxillary fossa have been laid bare in the dissection of Meckel's ganglion, but they may be now completely traced out.

Nasal nerve lies beneath nasal bone; gives branch to septum and to outer wall.

The *nasal nerve* (of the ophthalmic) (fig. 34, [6]) has been already seen in the skull and orbit. Entering the nasal fossa by an aperture at the front of the ethmoid bone, the nerve gives a branch to the membrane of the septum, and is continued in a groove behind the os nasi to the lower margin of this bone where it escapes to the surface of the nose in the face (fig. 9, [7], p. 45).

Branches. The *branch to the septum* (fig. 33) divides into filaments that ramify on the anterior part of that partition, and reach nearly to the lower border.

One or *two filaments* are likewise furnished by the nerve to the mucous membrane on the outer wall of the nasal fossa; these extend as low as the inferior spongy bone.

Branches of internal maxillary artery are palatine branch; nasal branches,

TERMINAL BRANCHES OF THE INTERNAL MAXILLARY ARTERY. The branches of the artery in the spheno-maxillary fossa, which have not been examined, are the superior palatine, naso-palatine, pterygo-palatine, and vidian.

The *superior* or *descending palatine* is the largest branch, and accompanies the large palatine nerve through the canal, and along the roof of the mouth; it anastomoses behind the incisor teeth with its fellow, and with a branch through the incisor foramen. This artery supplies offsets to the soft palate and tonsil through the other palatine canals, and some twigs are furnished to the lining membrane of the nose. In the roof of the mouth the mucous membrane, glands, and gums, receive their vessels from it.

The *nasal* or *spheno-palatine artery* enters the nose through the spheno-palatine foramen, and divides into branches:—Some of these

are distributed on the spongy bones, and the outer wall of the nasal fossa, and supply offsets to the posterior ethmoidal cells. One long

one to septum nasi; branch, artery of the septum (*art. naso palatina*), runs on the partition between the nasal fossæ to the incisor foramen, through which it anastomoses with the superior palatine in the roof of the mouth; this branch accompanies the naso-palatine nerve, and covers the septum with numerous ramifications.

pterygo-palatine branch; The *pterygo-palatine* is a very small branch which, passing backwards through the canal of the same name, is distributed to the lining membrane of the pharynx.

vidian branch. The *vidian* or *pterygoid branch* is contained in the vidian canal with the nerve of the same name, and ends on the mucous membrane of the Eustachian tube and the upper part of the pharynx.

Other nasal arteries. Some small *nasal arteries* are furnished to the roof of the nasal fossa by the posterior ethmoidal branch of the ophthalmic (p. 46). Also the *anteror ethmoidal* (internal nasal, p. 46), enters the cavity with the nasal nerve, and ramifies in the lining membrane of the fore part of the nasal chamber as low as the vestibule; a branch passes to the face between the os nasi and the cartilage, with its nerve. Other offsets from the facial artery supply the nose near the nostril.

Veins; alveolar plexus. *Veins.* The veins accompanying the terminal branches of the internal maxillary artery unite in the spheno-maxillary fossa in the *alveolar* plexus. Into this venous intercommunication offsets are received from the pterygoid plexus and the infraorbital vein; and from it a large trunk (anterior internal maxillary) is directed forwards below the malar bone to join the facial vein (p. 28). Beneath the mucous membrane of the nose the veins have a plexiform arrangement, as before said.

Facial nerve. FACIAL NERVE IN THE TEMPORAL BONE (fig. 35). This nerve winds through the petrous part of the temporal bone; and it is followed with difficulty in consequence of the extreme density of the bone, and the absence of marks on the surface to indicate its position. To render this dissection easier, the student should be provided with a temporal bone, in which the course of the facial nerve and the cavity of the tympanum are displayed.

Dissection of nerve in the bone, *Dissection.* The examination of the nerve is to be begun at the stylo-mastoid foramen, and to be carried forwards from that point. With this view, the side of the skull should be sawn through vertically between the meatus externus and the anterior border of the mastoid process, so as to open the posterior end of the aqueduct of Fallopius. The nerve will be then seen entering deeply into the substance of the temporal bone; and it can be followed by cutting away with the bone forceps all the bone projecting above it. In this last step the cavity of the tympanum will be more or less opened, and the chain of bones in it laid bare.

and its genu; The nerve is to be traced onwards along the inner side of the tympanum, till it becomes enlarged, and bends suddenly inwards to the meatus auditorius internus. The surrounding bone is to be removed from that enlargement so as to allow of the petrosal nerves

being traced to it ; and the meatus auditorius is to be laid open, to see the facial and auditory nerves in that hollow.

The course of the chorda tympani nerve (branch of the facial) across the tympanum will be brought into sight by the removal of the central ear bone, the incus. This nerve may be also followed to the facial through the wall of the cavity behind, as well as out of the cavity in front. of chorda tympani ;

The remaining branches of the facial nerve in the bone are very minute, and are not to be seen except on a fresh piece of the skull which has been softened in acid. The student may therefore omit the paragraphs marked with an asterisk, till he is able to obtain a part on which a careful examination can be made. and other branches.

Fig. 35.*

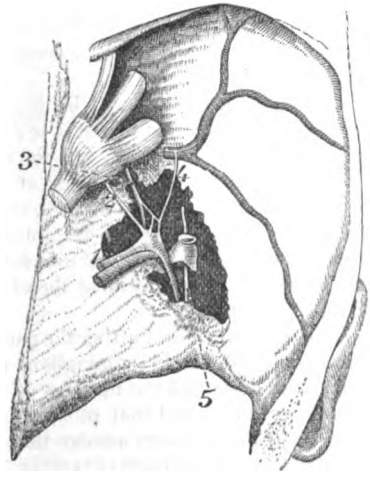

The *facial nerve* (fig. 35, [1]) is received into the internal auditory meatus, and entering the aqueduct of Fallopius at the bottom of that hollow, is conducted through the temporal bone to the stylo-mastoid foramen and the face (p. 36). In its serpentine course through the bone, the nerve is first directed outwards to the inner wall of the tympanum : at that spot it bends backwards, and is marked by a gangliform swelling (intumescentia gangliformis), to which several small nerves are united. From this swelling the nerve is continued through the arched aqueduct, to the aperture of exit from the bone. Facial nerve winds through temporal bone, is marked by swelling which receives twigs.

The *branches* of the nerve in the bone serve chiefly to connect it with other nerves ; but one supplies the tongue, and another the stapedius muscle.

° *Connecting branches* communicate with the auditory and glosso-pharyngeal nerves ; and with two trunks (superior and inferior maxillary) of the fifth nerve. Branches joining nerve

° *Union with the auditory nerve.* In the bottom of the meatus the facial and auditory nerves are connected by one or two minute filaments. to auditory,

° *Connecting branches of the gangliform enlargement.* The swelling of the facial nerve receives three small twigs. One in front is the *large superficial petrosal* nerve[2] (vidian) ; another is the *small superficial petrosal*[3] of the tympanic nerve ; and the third is the *external* to superior maxillary tympanic, and sympathetic,

* Nerves joining the enlargement of the facial nerve. 1. Facial nerve. 2. Large superficial petrosal. 3. Small superficial petrosal from Jacobson's nerve. 4. External superficial petrosal. 5. Chorda tympani of the facial.

superficial petrosal, [4], which is derived from the sympathetic on the middle meningeal artery.

The *branch* of the *stapedius muscle* arises at the back of the tympanum, and reaches its muscle by a special canal.

to gustatory by chorda tympani.

Chorda tympani. This long but slender branch of the facial nerve crosses the tympanum, and ends in the tongue. Arising about a quarter of an inch from the stylo-mastoid foramen, it enters the tympanum below the pyramid. In the cavity (fig. 35, [5]), the nerve is directed forwards across the handle of the malleus and the membrana tympani to the Glaserian fissure, or to an aperture on the inner side, through which it leaves the tympanum. As it issues from the cavity it emits a small branch to the laxator tympani muscle (?).

Outside the skull the chorda tympani joins the gustatory nerve, and continues along it to the submaxillary ganglion and the tongue (p. 98).

Auditory nerve.

The AUDITORY NERVE will be learnt with the ear. Entering the auditory meatus with the facial it divides into two parts, of which one belongs to the cochlea, and the other to the vestibule.

Otic ganglion.

OTIC GANGLION. At this stage of the dissection there is little to be seen of the ganglion, but the student should keep in mind that it is one of the things to be examined in a fresh part. Its situation is on the inner aspect of the inferior maxillary nerve, close to the base of the skull, and it must therefore be sought on the inner side of that nerve-trunk.

Dissection, to find it,

Dissection (fig. 36). Putting the part in the same position as for the examination of Meckel's ganglion, the dissector should define the Eustachian tube and the muscles of the palate, and then take away the levator palati and that tube, using much care in removing the last. When some loose areolar tissue has been cleared away the internal pterygoid muscle (*b*) comes into view, with the trunk of the inferior maxillary nerve above it; and a branch (internal pterygoid, [5]) descending from that nerve to the muscle. If the nerve to the pterygoid be taken as a guide, it will lead to the ganglion.

to define ganglion and its branches.

To complete the dissection, saw vertically through the petrous part of the temporal bone, near the inner wall of the tympanum, the bone being supported whilst it is divided. Taking off some membrane which covers the ganglion, the student may follow backwards a small branch to the tensor tympani muscle; but he should open the small tube that contains the muscle, by entering it below through the carotid canal. Above this small branch there is said to be another minute nerve (small superficial petrosal), which issues from the skull, and joins the back of the ganglion. A small twig is to be sought from the front of the ganglion to the tensor palati muscle; and one, near the same spot, to join the sympathetic nerve on the large meningeal artery.

Otic ganglion is on inner side of inferior maxillary.

The OTIC GANGLION (gang. auriculare, Arnold, fig. 36,) is a small reddish body, which is situate on the inner surface of the inferior maxillary nerve close to the skull, and surrounds the origin of the nerve to the internal pterygoid muscle. By its inner surface the ganglion is in contact with the Eustachian tube, and at a little

distance, behind, lies the large meningeal artery. In this ganglion, as in the others connected with the fifth nerve, filaments from motor, sensory, and sympathetic nerves are blended. Some twigs are furnished by it to muscles. Structure.

Connecting branches—roots. The ganglion is joined by a fasciculus from the motor part of the inferior maxillary nerve, and is closely Branches join it with fifth,

Fig. 36.*

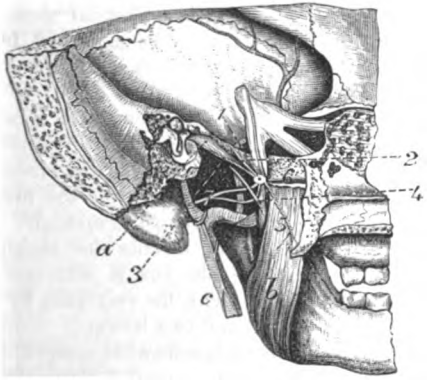

united with the branch of that nerve to the internal pterygoid muscle, thus receiving two of its roots, motor and sensory, from the fifth nerve. Its connection with the sympathetic is established by a twig from the plexus on the large meningeal artery.† sympathetic.

Branches to muscles. Two muscles receive their nerves from the otic ganglion, viz. tensor tympani and circumflexus palati. The *nerve* to the *tensor tympani*, [3], is directed backwards, and enters the bony canal containing that muscle. The *branch* for the *circumflexus*, [6], arising from the front of the ganglion, may be supposed to be derived from the internal pterygoid nerve. Other branches enter muscles.

The *nerve of the internal pterygoid muscle*, [5], arises from the inner side of the inferior maxillary nerve near the skull, and penetrates the deep surface of the muscle. This branch is joined by a fasciculus from the motor root of the fifth nerve. Nerve of internal pterygoid.

Directions. The remainder of the pterygo-maxillary region of the left side may be now examined. Directions.

* Inner view of the otic ganglion. *a.* Tensor tympani muscle. *b.* Internal pterygoid muscle with its nerve entering it. *c.* External carotid artery with the sympathetic on it. 1. Otic ganglion. 2. Branch of Jacobson's nerve. 3. Nerve to tensor tympani. 4. Chorda tympani joining gustatory. 5. Nerve to pterygoideus internus. 6. Nerve of tensor palati. 7. Auriculo-temporal nerve.

† Further, the ganglion is said to be connected with the tympanic nerve (of the glosso-pharyngeal) by means of the small superficial petrosal nerve, 2, joining the posterior part.

SECTION XV.

DISSECTION OF THE TONGUE.

Directions. *Directions.* The tongue and larynx are to remain connected with each other whilst the student learns the general form and structure of the tongue.

Dissection. *Dissection.* The ends of the extrinsic lingual muscles that have been detached on the right side may be shortened, but enough of each should be left to trace it afterwards into the substance of the tongue.

Tongue. The TONGUE occupies the floor of the mouth, and is rather flattened, with the larger end turned backwards. It is free over the greater

Situation and form. part of its surface; but at the back, and at the posterior two thirds of the under surface, it gives attachment to the muscles and the mucous membrane which fix it to the parts around.

Connections of apex, and base. The tip of the tongue (apex) touches the incisor teeth. The base, which looks towards the pharynx, is attached to the hyoid bone, and is connected likewise with the epiglottis by three folds of mucous membrane—a central and two lateral.

Upper surface. The upper surface or dorsum is somewhat convex, and is received into the hollow of the roof of the mouth; along the anterior two thirds it is divided into two equal halves by a median groove, which ends behind in a hollow named foramen cæcum. This surface is covered with papillæ over the anterior two thirds; but is smoother at the posterior third, though even here the surface is irregular in

Under surface. consequence of projecting mucous glands and follicles. The under surface, free only in part, gives attachment to the mucous membrane, and to the different lingual muscles connected with the hyoid bone and the jaw; and in front of those muscles is a fold of the mucous membrane named frænum linguæ.

Borders. The borders of the tongue are thick and round at the base of the organ, where they are marked by vertical ridges and furrows; but gradually become thinner near the tip.

Kinds of papillæ; *Papillæ.* On the dorsum of the tongue are the following kinds of papillæ; the conical and filiform, the fungiform, and the circumvallate.

conical and filiform, The *conical* and *filiform* papillæ are the numerous small projections, like the villi on the mucous membrane of the small intestine, which cover the anterior two thirds of the dorsum of the tongue.

situation on front of tongue; Some of the papillæ (conical) are wider at their attached than at three free ends; and these are most developed over the central part of the tongue. Others become longer (filiform), especially towards the sides of the tongue. These papillæ are furnished with minuter papillæ, and are provided at the tip with hair-like processes of the epithelium. Towards their limit behind, as well as on the side of the tongue, they have a linear arrangement.

fungiform The *fungiform* papillæ are less numerous but larger than the pre-

ceding set, amongst which they are scattered. They are wider at the free end than at the part fixed to the tongue, and project beyond the other set; they are situate mostly at the tip and sides of the tongue. They are covered with small simple papillæ. mostly at tip and sides;

The *circumvallate* or *caliciform* are fewer in number and larger than the others, and are placed at the junction of the two anterior with the posterior third of the tongue: their number varies from eight to ten. These papillæ extend across the tongue in a line resembling the letter V with the point turned backwards. Each papilla consists of a central truncated stem of a conical form, which is surrounded by a fold of the mucous membrane; its wider end or base projects above the surface, whilst the apex is attached to the tongue. Both the papilla and the surrounding fold are furnished with smaller secondary papillæ. caliciform, near root of tongue; form;

Minute simple papillæ exist behind the caliciform kind, and on the under surface of the free portion of the tongue; but they are not observed till the epithelium is removed. other papillæ.

Taste buds. Around each circumvallate papilla is a circle of small peculiar bodies, which are covered by the epithelium: each is like a small carafe in shape, the base resting on the corium. They are formed of elongated epithelium-like cells, of which the central, resembling olfactorial cells, are supposed to be connected with the nerve of taste. Taste buds, or gustative cells.

A small collection of similar bodies occupies the back of the tongue, on each side, just in front of the anterior pillar of the fauces.

Structure of the Papillæ. The *simple* papillæ are constructed like those of the skin, viz. of a projecting cone of membrane, which is covered by epithelium, and filled with a loop of capillaries, and a nerve. Structure of papillæ. Of simple,

The other *compound* forms of the papillæ may be said to be produced by outgrowths from the simple kind. Thus smaller papillary eminences spring from the common cone of limiting membrane; and each has its separate investment of epithelium, by which the brush-like appearance on the surface is produced. From the plexus of capillary vessels in the interior of the cone a looped offset is furnished to each smaller papillary projection. The central nerve sends offsets to the different subdivisions of the papilla, on some of which end-bulbs may be recognised. of compound.

STRUCTURE. The tongue consists of two symmetrical halves separated by a fibrous layer in the middle line. Each half is made up of muscular fibres with interspersed fat; and entering it are the lingual vessels and nerves. The tongue is enveloped by the mucous membrane; and a special fibrous layer attaches it to the hyoid bone. Parts found in tongue.

Dissection. To define the septum, and the membrane attaching the tongue to the hyoid bone, the tongue is to be placed on its dorsum; and, the remains of the right mylo- and genio-hyoideus having been removed, the genio-hyo-glossi muscles are to be cleaned, and drawn from one another along the middle line. After separating those muscles, except for an inch in front, and cutting across their inter- Define septum;

hyo-glossal membrane

communicating fibres, the edge of the septum will appear. By tracing the hinder fibres of the genio-hyo-glossus muscle towards the os hyoides, the hyo-glossal membrane will be arrived at.

and inferior lingualis.

Outside that triangular muscle in the middle line is the longitudinal bundle of the inferior lingualis, which will be better seen subsequently.

Fibrous structures of tongue;

Fibrous tissue. Along the middle line of the tongue is placed a thin lamina of this tissue, forming a septum: the root of the tongue is attached by another fibrous structure, the hyo-glossal membrane; and covering the greater part of the organ is a submucous layer of the same tissue.

its septum;

Septum. This structure forms a vertical partition between the two halves of the tongue (fig. 37, H), and extends from the base to the apex. It is thicker posteriorly than anteriorly, and is connected behind with the hyo-glossal membrane. To each side the transverse muscle is connected. Its disposition may be better seen subsequently on a vertical section. In some instances a small fibro-cartilage, about a quarter of an inch deep and long, exists at the back of the septum.

fibro-cartilage.

Hyo-glossal membrane.

The *hyo-glossal membrane* is a thin but strong fibrous lamina, which attaches the root of the tongue to the upper border of the body of the hyoid bone. On its under or anterior surface some of the hinder fibres of the genio-hyo-glossi are inserted, as if this was their aponeurosis to attach them to the os hyoides.

Sub-mucous aponeurosis.

The *sub-mucous fibrous* or aponeurotic *stratum* of the tongue invests the organ, and is continued into the sheaths of the muscles. Over the posterior third of the dorsum its strength is greater than elsewhere; and in front of the epiglottis it forms bands in the folds of the mucous membrane in that situation. Into it are inserted the muscular fibres which end on the surface of the tongue.

Muscles in each half.

MUSCLES. Each half of the tongue is made up of extrinsic and intrinsic muscles. The former or external are distinguished by

Two kinds.

having only their termination in the tongue; and the latter or internal, by having both origin and insertion within the organ—that is to say, springing from one part and ending at another.

Extrinsic; number.

The *extrinsic muscles* (fig. 37) are the following: palato and stylo-glossus, hyo and genio-hyo-glossus, and pharyngeo-glossus. Only the lingual endings of these are now to be looked to.

Dissection of palato-, stylo-, and hyo-glossus.

Dissection. After the tongue has been firmly fastened on its left side, the extrinsic muscles may be dissected on the right half. Three of these muscles, viz. palato, D, stylo, B, and hyo-glossus, C, come together to the side of the tongue, at the junction of the middle and posterior third; and, to follow their radiating fibres forwards, it will be necessary to remove from the dorsum, between them and the tip, a thin layer consisting of the mucous membrane and fleshy fibres of the upper lingualis. Beneath the tip a junction between the stylo-glossus muscles of opposite sides is to be traced.

Of constrictor muscle.

The piece of the constrictor muscle, G, which is attached to the tongue, and the ending of the genio-hyo-glossus, will come into view on the division of the hyo-glossus.

Only the two parts of the hyo-glossus (basio and cerato-glossus, p. 95), which arise from the body and great wing of the hyoid bone, are referred to above. To lay bare the third part, or the chondro-glossus, F, which is a small muscular slip attached to the small cornu of the os hyoides, turn upwards the dorsum of the tongue, and feel for the small cornu of the hyoid bone through the mucous membrane. Then remove the mucous membrane in front of the cornu, and the fibres of the muscle radiating forwards will be visible.

Of chondro-glossus.

The *palato* and *stylo-glossus* muscles, D and B, are partly combined at their attachment to the lateral part of the tongue, and form, together with the following muscle, an expansion over the anterior two thirds of the dorsum beneath the superficial lingualis. In this stratum the fibres radiate from the point of contact of the muscles with the tongue—some passing almost horizontally inwards to the middle, and others obliquely forwards to the tip of the organ.

Combined palato- and stylo-glossus; Fibres.

Fig. 37.*

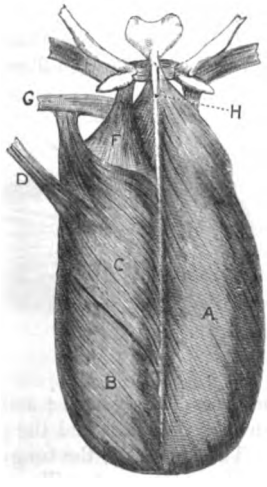

A great portion of the *stylo-glossus* is directed along the side of the tongue; and some fibres are inclined to the under surface in front of the hyo-glossus, to join those of the opposite muscle beneath the tip.

Stylo-glossus joins fellow.

Hyo-glossus. The two superficial parts of the muscle (basio- and cerato-glossus, C, p. 95) enter the under surface of the tongue, between the stylo-glossus and the lingualis. After entering that surface by separate bundles, they are bent round the margin, and form, with the two preceding muscles, a stratum on the dorsum of the tongue.

Hyo-glossus; superficial parts;

The third part of the muscle, or the *chondro-glossus*, F, is distinct from the rest. About two or three lines wide at its *origin* from the root of the small cornu, and from part of the body of the os hyoides, the muscle enters beneath the upper lingualis, and passes obliquely inwards over the posterior third of the dorsum, to blend with the hyo-glossus.

deeper part, chondro-glossus, origin, ending in the tongue.

Cortex of the tongue. The muscles above described, together with the superficial lingualis, constitute a cortical layer of oblique and longitudinal fibres, which covers the tongue, except below where some muscles are placed, and resembles "a slipper turned upside down." This stratum is pierced by deeper fibres.

Muscular cortex of tongue.

The *genio-hyo-glossus* (fig. 38, A) enters the tongue vertically on the side of the septum, and perforates the cortical covering to end

Arrangement in the tongue;

* Muscles on the surface of the tongue. A. Superficial lingualis. B. Stylo-glossus. C. Hyo-glossus. D. Palato-glossus. F. Chondro-glossus. G. Pharyngeo-glossus. H. Septum linguæ (Zaglas).

in the submucous tissue. In the tongue the fibres spread like the rays of a fan from apex to base, and are collected into bundles as they pass through the transversalis. The most posterior fibres end on the hyo-glossal membrane and the hyoid bone; and a slip is prolonged to them, beneath the hyo-glossus, from the upper constrictor of the pharynx. A vertical section at a future stage will show the radiation of its fibres.

its posterior fibres.

Constrictor in the tongue, how ends.

The *pharyngeo-glossus* (glosso-pharyngeus), or the fibres of the upper constrictor attached to the side of the tongue, passes amongst fibres of the hyo-glossus, and is continued with the transverse muscle to the septum.

Intrinsic muscles.

The *intrinsic muscles* (fig. 38) are three in number in each half of the tongue, viz., transversalis, with a superior and an inferior lingualis.

First show inferior,

Dissection. To complete the preparation of the inferior lingualis on the right side, the fibres of the stylo-glossus covering it in front, and those of the genio-hyo-glossus over it behind, are to be cut through.

Fig. 38.*

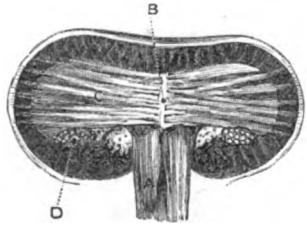

then superior lingualis,

The superior lingualis (fig. 37,A) may be shown, on the left side, by taking the thin mucous membrane from the upper surface from tip to base.

then transversalis.

The transversalis (fig. 38,C) may be laid bare on the right side, by cutting away on the upper surface the stratum of the extrinsic muscles already seen; and by removing on the lower surface, the inferior lingualis and the genio-hyo-glossus.

Trace the nerves.

The nerves of the tongue are to be dissected on the left half as well as the part will admit; but a recent specimen would be required to follow them satisfactorily.

Transversalis is horizontal.

The *transversalis* muscle (fig. 38, C) forms a horizontal layer in the substance of the tongue from base to apex. The fibres are

Attachments.

attached internally to the side of the septum, and are directed thence outwards, the posterior being somewhat curved, to their insertion into the side of the tongue.

Fibres.

Its fibres are collected into flattened bundles, so as to allow the passage between them of the ascending fibres of the genio-hyo-glossus.

Use.

Action. By the contraction of the fibres of the two muscles the tongue is made narrower and rounder, and is increased in length.

Upper lingualis.

Origin.

Fibres.

The *superior lingualis* (fig. 37, A, noto-glossus of Zaglas) is a very thin layer of oblique and longitudinal fibres close beneath the submucous tissue on the dorsum of the tongue. Its fibres arise from the frænum epiglottidis, and from the fibrous tissue along the middle line; from this attachment they are directed obliquely out-

* Intrinsic muscles of the tongue. A. Genio-hyo-glossus. B. Septum linguæ, C. Transversalis. D. Inferior lingualis (Zaglas).

wards, the anterior becoming longitudinal, to the margin of the tongue, at which they end in the fascia. Ending.

Action. Both muscles tend to shorten the tongue: and they will bend the point back and up. Use.

The *inferior lingualis* (fig. 38, D) is much stronger than the preceding, and is placed under the tongue, between the hyo and genio-hyo-glossus. The muscle arises posteriorly from the fascia at the root of the tongue; and the fibres are collected into a roundish bundle: from its attached surface fasciculi are continued vertically upwards through the transverse fibres to the dorsum; and at the anterior third of the tongue, where the muscle is overlaid by the stylo-glossus, some of the fibres are applied to that muscle and distributed with it. Lower lingualis. Origin. Ending.

Action. Like the upper lingualis this muscle shortens the tongue, and bends the point down and back. Use.

The *mucous membrane* is a continuation of that lining the mouth, and is provided with a laminar epithelium. It partly invests the tongue, and is reflected off at different points in the form of folds (p. 148). At the epiglottis are three small *glosso-epiglottid* folds, connecting this body to the root of the tongue; the central one of these is called the frænum of the epiglottis. Like the membrane of the mouth, it is furnished with numerous glands, and some follicles. Mucous membrane; its epithelium. Folds.

The *follicles* are depressions of the mucous membrane, which are surrounded by closed capsules in the submucous tissue, like the arrangement in the tonsil: they occupy the dorsum of the tongue between the papillæ circumvallatæ and the epiglottis, where they form a stratum, close beneath the mucous membrane. Follicles.

The *glands* (lingual) are racemose or compound in structure, similar to those of the lips and cheek, and are placed beneath the mucous membrane on the dorsum of the tongue behind the papillæ vallatæ. A few are found in front of the circumvallate papillæ, where they project into the muscular substance. Some of their ducts open on the surface; others into the hollows around the vallate papillæ, or into the foramen cæcum and the depressions of the follicles. and glands at the base,

Opposite the papillæ vallatæ, at the margin of the tongue, is a small cluster of submucous glands. Under the tip of the tongue, on each side of the frænum, is another elongated collection of the same kind of glands imbedded in the muscular fibres, from which several ducts issue. glands at the side, and beneath tip.

NERVES. There are three nerves on the under surface of each half of the tongue, viz. the gustatory, the hypoglossal, and the glosso-pharyngeal (fig. 23). Nerves from three sources,

The *gustatory nerve* gives upwards filaments to the muscular substance, and to the two smallest sets of papillæ, conical and fungiform; it joins also the hypo-glossal nerve. gustatory,

The *hypo-glossal nerve* is spent in long slender offsets to the muscular substance of the tongue. hypo-glossal,

The *glosso-pharyngeal* nerve divides under the hyo-glossus into and glosso-pharyngeal.

two branches :—One turns to the dorsum, and ramifies in the mucous membrane behind the foramen cæcum. The other passes beneath the side of the tongue, and ends in branches for the muscular substance ; it supplies the papillæ circumvallatæ, as well as the mucous membrane covering the lateral part of the tongue.

Arteries and veins.

VESSELS. The arteries are derived chiefly from the lingual of each side ; these, together with the veins, have been examined (p. 97).

SECTION XVI.

DISSECTION OF THE LARYNX.

Outline of larynx.

The LARYNX is the upper dilated part of the air tube, in which the voice is produced. It is constructed of several cartilages united together by ligamentous bands ; of muscles for the movement of the cartilages ; and of vessels and nerves. The whole is lined by mucous membrane.

Dissection.

Dissection. The tongue may be removed from the larynx by cutting through its root, but this is to be done without injuring the epiglottis.

If the student learns the laryngeal cartilages before he begins the dissection of the larynx, he will obtain more knowledge from the study of this Section.

Situation and form.

Occupying the middle line of the neck, the larynx is placed in front of the pharynx, and between the carotid vessels. It is pyramidal in form. The base is turned upwards, and is attached to the hyoid bone ; and the apex is continuous with the trachea.

Size.

In length it measures in man one inch and a half; in width at the top one inch and a quarter, and at the lower end one inch.

Position.

The front is prominent along the middle line of the neck ; and the posterior surface is covered by the mucous membrane of the pharynx.

Is very moveable.

The larynx is very moveable, and during deglutition is elevated and depressed by the different extrinsic muscles.

Six special muscles of larynx.

MUSCLES. Commonly five pair and one single muscle are described in the larynx. Three are outside the cartilages, and the rest are more or less concealed by the thyroid cartilage.

Directions. On one side of the larynx, say the right, the muscles may be dissected, and on the opposite side the nerves and vessels ; and those superficial muscles are to be first learnt, which do not require the cartilages to be cut.

Dissection

Dissection. The larynx being extended and fastened with pins, the dissector may clear away from the os hyoides and the thyroid cartilage the following extrinsic muscles, viz. constrictor, sterno-hyoid, sterno-thyroid, and thyro-hyoid.

of the external set of muscles.

In front, between the thyroid and cricoid cartilages, one of the three small external muscles,—crico-thyroid (fig. 39), will be recognised.

The other two external muscles (fig. 40) are situate at the pos-

terior aspect of the larynx: to denude them it will be necessary to turn over the larynx, and to remove the mucous membrane covering it. On the back of the cricoid cartilage the dissector will find the crico-arytænoideus posticus muscle; and above it, on the back of the arytænoid cartilages, the arytænoid muscle will appear.

The CRICO-THYROIDEUS MUSCLE (fig. 39, [1]) is triangular in form, and is separated by an interval from the one on the opposite side. It *arises* from the front and the lateral part of the cricoid cartilage; Crico-thyroideus. Origin.

Fig. 39.* Fig. 40.†

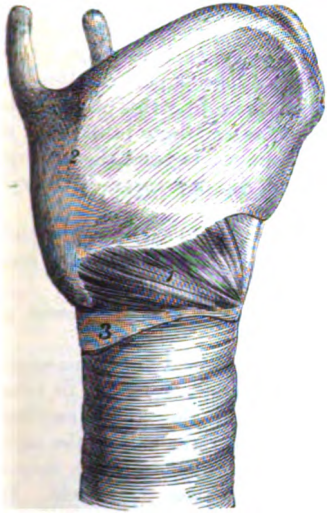

and its fibres ascend to be *inserted* into the lower cornu, and the lower border of the thyroid cartilage as far forwards as a quarter of an inch from the middle line; also, for a short distance (a line), into the inner surface of that cartilage. The muscle rests on the crico-thyroid membrane, and is concealed by the sterno-thyroid muscle. Insertion.

Action. It approaches the thyroid to the cricoid cartilage, making longer the distance between the thyroid and the arytænoid cartilages; and tightens indirectly the vocal cords. Use.

The CRICO-ARYTÆNOIDEUS POSTICUS MUSCLE (fig. 40, [C]) lies on the posterior surface of the cricoid cartilage. Its *origin* is from the depression on the side of the vertical ridge at the back of that cartilage. From this origin the fibres are directed outwards, and are *inserted* into a projection at the outer side of the base of the arytænoid cartilage. Crico-arytænoideus posticus is on back of cricoid cartilage.

* Front view of the larynx. 1. Crico-thyroid muscle. 2. Thyroid cartilage. 3. Cricoid cartilage.

† Hinder view of the larynx. A. Superficial piece of the arytænoideus muscle. B. Deep piece of the arytænoideus. C. Crico-arytænoideus posticus.

Use.

Action. It rotates the arytænoid cartilage, turning out the lateral projection at the base, and enlarges the interval between the cartilages. At the same time the upper orifice of the larynx is widened by the separation from each other of its lateral boundaries.

Kerato-cricoideus.

Musculus kerato-cricoideus (Merkel). This is a small fleshy slip which is occasionally seen below and close to the preceding muscle; it arises from the cricoid cartilage, and is inserted into the back of the lower cornu of the thyroid cartilage.

Arytæ-noideus;

The ARYTÆNOIDEUS is a single muscle in the middle line (fig. 40, [B]), and is placed on the posterior surface of the arytænoid cartilages: it possesses two sets of fibres, superficial and deep, with different

deep transverse fibres,

directions. The deep fibres, B, are transverse, and are inserted into the outer border and the posterior surface of each cartilage; they

superficial oblique.

close the interval between the cartilages. The superficial fibres, A, consist of two oblique fasciculi, which cross like the parts of the letter X, each passing from the base of one cartilage to the apex of the other: a few of these fibres are continued beyond the cartilage to join the thyro-arytænoid muscle and the depressor of the epiglottis.

Use.

Action. The muscle causes the small arytænoid cartilages to glide towards one another, and diminishes much, or may close the rima glottidis.

Acting with the depressors of the epiglottis it will assist in shutting the upper orifice of the larynx.

Dissection of internal muscles.

Dissection. The remaining muscles and the vocal apparatus would be learnt better on a fresh larynx, if this can be obtained. To bring into view the muscles, which are concealed by the thyroid cartilage (fig. 41), it will be necessary to remove the right half of the cartilage, by cutting through it a quarter of an inch from the middle

Remove half of cartilage.

line, after its lower cornu has been detached from the cricoid. By dividing next the crico-thyroid membrane attached to the lower edge, and the thyro-hyoid ligament connected with the upper margin, the loose piece will come away on separating the subjacent areolar tissue from it.

Position of muscles.

By the removal of some areolar tissue, the dissector will define inferiorly the lateral crico-arytænoid muscle; above it, the thyro-arytænoideus muscle; and still higher, the thin muscular fibres (depressor of the epiglottis) in the fold of mucous membrane between the epiglottis and the arytænoid cartilage. On cleaning the fibres of the thyro-arytænoideus near the front of the larynx, the top of the sacculus laryngis with its small glands will appear above the fleshy fibres.

Lateral crico-arytæ-noideus

THE CRICO-ARYTÆNOIDEUS LATERALIS (fig. 41 [3]) is a small lengthened band, which *arises* from the upper border of the cricoid cartilage at the lateral aspect; its fibres are directed backwards to be *inserted* into a projection on the outer side of the base of the arytænoid cartilage, and into the contiguous part of the outer surface.

Is beneath thyroid cartilage.

This muscle is concealed by the crico-thyroideus, and its upper border is contiguous to the succeeding muscle.

Action. Rotating the arytænoid cartilage by moving inwards the projection on the outer side of the base, it replaces the cartilage after this has been everted by the crico-arytænoideus posticus. It may also approach the one vocal cord to the other, and so narrow the glottis. Use.

Fig. 41.*

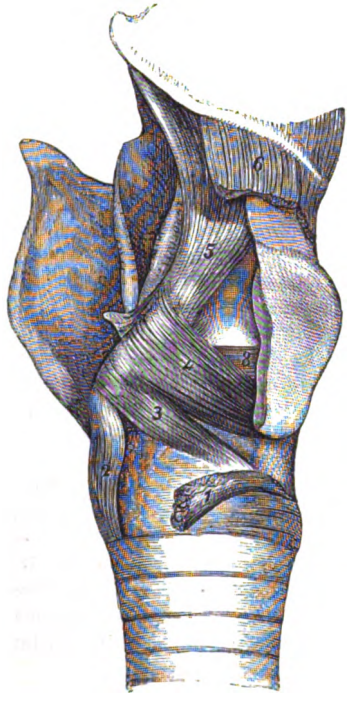

Thyro-arytænoideus.

Some fibres ascend to tip,

others to base of arytænoid cartilage.

Connections.

The THYRO-ARYTÆNOIDEUS MUSCLE (fig. 41) extends from the thyroid to the arytænoid cartilage; it is thick below, but thin and expanded above. The muscle *arises* from the thyroid cartilage near the middle line, for about the lower half of the depth, and from the crico-thyroid ligament. The fibres are directed backwards with different inclinations; — The external,[4], ascend somewhat and are *inserted* into the upper part of the outer surface of the arytænoid cartilage, and blend with the depressor of the epiglottis. The internal and lower fibres, [8], are transverse, and form a thick bundle, which is *inserted* into the fore part of the base of that cartilage, and into the outer surface.

By its outer surface the muscle is in contact with the thyroid cartilage; and the inner surface rests on the vocal cords, and on the ventricle of the larynx and the pouch.

Action. It moves forward the arytænoid cartilage towards the thyroid, and relaxes the vocal cord. By a thin band of fibres along the upper edge the rima glottidis can be narrowed, and the vocal cord put into the vocalizing position. Use on cord.

The DEPRESSOR OF THE EPIGLOTTIS (fig. 41, [5] thyro-arytæno-epiglottideus) is a thin muscular layer by the side of the upper opening of the larynx. Its fibres *arise* posteriorly from the front of the arytænoid cartilage, some being continuous below with fibres of the arytænoid and thyro-arytænoid muscles; and anteriorly by a narrow slip from the thyroid cartilage near the middle line. From those attachments the fibres turn upwards with very different Depressor of epiglottis; origin.

* View of the internal muscles of the larynx. 1. Crico-thyroideus detached. 2. Crico-arytænoideus posticus. 3. Crico-arytænoideus lateralis. 4. Thyro-arytænoideus, superficial part. 5. Depressor of the epiglottis. 6. Thyro-hyoideus, cut. 8. Deep or transverse part of thyro-arytænoideus.

Insertion. directions, and are *inserted* into the border of the epiglottis on the same side. The strength of the muscle varies much in different bodies.

Some of the lower fibres of the muscle, which cover the top of the laryngeal pouch, have been described by Mr. Hilton as a separate muscle with the name *arytæno-epiglottideus inferior*.

Use on aperture of larynx, *Action.* By the contraction of the fibres, the tip of the arytænoid cartilage will be moved forwards and inwards, and the epiglottis will be lowered over the orifice of the larynx.

on sacculus. The fibres of the muscles which are spread over the sacculus will compress it, and assist in the expulsion of the contents.

Parts inside larynx. PARTS INSIDE THE LARYNX. The parts more immediately concerned in the production of the voice are, the vocal cords, the glottis, and the ventricle of the larynx and its pouch; these are placed within, and are protected by the laryngeal cartilages.

Dissection to expose them. *Dissection.* For the purpose of displaying the vocal apparatus, let the tube of the larynx be divided along the posterior part, as in fig. 42; and in cutting through the arytænoid muscle, let the incision be rather to the right of the middle line, so as to avoid the nerves entering it.

On looking into the larynx a hollow (ventricle) will appear on each side; and bounding the ventricle above and below are the whitish bands of the vocal cords.

If a probe be passed into that hollow, it will enter a small pouch (sacculus laryngis) by an aperture in the anterior and upper part. The dissector should fill the sacculus on the left side by introducing a small bit of cotton wool into it.

Laryngeal space. The *laryngeal space* reaches from the epiglottis to the lower border of the cricoid cartilage. It opens above into the pharynx, and below into the trachea; and in the intermediate portion are lodged the parts producing voice.

Upper orifice, shape, The *upper orifice* of the larynx (fig. 29, N) will be evident on placing in contact the cut surfaces. It is triangular in shape, with the base in front and the apex behind, and its sides are sloped obliquely downwards in the antero-posterior direction. Its boundaries,—the epiglottis in front, the arytænoid muscle and cartilages behind, and the arytæno-epiglottidean fold of mucous membrane on each side. This aperture is closed by the epiglottis during deglutition.

and boundaries.

Lower opening. The *lower opening*, limited by the inferior edge of the cricoid cartilage, is circular in form, and is of the same size as that cartilage.

Cavity of larynx, shape and size. The *laryngeal cavity* is much reduced in size within the thyroid cartilage by the vocal cords, and is dilated above and below them for the purpose of allowing their free vibration. The lower dilatation may be seen to be as large as the ring of the cricoid; and the upper, much smaller, corresponds with the ventricles of the larynx. Above the upper bulge the wall of the larynx slants up to the epiglottis.

Glottis, position, The *glottis* or *rima glottidis*, is the interval between the lower vocal cords (fig. 44); it is placed on a level with the base of the

arytænoid cartilage, and is the narrowest part of the laryngeal cavity.

construction, Its sides are constructed partly of ligament and partly of cartilage :—thus, for about the two anterior thirds is the elastic vocal cord (fig. 42, B), whilst at the posterior third is the smooth inner surface of the arytænoid cartilage, E. Behind it is bounded by the arytænoid muscle; and in front by the thyroid cartilage and the attachments of the vocal cords.

size differs. The size of the interval differs in the two sexes. In the male it measures from before back nearly an inch (less a line), and across at the base, when dilated, about a third of the other measurement. In the female the dimensions will be less by two or three lines.

Changes in size, in two ways. Alterations in the size and form affect the interval where it is bounded by the cartilages, as well as where it is limited by the ligaments. In the former part, the changes are occasioned by the movements of the arytænoid cartilages; but in the latter they are due to the lengthening and shortening of the bands.

Form in rest. In the state of rest it is a narrow fissure which is enlarged a little behind and rounded; but when dilated it is triangular in form, like the upper orifice, though its base is turned backwards to the arytænoid muscle. In the living body the fissure is larger in inspiration than in expiration. The muscles too are constantly producing alterations in the fissure, some acting more immediately on the cartilages as dilators and contractors of the base; and others altering the state of the ligaments,—elongating and shortening the sides.

Action of the muscles, on sides, on base. The base is enlarged, and the interval rendered triangular by the posterior crico-arytænoid; and is diminished by the arytænoid, and the lateral crico-arytænoid. And the ligamentous sides are elongated and made tense by the crico-thyroidei; but are shortened by the thyro-arytænoidei.

Ventricle. Situation. The *ventricle* of the larynx (fig. 42, A) is best seen on the left side. It is the oval hollow between the vocal cords, whose upper margin is semilunar, and the lower straight. It is lined by the mucous membrane, and on the outer surface are the fibres of the thyro-arytænoid muscle. In the anterior end is the aperture into the laryngeal pouch.

Pouch of larynx. The *laryngeal pouch* (sacculus laryngis) (fig. 42, D), has been laid bare partly on the right side by the removal of the half of the thyroid cartilage (p. 156), but it will be seen again in the subsequent dissection for the vocal cords.

Form and position. It is a small membranous sac, half an inch deep and cylindrical in form, which projects upwards between the upper vocal cord and the thyroid slip of the depressor of the epiglottis, and reaches sometimes as high as the upper border of the thyroid cartilage. Its cavity communicates with the front of the ventricle by a somewhat narrow aperture. On the outer surface are numerous small glands, whose ducts are transmitted through the coats of the sac to the inside. Small nerves are distributed over the top. Its upper part is covered by the muscular slip before referred to.

Surrounding parts.

Dissection of vocal cords,

Dissection. The general shape and position of the vocal cords are evident on the left half of the laryngeal tube, but to show more fully the nature of the lower cord, put the cut surfaces in contact, and detach on the right side the crico-arytænoideus lateralis from its cartilages. Remove in like manner the thyro-arytænoideus, raising it from before back. By the removal of the last muscle a fibrous membrane crico-thyroid (fig. 44, [6]) comes into view, and its upper free edge will be perceived to constitute the inferior or true vocal cord. Whilst taking away the thyro-arytænoideus, the ventricle and the sacculus laryngis, which are formed chiefly by mucous membrane, will disappear.

Fig. 42.*

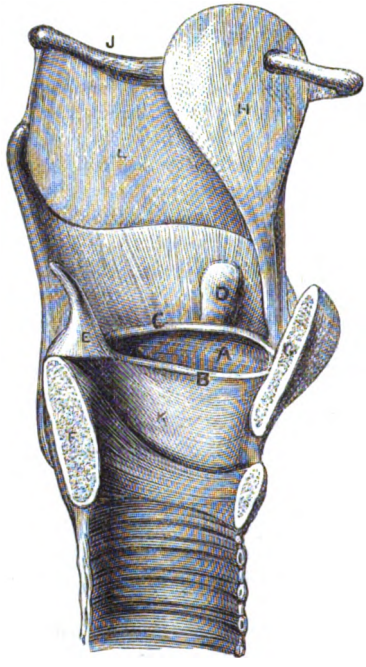

and crico-thyroid membrane.

Vocal cords.

The *vocal cords* or the *thyro-arytænoid ligaments*, (fig. 42), are two bands on each side, which are extended from the angle of the thyroid to the arytænoid cartilage,—one forming the upper, the other the lower margin of the ventricle.

Upper ligament

The *upper ligament* (false vocal cord, fig. 42, [C]) is semi-lunar in form, and is much weaker than the other. It is fixed in front to the angle of the thyroid cartilage, near the attachment of the epiglottis; and behind to the outer surface of the arytænoid cartilage. This ligament consists mostly of white fibrous tissue, which is continuous with that in the arytæno-epiglottidean fold of mucous membrane.

is a very slight fibrous band.

Inferior vocal cord,

The *inferior ligament* (chorda vocalis, fig. 42, [B]) is attached in front to the angle of the thyroid cartilage, about half way down below the notch; the ligament is directed backwards, and is inserted into the anterior prominence at the base of the arytænoid cartilage. It is about seven lines long in man, and two less in the woman. Internally this band is covered by thin mucous membrane, and projects towards its fellow into the cavity of the larynx,—the interval between it and the opposite one being the glottis. Ex-

length, has these connections.

* Vocal apparatus, on a vertical section of the larynx. A. Ventricle of the larynx. B. True vocal cord. C. False vocal cord D. Sacculus laryngis. E. Arytænoid cartilage. F. Cricoid cartilage. G. Thyroid cartilage. H. Epiglottis. K. Crico-thyroid ligament. L. Thyro-hyoid ligament.

ternally it is connected with the thyro-arytænoid muscle. And inferiorly it is continuous with the crico-thyroid ligament, K. The edge that bounds the ventricle is straight and well defined, and vibrates to produce sounds. The ligament is composed of fine elastic tissue. Nature.

The *mucous membrane* of the larynx is continued from that investing the pharynx, and is prolonged to the lungs through the trachea. When entering the larynx it is stretched between the epiglottis and the tip of the arytænoid cartilage, forming the arytæno-epiglottid fold on each side of the laryngeal orifice: at this spot it is very loose, and the submucous tissue abundant. In the larynx the membrane lines closely the cavity, sinks into the ventricle, and is prolonged into the laryngeal pouch. On the thyro-arytænoid ligaments it is very thin and adherent, allowing these to be visible through it. Mucous membrane of larynx. Arrangement.

In the small part of the larynx above the vocal cords, the epithelium is of the laminar kind, and free from cilia. But a columnar ciliated epithelium covers the surface below the level of the superior cords, though it becomes flattened without cilia on the cords: on the epiglottis it is ciliated in the lower half. Epithelium differs in kind.

Numerous branched *glands* are connected with the mucous membrane of the larynx; and the orifices will be seen on the surface, especially at the posterior aspect of the epiglottis. In the edge of the arytæno-epiglottidean fold there is a little swelling occasioned by a mass of subjacent glands (arytænoid); and along the upper vocal cord lies another set. None exist over the vocal cords, but close to those bands is the collection of the sacculus laryngis, which lubricates the ventricle and the lower vocal cord. Glands.

Dissection of nerves and vessels. The termination of the laryngeal nerves may be dissected on the untouched side of the larynx. For this purpose the other half of the thyroid is to be disarticulated from the cricoid cartilage, care being taken of the recurrent nerve, which lies near the joint between the two. The trachea and larynx should be fastened down with pins; and after the thyroid has been drawn away from the cricoid cartilage, the inferior laryngeal nerve can be traced over the side of the latter cartilage to the muscles of the larynx, and the mucous membrane of the pharynx. Dissection of nerves: inferior,

Afterwards the superior laryngeal is to be found as it pierces the thyro-hyoid membrane, and branches of it are to be followed to the mucous membrane of the larynx and pharynx. Two communications are to be looked for between the laryngeal nerves; one is beneath the thyroid cartilage, the other in the mucous membrane of the pharynx. superior laryngeal:

An artery accompanies each nerve, and its offsets are to be dissected at the same time as the nerve. of vessels.

NERVES. The nerves of the larynx are the superior and inferior laryngeal branches of the pneumo-gastric (p. 111); the former is distributed to the mucous membrane, and the latter mostly to the muscles. Nerves are from vagus.

The *inferior laryngeal* nerve (recurrent), when about to enter the Recurrent nerve

larynx, furnishes backwards an offset to the mucous membrane of the pharynx; this joins filaments of the upper laryngeal. The nerve passes finally beneath the ala of the thyroid cartilage, and ends in branches for all the special muscles of the larynx, except the crico-thyroideus. Its small muscular branches are superficial, but that to the arytænoid muscle lies beneath the crico-arytænoideus posticus. Beneath the thyroid cartilage the inferior is joined by a long offset of the upper laryngeal nerve.

supplies special muscles except one.

Superior laryngeal nerve

The *superior laryngeal* nerve pierces the thyro-hyoid ligament, and gives offsets to the mucous membrane of the pharynx; it furnishes also a long branch beneath the ala of the thyroid cartilage to communicate with the recurrent nerve. The trunk terminates in many branches for the supply of the mucous membrane:—Some of these ascend in the arytæno-epiglottid fold to the epiglottis, and the root of the tongue. The others, which are the largest, descend on the inner side of the ventricular pouch, and supply the lining membrane of the larynx as low as the vocal cords. One nerve of this set pierces the arytænoid muscle, and ends in the mucous membrane.

joins recurrent.

and ends in mucous membrane.

Arteries

VESSELS. The arteries of the larynx are furnished from the superior and inferior thyroid branches (p. 79 and 71).

from superior thyroid:

The *laryngeal branch* of the *superior thyroid artery* enters the larynx with the superior laryngeal nerve, and divides into ascending and descending branches; some of these enter the muscles, but the rest supply the epiglottis, and the mucous membrane from the root of the tongue to the chorda vocalis. Like the nerves, it unites with the following artery both beneath the ala of the thyroid cartilage, and in the mucous membrane of the pharynx.

from inferior thyroid.

The *laryngeal branch* of the *inferior thyroid artery* ascends on the back of the cricoid cartilage, and ends in the mucous membrane of the pharynx and the posterior muscles of the larynx.

Other source.

Some other twigs from the superior thyroid artery perforate the crico-thyroid membrane, and ramify in the mucous lining of the interior of the larynx at the lower part.

Veins end differently.

Laryngeal veins. The vein accompanying the branch of the superior thyroid artery, joins the internal jugular or the superior thyroid vein (p. 79); and the vein with the artery from the inferior thyroid opens into the plexus of the inferior thyroid veins (p. 71).

SECTION XVII.

HYOID BONE, CARTILAGES AND LIGAMENTS OF THE LARYNX, AND STRUCTURE OF THE TRACHEA.

Dissection

Dissection. All the muscles and the mucous membrane are to be taken away so as to denude the hyoid bone, the cartilages of the larynx, and the epiglottis; but the piece of membrane joining the hyoid bone to the thyroid cartilage, and the ligament uniting one cartilage to another on the left side, should not be destroyed.

In the arytæno-epiglottidean fold of mucous membrane, a small cartilaginous body (cuneiform) may be recognised; an oblique whitish projection indicates its position.

The *hyoid bone* (os hyoides) (fig. 43) is situate between the larynx and the root of the tongue. Resembling the letter U, placed horizontally and with the legs turned backwards, it offers for examination a central part or body, and two lateral pieces or cornua on each side. Hyoid bone. Form.

The body, C, is thin and flattened and measures most in the transverse direction. Convex in front, where it is marked by a tubercle, it presents an uneven surface for the attachment of muscles; whilst on the opposite aspect it is concave. To the upper border the fibrous membrane (hyo-glossal) fixing the tongue is attached. Body of the bone.

The cornua are two in number on each side (large and small). The *large* cornu, H, continues the bone backwards, and is joined to the body by an intervening piece of cartilage. The surfaces of this cornu look somewhat upwards and downwards; and the size decreases from before backwards. It ends posteriorly in a tubercle. The *small* cornu, or appendix, J, is directed upwards from the point of union of the great cornu with the body, and is joined by the stylo-hyoid ligament; it is seldom wholly ossified. Side pieces, large and small.

CARTILAGES OF THE LARYNX (fig. 43). There are four large cartilages in the larynx, on which the vocal cords are fixed and supported, viz., the thyroid, the cricoid, and the two arytænoid. In addition there are some yellow fibro-cartilaginous structures, viz., the epiglottis, a capitulum to each arytænoid cartilage, and a small ovalish piece (cuneiform) in each arytæno-epiglottidean fold of mucous membrane. In larynx there are four large and some small cartilages.

The *thyroid cartilage*, B, is the largest of all: it forms the front of the larynx, and protects the vocal apparatus as with a shield. The upper part of the cartilage is considerably wider than the lower, and in consequence of this form the larynx is somewhat funnel-shaped. The anterior surface is prominent in the middle line, forming the subcutaneous swelling named *pomum Adami;* but the cartilage is concave behind at the same spot, and gives attachment to the epiglottis and the thyro-arytænoid muscles and ligaments. The upper border is notched in the centre. Thyroid cartilage is convex in front, concave behind.

The cartilage consists of two square halves, which are united in the middle line. Posteriorly each half of the cartilage has a thick border, which terminates upwards and downwards in a rounded process or cornu (E and F). Both cornua are bent slightly inwards: of the two, the upper, E, is the longest; but the lower one, F, is thicker than the other, and articulates with the cricoid cartilage. The inner surface of each half is smooth; but the outer is marked by an oblique line for the attachment of muscles, which extends from a tubercle near the root of the upper cornu, almost to the middle of the lower border. Formed of two halves, each having borders and cornua.

The *cricoid cartilage*, D, is stronger though smaller than the thyroid, and encircles the cavity of the larynx; it is partly con- Cricoid cartilage.

Form.

cealed by the shield-like cartilage, below which it is placed. It is very unequal in depth before and behind,—the posterior part being three times deeper than the anterior, something like a signet ring. Its contained space is about as large as the fore finger.

Surfaces.

The outer surface is rough, and gives attachment to muscles. At the back of the cartilage there is a flat and rather square portion, which is marked by a median ridge between two contiguous muscular depressions. On each side, immediately in front of the square part, is a shallow articular mark, which receives the lower cornu of the thyroid cartilage. The inner surface is smooth, and is covered by mucous membrane.

Fig. 43.*

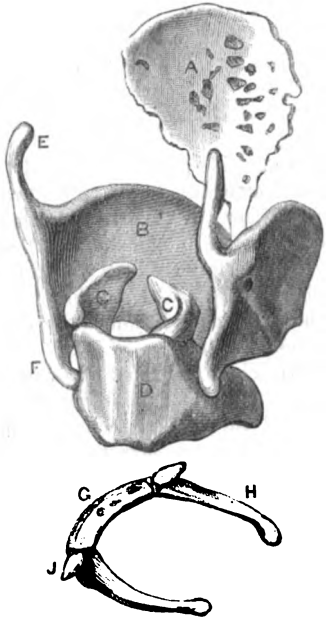

Borders; the uppermost uneven.

The lower border is undulating, and is united to the trachea by fibrous membrane. The upper border is nearly straight posteriorly, opposite the deep part of the ring; and this portion is limited on each side by an articular mark for the arytænoid cartilage. In front of that spot the border is sloped obliquely downwards to the middle line. At the middle line behind there is a slight excavation in each border.

Arytænoid cartilages.

The two *arytænoid cartilages*, C, are placed one on each side at the back of the larynx, on the upper border of the cricoid cartilage. Each is pyramidal in shape, is about half an inch in depth, and offers for examination a base and apex, and three surfaces.

Situation and form.

Base.

The base has a slightly hollowed surface behind for articulation with the cricoid cartilage, and is elongated in front into a point which gives attachment to the vocal cord. The apex is directed backwards and somewhat inwards, and is surmounted by the cartilage of Santorini.

Apex.

Three surfaces.

The inner surface is narrow, especially above, and flat. The outer is wide and irregular, and on it is a small projection at the base, which receives the insertion of some of the muscles. At the posterior aspect the cartilage is concave and smooth.

Fibro-cartilages of Santorini.

Cartilages of Santorini. Attached to the apex of each arytænoid

* Hyoid bone and the laryngeal cartilages: C. Body of the hyoid bone. H. Large cornu. J. Small cornu.
A. Epiglottis. B. Thyroid cartilage. C. Arytænoid cartilage. D. Cricoid cartilage. E. Upper cornu, and F. Lower cornu of the thyroid cartilage.

cartilage is the small, conical, fibro-cartilage of Santorini (corniculum capitulum), which is bent inwards towards the one of the opposite side. The arytæno-epiglottidean fold is connected with it.

Cuneiform cartilages. Two other small fibro-cartilaginous bodies, one on each side, which are contained in the arytæno-epiglottid folds, have received this name. Each is somewhat elongated and rounded in form, like a grain of rice ; it is situate obliquely in front of the capitulum of the arytænoid cartilage, and its place in the fold of the mucous membrane is marked by a slight whitish projection. Fibro-cartilages of Wrisberg.

The *epiglottis* (fig. 43, [A]) is single, and is the largest of the pieces of yellow fibro-cartilage. In form it is cordate ; and it resembles a leaf, with the stalk below and the lamina or expanded piece above. Its position is behind the tongue, and in front of the orifice of the larynx. During respiration it is placed vertically ; but during deglutition it takes a horizontal direction so as to close the opening of the larynx. Epiglottis. Form and position.

The anterior surface is bent forwards to the tongue, to which it is connected by three folds of mucous membrane ; and the posterior surface, hollowed laterally, is convex from above down. To its sides the arytæno-epiglottid folds of mucous membrane are united. After the mucous membrane has been removed from the epiglottis its substance will be seen to be perforated by numerous spaces, which lodge mucous glands. Surfaces. Sides. Foot stalk. Glands in it.

Between the epiglottis and the hyoid bone is a mass of yellowish fat with some glands ; this has been sometimes called the epiglottidean gland. Supposed gland.

LIGAMENTS OF THE LARYNX. The larynx is connected by extrinsic ligaments with the hyoid bone above and the trachea below. Other ligaments unite together the cartilages, sometimes with joints. Ligaments of the larynx,

Union of the larynx with the hyoid bone and the trachea. A thin loose elastic membrane (thyro-hyoid) extends from the thyroid cartilage to the hyoid bone ; and a second membrane connects the cricoid cartilage with the trachea. between os hyoides and trachea.

The *thyro-hyoid ligament* (fig. 42, [L]) is attached on the one part to the upper border of the thyroid cartilage ; and on the other, to the upper border of the hyoid bone, at the posterior aspect. Of some thickness in the centre, it gradually becomes thinner towards the sides ; and it ends laterally in a rounded elastic cord, which intervenes between the extremity of the hyoid bone and the upper cornu of the thyroid cartilage. Thyro-hyoid membrane. Arrangement.

The superior laryngeal nerve and vessels perforate the ligament, and a synovial membrane is placed between it and the posterior surface of the hyoid bone. In the elastic lateral cord of the ligament will be found occasionally a small ossific nodule (cartilago triticea). Connections.

The membrane joining the lower border of the cricoid cartilage to the first ring of the trachea—*crico-tracheal ligament*, resembles the bands joining the rings of the trachea to each other. Crico-tracheal membrane.

Union of the cricoid and thyroid cartilages. These cartilages are Between

cricoid and thyroid cartilages are joined in the middle line in front by ligament; and on the side, by a joint, with the small cornu of the thyroid cartilage.

an anterior ligament, The *crico-thyroid ligament* or membrane (fig. 44, [6]) closes the space between the thyroid, cricoid, and arytænoid cartilages, and the right half is now visible. It is yellow in colour, and is formed mostly of elastic tissue. At the centre it is thick and strong, but is thinner on each side as it is continued backwards. By the lower border it is fixed to the upper edge of the cricoid as far back on each side as the joint with the arytænoid cartilage. Its upper border, free and rounded, is covered by mucous membrane, and forms the lower vocal cord. In front it is united to the thyroid cartilage; and behind to the base of the arytænoid.

Fig. 44.*

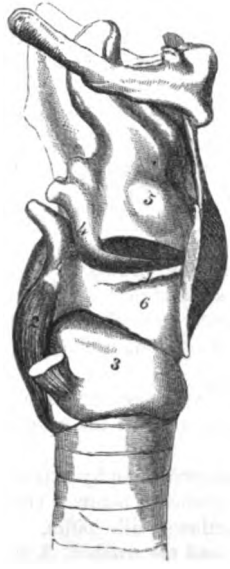

The ligament is partly concealed by the crico-thyroid muscle, and some small apertures exist in it for the passage of fine arteries into the larynx.

Use; The strong fore part of the ligament serves the purpose of uniting the two large laryngeal cartilages; and the lateral, closing the larynx, ends above in the vocal cord.

and a lateral joint, A *capsular ligament* surrounds the articular surfaces between the side of the cricoid and the lower cornu of the thyroid cartilage. Its fibres are strongest behind. A *synovial membrane* lines the capsule.

use. This joint admits forward and backward movements of the thyroid cartilage, by which the condition of the vocal cords is altered. If that cartilage is moved forwards the cords are stretched, and if backwards the cords are relaxed.

Between cricoid and arytænoid *Articulation of the cricoid and arytænoid cartilages.* The articular surfaces of the cartilages are retained by a loose capsule, and possess a synovial sac.

is a capsule and synovial sac. The *capsular ligament* is fixed to each cartilage around its articular surface; and is the strongest on the inner and posterior aspects —*posterior ligament.* A loose *synovial membrane* is present in the articulation.

Use. The arytænoid cartilage glides freely forwards and backwards, inwards and outwards; but if its horizontal movements are controlled by muscular action, it can be rotated around a vertical axis, the anterior spur being moved inwards and outwards. Obviously the state of the vocal cords will be changed by the movements of

* View of the vocal cords and crico-thyroid ligaments. 1. True vocal cord. 2. Post. crico arytæn. muscle. 3. Cricoid cartilage. 4. Arytænoid cartilage. 5. Sacculus laryngis. 6. Crico-thyroid membrane.

the cartilages. When the arytænoids glide in and out the cords will be approximated and separated; when backwards and forwards, the cords will be tightened and relaxed; and in rotation the cords will be moved away from, and brought towards each other. Action on vocal cords.

A kind of *capsule*, formed of thin scattered fibres, with a *synovial sac* unites the apex of the arytænoid cartilage with the hollowed base of the capitulum of Santorini. Sometimes these cartilages are blended together. Between arytænoid and capitulum.

Fibrous bands (thyro-arytænoid) join the *thyroid* with the *arytænoid cartilages*, and have been examined as the vocal cords (p. 160). Between thyroid and arytænoid.

Ligaments of the epiglottis. A band, *thyro-epiglottidean*, connects the foot-stalk of the epiglottis to the thyroid cartilage, close to the excavation in the upper border of the latter (fig. 42). Some fibrous and elastic tissues—*hyo-epiglottid ligament*, connect likewise the front of the epiglottis to the hyoid bone. Two ligaments of epiglottis.

STRUCTURE OF THE TRACHEA. The air tube consists of a series of pieces of cartilage (segments of rings) (fig. 40), which are connected together by fibrous tissue. The interval between the cartilages at the back of the tube is closed by fibrous membrane, and by muscular fibres and mucous glands. The trachea is lined by mucous membrane with subjacent elastic tissue. Constituents of trachea.

Cartilages. The pieces of cartilage vary in number from sixteen to twenty. Each forms an incomplete ring, which extends about three fourths of a circle; and each is convex forwards, forming the front and sides of the air tube. Both above and below, the cartilaginous pieces are less constant in size and form; for towards the larynx they increase in depth, whilst in the opposite direction they may be slit at their ends or blended together; and the lowest piece of cartilage is shaped like the letter V. Cartilages. Form. Peculiarities.

A fibrous tissue is continued from one to another on both aspects, though in greatest quantity externally, so as to incase and unite them; and it is extended across the posterior part of the air tube. Fibrous tissue.

Dissection. On removing for about two inches the fibrous membrane and the mucous glands from the interval between the cartilages at the back of the trachea, the muscular fibres will appear. Dissection.

After the muscular fibres have been examined the membranous part of the tube may be slit down, to see the elastic tissue and the mucous membrane.

Muscular fibres. Between the ends of the cartilages is a continuous layer of transverse bundles of unstriated muscle, which is attached to the truncated ends and the inner surface of the cartilages. By the one surface the fleshy fibres are in contact with the membrane and glands, and by the other with the elastic tissue. Some longitudinal fibres are superficial to the transverse; they are arranged in scattered bundles, and are attached to the fibrous tissue. Muscular fibres close trachea behind.

The *elastic tissue* forms a complete lining to the tracheal tube beneath the mucous membrane; and at the posterior part, where the cartilages are deficient, it is gathered into strong longitudinal Elastic tissue lines trachea.

folds. This layer is closely connected with the mucous membrane covering it.

Mucous membrane, epithelium, The *mucous membrane* of the trachea lines the tube, and resembles that of the larynx in being furnished with a columnar ciliated epithelium.

and glands. Connected with this membrane are numerous branched *mucous glands* of variable size. The largest are found at the back of the trachea, in the interval between the cartilages, where some are placed beneath the fibrous membrane with the muscular fibres, and others outside that layer.

Other smaller glands occupy the front and sides of the trachea, being situate on and in the fibrous tissue connecting the cartilaginous rings.

Section XVIII.

PREVERTEBRAL MUSCLES AND VERTEBRAL VESSELS.

Deep muscles of spine. *Directions.* On the piece of the spinal column which was laid aside after the separation of the pharynx from it the student is to learn the deep muscles on the front of the vertebræ.

Dissection. *Dissection.* The prevertebral muscles will be prepared by removing the fascia and areolar tissue. The muscles are three in number on each side (fig. 45), and are easily distinguished. Nearest the middle line, and the longest, is the longus colli; the muscle external to it, which reaches to the head, is the rectus capitis anticus major; and the small muscle close to the skull, which is external to the last and partly concealed by it, is the rectus capitis anticus minor. The smaller rectus muscle is often injured in cutting through the basilar process of the occipital bone.

Longus colli. The LONGUS COLLI MUSCLE (fig. 45, A) is situate on the bodies of the cervical and upper dorsal vertebræ, and is pointed above, but

Origin larger below. It consists of two parts—internal and external, the former being vertical, and the latter oblique in direction, as on the right side of the figure.

by two pieces. The internal piece *arises* by fleshy and tendinous processes from the bodies of the two upper dorsal and two lower cervical vertebræ; and the external piece takes origin from the anterior transverse processes of four cervical vertebræ (sixth, fifth, fourth and third). Both parts of the muscle are blended above, and the whole

Insertion. is *inserted* by four slips into the bodies of the four upper cervical vertebræ.

Some of the lowest fibres of the muscle are attached separately by tendon to the anterior transverse process of one or two of the lower cervical vertebræ.

Parts in contact with it. In contact with the anterior surface of the muscle is the pharynx. The inner border is at some distance inferiorly from the muscle of the opposite side, but superiorly only the pointed anterior common ligament of the vertebræ separates the two. The outer border is

contiguous to the scalenus, to the vertebral vessels, and to the rectus capitis anticus major muscle.

Action. Both muscles bend forwards the neck; and the upper oblique fibres of one will turn the head and neck to the same side, by the attachment to the atlas and bodies of the vertebræ. Use.

The RECTUS CAPITIS ANTICUS MAJOR (fig. 45, [B]) is external to the preceding muscle, and is largest at the upper end. Its *origin* is by pointed tendinous slips, with the longus colli, from the summits of the anterior transverse processes of four cervical vertebræ (sixth, Rectus capitis major. Origin.

Fig. 45.*

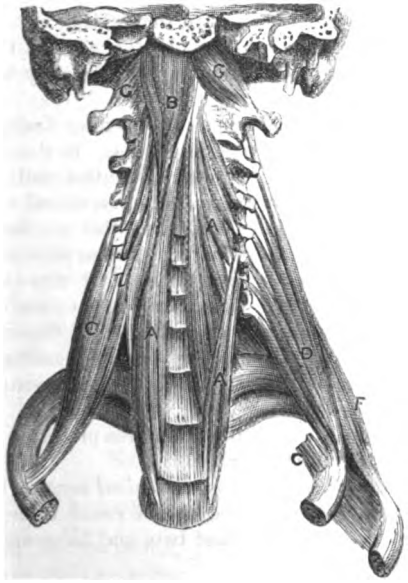

fifth, fourth, and third); and the fibres ascend to be *inserted* into the basilar process of the occipital bone, in front of the foramen magnum. Insertion.

The anterior surface of the muscle is covered by the pharynx, and by the carotid artery and the numerous nerves near the base of the skull. The muscle partly conceals the following one. At its insertion the rectus is fleshy, and reaches from the middle line to the temporal bone. Connections.

Action. Both muscles incline forwards the head; and one will bring the face to the same side by rotating the head. Use.

The RECTUS CAPITIS ANTICUS MINOR (fig. 45, [G]), is a small flat muscle, which *arises* from the anterior transverse process and body Rectus capitis minor is

* Deep muscles of the front of the neck, and the scaleni muscles. A. Longus colli. B. Rectus capitis anticus major. C. Scalenus anticus. D. Scalenus medius. F. Scalenus posticus. G. Rectus capitis anticus minor.

beneath preceding. of the atlas; and is *inserted* into the basilar process of the occipital bone between the foramen magnum and the rectus major, and half an inch from its fellow.

The anterior primary branch of the suboccipital nerve lies between the borders of this muscle and the rectus capitis lateralis.

Use. *Action.* Its power is very slight, but it will help in moving forwards the head.

Dissection of intertransversales. *Dissection.* The small intertransversales muscles will come into view when the other muscles have been removed from the front and back of the transverse processes. By tracing towards the spine the anterior primary branches of the cervical nerves, the intertransversales will be readily seen on their sides.

After the muscles and nerves have been examined, the tips of the conjoined transverse processes may be cut off to lay bare the vertebral artery.

Intertransverse muscles. The INTERTRANSVERSE MUSCLES are slender fleshy slips in the intervals between the transverse processes. In the neck there are

Number and attachments. seven pairs—the first being between the atlas and axis, and the last between the lowest cervical and the first dorsal vertebra. One set is attached to the anterior, and the other to the posterior tubercles on the tips of the conjoined transverse processes.

Connections. Between the muscles, except in the first two spaces, is the anterior primary branch of a cervical nerve; and beneath the posterior muscle is the other primary branch of the same nerve. In

Peculiarities. the upper space the posterior muscle is often wanting; and in the lowest space, the muscle of the anterior set is smaller than the others, or it may be absent.

Use. *Action.* By approximating the transverse processes these muscles bend the spinal column laterally.

Cervical nerves in their foramina give *Cervical nerves at their exit from the spinal canal.* The trunks of the cervical nerves issue from the spinal canal through the intervertebral foramina, except the first two, and bifurcate into anterior and posterior branches.

anterior The *anterior primary branch* passes outwards between the intertransverse muscles, and joins in plexuses with its fellows (p. 72).

and posterior branches. The *posterior primary branch* turns to the Back (p. 394) beneath the posterior intertransverse muscle, and the other muscles attached to the posterior transverse processes; in its course it lies close to the bone between the articular processes of the vertebra.

First two nerves differ *Peculiarities in the first two.* The first two nerves leave the spinal canal above the neural arches of the atlas and axis, and divide at the back of the neck into anterior and posterior branches.

in both anterior and The *anterior primary branch* of the first or suboccipital nerve has been examined (p. 113). The anterior branch of the second nerve, after perforating the membrane between the neural arches of the first and second vertebræ, is directed forwards outside the vertebral artery, and beneath the first pair of intertransverse muscles, to join the cervical plexus.

posterior branches. The *posterior primary branches* of the first two nerves are described in the dissection of the Back (p. 396).

The *vertebral artery* has been seen at its origin in the neck (p. 69); and its termination is described with the vessels of the brain. Entering usually the foramen in the sixth cervical vertebra, the artery ascends vertically through the corresponding foramina in the other vertebræ. Finally the vessel turns backwards on the neural arch of the atlas; and, passing beneath the ligament joining that vertebra with the os occipitis, enters the skull through the foramen magnum. In its course through the foramina the artery lies in front of the anterior trunks of the cervical nerves, except those of the first and second,—the former of which crosses on the inner, and the latter on the outer side. The vessel is accompanied by a vein, and by a plexus of nerves of the same name.

Vertebral artery in cervical vertebræ.

Position to the nerves.

A vein, and nerves are with it.

In the neck the artery furnishes small twigs to the surrounding muscles, the spinal canal, and the spinal cord.

Branches.

The *vertebral vein* begins by small radicles in the occiput, and in the muscles of the back of the neck, and enters the aperture of the atlas, where it receives sometimes a vein from the skull through the posterior condyloid foramen of the occipital bone. Accompanying the artery, the vein traverses the apertures between the transverse processes, and ends in the subclavian vein (p. 71).

Vertebral vein

ends in subclavian.

In its course it is joined by branches from the internal and external spinal veins; its other branches are described at p. 70.

Branches.

The *vertebral plexus of nerves* is derived from the inferior cervical ganglion of the sympathetic (p. 116). It surrounds the artery, and communicates with the spinal nerves as high as the third or fourth.

Vertebral plexus of nerves.

SECTION XIX.

LIGAMENTS OF THE VERTEBRÆ AND CLAVICLE.

Directions. On the remaining part of the spine, the ligaments connecting the cervical vertebræ to each other and to the occipital bone are to be learnt.

Directions.

Dissection. Disarticulate the last cervical from the first dorsal vertebra. Then remove altogether the muscles, vessels, nerves, and areolar tissue and fat from the cervical vertebræ. By sawing through the occipital bone, so as to leave only an osseous ring behind the foramen magnum, the ligaments between the atlas and the occipital bone can be more easily cleaned.

Dissection.

The COMMON LIGAMENTS attaching together the cervical vertebræ are similar to those uniting the vertebræ in other parts of the spine, viz., an anterior and a posterior common ligament; bands between the laminæ and spines; capsular ligaments and synovial membranes for the articulating processes; and an intervertebral ligament between the bodies of the bones.

Common ligaments of a vertebra;

Directions. The common ligaments will be best seen on the dorsal or lumbar portion of the spine where they are more fully developed; their preparation and description will be found at the end of the

these described elsewhere.

thorax, with the description of the ligaments of the spine (p. 373). Should the student examine them in the neck, to see their difference in this region of the spine, he should leave uncut the neural arches of the three highest cervical vertebræ, to which special ligaments are attached.

Special ligaments

SPECIAL LIGAMENTS unite the first two cervical vertebræ to each other and to the occipital bone: some of these are external to, and others within the spinal canal.

between first two vertebræ

The *ligaments outside the spinal canal* are thin fibrous membranes, which connect the bodies and arches of the first two vertebræ in

Fig. 46.*

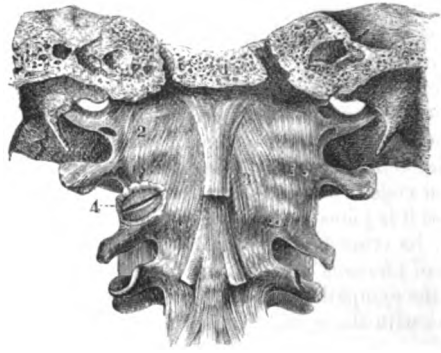

and occipital bone.

front and behind; and join the atlas with the occipital bone at the same aspects.

Capsular ligaments surround the articular surfaces of all the bones; but these will be examined more conveniently after the spinal canal has been opened.

Posterior and

Union of the atlas with the axis. The *posterior ligament* (atlo-axoid) (fig. 47, [2]) is a thin loose membrane, which is attached by one margin to the neural arch of the atlas, and by the other to the corresponding arch of the axis. Below the surface are some deeper and stronger fibres. The posterior primary branch of the second nerve pierces it.

anterior atlo-axoid

The *anterior ligament* (fig. 46, [3]) unites the bodies of the first two vertebræ in the same manner as the preceding ligament connects their arches. It is thickest in the middle.

and anterior

Union of the atlas with the occipital bone. The *anterior ligament* (occipito-atloid) (fig. 46, [2]) is thin and wide, and passes from the basilar process of the occipital bone, in front of the foramen magnum to the body of the atlas. The middle part of the ligament, which is fixed to the tubercle on the front of the atlas, is much the thickest.

* External ligaments in front between the atlas and axis and the occipital bone (Bourgery). 1. Sawn basilar process. 2. Anterior occipito-atloid. 3. Anterior atlo-axoid. 4. Articulation of the articular processes cut open.

The *posterior ligament* (fig. 47, [1]) is fixed to the occipital bone behind the foramen magnum, and to the neural arch of the atlas. It is thin; and at its attachment to the atlas the vertebral artery ([3]), and posterior occipito-atloid.

Fig. 47.*

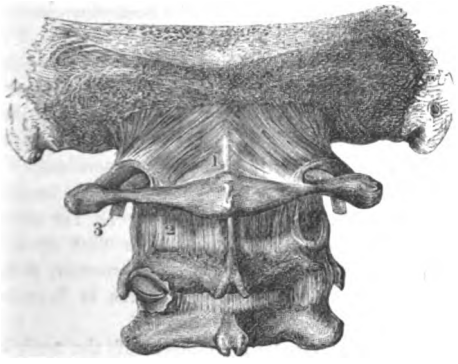

and the posterior primary branch of the suboccipital nerve pass beneath it.

The *ligaments inside the spinal canal* are much stronger, and assist in retaining the skull in place during the rotatory and nodding movements of the head. Between the occipital bone and the second Ligaments internally between same bones.

Fig. 48.†

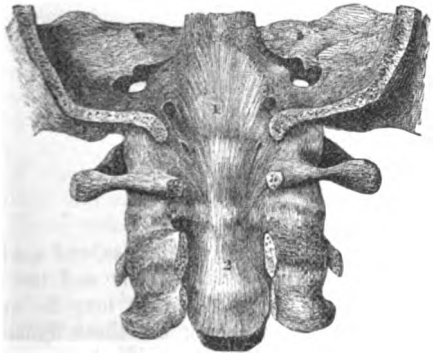

vertebra are three ligaments—a central, and two lateral or check; and the odontoid process of the axis is fixed against the body of the atlas by another transverse band.

Dissection. Supposing the neural arches of the cervical vertebræ Dissection of the ligaments.

* External ligaments behind between the atlas, axis, and the occipital bone.—1. Posterior occipito-atloid ligament. 2. Posterior atlo-axoid. 3. Vertebral artery entering beneath the occipito-atloid ligament.

† Internal ligament between occipital bone and axis (Bourgery). 1. and 2. Attachments of the occipito-axoidean ligament.

to be removed except in the first three, the arches of these vertebræ are to be sawn through close to the articular processes. Nextly the ring of the occipital bone bounding posteriorly the foramen magnum is to be taken away. Lastly, the student should detach the tube of dura mater from the interior of the spinal canal; and, on raising from below the upper end of the posterior common ligament of the bodies of the vertebræ, the ligamentous band between the occipital bone and the axis (occipito-axoid) will come into view.

Between skull and axis is a wide layer.

Union of the occipital bone with the axis. The *central ligament* (occipito-axoidean) (fig. 48, 1) is a strong layer beneath the posterior common ligament of the bodies of the vertebræ, and is rather triangular in form with the base uppermost. Above it is attached to the basilar process (on the cranial aspect) near the margin of the foramen magnum, extending as far on each side as the insertion of the check ligaments. From that spot it descends over the odontoid process, and, becoming narrower, is inserted into the body of the axis. Occasionally a bursa is found between it and the transverse ligament of the atlas.

Dissection of transverse ligament.

Dissection (fig. 49). After the removal of the occipito-axoidean ligament, by cutting transversely through it above, and reflecting it, the student should define a strong band, the transverse ligament,

Fig. 49.*

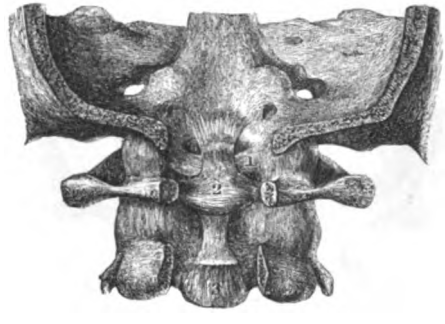

which crosses the root of the odontoid process, and sends upwards and downwards a slip to the occipital bone and the axis. The upper offset from the transverse ligament may be cut through afterwards for the purpose of seeing the check ligaments which diverge, one on each side, from the odontoid process.

Two lateral or check ligaments.

The lateral *odontoid* or *check ligaments* (fig. 49, 1) are two strong bundles of fibres, attached by one end to the side of the head of the odontoid process, and by the other to a depression on the inner surface of the condyle of the occipital bone. These ligaments are covered by the occipito-axoidean band; their upper fibres are short and almost horizontal, and the lower are longer and oblique.

* Internal ligaments between the occipital bone and the atlas and axis (Bourgery). 1. The left check ligament. 2. The transverse ligament, sending offsets upwards and downwards. 3. Cut end of the occipito-axoidean ligament.

Between the lateral bands is a central *odontoid ligament*, which connects the tip of the odontoid process to the margin of the basilar process of the occipital bone. With a central band.

Union of the atlas with the axis. The *transverse ligament* of the atlas (fig. 49, 2), is a flat, strong, arched band behind the odontoid process, which is attached on each side to a tubercle below the inner part of the articular process. This ligament is widest in the centre ; and at this spot it has a band of longitudinal fibres connected with the upper and lower margins (fig. 49), so as to produce a *cruciform* appearance : the upper band is inserted into the basilar process, and the lower, into the body of the second vertebra. Its surface towards the cord is concealed by the occipito-axoid ligament. To fix odontoid process there is a transverse ligament, named cruciform ;

This ligament fixes the odontoid process of the second vertebra against the body of the atlas, confining it in a ring (fig. 50).

When the transverse and check ligaments have been cut through, the tip of the odontoid process will be seen to have two cartilaginous articular surfaces,

Fig. 50.*

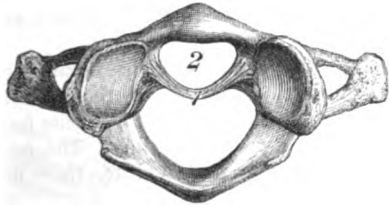

surfaces ; one in front where it touches the atlas, the other at the opposite aspect, where it is in contact with the transverse ligament. Two *synovial membranes* facilitate the movements of the odontoid process, one serving for the joint between this piece of bone and the atlas ; and the other for the joint between it and the transverse ligament. and two synovial membranes.

Union of the articular surfaces. The articular surfaces of the occipital bone and atlas are surrounded by a capsular ligament of scattered fibres, which is strongest externally and in front. When the joint is opened, the condyle of the occipital bone will be seen to look somewhat outwards, and the hollowed surface of the atlas inwards. A *synovial membrane* is present on each side. Capsule and synovial sac to articular surfaces.

The articular surfaces of the first two vertebræ are enclosed on each side by a capsule (fig. 46, 4), which is stronger in front than behind. On opening the joint the surfaces of the bones may be perceived to be almost horizontal. On each side there is a separate loose *synovial membrane*.

Movements of the head. The head can be bent forwards and backwards : turned from side to side—rotation ; and inclined towards the shoulder. Movements of head, kinds of.

* First vertebra with the odontoid process removed from the socket formed by the bone and the transverse ligament. 1. Transverse ligament with its offsets cut. 2. Socket for the odontoid process.

To and fro. Nodding takes place in the joints between the atlas and occipital bone, the condyles gliding forwards and backwards. When the head is moved more freely, flexion and extension of the cervical vertebræ come into play.

Rotation. Rotation is permitted by the several joints between the atlas and axis. In this movement the axis is fixed, and the atlas, bound to it by the transverse ligament, moves to the right and the left, carrying the weight of the head. Too great a movement of the face to the side is checked by the odontoid ligament. Only part of the whole of the rotatory movement to one side is obtained between the atlas and axis, the rest being made up by the neck.

Head laterally. Approximation of the head to the shoulder is effected by the neck movement: perhaps a very slight degree of it may be due to gliding downwards of the occipital condyle of the same side on the articular surface of the atlas.

Joint at sternal end of clavicle. STERNO-CLAVICULAR ARTICULATION (fig. 51). The articular surfaces are somewhat irregular and adapted to each other, with an intermediate fibro-cartilage; and they are retained in contact by a capsular ligament; by a band to the first rib; and by another between the ends of the clavicles.

Dissection. *Dissection.* For the examination of the ligaments of the sterno-clavicular articulation, take the piece of the sternum that was set aside for the purpose (p. 121). If the ligaments have become dry, they may be moistened for a short time. The several ligaments will appear in the situation indicated by their names, after the removal of some fibrous tissue.

Capsular ligament. *Capsular ligament.* This is a thin membranous expansion (fig. 51, [1]), which incases the articular ends of the bones and the fibro-cartilage. It is attached near the articular surface of each bone, and is thinner before than behind. Sometimes the stronger fibres in front and at the back are described as separate ligaments.

Interclavicular, The *interclavicular ligament* (fig. 51, [3]) extends above the sternum, between the ends of the clavicles. The fibres do not cross in a straight line, but dip into the hollow between the collar bones, and are connected with the upper piece of the sternum.

and costo-clavicular ligament. The *costo-clavicular ligament* (fig. 51, [2]) is a short strong band of oblique fibres between the first rib and the clavicle. Inferiorly it is fixed to the upper surface of the cartilage of the first rib, and superiorly to a tubercle on the under surface of the clavicle near the sternal end. The subclavius muscle is in front of the ligament.

Sometimes the clavicle touches the rib, and is provided with an articular surface and a synovial membrane.

Fibro-cartilage. The *interarticular fibro-cartilage* (fig. 51, [7]) will come into view by cutting the ligaments before described, and raising the clavicle. It is ovalish in form and flattened, but is thicker at the circumference than the centre.

Attachments. By its upper margin and surface the cartilage is united to the head of the clavicle which is embedded in it; and by the opposite surface and margin it is inserted into the cartilage of the first rib. At its circumference it unites with the capsule of the

joint. Sometimes there is an aperture in the centre of the fibro-cartilage.

Two *synovial sacs* are present in the articulation, one on each side of the fibro-cartilage. The sac in contact with the sternum is looser than that touching the clavicle. Two synovial membranes.

Movement. The inner end of the clavicle can be moved up and down, and forwards and backwards, and the direction it takes is Motion, four ways.

Fig. 51.*

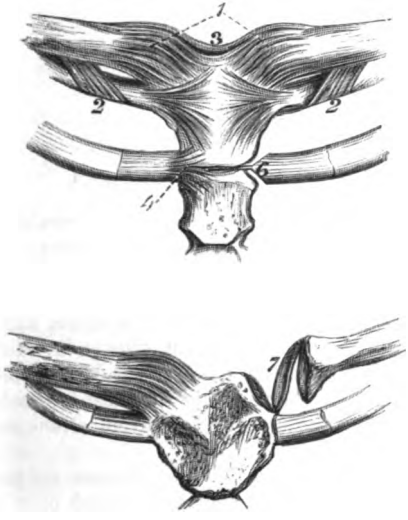

the opposite to that of the limb and the shoulder. Thus when the limb is depressed the sternal end of the clavicle is raised; and if the arm is elevated, the inner end of that bone will be lowered. When the shoulder is forced back the collar bone moves forwards at the sternum; and the inner end of that bone will project back when the shoulder is impelled forwards. The extent of each movement is but limited, though those forwards and upwards are the freest; and dislocation may ensue in any direction, except downwards.

* Ligaments of the inner end of the clavicle, and of the cartilage of the second rib. 1. Capsule. 2. Costo-clavicular ligament. 3. Interclavicular ligament. 4. Ligaments of the second rib with the sternum. 6. Interarticular fibro-cartilage of second rib. 7. Interarticular fibro-cartilage of the clavicle.

CHAPTER II.

DISSECTION OF THE BRAIN.

SECTION I.

MEMBRANES AND VESSELS.

Position of the brain.

DURING the examination of the membranes, vessels, and nerves, the brain is to be placed upside down, resting in the coil of a cloth which supports it evenly.

Three membranes.

MEMBRANES OF THE BRAIN. The coverings of the brain (meninges) are three in number, viz. dura mater, pia mater, and arachnoid membrane. The dura mater is a firm fibrous investment, which separates and supports pieces of the brain, and serves as an endosteum to the bones. The pia mater is the most internal layer, and is very vascular. And the arachnoid is a thin serous sac, which is situate between the other two.

Besides enveloping the brain, these membranes are prolonged on the cord into the spinal canal. Only the cranial part of the two

Dura mater.

last will be now noticed. For the description of the cranial portion of the dura mater, see p. 9.

Arachnoid membrane.

The ARACHNOID is a thin serous membrane, which lines the inner surface of the dura mater, and is reflected over the pia mater and the brain. Around the vessels and nerves intervening between the skull and the brain, the membrane forms sheaths, which extend a short distance into the several apertures, and become continuous with the parietal or cranial portion. Like other serous membranes, it forms a sac which contains a lubricating moisture; and it consists of a parietal and a visceral part.

Parietal part.

The *parietal* part is inseparably united to the inner surface of the dura mater, giving this a smooth and polished surface, and is continued over the pieces of the fibrous membrane projecting between portions of the brain.

Visceral part is not close to brain,

The *visceral* part covers the encephalon loosely, especially at the under surface of the brain, and is united to the underlying pia mater by fibrous processes; beneath it there is a considerable interval (subarachnoid space). On the upper or convex surface of the great brain the membrane passes from one convolution to another, without dipping into the intervening sulci; though it lines the great median fissure as low as the extent of the falx. On the lower surface of

the cerebrum there is a large space between it and the centre of the brain. Still more posteriorly, between the hemispheres of the little brain, there is an interval, similar to that at the under surface of the cerebrum.

hollow beneath

varies at spots;

The *subarachnoid space* or the interval between the arachnoid membrane and the pia mater, is larger in one spot than another; and it contains more or less fluid, which has been named *cerebro-spinal*. The space is largest at the under surface of the great brain, about its middle, and in the fissure between the hemispheres of it and the cerebellum. Under the arachnoid, at the front of the fissure between the halves of the cerebellum, is the aperture of the fourth ventricle, by which that cavity communicates with the subarachnoid space.

it is the subarachnoid space,

which opens into brain.

The PIA MATER closely invests the brain, and dips into the fissures, as well as into the sulci between the convolutions and laminæ. Besides covering the exterior of the brain, it sends processes into the interior to supply vessels to the walls of the enclosed space: thus, one penetrates into the cerebrum below the corpus callosum, and is named velum interpositum; and two vascular fringes, which project into the fourth ventricle, are known as the choroid plexuses of that cavity.

Pia ma

sends pieces into the brain:

This membrane is a network of vessels, and is constructed of the minute ramifications of the arteries and veins entering into, or issuing from the cerebral substance; whilst the intervals between the vessels are closed by fine areolar tissue, so as to form a continuous thin layer. From the under surface of the membrane proceed numerous fine vessels for the nutrition of the brain.

it is a network of blood-vessels.

Vessels and nerves. The arachnoid membrane has but few vessels, whilst the pia mater is composed almost entirely of vessels. The pia mater is largely supplied by offsets of some cranial nerves, and by branches of the sympathetic which acccompany the vessels at the base of the brain (p. 20). Bochdalek has described branches to the arachnoid from some cranial nerves.

Vessels and nerves of membranes.

SUBDIVISIONS OF THE ENCEPHALON. Before the description of the arteries is given, the chief subdivisions of the encephalon may be shortly noticed.

The cranial or encephalic mass of the nervous system (fig. 59) consists of cerebrum or great brain, cerebellum or small brain, pons, and medulla oblongata. Each of these parts has the following situation and subdivisions:—

Outline of cranial mass.

The medulla oblongata, or the upper end of the spinal cord (fig. 59, *a*), lies in the groove between the halves of the small brain, and is divided into two symmetrical parts by a median fissure. To it several of the cranial nerves are united.

Upper part of spinal cord

The pons Varolii (fig. 59, *d*) is situate in front of the medulla oblongata, and is marked along the middle by a groove, which indicates its separation into halves. Anterior to it are two large processes (crura cerebri, *f*) connecting it to the great brain; on each side it is united to the small brain by a similar white mass (crus cerebelli); and behind it is the enlarged upper end of the cord.

Pons Varolii

and its crura.

Cerebellum. The cerebellum (fig. 59, *b*), or the small brain, is separated into two by a median fissure, and each half will be subsequently seen to consist of lobes.

Cerebrum, and its great divisions. The cerebrum (fig. 59, *r* and *p*), or the large brain, is divided into hemispheres by a longitudinal fissure in the middle line ; and each half is further subdivided into two by a transverse sulcus,—the fissure of Sylvius. In the centre of the cerebrum, between the hemispheres and in front of the pons, are several small bodies which will be afterwards enumerated.

Dissection of vessels

Dissection. To follow out the arteries, let the brain remain upside down, and let the arachnoid membrane be removed from them. Having displayed the trunks of the vertebral arteries on the medulla oblongata, and those of the carotid near the median fissure of the large brain, the student should lay bare on one side the branches

of large brain ; to the large brain. Define first the two arteries (anterior cerebral) lying in the median fissure and joining by a short branch ; next, an artery that passes outwards in the fissure of Sylvius (middle cerebral), and pursue it to the outer surface of the hemisphere. Look then for a much smaller vessel (choroid), which sinks into the brain on the outer side of the crus cerebri. By gently raising the cerebellum on the same side, the last artery of the cerebrum (posterior cerebral) may be traced back along the inner aspect of the hemisphere.

of small brain. Two arteries pass out to the small brain. One on the upper surface (upper cerebellar) may be brought into view on raising the cerebellum, with the slender fourth nerve by its side. The other artery (lower cerebellar) turns inwards to the median hollow, and may be easily followed.

Arteries of the brain. ARTERIES OF THE BRAIN (Fig. 52). The brain is supplied with blood by the vertebral and internal carotid arteries.

Vertebral ends in basilar, The VERTEBRAL ARTERY, [12], is a branch of the subclavian trunk (p. 70), and enters the skull through the foramen magnum ; directed upwards round the medulla oblongata, it blends with its fellow in a common trunk (basilar) at the lower border of the pons. As the

winds round medulla. vessel winds round the upper end of the cord, it lies between the roots of the suboccipital and hypoglossal nerves ; but it is afterwards internal to the last.

Branches *Branches.* Between its entrance into the spinal canal and its termination, each artery furnishes offsets to the spinal cord, the dura mater, and the cerebellum.

to spinal cord, *a.* The *posterior spinal branch* is of inconsiderable size, and arises opposite the back of the medulla : it descends along the side of the

anterior and cord, behind the nerves, and anastomoses with its fellow, and with branches that enter by the intervertebral foramina.

posterior ; *b.* The *anterior spinal branch* ([13]) is small like the preceding, and springs from the trunk opposite the front of the spinal cord. It joins the corresponding twig of the opposite side, and the resulting vessel is continued along the middle of the cord on the anterior aspect.

to dura mater. *c.* The *posterior meningeal artery* leaves the vertebral trunk oppo-

site the foramen magnum, and ramifies in the dura mater lining the fossa of the occipital bone.

d. The *inferior cerebellar artery* (posterior [10]) is distributed to the under surface of the cerebellum. Taking origin from the end of the vertebral, this branch winds backwards round the medulla, between the pneumo-gastric and spinal accessory nerves, to the

Branch to the under part of cerebellum:

Fig. 52*.

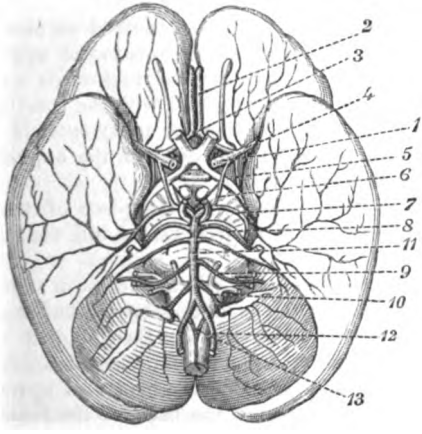

median fissure of the cerebellum. Directed onwards along the fissure the artery reaches the upper surface of the small brain, and there anastomoses with the superior cerebellar artery.

An offset of this branch ramifies over the under part of the cerebellum, and ends externally by anastomosing with the artery of the upper surface. As the vessel lies by the side of the aperture of the fourth ventricle it gives a small *choroid* twig to the plexus of that cavity.

offsets.

The BASILAR ARTERY ([11]), formed by the union of the two vertebrals, reaches from the lower to the upper border of the pons, where it ends by dividing into two branches (posterior cerebral) for the cerebrum. The vessel touches the basilar process of the occipital bone, from that circumstance receiving its name, and lies in the median groove of the pons. On each side of, and almost parallel to it is the sixth nerve.

Basilar artery. Extent and situation.

Branches. Besides the two terminal branches mentioned above, the artery supplies transverse offsets to the pons and the under part of the cerebellum, and a large branch to the upper surface of the cerebellum.

Branches:

* Arteries at the base of the brain. 1. Internal carotid trunk. 2. Anterior cerebral branch. 3. Anterior communicating. 4. Middle cerebral branch. 5. Choroidal branch. 6. Posterior communicating. 7. Posterior cerebral branch. 8. Upper cerebellar branch. 9. Internal auditory branch. 10. Inferior cerebellar branch. 11. Basilar artery. 12. Vertebral artery. 13. Anterior spinal branch.

transverse to the pons,

a. The *transverse arteries* of the pons are four or six small twigs, which are named from their direction, and are distributed to the substance of the pons. One of them (9) gives an offset (auditory) to the internal ear along the auditory nerve.

and inferior cerebellar.

b. Resembling this set of branches is the following artery, the *inferior cerebellar* (anterior) : this arises from the basilar trunk, and extends to the fore part of the under surface of the cerebellum, on which it is distributed.

Superior cerebellar :

c. The *superior cerebellar artery* (8) is derived from the basilar so near the termination as to be often described as one of the final branches of that vessel. Its destination is to the upper surface of the small brain, to which it is directed backwards over the third nerve and the crus cerebri, but parallel with the fourth nerve. On the upper surface of the cerebellum the artery spreads its ramifications, which anastomose with the vessel of the opposite side, and with the inferior cerebellar artery.

offsets.

Some twigs of this vessel enter the piece of the pia mater (velum interpositum), which projects behind into the interior of the cerebrum.

Posterior cerebral artery ;

d. The *posterior cerebral artery* (7) takes on each side a backward course, similar to that of the preceding artery, but separated from it by the third nerve. The vessel is then applied to the inner surface of the cerebrum, and divides into many branches : some of these supply the under part, whilst others turn upwards on both the outer and inner surfaces of the back of the hemisphere, and anastomose with the other cerebral arteries.

branches

Near its origin it is joined by the posterior communicating artery of the carotid ; and its branches to the brain are the following :—

to base of brain.

Numerous small long branches leave it close to its origin, and enter the base of the brain between the crura cerebri (posterior perforated spot).

Choroid branch.

A small *choroid* artery (posterior) supplies the fold of pia mater which projects into the cerebrum : this small branch is transmitted between the crus and hemisphere of the cerebrum to the velum interpositum and the choroid plexus.

Part of brain supplied by vertebral arteries.

From the foregoing examination of the offsets of the vertebral arteries and the basilar trunk, it appears that about half the encephalon—viz. the medulla oblongata, the pons, the cerebellum, and the posterior third of the cerebrum—receives its blood through branches of the subclavian arteries.

Internal carotid

The INTERNAL CAROTID ARTERY (1) terminates in branches for the remaining part of the cerebrum. The vessel emerges from the cavernous sinus (p. 19) inside the anterior clinoid process, and

ends in cerebral arteries.

divides at the inner end of the fissure of Sylvius into cerebral and communicating arteries. At the base of the brain the carotid lies between the second and third nerves, but nearest the former.

Branches.

Branches. In the skull the carotid gives off the ophthalmic offset, before it ceases in the following terminal branches to the cerebrum.

Anterior cerebral and

a. The *anterior cerebral artery* (2) supplies the inner part of the cerebral hemisphere. It is directed forwards to the median fissure

between the halves of the large brain; and as it is about to enter, it is united to its fellow by a short thick branch,—the *anterior communicating* (3). Then passing into the fissure, it bends round the anterior part of the corpus callosum, so as to be placed on the upper aspect in the natural position of the brain, and is continued backwards, distributing offsets nearly to the posterior extremity of the hemisphere.

anterior communicating artery;

It gives off numerous *branches*, and some of them supply the base of the cerebrum, thus:—

its offsets

Near the commencement it furnishes small branches to the brain (anterior perforated spot) contiguous to the inner end of the fissure of Sylvius: and it distributes some offsets to the under part of the frontal lobe.

to base of brain.

b. The *middle cerebral artery* (4) is the largest branch of the carotid, and ramifies over the outer side of the hemisphere. Entering the fissure of Sylvius, the artery divides into many large pieces, which issue at the outer end of that groove and, spreading over the external surface of the hemisphere, inosculate with the other two cerebral arteries at the front, the back, and the upper part of the brain. Only a few fine *offsets* require special notice:

Middle cerebral artery

ends in outer part of hemisphere:

A set of small branches arise at the inner end of the fissure of Sylvius, and enter the cerebral substance through the substantia perforata antica.

offsets.

c. The *posterior communicating artery* (5) is a small twig, which is directed backwards parallel to, and on the inner side of the third nerve, to join the posterior cerebral artery (of the basilar) near the pons.

Posterior communicating.

d. The *choroid artery* (anterior) (6) is small in size, and arises either from the trunk of the carotid, or from the middle cerebral artery: it passes backwards on the outer side of the preceding, and finds its way between the hemisphere and the crus cerebri to the choroid plexus of the lateral ventricle.

Choroid artery.

Circle of Willis. The arteries at the under part of the brain are united freely both on their own side and across the middle line in an arterial anastomosis,—the circle of Willis. On each side this circle is formed by the trunk of the internal carotid giving forwards the anterior cerebral, and backwards the posterior communicating artery. In front it is constructed by the converging anterior cerebral, and the anterior communicating artery. And behind is the bifurcation of the basilar trunk into the posterior cerebrals. In the area of the circle lie several bodies corresponding with the floor of the third ventricle.

Circle of Willis;

vessels that take a share

The complete inosculation between the cranial vessels in the circle of Willis allows at all times a free circulation of blood through the brain, even though a large vessel on one side of the neck should be obstructed.

and the free inosculation between them.

The VEINS of the brain enter the sinuses of the dura mater, instead of uniting into trunks as companions to the arteries.

Veins of the brain.

Two sets of veins belong to the *cerebrum*, viz. superficial or external, and deep or internal.

Two sets of cerebrum,

external and internal. The external veins of the upper surface are collected into the superior longitudinal sinus (p. 10); and those of the lateral and under parts enter the sinuses in the base of the skull, especially the lateral sinus.

The deep veins of the interior of the cerebrum join the veins of Galen, and reach the straight sinus.

External of cerebellum. The veins of the *cerebellum* end differently above and below. On the upper surface they are received by the veins of Galen and the straight sinus; and on the lower surface they terminate in the occipital and lateral sinuses.

Dissection. *Dissection.* The pia mater and the vessels are now to be stripped from the brain, and the origin of the cranial nerves is to be defined with great care. Over the chief part of the cerebrum, the pons, and the medulla, the pia mater can be detached with tolerable facility by using two pairs of forceps; but on the cerebellum the membrane adheres so closely as to require much care in removing it without tearing the substance of the brain.

Care to be taken in removing pia mater. In clearing out the fissure between the halves of the cerebellum on the under surface, the membrane bounding the opening of the fourth ventricle (p. 230) will probably be taken away: therefore the position, size, and limits of that opening between the back of the medulla oblongata and the cerebellum should be now noted.

When the surface has been cleaned, the brain is to be replaced in the spirit, but it is to be turned over occasionally, so that all the parts may be hardened.

SECTION II.

ORIGIN OF THE CRANIAL NERVE.

Origin The cranial nerves take origin from the encephalon, with one exception (spinal accessory), and pass from it through apertures in the skull.

is apparent and real. The origin of a nerve is not determined by the place at which it appears on the surface, for fibres or roots may be traced deeply into the brain substance. Each nerve has therefore a superficial or apparent, and a deep or real origin in the encephalon.

With respect to the superficial attachment there cannot be any doubt; but there is much difference of opinion concerning the deep origin, in consequence of the difficulty of tracing the roots. When the roots are followed into the encephalon, they enter masses of gray substance, which are looked upon as ganglia of origin.

Real enters gray matter.

Classification as nine or twelve pairs. The cranial nerves may be regarded either as nine or twelve pairs, according to the mode of classifying them.*

* Those anatomists, who take the smaller number after the example of Willis, include in one nerve all the trunks contained in the same aperture of the skull; as in the case of the eighth nerve, which consists of three trunks in the foramen jugulare. But those who are disposed with Sömmerring to

The several nerves may be designated first, second, third, and so forth: this numerical mode of naming applies to all, and is the one generally used. Designation

But a second name has been derived for some of the nerves from the parts to which they are supplied; as instances of this nomenclature the terms hypo-glossal, pneumo-gastric, may be taken. And a different appellation is given to others, in consequence of the function conferred on the part to which they are distributed, as the terms auditory and olfactory express. In this way two names may be employed in referring to a nerve:—one being numerical, the other local or functional, as is exemplified below. from number, name of part, or function.

The FIRST or OLFACTORY NERVE (olfactory process, fig. 53[1]) is soft and pulpy, being destitute of a neurilemma; and it may be considered an advanced part of the brain, for it has both gray substance and white fibres in its composition, like the cerebrum. Olfactory nerve

The olfactory process is a flat-looking band, wider at each end than in the middle, which is lodged in a sulcus on the under aspect of the frontal lobe of the cerebrum, and is kept in position by the reflection of the arachnoid membrane over it. When the so-called nerve is raised from the sulcus, it is prismatic in form, the apex of the prism being directed downwards (in this position). lies on frontal lobe,

Anteriorly the nervous substance swells into the *olfactory bulb*— a pyriform grayish mass, about half an inch in length, which rests on the ethmoid bone, and distributes nerves to the nose. forms olfactory bulb,

Posteriorly the olfactory process is connected to the cerebrum by three roots, external, internal, and middle.

The *external* or *long root* is a slender white band, which is directed backwards along the outer part of the anterior perforated space, and across the fissure of Sylvius, and sinks into the substance of the cerebrum. has external

The *internal* or *short root*, not always visible, is white and delicate, and comes from the inner side of the cerebral hemisphere. internal and

The *middle* or *gray root* is connected with the gray matter on the surface of the brain, by means of a conical elevation at the back of the sulcus which lodges the nerve. middle root.

Deep Origin. The external root is said to be traceable to one of the convolutions of the island of Reil. The inner root joins a band of white fibres connected with a convolution (gyrus fornicatus) to be afterwards examined. And the middle root, continuous with the gray matter of the convolutions, contains white fibres which enter the corpus striatum. Origin.

The SECOND or OPTIC ([2]) is the largest of the cranial nerves, except the fifth, and appears as a flat band on the crus cerebri. Anteriorly the nerves of opposite sides are united in a commissure. Posterior to the commissure the nerve is named optic *tract;* but beyond the commissural union, where it is round and firm, it is called optic *nerve*. The destination of the nerve is to the eyeball. Optic nerve, part called tract, part nerve.

enumerate twelve nerves, consider each of the three trunks of the eighth nerve before mentioned, to constitute a separate cranial nerve, notwithstanding that it may be combined with others in the foramen of exit.

Origin from cerebrum.

The *origin* of the nerve will be afterwards seen to come from the optic thalamus and the corpora geniculata, and from one of the corpora quadrigemina (nates).

Tract of the nerve.

The *tract* is the flattened part of the optic winding round the peduncle of the cerebrum. In front it ends in the commissure, and behind it splits into two pieces by which it is fixed to the brain. As the tract reaches forwards it crosses the crus cerebri, to which it is attached by its outer or anterior edge; and in front of the

Fig. 53.*

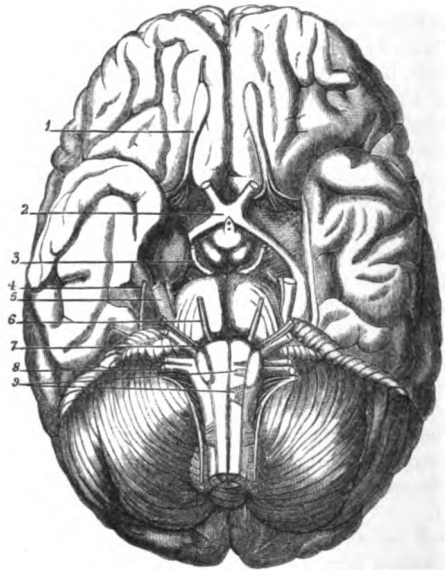

crus it is placed between the substantia perforata antica on the outside, and the tuber cinereum on the inside, but whether it receives filaments from the latter is uncertain.

Its commissure: situation,

The *commissure* (chiasma) of the nerves measures half an inch across, and lies on the olivary eminence of the sphenoid bone, within the circle of Willis. It is placed in front of the tuber cinereum; and passing beneath it (in this position of the brain) is the thin lamina cinerea.

arrangement of fibres.

In the commissure each tract is resolved into three sets of fibres with the following arrangement:—The outer fibres, few in number, are continued straight to the eyeball of the same side. The middle, the largest, decussate with the corresponding bundle of the other

* Origin of the cranial nerves. 1. Olfactory. 2. Optic. 3. Motor oculi. 4. Trochlear. 5. Trigeminal with small and large root. 6. Abductor oculi. 7. Facial and auditory, the former smaller and internal. 8. Eighth nerve, consisting of three trunks in a line: the upper, glosso-pharyngeal; the middle, pneumo-gastric; and the lowest spinal accessory. 9. Roots of attachment of the hypoglossal nerve.

tract,—those of the right nerve being continued to the left side, to the opposite eye, and *vice versâ*. And the most internal are continued through the tract of the other side back to the brain without entering the eye. At the front of the commissure, are placed some transverse fibres, which are prolonged to the eyeballs through the portion of each nerve in front of the commissure, but have not any connection with the tracts and the brain.

Trunk of nerve.

The part called nerve extends from the commissure to the eyeball. Leaving the skull by the optic foramen, it receives a tube of dura mater, and its course in the orbit is described in p. 46. In the eyeball it ends in the retina.

Origin of third nerve

The THIRD NERVE (3), motor nerve of the eyeball, is round and firm, and is attached by a slanting line of threads to the inner surface of the cerebral peduncle, near the locus perforatus, and close in front of the pons Varolii.

deep in crus cerebri.

Deep origin. The deep origin is uncertain. According to Stilling,* the fibres of the nerve pierce the peduncle, passing through the locus niger, and enter a nucleus of gray substance near the floor of the aqueduct of Sylvius.

Origin of fourth nerve from cerebellum,

The FOURTH OR TROCHLEAR NERVE (4) cannot be followed backwards at present to its origin. It is the smallest of the cranial nerves, and is attached to the valve of Vieussens over the fourth ventricle (fig. 68,4). The nerve appears between the cerebrum and the cerebellum, on the side of the crus cerebri; and is directed forwards to enter an aperture in the free edge of the tentorium cerebelli near the posterior clinoid process.

and Sylvian aqueduct.

Deep origin. In entering the valve of Vieussens, filaments of the nerves of opposite sides cross and communicate. Each divides into two roots; the anterior enters a nucleus of gray matter on the side of the aqueduct of Sylvius; the posterior joins a nucleus (upper trigeminal) near the top of the fourth ventricle (Stilling).

Fifth nerve has two roots.

The FIFTH OR TRIGEMINAL is the largest of all the cranial nerves, and consists of two roots, ganglionic or sensory, and aganglionic or motor, which are intermixed beyond the ganglion.

Origin from pons,

The nerve is attached to the side of the pons Varolii, nearer the upper than the lower border (5). The small or aganglionic root is highest, and is separated from the large one by two or three of the transverse fibres of the pons. Both roots pass outwards through an aperture in the dura mater, above the petrous part of the temporal bone, and are blended in the peculiar manner stated in page 18.

in floor of fourth ventricle;

Both roots penetrate the fibres of the pons, and are connected with nuclei in the floor of the fourth ventricle.

beginning of the large root,

Deep origin. The *large root* divides into two near the mass of gray matter called locus cærulus (p. 229). One piece arises from the gray matter near the locus cæruleus (upper trigeminal nucleus); and the other, from a deeper nucleus, *lower trigeminal*, opposite the lower border of the pons, within the fasciculus teres (Stilling).

and of small

The *small root* begins with the fourth nerve in the *upper trigeminal* nucleus near the top of the fourth ventricle (Stilling).

* *Untersuchungen über den Bau des Hirnknotens.*

Origin of sixth nerve.

The SIXTH NERVE (6), abducent nerve of the eyeball, springs from the pyramidal body close to the pons, and by a second band from the lower border of the pons.

from fourth ventricle.

Deep origin. The fibres of the nerve bend backwards, through the medulla oblongata, to a nucleus in the floor of the fourth ventricle, whose position is on the outer part of the fasciculus teres, and behind the anterior fossa. See Anatomy of the Fourth Ventricle (p. 229).

Seventh nerve has two parts.

The SEVENTH CRANIAL NERVE (Willis 7) appears at the lower border of the pons near the restiform body. It consists of two distinct trunks, facial and auditory; the former being the motor nerve of the face, and the latter the special nerve of the organ of hearing.

Origin of the facial.

The *facial nerve* (portio dura, seventh nerve, Sömmerring) is firm and round, and smaller than the auditory, internal to which it is placed. It comes from the lateral tract of the medulla, and is connected by a slip with the lower border of the pons.

Small accessory piece.

The facial nerve receives a small accessory band of fibres (intermediate portion of Wrisberg) from the same part of the medulla, and enters the internal meatus with the auditory trunk.

Auditory nerve.

The *auditory nerve* (portio mollis, eighth nerve, Sömmerring) has a surface attachment to the restiform body and the floor of the fourth ventricle. The nerve is very soft, and receives one of its names from that fact.

Deep origin of facial;

Deep origin. The *facial nerve* penetrates to the floor of the fourth ventricle, and arises from the same nucleus as the sixth nerve, which it joins (Clarke*).

of auditory.

The fasciculus of the *auditory nerve* which reaches the floor of the fourth ventricle, bends backwards over the restiform body to the auditory nucleus; and some arciform fibres out of the median sulcus are joined with this part of the root. The other fasciculus pierces the restiform body, and takes origin from a network connected with the posterior pyramid (Clarke).

Eighth nerve has three parts.

The EIGHTH CRANIAL NERVE (Willis 8) is placed along the side of the medulla oblongata, and consists of three distinct trunks, glosso-pharyngeal, pneumo-gastric, and spinal accessory: the names of the first two indicate their destination; and the last, besides being accessory to the pneumo-gastric, supplies some muscles.

Origin of glosso-pharyngeal.

The *glosso-pharyngeal nerve* (ninth nerve, Sömmerring) is the smallest of the three, and is situate highest. Its apparent origin is by three or more fibrils, which penetrate the lateral tract of the medulla close to the facial nerve.

Vagus.

The *pneumo-gastric* or *vagus* (tenth nerve, Sömmerring) is connected with the lateral tract of the medulla, below the glosso-pharyngeal nerve, by a series of filaments, which are collected at first into bundles, but are finally gathered into one flat band.

Spinal accessory has two parts;

The *spinal accessory nerve* (eleventh nerve, Sömmerring) consists of two parts—accessory to the vagus, and spinal.

accessory;

The *accessory* part is of small size, and arises by fine filaments in a line with the root of the vagus, as low as the first cervical nerve.

* On the structure of the Medulla Oblongata, by J. Lockhart Clarke, F.R.S., in the Philosophical Transactions for 1858, part i.

Finally this fasciculus throws itself into the pneumo-gastric nerve outside the skull. (See p. 112.)

The *spinal* part is firm and round, like the third or the sixth nerve, but only a small piece of it can be seen. It arises by a number of fine filaments from the lateral column of the spinal cord near the lateral fissure, as low as the sixth cervical nerve. As the nerve ascends along the side of the cord it lies between the ligamentum denticulatum and the posterior roots of the spinal nerves, with the upper of which it may be connected ; and it finally enters the skull by the foramen magnum. spinal:

All three nerves converge below the crus cerebelli, and rest on a small lobe of the cerebellum (flocculus). From that spot they are directed outwards to the foramen jugulare (p. 19). all converge n the skull

The fibrils of the nerves pierce the medulla ; and each nerve, except the spinal part of the eleventh, takes origin from a special deposit of gray matter at the back of the medulla oblongata, and near the lower angle of the fourth ventricle (p. 229).

Deep origin. The *glosso-pharyngeal* penetrates as far as the vagus nucleus, where it ends in fibrils which enter that deposit. Deep origin of glosso-pharyngeal

The *vagus nerve* arises in a special nucleus (p. 229) ; but some fibrils pass through the hypoglossal nucleus. of the vagus :

The *accessory part* of the *spinal accessory nerve* is transmitted to a special nucleus below that of the vagus ; and some fibres decussate across the middle line with their fellows. of accessory

The roots of the *spinal part* of the nerve, piercing the lateral column of the cord, pass through a collection of cells to the anterior cornu of the crescent (Clarke). and spinal.

The NINTH or HYPOGLOSSAL NERVE of Willis (twelfth nerve, Sömmerring[9]) is placed on the front of the medulla oblongata, and arises by a series of filaments from the sulcus between the pyramidal and olivary bodies, in a line with the anterior roots of the spinal nerves. Ninth nerve.

The filaments of origin unite into two bundles, which pierce separately the dura mater, and do not blend together till they are outside the cranial cavity. Origin from medulla.

Deep origin. The filaments of the nerve can be traced through the corpus olivare to a nucleus below the level of the fourth ventricle, and in front of the canal of the cord ; but some bend inwards to decussate with the nerve of the opposite side (Clarke). Deep origin near fourth ventricle.

SECTION III.

MEDULLA OBLONGATA AND PONS VAROLII.

The medulla oblongata and the pons are interposed between the spinal cord and the brain proper.

Directions. On a single brain the student may learn nearly all the anatomy of the medulla and pons ; but if he can procure one hardened specimen of the medulla oblongata and pons united, Directions.

and another of a vertical median section through those bodies, he will comprehend much more readily the following description of them.

Position. *Position.* The brain is to remain in the same position as for the examination of the nerves and vessels.

Upper part of spinal cord. The MEDULLA OBLONGATA is the dilated upper end of the spinal cord which is contained in the cranium (fig. 54). Its limit is the lower border of the pons in one direction, and the upper margin Situation. of the atlas in the other. This portion of the cord is pyramidal in

Fig. 54.* Fig. 55.†

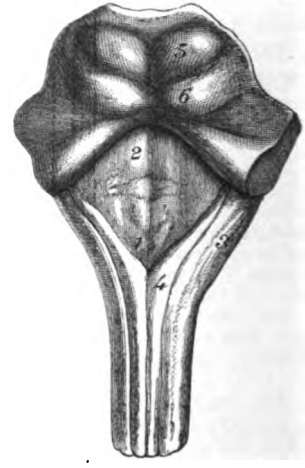

form, and measures about one inch and a quarter in length; half an inch in breadth below, and about an inch at its widest part.

Base. Its base joins the pons, the transverse fibres of the latter marking Apex. its limit; and its apex is blended with the spinal cord. The Surfaces. anterior surface is irregularly convex, and is in contact with the hollowed basilar process of the occipital bone. The opposite surface is somewhat excavated superiorly, where it forms the floor of the fourth ventricle; and it rests in the fissure between the halves of the cerebellum. On the posterior aspect there are not any cross fibres of the pons, as in front, to mark the extent of the medulla.

Division into halves by fissures. The medulla oblongata is divided into halves by a median fissure in front and behind. The fissures are in a line with those along the cord: the anterior ceases at the pons in a dilation (foramen cæcum), but the posterior is prolonged, behind the pons, into the floor of the fourth ventricle.

Components of each half. Each half of the medulla is constituted of pieces continuous with

* Anterior view of the medulla oblongata and pons. 1. Anterior pyramid. 2. Lateral tract. 3. Restiform body. 5. Corpus olivare. 6. The decussation.

† Hinder view of the medulla oblongata.—1. Floor of the fourth ventricle. —2. Eminentia teres. 3. Restiform body. 4. Posterior pyramid.

those of the spinal cord (fig. 54) ; and slight grooves indicative of these divisions are to be seen on the surface. Thus at the middle line in front is the anterior pyramid (1) corresponding with the anterior column of the cord ; at the middle line behind is the small posterior pyramid (fig. 55 4) continuous with the posterior median column. On the side is the larger projecting restiform body (fig. 54 3), joining below the posterior column of the cord ; and between this and the anterior pyramid is the lateral tract (2), with an oval projecting body (corpus olivare 5) on the exterior, which blends below with the lateral column.

Anterior pyramid is most internal

The *anterior pyramid* (fig. 54 1) is the most internal eminence and receives its name from its position and form. Situate on the side of the median fissure, it is internal to the olivary body, from which it is separated by a slight groove. Enlarging as it ascends, this body enters the pons, but, before disappearing beneath the transverse fibres, it is somewhat constricted and rounded.

Lateral tract

Lateral tract and *olivary body*. The lateral tract (funiculus lateralis 2) fills the interval between the anterior pyramid and the restiform body. Its surface width is not the same throughout: opposite the lower part of the medulla oblongata it measures as much as the pyramid ; but near the pons it is much concealed by the olivary body, so that it is seen only in the narrow interval between the corpus olivare and the restiform body.

not uniform in size :

Olivary body does not reach pons.

The olivary body (corpus olivare 5) is an oval projection, about half an inch long. A shallow groove separates it from the pyramid, and a deeper and wider one intervenes between it and the restiform body. This eminence is shorter than the pyramid, and does not reach to the pons. Its upper end is most prominent ; and arching round the lower end, and over the surface, are some white fibres (fibræ arciformes).

Some arched fibres.

Restiform body is the largest piece.

Restiform body (3). The restiform body (restis, a rope) forms the largest prominence on the half of the medulla oblongata, and cannot be seen satisfactorily except on a distinct preparation. It is posterior to the lateral tract, and projects on the side, so as to give the width to the upper part of the medulla oblongata. Behind, the restiform bodies diverge above from each other, and between them is the space of the fourth ventricle.

Posterior pyramid is close to posterior median fissure.

The *posterior pyramid* (funic. gracilis, fig. 55, 4) lies along the side of the posterior median fissure, and is much narrower than either of the other component pieces. By drawing forwards the medulla it will be seen to be slightly enlarged (clava) at the apex of the fourth ventricle, and then to become gradually indistinct along the inner part of the corpus restiforme.

Structure of medulla.

Structure. From the interposition of the medulla oblongata between the brain and the spinal cord, it is continuous with both. Below, the constituent pieces of each half join directly (as before said) those of the spinal cord ; but, above, they are continued chiefly to the cerebrum, only one piece (restiform) entering the cerebellum.

Dissection

Dissection (fig. 56). The student has now to show the continuity

to trace the pyramid.

of the constructing bodies of one half of the medulla oblongata with those of the spinal cord. Let him trace out first the fibres of the pyramid on the right side: in it two sets of fibres have to be shown—one from the same, and one from the opposite side of the cord. The fibres from the opposite half of the cord will appear in the median fissure, when the pyramids are gently drawn from one another, where they are named the decussating fibres; and to lay these bare more completely, the small part of the anterior column

Fig. 56.*

of the cord on the opposite side, which remains below the cross fibres (for the cord has been cut through near these), may be forcibly turned outwards.

Fibres of anterior pyramid.

Derivation.

The *anterior pyramid* (fig. 56, *a*) receives fibres inferiorly from the anterior column of the cord of its own side, and from the opposite half of the cord. The inner set of fibres, *b*, deep at their origin, become superficial, and are directed upwards close to the median fissure, joining the fibres continued from the anterior column of the cord; and as the inner fibres of each pyramid are derived from the opposite side, they cross each other in the median line—forming thus the decussation of the medulla oblongata.

Destination.

The fibres of the pyramid are white and longitudinal, and are collected into a bundle of a prismatic form. Superiorly they enter the pons (fig. 56), to reach the cerebrum.

Dissection of lateral tract.

Dissection. For the purpose of seeing the arrangement of the fibres

* Fibres of the medulla, pons, and crus cerebri. *a*. Anterior pyramid. *b*. Decussation of the medulla oblongata (decussation of the pyramids). *c*. Fibres of the pyramid in the pons. *d*. Fibres of the pyramid in the crus cerebri. *e*. Superficial fibres of the pons, cut through and reflected. *f*. Superficial fibres of the pons, in place.

of the lateral tract, the anterior pyramid is to be cut across on the right side between its decussation and the olivary body (fig. 57), and to be raised towards the pons.

The *lateral tract* of the medulla (*b*) is prolonged inferiorly into the portion of the spinal cord between the anterior and posterior roots of the nerves. The continuation of the tract ascends beneath the olivary body, and leaving the surface of the medulla enters the pons (fig. 57).* Lateral fibres of medulla pass deeply.

The *olivary body*, and its *fillet* (fig. 57, *c*). The olivary mass consists of three parts, viz. a gray incasing layer, a nucleus, and a band prolonged from it—the fillet. Olivary body, composition,

Fig. 57.*

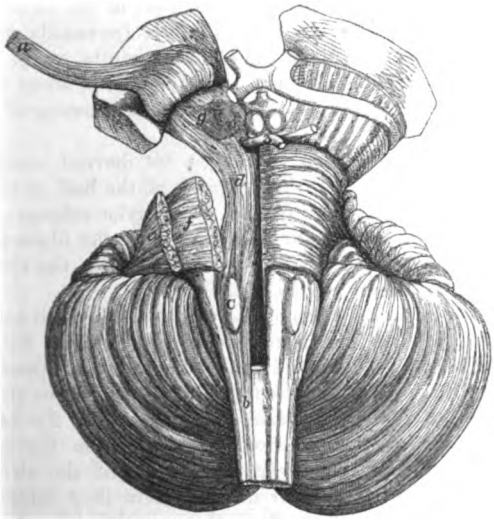

When the olivary body has been sliced obliquely, a very thin wavy layer of gray substance surrounding a nucleus of whitish matter will be apparent: this is the corpus dentatum (fig. 58, *f*). It forms a thin plaited capsule or bag, having a zigzag outline in a section, with the dilatation towards the surface, and the narrowed neck open and directed backwards near the middle line. It consists of small nucleated, and ramified nerve cells.† corpus dentatum is an incomplete sac open behind.

* Fibres of the lateral tract and of the olivary body. *a*. Anterior pyramid fibres, cut through, and raised as far as the optic thalamus. *b*. Lateral tract of the medulla oblongata. *c*. Olivary body, and fillet of the olivary body issuing at the upper end. *d*. Fibres of the lateral tract in the pons and crus cerebri. *e*. Superficial, and *f*. Deep transverse fibres of the pons, cut through, and turned outwards. *g*. Locus niger in the crus cerebri, between the fibres of the lateral tract and pyramid.

† The arrangement of the fibres in the sac is most complicated, and a fuller account may be obtained by consulting Mr. Clarke's Paper in the Philosophical Transactions for 1858.

Nucleus and transverse commissure.

The nucleus is the yellowish white substance filling the capsule; and from it and the capsule issue transverse fibres, which unite the olivary bodies across the middle line (fig. 58, *g*): this uniting band is close below the anterior median fissure.

Fillet, composition.

The fillet is a narrow band of fibres, which ascends from the olivary body to the cerebrum (fig. 57). It is formed both by longitudinal fibres of the lateral tract which diverge to enclose the corpus olivare, and by fibres derived from the sac.

Restiform body enters cerebellum.

The *restiform body* (fig. 54, [3]) is continuous inferiorly with the posterior column of the cord. Superiorly it bends outwards to the cerebellum without entering the pons.

Pyramid passes to cerebrum.

The *posterior pyramid* runs below into the posterior median column of the cord, and is directed above along the floor of the fourth ventricle, joining the fibres of the lateral tract of the same side.

Decussation of medulla.

The *decussation of the medulla oblongata* (pyramids, fig. 56, *b*) occupies the anterior groove of the oblong medulla, at the distance of three quarters of an inch from the pons. It is about a quarter of an inch in length, and is constructed by the crossing of three or four bundles of fibres from each side.

Mr. Clarke's view of the decussation.

In this intercommunication the fibres are derived, according to Mr. Clarke, from all the constituent parts of the half of the spinal cord of the opposite side, except from the anterior column; but the chief portion of the decussation is formed by the fibres from the opposite lateral column, blended with offsets from the contiguous gray substance of the crescent (p. 413).

Commissural fibres.

Arched or *commissural fibres* of the medulla. In each half of the medulla oblongata are fine transverse fibres, both on the exterior and in its substance. At the middle line the fibres of opposite sides unite, and give rise to a commissure between the halves (raphé).

Superficial set; beginning and ending.

The *superficial transverse fibres* (fig. 58, *s*, and fig. 54), more marked in some bodies, issue from the nucleus in the restiform body (Clarke), and advance over the surface of the olivary and pyramidal bodies to the anterior fissure, where they enter the half of the medulla of the same, and of the opposite side. Below the olivary body they form oftentimes a distinct band, the *fibræ arciformes* (fig. 54).

Fibræ arciformes.

Deep set; beginning, and ending.

The *deep transverse fibres* (fig. 58, *h*) are to be seen with the microscope on thin hardened transverse sections; they begin behind in nuclei of the posterior pyramid and restiform body (Clarke), and penetrate between the longitudinal fibres, and through the corpus olivare, as they reach forwards to enter the raphé in the middle line.

Raphé. Situation, and use.

The *raphé* (fig. 58, *h* and *g*), in which the arched fibres meet, occupies the middle line of the medulla above the decussation of the pyramids, and serves as the commissure between the halves of the medulla and the olivary bodies.

Gray matter of the medulla.

Gray matter of the medulla oblongata. In the medulla oblongata there are the remains of the gray matter of the spinal cord; and some special deposits. Cross sections of the part when hardened would be required to see them.

Remains of gray matter of the spinal cord. At the lower end of the medulla the central gray matter resembles that in the spinal cord (fig. 126), but it undergoes the following changes :*—The posterior cornu increases in bulk, and extends towards the side of the cord, where it appears on the surface, in front of the restiform body, as the gray tubercle of Rolando (tuberculo cinero, fig. 58, *t*). Higher in the medulla it becomes the chief nucleus of the sensory root of the fifth nerve.

Changes at lower end of medulla.

Posterior cornu,

The piece of the gray commissure behind the central canal of the cord joins, above, the nucleus of the vagus nerve, and contributes to the auditory nucleus : and the piece in front of the canal is laid

gray commissure ;

Fig. 58.†

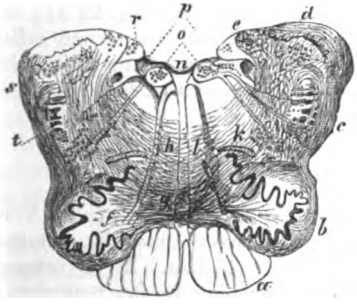

bare in the floor of the fourth ventricle by the inclination outwards of the restiform bodies ; above it enters the fasciculi teretes (p. 229).

Special deposits of gray matter. Other gray deposits exist in the medulla, both in front and behind :—those behind are near the floor of the fourth ventricle, and serve as nuclei of origin for certain nerves ; whilst those in front are interspersed amongst the fibres of the lateral columns of the cord.

Special deposits of gray matter.

Nuclei at the back of the medulla. A *nucleus* for the *hypoglossal nerve* is deposited in front of the central canal, and extends upwards into the floor of the fourth ventricle close to the median sulcus (fig. 58, *o*).

Nucleus of ninth nerve.

The *nucleus* of the accessory part of the *spinal accessory nerve* is placed opposite that of the hypoglossal, but behind the central canal.

Nucleus of spinal accessory

* The description of the arrangement of the gray matter in the medulla oblongata is a summary of the facts contained in Mr. Clarke's Paper in the "Transactions of the Royal Society for 1858."

† Transverse section of the medulla oblongata above the middle of the olivary body (Clarke). *a*. Anterior pyramid. *b* and *c*. Lateral Column. *d*. Restiform body. *e*. Posterior pyramid. *f*. Corpus olivare with roots of the ninth nerve piercing it. *g*. Olivary commissure. *h*. Deep transverse or commissural fibres of the medulla meeting in the raphé (a few more are added in this cut from a second drawing). *k*. Accessory olivary nucleus. *l*. Other gray deposits inside the olivary body. *n*. Floor of the fourth ventricle covered by epithelium. *o*. Nuclei of the ninth nerve. *p*. Nuclei of the vagus and glosso-pharyngeal nerves. *r*. Nucleus of the auditory nerve. *s*. Superficial transverse fibres. *t*. Remains of the gelatinous substance (tuberculo cinereo).

Nucleus of vagus,

The *nucleus of the vagus* begins on a level with the fourth ventricle (fig. 58, *p*), and is continuous below with that of the accessory nerve. On the surface it forms a pyriform swelling along the inner side of the posterior pyramid, and limits laterally the calamus scriptorius.

and of glosso-pharyngeal.

Above, this sinks under the auditory nucleus, and joins a *nucleus* for the *glosso-pharyngeal nerve* in a line with it.

Nucleus of auditory.

Above the last two nerves is another collection of cells serving as a *nucleus* for the *auditory nerve*. This projects on the lateral part of the medulla (fig. 58, *r*).

Gray matter in olivary body,

At the front of the medulla. Outside the pyramid is the *gray layer* of the *olivary body* (fig. 58, *f*) already described (p. 193).

behind it,

Behind this is another separate, elongated and flattened yellowish streak, the *accessory olivary nucleus* (fig. 43, *k*) ; while at the inner part of the olive, near the *raphé*, is a second *collection* (fig. 58, *l*),

and at the inner side.

which is broken up into pieces. Both of the last deposits Mr. Clarke considers to be but pieces of the cut folds of the corpus dentatum.

PONS VAROLII.

Pons:

The PONS, or ANNULAR PROTUBERANCE (pons Varolii, nodus encephali, fig. 54) is situate above the medulla oblongata, and between

position,

the hemispheres of the cerebellum. In its natural position in the skull it lies below the opening in the tentorium cerebelli. It is

form,

nearly of a square shape, though it is rather widest from side to side, and measures two inches in the last direction.

surfaces,

The anterior surface is grooved along the middle line, and is received into the basilar hollow in the base of the skull. By the opposite surface the pons forms part of the floor of the fourth ventricle.

and borders.

The upper border is longest and most curved, and arches over the cerebral peduncles ; and the lower border overlays the medulla oblongata. On each side is the crus cerebelli, whose fibres radiate over the surface.

It is formed by longitudinal and transverse fibres.

Structure. In the pons are alternating strata of transverse and longitudinal fibres (fig. 56) :—The transverse set are continuous with the fibres of the crus cerebelli, much gray matter being interspersed : and the longitudinal are prolonged from the medulla oblongata.

Dissection to expose the fibres.

Dissection. The transverse superficial fibres of the pons being divided along the line of the pyramidal body of the right side (fig. 56), may be turned outwards so as to denude the longitudinal fibres (*c*) of the pyramid ; and this first set of longitudinal fibres, having been cut across already in the medulla oblongata, may be raised as far as the upper border of the pons. Beneath them will appear the second or deep set of transverse fibres of the pons (fig. 57, *f*).

The deep transverse fibres may be cut through outside the pyramidal (fig. 57) ; then the deep longitudinal fibres from the lateral column and the posterior pyramid (*d*) will appear. Amongst

this last set of longitudinal fibres is the fillet of the corpus olivare, which the dissector should trace upwards from that body.

The superficial fibres of the pons can be seen on the side that is untouched.

The *transverse fibres* of the annular protuberance (fig. 56), are collected chiefly into two strata—a superficial and deep, which unite with their fellows in the middle line: they are commissural fibres of the cerebellum, and are derived from the crus or middle peduncle of that body. There are a few other transverse, which serve also as a commissure. The transverse fibres form a

The superficial set (fig. 56, *f*) are mostly horizontal, but some from the upper margin of the pons descend obliquely over the others. superficial

The deep layer (fig. 57, *f*) is thickest, and contains much gray matter between its fibres. and a deep layer.

The *longitudinal fibres* consist of two sets, viz. one from the anterior pyramidal body; and the other from the lateral tract and the posterior pyramid, to which a slip is added from the corpus olivare. The fibres are not continued simply through the pons, but are increased in number by the addition of others (peduncular) which, beginning in the upper two thirds of the pons, join them on the outer side. Two sets of longitudinal fibres.

The fibres of the anterior pyramid (fig. 56, *c*) pass through the pons between the two sets of transverse fibres, but not as one mass, for they are divided into a number of small bundles in their progress. Much increased in number, the fibres enter the crus cerebri at the upper border of the pons, and construct that fasciculated surface of the peduncle (*d*), which is now uppermost. From anterior pyramid;

The fibres of the lateral column and posterior pyramid are altogether deeper than the transverse fibres of the pons (fig. 57, *d*), and are mixed up with gray matter; they are also more numerous than the preceding set. They project close to the middle line, in the floor of the fourth ventricle, and form the eminence of the fasciculus teres (fig. 55, [2]); from that spot they are continued upwards to the crus cerebri, of which they form the deeper or cerebral part (fig. 57, *d*). In the pons a band from the olivary fasciculus is added to these fibres. from lateral tract and posterior pyramid,

The olivary fasciculus (fillet, fig. 57) divides into two slips in the pons. One passes backwards to the upper (in this position deeper) part of the crus cerebri, and ends in and beneath the corpora quadrigemina (p. 219, fig. 65, [4]). The other is continued to the crus cerebri with the fibres of the lateral column. from olivary body.

Commissure of the pons. At the back of the pons there is a commissure between the halves, opposite the deep longitudinal fibres. It consists, like that of the medulla oblongata, of fine antero-posterior and transverse fibres. Commissure of pons.

SECTION IV.

DISSECTION OF THE CEREBRUM.

Situation of the cerebrum.

The cerebrum, or the great brain, is the largest of the subdivisions of the encephalon, and weighs on an average 49 oz. in the male, and 44 oz. in the female. It fills the upper part of the cavity of the skull; and its under surface would correspond with a line on the head from the eyebrow to the articulation of the jaw; and from this point to the occipital protuberance.

Form; has two hemispheres joined by median pieces.

Taking the general form of the cranium, the cerebrum is convex on the upper aspect, and uneven on the lower. It consists of two hemispheres, which are placed side by side, and are partly separated by a median or longitudinal fissure. Across the middle line the halves are united by certain interior parts (commissures), as well as by several connecting structures at the under surface. Superiorly the surface of the hemisphere is without any large cleft; but inferiorly it is divided into two by a transverse fissure—that of Sylvius.

Under surface of cerebrum, partly split.

UNDER SURFACE OR BASE OF THE CEREBRUM (fig. 59). At its under surface the cerebrum is very irregular, in consequence of its fitting into inequalities in the base of the skull; and on this aspect the separation into hemispheres is not so complete as on the upper, for the median fissure exists only at the front and back. The following objects are to be recognised at the base of the brain along the middle line.

Parts along the middle line.

Immediately in front of the pons (*d*) are two large white masses, the peduncles of the cerebrum (crura cerebri, *f*), one belonging to each hemisphere; and between them is a space perforated by vessels, which is named locus perforatus posticus (*g*). Outside the peduncle is the optic tract (*i*); and between it and the inner part of the hemisphere is a fissure leading into the lateral ventricle.

In front of the peduncles are placed two white bodies like peas, the corpora albicantia (*e*); and anterior to these a grayish mass, called tuber cinereum (*h*). From the tuber cinereum a conical reddish tube, the infundibulum, descends to the pituitary body in the sella Turcica of the sphenoid bone.

Anterior to the tuber cinereum are the converging optic tracts with their commissure (*i*). Beneath the commissure lies a thin grayish layer—lamina cinerea, *m*; and still farther forwards is the great longitudinal fissure between the hemispheres, with the white corpus callosum (*n*) in the bottom of it.

At the inner end of the transverse fissure (Sylvian) across the hemisphere, is another spot, perforated by vessels, and distinguished by the name substantia perforata, or locus perforatus anticus (*l*).

Crus cerebri is fixed in hemisphere.

Peduncle of the cerebrum (crus cerebri, *f*). This is a large, white, stalk-like piece, which reaches from the upper border of the pons to the under part of the cerebral hemisphere of the same side, near

the inner margin. In the natural position the two peduncles fill the opening in the tentorium cerebelli. Each is about three-quarters of an inch long, and widens as it approaches the cerebrum. Crossing its outer surface is the optic tract; and between the crura of opposite sides is the interpeduncular space, which contains the locus perforatus, the corpora albicantia, and the tuber cinereum.

Structure. The peduncle consists of longitudinal fibres, continuous with the longitudinal fibres of the pons, which enclose here a mass of gray matter between them. Formed of longitudinal fibres.

Fig. 59.*

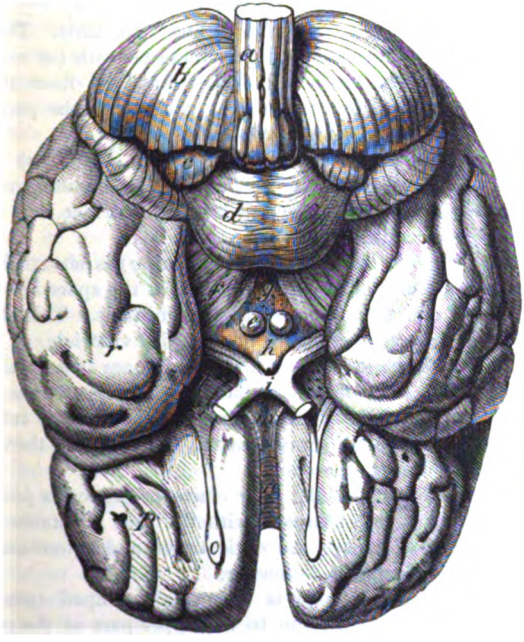

Dissection. For the purpose of showing the structure of the crus, on the right side (fig. 57), the optic tract should be divided, and the fibres continuous with the anterior pyramid of the medulla oblongata should be raised as far into the crus as the optic thalamus. In this proceeding the mass of gray matter (locus niger, *g*) will Dissection.

* Under surface of the brain. *b.* Cerebellum. *r.* Temporo-sphenoidal lobe of the cerebrum. *p.* Frontal lobe of the cerebrum: the great fissure between the two lobes, is the Sylvian. *a.* Medulla oblongata. *d.* Pons Varolii. *f.* Crus cerebri. *g.* Locus perforatus posticus. *e.* Corpus Albicans. *h.* Tuber cinereum. *i.* Commissure of the optic nerves. *l.* Locus perforatus anticus. *m.* Lamina cinerea. *n.* Lower end (rostrum) of the corpus callosum in the great median fissure: the point in front where it bends is named *genu*. On each side of the lamina cinerea a narrow white band is continued from the end of the corpus callosum: this is the fillet of the corpus callosum.

appear; and beneath it will be seen a second or deeper set of longitudinal fibres (*d*).

Its superficial fibres

The *superficial fibres*, which form the under or free surface of the crus, are continued from the anterior pyramidal body (fig. 56, *c*). They are longitudinal in direction, and coarse in texture, and are directed upwards radiating to the cerebrum. The surface of the

form crust;

peduncle, which is composed of these fibres, is called the *fasciculated* portion, or the *crust*.

deep fibres

The *deeper fibres* are also prolonged to the cerebrum. They are derived chiefly from the lateral tract and posterior pyramid of the medulla oblongata, with a slip from the olivary fasciculus (fig. 57, *d*). Others come from the cerebellum, and mix with the former: some of these decussate across the middle line * (p. 226). The fibres obtained from these four sources are situate beneath (as now seen) the locus niger: besides being deeper they are finer than the

form tegmentum.

superficial set, and enclose much gray substance: the part of the crus formed by them is named *tegmentum*.

Gray matter of crus.

The gray matter (locus niger) of the crus (fig. 57, *g*) forms a thin layer which reaches nearer the inner than the outer margin of the peduncle; it is convex towards the free surface, but concave in the opposite direction.

Locus perforatus.

The *posterior perforated spot* (pons Tarini, *g*) is situate between the peduncles of the cerebrum; in the area of the space is a layer of grayish matter, and numerous vessels penetrate it. This structure forms the hinder part of the floor of the third ventricle.

Corpora albicantia.

The *corpora albicantia* (corp. mamillaria, *e*) are two small, white bodies, about the size of peas, which are constructed in greater part by the crura of the fornix. If one, say the right, is cut across, it will be seen to contain gray matter. In front of them is the gray mass of the tuber cinereum.

Tuber cinereum

The median eminence of the *tuber cinereum* (*h*) forms part of the third ventricle, and is continuous with the gray substance in that cavity. In front of it are the optic tracts and commissure, and from its centre projects the following.

and infundibulum.

The *infundibulum* (funnel) is a conically-shaped tube which reaches from the tuber cinereum to the upper part of the posterior lobe of the pituitary body. It consists of a layer of gray matter, surrounded by the pia mater; and it is lined by the ependyma of the third ventricle, as far as it is pervious. In the fetus this tube is open between the third ventricle and the pituitary body, but in the adult it is closed inferiorly.

Pituitary body.

The *pituitary body* will be very imperfectly seen when it has been dislodged from its resting place: therefore it should be sometimes examined in the base of the skull by removing the surrounding bone. Its use is unknown.

Situation.

It is situate in the hollow (sella Turcica) on the sphenoid bone,

* M. Foville describes a median commissure for the medulla oblongata, pons, and cerebral peduncles, which is composed of the interweaving of fibres of opposite sides. See the work of M. Foville entitled: *Traité complet de l'Anatomie, &c., du Système Nerveux cérébro-spinal*, p. 323, 1844.

and consists of two lobes, anterior and posterior. The anterior is the largest, and is hollowed out behind, where it receives the round posterior lobe. In the adult this body is solid, and firm in texture; but in the fetus it is hollow, and opens into the third ventricle through the infundibulum.

Structure. It is firm and reddish externally, but softer and rather yellow internally. In it are nucleated cells, mixed with a granular semi-fluid material; and the whole is contained in roundish spaces, which are constructed by a stroma of areolar tissue with blood-vessels. Structure.

Dissection. To see the lamina cinerea and the anterior termination of the corpus callosum, the hemispheres are to be gently separated from each other in front. Dissection.

The *lamina cinerea* (*m*) is a thin concave layer of gray substance, which gradually tapers forwards from the tuber cinereum to the anterior termination of the corpus callosum. This stratum closes the anterior part of the third ventricle, and is continuous laterally with the anterior perforated spot. In consequence of its great thinness, this structure is often broken through in removing the brain. Gray lamina.

The *corpus callosum* (*n*), bent in front, is continued horizontally backwards in the longitudinal fissure to the lamina cinerea, and ends by two white narrow bands, the fillets or peduncles of the corpus callosum: each band is continued onwards by the side of the lamina cinerea to the anterior perforated spot. To the anterior bend of the corpus callosum the term knee (genu) is applied, and to the prolonged central part the appellation rostrum has been given. Laterally the corpus callosum reaches into the frontal lobe, and forms part of the floor of the lateral ventricle. Corpus callosum — ends inferiorly in two bands, — and extends into hemisphere.

Anterior perforated spot (substantia perforata antica, *l*) is a space near the inner end of the fissure of Sylvius, which is situate between the frontal and temporo-sphenoidal lobes of the cerebrum, and external to the optic tract. On the inner side it is continuous with the lamina cinerea; and crossing it, from within outwards, is the fillet of the corpus callosum. This space is gray on the surface; it corresponds with the corpus striatum in the interior of the brain, and is perforated by numerous vessels for that body. Substantia perforata antica.

Position of the part. Now the base of the cerebrum has been dissected, the brain should be turned over for the examination of the upper part. Something should then be placed beneath the front, in order that it may be raised to the same level as the back; and a rolled-up cloth should loosely encircle the whole, to support the hemispheres. Position of brain to examine upper part.

Upper Surface of the Cerebrum. On the upper surface the cerebrum, taken as a whole, is oval in form, and is convex in its outline, in accordance with the shape of the skull. Cerebrum is convex above, and

A *median longitudinal fissure* divides the cerebrum incompletely into two halves. At the front and back the hemispheres are quite separated by it; but at the middle and under parts they are united by connecting pieces, the largest of which is the white corpus callosum. In it the falx cerebri is lodged. divided into two by a median fissure.

Each half

Each hemisphere is larger in front than behind. Its outer surface is convex; but the inner is flat, and in contact in front with the opposite half. On the upper aspect the surface of the hemisphere is divided by fissures into lobes, and on the under aspect it is cleft into two large pieces by the fissure of Sylvius. The superficies of

is marked by convolutions and sulci.

the hemisphere is marked by tortuous eminences, the projections on it being named convolutions or gyri, and the intervening depressions, sulci or anfractuosities.*

Three fissures.

FISSURES OF THE HEMISPHERE. The larger fissures separate the lobes, and the smaller sulci mark the extent of particular convolutions. The fissures dividing the hemisphere into lobes are the three following:—

Fig. 60.†

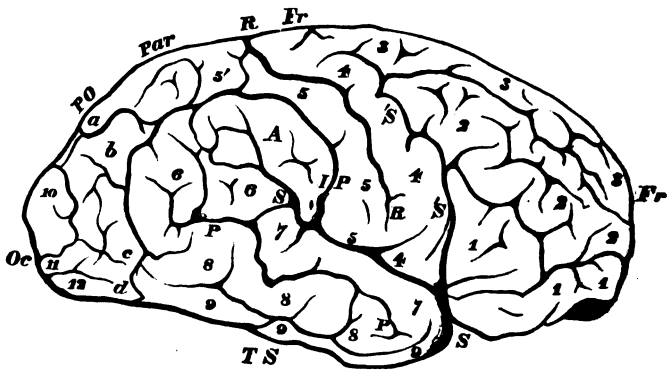

Sylvian,

The *fissure of Sylvius* (*S*, fig. 60) begins below at the anterior perforated spot, and directed out between the frontal and temporo-sphenoidal lobes, divides into two pieces, anterior and posterior.

fore part,

The anterior limb *'S*, ascends for a short distance into the frontal lobe.

hinder part.

The posterior limb, the continuation of the fissure, is directed obliquely upwards and backwards to about the middle of the outer face of the hemisphere. At its extremity it is sometimes divided into smaller sulci.

* In the following description of the surface anatomy of the cerebrum I have followed chiefly the arrangement of Professor Turner in his paper "ON THE CONVOLUTIONS OF THE HUMAN CEREBRUM;" and to him I am indebted for permission to copy the woodcuts employed in illustration of his publication.

† Lobes of the hemisphere, and convolutions and fissures of the outer surface. —*Fr.* Frontal lobe. *Par.* Parietal lobe. *Oc.* Occipital lobe. *T S.* Temporo-sphenoidal lobe. *R.* Fissure of Rolando. *S.* Posterior. *'S.* Ascending limb of the Sylvian fissure. *PO.* Place of the external parieto-occipital fissure which is not visible in a side view. *IP.* Intra-parietal sulcus. *P.* Parallel sulcus.—1, inferior; 2, middle; and 3, superior frontal gyrus; 4, ascending frontal; and 5, ascending parietal gyrus; 5', parietal lobule; 6, angular gyrus; 7, superior; 8, middle; and 9, inferior temporo-sphenoidal gyrus; 10, superior; 11, middle; and 12, inferior occipital convolution. A. Supra-marginal convolution—*a*, first; *b*, second; *c*, third; and *d*, fourth, annectant gyrus.

Fissure of Rolando (*R.* fig. 60). Beginning above, about half way along the hemisphere, in or near the longitudinal fissure of the cerebrum, it is prolonged outwards between the frontal and parietal lobes nearly to the posterior part of the Sylvian fissure,—about the middle of that limb. Fissure of Rolando.

The *external parieto-occipital fissure* (opposite *P O*, fig. 60,) begins in the median longitudinal fissure half way between the preceding and the hinder end of the hemisphere. It is very variable in extent, being sometimes an inch long, and at others only a slight indentation; but it may be always recognised by its continuity with the perpendicular fissure on the inner face of the hemisphere (fig. 62). Outer parieto-occipital fissure.

LOBES OF THE HEMISPHERE. Each hemisphere is divided into five lobes, which have the following names and limits:— Number of lobes;

The *frontal lobe* (*Fr*, fig. 60) forms the anterior half of the hemisphere. It is limited below by the fissure of Sylvius *S*, and behind by the fissure of Rolando,* *R*. Its under part, which rests on the orbital plate, has been called the orbital lobule. Frontal lobe and lobule.

The *parietal lobe* (*Par*, fig. 60) is placed behind the preceding, and reaches down to the Sylvian fissure. It is about half as long as the frontal. In front it is bounded by the fissure of Rolando, *R*, and behind by the parieto-occipital (*P O*). The upper and hinder part, close to the median fissure, is named the parietal lobule (5′). Parietal lobe and lobule.

The *occipital lobe* (*Oc*, fig. 60) constitutes the pointed end of the hemisphere and measures about a fifth of the whole. In front it is separated from the parietal lobe by the parieto-occipital fissure (*P O*), but below it blends with the following lobe. It rests on the tentorium. On the inner surface is a triangular piece, the occipital lobule (2′, fig. 62). Occipital lobe and lobule.

The *temporo-sphenoidal lobe* (*T S*, fig. 60) projects into the middle fossa of the base of the skull. It is situate behind the fissure of Sylvius, and below the parietal and occipital lobes. The outer surface is in contact with the cranium, and the opposite is supported mainly on the tentorium. Temporo-sphenoidal lobe.

The *central lobe*, or the island of Reil (*C*, fig. 61), lies in the Sylvian fissure, and is concealed by the overlapping of the frontal and temporo-sphenoidal lobes. On separating those lobes it will be seen to be bounded in front and behind by the limbs of the Sylvian fissure, and externally by a deep groove separating it from the frontal and parietal lobes. It is of a triangular form with the apex down. Central lobe

CONVOLUTIONS OF THE CEREBRUM. In different brains the convolutions vary slightly in form, and even in the two hemispheres of the same cerebrum they are not exactly alike; but there is always similarity enough for the recognition of the chief eminences. Each lobe possesses convolutions, but these run into each other by means of smaller gyri, either on the surface of the brain or at the bottom of the sulci; and the student may experience some difficulty at first in defining the limits of each. It is in the smaller gyri that the greatest variation will be found. Convolutions of hemisphere.

* By some the anterior limb of the fissure S is made the hinder bound of the lobe; but this is not so good an arrangement as the one in the text.

On outer surface.

A. CONVOLUTIONS OF THE OUTER SURFACE. About the middle of the hemisphere are two straight vertical convolutions, one on each side of the fissure of Rolando, *R*, which will serve as a starting point. In front of those two the convolutions are longitudinal; and behind they take an oblique direction to the back of the brain.

Frontal convolutions.

a. The *frontal convolutions* (fig. 60) form two sets, one on the outer, the other on the under surface of the frontal lobe: those on the outer aspect are four, viz., one vertical or posterior, and three longitudinal or anterior, as follows:—

Four outer: one ascending,

The *ascending frontal* (4) is the vertical, straight convolution, which bounds in front the Rolando fissure. It reaches down from the median to the Sylvian fissure (posterior limb). Along the anterior border it is joined by the three frontal convolutions; and below it unites with the most anterior convolution of the parietal lobe round the lower end of the fissure of Rolando, *R*.

and three longitudinal.

The three *longitudinal frontal convolutions* are much subdivided and blended, and are separated by two intervening sulci. They are named *superior* (3), *middle* (2), and *inferior* (1): they communicate behind by secondary gyri with the ascending frontal (4), the highest having often two processes; and are directed forwards one outside another to the anterior extremity of the hemisphere.

Inferior, with marginal.

The under or orbital surface of the frontal lobe, concave, is represented in fig. 61. Near the inner margin is a sulcus, the olfactory, lodging the olfactory nerve; and internal to it is the lower end of the marginal convolution (17). External to the sulcus lies a convolution, which is pointed behind, but widened and subdivided in front, and encloses smaller gyri and sulci within its coil: this has been subdivided into three parts, an inner (2), a posterior (3), and an external (6).

Four parietal convolutions:

b. The *parietal convolutions* (fig. 60), like the outer frontal, are four in number; an anterior, or ascending, which is vertical along the fissure of Rolando, and three directed back from it.

first, or ascending,

The *ascending parietal* (5), narrow and straight, limits behind the fissure of Rolando, and reaches from the middle line to the hinder limb of the Sylvian fissure, *S*. Above, it runs into the parietal lobule, 5′; and below, it joins the ascending frontal round the lower end of the fissure of Rolando. Behind it is separated from the other gyri of the parietal lobe by a sulcus, *I P*.*

second, or parietal lobule;

The *parietal lobule* (5′) appears to be an appendage to the upper end of the ascending convolution, and is continued back along the upper margin of the hemisphere as far as the parieto-occipital fissure. Subdivided on the surface into two chief parts it is joined behind to the occipital lobe by the small annectant gyrus (*a*). To its outer side lies the upper end of the intraparietal sulcus; and here it joins usually the following convolution, *A*.

third, or supra-marginal:

The *supra-marginal convolution*, *A*, lying outside and below the

* The *intraparietal sulcus* (*I P*, fig. 60, Turner), is placed between the ascending parietal and the supra-marginal convolution, *A*. Above, it is directed back near the upper part of the hemisphere, separating the parietal lobule (5′) and the supra-marginal convolution, *A*.

preceding, is interposed between the intraparietal sulcus, *I P*, and the Sylvian fissure (outer end). Variable in shape it joins, below, the ascending parietal convolution (5); it may communicate above with the parietal lobule, and behind with the following.

The *angular convolution* (6), very-complicated and not well defined, is placed at the extremity of the hinder limb of the Sylvian fissure, and is composed of two or three pieces. Above it is the parietal lobule; and below, the temporo-sphenoidal lobe which it joins. In front lies the supra-marginal convolution; and behind, the occipital lobe, with which it blends by the small annectant gyrus (*b*). fourth, or angular.

Fig. 61.*

c. The *occipital convolutions* (fig. 60) are small and very much divided, so that their outline is uncertain. They are three in number, lying one above another, and separated by sulci, something like the frontal gyri at the opposite end of the hemisphere. Three occipital convolutions;

The upper (10), forming part of the margin of the longitudinal fissure, receives an annectant gyrus from the parietal lobule. upper,

. The middle (11), crossing outwards the hemisphere, has two annectant gyri to other convolutions; one (*b*) joining it above to the angular convolution, and another (*c*) passing to the middle temporo-sphenoidal convolution. middle,

The inferior (12) occupies the tip of the hemisphere between the upper and under surfaces. At the inner end it is continuous with the upper gyrus; and at the outer end with the inferior temporo-sphenoidal convolution (9) by an annectant gyrus (*d*). and lower.

d. The *temporo-sphenoidal convolutions* (fig. 60), three in number, run from above down, and are separated from one another by two sulci. Three temporo-sphenoidal convolutions:

The superior (7) bounds posteriorly the horizontal limb of the Sylvian fissure. At the upper end it is connected by a gyrus with the angular convolution. upper,

The middle (8) is separated from the first by the parallel sulcus (*P*). Above, it blends commonly with the angular convolution, and middle,

* View of the orbital lobule and the central lobe.—*C*. Island of Reil, or median lobe. *O*. Olfactory sulcus. 2. Internal; 3, posterior; and 6, external orbital convolution. 17. Marginal convolution of the hemisphere.

is connected to the middle occipital convolution by an annectant gyrus (*c*).

lower, The inferior (9), less well marked than the other two, forms part also of the inner surface of the temporo-sphenoidal lobe (p. 208). By the upper end it is united to the third occipital convolution by an annectant gyrus (*d*).

with parallel sulcus. The *parallel sulcus* (*P*, fig. 60), named from its position to the Sylvian fissure, extends from the lower end of the temporo-sphenoidal lobe to the angular convolution.

Central lobe convolutions. *e.* The *convolutions of the central lobe* (*C*, fig. 61), about six in number, are straight for the most part, and are separated by shallow sulci: they are directed upwards from apex to base of the lobe. The posterior gyri are the longest and broadest; and the anterior joins the convolution of the under surface of the orbital lobule.

Convolutions on inner surface of hemisphere. B. The CONVOLUTIONS OF THE INNER SURFACE of the hemisphere (fig. 62) are generally well defined; but some being so long as to reach beyond the extent of a lobe, the arrangement of them in lobes cannot be followed, as on the exterior.

How to see them. *Dissection.* Without the use of a separate hardened hemisphere, the parts to be now described will not be seen satisfactorily. If the student possesses only one brain, he may bring into view much of the inner surface by cutting off the left hemisphere as low as the white corpus callosum in the median fissure.

Convolution of corpus callosum. *Convolution of the corpus callosum*, gyrus fornicatus (18), is long and simple, and arches round the body from which it takes its name. Beginning at the base of the brain in the anterior perforated spot, it bends backwards in contact with the corpus callosum (*Cal*), and below the back of that body blends by a narrowed piece with the uncinate convolution (19) of the temporo-sphenoidal lobe. Anteriorly a sulcus separates it from the following convolution; and smaller gyri often connect the two across that sulcus.

Marginal convolution, The *marginal convolution* (17) is named from its position on the edge of the median fissure. Its extent is rather more than half the length of the hemisphere, for it begins in front at the anterior perforated spot, and terminates near the back of the corpus callosum, just behind the fissure of Rolando. It is much subdivided on the surface; and on the under part of the frontal lobe (fig. 61) it lies internal to the olfactory sulcus. Between it and the preceding convolution is situate the calloso-marginal sulcus (*i*) which marks its hinder limit.

and calloso-marginal sulcus. The *calloso-marginal sulcus* (*i*, Huxley), designated from its situation, begins in front below the corpus callosum, and ends behind, near the back of the same body, by ascending to the edge of the hemisphere. Smaller gyri uniting the two bounding convolutions, frequently interrupt it; and secondary sulci are prolonged from it into the same convolutions.

Quadrilateral lobule. The *quadrilateral lobule* (18′) reaches from the marginal convolution in front to the parietal-occipital fissure behind. It is much divided by sulci, and projects above to the edge of the hemisphere; it joins below the gyrus fornicatus.

The *occipital lobule* (25) is triangular in shape, with the base upwards at the margin of the hemisphere. Measuring about an inch and a half in depth, it lies between the internal parieto-occipital fissure, *PO*, and the calcarine sulcus (*l*). Sulci running from apex to base divide it into four or five narrow convolutions. Occipital lobule.

Internal perpendicular or *parieto-occipital fissure* (*PO*, fig. 62) separates the two preceding lobules. Continuous with the external fissure of the same name, it opens below into the following. Inner parieto-occipital fissure.

The *calcarine sulcus l*, (Huxley) is directed across the back of the hemisphere below the level of the corpus callosum, and ends in front at the gyrus fornicatus (18), whose hinder limit it marks. Calcarine sulcus.

Fig. 62.*

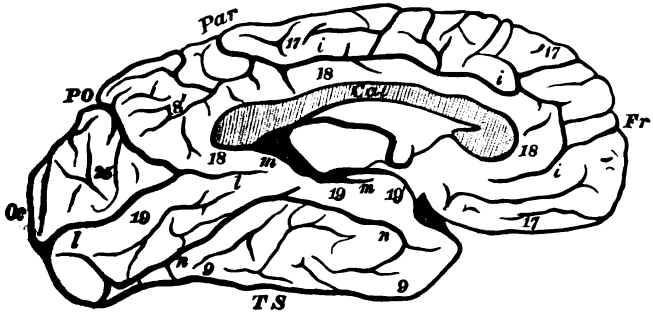

It receives above the internal perpendicular fissure; and it sinks into the posterior cornu of the lateral ventricle, forming the eminence of the hippocampus minor.

Internal temporo-sphenoidal convolutions (fig. 62) are two in number, viz., the uncinate and dentate, and occupy the tentorial surface of the hemisphere. Two temporo-sphenoidal convolutions:

The *uncinate* or *hippocampal convolution* (19), is prolonged from the posterior end of the hemisphere nearly to the tip of the temporo-sphenoidal lobe. It is somewhat narrowed in the middle, where the gyrus fornicatus blends with it; and is enlarged at each end, especially at the posterior where it is subdivided by sulci. Below it is a long curved sulcus, the collateral (*n*); and above it are the calcarine (*l*), and the dentate sulcus (*m*). From the anterior extremity a narrow piece (19, uncus) is prolonged back for half an inch on the inner side, like a hook. Uncinate:

Below the uncinate convolution is part of the inferior temporo-sphenoidal convolution (9), before described, which forms the lower

* Convolutions and sulci on the inner face of the hemisphere.—*P.O.* Internal parieto-occipital fissure. *Cal*, Corpus callosum, cut. *i*, calloso-marginal sulcus; *l*, calcarine sulcus; *m*, dentate sulcus; *n*, collateral sulcus; 17, marginal gyrus; 18, convolution of corpus callosum; 18′, quadrilateral lobule; 19, uncinate gyrus; 19′, crochet or hook of the uncinate gyrus; 25, occipital lobule; 9, inferior temporo-sphenoidal gyrus partly seen.

edge of the temporo-sphenoidal lobe, appearing more largely on the inner than the outer face.

with collateral

The *collateral sulcus n*, (Huxley) courses along the lower border of the uncinate convolution ; it projects into the inferior cornu of the lateral ventricle, and gives rise to the prominence of the eminentia collateralis. Secondary sulci emanate from it, and it is often interrupted by cross gyri.

and dentate sulcus ;

The *dentate sulcus m*, (Huxley) is the deep groove at the upper edge of the uncinate convolution ([19]), and corresponds with the prominence of the hippocampus major in the descending cornu of the lateral ventricle. Upwards it is limited by the corpus callosum (*Cal*) and downwards it intervenes between the hook and the body of the uncinate convolution.

dentate convolution.

In the dentate sulcus is the gray substance of the hemisphere, which presents a notched border at the inner edge of the temporo-sphenoidal lobe ; this has been called the *dentate convolution*, and will be better seen in a subsequent stage of the dissection of the brain (p. 214).

A convolution has base and summit ;

Structure of the Convolutions. Each convolution is continuous with the interior of the brain on the one side (base) ; and is free on the surface of the brain on the other side, where it presents a summit and lateral parts. On a cross section it will be seen to consist externally of gray cerebral substance as a cortical layer,

is gray outside

which is continued from one eminence to another over the surface of the hemisphere ; and internally it is composed of white brain substance—the medullary part, which is derived from the fibrous mass in the interior. The cortical layer is composed of two, or in some parts of three strata, which are separated by intervening paler layers ; and an outer white stratum, which covers the surface, is most marked over the internal and lower portions of the uncinate convolution.

and white within.

Its structure.

Outline of cerebrum.

INTERIOR OF THE CEREBRUM. The cerebrum consists on each side of a dilated part or hemisphere, and of a stalk or peduncle. In the interior of the hemispheres is a large central space, which is subdivided into smaller hollows or ventricles, and contains a piece of the pia mater. And the whole, except the peduncle, is surrounded by a convoluted crust.

In conducting the dissection of the cerebrum, the student will learn the form and situation of the several constituent parts, and the connections between these by means of fibres.

Cut down to ovale minus of the hemisphere.

Dissection. Supposing both hemispheres entire, the left is to be cut off to the level of the convolution of the corpus callosum. When this has been done, the surface displays a white central mass of an oval shape (centrum ovale minus), which sends processes into the several convolutions. In a fresh brain this surface would be studded with drops of blood escaping from the divided vessels.

Reflect gyrus fornicatus.

Next, the convolution of the corpus callosum is to be divided about the middle, and the two pieces are to be thrown backwards and forwards. Under it lies a thin narrow band, the covered band of Reil, which bends down before and behind the corpus callosum.

A similar dissection is to be carried out on the opposite side; and the hemisphere being removed to the level of the corpus callosum, the transverse fibres of that body are to be defined as they radiate to the convolutions. On right side cut off top of cerebrum.

Now a much larger white surface comes into view (larger oval centre), which has been named centrum ovale, Vieussens; and the white mass in each hemisphere is seen to be continuous, across the middle line, through the corpus callosum. Centrum ovale majus is deeper.

The *corpus callosum* reaches from the one half of the cerebrum to the other, and forms the roof of a space (lateral ventricle) in each hemisphere. Between the halves of the brain, where it occupies the longitudinal fissure, it is of small extent, being about four inches in length, and somewhat arched from before backwards. It is narrower in front than behind, and extends nearer to the anterior than the posterior part of the cerebrum. Corpus callosum. Situation and form.

In front the corpus callosum is bent to the base of the brain (fig. 59, *n*), as before described (p. 201); and behind it ends in a thick roll, which is connected with the subjacent fornix. Anterior end bends down.

On the upper surface the fibres are directed from the hemispheres to the middle line,—the middle being transverse, but the anterior and posterior oblique. Along the centre is a ridge or raphé, and close to it are two or more slight longitudinal white lines (nerves of Lancisi). Still further out may be seen other longitudinal lines (covered band,) beneath the convolution of the corpus callosum, if all of them have not been taken away in the removal of that convolution. The central longitudinal fibres are prolonged downwards in front, and joining the covered band or fillet are continued to the anterior perforated spot. Upper surface, transverse and longitudinal fibres.

Dissection. In order to see the thickness of the corpus callosum, and to bring into view the parts in contact with its under surface, a cut is to be made through it on the right side about half an inch from the central ridge; and this is to be extended forwards and backwards, as far as the limits of the underlying ventricle. Whilst cutting through the corpus callosum, the student may observe that a thin membraniform structure lines its under surface. Dissection.

The *corpus callosum* is thicker at each end than at the centre, in consequence of a greater number of fibres being collected from the cerebrum; and the posterior part is the thickest of all. Connected with its under surface along the middle is the septum lucidum or partition between the ventricles (fig. 63, *b*), and still posterior to that is the fornix (*c*). Is thickest at each end. Under surface.

This is the chief commissural body of the halves of the brain, and reaches laterally even to the convolutions, but its fibres are not distinct far in the hemisphere. Use.

Dissection. The left lateral ventricle is to be now opened in the same way as the right; and to prepare for the examination of the cavity on the right side, as much of the corpus callosum as forms the roof of the space is to be removed. A part of the ventricle extends down in the temporo-sphenoidal lobe towards the base of the brain; and to open it, a cut is to be carried outwards and Dissection.

downwards, through the substance of the hemisphere, along the course of the hollow. (See fig. 63.)

Five ventricles are in the brain.

VENTRICLES OF THE BRAIN.—The ventricular spaces in the interior of the cerebrum are derived chiefly from the subdivision of a large central hollow, and are five in number. One (lateral) is contained in each hemisphere; and these constitute the first and second. The third occupies the middle line of the brain near the under surface; and the small fifth is included in the partition between the lateral ventricles. The fourth is situate between the cerebellum and the posterior surfaces of the medulla oblongata and pons.

Lateral ventricle.

The *lateral ventricles* (fig. 63) are two in number, one in each hemisphere; they are separated incompletely in the middle line by a septum, and they communicate by an aperture below that partition. The interior is lined by a thin stratum of areolar tissue covered by nucleated epithelium (the ependyma ventriculorum), with cilia at some spots.

Shape and position; three cornua.

Each is a narrow interval, which reaches into the anterior, posterior, and middle regions of the corresponding hemisphere. Its central part (body) is almost straight, but the extremities (cornua) are curved. Thus there are three cornua in each, which have the following disposition:—The anterior is directed outwards from its fellow in the other hemisphere. The posterior or the digital cavity is much smaller in size, and is bent inwards in the occipital lobe towards the one of the opposite side. And the inferior cornu, beginning opposite the posterior fold of the corpus callosum (*a*), descends in a curved direction in the temporo-sphenoidal lobe, with the concavity of the bend turned inwards.

Consists of two parts.

For the purpose of examining its boundaries, the ventricle may be divided into an upper or horizontal, and a lower or descending part.

One is horizontal.

The upper or horizontal portion reaches from the frontal to the occipital lobe, and is curved like the Italic letter *f*.

Its roof: floor, and bodies along it.

The roof is formed by the corpus callosum. The floor is irregular in outline, and presents from before backwards the following objects:—first, a small piece of the reflected corpus callosum (p. 201); next, a large, gray body, the corpus striatum (*e*); behind this, the large white projection, named optic thalamus (*g*); and between the two last bodies is a white band (*f*), tænia semicircularis. On the surface of the optic thalamus is a vascular fold of the pia mater (*h*),—the plexus choroides, together with the thin white half of the fornix (*c*). Close behind the thalamus is the beginning of a projection (hippocampus major, *l*), in the floor of the descending part of the lateral ventricle; and in the posterior cornu is an elongated eminence, the hippocampus minor (*i*).

Median boundary.

The inner boundary (septum ventriculorum) consists of a thin layer, which is sometimes named septum lucidum (fig. 63, *b*). Its extent corresponds with the central part of the corpus callosum. Below it and the fornix, opposite the front of the optic thalamus, is

Aperture between two.

the aperture of communication (foramen of Monro) between the two lateral ventricles.

The lower or descending portion of the ventricle winds beneath the optic thalamus, and forms a curve like the half-bent fore finger. The roof is formed by the optic thalamus and the contiguous part of the hemisphere. In the floor is a large curved, convex eminence, somewhat indented at the end,—the hippocampus major (*l*) ; and along its concave margin is a thin white band—tænia (*d*), which is prolonged from the fornix. External to the projection of the

The descending part: roof; floor, and bodies on it.

Fig. 63.*

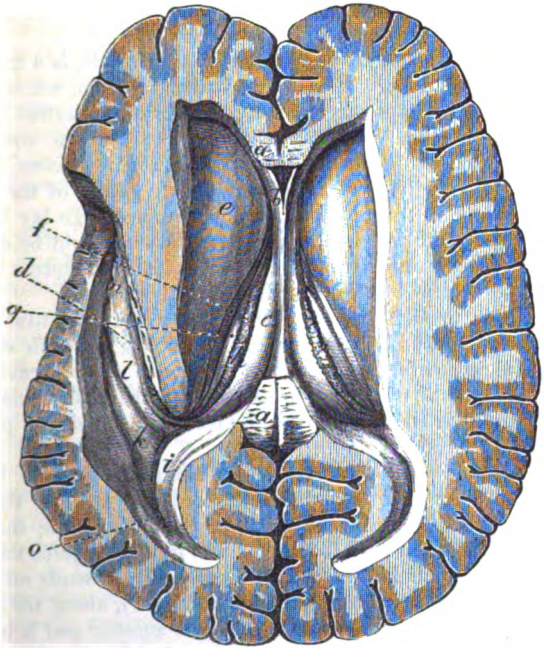

hippocampus is another white eminence, the eminentia collateralis (*k*), which tapers from above down. In this cornu of the ventricle is the vascular fringe of the plexus choroides.

The *septum lucidum* (fig. 63, *b*), or the thin structure between the lateral ventricles, is translucent, and hangs vertically in the middle line along the anterior two thirds of the corpus callosum. It is somewhat triangular in form, with the base turned forwards, and the pointed extremity backwards. Its surfaces look to the

Septum lucidum; position, form, surfaces,

* View of the lateral ventricles: on the left side the descending cornu is laid open. (From a cast in the museum of University College, London.) *a.* Remains of the corpus callosum. *b.* Septum lucidum, enclosing the small space of the fifth ventricle. *c.* Fornix. *d.* Posterior crus or tænia of the fornix. *e.* Corpus striatum. *f.* Tænia semicircularis. *g.* Optic thalamus. *i.* Choroid plexus. *i.* Hippocampus minor. *k.* Eminentia collateralis. *l.* Hippocampus major. *o.* Digital fossa.

lateral ventricles. The upper border is attached altogether to the under surface of the corpus callosum; and the lower border is joined in part to the fornix (*c*), but in front of that body it is inserted into the under or reflected portion (rostrum) of the corpus callosum (p. 201). The septum consists of two layers, which enclose a space—the fifth ventricle; and each layer is formed of white substance, with an external coating of gray matter.

borders,

composition.

Dissection.

Dissection. The space of the fifth ventricle will come into view by cutting through the piece of the corpus callosum which remains in the middle line, and by detaching the anterior half from the septum lucidum, and raising it. (See fig. 63.)

Fifth ventricle.

The *ventricle of the septum*, or the fifth ventricle, is a triangular space in the fore part of the ventricular partition, where this is deeper. Like the septum containing it, its size is greatest in front. Its surface has an epithelial covering like that in the lateral ventricles. In the adult it is closed; but in the fetus it opens inferiorly into the third ventricle between the pillars of the fornix.

Dissection.

Dissection. The fornix is to be next examined. To lay bare this body the posterior part of the corpus callosum should be detached with care from it, and thrown backwards; and the septum lucidum should also be removed from its upper surface.

Fornix: position and form.

The *fornix*, or arch (fig. 63, *c*), is a thin white horizontal stratum beneath the corpus callosum, which, projecting on each side into the lateral ventricle, forms part of the floor of that cavity. Its centre or body is triangular in shape, with the base turned backwards; and it is continuous with the rest of the brain by processes or crura before and behind.

Upper surface and borders.

To the upper surface of the body, along the middle line, the septum lucidum is attached. Each border is free in the corresponding lateral ventricle, where it rests on the optic thalamus;

Posterior and

and along it lies the choroid plexus. At its base it joins the corpus callosum in the middle line, whilst on each side it sends off a small riband-like band—tænia hippocampi (fig. 64, *c*), along the concave

anterior part.

margin of the hippocampus major. At the anterior end it is arched over the foramen of Monro, opposite the front of the optic thalamus, and ends likewise in two processes or crura, which will be afterwards followed to the corpora albicantia and the optic thalami (p. 218).

Under surface

If the fornix be cut across near its front, the foramen of Monro will be opened, and the descending anterior pillars will be seen (fig. 64). When the posterior part is raised, it will be found to be supported on a process of the pia mater, named velum interpositum. And near its base (on the under aspect) between the two offsets of the tæniæ hippocampi, is a triangular surface, which is marked by

marked by lines.

transverse lines: the part which is so defined has been called the lyra (fig. 64, *a*).

Fornix formed of two bands.

The fornix may be described as consisting of two bands, right and left, which are united for a certain distance in the central part or body. According to this view each band, commencing in the optic thalamus, passes over the foramen of Monro, and after form-

ing the body of the fornix, is continued as a distinct piece to the uncinate convolution.

The *foramen of Monro* is the interval beneath the anterior end of the fornix, which opens on each side by a slit between the edge of the fornix and the optic thalamus. In it the plexus choroides lies; and through it the lateral ventricles communicate with one another, and with the third ventricle. This aperture joins lateral ventricles.

FLOOR OF THE LATERAL VENTRICLE.—The student may leave untouched, for the present, the membrane (velum interpositum) on which the fornix rests; and proceed to examine, on the right side, the different bodies which have been enumerated as constituting the floor of the lateral ventricle. In floor of lateral ventricle is

The *corpus striatum* (superior ganglion of the cerebrum) (fig. 63, c,) is the large gray body in the front of the lateral ventricle. It is placed opposite the island of Reil in the fissure of Sylvius; and it has received its name from the striated appearance of a vertical section. striate body in front.

Dissection. To see the composition of the corpus striatum, the student should slice off the upper and outer part until certain white fibres crossing it obliquely from within outwards are reached. The knife should then be carried through these intersecting white fibres until another mass of gray substance, similar to the first, is arrived at. Dissection for structure.

The *striate body* is a pyriform mass of gray matter of considerable thickness, which is surrounded by the white substance of the hemisphere, except where it projects into the lateral ventricle. Its position is oblique with respect to the middle line of the brain, for the anterior end is near the septum of the ventricles, while the posterior is external to the optic thalamus. By means of the incision in the corpus striatum, white fibres can be seen to be directed through it in such a way as to divide the gray matter into two portions, one being situate in the ventricle (intra-ventricular) above the white fibres; and the other outside the ventricular space (extra-ventricular), below those fibres. Its form, and position: is divided into two parts by white fibres.

The *intra-ventricular* piece (nucleus caudatus) is shaped like a kite, and projects into the floor of the ventricle. The end, directed forwards, is large and rounded; whilst the opposite end is thin and pointed, and is continued backwards, outside the optic thalamus, to the roof of the descending cornu of the lateral ventricle. Numerous veins cover this part of the corpus striatum. One part in the ventricle,

The *extra-ventricular* part (nucleus lenticularis) will be better seen afterwards, by sections made from the outer side or from below. It is oval in form, but does not reach so far back as the other, and is bounded inferiorly by a white capsule; through it the anterior commissure of the brain passes very obliquely, as a subsequent dissection will show (p. 217). the other outside that cavity.

The *tænia semicircularis* (fig. 63, *f*) is a thin and narrow white band of longitudinal fibres, which lies between the corpus striatum and the optic thalamus. In front this band becomes broader and joins the pillar of the fornix; and behind it is continued, along Tænia semicircularis

ends in inferior cornu.

with the pointed end of the corpus striatum, into the white substance of the roof of the descending cornu of the lateral ventricle. Superficial to the anterior part of the tænia is a yellowish semi-transparent layer (lamina cornea); and beneath this pass some small veins from the corpus striatum, in their course to the veins of Galen.

Optic thalamus after.

The *optic thalamus* is only partly laid bare in this stage of the dissection, and its examination may be omitted till the third ventricle has been learnt (p. 217).

Hippocampus in posterior cornu:

The *hippocampus minor* (calcar avis) resembles a cock's spur (fig. 63, *i*), as it lies in the posterior cornu of the ventricle. It is pointed at its hinder extremity, and is covered on the free surface by a medullary layer continuous with the corpus callosum. When it is cut across a gray stratum will be found beneath the white; and the eminence itself will be seen to be produced by the extension inwards of the calcarine sulcus at the inner surface of the hemisphere (p. 207).

Hippocampus major in lower cornu;

The *hippocampus major* (fig. 63, *l*) is the curved projection in the floor of the descending cornu of the lateral ventricle. Convex on the surface that looks to the cavity, this body is curved in the same direction as the cornu, and has its concavity turned inwards. The

has a large end

anterior extremity is the largest, and presents two or three indentations, which give it the appearance of the foot of a feline animal; it is named pes hippocampi.

and band on its surface.

Along the inner or concave margin is the small band or tænia (fig. 64, *c*), which is prolonged from the fornix; it ends below by joining the small recurved part of the uncinate convolution (p. 207).

Dissection.

Dissection. To examine more fully the hippocampus, the pieces of the corpus callosum and fornix, which remain in the middle line, should be divided longitudinally, and the posterior part of the right hemisphere should be drawn away from the rest of the brain. When the pia mater has been removed from the inner side of the hippocampus, and this projection has been cut across, its structure will be manifest.

Structure of hippocampus.

The *hippocampus* is covered on the ventricular surface by a medullary layer, with which the tænia or the band of the fornix blends. On its opposite surface is the hollow of the dentate sulcus on the exterior of the brain, which is filled with gray substance. Along the free margin of the hippocampus the gray matter projects in the form of a notched ridge, the *lamina dentata:* this is external to the cavity of the ventricle, beneath the tænia, and has been named the dentate convolution (p. 208).

Great transverse fissure

Transverse fissure of the cerebrum. By drawing the separated right hemisphere away from the crus cerebri and the optic thalamus, and replacing it, the dissector will comprehend the position, and the boundaries, on one side, of the great cleft at the posterior part of the brain.

is beneath fornix,

This fissure lies beneath the fornix; and opens into the lateral ventricle along the edge of the fornix on each side, from the foramen of Monro to the extremity of the descending cornu. The slit

opening into the lateral ventricle is bounded by the edge of the fornix on the one side, and by the optic thalamus and crus cerebri on the other. A piece of pia mater projects into the transverse fissure, forming a horizontal central piece, velum interpositum, beneath the fornix (fig. 64, *g*); and thinner lateral pieces with terminal fringes in the lateral ventricles (*f*). But the slit through which the membrane enters the ventricle is closed by the lining structure of that cavity being continued on the intruded part.

and reaches base of brain.

Pia mater enters it.

Fig. 64.*

PARTS IN THE MIDDLE LINE OF CEREBRUM. The student is now to return to the examination of the parts in the centre of the brain, viz., the fold of pia mater and its vessels, with the third ventricle. At the same time the optic thalamus is to be seen.

Parts in the middle of the brain.

The *velum interpositum* (fig. 64, *g*) is the central portion of the fold of pia mater entering the great transverse fissure. Triangular in shape, it has the same extent as the body of the fornix, and reaches in front to the foramen of Monro. The upper surface is in

Velum, or fold of pia mater,

* Second view of the dissection of the brain, the fornix being cut through in front and raised. (From a cast in the Museum of University College, London.) *a*. Fornix. *b*. Hippocampus major. *c*. Tænia hippocampi, or hinder crus of the fornix. *d*. Corpus striatum. *e*. Optic thalamus. *f*. Choroid plexus. *g*. Velum interpositum.

contact with the fornix, to which it supplies vessels. And the lower surface, looking to the third ventricle, covers the pineal body, and a part of each optic thalamus : underneath it in the middle line are the two choroid plexuses of the third ventricle. Along each side is another vascular roll (choroid plexus).

is over third ventricle;

on its side is the choroid plexus of the lateral ventricle.

The *choroid plexus* of the lateral ventricle (fig. 64, *f*) is the red, somewhat rounded and fringed margin of the piece of pia mater contained in the lateral ventricle, which extends from the foramen of Monro to the extremity of the descending cornu. Its lower end is larger than the upper. On its surface the choroid plexus is villous ; and the villi, minutely subdivided, are covered by flattened nucleated epithelium, with fat granules and pigment in the cells.*

Vessels of the velum.

Arteries;

veins;

Vessels of the velum. Small *arteries* have been already traced to the velum and the choroid plexus from the cerebral and cerebellar arteries (p. 182) : they are three on each side, and supply the surrounding cerebral substance. The *veins* of the choroid plexus receive branches from the ventricle, and end in the following.

with veins of Galen.

Veins of Galen. Along the centre of the velum are placed two large veins with this name ; they begin at the foramen of Monro, by the union of branches from the corpus striatum and the choroid plexus. Lying side by side in the membrane they are usually united into one at the posterior part of the velum ; and through this they join the straight sinus.

Dissection.

Dissection. When the velum interpositum has been raised and thrown backwards, the third ventricle will be visible (fig. 68). In reflecting the piece of pia mater the student must be careful of the pineal body (*g*) behind, which would otherwise be detached, as it is surrounded by the membrane. On the under surface of the velum are the choroid plexuses of the third ventricle.

Other choroid plexuses.

The *choroid plexuses* of the *third ventricle* are two short and narrow fringed bodies below the velum, which resemble the like structures in the lateral ventricle.

Third ventricle is near base of brain.

The *third ventricle* is the interval between the optic thalami (fig. 68). Its situation is in the middle line of the cerebrum, below the level of the other ventricles with which it communicates ; and it reaches to the base of the brain. Its boundaries and communications are the following :—

Roof.

Floor.

The roof is formed by the velum interpositum and the fornix. The floor is very oblique from behind forwards, so that the depth of the cavity is about an inch in front and half an inch behind : it corresponds with the parts at the base of the brain, which lie between the crura cerebri and the median fissure (fig. 59), viz., locus perforatus, corpora albicantia tuber cinereum, commissure of the optic nerves, and lamina cinerea. On the sides of the cavity

Parts on the sides,

in front,

are situate the optic thalami (*b*). In front of the space are the descending pillars of the fornix, with the anterior commissure of the

* Particles of brain sand, like that in the pineal body, are sometimes present in the choroid plexus.

cerebrum (*c*) in the interval between them. Behind are the posterior commissure (*e*) and the pineal body (*g*). Crossing the centre of the ventricle, from one optic thalamus to another, is a band of gray matter—the soft commissure (*d*). and behind.

This space communicates with the other ventricles of the brain in the following way:—In front it joins each lateral ventricle through the foramen of Monro; and in the fetus it opens into the fifth ventricle. Behind is a passage beneath the posterior commissure into the fourth ventricle, which is named aqueduct of Sylvius. In the floor, in front, there is a depression opposite the infundibulum (iter ad infundibulum). Openings into other ventricles.

The lining of the ventricle (ependyma) is continued into the neighbouring cavities through the different apertures of communication, and closes the iter ad infundibulum. Lining of cavity.

Gray matter of the ventricle. A stratum of gray matter covers most of the surface of the ventricle. At the lower part of each optic thalamus it envelops the crus of the fornix, and ascends to the septum lucidum; and in the floor of the cavity it exists in abundance entering into the corpora albicantia. In the middle of the space it reaches from side to side, and forms the *soft commissure* (*d*). Gray matter of the ventricle. Soft commissure.

The *anterior commissure* of the cerebrum (*e*) is a round bundle of white fibres about as large as a crow-quill, which passes through both corpora striata, and connects the opposite hemispheres. To see it in one half of its extent, the following dissection should be made:— Anterior commissure:

Dissection. On the side on which the corpus striatum has been cut into, the commissure is to be followed into the interior of that body by scraping away the intraventricular gray matter with the handle of the scalpel. The commissure may be seen then to perforate the front of the corpus striatum below the white fibres; and it should be followed through the extraventricular mass of gray matter of the same body. To see it, cut corpus striatum.

The *anterior commissure* is free in the middle line for about the eighth of an inch, where it lies before the pillars of the fornix. Laterally it perforates the corpus striatum, passing in succession through the intraventricular gray mass, the white fibres, and the extraventricular gray mass. Lastly, the commissure pierces the white layer bounding externally the striate body, and spreads in the hemisphere over the inferior cornu of the lateral ventricle, communicating with the temporo-sphenoidal and central lobes. Position: and course to hemisphere.

The *posterior commissure* of the cerebrum (*e*) is smaller than the anterior, and is placed above the passage into the fourth ventricle. Laterally it enters the substance of the optic thalamus; and pierces this body to end in the hemisphere. Posterior commissure.

The connections of the *thalamus opticus* (inferior ganglion of the cerebrum, fig. 68, *b*) will be best seen on the side on which the inferior cornu of the lateral ventricle has been opened. It has the form of a cube, and bounds the lateral and third ventricles. Thalamus opticus.

The upper surface projects in the floor of the lateral ventricle, and is marked in front by a prominence—anterior tubercle, near Upper surface.

Under part. the tænia semicircularis. The under surface forms a portion of the roof of the inferior cornu of the lateral ventricle, and into it the crus cerebri is inserted.

Inner side. By the inner side it enters into the third ventricle; and along its
Outer side, upper edge lies the peduncle of the pineal body. On the outer side are the corpus striatum, the tænia semicircularis, and the substance of the hemisphere.

anterior, and posterior ends. The anterior end looks to the foramen of Monro. And the posterior part, which is free in the inferior cornu of the lateral ventricle, presents inferiorly two small roundish tubercles, which are placed one outside and the other inside the bend (genu) of the optic nerve, and are named from their position to it, *internal* and *external geniculate* bodies.

Corpora geniculata.

The structure of the optic thalamus will be subsequently referred to, p. 222.

Optic nerve. The *origin* of the *optic nerve* can now be seen. At the back of
Origin. the crus cerebri the optic tract receives fibres from the thalamus which it touches, and then divides into two terminal bands:—One of these is connected with the gray matter in the external geniculate body, and is continued onwards to one of the corpora quadrigemina (nates); the other is connected with the internal geniculate body.

Dissection. *Dissection.* The origin of the fornix in the optic thalamus may be followed out next. As a preparatory step the anterior commissure, the front of the corpus callosum, and the commissure of the optic nerves should be cut along the middle line, so that the left hemisphere can be separated from the other. On the left hemisphere the crus of the fornix is to be traced downwards through the gray matter of the third ventricle to the corpus albicans, and thence upwards into the optic thalamus.

Origin of fornix in thalamus; how forms corpus albicans: *Anterior pillar of the fornix.* The fornix begins in the thalamus near the tubercle on the upper surface, from this spot it descends in a curved direction to the corpus albicans, where it makes a turn like half of the figure 8, and furnishes a white envelope to the gray matter of that body. The crus then ascends through the gray substance in front of the optic thalamus, and is applied to the like

joined by other fibres. part of the opposite side to form the body of the fornix. It is joined by bands of fibres from the tænia semicircularis and peduncle of the pineal body.

The *pineal body* and the *corpora quadrigemina*, which are placed behind the third ventricle, may be next examined.

Dissection. *Dissection.* All the pia mater should be carefully removed from the surface of the quadrigeminal bodies, especially on the right side, on which they are to be seen. The posterior part of the hemisphere of the same side may be taken away.

Pineal gland; position, shape, attachment to thalamus. The *pineal gland* (conarium) is a small conical body (fig. 68, *g*), which is situate above the posterior commissure, and between the anterior pair of the corpora quadrigemina. In shape like the cone of a pine, it is about a quarter of an inch in length, and has the base turned forwards. It is connected to the optic thalami by two white bands,—peduncles of the pineal body (*f*): these begin at the

base, and extending forwards, one along the inner side of each thalamus, end by joining the crura of the fornix. At the base of the gland is a band of transverse whitefibres which unites it with the posterior commissure.

This body is of a red colour and vascular, and encloses two or more cells containing a thick fluid, with amyloid bodies, and a calcareous material (brain sand) consisting of particles of phosphate and carbonate of lime, and phosphate of magnesia and ammonia.* In its substance are large pale nucleated cells. Structure.

The *corpora quadrigemina* (fig. 68) are four small bodies, which are arranged in pairs, right and left, and are separated by a median groove. Each pair is situate on the upper aspect of the cerebral peduncle of the same side. Corpora quadrigemina.

The anterior eminence (*h*, nates) is somewhat larger than the posterior, from which it is separated by a slight depression; it is oblong from before backwards, and sends forwards a white band to join the optic tract and thalamus. Anterior one.

The posterior eminence (*i*, testis) is rounder in form and whiter in colour than the preceding: it has also a lateral white band which is directed beneath the corpus geniculatum internum, and blends with the peduncular fibres in the thalamus opticus. Posterior one.

These bodies are small masses of gray substance enveloped by white, and are placed on the band of the fillet which forms the roof of the aqueduct of Sylvius. The processes (brachia) to the optic thalamus are accessory parts to the peduncular fibres of the cerebrum (p. 220). Structure and their bands.

Fillet of the olivary body. If the upper margin of the cerebellum be pulled aside, a white band, about a quarter of an inch in width, will be seen to issue from the transverse fibres of the pons, and to bend upwards over the peduncle of the cerebellum to the corpora quadrigemina (fig. 65, 4). Fillet of olivary body

This is the upper or commissural piece of the fillet (p. 127), which passes beneath the corpora quadrigemina, and joins with the similar band of the opposite side over the Sylvian aqueduct. passes beneath corpora quadrigemina.

STRUCTURE OF THE CEREBRUM. In each cerebral hemisphere three principal sets of constituent fibres are recognised, viz., diverging, transverse, and longitudinal. The former are in part derived from the spinal cord; while the two latter, joining distant pieces of the cerebrum, are considered to be only connecting or commissural in their office. Three sets of fibres in cerebrum.

Peduncular or diverging fibres (fig. 56). In the crus cerebri two bundles of longitudinal fibres are collected; there these are connected with gray matter, and are derived from the medulla oblongata (p. 200). Fibres of crus cerebri to the hemisphere.

Dissection. A complete systematic view of the diverging fibres cannot be now obtained on the imperfect brain. At this stage the Dissection of them

* These particles are referred to by Kölliker, as pathological products; and the concentrically arranged masses amongst them are said to be incrustations of fibrin coagula.

chief purpose is to show the passage of the radiating fibres from the crus through the two cerebral ganglia.

in the corpus striatum

To trace the diverging fibres onwards beyond the crus cerebri, and through the corpus striatum, the nucleus caudatus of this body should be scraped away (fig. 65); and the dissection should be made on the left side on which the striate body and the optic thalamus remain uncut. In this proceeding the pecten of Reil comes into view, viz., white fibres with intervening gray matter in the corpus striatum, giving the appearance of the teeth of a comb.

On taking away completely the prolonged part of the nucleus caudatus, others of the same set of fibres will be seen issuing from the outer side of the optic thalamus, and radiating to the posterior and inferior lobes.

and optic thalamus.

After tracing those fibres, the upper part of the optic thalamus may be taken away at the posterior end, to denude the accessory bundles to the peduncular fibres, from the corpora quadrigemina and the superior peduncle of the cerebellum (fig. 65, [1]): the last band lies beneath the corpora quadrigemina.

Fibres of peduncle diverge

Their *arrangement* (fig. 65, [6]). Some of the *diverging fibres* radiate from the peduncle of the cerebrum to the surface of the hemisphere, passing in their course through the two cerebral ganglia (optic thalamus ([6]) and corpus striatum ([9])), and they form a conically-shaped bundle, whose apex is below and base above.

in corpus striatum and thalamus:

The fibres forming the free or fasciculated surface (crust) of the peduncle (fig. 56) pass through the striate body. The fibres on the opposite aspect, which form the tegmentum (fig. 57, *d*), are transmitted through the under part of the optic thalamus, and through the corpus striatum, reaching as far forwards as, but much farther back than those of the crust.

their accessory bands.

In the thalamus and the corpus striatum the fibres are greatly increased in number. The upper or sensory set receive also accessory bundles in the crus cerebri (p. 200) from the superior peduncle of the cerebellum (fig. 65, [1]); and in the thalamus from the pair of the corpora quadrigemina, and the corpora geniculata of the same side.

In the hemisphere they extend to convolutions.

On escaping from the striate body and the thalamus the fibres decussate with the converging fibres of the corpus callosum, and radiate thence into the anterior, middle, and posterior parts of the cerebral hemisphere, forming the *corona radiata*. In the hemisphere the fibres are continued to the convolutions: their expansion in the hemisphere resembles a fan bent down in front and behind, forming thus a layer which is concave on the under side.

Fibres not reaching throughout.

Their *extent*. All the fibres of the peduncle do not reach the surface of the brain, for some end in the corpus striatum and the optic thalamus, especially in the former. And some of the fibres in the convulutions begin in the ganglionic bodies above mentioned, and extend to the surface of the hemisphere.* Thus, in addition

* According to some authors none of the fibres of the peduncle reach farther than the corpus striatum and the optic thalamus.

to the fibres continued throughout, viz., from the crus to the surface, some unite the peduncle of the cerebrum with the ganglia, and others connect the ganglia with the convolutions on the exterior.

Their *source*. The fibres thus entering inferiorly the cerebrum through its peduncle, and continued thence to the periphery of the hemisphere, are derived from the component pieces of the medulla oblongata except the restiform body (fig. 57), viz., from anterior pyramid, lateral column and olivary body, and posterior pyramid (p. 191): they serve to connect the spinal cord with the cerebrum. The *decussation* between opposite sides has been before referred to (p. 194). Source from cord. Decussation.

The *transverse or commissural fibres* connect the hemispheres of the cerebrum across the middle line. They give rise to the great commissure or the corpus callosum (p. 209): and to the anterior and posterior commissures (p. 217). Those bodies have been already examined. Commissural transverse fibres.

Fig. 65.*

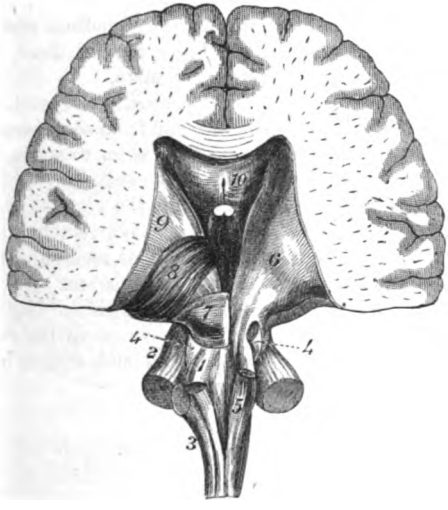

Longitudinal fibres. Other connecting fibres pass from before backwards, uniting together parts of the same hemisphere. The chief bands of this system are the following, the fornix, the tænia semicircularis, and the peduncles of the pineal body. Other Commissural longitudinal fibres.

* Connection posteriorly between the cerebrum and the medulla oblongata and cerebellum. 1. Superior peduncle. 2. Middle, and 3, inferior peduncle of the cerebellum. 4. Process from the fillet of the olivary body to the corpora quadrigemina: on the right side it is cut and reflected. 5. Posterior pyramid. 6. Continuation of the lateral tract into the optic thalamus. 7. Corpora quadrigemina. 8. Optic thalamus. 9. Corpus striatum. 10. Corpus callosum.

longitudinal fibres may be enumerated on the upper and under surfaces of the corpus callosum along the middle line, together with the band of the convolution of the corpus callosum: these fibres are connected with the anterior perforated spot of the base of the brain.

Structure of optic thalamus,

Structure of the optic thalamus. The thalamus is about an inch deep, and the following is a summary of its structure, as displayed in the previous dissections.

The upper and inner half is formed chiefly of gray matter, with which the undermentioned white bands are connected:—Thus through it pass the fornix in front, and the posterior commissure behind; whilst the peduncles of the pineal body lie along the inner side, and the tænia semicircularis along the outer.

The lower and outer part consists mainly of white fibres directed upwards, and these are derived from the peduncle of the cerebrum inferiorly, and from the peduncle of the cerebellum and the corpora quadrigemina superiorly: to the hinder part of these, two slips of fibres are added from the corpora geniculata.

and of corpora geniculata.

The *corpora geniculata* contain gray substance inside. Into these bodies fibres of the optic tract enter; and from each issues a band to join the fibres of the crus cerebri. They seem to serve as accessory ganglia to the peduncular fibres of the cerebrum.

Section of corpus striatum from outside.

Corpus striatum. By slicing through the corona radiata on the left side, so as to bring into view the extraventricular nucleus of the corpus striatum, the extent and form of that mass, and the situation of the anterior commissure in it, will be apparent.

Section of crus cerebri.

Crus cerebri. By a vertical section through the left peduncle of the cerebrum, the disposition and the thickness of the two layers of its longitudinal fibres: and the situation and extent of the locus niger between them, may be observed.

SECTION V.

THE CEREBELLUM.

Prepare cerebellum.

Dissection. The cerebellum (fig. 59, *h*) is to be separated from the remains of the cerebrum, by carrying the knife through the optic thalamus so that the small brain, the corpora quadrigemina, the crura cerebri, the pons, and the medulla oblongata, may remain united together.

Parts to be separated from one another.

All the pia mater is to be carefully removed from the median fissure on the under surface; and the different bodies in that fissure are to be separated from one another. Lastly the handle of the scalpel should be passed along a sulcus at the circumference, which is continued from the crus, between the upper and under surfaces.

Form and

The *cerebellum*, little brain (fig. 66), is flattened from above down, so as to be widest from side to side, and measures about four inches across. This part of the encephalon is situate in the posterior fossæ

of the base of the skull, beneath the tentorium cerebelli. Like the cerebrum, it is incompletely divided into two hemispheres;—the division being marked by a wide median groove along the under surface, and by a notch at the posterior border which receives the falx cerebelli.

position of cerebellum.

Division into two.

UPPER SURFACE. On the upper aspect the cerebellum is raised in the centre (fig. 68), but sloped towards the circumference. There is not any median sulcus on this surface; and the halves are united by a central constricted part,—the superior vermiform process. Separating the upper from the under surface, at the circumference, is the *horizontal fissure*, which is wide in front, and extends backwards from the pons Varolii to the middle line of the cerebellum.

No groove on the upper surface; halves joined.

Horizontal fissure.

The UNDER SURFACE is convex, being received into the fossæ of

A hollow below,

Fig. 66.*

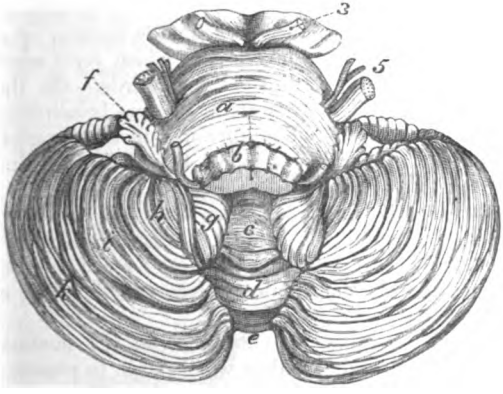

the base of the skull, and is divided into hemispheres (fig. 66) by a median hollow (vallecula).

The *central fissure*, or the vallecula, is wider at the middle than at either the anterior or the posterior end, and receives the medulla oblongata. In the bottom of the fissure is a mass named inferior vermiform process (fig. 66, *c* to *e*), which corresponds with the central part connecting the halves of the cerebellum on the upper surface. The two vermiform processes constitute the general commissure of the halves of the cerebellum.

which is called valley, and contains vermiform process.

Constituents of the vermiform process. In the inferior vermiform process are the following eminences, which may be easily separated

Constituents of vermiform process.

* Under part of the cerebellum, seen from behind, the medulla oblongata, *b*, being cut away in greater part. *a*. Pons Varolii. *b*. Medulla oblongata, cut through. *c* to *e*. Inferior vermiform process, consisting of;—*c*. Uvula. *d*. Pyramid. *e*. Commissural laminæ.

Lobes of each half of the cerebellum on the under surface. *f*. Subpeduncular. *g*. Amygdaloid. *h*. Biventral. *i*. Slender. *k*. Posterior. 3. Third nerve attached to the crus cerebri. 5. Two roots of the fifth nerve attached to the side of the pons Varolii.

Uvula, nodule, furrowed band, velum, pyramid, and commissures.

from one another with the handle of the scalpel:—Most anteriorly is a narrow body, the *uvula* (fig. 66, *c*), which is named from its resemblance to the same part in the throat; it is longer from before backwards than from side to side, and is divided into laminæ. Its anterior projection into the fourth ventricle is named *nodule*, or laminated tubercle (fig. 67.) On the side of the uvula is a band of gray matter with ridges and sulci, the *furrowed band* (fig. 67, *d*), which unites it with the almond-like lobe of the hemisphere. Connected with the nodule is a thin white layer,—the *medullary velum* (*b*); but this, and the furrowed band will be seen in a subsequent dissection (p. 225). Behind the uvula is a tongue-shaped body, named *pyramid* (fig. 66, *d*), which is elongated from side to side, and is marked by transverse laminæ. Farther back are certain transverse pieces (*e*), extending between the posterior lobes of the hemispheres, of which they were considered by Reil to be the commissures.

Laminæ and their arrangement.

Laminæ. The surface of the cerebellum is covered by plates or laminæ (fig. 68), instead of convolutions, which form segments of circles with their convexity directed backwards. On the upper aspect the anterior laminæ pass from the one hemisphere to the other, with only a slight bending forwards in the superior vermiform process; but on the under aspect they join the sides of the different commissures in the median fissure.

Sulci are shallow and deep.

Sulci. Between the laminæ are sulci, which are lined by the pia mater, and reach to different depths: the shallower separate the laminæ; but the deeper limit the lobes, and reach downwards to the white substance of the interior. Here and there the sulci are interrupted by cross laminæ.

A lamina has white inside;

Structure of the laminæ. On cutting across the laminæ of the upper surface on the right side they will be seen to possess a white internal, and a gray external layer (fig. 68). The white part is derived from a central medullary mass; and dividing, like the branching of a tree, it ends in small lateral offsets which enter the subdivisions of the laminæ.

collateral white fibres;

The white stalk of the lamina is composed mostly of fibres derived from the central mass, but there are other fibres which pass from one lamina to another beneath the sulci.

and gray outside.

The stratum of gray matter enveloping the white substance resembles the cortical covering of the convolutions of the cerebrum. It is constructed of two strata, inner and outer, which can be distinguished by a difference in their colour. The superficial stratum is clear and gray, and about equal to the other in thickness; but the deeper one is of a rust-colour, and is generally thickest in the hollows between the laminæ. Between the two a layer of ramified cells (Purkinje) may be recognised with the microscope.

Seven lobes in each hemisphere.

LOBES OF THE HEMISPHERE. Each hemisphere is subdivided into lobes on both aspects.

Two lobes on upper surface.

On the upper surface there are two lobes, anterior and posterior, which are separated by a sulcus, but the interval between them is not well marked. The *anterior* or *square lobe* extends back to a

level with the posterior edge of the vermiform process; and the *posterior* reaches thence to the great horizontal fissure at the circumference.

On the under surface of the hemisphere (fig. 66), there are five lobes; three of them are separated by sulci amongst the laminæ on this aspect, but they are scarcely more distinct than the lobes on the upper surface. Beginning behind, the student will meet first the *posterior lobe* (*k*), which joins the commissural laminæ behind the pyramid in the valley. Next in succession is the *slender lobe* (*i*), which is connected with the posterior part of the pyramid, as well as with the other transverse laminæ behind that body. And lastly, attached to the side of the pyramid, is the *biventral lobe* (*h*).

Five on surface, viz., posterior, slender, and biventral.

The two other lobes, though smaller are more separate, and appear between the biventral lobe and the medulla oblongata:— One of these is the *amygdaloid lobe* (*g*), which projects into the vallecula opposite the uvula, and touches the medulla oblongata. The other is a small pyramidal slip, which is directed outwards over (the under surface of the cerebellum being uppermost) the crus cerebelli, and is named *flocculus*, or subpeduncular lobe (*f*).

Two in valley: amygdaloid and flocculus.

Dissection. To see the flocculus and the posterior medullary velum, the biventral and slender lobes are to be sliced off on the left side, so that the amygdaloid lobe may be everted from the valley (fig. 67). The flocculus is laid bare by this proceeding, and pass-

Dissection for flocculus.

Fig. 67.*

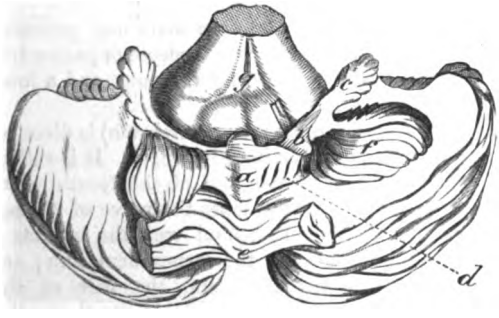

ing from it to the tip of the uvula is the thin and soft white layer of the posterior velum (*b*); beneath the last a bit of paper may be inserted. The furrowed band on the side of the uvula can be fully seen now.

Flocculus and medullary velum. The position of the flocculus to the crus cerebelli has been before mentioned. This body (*c*)

Position and structure of flocculus.

* View from behind of the under surface of the cerebellum, with some of the lobes removed to show the posterior medullary velum. *a*. Uvula, *e*. Pyramid. *b*. Posterior medullary velum with a bit of whale-bone under it. *c*. Subpeduncular lobe or flocculus. *d*. Furrowed band. *f*. Amygdaloid lobe, turned aside. *g*. Medulla oblongata raised, showing posterior surface.

resembles the other lobes in structure, and may be considered a rudimentary lobe; for it is divided on the surface into laminæ, and contains a white medullary centre which furnishes offsets to the laminæ.

Posterior medullary velum.

Passing from the flocculus to the tip of the inferior vermiform process (nodule) is the half of a thin white layer (*b*), the *posterior medullary velum*, which serves as a commissure to the flocculi. On each side this band is semilunar in form. Its anterior edge is free; but its posterior border is attached in front of the transverse furrowed band (*d*). In front of the nodule the pieces of opposite sides are united.

Form and attachments.

Cerebellum is solid internally.

INTERIOR OF THE CEREBELLUM. In the cerebellum there is not any cavity or ventricle enclosed as in the cerebrum. In the interior there is a large white centre, corresponding with that of the cerebrum, which furnishes offsets to the laminæ, and to other parts of the encephalon.

Dissection of centre,

Dissection. For the purpose of seeing the medullary centre, with its contained corpus dentatum, remove all the laminæ from the upper surface on the left side. This dissection may be accomplished by placing the scalpel in the horizontal fissure at the circumference, and carrying it inwards as far as the upper vermiform process, so as to detach the cortical stratum. If the corpus dentatum does not at first appear, thin slices may be made anteriorly till it is reached.

and corpus dentatum.

White centre of cerebellum.

MEDULLARY CENTRE. In the centre of each cerebellar hemisphere is a large white mass, containing in its substance a dentate body. From its surface offsets are furnished to the different laminæ. And from the fore part proceeds a large stalk-like process, the crus cerebelli, which is subdivided into three pieces or peduncles, an upper for the cerebrum, a middle piece for the pons, and a lower one for the medulla oblongata.

Gives offsets, viz.,

superior peduncle

The *superior peduncle* (processus ad cerebrum) is directed forwards towards the corpora quadrigemina (fig. 68, *l*). It is rather flattened in shape, and forms part of the roof of the fourth ventricle: between the processes of opposite sides the valve of Vieussens (*k*) is situate. Its fibres, continuous behind with the inferior vermiform process, receive an offset from the corpus dentatum; and passing beneath the band of the fillet and the pair of the corpora quadrigemina of the same side (fig. 65), enter the optic thalamus and are applied to the fibres of the crus cerebri (p. 220).

above fourth ventricle.

Its fibres partly decussate.

Beneath the copora quadrigemina the internal fibres of the peduncle are directed across the middle line, through the bundle prolonged from the fasciculus teres.* In this way the fibres of each peduncle end partly in the same, and partly in the opposite hemisphere of the cerebrum.

Valve of Vieussens between the two.

Between the superior peduncles is a thin, translucent, white layer, —the *valve of Vieussens* (velum medullare anterius), which enters

* This intercommunication was known to Reil, and was named "ansa" by him, but the decussation has been since noticed by Stilling, *Ueber den Bau des Hirnknotens:* 1846.

into the roof of the fourth ventricle (fig. 68, *k*). It is thin and pointed anteriorly, but widens behind, where it is connected with the under part of the vermiform process. Near the corpora quadrigemina the fourth nerve (4) is attached to the surface of the valve; and close to the cerebellum the velum is marked by some gray transverse ridges.

Middle peduncle

The *middle peduncle* (processus ad pontem), commonly named the crus cerebelli (fig. 65, 2), is the largest of the three peduncular processes. Its fibres begin in the lateral part of the hemisphere, and are directed forwards to the pons, of which they form the transverse fibres, and unite with the peduncle of the opposite side. This peduncle is supposed to serve as a commissural or connecting band between the halves of the cerebellum.

Is the commissure of cerebellum.

Inferior peduncle to medulla.

The *inferior peduncle* (fig. 65, 3) (processus ad medullam) passes downwards to the medulla oblongata, and gives rise to the restiform body. Its fibres begin chiefly in the laminæ of the upper surface of the hemisphere. It will be better seen when the fourth ventricle has been opened.

Destination of fibres.

The fibres in the peduncles connect one cerebellar hemisphere with the cerebrum; with its fellow; and with the medulla oblongata of the same side, in the manner mentioned above.

Corpus dentatum.

Situation and structure.

The *dentate body* (corpus dentatum) is contained in the white mass of the hemisphere, and resembles the like part in the corpus olivare of the medulla oblongata. This body measures nearly an inch from before back, and is situate near the inner part of the white centre. It consists of a small plicated capsule, which, when cut across, appears as a thin, wavy, grayish-yellow line; the bag is open at the front, and encloses a *nucleus* of whitish substance. Through its aperture issues a band of fibres from the nucleus to join the superior peduncle.

Dissection.

Dissection. One other section (fig. 68) must be made to show the fourth ventricle, and the structure of the vermiform process. The cerebellum still resting on its under surface, let the knife be carried vertically through the centre of the vermiform processes; and then the structure of the central uniting part, as well as the boundaries of the fourth ventricle, may be observed on separating the halves of the cerebellum.

Vermiform process is like other parts.

Structure of the vermiform process (fig. 68). The upper and lower vermiform processes of the cerebellum are united in one central piece which connects together the hemispheres. The structure of this connecting piece is the same as that of the rest of the cerebellum, viz. a central white portion and investing laminæ. Here the branching appearance of a tree (arbor vitæ) is best seen, in consequence of the laminæ being more divided, and the white central stalk being longer and more ramified.

Fourth ventricle.

Form and extent,

The FOURTH VENTRICLE (fossa rhomboidalis) is a space between the cerebellum and the posterior surface of the medulla oblongata and pons (fig. 68). It has the form of a lozenge, with the points placed upwards and downwards. The upper angle reaches as high as the upper border of the pons: and the lower, to a level with

breadth, the inferior end of the olivary body. Its greatest breadth is opposite the lower edge of the pons; and a transverse line in this situation would divide the hollow into two triangular portions—upper

Fig. 68.*

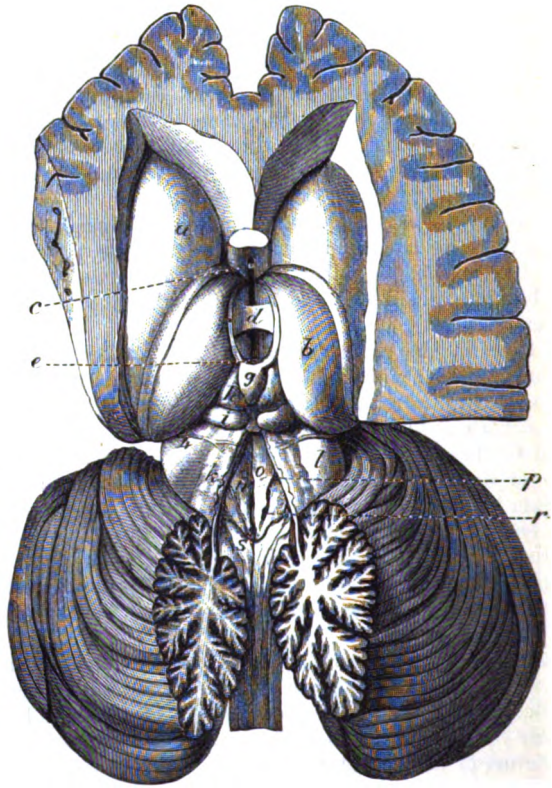

calamus scriptorius. and lower. The lower half has been named *calamus scriptorius* from its resemblance to a writing pen.

Lateral boundary. The *lateral boundaries* are more marked above than below. For

* View of the third and fourth ventricles; the former being obtained by the removal of the velum interpositum; and the latter by dividing vertically the vermiform process of the cerebellum. (From a cast in the Museum of University College.) The third ventricle is the interval in the middle line between the optic thalami, *b*. *a*. Corpus striatum. *b*. Optic thalamus. *c*. Anterior commissure. *d*. Middle or soft commissure. *e*. Posterior commissure. *g*. Pineal body. *f*. Peduncle of the pineal body. *h* and *i*. Left pair of the corpora quadrigemina.

The fourth ventricle, *n*, is at the back of the medulla oblongata. *k*. Valve of Vieussens. *l*. Upper peduncle of the cerebellum. *o*. Eminentia teres. *p*. Anterior fossa. *r*. Posterior fossa. *s*. Posterior pyramid. 4. Origin of the fourth nerve from the valve of Vieussens.

about half way down, the cavity is limited on each side by the superior peduncle of the cerebellum (*l*), which projecting over it, forms part of the roof; and along the lower half lies the eminence of the restiform body (fig. 55, [3]).

The *roof* of the space is somewhat arched, and is formed above by the valve of Vieussens (*k*), and the under part of the vermiform process; and below, by the reflection of the pia mater from that process to the spinal cord. Roof.

The *floor* of the ventricle is constituted by the posterior surfaces of the medulla oblongata and pons, and is grayish in colour. Along its centre is a median groove, which ends below, near the point of the calamus, in a minute hole,—the aperture of the canal of the cord. On each side of the groove is a spindle-shaped elevation, the *fasciculus s. eminentia teres* (*o*). This eminence reaches the whole length of the floor, and is pointed and little marked inferiorly, where it is covered by gray substance; but it becomes whiter and more prominent superiorly, and its widest point is opposite the lower border of the pons. Floor. Parts in it are, median groove, and central canal. Fasciculus teres.

The outer border of the eminence is limited externally by a slight groove, which points out the position of two small fossæ (fovea anterior et posterior). The *posterior* (*r*) is near the lower end of the groove; and the *anterior* (*p*) is opposite the crus cerebelli. Above the anterior fossa is a deposit of very dark gray substance, which has a bluish appearance as it is seen through the thin stratum covering it;[o] from it a bluish streak is continued upwards, at the outer edge of the eminentia teres, to the opening in the top of the fourth ventricle. Foveæ, posterior, anterior. Locus cæruleus.

Crossing the floor on each side, opposite the lower border of the pons, are some white lines, which vary much in their arrangement (fig. 55): they issue from the central median fissure, and enter the auditory nerve (p. 188). White striæ.

Besides the objects above mentioned, there are other eminences in the floor of the ventricle indicating the position of the nuclei of origin of certain nerves. Eminences of nerve nuclei.

In the lower half of the space are three slight eminences on each side for the hypo-glossal, vagus, and auditory nerves:—that for the hypo-glossal is close to the middle line below, and corresponds with the lower pointed end of the eminentia teres. The other two, outside that eminence, are placed in a line one above another, but separated by a well-marked groove (fovea posterior); the lower is the nucleus of the vagus and glosso-pharyngeal nerves, and the upper is the nucleus of the auditory nerve. Running into the lower end of the vagus nucleus, is the nucleus of the accessory portion of the spinal accessory nerve. (See p. 189.) In lower half; nuclei of the lingual, vagus, glosso-pharyngeal, auditory and accessory.

In the upper half of the space some other nerves take origin from nuclei, but there is only one projection. This is placed over the common nucleus of the sixth and the facial nerve: it is a In upper half,

[o] The term locus cæruleus has been applied to the bluish spot, and the dark vesicular matter in it has been named *substantia ferruginea*.

nucleus of the sixth and facial.

rounded elevation on the outer part of the eminentia teres, about a line above the white cross striæ on the floor, and close behind the fovea anterior.

Openings of the ventricle.

The fourth ventricle communicates at the upper end with the third ventricle through the Sylvian aqueduct; and with the subarachnoid space of the cord and brain, through an aperture in the pia mater intervening between the medulla and the cerebellum: laterally, the ventricular space is extended for a short distance between the cerebellum and the side of the medulla oblongata.

Its lining and epithelium.

The lining of the other ventricles is prolonged into this by the aperture of communication with the third. Covering the floor is a columnar epithelium, which is continuous with that in the upper part of the central canal of the spinal cord (Clarke).

Choroid plexus of the cavity.

In this ventricle is a vascular fold—*choroid plexus*, on each side, similar to the body of the same name in the other ventricles. It is attached to the inner surface of the membrane (pia mater) which closes the ventricle between the medulla and the cerebellum, and it extends upwards on the side of the opening into the subarachnoid space. Its vessels are supplied by the inferior cerebellar artery.

Gray matter forms surface stratum.

Gray matter of fourth ventricle. The gray matter forms a surface-covering for the floor of the fourth ventricle. It is continuous below with the gray commissure of the cord, and extends upwards to the aqueduct of Sylvius (p. 195). The special nuclei have been referred to already (p. 229).

Special deposits.

TABLE OF THE CHIEF ARTERIES OF THE HEAD AND NECK.

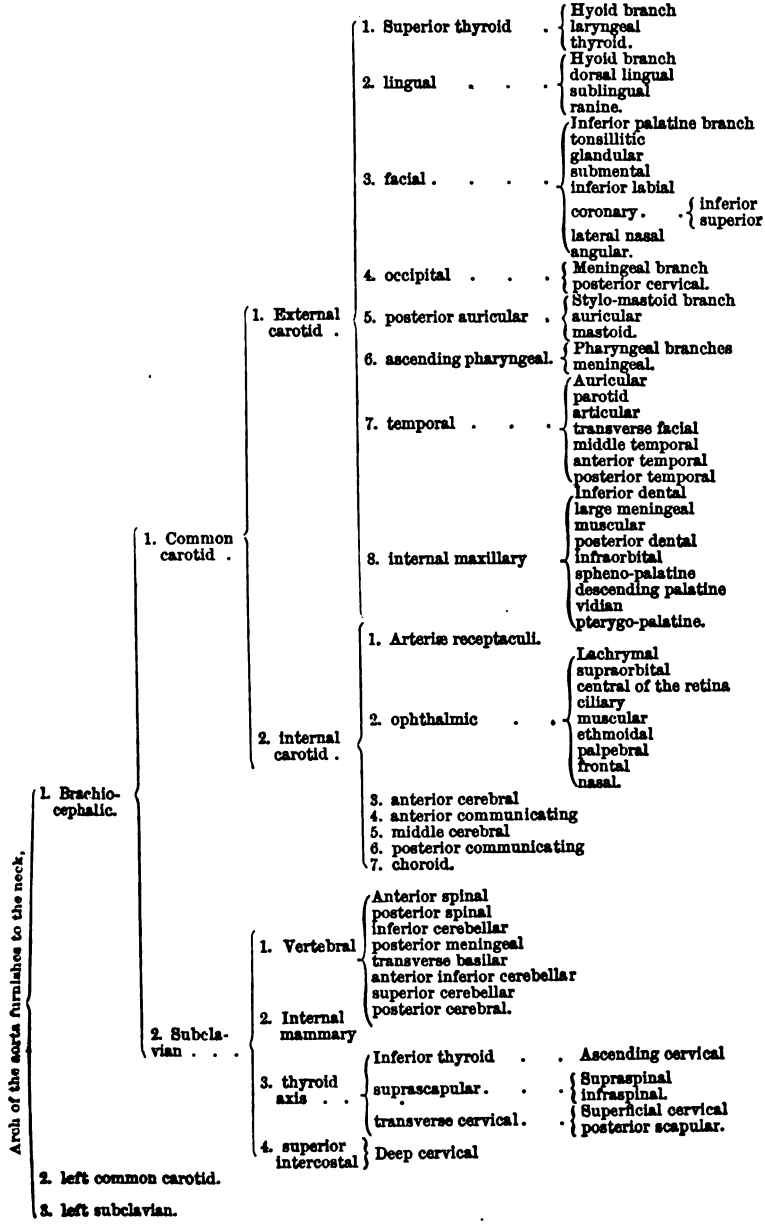

TABLE OF THE CHIEF VEINS OF THE HEAD AND NECK.

- Brachio-cephalic is formed by the union of
  - Internal jugular
    - 1. Lateral sinus
      - Superior longitudinal sinus
      - inferior longitudinal sinus
      - straight sinus
      - occipital sinuses
      - ophthalmic vein
      - superior petrosal
      - inferior petrosal.
    - 2. ascending pharyngeal
      - Meningeal branches
      - pharyngeal.
    - 3. lingual
      - Superficial dorsal
      - lingual
      - ranine.
    - 4. facial
      - Angular
        - Supraorbital
        - frontal
        - palpebral
        - nasal.
      - inferior palpebral
      - dorsal and lateral nasal veins.
      - anterior internal maxillary
        - Alveolar branches
        - infraorbital
        - descending palatine
        - naso-palatine
        - vidian.
      - coronary
        - superior
        - inferior
      - buccal
      - masseteric
      - labial
      - submental
      - inferior palatine
      - tonsillitic
      - glandular.
    - 5. occipital
      - Mastoid vein
      - cervical.
    - 6. superior thyroid.
      - Thyroid
      - laryngeal.
    - 7. middle thyroid.
  - subclavian.
    - 1. Vertebral
      - Spinal
      - deep cervical
      - ascending cervical.
    - 2. external jugular.
      - 1. Internal maxillary
        - Large meningeal
        - inferior dental
        - deep temporal
        - pterygoid
        - masseteric.
      - 2. temporal
        - Anterior
        - posterior
        - middle temporal
        - parotid
        - anterior auricular
        - transverse facial.
      - 3. posterior auricular
        - Auricular
        - stylo-mastoid.
      - 4. branch to the internal jugular.
      - 5. suprascapular
        - Supraspinal
        - infraspinal.
      - 6. transverse cervical
        - Superficial cervical
        - posterior scapular.
    - 3. anterior jugular.

TABLE OF THE CRANIAL NERVES.

1. First nerve . . Filaments to the nose.
2. Second nerve . To retina of the eyeball.
3. Third nerve. . To muscles of the orbit.
4. Fourth nerve . To superior oblique muscle.
5. Fifth or tri-facial nerve.
   - Ophthalmic .
     - Meningeal
     - lachrymal . . . → Lachryma, palpebral.
     - frontal . . . → Supraorbital, supratrochlear.
     - nasal . . . . → To lenticular ganglion, ciliary nerves, infratrochlear, nasal.
   - ophthalmic or lenticular ganglion .
     - Connecting branches → To nasal nerve, to third nerve, to sympathetic.
     - ciliary nerves.
   - superior maxillary . .
     - Orbital branch . . → Malar, temporal.
     - to Meckel's ganglion
     - posterior dental
     - anterior dental
     - infraorbital.
   - Meckel's ganglion . .
     - Internal branches . → Nasal, naso-palatine.
     - ascending . . . To the orbit.
     - descending . . . → Anterior palatine, posterior, external.
     - posterior . . . → Vidian, pharyngeal.
   - inferior maxillary . .
     - Small or muscular part → Deep temporal, masseteric, buccal, pterygoid.
     - large or sensory part
       - Auriculo-temporal . → Articular and to meatus, parotid, auricular, temporal.
       - gustatory . . . → To submaxillary and sublingual ganglia, to hypoglossal, to the tongue.
       - inferior dental . . → Mylo-hyoid, labial, incisor.
   - otic ganglion .
     - Connecting branches → To Jacobson's nerve, to the fifth and sympathetic.
     - branches for muscles.
   - submaxillary ganglion .
     - Connecting branches → To the gustatory, chorda tympani, and sympathetic.
     - branches to the glands and the mucous membrane of the mouth.

TABLE OF THE CRANIAL NERVES—*continued.*

- 6. Sixth nerve . . . To external rectus.
- 7. Seventh nerve, or facial
  - Connecting branches
    - To join auditory
    - to Meckel's ganglion
    - tympanic and sympathetic nerves
    - the chorda tympani.
  - Branches for distribution
    - Posterior auricular
    - digastric branch
    - stylo-hyoid branch.
    - temporo-facial
      - Temporal
      - malar
      - infraorbital.
    - cervico-facial
      - Buccal
      - supramaxillary
      - inframaxillary.
- 8. Eighth nerve, or auditory
  - To the portio dura nerve to cochlea.
  - nerve to vestibule
    - To the common sac
    - to the saccule
    - to the semicircular canals.
- 9. Ninth nerve, or glosso-pharyngeal
  - Connecting branches
    - To vagus
    - To sympathetic.
    - Jacobson's nerve
      - Joins otic ganglion,
      - supplies tympanum.
  - Branches for distribution
    - To carotid artery
    - to the pharynx
    - tonsillitic branches
    - muscular
    - lingual.
- 10. Tenth nerve, or pneumo-gastric
  - Connecting branches
    - To glosso-pharyngeal
    - sympathetic and auricular nerves
    - to hypoglossal.
  - Branches for distribution
    - Pharyngeal nerve.
    - superior laryngeal
      - External laryngeal
      - ascending
        - to the mucous membrane
      - descending
      - to join inferior laryngeal.
    - cardiac nerves.
    - inferior laryngeal
      - Cardiac
      - œsophageal, tracheal to constrictor and muscles of larynx
      - to join superior laryngeal
- 11. Eleventh nerve, or spinal accessory
  - Connecting branches
    - To pneumo-gastric
    - to the cervical plexus.
  - Branches for distribution
    - To sterno-mastoideus and trapezius.
- 12. Twelfth nerve, lingual or hypoglossal
  - Connecting branches
    - To pneumo-gastric nerve
    - to sympathetic
    - to loop of atlas
    - to gustatory nerve.
  - Branches for distribution
    - Descendens noni
    - thyro-hyoid nerve
    - to the lingual muscles and tongue.

TABLE OF THE SPINAL AND SYMPATHETIC NERVES OF THE HEAD AND NECK.

Spinal Nerves.

- The cervical spinal nerves divide into
  - Anterior branches
    - The first four form the CERVICAL PLEXUS, which gives
      - Superficial ascending → Small occipital nerve; great auricular; superficial cervical.
      - superficial descending → Supraacromial; supraclavicular; suprasternal.
      - deep internal → To pneumo-gastric; to hypoglossal; to sympathetic; to join spinal accessory; nerves to descendens noni.
      - deep muscular → To rectus muscles; to diaphragm; to sterno-mastoideus; to trapezius; to levator anguli scapulæ.
    - The last four and part of first dorsal form the BRACHIAL PLEXUS, which gives
      - Branches above the clavicle → The rhomboid nerve; to phrenic nerve; suprascapular nerve; subclavian branch; posterior thoracic; to scaleni muscles.
      - branches below → Are dissected with the upper limb.
  - posterior branches → Are distributed to the muscles of the Back, and give off cutaneous nerves.

Sympathetic Nerve.

The sympathetic nerve in the neck.

1. Superior cervical ganglion has
   - Ascending branches, which unite in plexuses
     - Carotid plexus, which gives → Branch to tympanic plexus; to vidian; to sixth and fifth cranial nerves.
     - Cavernous plexus, which gives branches → To third cranial nerve; to fourth cranial nerve; to the fifth and lenticular ganglion; to carotid artery and branches.
   - external branches → To join pneumo-gastric and hypoglossal nerves; to spinal nerves.
   - internal branches → Pharyngeal branches; superficial cardiac nerve.
   - branches to vessels → Nervi molles.
2. Middle cervical ganglion
   - External branches → To spinal nerves.
   - internal → Middle cardiac nerve; to supply thyroid body and join external laryngeal.
3. Inferior cervical ganglion
   - Anterior branches → To the subclavian artery.
   - external → To the spinal nerves forming vertebral plexus.
   - internal → Inferior cardiac nerve.

CHAPTER III.

DISSECTION OF THE UPPER LIMB.

SECTION I.

THE WALL OF THE THORAX AND THE AXILLA.

Directions for the dissection.

THE wall of the chest and the axilla, which are described in this Section, are to be learnt within a fixed time, in order that the examination of the thorax may be undertaken. Whilst the dissection of the thorax is in progress, the student will have to discontinue his labours on the upper limb; but, on the completion of that cavity, he must be ready to begin the part of the Back that belongs to him.

Position of the body.

Position. Whilst the body lies on the back, the thorax is to be raised to a convenient height by a block; and the arm, being slightly rotated outwards, is to be placed at a right angle to the trunk.

Directions. Before the dissection is entered on, attention should be given to the depressions on the surface, to the prominences of muscles, and to the projections of the bones; because these serve as guides to the position of vessels and nerves beneath the skin.

Marking of the surface.

Arm-pit.

Surface-marking. Between the arm and the chest is the hollow of the arm-pit, in which the large vessels and nerves of the limb are lodged. The extent of this hollow may be seen to vary much with the position of the limb to the trunk; for in proportion as the arm is elevated, the fore and hinder boundaries are carried upwards and rendered tense, and the depth of the space is diminished. In this spot the skin is of a dark colour, and is furnished with hairs and large sweat glands.

Head of bone to be felt.

If the arm is forcibly raised and moved in different directions, whilst the fingers of one hand are placed in the arm-pit, the head of the humerus may be recognised.

Shoulder arch of bone.

On the outer side of the limb is the prominence of the shoulder; and immediately above it is an osseous arch, which is formed internally by the clavicle, and externally by the spine and the acromion process of the scapula. Continued downwards from about the middle of the clavicle, is a slight depression between the pectoral and deltoid muscles, in which the coracoid process can be felt near that bone. A second groove, extending outwards from the sternal end of the clavicle, corresponds with the interval between the clavicular and the sternal origin of the great pectoral muscle.

Intermuscular depressions.

Arm: its

Along the front of the arm is the prominence of the biceps

muscle; and on each side of that eminence is a groove, which subsides inferiorly in a depression in front of the elbow-joint. The inner of the two grooves, the deepest, indicates the position of the brachial vessels. prominence and grooves.

If the elbow joint be semiflexed, the prominences of the outer and inner condyles of the humerus will be rendered evident, especially the inner. Below the outer condyle, and separated from it by a slight interval, the head of the radius projects; it may be recognised by rotating that bone, the fingers at the same time being placed over it. At the back of the articulation is the prominence of the olecranon. Prominences around the elbow joint.

Dissection. As the first step in the dissection, raise the skin from the side of the chest and the arm-pit, over the great pectoral muscle and the hollow of the axilla, by means of the following incisions:—One is to be made along the middle of the sternum. A second, carried along the clavicle for the inner two-thirds of that bone, is to be continued down the front of the arm rather beyond the anterior fold of the arm-pit, and then to be turned across the inner surface of the arm as far as the hinder fold of the axilla. From the xiphoid cartilage a third cut is to be directed outwards over the side of the chest, as far back as to a level with the posterior fold of the arm-pit. Dissection to raise the integument.

The flap of skin now marked out should be reflected outwards beyond the axilla; but it should be left attached to the body, in order that it may be used for the preservation of the part. Reflect skin.

The *subcutaneous fatty layer* of the thorax resembles the same structure in other parts of the body; but in this region it does not contain much fat. Fasciæ; superficial;

Beneath the subcutaneous layer is a *deeper* and stronger *special fascia* which closely invests the muscles, and is continuous with the deep fascia of the arm. It is thin on the side of the chest, but becomes much thicker where it is stretched across the axilla. An incision through it, over the arm-pit, will render evident its increased strength in this situation, and the casing it gives to the muscles bounding the axilla; and if the fore finger be introduced through the opening, some idea will be gained of its capability of confining an abscess in that hollow. and deep; where thickest.

Dissection. The cutaneous nerves of the side of the chest are to be next sought. At the spots where they are to be found they are placed beneath the fat, so that the student must cut through it; and those on the clavicle lie also beneath the platysma muscle. Small vessels will indicate the position of the nerves. Dissection of cutaneous nerves of the chest,

Some of them (from the cervical plexus) cross the clavicle at the middle, and the inner end. Others (anterior cutaneous of the thorax) appear at the side of the sternum,—one from each intercostal space. And the rest (lateral cutaneous of the thorax) should be looked for along the side of the chest, about one inch below the anterior fold of the axilla, there being one from each intercostal space except the first: as the last-mentioned nerves pierce the wall of the thorax, they divide into an anterior and a posterior piece. from cervical, and intercostal;

nerve of Wrisberg.

The posterior pieces of the highest two nerves are larger than the rest. They are to be followed across the arm-pit, and a junction is to be found there with a branch (nerve of Wrisberg) of the brachial plexus.

Cutaneous nerves of cervical plexus.

Cutaneous nerves of the cervical plexus. These cross the clavicle and are distributed to the integuments over the pectoral muscle. The most internal branch (sternal) lies near the inner end of the bone, and reaches but a short distance below it. Other branches (clavicular), two or more in number and larger in size, cross the centre of the clavicle, and extend to near the lower border of the pectoralis major; they join one or more of the anterior cutaneous nerves of the thorax.

Cutaneous branches of intercostals; two rows.

The *cutaneous nerves of the thorax* are derived from the trunks of the intercostal nerves between the ribs (fig. 69). Of these there are two sets:—One set, lateral cutaneous nerves of the thorax, arise from the trunks of those nerves about mid way between the spine and the sternum. The other set, anterior cutaneous nerves of the thorax, are the terminations of the same intercostal trunks at the middle line of the body.

One along middle line.

The *anterior cutaneous* nerves piercing the pectoral muscle, are directed outwards in the integuments as slender filaments. The offset of the second nerve joins a cutaneous branch of the cervical plexus; and the others supply the integuments and the mammary gland. Small cutaneous branches of the internal mammary vessels accompany the nerves.

The other on side of the chest:

The *lateral cutaneous* nerves (fig, 69) issue with companion vessels between the digitations of the serratus muscle, and divide into an anterior and a posterior piece. There is not usually any lateral cutaneous nerve to the first intercostal trunk.

these have anterior and

The *anterior offsets* (9) bend over the pectoral muscle, and end in the integuments and the mammary gland: they increase in size downwards, and the lowest give twigs to the digitations of the external oblique muscle. The cutaneous nerve of the second intercostal trunk wants commonly the anterior offset.

posterior pieces.

The *posterior offsets* (8) end in the integuments over the latissimus dorsi muscle and the back of the scapula, and decrease in size from above down.

One reaches the arm.

The branch of the second intercostal nerve is larger than the rest, and perforates the fascia of the axilla; it supplies the integument of the arm (p. 266), and is named *intercosto-humeral.* As it crosses the axilla it is divided into two or more pieces, and is connected to the nerve of Wrisberg (5) by a filament of variable size.

Third nerve.

The branch of the third intercostal gives filaments likewise to the arm-pit and the inner side of the arm.

Office of the breast.

The MAMMA is the gland for the secretion of the milk, and is situate on the lateral aspect of the front of the chest.*

* If the student has a male body, he may disregard the description of the mamma; and if the body is a female, he may set aside the breast for a more convenient examination of its structure.

Resting on the great pectoral muscle, it is hemispherical in form, but it is rather most prominent at the inner and lower aspects. Its dimensions and weight vary greatly. In a breast not enlarged by lactation, the width is commonly about four inches. Longitudinally it extends from the third to the sixth or seventh rib, and transversely from the side of the sternum to the axilla. Its thickness is about one inch and a half. The weight of the mamma ranges from six to eight ounces.

Form and position; with its dimensions and weight.

Nearly in the centre of the gland (rather to the inner side) rises the conical or cylindrical projection of the nipple or mamilla. This prominence is about half an inch or rather more in length, is slightly turned outwards, and presents in the centre a shallow depression, where it is rather redder. Around the nipple is a coloured ring,— the *areola*, about an inch in width, whose tint is influenced by the complexion of the body, and is altered during the times of menstruation, pregnancy, and lactation. The skin of the nipple and areola is provided with numerous papillæ and lubricating glands; and on the surface are some small tubercles marking the position of the ducts of glands.

Position and form of the nipple, the areola: colour is altered. Skin has glands.

In the male the mammary gland resembles that of the female in general form, though it is less prominent; and it possesses a small nipple, which is surrounded by an areola provided with hairs. The glandular or secretory structure is imperfect.

Breast of the male.

Structure. In its texture the mamma resembles those compound glands which are formed by the vesicular endings of branched ducts. It consists of small vesicles, which are united to form lobules and lobes. Connected with each lobe is an excretory or lactiferous duct.

Structure.

A layer of areolar tissue, containing fat, surrounds the gland, and penetrates into the interior, subdividing it into lobes; but in the ultimate structure of the gland, and in the nipple and areola, there is not any fatty substance. Some fibrous septa fix the gland to the skin, and support it; these are the *ligamenta suspensoria* of Sir A. Cooper.

Investing and fibrous tissue.

Vesicles. The little vesicles or cells at the ends of the most minute ducts are rounded in shape, and when filled with milk or mercury are just visible to the naked eye, being about the size of a small pinhole in paper. (Cooper.) Each is surrounded externally by a close vascular network.

Texture and form of the vesicles.

Lobules and lobes. A collection of the vesicles around their ducts form the lobule or glandule, which varies in size from a pin's head to a small tare. By the union of the lobules the lobes are produced, of which there are about twenty altogether, and each is provided with a distinct duct.

Vesicles form lobules, and lobules lobes.

The *ducts* issuing from the several lobes (about twenty) are named from their office *galactophorus;* they converge to the areola, where they swell into oblong dilatations or reservoirs (sacculi) of one-sixth to one-third of an inch in width. Onwards from that spot the ducts become straight; and, surrounded by areolar tissue and vessels, are continued through the nipple, nearly parallel to one

Lactiferous ducts;

open on end of nipple. another, and gradually narrowing in size, to open on the summit by apertures varying from the size of a bristle to that of a common pin.

Structure. Like some other excretory ducts, the milk tubes consist of an external or fibrous, and of an internal or mucous coat: they and the vesicles are lined by a columnar epithelium, which becomes flattened towards the outer opening.

Small glands of skin. Beneath the skin of the nipple and areola are branched lubricating glands, which open on the tubercles before mentioned.

Arteries of the gland and veins. *Bloodvessels.*—The *arteries* are supplied by the axillary, internal mammary, and intercostal, and enter both surfaces of the gland. The *veins* end principally in the axillary and internal mammary trunks; but others enter the intercostal veins.

Nerves. The *nerves* are supplied from the anterior and lateral cutaneous branches of the thorax, viz., from the third, fourth, and fifth intercostal nerves.

Lymphatics. The *lymphatics* of the inner side open into the anterior mediastinal glands: but on the outer side they reach the axillary glands.

Dissection of pectoral muscle. *Dissection* (fig. 69). With the limb in the same position to the trunk, the student is first to remove the fascia and the fat from the surface of the great pectoral muscle. In cleaning the muscle the scalpel should be carried in the direction of the fibres, viz., from the arm to the thorax; and the dissection may be begun at the lower border on the right side, but at the upper border on the left side.

Remove fat of axilla, The fascia and the fat are to be taken from the axilla, without injury to the numerous vessels, nerves, and glands in the space. The dissection will be best executed by cleaning first the large axillary vessels at the outer part, where these are about to enter the

follow vessels. arm: and then following their branches which are directed to the chest, viz., the long thoracic under cover of the anterior boundary, and the circumflex and subscapular vessels and nerves along the posterior boundary. Some arterial twigs entering the axillary glands should be traced out.

Clean back of space. In taking away the fascia and fat from the muscles in the posterior boundary of the space, the small internal cutaneous nerve of the musculo-spiral should be looked for near the great vessels.

Trace nerves of plexus, The large nerves of the brachial plexus are then to be defined. The smallest of these, which possibly may be destroyed, is the nerve of Wrisberg: it lies close to the hinder edge of the axillary vein, and joins with the intercosto-humeral nerve.

and on inner wall. When cleaning the serratus muscle on the ribs the student is to seek on its surface the posterior thoracic nerve; and to trace the posterior offsets of the intercostal nerves crossing the axilla.

THE AXILLA.

Situation and form of the arm-pit. The axilla is the hollow between the arm and the chest (fig. 69). It is somewhat pyramidal in form, and its apex is directed upwards to the root of the neck. The space is larger near the thorax than at the arm, and its boundaries are as follows:—

Boundaries. *Boundaries.* In front and behind the space is limited by folds,

which are constructed by the muscles passing from the trunk to the upper limb. In the anterior fold are the two pectoral muscles, but these take unequal shares in its construction, in consequence of the difference in their size and shape :—thus the pectoralis major A extends over the whole front of the space, reaching from the clavicle to the lower edge of the anterior fold ; whilst the pectoralis minor B, which is a narrow muscle, corresponds only with the middle third of the depth. In the posterior boundary, from above

The pectoral muscles in front,

Fig. 69.*

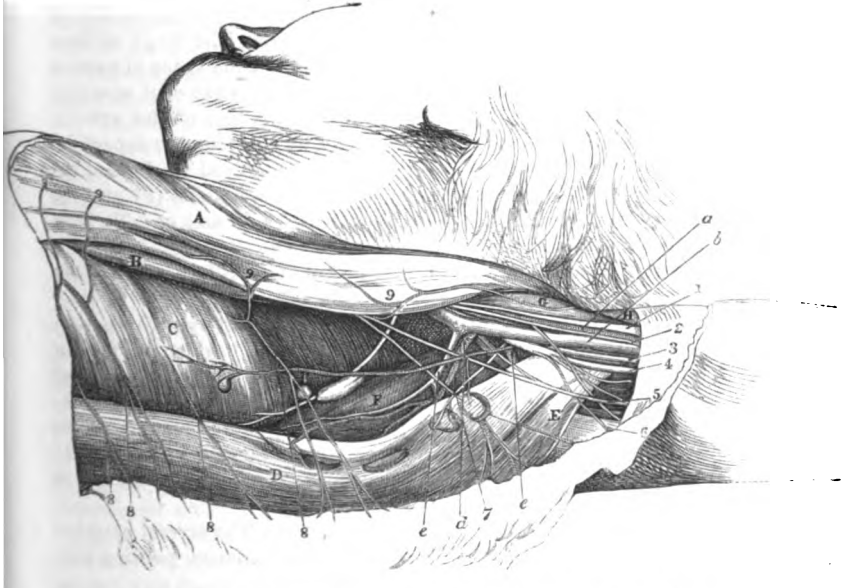

downwards, lie the subscapularis F, the latissimus dorsi muscle D, and the teres major E : this boundary reaches farther out than the anterior, especially near the humerus ; and its free margin which is formed by the latissimus dorsi, projects forwards beyond the level of the subscapularis.

and latissimus, teres, and subscapularis behind.

On the inner side of the axilla lie the first four ribs, with their intervening intercostal muscles, and the part of the serratus magnus G taking origin from those bones. On the outer side the space has

On the inner and outer sides.

* View of the dissected axilla (Illustrations of Dissections.) *Muscles :* A. Pectoralis major. B. Pectoralis minor. C. Serratus magnus. D. Latissimus dorsi. E. Teres major. F. Subscapularis. G. Coracho-brachialis. H. Biceps. *Vessels : a.* Axillary artery. *b.* Axillary vein. *c.* Subscapular vein. *d.* Subscapular artery. *e.* Posterior circumflex artery. *Nerves :* 1. Median. 2. Internal cutaneous. 3. Ulnar. 4. Musculo-spiral. 5. Nerve of Wrisberg. 6. Internal cutaneous of musculo-spiral. 7. Subscapular. 8. Posterior pieces of the lateral cutaneous of the thorax. 9. Anterior pieces of cutaneous of the thorax.

but small dimensions, and is limited by the humerus and the coraco-brachialis and biceps muscles (G and H).

Situation of the apex and base.

The apex of the hollow is situate between the clavicle, the upper margin of the scapula, and the first rib; and the forefinger may be introduced into the space for the purpose of ascertaining the upper boundaries, and the depth. The base or widest part of the pyramid is turned downwards, and is closed by the thick aponeurosis reaching from the anterior to the posterior fold.

Contents of the space.

Contents of the space. In the axilla are contained the axillary vessels and the brachial plexus, with their branches; some branches of the intercostal nerves; together with lymphatic glands, and a large quantity of loose areolar tissue and fat.

Position of large vessels, and connections

Position of the trunks of vessels and nerves. The large axillary artery (*a*) and vein (*b*) cross the outer portion of the space in passing from the neck to the upper limb. The part of each vessel now seen lies close to the humerus, reaching beyond the line of the anterior fold of the arm-pit, and is covered only by the common superficial coverings, viz., the skin, the fatty layer or superficial fascia, and the deep fascia. Behind the vessels are the subscapularis (F) and the tendons of the latissimus and teres muscles (D and E). To their outer side is the coraco-brachialis muscle (G).

with vein and nerves.

On looking into the space from below, the axillary vein (*b*) lies on the thoracic side of the artery.

After the vein has been drawn aside, the artery will be seen amongst the large nerves of the upper limb, having the median trunk ([1]) to the outside, and the ulnar ([3]) and the small nerve of Wrisberg ([5]) to the inner side; the internal cutaneous ([2]) generally superficial to, and the musculo-spiral ([4]) and circumflex nerves beneath it. This part of the artery gives branches to the side of the chest and the shoulder. The vein receives some branches in this spot.

Situation of branches

Position of the branches of vessels and nerves. The several branches of the vessels and nerves have the undermentioned position with respect to the boundaries:—

in front,

Close to the anterior fold, and concealed by it, the long thoracic artery runs to the side of the chest; and taking the same direction, though nearer the middle of the hollow, are the small external mammary artery and vein.

behind,

Extending along the posterior fold, within its free margin and in contact with the edge of the subscapularis muscle, are the subscapular vessels and nerves (*d* and [7]); and near the humeral end of the subscapularis the posterior circumflex vessels and nerve (*e*) bend backwards beneath the large axillary trunks.

inside.

On the inner boundary, at the upper part, are a few small branches of the superior thoracic artery, which ramify on the serratus muscle; but these are commonly so unimportant, that this part of the axillary space may be considered free from vessels with respect to any surgical operation. Lying on the surface of the serratus magnus, is the nerve to that muscle; and perforating the inner boundary of the space, are the lateral cutaneous nerves of the thorax,—two or more offsets

of which are directed across the axilla to the arm, and receive the name intercosto-humeral.

The *lymphatic glands* of the axilla are arranged in two sets : one is placed along the inner side of the bloodvessels ; and the other occupies the lower and hinder parts of the space, lying near and along the posterior boundary. Commonly they are ten or twelve in number ; but in number and size they vary much. Small vascular twigs from the branches of the axillary vessels are furnished to them. Lymphatic glands of the axilla :

The glands by the side of the bloodvessels receive the lymphatics of the arm ; and those along the hinder boundary are joined by the lymphatics of the fore part of the thorax and posterior surface of the Back, as well as by some from the mamma. Most of the efferent ducts unite to form a trunk, which opens into the lymphatic duct of the neck of the same side ; some may enter separately the subclavian vein. end in the lymphatic duct.

The PECTORALIS MAJOR, A, is triangular in shape, with the base at the thorax and the apex at the arm. It *arises* internally from the front of the sternum, and the cartilages of the true ribs except the last ; superiorly from the sternal half of the clavicle ; and inferiorly from the aponeurosis of the external oblique muscle of the abdomen. From this wide origin the fibres take different directions,—those from the clavicle being inclined obliquely downwards, and those from the lower ribs upwards beneath the former; and all end in a tendon, which is *inserted* into the outer edge of the bicipital groove of the humerus for about two inches. Pectoralis muscle. Origin from chest and clavicle. Insertion into the humerus.

This muscle bounds the axilla anteriorly, and is connected sometimes to its fellow by fibres in front of the sternum. Besides the superficial structures and the mamma, the platysma covers the pectoralis major close below the clavicle. A lengthened interval, which corresponds with a depression on the surface, separates the clavicular from the sternal attachment. One border (outer) is in contact with the deltoid muscle, and with the cephalic vein and a small artery ; and the lower border forms the margin of the anterior fold of the axilla. The parts covered by the muscle will be seen subsequently. Parts covering it, and along the borders.

Action. If the humerus is hanging, the muscle will move forwards the limb until the elbow reaches the front of the trunk, and will rotate it in. Use on the hanging,

When the limb is raised, the pectoralis depresses and adducts it ; and acting with other muscles inserted into the opposite side of the humerus, it may dislocate the head of that bone when the lower end is raised and fixed, as in a fall on the elbow. raised,

Supposing both limbs fixed as in climbing, the trunk will be raised by both muscles ; and the ribs can be elevated in laborious breathing. and fixed limb.

Dissection (fig. 70). The great pectoral muscle is to be cut across now in the following manner :— Dissection.

Only the clavicular part is to be first divided, so that the branches of the nerve and artery to the muscle may be found. Reflect the Cut clavicular part of the pectoral.

cut piece of the muscle, and press the limb against the edge of the table, for the purpose of raising the clavicle and rendering tight the fascia attached to that bone; on carefully removing the fat, and a piece of fascia prolonged from the upper border of the small pectoral muscle, the membranous costo-coracoid sheath will be seen close to the clavicle, covering the axillary vessels and nerves.

Trace vessels and nerves.

At this stage the cephalic vein is to be defined as it crosses inwards to the axillary vein. A branch of nerve (anterior thoracic), and the acromial thoracic vessels, which perforate the sheath around the axillary trunks, are to be followed to the pectoral muscles.

Divide the rest of the muscle to see its insertion.

The remaining part of the pectoralis major may be cut about its centre, and the pieces may be thrown inwards and outwards. Any fat coming into view is to be removed; and the insertion of the tendon of the pectoralis is to be followed to the humerus.

Tendon of insertion of pectoralis.

Insertion of the pectoralis. The tendon of the pectoralis consists of two parts, anterior and posterior, at its attachment to the bone;—the anterior receives the clavicular and upper sternal fibres, and joins the tendon of the deltoid muscle; and the posterior gives attachment to the lower ascending fibres. The tendon is from two inches to two inches and a half wide, and sends upwards one expansion over the bicipital groove to the capsule of the shoulder joint, and another to the fascia of the arm.

Parts covered by the muscle.

Parts covered by the pectoralis. The great pectoral muscle covers the pectoralis minor, and forms alone, above and below that muscle, the anterior boundary of the axilla. Between the pectoralis minor and the clavicle it conceals the subclavius muscle, the sheath containing the axillary vessels, and the branches perforating that sheath. Below the pectoralis minor it lies on the side of the chest, on the axillary vessels and nerves, and on the biceps and coracobrachialis muscles near the humerus.

Pectoralis minor arises from chest:

The PECTORALIS MINOR (fig. 70, B) resembles the preceding muscle in shape, and is extended like it from the thorax to the arm. Its *origin* is connected by slips with the third, fourth, and fifth ribs, external to their cartilages; and between the ribs, with the aponeu-

inserted into coracoid.

rosis covering the intercostal muscles. The fibres converge to their *insertion* into the anterior half of the upper surface of the coracoid process of the scapula.

Connections with parts around.

This muscle is placed before the axillary space, and assists the pectoralis major in forming the middle of the anterior boundary: in that position it conceals the axillary vessels and the accompanying nerves. The upper border lies near the clavicle, but between it and that bone is an interval of a somewhat triangular form. The lower border projects beyond the pectoralis major, close to the chest; and along it the long thoracic artery lies. The tendon of insertion is united with the short head of the biceps and the coracobrachialis.

Use on scapula,

Action. Acting with the serratus magnus it moves the scapula forwards and somewhat downwards.

on ribs.

In laborious breathing it becomes an inspiratory muscle, as it takes its fixed point at the scapula.

Dissection. Supposing the clavicle raised by pressing backwards the arm, as before directed, the tube of fascia around the vessels will be demonstrated by making a transverse cut in the costo-coracoid membrane near the clavicle, so that the handle of the scalpel can be passed beneath it. By raising the lower border of the subclavius this muscle will be seen to be incased by fascia, which is attached to the bone both before and behind it.

Dissection of costo-coracoid fascia.

The *costo-coracoid membrane*, or ligament (fig. 70), is a firm membranous band, which receives this name from its attachment on the one side to the rib, and on the other to the coracoid process of the scapula. Between those points it is inserted into the clavicle, enclosing the subclavius muscle; and is joined by the piece of fascia that incases the small pectoral muscle. From its strength and position it gives protection to the vessels surrounded by their loose sheath.

Costo-coracoid membrane

conceals subclavius,

When traced downwards it is found to descend on the axillary vessels and nerves, joining externally the fascia on the coraco-brachialis muscle, and blending with the sheath of the axillary vessels beneath the small pectoral muscle. Its extent is not so great on the inner as on the outer side, for internally it reaches but a very short distance on the axillary vein.

and joins sheath of vessels;

The *sheath* of the axillary vessels and nerves, E, is derived from the deep fascia of the neck, being prolonged from that on the scaleni muscles; and resembles, in its form and office, the funnel-shaped tube of membrane surrounding the femoral vessels in the upper part of the thigh. It is strongest near the subclavius muscle, where the costo-coracoid band joins it. The anterior part of the tube is perforated by the cephalic vein (*e*), the acromial thoracic vessels (*a*), and the anterior thoracic nerve (1).

sheath of vessels:

strongest in front.

Dissection. After the costo-coracoid membrane has been examined, the remains of it are to be taken away; and the subclavius muscle, and the axillary vessels and nerves with their branches, are to be carefully cleaned.

Clean the vessels.

The SUBCLAVIUS MUSCLE (fig. 70, D) is roundish in form, and is placed between the clavicle and the rib. It *arises* by a tendon from the first rib, at the junction of the osseous and cartilaginous parts, and in front of the costo-clavicular ligament. The fibres ascend obliquely, and are *inserted* into a groove on the under surface of the clavicle, which reaches between the two tubercles (internal and external) for the attachment of the costo and coraco-clavicular ligaments.

Subclavius muscle

is attached to clavicle and first rib

The muscle overhangs the large vessels and nerves of the limb, and is enclosed, as before said, in a sheath of fascia.

Connections.

Action. It depresses the clavicle, and indirectly the scapula; but if the shoulder is fixed it elevates the first rib.

Use.

The AXILLARY ARTERY (fig. 70) continues the subclavian trunk to the upper limb. The part of the vessel to which this name is applied is contained in the axilla, and extends from the lower border of the first rib to the lower edge of the teres major muscle (H).

Axillary artery;

xtent;

course, arched in the axilla.

In the axillary space its position will be marked by a line from the middle of the clavicle to the inner edge of the coraco-brachialis. Its direction will vary with the position of the limb to the trunk; for when the arm lies by the side of the body the vessel is curved, its convexity being upwards; and in proportion as the limb is re-

Fig. 70.*

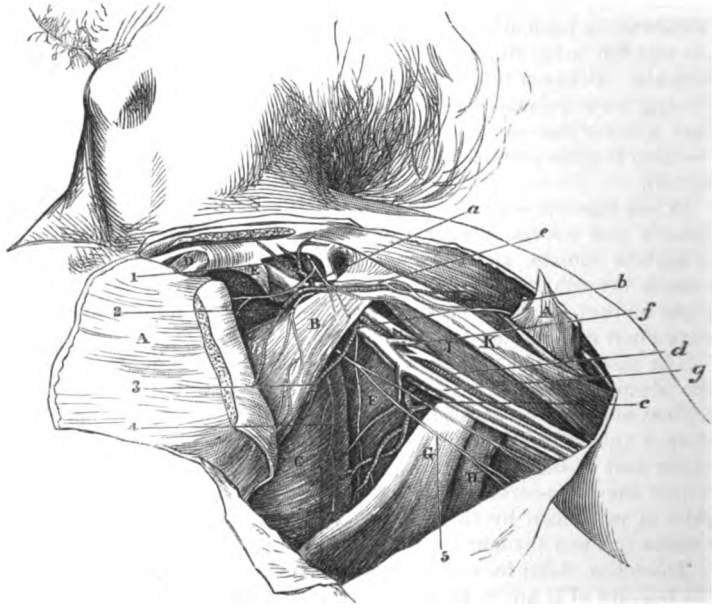

moved to a right angle with the chest, the artery becomes straight. In the upper part of the axilla the vessel is deeply placed, but it becomes superficial as it approaches the arm.

The depth varies.

Its connections with the surrounding objects are numerous; and the description of these will be methodised by dividing the artery into three parts—one above, one beneath, and one below the small pectoral muscle.

Connections:—

above small pectoral; with muscles,

Above the small pectoral muscle the artery is contained in the axillary sheath of membrane, E. This part is concealed by the clavicular portion of the great pectoral muscle. Behind it are the

* Second view of the dissection of the thorax (Illustrations of Dissections). *Muscles:* A. Pectoralis major, cut. B. Pectoralis minor. C. Serratus magnus, D. Subclavius. E. Axillary sheath. F. Subscapularis. G. Latissimus dorsi. H. Teres major. J. Coraco-brachialis. K. Biceps. *Vessels: a.* Acromial-thoracic branch. *b.* Long thoracic branch. *c.* Subscapular branch. *d.* Axillary artery. *e.* Cephalic vein. *f.* Brachial veins joining the axillary vein, *g.* *Nerves:* 1 and 2. Anterior thoracic branches. 3. Subscapular branch. 4. Nerve to the serratus. 5. Intercosto-humeral branch.

intercostal muscles of the first space and the first digitation of the serratus magnus.

To the thoracic side is placed the axillary vein (*g*). The cephalic vein (*e*), and offsets of the acromial thoracic artery and vein, cross over it. vessels,

On the acromial side lie the two cords of the brachial plexus, separated from the vessel by a slight interval. Superficial to it lies an anterior thoracic nerve; and beneath, is the posterior thoracic. and nerves.

Beneath the pectoralis, the pectoralis minor and major B and A are superficial to the axillary vessel. But there is not any muscle immediately in contact behind, for the artery is placed across the top of the axilla, particularly when the limb is in the position required by the dissection. Beneath pectoral; with muscles,

The companion vein (*g*) lies to the inner side, but separated from the arterial trunk by a bundle of nerves. vein,

In this position the cords of the brachial plexus, lie around it, one being outside, a second inside, and a third beneath the artery. and nerves.

Beyond the pectoralis minor the artery is concealed by the lower border of the great pectoral muscle A, but thence to its termination it is covered only by the integuments and the fascia. Beneath it are the subscapularis muscle, F, and the tendons of the latissimus and teres, G and H. To the outer side is the coraco-brachialis muscle, J. And beyond the pectoral; with muscles,

The axillary vein remains as above on the thoracic side of the artery. with vein,

Here the artery lies in the midst of the large trunks of nerves into which the brachial plexus has been resolved:—On the outer side is the median nerve, with the musculo-cutaneous for a short distance; and on the inner side are the ulnar, and the nerve of Wrisberg. Superficial to the vessel is the internal cutaneous; and behind are the musculo-spiral and circumflex nerves, the latter extending only as far as the border of the subscapular muscle. and nerves.

The *branches* of the axillary artery are furnished to the wall of the thorax and the shoulder. The thoracic branches are four in number; two (superior and acromial thoracic) arise from the artery above the pectoralis minor; one (alar thoracic) beneath the muscle; and one (long thoracic) at the lower border. Three branches are supplied to the shoulder, viz., subscapular and two circumflex; the first springs opposite the edge of the muscle of the same name, and the others wind round the neck of the humerus. The last offsets are the external mammary and some muscular twigs. Branches to the thorax and the shoulder.

The *superior thoracic* branch is the highest and smallest offset, and arises opposite the first intercostal space; it ramifies on the side of the chest, anastomosing with the intercostal arteries. Upper thoracic.

The *acromial thoracic* branch (fig. 70, *a*) is a short trunk on the front of the artery, which appears at the upper border of the pectoralis minor, and opposite the interval between the large pectoral and deltoid muscles. Its branches are directed inwards, outwards, and upwards:— Acromial thoracic is large,

a. The inner set supply the thoracic muscles, and give a few offsets and supplies

thorax and shoulder: to the side of the chest to anastomose with the intercostal and other thoracic arteries.

inferior acromial offset, *b*. The outer or acromial set end mostly in the deltoid; but one small artery accompanies the cephalic vein for a short distance; and another (*inferior acromial*) perforates the deltoid muscle, and anastomoses on the acromion with a branch of the suprascapular artery of the neck (p. 387).

muscular offsets. *c*. One or two small twigs ascend to the subclavius and deltoid muscles.

Alar thoracic. The *alar thoracic* is very inconstant as a separate branch, and its place is taken by offsets of the subscapular and long thoracic arteries; it is distributed to the glands and fat of the axillary space.

Long thoracic. The *long thoracic* branch is directed along the border of the pectoralis minor (fig. 70, *b*) to about the sixth intercostal space; it supplies the pectoral and serratus muscles, and anastomoses, like the other branches, with the intercostal and thoracic arteries. In the female it gives branches to the mammary gland.

External mammary. An *external mammary artery* is commonly met with, especially in the female; its position is near the middle of the axilla with a companion vein. It supplies the glands, and ends in the wall of the thorax below the preceding.

Subscapular has The *subscapular* branch (fig. 70, *c*) courses with a nerve of the same name along the subscapularis, as far as the lower angle of the scapula, where it ends in branches for the serratus magnus, and the latissimus dorsi and teres muscles: it gives many offsets to the glands of the space.

a dorsal branch, and infrascapular. Near its origin the artery sends backwards a considerable *dorsal* branch round the edge of the subscapular muscle: this gives an *infrascapular* offset to the ventral aspect of the scapula, and then turns to the dorsum of that bone, where it will be afterwards dissected (p. 263).

The subscapular artery is frequently combined at its origin with other branches of the axillary, or with branches of the brachial artery.

Two circumflex. The *circumflex* branches (anterior and posterior) arise near the border of the subscapular muscle. One turns in front of, and the other behind the humerus. They will be followed in the examination of the arm (p. 258).

Muscular. Small *muscular offsets* enter the coraco-brachialis muscle.

Axillary vein, extent and connections. Branches. The AXILLARY VEIN (*g*) continues upwards the basilic vein of the arm and has the same extent and connections as the axillary artery. It lies to the thoracic side of its artery, and receives thoracic and shoulder branches. Opposite the subscapular muscle it is joined externally by a large vein, which is formed by the union of the venæ comites of the brachial artery; and near the clavicle the cephalic vein opens into it.

Dissection of brachial plexus *Dissection.* To follow out the branches of the brachial plexus, cut through the pectoralis minor near its insertion into the coracoid process, and turn it towards the chest, but without injuring the thoracic nerves in contact with it. The axillary vessels are next to

be cut across below the second rib,* and to be drawn down with hooks; and their thoracic branches may be removed at the same time. A dense fascia is to be cleared away from the large nerves of the plexus.

The BRACHIAL PLEXUS results from the union of the anterior branches of the four lower cervical nerves with part of the first dorsal; and a slip is added to it above, from the lowest nerve in the cervical plexus. It is placed successively in the neck and the axilla, and is divided opposite the coracoid process into large trunks for the supply of the limb. The part of the plexus above the clavicle is described in the dissection of the head and neck (p. 72). The part below the clavicle has the same connections with the surrounding muscles as the axillary artery. The nerve trunks interlace in it generally in the following manner :— Nerves entering brachial plexus. Its situation and connections.

At first the plexus consists of two bundles of nerves, which lie on the outer side of the artery, and are thus constituted ;—the one nearest the vessel is formed by the last cervical with a piece of the first dorsal nerve ; and the other, by the fifth, sixth, and seventh cervical nerves. A little lower down a third or posterior cord is produced by the union of two fasciculi, one from each of the other bundles ; so that, beneath the small pectoral muscle, the plexus consists of three large cords, one being on the outer side, another internal to, and the third behind the vessel. Occasionally there may be some deviation from the above-mentioned arrangement. The nerves form three cords around the artery,

The *branches* of the plexus below the clavicle arise from the several cords in the following way :— and give branches, viz.,

The *outer cord* gives origin to one anterior thoracic branch, the musculo-cutaneous trunk, and the outer head of the median nerve. from the outer,

The *inner cord* produces a second anterior thoracic nerve, the inner head of the median, the internal cutaneous, the nerve of Wrisberg, and the ulnar nerve. inner, and

The *posterior cord* furnishes the subscapular branches, and ends in the circumflex and musculo-spiral trunks. posterior cord.

Only the thoracic and subscapular nerves are dissected to their termination at present ; the remaining nerves will be seen in the arm. The following are seen, viz.,

The *anterior thoracic* branches (fig. 70, [1] and [2]), two in number, are named outer and inner, like the cords from which they come. two anterior thoracic,

The *outer* nerve crosses inwards over the axillary artery, to the under surface of the great pectoral muscle in which it ends. On the inner side of the vessel it communicates with the following branch. outer

The *inner thoracic* branch turns upwards between the artery and vein, and after receiving the offset from the other, ends in many branches to the under surface of the pectoralis minor. Some twigs enter the great pectoral muscle, after passing either through the pectoralis minor or above its border. and inner.

The *subscapular nerves* are three in number, and take their names from the muscles supplied :— Three subscapular :

* The student must be careful not to cut the vessels higher than the spot mentioned, otherwise he will injure the dissection of the neck.

upper, The branch of the subscapularis is the highest and smallest, and enters the upper part of that muscle.

lower, and The nerve of the teres major gives a small offset to the inferior part of the subscapularis, and ends in its muscle.

long subscapular. A long nerve of the latissimus dorsi (3) takes the course of the subscapular artery along the posterior wall of the axilla, and enters the fleshy fibres near the outer end.

Posterior thoracic. Another small nerve, *nerve to the serratus* (4, posterior thoracic), lies on the surface of the serratus muscle. It arises above the clavicle (p. 72), from the fifth and sixth cervical nerves; it descends behind the axillary artery, and enters that surface of the serratus magnus which is turned towards the axilla.

Latissimus dorsi. The LATISSIMUS DORSI MUSCLE, G, may be examined as far as it enters into the posterior fold of the axilla. Arising from the spinal column and the back of the trunk, and crossing the lower angle of

Insertion the scapula, the muscle ascends to be *inserted* into the bottom of the bicipital groove by a tendon, one inch and a half in width, in front of the teres; at the lower border aponeurotic fibres connect the two, but a bursa intervenes between them near the insertion.

Dissection of the serratus. *Dissection.* To lay bare the serratus muscle between the side of the chest and the base of the scapula, the arm is to be drawn from the trunk, so as to separate the scapula from the thorax. The nerves of the brachial plexus may be cut through opposite the third rib; and the fat and fascia should be cleaned from the muscular fibres.

Serratus muscle is attached to the ribs and scapula, The SERRATUS MAGNUS MUSCLE (fig. 71, A) extends between the scapula and the thorax. It *arises* by nine pointed processes from the outer surface of the eight upper ribs,—the second rib having two pieces; and between the ribs it takes origin from the aponeurosis covering the intercostal muscles. The fibres converge towards the

and its fibres seem to form three parts. base and angles of the scapula, but from a difference in their direction the muscle appears to consist of three parts.

The *upper* part is attached internally to the first two ribs and an aponeurotic arch between them; and externally to an impression on the ventral surface of the upper angle of the scapula. A *middle* piece, which is very thin, extends from the second, third, and fourth ribs, to the base of the shoulder bone. And a *lower* portion, which is the strongest, is connected on the one side with four ribs (fifth, sixth, seventh, and eighth), where it digitates with like processes of origin of the external oblique muscle; and, on the other side, it is fixed into the special surface on the costal aspect of the lower angle of the scapula.

Connections of the muscle. The serratus is applied against the ribs and the intercostal muscles, and is partly concealed by the pectoral muscles and the axillary vessels and nerves: in the ordinary position of the arm the scapula and the subscapularis are in contact with it.

Use on scapula. *Action.* The whole muscle acting, the scapula is carried forwards. But the lower and stronger fibres can move forwards the lower angle, rotating the bone around an axis through the centre, and raise the acromion.

Dissection *Dissection.* The intercostal muscles will be brought into view by

detaching the processes of origin of the serratus from the ribs for a couple of inches, and by taking away the loose tissue on the surface. Towards the front of the chest is a thin aponeurosis, which is continued forwards from each external intercostal to the sternum; this is to be retained in the third intercostal space. Some of the lateral cutaneous nerves should be preserved. of the intercostal muscles.

The INTERCOSTAL MUSCLES are named from their position between the ribs. There are two layers in each space, but neither occupies the whole length of the space. The direction of the fibres differs in each stratum; for, whilst the fibres of the external muscle run very obliquely downwards and forwards, those of the internal have an opposite direction between the osseous parts of the ribs, so that the two sets cross. Intercostal muscles are two layers.

Fig. 71.*

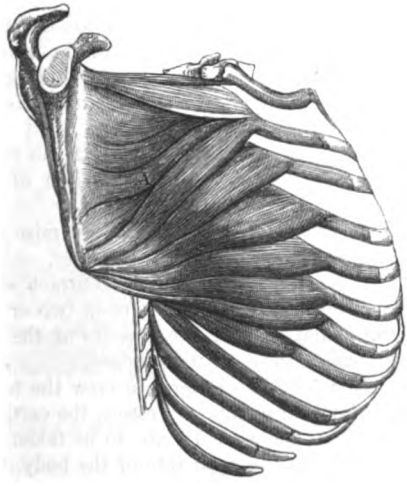

The *external muscle* is fixed to the outer margin of the ribs of each intercostal space, and consists of fleshy and tendinous fibres. Posteriorly the fibres begin at or near the tubercle of the rib; and anteriorly they end short of the middle line, but after a different manner in the upper and lower spaces:—In the intervals between the true ribs, they cease near the costal cartilages, and a thin aponeurosis is continued onwards from the point of ending to the sternum. In the lower spaces they are continued between the cartilages (Theile) reaching the end of the ribs in the last two. Outer layer is deficient anteriorly

difference above and below.

Dissection. The internal intercostal muscle will be seen by cutting through and removing the external layer and the fascia in one of the widest spaces, say the second; it will be recognized by the difference in the direction of the fibres. Dissection of deeper muscle,

Far back between the two muscles, and close to the rib above, the intercostal nerve and vessels will appear. A branch of the nerve to the surface (lateral cutaneous of the thorax) should be followed through the external muscle; and the trunk of the nerve is to be traced forwards in one or more spaces to the sternum, and the surface of the thorax. of nerves and vessels.

The hinder part of the muscles will be seen in the dissection of the Back and Thorax.

* Diagram of the attachments of the serratus magnus muscle, A.

Inner layer deficient behind; The *internal intercostal* muscle, attached to the inner border of the ribs bounding the intercostal space, begins in front at the extremity of the ribs, and ceases behind near their angles. Posteriorly they do not end at the same distance from the spine, for the upper and lower approach nearer than the middle; and, anteriorly, in the two lowest spaces, the muscular fibres are continuous with the internal oblique of the abdomen. One surface is covered by the external muscle and the intercostal vessels and nerve; and the opposite surface is in contact with the pleura.

joins internal oblique below.

Use of outer muscles; *Action.* By the alternate action of the intercostal muscles the ribs are moved in respiration.

The *external intercostals* elevate the ribs and evert the lower edges, so as to enlarge the thorax in the antero-posterior and transverse directions: they come into play during inspiration.

inner layer, laterally, The *internal intercostals* act in a different way at the side and fore part of the chest.

Between the osseous parts of the ribs they depress and turn in those bones, diminishing the size of the thorax; and they are brought into use in expiration.

in front. Between the rib-cartilages they raise the ribs, and become muscles of inspiration, like the outer layer.

Both acting. If both sets of muscles contract simultaneously the motion of the ribs will be arrested; or if two or more ribs are broken near the spinal column, the muscles of the space or spaces injured will be unable to move those bones.

Dissection of internal mammary vessels. *Dissection.* To bring into view the triangularis sterni muscle and the internal mammary vessels, the cartilages of the true ribs, except the first and seventh, are to be taken away with the intervening muscles on the right side of the body;* but the two ribs mentioned are to be left untouched for the benefit of the dissectors of the abdomen and head and neck. Small arteries to each intercostal space and the surface of the thorax, and the intercostal nerves, are to be preserved. The surface of the triangularis sterni will be apparent when the loose tissue and fat are removed.

Triangularis sterni The TRIANGULARIS STERNI (fig. 72, A) is a thin muscle beneath the costal cartilages. It *arises* internally from the side of the xiphoid cartilage, from the side of the sternum as high as the third costal cartilage, and usually from the inner ends of the lower three true costal cartilages. Its fibres are directed outwards, the upper being most oblique, and are *inserted* by fleshy fasciculi into the true ribs except the last two and the first, at the junction of the bone and cartilage; and into an aponeurosis in the intercostal spaces.

is in the thorax and attached to the ribs.

Connections. The muscle is covered by the ribs and the internal intercostals, and by the internal mammary vessels and the intercostal nerves. It lies on the pleura. Its lower fibres touch those of the transversalis abdominis (fig. 72, B).

Use. *Action.* The muscle assists in depressing the anterior ends of the

* On the left side the vessels and the muscle may have been destroyed by the injection of the body.

ribs; and by diminishing the size of the thorax, it becomes an expiratory muscle.

Internal mammary

The *internal mammary artery* is a branch of the subclavian (p. 70), and enters the thorax beneath the cartilage of the first rib. It is continued through the thorax, lying beneath the costal cartilages and about half an inch from the sternum, as far as the interval between the sixth and seventh ribs; there it gives externally a large muscular branch (musculo-phrenic), and passing beneath the seventh rib, enters the sheath of the rectus muscle in the wall of the abdomen. In the chest the artery lies on the pleura and the triangularis sterni, and is crossed by the intercostal nerves. It is accompanied by two veins, and by a chain of lymphatic glands. The following *branches* take origin in the thorax:—

Fig. 72.*

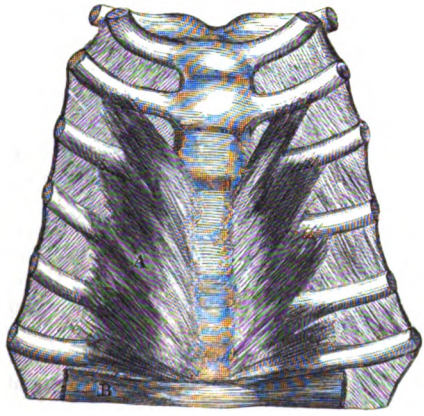

courses through thorax to abdomen.

Branches

a. A small branch (*comes nervi phrenici*) arises as soon as the artery enters the chest, and descends to the diaphragm along the phrenic nerve.

with phrenic nerve,

b. A few small *mediastinal* branches are distributed to the remains of the thymus gland, the pericardium, and the triangularis sterni muscle.

mediastinal

c. Two *anterior intercostal branches* turn outwards in each space, one being placed on the border of each costal cartilage, and terminate by anastomosing with the aortic intercostal arteries.

intercostal, and

d. Perforating branches, one or two opposite each space, pierce the internal intercostal and pectoral muscles, and are distributed on the surface of the thorax with the anterior cutaneous nerves: the lower branches supply the mamma in the female.

perforating branches,

e. The *musculo-phrenic* branch courses outwards beneath the cartilages of the seventh and eighth ribs, and enters the wall of the abdomen by perforating the diaphragm: it supplies anterior branches to the lower intercostal spaces. Its termination will appear in the dissection of the abdomen (p. 454.)

musculo-phrenic branch.

Two *veins* accompany the artery; these join into one trunk, which opens into the innominate vein.

Veins.

The *intercostal nerves*, seen now in the anterior half of their extent, are the anterior primary branches of the dorsal nerves, and supply

Intercostal nerves:

* View from behind of the attachments of the triangularis sterni muscle, A.

course, the wall of the thorax. Placed at first between the layers of the intercostal muscles, each gives off the lateral cutaneous nerve of the thorax, about midway between the spine and the sternum. Diminished in size by the emission of that offset, the trunk is continued onwards, at first in, and afterwards beneath the internal intercostal muscle as far as the side of the sternum, where it ends as the anterior cutaneous nerve of the thorax. *Branches* supply the intercostal muscles, and the triangularis sterni.

termination, and branches.

Intercostal arteries branch into two: The *aortic intercostal arteries* lie with the nerves between the strata of intercostal muscles, and nearer the upper than the lower rib bounding the intercostal space. About the mid point of the space (from before back) the artery bifurcates :—one branch follows the line of the upper rib, and the other descends to the lower rib ; both anastomose anteriorly with the intercostal offsets of the internal mammary artery.

offsets. A small *cutaneous offset* is distributed with the lateral cutaneous nerve of the thorax ; and other branches are furnished to the thoracic wall.

At this stage the thorax and back are dissected. *Directions.* The dissector of the upper limb waits now the appointed time for the examination of the thorax. But as soon as the body is turned he is to take his share in the dissection of the Back, and to proceed with the paragraphs marked for him in Chapter V.

After the Back is finished the limb is to be detached from the trunk by sawing the clavicle about the middle, and cutting through the soft parts connected with the scapula.

SECTION II.

SCAPULAR MUSCLES, VESSELS, NERVES, AND LIGAMENTS.

Position. *Position.* After the limb has been separated from the trunk it is to be placed with the subscapularis uppermost.

Dissection of muscles. *Dissection.* The different muscles that have been traced to the scapula in the dissection of the front of the thorax and the Back, are now to be cleaned, and to be followed to their insertion into the bone. A small part of each, about an inch in length, should be left for the purpose of ascertaining the osseous attachment.

Between the larger rhomboid muscle and the serratus magnus at the base of the scapula, run the posterior scapular artery and vein, whose ramifications are to be traced.

Muscles inserted To the borders and the angles of the scapula the following muscles are connected :—

into upper margin of the scapula, From the *upper margin* of the scapula arises one muscle, the omohyoid (fig. 73, E). At its origin that muscle is about half an inch wide ; it is attached to the edge of the bone behind the notch, and sometimes to the ligament which converts the notch into a foramen.

into lower margin; The *lower margin*, or costa, gives origin to the long head of the

triceps (fig. 79, A), and to some fibres of the teres major, G; these attachments will be ascertained in the progress of the dissection.

The *base* of the bone has many muscles inserted into it (fig. 74). Between the superior angle and the spine is the levator anguli scapulæ, H. Opposite the spine the rhomboideus minor, J, is fixed. And between the spine and the inferior angle the rhomboideus major, K, is attached: the upper fibres of this muscle end often in an aponeurotic arch, and are connected indirectly to the bone by means of an expansion from it. Internal to those muscles, and inserted into all the base of the scapula, is the serratus magnus muscle (fig. 73, D). into the base;

Fig. 73.*

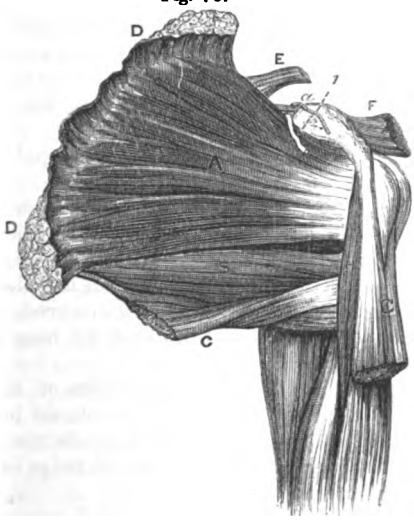

On the inner surface of the upper and lower *angles* of the scapula the fibres of the serratus magnus are collected. On the outer surface of the inferior angle lies the teres major (fig. 74, D) which will be subsequently seen. into the angles of the bone;

The insertion of the small pectoral muscle into the fore part of the upper surface of the *coracoid process* may be ascertained at this stage of the dissection (fig. 73, F). into coracoid process.

Dissection. By the separation of the serratus from the subscapularis a thin fascia comes into view, which belongs to the last muscle, and is fixed to the bone around its margins: after it has been observed, it may be removed. Dissection and fascia,

The subscapularis muscle is to be followed forwards to its insertion into the humerus. Next, the axillary vessels, and nerves, and the offsets of these to the muscles, should be well cleaned. of subscapularis.

The SUBSCAPULARIS MUSCLE (fig. 73, A) occupies the under surface of the scapula, and is concealed by that bone when the limb is in its natural position. The muscle *arises* from the concave surface on the ventral aspect of the scapula, except at the angles, and this attachment reaches forwards nearly to the neck; it is united also to Subscapularis fills the hollow of scapula;

* View of the subscapularis and the surrounding muscles. The other muscles fixed into the base of the scapula are shown in fig. 74. A. Subscapularis. B. Teres major. C. Latissimus dorsi. D. Serratus magnus. E. Omo-hyoideus. F. Pectoralis minor. G. Biceps. H. Coraco-brachialis. c. Supra-scapular artery. 1. Supra-scapular nerve passing through the notch.

is inserted into humerus.

the ridges of the bone by tendinous processes. Externally it is *inserted* by a tendon into the small tuberosity of the humerus, and by fleshy fibres into the neck for nearly an inch below that process.

Connections.

By one surface the muscle bounds the axilla, and is in contact with the axillary vessels and nerves and the serratus magnus. By the other, it rests against the scapula and the shoulder joint; and between its tendon and the root of the coracoid process is a bursa, which communicates generally with the synovial membrane of that joint. The lower border projects much beyond the scapula; it is contiguous to the teres major, the latissimus dorsi, and the long head of the triceps: along this border is the subscapular artery, which gives backwards its dorsal branch.

Use with arm loose

Action. It rotates in the hanging limb; and when the humerus is raised it depresses that bone.

and fixed.

If the humerus is fixed the subscapularis supports the shoulder joint with the other scapular muscles.

Dissection of the

Dissection. The subscapular muscle is to be separated from the scapula, but a thin layer of fibres, in which the vessels lie, is to be left on the bone; as it is raised its tendinous processes of origin, the connection between its tendon and the capsule of the shoulder joint, and the bursa, are to be observed. A small arterial anastomosis on the ventral surface of the bone is to be dissected out of the fleshy fibres.

small infrascapular artery.

The *infrascapular artery* ramifies on the ventral surface of the scapula, and is an offset of the dorsal branch of the subscapular vessel (p. 248): entering beneath the subscapularis muscle, it forms an anastomosis with small twigs of the supra and posterior scapular branches.

Position of limb.

Position. The examination of the muscles on the opposite surface of the scapula may be next undertaken. For this purpose the scapula is to be turned over; and a block, which is deep enough to make the shoulder prominent, is to be placed between that bone and the arm.

Dissection of the shoulder.

Dissection. The skin is to be removed from the prominence of the shoulder, by beginning at the anterior border of the deltoid muscle. After its removal some small cutaneous nerves are to be found in the fat:—the upper of these extend over the acromion; and another comes to the surface about half way down the posterior border of the deltoid muscle.

Cutaneous nerves.

Superficial nerves. Branches of nerves, *super-acromial*, descend to the surface of the shoulder from the cervical plexus (p. 57.). A *cutaneous branch* of the circumflex nerve (fig. 74, [2]) turns forwards with a small companion artery from beneath the posterior border of the deltoid, and supplies the integuments covering the lower two thirds of the muscle.

Dissection of deltoid muscle.

Dissection. The fat and fascia are now to be taken from the fleshy deltoid, its fibres being made tense at the same time. Beginning at the anterior edge of the muscle, the dissector is to carry the knife upwards and downwards along the fibres, in order that its coarse muscular fasciculi may be more easily cleaned. As the

posterior edge is approached, the cutaneous nerve and vessels escaping from beneath it, are to be dissected out.

At the same time the fascia may be removed from the back of the scapula, so as to denude the muscles there.

Deltoid muscle.

The DELTOID MUSCLE is triangular in form (fig. 74, F), with the base at the scapula and clavicle, and the apex at the humerus. It

Origin.

arises from nearly all the lower border of the spine of the scapula, from the anterior edge of the acromion, and from the outer half or third of the clavicle. Its fibres converge to a tendon which is

Insertion.

inserted into a triangular impression, two to three inches long and about one inch wide at the base, above the middle of the humerus on the outer surface.

Adjacent parts.

The anterior border is contiguous to the pectoralis major muscle and the cephalic vein ; and the posterior rests on the infraspinatus and triceps muscles. The origin of the muscle corresponds with the attachment of the trapezius to the bones of the shoulder ; the insertion is united with the tendon of the pectoralis major, and a fasciculus of the brachialis anticus is attached on each side of it.

Use on free and fixed limb.

Action. The whole muscle raises the humerus and abducts it from the trunk. The limb being raised, the anterior fibres will carry it forwards, and the posterior fibres will move it backwards.

When the humerus is fixed as in climbing, the muscle assists in supporting the weight of the body, and strengthening the shoulder joint.

Dissection to detach deltoid.

Dissection (fig. 74). The deltoid is to be divided near its origin, and is to be thrown down as much as the circumflex vessels and nerve beneath will permit. As the muscle is raised a large thick bursa between it and the head of the humerus comes into sight. The loose tissue and fat are to be taken away from the circumflex vessels and nerve ; and the size of the bursa having been looked to, the remains are to be removed. The insertion of the muscle should be examined.

Parts covered by the deltoid.

Parts covered by deltoid. The deltoid conceals the head and upper end of the humerus, and those parts of the dorsal scapular muscles which are fixed to the great tuberosity. A large bursa, sometimes divided into sacs, intervenes between the head of the humerus and the under surface of the deltoid muscle and the acromion process. Below the head of the bone are the circumflex vessels and nerve, and the upper part of the biceps muscle. In front of the humerus is the coracoid process with its muscles.

Dissection of posterior circumflex vessels, and anterior.

Dissection. By following back the posterior circumflex vessels and nerve through a space between the humerus and the long head of the triceps, G, their connection with the axillary trunks will be arrived at. In clearing the fat from the space a branch of the nerve to the teres minor muscle is to be sought close to the border of the scapula, where it is surrounded by dense fibrous tissue.

Arching outwards in front of the neck of the humerus, is the small anterior circumflex artery : this is to be cleaned.

Two circumflex arteries,

The *circumflex arteries* arise near the termination of the axillary

trunk (p. 248); they are two in number, and are named anterior and posterior from their position to the neck of the humerus.

anterior and posterior;

The *anterior branch* is a small artery, which courses beneath the coraco-brachialis and biceps muscles, and ascends in the bicipital groove to the articulation and the head of the humerus: it anastomoses with small offsets of the posterior circumflex.

The *posterior circumflex* artery (fig. 74, *a*), larger in size, winds backwards through a space between the humerus and the long head

Fig. 74.*

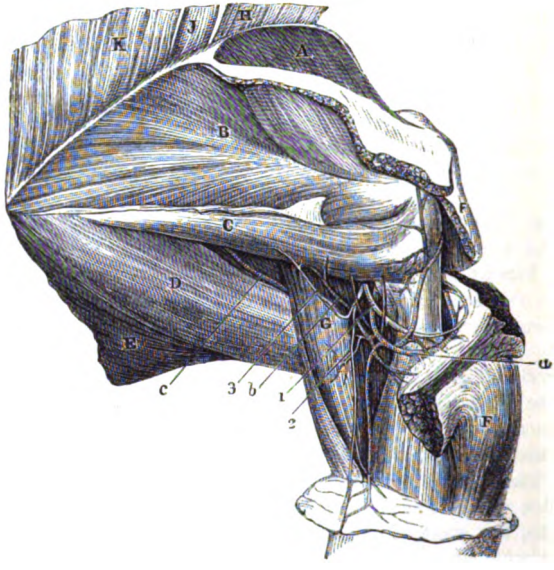

of the triceps, and is distributed chiefly to the deltoid muscle, in which it anastomoses with the acromial thoracic and upper profunda arteries.

its offsets.

Branches are given from it to the head of the humerus and the shoulder joint, and to anastomose with the anterior circumflex artery. It supplies branches likewise to the teres minor, the long head of the triceps, and the integuments.

One circumflex nerve;

The *circumflex nerve* (fig. 74, [1]) leaves the arm-pit with the posterior circumflex artery (p. 249), and bends round the neck of the humerus,

* View of the muscles of the dorsum of the scapula, and of the circumflex vessels and nerve. (Illustrations of Dissections.) *Muscles:* A. Supra-spinatus. B. Infra-spinatus. C. Teres minor. D. Teres major. E. Latissimus dorsi. F. Deltoid. G. Triceps (long head). H. Levator anguli scapulæ. J. Rhomboideus minor. K. Rhomboideus major. *Arteries:* *a*. Posterior circumflex artery. *b*. Branch to teres minor. *c*. Dorsal scapular branch of subscapular. *Nerves:* 1. Posterior circumflex. 2. Its cutaneous offset to the arm. 3. Branch to the teres minor muscle.

beneath the deltoid muscle in which it ends. Many and large branches enter the deltoid, and terminate in it; one or two filaments pierce the fibres and become cutaneous. ends in deltoid:

Branches. In the axilla it gives an *articular* filament to the under part of the shoulder-joint. Behind the humerus it furnishes an *offset* to the *teres minor* (3), which has a reddish gangliform swelling on it. And at the edge of the deltoid it gives origin to the *cutaneous nerve* (2) before noticed. branches: articular, to teres, cutaneous.

The INFRASPINATUS MUSCLE (fig. 74, B) occupies the infraspinal part of the scapula, and extends to the head of the humerus. The muscle *arises* from the infraspinal fossa, except at three spots, viz. the neck, and the lower angle and inferior border where the teres muscles are attached; it arises also from the lower side of the spinous process, and from the special fascia covering the surface. Its fibres converge to a tendon, which is *inserted* into the middle impression on the great tuberosity of the humerus, and joins the tendons of the supraspinatus and teres minor. Infraspinatus arises from fossa of that name; Insertion,

A part of the muscle is subcutaneous, and the fibres arising from the spine of the scapula overlay the tendon: the upper portion is concealed by the deltoid, and the lower end, by the latissimus dorsi. The lower border is parallel to the teres minor, with which it is sometimes united. The muscle lies on the scapula and the humero-scapular articulation, but between it and the joint is a small bursa. partly covered by deltoid. Other connections.

Action. With the humerus hanging it acts as a rotator outwards; and when the bone is raised it will move the same backwards in concert with the hinder part of the deltoid. Use.

The TERES MINOR (fig. 74, C) is a narrow fleshy slip, which is often united inseparably with the preceding muscle, along whose lower border it lies. It *arises* on the dorsum of the scapula from a special surface along the upper two thirds of the inferior costa of the bone, and from the investing fascia; and it is *inserted* by a tendon into the lowest of the three marks on the great tuberosity of the humerus, as well as by fleshy fibres into the humerus below that spot—about an inch altogether. Teres minor is on back of the scapula. Insertion.

This muscle is partly covered by the deltoid; it rests on the long head of the triceps and the shoulder joint. Underneath it the dorsal branch of the subscapular artery turns. Parts around it.

Action. The limb hanging, the muscle rotates it out and moves it back; the arm being raised the teres depresses the humerus. Use on arm,

In climbing it supports the joint like the preceding scapular muscles. on joint.

The TERES MAJOR muscle (fig. 74, D) is extended from the inferior angle of the scapula to the humerus. Its *origin* is from the rough dorsal surface of the bone at the inferior angle; from the inferior costa as far forwards as an inch from the long head of the triceps; and from the fascia covering the teres minor. The fibres end in a tendon which is *inserted* partly into, and partly behind the inner edge of the bicipital groove of the humerus. Teres majo Origin. Insertion.

This muscle assists in forming the posterior fold of the axilla; Adjacent muscles,

and is situate beneath the axillary vessels and nerves near the humerus (fig. 70). At its origin it is in contact with the latissimus dorsi. The upper border is contiguous to the subscapularis muscle, and the lower is received into a hollow formed by the fibres of the latissimus dorsi. At the humerus the tendon of the muscle is one inch and a half to two inches wide, and is placed behind that of the latissimus : the two are separated above by a bursa ; but they are united below, and an expansion is sent from them to the fascia of the arm. A second bursa lies between the tendon and the bone.

tendon and bursæ.

Use on swinging

Action. If the limb hangs it is carried back behind the trunk, and is rotated inwards by the muscle. The humerus being raised, the muscle depresses and abducts it.

and fixed limb.

With the limb fixed by the hand the teres will cause the lower angle of the scapula to move forwards.

Spaces between the teres :

Below the scapula (inferior costa), where the teres muscles separate from one another, is a triangular interval, which is bounded in front by the shaft of the humerus, and above and below by the teres muscles. This space is divided into two by the long head of the triceps. Through the anterior part, which is of a quadrilateral shape, the posterior circumflex vessels and the circumflex nerve pass : and opposite the posterior triangular space, the dorsal branch (*c*) of the subscapular artery bends backwards.

anterior and posterior.

Dissection

Dissection (fig. 75). In order that the acromion process may be sawn through to expose the supraspinatus muscle, the ligaments of the scapula and clavicle, which would be injured by such a proceeding, should be next dissected.

of ligaments of the clavicle.

A ligament (coraco-clavicular) ascends from the coracoid process to the under part of the clavicle : on removing the areolar tissue it will be seen to consist of two parts, anterior and posterior, differing in size, and in the direction of the fibres.

capsular ;

A capsular ligament, connecting the outer end of the clavicle with the acromion, will be recognised by taking away the fibres of the trapezius and deltoid muscles.

and of scapula.

Another strong band (coraco-acromial) passing transversely between the acromion and the coracoid process ; and a small fasciculus (posterior proper ligament), placed over the notch in the superior costa, are then to be defined.

Union of the clavicle and scapula.

LIGAMENTS OF THE CLAVICLE AND SCAPULA (fig. 75). The outer end of the clavicle is connected to the scapula by a distinct joint with the acromion, and by a strong ligament (coraco-clavicular) between it and the coracoid process.

Coraco-clavicular has

The *coraco-clavicular* ligament consists of two portions, each having a different direction and designation.

a conical

The posterior piece (1), called *conoid* from its shape, is fixed by its apex to the posterior and inner part of the coracoid process ; and by its base to the tubercle and the contiguous under surface of the clavicle, at the junction of the outer with the middle third of the bone.

and a square piece.

The anterior part (2), *trapezoid ligament*, is larger than the conoid

piece : it is connected inferiorly to the inner border of the caracoid process along the hinder half ; and superiorly to the line on the under surface of the clavicle which extends outwards from the tubercle before mentioned. The two pieces of the ligament are in apposition posteriorly, but are separated by an interval in front.

Use. Both pieces of the ligament support the scapula in a state of rest. They serve also to restrain the rotatory movements of

Use of ligament.

Fig. 75.*

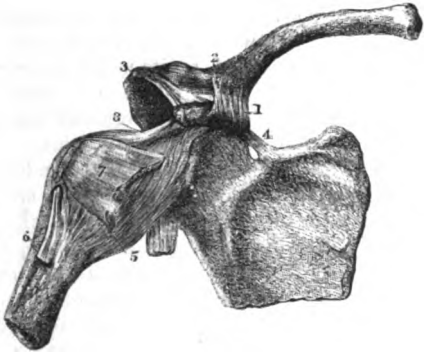

that bone ; thus when the acromion is rotated down, the motion is checked by the trapezoid band ; and when upwards, by the conoid piece.

Acromio-clavicular articulation. The articular surfaces of the clavicle and acromion process of the scapula are connected together by a *capsule* formed of strong fibres. Some of the fibres are thicker above and below, and are considered to constitute a *superior* and an *inferior* ligament.

Joint with acromion.

Capsule.

An *interarticular fibro-cartilage* generally exists at the upper part of the joint ; but sometimes it forms a complete interarticular septum. If the fibro-cartilage is perfect, there are two *synovial membranes* present in the joint ; if it is imperfect, there is only one. The joint should be opened to see the cartilage and the synovial membrane.

Fibro-cartilage, and synovial sac.

Movements. In this articulation there are limited fore and back, and up and down movements of the scapula.

Movements

Besides, there is a gliding movement of the acromion on the clavicle in rotation of the scapula. For instance, when the acromion is depressed, its articular surface moves from above down at the fore part of the joint, and from below up at the back. When

in rotation of scapula.

* Ligaments of the clavicle and scapula, and of the shoulder joint (altered from Bourgery and Jacob). 1. Conoid ligament. 2. Trapezoid ligament. 3. Anterior ligament of the scapula. 4. Posterior scapular ligament. 5. Capsule of the shoulder joint. 6. Tendon of the long head of the biceps entering the joint. 7. Tendon of the subscapularis muscle. 8. Coraco-humeral ligament.

the acromion is elevated the surface moves in exactly the opposite way.

Ligaments of scapula.

SCAPULAR LIGAMENTS. The *special ligaments* of the scapula are two in number, anterior and posterior, and extend from one point of the bone to another.

Posterior and

The *posterior* ligament (4) is a narrow fasciculus of fibres stretching across the notch in the upper costa of the scapula. By one end it is attached to the base of the coracoid process, and by the other to the costa behind the notch. It converts the notch into a foramen, through which the suprascapular nerve passes.

anterior;

The *anterior* or *coraco-acromial* ligament (3) is triangular in form, and extends transversely between the acromion and the coracoid process. Externally it is inserted by its point or apex into the tip of the acromion; and internally, where it is much wider, it is attached to all the outer border of the coracoid process, reaching backwards to the capsule of the shoulder joint. The ligament consists usually of two thickened bands, anterior and posterior, with a thin intervening part. It forms part of an arch above the shoulder joint, which stops the ascent of the head of the humerus.

this is formed of two pieces.

Use.

Dissection.

Dissection. To lay bare the supraspinatus muscle, the acromion process is to be sawn through, and to be turned aside with the outer end of the clavicle; but in a repetition of the dissection of the upper limb, the bone may be left uncut for the purpose of seeing the use of the coraco-acromial arch. A strong fascia covers the surface of the muscle; this is to be taken away after it has been observed.

Supraspinatus; origin

The SUPRASPINATUS MUSCLE (fig. 74, A) has the same form as the hollow of the bone it fills. It *arises* from the surface of the supraspinal fossa of the scapula, except from the cervical part; from the upper side of the spine of the bone; and from the fascia covering the surface. Its fibres end in a tendon, which crosses over the shoulder joint, and is *inserted* into the upper impression on the great tuberosity of the humerus.

is inserted into humerus.

Connections.

The muscle is concealed by the trapezius and the acromion process; and it rests upon the scapula, the shoulder joint, and the suprascapular vessels and nerve. Its tendon joins that of the infraspinatus at the attachment to the humerus.

Use.

Action. It comes into use with the deltoid in raising the limb, and supporting the joint.

Dissection of supra-scapular vessels.

Dissection (fig. 79). The vessels and nerves on the dorsum of the scapula can be traced by detaching from behind forwards the supra and infraspinatus muscles, so as to leave a thin layer of the fleshy fibres with the ramifying blood-vessels on the surface of the bone. In the supraspinal fossa are the suprascapular vessels and nerve, which are to be followed beneath the acromion to the infraspinal fossa; and entering the infraspinal fossa, beneath the teres minor muscle, is the dorsal branch of the subscapular artery. The anastomosis between those vessels should be pursued in the fleshy fibres and cleaned.

Supra-

The *suprascapular artery* (*a*) is derived from the subclavian

trunk, and is one of the branches of the thyroid axis (p. 70). After a short course in the neck it passes over the ligament at the superior costa, and crossing beneath the supraspinatus muscle, ends in the infraspinal fossa, where it gives offsets to the infraspinatus muscle and the scapula, and anastomoses with the dorsal branch of the subscapular, and the posterior scapular of the subclavian (p. 70). scapular artery ends in infraspinatus, and

Beneath the supraspinatus it furnishes a *supraspinal* branch for the supply of the muscle, the bone, and the shoulder joint. gives a supraspinal branch.

The companion *vein* of the suprascapular artery joins the external jugular vein. Vein.

The *suprascapular nerve* (1) is a branch of the brachial plexus (p. 73). When it reaches the costa of the scapula, it enters the supraspinal fossa beneath the posterior special ligament. In the fossa it supplies two branches to the supraspinatus; and it is continued beneath a fibrous band to the infraspinatus muscle, in which it ends. Suprascapular nerve, branches.

The nerve gives some *articular* filaments to the shoulder joint, and other offsets to the scapula. Articular

The *posterior scapular artery* runs along the base of the scapula beneath the rhomboid muscles, furnishing offsets to them and the surfaces of the bone. It is more fully noticed with the dissection of the Back (p. 387). Posterior scapular artery.

The *dorsal branch* of the *subscapular artery* (*b*, p. 248) turns below the inferior costa of the scapula, opposite the posterior of the two spaces between the teres muscles. Entering the infraspinal fossa beneath the teres minor, it supplies that muscle and the infraspinatus, and communicates with the suprascapular artery. This vessel sends a branch along the dorsum of the scapula between the teres muscles, towards the inferior angle of the bone. Dorsal branch of subscapular artery.

Section III.

THE FRONT OF THE ARM.

Position. For the dissection of the superficial vessels and nerves on the front of the arm the limb should lie flat on the table, with the front uppermost. Position

Dissection. The skin is to be raised from the fore and hinder surfaces of the arm and elbow joint. To reflect it, make one incision along the centre of the limb as far as two inches below the elbow; and at the termination, a second cut half round the forearm. Strip now the skin from the limb as low as the transverse incision, so that the fat which contains the cutaneous vessels and nerves may be denuded. Between the skin and the prominence of the olecranon a bursa may be seen. and incisions in the skin.

The cutaneous veins (fig. 76) may be sought first in the fat: they are very numerous below the bend of the elbow, as they issue from beneath the integument. One n the centre of the forearm is the median vein, which bifurcates rather below the elbow. External Seek superficial veins.

to this is a small vein (radial); and internal to it are the anterior and posterior ulnar veins, occupying the front and back of the forearm. At the elbow these veins are united into two; one (basilic) is to be followed along the inner side, and the other (cephalic) along the outer side of the arm.

Trace cutaneous nerves

The cutaneous nerves may be next traced out. Where they perforate the deep fascia they lie beneath the fat; and this layer must be scraped through to find them.

of outer side

On the outer side of the arm, about its middle, two external cutaneous branches of the musculo-spiral are to be sought. In the outer bicipital groove, in front of the elbow or rather below it, the cutaneous part of the musculo-cutaneous nerve will be recognised.

and inner side of the limb.

On the inner part of the limb the nerves to the surface are more numerous. Taking the basilic vein as a guide, the internal cutaneous nerve of the forearm will be found by its side, about the middle of the arm; and rather external to this nerve is a small cutaneous offset from it, which pierces the fascia higher up. Scrape through the fat behind the internal cutaneous, in the lower third of the arm, for the small nerve of Wrisberg; and in the upper third, follow the small nerves which have been already met with in the dissection of the axilla, viz., the intercosto-humeral, and the internal cutaneous of the musculo-spiral.

Superficial fat.

Superficial fascia. The subcutaneous fatty layer forms a continuous investment for the limb, but it is thicker in front of the elbow than in the other parts of the arm. In that spot it encloses the superficial vessels and lymphatics.

The cutaneous veins:

CUTANEOUS VEINS. The position and the connections of the superficial veins in front of the elbow are to be attentively noted by the dissector, because the operation of venesection is practised in one of them.

median vein

The *median vein* of the forearm (fig. 76,[2]) divides into two branches, internal and external, rather below the bend of the elbow; and at its point of division it is joined by an offset from a deep vein.

divides into two branches.

The internal branch (median basilic) crosses to the inner border of the biceps, and unites with the ulnar veins ([3]) to form the basilic vein of the inner side of the arm. The external branch (median cephalic) is usually longer than the other, and by its junction with the radial vein ([7]) gives rise to the cephalic vein of the arm.

The connections of the two veins into which the median bifurcates are described below:—

Position and connections of median cephalic,

The *median cephalic* vein (fig. 76) is directed obliquely, and lies over the hollow between the biceps and the outer mass of muscles of the forearm. Beneath it is the trunk of the musculo-cutaneous nerve; and over it some small offsets from that nerve are directed. This vein is altogether removed from the brachial artery, and is generally smaller than the median basilic vein. If opened with a lancet it does not generally yield much blood, in consequence of its position in a hollow between muscles rendering compression of it very uncertain and difficult.

and of the

The *median basilic* vein (fig. 76,[1]) is more horizontal in direction

than the preceding, and crosses the brachial artery. It is larger than the corresponding vein of the outer side of the arm, and is firmly supported by the underlying fascia,—the aponeurosis of the arm, strengthened by fibres from the biceps tendon, intervening between it and the brachial vessels. Branches of the internal cutaneous nerve lie beneath it, and some twigs of the same nerve are placed over it. median basilic vein.

Fig. 76.*

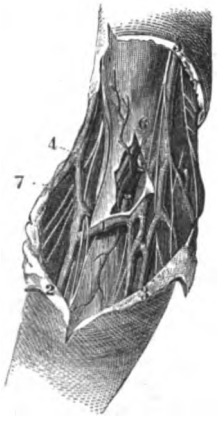

The median basilic is the vein on which the operation of blood-letting is commonly performed. It is selected in consequence of its usually larger size, and more superficial position, and of the ease with which it may be compressed ; but from its close proximity to the brachial vessels, the spot to be opened should not be immediately over the trunk of the artery. Venesection is practised in this branch.

The *basilic vein* (fig. 76,[5]), commencing as before said, ascends near the inner border of the biceps muscle to the middle of the arm, where it passes beneath the deep fascia, and is continuous with the axillary vein. In this course it lies to the inner side of the brachial artery. Basilic vein on inner side of the arm.

The *cephalic vein* (fig. 76, [2]), is derived chiefly from the external branch of the median, for the radial vein is oftentimes very small : it is continued to the shoulder along the outer side of the biceps, and sinks between the deltoid and pectoral muscles, near the clavicle, to open into the axillary vein. Cephalic vein at outer side.

The *superficial lymphatics* of the arm lie for the most part along the basilic vein, and enter into the glands of the axilla. A few lymphatics accompany the cephalic vein, and end as the others in the axillary glands. Superficial lymphatics.

One or more superficial lymphatic glands are commonly found near the inner condyle of the humerus. Glands.

Cutaneous Nerves. The superficial nerves of the arm appear on the inner and outer sides, and spread so as to cover the surface of the limb. With one exception (intercosto-humeral) all are derived from the brachial plexus, either as distinct branches, or as offsets of other nerves. On the outer side of the limb are branches of the musculo-spiral and musculo-cutaneous nerves. On the inner side are two internal cutaneous nerves, large and small, (from the plexus,) a third internal cutaneous from the musculo-spiral, and the intercosto-humeral nerve. The superficial nerves.

* Cutaneous veins and nerves at the bend of the elbow. (Quain's "Arteries.") —1. Median basilic vein. 2. Median vein of the forearm bifurcating. 3. Anterior ulnar veins. 4. Cephalic vein formed by radial from behind and the median cephalic in front. The musculo-cutaneous nerve is by the side of it. 5. Basilic vein, with the large internal cutaneous nerve by its side. 6. Brachial artery, with its companion veins (one cut). 7. Radial vein.

Two external cutaneous of musculo-spiral, upper, and lower.

EXTERNAL CUTANEOUS NERVES. The *external cutaneous branches of the musculo-spiral nerve* are two in number, and appear at the outer side of the limb about the middle. The *upper* small one turns forwards with the cephalic vein, and reaches the front of the elbow, supplying the anterior part of the arm. The *lower* and larger pierces the fascia somewhat farther down, and after supplying some cutaneous filaments, is continued to the forearm.

One of musculo-cutaneous.

The cutaneous part of the *musculo-cutaneous nerve* pierces the fascia in front of the elbow; it lies beneath the median cephalic vein, and divides into branches for the forearm.

Two internal cutaneous of brachial plexus:

INTERNAL CUTANEOUS NERVES. The *larger internal cutaneous nerve* perforates the fascia in two pieces, or as one trunk that divides almost directly into two :—Its external branch passes beneath the median basilic vein to the front of the forearm; and the internal winds over the inner condyle of the humerus to the back of the forearm.

A *cutaneous* offset of the nerve pierces the fascia near the axilla, and reaches as far, or nearly as far as the elbow : it supplies the integuments over the inner part of the biceps muscle.

large and small.

The *small internal cutaneous nerve* (Wrisberg) appears below the preceding, and extends to the interval between the olecranon and the inner condyle of the humerus, where it ends in filaments over the back of the olecranon. The nerve gives offsets to the lower third of the arm on the inner and posterior surfaces, and joins above the elbow the inner branch of the larger internal cutaneous nerve.

Cutaneous of musculo-spiral.

The *internal cutaneous branch* of the musculo-spiral nerve, becoming subcutaneous in the upper third, winds to the back of the arm, and reaches nearly as far as the olecranon.

Intercosto-humeral.

The *intercosto-humeral branch* of the second intercostal nerve (p. 238), perforates the fascia near the axilla, and ramifies in the inner side and posterior surface of the arm in the upper half. But the size and distribution of the nerve will depend upon the development of the small internal cutaneous and the offset of the musculo-spiral.

Deep fascia of the arm.

The *aponeurosis* of the arm is a white shining membrane which surrounds the limb, and sends inwards processes between the muscles. Over the biceps muscle it is thinner than elsewhere. At certain points it receives accessory fibres from the subjacent tendons :—thus in front of the elbow an offset from the tendon of the biceps joins it; and near the axilla the tendons of the pectoralis major, latissimus dorsi, and teres, send prolongations to it.

Disposition above and below;

At the upper part of the limb the fascia is continuous with that of the axilla, and is prolonged over the deltoid and pectoral muscles to the scapula, clavicle, and chest. Inferiorly it is continued to the forearm, and is connected to the prominences of bone around the elbow joint, especially to the condyloid ridges of the humerus, so as to give rise to the intermuscular septa of the arm.

forms intermuscular septa.

Directions to be observed.

Directions. As the back of the arm will not be dissected now, the skin may be replaced on it until the front has been examined.

And to keep in place the vessels and nerves at the upper part of the limb, these should be tied together with string in their natural position to one another, and fastened to the coracoid process.

Position of limb.

Position. The limb is still to lie on the back, but the scapula is to be raised by means of a small block; and the bladebone is to be fixed in such a position as to render tense the muscles. The inner surface of the arm is to be placed towards the dissector.

Dissection of muscles and vessels,

Dissection. The aponeurosis is to be reflected from the front of the arm by an incision along the centre, like that through the integuments; and it is to be removed on the outer side as far as the outer condyloid ridge of the humerus, but on the inner side rather farther back than the corresponding line, so as to lay bare part of the triceps muscle. In raising the fascia the knife must be carried in the direction of the fibres of the biceps muscle; and to prevent the displacement of the brachial artery and its nerves, fasten them here and there with stitches.

and elbow hollow.

In front of the elbow is a hollow containing the brachial vessels: the artery should be followed into it, to show its ending in the radial and ulnar trunks.

Position of the muscles of the arm.

MUSCLES ON THE FRONT OF THE ARM. There are only three muscles on the front of the arm. The one along the centre of the limb is the biceps; and that along its inner side, reaching about half way down, is the coraco-brachialis. The brachialis anticus lies beneath the biceps. Some muscles of the forearm are connected to the inner and outer condyles of the humerus, and to the ridge above the outer condyle.

Biceps has a short and long head.

Origin from the scapula.

The BICEPS MUSCLE (fig. 78, [B]) forms the prominence observable on the front of the arm. It is wider at the middle than at either end; and the upper end consists of two tendinous pieces of different lengths, which are attached to the scapula. The short head *arises* from the apex of the coracoid process in common with the coraco-brachialis muscle (fig. 73); and the long head is attached to the upper part of the glenoid cavity of the scapula, within the capsule of the shoulder joint (fig. 89). Muscular fibres spring from each tendinous head, and blend about the middle of the arm in a fleshy belly, which is somewhat flattened from before back. Inferiorly the biceps ends in a tendon, and is *inserted* into the tubercle of the radius.

Insertion into radius.

Parts covering

and beneath it.

Inner border is guide to the artery.

The muscle is superficial except at the extremities. At the upper part it is concealed by the pectoralis major and deltoid muscles; and at the lower end the tendon dips into the hollow in front of the elbow, having previously given an offset to the fascia of the arm. Beneath the biceps are the brachialis anticus muscle, the musculo-cutaneous nerve, and the upper part of the humerus. Its inner border is the guide to the brachial artery below the middle of the humerus, but above that spot the coraco-brachialis muscle intervenes between them. The connection of the long head of the biceps with the shoulder joint, and the insertion of the muscle into the radius, will be afterwards learnt.

Use on radius, and the trunk, on humerus.

Action. It bends the elbow-joint, and acts powerfully in supinating the radius. When the body is hanging by the hands it will apply the scapula firmly to the humerus, and will assist in raising the trunk.

With the arm hanging and the radius fixed, the long head will assist the abductors in removing the limb from the thorax; and after the limb is abducted, the short head will aid in restoring it to the pendent position.

Coraco-brachialis. Origin. Insertion.

The CORACO-BRACHIALIS (fig. 73, H) is roundish in form, and is named from its attachments. Its *origin* is fleshy from the tip of the coracoid process, and from the tendinous short head of the biceps. Its fibres become tendinous, and are *inserted*, below the level of the deltoid muscle, into the ridge on the inner side of the humerus: from the insertion an aponeurotic slip is continued upwards to the head of the humerus, and is joined by fleshy fibres.

Connections of surrounding parts.

Part of the muscle is beneath the pectoralis major (fig. 78), and forms a prominence in the axilla; but the rest is superficial, except at the insertion where it is covered by the brachial vessels and the median nerve. The coraco-brachialis conceals the subscapular muscle, the anterior circumflex vessels, and the tendons of the latissimus and teres. Along the inner border are the large artery and nerves of the limb. Perforating it is the musculo-cutaneous nerve.

Use on limb, hanging and fixed.

Action. The hanging limb is abducted to the thorax by this muscle; and the action is greater in proportion as the humerus is removed from the trunk.

The humerus being fixed, the muscle will bring down the scapula, and assist in keeping the articular surfaces of the shoulder joint in apposition.

Brachial artery extends to elbow.

The BRACHIAL ARTERY (fig. 77, 4) is a continuation of the axillary trunk, and supplies vessels to the upper limb. It begins at the lower border of the teres major muscle, and terminates rather below the bend of the elbow, or "opposite the neck of the radius" (Quain), in two branches—radial and ulnar, for the forearm.

Position to bone, and in the limb.

In the upper part of its course, the vessel is internal to the humerus, but afterwards in front of that bone; and its situation is indicated by the surface depression along the inner border of the biceps and coraco-brachialis muscles.

Connections with fasciæ and muscles,

In all its extent the brachial artery is superficial, being covered by the integuments and the deep fascia; but at the bend of the elbow it becomes deeper, and is crossed by the prolongation from the tendon of the biceps. Posteriorly the artery has the following muscular connections (fig. 78):—Whilst it is inside the humerus it is placed over the long head of the triceps, F, for two inches, but separated partly by the musculo-spiral nerve and profunda vessels; and over the inner head, G, of the same muscle for about an inch and a half. But when the vessel turns to the front of the bone, it lies on the insertion of the coraco-brachialis, C, and on the brachialis anticus, H. To the outer side are laid the coraco-brachialis and biceps muscles, C, and B, the latter overlapping it.

with veins,

Veins. Venæ comites lie on the sides of the artery (fig. 78, *d*),

encircling it with branches, and the median basilic vein crosses over it at the elbow. The basilic vein is near, and inside the artery above, but is superficial to the fascia in the lower half of the arm.

The *nerves* in relation with the artery are the following :—The internal cutaneous (2) is in contact with the vessel until it perforates the fascia about the middle of the arm. The ulnar nerve (4) lies to the inner side as far as the insertion of the coraco-brachialis muscle ; and the musculo-spiral (fig. 69, 4) is behind for a distance of two inches. The median nerve (1) is close to the vessel throughout, but alters its position in this way :—as low as the insertion of the coraco-brachialis it is placed on the outer side, but it then crosses obliquely either over or under the artery, and becomes internal about two inches above the elbow joint. and with four nerves.

Fig. 77.*

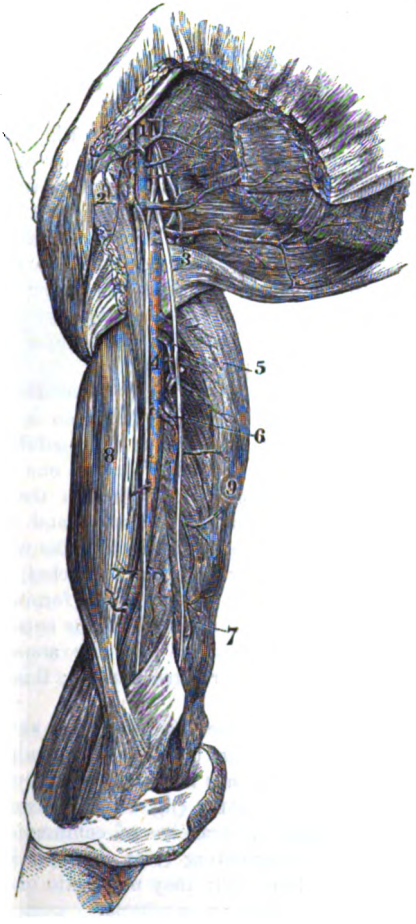

Peculiarities in position. The brachial trunk may leave the inner border of the biceps in the lower half of the arm, and course along the intermuscular septum, with or without the median nerve, to the inner condyle of the humerus. At this spot the vessel is directed to its ordinary position in front of the elbow, either through or beneath the fibres of the pronator teres, which has then a wide Deviation in position :

* Axillary and brachial arteries and their branches. (Quain's "Arteries.") —1. Axillary artery and branches : the small branch above the figure is the highest thoracic, and the larger branch close below, the acromial thoracic. 2. Long thoracic branch. 3. Subscapular branch. 4. Brachial artery and branches. 5. Superior profunda branch. 6. Inferior profunda branch. 7. Anastomotic branch. 8. Biceps muscle. 9. Triceps muscle. The median and ulnar nerves are shown in the arm ; the median is close to the brachial artery.

origin. In this unusual course the artery lies behind a projecting bony point of the humerus.

In muscular covering.

Muscular covering. In some bodies the humeral artery is covered by an additional slip of origin of the biceps, or of the brachialis anticus muscle. And sometimes a slip of the brachialis may conceal, in cases of high origin of the radial, the remainder of the arterial trunk continuing to the forearm.

Its branches are muscular;

Branches spring both externally and internally from the brachial artery (fig. 77). Those on the outer side, *muscular*, supply the coraco-brachialis, biceps, and brachialis anticus; those on the inner side are named superior, and inferior profunda, nutritious, and anastomotic.

superior profunda,

The *superior profunda* branch (5) is larger than the others, and leaves the artery near the lower border of the teres major; it winds backwards with the musculo-spiral nerve to the triceps muscle, and will be dissected with the back of the arm (p. 273).

inferior profunda,

The *inferior profunda* branch (6) arises opposite the coraco-brachialis muscle, and accompanies the ulnar nerve to the interval between the olecranon and the inner condyle of the humerus. There it anastomoses with the posterior ulnar recurrent and anastomotic branches, and supplies the triceps. It arises often in common with the superior profunda artery.

nutrient of the bone,

A *nutritious* artery of the bone shaft begins near the preceding branch, and enters the large aperture about the middle of the humerus; it is distributed to the osseous and medullary substance.

and anastomotic.

The *anastomotic* branch (7) arises one or two inches above the elbow, and courses inwards through the intermuscular septum to the hollow between the olecranon and the inner condyle of the humerus. Here the artery inosculates with the inferior profunda and posterior ulnar recurrent branches, and gives twigs to the triceps muscle: one of the offsets forms an arch across the back of the humerus with a branch of the superior profunda.

In front of the elbow joint the anastomotic branch sends an offset to the pronator teres muscle; this joins the anterior ulnar recurrent branch.

Aberrant branches.

Vasa aberrantia. Occasionally long slender vessels connect the brachial or the axillary trunk with the radial artery: this accessory vessel very rarely ends in the ulnar artery.

Veins end in the axillary.

The BRACHIAL VEINS (fig. 78, *d*) accompany the artery, one on each side, and have branches of communication across that vessel; they receive contributing veins corresponding with the branches of the arteries. Superiorly they unite into one, which joins the axillary vein near the subscapular muscle.

Nerves on front of arm.

NERVES OF THE ARM (fig. 78). The nerves on the front of the arm are derived from the terminal cords of the brachial plexus. Few of them furnish offsets above the elbow, as they are continued, for the most part without branching, to the forearm and the hand. The cutaneous branches of some of them have been already referred to (p. 265).

Median nerve with the artery,

The *median nerve* (1) arises from the brachial plexus by two roots, one from the outer, and the other from the inner cord (p. 249). Its

destination is to the palm of the hand; and it accompanies the brachial artery to the forearm. Beginning on the outer side of the artery, the nerve crosses over or under it about the middle of the arm, and is placed on the inner side a little above the elbow. It does not give any branch in the arm; but there may be a fasciculus connecting it with the musculo-cutaneous nerve. Its connections with muscles are the same as those of the artery.

has not any branch.

The *ulnar nerve* (4), derived from the inner cord of the brachial plexus, ends at the inner side of the hand. In the arm the nerve

Ulnar nerve

Fig. 78.*

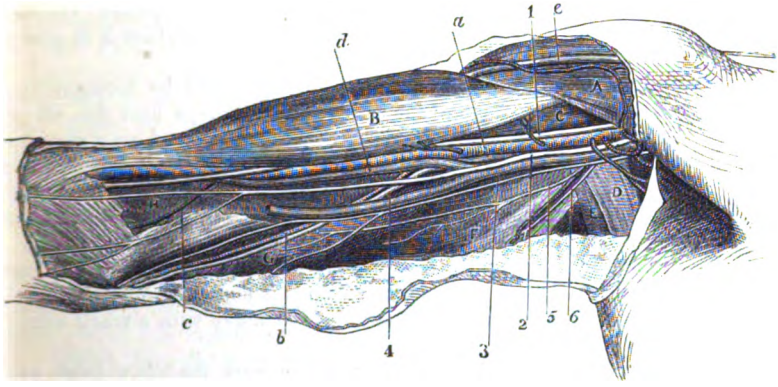

lies at first close to the inner side of the axillary, and then of the brachial artery as far as the insertion of the coraco-brachialis; leaving now the blood-vessel, it is directed inwards through the inner intermuscular septum to the interval between the olecranon and the inner condyle, being surrounded by the muscular fibres of the triceps. There is not any branch from the nerve till it reaches the elbow joint.

is without branch as far as the elbow.

The *internal cutaneous* (2) is a tegumentary nerve of the forearm, to which it is prolonged like the others. Arising from the inner cord of the plexus, it is at first superficial to the humeral artery as far as the middle of the arm, where it divides into two branches that perforate the investing fascia and reach the forearm (p. 266). Near the axilla it furnishes a small cutaneous offset to the integuments of the arm.

Internal cutaneous nerve beneath the fascia.

The *small internal cutaneous nerve* (3 nerve of Wrisberg) arises with the preceding. Concealed at first by the axillary vein, it is directed inwards beneath (but sometimes through) that vein, and

Nerve of Wrisberg partly

* Muscles, and deep vessels and nerves of the arm. (Illustrations of Dissections.) *Muscles:* A. Pectoralis major. B. Biceps. C. Coraco-brachialis. D. and E. Latissimus and teres. F. Long head of the triceps. G. Inner head of triceps. H. Brachialis anticus. *Nerves:* 1. Median. 2. Internal cutaneous. 3. Nerve of Wrisberg. 4. Ulnar. 5. Muscular to the triceps; and 6, internal cutaneous from the musculo-spiral.

beneath the fascia. joins with the intercosto-humeral nerve. Afterwards it lies along the inner part of the arm as far as the middle, where it perforates the fascia to end in the integument (p. 266).

Musculo-cutaneous nerve in the arm. The *musculo-cutaneous nerve* (nerv. perforans, Casserii), named from supplying muscles and integuments, ends on the surface of the fore-arm. It leaves the outer cord of the brachial plexus opposite the lower border of the pectoralis minor (fig. 70) and perforates directly the coraco-brachialis : it is then directed obliquely to the outer side of the limb between the biceps and brachialis anticus muscles. Near the elbow it becomes a cutaneous nerve of the forearm.

Its muscular branches. *Branches.* The nerve furnishes branches to the muscles in front of the humerus, viz., the coraco-brachialis as it passes through the fibres, and to the biceps and brachialis anticus where it is placed between them.

Dissection. *Dissection.* The brachialis anticus muscle will be brought into view by cutting through the tendon of the biceps near the elbow, and turning upwards this muscle. The fascia and areolar tissue should be taken from the fleshy fibres ; and the lateral extent of the muscle should be well defined on each side, so as to show that it reaches the intermuscular septum largely on the inner side, but only for a short distance above on the outer side.

Define brachialis.

Some care is required in detaching the brachialis externally from the muscles of the forearm, to which it is closely applied. As the muscles are separated the musculo-spiral nerve with a small artery comes into sight.

Brachialis anticus. The BRACHIALIS ANTICUS (fig. 78, H) covers the elbow-joint, and the lower half of the front of the humerus. It *arises* from the anterior surface of the humerus below the insertion of the deltoid muscle ; and from the intermuscular septa on the sides, viz., from all the inner, but from only the upper part of the outer (about one inch and a half). The fleshy fibres converge to a tendon, which is *inserted* into the impression on the front of the coronoid process of the ulna (p. 289).

Origin.

Insertion.

Connection of surfaces, of borders. This muscle is concealed by the biceps. On it lies the brachial artery, with the median, musculo-cutaneous, and musculo-spiral nerves. It covers the humerus and the articulation of the elbow. Its origin embraces by two pieces the attachment of the deltoid ; and its insertion is placed between two fleshy points of the flexor profundus digitorum. The inner border reaches the intermuscular septum in all its length ; but the outer is separated below from the external intermuscular septum by two muscles of the fore-arm (supinator longus and extensor carpi radialis longior), which extend upwards on the humerus.

Use, fore-arm free, and fixed. *Action.* The brachialis brings forwards the ulna towards the humerus, and bends the elbow-joint.

If the ulna is fixed, as in climbing with the hands above the head, the muscle bends the joint by raising the humerus.

BACK OF THE ARM.

Position. During the examination of the back of the arm, the limb is to be raised in a semiflexed position by means of a block beneath the elbow. The scapula is to be brought nearly in a line with the humerus, so as to tighten the muscular fibres; and it is to be fastened with hooks in that position. Position of the part.

Dissection (fig. 79). On the back of the arm there is one muscle, the triceps, with the musculo-spiral nerve and superior profunda vessels. The skin having been reflected already, the muscle will be laid bare readily, for it is covered only by fascia. To take away the fascia, carry an incision along the middle of the limb to a little below the elbow; and in reflecting it, the subaponeurotic loose tissue should be removed at the same time. How to lay bare the triceps,

Fig. 79.*

Separate the middle from the inner and outer heads of the muscle; and trace the musculo-spiral nerve and vessels beneath it. Define the outer head which reaches down to the spot at which the musculo-spiral nerve appears on the outer side. and separate pieces.

The TRICEPS MUSCLE (fig. 79,) is divided superiorly into three heads of origin, inner, outer, and middle: two of these are attached to the humerus, and one to the scapula. Triceps muscle has three heads.

The *middle* piece, or head, A, is the longest, and has a tendinous origin, about an inch wide, from the inferior costa of the scapula close to the glenoid cavity, where it is united with the capsule of the shoulder joint. Origin of middle head,

The *outer head*, B, is narrow and *arises* from the back of the of outer head,

* Dissection of the dorsal scapular vessels and nerve, and of the triceps muscle of the arm. *Muscles:* A. Long head of the triceps. B. Outer head, with a bit of whalebone beneath it to mark the extent of its attachment down the humerus. C. Inner head of the triceps. D. Anconeus. E. Supinator longus. F. Extensor carpi radialis longus. G. Teres major. H. Teres minor. I. Infra-spinatus, cut across. J. Supra-spinatus, cut through. *Arteries: a.* Supra-scapular. *b.* Dorsal scapular. *c.* Posterior circumflex. *Nerves:* 1. Supra-scapular. 2. Posterior circumflex.

and of inner head. humerus above the spiral groove, extending from the root of the large tuberosity to that groove. The *inner head*, C, fleshy and wide, *arises* from the posterior surface of the humerus below the spiral groove, reaching laterally to the intermuscular septa, and gradually tapering upwards as far as the insertion of the teres major (Theile).

Direction of the fibres. From the different heads the fibres are directed with varying degrees of inclination to a wide common tendon at the elbow.

Insertion. Inferiorly the muscle is *inserted* into the end of the olecranon process of the ulna, and gives an expansion to the aponeurosis of the forearm. Between the tip of the olecranon and the tendon is a small bursa.

Connections of the muscle. The triceps is superficial, except at the upper part where it is overlapped by the deltoid muscle. It lies on the humerus, and conceals the musculo-spiral nerve, the superior profunda vessels, and the articulation of the elbow. On the sides the muscle is united to the intermuscular septa; and the lower fibres are continuous externally with the anconeus—a muscle of the forearm.

Use when ulna free. *Action.* All the pieces of the triceps combining in their action will bring the ulna into a line with the humerus, and extend the elbow-joint. As the long head passes the shoulder it can depress the raised humerus, and adduct the bone to the thorax.

Two intermuscular septa. The *intermuscular septa* are fibrous processes continuous with the investing aponeurosis of the arm, which are fixed to the ridges leading to the condyles of the humerus: they intervene between the muscles on the front and back of the limb, and give attachment to fleshy fibres.

An inner and The *internal* is the strongest, and reaches as high as the coracobrachialis muscle, from which it receives some tendinous fibres. The brachialis anticus is attached to it in front, and the triceps behind; and the ulnar nerve, and the inferior profunda and anastomotic vessels pierce it.

outer. The *external* septum is thinner, and ceases at the deltoid muscle. Behind it is the triceps; and in front are the brachialis anticus, and the muscles of the forearm (supinator longus and extensor carpi radialis longior) arising above the condyle of the humerus: it is pierced by the musculo-spiral nerve and the accompanying vessels.

Dissection of vessels and nerve. *Dissection.* To follow the superior profunda vessels and the musculo-spiral nerve, the middle head of the triceps should be cut across over them, and the fatty tissue should be removed. The trunks of the artery and nerve are to be afterwards followed below the outer head of the triceps to the front of the humerus.

Trace branches. To trace out the branches of the nerve and artery, which descend to the olecranon and the anconeus muscle, the triceps is to be divided along the line of union of the outer with the middle head; and the veins are to be cut away.

Superior profunda artery lies behind the humerus. The *superior profunda* branch of the brachial artery (p. 270) turns to the back of the humerus between the inner and outer heads of the triceps; in this position it supplies branches to the triceps and deltoid muscles, and is continued onwards in the groove in the bone

to the outer part of the arm, where it divides into its terminal offsets :—One of these, which is very small, courses on the musculo-spiral nerve to the front of the elbow, anastomosing with the recurrent radial branch : whilst others continue along the intermuscular septum to the elbow, and join the radial and posterior interosseous recurrent branches.

Supplies triceps, and forms a circle around joint.

Branches. Most of the terminal offsets of the vessel descend to the olecranon, supplying the triceps, and communicate with the inferior profunda and anastomotic branches of the brachial artery (p. 270); and with the recurrent branches of the arteries of the forearm except the anterior ulnar. One slender twig accompanies a branch of the musculo-spiral nerve, and ends in the anconeus muscle below the outer condyle of the humerus.

Cutaneous offsets.

Two or more *cutaneous* offsets arise on the outer side of the arm, and accompany the superficial nerves.

Musculo-spiral nerve winds

The *musculo-spiral nerve* (fig. 70) is the largest trunk of the posterior cord of the brachial plexus (p. 249) and is continued along the back and outer part of the limb to the hand. In the arm the nerve winds with the profunda artery beneath the triceps muscle. At the outer aspect of the arm it is continued between the brachialis anticus and supinator longus muscles to the external condyle of the humerus, in front of which it divides into the radial and posterior interosseous nerves. The nerve gives muscular branches, and the following cutaneous offsets to the inner and outer sides of the limb.

to outer side of the arm.

Branches.

Internal cutaneous branch.

a. The *internal cutaneous* branch of the arm (fig. 78, [6]) is of small size, and arises in the axillary space in common with the branch to the inner head of the triceps ; it is directed across the posterior boundary of the axilla to the inner side of the arm, where it becomes cutaneous in the upper third, and is distributed as before said (p. 266).

Two external cutaneous.

b. The *external cutaneous* branches springing at the outer side of the limb are two in number : they are distributed in the integuments of the arm and forearm (p. 266).

Branches to the triceps,

c. The *muscular* branches to the triceps are numerous, and supply all three heads. One slender offset for the inner head, arises in common with the inner cutaneous branch, and lies close to the ulnar nerve till it enters the muscular fibres at the lower third of the arm. Another long and slender branch behind the humerus, appearing as if it ended in the triceps, can be followed downwards to the anconeus muscle.

and anconeus,

brachialis and muscles of forearm.

d. On the outer side of the limb the musculo-spiral nerve supplies the brachialis anticus in part, and two muscles of the forearm, viz. supinator longus and extensor carpi radialis longior.

Subanconeal slip.

Subanconeus muscle. A thin fleshy stratum of the under part of the triceps near the elbow has been so named. It is described as consisting of two fasciculi, inner and outer, which are attached above the fossa for the olecranon, and end in the synovial sac of the joint. A corresponding muscle is placed beneath the extensor of the knee joint.

Attachments.

Use. *Action.* It is said to raise the synovial membrane in extension of the joint.

Directions. *Directions.* As the dissection of the arm has been completed as far as the elbow, it will be advisable to keep moist the shoulder joint until it is examined with the other ligaments.

Section IV.

THE FRONT OF THE FOREARM.

Position of the limb. *Position.* The limb is to be placed with the palm of the hand uppermost; and the marking of the surface, and the projections of bone, are first to be noted.

Surface of the forearm. *Surface-marking.* On the anterior aspect of the forearm are two lateral depressions, corresponding with the position of the main vessels. The external is placed over the radial artery, and inclines towards the middle of the limb as it approaches the elbow. The internal groove is evident only beyond the middle of the forearm, and points out the place of the ulnar artery.

Bony projections. The bones (radius and ulna) are sufficiently near the surface to be traced in their whole length: each ends below in a point,—the styloid process; and that of the radius is the lowest. A transverse line of the wrist joint. line separates the forearm from the hand, and the articulation of the wrist is about an inch above it.

Surface of palm of the hand. On each side of the palm of the hand is a large projection; the external of these (thenar) is formed by muscles of the thumb, and the internal (hypo-thenar) by muscles of the little finger. Between the projections is the hollow of the palm, which is pointed towards the wrist. Two transverse lines are seen in the palm, but neither reaches completely across it: the anterior one will direct to the line of the articulations between the metacarpus and the phalanges, but is about a quarter of an inch behind the three inner joints when the fingers are extended.

Position of palmar arch. The superficial palmar arch of arteries reaches forwards a little way into the hollow of the hand, and its position may be marked by a line across the palm from the root of the thumb, when that digit is placed at a right angle to the hand.

Surface of the fingers. Transverse lines are seen on both aspects of the joints of the thumb and fingers. The lines on the palmar surface of the fingers may be used to detect the articulations of the phalanges. Thus the joint between the metacarpal phalanx and the next will be found Lines on the about a line in front of the chief transverse groove; whilst the articulation between the last two phalanges is situate about a line in front of the single mark.

Dissection to remove the skin. *Dissection.* With the limb lying flat on the table, an incision is to be carried through the skin along the middle of the front of the forearm, as far as an inch beyond the wrist; and at its termination a transverse one is to cross it. The skin is to be reflected carefully

from the front and back of the forearm, without injury to the numerous superficial vessels and nerves beneath; and it should be taken also from the back of the hand, by prolonging the ends of the transverse cut along each margin to a little beyond the knuckles. The whole of the fore finger should have the integument removed from it, in order that the nerves may be followed to the end.

Seek the superficial vessels and nerves in front,

The superficial vessels and nerves can be now traced in the fat; they have the following position, and most of them have been partly dissected:—Along the inner side, in front of the forearm with the ulnar veins, is the continuation of the internal cutaneous nerve; and near the wrist there is occasionally a small offset from the ulnar nerve. On the outer side with the radial vein is the superficial part of the musculo-cutaneous nerve.

Close to the hand, in the centre of the forearm, and inside the tendon of the flexor carpi radialis which can be rendered prominent by extending the wrist, the small palmar branch of the median nerve should be sought beneath the fat. On the ulnar artery, close inside the pisiform bone, a small palmar branch of the ulnar nerve is to be looked for.

behind,

At the back of the forearm the largest external cutaneous branch of the musculo-spiral nerve is to be traced onwards; and offsets are to be followed to this surface from the nerves in front.

and on the back of the hand.

On the posterior part of the hand is an arch of superficial veins. Winding back below the ulna is the dorsal branch of the ulnar nerve; and lying along the outer border of the hand is the radial nerve: these should be traced to the fingers.

Subcutaneous veins of the forearm are

CUTANEOUS VEINS. The superficial veins are named median, radial, and ulnar, from their position in the limb.

Arch on the hand;

Superficial arch on the back of the hand. This arch is more or less perfect, and receives the posterior superficial digital veins. At the sides the arch terminates in the radial and ulnar veins.

radial;

The *radial vein* begins in the outer end of the arch above mentioned, and in some small radicles at the back of the thumb. It is continued along the forearm, at first behind and then on the outer border as far as the elbow, where it gives rise to the cephalic vein by its union with the outer branch of the median vein (fig. 76, [7]).

ulnar: two sets,

The *ulnar veins* are anterior and posterior, and occupy the front and back of the limb:—

anterior

The *anterior* arises near the wrist by the junction of small roots from the hand, and runs on the inner part of the forearm to the elbow; here it unites with the inner branch of the median, and forms the basilic vein (fig. 76, [8]).

and posterior;

The *posterior* ulnar vein is situate on the back of the limb. It commences by the union of a branch, "vena salvatella," from the back of the little finger, with an offset of the venous arch; it is continued along the back of the forearm nearly to the elbow, and bends forwards to open into the anterior ulnar vein.

median.

The *median vein* takes origin near the wrist by small branches which are derived from the palmar surface of the hand; and it is directed along the centre of the forearm nearly to the elbow. Here

the vein divides into external and internal pieces (median basilic and median cephalic), which unite, as before seen (fig. 76, [2]), with radial and ulnar veins. At its point of bifurcation the median receives a communicating branch from a vein (vena comes) beneath the fascia.

Superficial nerves of forearm

CUTANEOUS NERVES. Some of the superficial nerves of the forearm are continued from the arm:—those on the inner side from the large internal cutaneous nerve; and those on the outer, from the two external cutaneous nerves of the musculo-spiral, and the musculo-cutaneous. On the forepart of the limb there is occasionally a small offset of the ulnar nerve near the wrist. On the

and back of hand are,

back of the hand is the termination of the radial nerve, together with a branch of the ulnar nerve.

internal cutaneous;

The *internal cutaneous nerve* (p. 271) is divided into two. The *anterior* branch extends on the front of the forearm as far as the wrist, and supplies the integuments on the inner half of the anterior surface. Near the wrist it communicates sometimes with a cutaneous offset from the ulnar nerve. The *posterior* branch continues along the back of the forearm (ulnar side) to rather below the middle.

external cutaneous;

The *cutaneous part* of the musculo-cutaneous nerve (p. 272) is prolonged on the radial border of the limb to the ball of the thumb, over which it terminates in cutaneous offsets. Near the wrist the nerve is placed over the radial artery, and some twigs pierce the fascia to ramify on the vessel, and supply the carpus. A little above the middle of the forearm the nerve sends backwards a branch to the posterior aspect, which reaches nearly to the wrist, and communicates with the radial, and the following cutaneous nerve.

external cutaneous of musculo-spiral.

The *external cutaneous branch* of the musculo-spiral nerve (p. 275) after passing the elbow, turns to the hinder part of the forearm, and reaches as far as the wrist. Near its termination it joins the preceding cutaneous nerve.

Ending of the radial nerve

The *radial nerve* ramifies in the integument of the back of the hand and some of the digits. It becomes cutaneous at the outer border of the forearm in the lower third, and after giving some filaments to the posterior aspect of the limb, divides into two branches:—

by external and

One (external) is joined by the musculo-cutaneous nerve, and is distributed on the radial border and the ball of the thumb.

internal branch,

The other branch (internal) supplies the remaining side of the thumb, both sides of the next two digits, and half the ring finger; so that the radial nerve distributes the same number of digital branches to the dorsum as the median nerve furnishes to the palmar

which supply some digits.

surface. This portion of the radial nerve communicates with the musculo-cutaneous and ulnar nerves; and the offset to the contiguous sides of the ring and middle fingers is joined by a twig from the dorsal branch of the ulnar nerve.

Termination.

On the side of the fingers each of these dorsal branches is united with an offset from the digital nerve on the palmar surface.

Branch of ulnar nerve to back of

The *dorsal branch* of the *ulnar nerve* gives offsets to the rest of the fingers and the back of the hand. Appearing by the styloid

process of the ulna, it joins the radial nerve in an arch across the back of the hand, and is distributed to both sides of the little finger, and to the ulnar side of the ring finger: it communicates with the part of the radial nerve supplying the space between the ring and middle fingers. The ulnar nerve furnishes branches to the same digits on the palmar surface. hand and some fingers.

The *aponeurosis* of the forearm is continuous with a similar investment of the arm. It is of a pearly white colour, and is formed of fibres which cross obliquely: it furnishes sheaths to the muscles, and is thicker behind than before. Deep fascia of the forearm.

Near the elbow it is stronger than towards the hand; at that spot it receives fibres from the tendons of the biceps and brachialis anticus, and gives origin to the muscles attached to the inner condyle of the humerus. On the back of the limb the aponeurosis is connected to the margins of the ulna, so as to leave the upper part of the bone subcutaneous; and it is joined by fibres from the tendon of the triceps. In front. On the back of the limb.

Horizontal processes are sent downwards from the aponeurosis to separate the superficial and deep layers of muscles, both on the front and back of the forearm; and longitudinal white bands indicate the position of the intermuscular processes, which isolate one muscle from another, and give origin to the muscular fibres. Intermuscular pieces.

At the wrist the fascia joins the anterior annular ligament; and near that band the tendon of the palmaris longus pierces it, and receives a sheath from it. Close to the pisiform bone there is an aperture through which the ulnar vessels and nerve enter the fat of the hand. Behind the wrist it is thickened by transverse fibres, giving rise to the posterior annular ligament; but on the back of the hand and fingers the fascia becomes very thin. At the wrist; posterior annular ligament.

Dissection. The skin is to be replaced on the back of the forearm and hand, in order that the denuded parts may not become dry. Beginning the dissection on the anterior surface of the limb, let the student divide the aponeurosis as far as the wrist, and take it away with the cutaneous vessels and nerves, except the small palmar cutaneous offsets of the median and ulnar nerves near the wrist. In cleaning the muscles it will be impossible to remove the aponeurosis from them at the upper part of the forearm without detaching muscular fibres. Take away fascia, nerves, and veins.

In front of the elbow is the hollow, already partly dissected, between the two masses of muscles arising from the inner and outer sides of the humerus. The space should be carefully cleaned, so as to display the brachial and forearm vessels, the median nerve and branches, the musculo-spiral nerve, and the recurrent radial and ulnar arteries. Clean out hollow of elbow.

In the lower half of the forearm a large artery, radial, is to be laid bare along the radial border; and at the ulnar side, close to the annular-ligament, the trunk of the ulnar artery will be recognised, as it becomes superficial. These vessels and their branches should be carefully cleaned; but the collateral muscles should be fixed with stitches to prevent their displacement.

Define anterior annular ligament.

The anterior annular ligament of the wrist, which arches over the tendons passing to the hand, is next to be defined. This strong band is at some depth from the surface; and whilst the student removes the fibrous tissue superficial to it, he must take care of the small branches of the median and ulnar nerves to the palm of the hand. The ulnar vessels and nerve pass over the ligament, and will serve as a guide to its depth.

Hollow in front of the elbow.

Hollow in front of the elbow (fig. 80). This hollow corresponds with the popliteal space at the knee, and is situate between the inner and the outer muscles of the forearm. The interval is somewhat triangular in shape, and the wider part is towards the humerus. It

Boundaries.

is bounded on the outer side by the supinator longus muscle, and on the inner side by the pronator teres. The aponeurosis of the limb is stretched over the space; and the bones, covered by the brachialis anticus and supinator brevis, form the deep boundary.

Contents of the space

Contents. In the hollow are lodged the termination of the brachial artery with its veins, and the median nerve; the musculo-spiral nerve; the tendon of the biceps muscle; and small recurrent vessels, with much fat and a few glands.

and their position to one another.

These several parts have the following relative position:—The tendon of the biceps is directed towards the outer boundary to reach the radius; on the outer side, concealed by the supinator longus muscle, is the musculo-spiral nerve. Nearly in the centre of the space are the brachial artery and veins and the median nerve, the nerve being internal; but as the artery is inclined to the outer side of the limb, they soon become distant from one another about half an inch. The brachial artery divides here into two trunks—radial and ulnar; and the recurrent radial and ulnar branches appear in the space—the first on the outer, and the other on the inner side.

Lymphatic glands.

Two or three lymphatic glands lie on the sides of the artery, and one below its point of splitting.

MUSCLES ON THE FRONT OF THE FOREARM (fig. 80). The muscles on the front of the forearm are divided iuto a superficial and a deep layer.

Superficial layer has five muscles.

In the superficial layer there are five muscles, which are fixed to the inner condyle of the humerus, mostly by a common tendon, and lie in the undermentioned order from the middle to the inner side of the limb:—pronator radii teres, flexor carpi radialis, palmaris longus, flexor carpi ulnaris; and deeper and larger than any of these is the flexor sublimis digitorum.

The deep layer will be met with in a subsequent dissection (p. 287).

Pronator teres.

Origin.

The PRONATOR RADII TERES (fig. 80,[3]) *arises* from the inner condyle of the humerus by the common tendon; from the ridge above the condyle by fleshy fibres; from the inner edge of the coronoid process by a second tendinous slip; and from the fascia, and the

Insertion.

septum between it and the next muscle. It is *inserted* by a flat tendon into an impression, an inch in length, on the middle of the outer surface of the radius.

Connections.

The muscle is superficial except at the insertion, where it is

covered by the radial artery, and some of the outer set of muscles, viz. supinator longus, and radial extensors of the wrist. The pronator forms the inner boundary of the triangular space in front of the elbow; and its inner border touches the flexor carpi radialis. By gently separating the muscle from the rest, it will be found to lie on the brachialis anticus, the flexor sublimis digitorum, and the ulnar artery and the median nerve: the second small head of origin is directed inwards between that artery and nerve.

Action. The pronator assists in bringing forwards the radius over the ulna, so as to pronate the hand. When the radius is fixed the muscle raises that bone towards the humerus, bending the elbow-joint.

The FLEXOR CARPI RADIALIS (fig. 80,[4]) takes its *origin* from the common tendon, from the aponeurosis of the limb, and from the intermuscular septum on each side. The tendon of the muscle, becoming free from fleshy fibres about the middle of the forearm, passes through a groove in the os trapezium, outside the anterior annular ligament, to be *inserted* mainly into the base of the metacarpal bone of the index finger, and by a slip into that of the middle finger.

The muscle rests chiefly on the flexor sublimis digitorum; but near the wrist it lies over the flexor longus pollicis,—a muscle of the deep layer. As low as the middle of the forearm the muscle corresponds externally with the pronator teres, and below that with the radial artery to which its tendon is taken as the guide. The ulnar border is in contact at first with the palmaris longus muscle, and for about two inches above the wrist, with the median nerve.*

Action. The hand being free the muscle flexes first the wrist joint, inclining the hand somewhat to the radial side; and will assist in bringing

Fig. 80.†

Use on radius and elbow.

Radial flexor of the wrist.

The muscle is superficial;

is the guide to radial artery.

Use on wrist and radius.

* In the body of a woman which was well developed, the muscle was absent on both sides.

† Superficial view of the forearm (Quain's Arteries). 1. Radial artery with its nerve outside. 2. Ulnar artery and nerve where they are superficial. 3. Pronator teres. 4. Flexor carpi radialis. 5. Palmaris longus. 6. Flexor sublimis. 7. Flexor carpi ulnaris. 8. Supinator longus. 9. Biceps.

forwards the lower end of the radius in pronation. Still continuing to contract, it bends the elbow.

Long palmar muscle

The PALMARIS LONGUS (fig. 80, [5]) is often absent: or it may present great irregularity in the proportion between the fleshy and tendinous parts. Its *origin* is connected, like that of the preceding muscle, to the common tendon, the fascia, and the intermuscular septa. Its

lies over annular ligament and joins the fascia of palm.

long thin tendon is continued along the centre of the forearm; and piercing the aponeurosis, it passes over the annular ligament to end in the palmar fascia, and to join by a tendinous slip the short muscles of the thumb.

The palmaris is situate between the flexor carpi radialis and ulnaris, and rests on the flexor sublimis digitorum.

Use.

Action. Rendering tense the palmar fascia, the palmaris will afterwards bend the wrist and elbow, like the other muscles of the superficial layer.

Flexor carpi ulnaris.

The FLEXOR CARPI ULNARIS (fig. 80, [7]) has an aponeurotic *origin*

Origin.

from the inner condyle of the humerus; from the inner side of the olecranon; and from the ridge of the ulna between the internal and posterior surfaces for three fourths of the length. Most of the fibres are continued vertically downwards, but others obliquely forwards to a tendon on the anterior aspect of the muscle in the

Insertion into pisiform bone.

lower half, some joining it as low as the wrist; and the tendon is *inserted* into the pisiform bone,—an offset being sent to the muscles of the little finger.

Adjacent parts.

One surface of the muscle is in contact with the fascia; and its tendon, which can be felt readily through the skin, may be taken as the guide to the ulnar artery. To its radial side are the palmaris and flexor digitorum sublimis muscles. When the attachment to the inner condyle has been divided, the muscle will be seen to conceal the flexor digitorum sublimis and flexor profundus, the ulnar nerve, and the ulnar vessels; between the attachments to the condyle and the olecranon the ulnar nerve enters the forearm.

Use.

Action. The wrist is bent, and the hand is drawn inwards by the contraction of the muscle.

Course and extent of the radial artery.

The RADIAL ARTERY (fig. 80, [1]) is one of the vessels derived from the bifurcation of the brachial trunk; and its destination is the palm of the hand. It is placed first along the outer side of the forearm as far as the end of the radius; next it winds backwards below the extremity of that bone: and it enters finally the palm of the hand through the first interosseous space. In consequence of this circuitous course the artery will be found in three different dissections, viz. the front of the forearm, the back of the wrist, and the palm of the hand.

Situation in the forearm.

In the front of the forearm. In this region of the limb the position of the artery will be marked, on the surface, by a line from the centre of the hollow of the elbow to the fore part of the styloid process of the radius. At first it lies on the inner side of the radius, but afterwards over that bone. This vessel is smaller than the ulnar artery, though it appears in direction to be the continuation of the brachial trunk; it is partly deep and partly superficial and

where it is more superficial in the lower half, it can be felt beating as the pulse near the wrist during life.

Connections in upper half, with muscles,

In its *upper half* the vessel is placed beneath the supinator longus (2); and rests successively on the following muscles, the fleshy supinator brevis, the pronator teres (3), part of the thin origin of the flexor sublimis (6), and sometimes on the biceps tendon (9).

veins,

Veins. Venæ comites lie on the sides, with cross branches over the artery.

and nerve.

Nerve. The radial nerve is parallel to, and outside it, but separated by a slight interval.

In lower half with muscles,

In its *lower half* the artery with its venæ comites is superficial, being covered only by the teguments and the deep fascia. Here it is placed in a hollow between the tendons of the supinator longus (8) and flexor carpi radialis (4). It lies from above down on the origin of the flexor sublimis, on two other muscles of the deep layer, viz. flexor pollicis longus and pronator quadratus, and lastly on the end of the radius.

nerve.

Nerves. The radial nerve is still on the outer side until it passes backwards beneath the tendon of the supinator longus, and becomes cutaneous. Superficial to the lower end are the ramifications of the musculo-cutaneous nerve, some of which reach the vessels (p. 278).

Branches,

Branches. The radial artery furnishes many unnamed muscular and nutrient offsets to the surrounding parts; and three named branches, viz. recurrent radial, superficial volar, and anterior carpal.

radial recurrent,

The *radial recurrent* is the first branch, and supplies the muscles on the outer side of the limb. Its course is almost transverse to the supinator longus, beneath which it terminates in that muscle and the two radial extensors of the wrist. One offset ascends beneath the supinator, and anastomoses with the superior profunda branch of the brachial artery.

superficial volar.

The *superficial volar* branch (fig. 83, *c*) arises usually near the lower end of the radius. It is directed towards the palm of the hand, across or through the mass of muscles in the ball of the thumb, and it either ends in those muscles, or joins the superficial palmar arch.

anterior carpal.

The *anterior carpal* branch is very inconsiderable in size, and will be seen in the examination of the deep layer of muscles. Arising rather above the end of the radius, it passes transversely at the lower border of the pronator quadratus, and anastomoses with a similar branch from the ulnar artery: from the arch thus formed, offsets are given to the carpus.

Variations of the radial.

Peculiarities of the radial artery. When the radial arises high in the arm, its course is close to the brachial artery, along the edge of the biceps muscle; and in passing the bend of the elbow it may be occasionally subcutaneous, viz., above the deep fascia, and be liable to injury in venesection. In the forearm it may be likewise subcutaneous, and superficial to the supinator longus muscle.

Dissection of flexor sublimis.

Dissection. To bring into view the flexor sublimis digitorum, the flexor carpi radialis and palmaris longus must be cut through near

the inner condyle of the humerus, and turned to one side. Small branches of the ulnar artery and median nerve may be seen entering the under surfaces of those muscles. For the present, the pronator teres may be left uncut.

Superficial flexor of fingers. Origin.

The FLEXOR DIGITORUM SUBLIMIS vel PERFORATUS (fig. 80, [6]) is the largest of the muscles of the superficial layer, and is named from its position to another flexor in the deep layer. It *arises* from the inner condyle of the humerus and the internal lateral ligament, and from the intermuscular septa in common with other muscles: it takes origin in addition from the bones of the forearm, viz. from the inner edge of the coronoid process of the ulna; from the oblique line below the radial tubercle; and from the anterior margin of the radius as far as, or one or two inches below the insertion of the pronator teres. Rather below the middle of the forearm the muscle ends in four tendons, which are continued beneath the annular liga-

Insertion.

ment and across the hand, to be *inserted* into the middle phalanges of the fingers, after being perforated by the tendons of the deep flexor.

Connections with parts around.

The flexor sublimis is concealed by the other muscles of the superficial layer; and the radial vessels lie on the attachment to the radius. Along the inner border is the flexor carpi ulnaris, with the ulnar vessels and nerve. The tendons of the muscle are arranged in pairs before they pass beneath the annular ligament of the wrist;—the middle and ring finger tendons being anterior, and those of the index and little finger posterior in position. On dividing the condyloid and coronoid attachments, the muscle will be seen to cover two flexors of the deep layer (flexor digitorum profundus and flexor pollicis), the median nerve, and the upper part of the ulnar artery.

Use on fingers,

Action. This flexor bends primarily the middle joint of each finger; and is then able to bring the nearest phalanx towards the palm in consequence of being bound thereto by a sheath. But when the nearest phalanx is fixed by the extensor of the fingers, it remains straight whilst the superficial flexor moves the second phalanx.

on elbow and wrist.

After the fingers are bent the muscle will help in flexing the wrist and elbow joints.

Ulnar artery ends in palm of hand.

The ULNAR ARTERY (fig. 81, [G]) is the larger of the two branches coming from the bifurcation of the brachial trunk; and is directed along the inner side of the limb to the palm of the hand, where it forms the superficial palmar arch, and joins offsets of the radial artery. In the forearm the vessel has an arched direction; and its depth from the surface varies in the first and last parts of its course.

Course in upper half.

In the *upper half* the artery is inclined obliquely inwards from the centre of the elbow to the inner side of the limb, midway between

Connections with muscles.

the elbow and wrist. It courses between the superficial and deep layers of muscles, being covered by the pronator teres, flexor carpi radialis, palmaris longus, and flexor sublimis. Beneath it lie the brachialis anticus, for a short distance, and the flexor profundus, c.

Veins. Two companion veins are situate on the sides of the artery, and join freely over it. Position of veins

Nerves. The median nerve (1) lies to the inner side of the vessel for about an inch, but then crosses over it to gain the outer side. About the middle of the forearm the ulnar nerve (4) approaches the artery and continues thence on the inner side. and nerves.

In the *lower half* it has a straight course to the pisiform bone, and is covered by the teguments and fascia, and the flexor carpi ulnaris as far as the wrist. To the outer side are the tendons of the flexor sublimis. Beneath it is the flexor profundus, C.

Fig. 81.*

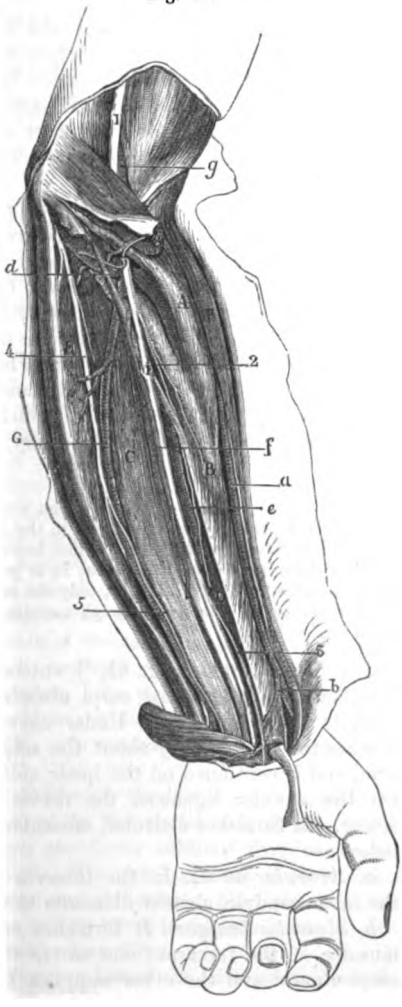

Lower half

in relation with muscles,

veins,

nerves.

Position on the annular ligament.

Veins. Two companion veins accompany the artery, as in the upper part, and are united across it at intervals.

Nerves. The ulnar nerve (4) lies close to, and on the inner side of the vessels; and a small branch (5), sending twigs around the artery, courses to the palm of the hand.

On the *annular ligament* of the wrist the artery has passed through the fascia and lies close to the pisiform bone. The ulnar nerve, with its palmar branch, still accompanies the vessel on the inner side.

Branches. The greater number of the collateral offsets of the artery are distributed to the muscles. But the named branches are the following:— Its branches are

* Dissection of the deep layer of muscles of the forearm, and of the vessels and nerves between the two layers of muscles of the forearm. (Illustrations of Dissections.) *Muscles:* A. Pronator teres. B. Flexor longus pollicis. C. Flexor digitorum perforans. D. Pronator quadratus. E. Flexor carpi

anterior and

a. The *anterior ulnar recurrent* branch (*d*) arises generally in common with the next, and, ascending on the brachialis anticus muscle, inosculates with the small anastomotic artery beneath the pronator radii teres. It gives offsets to the contiguous muscles.

posterior recurrent,

b. The *posterior ulnar recurrent* branch (*d*), of larger size than the anterior, is inclined beneath the flexor sublimis muscle to the interval between the inner condyle and the olecranon. There it passes with the ulnar nerve between the attachments of the flexor carpi ulnaris, and joins the ramifications of the inferior profunda and anastomotic arteries on the inner side of the elbow joint. Some of its offsets enter the muscles, and others supply the articulation and the ulnar nerve.

interosseous,

c. The *interosseous* branch is a short thick trunk, about an inch long, which is directed backwards towards the interosseous membrane, and divides into anterior and posterior interosseous: these branches will be afterwards followed (p. 288).

metacarpal,

d. The *metacarpal* branch arises from the artery near the lower end of the ulna, and runs along the metacarpal bone of the little finger, of which it is the inner dorsal branch.

and carpal.

e. The *carpal* branches (anterior and posterior) ramify on the front and back of the carpus, on which they anastomose with corresponding offsets of the radial artery, and from arches across the wrist.

The origin and course may vary.

Peculiarities of the ulnar artery. The *origin* of the artery may be transferred to any point of the main vessel in the arm or axilla. Once the origin was found between two and three inches below the elbow. (Quain.)

When it begins higher than usual it is generally superficial to the flexor muscles at the bend of the elbow, only one exception, Quain, but beneath the aponeurosis of the forearm; though sometimes it is subcutaneous with the superficial veins.

Ulnar nerve in the forearm.

The ULNAR NERVE (fig. 81, [4]) enters the forearm between the attachments of the flexor carpi ulnaris to the olecranon and inner condyle of the humerus. Under cover of that muscle the nerve reaches the ulnar artery about the middle (in length) of the forearm, and is continued on the inner side of the vessel to the hand. On the annular ligament the nerve is rather deeper than the artery. It furnishes articular, muscular, and cutaneous branches as below:—

Its branches are

to elbow joint,

a. Articular nerves. In the interval between the olecranon and the inner condyle, slender filaments to the joint arise.

to two muscles of forearm,

b. Muscular branches. It furnishes offsets near the elbow to two muscles of the forearm; one enters the upper part of the flexor carpi ulnaris, and the other supplies the inner half of the flexor profundus digitorum.

cutaneous

c. Cutaneous nerve of the forearm and hand. About the middle of

ulnaris. *Arteries:* *a.* Radial trunk. *b.* Cutaneous branch of it to the palm of the hand. *c.* Ulnar trunk. *d.* Its recurrent branch. *f.* Branch with the median nerve. *e.* Anterior interosseous. *g.* Brachial trunk. *Nerves:* 1. Median. 2. Anterior interosseous. 3. Cutaneous palmar branch. 4. Ulnar trunk. 5. Cutaneous palmar branch of ulnar.

the forearm arises a small palmar branch ([b]), which courses on the ulnar artery, sending twigs around that vessel, to end in the integuments of the palm of the hand: sometimes a cutaneous offset perforates the aponeurosis near the wrist, and joins the internal cutaneous nerve.

branch of palm of hand,

d. The *dorsal cutaneous nerve of the hand* arises about two inches above the end of the ulna, and passes obliquely backwards beneath the flexor carpi ulnaris: perforating the aponeurosis it is lost on the back of the hand and fingers (p. 278).

cutaneous nerve of back of hand.

The MEDIAN NERVE (fig. 81, [1]) leaves the hollow of the elbow between the heads of origin of the pronator teres, and takes the middle line of the limb to the hand. It is placed beneath the flexor sublimis as low as two inches from the annular ligament, where it becomes superficial along the outer border of the tendons of that muscle. Lastly the nerve passes beneath the annular ligament to the palm of the hand. The nerve supplies the muscles on the front of the forearm, and furnishes a cutaneous offset to the hand.

Median nerve lies between the two layers of muscles.

Muscular offsets leave the trunk of the nerve near the elbow, and are distributed to all the muscles of the superficial layer except the flexor carpi ulnaris; in addition, the nerve supplies the deep layer through the interosseous branch (p. 289), except the inner half of the flexor profundus digitorum.

Supplies the front muscles, except one and a half.

The *cutaneous palmar branch* ([3]) arises in the lower fourth of the forearm; it pierces the fascia near the annular ligament, and crosses over that ligament to reach the palm of the hand.

A cutaneous branch to palm of hand.

The RADIAL NERVE is the smaller of the two branches into which the musculo-spiral divides at the elbow. This nerve is placed along the outer border of the limb, under cover of the supinator longus (fig. 80), and on the outer side of the radial artery till within three inches of the wrist, where it becomes cutaneous at the posterior border of the supinator tendon. On the surface of the limb it divides into two branches, which are distributed on the dorsum of the hand, and digits (p. 278). No muscular offset is furnished by the nerve.

Radial nerve in the forearm, ends on back of the hand.

Dissection (fig. 81). To examine the deep layer of muscles it will be necessary to draw well over to the radial side of the forearm the pronator teres; to detach the flexor sublimis from the radius, and to remove its fleshy part. The areolar tissue is to be taken from the deep muscular fibres; and the anterior interosseous vessels and nerve, which lie on the interosseous membrane, and are concealed by the muscles, are to be traced out.

Dissection of deep layer of muscles:

Above the ends of the forearm-bones the arch of the anterior carpal arteries may be defined.

show carpal arch.

DEEP LAYER OF MUSCLES. There are only three deep muscles on the front of the forearm. One lies on the ulna, and is the deep flexor of the fingers; a second covers the radius, viz. the long flexor of the thumb; and the third is the pronator quadratus, which lies beneath the other two, near the lower end of the bones.

Three muscles in the deep layer.

The FLEXOR DIGITORUM PROFUNDUS vel PERFORANS (fig. 81, [c]) *arises*

Deep flexor of fingers.

Origin. from the anterior and inner surfaces of the ulna for three-fourths of the length of the bone; from the inner half of the interosseous ligament for the same distance; and from an aponeurosis common to the muscle and the flexor carpi ulnaris. The muscle has a thick fleshy belly, and ends in tendons which, united together, pass Insertion. beneath the annular ligament, and are *inserted* into the last phalanges of the fingers.

Parts around it. The cutaneous surface of the muscle is in contact with the ulnar nerve and vessels, the superficial flexor of the fingers, and the flexor carpi ulnaris. The deep surface rests on the ulna and the pronator quadratus muscle. The outer border touches the flexor pollicis longus and the anterior interosseous vessels and nerve; and the inner is connected by aponeurosis to the posterior margin of the ulna.

Use on fingers and wrist. *Action.* The muscle bends the last joints of the fingers, and the wrist; but it does not act on the last phalanx till after the second has been moved by the flexor sublimis.

How fingers are bent. The fingers are approximated and the joints bent in the following order:—firstly, the articulation between the metacarpal and the middle phalanx is flexed, secondly, the last phalangeal joint, and thirdly the metacarpo-phalangeal.

Long flexor of thumb. Origin. The FLEXOR LONGUS POLLICIS (fig. 81, B) *arises* from the hollowed anterior surface of the radius, as low as the pronator quadratus; from the outer part of the interosseous membrane; and by a round distinct slip from the coronoid process of the ulna, internal to the attachment of the brachialis anticus. The fleshy fibres descend to a tendon, which is continued beneath the annular ligament, and is Insertion. *inserted* into the last phalanx of the thumb.

Parts above and beneath it. On the cutaneous surface of the muscle is the flexor sublimis, with the radial vessels for a short distance inferiorly. The muscle lies on the radius and the pronator quadratus. To the inner side is the flexor profundus digitorum.

Use. *Action.* It bends both joints of the thumb, but firstly the distal or ungual. After the phalanges are drawn downwards the muscle flexes the wrist.

Pronator quadratus The PRONATOR QUADRATUS (fig. 81, D) is a flat muscle, and lies on the lower fourth of the bones of the forearm. It *arises* from the anterior and inner surfaces of the ulna, where it is somewhat widened, and is *inserted* into the fore part of the radius for about two inches.

Is deep in position. The anterior surface is covered by the tendons of the flexor muscles of the fingers, and by the radial vessels; and the posterior surface rests on the radius and ulna with the intervening membrane, and on the interosseous vessels and nerve. Along its lower border is the arch formed by the anterior carpal arteries.

Use. *Action.* The end of the radius is moved forwards over the ulna by this muscle, and the hand is pronated.

Anterior interosseous artery. The *anterior interosseous artery* (fig. 81, *e*) is continued on the front of the interosseous membrane, between the two flexors or in the fibres of the flexor digitorum, till it reaches an aperture beneath

the pronator quadratus. At that spot the artery turns from the front to the back of the limb, and descends to the back of the carpus, where it ends by anastomosing with the posterior interosseous and carpal arteries.

Branches. Numerous offsets are given to the contiguous muscles. Muscular branches.

One long branch (*f*), *median*, accompanies the median nerve, supplying it, and either ends in the flexor sublimis, or extends beneath the annular ligament to the palmar arch. Median:

About the middle of the forearm two *nutrient* vessels of the radius and ulna arise from the artery. nutrient to the bones

Where it is about to pass through the interosseous membrane it furnishes twigs to the pronator quadratus; and one branch is continued beneath that muscle to anastomose with the anterior carpal arteries. and the carpus.

The *anterior interosseous nerve* is derived from the median (fig. 81,[2]), and accompanies the artery of the same name to the pronator quadratus muscle, the under surface of which it enters. Some lateral branches are distributed by it to the deep flexor muscles. Anterior interosseous nerve ends in pronator.

Dissection. The attachment of the biceps and brachialis anticus to the bones of the forearm may be now cleaned and examined. Dissection.

The *insertion of the brachialis anticus* takes place by a broad thick tendon, about an inch in length, which is fixed into the coronoid process of the ulna, except at the inner edge; and into the contiguous rough part of the bone. Insertion of brachialis anticus.

Insertion of the biceps. The tendon of the biceps is inserted into the inner part of the tubercle of the radius, and slightly into the bone behind it. A bursa intervenes between it and the front of the tubercle. At its attachment the anterior surface becomes external; and the opposite. The supinator brevis muscle partly surrounds the insertion. Insertion of the biceps.

Section V.

THE PALM OF THE HAND.

Dissection (fig. 83). The digits being separated and fixed firmly with tacks, the skin is to be reflected from the palm of the hand by means of two incisions. One is to be carried along the centre from the wrist to the fingers; and the other is to be made from side to side, at the termination of the first. In raising the inner flap, the small palmaris brevis muscle will be seen at the inner margin of the hand; and its insertion into the skin may be left till the muscle has been learnt. In the fat the ramifications of the small branches (palmar) of the median and ulnar nerves are to be traced. Dissection. Seek the cutaneous nerves, and muscle.

The student should remove the fat from the palmaris muscle, and from the strong palmar fascia in the centre of the hand; and he should take care not to destroy a transverse fibrous band (transverse ligament) which lies across the roots of the fingers. When cleaning Define the palmar fascia,

the fat from the palmar fascia he will recognise, near the digits, the digital vessels and nerves; and must be especially careful of

vessels and nerves,

two,—viz., those of the inner side of the little finger and outer side of the index finger, which appear farther back than the rest, and are most likely to be injured. By the side of the vessels and nerves to the fingers four slender lumbricales muscles are to be defined.

and expose digital sheaths.

Lastly, the skin and the fat may be reflected from the thumb and fingers by an incision along each, in order that the sheaths of the tendons with the collateral vessels and nerves may be laid bare.

Cutaneous palmar nerves.

Cutaneous palmar nerves. Some unnamed twigs are furnished to the integument from both the median and ulnar nerves in the hand; and two named cutaneous nerves ramify in the palm.

One of median,

One is an offset of the median nerve (p. 287), and crosses the annular ligament: it extends to about the middle of the palm, and is united with the palmar branch of the ulnar: a few filaments are furnished to the ball of the thumb.

other of ulnar nerve.

The other palmar branch is derived from the ulnar nerve (p. 286); it has been traced on the ulnar artery to the hand, and its distribution in the palm may be now observed.

Palmaris brevis is subcutaneous,

The PALMARIS BREVIS (fig. 83, H) is a small subcutaneous muscle, about two inches wide, whose fibres are collected into separate bundles. It is attached on the outer side to the palmar aponeurosis, and its fibres are directed inwards to join the skin at the inner border of the hand.

and ends in the skin.

This muscle lies over the ulnar artery and nerve. After it has been examined it may be thrown inwards with the skin.

Use.

Action. Drawing the skin of the inner border of the hand towards the centre, it deepens the hollow or cup of the palm.

Palmar fascia.

The *palmar fascia* or aponeurosis consists of a central and two lateral parts; but the lateral, which cover the muscles of the thumb and little finger, are so thin as not to require separate notice.

Its central part

The *central part* is a strong, white layer, which is pointed at the wrist, but is expanded towards the fingers, where it nearly covers the palm of the hand. Posteriorly the fascia receives the tendon of the palmaris longus, and is connected to the annular ligament; and anteriorly it ends in four processes, which are continued forwards, one for each finger, to the sheaths of the tendons. At the point of separation of the pieces from one another some transverse fibres are placed, which arch over the lumbricalis muscle, and the digital vessels and nerve appearing at this spot. From the pieces of the fascia a few superficial longitudinal fibres are prolonged to the integuments near the cleft of the fingers.

ends in a piece for each finger,

and in the skin.

Dissection.

Dissection. To follow one of the digital processes of the fascia to its termination, the superficial fibres being first removed, it may be divided longitudinally by inserting the knife beneath it opposite the head of the metacarpal bone.

Deep ending of the pieces of fascia.

Ending of the processes. Each process of the fascia sends downwards an offset on each side of the tendons, which is fixed to the deep ligament connecting together the ends of the metacarpal bones, and to the edge of the metacarpal bone for a short distance.

The *superficial transverse ligament of the fingers* is a thin fibrous band, which stretches across the roots of the four fingers, and is contained in the fold of skin, forming the rudiment of a web between them. Beneath it the digital nerves and vessels are continued onwards to their terminations.

Ligament of the fingers.

Sheath of the flexor tendons (fig. 82). Along each finger the flexor tendons are retained in place against the phalanges by a fibrous sheath. Opposite the middle of each of the two nearest phalanges the sheath is formed by a strong fibrous band (*e* and *f*) (ligamentum vaginale), which is almost tendinous in consistence; but opposite the joints it consists of a thin membrane with scattered and oblique fibres. If the sheath be opened it will be seen to be lined by a synovial membrane, which forms long and slender vascular folds (vincula vasculosa) between the tendons and the bones.

Sheath of the tendons varies in thickness.

Fig. 82.*

Has a synovial sac.

Dissection. The palmar fascia, and the thinner parts of the digital sheaths opposite the joints of the fingers may be taken away. On the removal of the fascia the palmar arch of the ulnar artery, and the median and ulnar nerves, become apparent.

Dissection.

Palmar Part of the Ulnar Artery (fig. 83). In the palm of the hand the ulnar artery is directed towards the muscles of the thumb, where it communicates with two offsets of the radial trunk, viz., the superficial volar branch (*c*), and the branch to the radial side of the forefinger (*f*). The curved part of the artery, which lies across the hand, is named the *superficial palmar arch* (*d*).—Its convexity is turned towards the fingers, and its position in the palm would be nearly marked by a line across the hand from the cleft of the thumb.

Superficial palmar arch.

Position in the hand and connections.

The arch is comparatively superficial; it is covered in greater part by the integuments and the palmar fascia, but at the inner border of the hand the palmaris brevis muscle (H) lies over it. Beneath it are the flexor tendons and the branches of the ulnar and median nerves. Venæ comites lie on its sides.

Branches. From the convexity of the arch proceed the digital arteries, and from the concavity some small offsets to the palm of the hand. A small branch (profunda) arises as soon as the artery enters the hand.

Branches are

a. The *profunda* or communicating *branch* (fig. 84, *b*), passes

to join the deep arch,

* The extensor tendon of the finger with its accessory muscles, and the sheath of the flexor tendons. *a*. Extensor tendon, with *b*, interosseous, and *c*, lumbricales muscles joining it. *d*. Flexor tendon; *e* and *f*, thicker parts of its sheath.

downwards with a branch of the ulnar nerve between the abductor and short flexor muscles of the little finger, to inosculate with the deep palmar arch of the radial artery (p. 298).

four digital branches: *b*. The *digital branches* (*g*) are four in number, and supply both sides of the three inner fingers and one side of the index finger. The branch to the inner side of the hand and little finger is undivided; but the others, corresponding with the three inner interosseous spaces, bifurcate anteriorly to supply the contiguous sides of the above-said digits. In the hand these branches are accompanied by the digital nerves, which they sometimes pierce.

in the hand.

They join offsets of the deep arch. Near the root of the fingers they receive communicating branches from offsets of the deep arch; but the digital artery of the inner side of the little finger has its communicating branch about the middle of the palm.

Termination on the fingers; From the point of bifurcation the branches extend along the sides of the fingers; and over the last phalanx the vessels of opposite sides unite in an arch, from whose convexity offsets proceed

offsets, to supply the ball of the finger. Collateral offsets are furnished to the finger and the sheath of the tendons; and small twigs are

and arches. supplied to the phalangeal articulations from small arterial arches on the bones—an arch being close behind each joint. On the dorsum of the last phalanx is another arch near the nail, from which the nail-pulp is supplied.

Ulnar nerve in the hand, PALMAR PART OF THE ULNAR NERVE (fig. 83, [1]). The ulnar nerve divides on or near the annular ligament, into a superficial and a deep branch.

has a deep and The *deep branch* accompanies the profunda artery to the muscles, and will be subsequently dissected with that vessel (fig. 84).

superficial branch. The *superficial branch* furnishes an offset to the palmaris brevis muscle, and some filaments to the integument of the inner part of the hand, and ends in two digital nerves for the supply of both sides of the little finger, and half the next.

Digital nerves are two. *Digital nerves* ([2]). The more internal nerve is undivided, like the corresponding artery.

The other is directed to the cleft between the ring and little fingers, and bifurcates for the supply of their opposed sides: in the palm of the hand this last branch is connected with an offset ([5]) of the median nerve.

Along the sides of the fingers the digital branches have the same arrangement as those of the median nerve.

Median nerve supplies muscles and fingers. PALMAR PART OF THE MEDIAN NERVE (fig. 83, [3]). As soon as the median nerve issues from beneath the annular ligament it becomes enlarged and somewhat flattened, and divides into two nearly equal parts for the supply of digital nerves to the thumb and the remaining two fingers and a half: the more external of the two portions furnishes a small muscular branch to the ball of the thumb. The trunk of the nerve and its branches are covered by the palmar fascia; and beneath them are the tendons of the flexor muscles.

Branch to the muscles. *a*. The *branch to muscles of the thumb* ([4]) supplies the outer half

of the short flexor, and ends in the abductor and opponens pollicis muscles.

b. The *digital nerves* (5) are five in number. Three of them, which are distributed to the sides of the thumb and the radial side of the fore finger, are undivided, and come from the external of the two pieces into which the trunk of the median splits. The Five digital nerves.

Fig. 83.*

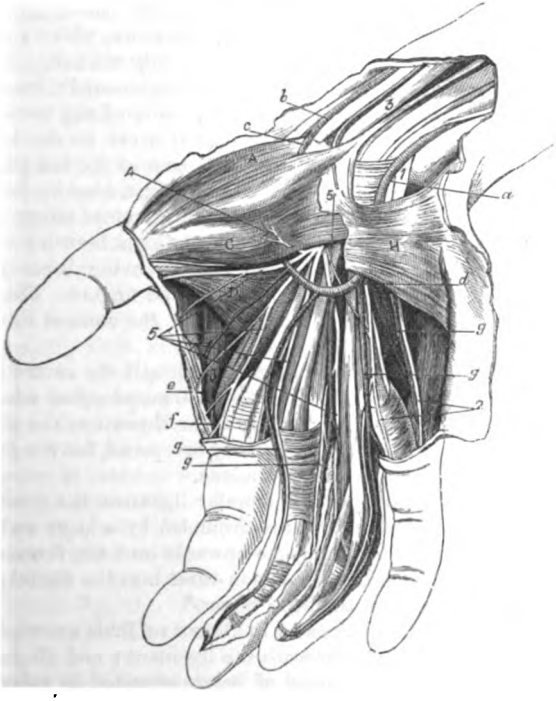

other two spring from the inner piece of the nerve, and are bifurcated to supply the opposed sides of the middle and fore, and the middle and ring fingers.

The *first two* nerves belong to the thumb, one being on each side and the most external is said to communicate with branches of the radial nerve. First two,

* Dissection of the superficial vessels and nerves of the palm of the hand, with some of the superficial muscles. (Illustrations of Dissections.) *Muscles:* A. Abductor pollicis. C. Flexor brevis. D. Adductor pollicis. H. Palmaris brevis. *Arteries:* *a*. Trunk of ulnar, and *b*, of radial. *c*. Superficial volar branch. *d*. Superficial palmar arch. *e*. Branch uniting the arch with *f* the radial digital branch of the forefinger. *g*. Four digital branches of the superficial arch. *Nerves:* 1. Ulnar, and 2, its two digital branches. 3. Median, and 5, its digital branches to three fingers and a half. 4. Branch of the median to some muscles of the thumb. 5. Communicating branch from the median to the ulnar.

third, The *third* is directed to the radial side of the index finger, and gives a branch to the most external lumbrical muscle.

fourth, The *fourth* furnishes a nerve to the second lumbrical muscle, and divides to supply the contiguous sides of the fore and middle fingers.

fifth. The *fifth*, like the fourth, is distributed by two branches to the opposed sides of the middle and ring fingers : it communicates with a branch of the ulnar nerve.

On the sides of the fingers : lateral offsets. *On the fingers.* On the sides of the fingers the nerves are superficial to the arteries, and reach to the last phalanx, where they end in filaments for the ball, and the pulp beneath the nail. In their course forwards the nerves supply chiefly tegumentary branches : one of these is directed backwards by the side of the metacarpal phalanx, and after uniting with the digital nerve on the back of the finger (p. 278), is continued to the dorsum of the last phalanx.

Dissection of the deep tendons. *Dissection.* The tendons of the flexor muscles may be followed next to their termination. To expose them the ulnar artery should be cut through below the origin of the profunda branch ; and the small superficial volar branch (of the radial) having been divided, the palmar arch is to be thrown towards the fingers. The ulnar and median nerves are also to be cut below the annular ligament, and turned forwards.

Divide ligament, A longitudinal incision is to be made through the centre of the annular ligament, without injuring the small muscles that arise from it, and the pieces of the ligament are to be thrown to the sides.

open sheaths. Finally the sheaths of the fingers may be opened for the purpose of observing the insertion of the tendons.

Synovial sac surrounds tendons. FLEXOR TENDONS. Beneath the annular ligament the tendons of the deep and superficial flexors are surrounded by a large and loose synovial membrane, which projects upwards into the forearm and downwards into the hand, and sends an offset into the digital sheath of the thumb and that of the little finger.*

Superficial flexor in the hand. Insertion. *Flexor sublimis.* The tendons of the flexor sublimis are superficial to those of the deep flexor beneath the ligament ; and all four are nearly on the same level, instead of being arranged in pairs as in the forearm. After crossing the palm of the hand they enter the sheath of the fingers (fig. 82, *e*) ; and each is *inserted* by two processes into the margins of the middle phalanx, about the centre.

Slit for the deep flexor. When first entering the digital sheath, the tendon of the flexor sublimis conceals that of the flexor profundus ; but near the front of the first phalanx it is split for the passage of the tendon of the latter muscle.

Dissection. *Dissection.* To see the tendons of the deep flexor and the lumbrical muscles, the flexor sublimis must be cut through above the wrist, and thrown towards the fingers. Afterwards the areolar tissue should be taken away.

Tendons of deep flexor *Flexor profundus.* At the lower border of the annular ligament the tendinous mass of the flexor profundus is divided into four

* Theile refers the notice of this fact to M. Maslieurat-Lagémard, in No. 18 of the "Gazette Médicale," for 1839.

pieces, though in the forearm only the tendon of the fore finger is distinct from the rest. From the ligament the four tendons are directed through the hand to the fingers, and give origin to the small lumbricales muscles. At the root of the fingers each enters the digital sheath with a tendon of the flexor sublimis, and having passed through that tendon, is *inserted* into the base of the last phalanx.

cross the hand

to their insertion.

Between both flexor tendons and the bones are thin membranes, one for each. By means of this each tendon is connected with the capsule of the joint, and the fore part of the phalanx immediately behind the bone into which it is inserted.

Short folds to both flexor tendons.

The *lumbricales muscles* (fig. 84, 1) are four small fleshy slips, which *arise* from the tendons of the deep flexor near the annular ligament; and are directed to the radial side of the fingers, to be *inserted* into an aponeurotic expansion on the dorsal aspect of the metacarpal phalanx (fig. 82, c).

Lumbrical muscles.

These muscles are concealed for the most part by the tendons and vessels that have been removed; but they are subcutaneous for a short distance between the processes of the palmar fascia. The outer two arise from single tendons, but each of the others is connected with two tendons.

Connections.

Different origin.

Action. By their insertion into the long extensor tendon they will aid it in straightening the two last phalangeal joints; and when the metacarpo-phalangeal joints are much bent they may assist in maintaining the flexion of those articulations.

Use as extensors and flexors.

Tendon of the flexor pollicis longus. Beneath the annular ligament this tendon is external to the flexor profundus, and turns outwards between the heads of the flexor brevis pollicis (fig. 84), to be *inserted* into the last phalanx of the thumb. The common synovial membrane surrounds it beneath the annular ligament, and sends a prolongation, as before said, into its digital sheath.

Tendon of long flexor of thumb, its insertion.

Dissection (fig. 84). The deep palmar arch of the radial artery, with the deep branch of the ulnar nerve, and the interossei muscles, will come into view if the flexor profundus is cut above the wrist, and thrown with the lumbricales muscles towards the fingers; but in raising the tendons the student should preserve two fine nerves and vessels entering the two inner lumbrical muscles.

Dissection of muscles of thumb and little finger,

The dissection of the muscles of the ball of the thumb and the little finger is next to be prepared. Some care is necessary in making a satisfactory separation of the different small thumb muscles; but those of the little finger are more easily defined.

SHORT MUSCLES OF THE THUMB (fig. 84). These are four in number, and are named from their action on the thumb. The most superficial is the abductor pollicis; beneath it is the opponens pollicis, B, which will be recognised by its attachment to the whole length of the metacarpal bone. To the inner side of the last is the bifid short flexor. And the wide muscle coming from the third metacarpal bone is the adductor of the thumb.

Four muscles in the ball of the thumb, viz.,

The ABDUCTOR POLLICIS, A, is about an inch wide, and is thin, and superficial to the rest. It *arises* from the upper part of the annular

Abductor.

Attachments. ligament at the radial side, and from the ridge of the os trapezium; and is *inserted* into the base of the first phalanx of the thumb.

Is the most superficial. The muscle is subcutaneous, and rests on the opponens pollicis: it is connected oftentimes at its origin with a slip from the tendon of the extensor ossis metacarpi pollicis.

Use. *Action.* It removes the metacarpal bone of the thumb from the other digits; and when it has so acted it may assist slightly the short flexor in bending the metacarpo-phalangeal joint.

Dissection. *Dissection.* The opponens pollicis will be seen on cutting through the abductor. To separate the muscle from the short flexor on the inner side, the student should begin near the fore part of the metacarpal bone, where there is usually a slight interval.

Opponens fixed to metacarpal bone, The OPPONENS POLLICIS, B, *arises* from the annular ligament beneath the preceding, and from the os trapezium and its ridge; it is *inserted* into the front and the outer border of the metacarpal bone for the whole length.

beneath former. This muscle is partly concealed by the preceding, though it projects on the outer side. Along its inner border is the flexor brevis pollicis. An insertion into the external sesamoid bone is described by Theile.

Use. *Action.* From its attachment to the metacarpal bone it is able to draw that bone inwards over the palm of the hand, turning it at the same time, so as to allow the ball of the thumb to be applied to the ball of each of the fingers, as in picking up a pin.

Flexor brevis. The FLEXOR BREVIS POLLICIS, C, is the largest of the short muscles of the thumb; it consists of two pieces (inner and outer) at the insertion, but these are united at the origin. Posteriorly it *arises*

Origin: from the os trapezoides and os magnum; from the bases of the second and third metacarpal bones; and from the annular ligament,

is inserted by two parts. at the lower part. In front it is *inserted* by two heads into the sides of the base of the first phalanx of the thumb,—the inner piece being united with the adductor, and the outer with the abductor pollicis. A sesamoid bone is connected with each head at its insertion.

It is deep in the hand. The tendon of the long flexor lies on this muscle, occupying the interval between the processes at the insertion; and the deep palmar arch of the radial artery issues beneath the inner head.

Use. *Action.* The muscle bends the metacarpo-phalangeal joint, and assists the opponens in drawing the thumb forwards and inwards over the palm.

Adductor The ADDUCTOR POLLICIS D, is pointed at the thumb, and wide at the opposite end. Its *origin* is fixed to the anterior or lower two-thirds of the metacarpal bone of the middle digit, on the palmar

joins short flexor. aspect; and its *insertion* is attached, with that of the short flexor, to the inner side of the first phalanx of the thumb.

Connections. The cutaneous surface is in contact with the tendons of the flexor profundus and the lumbrical muscles; and the deep surface lies over (in this position) the first dorsal interosseous muscle, J, and the second and third metacarpal bones with the intervening muscle.

Action. By its contraction the thumb is applied to the radial border of the hand, and approximated to the fingers. Use.

SHORT MUSCLES OF THE LITTLE FINGER (fig. 84). There are commonly two muscles in the ball of the little finger,—an abductor Two or three muscles to little finger.

Fig. 84.*

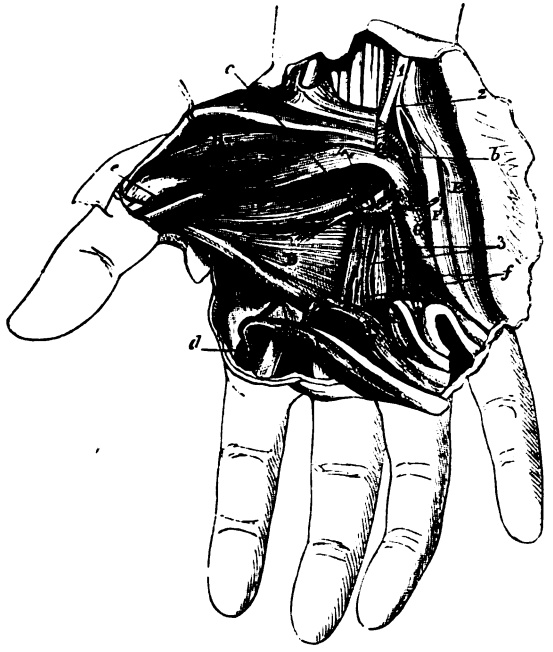

and an adductor. Sometimes there is a small flexor, F, between the other two.

The ABDUCTOR MINIMI DIGITI, E, is the most internal of the short muscles. It *arises* from the pisiform bone and the tendon of the flexor carpi ulnaris, and is *inserted* into the ulnar side of the base of the first phalanx of the little finger; an offset from it reaches the extensor tendon on the back of the phalanx. The palmaris brevis partly conceals the muscle. Abductor is the most internal.

Action. Firstly it draws the little finger away from the others; but continuing to act it bends the metacarpo-phalangeal joint. Use.

* Deep dissection of the palm of the hand. (Illustrations of Dissections.) *Muscles:* A. Abductor pollicis. B. Opponens pollicis. C. Flexor brevis pollicis. D. Adductor pollicis. E. Abductor minimi digiti. F. Flexor brevis minimi digiti. G. Opponens minimi digiti. I. Lumbricales. J. First dorsal interosseous. *Vessels: a.* Ulnar artery, cut. *b.* Profunda branch. *c.* Deep palmar arch. *d.* Radial digital artery of the index finger. *e.* Arteria magna pollicis. *f.* Interosseous arteries. *Nerves:* 1. Ulnar nerve, cut. 2. Deep branch of the palm of the hand, and 4, its continuation to end in some of the thumb muscles. 3. Offsets to the inner two lumbricales.

Flexor brevis is often absent.

The FLEXOR BREVIS MINIMI DIGITI, F, appears often to be a part of the abductor. Placed at the radial border of the preceding muscle, it takes *origin* from the tip of the process of the unciform bone, and slightly from the annular ligament; it is *inserted* with the abductor into the first phalanx.

Use.

It lies on the abductor; and near its origin it is separated from the abductor muscle by the deep branches of the ulnar artery and nerve.

Opponens pollicis.

Action. The first phalanx is moved towards the palm by this muscle, and the metacarpo-phalangeal joint is bent.

The ADDUCTOR vel OPPONENS MINIMI DIGITI, G, resembles the opponens pollicis in being attached to the metacarpal bone. Its *origin* is from the process of the unciform bone, and the lower part of the annular ligament: its *insertion* is fixed into the ulnar side of the metacarpal bone of the little finger.

The adductor is partly overlaid by the preceding muscles; and beneath it the deep branches of the ulnar artery and nerve pass.

Use.

Action. It raises the inner metacarpal bone, and moves it towards the others, so as to deepen the palm of the hand.

Dissection of deep arch and

Dissection. The radial artery comes into the hand between the first two metacarpal bones; and to lay bare the vessel, it will be requisite to detach the origin of the flexor brevis pollicis. The deep palmar arch, and the branch of the ulnar nerve accompanying it, together with their offsets, are to be dissected out.

interossei muscles and fascia.

A fascia, which covers the interossei muscles, is to be removed, when the dissector has observed its connection with the transverse ligament uniting the heads of the metacarpal bones.

Radial artery in hand

RADIAL ARTERY IN THE HAND (fig. 84). The radial artery enters the palm at the first interosseous space, between the heads of the first dorsal interosseous muscle: and after furnishing one branch to the thumb, and another to the index finger, turns across the hand towards the ulnar side, with its venæ comites, forming the deep arch.

forms deep arch

The *deep palmar arch* (*c*) extends from the interosseous space to the base of the metacarpal bone of the little finger, where it joins the profunda communicating branch (*b*). Its convexity, which is but slight, is directed forwards; and its situation is nearer the carpal bones than that of the superficial arch. The arch has a deep position in the hand, and lies on the metacarpal bones and the interossei muscles. It is covered by the long flexor tendons, and in part by the flexor brevis pollicis. The *branches* of the arch are the following:—

which lies near carpal bones,

and beneath muscles.

Branches:

Recurrent.

a. Recurrent branches pass from the concavity of the arch to the front of the carpus; these supply the bones, and anastomose with the other carpal arteries.

Perforating.

b. Three perforating arteries pierce the three inner dorsal interossei muscles, and communicate with the interosseous arteries on the back of the hand.

Inter-osseous.

c. Usually there are *three palmar interosseous arteries* (*f*), which occupy the three inner metacarpal spaces, and terminate by joining

the digital branches of the superficial palmar arch at the cleft of the fingers. These branches supply the interosseous muscles, and the two or three inner lumbricales ; they vary much in their size and arrangement.

d. Digital branches of the radial. The *large artery of the thumb* (*e*) (art. princeps pollicis) runs between the first metacarpal bone and the flexor brevis pollicis, to the interval between the heads of the muscle, where it divides into the two collateral branches of the thumb : these are distributed like the arteries of the superficial arch (p. 292). Digital branches. Artery of the thumb.

e. The *digital branch of the index finger* (*d*) (art. radialis indicis) is directed over the first dorsal interosseous muscle, J, and beneath the short flexor and the adductor pollicis, to the radial side of the forefinger. At the anterior border of the adductor pollicis, D, this branch is usually connected by an offset with the superficial palmar arch ; and at the end of the digit it unites with the branch furnished to the opposite side by the ulnar artery. Artery of the fore-finger.

The *deep branch of the ulnar nerve* ([2]) accompanies the arch of the radial artery as far as the muscles of the thumb, and terminates in offsets to the adductor pollicis and the inner head of the short flexor. Deep branch of ulnar nerve,

Branches. Near its origin the nerve furnishes branches to the muscles of the little finger. In the palm it gives offsets to all the palmar and dorsal interosseous muscles, and to the inner two lumbrical muscles ([3]), besides the terminal branches before mentioned. Muscular offsets.

The *transverse metacarpal ligament* connects together the heads of the four inner metacarpal bones. Its cutaneous surface is hollowed where the flexor tendons cross it ; and beneath it the interossei muscles pass to their insertion. To the posterior border the fascia covering the interossei muscles is united. The ligament should now be taken away to see the interossei muscles. Ligament of heads of metacarpal bones.

The INTEROSSEI MUSCLES, so named from their position between the metacarpal bones, are seven in number. Two muscles occupy each space, except in the first where there is only one ; they arise from the metacarpal bones, and are inserted into the first phalanx of the fingers. They are divided into palmar and dorsal interossei ; but all the small muscles are evident in the palm of the hand, though some project more than the others. Seven interossei muscles, divided into palmar and dorsal.

The *palmar* muscles (fig. 85), three in number, are smaller than the dorsal set, and are most prominent in the palm of the hand. They *arise* from the palmar surface of the metacarpal bones of the fingers on which they act, viz., those of the fore, ring, and little fingers ; and they are inserted into the ulnar side of the fore, and the radial side of the other two digits. Number and origin of palmar.

Both sets of muscles have a similar termination (fig. 82, *b*) :— the fibres end in a tendon, which is *inserted* into the side of the first or metacarpal phalanx, and sends an expansion to join the extensor tendon on the dorsum of the bone. Common insertion of both sets.

The *dorsal* interossei (fig. 86) extend farther back than the palmar set, and *arise* by two heads from the lateral surfaces of the meta- Dorsal set. Origin.

Arrangement.

carpal bones between which they lie. The dorsal muscles are thus allotted to the digits:—two belong to the second finger, a third is connected with the radial side of the fore, and the fourth with the ulnar side of the ring finger.

Action as flexors and extensors.

Action. They help to bend the metacarpo-phalangeal joints by their attachment to the first phalanx; and will assist in the extension

Fig. 85.*

Fig. 86.†

of the two last phalangeal joints through their union with the extensor tendon.

as abductors and adductors.

Further, the interossei can separate and approximate the straightened fingers:—thus the palmar set adduct to the second finger; and the dorsal abduct from the middle line of the second finger—the two fixed to this digit moving it to the right and left of that line.

Dissection.

Dissection. The attachments of the annular ligament to the carpal bones on each side are to be next dissected out by taking away the small muscles of the thumb and little finger. Before reading its description, the ends of the cut ligament may be placed in apposition, and fixed with a stitch.

Annular ligament of front of wrist

The *anterior annular ligament* is a firm ligamentous band, which arches over and binds down the flexor tendons of the fingers. It is attached externally to the front of the os scaphoides, and to the fore and inner parts, and ridge of the os trapezium; and internally to the unciform and pisiform bones. By its upper border it is connected with the aponeurosis of the forearm; and by its anterior surface it is joined by the palmar fascia. On it lie the palmaris longus and the ulnar artery and nerve.

* Three palmar interosseous muscles. *a.* Muscle of the little finger; *b*, of the ring finger; and *c*, of the forefinger.

† Four dorsal interosseous muscles. *d.* Muscle of the forefinger, called sometimes abductor indicis. *e* and *f.* Muscles of the middle finger. *g.* Muscle of the ring finger.

Dissection. Next follow the tendon of the flexor carpi radialis through the os trapezium to its insertion into the metacarpal bones. Dissection.

The *tendon of the flexor carpi radialis*, in passing from the forearm to the hand, lies in the groove in the os trapezium between the attachments of the annular ligament to the bone, but outside the arch of that ligament; here it is bound down by a fibrous sheath lined by a synovial membrane. The tendon is *inserted* into the base of the metacarpal bone of the index finger, and sends a slip to that of the middle digit. Insertion of flexor carpi radialis.

SECTION VI.

BACK OF THE FOREARM.

Position. During the dissection of the back of the forearm the limb lies on the front, and a small block is to be placed beneath the wrist for the purpose of stretching the tendons. Position.

Dissection (fig. 87). The fascia and the cutaneous nerves and vessels are to be reflected from the muscles of the forearm, and from the tendons on the back of the hand; but in removing the fascia in the forearm, the student must be careful not to cut away the posterior interosseous vessels, which are in contact with it on the ulnar side in the lower third. A thickened band of the fascia opposite the carpus (the posterior annular ligament) is to be left. Take away the superficial nerves and the fascia.

Let the integument be removed from the fingers, in order that the tendons may be traced to the end of the digits. Strip fingers.

The several muscles should be separated from one another up to their origin, especially the two radial extensors of the wrist. Separate muscles.

The *posterior annular ligament*, K, consists of the special aponeurosis of the limb, thickened by the addition of some transverse fibres, and is situate opposite the lower end of the bones of the forearm. This band is connected at the outer side to the radius, and at the inner to the cuneiform and pisiform bones. Processes from it are fixed to the bones beneath, and confine the extensor tendons. The ligament will be subsequently examined more in detail. Annular ligament behind the wrist.

SUPERFICIAL LAYER OF MUSCLES (fig. 87). The muscles are arranged in a superficial and a deep layer, as on the anterior part of the forearm. The superficial layer contains seven muscles, which arise mostly by a common tendon from the outer condyle of the humerus, and have the undermentioned position one to another from without inwards;—the long supinator, A, the two radial extensors of the wrist, B and C (long and short), the common extensor of the fingers, D, the extensor of the little finger, E, and the ulnar extensor of the wrist, F. There is one other small muscle near the elbow, the anconeus, G. Superficial layer has seven muscles, viz.

The SUPINATOR RADII LONGUS, A, reaches upwards into the arm, and limits on the outer side the hollow in front of the elbow. The Supinator longus,

origin, muscle *arises* from the upper two-thirds of the outer condyloid ridge of the humerus, and the front of the external intermuscular septum. The fleshy fibres end about the middle of the forearm in a tendon, which is *inserted* into the lower end of the radius, close above the styloid process.

Fig. 87.*

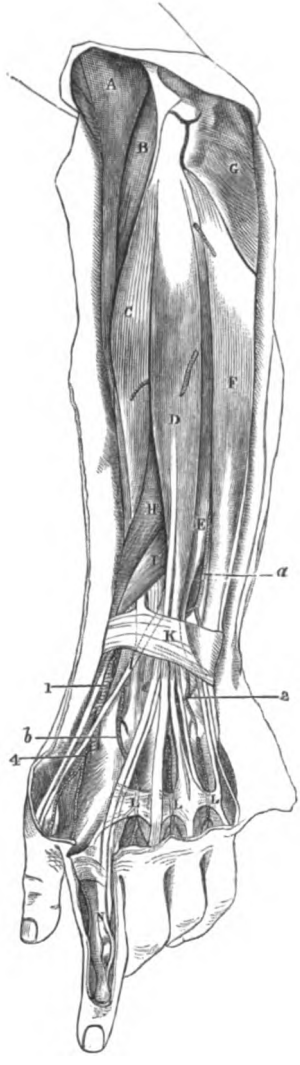

insertion.

Connections.

In the arm the margins of the supinator are directed towards the surface and the bone, but in the forearm the muscle is flattened over the others, with its edges forwards and backwards. Its anterior border touches the biceps and the pronator teres; and the posterior is in contact with both radial extensors of the wrist. Near its insertion the supinator is covered by two extensors of the thumb. Beneath the muscle are the brachialis anticus and musculo-spiral nerve, the extensors of the wrist, the radial vessels and nerve, and the radius.

Is the guide to the radial artery.

Use,

Action. The chief use of this supinator is to bend the elbow joint. But if the radius is either forcibly pronated or supinated the muscle can put the hand into a state intermediate between pronation and supination,—the thumb being brought above the forefinger.

radius free and fixed.

If the radius is fixed as in climbing, the muscle will bring up the humerus, bending the elbow.

Extensor carpi longus.

The EXTENSOR CARPI RADIALIS LONGIOR, B, *arises* from the lower third of the outer condyloid ridge of the humerus, and the front of the contiguous intermuscular septum; and from the septum between it and the next muscle. The muscle lies on the short radial extensor, being partly covered by the supinator longus; and its tendon passes beneath the extensors of the thumb, and

* Superficial layer of muscles on the back of the forearm, with some vessels. (Illustrations of Dissections.) *Muscles:* A. Supinator longus. B. Extensor carpi radialis longus. C. Extensor carpi radialis brevis. D. Extensor com-

the annular ligament, to be *inserted* into the base of the metacarpal bone of the index finger. Along its outer border lies the radial nerve. Insertion.

Action. The long extensor straightens first the wrist, and bends next the elbow joint. Use, hand free

If the hand is fixed in climbing, it will act on the humerus like the long supinator. and fixed.

The EXTENSOR CARPI RADIALIS BREVIOR, C, is attached to the outer condyle of the humerus by a tendon common to it and the three following muscles, viz. common extensor of the fingers, extensor of the little finger and ulnar extensor of the wrist: it takes origin also from the capsular ligament of the elbow joint. The tendon of the muscle is closely connected with the preceding, and after passing with it through the same compartment of the annular ligament, is *inserted* into the base of the metacarpal bone of the middle finger. Extensor carpi brevis. Origin. Insertion.

Concealed on the outer side by the two preceding muscles, this extensor rests on the radius and two of the muscles attached to it, that is to say, on the supinator brevis, and the pronator teres. Along the ulnar side is the common extensor of the fingers; and the extensors of the thumb come between it and the digital extensor. Both radial extensors of the carpus have usually a bursa at the insertion. Parts around it.

Action. This muscle resembles its fellow in extending the wrist, but differs from it in extending the bent elbow. Use on wrist

Acting with the long extensor of the wrist it will move the hand in the act of supination. and radius.

The EXTENSOR COMMUNIS DIGITORUM, D, is single at its origin, but is divided inferiorly into four tendons. It *arises* from the common tendon, from aponeurotic septa between it and the muscles around, and from the aponeurosis of the limb. Near the lower part of the forearm the muscle ends in three tendons, which pass through a compartment of the annular ligament with the indicator muscle; below the ligament, the most internal tendon divides into two, and all four are directed along the back of the hand to their insertion into the last two phalanges of the fingers. Common extensor muscle. Origin.

On the back of the fingers the tendons have the following arrangement. On the dorsum of the first phalanx each forms an expansion with the tendons of the lumbricales and interossei muscles (fig. 82). At the front of that phalanx it divides into three parts (fig. 87, N):—the central one is fixed into the base of the second phalanx, whilst the lateral pieces unite, and are inserted into the base of the last phalanx. Opposite the first two articula- Insertion into the phalanges.

munis digitorum. E. Extensor minimi digiti. F. Extensor carpi ulnaris. G. Anconeus. H. Extensor ossis metacarpi pollicis. I. Extensor primi internodii. J. Extensor secundi internodii pollicis. K. Posterior annular ligament. L. Bands uniting the tendons of the common extensor on the back of the hand. M. Insertion of the common extensor into the last two phalanges. *Arteries:* a. Posterior interosseous. 1. Radial. 2. Posterior carpal arch. b. Metacarpal branch. 4. Dorsal branches of thumb and forefinger.

tions of each finger the tendon sends down lateral bands to join the capsule of the joint. On the fore and little fingers the expansion is joined by the special tendons of those digits.

Connections of the muscle. This muscle is placed between the extensors of the wrist and little finger, and conceals the deep layer. On the back of the hand the tendons are joined by cross pieces, L, which are strongest between the ring finger tendon and its collateral tendons; they prevent the ring finger being raised if the others are closed.

Use, on the fingers, *Action.* The muscle straightens the phalanges of the fingers from root to tip, and separates the digits from each other. With the interossei and lumbricales it can extend the nearest joint of each finger whilst the two farthest are bent by the flexors; and it can straighten the last two joints when the nearest is bent.

on elbow and wrist. The digits being straightened, it will assist the other muscles in extending the wrist and the elbow.

Extensor of little finger. The EXTENSOR MINIMI DIGITI, E, is the most slender muscle on the back of the forearm, and appears to be but a part of the common

Origin. extensor. Its *origin* is in common with that of the extensor communis, but it passes through a distinct sheath of the annular ligament. Beyond the ligament the tendon splits into two, and only

Termination. one unites by a cross piece with the tendon of the common extensor: both finally join the common expansion on the first phalanx of the little finger.

Use. *Action.* It extends the little finger and moves back the wrist and elbow. As the inner piece of the split tendon is not united with the common extensor, it can straighten the digit during flexion of the other fingers.

Extensor carpi ulnaris. The EXTENSOR CARPI ULNARIS MUSCLE, F, arises from the common tendon, and the aponeurosis of the forearm; it is also fixed by fascia to the posterior border of the ulna below the anconeus

Origin. muscle (about the middle third). Its tendon becomes free from fleshy fibres near the annular ligament, and passes through a separate sheath in that structure to be *inserted* into the base of the metacarpal bone of the little finger.

Insertion.

Connections. Beneath this extensor are some of the muscles of the deep layer, with part of the ulna. On the outer side is the extensor of the little finger, with the posterior interosseous vessels.

Use. *Action.* As the name expresses, the muscle puts back the wrist, and inclines the hand towards the ulnar side: it can then extend the elbow joint.

Anconeus, The ANCONEUS, G, is a small triangular muscle near the elbow. It *arises* from the outer condyle of the humerus by a tendon

origin, distinct from, and on the ulnar side of the common tendon of origin of the other muscles. From this origin the fibres diverge

insertion; to their *insertion* into the outer side of the olecranon, and into the impression on the upper third of the posterior surface of the ulna.

touches the triceps. The upper fibres are nearly transverse, and are contiguous to the lowest of the triceps muscle. Beneath the anconeus lie the supinator brevis muscle, and the recurrent interosseous vessels.

Action. Commonly it acts on the ulna, and assists the triceps in extending the elbow. Use.

Dissection (fig. 88). For the display of the deep muscles at the back of the forearm, and the posterior interosseous vessels and nerve, three of the superficial muscles, viz. extensor communis, extensor minimi digiti, and extensor carpi ulnaris, are to be detached from their origin and turned aside; in this proceeding the small branches of the nerve and artery entering the muscles may be divided. Dissection of deep layer of muscles,

The loose tissue and fat are then to be removed from the muscles, and the ramifications of the artery and nerve; and a slender part of the nerve, which sinks beneath the extensor of the second phalanx of the thumb about the middle of the forearm, should be traced beyond the wrist. and interosseous vessels and nerve.

The separation of the muscles should be made carefully, because the highest two of the thumb are not always very distinct from each other.

DEEP LAYER OF MUSCLES (fig 88). In this layer there are five small muscles, viz. one supinator of the forearm, and four special extensor muscles of the thumb and forefinger. The highest muscle, surrounding partly the upper end of the radius, is the supinator brevis, D. Below this are the three muscles of the thumb in the following order:—the extensor of the metacarpal bone, E, the extensor of the first, F, and that of the second phalanx, G. On the ulna the indicator muscle, H, is placed. Five muscles in the deep layer viz.

The EXTENSOR OSSIS METACARPI POLLICIS, E, is the largest and highest of the extensor muscles of the thumb, and is sometimes united with the supinator brevis. It Extensor metacarpi pollicis.

Fig. 88.*

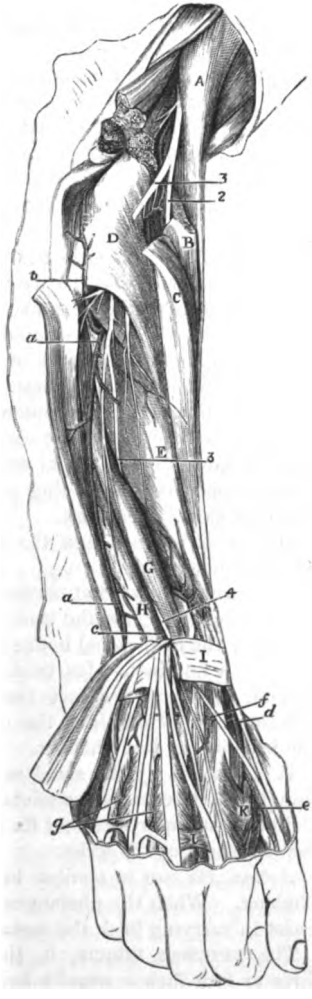

* Dissection of the deep layer of muscles, and the vessels and nerve on the back of the forearm. (Illustrations of dissections.) *Muscles:* A. Supinator longus. B. and C. Radial extensors of the carpus, cut. D. Supinator brevis. E. Extensor ossis metacarpi pollicis. F. Extensor primi internodii. G. Ex-

Origin. *arises* from the posterior surface of the radius for three inches below the supinator brevis; from the ulna for the same distance by a narrow special impression on the upper and outer part of the posterior surface; and from the intervening interosseous membrane. The tendon is directed outwards over the radial extensors of the wrist, and through the annular ligament, to be *inserted* Insertion. into the base of the metacarpal bone of the thumb, and by a slip into the os trapezium.

The muscle is at first deep, but The muscle is concealed at first by the common extensor of the fingers; but it becomes cutaneous between the last muscle and the extensors of the wrist, about two inches above the end of the radius afterwards superficial. (fig. 87). Opposite the carpus the radial artery winds backwards beneath its tendon. Between the contiguous borders of this muscle and the supinator brevis the posterior interosseous artery (*a*) appears.

Use. *Action.* By this muscle the thumb is moved backwards from palm of the hand, and the wrist is extended on the radial side.

Extensor of first phalanx. The EXTENSOR PRIMI INTERNODII POLLICIS, F, is the smallest muscle of the deep layer, and its tendon accompanies that of the preceding Origin. extensor. Its *origin*, about one inch in width, is from the radius and the interosseous membrane, close below the attachment of the preceding muscle. The tendon passes through the same space in the annular ligament as the extensor of the metacarpal bone, and is Insertion. *inserted* into the metacarpal end of the first phalanx of the thumb. With respect to surrounding parts this muscle has the same Connections. connections as the preceding.

Use. *Action.* It extends first the nearest phalanx, and then the wrist, like its companion.

Extensor of second phalanx. The EXTENSOR SECUNDI INTERNODII POLLICIS, G, arises from the ulna for four inches below the anconeus, along the ulnar side of the ex- Origin. tensor of the metacarpal bone; and from the interosseous membrane, below, for one inch. Its tendon passing through a sheath in the annular ligament, distinct from that of the other two extensor Insertion. muscles, is directed along the dorsum of the thumb to be fixed to the base of the last phalanx.

Is lower than the preceding two. It is covered by the same muscles as the other extensors of the thumb, but it becomes superficial nearer the lower end of the radius. Below the annular ligament its tendon crosses the radial artery, and the extensors of the wrist.

Use. *Action.* Its use is similar to that of the extensor of the first phalanx. When the phalanges are straight, the two extensors will assist in carrying back the metacarpal bone.

Indicator muscle. The EXTENSOR INDICIS, H, (indicator) arises from the ulna for three or four inches, usually beyond the middle, and internal to the

tensor secundi internodii. H. Extensor indicis. I. Posterior annular ligament. *Arteries: a.* Posterior interosseous. *b.* Recurrent interosseous. *c.* Dorsal part of the anterior interosseous. *d.* Dorsal part of the radial. *e.* Dorsal branches to the thumb and fore finger. *f.* Dorsal carpal arch. *g.* Two posterior interosseous (ulnar) of the hand. *Nerves:* 2 Radial. 3. Posterior interosseous at its origin, and 4, near its ending in a swelling on the back of the carpus.

preceding muscles ; and from the interosseous ligament below. Near the annular ligament the tendon becomes free from muscular fibres, and passing through that band with the common extensor of the fingers, is applied to, and blends with the external tendon of that muscle in the expansion on the phalanx of the forefinger. Origin and insertion.

Until this muscle has passed the liganent it is covered by the superficial layer, but it is afterwards subaponeurotic.

Action. The muscle can point the fore finger even when the three inner fingers are bent, inclining it towards the others at the same time. And it will help the common extensor of the digitis in pulling back the hand. Use.

Dissection. To lay bare the supinator brevis, it will be necessary to detach the anconeus from the external condyle of the humerus, and to cut through the supinator longus and the radial extensors of the wrist. After those muscles have been divided, the fleshy fibres of the supinator are to be followed forwards to their insertion into the radius ; and that part of the origin of the flexor profundus digitorum, which lies on the outer side of the insertion of the brachialis anticus, is to be removed. Dissection of supinator brevis.

The SUPINATOR BREVIS, D, surrounds the upper end of the radius, except at the tubercle and along a slip of bone below it. It arises from a depression below the small sigmoid cavity of the ulna, from the external margin of the bone for two inches below that pit, and from the orbicular ligament of the radius and the external lateral ligament of the elbow joint. The fibres pass outwards, and are *inserted* into the upper third or more of the radius, except at the inner part, reaching downwards to the insertion of the pronator teres, and forwards to the hollowed anterior surface. Origin of short supinator; and insertion.

The supinator is concealed altogether at the posterior and external aspects of the limb by the muscles of the superficial layer ; and anteriorly the radial vessels and nerve lie over it. The lower border is contiguous to the extensor ossis metacarpi pollicis, only the posterior interosseous vessels (*a*) intervening. Through the substance of the muscle the posterior interosseous nerve (3) winds to the back of the limb. Overlying and contiguous parts.

Action. When the radius has been moved over the ulna as in pronation, the short supinator comes into play to bring that bone again to the outer side of the ulna. Use.

The *posterior interosseous artery* (fig. 88, *a*) is an offset from the common interosseous trunk (p. 286), and reaches the back of the forearm above the ligament between the bones. Appearing between the contiguous borders of the supinator brevis and extensor ossis metacarpi, the artery descends at first between the superficial and deep layers of muscles ; and afterwards, with a superficial position in the lower third of the forearm, along the tendon of the extensor carpi ulnaris as far as the wrist, where it ends by anastomosing with the carpal and anterior interosseous arteries. It furnishes *muscular* offsets to the contiguous muscles, except the two or three outer ; and the following recurrent branch :— Posterior interosseous artery between the layers of muscles, and superficial.

The *recurrent* branch (*b*) springs from the artery near the com- Its recurrent branch.

mencement, and ascends on or through the fibres of the supinator, but beneath the anconeus, to supply both those muscles and the elbow joint; and to anastomose with the superior profunda artery in the last-named muscle, as well as with the recurrent radial.

Interosseous nerve.

The *posterior interosseous nerve* (3) takes origin from the musculo-spiral trunk (p. 275), and winds backwards through the fibres of the supinator brevis. Escaped from the supinator, the nerve is

Position to muscles.

placed between the superficial and deep layers of muscles as far as the middle of the forearm. Much reduced in size at that spot, it sinks beneath the extensor of the second phalanx of the thumb, and runs on the interosseous membrane to the back of the carpus.

Termination on back of the carpus.

Finally the nerve enlarges beneath the tendons of the extensor communis digitorum, and terminates in filaments to the ligaments and the articulations of the carpus.

Its muscular offsets.

Branches. It furnishes offsets to all the muscles of the deep layer; and to those of the superficial layer with the exception of the three following, viz. anconeus, supinator longus, and extensor carpi radialis longior.

Radial artery on back of wrist.

RADIAL ARTERY AT THE WRIST (fig. 88). The radial artery (*d*), with its venæ comites, winds below the radius to the back of the carpus, and enters the palm of the hand at the first interosseous space, between the heads of the first dorsal interosseous muscle. At

Connections with parts around

first the vessel lies deeply on the external lateral ligament of the wrist joint, and beneath the tendons of the extensors of the metacarpal bone, E, and first phalanx of the thumb, F; but afterwards it is more superficial, and is crossed by the tendon of the extensor of the second phalanx of the thumb, G.

and nerves.

Offsets of the external cutaneous nerve entwine around the artery,

Branches are small.

and the radial nerve is superficial to it. Its *branches* are numerous but inconsiderable in size:—

To back of carpus,

a. The *dorsal carpal branch* (*f*) passes transversely beneath the extensor tendons, and forms an arch with a corresponding offset of the ulnar artery; with this arch the posterior interosseous artery joins.

dorsal interosseous,

From the carpal arch branches (*g*) descend to the third and fourth interosseous spaces, and constitute two of the three *dorsal interosseous arteries:* at the cleft of the fingers each divides into two, which are continued along the dorsum of the digits. In front they communicate with the digital arteries; and behind they are joined by the perforating branches of the palmar arch.

metacarpal branch,

b. The *metacarpal* or *first dorsal interosseous branch* (fig. 87, *b*), reaches the space between the second and third metacarpal bones, and anastomoses, like the corresponding arteries of the other spaces, with a perforating branch of the deep palmar arch. Finally it is continued to the cleft of the fingers, where it joins the digital artery of the superficial palmar arch, and gives small dorsal branches to the index and second fingers.

dorsal arteries of thumb

c. Two small *dorsal arteries of the thumb* (*c*) arise opposite the metacarpal bone, along which they extend, one on each border, to be distributed on its posterior aspect.

d. The *dorsal branch of the index finger* is distributed on the radial edge of that digit. and fore-finger.

The different divisions of the *annular ligament* may be seen more completely by cutting the sheaths of the ligament over the several tendons passing beneath. There are six separate compartments, and each is lubricated by a synovial membrane. The most external one lodges the first two extensors of the thumb. The next is a large hollow for the two radial extensors of the wrist; and a very small space for the extensor of the second phalanx of the thumb follows on the ulnar side. Farther to the inner side is the common sheath for the extensor of the fingers, and that of the fore finger; and then comes a slender compartment for the extensor of the little finger. Internal to all is the space for the extensor carpi ulnaris. The last muscle grooves the ulna; but the others lie in hollows in the radius in the order mentioned above, with the exception of the extensor minimi digiti which is situate between the bones. Sheaths of annular ligament. from without inwards. Bones grooved by the tendons; and not.

Dissection. If the supinator brevis be divided by a vertical incision, and reflected from the radius, its attachment to that bone will be better understood. To see insertion of supinator

The posterior interosseous nerve, and the offsets from its gangliform enlargement, may be traced more completely after the tendons of the extensor of the fingers and indicator muscle have been cut at the wrist. interosseous nerve.

The dorsal surface of the posterior interossei muscles of the hand may be cleaned, so that their double origin, and their insertion into the side, and on the dorsum of the phalanges, may be observed. Between the heads of origin of these muscles the posterior perforating arteries appear. and interossei muscles.

Section VII.

LIGAMENTS OF THE SHOULDER, ELBOW, WRIST, AND HAND.

Directions. The ligaments of the remaining articulations of the limb, which are still moist, may be examined at once; but if any of them have become dry, they may be softened by immersion in water, or with a wet cloth, whilst the student learns the others. Directions.

Dissection. For the preparation of the external ligaments of the shoulder-joint the tendons of the surrounding muscles, viz. subscapularis, supra and infraspinatus, and teres minor, must be detached from the capsule; and as these are united with it, some care will be needed not to open the joint. Dissection of external ligaments of shoulder.

Shoulder Joint. This ball and socket joint (fig. 89) is formed between the head of the humerus and the glenoid fossa of the scapula. Inclosing the articular ends of the bones is a fibrous capsule lined by a synovial membrane. A ligamentous band Shoulder joint; outline of.

(glenoid ligament) deepens the shallow scapular cavity for the reception of the large head of the humerus.

Looseness. The bones are but slightly bound together by ligamentous bands, for, on the removal of the muscles, the head of the humerus may be drawn from the scapula for the distance of an inch.

Capsular ligament. The *capsular ligament* (fig. 75, [5]) surrounds loosely the articular ends of the bones; it is thickened above and below, and receives fibres from the contiguous tendons.

Attachments At the upper edge it is fixed around the articular surface of the scapula, where it is connected with the long head of the triceps. At the lower edge the ligament is fixed (fig. 89) to the neck of the humerus close to the articular surface above, but at a little distance therefrom below; and its continuity is interrupted between the tuberosities (*b*) by the tendon of the biceps muscle, over which it is continued along the bicipital groove (fig. 75). On the inner side there is generally an aperture in the capsule, below the coracoid process, through which the synovial membrane of the joint is continuous with the bursa beneath the tendon of the subscapularis.

Aperture.

Muscles around. The following muscles surround the articulation;—above and behind are the supraspinatus, infraspinatus, and teres minor; below, the capsule is only partly covered by the subscapularis; but internally it is well supported by the last-named muscle.

Accessory band. On the front of the capsule is a rather thick band of fibres,—the *coraco-humeral* or *accessory* ligament (fig. 75, [8]), which springs from the base of the coracoid process of the scapula, and widening over the front of the joint, is attached to the margins of the bicipital groove, and to the tuberosities.

Dissection of internal ligaments. *Dissection.* To see the interior of the articulation cut circularly through the capsule near the scapula. When this has been done the attachment of the capsule to the bones, the glenoid ligament, and the tendon of the biceps will be manifest.

Tendon of the biceps. The *tendon of the biceps* muscle arches over the head of the humerus, and serves the purpose of a ligament in restraining the upward and outward movements of that bone. It is attached to the upper part of the glenoid fossa of the scapula (fig. 89, *d*), and is united on each side with the glenoid ligament. At first flat, it afterwards becomes round, and entering the groove between the tuberosities of the humerus, it is surrounded by the synovial membrane.

Glenoid ligament. The *glenoid ligament* (fig. 89, *c*) is a firm fibro-cartilaginous band, which surrounds the fossa of the same name, increasing it for the reception of the head of the humerus. It is about two lines in width, and is connected in part with the sides of the tendon of the biceps; but most of its fibres are fixed separately to the margin of the glenoid fossa.

Synovial membrane. The *synovial membrane* lines the articular surface of the capsule, and is continued through the aperture on the inner side to join the bursa beneath the subscapular muscle. The membrane is reflected around the tendon of the biceps, and lines the bicipital groove of the humerus.

Articular surfaces (fig. 89). The convex articular head of the humerus is two or three times larger than the hollow in the scapula, and forms rather less than the half of a sphere. The head of the bone is supported on a neck, which is joined to the shaft at an angle as in the femur, and a rotatory movement is possessed by the humerus in consequence. Surface of humerus

The glenoid surface of the scapula is oval in form with the large end down, and is very shallow; it is not nearly large enough to cover the head of the humerus. f scapula.

Movements. In this joint there is the common motion in four directions, with the circular or circumductory; and in addition a movement of rotation. Kinds of movement.

In the *swinging* or to and fro *movement*, the carrying forwards of the humerus constitutes flexion, and the moving it backwards, ex- Flexion and

Fig. 89.*

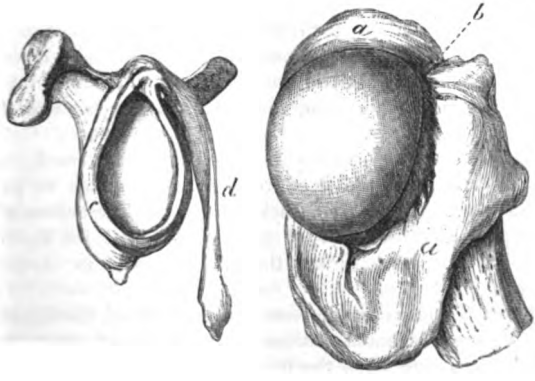

tension. Flexion is freer than extension; and when the joint is most bent the scapula, rotating on its axis, follows the head of the humerus, so as to keep the centre of the glenoid fossa applied to the middle of the articular surface of the arm-bone. In extension the articular surface of the scapula does not move after the humerus. extension. Scapula moves in flexion not in extension.

During these movements the head of the bone rests in the bottom of the glenoid fossa, turning forwards and backwards around a line representing the axis of the head and neck; and it cannot be dislodged by either the rapidity or the degree of the motion. Movements of humerus.

The muscles have more influence than the loose capsule in controlling the swinging motion. Muscles, their use.

Abduction and *adduction.* When the limb is raised, it is abducted, and when depressed, adducted; and in both cases the humerus rolls on the scapula which is fixed.

* View of the interior of the shoulder-joint. *a.* Attachment of the capsule to the neck of the humerus. *b.* Interval of the bicipital groove. *c.* Glenoid ligament around the glenoid fossa. *d.* Tendon of the biceps fixed to the top of the fossa.

Abduction. State of bone and capsule.

During abduction the head of the humerus descends to the lower and larger part of the glenoid fossa, and projects beyond it against the capsule; whilst the great tuberosity rubs against the arch of the acromion. In this condition a little more movement down of the head either by muscles depressing it, or by force elevating the farther end of the bone, will throw it out of place, giving rise to dislocation.

Adduction. Bone and capsule.

In adduction the head of the bone rises into the socket, the limb meets the trunk, and the tense capsule is set at rest. After the reduction of a dislocation the limb is fixed to the side of the body as security against further displacement.

Circumduction.

In *circumduction* the humerus passes in succession through the four different states before mentioned, and the limb describes a cone, whose apex is at the shoulder and base at the digits.

Rotation in, state of bone;

Rotation. There are two kinds of rotatory movement, viz. in and out; and in each the motion of the head and shaft of the bone has to be considered.

In rotation in, the great tuberosity is turned forwards, and the head rolls from before back across the glenoid fossa so as to project behind. The shaft is moved forwards round a line lying on its inner side, which reaches from the centre of the head to the inner condyle.

and out, state of bone,

In rotation out, the osseous movements are reversed: thus the tuberosity turns back, the head rolls forward so as to project in front, and the shaft is carried back around the line before said.

and capsule.

The upper thickened part of the capsule will be tightened in rotation, but the muscles are the chief agents in checking the movements.

Dissection of the elbow joint.

Dissection. To make the necessary dissection of the ligaments of the elbow, the brachialis anticus must be taken away from the front, and the triceps from the back of the joint. The muscles connected with the outer and inner condyles of the humerus, as well as the supinator brevis and the flexor profundus, are to be removed. With a little cleaning the four ligaments—anterior, posterior, and two lateral—will come into view.

The interosseous membrane between the bones of the forearm will be prepared by the removal of the muscles on both surfaces.

Bones forming the elbow joint.

THE ELBOW JOINT (fig. 90). In this articulation the lower end of the humerus is received into the hollow of the ulna, so as to produce a hinge-like arrangement; and the upper end of the radius assists to form part of the joint. Where the bones touch the surfaces are covered with cartilage, and their articular ends are kept in place by the following ligaments:—

The ligaments are

External lateral.

The *external lateral ligament* is a roundish fasciculus, which is attached by one end to the outer condyle of the humerus, and by the other to the orbicular ligament around the head of the radius. A few of the posterior fibres pass backwards to the external margin of the ulna.

Internal lateral.

The *internal lateral ligament* is triangular in shape. It is pointed at its upper extremity, and is connected to the inner condyle of the

humerus. The fibres diverge, and are inserted in this way:—The anterior, which are the strongest, are fixed to the edge of the coronoid process; the posterior are attached to the side of the olecranon; whilst a few middle fibres join a transverse ligamentous band over the notch between the olecranon and the coronoid process. The ulnar nerve is in contact with the ligament; and vessels enter the joint by an aperture beneath the transverse band.

A notch on inner side of the joint.

Fig. 90.*

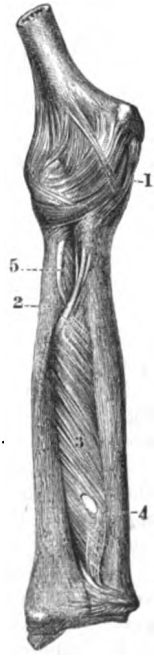

Anterior ligament.

The *anterior ligament* is thin, and its fibres are separated by intervals in which masses of fat are lodged. By its upper edge the ligament is inserted into the front of the humerus, and by its lower into the front of the coronoid process and the orbicular ligament. The brachialis anticus muscle covers it.

Posterior ligament.

The *posterior ligament* is much thinner and looser than the anterior and is covered completely by the triceps muscle. Superiorly it is attached to the humerus above the fossa for the olecranon: and inferiorly it is inserted into the olecranon. Some few fibres are transverse between the margins of the fossa before mentioned.

Dissection

Dissection. Open the joint by an incision across the front near the humerus, and disarticulate the bones, in order that the articular surfaces may be seen.

Synovial membrane.

The *synovial membrane* of the joint passes from one bone to another along the inner surface of the connecting ligaments. It projects between the radius and the orbicular ligament, and serves for the joint of the head of that bone with the small sigmoid cavity of the ulna.

Lower end of the humerus.

Articular surfaces. The humerus presents inferiorly two distinct articular faces for the bones of the forearm. The one for the radius, on the outer side, consists of a rounded eminence (capitellum) on the front of the bone, which is covered with cartilage only on the anterior aspect. The surface in contact with the ulna is limited internally and externally by a prominence, and hollowed out in the centre (trochlea). On the front of the humerus above the articular surface are two depressions which receive the coronoid process and the head of the radius during flexure of the joint; and on the posterior aspect is a large fossa for the reception of the olecranon in extension of the joint.

Two articular surfaces, and three fossæ.

End of the ulna.

On the end of the ulna the large sigmoid cavity is narrowed in the centre, but expanded in front and behind (fig. 91). A slightly

* The ligaments of the elbow joint, and the shaft of the radius and ulna (Bourgery and Jacob).—1. Capsule of the elbow joint. 2. Oblique ligament. 3. Interosseous ligament. 4. Aperture for blood-vessels. 5. Tendon of the biceps.

raised line extends from front to back, and is received into the hollow of the trochlea of the humerus. Across the bottom of the cavity the cartilage is wanting completely, or for a greater or smaller distance.

End of the radius. The end of the radius presents a circular depression with a raised margin. In the bent state of the joint the hollow of the radius fits on the outer eminence of the humerus, and the bone is supported during rotation of the limb.

Kind of motion: *Movement.* This joint is like a hinge in its movements, and permits only flexion and extension.

bending. In *flexion* the bones of the forearm move forwards, each on its own articular surface, so as to leave the back of the humerus uncovered. The extent is checked by the meeting of the bones of the arm and forearm. Owing to the slanting surface of the humerus the hand falls inside the limb when the joint is fully bent.

state of ligaments; The ligaments are relaxed, with the exception of the following, viz. the posterior, and the hinder part of the internal lateral.

extending. In *extension* the ulna and radius are carried back over the articular surface of the humerus until they come into a line with the arm-bone. This movement is checked by the olecranon touching the humerus.

state of ligaments; The anterior ligament, and the fore part of the internal lateral ligament are made tight, but the hinder fibres of the internal lateral are relaxed.

Radius is joined to ulna. UNION OF THE RADIUS AND ULNA. The radius is connected with the ulna at both ends by means of distinct ligaments and synovial membrane; and the shafts of the bones are united by interosseous ligaments.

At the upper end by *Upper radio-ulnar articulation.* In this joint the head of the radius is received into the small sigmoid cavity of the ulna, and is kept in place by the following ligamentous band:—

orbicular ligament around the head of the bone, The *annular* or *orbicular ligament* (fig. 91, *a*) is about one third of an inch wide, and is stronger behind than before; it is placed around the prominence of the head of the radius, and is attached to the anterior and posterior edges of the small sigmoid cavity of the ulna. Its upper border, the widest, is connected with the ligaments of the elbow joint; but the lower is free, and is applied around the neck of the radius. In the socket formed by this ligament and the cavity of the ulna, the radius moves freely.

and synovial membrane. The *synovial membrane* is a prolongation of that lining the elbow joint; it projects inferiorly between the neck of the radius and the lower margin of the annular ligament.

Union of the shafts. *Ligaments of the shafts of the bones.* The aponeurotic stratum connecting together the bones in nearly their whole length consists of the two following parts:—

Radius is joined in the middle by interosseous membrane: The *interosseous membrane* (fig. 90, [3]) is a thin fibrous layer, which is attached to the contiguous margins of the radius and ulna, and forms an incomplete septum between the muscles on the front and back of the forearm. Most of its fibres are directed obliquely

inwards towards the ulna, though a few on the posterior surface have an opposite direction. Superiorly the membrane is wanting for a considerable space, and through the interval the posterior interosseous vessels pass backwards. Some small apertures exist in it for the passage of vessels; and the largest of these (4) is about two inches from the lower end, through which the anterior interosseous artery turns to the back of the wrist. The membrane gives attachment to the deep muscles.

this is deficient above.

Fig. 91.*

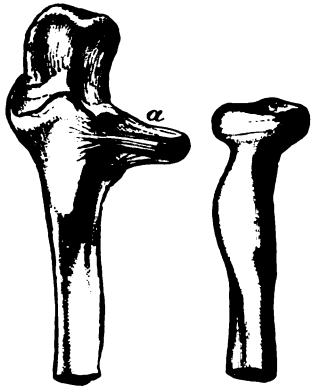

The *round ligament* (fig. 90, 2) is a slender band above the interosseous membrane, whose fibres have a direction opposite to those of the membrane. By one end it is fixed to the front of the coronoid process, and by the other to the radius below the tubercle. The ligament divides into two the space above the interosseous membrane. Oftentimes this band is not to be recognised.

By round ligament.

The lower radio-ulnar articulation cannot be well seen till after the examination of the wrist joint (p. 317).

The lower end after.

Movement of the radius. The radius moves forwards and backwards around the ulna. The forward motion, directing the palm of the hand towards the ground, is called pronation; and the backward movement, by which the palm of the hand is placed up, is named supination.

Kind of motion of radius,

In *pronation* the upper end of the bone rotates within the band of the orbicular ligament without shifting its position to the ulna. The lower end, on the contrary, moves over the ulna from the outer to the inner side, describing half a circle; and the shaft crosses obliquely that of the ulna.

pronation

In *supination* the lower end of the radius turns backwards over the ulna; the shafts come to be placed side by side, the radius being external; and the upper end rotates from within out in its circular band.

supination;

In these movements the radius revolves round a line, internal to the shaft, which is prolonged upwards through the neck and head of the bone, and downwards through the centre of a circle of which the small sigmoid cavity of the ulna is a segment (Ward).

motion around an axis;

The upper end of the bone is kept in place by the orbicular ligament; the lower end by the triangular fibro-cartilage; and the shafts are united by the interosseous ligament, which is tightened in supination, and is relaxed in pronation.

use of ligaments;

In fracture of either bone the movements cease; in the one case

in fracture

* View of the orbicular ligament (*a*) of the radius, which retains the upper end of the bone against the ulna.

motion ceases. because the radius cannot be moved except it is entire ; and in the other because the broken ulna cannot support the revolving radius.

Dissection. *Dissection.* To see the ligaments of the wrist-joint, the tendons and the annular ligaments must be removed from both the front and back : and the fibrous structures and the small vessels should be taken from the surface of the ligaments.

Bones forming wrist. THE WRIST JOINT (fig. 92). The lower end of the radius, and the first row of the carpal bones, except the os pisiforme, enter into the wrist-joint.

united by Four ligaments maintain in contact the osseous surfaces, viz. anterior and posterior, and two lateral. The ulna is shut out from this articulation by means of a piece of fibro-cartilage.

Fig. 92.*

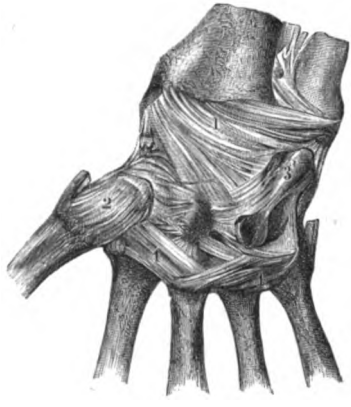

external lateral, The *external lateral ligament* is a short and strong band, which intervenes between the styloid process of the radius and the outer part of the scaphoid bone.

internal lateral, The *internal lateral ligament* is smaller than the external, but is longer than it. It is attached by one end to the styloid process of the ulna, and by the other to the rough, upper part of the cuneiform bone. Some of the anterior fibres are continued to the pisiform bone.

anterior and The *anterior ligament* (fig. 95, [1]) takes origin from the radius and the fibro-cartilage, and is inserted into the first row of carpal bones, except the pisiform, at the anterior surface.

posterior ligament. The *posterior ligament* (fig. 95, [1]) is membranous, like the anterior, and its fibres are directed downwards and inwards. Superiorly it is attached to the radius and the fibro-cartilage ; and inferiorly it is fixed, like the anterior, to the three outer carpal bones of the first row on the posterior aspect.

Dissection. *Dissection.* To see the form of the articulating surfaces, the joint may be opened by a transverse incision through the posterior ligament, near the bones of the carpus.

Surface of radius. *Articular surfaces* (fig. 93). The end of the radius, and the fibro-cartilage (*c*) uniting it with the ulna, form an arch for the reception

* Front view of the articulations of the wrist joint, and carpal and metacarpal bones (Bourgery and Jacob).—1. Anterior ligament of the wrist joint. 2. Capsule of the joint of the metacarpal bone of the thumb with the os trapezium. 3. Pisiform bone, with its separate joint and ligamentous bands. 4. Transverse bands to the head of the metacarpal bones.

of the carpal bones; and the surface of the radius is divided by a prominent line into an external triangular, and an internal square impression. The three carpal bones of the first row constitute a convex eminence (fig. 94), which is received into the hollow before mentioned in this way;—the scaphoid bone (*a*) is opposite the external mark of the radius; the semilunar bone (*b*) touches the square impression, and part or all of the triangular fibro-cartilage; whilst the cuneiform bone (*c*) is in contact with the capsule (Henle), and sometimes with part of the fibro-cartilage.

Of first row of carpal bones.

Surfaces touching.

The *synovial membrane* has the arrangement common to simple joints. This joint communicates occasionally with the lower radio-ulnar articulation by means of an aperture in the fibro-cartilage separating the two.

Synovial sac.

Movement. The wrist is a condyloid articulation, and possesses angular motion in four different directions, with circumduction.

Kind of motion:

Flexion and extension. In flexion the hand is moved forwards and inwards, whilst the carpus rolls on the radius from before back, and projects behind, stretching the posterior ligament. In extension the hand is carried backwards and outwards, and the row of carpal bones moves in the opposite direction, viz. from behind forwards, so as to cause the anterior ligament to be tightened. The hinder movement is freer than the forward.

flexion; extension;

Abduction and *adduction.* The row of carpal bones moves transversely inwards in the former, and outwards in the latter state; and the movement is freer towards the ulnar than the radial side.

Abduction.

The lateral ligaments are put on the stretch, the inner in abduction and the outer in adduction; and the motion is limited on the outer side by the meeting of the styloid process of the radius with the scaphoid bone.

State of ligaments.

Circumduction. The hand describes a cone in this movement, whose apex is at the wrist and base at the digits; and it moves more freely in extension and adduction than in the opposite directions.

Circumduction.

Lower Radio-ulnar Articulation. In this articulation the convexity at the end of the ulna is received into a concavity on the radius;—an arrangement just the opposite to that between the upper ends of the bones.

Lower ends of radius and ulna joined by

The chief bond of union between the bones is a strong fibro-cartilage; but a kind of *capsule* consisting of scattered fibres; surrounds loosely the end of the ulna.

capsule.

Fig. 93.*

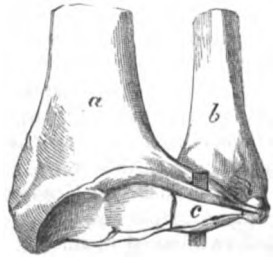

The *triangular fibro-cartilage* (fig. 93, *c*) is placed transversely beneath the end of the ulna, and is thickest at its margins and apex. By its base the cartilage is fixed to the ridge which separates the carpal from the ulnar articulating

Triangular fibro-cartilage.

* The wrist joint opened to show the arch formed by the radius with the uniting fibro-cartilage, *c*. *a*. Radius. *b*. Ulna.

Attachments and connections. surface of the radius; and by its apex to the styloid process of the ulna, and the depression at the root of that point of bone. Its margins are united with the contiguous anterior and posterior ligaments of the wrist joint; and its surfaces enter into different joints, viz., the wrist, and the lower radio-ulnar. It serves to unite the radius and ulna, and to form part of the socket for the carpal bones. Occasionally it is perforated by an aperture.

Synovial membrane. The *synovial membrane* (membrana sacciformis) is very loose, from which circumstance it has received its name, and ascends between the radius and the ulna: it is separated from that of the wrist-joint by the triangular fibro-cartilage.

Use. The motion in this articulation is referred to with the movements of the radius (p. 315).

Bones are joined into two rows. UNION OF THE CARPAL BONES. The several bones of the carpus are united into two rows by small dorsal, palmar, and interosseous bands; and the two rows are connected to each other by wide separate ligaments.

Dissection of carpal and metacarpal joints. *Dissection.* The articulation of the carpal bones with each other will be prepared by taking away all the tendons from the hand, and cleaning carefully the whole of the connecting ligamentous bands. Two distinct ligaments from the pisiform bone to the unciform and fifth metacarpal are to be defined in the palm.

At the same time the ligamentous bands uniting the metacarpal with the carpal bones and with one another should be dissected.

How first row is united. *Bones of the first row* (fig. 94). The os semilunare is united to the lateral bones, viz. scaphoid and cuneiform by a *dorsal* (fig. 94, *d*), and a *palmar* transverse band; as well as, it is said, by an *interosseous* ligament at the upper part of the contiguous surfaces.*

Separate ligaments of pisiform bone. The pisiform bone is articulated to the front of the cuneiform by a distinct *capsule* and a *synovial* membrane (fig. 92, [3]). It has further two special firm ligaments;—one of these is attached to the process of the os unciforme, and the other to the base of the fifth metacarpal bone.

Second row is like first. The *bones of the second row* (fig. 94) are connected together in the same way as those of the first, viz. by a *dorsal* (*i*) and a *palmar* band of fibres from one bone to another. Between the contiguous rough surfaces of the several ossicles are *interosseous* ligaments, one in each interval.

A gliding movement. *Movement.* Only a small degree of gliding motion is permitted between the different carpal bones, in consequence of the flattened articular surfaces, and the interosseous ligaments uniting one to another; and this is less in the second than in the first row.

Transverse carpal joint, anterior, posterior, *One row with another* (transverse carpal joint, fig. 94). The two rows of carpal bones are connected by an anterior and posterior, and two lateral ligaments.

The *anterior ligament* (*p*) consists of strong irregular fibres, and intervenes between the two rows (except the pisiform) on the palmar aspect. The *posterior* ligament, which is longer and looser,

* Interosseous ligaments in this row, distinct from the other bands, can scarcely be said to exist.

and the greater number of whose fibres are transverse, has a corresponding attachment on the dorsal aspect of the same bones.

Of the *lateral ligaments* the external (*k*) is the best marked, and extends between the os trapezium and the scaphoid bone; the internal ligament (*l*) reaches between the cuneiform and unciform bones. and lateral ligaments.

Dissection. After the division of the lateral and posterior ligaments, the one row of bones may be separated far enough from the other, to allow a sight of the articular surfaces. Dissection.

Articular surfaces. The first row of carpal bones (except pisiform) forms internally an arch with the scaphoid (*a*), semilunar (*b*) and cuneiform bone (*c*), whose hollow is turned towards the second; and externally a prominence with the scaphoid (*a*), which is received into a concavity in the other row. In the second row the os magnum (*g*) and os unciforme (*h*) present a condyloid projection, which is received into the arch before mentioned; but the two outer bones (trapezium and trapezoid, *e* and *f*) are much below the level of the others, and form a slight hollow for the reception of the outer part of the scaphoid bone. Surface of each row in contact.

Fig. 94.*

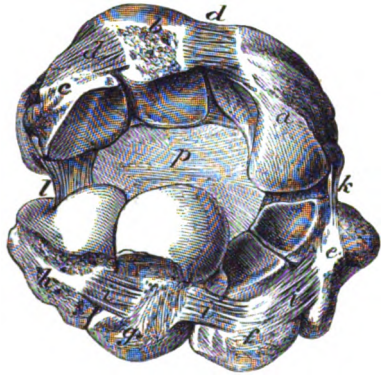

One *synovial membrane* serves for the articulation of all the carpal bones, except the pisiform with the cuneiform. Lining the joint between the two rows of the carpus, the membrane sends upwards and downwards prolongations between the individual bones. The offsets upwards are two, and they sometimes join the synovial membrane of the wrist joint; but the offsets in the opposite direction are three, and may be continued to all, or only to some of the articulations between the four inner metacarpal with their carpal bones. One synovial membrane for the carpal bones, and some metacarpals

Movements. The transverse carpal joint is partly condyloid, but only forward and backward motion is permitted. All lateral and circumductory movement is arrested, if the rows are closely applied together, by the scaphoid striking against the os magnum on the one side, and the cuneiform against the unciform on the other. Kind of motion.

Flexion. As the hand is brought forwards the lower row of carpal Flexion.

* Articulations of one carpal bone with another, and of the two rows with each other. The joint between the two rows is opened behind. *a.* Scaphoid bone. *b.* Semilunar, *c.* Cuneiform. *d.* Dorsal transverse bands between those bones. *e.* Trapezium bone. *f.* Trapezoid. *g.* Os Magnum. *h.* Unciform. *i.* Dorsal transverse bands joining the bones. *k.* External lateral ligament of the intercarpal joint. *l.* Internal lateral. *p.* Anterior ligament.

bones moves backwards, and renders prominent the posterior ligament. This motion is also brought into play in full bending of the wrist.

Extension. *Extension.* The backward movement is freer than flexion. As the lower carpal row moves towards the palm, its progress is checked by the anterior ligament of the joint, and by the strong flexor tendons.

Metacarpal bones joined by bases

UNION OF THE METACARPAL BONES. The metacarpal bones of the four fingers are connected at their bases by the following ligaments :—A superficial *dorsal* (fig. 95) and *palmar* fasciculus of fibres passes transversely from one bone to the next ; and the bands in the palm are the strongest (fig. 92). Besides, there is a short *interosseous* ligament between the contiguous rough surfaces of the bones.

Fig. 95.*

by side union

Lateral union. Where the metacarpal bones touch they are covered by cartilage ; and the articular surfaces are furnished with prolongations of the synovial membrane serving for their articulation with the carpus.

and by their heads.

At their anterior ends the same four metacarpal bones are connected by the deep *transverse ligament*, which was seen in the dissection of the hand (p. 299).

Carpal and metacarpal joint :

UNION OF THE METACARPAL AND CARPAL BONES. The metacarpal bones of the fingers are articulated with the carpal bones after one plan ; but the bone of the thumb has a separate joint.

that of the thumb.

The *metacarpal bone of the thumb* articulates with the os trapezium ; and the ends of the bones are incased in a separate capsular ligament (fig. 92, ²). The joint is furnished with a *synovial membrane* which is simple in its arrangement.

Motion.

The *thumb-joint* possesses angular movement in opposite directions, with opposition and circumduction, thus :—

Bending.

Flexion and extension. When the joint is flexed the metacarpal bone is brought into the palm of the hand, without the ball of the thumb being turned to the tips of the fingers. Extension of the joint is very free, and by it the metacarpal bone is removed from the palm towards the outer border of the forearm.

Extending.

Lateral motion and

Abduction and *adduction.* By these movements the metacarpal bone is placed in contact with, or removed from the fore finger.

* Posterior ligaments of the wrist, and carpal and metacarpal bones (Bourgery and Jacob). 1. Posterior radio-carpal. 2. Carpo-metacarpal joint of the thumb.—3, 3. Transverse bands between the bases of the metacarpal bones.

Opposition. In this movement the ball of the thumb is turned towards the tip of each finger by a half circumductory motion of the metacarpal bone; and in picking up a pin the joints of the thumb, and the two last joints of the fingers will be bent. opposition.

The metacarpal bones of the fingers receive longitudinal bands from the carpal bones on both aspects, thus :— Joints of other fingers

The *dorsal ligaments* (fig. 95) are two to each, except to the bone of the little finger. The bands of the metacarpal bone of the fore finger come from the os trapezium and os trapezoides; those of the third metacarpal are attached to the os magnum and os trapezoides; the bone of the ring finger receives its bands from the os magnum and os unciforme; and to the fifth metacarpal bone there is but one ligament from the unciform. through dorsal

The *palmar ligaments* (fig. 92) are weaker and less constant than the dorsal. There is one to each metacarpal bone, except that of the little finger. These ligaments may be oblique in direction; and a band may be divided between two, as in the case of the ligament attached to the os trapezium and the second and third metacarpals. Sometimes one or more may be wanting. and palmar bands.

On the ulnar side of the metacarpal bone of the middle digit is a longitudinal *lateral band*, which is attached behind to the os magnum and unciforme, and before to the rough ulnar side of the base of the above mentioned bone. Sometimes this band isolates the articulation of the last two metacarpals with the unciform bone from the remaining carpo-metacarpal joint; but more frequently it is divided into two parts, and does not form a complete partition. Lateral band:

This band may be seen by opening behind the articulation between the unciform and the last two metacarpal bones; and by cutting through the transverse ligaments joining the third and fourth metacarpals so as to allow their separation. how seen.

Movement. Scarcely any appreciable antero-posterior movement exists in the articulations of the bases of the metacarpal bones of the fore and middle fingers; but in the ring and little fingers the motion is greater, with slight abduction and adduction. Gliding motion.

Dissection. The articulating surfaces of the bones in the carpo-metacarpal articulation may be seen by cutting through the rest of the ligaments on the posterior aspect of the hand. Dissection.

Articular surfaces. The metacarpal bone of the fore finger presents a hollowed articular surface, which receives the prominence of the os trapezoides, and articulates laterally with the os trapezium and os magnum. The middle finger metacarpal articulates with the os magnum. The metacarpal bone of the ring finger touches the unciform bone and the os magnum. And the little finger bone is opposed to the os unciforme. Articular surfaces, and contact.

Synovial membranes. Usually two synovial membranes are interposed between the carpal and metacarpal bones, viz. a separate one for the bone of the thumb, and offsets of the common carpal synovial sac (p. 319) for the others. Sometimes there is a distinct synovial sac for the articulation of the os unciforme with the two inner metacarpals. Synovial sacs, two or three.

Interosseous ligaments, metacarpal, and carpal.

Interosseous ligaments. The interosseous ligaments between the bases of the metacarpal bones may be demonstrated by detaching one bone from another. There are also strong fibrous pieces between all the carpal bones in the second row; and slight ones are described as present on each side of the os semilunare in the first row.

Dissection of finger joints.

Dissection. For the examination of the joint between the head of the metacarpal bone and the first phalanx of the finger, it will be requisite to clear away tendons and the tendinous expansion around it. A lateral ligament on each side, and an anterior thick band are to be defined. One of the joints may be opened to see the articular surfaces.

The same dissection may be made for the articulations between the phalanges of the finger.

Metacarpal bones and phalanges:

UNION OF METACARPAL BONE AND FIRST PHALANX (fig. 96). In this joint the convex head of the metacarpal bone is received into the glenoid fossa of the phalanx, and the two are retained in contact by the extensor and flexor tendons, and by the following ligaments:—

Fig. 96.*

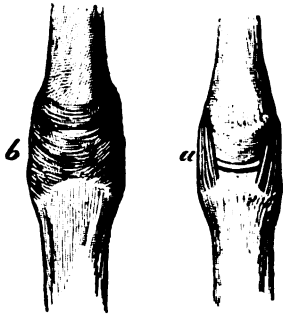

latera ligament,

The *lateral ligament* (*a*) is the same on both sides of the joint. Each is triangular in form; it is attached by its upper end to the tubercule on the side of the head of the metacarpal bone, and below it is inserted into the phalanx and the anterior ligament.

anterior ligament,

The *anterior ligament* (*b*) is a longitudinal band, which is fixed firmly to the phalanx, but loosely to the metacarpal bone. It is fibro-cartilaginous in texture, and is grooved for the flexor tendon: to its sides the lateral ligaments are united.

posterior.

Covering the upper part of the joint is the extensor tendon; this takes the place of a dorsal ligament, and sends down an expansion on each side, which serves as a capsule to the articulation. The

Synovial sac.

synovial membrane of the joint is a simple sac.

Joint of thumb.

In the articulation of the thumb two sesamoid bones are connected with the anterior ligament, and receive most of the fibres of the lateral ligaments.

Kind of motion.

Movements. Motion in four opposite directions, and circumduction, exist in these condyloid joints.

Extending.

Extension and flexion. The phalanx moves backwards in extension, so as to give an angle with the metacarpal bone. The anterior ligament and the flexor tendons are stretched, and control the move-

Bending.

ment. In flexion the phalanx glides forwards under the head of the metacarpal bone, and leaves this exposed to form the knuckle when the finger is shut. The lateral ligaments and the extensor tendon are put on the stretch as the joint is bent.

Abduction and *adduction* are the lateral movements of the finger from or towards the middle line of the hand. The lateral ligament of the side of the joint which is rendered convex will be tightened, and the other will be relaxed. Lateral motion.

The *circumductory* motion is less impeded in the thumb, and in the fore and little fingers than in the others; and in the thumb it allows the turning of the last phalanx towards the other digits in the movement of opposition. Circumductory.

UNION OF THE PHALANGES. The ligaments of these joints are similar to those in the metacarpo-phalangeal articulation, viz. two lateral and an anterior. Joints of the phalanges have

The *lateral ligaments* are triangular in form. Each is connected by its apex to the side of the phalanx near the front; and by its base to the contiguous phalanx and the anterior ligament. lateral and

The *anterior ligament* has the same mode of attachment between the extremities of the bones as in the metacarpo-phalangeal joint, but it is not so strong; and the extensor tendon takes the place of a posterior band as in that articulation. anterior ligament.

There is a simple *synovial membrane* present in the joint. Synovial sac.

The joint of the second with the last phalanx is like the preceding in the number and disposition of its ligaments; but all the articular bands are much less strongly marked. Last joint.

Articular Surfaces. The anterior end of each phalanx is marked by a pulley-like surface. The posterior end presents a transversely hollowed fossa, and is provided with a crest which fits into the central depression of the opposed articular surface. Surface of the bones.

Movements. The two interphalangeal joints can be bent and straightened like a hinge. Kind of motion.

Flexion and extension. In flexion, the farther phalanx moves under the nearer in each joint, and the motion is checked by the lateral ligaments and the extensor tendon: in the joint between the middle and the metacarpal phalanx this movement is most extensive. Bending.

In extension the farther phalanx comes into a straight line with the nearer one, and the motion is stopped by the anterior ligament and the flexor tendons. Extending.

TABLE OF THE CHIEF ARTERIES OF THE UPPER LIMB.

The subclavian is continued in the arm by . . .

1. Axillary artery .
- Superior thoracic
- acromial thoracic . . . → Muscular; inferior acromial; humeral thoracic.
- long thoracic
- alar thoracic
- subscapular . . . . → Dorsal artery . → Infrascapular; muscular
- external mammary
- anterior circumflex
- posterior circumflex.

2. brachial artery .
- To coraco-brachialis
- superior profunda . . . → Muscular to triceps; and anconeus; anastomotic.
- nutritious
- inferior profunda . . . → Muscular to triceps; anastomotic.
- anastomotic
- muscular.

3. radial artery .
- Recurrent
- muscular
- superficial volar
- posterior carpal
- anterior carpal
- metacarpal
- dorsal of the thumb.
- of the index finger
- princeps pollicis
- radialis indicis
- deep arch . . . . → Recurrent; perforating; interosseous; communicating.

4. ulnar artery
- Anterior recurrent
- posterior recurrent
- interosseous . . . . → Anterior . . → Nutritious muscular.
- posterior . . → Recurrent muscular.
- muscular
- dorsal of the hand, or metacarpal . . . . → Dorsal carpal; metacarpal or interosseous.
- anterior carpal
- superficial arch . → Communicating; four digital branches; cutaneous; muscular.

TABLE OF THE SPINAL NERVES OF THE UPPER LIMB.

BRACHIAL PLEXUS gives off below the clavicle

- Anterior thoracic — Superficial; deep.
- subscapular — Superior; inferior; long.
- circumflex — Articular; cutaneous; to teres minor; to deltoid.
- nerve of Wrisberg.
- internal cutaneous — Small cutaneous anterior of forearm; posterior of forearm.
- musculo-cutaneous — To coraco-brachialis; biceps and brachialis anticus; cutaneous external of forearm; articular to carpus.
- median — To pronator teres; to muscles of forearm, except flexor ulnaris and part of profundus; anterior interosseous; cutaneous palmar; to muscles of thumb in part; five digital branches.
- ulnar — Articular to elbow; to flexor carpi ulnaris; to flexor profundus in part; cutaneous branch of forearm and palm; dorsal cutaneous of the hand; superficial palmar division — Communicating; two digital branches; deep palmar nerve.
- musculo-spiral — Internal cutaneous; to triceps; and anconeus; external cutaneous; to supinator and extensor radialis longus; posterior interosseous — Muscular; articular; radial — Cutaneous of back of thumb, and of first two fingers and half the next.

CHAPTER IV.

DISSECTION OF THE THORAX.

SECTION I.

CAVITY OF THE THORAX.

Definition.

THE cavity of the thorax is the space included by the spinal column, the sternum, and ribs, and by certain muscles in the intervals of the bony framework. In it the organs of respiration, and the heart with its great vessels are lodged: and through it the gullet, and some vessels and nerves are transmitted.

Contents of cavity.

Dissection to open thorax.

Dissection. Supposing the soft parts covering in front the bony parietes of the thorax to have been examined and taken away, the cavity is to be opened by removing a portion of the anterior boundary. To make a sufficient opening in the thorax, the sternum is to be sawn through opposite the interval between the first two ribs, and again between the cartilages of the fifth and sixth ribs. After detaching the lining membrane (pleura) from the inner surface of the chest, the student is to cut through the true ribs, except the first and seventh,* as far back as he can conveniently reach. The loose sternum and the ribs can be removed by dividing the internal mammary vessels, the triangularis sterni, and the intercostal muscles in the first and sixth spaces. The bag of the pleura, and the cavity with its contents, will be now ready for examination.

Sternum to be kept.

The sternum and the cartilages of the ribs will be required hereafter for the dissection of the ligaments.

Form in general.

Form. The included cavity is irregularly conical, with the apex above and the base down; and it appears, from the collapsed state of the lungs, to be only partly filled by the contained viscera, but during life the whole of the now vacant space is occupied by the expanded lungs. On a horizontal section its shape would appear somewhat cordiform; for the cavity is flattened on the sides, is diminished in the middle line by the prominent spinal column, and is projected backwards on each side of the spine.

On a cross section.

Boundaries.

Boundaries. On the sides are the ribs with their intercostal muscles; whilst in front is the sternum; and behind is the spine.

* The student must be mindful to leave those ribs uncut; the division of them will not be advantageous to him, and will injure the dissection of the neck and abdomen.

The base is constructed at the circumference by the last dorsal vertebra behind, by the end of the sternum before, and by the ribs on the side; whilst the space included by the bones is closed by the diaphragm. The base,

The base is wider transversely than from front to back, and is convex towards the chest; though at certain spots it projects more than at others. Thus in the centre it is lower than at the sides, and is on a level with the base of the xiphoid cartilage. On the right side it rises to a level with the upper border of the fifth rib near the sternum; and on the left, to the corresponding part of the upper border of the sixth rib.* From the lateral projections, the diaphragm slopes suddenly towards its attachment to the ribs, but more behind than before, so as to leave a narrow interval between it and the wall of the chest. The level of this attached edge will be marked by an oblique line, over the side of the chest, from the base of the xiphoid cartilage to the tenth rib; but it differs slightly on the two sides, being rather lower on the left (fig. 97). surface, and height: its side level.

The apex of the space is continued higher than the osseous boundary, and reaches into the root of the neck. Its highest point is not in the middle line, for there the windpipe, bloodvessels, &c. lie; but is prolonged on each side for an inch or an inch and a half above the first rib, so that the apex may be said to be bifid. Each point projects between the scaleni muscles, and under the subclavian bloodvessels; and in the interval between them lie the several things passing between the neck and the thorax. Apex reaches into neck, is bifid. How bounded.

Dimensions. The extent of the thoracic cavity does not correspond with the apparent size externally; for the space included by the ribs below is occupied by the abdominal viscera, and the cavity reaches above into the neck. Exterior size not that of cavity.

In consequence of the arched condition of the diaphragm, the depth of the space varies greatly at different points. At the centre, where the depth is least, it measures about seven inches, but at the back as much again; and the other vertical measurements can be estimated by means of the data given of the level of the base on the wall of the thorax. Depth varies before; behind; on sides.

Alterations in capacity. The size of the thoracic cavity is constantly varying during life with the condition of the ribs and diaphragm in breathing. Size is altered in life;

The horizontal measurements are increased in inspiration, when the ribs are raised and separated from one another; and are diminished in expiration as the ribs approach and the sternum sinks. transversely by ribs:

An alteration in depth is due to the condition of the diaphragm in respiration; for the muscle descends when air is taken into the lungs, increasing thus the cavity; and ascends when the air is expelled from those organs, so as to restore the previous size of the space, or to diminish it in violent efforts. But the movement of the diaphragm is not equal throughout, and some parts of the cavity in depth by diaphragm, but unequally.

* This is the height in the dead body. The level to which it may reach in great respiratory efforts during life will be stated with the account of the Diaphragm (p. 529).

will be increased more than others. For instance, the central tendinous piece, which is joined to the heart-case, moves but slightly; but the lateral, bulging, fleshy halves descend freely, and add greatly to the size of the lateral part of the chest by their separation from the thoracic parietes.

Thorax lessened, how?

The thoracic cavity may be diminished by the diaphragm being pushed upwards by enlargement, either temporary or permanent, of the viscera in the upper part of the abdomen; or by the existence of fluid in the latter cavity.

THE PLEURÆ.

Sac of the pleura.

The pleuræ are two serous membranes, or closed sacs, which are reflected around the lungs in the cavity of the thorax. One occupies the right, and the other the left half of the cavity; they approach each other along the middle line of the body, forming a thoracic partition or mediastinum.

Form.

Each pleura is conical in shape; its apex projects into the neck above the first rib (fig. 97), and its base is in contact with the diaphragm. The outer surface is rough, and is connected to the lung and the wall of the thorax by areolar tissue, but the inner surface is smooth, and secerning. Surrounding the lung, and lining the interior of one half of the chest, the serous membrane consists of a parietal part—pleura costalis, and of a visceral part—pleura pulmonalis.

Outer surface.

Inner surface.

Disposition in thorax.

Difference in sac of right and left side.

There are some differences in the shape and extent of the two pleural bags. On the right side the bag is wider and shorter than on the left; and on the latter it is narrowed by the projection of the heart to that side.

The continuity is here traced over the lung and above it.

The continuity of the bag of the pleura over the lung and the wall may be traced circularly from a given point to the same, in the following manner:—Supposing the membrane to be followed outwards from the sternum, it may be traced on the wall of the chest as far as the spinal column; here it is directed forwards to the root of the lung, and is reflected over the viscus, covering its surface, and connecting together its different lobules. From the front of the root the pleura may be followed over the side of the pericardium to the sternum. Below the root the pleura gives rise to a thin fold, the *ligamentum latum pulmonis*, which intervenes between the inner surface of the lung and the side of the pericardium.

If the serous sac be traced above the root of the lung, it describes a circle without deflection over a viscus.

Along middle the sacs form a partition.

The mediastinum. The median thoracic partition, or the mediastinum, is formed by the approximation of the pleural bags along the middle line, and is constructed of two layers,—one being derived from each sac. About midway between the sternum and the spine the contiguous strata of the mediastinum are widely separated by the heart; but in front of, and behind the heart they

approach near each other. To the portions before and behind that viscus the terms "anterior and posterior mediastina" are sometimes applied.

Part of septum in front of the heart.

The *part in front of the heart* (anterior mediastinum) extends from the back of the sternum to the pericardium. Behind the second piece of the sternum the pleural bags touch each other, but above and below that spot they are separated by an interval; so that the space between them (interpleural) is narrowed at the centre, and is inclined below to the left of the middle line. In the upper part of the space are the remains of the thymus gland, and the origin of some of the hyoid and thyroid muscles; and in the lower part is some areolar tissue, together with the triangularis sterni muscle of the left side.

Contents.

Part behind heart, and a larger space,

The *part behind the heart* (posterior mediastinum) intervenes between the back of the pericardium with the roots of the lungs, and the spinal column. Its lateral boundaries are the opposite pleural sacs, which are separated here by a larger interpleural interval than in front of the heart. If the pleura be divided behind the lung on the right side, the extent of the space and its contents will appear:—in it are contained the different bodies on the front of the spine, viz., the aorta, the vena azygos, the thoracic duct, the œsophagus with its nerves, the trachea, the splanchnic nerves at the lower part, and some lymphatic glands.

its contents.

Clean pericardium and

Dissection. The pleura and the fat are now to be cleaned from the side of the pericardium.

the root of the lung.

The root of the lung is to be dissected out by taking away the pleura and the areolar tissue from the front and back, without injuring its several component vessels. In this dissection the phrenic artery and nerve will be found in front of the root, together with a few nerves (anterior pulmonary); the last are best seen on the left side. Behind the root of the lung is the vagus nerve, dividing into branches; and arching above the right one is the large azygos vein.

Trace the nerves and vein.

For the present, the arch of the aorta and the small nerves on it may be left untouched.

Thymus body in fetus.

The *thymus body* is a fetal organ, like the thyroid body, whose use is unknown. It occupies chiefly the upper part of the thorax; and it may be best examined in a full-grown fetus.

Size and extent at birth.

At birth it is about two inches in length, and is of a grayish colour: it possesses two lobes of a conical form, which touch each other. Its upper end is pointed and extends on the trachea as high as the thyroid body; and the lower wider part reaches as far as the fourth rib. In the thorax it rests on the aortic arch and large vessels, on the left innominate vein, and on the pericardium.

Remains in adult.

In the adult all that remains of the thymus is a brownish rather firm material in the interpleural space beneath the upper end of the sternum.

Structure.

In its perfect state it resembles much the thyroid body; and a whitish fluid, containing lymph-like corpuscles, escapes from it when it is cut.

CONNECTIONS OF THE LUNGS.

Number and use. The lungs are two in number, and are contained in the cavity of the thorax, one on each side of the spinal column. In these organs the blood is changed in respiration.

Form. The lung is of a somewhat conical form, and takes it shape from the space in which it is lodged. It is unattached, except at the inner side where the vessels enter ; and it is covered by the bag of the pleura. Its base and apex, borders and surfaces can be distinguished by differences in form : it is divided also into lobes by fissures ; and it has a root formed out of its vessels and nerves.

Base touches diaphragm : shape and level. The base of the lung is hollowed in the centre and thin at the circumference, and fits on the convexity of the diaphragm. Following the shape of that muscle, it is sloped obliquely from before backwards, and reaches in consequence much lower posteriorly than anteriorly. Its position with respect to the wall of the thorax may be ascertained externally by taking the level of the diaphragm as a guide (p. 327) ; and it will be a rib's breadth lower in front on the left, than on the right side (fig. 97). The apex is rounded, and projects an inch to an inch and a half above the first rib, where it lies beneath the clavicle, the anterior scalenus muscle, and the subclavian artery.

Apex is in the neck.

Anterior edge is thin : position on right and left side. The anterior edge or border is thin, and overlays in part the pericardium. On the right side it lies along the middle of the sternum as low as the sixth costal cartilage (fig. 97). On the left side it reaches the mid-line of the chest as low as the fourth costal cartilage ; but below that spot it presents a V-shaped notch (fig. 97), whose apex is opposite the outer part of the cartilage of the fifth rib. Two fissures are seen in the border of the right lung, but only one in that of the left. The posterior border is as long again as the anterior, and projects inferiorly between the lower ribs and the diaphragm ; it is thick and vertical, and is received into the hollow by the side of the spinal column.

Posterior edge is thick.

External surface. The outer surface of the lung is convex, and is in contact with the wall of the thorax : a large cleft divides it into two pieces (lobes of the lung), and on the right side there is a second smaller fissure.

Internal surface gives attachment to the root. The inner surface is flat when compared with the outer : altogether in front is the hollow corresponding with the heart and its large vessels, which is greatest on the left lung ; and behind this, but nearer the posterior than the anterior border, is a fissure about three inches long, *hilum pulmonis*, which receives the vessels of the root of the lung.

Division into lobes. Left has two, and the right three lobes. Each lung is divided incompletely into two pieces or lobes by an oblique fissure, which begins near the apex, and ends in the anterior border near the base : from the form of the lung and the direction of the fissure, the lower lobe is necessarily the largest. In the right lung a second horizontal fissure is directed forwards from the middle of the oblique one to the anterior border, and cuts off a small triangular piece from the upper lobe : this is the third lobe of the

lung. Occasionally there may be a trace of the third lobe in the left lung.

Besides the difference in the number of the lobes, the right lung is larger and heavier, and is wider and more hollowed out at the base than the left; it is also shorter by an inch. The increased length and the narrowness of the left lung are due to the absence

Difference in form and size of the lungs.

Fig. 97.*

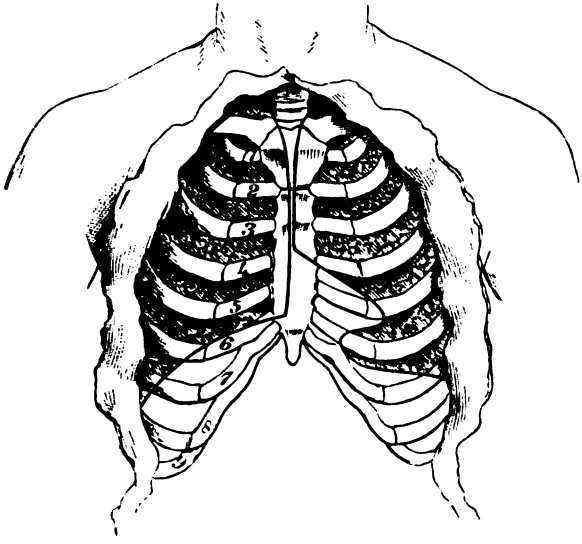

of a large projecting body like the liver under it, and to the direction of the heart to the left side.

The *root of the lung* consists of the vessels entering the fissure on the inner surface; and as these are bound together by the pleura and some areolar tissue they form a foot-stalk, which fixes the lung to the heart and the windpipe. The root is situate at the inner surface, about midway between the base and apex, and about a third of the breadth from the posterior border of the lung.

Root of the lung.

Situation.

In front of the root on both sides, are the phrenic and the anterior pulmonary nerves, the former being at some little distance from it; and anterior to the right root is the descending cava. Behind on both sides, is the posterior pulmonic plexus; and on the left side there is, in addition, the descending aorta. Above on the right side is the vena azygos; and on the left side, the arch of the aorta. Below each root is the fold of pleura called ligamentum latum pulmonis.

Connections.

In the root of the lung are collected a branch of the pulmonary artery, two pulmonary veins, and a division of the air tube (bronchus);

Constituents of the root;

* Diagram to show the difference in the anterior border of the right and left lung, the edge being indicated by the dark line; and to mark the different level of the base on the two sides.

small nutritive bronchial arteries and veins, and some nerves and lymphatics. The large vessels and the air tube have the following position to one another :—

their relative position.

On both sides the bronchus is most posterior, the pulmonary veins most anterior, and the pulmonary artery between the other two. In the direction from above down the position on the right side is, bronchus, pulmonary artery, and pulmonary veins ; but on the left side the bronchus and artery have changed places, consequently the relative position will there be, artery, bronchus, and veins. This difference in the two sides may be accounted for by the left branch of the air tube being at a lower level than the right.

THE PERICARDIUM.

Pericardium.

The bag containing the heart is named the pericardium. It is situate in the middle of the thorax, in the interval between the pleuræ of opposite sides.

Clean vessels of heart.

Dissection. Supposing the surface of the pericardium to be already cleaned, the student should next dissect out the large vessels connected with the heart ; and trace the nerves.

First aorta,

The large artery curving to the left above the heart is the aorta, which furnishes three trunks to the head and the upper limbs, viz., innominate to the right, next left common carotid, and left subclavian. On its left side lies the large pulmonary artery.

then innominate veins

Above the arch of the aorta a large venous trunk, left innominate, crosses over the three beforesaid arteries, and ends by uniting on the right side with the right innominate vein in the upper cava. Several small veins, which may be mistaken for nerves, ascend over

and branches,

the aorta, and enter this trunk. Define the branches of this vein, and especially one crossing the aortic arch towards the left side, which is the left superior intercostal vein (fig. 350, *i*.).

and upper cava.

The large vein by the side of the aorta which enters the top of the heart is the upper cava : look for the azygos vein opening into it behind.

Seek small nerves crossing arch of aorta.

Seek the following nerves of the left side which cross the arch of the aorta :—The nerve most to the left, and the largest, is the vagus ; the next largest in size on the right of the vagus is the phrenic. Between the preceding nerves, and close to the coats of the artery, are the two following,—the left superficial cardial nerve of the sympathetic, and the cardiac branch of the left vagus ; of the two, the last is the smaller, and on the right of the other.

Dissect superficial plexus in arch of aorta.

The cardiac nerves from the left vagus and sympathetic are to be pursued onwards to a small plexus (superficial cardiac) in the concavity of the aorta. An offset of the plexus is to be traced downwards between the pulmonary artery and the aorta towards the anterior coronary artery of the heart ; and another prolongation is to be found coming forwards from the deep cardiac to the superficial plexus : this dissection is difficult, and will require care.

When the pericardium is afterwards opened the nerves will be

followed on the heart. Oftentimes these small nerves are destroyed in injecting the body.

The *pericardium* is larger than the viscus it contains. Somewhat conical in form, the wider part of the bag is turned towards the diaphragm, and the narrower part upwards to the large vessels of the heart. Pericardium, size and form.

Occupying the interpleural space, it is situate behind the sternum, and projects below on each side of that bone, but much more towards the left than the right side. Laterally the pericardium is covered by the pleura, and the phrenic nerve and vessels lie in contact with it. Its anterior and posterior surfaces correspond with the objects in the interpleural space; and on the anterior aspect the bag is partly covered by the margins of the lungs, especially the left. Position. Connections.

The heart-case consists of a fibrous structure, which is lined internally by a serous membrane. Composition.

The *fibrous* part surrounds the heart entirely, and is pierced by the different vessels of that organ: it gives prolongations around the vessels, and the strongest of these sheaths is on the aorta. Inferiorly it is united by fibres to the central tendon of the diaphragm. Fibrous part gives sheaths to vessels

This membrane is thickest at the upper part, and is formed of fibres crossing in different directions, many being longitudinal. When the pericardium has been cut open, the serous lining will be discernible. Its structure.

The *serous sac* lines the interior of the fibrous pericardium, and is reflected over the surface of the heart. Like other serous membranes, the arachnoid for example, it has a parietal and a visceral part. After lining the interior of the fibrous case, to which it gives the shining appearance, the membrane is conducted to the surface of the heart by the different vessels. As it is reflected on the aorta and the pulmonary artery it contains those vessels in one tube, not passing between their contiguous surfaces; and at the posterior part of the pericardium it forms a pouch between the pulmonary veins of opposite sides. Serous layer lines fibrous, and covers surface of heart. Peculiarities in its reflections.

In front of the root of the left lung the serous layer forms a vertical band, the *vestigial fold of the pericardium* (Marshall), which includes the remains of the left innominate vein of the fetus. On separating the pulmonary artery from the bronchus, the band will be better seen. Vestigial fold.

The *vessels* of the pericardium are derived from the aorta, the internal mammary, the bronchial, the œsophageal, and the phrenic arteries. Vessels.

Nerves. According to Luschka the pericardium receives nerves from the phrenic, sympathetic, and right vagus. Nerves.

THE HEART AND ITS LARGE VESSELS.

The heart is a hollow muscular viscus, and is the agent in the propulsion of the blood through the body. Into it, as the centre of the vascular system, veins enter; and from it the arteries issue. The heart is hollow.

Form. *Form.* When the heart is distended, its form is conical, but it is rather flattened from before backwards. Its surfaces, and borders have the following differences:—the anterior surface is slightly convex, whilst the posterior is nearly flat; the left border is thick and round, but the right is thin, sharp, and less firm.

Surfaces and borders.

Size and weight. *Size.* The size varies greatly, and in general the heart of the woman is smaller than that of the man. Its average weight is from ten to twelve ounces in the male, and from eight to ten in the female. The measurements may be said to be about four inches and three quarters in length, three inches and a half in width, and two inches and a half in thickness.

Situation in the chest; its axis, oblique, placed almost horizontally. *Position and Direction.* The heart lies beneath the lower two-thirds of the sternum, and projects on each side, but more on the left than the right. Its axis is not parallel to, but is inclined obliquely across that of the body; and its position is almost horizontal with the base directed backwards and to the right, and the apex forwards and to the left side. The left margin of the viscus is undermost, whilst the right is foremost.

Only some parts touch the wall. In consequence of the direction of the heart in the thorax, only some parts can be near, or in contact with the parietes:—thus the right half and the apex will correspond with the thoracic wall, though mostly with lung intervening, whilst the base is directed away from the sternum and the costal cartilages: and the left half will be undermost and deep in the cavity.

Limits of base and apex *Limits* (fig. 98). The limits of the whole heart are the following: the base is opposite the spinal column, and corresponds with four dorsal vertebræ (5th to 8th). The apex strikes the wall of the thorax during life just below the fifth rib, near the junction with the cartilage.

of upper margin, The upper limit would be shown by a line across the sternum on a level with the upper edge of the third costal cartilage. And the lower limit would be marked by a line over the junction of the sternum with the xiphoid cartilage, drawn from the articulations of the sixth and seventh cartilages of the right side to the spot where the apex touches.

lower border.

Lateral limits. Its lateral limits are the following. On the right it projects from one to one inch and a half beyond the middle line of the sternum, and its increase in this direction is constantly varying with the degree of distension of the right half of the heart. On the left side the apex projects three inches to three inches and a half from the centre of the breast bone.

The heart is double. *Component parts.* The heart is a double organ, and is made up of two similar halves. In each half are two hollow portions, an auricle and a ventricle: these on the same side communicate, and are provided with vessels for the entrance and exit of the blood. On the surface are grooves indicatory of this composition. Thus, passing circularly round the heart nearer the base than the apex, is a groove which cuts off the thin auricular from the fleshy ventricular part. A longitudinal sulcus on each surface marks the situation of a median partition between the ventricles: this sulcus does not occupy

Grooves, circular and longitudinal; how placed.

the mid space either on the anterior or the posterior aspect, but is nearer the left border of the heart in front, and the right border behind; so that most of the anterior surface is formed by the right, and the greater part of the posterior surface by the left ventricle.

The *auricles* are two (right and left) and receive their appellation from the resemblance of the appendices to the dog's ears: they are

Number and situation of the auricles.

Fig. 98.*

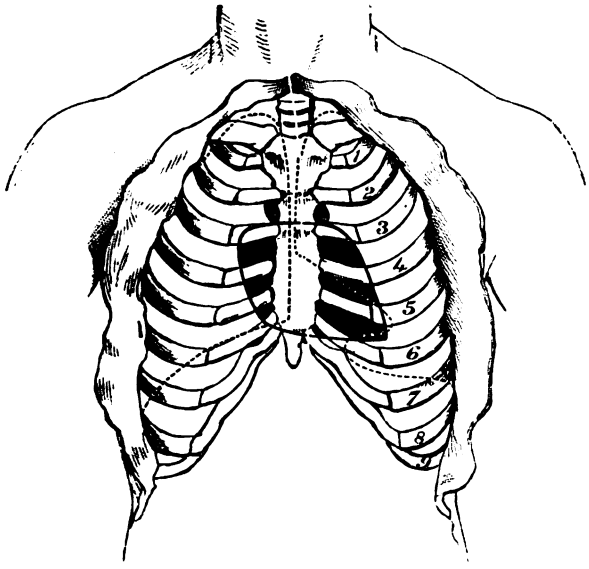

placed so deeply at the base of the heart, that only the tip of the right one comes forwards to the sternum. The auricles are much thinner than the ventricles.

The *ventricles* reach unequal distances on the two aspects of the heart:—thus the right one forms the thin right border and the greater part of the anterior surface; but the left enters alone into the apex, and constructs the left border, and most of the posterior surface of the heart.

The ventricles, right, left.

Dissection. Before opening the heart the coronary arteries are to be dissected on the surface, with the small nerves and veins that accompany them. The two arteries appear on the sides of the pulmonary artery, and occupy the grooves on the surface of the heart, where they are surrounded by fat: one branches over the right, and the other over the left side. With the anterior artery is a plexus of nerves, which is to be followed upwards to the superficial

Dissect coronary vessels and nerves,

* Diagram shewing the position of the heart to the ribs and sternum, the soft parts being removed from the exterior of the thorax. The edge of each lung is shown by a dotted line.

cardiac plexus ; and with the remaining artery another plexus is to be sought.

and coronary sinus.

In the groove at the back of the heart between the auricles and ventricles, the student will find the large coronary vein, and the dilated coronary sinus, in which it ends on the right: the last should be defined and followed to its ending in the right auricle.

Two arteries of the heart, viz.,

The *coronary arteries* are two small vessels which are so named from their course around the heart: they are the first branches of the aorta. One is distributed mostly on the right, and the other on the left side of the heart.

right coronary.

The *right coronary* branch appears on the right side of the pulmonary artery, and is directed onwards in the depression between the right auricle and ventricle, to end in the left half of the heart on the posterior aspect. In its course branches are distributed upwards and downwards to the right half of the viscus. Two of these are of larger size than the rest:—one runs on the anterior aspect of the right ventricle towards the free margin ; the other descends on the back of the heart towards the apex, along the septum between the ventricles.

left coronary artery.

The *left coronary* branch is inclined behind the pulmonary artery to the left side of that vessel, and in the groove between the left auricle and ventricle to the back of the same side of the heart. Like the preceding artery, it furnishes offsets to the substance of the auricle and ventricle of its side ; the largest of these descends in the anterior sulcus over the septum ventriculorum towards the apex.

Veins of the heart.

The *veins* of the substance *of the heart* (cardiac) are not the same in number, nor have they the same arrangement as the arteries. There may be said to be three sets, but for the most part they are collected into one large trunk, the coronary sinus, which opens into the right auricle.

Coronary sinus ;

The *coronary sinus* (fig. 99, [1]) will be seen on raising the heart to be placed in the sulcus between the left auricle and ventricle.

extent ;

About an inch usually in extent, it is joined at the one end by the great coronary vein ([4]) ; and at the other it opens into the right auricle. It is crossed by the muscular fibres of the left auricle. Inferiorly and at its right end it receives some branches from the back of the ventricles ([3] and †) ; and nearly at its left extremity

veins joining it.

another vein ([2]),—the *oblique* vein (Marshall), which ascends along the back of the left auricle.

Valves in the veins.

On slitting the sinus with a scissors the openings of its different veins will be seen to be guarded with valves, with the exception of the oblique vein ; and at its right end is the large Thebesian valve of the right auricle.

Large cardiac vein is single.

The *great cardiac* or *coronary vein* begins in front near the apex of the heart, in the substance of the ventricles. The vessel turns to the posterior surface in the sulcus between the left auricle and ventricle, and opens into the coronary sinus (fig. 99, [4]). It receives collateral branches in its course, and its ending in the sinus is marked by two valves.

Anterior and *posterior cardiac veins.* Some small veins on the anterior surface of the right ventricle open separately, by one or more trunks, into the lower part of the right auricle. Similar small veins exist over the back of the ventricles; and one, larger than the rest, lies over the septum ventriculorum: they enter the coronary sinus by separate valved openings. Small anterior and posterior cardiac veins.

Smallest cardiac. A third set of veins (venæ minimæ) lie in the substance of the heart, and are noticed in the description of the right auricle (p. 338). Smallest cardiac.

Cardiac nerves. The nerves for the supply of the heart are derived from a large plexus (cardiac) around the roots of the aorta and pulmonary artery. Part of this plexus is superficial to the pulmonary artery, and part beneath; and an offset is sent from each with a coronary artery. Only the superficial piece of the plexus can now be seen. Cardiac nerves.

Fig. 99.*

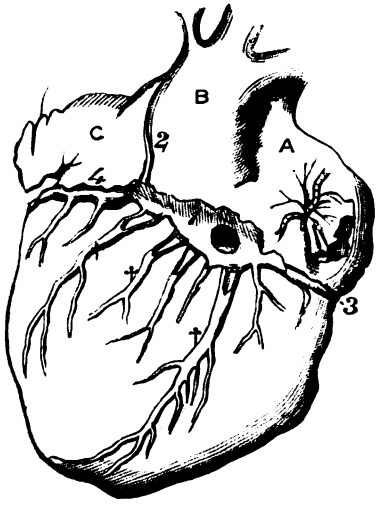

Superficial plexus

The *superficial cardiac plexus* is placed below the arch of the aorta, and by the side of the ductus arteriosus. The nerves joining it are the left superficial cardiac of the sympathetic, the lower cardiac of the left vagus (p. 355), and a considerable bundle from the deep cardiac plexus. A small ganglion is sometimes seen in the plexus. Inferiorly it sends off nerves on the right coronary artery to the heart. A few filaments run on the left division of the pulmonary artery to the left lung.

ends in anterior coronary.

The *right coronary nerves* pass from the plexus to the right coronary artery, and receive near the heart a communicating offset from the deep cardiac plexus. Anterior coronary,

The *left coronary nerves* are derived, as will be subsequently seen, from the deep cardiac plexus, and accompany the left coronary artery to the heart. posterior plexus,

At first the nerves surround the arteries, but they soon leave the vessels, and becoming smaller by subdivision, are lost in the muscular substance of the ventricles. On and in the substance of the heart the nerves are marked by small ganglia. ending in the heart.

* Back of the heart with the coronary sinus and its veins. (Marshall.) A. Right auricle. B. Left auricle, with the auricula, C. 1. Coronary sinus. 2. Oblique vein. 3. Vein from the right side of the heart. 4. Left or great cardiac vein. †† Veins joining the sinus from the back of the ventricles.

Four cavities of the heart.

The CAVITIES OF THE HEART may be examined in the order in which the current of the blood passes through them, viz. right auricle and ventricle, and left auricle and ventricle.

Dissection to open right auricle.

Dissection. In the examination of its cavities the heart is not to be removed from the body. To open the right auricle, an incision may be made in it near the right or free border, and from the superior cava nearly to the inferior cava; from the centre of that incision the knife is to be carried across the anterior wall to the auricula. By means of those cuts an opening will be made of sufficient size; and on removing the coagulated blood, and raising the flaps with hooks or pieces of string, the cavity may be examined.

Form of right auricle.

The CAVITY OF THE RIGHT AURICLE (fig. 100) is of an irregular form,* though when seen from the right side, with the flaps held up, it has somewhat the appearance of a cone, with the base to the right and the apex to the left.

Its base:

The widened part or *base* of the cavity is turned towards the right side, and at its extremities are the openings of the superior and inferior cavæ. Between those vessels the cavity projects a little, and presents a slight elevation in some bodies (tubercle of Lower). The

apex.

apex is prolonged downwards towards the junction of the auricle with the ventricle, and in it is the opening into the right ventricular cavity.

Anterior wall presents auricula.

The *anterior wall* is thin and loose. Near the base is an opening leading into the pouch of the appendix or auricula (*h*), which will admit the tip of the little finger. Around and in the interior of the appendix, are fleshy bands, named musculi pectinati, which run mostly in a transverse direction, and form a network that contrasts with the general smoothness of the auricle.

Posterior wall is marked by fossa ovalis.

The *posterior wall* corresponds mostly with the septum between the auricles, in consequence of the position of the heart (p. 334). On it, close to the inferior cava, is a large oval depression, the fossa ovalis (*d*), which is the remains of an opening between the auricles in the fetus: inferiorly it merges into the lower cava. A thin semi-transparent structure forms the bottom of the fossa; and there is oftentimes a small oblique aperture into the left auricle at its upper part. Around the upper three-fourths of that hollow is an

Annulus of Vieussens.

elevated band of muscular fibre, called *annulus* seu *isthmus Vieussenii*, which is most prominent above and on the left side, and gradually subsides inferiorly.

Apertures of sinus

Altogether at the lower end of the posterior wall is the aperture of the coronary sinus (*e*). Other small apertures are scattered over this surface:—some lead only into depressions; but others are the

and smallest veins.

mouths of veins of the substance of the heart (venæ cordis minimæ) (p. 337), and are named foramina Thebesii (*f*).

Situation of cavæ,

The chief *apertures* in the auricle are those of the two cavæ, coronary sinus, and ventricle. The opening of the superior cava (*a*)

* The term cavity of the auricle has been sometimes applied to the appendix, and the term sinus venosus to the rest of the space here named auricle.

is in the front and top of the auricle, and its direction is forwards. The inferior cava (*b*) enters the back of the cavity near the septum, and is directed inwards to the fossa ovalis (*d*). The auriculo-ventricular opening (*c*) is the largest of all, and is situate at the lowest point of the cavity. Between this and the septum is placed the opening of the coronary sinus (*e*) which is about as large as a turkey-quill.

of auriculo-ventricular opening, of coronary sinus.

Fig. 100.*

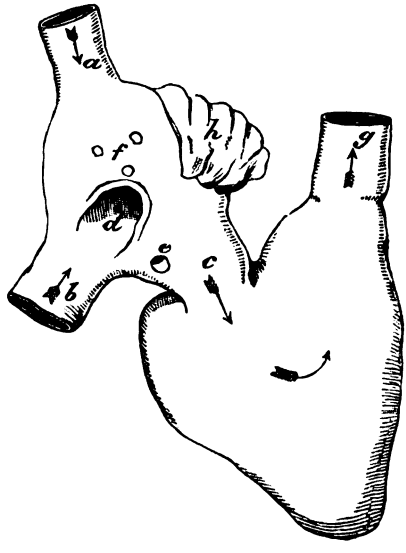

Valves of chief apertures.

Inferior cava has Eustachian valve,

All the large vessels, except the superior cava, have some kind of valve. In front of the inferior cava is a thin fold of the lining membrane of the cavity, the Eustachian valve, which is only a remnant of a much larger structure in the fetus. This valve in its perfect state is semilunar in form, with its convex margin attached to the anterior wall of the vein, and the other free in the cavity of the auricle. It is wider than the vein opening: and its surfaces are directed forwards and backwards: its free margin is often reticular. The aperture of the coronary sinus is closed by a thin fold of the lining membrane—valve of Thebesius. The auriculo-ventricular opening will be seen, in examining the right ventricle, to be provided with valves, which prevent blood running back into the auricle.

one to coronary sinus, and to auriculo-ventricular opening.

In the adult there is but one current of blood in the right auricle towards the ventricle. But in the fetus there are two streams in the cavity; one of pure, and the other of impure blood, which cross one another in early life, but become more commingled as birth approaches. The placental or pure blood entering by the inferior cava, is directed by the Eustachian valve chiefly into the left auricle, through the foramen ovale in the septum; whilst the current of systemic or impure blood, coming in by the superior cava, flows downwards in front of the other to the right ventricle.

Course of blood in auricle in adult, and in the fetus.

Dissection. To see the cavity of the right ventricle, the student should pierce it with the scalpel below the opening from the auricle, and cut out inferiorly near the apex of the heart without injuring

To open right ventricle.

* Diagram of the two cavities of the right side of the heart. *a*. Upper cava, *b*. Lower cava. *c*. Right auriculo-ventricular opening. *d*. Fossa ovalis. *e*. Opening of the coronary sinus. *f*. Foramina Thebesii, the openings of veins. *g*. Aperture of the pulmonary artery. *h*. Auricular appendix.

the septum ventriculorum. A flap is thus formed, like the letter V, of the anterior part of the ventricle. In the examination of the cavity of the right ventricle, both the flap and the apex of the heart should be raised with hooks or string, so that the space may be looked into from below.

Cavity of right ventricle.

The CAVITY OF THE RIGHT VENTRICLE (fig. 100) is triangular in form, and has the base turned upwards to the auricle of the same side. On a cross section the cavity would appear semilunar in shape from before back, with the septum between the ventricles convex towards the cavity.

Apex. Base and its openings.

The *apex* of the cavity reaches the right border of the heart at a short distance from the tip. The *base* of the ventricle is sloped, and is perforated by two apertures; one of these, on the right, leading into the auricle, is the right auriculo-ventricular opening (*c*); the other on the left, and much higher, is the mouth of the pulmonary artery (*g*). The part of the cavity communicating with the pulmonary artery is funnel-shaped, and is named infundibulum or conus arteriosus.

Anterior and posterior wall.

The *anterior wall*, or the loose part of the ventricle, is comparatively thin, and forms most of the anterior surface of the ventricular portion of the heart. The *posterior wall* corresponds with the septum between the ventricles, and is much thicker.

Interior of the cavity is uneven: on it there are three sets of fleshy columns.

Over the greater part of the cavity the surface is irregular, and is marked by projecting fleshy bands of muscular fibres, the *columnæ carneæ;* but near the aperture of the pulmonary artery the wall becomes smooth. The fleshy columns are of various sizes, and of three different kinds. Some form merely a prominence in the ventricle, as on the septum. Others are attached at each end, but free in the middle (trabeculæ carneæ). And a third set, which are fewer in number and much the largest, project into the cavity, and form rounded bundles, named *musculi papillares;* these give attachment by their free ends to the little tendinous cords of the valve of the auriculo-ventricular opening.

Opening from the auricle; position; form and size;

The *auriculo-ventricular orifice* (*c*) is situate in the base of the ventricle, and is opposite the centre of the sternum, between the third costal cartilages. It is slightly larger than the corresponding aperture of the left side of the heart. It is oval from side to side, its shape being maintained by a strong fibrous band around it; and it measures one inch and a quarter in diameter.

is guarded by the tricuspid valve:

Prolonged from the circumference of the opening is a thin membranous valve, which projects into the cavity of the ventricle. Near its attachment to the heart the valve is undivided, but it presents three chief points at its lower margin, and is named *tricuspid;* to the lower margin are attached small tendinous cords (chordæ tendineæ), which unite it to the muscular bundles of the ventricle. Its three slips or tongues are thus placed:—one touches the front of the ventricle; another is in contact with the posterior wall; and the remaining slip, the largest and most moveable, is interposed between the apertures into the auricle and pulmonary artery.

the pieces.

Structure of valve:

The tricuspid valve is constructed by the lining membrane of the

heart, which encloses fibrous tissue. The central part of each tongue is strong, whilst the edges are thin and notched ; and between the stronger pieces there are sometimes thinner points (Kürschner).

attachment by tendinous cords.

The *chordæ tendineæ*, which keep the valve in place, ascend from the musculi papillares into the intervals between the pieces of the valve, and are connected with both.* They end on the surface of the valve turned away from the opening ;—some reaching the attached upper margin ; others entering the central thickened part, and the thin edge and point of the tongue.

Its use.

As the blood enters the cavity the valve is raised so as to close the opening into the auricle ; and its protrusion into the other cavity during the contraction of the ventricle is arrested by the small tendinous cords. The valve participates in the production of the first sound of the heart.

Mouth of pulmonary artery ; position ;

The *mouth* of the *pulmonary artery* (*g*) will be seen when the incision in the anterior wall of the ventricle is prolonged into it. Round in shape, it is situate on the left of the opening into the auricle, and is opposite the inner end of the second intercostal space of the left side. Its diameter is rather less than an inch.

has three valves :

Into it the funnel-shaped portion of the right ventricle is prolonged, and in its interior are three semilunar or sigmoid valves.

their attachment.

Semilunar valves. Each valve is attached to the side of the vessel by its convex border ; and is free by the opposite edge, in which there is a slightly thickened nodule—the *corpus Arantii*. In the wall of the artery opposite each valve is a slight hollow, the *sinus of Valsalva*, which is better marked in the aorta.

Structure of sigmoid valves.

The valves resemble the tricuspid in structure, for they are formed of fibrous tissue with a covering of the lining membrane. In each valve the fibres have this arrangement : there is one band along the attached margin ; a second along the free edge, which is connected with the projecting nodule ; and a third set of fibres is directed from the nodule across the valve, so as to leave a semilunar interval on each side near the free edge, which has been named *lunula*.

Their use.

The use of the valves is obvious, viz. to give free passage to fluid in one direction, and to prevent its return. Whilst the blood is entering the artery the valves are placed against the wall ; but when the elasticity of the vessel acts on the contained blood the valves are thrown towards the centre of the vessel, and arrest the flow of the fluid into the ventricle. They are concerned also in giving rise to the second sound of the heart.

To open left auricle.

Dissection. To open the cavity of the left auricle the apex of the heart is to be raised, and a cut is to be made across the posterior surface of the auricle from the right to the left pulmonary veins. Another short incision should be made downwards at right angles to the first. The apex of the heart must necessarily be raised during the examination of the cavity.

* The papillary muscles are collected into two principal groups, whose tendons enter the interval on each side of the anterior tongue of the valve. In the interval between the left and posterior segments of the valve the tendinous cords are very small, and spring from the septum ventriculorum.

Shape of cavity of left auricle.

The CAVITY OF THE LEFT AURICLE (fig. 101) is smaller than that of the right side. Irregularly conical in shape, the wider part is turned towards the spinal column, and receives the pulmonary veins; and the narrower part (*l*) opens inferiorly into the left ventricle.

On anterior wall is auricula.

On the left side towards the base, is the aperture of the pouch of the auricula (*m*), which is narrower than that in the right auricle. In the interior of the pouch, as well as around the entrance, are fleshy fibres (musculi pectinati) which resemble those before seen in the other auricle.

Fig. 101.*

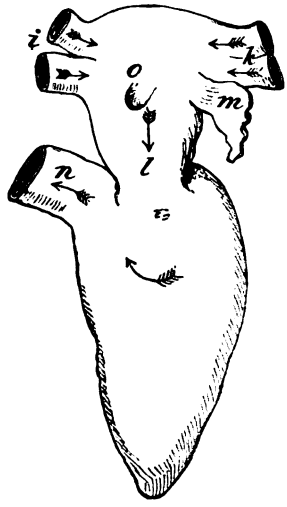

On septum remnant of foramen ovale.

On the boundary corresponding with the septum auricularum is a superficial fossa (fig. 101, *o*), the remains of the oval aperture through that partition; this is bounded below by a projecting ridge, concave upwards, which is the edge of the structure or valve that closed the opening of the fetus. This impression in the left auricle is above the fossa ovalis in the right cavity, because the aperture between the two in the fetus is an oblique canal through the septum.

Openings: four pulmonary veins,

The *apertures* in this auricle are those of the four pulmonary veins, two on each side, together with the opening of communication with the left ventricle. The mouths of each pair of pulmonary veins are close to one another; those from the right lung (*i*) open into the extreme right of the auricle near the septum, and those from the left lung (*k*) enter the opposite side of the cavity, near the auricula.

and to ventricle.

Valves.

The pulmonary veins are not provided with valves. The aperture into the ventricle (*l*) will be subsequently seen to have a large and complicated valve to guard it, as on the right side.

Current of blood in adult; in fetus.

In the adult the blood enters this cavity from the lungs by the pulmonary veins, and flows to the left ventricle by the large inferior opening between the two. In the fetus the lungs are impervious to the air and the mass of the circulating fluid; and the left auricle receives its pure blood at once from the right auricle through the aperture in the septum (foramen ovale).

How to open left ventricle.

Dissection. The left ventricle may be opened by an incision along both the anterior and the posterior surface, near the septum; these are to be joined at the apex, but are not to be extended upwards

* Diagram of the two cavities of the left side of the heart. *k*. Left pulmonary veins. *i*. Right pulmonary veins. *o*. Remains of the foramen ovale. *l*. Left auriculo-ventricular opening. *m*. Auricular appendix. *n*. Aperture of the aorta.

so as to reach the auricle. On raising the triangular flap the interior of the cavity will be visible.

The CAVITY OF THE LEFT VENTRICLE (fig. 101) is longer, and more conical in shape than that of the opposite ventricle ; and is oval or almost circular, on a transverse section. Form of left ventricle.

The *apex* of the cavity reaches the apex of the heart. The *base* is turned towards the auricle, and is not sloped like that of the right ventricle ; in it are the openings into the aorta (*n*) and the left auricle (*l*). Apex. Base with its openings.

The *walls* of this ventricle are thickest, and the anterior boundary is formed by the septum ventriculorum. Walls.

Its *surface* is irregular, like that of the right ventricle, in consequence of the projections of the fleshy columns, or carneæ columnæ ; but near the great artery (aorta) the surface is smoother. There are three sets of fleshy columns in this as in the right ventricle. But the set (musculi papillares), which project into the cavity, and receive the small tendinous threads of the valve, are the most marked : these are arranged chiefly in two large bundles, and spring from the anterior and posterior walls of the cavity. Inner surface has fleshy columns, and some very large.

The *aperture* into the *left auricle* (*l* auriculo-ventricular) is placed beneath the orifice of the aorta, but close to it, only a thin fibrous band intervening between the two. It is rather smaller than the corresponding aperture of the right side, being somewhat more than an inch in diameter, and is longest in the transverse direction. Placed, as before said, beneath the aortic aperture, it extends also to the right, so as to lie beneath the left extremity of the right auriculo-ventricular opening. It is furnished with a membranous valve (mitral) which projects into the ventricle. Left auriculo-ventricular aperture. Form and size. Position. It has a large valve.

The *mitral valve* is stronger and of greater length than the tricuspid, and has also firmer and more tendinous cords : it takes its name from a fancied resemblance to a mitre. Attached to a fibrous ring around the aperture, as well as to the aortic fibrous ring, it is divided below by a notch on each side into two pieces. Its segments lie one before another, with their edges directed to the sides, and their surfaces towards the front and back of the cavity. The anterior tongue of the valve intervenes between the auricular and aortic openings, and is larger and looser than the posterior. Mitral valve: segments,

The mitral resembles the tricuspid valve in its structure and office. Its segments consist of thicker and thinner parts ; and in the notches at the sides there are also thinner pieces between the two primary segments. The tendinous cords ascend to be attached to the valve in the notches between the tongues ; and they end on the segments in the same way as in the tricuspid valve. Each of the large papillary muscles acts on both portions of the valve. structure, attachmen of cords.

When the blood enters the cavity, the pieces of the valve are raised as on the right side, and meet to close the passage into the left auricle. In combination with the tricuspid it assists in producing the first sound of the heart. Use.

The *opening of the aorta*, anterior to that of the auricle, is next the septum of the ventricles. Its aperture is round, and rather Aortic opening

position and form. smaller than that of the pulmonary artery, and measures about three quarters of an inch in diameter. It is situate opposite the inner end of the third left intercostal space.

Is guarded by three sigmoid valves. In its interior are three *semilunar* or *sigmoid valves*, which are larger and stronger than the corresponding parts in the pulmonary artery, but have a like structure and attachment. The projection in the centre of each valve, viz. the *corpus Arantii*, is better marked. Opposite each valve the coat of the aorta is bulged as in the pulmonary artery, though in a greater degree, and presents a little hollow on the inner side, named *sinus of Valsalva*. The apertures of the coronary arteries are placed behind two of the valves.

Sinus of Valsalva.

Use. Like the valves in the pulmonary artery these meet in the middle line to stop the blood passing back into the ventricle, and combine with them in causing the second sound of the heart.

Position of apertures, *Position of the ventricular apertures.* Two openings have been seen in each ventricle,—one of the auricle of its own side of the heart, and one of an artery.

of arteries and The apertures of the arteries (aorta and pulmonary) are nearest the septum ; and as the two vessels were originally formed from one tube, they are close together, but the pulmonary artery is the

auricles; more anterior of the two. The aperture of communication with each auricle is nearer the circumference of the heart, and is posterior to the artery issuing from the fore part of the ventricle.

and from before back. The position of the openings to one another from before backwards has been before referred to ;—viz., the right is partly before the left auriculo-ventricular ; and the opening of the pulmonary artery is anterior to that of the aorta, and rather higher than it.

Structure of the heart. STRUCTURE. The heart is composed of strata of muscular fibres, and of certain fibrous rings with a fibro-cartilage.

Directions. The structure may be studied in the heart of the sheep or ox, in which the fibres have been hardened and the connective tissue destroyed by boiling, so as to allow of the fibres being separated. The description of the structure of the heart may be omitted by the student till a suitable preparation of the fibres can be made.

Fibrous bands The *fibrous structure* forms rings around the auriculo-ventricular and arterial orifices, and is prolonged into the valves connected with those openings.

form rings around auriculo-ventricular The *auriculo-ventricular rings* give attachment to the framework of fibrous tissue in the tricuspid and mitral valves. They are distinct from the bands encircling the mouths of the arteries, except at the front of the left auriculo-ventricular opening, where the auricular and arterial circles blend.

and arterial openings. An *arterial ring* surrounds each large artery (aorta and pulmonary), fixing those vessels, and giving attachment to some muscular fibres. It is a circular band, with three notches in the margin towards the

To the last the sigmoid valves, artery ; these are filled by corresponding projections of the artery, and give attachment internally to the sigmoid valves along their semilunar edges.

and middle coat of the artery are fixed. The artery is connected with the band of fibrous tissue in the following manner :—Its middle coat presents three projections,

which are received into the notches of the fibrous ring, being joined thereto by fibrous tissue; and the junction between the two is strengthened externally by the outer arterial coat and the pericardium, and internally by the endocardium.

Fibro-cartilage.

Behind the aortic aperture, between it and the auriculo-ventricular orifices, is a *piece* of *fibro-cartilage*, with which the fibrous rings are united.

Muscular substance of heart.

The *muscular fibres* belong to the involuntary class, though marked with transverse striæ, and form concentric layers, which enclose the cardiac cavities. In the auricles the fibres are separate from those in the ventricles.

Disposition in the auricles,

In the *wall of the auricles* the fibres are mostly transverse (fig. 102, *a*), and are best marked near the ventricles, though they form there but a thin layer; and some of the fibres dip into the septum between the auricular cavities.

Fig. 102.*

where they are transverse,

Besides this set there are annular fibres around the appendages of the auricles, and the endings of the different veins.

annular,

Lastly a few oblique fibres (*c* and *d*) pass upwards over the auricles both in front and behind.

and oblique.

Detach the auricles.

Dissection. The auricles having been learnt, separate them from the ventricles by dividing the fibrous auriculo-ventricular rings. Next clean the fleshy fibres of the ventricles by removing all the fat from the base of the heart around the two arteries (aorta and pulmonary), and from the anterior and posterior surfaces.

Before cutting into the heart let the student note that the anterior surface is to be recognised by the fibres turning in at the septum, with the exception of a small band at the base a third of an inch wide; and that at the posterior aspect the fibres are continued from the left to the right ventricle across the septum. Separate partly the ventricles in front along the septum by dividing the band near the base, and sinking the knife for about an inch into the groove between them. Disjoin then the aorta and pulmonary artery along the middle line, so as to leave one attached to each ventricle as in fig. 103.

Partly separate ventricles.

To show the laminar composition of the left ventricle divide its

To show layers of left ventricle.

* Muscular fibres of the auricles. *f*. Inferior cava, and *e*, superior cava of the right auricle. *g*. Right, and *h*, left pulmonary veins of the left auricle. *a*. Transverse fibres of the right, and *b*, transverse fibres of the left auricle, entering the septum auricularum. *c*. Oblique fibres of the left, and *d*, of the right auricle. Annular fibres surround the auriculæ and the veins.

fibres in front longitudinally near the septum, and transversely about half an inch below the left auriculo-ventricular opening; but the cut is to be very shallow, because seven layers, each about as thick as the thin end of the scalpel, are to be demonstrated. From the lines of incision reflect the different layers down to the apex, upwards to the auriculo-ventricular aperture, and back into the septum. As the layers are raised the fleshy fibres will be seen to change their direction; and the outer three to be thinner than the three internal.

Layers of left ventricle.

The LEFT VENTRICLE is a hollow cone, and its wall is formed of layers of fibres, as if a flat muscle had been rolled up into a conical figure (fig. 103). Seven layers enter into the construction of the wall; and they are arranged into three external (1, 2, 3), three internal (5, 6, 7), and a central one (4). All are not prolonged equal distances on the ventricle, for the outermost and the innermost reach farthest towards apex and base; and the second external and its corresponding inner layer (sixth) extend farther than the third and the fifth. The fourth is the shortest of all. Consequently the wall is thickest about the middle third where all the layers are present, and gradually becomes thinner upwards and downwards, until there is only the outermost layer at the apex, and the most external and internal (1st and 7th) at the base. (Dr. Pettigrew, Phil. Trans. 1864.)

Number.

Arrangement.

Fig. 103.*

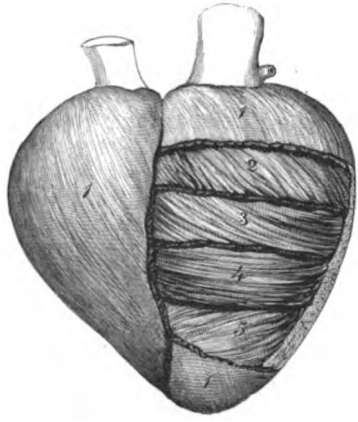

Extent.

Wall thickest,

and thinnest.

Direction of fibres

Direction of the fibres. Each stratum is formed of fleshy fibres with the undermentioned direction, supposing the ventricle standing on the apex, and the anterior surface towards the dissector.

in the three outer,

In the three external strata (1, 2, 3) the fibres are inclined downwards from the base and septum to the apex of the ventricle, and become less vertical in each.

middle,

The fourth or mid layer (4) possesses transverse fibres; and it is nearer the outer than the inner surface of the wall.

and three inner layers.

In the three inner strata the fibres change their direction, as is shown by 5, and are directed upwards from the apex and septum to the base of the ventricle; so that they cross the fibres of the outer layers like the legs of the letter X, becoming more oblique in each layer, and the internal are almost vertical.

* A diagram of the arrangement of the fibres in layers in the left ventricle. 1. First or external layer. 2. Second external. 3. Third external. 4. Central layer. 5. The outermost of the three inner strata.

Continuity of the fibres. With a piece of muscle rolled into a cone, as before said, the fibres of the different layers would be necessarily continuous at the apex; but in the heart they are united at apex and base. Thus the outermost layer is continuous at the apex and base with the innermost, the fibres being curved in at the tip and out at the base. In like manner the fibres of the second layer are united with those of the sixth; and the third stratum with the fifth. From the three outer layers, fibres are continued to the right ventricle at the back of the heart, forming the "common fibres."

Fibres continuous

at apex and base.

The common fibres behind.

Each of the three outer layers consists of two sets of fibres, which occupy the front and back of the ventricle. By the turning inwards of the two bundles on opposite sides of the apex, the wall is prevented from having a slanting side, like a piece of paper rolled into a cone. And by the turning outwards of two sets of fibres (anterior and posterior) at the base of the ventricle from each inner layer, the sides of the auriculo-ventricular opening are made level like those of the apex. Many of the fibres of the outer layers are attached to the fibrous ring around the aorta.

Spiral course in three outer layers.

Course in three inner.

The fibres of the fourth layer are continued into the septum ventriculorum.

In central layer.

Dissection. To display the layers and fibres of the right ventricle, great care will be needed because of the thinness of the wall; but the same number of layers exists in this, as on the other side of the heart.

To show composition of right ventricle.

Make a vertical cut along the anterior aspect from the root of the pulmonary artery to the apex of the ventricle; and reflect the several layers forwards and backwards from that incision. As the three outer are raised let them be traced on the one hand into the part of the septum detached from the left ventricle; and on the other into the left ventricle through the continuity of the "common fibres" behind.

The RIGHT VENTRICLE possesses seven layers in its wall, like the left, though they are much thinner. They are arranged as in the other ventricle into three external, three internal, and a fourth or intermediate. In like manner the wall decreases from the centre towards the base and apex; but at the tip it is thicker than the apex of the left half of the heart (Pettigrew).

Number of layers.

Thickness.

Directions of the fibres. In this as in the other ventricle, the fibres of the three outer layers run down from the base to the fore part of the septum and the apex of the heart: the outer being most vertical. In the fourth stratum the fibres have a transverse direction, as in the corresponding layer of the left ventricle. And in the three inner layers they are directed upwards from the apex to the base of the ventricle across the fibres of the three outer strata, the deepest being the most vertical.

Direction of fibres in three outer, central, and three inner layers.

Continuity of the fibres. The fibres are not distinct from those of the left ventricle, but are derived in the three outer layers from the "common fibres" and the septum, and from the auriculo-ventricular opening. They are then continued forwards to the front of the

Derivation of fibres in outer layers

septum ventriculorum, where they leave the surface, and bending back construct the right part of the septum: at the back of that partition they blend with the "common fibres" of the left ventricle.

and in central: The fourth layer fibres are continuous for the most part with the "common fibres" crossing the posterior groove. At the apex the

not spiral at apex. three outer layers do not enter in a whorl as in the left ventricle; but at the base they are continuous with the three inner as on the other side of the heart.

Common fibres in front, Many of the fibres of the external layer are attached to the ring of the pulmonary artery; and the narrow slip from the right to the left ventricle, near the base in front, receives its fibres from the two outer strata.

Cavity produced. In this ventricle the fibres are arranged as if there had been originally one common cavity in the heart—the left ventricle, from which the right had been separated during the growth by a pushing inwards of a partition from the fore part.

Septum of ventricles. *Septum ventriculorum.* This partition between the two cavities has been divided anteriorly into right and left portions by the previous dissection; and the layers of the ventricles may be traced into them.

How formed; fibres. It is rather thicker than the wall of the left ventricle, and is formed by the fibres of both ventricles. About one-third belongs to the right, and two-thirds to the left ventricle. Where the two portions touch the fibres mingle, and altogether behind lie the "common fibres" of the two ventricles.

Lining membrane of the heart *Endocardium.* Lining the interior of the cavities of the heart is a thin membrane, which is named endocardium. It is continuous on the one hand with the lining of the veins, and on the other with

forms folds in the interior. that of the arteries. Where the membrane passes from an auricle to a ventricle, or from a ventricle to an artery, it forms duplicatures or valves, in which fibrous tissue is enclosed; and in the ventricles it covers the tendinous cords of the valves, and the projecting muscular bundles.

Thickness and structure. The thickness of the membrane is greater in the auricles than in the ventricles, and in the left than in the right half of the heart. In its structure it resembles a serous membrane.

Vessels of the heart. GREAT VESSELS OF THE HEART. The arteries which take origin from the heart are the aorta and the pulmonary. The large veins entering the heart, besides the coronary, are the superior and inferior cava, and the pulmonary.

The pulmonary artery The PULMONARY ARTERY is a short thick trunk, which conveys the dark or impure blood from the right side of the heart to the lungs. From its commencement in the right ventricle the vessel is directed

divides into two for the lungs. upwards on the left of the aorta; and at a distance of an inch and a half or two inches, it divides into two branches of nearly equal size for the lungs. The trunk of the pulmonary artery is contained

Connections. in the pericardium; and beneath it is the beginning of the aorta. On each side are the coronary artery and the auricular appendix.

Ligament of arterial duct. Near the bifurcation of the artery is a ligamentous cord about as large as a crow-quill, the remnant of the arterial duct, which passes

from the left branch of the vessel to the arch of the aorta, and is named *ligamentum ductûs arteriosi.*

The *right branch* is longer than the left. In its course to the lung it lies beneath the aorta and the vena cava superior, and rests on the bronchus or piece of the air-tube : and as it passes outwards it lies above the level of the right auricle of the heart. At the lung the artery divides into three primary branches, one for each lobe. Right branch is longest.

Fig. 104.*

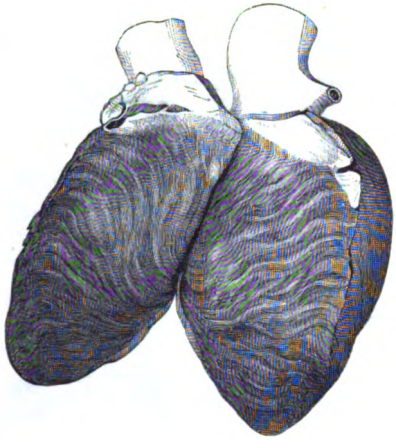

The *left branch* is rather smaller than the right ; it is directed in front of the descending aorta and the left bronchus to the fissure of the root of the lung, where it ends in two branches for the two pulmonic lobes. Left branch

As the right and left branches of the pulmonary artery pass outwards, they cross the two air-tubes resulting from the division of the trachea, and enclose with them a lozenge-shaped space which contains some bronchial glands. Space at the bifurcation.

Ductus arteriosus. This ligamentous structure was the continuation in the fetus of the trunk of the pulmonary artery, and was larger than either branch to the lung. At that period the vessel receives the name arterial canal or duct (ductus arteriosus, Botalli), and opens into the aorta rather beyond the origin of the last great vessel of the head and neck from the arch. Condition of the artery in the fetus.

As the lungs do not give passage to the circulating fluid in the fetus, the impure blood in the pulmonary artery passes through the arterial duct into the aorta below the attachment of the vessels of the head and neck, in order that it may be transmitted to the placenta to be purified. But after birth, when the function of the lungs is established, the current of blood is directed along the branches of the pulmonary artery instead of through the arterial duct ; and this tube becoming gradually smaller, is obliterated before the eighth or tenth day, and forms finally the ligament of the arterial duct. Use.

The AORTA is the great systemic vessel which conveys the blood from the heart to the different parts of the body. It arches backwards at first to reach the spinal column, and is continued on the spine through the chest and abdomen. In the thorax the vessel is This great vessel extends

* The formation of the septum ventriculorum by the fibres of both ventricles is represented in this cut.

through chest and abdomen. divided into two parts—arch of the aorta, and the descending or thoracic aorta.

Its first part is arched. *Arch of the aorta* (fig. 105). The aorta has its origin in the left ventricle, and curving backwards over the windpipe and the gullet, forms an arch which ceases on the left side of the spinal column,

The extent at the lower border of the fifth dorsal vertebra. The arch has its convexity upwards and to the right, and its concavity to the root of the left lung ; and from it the large vessels for the supply of the upper part of the body take their origin. For the purpose of reducing to order the numerous connections of this portion of the aorta, it is divided into three parts—ascending, transverse, and descending.

Fig. 105.*

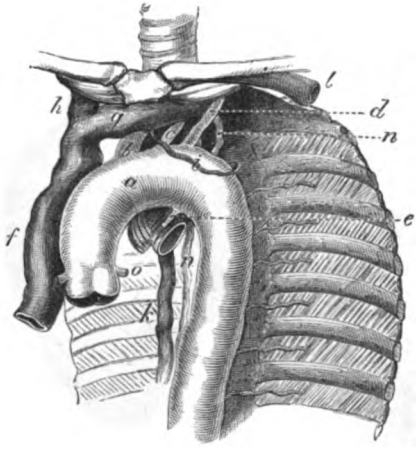

and divisions of the arch.

First part : The *first* or *ascending part* is about two inches in length, or slightly

length and connections. more, and is directed upwards behind, and close to the sternum : it reaches as high as the upper border of the cartilage of the second rib on the right side, and is contained nearly altogether in the pericardium. At first the pulmonary artery is superficial to it ; but, as the vessels take different directions, the arch is soon uncovered, and remains so to its termination. Behind it are the right branches of the pulmonary vessels. On the right side is the descending cava ; and on the left, the pulmonary artery. Near the heart the vessel bulges opposite the semilunar valves (fig. 105). There is some-

Gives origin to coronary arteries. times another dilatation along the right side, which is named the great *sinus* of the aorta.

Second part is transverse. The *second* or *transverse portion* recedes from the sternum and reaches from the second right costal cartilage to the left side of the body of the fourth dorsal vertebra (the lower border). It rests upon the trachea above the bifurcation, and is placed over the

Connections. œsophagus and the thoracic duct. Lying in front of this piece of the artery are the vagus, phrenic, and superficial cardiac nerves of the left side,—the first nerve sending backwards its recurrent branch

Gives origin to large vessels. beneath the vessel. Along the upper border is the left innominate

* Arch of the aorta and its great vessels. *a*. Aortic arch. *b*. Innominate artery. *c*. Left common carotid. *d*. Left subclavian. *e*. Ligamentum ductûs arteriosi. *f*. Vena cava superior. *g*. Left innominate vein. *h*. Right innominate vein. *i*. Left upper intercostal vein. *k*. Vena azygos major. *l*. Left subclavian vein. *n*. Thoracic duct. *o*. Coronary artery.

vein (*g*), to which the left upper intercostal vein (*i*) is directed over the left side of the arch ; and to the lower border near the termination, the remnant of the arterial duct (*e*) is attached. From it arise the three great vessels of the head and upper limbs.

Third part is without branches.

The *third* or *descending* part of the arch is very short, extending from the lower edge of the fourth to that of the fifth dorsal vertebra.* It lies against the fifth vertebra, and the fibro-cartilage between this and the fourth, and is covered by the pleura of the left side of the chest.

Things contained in the arch.

In the concavity of the arch of the aorta are contained the root of the left lung, the branching of the pulmonary artery with its arterial duct, and the left recurrent nerve. Deeper than those things, the œsophagus and the thoracic duct, with some lymphatic glands, may be recognised.

Five branches of the arch:

The *branches* of the arch of the aorta are five in number ; two come from the ascending, and three from the transverse part. The first two are the coronary arteries of the heart (*o*), which have been already noticed (p. 336). The other three are much larger in size, and supply the neck, the head, and the upper limbs. First on the right is the large trunk of the innominate artery (*b*) ; close to it is the left carotid (*c*) ; and last of all comes the left subclavian (*d*).

Innominate artery ends in carotid and subclavian.

The INNOMINATE ARTERY (*b* brachio-cephalic), the first and largest of the three branches, measures from one inch and a half to two inches in length. Ascending to the right beneath the sternum, it subdivides opposite the sterno-clavicular articulation into the right common carotid and the subclavian artery.

Length and connections.

The artery is crossed by the left innominate vein (*g*), and lies behind the upper piece of the sternum, and the origin of the hyoid and thyroid muscles. At first it rests on the trachea, but as it ascends it is placed on the right side of the air-tube. On its right is the innominate vein of the same side (*h*). Usually no lateral branch arises from the artery.

Left common carotid.

LEFT COMMON CAROTID ARTERY (*c*). The common carotid artery of the left side of the neck is longer than the right by the distance between the arch and the top of the sternum.

Connection in the thorax.

In the thorax the artery ascends obliquely to the left sterno-clavicular articulation, but not close to the first piece of the sternum and the origin of the depressor muscles of the hyoid bone and larynx. In this course it passes beneath the left innominate vein (*g*), and the remains of the thymus gland. At first it lies on the trachea, but it crosses afterwards to the left of that tube, so as to be placed over the œsophagus and the thoracic duct. To its outer side is the left vagus, with one or more cardiac branches of the sympathetic nerve.

* It is usually said that the second part of the aortic arch ends opposite the left side of the body of the second dorsal vertebra, and the third part, opposite the lower edge of the third vertebra. After examination, I have accepted the statement of Mr. Wood respecting the position of the aortic arch to the dorsal vertebræ. (Journal of Anatomy and Physiology for 1868.)

In the neck the connections of the vessels of opposite sides are not the same (p. 118).

Left subclavian artery.

The LEFT SUBCLAVIAN ARTERY (*d*) ascends to the neck through the upper aperture of the thorax. Beyond the first rib the vessels of opposite sides are alike (p. 117).

Course and connections in the thorax.

The trunk is directed almost vertically from the arch of the aorta to the inner margin of the first rib. In the thorax the vessel lies deeply, resting at first on the œsophagus, and afterwards on the vertebral column and the longus colli muscle. It is invested by the left pleural bag in all its extent. On its inner side is the trachea, and near the upper opening of the thorax the œsophagus with the thoracic duct is inside it. Somewhat anterior to the level of the artery, though running in the same direction, are some of the cardiac nerves.

Veins of the heart are:—

VEINS OF THE HEART (fig. 105.) In addition to the cardiac veins (p. 336) there are the superior and inferior cava, and the pulmonary veins:—the former are the great systemic vessels which return impure blood to the right auricle; and the latter convey pure blood from the lungs into the left auricle.

Superior cava;

The SUPERIOR OR DESCENDING CAVA (*f*) results from the union of the right and left innominate veins, and brings to the heart the blood of the head and neck, upper limbs, and thorax.

formed by innominate veins;

Its origin is placed on the right side of the sternum, opposite the interval between the cartilages of the first two ribs. From that spot the large vein descends to the pericardium, perforates the fibrous layer of that bag about one inch and a half above the heart,

ends in heart.

and ends in the right auricle. On its outer surface the vein is covered by the pleura, and the phrenic nerve is in contact with it.

Connections.

To the inner side is the ascending part of the arch of the aorta. Behind the vein is the root of the right lung.

Its branches.

When the cava is about to perforate the pericardium it is joined by the large azygos vein of the thorax (*k*); and higher up it receives small veins from the pericardium, and the parts in the mediastinal space.

Innominate veins are right and left.

The *innominate veins* are united inferiorly in the trunk of the descending cava. They are two in number, right and left; and each is formed near the inner end of the clavicle, by the union of the subclavian and internal jugular veins. The trunks differ in length and direction, and in their connections with the surrounding objects.

Right, an inch and a half long;

The *right* vein (*h*) is about one inch and a half long, and descends vertically, on the right side of the innominate artery, to its junction with the vein of the opposite side. On the outer surface the pleura covers it, and along it the phrenic nerve is placed.

left, twice as long and oblique in direction.

The *left* vein (*g*) is twice as long as the right, and is directed obliquely downwards above the level of the arch of the aorta. It crosses behind the sternum, and the remains of the thymus gland; and it lies on the three large branches of the aortic arch, as well as on the several nerves descending over the arch.

Their branches.

The *branches* of the veins are nearly alike on the two sides. Each

receives the internal mammary, the inferior thyroid, and the superior intercostal of its own side; and the left vein is joined in addition by some small thymic and pericardiac veins.

Sometimes the innominate veins are not united in the vena cava, but descend separately to the heart, where each has a distinct opening in the right auricle. When such a condition exists, the right vein takes the course of the upper cava in front of the root of the right lung; but the left vein descends in front of the root of the left lung, and turning to the back of the heart, receives the cardiac veins, before it opens into the right auricle. A cross branch connects the two above the heart.* Sometimes they open separately into the heart.

This occasional condition in the adult is a regular one in a very early period of the growth of the fetus; and two vessels are also persistent in some mammalia. When this usual in fetus.

Change of the two veins into one. The changes taking place in the veins during the growth of the fetus, to produce the arrangement common in the adult, concern the trunk on the left side. The following is an outline of them. First the cross branch between the two trunks enlarges, and forms the future left innominate vein. Next the left trunk below the cross branch disappears at its middle, and undergoes transformations at each end:—At the upper end it becomes converted into the superior intercostal vein. At the lower part it remains pervious for a short distance as the coronary sinus; and even the small oblique vein opening into the end of that sinus in the adult (p. 336), is a remnant of the trunk of the vein that lay beneath the heart. How two are changed into one, and coronary sinus formed.

In the adult there is a vestige of the occluded vessel in the form of a fold of the serous membrane of the pericardium in front of the root of the left lung; this Mr. Marshall names the *vestigial fold* of the pericardium (p. 333). † Vestige in the pericardium.

The INFERIOR or ASCENDING CAVA enters the right auricle as soon as it has pierced the diaphragm. No branches join the vein in the thorax. The anatomy of this vein will be given with the vessels of the abdomen (p. 536). Inferior cava.

The PULMONARY VEINS are two on each side. They issue from the fissure of the root of the lung, and end in the left auricle: their position to the other vessels of the root has been noticed at p. 332. Four pulmonary veins.

The right veins are longer than the left, and lie beneath the aorta and the right auricle of the heart. The superior receives its roots from the upper and middle pulmonic lobes, and the inferior vein is formed by branches of the lower lobe. Right veins longest.

The left veins cross in front of the descending aorta; and one springs from each lobe of the lung. Left veins.

NERVES OF THE THORAX.

The pneumo-gastric and the sympathetic nerves supply the viscera of the thorax. Through the cavity courses the phrenic nerve to the diaphragm. Nerves of the thorax.

Dissection. The phrenic nerve is sufficiently denuded for its exa- To trace the nerves,

* An example of two large vessels, "double vena cava," opening into the right auricle in the adult, is contained in the Museum of University College.

† See a paper by Mr. Marshall on the development of the veins of the neck (Philosoph. Transac. 1850.)

mination ; but the student should trace the vagus nerves through the thorax.

particularly vagus.

The vagus is to be followed, on both sides, behind the root of the lung, and its large plexus in that position is to be dissected out : a few filaments of the gangliated cord of the sympathetic coming forwards over the spinal column to the plexus, must be looked for. In front of the root on the left side, the nerve supplies a few pulmonary filaments. Beyond the root the vagus is to be pursued along the œsophagus by raising the lung and removing the pleura.

Phrenic nerve of the cervical plexus, passes to diaphragm.

The PHRENIC NERVE is a branch of the cervical plexus (p. 73). In its course through the thorax it lies along the side of the pericardium, and at a little distance in front of the root of the lung, with a small companion artery. When near the diaphragm it is divided into branches : these perforate the muscle, and are distributed on the under surface. The nerves of opposite sides differ in length, and in their connections above the root of the lung.

Right nerve above root of lung.

The *right* nerve is deeper at first, and is also shorter and straighter than the left. In entering the chest it crosses behind the subclavian vein, but in front of the internal mammary artery; and it lies afterwards along the right side of the innominate vein and superior cava till it reaches the root of the lung.

Left nerve above root :

The *left* nerve crosses the subclavian artery, but has the same position as the right to the mammary vessels when entering the cavity. In the thorax it is directed in front of the arch of the aorta to the root of the lung, and makes a curve lower down around

is longer than right.

the projecting heart. Before reaching the aorta the nerve is placed external to the left common carotid artery ; and crosses the left vagus from without inwards, so as to be internal to that nerve on the arch.

Some offsets.

Branches. Some small filaments are said to be furnished from the nerve to the pleura and pericardium.

Internal mammary artery

Internal mammary artery. A small part of this artery, which lies beneath the first rib, and winds round the phrenic nerve and the innominate vein to reach the side of the sternum, is now to be learnt. It gives the following offset :—

gives phrenic branch.

The *superior phrenic branch* (comes nervi phrenici) is a very slender artery, which accompanies the phrenic nerve to the diaphragm, and is distributed to that muscle, anastomosing therein with other branches of the aorta (p. 534), and with the musculo-phrenic branch of the internal mammary (p. 253).

Vagus nerve.

The PNEUMO-GASTRIC NERVE (p. 188) passes through the thorax to the abdomen. In the lower part of the thorax the nerves of opposite sides have a similar position, for they pass behind the root of the lung, each on its own side, and along the œsophagus to the stomach. But above the root of the lung, the right and left nerves differ much. Each supplies branches to the viscera, viz. to the heart, the windpipe and lungs, and the gullet.

Right vagus above lung root,

The *right* vagus is posterior to the left in position. It enters the thorax between the subclavian artery and the innominate vein,

and is directed obliquely backwards, by the side of the trachea and between this tube and the œsophagus, to the posterior aspect of the root of the lung, where it gives rise to the posterior pulmonary plexus. From the plexus two large offsets are continued to the back of the gullet, and unite below into one trunk, which reaches the posterior surface of the stomach.

and on back of œsophagus.

The *left* nerve appears in the thorax on the outer side of the left common carotid artery, and courses over the arch of the aorta, and beneath the root of the lung, forming there a larger plexus than on the right side. From the pulmonic plexus one or two branches pass to the front of the œsophagus, and join with offsets of the right nerve in a plexus ; but these pieces are collected finally into one trunk, which is continued on the front of the gullet to the anterior part of the stomach.

Left nerve above root of lung,

and on front of œsophagus.

The *branches* of the pneumo-gastric nerve in the thorax are the following :—

Branches are ;—

a. The *recurrent* or *inferior laryngeal* nerve, arising on the right side on a level with the subclavian artery, and on the left at the lower border of the arch of the aorta, bends backwards to the trachea, along which it ascends to the larynx. On each side this branch is freely connected with the cervical cardiac branches of the sympathetic nerve, especially on the left side beneath the arch of the aorta.

Recurrent laryngeal.

b. Cardiac branches (thoracic). Besides the cardiac branches furnished by the vagus in the neck, other offsets pass in front of the trachea to the cardiac plexus. On the right side they come from the trunk of the vagus and the recurrent branch, but they are supplied by the recurrent nerve alone on the left side.

Cardiac branches ;

The termination of the lower *cervical cardiac branch* of each vagus nerve (p. 111) may be now seen. The branch of the right lies by the side of the innominate artery, and joins a cardiac nerve of the sympathetic of the same side ; and the branch of the left vagus crosses over the arch of the aorta, to end in the superficial cardiac plexus (p. 337).

lower cervical cardiac branch.

c. Pulmonary branches. There are two sets of nerves for the lung, one on the anterior and the other on the posterior aspect of the root.

Pulmonary branches :

The anterior branches are two or three in number, and small in size, and communicate with filaments of the sympathetic on the pulmonary artery : these nerves are best seen on the left side.

small anterior,

The posterior branches are the largest and much the most numerous. Forming a plexiform arrangement (posterior pulmonary plexus) behind the root of the lung by the flattening and splitting of the trunk of the nerve, they are joined by filaments from the third and fourth ganglia of the knotted cord of the sympathetic, and are conveyed into the lung on the divisions of the air tube.

large posterior, form a plexus.

d. Œsophageal branches are furnished to the gullet, but in greatest abundance in the lower half. Below the root of the lung the branches of the pneumo-gastric nerves surround the œsophagus with a network (*plexus gulæ*).

Œsophageal branches form a plexus.

Sympathetic in thorax consists of

SYMPATHETIC NERVE. In the thorax the sympathetic nerve consists of a knotted cord along each side of the spinal column, which communicates with the spinal nerves: and of a large prevertebral or cardiac plexus, which distributes branches to the heart and the lungs.

a gangliated cord,

The gangliated cord will be seen in a future stage of the dissection, after the heart and the lungs have been removed (p. 366).

and a central cardiac plexus.

The CARDIAC PLEXUS lies at the base of the heart around the great blood-vessels. A part of this network, the superficial cardiac plexus, has been already described (p. 337). The remaining part, or the deep cardiac plexus, is placed beneath the arch of the aorta.

Dissection of the plexus.

Directions. The cardiac plexus has been injured by the previous examination of the heart, so that it should be dissected in a body in which the heart and the large vessels are entire.

To find the right part.

Dissection. The arch of the aorta is to be cut across near the heart and close above the pulmonary artery, and is to be drawn over to the left side: next, the upper cava is to be divided above the entrance of the vena azygos, and its lower part is to be thrown down. By the removal of some fibrous and fatty tissues and lymphatic glands, the right part of the plexus, in which the nerves of the right side are united, will be seen in front of the trachea, above the right branch of the pulmonary artery. The offsets to the heart should be followed downwards on the trunk of the pulmonary artery; and those to the lung should be traced along the right branch of that vessel.

To expose the left.

To lay bare the part of the plexus into which the nerves of the left side of the body enter, the arch is to be cut through a second time, to the right of and close to the junction of the ligamentum arteriosum with it; and the transverse part of the arch is to be turned upwards with the great vessels attached. The lymphatic glands and the areolar and fatty tissue being cleared away from the plexus as on the opposite side, the offsets to the posterior coronary plexus of the heart will be visible.

Deep cardiac plexus.

Deep cardiac plexus. This large centre is situate between the trachea and the arch of the aorta, above the branches of the pul-

Its situation;

monary artery. In it are united the cardiac nerves of the sympathetic of both sides of the neck, except the highest nerve of the left side: and the cardiac branches of the vagus in the neck and chest, with the exception of the lowest cervical branch of the left side. From it nerves are furnished to the heart and lungs.

two parts.

The several nerves entering the plexus are not intermingled in a plexiform mass in front of the trachea; but those of the right side unite together on the right of the air tube, and those of the left have a like junction on their side.

Right part, how formed.

The *right part of the plexus* is placed above the right branch of the pulmonary artery, and receives the nerves of the right side, viz. the cardiac nerves of the sympathetic in the neck; the cardiac branches of the trunk of the vagus, in both the neck and chest; and the cardiac offsets of the recurrent branch.

Branches to

The branches of this half of the plexus are distributed mostly to

the right side of the heart, and pass downwards before and behind the right branch of the pulmonary artery: those in front running on the trunk of the pulmonary artery to end in the anterior coronary plexus (p. 337); and the nerves behind supply the right auricle of the heart. Offsets are sent laterally on the branch of the artery to the root of the lung.

anterior coronary plexus.

A few go to root of lung.

The *left half of the plexus* lies close to the ligamentum arteriosum, and rather on the left of the trachea. In it are collected the cardiac nerves of the sympathetic ganglia of the left side of the neck, except the highest; and numerous and large branches of the left recurrent nerve of the vagus.

Left part: nerves entering it:

Nerves descend from it to the heart around the left branch and the trunk of the pulmonary artery, and after supplying branches to the left auricle, terminate in the posterior coronary plexus (p. 337). A considerable offset is directed forwards by the side of the ligamentum ductûs arteriosi to the superficial cardiac plexus; and some nerves reach the left anterior pulmonary plexus by coursing along the branch of the pulmonary artery.

offsets end in left coronary plexus.

and in root of lung.

Termination of the *cardiac branches* of the *sympathetic nerve* of the neck (p. 115).

Other cardiac nerves.

On the right side there are usually only two cardiac nerves entering the thorax, for the highest nerve is blended commonly with one of the others. The middle and inferior nerves pass beneath the subclavian artery to the right half of the deep plexus: they communicate with the branches of the recurrent laryngeal nerve of the vagus.

Two right enter deep plexus.

On the left side the highest cardiac nerve lies over the arch of the aorta, and ends in the superficial cardiac plexus; it may give a branch beneath the arch to the deep plexus. Only one other nerve, the lower cardiac, may be seen entering the left side of the deep plexus, as the middle one oftentimes blends with it.

One left enters superficial; others the deep plexus.

THE TRACHEA AND THE LUNG.

Dissection. To see the pieces of the air tube in the root of the lung, it will be necessary to remove the pulmonary artery with its branches, and the pulmonary veins. And when the transverse part of the arch of the aorta, which has been already cut through, is turned to one side, the dissector will be able to clear away the bronchial glands, the nerves, and the fibrous tissue from the part of the trachea in the thorax, and from the branches into which it bifurcates.

To see the trachea and its divisions.

The TRACHEA, or the air tube, reaches from the larynx to the lungs, and lies on the front of the spinal column. The tube begins opposite the fifth cervical vertebra; and it ends commonly at the fourth dorsal vertebra by dividing into two pieces (bronchi) one for each lung. Its point of splitting may be a vertebra lower.

Trachea

ends in bronchi.

Its connections in the neck are described in p. 120, and its structure in p. 167. The tube in the thorax remains to be studied.

In the neck.

Its connections in the thorax.

In the thorax the trachea is situate with the great vessels in the space between the pleural bags. Here it is covered by the arch of the aorta, by the innominate and left carotid arteries, and by the cardiac plexus of nerves. Behind the air tube is the œsophagus, which is slightly inclined to the left near the arch of the aorta. On the right side are the vagus, and the innominate artery, for a short distance, after this has passed over the trachea; and on the left side lie the left subclavian artery, and the vagus with its recurrent branch.

Bronchi lie in the roots of the lungs; are like the trachea in form.

The *bronchi*, or the branches of the air tube, are contained in the roots of the lungs, and are surrounded by vessels, glands, and nerves. Near the lung each is divided into as many primary pieces as there are lobes. In their structure and form the bronchi resemble the windpipe, for they are round and cartilaginous in front, but flat, and muscular and membranous behind. Their position behind the other pulmonary vessels has been described at p. 332; but the characters of each are now to be noticed.

The right differs from the left branch.

The *right* branch is about an inch in length, and is larger than the left; it passes outwards, on a level with the fourth dorsal vertebra, beneath the arch of the aorta and the upper cava, and above the right pulmonary artery: the vena azygos arches above it.

The *left* branch, about two inches long, is directed obliquely downwards through the arch of the aorta, and joins the root of the left lung a vertebra lower than on the opposite side. The tube lies on the œsophagus and thoracic duct, and on the aorta; it is at first below the level of the corresponding pulmonary artery.

Course and connections.

Remove the lungs.

Dissection. The lungs are to be removed now from the body by cutting through the vessels of the root.

Take away heart and pericardium.

The remains of the heart and pericardium are to be taken away afterwards. For their removal the inferior cava is to be divided, and the pericardium to be detached from the surface of the diaphragm; in removing the pericardium, the dissector should be careful not to injure the things contained in the interpleural space in front of the spine.

Surface of lung is smooth; is marked by lobules and small cells.

PHYSICAL CHARACTERS OF THE LUNG. The surface of the lung is smooth and shining, and is invested by the pleura. Through the serous covering the mass of the lung may be seen to be divided by septa, into small irregularly sized pieces or lobules. On looking closely at it, especially at a thin margin, minute cells will be perceived in it.

Colour varies with age.

The tint of the lung varies with age. In infancy the colour is a pale red; but in the adult the texture becomes grayish, and presents here and there dark gray spots or lines of pigment, whose shade deepens with increasing age, and becomes even black in old people.

Accidental colour.

After death, the colour of the posterior border may be bluish-black from the accumulation of blood.

Consistence.

To the touch the lung is soft and yielding, and on a section the pulmonary substance appears like a sponge; but the lung which is deprived of air by pressure has a tough leathery feel.

Crepitation,

Slight pressure with the thumb and finger drives the air from the containing spaces through the pulmonary structure, and produces the

noise known as crepitation. If the lung contains serum, a frothy red fluid will run out when it is cut.

The texture of the lung is very elastic; this elasticity causing the organ to diminish greatly when the thorax is opened, and to expel air that may be blown into it. and elasticity

The specific gravity of the lung varies with the conditions of dilatation and collapse, or of infiltration with fluid. When the pulmonary substance is free from fluid, and filled with air, it floats in water; but when it is quite deprived of air it is slightly heavier than water, and sinks in that fluid. The weight of the lung is influenced greatly by the quantity of foreign material contained in its texture; ordinarily it ranges from eighteen to twenty one ounces, and the right lung is about two ounces heavier than the left. In the male the lungs are larger, and slightly heavier than in the female. Specific gravity, and weight of the lung.

Dissection. By tracing the large branches of the bronchi, and the blood-vessels and nerves into the lung, the mode of branching of the air tube will be apparent; and by inflating a part of the lung, the cellular structure may be seen. But the arrangement of the small air cells about their tube, and the disposition of the different vessels, cannot be ascertained without fine injections and a microscope. Follow bronchi and vessels into the lung.

STRUCTURE OF THE LUNG. The spongy pulmonary tissue consists of minute recesses or cells, in which the smallest branches of the air tube terminate; and the mass of the lung is formed by the collection of those cells into small groups or lobules, and by the aggregation of the lobules into larger masses or lobes. Each lobule is distinct from its fellows, and is furnished with its air tube and nerves, and with its set of vessels concerned in the function and nutrition. Outline of the elements of the lung.

The portions of the lung are united by a serous covering, prolonged continuously over the surface; and by a subserous layer of areolar tissue which penetrates into the interior, subdividing it into pieces. These several parts are examined more in detail below. Covering and uniting layers.

Serous and subserous coverings. The casing derived from the pleura is thin and transparent, and forms an entire capsule for the lung, except at the root where the vessels enter. The subserous areolar layer contains fibres of elastic tissue, and not only covers the surface, but extends inwards, establishing the division of the mass into lobules: where it separates the lobules it is named interlobular tissue, and is free from fat. Serous covering and areolar tissue.

Bronchial branches in the lung. When a bronchus is followed into the pulmonary structure it is found to divide generally in a binary order, and to diminish in size at each subdivision, until one terminal offset appertains to a lobule. In the lobule the tube has a diameter of $\frac{1}{60}$ to $\frac{1}{30}$ of an inch. When this last degree of diminution is reached, the tube gives origin to the air cells. Branches of the bronchi in the lung, till they end in cells.

The larger bronchial branches have the same composition as the trachea, but they are round in the lung, instead of being semi-elliptical as in the trachea. The smallest branches want some of Difference in tubes in form.

the elements found in the larger bronchi; and those from which the cells spring are irregular in shape, appearing to be spaces amongst the cells rather than tubes with continuous walls.

Changes in air tube in the lung.

Changes in the bronchi. The modifications of the component parts of the bronchi are the following:—The *pieces of cartilage* are broken up in the smaller bronchial tubes, and are scattered over the wall as irregular fragments. Becoming thinner and smaller as the subdivision of the air tube proceeds, they at last disappear, and are absent from the terminal branches. The *fibrous* and *elastic* tissues of the bronchial tubes are continued to the air cells, but in the small cell-bearing branches, the bundles of elastic tissue are diffused, and, much diminished in strength, blend with the fibrous or areolar tissue to form the wall. The *muscular fibres* are spread over the inner surface of the smaller bronchi, where they have an annular arrangement; they extend beyond the limit of the pieces of cartilage, but they cease where the cells begin. The *mucous membrane* becomes thinner as it extends onwards, and is finally continued to the cells, where it is transparent. Its epithelium is columnar and ciliated in the bronchial tubes, but is changed to laminar in the air cells.

Pieces of cartilage.

Fibrous and elastic tissue.

Muscular fibres.

Mucous membrane.

Lobules, how formed.

Lobules and lobes. A lobule is a cluster of air cells around a terminal branch of the air tube. Varying in size and shape, each lobule is invested by areolar tissue, and possesses its own offset of the air tube, as well as distinct branches of vessels and nerves.

Lobes.

The lobes are produced by the aggregation of the lobules.

Nature and form of the air cells;

position on air tubes.

Size.

Structure.

The *air cells* are the little recesses or dilatations connected with the smallest branches of the air tube. They are polyhedral in form, except on the surface of the lung, and are distinct one from another, save through the channel of the air passage. The cells are clustered in groups around the terminal pieces of the air tube, with which they communicate by large orifices; they are about $\frac{1}{100}$ of an inch across, but they are larger on the surface and at the edges than deep in the lung. The cell wall is formed by areolar and elastic tissue, and is lined by a transparent mucous membrane possessing laminar epithelium. Beneath the mucous lining is a network of capillaries of the pulmonary vessels.

Vessels of the lung.

VESSELS OF THE LUNG. Two sets of vessels are furnished to the lung, one being concerned in its function, the other in the nutrition. The vessels conveying blood to the lung to be aërated, and carrying that fluid away after it has been subjected to the respiratory process, are named pulmonary. The vessels connected with the nutrition of the texture are called bronchial.

Pulmonary artery

The *pulmonary artery* divides like the bronchus, which it accompanies to the lobule. At the lobule the arterial branch is minutely subdivided, and its ramifications enter the interlobular fissure to end in the cell wall in the following way:—Over the bottom of the cell they form a very fine capillary network, but around the opening they give rise to a circular vessel; and the circles of several cells communicate with each other.

and vein.

The *pulmonary veins* begin in the vascular network before men-

tioned. The twigs issuing from the several lobules are destitute of valves, and are united in larger tubes which course to the root of the lung. Although the small lobular branches of the arteries remain separate from one another, the corresponding veins anastomose together.

Bronchial artery.

The *bronchial arteries* enter the lung on the air tube, and supply deep branches to it and the contiguous glands, to the large blood-vessels, and to the interlobular areolar tissue of the lung. On the smallest air tubes minute branches anastomose with offsets of the pulmonary arteries.

Superficial offsets.

Superficial tortuous offsets of the artery ramify beneath the pleura, forming a capillary network.

Bronchial vein.

The *bronchial vein* begins by twigs corresponding with the superficial and deep branches of the artery. Leaving the lung at the root, the vein ends differently on opposite sides of the body (p. 362).

Pulmonary nerves.

Lymphatics.

Nerves and lymphatics. The lung receives *nerves* from the vagus and the sympathetic; and the offsets follow the branches of the air tube, but their ending is uncertain. Remak describes small ganglia on the sympathetic filaments. The *lymphatics* of the lung are both superficial and deep, and enter the bronchial glands at the root of the lung.

PARTS ON THE SPINE AND THE SYMPATHETIC CORD.

In front of the spinal column are the objects in the interpleural space of the posterior half of the mediastinum, viz. the aorta, azygos veins, thoracic duct, œsophagus, and splanchnic nerves.

Dissection of thoracic duct,

Dissection. The thoracic duct should be found first near the diaphragm by removing the pleura; there it is about as large as a crow quill, and rests against the right side of the aorta: this slender vessel may be injected with tallow.

of other objects,

The areolar tissue and the pleura are to be cleared away from the different things before mentioned; and the azygos or intercostal veins, one on the right and two on the left of the aorta, should be dissected. Next follow the thoracic duct upwards beneath the arch of the aorta, and along the œsophagus beneath the pleura, till it leaves the upper aperture of the thorax.

and of sympathetic.

After raising the pleura from the inner surface of the chest, the gangliated cord of the sympathetic nerve will be seen lying over the heads of the ribs. Branches are to be followed outwards from the ganglia to the intercostal nerves; and others inwards over the bodies of the vertebræ,—the lowest and largest of these forming the three trunks of the splanchnic nerves.

Thoracic aorta: extent;

The DESCENDING THORACIC AORTA is the part of the great systemic vessel above the diaphragm. Its extent is from the lower border of the fifth dorsal vertebra (the left side), where the arch ceases, to the front of the last dorsal vertebra.

course;

Contained in the interpleural space in front of the spine, the vessel is rather curved, lying at its upper end on the left, but below on the front of the spinal column. Beneath it are the vertebræ and

and connections. the smaller azygos veins. In front of the vessel is the root of the left lung with the pericardium. On its left side it is covered throughout by the pleura ; and on its right side are the œsophagus and the thoracic duct, though near the diaphragm the gullet is placed over the aorta.

Branches. The *branches* of the vessel are distributed to the surrounding parts, and are named from their destination bronchial, pericardial, œsophageal, mediastinal, and intercostal.

Arteries of the lung: distribution: *a.* The *bronchial arteries* supply the structure of the lungs, and adhere to the posterior part of the bronchial tubes, on which they ramify (p. 361) ; they give some twigs to the bronchial glands and the œsophagus.

two left, For the left lung there are two arteries (superior and inferior), which arise from the front of the aorta at a short distance from each other.

one right. The artery of the right lung arises in common with one of the left bronchial arteries (superior), or from the first intercostal artery of the right side.

Vein of the lung. *Bronchial veins.* A vein issues from the root of each lung, and ends in the following manner :—the right joins the larger azygos vein ; and the left ends in the superior intercostal vein of its own side.

Pericardial branches. *b.* The *pericardial branches* are some irregular twigs, which are furnished to the posterior part of the cardiac bag.

Œsophageal branches. *c.* *Œsophageal branches* arise at inconstant points of the aorta, and are four or five in number. Ramifying in the gullet, the vessels anastomose with one another ; above, they communicate with branches of the inferior thyroid artery near the pharynx ; and below, with twigs of the coronary artery of the stomach.

Mediastinal branches. *d.* Small *mediastinal branches* (posterior) supply the areolar tissue and the glands in the interpleural space.

Intercostal arteries: *e.* The *intercostal arteries* are ten on each side ; nine are furnished to the same number of lower intercostal spaces, whilst the last lies

number, below the twelfth rib : to the upper two spaces branches are supplied from the intercostal artery of the subclavian trunk.

course to intercostal spaces, These small vessels arise from the posterior part of the aorta, and run outwards on the bodies of the vertebræ, beneath the cord of the sympathetic nerve, to the intercostal spaces, where each divides into an anterior and a posterior branch. In this course the upper arteries have a somewhat oblique direction ; and as the aorta

right longest. lies on the left of the spine the right vessels are the longest : the right run also beneath the œsophagus, the thoracic duct, and the large azygos vein. Many twigs are supplied to the bodies of the vertebræ.

The anterior branch of upper In the spaces bounded by the true ribs, the *anterior branch*, the larger of the two, continues onwards between the muscular strata nearly to the anterior third of the intercostal space, where it ends in two pieces, which anastomose with the intercostal arteries of the

occupies intercostal space internal mammary (p. 253). At first the artery lies in the middle of the intercostal space, beneath the pleura and a fascia from the internal intercostal muscle, and resting on the external intercostal

layer ; but near the angle of the rib it ascends to the upper boundary. Accompanying the artery are the intercostal vein and nerve,—the vein being commonly above, and the nerve below it ; but in the upper spaces the nerve is, at first, higher than the artery.

with vein and nerve.

Below the true ribs the vessels are contained partly in the thoracic and partly in the abdominal wall. Behind they have the same course and connections as the higher intercostals ; but in the wall of the abdomen they lie between the two deep muscles ; they will be noticed hereafter (p. 453).

Anterior branch of lower enters wall of abdomen.

Branches are furnished to the intercostal and abdominal muscles, and to the ribs. About the centre (from front to back) of the intercostal space a superficial twig arises, which accompanies the cutaneous nerve.

sets.

The highest artery of the aortic set of intercostals anastomoses with the superior intercostal branch of the subclavian artery ; and the lowest (below the last rib) enters the abdominal wall, and anastomoses with the lumbar arteries (p. 544).

Anastomoses.

The *posterior branch* turns backwards between a vertebra and an ascending costo-transverse ligament, and is distributed in the Back (p. 397). As it passes by the intervertebral foramen it furnishes a small spinal branch to the vertebræ and the spinal cord. (See VESSELS OF THE SPINAL CORD.)

Posterior branch turns to the back.

The *intercostal vein* resembles closely the artery in its course and branching. Near the head of the rib it receives a contributing dorsal branch, and then joins an azygos vein.

Intercostal vein.

The *superior intercostal artery* of the subclavian trunk (p. 71) descends over the neck of the first rib, external to the ganglion of the sympathetic, and supplies a branch to the first intercostal space : continuing to the second space, which it supplies in like manner, it anastomoses with the upper aortic branch.

Superior intercostal supplies one or two spaces.

Its intercostal offsets divide into an anterior and a posterior branch, like the arteries from the aorta.

The *vein* accompanying the artery opens into the innominate vein of the same side. The left superior intercostal vein (fig. 105, *i*), formed by branches from the two or three highest spaces, is joined by the left bronchial vein, and ends in the left innominate vein, after crossing the arch of the aorta.

Its vein on the right and left sides.

The INTERCOSTAL OR AZYGOS VEINS are two in number on the left side and one on the right, and receive branches corresponding with the offsets furnished by the thoracic aorta.

Three azygos veins.

The *right* or *larger azygos* (fig. 106, [3]) begins in the lumbar veins on the right side of the spine ; and its origin is described with the vessels of the abdomen. It enters the thorax through the aortic opening of the diaphragm, and ascends on the right side of the thoracic duct, over the intercostal arteries and the bodies of the vertebræ. Opposite the fourth intercostal space the vein arches forwards above the root of the right lung, and enters the superior cava as this vessel pierces the pericardium. Its valves are very incomplete, so that blood may flow either way ; and the intraspinal and intercostal veins may be injected through it.

Large azygos is on right side of spine, and joins superior cava.

Branches joining it.

Branches. In this vein are collected the intercostals of the right side below the upper two spaces; some of the intercostals of the left side of the thorax, through the left azygos veins; and some small œsophageal, mediastinal, and vertebral veins, with the right bronchial vein.

Use of vein.

By means of the right azygos vein the inferior communicates with the superior cava, so that blood may reach the heart from the lower half of the body, if the inferior cava should be obstructed; or the opposite, if the upper cava is impervious.

Left lower vein

The *left lower azygos vein* (fig. 106, [4]) begins in the abdomen in the lumbar veins of the left side of the vertebral column. Entering the thorax along with the aorta, or through the crus of the diaphragm, the vein ascends on the left of the aorta as high as the seventh or eighth dorsal vertebra, where it crosses beneath that vessel and the thoracic duct to end in the right azygos. It receives the four or five lower intercostal veins of the left side, and some œsophageal and mediastinal branches.

begins in abdomen,

ends in larger azygos.

Branches.

Left upper vein.

The *left upper azygos vein* (fig. 106, [5]) is formed by offsets from the spaces between the superior intercostal and the preceding. Receiving three or four branches, the trunk either joins the lower azygos of its own side, or crosses the spine to open into the right vein.

Œsophagus

The ŒSOPHAGUS or gullet is a hollow muscular tube, which extends from the pharynx to the stomach: the cervical portion has been described at p. 120, and the thoracic part is now to be examined.

in the thorax

Appearing in the thorax rather to the left of the middle line, the gullet is directed beneath the arch of the aorta, and reaches the middle of the spine about the fifth dorsal vertebra. From that spot it is continued through the interpleural space on the right of the aorta, till near the diaphragm, where it takes a position over the aorta, to gain the œsophageal opening of that muscle.

passes through diaphragm.

Parts covering it,

As far as the aortic arch the œsophagus lies beneath the trachea, though it is inclined somewhat to the left of the air tube; beyond the arch it is crossed by the left bronchus, and is concealed by the pericardium as far as the diaphragm. At the upper part of the thorax the gullet rests on the longus colli muscle and the vertebræ; but below the arch of the aorta it is separated from the spine by the intercostal vessels, and the aorta. Laterally it touches the left pleura above the arch, and both pleuræ below, but more of the right than the left. Below the bronchus the pneumo-gastric nerves surround the œsophagus with their branches; and above the same spot the thoracic duct is in contact with it on the left.

beneath it,

and on sides.

Three coats are in it.

Structure. If a piece of the gullet be removed and distended with tow, it will be easy to show a muscular, fibrous, and mucous coat, one within another.

A muscular coat of

The *muscular coat* is thick and strong, and possesses two layers of fibres, of which the external is longitudinal, and the internal circular in direction, like the muscular tunic of the other parts of the alimentary tube. In the upper third of the œsophagus the fibres are red, but below that spot the colour becomes paler.

The *external layer* is formed of parallel longitudinal fibres, which form an entire covering, and end below on the stomach. The fibres begin opposite the cricoid cartilage (p. 132); and at intervals varying from half an inch to an inch and a half, they are connected with tendinous points ($\frac{1}{20}$ to $\frac{1}{10}$ of an inch long) like the fibres of the rectus abdominis muscle. external longitudinal

The *internal layer* of circular fibres is continuous above with the fibres of the pharynx; they are more oblique at the middle than at either end of the œsophagus. and internal circular fibres.

The *fibrous layer* is situate between the muscular and mucous coats, and attaches the one to the other loosely. Fibrous layer.

The *mucous coat* will be seen on cutting open the tube: it is reddish in colour above but pale below, and is very loosely connected with the muscular coat, so that it is thrown into longitudinal folds when the œsophagus is contracted. Lining the interior is a thick layer of scaly epithelium; and the surface is studded with minute papillæ. Mucous coat. Epithelium and papillæ.

Some *compound glands* (œsophageal) are scattered along the tube: at the lower end of the gullet they are most numerous, and form a ring (cardiac) close to the stomach. Some glands.

Lymphatics of the Thorax. In the thorax are lymphatic vessels of the wall and the viscera, which enter collections of glands, and end in one or other of the lymphatic ducts. Besides these, the large thoracic duct traverses the thorax in its course from the abdomen to the neck. Lymphatics in the thorax.

Lymphatic glands. Along the course of the internal mammary artery lies a chain of *sternal* or mediastinal glands, which receive lymphatics from the front of the chest, the thymus body, the pericardium, and the upper surfaces of the diaphragm and liver. Sternal glands.

On each side of the spine, near the heads of the ribs, as well as between the intercostal muscles, is placed a group of *intercostal* glands for the reception of the lymphatics of the posterior wall of the thorax. Intercostal.

Numerous *bronchial* glands are situate at the division and along the side of the trachea, through which the lymphatics of the lung pass; and beneath the arch of the aorta are a few *cardiac* glands, to which the lymphatics of the heart are directed. Bronchial and cardiac.

Along the side of the aorta and œsophagus is a chain of *œsophageal* glands, which are joined by the lymphatics of the œsophagus, and communicate with those of the lungs. Œsophageal.

The *thoracic duct* (fig. 106, [1]) is the main channel by which the lymphatic and lacteal fluid of the lower half of the body, and of the left side of the upper half of the body, is conveyed into the blood. The duct begins in the abdomen in an enlargement (chyli receptaculum, p. 540), and ends in the left subclavian vein of the neck. It is about eighteen inches in length, and is contained in the thorax, except at its origin and termination. It has the undermentioned connections:— Thoracic duct. begins in the abdomen and ends in neck.

Entering the cavity on the right of the aorta and through the same opening, the duct ascends on the right side of that vessel, Connections in the thorax:

as high as the arch. Opposite the fifth dorsal vertebra it passes beneath the aortic arch, and is applied to the left side of the œsophagus, on which it is conducted to the neck under the left subclavian artery. At the lower part of the neck the duct arches outwards, as before described (p. 117), to open into the left subclavian vein.

Fig. 106.*

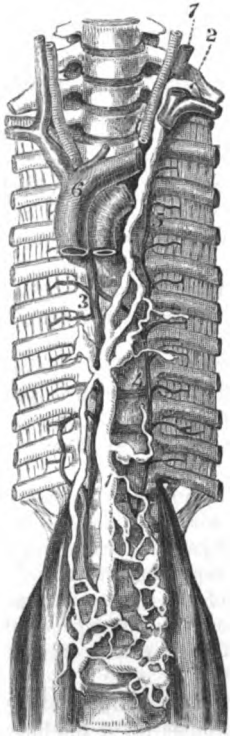

may be divided;

is furnished with valves,

receives most lymphatics.

Right duct is in the neck:

receives lymphatics of one-fourth of body.

In this course the tube is oftentimes divided in two, which unite again; or its divisions may even form a plexus. Near its termination it is frequently branched. It is provided with valves at intervals, like a vein; and these are in greatest number at the upper part.

Branches. In the thorax the duct receives the lymphatics of the left half of the cavity, viz., from the sternal and intercostal glands; also the lymphatics of the left lung, the left side of the heart, and the trachea and œsophagus.

The *right lymphatic* duct (fig. 27) receives large branches from the viscera of the thorax. It is a short trunk, about half an inch in length, and opens into the angle of union of the subclavian and jugular veins of the same side (p. 71): its opening is guarded by valves.

Branches. Into this trunk the lymphatics of the right upper limb, and right side of the head and neck pour their contents. In addition, the lymphatics of the right side of the chest, right lung and right half of the heart, and some from the right lobe of the liver, after passing through their respective glands, unite into a few large trunks, which ascend beneath the innominate vein to reach the duct in the neck.

Structure.

Structure of the ducts. The wall of the tube resembles that of the blood-vessels in structure (p. 118).

Thoracic cord of sympathetic

CORD OF THE SYMPATHETIC NERVE. The thoracic part of the gangliated cord of the sympathetic nerve is covered by the pleura, and is placed over the heads of the ribs, and the intercostal vessels.

has twelve ganglia.

The ganglia on it are usually twelve, one being opposite each dorsal nerve, but this number varies much. The upper ganglion is the largest; and the last two are rather anterior to the line of the

* View of the thoracic duct, and the intercostal veins. 1. Thoracic duct. 2. Ending of the duct in the left subclavian vein. 3. Large or right azygos vein. 4. Left lower azygos or intercostal vein. 5. Left upper azygos or intercostal. 6. Vena cava superior. 7. Left internal jugular vein, cut through.

others, being situate on the side of the bodies of the corresponding vertebræ.

Each ganglion furnishes external branches to communicate with the spinal nerves, and internal for the supply of the viscera.

Branches

External or *connecting branches* (fig. 107). Two offsets pass outwards from each ganglion to join a spinal nerve (intercostal). In the branches of communication both spinal and sympathetic nerve fibrils are combined; but one (*h*) consists almost entirely of spinal, and the other (*i*) nearly altogether of sympathetic nerve fibres.

to join spinal nerves

Fig. 107.*

to supply viscera.

The *internal* or *visceral branches* differ in size and distribution, according as they are derived from the upper or lower six ganglia.

The offsets of the *upper six* are very small, and are distributed to the aorta, and the vertebræ with the ligaments. Mr. Swan describes a plexus in front of the spine, from the union of the branches of opposite sides. From the third and fourth ganglia offsets are sent to the posterior pulmonary plexus.

Upper six ganglia offsets are small;

The branches of the *lower six* are larger and much whiter than the others, and are united to form visceral or splanchnic nerves of the abdomen: these are three in number (large, small, and smallest,) and pierce the diaphragm to end in the solar and renal plexuses.

lower six, large, and form

The *great splanchnic nerve* is a large white cord, which receives roots apparently from only four or five ganglia (sixth to the tenth), but its fibres may be traced upwards on the knotted cord as high as the third ganglion. Descending on the bodies of the vertebræ, it pierces the fibres of the crus of the diaphragm, and ends in the semilunar ganglion of the abdomen. At the lower part of the thorax the nerve may present a ganglion.

great splanchnic

to semilunar ganglion;

* Scheme to illustrate the connection between the spinal and sympathetic nerves. (Todd and Bowman.) *a*. Posterior root of a spinal nerve, with a ganglion, *c*. *b*. Anterior root. *d*. Posterior primary branch. *e*. Anterior primary branch of the spinal nerve. *f*. Knotted cord of the sympathetic. *g*. Ganglia on the cord. *h*. White offset from the spinal to the sympathetic nerve. *i*. Grey offset from the sympathetic to the spinal nerve.

small splanchnic to cœliac plexus;

The *small splanchnic nerve* begins in the tenth and eleventh ganglia, or in the intervening cord. It is transmitted inferiorly through the crus of the diaphragm, and enters the part of the solar plexus by the side of the cœliac artery.

smallest splanchnic to renal plexus.

The *smallest splanchnic nerve* springs from the last ganglion, and accompanies the other nerves through the diaphragm: in the abdomen it ends in the renal plexus. This nerve may be absent, and its place may be taken by an offset of the preceding.

PARIETES OF THE THORAX.

Soft parts bounding the thorax.

Between the ribs are lodged the two layers of intercostal muscles, with the intervening nerves and arteries; and inside the ribs lies a thin fleshy layer behind,—the infracostals. At the base of the thorax is the diaphragm.

Infracostal; position, attachments:

The INFRACOSTAL MUSCLES are small slips of fleshy fibres, which are situate on the inner surface of the ribs, where the internal intercostals cease. Apparently part of the inner intercostals, they arise from the inner surface of one rib, and are attached to the like surface of the rib next succeeding.

irregularities.

They are uncertain in number, but there may be ten: they are smaller above than below, and the upper and lower may pass over more than one space.

Use.

Action. These thin muscles approach the ribs to one another, diminishing the size of the thoracic cavity, and act thus as expiratory muscles.

Intercostal muscles.

INTERCOSTAL MUSCLES. The anterior part of the muscles has been described (p. 251); and the posterior part may be now examined from the inner side.

Inner layer reaches angle of the rib.

The *inner muscle* begins at the sternum, and reaches backwards to the angle of the ribs in the middle spaces, but, higher and lower, the muscular fibres approach nearer the spine. Where the fibres cease, a thin fascia is continued backwards over the outer muscle.

Connections.

The inner surface is lined by the pleura, and the opposite surface is in contact with the intercostal nerve and vessels.

Outer layer extends back to head of the rib.

External muscle. When the fascia and the infracostal muscles have been removed, the external intercostal will be seen between the posterior border of the internal muscle and the spine. Its fibres cross those of the inner intercostal layer. Whilst this muscle extends backwards to the tubercle of the rib, it does not generally reach farther forwards than the rib cartilages, as before said (p. 251).

Use.

Action. The use of the intercostal muscles in respiration is given in p. 252.

Trace nerves.

Dissection. In a few spaces the internal intercostal muscle may be cut through, and the intercostal nerve and artery traced outwards.

Intercostal nerves.

The INTERCOSTAL NERVES are the anterior primary branches of the dorsal nerves. Twelve in number, they occupy the intercostal spaces, without communicating in a plexus; and the last is placed below

the twelfth rib. The upper six lie between the ribs, and are confined to the wall of the thorax; whilst the lower six are prolonged into the abdominal wall, where the ribs cease in front. Upper six are in spaces,

Upper six. At first the nerves lie between the pleura and subjacent fascia and the external intercostal muscle, with an artery and vein; but they enter soon between the intercostals, and extend forwards to the middle line. Near the head of the rib each is joined by filaments from the sympathetic. In its course each supplies *branches* to the intercostals and the ribs; and cutaneous offsets to the surface, which are described in the dissections of the upper limb (p. 238), and wall of the abdomen (p. 438). Connections with muscles; with sympathetic. Offsets.

There are some deviations in the first and second nerves from the arrangement above specified. Exceptions in first two.

The *first nerve* ascends in front of the neck of the highest rib, and ends in the brachial plexus. Before it leaves the chest it supplies to the first intercostal space a branch, which furnishes muscular offsets, and becomes cutaneous by the side of the sternum. There is not any lateral cutaneous offset from this branch, except when the second nerve is not as large as usual. First nerve enters mostly brachial plexus.

The *second nerve* may extend a considerable way on the wall of the chest before entering between the intercostal muscles, and may ascend even to the first space. It is remarkable in having a very large lateral cutaneous branch (p. 238). In front it ends like the others. Second nerve.

Upper surface of the diaphragm. The centre of the muscle is tendinous, and the sides are fleshy. In contact with the upper surface are the lungs laterally, and the pericardium in the middle: the phrenic vessels and nerves pierce this surface, external to the pericardium. In the diaphragm are the following apertures:—one for the œsophagus and the pneumogastric nerves, a second for the vena cava, a third for the aorta with the thoracic duct and the large vena azygos, and a fourth on each side for the splanchnic nerves. Beneath it the sympathetic passes into the abdomen. Upper surface of diaphragm. Parts touching. Apertures in it.

The arch of the diaphragm towards the thorax has been before referred to (p. 327). Curve.

Directions. The dissector of the thorax now waits while the examination of the Back is made. Afterwards he is to learn the ligaments of the ribs and spine: a notice of these will be found in the following Section. The dissection of the Back is now made.

Section II.

LIGAMENTS OF THE TRUNK.

The ligaments of the vertebræ, ribs, and sternum, are included in this Section.

Articulation of the Ribs. The osseous part of each rib is united to the spinal column on the one side, and the rib cartilage on the A rib is united with the verte-

bræ and the cartilage.

other. Between it and the spine are two sets of ligaments, viz., one between the head of the bone and the bodies of the vertebræ; and a second from the neck and tubercle to the transverse processes of the vertebræ.

To see ligaments of the vertebræ;

Dissection. For the purpose of examining the ligaments between the rib and the vertebræ, take a piece of the spinal column with three or four ribs attached. After removing the intercostal and other muscles, and the loose tissue from the surface of the bones, the student will be able to define, as below, the ligaments passing from the head and neck of the rib to the bodies and transverse processes of the vertebræ.

of rib and sternum.

The ligaments attaching the costal cartilage to the rib and sternum are to be dissected on the part of the thorax which was removed in opening the cavity.

Ligaments of head of rib are

LIGAMENTS OF THE HEAD OF THE RIB. Where the head of the rib is received into a hollow in the bodies of two contiguous vertebræ, the articulation is provided with two retaining ligaments — costo-vertebral and interarticular, with two synovial sacs.

Fig. 108.*

costo-vertebral or stellate:

The *costo-vertebral ligament* (fig. 108, [3]), named *stellate* from its form, is composed of radiating fibres, and is placed in front of the joint. Attached by one end to the rib, it is divided at the other into three sets of fibres:—The upper, the largest, ascends to the body of the vertebra above the rib head; the lower descends to the vertebra below the head; and the central part is united with the fibro-cartilage between the vertebræ.

attachments,

differs in certain ribs.

Where the rib is in contact with only one vertebra, as in the first, eleventh, and twelfth, the ligament has but two sets of fibres. The chief fibres in those three joints are fixed into the body of that vertebra which is touched by the costal head; whilst the ascending band is attached to the body of the vertebra immediately above. In the first rib-joint the ascending band is continued to the last cervical vertebra.

Inter-articular,

The *interarticular ligament* will be seen when the stellate is divided. It is a short thin band of fibro-cartilage, which is attached on one side to the ridge separating the articular surfaces on the head of

* Ligaments of the ribs and vertebræ (Bourgery).—1. Anterior ligament of the bodies of the vertebræ. 2. Lateral part of the anterior ligament of the spine. 3. Ligament (stellate) between the vertebræ and head of the rib. 4. Ascending costo-transverse ligament. 5. Interspinous ligament.

the rib, and on the other to the fibro cartilage between the vertebræ. In the joints of the first, eleventh, and twelfth ribs, where the head is not in contact with the intervertebral substance, the ligament is absent.

Synovial sacs. There are two sacs in the articulation, one on each side of the interarticular ligament. In the three joints before mentioned (1st, 11th, and 12th) there is but one sac. with synovial sacs.

Movements. In the costo-vertebral articulation there is a gliding of the rib up and down, and forwards and backwards. The movement of the head is more limited in the first seven ribs which are fixed to the sternum than in the others ; and is greatest in the last two, in consequence of the ribs being free anteriorly, and not fixed behind by a joint to the transverse process. Kind of movement; degree.

During the increase and decrease of the chest the body of the rib is rotated out and in, around a line subtending the arc of the circle of which its fore part is a segment. The degree of motion is greatest in the longest ribs. Motion of rib-body.

LIGAMENTS OF THE NECK AND TUBERCLE. Three ligaments (costo-transverse) pass from the neck and tubercle of the rib to two transverse processes. And there is a synovial sac between the rib and its transverse process. Ligaments of neck of rib,

The *anterior costo-transverse* ligament (fig. 108, [4]) is larger and longer than the others. It ascends from the upper edge of the neck to the transverse process of the upper of the two vertebræ with which the head articulates : it is wanting to the first rib. Between this ligament and the vertebra the posterior branches of the intercostal vessels and dorsal nerve pass ; and externally it is joined by the fibrous membrane between the strata of the intercostal muscles. anterior costo-transverse,

The *posterior costo-transverse* (fig. 115, [3]) is placed at the posterior aspect of the rib. It is a short band of fibres between the rough part of the tubercle and the tip of the transverse process of the lower of the two vertebræ touched by the rib head. This band is longest in the lowest two ribs. posterior costo-transverse,

The *middle* or *interosseous costo-transverse* is placed horizontally between the neck of the rib and the transverse process with which the tubercle articulates. It will be best seen by sawing horizontally through the rib and the transverse process. Its fibres are mixed with reddish areolar tissue. middle costo-transverse.

In the last two ribs the interosseous costo-transverse blends in one band with the posterior costo-transverse ligament. In the two last ribs.

Synovial sac. If the posterior ligament is divided, a *synovial membrane* will be exposed in the joint between the tubercle of the rib and the transverse process. Synovial sac,

In the lowest pair of ribs, which do not touch transverse processes, the synovial sac is absent. where absent.

Movement. In the motion of the rib, the bone glides upwards and downwards on the articular facet of the transverse process ; and the degree will be limited by the surrounding costo-transverse ligaments. Motion.

Union of the costal cartilages.

LIGAMENTS OF THE STERNAL CARTILAGES. The cartilages of the true ribs except the first are united to the sternum by a fibrous capsule, which covers a synovial membrane; and externally they are joined to the osseous part of the rib. The first is generally ossified to the sternum; and some of the lower cartilages touch each other, and are connected together by fibrous bands with synovial membranes.

Cartilages with the sternum.

In the *chondro-sternal articulation* (fig. 51, [4]), the cartilages are received into the depressions on the side of the sternum, and are fixed in their position by a capsule of surrounding fibres. In front and behind the capsule are thickened bands, which have been described as *anterior* and *posterior ligaments.*

Synovial sac.

Between the cartilage and the bone is a *synovial* membrane.

Second cartilage has a double joint.

In the joint of the second cartilage there is an interarticular ligament (fig. 51, [6]), as in the head of the rib, which joins the cartilage between the pieces of the sternum. A synovial sac exists on each side of the interarticular ligament.

Costo-xiphoid ligament.

A separate band of fibres joins the cartilage of the seventh rib to the xiphoid cartilage, and is named *costo-xiphoid ligament.*

Costal cartilage with rib.

Costal cartilage with the rib. The bony part of the rib is hollowed to receive the costal cartilage, and the periosteum of the rib is the investing membrane between the two.

Cartilages with one another.

COSTAL CARTILAGES TO ONE ANOTHER. The contiguous surfaces of the costal cartilages from the sixth to the ninth are flattened, and are connected by ligamentous fibres; each articulation is provided with a *synovial membrane.*

Motion.

Movement. There is only a limited gliding motion in the chondro-sternal and the interchondral articulations. The second rib-cartilage joint is the most moveable.

False cartilages.

ASTERNAL CARTILAGES. The cartilages of the three first false ribs, are united only by end-bands of fibrous tissue, and are freer to move than those which are attached to the sternum. The lowest two, which are separate from one another, are the least fixed.

Union of pieces of sternum.

ARTICULATION OF THE STERNUM (fig. 51). As the two pieces of the bone are united by cartilage without any synovial membrane, the kind of articulation is sometimes named synchondrosis. The articulation is strengthened by anterior and posterior longitudinal fibres.

Motion slight.

Movement. In articulations through the medium of cartilage, as here and in the pelvis, there is very little motion to be perceived, even when the osseous pieces are forcibly pulled by the hands.

Two sets of ligaments unite the vertebræ.

ARTICULATION OF THE VERTEBRÆ. The vertebræ of the spinal column are united together by two sets of ligaments—one for the bodies, and the other for the arch and processes.

Along the spinal column the ligaments have a general resemblance, and one description will suffice except for those between the first two vertebræ and the head, and those of the pelvis.

How to see the several ligaments.

Dissection. After the articulations of the ribs have been examined, the same piece of the spinal column will serve for the preparation of the ligaments of the bodies of the vertebræ. The anterior liga-

ment of the bodies will be defined with very little trouble, by removing the areolar tissue.

It is supposed that the spinal canal has been opened to examine the spinal cord, and that the posterior ligament of the bodies of the vertebræ is laid bare ; but if the canal should not be open, the neural arches of the vertebræ are to be removed by sawing through the pedicles.

The remaining ligaments between the neural arches, spines, and articular processes of the bones, may be dissected on the piece taken away in opening the spinal canal.

LIGAMENTS OF THE BODIES. The bodies of the vertebræ are united by an anterior and a posterior common ligament, with an intervening piece of fibro-cartilage.

The bodies are united by :

The *anterior common ligament* (fig. 109, *a*) reaches from the atlas to the sacrum : it is widest opposite the lumbar vertebræ, and is narrowed upwards. It consists of a central wide and thick part (*a*), and of a thinner portion (*b*), on each side of the body of the vertebra. If the central piece be cut across at intervals it will be seen to be thickest opposite the hollow of the bodies.

Anterior common ligament, width, and thickness :

Fig. 109.*

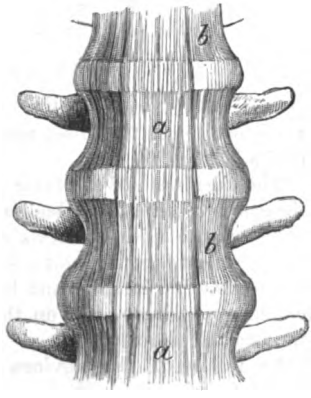

The fibres of the middle piece are longitudinal in direction. By detaching parts of the ligament, the superficial fibres will be seen to reach three or more vertebræ, whilst the deep extend from bone to bone. A greater number of the fibres are attached to the intervertebral fibro-cartilages than to the bones ; and more are fixed to the margins than the centre of the body.

length,

attachment of fibres,

The *posterior common ligament* (fig. 110), much thinner than the anterior, is contained in the spinal canal, lying on the posterior surface of the vertebræ, and extends from the sacrum to the occipital bone. This ligament is wide above, and diminishes in size downwards, just the opposite of the anterior. In the neck, A, it is loose, and extends across the bodies. In the back and loins it is a narrow band, B, which sends off on each side a pointed process to be attached to the pedicle of the neural arch ; and it is wider opposite the intervertebral discs than on the bodies, so that the margins are dentate. One surface of the ligament is in contact with the dura mater ; and between the band and the vertebræ are the intraspinal vessels.

Posterior common ligament.

Form.

Connections.

Its fibres are superficial and deep as in the anterior ligament, and

Attachment of fibres.

* Anterior common ligament of the bodies of the vertebræ. *a*. Middle strong part, and *b*, lateral thin part of the ligament.

are more closely united with the intervertebral substance than with the bone.

To see the intervertebral substance.

Dissection. To see the intervertebral substance, the anterior and posterior common ligaments must be taken away. One vertebra should be detached from the fibro-cartilage to obtain a horizontal view of this structure ; and two other vertebræ should be sawn

Fig. 110A.*

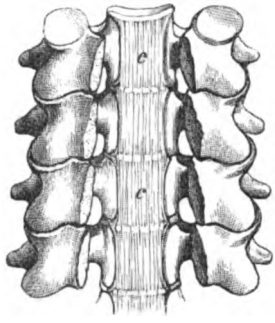

Fig. 110B.†

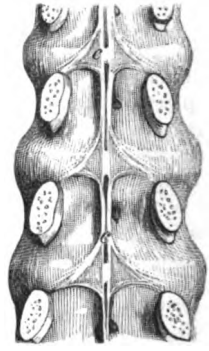

vertically to see the difference in the consistence and arrangement of its laminæ.

Intervertebral substance has the width of the bones,

The *intervertebral substance* (fig. 111) is placed between the contiguous surfaces of the bodies of the vertebræ, except between the atlas and the axis. It forms a flattened disc between each pair of the vertebræ, and its width is determined by the size of the bones. It is connected in front and behind with the anterior and posterior common ligaments, and on the sides with the stellate ligament of the head of the rib.

constituent parts;

By means of the previous dissections, the intervertebral substance may be observed to consist of two distinct parts ; an external, firm and laminar, and an internal, soft and elastic (fig. 112).

the outer laminæ, how arranged; all not vertical;

The outer laminar part (fig. 113, *a*) forms more than half of the disc, and is composed of pieces of fibro-cartilage with layers of fibrous tissue. All the strata are arranged one within another, like the scales of an onion, and are connected by their edges to the bodies of the vertebræ ; but all have not a vertical direction, for whilst the outer pieces are straight, the inner are bent with the convexity outwards (fig. 112, Humphry). The laminæ do not form complete rings, but those composed of fibrous tissue reach farther than those of fibro-cartilage : the free ends of both layers overlap.

the fibres of the layers cross.

Each layer is constructed of oblique fibres ; and the fibres of one layer are directed across those of another like the legs of the letter

* Two views of the posterior common ligament, *c*, of the bodies of the vertebræ, to show the difference in shape. A, refers to its form in the neck, and B, to its shape in the loins.

X (fig. 111). This disposition of the fibres will be best seen on the discs between the lumbar vertebræ; and it may be rendered evident by dissecting layer after layer.

Fig. 111.*

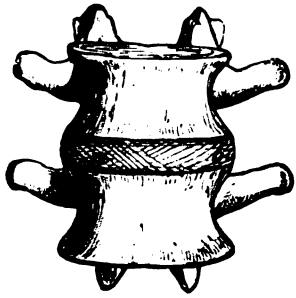

Fig. 112†.

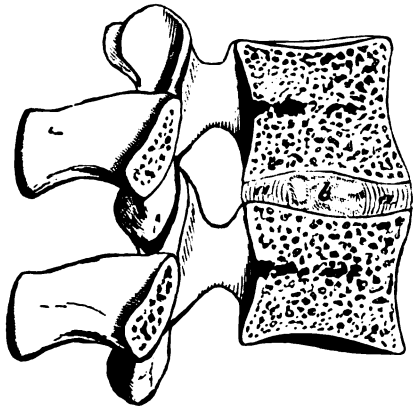

The central or pulpy portion of the disc (fig. 113, *b*) is very soft and elastic, and projects when two vertebræ and the interposed mass are sawn through. Placed nearer the back than the front of the disc, it is more marked in the loins and neck than in the dorsal region. It has a yellowish colour, and is deficient in the stratiform arrangement so conspicuous at the circumference.

Inner part: situation, where largest,

Towards the confine of the two portions of the intervertebral substance, there is an alternating arrangement of fibrous tissue and fibro-cartilage, though the former is gradually diminishing; but towards the centre a loose fibro-cartilaginous material with large cells preponderates.

Structure: is fibro-cartilaginous.

Fig. 113.‡

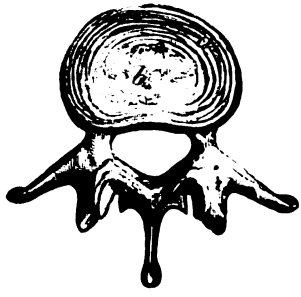

The surfaces of the vertebræ in contact with the disc, have a cartilaginous covering; this may be seen by cutting the intervertebral substance from the bone. Over the centre of the osseous surface it forms a continuous layer, but towards the circumference it consists of separate pieces.

Cartilage covering bones.

The discs are thicker between the lumbar and cervical, than

Thickness

* Intervertebral substance in the lumbar region with its laminæ displayed. *a*. Superficial, and *b*, deeper layer, the fibres in each taking a different direction.

† Vertical section of the intervertebral substance to show the direction of the layers. *a*. Circumferential layers bent outwards. *b*. Central pulpy part.

‡ A horizontal cut through an intervertebral fibro-cartilage.—*a*. Laminar external part. *b*. Pulpy central substance of the fibro-cartilage.

and form of discs.

between the upper and middle dorsal vertebræ; and where the spinal column is arched forwards, as in the loins and neck, they are deepest at the anterior edge, being wedge-shaped. The thinnest piece is situate between the second and third cervical vertebræ, and the thickest between the fifth lumbar and the sacrum.

Unites vertebræ,

Use. The intervertebral substance unites together the vertebræ so firmly as to prevent displacement of those bones without rupture of it.

admits movement,

By means of the central elastic part the revolving motion of one bone on another is produced; and the degree of the movement is limited by the circumferential laminar portion.

makes column convex,

Through its wedge-shaped form the disc is chiefly instrumental in giving rise to the convexity of the spinal column in the loins and neck; and through its elasticity it moderates the effect of jars or shocks transmitted from bone to bone.

and adds to the length.

The depth of its several pieces amounts to about a fourth of the length of the moveable part of the spinal column; but as it yields under pressure, the height of the body will be shorter from half an inch to an inch in the course of the day, according to the fatigue undergone.

Several ligaments of the vertebral processes.

Ligaments of the Neural Arch and Processes. The several processes of the vertebræ have special uniting ligaments:—thus the articular processes are joined by a capsule and a synovial membrane; the neural arches are connected by yellow ligaments; the spinous processes have one band along the tip and another between them; and the transverse processes are provided with intervening bands of fibres.

Articular have capsule and sac.

Ligaments of Articular processes. Between the articulating processes there is a moveable joint, in which the bones are covered with cartilage, and are surrounded by a loose *capsular* ligament of scattered fibres, enclosing a *synovial* membrane. In the cervical part of the spine the capsular ligaments are looser than in the dorsal or lumbar region.

Motion and degree.

Movement. With flattened articular surfaces is combined a gliding of one bone upon another. This movement is least limited in the neck, the loins, and the lower dorsal vertebræ.

How processes act.

By the difference in the shape of the articulating processes, the kind of motion in the spine is determined; and by their arrangement the degree is limited, and the vertebræ are partly maintained *in situ*. In dislocation of the spinal column they are generally broken before a vertebra can be dislodged from its imbricated position.

Ligaments of arches.

Ligaments of the arches. The *ligamenta subflava* (fig. 114, [2]) so named from their colour, are situate between the neural arches of the vertebræ, and close the spinal canal behind. Between each pair of arches are two ligaments, one for each half of the arch, which approach one another along the middle line, and reach on each side from the root of the spinous process to the pedicle of the arch.

Attachments.

Structure.

Each consists of elastic yellow tissue. It is attached above to the inner surface of the one neural arch, but below to the upper border and outer surface of the other.

Between the first two vertebræ and the skull there are special fibrous ligaments in the corresponding situation (p. 172).

Ligaments of the spines. Along the tips of the spinous processes of the dorsal and lumbar vertebræ is a longitudinal band of fibres (fig. 115, [1]),—the *supraspinous* ligament. It is thickest in the Ligaments of spines

Fig. 114.*

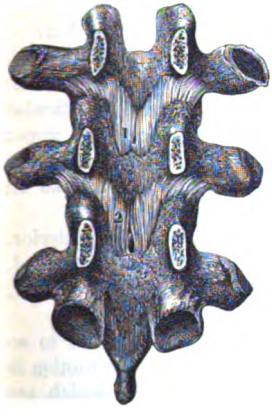

Fig. 115.†

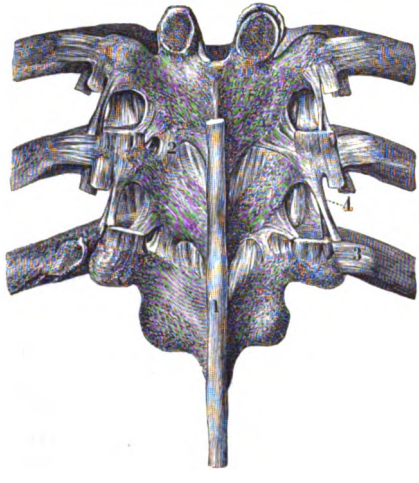

lumbar region of the spine, and is formed by superficial and deep fibres; the former reach over three or more spines, whilst the latter pass from bone to bone. It is closely united with the tendons of the muscles.

The band of the ligamentum nuchæ, which is composed of fibrous tissue, takes its place in the neck.

Along the spinal column there are also thin membranous *interspinous* ligaments (fig. 108, [5]), which reach from the root to the tip of the spinous processes. The strength of these bands is dependent upon the interval they fill; they are more marked in the lumbar than the other vertebræ, and they are least strong in the cervical region. and between them.

Ligaments of the transverse processes. In the loins the *intertransverse ligaments* are thin membranous bands in the intervals between the processes. In the dorsal vertebræ they are round bundles of fibres (fig. 115, [4]). And in the neck the fibres exist only at the apex of the processes, or they may be wanting here and there. Ligaments of transverse processes.

* An inner view of the neural arches of the vertebræ, with their interposed ligaments.—1 and 2. Ligamenta subflava. (Bourgery and Jacob.)

† Ligaments of the processes of the vertebræ, and of the ribs. (Bourgery.) —1. Supraspinous band of ligament. 2. Ligamentum subflavum. 3. Posterior costo-transverse ligament: on the opposite side the band has been removed and the joint opened. 4. Intertransverse ligament.

Ligaments of special vertebræ.

LIGAMENTS OF SPECIAL VERTEBRÆ. The ligaments of the first two cervical, and of the sacral and coccygeal vertebræ, will be given with the dissection of the neck (p. 172) and of the pelvis (Section vii.).

Kinds of motion.

MOVEMENTS OF SPINAL COLUMN. The spinal column can be bent forwards, backwards, and to each side ; and can be rotated.

Flexion ;

In *flexion* the vertebræ between the axis and sacrum are bowed forwards. The greatest movement takes place between the last two lumbar vertebræ and the sacrum (Humphry) ; there is an intermediate degree in the neck ; and the least is in the upper half of the dorsal region, where the ribs are united to the sternum.

degree.

Movement of bones.

The bodies of the bones are brought nearer together in front, whilst they are separated behind. The inferior pair of articular processes of the second vertebra glide upwards on the upper articular of the third vertebra ; the inferior of the third bone move in like manner on the upper processes of the fourth ; and so on throughout the moveable column.

State of ligaments.

The ligament in front of the bodies is loose, but the posterior, and those uniting the neural arches and processes, are stretched. The fore part of each intervertebral disc is squeezed and thinner, and the back is elongated.

Extension ;

In *extension*, the vertebræ are arched backwards, but not to so

where most, and least.

great a degree as when the spine is bent forwards. The motion is most in the neck ; and is least in the dorsal vertebræ, which are fixed by the true ribs and the sternum, and are impeded in their movement by the overlapping spinous processes.

Movement of bones.

The posterior parts of the vertebræ are approximated, whilst the anterior are separated ; and the inferior articular processes of each (from the second cervical to the sacrum) glide downwards, on the upper articular processes of the next succeeding bone.

State of ligaments.

The condition of the ligaments is the opposite to that in flexion. Thus, the intervertebral discs are compressed behind and widened before ; the spinous and subflaval are relaxed ; the anterior common of the bodies is tightened, and the hinder band is slackened.

Side bending ;

Lateral inclination. The spine can be curved to the right or the left side. Like the other movements, this bend is least in the more fixed

extent.

upper dorsal vertebræ, and is greatest in the neck.

Movement of bones.

On the concave side of the curve, say the right, the bodies are brought nearer together ; and are carried away from each other on the opposite aspect. The right inferior articular surface glides down, and the left up, in the joints with the vertebra beneath.

State of ligaments.

On the right side the ligaments will be relaxed and the intervertebral substance compressed ; and on the left those structures will be tightened so as to check the movement.

Rotation :

Rotation is the twisting of the bodies of the vertebræ around a line through their centres, the fore part being turned to the right

where present.

and to the left. Its degree is greatest in the cervical and the upper dorsal vertebræ, but is absent in the lumbar part of the column.

Motion of bones.

The vertebral bodies are directed horizontally, and the articular processes move differently on the two sides. Supposing the face

turned to the right, the processes of the right side glide inwards towards, and those of the left side outwards from the spinal canal.

State of ligaments.

The flat ligaments and the intervertebral discs of the bodies, and the ligaments of the neural arches, will be less tight on the side to which the face is directed than on the other.

Dislocation of spine, with fracture, and without.

Dislocation of one vertebra from another without fracture seldom occurs, in consequence of the way in which the inferior pair of articular processes is placed behind the superior of the next following bone, like scales. In the cervical region, where the articular surfaces are more horizontal, simple displacement may occasionally take place.

CHAPTER V.

DISSECTION OF THE BACK.

Directions.

Directions. The dissection of the Back may be undertaken by one student; or conjointly by the dissectors of the head and upper limbs,—the former preparing the neck, and the latter making ready the dorsal and lumbar regions.

If the Back should be allotted to more than one student, the dissector of the upper limb may attend chiefly to the paragraphs marked with an asterisk; and the dissector of the neck may study specially the paragraphs which are not so marked. But as many of the dissections in the earlier stages require the co-operation of the students employed on the same side of the body, a general attention may be given to the whole by each.

The dissector of the abdomen is to examine the arrangement of the fascia lumborum, after the first layer of the dorsal muscles has been learnt.

Position of body.

Position. The body lies with the face downwards; and the trunk is to be raised by blocks beneath the chest and the pelvis, so that the limbs may hang over the end and sides of the dissecting table. To make tense the neck, the head is to be depressed and fastened with hooks.

Strata in back.

In this region there are five successive strata of muscles, amongst which vessels and nerves are interspersed.

To raise the skin.

Dissection. The first step is to raise the skin in two flaps, by means of the following incisions:—One cut is to be made along the middle of the body from the occipital protuberance to the back of the sacrum. Another is to be carried from the last dorsal vertebra to the acromion process of the scapula. The flap of skin above the last cut is to be turned outwards by the dissectors of the head and upper limb.

By another transverse incision opposite the iliac crest, the remaining piece of integument may be detached, and reflected by the dissector of the upper limb in the same direction as the other flap.

Under the upper flap of skin is placed the trapezius, and underneath the lower one the latissimus dorsi muscle.

Seek cutaneous nerves.

The cutaneous nerves may be now sought in the superficial fatty layer: they are accompanied by small cutaneous arteries which will guide the student to their position. The nerves vary much in size in the different parts of the Back, and their number is also irregular:

as a general rule, there is one opposite each vertebra except in the neck.

To find them in the cervical region look near the middle line, from the 3rd to the 6th vertebra, and trace an offset from the third nerve upwards to the head: the branch of the second nerve (large occipital) has been laid bare at the back of the head (p. 5). In the neck,

Opposite the upper part of the thorax, they will be best found near the spines of the vertebræ, where they lie at first beneath the fat; but at the lower part, and in the loins, they issue in a line with the angles of the ribs. In thorax and loins.

The cutaneous branches of the sacral nerves are included in the dissection of the lower limb. Sacral.

CUTANEOUS NERVES. The tegumentary nerves are derived from the posterior primary branches of the spinal nerves, which subdivide amongst the deep muscles into two pieces, inner and outer. Arteries accompanying the greater number of the nerves, bifurcate like them, and furnish cutaneous offsets. Cutaneous nerves how derived.

Cervical nerves. In the neck the nerves are derived from the inner of the two pieces into which the posterior trunks bifurcate: they perforate the trapezius, and supply the neck and the back of the head. They are four in number, viz., one from each, except the first and the three last. In the neck. Source.

The *branch* of the *second nerve* is named large occipital, and accompanies the occipital artery to the back of the head (p. 8). Second

The *branch* of the *third cervical nerve* supplies a transverse offset to the neck, and then ascends to the lower part of the head, where it is distributed near the middle line, uniting with the great occipital nerve (p. 8). and third nerve.

° *Dorsal nerves.* These are obtained from both the inner and outer pieces—the upper six from the inner, and the lower six from the outer. On the surface they are directed outwards in the integument over the trapezius and latissimus dorsi muscles. In the dorsal region

The *upper six* perforate the trapezius near the spines of the vertebræ; and the branch of the second, which is larger than the rest, reaches as far as the scapula. The *lower six* pierce the latissimus dorsi mostly in a line with the angles of the ribs; they are oftentimes uncertain in number. Upper six, Lower six.

° *Lumbar nerves.* In the loins the nerves are derived from the outer pieces of the first three; they perforate the latissimus dorsi muscle at the outer border of the erector spinæ, and crossing the iliac crest of the innominate bone, are distributed in the integuments of the buttock. In the loins.

° FIRST LAYER OF MUSCLES (fig. 116). Two muscles, the trapezius and the latissimus dorsi, are included in this layer. Two muscles in first layer.

Dissection. The superficial fatty layer is to be taken from the trapezius and latissimus dorsi in the direction of the fibres of each, viz., from the shoulder to the spinal column; and the upper limb is to be carried backwards or forwards according as it may be necessary to put on the stretch different portions of the muscles. Dissection.

Some of the cutaneous nerves and vessels may be left, in order that they may be traced afterwards through the muscles to their origin.

Trapezius. The TRAPEZIUS MUSCLE (fig. 116, A) is triangular in shape, with the base towards the spine, but the two have a trapezoid form.

Fig. 116.*

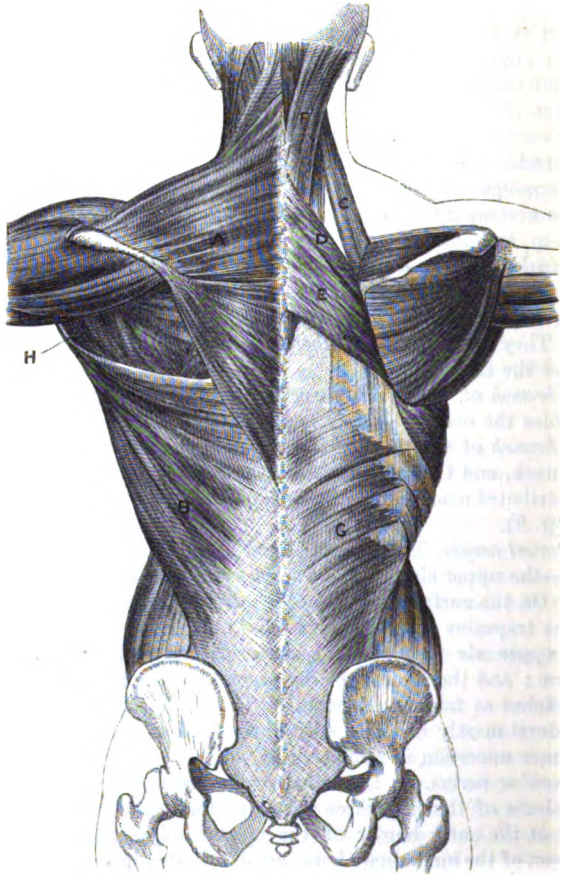

Origin. The muscle has an extensive aponeurotic *origin* along the middle line from the spines of all the dorsal vertebræ and their supraspinous ligament; from the spinous process of the seventh cervical vertebra; from the ligamentum nuchæ between the last point and the head;

* Muscles of the back. On the left side the first layer is shown, and on the right side the second layer, with part of the third. A. Trapezius. B. Latissimus dorsi. C. Levator anguli scapulæ. D. Rhomboideus minor. E. Rhomboideus major. F. Splenius. G. Serratus posticus inferior.

and lastly from the inner third of the superior transverse ridge of the occipital bone. From this origin the fibres are directed outwards, converging to the shoulder, and are *inserted* into the outer third of the clavicle, at its posterior aspect; into the posterior border of the acromion; and into the upper edge of the spine of the scapula as far as an inch from the root of that process, as well as into a rough impression on the surface of the spine near the hinder part. Insertion.

The muscle is subcutaneous. At the outer side the lowest fleshy fibres end in a small triangular tendon, which glides over the smooth surface of the root of the spine of the scapula. The anterior border bounds behind the posterior triangular space of the neck. By its insertion the trapezius corresponds with the origin of the deltoid muscle. Connections.

Action. If all the fibres of the muscle act, the scapula gliding on the ribs is moved upwards and towards the spinal column; but the upper fibres can assist other muscles in elevating, and the lower fibres will help in depressing that bone. Use: scapula moveable,

When the scapula is prevented from gliding on the ribs, the trapezius imparts a rotatory movement to it, and raises the acromion. in rotation of bone.

Dissection. The fibres of the trapezius are to be divided near the scapula, over the situation of the spinal accessory nerve, so that the ramifications of that nerve in the muscle, and its junction with the branches of the cervical plexus may be observed. A small artery to the trapezius (art. superficialis colli) accompanies the nerve. Trace spinal accessory.

The *spinal accessory cranial nerve* (p. 112) having crossed the posterior triangle of the neck, passes beneath the trapezius, and forms a plexiform union with branches of the third and fourth nerves of the cervical plexus. The nerve is distributed nearly to the lower border of the muscle. Spinal accessory nerve in trapezius.

Dissection. To see the parts covered by the trapezius, the pieces of the divided muscle are to be thrown inwards and outwards. Dissection to reflect trapezius;

The dissector of the neck should now clean the splenius, and define the things beneath the clavicle, viz. the posterior belly of the omo-hyoid muscle with the suprascapular nerve and vessels; the transverse cervical vessels; and the small branches of nerves to the levator anguli scapulæ and rhomboid muscles. If the trapezius be detached along the middle line, the ligamentum nuchæ, from which it takes origin, will be brought into view. to prepare parts in the neck.

° The dissector of the upper limb should clean the fibres of the rhomboidei and levator anguli scapulæ muscles, which are fixed to the base of the scapula; and whilst this is being done, the scapula is to be drawn away from the trunk to make tense the fleshy fibres. Clean the scapular muscles.

° *Parts covered by the trapezius.* The trapezius conceals in the neck the splenius, a small part of the complexus, and the levator anguli scapulæ; in the dorsal region it covers the following muscles, —the rhomboidei, the erector spinæ, and the latissimus dorsi. Near the insertion it lies over the supraspinatus muscle. Parts covered by trapezius.

The *ligamentum nuchæ* is a narrow fibrous band, which extends Ligamentum nuchæ.

from the spinous process of the seventh cervical vertebra to the occipital protuberance. From its under surface processes are continued to the spines of the six lower cervical vertebræ, so that it serves as a partition between the muscles of opposite sides of the neck. In man it is not formed of elastic tissue.

Latissimus dorsi.

° The LATISSIMUS DORSI (fig. 116, [B]) is the widest muscle in the back, and is thin and aponeurotic at its inner attachment.

Origin.

It *arises* along the middle line from the spinous processes of the six lower dorsal, all the lumbar, and the upper two sacral vertebræ, as well as from the supraspinous ligament. On the outer side it arises by an aponeurosis from the outer edge of the posterior half of the iliac crest ; and by three or four fleshy processes from as many of the lower ribs, which digitate with pieces of the external oblique muscle of the abdomen. And between the outer and inner attachments it is inseparably blended below with the subjacent tendon of the multifidus spinæ.

Insertion into humerus.

All the fibres converge to the inferior angle of the scapula, and after crossing that point of bone, are continued forwards to be *inserted* by tendon into the bottom of the bicipital groove of the humerus (p. 250).

Connections.

The muscle is subcutaneous, except a small part of the upper border which is covered by the trapezius. Near the scapula there is a space between the two, in which the rhomboid muscles appear. The lower or anterior border overlays the edge of the external oblique muscle of the abdominal wall in the interval between the last rib and the iliac crest, with the exception of a small part below. Frequently the latissimus has a distinct fleshy slip from the inferior angle of the scapula.

Use; on the limb when free,

Action. If the arm is hanging loose the muscle can move it behind the back, rotating it in at the same time. If the limb is raised, the latissimus, combining with the pectoralis and teres, will depress the humerus. From its attachment to the scapula this bone can be depressed with the arm.

and fixed.

Supposing the arm fixed, the fibres may elevate the ribs as an inspiratory muscle ; or they may assist the pectoralis major in drawing the moveable trunk towards the humerus, as in the act of climbing.

Dissection to reflect latissimus.

° *Dissection.* The latissimus is to be divided about midway between the spines of the vertebræ and the angle of the scapula, and the pieces are to be reflected inwards and outwards. In raising the inner half of the muscle, care must be taken not to destroy either the thin lower serratus with which it is united, or the aponeurosis continued upwards from the serratus. In the interval between the last rib and the iliac crest the latissimus is adherent to the aponeurosis of the transversalis abdominis muscle, and should not be detached from it.

Parts covered by the latissimus.

° *Parts covered by the latissimus.* The latissimus dorsi lies on the erector spinæ, the serratus posticus inferior, and the lower ribs with their intercostal muscles. As it rests on the angle of the scapula, it conceals the teres major, and part of the rhomboid muscle. Its position to the teres is worthy of note:—at the angle of the scapula

it covers the posterior surface of the teres, but nearer the humerus it turns round the lower border, and is inserted in front of that muscle. Between the angle of the scapula and the humerus the latissimus enters into the posterior boundary of the axilla. Forms axillary wall.

Dissection of fascia lumborum. After the latissimus dorsi has been reflected, the dissector of the abdomen can look to the disposition of the posterior tendon of the transversalis abdominis (fascia lumborum) between the last rib and the innominate bone. Dissection of fascia lumborum.

In the spot referred to are portions of the external and internal oblique muscles, left in the dissection of the wall of the abdomen. After the removal of those muscles the aponeurosis of the transversalis muscle (fascia lumborum) appears, and perforating it are two nerves :—one, the last dorsal with an artery near the last rib : and the other, the ilio-hypogastric with its vessels (p. 544), close to the iliac crest.

Two offsets are prolonged backwards from the fascia to the transverse processes. To see the more superficial layer which passes beneath the erector spinæ to the apices of the processes, the latissimus dorsi is to be cut through (both its aponeurosis and fleshy fibres) by a horizontal incision directed outwards from the spinous processes, on a level with the third lumbar vertebra. On raising the outer border of the erector spinæ muscle which comes into view, the strong process of the fascia will be apparent. Show two processes from it, superficial,

After dividing transversely this first prolongation, another muscle (quadratus lumborum) will be seen ; and on raising its outer border the second thin offset of the fascia will be evident on the abdominal aspect of that muscle. and deep.

The *fascia lumborum* (fig. 136, ^{C}) is the posterior aponeurosis or tendon of the transversalis abdominis muscle, and occupies the interval between the last two ribs and the crest of the hip bone. By its cutaneous surface it gives attachment to the internal oblique muscle, and sometimes to the external oblique. The last dorsal (^{1}) and ilio-hypogastric (^{2}) nerves, accompanied by vessels, pierce it in their course from the abdomen. From the hinder part of the aponeurosis two offsets are prolonged to the transverse processes of the lumbar vertebræ, and enclose the quadratus lumborum in a sheath. Fascia lumborum has two offsets behind,

The more superficial of the two is the strongest ; it lies beneath the erector spinæ in this position of the body, and is connected to the apices of the transverse processes, but it also fills the intervals between them : at the outer border of the erector spinæ it blends with the aponeurosis of the latissimus dorsi and inferior serratus. superficial,

The deeper or anterior prolongation passes on the abdominal surface of the quadratus lumborum, and is fixed to the tips and borders of the transverse processes. and deep,

In like manner the erector spinæ lies in another sheath, which is formed by the vertebral aponeurosis and the tendons of the latissimus and serratus on the one side, and by the superficial of the two prolongations of the fascia lumborum on the other. which form sheaths for muscles.

° Second Layer of Muscles (fig. 116). This stratum contains the Second

muscular layer. elevator of the angle of the scapula, and the large and small rhomboid muscles; besides these, the posterior belly of the omo-hyoid muscle, and some vessels and nerves bending backwards towards the scapula are included.

Dissection. *Dissection.* By the reflection of the trapezius and latissimus, and by the dissection made subsequently (p. 383), the several things in this layer will have been sufficiently prepared for learning.

Elevator of angle of scapula. Attachments ° The LEVATOR ANGULI SCAPULÆ (fig. 116, C) arises by tendinous slips from the posterior transverse processes of the upper three or four cervical vertebræ. The fibres form rather a roundish muscle, and are *inserted* into the base of the scapula between the spine and the superior angle.

and connections. At its origin the muscle lies beneath the sterno-mastoideus, and at its insertion beneath the trapezius, where it touches the serratus magnus muscle; the rest of the muscle appears in the posterior triangular space of the neck. Beneath it are some of the other cervical muscles, viz., splenius colli and cervicalis ascendens.

Use: on scapula. *Action.* The muscle raises the angle and hinder part of the scapula, and depresses the acromion; but united with the upper fibres of the trapezius, which prevent the rotation down of the acromion, it shrugs the shoulder.

on the neck. When the shoulder is fixed, the neck can be bent laterally to the same side by the levator.

Rhomboid muscles are two. ° RHOMBOIDEI MUSCLES. The thin muscular layer of the rhomboidei is attached to the base of the scapula, and consists of two pieces, large and small, which are separated by a slight interval.

Small muscle. ° The *rhomboideus minor* (fig. 116, D) is a thin narrow band, which *arises* from the spines of the seventh cervical and first dorsal vertebræ, and the ligamentum nuchæ; it is *inserted* into the base of the scapula, opposite the smooth surface at the root of the spine.

Large muscle. ° The *rhomboideus major* (fig. 116, E) is larger than the preceding by the width of three or more spinous processes. It *arises* from the spines of four or five dorsal vertebræ below the rhomboideus

Origin. minor, and from the supraspinous ligament; and its fibres are directed outwards and downwards to be fixed to the base of the

Insertion. scapula between the spine and the lower angle. Sometimes all the fibres do not reach the scapula directly, some ending on a tendinous arch near the bone.

Connections. The rhomboidei muscles are covered chiefly by the trapezius and latissimus; but a portion of the larger rhomboid is subcutaneous near the angle of the scapula.

Use: by themselves: with others. *Action.* From the direction of their fibres both rhomboidei will draw the base of the scapula upwards and backwards, so as to depress the acromion. In combination with the trapezius they will carry the scapula directly back; for as one tends to raise, and the other to depress the acromion, the bone will be moved in a direction between the two forces. By their united action the muscles help to fix the scapula.

Posterior The OMO-HYOID MUSCLE consists of two fleshy bellies, anterior and

posterior, which are united by an intervening tendon. Only the posterior half is now seen. belly of omo-hyoideus.

The muscle *arises* from the upper border of the scapula behind the notch, and from the ligament converting the notch into a foramen. The fibres form a thin, riband-like muscle, which is directed forwards across the lower part of the neck, and ends anteriorly in a tendon beneath the sterno-mastoideus (p. 64). The fleshy belly of the muscle is placed partly beneath the trapezius; and is partly superficial in the posterior triangular space of the neck, where it lies above the clavicle and the subclavian artery. It crosses the suprascapular vessels and nerve, and the brachial plexus near the scapula. Origin and termination. Connections.

Action. For the supposed use of the posterior belly of the omo-hyoideus, see page 64. Use.

The *suprascapular artery*, a branch of the subclavian (p. 70), is directed outwards across the lower part of the neck to the dorsum of the scapula. The vessel courses behind the clavicle with the suprascapular nerve, but beneath the trapezius and omo-hyoid muscles to the supraspinal fossa. Before entering the fossa it furnishes a small branch (supra-acromial) to the upper surface of the acromion. Supra-scapular artery ends on back of scapula.

The *suprascapular nerve*, an offset of the brachial plexus (p. 73), is inclined backwards to the superior border of the scapula. It passes through the notch in the upper costa of the bone, and terminates beneath the supraspinatus in the muscles of the dorsum of the scapula (p. 263). Supra-scapular nerve.

The *transverse cervical artery*, also a branch of the subclavian (p. 70), has the same direction as the suprascapular, towards the upper angle of the scapula, but is higher than the clavicle. Crossing the upper part of the space in which the subclavian artery lies, it passes beneath the trapezius, and divides into the two following branches—superficial cervical and posterior scapular: Transverse cervical artery divides into

a. The *superficial cervical branch* is distributed chiefly to the under surface of the trapezius though it furnishes offsets to the levator anguli scapulæ and the cervical glands. superficial cervical and

b. The *posterior scapular branch* crosses beneath the elevator of the angle of the scapula, and turns along the base of the scapula beneath the rhomboid muscles. If the rhomboid muscles are divided, the artery will be seen to furnish branches to them; and to give small anastomotic twigs to both surfaces of the scapula. This branch arises very frequently from the third part of the subclavian trunk. posterior scapular.

The *supra-scapular* and *transverse cervical veins* have the same course and branches as the arteries above described; they open into the external jugular, near its junction with the subclavian vein. Accompanying veins.

Nerve to the rhomboid muscles. This slender nerve of the brachial plexus (p. 72) courses beneath the elevator of the angle of the scapula, and is distributed to the rhomboidei on the under surface. Before its termination it supplies one or two twigs to the elevator of the scapula. Nerve of rhomboid muscle.

Third layer of muscles.

° THIRD LAYER (fig. 117). In this stratum are the following muscles:—the serratus posticus superior and inferior, with the splenius.

Dissection.

° *Dissection.* By reflecting the rhomboidei muscles towards the spinous processes, and removing loose areolar tissue, the thin upper serratus muscle beneath them will be laid bare.

The splenius and the inferior serratus have been previously exposed by the reflection of the trapezius and latissimus.

Serrati are two in number.

° The SERRATI muscles are very thin, and receive their name from their toothed attachment to the ribs. They are two in number, superior and inferior, and have aponeurotic origins from the spine of the vertebræ.

Smaller at top of thorax.

° The *serratus posticus superior* (fig. 117, A) *arises* from the ligamentum nuchæ, and from the spinous processes of the last cervical, and two or three upper dorsal vertebræ. The fleshy fibres are inclined down and out, and are *inserted* by slips into the second, third, and fourth ribs, external to their angles.

Fig. 117.*

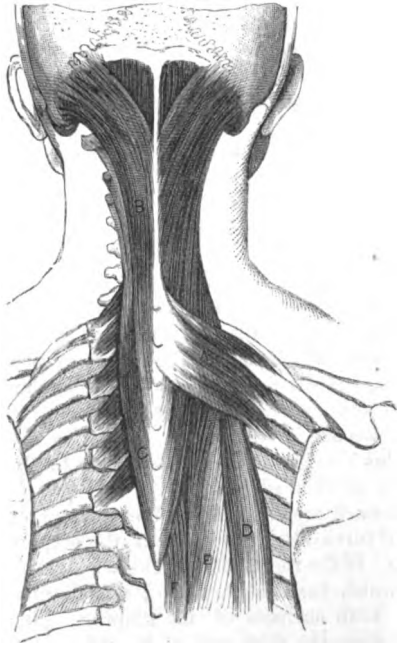

Attachments.

The muscle rests on the splenius, and is covered by the rhomboideus major.

Larger at bottom of thorax.

° The *serratus posticus inferior* (fig. 116, G) occupies the lumbar region, and is wider than the preceding muscle. Its aponeurosis of *origin* is inseparably united with that of the latissimus dorsi, and with the fascia lumborum, and is connected to the spinous processes of the last two dorsal and first three lumbar vertebræ. The fleshy fibres ascend to be *inserted* into the last four ribs in front of their angles, each successive piece extending further forwards than the one below.

Attachments.

Connections.

This muscle lies on the mass of the erector spinæ; and with its tendon the vertebral aponeurosis is united.

* Part of the third layer of the Back-muscles. A. Serratus posticus superior. B. Splenius capitis. C. Splenius colli. D. Ilio-costalis. E. Longissimus dorsi. F. Spinalis dorsi.

Action. The superior serratus raises the upper ribs, and officiates as an inspiratory muscle; and the inferior, depressing the lower ribs, becomes an expiratory muscle. Theile supposes the inferior to act indirectly as a muscle of inspiration, because, by fixing the lower ribs, it enables the diaphragm to contract more effectively. Use of both upper and lower.

° The *vertebral aponeurosis* is a fibrous expansion, which is spread over the fourth layer of muscles, and confines the erector spinæ in the vertebral groove. Vertebral aponeurosis.

Inferiorly it is thickened by the tendons of the latissimus and lower serratus; but it is continued above beneath the splenius, without joining the upper serratus, and blends with the deep fascia of the neck. Attachments: above.

Internally it is attached to the spinous processes. Externally it is connected to the posterior third of the iliac crest, uniting with the tendon of the latissimus; to the fascia lumborum between the hip-bone and the ribs; and in the dorsal region to the ribs and a fascia over the intercostal muscles. Below, between the pelvic and vertebral attachments, it blends with the underlying tendon of the erector spinæ and multifidus. Inside and outside. Below.

° *Dissection.* The upper serratus is to be cut through, and the subjacent vertebral aponeurosis taken away; and the part of the splenius muscle under the serratus should be cleaned. Dissection.

The SPLENIUS muscle (fig. 117) is thin and elongated; it is undivided internally, but is split externally into two parts. It takes origin along the middle line from the six upper dorsal spines, from the seventh cervical, and from the ligamentum nuchæ as high as the third cervical vertebra. Some fibres ascend to the head (splenius capitis), and others to the neck (splenius colli). Splenius has two parts:

The *splenius colli*, C, is *inserted* by tendinous slips into the posterior transverse processes of the upper three cervical vertebræ with, but behind the attachment of the elevator of the angle of the scapula. one to the neck: attachments:

The *splenius capitis*, B, much the largest, is *inserted* by a thin wide tendon into the apex and hinder border of the mastoid process, and into the bone behind it for about an inch and a half. one to the head: attachments.

This muscle is situate beneath the trapezius, the rhomboidei, and the serratus superior; and the insertion into the occipital bone is beneath the sterno-mastoideus. The complexus muscle projects above the upper border of the splenius capitis. Connections.

Action. The cranial parts of both muscles will carry the head directly back; and one will turn the face to the same side. Use of splenius capitis,

The splenius colli of both sides will bend back the upper cervical vertebræ; but one muscle will turn the face to the same side, being able to rotate the head by its attachment to the transverse process of the atlas. splenius colli.

° FOURTH LAYER. In this layer are included the spinalis dorsi; the erector spinæ, with its divisions, and accessory muscles to the neck; and the complexus muscle. Most of the vessels and nerves of the Back are to be learnt with this layer of muscles. Fourth layer of muscles.

Dissection (fig. 118). To lay bare the complexus muscle in the Dissection

of complexus. neck, the splenii must be detached from the spinous processes, and thrown outwards.

Define offsets from the erector spinæ. And whilst the large erector spinæ is being displayed in the dorsal and lumbar regions by the dissector of the upper limb, two prolongations from it to the cervical vertebræ and the head are to be defined by the dissector of the neck:—One, a thin narrow muscle, the cervicalis ascendens, is continued beyond the ribs from the outer piece of the erector (ilio-costalis), and is to be separated from the muscles around. The other is a larger offset of the inner piece of the erector (longissimus dorsi); blended at first with the fibres of the longissimus, it is divided afterwards, like the splenius, into a cranial part (trachelo-mastoid) and a cervical part (transversalis colli).

Show the erector spinæ and its divisions, viz. ° The serratus inferior is to be detached with the vertebral aponeurosis from the spines in the dorsal region, and the areolar tissue is to be cleaned from the surface of the large mass of the erector spinæ which now comes into view. Opposite the last rib is the beginning of an intermuscular interval, which divides the erector

Sacro-lumbalis: spinæ into an outer piece (sacro-lumbalis), and an inner (longissimus dorsi. By sinking the knife into this interval the sacro-lumbalis may be turned outwards, so as to uncover the fleshy slips of its accessory muscle, which are fixed to the angles of the ribs:

offset to the neck. a muscular slip (cervicalis ascendens) is prolonged from this to the neck.

Vessels and nerves. ° In preparing the sacro-lumbalis muscle, the external pieces of the dorsal nerves with their accompanying arteries will appear.

Separate spinalis dorsi; ° Before the longissimus can be displayed, it will be needful to detach, and raise towards the spinous processes the thin muscular

longissimus dorsi, fasciculus of the spinalis dorsi, which lies between that muscle and the spines of the vertebræ in the dorsal region. Then the attachments of the longissimus dorsi are to be traced out. Externally it has thin muscular processes of insertion into about the eight lower ribs. Internally it is inserted into the transverse processes of the lumbar and dorsal vertebræ by rounded tendons; and for the purpose of seeing these tendons, the longissimus should be drawn away from the spinous processes, and its superficial aponeurosis should be cut through below the ribs, along the line of separation between

and its offset to the neck. the muscle and the fleshy multifidus spinæ on the inner side. From this muscle, as from the sacro-lumbalis, a fleshy piece (transversalis colli and trachelo-mastoid) is continued into the neck.

Vessels and nerves. ° Between the longissimus and the multifidus spinæ are the internal pieces of the posterior branches of the dorsal and lumbar nerves, and intercostal and lumbar arteries and veins.

Spinalis dorsi, ° The SPINALIS DORSI is placed on the side of the spines of the dorsal vertebræ, and is united with the longissimus dorsi. Inferiorly it *arises* by tendinous processes from the spines of the last

along the dorsal vertebræ; two dorsal and first two lumbar vertebræ, and by fleshy fibres from the contiguous tendon of the longissimus. From this origin the fibres ascend, forming arches, whose concavity looks inwards, and are connected by tendinous processes to the spines of the dorsal

vertebræ as low as the eighth or ninth, or only for half that extent.

Action. Both muscles contracting will extend the dorsal region of the spine. Perhaps the muscle of one side may tend to incline the spine laterally. use of spinalis.

° The ERECTOR SPINÆ is the muscular mass on the side of the spine in the lumbar region. It is single and pointed below; and its cutaneous surface is covered near the sacrum by a wide and strong tendon, which is common to it and the multifidus spinæ. The muscle *arises* at the pelvis from the posterior fifth of the crest of the hip-bone at the inner aspect, except opposite the upper spinous process: in the lumbar region it is attached by fleshy and tendinous pieces to the transverse processes, to the tubercle (process. accessorius) at the root, and to the layer of the fascia lumborum external to each. Opposite the last rib it divides into ilio-costalis and longissimus dorsi. Erector spinæ is single at its origin. Attachments. Divides at the last rib into two.

° The ILIO-COSTALIS (SACRO-LUMBALIS) is the smallest of the two pieces resulting from the division of the erector spinæ. Its fibres end in six or seven flat tendons, which are connected together by their margins, and are inserted into the angles of as many of the lower ribs. The muscle is continued onwards to the other ribs and the neck by a fleshy part, which constitutes the two undermentioned muscles:— Sacro-lumbalis is inserted into six lower ribs.

° The *musculus accessorius ad sacro-lumbalem* begins by a series of tendinous and fleshy bundles on the angles of the lower six ribs, internal to the insertion of the ilio-costalis; and it ends in tendons, which are *inserted* into the remaining ribs (upper six), in a line with the ilio-costalis, and into the posterior transverse process of the seventh cervical vertebra. Musculus accessorius is attached to six upper ribs.

The *cervicalis ascendens* is a muscular slip prolonging the accessorius into the neck: this muscle is attached to four ribs (third, fourth, fifth, and sixth), and is inserted into the posterior transverse processes of three cervical vertebræ, viz., sixth, fifth, and fourth. Cervicalis ascendens reaches the neck.

° The LONGISSIMUS DORSI gradually decreases in size as it ascends along the thorax. Internally the muscle is *inserted* into the transverse processes of all the dorsal vertebræ by a series of tendinous and fleshy bundles; and externally it is attached to the ribs, except the first two or three, by thin fleshy processes between the tubercle and angle. Its muscular prolongation to the neck is united with the upper fleshy fibres, and splits into the two following pieces:— Longissimus dorsi insertion: is continued to the neck by the

The *transversalis colli* (fig. 118, B) *arises* from the transverse processes of the upper six dorsal vertebræ, and is *inserted* into the posterior transverse processes of the cervical vertebræ, except the first two and the last. transversalis colli

The *trachelo-mastoid* muscle (fig. 118, C transversalis capitis?) *arises* in common with the preceding, and is attached, besides, by distinct tendons to the articular processes of the last three or four cervical vertebræ. The muscle is thin and is *inserted* beneath the and to head by trachelo-mastoid.

splenius into the upper half of the back of the mastoid process: its insertion is about three quarters of an inch wide.*

Connections of erector spinæ in lumbar,

* *Connections of the erector spinæ.* The erector spinæ and its prolongations occupy the lumbar, thoracic, and cervical parts of the Back.

In the loins the muscle is contained in an aponeurotic sheath (p. 385), and has the multifidus spinæ on its inner side: its attachment on the inner surface of the innominate bone corresponds in part with the origin of the gluteus maximus on the outer side. The superficial tendon, which is common to it and the multifidus, will be described with the last-mentioned muscle (p. 401).

dorsal.

Opposite the ribs the ilio-costalis and longissimus dorsi are concealed by the muscles of the other layers already examined.

and cervical regions.

In the neck its accessory small muscles lie underneath the splenius and the trapezius:—the cervicalis ascendens is attached in a line with, but below the splenius colli; and the transversalis colli and trachelo-mastoid are more internal, or between the splenius and cervicalis and the complexus.

Use of both erectors:

Action. Taking their fixed point at the pelvis both erectors will keep the spine straight in sitting and standing; and, in rising from stooping to the ground, they will bring the trunk into the erect

in breathing;

posture. In laborious respiration, the spine being fixed, the muscles are able to depress the ribs, and assist in the expulsion of the air from the thorax.

of one on spine.

One muscle will incline the spinal column laterally and to its own side.

Use of accessory muscles:

The cervical prolongations of the erector act on the neck and head, as below:—

on neck, and ribs;

The *cervicalis ascendens.* Taking their fixed point below, both muscles will extend the cervical part of the spine; and acting from the transverse processes they will elevate the ribs. One muscle will give a lateral movement to the neck.

on neck,

The *transversalis colli* bends back the neck if the muscles of both sides contract together; or laterally towards its own side, if only one is used.

on head.

The *trachelo-mastoideus* will extend the head in concert with its fellow; or by itself will turn the face to its own side, and then help to approximate the head to the shoulder.

Complexus.

The COMPLEXUS (fig. 118, D) is internal to the prolongations from the longissimus dorsi, and converges towards its fellow of the opposite side at the occipital bone. Narrow at its lower end, the

Origin.

muscle *arises* by tendinous pieces from the transverse processes of the upper six dorsal vertebræ, from the spine of the last cervical, and from the articular processes of the cervical vertebræ as high

Insertion.

as the third. The fleshy fibres pass upwards to be *inserted* into an impression between the curved lines of the os occipitis, which reaches

* The anatomy of the prolongation from the longissimus might be simplified by describing it as the transversalis muscle with a double insertion, like the splenius, into the head and neck. In accordance with the nomenclature of the splenius the part to the head might be named *transversalis capitis*, and the part to the neck *transversalis colli*, as at present.

outwards nearly two inches from the occipital crest towards the trachelo-mastoideus.

The inner part of the complexus having two fleshy bellies with an intervening tendon, is described often as a separate muscle with the name *biventer cervicis*. Biventer cervicis.

The complexus is concealed by the splenius and trapezius: and Connections.

Fig. 118.*

the cutaneous surface is marked by a tendinous cross intersection towards the upper end. Two or three of the cervical nerves perforate it. Along the inner side is the semispinalis muscle, with the ligamentum nuchæ. Beneath it are the small recti and obliqui muscles, the semispinalis, and the cervical nerves and vessels.

Action. Both muscles will move the head directly back. One will draw the occiput down and back towards its own side. Use.

Dissection of vessels and nerves (fig. 119). In the neck the nerves and vessels will be brought into view by detaching the complexus Dissection of the nerves of the neck:

* Dissection of the muscles underneath the splenius. A. Longus colli. B. Transversalis colli. C. Trachelo-mastoid. D. Complexus. F. Splenius capitis, cut. G. Splenius colli, cut. H. Semispinalis dorsi. *a*. Occipital artery. 1. Great occipital nerve. 2. External piece of the second nerve. 3. Outer piece of the third nerve.

from the occipital bone and the spine of the seventh vertebra, and throwing it outwards carefully from the subjacent parts. Beneath the muscle is a dense fascia, in which are contained the ramifications of the cervical nerves, and the deep cervical and other vessels.

inner and outer branches.

Each nerve except the first divides into an inner and an outer piece. Dissect out first the inner pieces of the seven lowest, which lie partly over and partly beneath the fibres of the semispinalis muscle (G). The external pieces are very small; they are given off between the transverse processes close to where the trunks appear; they are to be looked for outside the complexus, entering the muscles prolonged from the erector spinæ.

Find suboccipital;

The first or suboccipital is the most difficult of the set to find: this little nerve is a short trunk, which is contained in the interval between the small recti and obliqui muscles near the head; it will be best found by looking for the small twigs furnished by it to the muscles around.

and the vessels.

The deep cervical artery is met with on the semispinalis muscle; a part of the vertebral artery will be detected in contact with the suboccipital nerve; and the occipital artery will be visible crossing the occipital bone.

Nerves and vessels in the dorsal region:

° Opposite the thorax the dorsal nerves and vessels will be readily displayed on the inner side of the longissimus dorsi muscle, on the removal of a little fatty tissue from between the transverse processes. External and internal pieces are to be traced from each nerve and vessel into the muscles; some of the former have been seen in the interval between the ilio-costalis and the longissimus dorsi.

in the lumbar region.

° The two pieces of the lumbar nerves and vessels will be found in the same line as the dorsal; but the inner set are the most difficult to be discovered.

° The small sacral nerves are placed beneath the multifidus spinæ, and will be dissected after the examination of that muscle (p. 401).

Posterior branches of spinal nerves.

° Posterior Primary Branches of the Spinal Nerves. The spinal nerves, with a few exceptions in the cervical and sacral groups, bifurcate in the intervertebral foramina into anterior and posterior primary branches (p. 170). The posterior supply the integuments and the muscles of the back, and are now to be learnt.

In the neck

In the neck. The posterior primary branches of the cervical nerves are eight in number, and issue between the transverse processes; but those of the first and second, which begin on the neural arches of the atlas and axis, cross those arches. All, except the first, divide into internal and external pieces.

they divide into two, except first.

External branches are small.

The *external pieces* (fig. 118) are very inconsiderable in size, and end in the splenius, and in the muscles prolonged from the erector spinæ.

Internal branches;

The *internal pieces* (fig. 119) are larger than the external; they are directed towards the spinous processes, the three lowest nerves passing beneath the semispinalis, and the four next over that muscle. By the side of the spines cutaneous branches are furnished to the

neck and the head by the nerves that are superficial to the semi-spinalis; these *cutaneous offsets* ascend to the surface through the splenius, the complexus, and the trapezius muscles, and are distributed as before seen (p. 381). In their course the nerves supply

some give cutaneous offsets.

Fig. 119.*

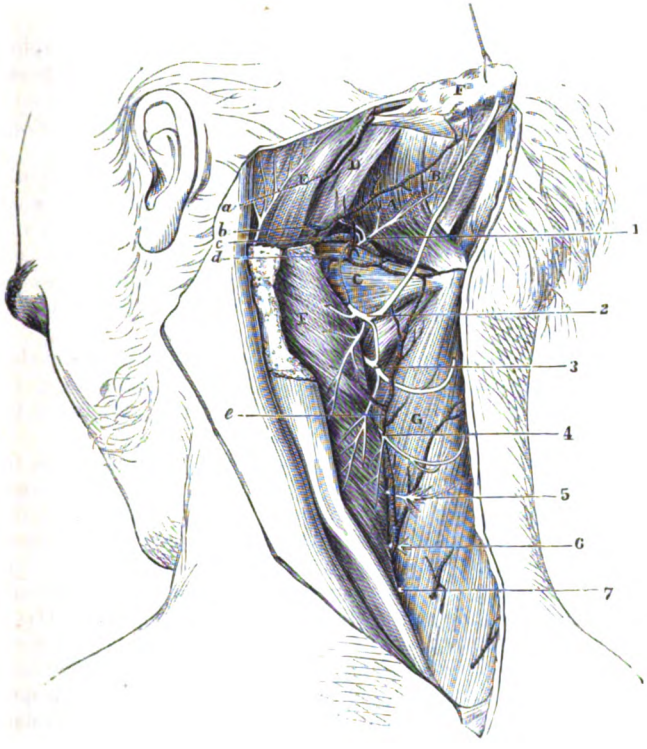

the surrounding muscles, viz., complexus, semispinalis, multifidus spinæ, and interspinales.

The *cutaneous branches* of the second and third nerves reach the head, and require a separate notice.

That of the second nerve (fig. 119, [2]), named *great occipital*, ap-

Second ends on head.

* Deep dissection of the back of the neck. (Illustrations of Dissections.) *Muscles:* A. Rectus posticus major. B. Rectus posticus minor. C. Obliquus inferior. D. Obliquus superior. E. Splenius capitis. F. Complexus, cut across. G. Semispinalis colli. *Arteries: a.* Occipital, and *b*, its cervical branch. *c.* Vertebral artery, and *d*, its cervical branch. *e.* Deep cervical artery of the subclavian. *Nerves:* 1. Suboccipital nerve (posterior branch). 2. Inner piece of the posterior primary branch of the second nerve. 3. Inner piece of the third nerve. 4. Inner piece of the fourth. And the remaining figures point to the inner pieces of the respective nerves.

pearing beneath the inferior oblique muscle to which it gives offsets, is directed upwards through the complexus and trapezius to end on the occiput (p. 8).

Third supplies neck and head.

The branch of the third nerve (fig. 119, [3]) supplies an offset to the integuments of the neck; and ascending to the head through the trapezius, is distributed to the lower part of the occiput, internal to the great occipital nerve. Usually this nerve joins the preceding both beneath, and superficial to the trapezius.

Suboccipital nerve different branching:

The *posterior primary branch of the suboccipital* or first spinal *nerve* (fig. 119,[1]) is very short, and appears in the interval between the recti and obliqui muscles. In passing from the spinal canal it is placed between the arch of the atlas and the vertebral artery. The following branches radiate from its extremity:—

ends in muscles.

One enters the under surface of the complexus near the cranial attachment. A slender branch is furnished to each of the small muscles bounding the space in which the nerve is contained, viz., the rectus major and minor, and the superior and inferior oblique: the offset to the last muscle joins the inner branch of the second cervical nerve. Occasionally this nerve gives a cutaneous branch to the occiput.

Posterior cervical plexus.

Posterior cervical plexus. Sometimes there is an intercommunication between the suboccipital nerve and the internal pieces of the next two cervical nerves beneath the complexus; this forms the posterior cervical plexus of M. Cruveilhier.

Dorsal nerves have inner and outer branches.

° In the *dorsal region.* The posterior primary branches of the dorsal nerves are twelve in number, and appear between the transverse processes. Each divides into an internal and an external piece; and these are distributed after the same plan as in the neck.

Outer branches of upper six;

° The *external pieces* increase in size from the first to the last, and are differently distributed above and below. The *upper six* or eight pass beneath the longissimus and its cervical prolongation, as far as the interval between the longissimus and the ilio-costalis, and end

of lower six,

by supplying these muscles and the levatores costarum. The *lower six* or four have a similar arrangement and distribution with respect to muscles; but, after reaching the interval between the ilio-costalis and the longissimus dorsi, they are continued to the surface through

give cutaneous.

the serratus and latissimus muscles, nearly in a line with the angles of the ribs.

Inner branches: upper six have cutaneous offsets,

° The *internal pieces* decrease in size from above downwards, and are directed inwards between the semispinalis dorsi and multifidus spinæ muscles; offsets are supplied to the muscles between which they are placed. The *upper six* become cutaneous along the side of the spinous processes by perforating the serratus, rhomboideus, and

lower six not.

trapezius. The *lower six* are small in size, and end in the multifidus spinæ muscle.

Lumbar nerves are divided into two.

° *In the loins.* The posterior primary branches of the lumbar nerves, five in number, appear between the erector and multifidus spinæ. In their mode of dividing and general arrangement they resemble the dorsal nerves. Cutaneous offsets are furnished by the external set of branches.

External branches give cutaneous from first three.

° The *external pieces* enter the erector spinæ, and supply it and the small intertransverse muscles. The first three pierce the erector spinæ, and become cutaneous after perforating the aponeurosis of the latissimus. The branch of the last nerve is connected with the corresponding part of the first sacral nerve by an offset near the bones.

Internal branches.

° The *internal pieces* are furnished to the multifidus spinæ muscle. Near their origin they are difficult to find, in consequence of being contained in grooves on the articular processes.

The vessels are

° VESSELS IN THE BACK. The vessels now dissected are the occipital and the deep cervical; part of the vertebral; and the posterior branches of the intercostal and lumbar arteries of the aorta. Veins accompany the arteries as a rule.

In the neck.

In the neck. The vessels in the neck are the occipital, the vertebral, and the deep cervical.

Part of the occipital artery,

The *occipital artery* (fig. 119, *a*) courses along the occipital bone. Appearing from beneath the digastric muscle, the vessel is directed backwards beneath the sterno-mastoideus, the splenius, and sometimes the trachelo-mastoideus, but over the obliquus superior and complexus muscles. Near the middle line it perforates the trapezius, and ascends to the occiput, on which it is distributed (p. 6). It supplies the surrounding muscles, and furnishes the following branch to the neck :—

which gives a cervical branch.

The *cervical branch* (*b* ram. princeps cervicalis) distributes twigs to the under part of the trapezius, and passing beneath the complexus, anastomoses with the vertebral and deep cervical arteries.

Part of the vertebral artery.

The *vertebral artery* (fig. 119, *c*) lies on the neural arch of the first vertebra, behind the articulating process, and appears in the interval between the straight and oblique muscles. Beneath it is the suboccipital nerve. Small branches are given to the surrounding muscles, and to anastomose with the contiguous arteries.

Deep cervical artery.

The *deep cervical artery* (fig. 119, *e*) is a branch of the superior intercostal (p. 71), and resembles the posterior branches of the other intercostal arteries. Passing back between the transverse process of the last cervical vertebra and the neck of the first rib, it ascends between the complexus and semispinalis muscles, as high as the upper border of the latter, and anastomoses with the cervical branch of the occipital artery. The contiguous muscles receive branches from it, and anastomoses are formed between its offsets and those of the vertebral.

Dorsal arteries are split into

° *In the dorsal region.* The posterior branches of the intercostal vessels (p. 362) pass back between the vertebræ and the anterior costo-transverse ligament and are divided like the nerves into inner and outer pieces.

inner and

° The *inner branches* end in the fleshy mass of the multifidus spinæ and semispinalis, and furnish small cutaneous offsets with the nerves.

outer branches,

° The *external branches* cross beneath the longissimus dorsi, and supply it and the ilio-costalis. Like the nerves, the lowest branches of this set are the largest and extend to the surface.

and give a branch to spinal cord.

As the dorsal branch of the intercostal artery passes by the intervertebral foramen, it furnishes a small *intraspinal artery* to the spinal canal (p. 415).

Lumbar arteries

° *In the loins.* The posterior branches of the lumbar arteries divide, like the intercostal, into internal and external pieces, as soon as they reach the interval between the longissimus dorsi and

are also divided into

multifidus spinæ. Each gives also a *spinal branch* to the spinal canal.

inner and

° The *internal branches* are small, and end in the multifidus spinæ muscle.

outer branches.

° The *external branches* supply the erector spinæ; and offsets are continued onwards to the integuments with the superficial nerves.

Veins are deep cervical,

VEINS. With the deep cervical artery is a large vein, *vena profunda cervicis*, which communicates with the occipital and other deep veins in this region, forming the posterior plexus of the neck, and passes forwards with its artery, between the transverse processes, to join the vertebral vein.

occipital,

The *occipital vein* lies with its artery, and communicates sometimes with the lateral sinus of the skull through the mastoid foramen.

dorsal and lumbar,

The *dorsal* and *lumbar* veins correspond in their branching and distribution with the arteries they accompany, and end in the intercostal veins and the vena cava.

and deep veins.

In contact with the spinous processes and plates of the vertebræ is a deeper set of veins (*dorsi spinal*), which anastomose freely together, and open into the veins in the interior of the spinal canal.

Muscles of the fifth layer.

° FIFTH LAYER. In this layer are the following small muscles:—the recti and obliqui, semispinalis, interspinales, multifidus spinæ, and intertransversales.

Dissection of the last layer of muscles.

Dissection. Most of the remaining muscles of the Back are uncovered by the previous dissection. Between the first two vertebræ and the occipital bone the small straight and oblique muscles extend.

° In the cervical and dorsal regions the semispinalis muscle appears, with the small interspinales internal to it; and occupying a corresponding position in the loins, is the multifidus spinæ.

° The small intertransverse muscles of the lumbar region will be found by removing the erector spinæ.

Rectus capitis major:

The RECTUS CAPITIS POSTICUS MAJOR (fig. 119, A) is the largest of the muscles between the occipital bone and the first two vertebræ,

attachments.

and *arises* from the side of the spinous process of the axis. It is *inserted* into the outer part of the inferior curved line of the occipital bone for about an inch, as well as into the surface below it.

Connections.

The muscle is directed outwards very obliquely, and forms one side of the triangular space which contains the suboccipital nerve and the vertebral artery. Its upper attachment lies beneath the superior oblique muscle.

Use of both, and one muscle.

Action. By the action of both muscles the head will be put backwards. By one rectus the face will be turned to the same side; and after the head has been so rotated, the muscle will assist in extending the head.

Rectus capitis minor;

The RECTUS CAPITIS POSTICUS MINOR (fig. 119, B) is internal to the

preceding, and is shorter than it. *Arising* from the neural arch of the atlas, the muscle is *inserted*, close to the middle line, into the inferior curved ridge of the occipital bone, and between this and the foramen magnum. attachments;

This small muscle is fan-shaped, and is deeper than the rectus major: it covers the ligament between the atlas and the occipital bone. The two small recti muscles correspond with the interspinales between the other vertebræ. connections: they are interspinals.

Action. Both muscles, or one, will have the same use, viz., to approach the occiput to the atlas. Use.

The OBLIQUUS INFERIOR (fig. 119,C) slants between the first two vertebræ. It *arises* from the spinous process of the axis, external to the rectus major muscle, and is *inserted* into the tip of the united transverse processes of the atlas. Obliquus inferior; attachments.

Action. One muscle turns the face to the same side by rotating the atlas on the axis. If both muscles act at the same time they will assist in keeping the head straight. Use of one; of both.

The OBLIQUUS SUPERIOR (fig. 119,D) takes *origin* from the upper part of the transverse process of the atlas, where the preceding muscle terminates; and is directed inwards to be *inserted* between the curved lines of the occipital bone, near the mastoid process. Obliquus superior; attachments;

This muscle is concealed by the complexus and trachelo-mastoideus, and crosses the vertebral artery. Its insertion is beneath the splenius (E), but above the rectus major muscle. connections.

Action. With its fellow the upper oblique will assist in carrying backwards the head. By the action of one muscle the occiput will be inclined backwards to the same side. Use of both; of one

The SEMISPINALIS (fig. 119G) occupies the vertebral groove in the dorsal and cervical regions, and extends from the transverse and articular processes to the spines of the vertebræ: it is undivided at the outer, but bifurcated at the inner attachment. It *arises* externally from the transverse processes of the ten upper dorsal vertebræ, and from the articular processes of the four lower cervical; and it is inserted by two pieces, as below:— Semispinalis is divided into

The lower piece, *semispinalis dorsi*, is *inserted* into the spinous processes of the upper four dorsal and the last two cervical vertebræ. semi-spinalis dorsi, and

The upper piece, *semispinalis colli*, is *inserted* into the spines of the cervical vertebræ above the attachment of the semispinalis dorsi, the atlas not receiving any slip. semi-spinalis colli.

The semispinalis muscle is covered by the complexus, and the deep cervical vessels. Some of the cervical nerves are superficial, and others beneath it. To its inner side is the multifidus spinæ muscle. Connections.

Action. The muscles of both sides acting together will extend the spine. One muscle will rotate the cervical and dorsal parts of the spine, so as to turn the face to the opposite side. Use of both of one muscle.

° The INTERSPINAL MUSCLES are placed, as their name expresses: they are arranged in pairs, one on each side of the interspinous ligament; and they are best seen in the neck and loins. Interspinal muscles in pairs.

in the neck; In the *cervical region* the muscles are absent from the interval between the first two vertebræ. They are small round bundles, and are attached above and below to the bifurcated apices of the spines.

in the back; ° In the *dorsal region* the muscles are rudimentary; they exist between the first two, and the lowest two pairs of spinous processes, and between the last dorsal and the first lumbar vertebra.

in the loins. ° In the *lumbar region* they are thin flat muscles, which reach the length of the spines.

Use on the spine. *Action.* By the approximation of the spinous processes these small muscles will help in extending the spine. Necessarily the movement of each pair is very slight, but the aggregate of all would amount to perceptible motion.

Inter-transverse muscles ° The INTERTRANSVERSE MUSCLES lie between the transverse processes of the vertebræ; but only those in the loins and the back are now dissected.

in the neck, In *the neck* they are double, like the interspinal muscles of the same vertebræ (p. 170).

in the dorsal region, ° In the *dorsal region* they are single rounded bundles, and are found only between the lower processes: their number varies from three to six.

in the loins. ° In the *lumbar region* the anterior set are four thin and fleshy planes. The posterior set are rounded bundles, which are attached to the accessory points at the roots of the transverse processes: these have been named *interaccessorii*.

Use on the spine. *Action.* The small intertransversales help to incline laterally the spine by approximating the transverse processes: the motion between a single pair of bones would be scarcely appreciable, as in the case of the interspinales.

Dissection of multifidus spinæ. *Dissection.* The multifidus spinæ muscle, which fills the hollow by the side of the spinous processes, may be now dissected. The upper part of the muscle is to be prepared and learnt by the dissector of the head and neck. It will be laid bare by cutting through the insertion of the semispinalis, and everting this.

In the neck, over sacrum and over ribs. ° Over the sacrum the thick aponeurosis covering the multifidus and the erector spinæ must be turned aside. In the dorsal region the muscle will appear now on detaching, and drawing the semispinalis from the spines.

Multifidus spinæ. ° The MULTIFIDUS SPINÆ muscle extends from the sacrum to the second vertebra, and is much larger towards the pelvis than in the neck.

Origin on sacrum; in loins; in Back. On the back of the sacrum it takes *origin* between the central and external row of processes, as low as the fourth aperture; from the inner surface of the iliac spine (posterior superior) of the hip bone; and from the ligaments connecting this bone to the sacrum. It is attached differently along its outer edge (origin) in the several regions of the spine:—In the loins it *arises* by large fasciculi from the accessory and the articular processes: in the dorsal region, from the transverse processes; and in the neck, from the articular processes of the five lower vertebræ. From these attachments the

fibres are directed obliquely inwards, some extending more than the length of one vertebra, to be *inserted* into the spines and the neural arches of the vertebræ from the second cervical to the third sacral. Insertion.

This muscle fills chiefly the vertebral groove, and is concealed by the erector spinæ and the semispinalis. The internal branches of the vessels and nerves in the back lie along its outer border. The small muscles described below may be said to be slips of the multifidus. Connections.

Action. By the use of the muscle of both sides, the spinal column can be extended ; and by the contraction of one, the spine will be rotated in the dorsal region and the neck, the face being turned to the opposite side. Use of both and one muscle.

° *Rotatores dorsi* (Theile). These are eleven small muscles beneath the multifidus spinæ in the dorsal region, and are separated from it by fine areolar tissue. Each is attached inferiorly to the tip and upper edge of a transverse process, and superiorly to the lower border of the neural arch of the vertebra next above. The first springs from the transverse process of the second vertebra. Rotatores spinæ are parts of multifidus.

Action. These small rotators will assist the larger muscle (multifidus) in turning the trunk to the opposite side. Use.

° The *aponeurosis* common to the multifidus and erector spinæ is fixed firmly to the surrounding bones, and furnishes attachment to the muscular fibres. In the middle line it is united with the spines of the lower lumbar vertebræ and sacrum. On the outer side it is attached to the posterior part of the iliac crest, and to the outer row of tubercles on the back of the sacrum, being connected at the last spot with the great sacro-sciatic ligament. Above, it is continued some way on the surface of the erector spinæ, but further on the longissimus dorsi than the ilio-costalis. Below, the latissimus dorsi and the vertebral aponeurosis blend with its cutaneous surface (p. 389). Aponeurosis of multifidus.

° *Dissection* (fig. 120). To find the branches of the sacral nerves, it will be necessary to remove the part of the multifidus spinæ which covers the sacrum. The first three nerves are split into two each : their external pieces will be found readily on the great sacro-sciatic ligament, from which they may be traced inwards ; the inner branches are very slender and difficult to be recognised. Dissection of sacral nerves.

The lowest two nerves are very small, and are to be sought on the back of the sacrum, below the attachment of the multifidus spinæ. They are not bifurcated like the others, but unite together, and with the coccygeal nerve in loops. The fourth comes through a sacral aperture, and the fifth between the sacrum and coccyx. The coccygeal nerve is still lower by the side of the coccyx.

Sacral Nerves (fig. 120). The posterior primary branches of the sacral nerves are five in number. Four issue from the spinal canal by the apertures in the back of the sacrum, and the fifth between the sacrum and the coccyx. The first three have the common branching into inner and outer pieces, like the other spinal nerves ; but the last two are undivided. Five sacral nerves ; are differently distributed.

First three have

° The *first three nerves* are covered by the multifidus spinæ, and divide regularly.

inner and

The *inner pieces* (1) are distributed to the multifidus ; and the last of this set is very fine.

outer branches;

The *outer pieces* (2) are larger, and have communicating offsets from one to another on the back of the sacrum : there, the branch of the first nerve is connected with the corresponding part of the last lumbar ; and the branch of the third joins in a similar manner the sacral nerve next below. After this looping they pass outwards to the surface of the great sacro-sciatic ligament, where they join a second time, and become cutaneous. (DISSECTION OF THE BUTTOCK.)

Fig. 120.*

the last give cutaneous offsets.

Last two are undivided.

° *Last two nerves* (4 *S* and 5 *S*). These nerves, which are below the multifidus, are much smaller than the preceding, and want the regular branching of the others : they are connected with each other and the coccygeal nerve by loops on the back of the sacrum. A few filaments are distributed to the back of the sacrum and the coccyx.

Coccygeal nerve.

Coccygeal nerve (1 *c*). Its posterior primary branch issues through the lower aperture of the spinal canal, and appears by the side of the coccyx. It is joined by a loop from the last sacral nerve, and ends on the posterior surface of the coccyx.

Small sacral arteries.

° SACRAL ARTERIES. Small branches leave the spinal canal with the sacral nerves ; they supply the muscular mass of the erector spinæ, and anastomose with branches on the back of the sacrum from the gluteal and sciatic arteries.

Dissection of costal muscles.

° *Dissection.* The examination of the posterior part of the wall of the thorax may be made before the body is again turned. By removing, opposite the ribs, the ilio-costalis and longissimus dorsi,

* Dissection of the sacral nerves (Lond. Med. Gazette, 1843). *Muscles :* A. Multifidus spinæ, and B. Erector spinæ : both cut. C. Gluteus maximus detached from its origin, and thrown down. D. Great sacro-sciatic ligament. *Nerves :* 5 *l.* Last lumbar. 1 *S* to 5 *S*, the five sacral nerves issuing from the sacrum. 1 *c*. The coccygeal nerve, escaping by the opening of the sacral canal. 1. Internal offsets of the last lumbar and first three sacral (these are too large in the cut) ; and 2, external offsets of the same nerves. 3. Anterior primary branch, and 4, posterior of the coccygeal nerve. 5. The nerve derived from the anterior primary branches of the lower sacral nerves in the pelvis, which pierces the sacro-sciatic ligament.

the small levatores costarum will be uncovered. The posterior part of the external intercostal muscle will be denuded at the same time.

Levatores costarum.

° The LEVATORES COSTARUM are twelve small fan-shaped muscles, which are connected with the hinder part of the ribs. Each, except the first, *arises* from the apex and lower border of the transverse process of a dorsal vertebra ; and is *inserted*, the fibres spreading out, into the upper border of the rib beneath, from the tubercle to the angle. The muscles increase in size from above down, and their fibres have the same direction as the external intercostal layer.

Attachments.

The first.

The first is fixed above to the transverse process of the last cervical vertebra, and below to the outer border of the first rib. Some of the four lower muscles are continued beyond one rib to that next succeeding : these longer slips have been named *levatores longiores costarum.*

Other elevator muscles.

Use.

Action. The muscles raise the hinder part of the ribs, as the name signifies, and the lowermost draw the bones somewhat back.

Outer intercostal muscle.

° The *external intercostal muscle* is continued backwards along the ribs as far as the tubercle, and is overlaid by the elevator muscle. Beneath the muscle are the intercostal nerve and artery.

Dissection.

Dissection. To trace the anterior and posterior primary branches of the dorsal nerves to their common trunk, the elevator of the rib and the external intercostal muscle are to be cut through in one or more spaces. The intercostal artery with its posterior branch is laid bare by this proceeding.

Dorsal nerve has

° The *dorsal nerves* split in the intervertebral foramina into anterior and posterior primary branches.

posterior

° The *posterior* branches are directed backwards, internal to the anterior costo-transverse ligament, and have been examined (p. 396).

and anterior branch.

The *anterior*, named intercostal, is continued between the ribs to the front of the chest : its anatomy is learnt in the dissection of the thorax (p. 369).

Intercostal artery.

° The *intercostal artery* has an almost exact correspondence with the dorsal nerve in its branching and distribution.

CHAPTER VI.

THE SPINAL CORD AND ITS MEMBRANES.

Cord is contained in spinal canal, invested by membranes.

THE spinal cord (medulla spinalis) gives origin to the spinal nerves, and is lodged in the osseous canal bounded by the bodies and neural arches of the vertebræ. It is invested by prolongations of the membranes of the brain, which form sheaths around and support it.

Dissection to show the cord

Dissection. After all the muscles have been taken from the arches and spines of the vertebræ, the spinal canal is to be opened by sawing through the neural arches, on each side, close to the articular processes; and the cuts of the saw should extend to the lower end of the sacrum, but not higher in the neck than the fourth cervical vertebra. As it is difficult to use the saw in the hollow of the lumbar region, a chisel and a mallet will be found useful to complete the division of the vertebral arches.

and the membranes.

The tube of the dura mater is covered by some veins and fat; and by a loose areolar tissue containing fluid sometimes, especially at the lower part. The fat may be scraped away with the handle of the scalpel; and the lateral prolongations of the membrane through the intervertebral foramina are to be defined.

Three membranes of the cord,

MEMBRANES OF THE CORD (fig. 122). Three membranes, like those on the brain, surround the cord, viz., an external tube of dura mater, an internal sheath of pia mater, and an intervening arachnoid or serous covering.

Dura mater surrounds cord loosely.

The *dura mater* (*a*) is the strongest tube, and is continuous with the membrane lining the interior of the skull. It forms a loose sheath along the spinal canal, as far as the second or third piece of the sacrum (fig. 121); but beyond that point it is continued by a slender impervious cord to the back of the coccyx (fig. 121, *b*).

Size of sheath.

The capacity of the sheath is greater than is needed for the contents; and its size is larger in the neck and loins than in the back.

Connections.

On the outer aspect the dura mater is smooth, when a comparison is made between it and that in the skull, for it does not act as a periosteum to the bones. Between it and the osseous surfaces are some vessels and fat; and it is connected to the posterior common ligament of the vertebræ by a few fibrous bands.

Offsets on spinal nerves

On each side the dura mater sends offsets along the spinal nerves in the intervertebral foramina: and these several offsets become

gradually longer inferiorly (fig. 121), where they form tubes which enclose the sacral nerves, and lie for some distance within the spinal canal. In the midst of the tubes, below, is the slender impervious cord (*b*), which blends with the periosteum covering the back of the coccyx. central inferior piece.

Dissection. To remove the spinal cord with the sheath of the dura mater from the body, the lateral processes in the intervertebral Dissection to remove cord,

Fig. 121.* Fig. 122.†

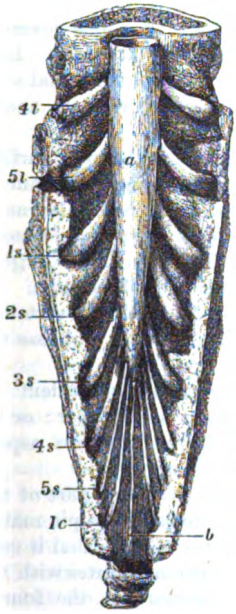

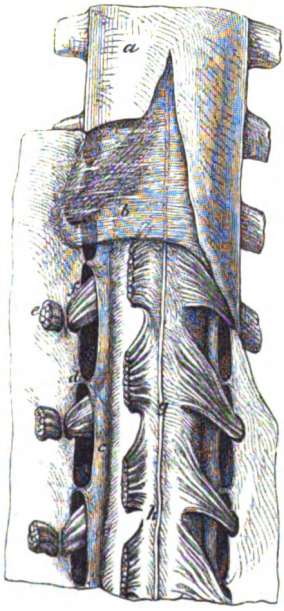

apertures are to be cut; and one or two of them in the dorsal region should be followed outwards beyond the intervertebral foramen by cutting away the surrounding bone. The central prolongation may be now detached from the coccyx; and the cord and

* Lower end of the dura mater with its central and lateral processes. (Museum of University College, London.) *a*. Large sheath of the dura mater. *b*. Central fibrous band fixing it to the coccyx. The lateral offsets encasing the last two lumbar, and the five sacral nerves, with the coccygeal nerve, are also shown. Each nerve is marked by the numeral, and the first letter of its name.

† View of the membranes of the spinal cord. *a*. Dura mater cut open and reflected. *b*. Small part of the translucent arachnoid, left. *h*. Pia mater, closely investing the spinal cord. *c*. Ligamentum denticulatum on the side of the cord, shown by cutting through the anterior roots of the nerves. *d*. Processes joining it to the dura mater. *g*. Anterior spinal artery and the fibrous band (linea splendens) on the cord. *e*. Anterior roots of the nerves, cut; and *f*, posterior, each entering a separate hole in the dura mater.

its membranes are to be divided opposite the lower cervical vertebræ, and to be removed by cutting the bands that attach the dura mater to the posterior ligament of the bodies of the vertebræ.

and see next covering. When the cord is taken out, place the anterior surface uppermost with the lateral offsets widely separated. To show the arachnoid covering, the dura mater is to be slit along the middle as far as the small terminal fibrous cord before referred to; but the membrane is to be raised whilst it is being cut through, so that the loose arachnoid on the cord may not be injured. Lastly fasten back the dura mater with pins.

Arachnoid membrane has a The *arachnoid membrane* (fig. 122, *b*) is the thin serous covering of the cord which is immediately beneath the dura mater. Like the corresponding membrane in the skull, it invests the spinal cord and lines the dura mater, and consists thus of a visceral and a parietal part.

parietal or attached, The outer or *parietal* part is inseparably joined to the inner surface of the dura mater, and gives to that membrane a shining appearance.*

loose or visceral layer, and space beneath. The inner or *visceral* layer surrounds the cord loosely, so as to leave a considerable interval between the two (sub-arachnoid space). At the lower end of the spinal canal the loose sheath is largest, and envelops the mass of nerves forming the cauda equina. As the different spinal nerve-roots extend to the intervertebral foramina, they receive loose tubes from the arachnoid, but lose the same when they perforate the dura mater.

To expose sub-arachnoid space. *Dissection.* The subarachnoid space may be made evident by placing the handle of the scalpel beneath the visceral layer: or by putting a piece of the cord in water, with the posterior aspect uppermost, and blowing air beneath that membrane.

Sub-arachnoid space contains a fluid, and opens into cavities of brain: The *subarachnoid space* separates the loose or visceral part of the arachnoid membrane, from the spinal cord invested by pia mater. Larger at the lower than the upper part of the spinal canal it contains a special fluid—*cerebro-spinal;* and it communicates with the cavity in the interior of the brain by an aperture in the fourth ventricle. Crossing the space, at the back of the cord, are bundles of fibrous tissue, which are most marked in the neck. In the space are contained the serrations of the ligamentum denticulatum, and the roots of the spinal nerves, with some vessels.

imperfect septum behind.

Dissection of next covering. *Dissection.* For the purpose of seeing the next covering of the cord with the ligamentum denticulatum, the arachnoid membrane is to be taken away; and two or three of the anterior roots of the upper dorsal nerves may be cut through and reflected, as in the wood cut 122.

Pia mater supports the cord, gives offsets. The *pia mater* (fig. 122, *h*) is much less vascular on the spinal cord than on the brain. Thicker and more fibrous in its nature, the membrane closely surrounds the cord with a sheath, and sends a thin prolongation into the anterior median fissure; it furnishes coverings to the roots of the spinal nerves.

* According to the opinion of Kölliker, the arachnoid membrane is a simple tube corresponding with the *visceral* layer in the text.

The outer surface of the pia mater is rough. Along the front is a central, anterior fibrous band (linea splendens, Haller); and on each side another fibrous band, the ligamentum denticulatum, is attached to it. Scattered through the membrane are branched pigment cells, which give a dark appearance in the cervical region. Fibrous bands.

Where the medulla spinalis ceases, viz., about the lower edge of the body of the first lumbar vertebra, the tube of the pia mater is suddenly reduced in size, and has the appearance of a round fibrous cord (fig. 124, *b*). This cord-like part (filum terminale) is provided with nervous substance above; and blends, below, with the central impervious prolongation of the dura mater. It serves to fix the lower end of the medulla spinalis, and has been named, from that circumstance, the *central ligament* of the cord. A vein and artery accompany this fibrous piece, and distinguish it from the surrounding nerves. It ends inferiorly in a fibrous piece, the central ligament.

The *ligamentum denticulatum* (fig. 122, *c*) is the white, fibrous toothed band, on each side of the spinal cord. It is named from its serrated appearance; and it has the same structure as the dura mater, except that it wants an epithelial covering. The dentate ligament,

Situate between the anterior and posterior roots of the nerves, the band reaches upwards to the medulla oblongata, and ends inferiorly on the lower pointed extremity of the cord. Internally it is united to the pia mater. Externally it ends in a series of triangular or tooth-like projections (*d*), which are fixed at intervals into the dura mater, each being about midway between the apertures of the roots of the spinal nerves. There are twenty or twenty-one denticulations; of which the first is attached to the dura mater opposite the margin of the occipital foramen, and the last, opposite the twelfth dorsal, or the first lumbar vertebra. is fixed on one side to cord, and on other to dura mater. Number and attachment of points.

This fibrous band supports the spinal cord, and has been called a ligament from that circumstance. Use.

Vessels and nerves of the membranes. The *dura mater* of the cord has but few vessels in comparison with that in the skull, for its office is different. Nerves are said to be furnished to it from offsets on the vessels supplying the cord. Vessels and nerves of dura mater,

The *arachnoid* is sparingly supplied with vessels like serous membranes in general; and proof of its containing nerves, in man, is yet wanting. of arachnoid;

The *pia mater* has a network of vessels in its substance, though this is less marked here than on the brain; and from them offsets enter the cord. In the membrane are many nerves, derived from the sympathetic. of pia mater.

Dissection. The arachnoid membrane is to be taken from the fibrils of the roots of the nerves on one side; and the roots are to be traced outwards to their transmission through two apertures in the dura mater for each nerve. Dissection of roots of nerves,

One of the offsets of the dura mater, which has been cut of some length, is to be laid open to show the contained ganglion. The student should define one ganglion, showing its bifid condition at the inner end (fig. 123 B), and should trace a bundle of threads of and the ganglion.

the posterior root into each point. The anterior root, consisting of two bundles of threads, is to be followed over the ganglion to its union with the posterior root beyond the ganglion.

Trunks of spinal nerves.

SPINAL NERVES. There are thirty-one pairs of spinal nerves; and each nerve is constructed by the blending of two roots (anterior and posterior) in the intervertebral foramen (fig. 123).

Number and groups.

They are divided into groups corresponding with the regional subdivisions of the spinal column, viz., cervical, dorsal, lumbar, sacral, and coccygeal. In each group the nerves are the same in number as the vertebræ, except in the cervical region of the spine where they are eight, and in the coccygeal region where there is only one.

Last nerve of a group below the vertebra.

In consequence of the number of nerves in the neck exceeding that of the vertebræ, the last is placed below the seventh vertebra; and the lowest nerve of each group, except the coccygeal, will be below its corresponding vertebra.

Fig. 123.*

Primary divisions.

Each nerve divides into two primary branches, anterior and posterior, the former of these is distributed to the front of the body and the limbs, and the latter is confined to the hinder part of the trunk.

Roots anterior and posterior.

ROOTS OF THE NERVES (fig. 123). Two roots (anterior and posterior) attach the nerve to the spinal cord; and these unite together to form a common trunk in the intervertebral foramen. The posterior root is marked by a ganglion, but the anterior root is aganglionic.

Posterior larger than anterior;

The *posterior* or *ganglionic roots* (fig. 123, *b*) surpass in size the anterior, and are formed by larger and more numerous fibrils. They are attached to the side of the

forms two bundles

cord between the posterior and lateral columns in a straight line, which they keep even to the last nerve.

that enter the ganglion.

In their course to the trunk of the nerve the fibrils converge to an aperture in the dura mater, opposite the intervertebral foramen; as they approach that aperture they are collected into two bundles (fig. 123 B, *b*) which, lying side by side, receive a sheath from

* A. Plan of the origin of a spinal nerve from the spinal cord. *a*. Anterior root. *b*. Posterior root. *c*. Ganglion on the posterior root. *d*. Anterior primary branch. *e*. Posterior primary branch of the nerve trunk.

B. A drawing to show the arrangement of the nerve-roots, and the form of the ganglion in a lumbar nerve. *b*. Posterior root gathered into two bundles of threads. *c*. The ganglion, bifid at the inner end. *a*. Threads of the anterior root, also gathered into two bundles.

the dura mater, and enter the two points of the intervertebral ganglion.

The *intervertebral ganglion* (fig. 123). Each posterior root is provided with a ganglion (*c*). The ganglia are reddish in colour, and oval in shape whilst they are surrounded by the dura mater; and their size is proportioned to that of the root. By means of the previous dissection, the ganglion may be seen to be bifid at the inner end (fig. 123 B), where it is joined by the bundles of fibrils of the root (*b*); it might be said to possess two small ganglia, one for each bundle of fibrils, which are blended at their outer ends. Number of ganglia, form, construction. Each is bifid.

Sometimes the first or suboccipital nerve is without a ganglion.

The *anterior* or *aganglionic roots* (fig. 123 A) arise from the side of the spinal cord by filaments which are attached irregularly—not in a straight line, and approach near the middle fissure at the lower end of the cord. Anterior root is without ganglion,

Taking the same direction as the posterior root to the intervertebral foramen, the fibrils enter a distinct opening in, and have a separate sheath of the dura mater. In their further course to the trunk of the nerve they are gathered into two bundles (fig. 123, B, *a*), and pass over the ganglion without joining it. Finally the anterior root blends with the posterior beyond the ganglion, to form the trunk. pierces dura mater and joins posterior root beyond ganglion.

Characters of the roots. Besides variations in the relative size of the two roots, the following characters are to be noted :— Characters of roots.

Union of the fibrils. The fibrils of contiguous anterior roots may be intermingled, and the fibrils of the neighbouring posterior roots may be connected in a like manner; but the anterior is never mixed with the posterior root. Some sets of fibrils join.

Size of the roots to each other. The posterior root is larger than the anterior, except in the suboccipital nerve; and the number of the fibrils is also greater. Further, the posterior is proportionally larger in the cervical than in any other group; in the dorsal nerves there is but a very slight difference in favour of the hinder root. Posterior root largest, proportionally largest in neck.

Size of both roots along the cord. Both roots are larger where the nerves for the limbs arise, than at any other part of the cord; and they are greater in the nerves to the lower than in those to the upper limbs. They are smallest at the lower extremity of the cord. Roots increase above down.

Direction and length of the roots. As the apertures of transmission from the spinal canal are not opposite the place of origin of the nerves, the roots must be directed more or less obliquely. This obliquity increases from above down; for in the upper cervical nerves the roots are horizontal, but in the lumbar and sacral nerves they have a vertical direction around the end of the medulla spinalis. The appearance of the long fibrils around the end of the cord (fig. 124) resembles the extremity of a horse's tail, and bears appropriately the term *cauda equina*. Oblique in their course. Most so inferiorly, and form cauda equina.

The length of the roots increases in proportion to their obliquity. Between the origin and the intervertebral foramen for the lowest cervical nerve the increase amounts to the depth of one vertebra; in the lowest dorsal nerve it equals the depth of two vertebræ; and in the Length increases from above down.

lumbar and sacral nerves each succeeding root becomes a vertebra longer, for the cord does not reach beyond the first lumbar vertebra.

Union of the roots in intervertebral foramen,

Place of union of the roots. Commonly the roots unite as before stated in the intervertebral foramina; and the trunk of the nerve bifurcates at the same spot into anterior and posterior primary branches (fig. 123, *d* and *e*). But deviations from this arrangement are found at the upper and lower ends of the spinal column in the following nerves.

except in first two cervical,

The roots of the first two cervical nerves join on the neural arches of the corresponding vertebræ; and the anterior and posterior primary branches diverge from the trunks in that situation.

the sacral,

In the sacral nerves the union of the roots takes place within the spinal canal; and the primary branches of the nerves issue by the apertures in the front and back of the sacrum.

and coccygeal nerves.

The roots of the coccygeal nerve are also united in the spinal canal; and the anterior and posterior branches of its trunk escape by the lower aperture of that canal.

Situation of ganglia.

Situation of the ganglia. The ganglia are placed commonly in the intervertebral foramina, but where the position of those apertures is irregular, as at the upper and lower extremities of the spinal column, they have the following situation:—In the first two nerves they lie on the neural arches of the atlas and axis. In the sacral nerves they are contained in the spinal canal. In the coccygeal nerve the ganglion is also within the canal, and about the middle of the long posterior root (Schlemm).

Exceptions in cervical, sacral, and coccygeal.

Arteries of cord are

VESSELS OF THE SPINAL CORD. The arteries on the surface of the cord are anterior and posterior spinal.

Anterior spinal, a single artery.

The *anterior spinal artery* occupies the middle line of the cord beneath the fibrous band before alluded to in that position. It begins by the union of two small branches of the vertebral artery (p. 180); and it is continued to the lower end of the cord by a series of anastomotic branches, which are derived from the vertebral and ascending cervical arteries in the neck, and from the intercostal arteries in the Back. Inferiorly it supplies the roots of the nerves forming the cauda equina, and ends on the central fibrous prolongation of the cord. The branches of this artery ramify in the pia mater, some entering the median fissure.

Termination,

Offsets.

Posterior arteries are two;

The *posterior spinal arteries*, one on each side, are continued from the upper to the lower part of the cord, behind the roots of the nerves. These vessels are furnished from the same source as the anterior (p. 180), and their continuity is maintained by a series of anastomotic offsets, which enter the canal along the spinal nerves.

lie on sides of cord.

Dividing into small branches, the vessels of opposite sides form a free anastomosis around the posterior roots, and some twigs enter the posterior fissure of the cord.

Veins.

The *veins* of the *spinal cord* are very tortuous and form a plexus on the surface. At intervals larger trunks arise, which accompany the spinal nerves to the intervertebral foramina, and end in the veins outside the spinal canal. Near the top of the cord the veins are united into two or more small branches, which, communicating

Termination.

At top of cord.

with the intraspinal veins, join in the skull the inferior cerebellar veins, or the inferior petrosal sinuses.

The SPINAL CORD (medulla spinalis) is the elongated rounded part of the cerebro-spinal centre, which is enclosed within the spinal canal. Invested by the membranes before examined, the medulla occupies about two-thirds of the length of its canal, and is much smaller than the bony case surrounding it.

The extent of the spinal cord is from the upper border of the atlas to the lower border of the first lumbar vertebra, but its termination inferiorly may be a little higher or lower than that spot. In the embryo before the third month the medulla reaches throughout the spinal canal, but it gradually recedes as the surrounding bones enlarge faster than it, until it takes the position it has in the adult. Its length is usually from fifteen to eighteen inches.

Superiorly the cord joins the medulla oblongata; and inferiorly it becomes pointed, being sometimes marked by one or two swellings, and ends in the fibrous prolongation, named the central ligament of the cord or filum terminale (fig. 124, *d*).

The size of the spinal cord is much increased where the nerves of the limbs are attached. There are therefore two enlargements on it, viz., cervical and dorsal: the one in the neck reaches from the third cervical to the first dorsal vertebra; the other in the Back is smaller, and is on a level with the last dorsal vertebra. In the upper enlargement the greatest thickness is from side to side; but in the lower swelling the measurement from before back rather exceeds the other.

Whilst the pia mater remains on the cord, the anterior surface is distinguished from the posterior by a central fibrous band and the anterior spinal artery; and by the irregular line of the anterior nerve-roots, which approach the middle towards the lower end.

Dissection. For the examination of the structure the student should possess a piece of the medulla which has been hardened in spirit, for the cord which is

Fig. 124.*

Situation of the cord.

Extent varies below,

and in the embryo.

Length.

Inferior termination in the adult.

Its size differs at spots.

Anterior surface, how known.

Dissection to see constituents of cord.

* Membranes of the spinal cord laid open, to show the lower end of the cord with the filum terminale. *a*. Dura mater, and *b*, the fibrous band fixing it to the coccyx. *c*. Pointed lower end of the cord. *d*. Filum terminale of the cord.

obtained from the spinal canal at this period, is not fitted for the purpose of dissection. Supposing the pia mater removed from the surface, with the roots of the nerves left on one side, the student will be able to observe the following divisions of the medulla.

Fissures of the cord are

FISSURES OF THE CORD (fig. 125). On the anterior and posterior aspects of the cord is a median longitudinal cleft—the anterior and posterior median fissures, which mark its division into halves; and along the line of the posterior roots of the nerves, in each half, is another slit—the lateral fissure.

anterior median,

The *anterior median fissure* (fig. 125) is wider than the posterior, and penetrates about one third of the thickness of the medulla: it is lined by a piece of the pia mater, and is deepest towards the lower end of the cord. White medullary substance lines the fissure; and in the bottom of it the white fibres are transverse, and are separated by apertures for blood-vessels.

Fig. 125.*

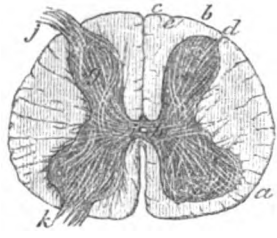

posterior median,

The *posterior median fissure* (fig. 125) is not so wide, or so well marked as the anterior; but it is best seen at the upper part of the neck, and in the lower or dorsal enlargement. Vessels of the posterior surface of the cord enter it.

lateral fissure

The *lateral fissure* is situate along the line of attachment of the fibrils of the posterior roots (fig. 125, *d*).

and posterior groove.

Between the lateral and posterior median fissures is a slight groove on the surface (fig. 125, *e*).

Sometimes a lateral fissure is described along the line of origin of the anterior roots (*k*), but there is not any cleft in that situation.

The cord is divided into

SEGMENTS OF THE CORD. Each half of the cord between the median fissures is divided into two by the lateral sulcus (fig. 125, *d*): the piece in front of that slit and the posterior roots of the nerves is called the antero-lateral column (*a*); and the piece behind, the posterior column (*b*).

antero-lateral column,

The *antero-lateral column* (fig. 125, *a*) includes rather more than two thirds of the half of the cord, extending backwards to the posterior roots of the nerves, and gives attachment to the anterior roots (*k*).

posterior column,

The *posterior column* (fig. 125, *b*) is situate between the lateral fissure (*d*), with the posterior roots of the nerves (*j*), and the central median fissure. Near the median fissure is a slight groove (*e*),

* A section of the spinal cord, to show its composition, and its divisions. Fissures in the middle line are the anterior and posterior median—the anterior being the wider. *d*. The lateral fissure. *e*. The slight groove between the lateral and the posterior median fissure, which marks the limit of the posterior median column. Columns: *a*. Antero-lateral. *b*. Posterior. *c*. Posterior median. Composition: *g*. Gray crescent, surrounded by white fibres. *h*. Gray transverse commissure, and *i*, canal of the cord in it. *j*. Posterior, and *k*, anterior root of a nerve entering the gray crescent.

which marks off a slender piece, the *posterior median column* (*c*): this portion is best seen in the cervical region of the cord.

A central piece, or the *commissure* of the cord, connects the halves and limits the depth of the median fissures. and commissure.

Different division of the cord. Each half of the cord is sometimes divided into three columns—anterior, lateral, and posterior, whose limits are the following:—The anterior reaches from the anterior roots of the nerves to the median fissure in front. The lateral column is limited before and behind by the roots of the nerves. The posterior with its small posterior median segment, is placed between the posterior roots and the median fissure behind. Different division.

Composition of the Cord (fig. 125). A horizontal section of the medulla shows more distinctly its division into halves, with the commissural or connecting piece between them. The same cut demonstrates the existence of a mass of gray matter in the interior, which is arranged in the form of two crescents (one in each half) united by a cross piece, and surrounded by white substance. Cord consists of gray and white matter.

The *commissure* (fig. 125, *h*) consists of two parts, viz., a transverse band of gray matter, with a white stratum in front. The commissure.

The gray transverse band (*gray commissure*) connects the opposite crescents, and consists of nerve cells, and of transverse nerve fibres derived from the halves of the cord and the roots of the nerves. The gray part:

In its centre is the shrunken canal of the spinal cord (fig. 125, *g*), which is best seen in the fetus. It reaches the whole length of the medulla, and a cross section of the cord shows it as a round spot. Above, it opens on the floor of the fourth ventricle, and below it is continued into the filum terminale. It is lined by a columnar ciliated epithelium; and is obstructed by a granular material near the upper opening (Clarke). its central canal; lined by epithelium.

The *white piece* of the *commissure* is formed partly by fibres of the anterior column; and partly by fibrils of the anterior roots of the nerves, which here decussate as they cross from the one half to the other. It is best marked opposite the enlargements on the cord, and is least developed in the dorsal region. The white part.

The half of the medulla. In the half of the cord, as in the commissure, gray and white portions exist; the former is elongated from before back, being crescentic in shape as before said, and is quite surrounded by the latter. The half of the cord.

The *gray crescent* (*g*) is semilunar in form, with the horns or cornua of the crescent directed towards the roots of the nerves, and the convexity to the middle line (fig. 125). The crescentic masses in the opposite halves of the cord are united by the gray commissure. The crescent.

The posterior cornu is long and slender (fig. 126, [1]), and reaches near the fissure along the attachment of the posterior nerve-roots. At its extremity, where it is slightly enlarged, it is encased with a rather transparent stratum of small nerve cells, which has been named the *substantia gelatinosa* (fig. 126, [3]). Posterior cornu. Substantia gelatinosa.

The anterior cornu (fig. 126, [2]) is shorter and thicker than the Anterior cornu.

other, and projects towards the anterior roots without reaching the surface. Its end has an irregular or zigzag outline.

Special tracts.

Mr. Clarke describes two special groups of cells, one on the outer and the other on the inner side of the gray crescent, which extend through the cord below the cervical swelling, and with which the roots of the nerves are connected.*

Vesicular column.

The inner group, or the *posterior vesicular column* (fig. 126, [8]), is close behind the transverse commissure ([5]);

Intermediate tract.

whilst the outer group, or the *intermediate tract* ([6]) is placed outside the crescent, about midway from front to back. The first is best marked in the dorsal enlargement, and the last in the upper part of the dorsal region. Above the cervical swelling of the cord only rudiments of those tracts remain; and the cells in a line with the intermediate tract are traversed by the roots of the spinal accessory nerve.

Fig. 126.†

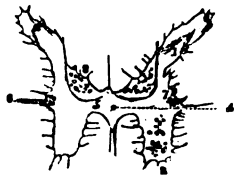

Size and extent.

White substance of the half of the cord.

The *white substance* of the *cord* is composed chiefly of nerve fibres disposed longitudinally in bundles, so as to give passage to intermediate vessels.

Areolar tissue.

A framework of very fine areolar tissue extends through the substance of the spinal cord, supporting the fibres and cells: this is continuous with the pia mater on the surface.

Gray and white substance vary.

Modifications in the *gray* and *white substance*. The white substance exceeds the gray in quantity in the neck and back; but it is less abundant in proportion to the gray matter in the lumbar region.

Crescents alter their shape.

The cornua of the gray crescents decrease in length from above down, especially the posterior, and towards the end of the cord they blend in one indented or cruciform mass.

Deep origin of nerves uncertain.

ORIGIN OF THE NERVES. The deep origin of the spinal nerves is uncertain, like that of the cranial nerves, but the fibrils in each root enter the gray matter of the cord (fig. 125).

Anterior root enters lateral column,

The *anterior root* (*k*) traverses the longitudinal fibres of the antero-lateral column in distinct bundles; and entering the anterior cornu of the gray crescent, it is resolved into three sets of fibres, external, internal, and middle:—

The outer set penetrate into the antero-lateral column.

anterior column of other side,

The inner set pass through the anterior column and across the median fissure to the opposite half of the cord, decussating with like fibres of the opposite side.

* Further researches on the gray substance of the spinal cord. By J. Lockhart Clarke, F.R.S., Philosoph. Trans. of the Royal Society for 1859. Part i.

† A representation of the gray substance in the interior of the spinal cord, near the middle of the dorsal region (Clarke). 1. Posterior cornu (caput cornu, Clarke) of the crescent. 2. Anterior cornu. 3. Casing of the substantia gelatinosa. 4. Central canal of the cord. 5. Transverse commissure. 6. Tractus intermedio-lateralis. 7. Cervix cornu of Clarke, reaching from the anterior points of the substantia gelatinosa to the level of the canal. 8. Posterior vesicular column.

The middle set enter the substance of the crescent, and are lost in it and the cells of the intermediate tract. and the crescent.

The *posterior root* (*j*) pierces chiefly the posterior column of the cord, and enters the posterior cornu of the crescent: but a few fibres penetrate by the lateral fissure. It terminates in two bundles of fibres. Posterior root

One bundle courses round the outer side of the vesicular column, some fibres enclosing, and others entering it; and a few fibrils escape into the posterior column of the cord, becoming longitudinal. joins vesicular and posterior column,

The second bundle is prolonged into the crescent and the intermediate tract, as well as into the transverse commissure behind the central canal of the cord. gray commissure, and crescent.

INTRASPINAL VESSELS (fig. 127). Arteries supply the cord and its membranes, and the bodies of the vertebræ. The veins form a remarkable plexus within the canal, but this will not be seen unless the veins have been specially injected. Vessels of the spinal canal.

Fig. 127.*

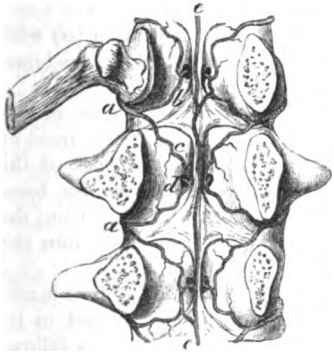

Fig. 128.†

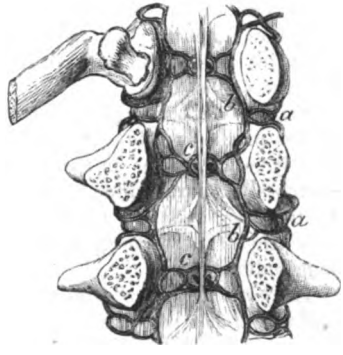

The *intraspinal arteries* (*a*) are derived from the vessels along the sides and front of the spinal column, viz. from the vertebral and ascending cervical in the neck, from the intercostal in the Back, and from the lumbar and lateral sacral below. They are distributed after the following plan:— Source of the intraspinal arteries.

As each artery enters the spinal canal by the intervertebral foramen, it divides into two branches, upper and lower. From the point of division the branches are directed, one (*b*) upwards and the other (*c*) downwards, behind the bodies of the two contiguous vertebræ, and join in anastomotic loops with an offset of the intra- Distribution to the vertebræ and the cord

* Intra-spinal arteries in the loins (Museum of University College, London). *a*. Branch of a lumbar artery. *b*. Ascending, and *c*, its descending offset. *d*. Offset to the body of the vertebra on each side. *e*. Central artery formed by offsets from the lateral loops.

† Intra-spinal veins in the loins. *a*. Branch to join a lumbar vein. *b*. Anterior longitudinal vein, one on each side. *c*. Veins from the bodies of the vertebræ.

by loops; spinal artery above and below. And from the loops offsets (*d*) are furnished to the periosteum and the bodies of the vertebræ. Anastomotic twigs connect the arches across the vertebræ.

The intraspinal vessels produce also a central longitudinal artery (*e*), like that on the front of the spinal cord, which lies on the bodies of the vertebræ, and is reinforced at intervals by offsets from the loops.

and a central vessel.

Intraspinal veins are large.

The *intraspinal veins* (fig. 128) consist of two anterior longitudinal vessels, which extend the whole length of the spinal canal; of veins inside the bodies of the vertebræ; and of a plexus of veins beneath the neural arches.

Anterior longitudinal are on bodies of vertebræ.

The *anterior longitudinal* veins (*a*) are close to the bodies of the vertebræ, one on each side of the posterior common ligament; and they are irregular in outline, owing to certain constrictions near the intervertebral foramina. They receive opposite the body of each vertebra the veins (*c*) from that bone; and through the intervertebral foramina they have branches of communication (*a*) with the veins outside the spine in the neck, the dorsal region, the loins, and the pelvis.

Veins of the vertebræ.

Veins of the bodies of the vertebræ. Within the channels in the bodies of the vertebræ are large veins, which join on the front of the bone with veins in that situation. Towards the back of the vertebra they are united in an arch, from which two trunks issue by the large apertures on the posterior surface. Escaped from the bone, the trunks diverge to the right and left, and open into the longitudinal veins.

Posterior spinal veins are in contact with arches.

The *posterior spinal veins* form a plexus between the dura mater and the arches of the vertebræ. A large vein may be said to lie on each side of the middle line, which joins freely with its fellow, and with the anterior longitudinal vein by lateral branches. Offsets from these vessels are directed through the intervertebral foramina, to end in the veins (*a*) at the roots of the transverse processes.

CHAPTER VII.

DISSECTION OF THE PERINÆUM.

SECTION I.

PERINÆUM OF THE MALE.

Directions. The perinæum may be allotted with greatest advantage to the dissector of the abdomen; and its examination should be made first, as the distinctness of many of the parts is destroyed soon after death. Before the body is placed in the position suited for the dissection, the student may practise passing the catheter along the urethra. Before the dissection pass catheter.

Position of the body. Whilst the body lies on the Back it is to be drawn to the end of the dissecting table, till the buttocks project slightly over the edge; and a moderately-sized block is to be placed beneath the pelvis, to raise the perinæum to a convenient height. The legs are to be raised and kept out of the way by the following means:—After the knees have been bent, and the thighs bent upon the trunk, the limbs are to be fastened with a cord in their raised position. For this purpose make one or two turns of cord round one bent knee (say the right); carry the cord beneath the table, and, encircling the opposite limb in the same manner, fasten it finally round the right knee. When the position has been arranged, let the student raise the scrotum, and place a small piece of cotton wool or tow within the anus, but let him avoid distending the rectum. Place the body in position, and fasten upwards the legs.

Superficial limits and marking. The perinæal space in the male is limited, on the surface of the body, by the scrotum in front, and by the thighs and buttocks on the sides and behind. The surface, limits.

This region is of a dark colour and is covered with hairs. In the middle line is the aperture of the anus, which is posterior to a line extended from the anterior part of the one ischial tuberosity to the other. In front of the anus the surface is slightly convex over the urethra, and presents a longitudinal prominent line or *raphé*, which divides the space into two halves. Between the anus and the tuberosity of the hip bone the surface is somewhat depressed over the hollow of the subjacent ischio-rectal fossa, especially in emaciated bodies. The anus, the raphé, hollow on side of anus,

The margin of the anal aperture possesses numerous converging

and folds and veins around that opening.

folds, but these are more or less obliterated by the position of the body and the distension of the rectum; and projecting oftentimes through and around the opening are some dilated veins (hæmorrhoids).

Bounding parts same as those of outlet of pelvis.

Deep boundaries. The deep boundaries of the perinæal space will be ascertained, in the progress of the dissection, to correspond with the inferior aperture or the outlet of the pelvis. The limits may be seen on a dry or prepared pelvis, on which the ligaments remain entire; and the student should trace on the body the individual boundaries with his finger. In front is the arch of the pubes; and at the posterior part is the tip of the coccyx, with the great gluteal muscles. On each side in front is the portion of the innominate bone which forms the pubic arch, viz. from the pubes to the ischial tuberosity; and still further back is the great sacro-sciatic ligament extending from the tuber ischii to the tip of the coccyx. This region sinks into the outlet of the pelvis as far as the recto-vesical fascia, which forms its floor.

Form of the space, and measurements.

Form and *size.* The interval included within the boundaries above said has the form of a lozenge, and measures about four inches from before backwards, and three inches between the ischial tuberosities.

Depth of the space.

Depth. The depth of the perinæum from the surface to the floor may be said to be generally about three inches at the anus, but this measurement varies in different bodies; and it amounts to about an inch near the pubes.

A line between the tuberosities divides it into two.

Division. A line from the front of the tuberosity of one side to the corresponding point on the other, will divide the perinæal space into two triangular parts. The anterior half (urethral) contains the penis and the urethra, with their muscles, and vessels and nerves. The posterior half (rectal) is occupied by the lower end of the large intestine, with its muscles, &c.

POSTERIOR HALF OF THE SPACE.

Contents and general position, of anal half.

This portion of the perinæal space contains the lower end of the rectum, surrounded by its elevator muscles and the muscles acting on the anus. The gut does not occupy however the whole of the interval between the pelvic bones; for on each side is a space, the ischio-rectal fossa, in which is contained much loose fat, with the vessels and nerves for the supply of the end of the gut.

Dissection of sphincter,

Dissection (fig. 129). The skin is to be raised from this part of the perinæum by the employment of the following cuts:—One is to be made across the perinæum at the front of the anus, and is to be extended rather beyond the ischial tuberosity on each side. A second is to be carried a little behind the tip of the coccyx in the same direction, and for the same distance. The two transverse cuts are to be connected by carrying the knife along the mid-line, and around the anus. The flaps of skin thus marked out, are to be raised and thrown outwards from the middle line: in detaching the skin from the margin of the anus, the superficial subcutaneous

sphincter muscles may be injured without care, for they are close to the skin, without the intervention of fat. The dissector should trace the external sphincter to the coccyx, and forwards for a short distance beneath the skin; and define a fleshy slip at each side in front and behind to the subcutaneous fatty layer. and subcutaneous muscle.

The next step is to bring into view the ischio-rectal hollow between the side of the rectum and the tuberosity of the hip bone. On the left side the fat is to be cleaned out of it without reference to the vessels and nerves, but on the opposite side a special dissection is to be made of them. To take out the fat from the left fossa, begin at the outer margin of the sphincter ani, and proceed forwards and backwards. In front the dissection should not extend farther than the anus, whilst behind it should lay bare the margin of the gluteus maximus. On the inner side of the hollow the levator ani (sometimes very pale) is to be dissected. On the outer boundary the pudic vessels and nerve should be denuded: they lie in a canal formed by fascia, and at some distance from the surface. Difference in cleaning the ischio-rectal fossæ. Dissection of left ischio-rectal fossa.

On the right side it is not necessary to clean the muscular fibres, when following the vessels and nerves. If the student begins at the outer border of the sphincter, he will find the inferior hæmorrhoidal vessels and nerve, which he may trace outwards to the pudic trunks: some of the branches, which join the superficial perinæal and inferior pudendal nerves, are to be followed forwards. In the posterior angle of the space seek a small offset of the fourth sacral nerve; and external to it, one or more branches of the sciatic nerve and vessels turning round the border of the gluteus. Near the front of the fossa is a superficial perinæal artery with nerve (of the pudic); and the last, after communicating with the hæmorrhoidal nerve, leaves the fossa. A second perinæal nerve with a deeper position may be found at the front of the hollow. On right side, seek vessels and nerves.

The ISCHIO-RECTAL FOSSA (fig. 229) is the space intervening between the rectum and the ischial part of the innominate bone. It is a subcutaneous and somewhat conical interval, which is larger behind than before, and diminishes in width as it sinks inside the hip bone. Its width is about one inch at the surface; and its depth about two inches at the outer side. It is filled by a soft granular fat. Situation of fossa. Form. Dimensions.

The inner or longest side of the space is very oblique, and is bounded by the levator ani (D), together with the coccygeus muscle posteriorly; but the outer side is vertical, and is formed by the obturator muscle and the fascia covering it. In front it is limited by the triangular ligament (to be afterwards seen); and behind are the great sacro-sciatic ligament, and the largest gluteal muscle. Towards the surface it is covered by the teguments, and is overlaid in part by the gluteus E and the sphincter externus A. Boundaries.

Position of vessels. Along the outer wall lie the pudic vessels and nerve (*a*), which are contained in a tube of fascia; opposite the ischial tuberosity, they are situate an inch and a half from the surface, but towards the front of the space they approach to about half an inch from the edge of the pubic arch. Crossing the centre Pudic vessels on the outer wall,

and nerves in the space.

of the hollow are the inferior hæmorrhoidal vessels and nerve (*b*), —branches of the pudic. At the anterior part, for a short distance, are two superficial perinæal nerves (2) (of the pudic); and at the posterior part is a small branch of the fourth sacral nerve (3), with cutaneous offsets of the sciatic vessels (*c*) and nerve (4) bending round the gluteus.

First cut in lithotomy enters this space.

Into this space the surgeon sinks his knife in the first incisions in the lateral operation of lithotomy; and as he carries it from

Fig. 129.*

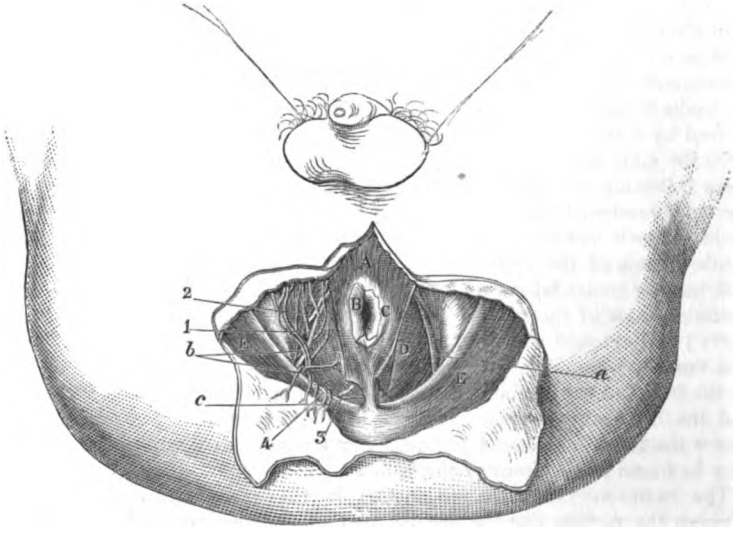

before backwards, he will divide the superficial hæmorrhoidal vessels and nerve.

Muscles of rectum.

MUSCLES. Connected with the lower end of the rectum are four muscles, viz. a fine cuticular muscle, and two sphincters (external and internal) with the levator ani.

Corrugator cutis.

Attachments.

Corrugator cutis ani † (fig. 129, B). This thin subcutaneous layer of involuntary muscle surrounds the anus with radiating fibres. Externally it blends with the subdermic tissue outside the internal sphincter; and internally it enters the anus and ends in the submucous tissue within the sphincter.

* A view of the dissection of the rectal half of the perinæum (Illustrations of Dissections). *Muscles:* A. External sphincter. B. Corrugator cutis, only part left. C. Internal sphincter. D. Levator ani. E. Gluteus maximus. *Arteries: a.* Trunk of the pudic artery. *b.* Inferior hæmorrhoidal. *c.* Branches of the sciatic. *Nerves:* 1. Inferior hæmorrhoidal. 2. Superficial perinæal. 3. Perinæal branch of the fourth sacral. 4. Small sciatic.

† Illustrations of Dissections, p. 243. Lond. 1865.

Action. By the contraction of the fibres the skin is raised into ridges radiating from the anus, such as may be seen when that aperture is firmly closed. Use.

The EXTERNAL SPHINCTER (fig. 129, A) (sphincter ani externus) is a flat, thin, orbicular muscle, which surrounds the lower end of the rectum. The fibres form ellipses around a central aperture, as in other orbicular muscles. It *arises* posteriorly by a fibrous band from the back of the coccyx near the tip, and by fleshy fibres on each side from the subcutaneous fatty layer. Its fibres pass forwards to the anus, where they separate to encircle that aperture; and are *inserted* in front into the central point of the perinæum, and into the superficial fascia by a fleshy slip on each side. External sphincter. Origin. Insertion.

The sphincter is close beneath the skin, and conceals partly the levator ani. The outer border projects over the ischio-rectal fossa, and the inner is contiguous to the internal sphincter. Connections.

Action. The muscle gathers into a roll the skin around the anus, and occludes the anal aperture: by its contraction it makes tense the central point of the perinæum. Use:

Commonly the fibres are in a state of involuntary slight contraction, but they may be firmly contracted under the influence of the will. usual state, unusual.

The INTERNAL SPHINCTER (fig. 129, C sphincter ani internus) is situate around the extremity of the intestine, internal to the preceding muscle, and its edge will be seen by removing the corrugator and the mucous membrane. The fibres of the muscle are pale, fine in texture, quite separate from the surrounding external sphincter, and encircle the lower part of the rectum in the form of a ring about half an inch in depth. The muscle is a thickened band of the involuntary circular fibres of the large intestine, and is not attached to the bone. Internal sphincter a pale band, is part of fibres of intestine.

Action. This sphincter assists the external in closing the anus: and its contraction is altogether involuntary. Use.

The LEVATOR ANI muscle (fig. 129, D) can be seen only in part; and the external sphincter may be detached from the coccyx, in order that its insertion may be more apparent. The muscle descends from its origin at the inner aspect of the hip bone, and is *inserted* along the middle line from the coccyx to the central point of the perinæum:—the most posterior fibres are attached to the side of the coccyx; and between that bone and the rectum the muscles of opposite sides are united in a median tendinous line. The middle fibres are blended with the side of the intestine (rectum). And the anterior are joined with the opposite muscle, in front of the rectum, in the central point of the perinæum. Insertion of levator ani into coccyx and tendon in front of it; into rectum, and the centre of the perinæum.

This muscle bounds the ischio-rectal fossa on the inner side; and unites with its fellow to form a fleshy layer, convex downwards, through which the rectum is transmitted. Deeper than the muscle is the recto-vesical fascia. Along the hinder border is placed the coccygeus. Connections.

Action. Its action on the rectum is to elevate and invert the lower end of the gut after this has been protruded and everted in the passage of the feces. Use on rectum,

on urethra. With the description of the muscle in the pelvis its action on the urethra will be referred to (p. 548).

Arteries of the space. ARTERIES (fig. 129). The pudic artery, with its inferior hæmorrhoidal branch, and other small offsets of it and the sciatic, are now visible.

Pudic artery. The *pudic artery* (*a*) is derived from the internal iliac in the pelvis (p. 564), and ascending to the genital organs, distributes offsets to

Course. the perinæum; one portion will be laid bare in the hinder, and the other in the anterior half of the perinæum.

Posterior part in fossa. As now seen, the vessel enters the posterior part of the ischio-

Depth and connections. rectal fossa, and courses forwards along the outer wall at the depth of one inch and a half behind, but of only half an inch in front. It is contained in an aponeurotic sheath which attaches it to the obturator fascia. The usual companion veins lie by its side; and two nerves accompany it, viz. the trunk of the pudic, and the perinæal

Offsets. branch of the same nerve which is nearer the surface. Its offsets in the posterior half of its course are the following:—

Inferior hæmorrhoidal. The *inferior hæmorrhoidal branch* (*b*) arises internal to the ischial tuberosity; it sends offsets inwards across the ischio-rectal fossa to the teguments, and the sphincter and levator ani muscles. On the rectum it anastomoses with the upper hæmorrhoidal branch, and with the artery of the opposite side. In a well injected body cutaneous branches may be seen to run forwards to the anterior part of the perinæum, and to communicate with the superficial perinæal branch.

Muscular offsets. Small *muscular branches* cross the front of the ischio-rectal fossa, and supply the anterior part of the levator ani muscle.

Branches of the sciatic. The *branches of the sciatic artery* (*c*) appear on the inner aspect of the gluteus maximus at the back of the fossa; some end in that muscle, and others are continued round its border to the fat.

Veins. *Veins* accompany the different arteries, and have a like course and ramification: the pudic end in the internal iliac (p. 565).

Nerves. NERVES (fig. 129). The nerves to be learned in this part of the perinæum are, the trunk of the pudic and its inferior hæmorrhoidal and perinæal branches; an offset of the fourth sacral; and some branches of the small sciatic.

Pudic nerve. The *pudic nerve* comes from the sacral plexus, and accompanies

Course and connections. the artery to the genitals. In the anal half of the perinæum it is placed deeper than the artery, and furnishes the two subjoined branches.

Inferior hæmorrhoidal. The *inferior hæmorrhoidal branch* (1) crosses the ischio-rectal fossa, and reaches the margin of the anus, where it terminates in offsets to the integument and the sphincter muscle. Other cutaneous off-

Termination. sets of the nerve turn forwards over the fossa, and communicate with one of the superficial perinæal nerves, and with the inferior pudendal (of the small sciatic) on the margin of the thigh.

Perinæal branch: The *perinæal branch* arises about half way along the fossa, and becomes superficial to the blood-vessels. It is larger in size than the continuation of the nerve to the penis, and divides into cutaneous, muscular, and genital offsets. Its two cutaneous offsets (super-

ficial perinæal) may be seen on the right side, where they lie for a short distance in the ischio-rectal fossa. offsets to the teguments.

The *hæmorrhoidal branch* of the *fourth sacral nerve* (3) reaches the ischio-rectal fossa by piercing the fibres of the levator ani. Appearing in the posterior part of the fossa, near the coccyx, the nerve ends by supplying the external sphincter, and the integuments behind the anus. Branch of sacral nerve supplies sphincter and skin.

One or two *cutaneous branches* of the *small sciatic nerve* (4) turn round the lower border of the gluteus, in their course to the teguments on its surface. Offsets of small sciatic.

ANTERIOR HALF OF THE PERINÆAL SPACE.

In the anterior part of the perinæal space are lodged the crura of the penis, and the tube of the urethra as it courses from the interior of the pelvis to the surface of the body. Placed about midway between the bones, the urethra is supported by the triangular ligament of the perinæum, and by its union with the penis. Urethral half. Contents and general position of parts.

Muscles are collected around the urethra to aid in the expulsion of the contents of that tube: some of these are superficial to, and some within the triangular ligament.

The vessels and nerve lie along the outer side, as in the posterior half, and send inwards offsets.

Dissection (fig. 130). To raise the skin from the anterior half of the perinæum, a transverse cut is to be made at the back of the scrotum, and is to be continued for a short distance (two inches) on each thigh. A second incision along the middle line will allow the flaps of skin to be reflected outwards. After the removal of the skin the subcutaneous fat (superficial fascia) which covers the front of the perinæal space, is to be blown up by means of a pipe introduced beneath it posteriorly. Each side is to be inflated to demonstrate a partition along the middle line, and a septum between the perinæal space and the thigh which prevents the air passing to the limb. Incisions to raise the skin. Blow up superficial fascia, and reflect it.

The student is next to cut through the superficial fascia on the left side from the scrotum to the ischio-rectal fossa; and after reflecting it, and removing loose fatty tissue, its line of attachment to the bones externally, and to the triangular ligament posteriorly, will be brought into view. The septum along the middle line should be also defined. To show more completely the attachment of this subcutaneous layer to the pubic arch between the perinæal space and the thigh, it will be necessary to take away from the left limb the fat on the fascia lata, external to the line of the bone. Define partition between thigh and perinæal space.

In the fat of the thigh on the right side the student should seek the inferior pudendal nerve, which pierces the fascia lata one inch anterior to the tuber ischii, and about the same distance from the margin of the pubic arch; and should trace its junction in the fat with the inferior hæmorrhoidal nerve. Afterwards the nerve is to be followed forwards to where it enters beneath the superficial fascia in the middle line. On right side seek inferior pudend nerve.

Superficial fascia: The *subcutaneous fatty layer* or the *superficial fascia* of the anterior half of the perinæum is continuous with that of the adjoining regions; and its depth, and the quantity of fat in it, will vary with the condition of the body. It resembles the corresponding stratum of the groin and upper part of the thigh, in consisting of two different portions.

its thickness varies.

Superficial and

One, a subcutaneous fatty part, continuous with that of the rest of the body, which loses its fat towards the scrotum, and possesses there involuntary muscular fibres.

The other deeper, but more membranous part, is of limited extent,

Fig. 130.*

deep part: and is connected with the firm subjacent structures. Externally it is fixed to the pubic arch of the hip-bone, outside the line of the crus penis and its muscle, extending as low as the ischial tuberosity. Posteriorly the stratum bends down to join the triangular ligament of the urethra; but in front it is unattached, and is continued to the scrotum and penis. By means of similar connections of the membrane on both sides, a space is enclosed over the anterior half of the perinæum. From its under surface a septum dips downwards in the middle line, and divides posteriorly the subjacent space into two; but anteriorly this partition is less perfect, or may disappear.

latter forms a pouch, open in front; this divided by a septum.

* Superficial dissection of the anterior half of the perinæum (Illustrations of Dissections). *Muscles:* A. Ejaculator urinæ. B. Erector penis. C. Transversalis perinæi. D. Levator ani. E. Gluteus maximus. G. Crus penis. H. Urethra. *Arteries:* *a*. Transverse perinæal. *b*. Superficial perinæal. *c*. Branch of sciatic. *Nerves:* 1. Inferior hæmorrhoidal. 2 and 3. Superficial perinæal. 4. Inferior pudendal.

Air blown beneath the fascia passes forwards to the scrotum ; and this direction is given to it by the deep connections of that membrane with parts around. Should urine be effused beneath the superficial fascia, the fluid will necessarily be directed forwards, like the air, through the scrotum to the penis and the front of the abdomen. Course of air and effused urine.

Dissection. The superficial vessels and nerves are to be dissected on the right side of the perinæum, by cutting through the superficial fascia in the same manner as on the left side. The long slender artery then visible is the superficial perinæal, which gives a transverse branch near its commencement. Two superficial perinæal nerves accompany the artery ; and the inferior pudendal nerve is to be traced forwards to the scrotum. Communications are to be sought between these nerves anteriorly, and between one of the perinæal and the inferior hæmorrhoidal posteriorly ; and all the nerves are to be followed backwards. Dissection of nerves and vessels on right side.

ARTERIES (fig. 130). The superficial and transverse perinæal arteries beneath the fascia are branches of the pudic, and are two or three in number. Superficial vessels of pudic.

The *superficial perinæal* branch (fig. 130, *b*), arising at the fore part of the ischio-rectal fossa, runs over or under the transverse muscle, and beneath the superficial fascia to the back of the scrotum, where it ends in flexuous branches. As the vessel lies internal to the pubic arch, it supplies offsets to the muscles beneath ; and in front it anastomoses with the external or superficial pudic branches of the femoral artery. Sometimes there is a second perinæal branch. Superficial perinæal ends in scrotum, and supplies muscles.

The *transverse artery* of the perinæum (fig. 130, *a*) arises from the preceding, and is directed transversely to the middle of the perinæal space, where it is distributed to the integuments and the muscles between the urethra and the rectum. It anastomoses with the one of the opposite side. Transverse artery.

Branches of *veins* accompany the arteries, and open into the trunk of the pudic vein : those with the superficial perinæal artery are plexiform at the scrotum. Veins with the arteries.

NERVES (fig. 130). There are three cutaneous nerves of the scrotum on each side, viz. inferior pudendal of the small sciatic, and two superficial perinæal branches of the pudic nerve. Cutaneous nerves of scrotum.

The *superficial perinæal nerves*, two in number, are named anterior and posterior from their relative position : both arise in the ischio-rectal fossa from the perinæal branch of the pudic nerve (p. 422). Two superficial perinæal.

The *posterior branch* (2) is continued forwards, beneath the superficial fascia, with the artery of the same name to the back of the scrotum. Whilst in the fossa the nerve gives inwards an offset to the integuments in front of the anus ; and this communicates with the inferior hæmorrhoidal nerve. Posterior crosses fossa to the scrotum,

The *anterior branch* (3) passes under the transverse muscle, and accompanies the other to the scrotum. Muscular offsets are furnished by it to the levator ani and the other superficial muscles. and anterior has same course as posterior ;

The superficial perinæal branches communicate with one another,

distributed to scrotum and penis.

and the posterior is joined by the inferior pudendal nerve. At the scrotum they are distributed by long slender filaments, which reach as far as the under surface of the penis. In the female these nerves supply the labia pudendi.

Muscular branches;

Other *muscular branches* of the pudic will be afterwards examined (p. 431).

Inferior pudendal nerve

The *inferior pudendal nerve* (4) is a branch of the small sciatic. It pierces the fascia lata about one inch in front of the ischial tuberosity, and enters beneath the superficial fascia of the perinæum,

ends in scrotum.

to end in the outer and fore parts of the scrotum. Communications take place between this nerve, the inferior hæmorrhoidal, and the posterior of the two superficial perinæal branches. In the female the inferior pudendal nerve is distributed to the labium.

Dissection of muscles of the urethra and penis.

Dissection. For the display of the muscles, the fatty layer, as well as the vessels and nerves of the left side, must be taken away from the anterior half of the perinæal space. Afterwards a thin subjacent aponeurotic layer is to be removed from the muscles. Along the middle line lies the ejaculator urinæ; and in cleaning it the student is to follow two fasciculi of fibres from it on the same side,—one in front, the other behind. On the outer edge of the space is the erector penis. And behind, passing obliquely between the other two, is the transverse muscle.

Of nerves.

The student should seek, on the right side, the branches of the two superficial perinæal nerves to the underlying muscles; and beneath the transversalis, an offset of the perinæal branch which supplies the deep muscles and the urethra.

Three muscles over triangular ligament.

MUSCLES (fig. 130). Superficial to the triangular ligament in the anterior half of the perinæal space, are three muscles, viz. the erector penis, the ejaculator urinæ, and the transversalis perinæi. Other muscles of the urethra are contained between the layers of the triangular ligament, and will be subsequently seen.

Central point,

Central point of the perinæum. Between the urethra and the rectum is a white fibrous spot, to which this term has been applied. It occupies the middle line, half an inch in front of the anus. In

where muscles join.

it the muscles acting on the rectum and the urethra are united; and it serves as a common point of support to the space.

Erector penis.

The ERECTOR PENIS (fig. 130, B) is the most external of the three muscles, and is narrower at each end than in the middle. It covers

Origin.

the crus penis; and its fibres *arise* from the ischial tuberosity farther back than the attachment of the penis, and from the bone

Insertion.

on each side of the crus. Superiorly the muscle is *inserted* into the inner and outer surfaces of the crus penis. It rests on the root of the penis and the bone.

Use.

Action. The muscle compresses the crus penis against the subjacent bone, and retards the escape of the blood from that organ by the veins: in that way it will contribute to the continuance of distention.

Ejaculator urinæ.

The EJACULATOR URINÆ muscle (fig. 130, A) lies on the urethra. The muscles of opposite sides unite by a median tendon along the middle line and in the central point of the perinæum (origin). The

fibres are directed outwards, curving around the convexity of the urethra, and give rise to a thin muscle, which has the following *insertion*:—The most posterior fibres are lost on the front of the triangular ligament. The anterior fibres, which are the longest and best marked, are *inserted* into the penis on its outer aspect, before the erector; and, according to Kobelt,* they send a tendinous expansion over the dorsal vessels of the penis. Whilst the middle or intervening fibres turn round the urethra, surrounding it for two inches, and join their fellows by a tendon.

Origin at middle line.

Insertion by three parts.

The ejaculator muscle covers the bulb and the urethra for three inches in front of the triangular ligament.† If the muscle be cut through on the right side, and turned off the urethra, the junction with its fellow above that tube will be apparent.

Surrounds the urethra.

Action. The two halves, acting as one muscle, can diminish the urethra, and eject forcibly its contents. During the flow of fluid in micturition the fibres are relaxed, but they come into use at the end of the process, when the passage has to be cleared. The action is involuntary in the emission of the semen.

Use,

voluntary and involuntary.

The TRANSVERSALIS PERINÆI (fig. 130, °) is a small thin muscle, which lies across the perinæum opposite the base of the triangular ligament. *Arising* from the inner surface of the pubic arch near the ischial tuberosity, it is inserted into the central point of the perinæum with the muscle of the opposite side, and with the sphincter ani and the ejaculator urinæ. Behind this muscle the superficial fascia bends down to join the triangular ligament.

Transversalis perinæi.

Origin.

Ends in central point.

Sometimes there is a second small fleshy slip, anterior to the transversalis, which has been named *transversalis alter*; this throws itself into the ejaculator muscle.

Accessory transversalis.

Action. From the direction of the fibres the muscle will draw backwards the central point of the perinæum, and help to fix it preparatory to the contraction of the ejaculator.

Use.

The three muscles above described, when separated from each other by the dissection, limit a triangular space, of which the ejaculator urinæ forms the inner boundary, the erector penis the outer side, and the transversalis perinæi muscle the base. In the area of this interval is the triangular ligament of the urethra, with the superficial perinæal vessels and nerves. Should the knife enter the posterior part of this space during the deeper incisions in the lateral operation of lithotomy, it will divide the transverse muscle and artery, and probably the superficial perinæal vessels and nerves.

A triangular space between the three muscles:

the knife may enter in lithotomy.

Dissection (fig. 131). For the display of the triangular ligament, the muscles and the crus penis, which are superficial to it, are to

Dissection of triangular ligament.

* Die Männlichen und Weiblichen Wollust-Organe, von G. L. Kobelt, 1844.

† Some of the deeper fibres which immediately surround the bulb, have been described as a separate stratum by Kobelt. These are separated from the superficial layer by thin areolar tissue, and join the corresponding part of the other muscle by a small tendon above the urethra. The name *compressor hemisphærium bulbi* has been proposed for it by that anatomist.

On the left side.

be detached in the following way :—On the left side the ejaculator urinæ is to be removed completely from the front of the ligament, and the erector muscle from the crus of the penis. Next, the crus penis is to be detached from the bone ; but this must be done with care so as not to cut the triangular ligament nor to injure, near the pubes, the terminal branches of the pudic artery and nerve to the penis.

On the right side.

On the right side the dissector should trace out beneath the transversalis the offsets of the perinæal nerve to the deep muscles and the urethra, with the vessels accompanying them.

Fig. 131.*

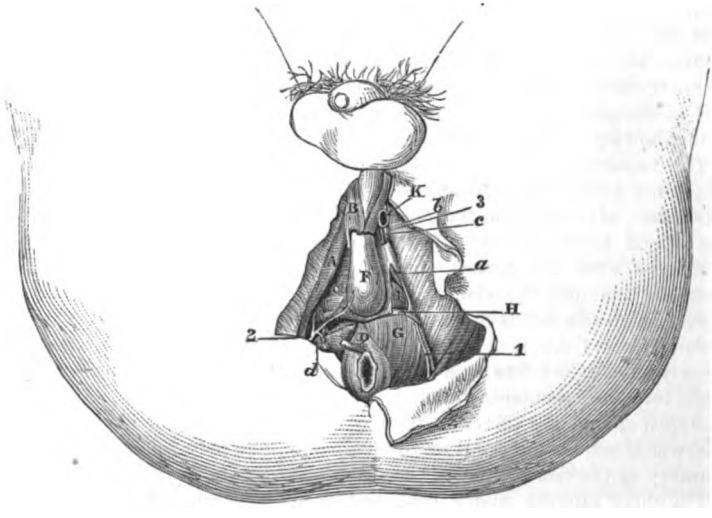

Triangular ligament of urethra.

The TRIANGULAR LIGAMENT OF THE URETHRA (fig. 131, C perinæal aponeurosis) occupies the anterior part of the pubic arch, and supports the urethral canal. The ligament is triangular in form, with its base below ; and it is about one inch and a half in depth.

Extent and form.

Attachments.

On each side it is fixed to the pubic arch beneath the crus penis. Its apex is connected with the symphysis pubis. Its base is turned towards the rectum, and is partly attached and partly free ;—in the middle line it is united with the central point of the perinæum ; whilst laterally it is free and sloped towards the bone, so that it is less deep at the centre than at the sides : connected with the lower

* Deep dissection of the perinæum (Illustrations of Dissections). *Muscles :* A. Erector penis. B. Ejaculator urinæ, cut. C. Triangular ligament. D. External sphinctor. F. Bulbous part of the urethra. G. Levator ani. H. Deep transverse. I. Constrictor urethræ. K. Crus penis, cut. *Arteries :* *a*. Pudic, in the triangular ligament. *b*. Dorsal of penis. *c*. Cavernous. *d*. Deep muscular and urethral branch. *Nerves :* 1. Pudic trunk. 2. Deep perinæal or muscular branch. 3. Dorsal of the penis.

border is a thin fascia which covers the surface of the levator ani muscle in the ischio-rectal fossa. Superficial to it are the muscles in the anterior half of the perinæal space; and the superficial fascia is united to it near the lower border. Parts over it.

The ligament is composed of two layers of membrane (anterior and posterior) which are united below. The posterior layer is derived from the recto-vesical fascia. The anterior is a separate membrane, formed chiefly of transverse fibres, but it is so thin as to allow the vessels and the muscular fibres to be seen through it. Consists of strata.

Perforating the fore part of the ligament, about one inch below the symphysis pubis, is the canal of the urethra, F; but the margin of the opening giving passage to that tube is blended with the tissue of the corpus spongiosum urethræ. About midway between the preceding opening and the symphysis pubis is the aperture for the dorsal vein of the penis; and external to this, near the bone on each side, the terminal parts of the pudic artery and nerve to the penis (*b* and 3) perforate the ligament by separate apertures. Apertures in it for urethra, for dorsal vein, and vessels and nerves.

Between the layers of the ligament are contained the membranous part of the urethra, with its muscles, vessels, and glands; and the bloodvessels and nerves of the penis. Between layers.

Dissection. The muscles between the layers of the ligament will be reached by cutting through with care, on the left side, the superficial stratum near its attachment to the bone, and raising and turning inwards that piece of membrane. By a little cautious dissection, and the removal of some veins, the following objects will come into view with the undermentioned position:— Dissection.

Parts between the layers of the ligament. Near the base is a narrow transverse muscle, H, which is directed to the bulb of the urethra. Higher up, and crossing inwards from behind the pubic arch, is the fasciculus of fibres of the constrictor urethræ muscle, I, which surrounds the membranous part of the urethra. And below the urethra are the glands of Cowper. Beneath the bone are the pudic vessels (*a*) and nerve, the former giving its branch to the bulb, and the latter being deeper in position; and below the pubes is the subpubic ligament. Deeper than all, the student may see the posterior layer of the ligament, continuous with the recto-vesical fascia which separates the perinæum from the pelvic cavity. Things in the triangular ligament.

MUSCLES. The two muscles connected with the membranous part of the urethra, are, deep transverse, and constrictor of the urethral passage. Muscles of urethra.

The DEEP TRANSVERSE MUSCLE (fig. 131, H, elevator urethræ, Santorini) is a thin flat band on a level with the base of the triangular ligament. It *arises* externally from the pubic arch of the innominate bone, and is directed below the tip of the bulb and the membranous part of the urethra to the middle line, where it joins the muscle of the opposite side, and is *inserted* into the central point of the perinæum. Deep transverse. Origin. Termination.

The muscle conceals Cowper's gland, and is frequently placed over the artery of the bulb. The transverse muscle is not always separate from the following. Connections.

Use.

Action. Like the superficial muscle it will fix the central point of the perinæum.

Constrictor of urethral passage.

The CONSTRICTOR MUSCLE (fig. 131, [1], constrictor isthmi urethralis) encloses the membranous part of the urethra, and consists of transverse fibres above and below that tube.

Transverse part arises from pubic arch,

The muscle *arises* by aponeurotic fibres from the pubic arch above the preceding, and from the posterior layer of the triangular ligament, but this attachment is not evident unless it has been dissected from behind. The fibres pass inwards, and separate near the urethra

and ends in middle line.

into two layers (fig. 132), of which one (*c*) passes over, the other (*d*) under that canal; in the middle line they unite (sometimes by tendon) with the like parts of the muscle of the opposite side.

Like a sphincter.

Fig. 132.*

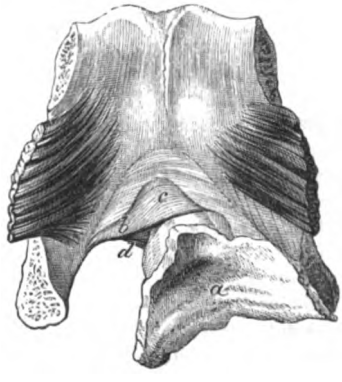

It may be considered a single muscle extending across the perinæum from one lateral attachment to the other, and enclosing the tube of the urethra, like the sphincter ani encircles the rectum.

Use on urethra

Action. The muscles of both sides act as a single sphincter in diminishing the membranous part of the urethra, and ejecting the contents of the tube. Like the ejaculator, they are relaxed whilst the urine is passing, but the two contract forcibly in expelling the last of that fluid.

in micturition.

Circular fibres of urethra,

Involuntary circular fibres within the constrictor muscle surround the urethra from the bulb to the prostate, and form a layer about $\frac{1}{30}$th of an inch thick; they are not fixed to bone, and are continuous behind with the circular fibres of the prostate. This layer

from the prostate to bulb.

is a portion of the large involuntary muscle, of which the prostate is chief part, surrounding the beginning of the urethra.†

Use.

Action. This involuntary layer assists in moving forwards the urine and the semen.

Cowper's glands.

The *glands of Cowper* will be found by cutting through the transverse muscle. They are situate below the membranous part of the urethra, one on each side of the middle line, and close behind the

Situation, size, and structure.

bulb. Each gland is about the size of a pea, and is made up of lobules; and the lobules are composed of small vesicles, which are lined by flattened epithelium.

* The symphysis pubis seen from behind with part of the urinary bladder and the prostate, and with the tube of the urethra surrounded by the constrictor muscle (Santorini). *a.* Bladder cut open: the swelling of the prostate surrounds it in front. *b.* Constrictor urethræ:—*c.* Part of the muscle above, and *d*, part underneath the urethra.

† See a Paper on the Arrangement of the Muscular Fibres of the Urethra, in vol. xxxix. 1856, of the Trans. of the Roy. Med. Chir. Society.

Connected with each is a minute duct, nearly an inch in length, which perforates obliquely the wall of the urethra (corpus spongiosum), and opens into the urethral canal about half an inch in front of the triangular ligament. Its aperture in the ordinary state does not admit a bristle. In the wall of the duct are unstriated muscular fibres; and the interior is lined by a columnar epithelium. The nature of the secretion of the gland is not known. Length and termination of the duct.

These bodies are sometimes so small as to escape detection, and they appear to decrease in size with advancing age. They vary in size.

Dissection. The student may complete the examination of the perinæum by tracing out the pudic vessels and nerve, and their remaining branches. From the point of its division beneath the crus into two branches (dorsal of the penis, and cavernous), the artery is to be followed backwards, along the pubic arch of the left side. The pudic nerve will be by the side of, but deeper than the artery. Dissection of the pudic vessels and nerve.

Pudic Artery (*a*). The posterior half of this artery has been already dissected (p. 422). In the anterior half of the perinæum it ascends between the layers of the triangular ligament, and along the pubic arch nearly to the pubes; there it perforates the superficial layer of the ligament, and divides into the arteries of the cavernous structure and dorsum of the penis. In this course it is placed beneath the constrictor urethræ, and is accompanied by venæ comites and the pudic nerve. Its offsets are subjoined:— Pudic artery ends on penis. Branches:—

a. The *artery of the bulb* of the urethra is a branch of considerable size, and arises near the base of the triangular ligament. Passing almost transversely inwards between the layers of that ligament, about half an inch from the base, the artery reaches the back of the bulb, and enters the spongy structure. Near the urethra it furnishes a small branch to Cowper's gland. artery of bulb in the triangular ligament,

The distance of this branch from the base of the ligament will be influenced by its origin nearer the front or back of the perinæal space. If the vessel arises farther behind than usual, it may be altogether below the ligament, and may cross the front of the ischio-rectal fossa, so as to be liable to be cut in the operation of lithotomy. its situation varies;

b. Deep muscular branches (*d*). As the artery is about to enter between the layers of the triangular ligament it furnishes one or more branches to the levator ani and sphincter, and fine twigs through the ligament to the constrictor and the urethra. muscular branches,

c. The *artery of the cavernous structure of the penis* (*c* art. corporis cavernosi) is one of the terminal branches of the pudic. At first this small vessel lies between the crus penis and the bone, but it soon enters the crus, and ramifies in the cavernous structure of the penis (p. 580). artery of body of penis,

d. The *dorsal artery of the penis* (*h*) is in direction and size the continuation of the pudic; it runs upwards between the crus and the bone, and reaches the dorsum of the penis by passing through the suspensory ligament. Its distribution with the accompanying nerve is noticed at page 440. It is much smaller in the female than the male. artery of dorsum of penis.

Accessory pudic artery, source.

Accessory pudic artery. In some cases the pudic artery is not large enough to supply the branches above described to the penis and the urethra. One or more offsets will be then contributed by an accessory vessel, which leaves the pelvis in front by piercing the triangular ligament. The source of this accessory artery is the internal iliac (p. 564).

Pudic veins.

The *pudic veins*, two in number, have the same connections as the artery; they receive similar branches, except that the dorsal vein of the penis does not join them.

Pudic nerve is with the artery and ends like it on penis.

The PUDIC NERVE has been examined in the ischio-rectal fossa (p. 422). In the anterior half of the perinæum it is much diminished in size, in consequence of the emission of the large perinæal branch, and courses with the artery between the layers of the triangular ligament; near the pubes it pierces the ligament (fig. 131, [3]). and is continued to the dorsum of the penis with the dorsal branch of the pudic artery; its termination is described at page 441. The deep muscles and the corpus spongiosum are supplied by the following branch.

Muscular offsets.

Perinæal branch.

Perinæal branch (p. 422). Arising in the ischio-rectal fossa it supplies superficial nerves, and ends near the base of the triangular ligament in deep muscular offsets: some of these (fig. 131, [2]) pass beneath the transversalis, and piercing the triangular ligament, supply the muscles within it. A long slender branch, *nerve of the bulb*, is distributed like the artery to the spongy structure investing the urethra: its filaments reach some way on the surface before disappearing in the corpus spongiosum urethræ.

Nerve of the bulb.

Superficial parts cut in lithotomy, cutting down to urethra

Parts cut in the lateral operation of lithotomy. This operation for stone in the bladder may be divided into three stages, viz., cutting down to the urethra, opening the canal, and slitting the tube and the neck of the bladder. In the external incisions the knife is entered near the middle line of the perinæum, half an inch in front of the anus, and is drawn backwards on the left side as far as midway between the ischial tuberosity and the anus. The skin and fat, and the inferior hæmorrhoidal vessels and nerve lying across the ischio-rectal fossa, will be cut in this first stage of the operation; and the transverse perinæal muscle and artery, and, possibly, the superficial perinæal vessels and nerves, may be divided, if the first incision is begun farther forwards.

in reaching the staff

In the subsequent attempt to reach the staff, when the knife is introduced into the front of the wound, the lower edge of the triangular ligament, the deep transverse urethral muscle, and the fore part of the levator ani will be divided; and when the knife is placed within the groove of the staff, the membranous part of the urethra will be cut, with the muscular fibre about it.

and in running knife along staff.

Lastly, as the knife is pushed along the staff into the bladder, it incises in its progress the membranous portion of the urethra, part of the prostate with large veins around it, and the neck of the bladder. When the last two parts are being cut the handle of the knife is to be raised, and the blade depressed; and the incision is to be made downwards and outwards in the direction of a line from

the urethra through the left lateral lobe of the prostate, above the level of the ejaculatory duct.

Parts to be avoided are rectum,

Parts to be avoided. In the first incisions in the ischio-rectal fossa, the rectum may be cut if the knife is turned inwards across the intestine, instead of being kept parallel with it; and if the gut is not held out of the way with the fore finger of the left hand. The pudic vessels on the outer wall of the ischio-rectal fossa may be wounded near the anterior part of the hollow, where they approach the margin of the triangular ligament; but, posteriorly, they are securely lodged inside the projection of the tuber ischii.

pudic vessels,

artery of bulb,

Whilst making the deeper incisions to reach the staff, the artery of the bulb lies immediately in front of the knife, and will be wounded if the incisions are made too far forwards; but the vessel must almost necessarily be cut, when it arises farther back than usual, and crosses the front of the ischio-rectal fossa in its course to the bulb of the urethra.

recto-vesical fascia,

and accessory pudic artery.

In the last stage of the operation the neck of the bladder should not be incised to a greater extent than is necessary for the extraction of the stone, lest the recto-vesical fascia separating the perinæum from the pelvis should be divided, and the abdominal cavity opened. Too large an incision through the prostate may wound also an unusual accessory pudic artery on the side of that body.

Directions.

Directions. When the dissection of the perinæum is completed, the flaps of skin are to be fastened together, after salt has been used, and the limbs are to be put down for the examination of the abdomen.

SECTION II.

PERINÆUM OF THE FEMALE.

Perinæum of female has special parts.

The perinæum in the female differs from that in the male more in the external form than the internal anatomy. On the surface it has special parts distinguishing it, viz., the aperture of the vagina, and the vulva with the labia.

Along middle, apertures of anus and vulva.

Surface marking. In the middle line, there are the two apertures of the anus and vulva, which are separated from one another by an interval of about an inch. The anus is situate rather farther back than in the male. And the vulva with the labia majora on the sides is placed in the situation of the scrotum of the other sex.

Parts within vulva.

Within the vulva at the upper part, is the clitoris, and two small membranous folds, labia minora, extend downwards from it. Below the clitoris is the small aperture of the urethra; and still lower down is the vagina, whose opening is sometimes partly closed by a thin piece of membrane, the hymen.

Boundaries alike in both sexes.

Deep boundaries. The deep boundaries of the perinæum are alike in both sexes; but in the female the outlet of the pelvis is larger than in the male.

Dissection. *Dissection.* The steps of the dissection are much the same in both sexes, and the same description will serve, generally, for the male and female perinæum.

Take first ischio-rectal fossa. First, the dissection of the ischio-rectal fossa is to be made. Afterwards the muscles, vessels and nerves of the posterior half of the perinæal space are to be examined. (See description of the male perinæum, p. 418 to 423.)

Then examine anterior half of perinæum. Next the skin is to be taken from the anterior half of the perinæal space, as in the male ; and the transverse incision in front is to be made at the anterior part of the vulva. The attachments of the superficial fascia are then to be looked to, and the cutaneous vessels and nerves are to be traced beneath it (p. 423 to 426).

Superficial fascia. *Superficial fascia.* The description of this fascia in the male will serve for the like part in the female, with these modifications ;—that in the female it is interrupted in the middle line, and is of less extent, in consequence of the aperture of the vulva ; and that it is continued forwards through the labia majora (the representative of the scrotum) to the inguinal region.

Dissection of the muscles. *Dissection.* The labia and the superficial fascia are to be removed, to follow the sphincter muscle around the opening of the vagina. Two other muscles are exposed at the same time, viz., the erector clitoridis on the pubic arch, and the transversalis perinæi passing across the perinæum to the central point.

Sphincter vaginæ. The SPHINCTER VAGINÆ is an orbicular muscle around the orifice of the vagina, and corresponds with the ejaculator urinæ in the male.

Origin. Posteriorly it is attached to the central point of the perinæum, where it mixes with the sphincter ani and transversalis muscles ; and its

Insertion. fibres are directed forwards on each side of the vagina, to be *inserted* into the body of the clitoris, and the front of the triangular ligament.

Use. *Action.* Like the other orbicular muscles the sphincter diminishes that part of the vagina which it encircles ; and it assists in fixing the central point of the perinæum.

Erector clitoridis. The ERECTOR CLITORIDIS resembles the erector of the penis in the male, though it is much smaller (p. 426).

Transversalis. The TRANSVERSALIS is similar to the muscle of the same name in the male. The one description will suffice for the muscle in both sexes (p. 427).

To expose triangular ligament. *Dissection.* To see the triangular ligament of the urethra, the erector and the crus clitoridis are to be detached from the bone, and the outer fibres of the sphincter vaginæ are to be removed.

Triangular ligament. The *triangular ligament* transmits the urethra, but is not quite so strongly marked as in the male (p. 428) ; its extent is partly interrupted behind by the large aperture of the vagina.

To see muscles of urethra. *Dissection.* By cutting through the superficial layer of the ligament in the same way as in the male (p. 429) ; the deep muscles, with the pudic vessels and nerve and their branches, will be arrived at.

Deep transverse muscle. The DEEP TRANSVERSE MUSCLE (depressor urethræ, Santorini) has the same origin externally as in the male (p. 429) ; and it meets its fellow at the middle line, like the muscle answering to it in the

other sex. Santorini described the muscle as passing over the urethra; hence the name given to it by its discoverer.

The CONSTRICTOR MUSCLE of the urethra resembles that of the male in its origin from the pubes, and its disposition around the urethra (p. 430). Within it is a circular layer of involuntary fibres, as in the other sex. Constrictor urethræ.

The description of the *pudic artery* (p. 431) will serve for both sexes, except that the branch in the female, which is the representative of the artery of the bulb in the male, is furnished to the vagina. The terminal branches are much smaller in the female. Pudic vessels.

The *pudic nerve* has the same peculiarity as the artery with respect to the branch to the vagina, and the smaller size of the terminal part of the nerve on the clitoris. Pudic nerve.

CHAPTER VIII.

DISSECTION OF THE ABDOMEN.

SECTION I.

WALL OF THE ABDOMEN.

Directions for the dissection.

THE dissection is to continue as far as the end of Section III. (p. 491) before the body is turned for the examination of the Back.

Position of the body.

Position. The body will be sufficiently raised by the blocks beneath the thorax and head for the dissection of the upper limbs and neck, but the dissector should see that the chest is higher than the pelvis. If the abdomen is flaccid, let it be inflated by an aperture through the umbilicus, but if it is firm, proceed with the dissection without blowing it up.

Appearances on the front of the abdomen.

Surface-marking. On its anterior aspect the abdomen is for the most part convex, especially in fat bodies; but on the sides, between the ribs and the crista ilii, the surface is somewhat depressed. Along the middle line is a slight groove over the linea alba, which presents about its centre the hollow of the umbilicus. Inferiorly the groove ceases a little above the pelvis in the prominence of the pubes; and superiorly it subsides below the ensiform cartilage in a hollow named the epigastric fossa. On each side of the middle line is the projection of the rectus muscle, and this is intersected in adult well-formed bodies by two or three transverse lines.

Projection of the pubes.

Underneath the eminence of the pubes the student will be able to recognize with his finger the symphysis pubis, and to trace outwards from it the osseous pubic crest which leads to the pubic spinous process. Rather above and to the outside of the pubes,

Abdominal rings,

outer,

the opening of the external abdominal ring may be felt; and the prominence of the spermatic cord descending through it to the testicle may be detected. The internal abdominal ring is still to

inner.

the outer side, though it cannot be recognized on the surface with the finger; but its position may be ascertained by taking a point midway between the symphysis pubis and the crest of the innominate bone, and a finger's breadth above Poupart's ligament.

Poupart's ligament.

If the finger is carried upwards and outwards between the abdomen and the thigh, it will detect the firm band of Poupart's ligament, and sometimes one or two inguinal glands.

Raise the

Dissection. The requisite incisions for raising the skin from the

sides and front of the belly are the following :—One cut is to extend outwards over the side of the chest from the ensiform cartilage to about midway between the sternum and the spine. A second incision is to be begun in the middle line midway between the umbilicus and the pubes, and to be carried outwards to the iliac crest, and along the crest till it ends opposite the first cut. Lastly, the hinder extremities of the two incisions are to be connected along the side of the chest and belly. The piece of skin thus marked out is to be raised towards the middle line, but is not to be taken away ; and the cutaneous vessels and nerves are to be sought in the fat at the side and middle line of the abdomen. skin from the front.

Along the side of the abdomen look for the lateral cutaneous nerves, five or six in number, which issue in a line with the corresponding nerves of the thorax. At first they lie beneath the fat, and divide into two : one offset is to be traced forwards, and the other backwards, with small cutaneous arteries. On the iliac crest, near the front, is a large branch from the last dorsal nerve ; and usually farther back on the crest, and deeper, is a smaller branch of the ilio-hypogastric nerve. Near the middle line the small anterior cutaneous nerves will be recognised with small arteries ; these are uncertain in number and size, and are to be followed outwards in the fat. Position of cutaneous nerves, on the side : and in front.

The piece of skin covering the lower part of the abdomen or the groin is next to be thrown downwards, on both sides, by an incision along the middle line to the root of the penis. After its reflection the cutaneous vessels and nerves are to be dissected on the right side, and the superficial fascia on the left. Take the skin from the groin.

To make the necessary dissection on the right side, all the fascia superficial to the vessels is to be raised in the same manner as the piece of skin. The vessels which will then appear are the superficial pudic internally, the superficial epigastric in the centre, and an offset of the superficial circumflex iliac artery externally. Some inguinal glands lie along the line of Poupart's ligament. Two cutaneous nerves are to be sought :—one, the ilio-inguinal, comes through the abdominal ring, and descends to the thigh and scrotum ; the other, ilio-hypogastric, appears in the superficial fascia above, and rather outside the abdominal ring. Seek vessels and nerves in right groin.

In the examination of the fatty layer on the left side two strata are to be made out, one over and one beneath the vessels. The layer that is superficial to the vessels is to be reflected by means of a tranverse cut from the front of the iliac crest, about two inches above Poupart's ligament ; and by a vertical one near the middle line to the pubes. The subjacent vessels mark the depth of this layer ; and when these are reached, a flap of the fascia, like that of the skin, is to be thrown towards the thigh. To define the thinner under stratum, cut it across in the same manner as the other layer, and detach it with the vessels from the tendon of the external oblique muscle. This stratum, like the preceding, is to be traced around the cord to the scrotum ; and as the student follows it downwards, he will find it connected with Poupart's ligament, and blended with the fascia lata close below that structure. Separate fascia in left groin into superficial and deep layer.

Superficial fascia is divided into two layers.

The subcutaneous layer contains fat,

except in the penis and scrotum.

Deeper layer is thin and membranous.

Special characters and disposition,

and ends on fascia lata.

Attachments determine course of effused urine.

Fascia in the female.

Cutaneous nerves

are derived from two sources.

Lateral cutaneous of the intercostal,

which divide into

posterior and

The subcutaneous fat, or the *superficial fascia*, is a single layer over the greater part of the abdomen; but in the groin it is divided into a subcutaneous and a deeper stratum by the vessels and the glands.

The *subcutaneous layer* contains the fat, and varies therefore in appearance and thickness in different bodies; for it is sometimes divisible into strata, whilst at others it is very thin, and somewhat membranous near the thigh. It is continuous with the fatty covering of the thigh and abdomen; and when traced to the limb, it is separated from Poupart's ligament beneath by the superficial vessels and glands. Internally it is continued to the penis and scrotum, where it changes its adipose tissue for involuntary muscular fibre; and after investing the testicle, it is prolonged to the perinæum.

The *deeper layer* (aponeurosis of the fascia lata, Scarpa) is thinner and more membranous than the other, and is closely united to the tendon of the external oblique by fibrous bands, especially towards the linea alba. Like the subcutaneous part, this layer is continued upwards on the abdomen, and inwards to the penis and the scrotum: here it becomes very thin, and reaches the perinæum, where it has attachments to the subjacent parts, as before specified (p. 424). Towards the limb, it ends a little below Poupart's ligament in the fascia lata across the front of the thigh; as it passes over the ligament it is closely joined to that band by fibrous tissue.

Urine effused in the perinæum from rupture of the urethra will be directed through the scrotum and along the spermatic cord to the abdomen (p. 425). From the arrangement of the deeper layer of the fascia across the thigh, it is evident that the fluid cannot pass down the limb, though its progress over the front of the abdomen is uninterrupted.

In the female the fatty layer of the groin is separable into two layers, and the disposition of each is nearly the same as in the male; but the part that is continued to the scrotum in the one sex, enters the labium in the other. In the female the round ligament of the uterus is lost in it.

CUTANEOUS NERVES. The nerves in the teguments are derived from the trunks of the lower intercostal nerves: thus the cutaneous branches, along the side of the belly, are offsets from five or six of those nerves; and the cutaneous branches, along the front, are the terminal parts of the same trunks. Two other cutaneous offsets from the lumbar plexus, viz., ilio-hypogastric and ilio-inguinal, appear at the lower part of the abdomen.

The *lateral cutaneous nerves* of the abdomen emerge between the digitations of the external oblique muscle, in a line with the same set of nerves on the thorax; and the lowest are the most posterior. As soon as they reach the surface they divide, with the exception of the last, into an anterior and a posterior branch:—

The *posterior branches* are small in size, and are directed back to the integuments over the latissimus dorsi muscle.

The *anterior branches* are continued nearly to the edge of the

rectus muscle, and increasing in size from above down, supply the integuments on the side of the belly; they furnish offsets to the digitations of the external oblique muscle. anterior branch.

The *lateral cutaneous branch* of the *last dorsal nerve* is larger than the rest, and does not divide like the others. After piercing the fibres of the external oblique muscle, it is directed over the iliac crest to the surface of the gluteal region (p. 638). Last dorsal nerve.

The *anterior cutaneous nerves* of the abdomen pierce the sheath of the rectus: in the integuments they bend outwards towards the lateral cutaneous nerves. The number, and the situation of these small nerves, are very uncertain. Anterior cutaneous nerves of intercostal.

The *ilio-hypogastric nerve* is distribnted by two pieces: one passes over the crista ilii (iliac branch), the other ramifies on the lower part of the abdomen (hypogastric branch):— Ilio-hypogastric of lumbar plexus:

(*a*) The *iliac branch* lies close to the crest of the hip bone near the last dorsal nerve, and enters the fat of the gluteal region, p. 638. iliac branch,

(*b*) The *hypogastric branch* pierces the aponeurosis of the external oblique muscle above the abdominal ring, and is distributed to the fat of the lower part of the abdomen. hypogastric branch.

The *ilio-inguinal nerve* becomes cutaneous through the external abdominal ring, and descends to the teguments of the scrotum, and upper and inner parts of the thigh. Ilio-inguinal nerve of the plexus.

Cutaneous Vessels. Cutaneous vessels run with both sets of nerves on the abdomen:—with the lateral cutaneous nerves are branches from the intercostal arteries; and with the anterior cutaneous are offsets from the intercostal, internal mammary, and epigastric vessels. In the groin are three small superficial branches of the femoral artery, viz., pudic, epigastric, and circumflex iliac. Vessels from two sources;

The *lateral cutaneous arteries* have the same distribution as the nerves they accompany. The anterior or chief offsets are directed towards the front of the abdomen, and end about the outer edge of the rectus muscle. both lateral

The *anterior cutaneous* vessels are irregular in number and in position, like the nerves. After piercing the sheath of the rectus, they run outwards with the nerves towards the other set of branches. and anterior cutaneous.

Branches of the femoral artery. Three cutaneous offsets ascend from the thigh between the layers of the subcutaneous fat, and ramify in the integuments of the genital organs and lower part of the abdomen. The greater portion of these vessels appears in the dissection of the thigh. From femoral artery three branches;

The *external pudic branch* (superficial) crosses the spermatic cord, to which it gives offsets, and ends in the integuments of the under part of the penis. external pudic,

The *superficial epigastric branch* ascends over Poupart's ligament, near the centre, and is distributed in the fat nearly as high as the umbilicus. superficial epigastric,

The *circumflex iliac branch* lies usually below the level of the iliac crest, and sends only a few offsets upwards to the abdomen. circumflex iliac.

Small *veins* accompany the arteries, and join the internal saphenous vein of the thigh. Veins.

Inguinal glands:

The *glands of the groin* are three or four in number, and lie along the line of Poupart's ligament. They are placed between the strata of the superficial fascia; and receive lymphatics from the abdominal wall, from the upper and outer portion of the thigh, and from the superficial parts of the genital organs. Their efferent ducts pass downwards to the saphenous opening in the thigh to enter the abdomen.

ducts enter abdomen.

Dissection of coverings of penis.

Dissection. After the examination of the superficial fat with its vessels and nerves the student may prepare the cutaneous coverings of the penis and scrotum. The skin may be divided along the dorsum of the penis, and thrown to each side; and the skin of the scrotum is to be reflected on the left side by means of a vertical incision.

Tegumentary covering of penis is thin, and without fat

Cutaneous coverings of the penis and scrotum. The penis is attached to the front of the pubes by a suspensory ligament, and is provided with a tegumentary covering continuous with that of the abdomen, but it loses the fat and acquires special characters.

forms prepuce

Around the end of the penis it forms the loose sheath of the prepuce in the following way:—When the skin has reached the extremity, it is reflected backwards as far as the base of the glans, constituting thus a sheath with two layers—the *prepuce;* it is afterwards continued over the glans, and joins the mucous membrane of the urethra at the orifice on the surface. At the under part of the glans, and behind the aperture of the urethra, the integument forms a small triangular fold, *frænum præputii.*

and frænum.

Sebaceous glands.

Where the skin covers the glans, it is inseparably united with that part, is very thin and sensitive, being provided with papillæ, and assumes in some cases the characters of a mucous membrane. Behind the glans are some sebaceous follicles—*glandulæ odoriferæ.*

Teguments in scrotum.

In the scrotum the superficial fascia becomes thin, and of a reddish colour. The prolongation around the testicle on one side is separate from that on the other side; and the two pouches, coming in contact in the middle line, form the *septum scroti.*

Muscular nature of fascia.

The subcutaneous layer in the scrotum, penis, and front of the perinæum, contains involuntary muscular fibres, to which the corrugation of the skin is owing. This contractile structure is named the *dartoid tissue.*

Dissection of vessels and nerves.

Dissection. By removing all the fatty tissue from the root of the penis and the front of the symphysis pubis, the suspensory ligament will be defined. And the dorsal arteries and nerves, with the dorsal vein of the penis, which will be partly laid bare, are to be followed forwards in the teguments.

Suspensory ligament of penis; attachments; contains vessels and nerves.

The *suspensory ligament of the penis* is a band of fibrous tissue, of a triangular form, which is attached by its apex to the front of the symphysis pubis near the lower part. Widening below, it is fixed to the upper surface of the body of the penis, and is prolonged on it for some distance. In the ligament are contained the dorsal vessels and nerves of the penis.

Source of vessels and nerves.

Dorsal vessels and nerves. The arteries and nerves on the dorsum of the penis, are the terminal parts of the pudic trunks of both

sides (p. 431). The vein accompanying the arteries enters the pelvis through the triangular perinæal ligament.

The *dorsal artery*, one on each side, pierces the suspensory ligament, and extends forwards to the glans, where it ends in many branches for that structure: in its course the vessel supplies the integuments and the body of the penis. It may be derived from the accessory pudic (p. 432). Dorsal artery of penis.

The *dorsal vein* is a single trunk, and commences by numerous branches from the glans penis and the prepuce. It runs backwards by the side of the artery, through the suspensory ligament, and the triangular ligament of the urethra, to join the prostatic plexus of veins. The vein receives branches from the erectile structure and the teguments of the penis. Dorsal vein ends in prostatic plexus.

Each *dorsal nerve* takes the same course as the artery, and ends like it in numerous branches to the glans penis. It furnishes a large branch to the corpus cavernosum penis, and other offsets to the integuments of the dorsum, sides, and prepuce of the penis. Dorsal nerve of pudic.

In the female these vessels are much smaller than in the male; they occupy the upper surface of the clitoris—the organ that represents the penis. Vessels on clitoris.

Dissection of the muscles. The surface of the external muscle of the abdominal wall (fig. 133) is now to be freed from fascia on both sides of the body. To expose external oblique muscle.

It is not advisable to begin cleaning this muscle in front, because there it has a thin aponeurosis, which is taken away too readily with the fat. Beginning the dissection at the posterior part, the student is to carry the knife obliquely upwards and downwards in the direction of the fibres. The thin aponeurosis before referred to is in front of a line extended upwards from the anterior end of the iliac crest; and as the dissector approaches that spot, he must be careful not to injure the tendon, more particularly above, where it lies on the margin of the ribs, and is very indistinct. Precautions.

On the right side the external abdominal ring, c, may be defined, to show the cord passing through it; and on the left side a thin fascia (intercolumnar), which is connected with the margin of that opening, is to be preserved. Lastly the free border of the external oblique should be made evident between the last rib and the iliac crest. To define abdominal ring.

MUSCLES OF THE ABDOMINAL WALL. On the side of the abdomen are three large flat muscles, which are named from their position to one another, and from the direction of their fibres. The most superficial muscle is the external oblique; the underlying one, the internal oblique; and the deepest, the transversalis. On the side are three flat muscles,

Along the middle line are placed other muscles which have a vertical direction. In front lie the rectus and pyramidalis, and behind is the quadratus lumborum: these are encased by sheaths derived from the aponeuroses of the lateral muscles. whose aponeuroses incase three vertical.

The EXTERNAL OBLIQUE MUSCLE (fig. 133, A) is fleshy on the side, and aponeurotic on the fore part of the abdomen. It *arises* by fleshy processes from the eight lower ribs; the five highest pieces External oblique muscle. Origin from ribs.

alternating with similar parts of the serratus magnus, and the lowest three with digitations of the latissimus dorsi muscle. From the attachment to the ribs the fibres are directed over the side of the abdomen in the following manner:—the lower ones descend almost vertically to be *inserted* into the anterior half or more of the iliac crest, at the outer margin: and the upper and middle fibres are continued forwards obliquely to the tendon or aponeurosis on the front of the belly.

Insertion into pelvis and linea alba.

Aponeurosis covers front of the belly:

The *aponeurosis* occupies the anterior part of the abdomen, in front of a line from the eighth rib to the fore point of the crista ilii; and it is rather narrower about the centre, than either above or below. Along the middle line this expansion ends in the linea alba —the common point of union of the aponeurosis of opposite sides. Above, it is thin, and is continued on the thorax to the pectoralis major and the ribs. Below, its fibres are stronger and more separate than above, and are directed obliquely downwards and inwards to the pelvis:—some of them are fixed to the front of the pubes; and the rest are collected into a firm band B (Poupart's ligament) between the pubic spine and the iliac crest.

Fig. 133.*

disposition above and below.

Connections.

Connections. The muscle is subcutaneous. Its posterior border is unattached between the last rib and the iliac crest, but is overlaid commonly by the edge of the latissimus dorsi, except a small piece below. Appearing through the aponeurosis, external to the linea alba, is a white line, the linea semilunaris, marking the outer edge of the rectus muscle (fig. 137); and crossing between the two are three or four whitish marks, the lineæ transversæ. Numerous small apertures in the tendon transmit cutaneous vessels and nerves; and near the pubes is the large opening of the external abdominal ring, C, which gives passage to the cord in the male, and the round ligament in the female.

Lines on the aponeurosis:

apertures in it:

Abdominal ring.

Action. Both muscles taking their fixed point at the pelvis will bend the trunk forwards as in stooping; but supposing the spine fixed they will draw down the ribs. If they act from the thorax they will elevate the pelvis.

Use of both muscles,

acting from pelvis,

and thorax.

* Dissection of the first lateral muscle in the wall of the belly. A. External oblique. B. Poupart's ligament. C. External abdominal ring. D. Gimbernat's ligament.

Should one muscle contract it will incline the trunk to the same side, or raise the pelvis, according as the upper or the lower attachment may be moveable: and after the trunk is bent it will turn the thorax to the opposite side. One muscle acting.

Parts of the aponeurosis. Besides the general arrangement of the aponeurosis over the front of the abdomen, the student is to examine more minutely the linea alba in the middle line; the external abdominal ring with the fascia prolonged from its margin; and the rounded border named Poupart's ligament.

Linea alba (fig. 137). This white band on the front of the abdomen marks the place of meeting of the aponeuroses of opposite sides. It extends from the xiphoid cartilage to the pubes, and serves as a ligament between the chest and pelvis. Its breadth is wider above than below; and it is perforated here and there by small apertures, which allow pellets of fat to protrude in some bodies. A little below the centre is the umbilicus, which projects now beyond the surface, though before the skin was removed, a hollow indicated its position. In the linea alba the aponeuroses are united: in its middle is umbilicus.

External abdominal ring (fig. 133, c). This opening is situate near the pubes between the diverging fibres of the aponeurosis. It is somewhat triangular in form, with the base at the crest of the pubes, and the apex pointing upwards and outwards. The long measurement of the aperture is about an inch, and the transverse about half an inch. External abdominal ring. Form and situation. Size.

Its margins are named pillars, and differ in form and strength. The inner one, thin and straight, is attached below to the front of the symphysis pubis, where it crosses the corresponding piece of the opposite side—that of the right muscle being superficial. The outer margin is the strongest, and is not straight like the inner, but forms a kind of groove for the support of the spermatic cord: this margin is continuous with Poupart's ligament, and is attached below to the pubic spine or tuberosity. A thin membrane (intercolumnar) covers the opening, and is derived from some fibres on the surface of the aponeurosis. Inner side or pillar. Outer pillar. A fascia prolonged from margin.

The ring gives passage in the male to the spermatic cord, and in the female to the round ligament; and in each sex the transmitted part lies on the outer pillar as it passes through, and obtains a covering from the intercolumnar fibres. Through this aperture the inguinal hernia protrudes from the wall of the abdomen. The cord in male, and hernia pass through it.

The *intercolumnar fibres* form a layer over the aponeurosis, and bind together its parallel fibres, so as to construct a firm membrane. Inferiorly, where they are strongest, a bundle is connected with the outer third of Poupart's ligament, and is continued back to the crista ilii. At the external abdominal ring the fibres stretch from side to side, and, becoming stronger and aggregated together, close the upper point of that opening; and as they are prolonged on the cord from the margin of the ring, they give rise to the membrane named *intercolumnar fascia*. On the left side, where the fascia is entire, this thin covering will be manifest on the surface of the cord, or on the round ligament in the female. Intercolumnar fibres, attachment inferiorly: they produce intercolumnar fascia.

To see insertion of Poupart's ligament.

Dissection. To see the attachments and connections of Poupart's ligament, it will be necessary to reflect, on both sides of the body, the lower part of the aponeurosis towards the thigh, as in fig. 138. For this purpose an incision is to be carried through the aponeurosis from the front of the iliac crest to about three inches from the linea alba; and the tendon is to be detached from the subjacent parts with the handle of the scalpel. When the aponeurosis cannot be separated farther from the tendons beneath, near the linea alba, it is to be cut in the direction of a vertical line to the symphysis pubis.

Throw down piece of external oblique,

and seek triangular ligament.

After the triangular piece of the aponeurosis has been thrown towards the thigh, the spermatic cord is to be dislodged from the surface of Poupart's ligament, to see the insertion of this band into the pubes, and to lay bare the fibres (triangular ligament) which ascend therefrom to the linea alba.

Poupart's ligament:

Poupart's ligament (fig. 134, [D]) is the lower border of the aponeurosis of the external oblique, which intervenes between the front of the crista ilii and the pubes. Externally it is round and cord-like, and is attached to the anterior superior iliac spine. Internally it widens as it approaches the pubes (fig. 133, [D]), and is inserted into the pubic spine and the pectineal line of the hip-bone for about three-quarters of an inch, forming a triangular-looking piece with its base directed outwards, which is named *Gimbernat's ligament* (fig. 136).

outer and inner attachments: forms Gimbernat's ligament.

Its direction, and parts in contact with it.

Poupart's ligament is not straight between its outer and inner attachments, but is curved downwards to the thigh; and it retains this position as long as the fascia lata remains uncut. Its outer half is oblique, and is firmly united with the subjacent iliac fascia: along the line of union of the two, the other lateral muscles of the abdominal wall are attached. Its inner half is placed over the vessels passing from the abdomen to the thigh.

Triangular ligament.

Triangular ligament. From the insertion of Gimbernat's ligament into the pectineal line, some fibres are directed upwards and inwards to the linea alba, where they blend with the other tendons. As the fibres ascend, they diverge and form a thin band, to which the above name has been given.

Dissection to expose internal oblique.

Dissection. The upper part of the external oblique is now to be taken away, on both sides of the body, to see the things underneath. The muscle may be detached by carrying the scalpel through the digitations on the ribs back to the free border, and then through the insertion into the crista ilii. It may be thrown forwards as far as practicable, after the nerves crossing the iliac crest are dissected out; but in raising it care must be taken not to detach the rectus muscle from the ribs above, nor to cut through the tendon of the internal oblique at the upper part. By the removal of the fatty tissue the underlying internal oblique muscle, with some nerves below on its surface, will be prepared.

Clean the cremaster.

At the lower border of the internal oblique the cremaster muscle on the cord is to be defined (fig. 135): it is about as wide as the little finger, and consists of fleshy loops which issue through the

external abdominal ring. Its inner attachment is tendinous, and is easily taken away.

Parts covered by external oblique (fig. 134). Beneath the external, is the internal oblique muscle, with the ribs and the intercostal muscles. At the lower part of the abdomen the muscle conceals the spermatic cord, and the branches of the lumbar plexus in the abdominal wall.

Parts covered by external oblique.

The INTERNAL OBLIQUE MUSCLE (fig. 134, A) is fleshy below and aponeurotic above, just the reverse of the preceding; and its fibres (except the lowest) ascend across those of the external oblique. The muscle *arises* along the outer half of Poupart's ligament; along the anterior two thirds of the crest of the hip bone; and from the tendon of the transversalis muscle, C, (fascia lumborum) in the interval between that bone and the last rib. The fibres diverge on the abdomen to their destination:—The upper are fleshy and ascend to be *inserted* into the cartilages of the lower three ribs, where they join the internal intercostal muscles of the lowest two spaces. The remaining fibres pass obliquely to the aponeurosis.

Internal oblique muscle.

Fig. 134.*

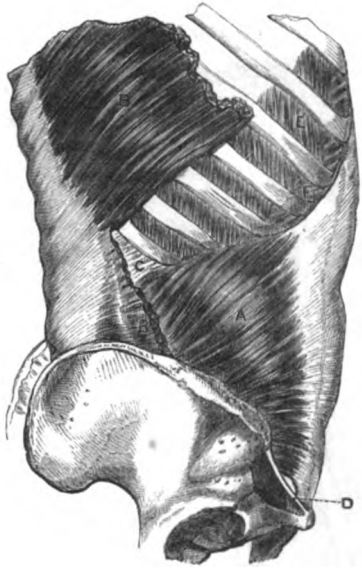

Origin from pelvis.

Insertion into the ribs and linea alba.

Aponeurosis of the muscle

The *aponeurosis* covers the front of the abdomen from the pelvis to the chest, and blends with its fellow along the middle line. For the most part it incases the rectus; but midway between the umbilicus and the pubes it is undivided, and lies in front of that muscle. Superiorly it is attached to the thorax after the following manner:—The stratum superficial to the rectus is fixed to the ninth rib, and blends with the aponeurosis of the external oblique; and the stratum beneath the rectus joins the cartilages of the eighth and seventh ribs, and the ensiform cartilage. Inferiorly its fibres become more distinct and separate from each other, and are inserted into the front of the pubes, and into the pectineal line for half an inch behind the attachment of Gimbernat's ligament.

divides to incase rectus: attachments to chest, and the pelvis.

Connections. The internal is covered by the external oblique muscle. It is attached on all sides, except between Poupart's

Parts in contact with oblique.

* Internal oblique muscle of the abdominal wall. A. Internal oblique. B. Latissimus dorsi, cut. C. Part of the hinder tendon of the transversalis muscle. D. Poupart's ligament. E. External: F. Internal intercostals.

ligament and the pubes where it arches over the cord, and has the cremaster muscle contiguous to it. The parts covered by the internal oblique cannot be seen till the muscle is reflected.

Use of both muscles,

Action. Both muscles will depress the ribs; and will assist in forcing back the viscera of the belly, which have been carried down by the descent of the diaphragm.

of one.

One muscle may incline the body laterally; and contracting with the external oblique of the other side (the fibres of the two having the same direction) it will rotate the trunk to the same side.

Cremaster muscle.

The CREMASTER MUSCLE (fig. 135, D) is a fasciculus of fibres, which lies along the lower border of the internal oblique muscle, and is named from suspending the testicle. The muscle has attachments, at the inner and outer sides, similar to those of the internal oblique.

Fig. 135.*

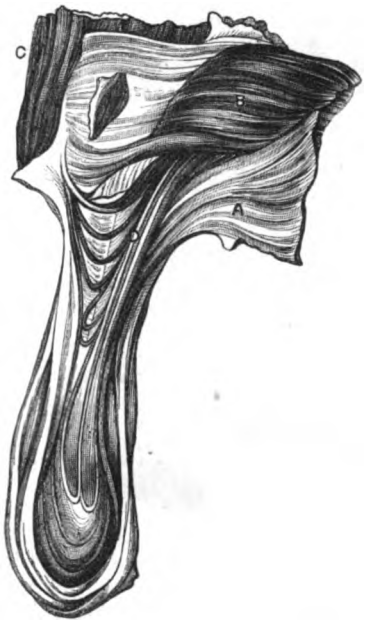

Attachments: external fleshy,

Externally it is fleshy, and *arises* from Poupart's ligament below, and in part beneath the internal oblique, with which some of the fibres are connected. Internally it is small, and is *inserted* by tendon into the front of the pubes, joining the tendon of the internal oblique.

internal tendinous;

forms loops over the cord,

Between the two points of attachment the fibres descend on the front and sides of the cord, forming loops, with the convexity downwards, which reach to and over the testis. The bundles of fibres are united by areolar tissue so as to give rise to a covering on the front of the cord, which in hernia is named the *fascia cremasterica*. Occasionally the fibres may be behind as well as on the sides and front of the cord.

giving rise to cremasteric fascia.

Use.

Action. It elevates the testicle towards the abdomen under the influence of the will; but it may be excited to contract involuntarily by cold, fear, &c.

In left groin replace the parts.

Dissection. On the left side of the body the student is not to make any further dissection of the abdominal wall; and the layers that have been reflected in the groin should be replaced,

* View of the lower part of the internal oblique with the cremaster muscle and the testicle. A. External oblique, reflected. B. Internal oblique. C. Rectus abdominis. D. Cremaster, with its loops over the spermatic cord and the testicle.

until the examination of that region in connection with hernia is resumed.

On the right side the dissection is to be carried deeper by the removal of the internal oblique and the cremaster. The last muscle may be reflected from the cord by means of a longitudinal incision. On right side reflect cremaster

To raise the internal oblique, it will be necessary to cut it through firstly near the ribs; secondly near the crest of the hip bone and Poupart's ligament; and lastly at the hinder part, so as to connect the two first incisions. Its depth will be indicated by a fatty layer between it and the transversalis. In raising the muscle towards the edge of the rectus, let the student separate with great care the lower fibres from those of the transversalis, with which they are often conjoined; and dissect out, between the two, the intercostal nerves and arteries, and the two branches of the lumbar plexus (ilio-hypogastric and ilio-inguinal) near the front of the crest of the hip bone. The offsets of the intercostals entering the muscle must be cut. and internal oblique.

Fig. 136.*

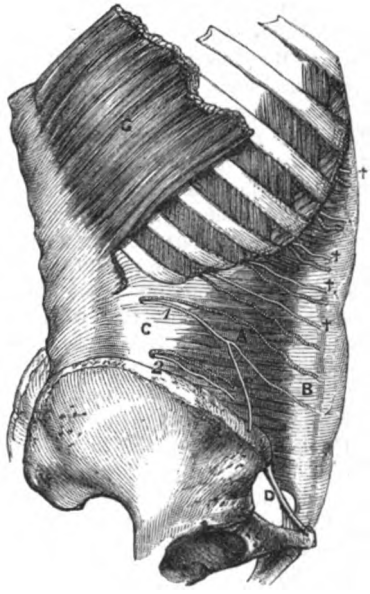

Parts covered by the oblique (fig. 136). The internal oblique conceals the transversalis muscle, and the vessels and nerves between the two. Near Poupart's ligament it lies on the spermatic cord and the fascia transversalis. The rectus muscle is covered below by the aponeurosis. Parts covered by internal oblique.

The TRANSVERSALIS MUSCLE (fig. 136, A) forms the third stratum in the wall of the abdomen, and differs from the two oblique in having a posterior as well as an anterior aponeurosis. Like the former muscle it is attached on all sides, except where the spermatic cord lies. At the pelvis it *arises* along the outer third of Poupart's ligament, and the anterior two thirds of the iliac crest. At the chest it takes origin from the lower six ribs, viz. by tendon from the lowest two, and by fleshy processes from the under surface of Transversalis muscle. Origin from chest, loins and pelvis.

* Dissection of the third lateral muscle in the wall of the belly, with the vessels and nerves on it. A. Transversalis muscle, with B, its anterior, and C, its posterior tendon (fascia lumborum). D. Poupart's ligament. 1. Last dorsal nerve with its accompanying artery. 2. Ilio-hypogastric nerve with its artery. †† Intercostal nerves and arteries.

the cartilages of the four next above. And between the chest and the pelvis it is connected with the lumbar vertebræ by means of the posterior aponeurosis or the fascia lumborum. All the fibres are directed to the aponeurosis in front.

Fibres end in aponeurosis.

Its anterior *aponeurosis* is widest below, as in the most external muscle. Internally it is continued to the linea alba, passing beneath the rectus as low as midway between the umbilicus and the pubes, but in front of the muscle below that spot. Its attachment below to the pelvis is nearly the same as the internal oblique; for it is fixed to the front of the pubes, and to the pectineal line for about an inch, but beneath the oblique muscle. Some of the fibres are spent on the transversalis fascia; and are connected with a thickened band of that fascia beneath Poupart's ligament, which is called the deep crural arch.

The aponeurosis passes beneath rectus except inferiorly.

Fibres to transversalis fascia.

Use by itself,

with others.

Action. The chief use of the muscle will be applied to diminishing the size of the abdominal cavity, and compressing the viscera; but it will assist the internal oblique in replacing the viscera pushed down in inspiration.

At pelvis unites in conjoined tendon.

Conjoined tendon. The aponeuroses of the internal oblique and transversalis muscles are united more or less near their attachment to the pubes, and give rise to the conjoined tendon. The aponeurosis of the oblique muscle extends about half an inch along the pectineal line; whilst that of the transversalis reaches an inch along the bony ridge, and forms the greater part of the conjoined tendon.

Posterior aponeurosis.

The *posterior aponeurosis* of the transversalis, or the fascia lumborum, c, is described in the dissection of the Back, p. 385.

Connections of transversalis muscle.

Connections. Superficial to the transversalis are the two muscles before examined; and beneath it is the thin fascia transversalis. Its fleshy attachments to the ribs digitate with like processes of the diaphragm. The lower border is fleshy in the outer, but tendinous in the inner half, and is arched above the internal abdominal ring.

Expose rectus and pyramidalis.

Dissection. To remove the aponeurotic layer from the rectus muscle of the right side, make a longitudinal incision through the tendinous sheath, and turn it to each side. As the fascia is reflected, its union with three or more tendinous bands across the rectus will have to be cut through; and near the pubes a small muscle, the pyramidalis, will be exposed. The dissector should leave the nerves entering the outer border of the rectus.

Leave the left side.

On the left side of the body the rectus should not be laid bare below the umbilicus, for the sake of the hernia to be seen on this side.

Rectus muscle.

The RECTUS MUSCLE (fig. 137, A) extends along the front of the abdomen from the pelvis to the chest. It is narrowest inferiorly, and is attached to the pubes by two tendinous processes;—one, internal and the smaller, *arises* from the front of the symphysis, where it joins the muscle of the opposite side; and the external process is attached to the pubic crest. Becoming wider towards the thorax, the rectus is *inserted* by three large fleshy processes into the ensiform cartilage, and the cartilages of the last three true ribs.

Attachments to pubes.

Insertion into ribs.

The muscle is contained in an aponeurotic sheath, except above and below; and its fibres are interrupted at intervals by irregular tendinous lines,—the inscriptiones tendineæ. Has cross tendons.

Action. It will draw down the thorax and the ribs, or raise the pelvis, according as its fixed point may be above or below. Besides imparting movement to the trunk, it will diminish the cavity of the thorax, and compress the viscera. Use on trunk, on abdomen.

Sheath of the rectus, D. This sheath is derived from the splitting of the aponeurosis of the internal oblique at the outer edge of the muscle. One piece passes before and the other under the rectus; and the two unite at the inner border so as to enclose it in a sheath. Inseparably blended with the stratum in front of the rectus is the aponeurosis of the external oblique; and joined in a similar manner with that behind, is the aponeurosis of the transversalis. Its sheath, how formed;

Fig. 137.*

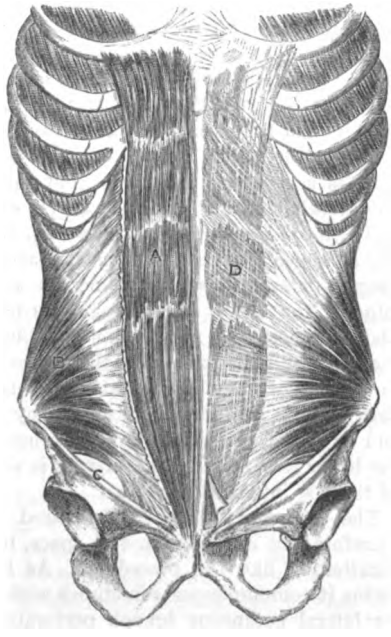

The sheath is deficient behind, both at the upper and lower end of the muscle. Above, the muscle rests on the ribs, without the intervention of the sheath which is fixed to the margin of the thorax. Below, midway between the umbilicus and the pubes, the internal oblique ceases to split, and passes altogether in front of the rectus, with the other aponeuroses. At the spot where the sheath is wanting inferiorily the muscle is in contact with the fascia transversalis, and a white semilunar line (the fold of Douglas) may be sometimes seen, when the outer edge of the rectus is raised, marking the cessation. deficient above and below.

The *lineæ transversæ* (fig. 137), on the surface of the abdomen are caused by tendinous intersections of the rectus. They are usually three in number, and have the following position; one is opposite the umbilicus, another at the ensiform cartilage, and the Lineæ transversæ are three or more. Situation.

* Rectus muscle of the abdomen, dissected on the right side, and in its sheath on the left. Close to the pelvis the pyramidalis is exposed. A. Rectus. B. Internal oblique. C. Poupart's ligament. D. Sheath of the rectus.

third midway between the two. If there is a fourth it will be placed below the umbilicus. These markings seldom extend the whole depth or breadth of the muscular fibres, more particularly above and below.

Linea semilunaris is at edge of rectus.

Linea semilunaris (fig. 137). This line corresponds with the outer edge of the rectus, and reaches from the eighth rib to the pubic spine of the hip-bone: it marks the line of division of the aponeurosis of the internal oblique muscle.

Pyramidalis muscle.

The PYRAMIDALIS MUSCLE (fig. 137) is triangular in form, and is placed in front of the rectus near the pelvis. The muscle *arises* by

Attachment.

its base from the front of the pubes, and is *inserted* into the linea alba about midway between the umbilicus and the pelvis. This small muscle is often absent.

Use.

Action. The muscle renders tight the linea alba; and when large it may assist slightly the rectus in compressing the viscera.

Nerves in wall of abdomen.

NERVES OF THE ABDOMINAL WALL (fig. 136). Between the internal oblique and transversalis muscles are situate the intercostal nerves; and near the pelvis are two branches of the lumbar plexus. Some arteries accompany the nerves, but they will be referred to with the vessels of the abdominal wall (p. 453).

Intercostal nerves are between oblique and transversalis:

The *lower six intercostal nerves* (fig. 136 † † †), enter the wall of the abdomen from the intercostal spaces. Placed between the two deepest lateral muscles, the nerves are directed forwards to the edge of the rectus, and through this muscle to the surface of the abdomen near the middle line (p. 439). About midway between the spine and the linea alba, the nerves furnish cutaneous branches

offsets.

to the side of the abdomen (lateral cutaneous, p. 438); and whilst between the abdominal muscles they supply muscular branches, and offsets of communication with one another. A greater part of the lower than of the upper nerves is visible, owing to the shortness of the last intercostal spaces.

Last dorsal nerve.

The *last dorsal nerve* (1) is placed below the twelfth rib, and therefore not in an intercostal space, but it has connections and a distribution like the preceding. As it extends forwards to the rectus it communicates sometimes with the ilio-hypogastric nerve. Its lateral cutaneous branch perforates the two oblique muscles (p. 439).

Branches of lumbar plexus.

Two *branches of the lumbar plexus*, viz., ilio-hypogastric and ilio-inguinal, are contained for a certain distance between the muscles of the wall of the abdomen, as they course forwards to the surface of the body.

Ilio-hypogastric lies near iliac crest;

The *ilio-hypogastric nerve* (2) perforates the back of the transversalis muscle near the iliac crest, and gives off the iliac branch. The nerve is then directed forwards above the hip bone, and is connected with its companion (ilio-inguinal). Perforating the fleshy part of the internal oblique near the front of the iliac crest, and the aponeurosis of the external oblique near the linea alba, the nerve becomes cutaneous (p. 439).

cutaneous branch.

Its *iliac branch* pierces both oblique muscles close to the crista ilii, to reach the gluteal region (p. 638).

The *ilio-inguinal nerve* perforates the transversalis muscle near the front of the iliac crest. It pierces afterwards the internal oblique, and reaches the surface of the thigh through the external abdominal ring (p. 439) : it furnishes offsets to the internal oblique, the cremaster, and the pyramidalis. Ilio-inguinal issues through ring.

Dissection. For the purpose of seeing the transversalis fascia, it will be necessary to raise, on the right side, the lower part of the transversalis muscle by two incisions ;—one of these is to be carried through the fibres attached to Poupart's ligament ; the other, across the muscle from the front of the hip bone to the margin of the rectus. With a little care the muscle may be separated easily from the thin fascia beneath. Dissection of transversalis fascia.

The *fascia transversalis* (fig. 138, [G]) is a thin fibrous layer between the transversalis muscle and the peritoneum. In the groin or inguinal region, where it is unsupported by muscles, the fascia is considerably stronger than elsewhere, and is joined by fibres of the aponeurosis of the transversalis muscle ; but farther from the pelvis it gradually decreases in strength, until at the thorax it becomes very thin. Fascia transversalis is best marked in the groin,

In the part of the fascia now laid bare, is the internal abdominal ring, which gives passage to the spermatic cord, or the round ligament, according to the sex ; it resembles the hole into the finger of a glove in being visible inside, but indistinguishable outside in consequence of a prolongation from the margin. On the inner side of the ring the fascia is thinner than on the outer, and is there fixed into the pubes and the pectineal line of the hip bone, behind the conjoined tendon with which it is united. internal abdominal ring ;

At Poupart's ligament the fascia is joined to the posterior margin of that band along the outer half ; but along the inner half it is directed down to the thigh, in front of the blood-vessels, to form the anterior part of a loose sheath (crural) around them. is partly joined to Poupart's ligament.

Internal abdominal ring (fig. 138). This opening is situate midway between the symphysis pubis and the anterior superior iliac spine, and half an inch above Poupart's ligament. From its margin a thin tubular prolongation of the fascia is continued around the cord, as before said. Situation of abdominal ring.

Dissection. The tubiform prolongation on the cord may be traced by cutting the fascia transversalis horizontally above the opening of the ring, and then longitudinally over the cord. With the handle of the scalpel the thin membrane may be reflected to each side, so as to lay bare the subperitoneal fat. Dissection to follow process on cord.

The *subperitoneal fat* forms a layer between the fascia transversalis and the peritoneum. Its thickness varies much in different bodies, but is greater at the lower part of the abdomen than higher up. This structure will be more specially examined in the dissection of the wall of the abdomen from the inside. Subperitoneal fat in the groin.

Dissection. After the subperitoneal fat has been seen, let it be reflected to look for the remains of a piece of peritoneum along the cord, in the form of a fibrous thread. Trace remains of peritoneum.

The *peritoneum*, or the serous sac of the abdominal cavity, projects Peritoneum of the groin

is prolonged on the cord; forwards slightly opposite the abdominal ring. Connected with it at that spot is a fibrous thread (the remains of a prolongation to the testis in the fetus) which extends a certain distance along the front of the cord. It is generally impervious, and can be followed only a very short way, but it may be sometimes traced as a fine band to the tunica vaginalis of the testis.

piece may be impervious,

or sacculated, or open.

In some bodies the process may be partly open, being sacculated at intervals; or it may form occasionally a single large bag in front of the cord. Lastly, as a rare state, the tube of peritoneum accompanying the testis in its passage in the fetus may be unclosed, so that a coil of intestine could descend in it from the abdomen.

In female may be partly open.

In the female the fetal tube of peritoneum remains sometimes pervious for a short distance in front of the round ligament; that unobliterated passage is named the *canal of Nuck*.

Spermatic cord

The SPERMATIC CORD (fig. 138, F) extends from the internal abdominal ring to the testis, and consists mainly of the vessels and the efferent duct of the gland, united together by coverings from the structures by or through which they pass.

is oblique in the abdominal wall, and vertical beyond.

In the wall of the abdomen the cord lies obliquely, because its aperture of entrance amongst, is not opposite its aperture of exit from the muscles; but escaped from the abdomen, it descends almost vertically to its destination. As it lies in this oblique passage named the inguinal canal, it is placed (at first) beneath the internal oblique, and rests against the fascia transversalis; but beyond the lower border of the oblique muscle, it lies on the upper surface of Poupart's ligament, with the aponeurosis of the external oblique between it and the surface of the body, and the conjoined tendon behind it.

Connections.

Coverings.

Its several coverings are derived from strata in the wall of the abdomen. Thus, from within out come, the subperitoneal fat, the tube of the fascia transversalis, the cremaster muscle continuous with the internal oblique, the intercolumnar fascia from the external oblique muscle, and lastly the superficial fascia and the skin.

In female round ligament is in place of cord.

The *round ligament*, or the suspensory cord of the uterus, occupies the inguinal canal in the female, and ends in the integuments of the groin. Its coverings are similar to those of the spermatic cord, except it wants the cremaster.

Dissection.

Dissection. The constituents of the cord will be displayed by cutting through longitudinally, and turning aside the different surrounding layers, and removing the areolar tissue. The dissector should trace branches of the genito-crural nerve and epigastric artery into the cremasteric covering.

Constituents of the cord;

Vessels and nerves of the cord. In the cord are collected together the spermatic artery and vein which convey the blood to, and take it away from the testis; the nerves and lymphatics of the testicle; and the vas deferens or the efferent duct.

vessel in female.

In the female a *branch* from the *ovarian artery* enters the round ligament.

Vas deferens.

The *vas deferens* reaches from the testicle to the urethra, and is

placed behind the other vessels of the cord; it will be recognised by its resemblance in feel to a piece of whipcord, when it is taken between the finger and the thumb. As it enters the abdomen through the opening in the fascia transversalis (internal ring), it lies on the inner side of the vessels of the testicle; and as it begins its descent to the pelvis, it winds behind the epigastric artery. Situation and course.

Cremasteric artery and nerve. The cremasteric covering of the cord has a separate artery and nerve. The *artery* is derived from the epigastric, and is distributed to the coverings of the cord. The *genital branch* of the *genito-crural* nerve enters the cord by the internal abdominal ring, and ends in the cremaster muscle. Artery and nerve of the coverings of the cord;

Cutaneous vessels and nerves are supplied to the teguments of the cord from the superficial pudic artery and the ilio-inguinal nerve. and cutaneous.

Dissection. By cutting through the spermatic cord near the pubes, and raising it towards the inner abdominal ring, a fibrous band below Poupart's ligament, the deep crural arch, will appear: it passes inwards to the pubes, and is to be defined with some care. Dissection of deep arch

The remaining vessels of the abdominal wall, viz., the epigastric and circumflex iliac, and the ending of the internal mammary artery, are to be next dissected. The epigastric and mammary arteries will be observed on raising the outer edge of the rectus, one above and the other below, ramifying in the muscle. and of the vessels in the wall of abdomen.

The epigastric, with its earliest branches, may be traced by removing the fascia transversalis from it near Poupart's ligament. The circumflex iliac artery lies behind the outer half of Poupart's ligament, and should be pursued along the iliac crest to its ending.

Deep crural arch. Below the level of Poupart's ligament is a thin band of transverse fibres over the femoral vessels, which has received the name deep crural arch from its position and resemblance to the superficial crural arch, (Poupart's ligament). This fasciculus of fibres, beginning about the centre of the ligament, is prolonged inwards to the pubes, where it is widened, and is inserted into the pectineal line at the deep aspect of the conjoined tendon of the broad muscles of the abdomen.* It is closely connected with the front of the crural sheath. Deep crural arch. Attachments.

VESSELS IN THE WALL OF THE ABDOMEN. On the side of the abdomen are the intercostal and lumbar arteries with the intercostal nerves. In the sheath of the rectus lie the epigastric and internal mammary vessels. And around the crest of the hip-bone bends the circumflex iliac branch. Vessels in abdominal wall.

The *intercostal arteries* (fig. 136) issue between the false ribs (p. 362), and enter the abdominal wall between the transversalis and internal oblique muscles: they extend forwards with the nerves, supplying the contiguous muscles, and the teguments. In front Intercostal arteries:

* Sometimes this structure is a firm distinct band, which is joined by some of the lower fibres of the aponeurosis of the external oblique. At other times, and this is the most common arrangement, it is only a thickening of the fascia transversalis with fibres added from the tendon of the transversalis muscle.

they anastomose with the internal mammary and epigastric: behind they communicate with the lumbar arteries.

lowest. The lowest artery accompanies the last intercostal nerve below the last rib, and is distributed with the nerve (p. 638).

Internal mammary. The *internal mammary artery*. The abdominal branch of this vessel (p. 253) enters the wall of the abdomen beneath the cartilage of the seventh rib. Descending in the sheath of the rectus, the vessel soon enters the substance of the muscle, and anastomoses in it with the epigastric artery.

Epigastric anastomoses with internal mammary; The *epigastric artery* (fig. 138, *a*) arises from the external iliac about a quarter of an inch above Poupart's ligament; it ascends in the sheath of the rectus and divides above the umbilicus into branches which enter that muscle, and anastomose with the internal mammary.

connections in wall of abdomen. As the artery courses to the rectus it passes beneath the cord and on the inner side of the internal abdominal ring; and it is directed obliquely inwards across the lower part of the abdomen, so as to form the outer boundary of a triangular space along the edge of the rectus. It lies at first beneath the fascia transversalis; but it soon perforates that fascia, and enters the sheath of the rectus over the semilunar border at the posterior aspect.

Branches: The *branches* of the artery are numerous, but inconsiderable in size:—

pubic joins obturator by an offset; *a*. The *pubic branch* is a small transverse artery, which runs behind Poupart's ligament to the posterior aspect of the pubes, and anastomoses with a similar branch from the opposite side. Behind the pubes it communicates with a small offset from the obturator artery (fig. 139, *f*): the size of this anastomosis varies much, but its situation is internal to the crural ring.

cremasteric; *b*. A *cremasteric branch* is furnished to the muscular covering of the cord.

muscular; *c*. *Muscular branches* are given from the outer side of the artery to the abdominal wall, which anastomose with the intercostal

cutaneous. arteries (p. 453), and others enter the rectus. *Cutaneous offsets* pierce the muscle, and ramify in the integuments with the anterior cutaneous nerves.

Epigastric veins. Two *epigastric veins* lie with the artery; they join finally into one, which opens into the external iliac vein.

Circumflex iliac is in wall of abdomen, and anastomoses with ilio-lumbar: The *circumflex iliac artery* arises from the outer side of the external iliac, opposite the epigastric, and courses around the iliac crest, as the name expresses. Having perforated the crural sheath, it passes beneath the transversalis muscle to the middle of the crest of the hip-bone. Here it pierces the transversalis, and is continued backwards between this and the internal oblique, to anastomose with the ilio-lumbar branch of the internal iliac artery. Its offsets are muscular and anastomotic.

muscular offsets *Branches*. Near the front of the iliac crest a small branch ascends between the internal oblique and transversalis muscles, supplying them, and anastomoses with the epigastric and intercostal arteries.

As the vessel extends backwards it gives lateral offsets, which supply the neighbouring muscles, and communicate on the one side with the ilio-lumbar, and on the other with the gluteal artery. and anastomotic.

The *circumflex iliac vein* is formed by the junction of two collateral branches, and crosses the external iliac artery nearly an inch above Poupart's ligament, to open into the external iliac vein. Circumflex vein.

SECTION II.

HERNIA OF THE ABDOMEN.

The lower part of the abdominal wall, which has been reserved on the left side of the body, should be now dissected for inguinal hernia. Inguinal hernia.

Dissection. The teguments and the aponeurosis of the external oblique having been thrown down in the previous examination of the wall of the abdomen, the necessary dissection of the inguinal region will be completed by raising the internal oblique muscle as in fig. 138. The dissection in the left groin.

To raise the oblique muscle, let one incision be made across the fleshy fibres from the iliac crest towards the linea alba: and after the depth of the muscle has been ascertained by the layer of areolar and fatty tissue beneath it, let the lowest fibres be carefully cut through at their attachment to Poupart's ligament. By elevating the muscle cautiously, the student will be able to separate it from the subjacent transversalis, so that it may be turned upwards on the abdomen. The separation of the two muscles just mentioned is sometimes difficult in consequence of their fibres being blended together, but a branch of the circumflex iliac artery marks their intermuscular interval. Reflect inner oblique.

The cremaster muscle is next to be divided along the cord, and to be reflected to the sides. Let the dissector then clean the surface of the transversalis muscle, without displacing its lower arched border; and trace with care the conjoined tendon of it and the internal oblique to show the exact extent outwards. The fascia transversalis and the spermatic cord should be likewise nicely cleaned. Cut the cremaster. Clean subjacent parts.

Crossing the interval apparent below the border of the transversalis muscle, are the epigastric vessels, which lie close to the inner side of the internal abdominal opening, but beneath the fascia transversalis. A small piece of the fascia may be cut out to show the vessels. Show the epigastric vessels.

INGUINAL HERNIA. A protrusion of intestine through the lower portion of the abdominal wall near Poupart's ligament (answering to the inguinal region), is named an inguinal hernia. The escape of the intestine in this region is predisposed to by the deficiencies in the muscular strata, by the passage of the spermatic cord through the abdominal parietes, and by the existence of fossæ on the inner surface of the wall. Situation of inguinal hernia. Predisposition naturally.

Course it follows.

The gut in leaving the abdomen either passes through the internal abdominal ring with the cord, or is projected through the part of the abdominal wall between the epigastric artery and the edge of the rectus muscle. These two kinds of hernia are distinguished by the names external and internal, from their position to the epigastric artery; or they are called oblique and direct, from the direction they take through the abdominal wall. Thus, the hernia protruding through the internal abdominal ring with the cord is called external from being outside the artery, and oblique from its slanting course; whilst the hernia between the edge of the rectus and the epigastric artery is named internal from being inside the artery, and direct from its straight course.

Two kinds: external or oblique; internal or direct.

External or oblique.

EXTERNAL or OBLIQUE INGUINAL HERNIA leaves the cavity of the abdomen with the spermatic cord, and traversing the inguinal canal, makes its exit from that passage by the external abdominal ring.

Anatomy of parts concerned.

Anatomy of the external hernia. To acquire a knowledge of the anatomy of this hernia it will be necessary that the space in which it lies (inguinal canal), the apertures by which it enters and leaves the wall of the abdomen (abdominal rings), and the coverings it receives in its progress, should be studied.

Inguinal canal.

The *inguinal canal* (fig. 138) is the interval between the flat muscles of the abdominal wall, which contains the spermatic cord in the male, and the round ligament in the female. Its direction is oblique downwards and inwards, being nearly parallel to, and above Poupart's ligament. And its length is about one inch and a half. Superiorly it ceases at the internal abdominal ring; and inferiorly it ends at the external abdominal ring.

Direction.

Length.

Openings.

Boundaries next surface;

Towards the surface of the body the canal is bounded by the teguments, and the two oblique muscles in this way:—The skin with the subjacent fatty layer, and the aponeurosis of the external oblique, A, reach the whole length of the passage; but the internal oblique, B, extends only for the outer third (half an inch).

next the abdominal cavity.

Towards the cavity of the abdomen, the wall of the canal is constructed by the conjoined tendon of the internal oblique and transversalis, and by the deep membranous strata in the wall of the abdomen in this wise:—The conjoined tendon, H, placed in front of the other structures, reaches along the inner two thirds of the space (about an inch); and beneath or behind it come the fascia transversalis, G, the subperitoneal fat, and the peritoneum, in the order mentioned, which are continued all along the passage.

Flooring and roof of the canal.

Along the lower part, or the floor, the canal is limited by the union of the fascia transversalis with Poupart's ligament, and by the fibres of the ligament inserted into the pectineal line; whilst along the upper part its extent is determined only by the apposition of the muscles.

Canal in the female.

In the female, the canal has the same length and boundaries, though it is usually somewhat smaller. In that sex it lodges the round ligament.

Internal abdominal ring:

The *internal abdominal ring* (fig. 138) is an aperture in the fascia transversalis, which is situate midway between the symphysis pubis

and the iliac crest, and half an inch above Poupart's ligament. It is oval in form, the extremities of the oval being directed upwards and downwards, and measures about half an inch; the fascia at its outer and lower parts is stronger than at the opposite sides. situation, form and margin,

Arching above and on the inner side of the aperture, is the lower border of the transversalis muscle, D, which is fleshy in the outer, but tendinous in the inner half. Below, it is bounded by Poupart's ligament. On the inner side lie the epigastric vessels (*a*). upper and inner boundary:

This opening in the fascia transversalis is the inlet to the inguinal canal, and through it the cord, or the round ligament, passes into parts transmitted through it.

Fig. 138.*

the wall of the abdomen. The external hernia enters the canal at the same spot. All the protruding parts receive as a covering the prolongation from the margin of the opening.

The *external abdominal ring* (fig. 133, C) is the outlet of the inguinal canal, and through it the spermatic cord reaches the surface of the body. This aperture is placed in the aponeurosis of the external oblique muscle, near the crest of the pubes; and from the External abdominal ring; situation.

* Dissection for inguinal hernia (Illustrations of Dissections). *Muscles:* A. External oblique tendon, thrown down. B. Internal oblique, the lower part raised. C. Cremaster muscle in its natural position. D. Transversalis muscle with a free border. F. Spermatic cord. G. Fascia transversalis. H. Conjoined tendon. *Arteries:* *a*. Epigastric vessels. *b*. Offset of the circumflex iliac to muscles.

margin a prolongation is sent on the parts passing through it (p. 443).

The intestine, following the course of the cord,

Course and coverings of the hernia. A piece of intestine leaving the abdomen with the cord, and passing through the inguinal canal to the surface of the body, will obtain a covering from every stratum of the wall of the abdomen in the groin, except from the transversalis muscle.

has coverings of the peritoneum and fat, fascia transversalis,

It receives its investments in this order :—As the intestine is thrust outwards, it carries before it first the peritoneum and the subperitoneal fat, and enters the tube of the fascia transversalis, F, (infundibuliform fascia) around the cord. Still increasing in size it is forced downwards to the lower border of the internal oblique

cremaster,

muscle, where it will have the cremasteric fascia, C, applied to it. The intestine is next directed along the front of the cord to the

spermatic fascia, superficial fascia and skin.

external abdominal ring, and in passing through that opening receives the investment of the intercolumnar or spermatic fascia. Lastly, as the hernia descends towards the scrotum, it has the additional coverings of the superficial fascia and the skin.

Number ;

In a hernia which has passed the external abdominal ring, the coverings from without inwards are the following :—the skin and the superficial fascia, the spermatic and cremasteric fasciæ, the fascia transversalis, the subperitoneal fat, and the peritoneum or

how produced.

hernial sac. Two of the coverings, viz., the peritoneal and subperitoneal, originate as the gut protrudes ; but the rest are ready formed around the cord, and the intestine slips inside them. The different layers become much thickened in a hernia that has existed for some time.

How to distinguish it.

Diagnosis. If the hernia is small and is confined to the wall of the belly, it gives rise to an elongated swelling along the inguinal canal. If it has proceeded farther, and entered the scrotum, it forms a flask-shaped tumour with the large end below, and the narrow neck occupying the inguinal passage.

The taxis.

Whilst efforts are being made to force back a piece of protruded intestine during life, the direction of the canal, and the situation of the internal abdominal ring, should be borne in mind.

Stricture where situate.

Seat of stricture. The protruded intestine may be constricted at the internal abdominal ring ; in the inguinal canal by the fleshy internal oblique muscle ; and at the external abdominal ring.

Cause.

The stricture is placed usually at the inner abdominal ring, and may be produced in two ways ;—either by a constricting fibrous band outside the narrowed neck of the tumour, or, by a thickening and contraction of the peritoneum itself at the inner surface of the neck.

To set free external

Divison of stricture. To set free the intestine, an incision is made down to the internal abdominal ring ; and, all fibrous bands outside the peritoneum being divided, the intestine is to be returned into the abdomen by gentle pressure.

and internal stricture.

Supposing the intestine cannot be replaced in the abdomen after the previous steps have been taken, the surgeon proceeds to lay open the peritoneum, and to divide the internal stricture, from

within out, on a director placed beneath it. With the view of avoiding the surrounding vessels, the cut is directed upwards on the front and mid-part of the hernia.

Terms applied to the inguinal hernia from its position.

Other designations. This kind of hernia has other names applied to it sometimes by surgeons, according as it has passed certain points in the wall of the abdomen. If the intestine remains in the inguinal canal, the term *bubonocele* is applied to the swelling; but if it has extended into the scrotum, the appellation *scrotal rupture*, or *oscheocele*, is given to the tumour.

Two varieties;

Varieties of the external hernia. There are two varieties (congenital and infantile), of the oblique inguinal hernia, which are distinguished by the condition of the peritoneal covering.

congenital hernia, how constituted:

Congenital hernia. This kind is found for the most part in the infant and the child, though it may occur in the adult male. In it the tube of peritoneum, which accompanies the testicle from the abdomen in the fetus, remaining unclosed, the intestine descends into a sac already formed for its reception.

coverings and course.

As it takes the course of the inguinal canal, it will possess the coverings before enumerated for the external hernia; and it passes at the first to the bottom of the scrotum, instead of being arrested at the top of the testis.

Diagnosis.

With care it may be distinguished, whilst it is of moderate size, by its position in front of the testicle.

Stricture.

For the seat, cause, and division of the stricture, refer to what is before stated for external hernia.

Infantile hernia.

Infantile hernia is much rarer than congenital, and cannot be distinguished from the common external hernia during life. It was first recognised in the young child, and received its name from that circumstance; but, like the congenital, it may be met with in the adult. Its chief differential character is derived from the state of the peritoneum.

How constituted.

The peritoneum has the following condition:—the tube of that membrane passing with the testicle in the fetus, is closed only at the internal abdominal ring, instead of being obliterated from that point down to the testicle, so that a large serous sac will be situate in front of the spermatic cord, and may occupy the inguinal canal. With this state of the peritoneum, should an external hernia with its coverings descend along the cord in the usual way, it will pass behind the unobliterated sac, like a viscus in a serous membrane. In this way there will be two sacs; an anterior (the tunica vaginalis), containing serum, and a posterior enclosing the intestine.

How known and treated.

The infantile hernia is first recognised during an operation by the knife opening the tunica vaginalis. The operator then proceeds to lay bare the neck of the hinder or hernial sac, and to treat the stricture of it as before described (p. 458).

Internal hernia.

THE INTERNAL or DIRECT INGUINAL HERNIA escapes on the inner side of the epigastric artery, and has a straight course through the abdominal parietes. Its situation and coverings, and the seat of stricture, will be better understood after the examination of the part of the abdominal wall through which it passes.

It passes through a triangular space:

Anatomy of the internal hernia. In the abdominal wall near the pubes is a triangular space (fig. 138) which is bounded by the epigastric artery on one side, the outer edge of the rectus muscle on the other, and the inner half of Poupart's ligament below: it

size,

measures about two inches from above down, and one inch and a half across at the base.

constituents of space:

The constituents of the abdominal wall in this spot are, the teguments; the strata of the muscles; and the layers lining the interior of the abdomen, viz., fascia transversalis, subperitoneal fat, and peritoneum. The muscles have the undermentioned arrangement:—

muscles.

The aponeurosis of the external oblique is pierced by an aperture (external abdominal ring) towards the lower and inner angle of the space through which the inguinal hernia is transmitted. The internal oblique and transversalis, which come next, are united together in the conjoined tendon; and as this descends to its insertion into the pectineal line, it covers the inner two thirds (about an inch) of the space; and leaves uncovered about half an inch between its outer edge and the epigastric vessels, where the fascia transversalis appears.

Hernia in this space of two kinds.

Any intestine protruding in this spot must make a new path for itself, and elongate the different structures, because there is not any opening by which it can descend, as in the external hernia. Further, the coverings of the hernia, and its extent and direction in the abdominal wall, must vary according as the gut projects through the portion of the space covered by the conjoined tendon, or through the part external to that tendon.

Coverings of the more common kind are

Course and coverings of the hernia. The common kind of the internal hernia (inferior) passes through the part of the triangular space which is covered by the conjoined tendon.

peritoneum and subjacent fat, fascia transversalis, conjoined tendon,

The intestine in protruding carries before it the peritoneum, the subperitoneal fatty membrane, and the fascia transversalis; next it elongates the conjoined tendon, or as in a sudden rupture, separates the fibres, and escapes between them. Then the intestine advances into the lower part of the inguinal canal, opposite the external

spermatic fascia, superficial fascia, and skin.

abdominal ring; and passes through that opening on the inner side of the cord, receiving at the same time the covering of the fascia spermatica. Lastly it is invested by the superficial fascia and the skin.

In number the coverings of the internal hernia are the same as those of the external; and in kind they are the same, with this exception, that the conjoined tendon is substituted for the cremasteric fascia.

The taxis.

The position of the openings in the abdominal wall should be kept in mind during attempts to reduce this kind of hernia; and the straightness of the course of the internal, in comparison with the external hernia, should be remembered.

How known from external:

Diagnosis. This rupture will be distinguished from external hernia by its straight course through the abdominal wall, and by the neck being placed close to the pubes.

impossible if it is large.

After this hernia has acquired a large size, an examination during

life cannot determine whether it began originally in the triangular space, or at the internal abdominal ring; for as an external hernia increases, its weight drags inwards the internal ring into a line with the external, and in this way the swelling acquires the appearance of a direct rupture.

Seat of stricture. The stricture in this form of hernia occurs most frequently external to the neck of the tumour, though it may be inside from thickening of the peritoneum: and it may occasionally be found at the external abdominal ring. Stricture, situation,

Division of the stricture. The neck of the tumour is to be laid bare, and all fibrous bands around it are to be divided without injury to the peritoneum; but if, after this has been done, the intestine cannot be put backwards into the abdomen, the sac is to be opened, and the internal constricting band is to be divided directly upwards on a director. to free from stricture;

In the operation on a large rupture appearing to be direct, the operator should cut on the front and mid-part of the tumour, so as to avoid the epigastric vessels, whose lateral position cannot be known. in large hernia.

Variety of internal hernia. Another kind of internal hernia (superior) occurs through that part of the area of the triangular space which is external to the conjoined tendon. Its existence is determined by the unusual position of the obliterated hypogastric artery inside the abdominal wall (p. 462). Rarer kind of internal hernia

The intestine protrudes through the wall of the abdomen close to the epigastric artery, and descends along nearly the whole of the inguinal canal to reach the external abdominal ring; so that the term "direct" would not apply strictly to this form of internal hernia. is oblique in direction with the cord.

Coverings. As the gut traverses nearly the whole of the inguinal canal, it has coverings exactly the same in number and kind as the external hernia, viz., the skin and the superficial fascia, the spermatic and cremasteric fasciæ, the fascia transversalis, and the subperitoneal fat with the peritoneum. Coverings are same as in external hernia.

Diagnosis. This form of internal hernia would be considered external during life from its course and its form; and yet it must be remembered that the epigastric vessels are placed on the outer part of its neck, whilst in the hernia which it stimulates, they lie on the inner side. Its nature can be ascertained with certainty only after death. Diagnosis not possible in life.

Seat of stricture. The constriction of the intestine will take place from similar causes, and at the same spots as in the external hernia. Stricture at same spots as external.

Division of the stricture. From an inability to decide always in the living body whether a small hernia is internal or external, the rule observed in dividing the stricture of the neck of the sac is, to cut down upon the mid-part of the tumour; and if it is necessary to open the peritoneum, to cut directly upwards, as in the other kinds of inguinal hernia. Division of stricture.

UMBILICAL HERNIA, or exomphalos, is a protrusion of the intestine through or by the side of the umbilicus. It is very variable in size, and its course is straight through the abdominal wall. Umbilical hernia. Course.

Coverings,

Coverings. The coverings of the intestine are few in number:—They are the skin and the superficial fascia; a prolongation from the tendinous margin of the umbilical opening: together with coverings of the fascia transversalis, the subperitoneal fat, and the peritoneum. Over the end of the tumour the superficial fascia blends with the other contiguous structures, and its fat disappears.

become united over the tumour,

changes in.

If the hernia is suddenly produced, it may want the investment otherwise derived from the edge of the umbilicus.

Stricture, where found.

Seat of stricture. The stricture on the intestine is generally at the margin of the tendinous opening in the abdominal wall; and it may be either outside, or in the neck of the sac, as in the other kinds of hernia. It should be remembered that the narrowed neck is at the upper end and not in the centre of the swelling.

Division of the stricture. The constriction may be removed by cutting externally the parts around the neck. Or if the sac is to be opened, the knife may be carried upwards in cutting the stricture; but there is not any vessel liable to injury in the operation.

Other abdominal herniæ are

femoral,

obturator,

ischiatic.

OTHER FORMS OF HERNIA. At each of the other apertures in the parietes of the abdomen, a piece of intestine may be protruded, so as to form a hernial tumour. For instance there may be *femoral hernia* below Poupart's ligament, with the femoral vessels; *obturator hernia* through the thyroid foramen, with the artery of the same name; and *ischiatic hernia* through the ischiatic notch.

The femoral hernia, as the most important, will be noticed presently; but the student may refer to some special treatise for information respecting the other abdominal herniæ.

Dissection of cords inside abdomen;

Dissection. The abdomen may be now opened to see the cords and the depressions on the posterior surface of the abdominal wall. A transverse cut may be made through the umbilicus across the front of the abdomen; and on holding up the lower half of the wall, fibrous cords will be seen ascending to the umbilicus from the pelvis.

one in middle line, another on each side,

Cords of the abdominal wall. In the middle line is the prominence of the remains of the urachus, which reaches from the summit of the bladder to the umbilicus. On each side is another cord of the obliterated hypogastric artery; this is directed from the side of the pelvis to the umbilicus, and lies usually behind or close to the epigastric artery, near Poupart's ligament.

forming two fossæ.

Fossæ. With this disposition of the cords, two fossæ are seen near Poupart's ligament, one on each side of the obliterated hypogastric artery; they correspond with the situation of the internal and external abdominal rings, and with the places where the external and internal (common kind) herniæ occur.

Sometimes last cord moved inwards, causing three fossæ.

But occasionally the cord of the obliterated hypogastric is moved inwards from the epigastric artery, to the line of junction of the outer with the inner two thirds of the triangular space through which the direct hernia comes. In this position of the cord there will be three fossæ on the lower part of the abdominal wall; viz. an inner between it and the urachus, a middle one between it and the epigastric vessels, and an external outside the epigastric artery.

And there may be one, two, or three inguinal herniæ, on each side of the body, according to the depth of the fossæ, and the predisposition to protrusion of the intestine. Number of the hernial protrusions.

FEMORAL HERNIA. In this hernia the intestine leaves the abdomen below Poupart's ligament, and descends in a loose membranous sheath around the femoral vessels. Only so much of the structures will be described here as can be now seen, the rest are noticed fully in the dissection of the thigh (p. 612). Situation of the femoral hernia.

Dissection. The dissection for the femoral hernia is to be made on the left side of the body. Dissection of the parts concerned.

The lower portion of the abdominal wall is to be divided from the umbilicus to the pubes. The peritoneum is to be detached from the inner surface of the wall near Poupart's ligament, by means of a transverse cut just above that band; and is to be raised from the iliac fossa. The layer of the subperitoneal fat is to be separated in the same way; but before this can be done, it will be necessary to cut through the spermatic cord, or the round ligament: as this layer is raised, some lymphatic glands will be laid bare by the side of the iliac vessels. Any loose tissue remaining is to be taken away to show the upper opening of the membranous crural sheath containing the femoral vessels, and the interval (crural ring) on their inner side (fig. 139). In this dissection the genito-crural nerve is seen on the iliac artery. Divide wall, detach inner strata take away fat.

Afterwards the fascia transversalis and the iliac fascia are to be traced to Poupart's ligament, to see the part that each takes in the production of the crural sheath.

Anatomy of femoral hernia. The membranes concerned in the femoral hernia are, the peritoneum: the subperitoneal fat; the transversalis and iliac fasciæ lining the interior of the abdominal cavity, with the sheath on the femoral vessels to which they give origin at Poupart's ligament. Anatomy of the structures.

The *peritoneum* lines the inner surface of the abdominal wall, without having any aperture for the escape of the intestine; and its thinness and weakness are apparent now it is detached. Peritoneal layer.

The *subperitoneal fat* extends as a continuous layer beneath the peritoneum, but is thickest and most fibrous at the lower part of the abdomen, where the iliac vessels pass under Poupart's ligament. At that spot it extends over the upper opening of the membranous sheath around the vessels; and internal to the vein, it covers the space of the crural ring, as well as a lymphatic gland which occupies that space. Subperitoneal fat,

Where this layer stretches over the crural ring it is named by M. Cloquet *septum crurale;* and it is described by him as being concave towards the abdomen, and convex towards the thigh. An inguinal gland is generally attached to its under surface. forms septum crurale

The *fascia transversalis* has been before noticed (p. 451). At Poupart's ligament it joins the iliac fascia, outside the situation of the large iliac artery (fig. 139); but internal to that spot it is continued downwards to the thigh in front of the femoral vessels, and forms the anterior part of the crural sheath. Fascia transversalis.

Iliac fascia.

The *iliac fascia* covers the iliacus muscle, and lies beneath the iliac vessels. At Poupart's ligament its disposition is similar to that of the transversalis fascia; for, external to the iliac vessels, it joins the fascia transversalis along the line of the ligament; but opposite the vessels an offset is prolonged into the posterior part of the crural sheath.

Sheath on femoral vessels.

The *crural sheath* is a loose membranous tube, which encloses the femoral vessels as they enter the thigh, and is obtained from the fasciæ lining the abdomen. Its anterior half is continuous with the fascia transversalis, and its posterior is derived from the fascia iliaca. The sheath is not entirely filled by the vessels, for a space (crural ring) exists on the inner side of the vein, through which the intestine descends in femoral hernia.

rural ring,

The *crural ring* (fig. 139, D) is referred to also in the dissection of the thigh, but its boundaries are better seen in the abdomen. It is the interval in the sheath, at the inner side of the femoral vein, which is about half an inch wide, and is filled by a lymphatic gland. Bounding it internally are Gimbernat's ligament, E, and the conjoined tendon; and limiting it externally is the femoral vein (*b*) without the intervention of the sheath. In front is Poupart's ligament, with the deep arch; and behind is the pubes, covered by the pectineus and the fascia lata. Along the front of the space, but at some little distance from it, lies the spermatic cord in the male, and the round ligament in the female.

Fig. 139.*

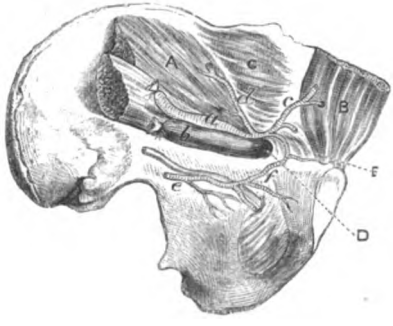

size and boundaries.

Constricting boundaries,

how relaxed.

Two of the boundaries, anterior and inner, are firm and sharp-edged, though their condition varies with the position of the limb; for if the thigh is raised and approximated to its fellow, those bounding parts will be relaxed.

Usual vessels around ring.

Position of vessels around the ring (fig. 139). On the outer side is the femoral vein (*b*); and above this are the epigastric vessels (*c*). In front is a small branch (pubic) from the epigastric artery to the back of the pubes; and the vessels of the spermatic cord may be said to be placed along the anterior aspect of the ring. The ring is bounded in the male by vessels in front and on the outer side.

* View of the parts concerned in femoral hernia (Quain's plates). *Muscles:* A. Iliacus covered by the iliac fascia. B. Rectus. C. Transversalis, covered by the transversalis fascia. D. Crural ring. E. Gimbernat's ligament. *Vessels:* *a.* Iliac artery. *b.* Iliac vein. *c.* Epigastric branch. *d.* Circumflex iliac. *e.* Obturator, with its nerve. *f.* Small branch joining obturator and epigastric arteries.

State of unusual vessels.

But in some bodies the obturator artery takes origin from the epigastric, and lies along the ring as it passes to the pelvis. It may have two positions with respect to the crural ring:—either it is placed close to the iliac vein, so as to leave the inner side of that space free from vessels; or it arches over the aperture, descending on the inner side at the base of Gimbernat's ligament; in this last condition the ring will be encircled except at the posterior part.

Femoral hernia.

Course of femoral hernia. The intestine leaves the abdomen by the opening of the crural ring; and it descends internal to the vein in the large crural sheath, as far as the saphenous opening in the thigh, where it projects to the surface.

From abdomen it gets peritoneum and subperitoneal fat,

Coverings. In its progress the intestine will push before it the peritoneum, and the subperitoneal fat (septum crurale); and it will displace, or cause to be absorbed, the gland which fills the crural ring. Having reached the level of the saphenous opening,

and crural sheath.

the intestine carries before it the inner side of the crural sheath, and a layer called the cribriform fascia; and, lastly, it is invested by the teguments of the thigh. The dissection of the thigh may be referred to for fuller detail (pp. 613 to 616).

Stricture either at neck, or at saphenous opening.

Seat of stricture. The stricture of a femoral hernia is placed opposite the base of Gimbernat's ligament, or lower down at the margin of the saphenous opening in the thigh. And the constriction may be caused either by a fibrous band outside the upper narrow end of the tumour, or by the thickening of the peritoneum inside the neck, as in inguinal hernia.

Incision to divide external

Divison of the stricture. To free the intestine from the constricting fibrous band arching over it, an incision is to be made down to the neck of the sac at the inner and upper part.

and internal.

And to relieve the deep stricture within the neck of the sac, the peritoneal bag is to be opened and a director introduced, and the knife is to be carried horizontally inwards, or upwards and inwards, through the thickened sac and a few fibres of the edge of Gimbernat's ligament.

Risk of wounding vessels in regular

Danger to vessels. When the incision is made upwards and inwards to loosen the constricting band in the neck of the tumour, there will not be any vessel injured unless the cut should be made so long as to reach the spermatic cord in the male, or the small pubic branch of the epigastric artery.

and irregular condition of them.

And when the incision is made directly inwards with the same view, there is not usually any vessel in the way of the knife. But in some few instances (once in about eighty operations, Lawrence), the obturator artery takes its unusual course in front of, and on the inner side of the neck of the hernia, and will be before the knife in the division of the stricture. As this condition of the vessel cannot be recognised beforehand, the surgeon will best avoid the danger of wounding the artery by a cautious and sparing use of the knife.

SECTION III.

CAVITY OF THE ABDOMEN.

Definition and contents.

The abdominal cavity is the space included between the spinal column behind, and the visceral arches of the vertebræ with their intervening muscles in front. It is lined by a serous membrane (peritoneum), and contains the digestive, urinary, and generative organs, with vessels and nerves.

Dissection to open abdomen.

Dissection. To prepare the cavity for examination, the remainder of the abdominal wall above the umbilicus is to be cut, along the left side of the linea alba, as far as the xiphoid cartilage. The resulting flaps may be thrown to the sides.

Is largest cavity in the body. Is oval.

Size and form. This space is the largest in the body. It is ovoidal in form with the ends upwards and downwards, so that it measures more in the vertical than the transverse direction; and it is much wider superiorly than inferiorly.

Boundaries above and below,

Boundaries. Above it is limited by the diaphragm; below by the recto-vesical fascia and the levatores ani, and the structures closing the outlet of the pelvis: both these boundaries are concave towards the cavity, and are in part fleshy, so that the space will be diminished by their contraction and flattening.

in front and on sides.

In front and on the sides the parietes are partly osseous and partly muscular:—thus towards the upper and lower limits is the bony framework of the skeleton, viz. the ribs in one direction and the pelvis in the other; but in the centre are stretched the muscles of the abdominal wall.

Behind is spine.

Behind is placed the spinal column with the muscles contiguous to it, viz. the psoas and the quadratus lumborum.

Depth is altered by action of diaphragm and levator ani.

Alterations in size. The dimensions of the cavity are influenced by the varying conditions of the boundaries. Its depth is diminished by the contraction and descent of the diaphragm, and the contraction and ascent of the levatores ani; and the cavity is restored to its former dimensions by the relaxation of those muscles.

Width by muscles in wall of abdomen.

The width is lessened by the contraction of the abdominal muscles; but it is increased, during their relaxation, by the action of the diaphragm forcing outwards the viscera. The greatest

How excreta expelled.

diminution of the space is effected by the simultaneous contraction of all the muscular boundaries, as in the expulsion of the excreta.

Division of space.

Division of the space. A division has been made of the space into the abdomen proper and the cavity of the pelvis.

Abdomen proper.

The *abdominal* portion reaches from the diaphragm to the brim of the pelvis, and lodges the ailmentary tube and its appendages, together with the kidneys.

Pelvic portion.

The *pelvic* portion is situate below the brim of the pelvis, and contains chiefly the generative and urinary organs.

Abdomen proper here described.

The following description concerns the part of the cavity between the diaphragm and the brim of the pelvis. Towards the end of

the dissection of the abdomen, the pelvic portion will receive a separate notice (p. 545). Pelvis after.

Regions. The upper part of the abdominal cavity is divided into regions by lines extended between certain points of the parietes. Abdominal cavity is marked out into regions.

If two circular lines are carried round the body, so that one shall be opposite the cartilage of the ninth rib, and the other on a level with the most prominent point of the crest of the hip bone, the cavity will be divided into three circles or zones, upper, middle, and lower.

Each of these circles has been further subdivided into three by a line, on each side, from the cartilage of the eighth rib to the centre of Poupart's ligament. The piece marked off, on each side, from the three circles by the vertical line is named respectively, from above downwards, hypochondriac, lumbar, and iliac; whilst the central part of each circle is designated from above down, epigastric, umbilical, and hypogastric. Three lateral on each side, and three central.

In addition, the middle and lower part of the hypogastric space is named pubic region, whilst the contiguous portions of the hypogastric and iliac constitute the inguinal region. Subdivisions.

Contents and their position. The alimentary tube, the liver, pancreas, spleen, and kidney, occupy the abdomen proper. Things in cavity.

Superficial view. On first opening the abdomen the following viscera appear:—On the right side is the liver, which is partly concealed by the ribs. On the left side a piece of the stomach is visible; but this viscus lies mostly beneath the ribs and the liver. Descending from the stomach is a fold of peritoneum (the large omentum), which reaches to the pelvis, and conceals the small intestine: in some bodies the omentum is raised into the left hypochondriac region, and leaves the intestine uncovered. Viscera seen without displacement.

If the bladder is distended, a small part of it may come into view just above the pelvis, but commonly it is not seen.

The alimentary tube presents differences in form, and is divided into stomach, small intestine, and large intestine: and the two last are further sub-divided, as it will afterwards appear. The several viscera have the following general position:—The small intestine is much coiled, and occupies the greater part of the cavity; whilst the great intestine arches around it. Both are fixed in position by pieces of the serous lining. Above the arch of the great intestine are situate the stomach, the liver, the spleen, and the pancreas; and below it, is the convoluted small gut. Behind the large intestine, on each side, is the kidney with its excretory tube. General division of alimentary tube: position of several parts: and of kidney.

Before the natural position of the viscera is disturbed, their situation in the different regions of the abdomen, and their connections with surrounding parts should be examined. Connections of viscera to be seen.

CONNECTIONS OF THE VISCERA.

The *stomach* (fig. 140, *a*) intervenes between the gullet and the small intestine, and is partly retained in position by pieces of the serous membrane. It is somewhat of a conical form, with the Position of stomach.

larger end to the left side; and it occupies the left hypochondriac, the epigastric, and part of the right hypochondriac region.

Extremities, large

The left end receives the œsophagus (*b*), by which it is firmly fixed to the diaphragm. It lies beneath the ribs, and is in contact with the spleen (*m*), to which it is connected by a fold of peritoneum (splenic omentum) : when this part of the stomach is distended it pushes up the diaphragm, and encroaches on the space for the

Fig. 140.*

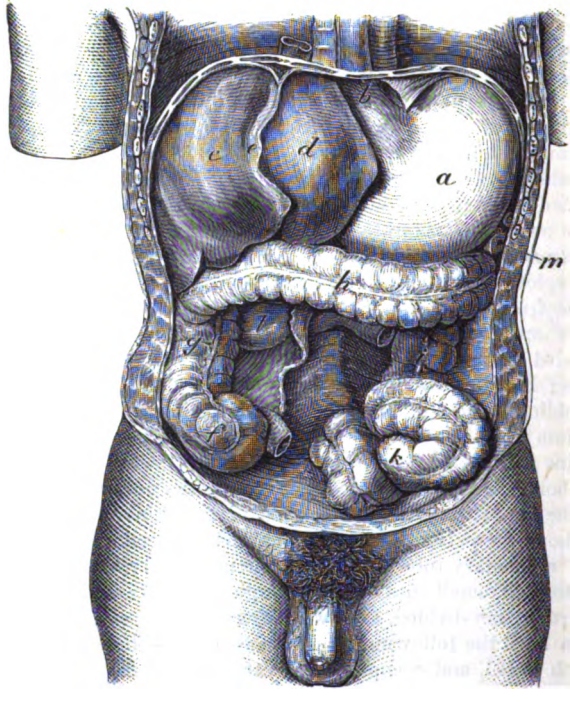

and small.

heart and the left lung. The right extremity ends in the small intestine, and reaches towards the gall bladder : it is in contact with the under part of the liver.

Surfaces.

The anterior surface touches, from left to right, the diaphragm, the abdominal wall, and the liver; and the posterior surface corresponds with the pancreas, the pillars of the diaphragm, the aorta and vena cava, and the solar plexus.

* Connections of the liver, stomach, spleen, and large intestine, the small intestine having been taken away. *a*. Stomach, and *b*, œsophagus. *c* and *d*. Right and left lobes of the liver, with *e*, the suspensory ligament. *f*. Cæcum. *g*. Ascending colon. *h*. Transverse. *i*. Descending, and *k*, sigmoid flexure of the colon. *l*. Duodenum. *m*. Spleen.

Borders.

The upper border is connected to the liver by a process of peritoneum, the small omentum; and the lower border gives attachment to another peritoneal fold, the great omentum or epiploon, which floats freely over the intestine.

Connections altered by its distension.

The form and the connections of the stomach with the surrounding parts will vary with the size. For when the viscus is empty it is flattened, its surfaces looking forwards and backwards, and its borders upwards and downwards; but when distended, it becomes somewhat circular, and makes a rotatory movement, so as to bring forwards the border usually lowest, and to turn upwards that surface which is directed forwards at other times.

Alterations in position from disease, and other causes.

The position and connections of the stomach may be altered by variations in the size of any of the surrounding organs, or by the accumulation of fluid in the chest, or in the belly. The stomach may be dragged down likewise by the great omentum entering a hernia; or it may be forced down towards the pelvis by the pressure of tight stays. In these different changes in position, the right end moves more than the left, because it is attached only by peritoneum to the parts around.

Small intestine: situation and divisions.

The *small intestine* (intestinum tenue) reaches from the stomach to the right iliac region, where it ends in the large intestine. It is divided into three parts, duodenum (twelve fingers' length), jejunum, and ileum: of the last two, the former receives its name from its empty condition, and the latter from its numerous coils.

Duodenum.

The *duodenum* (fig. 140, *l*) cannot be satisfactorily seen at present, and it will be examined afterwards (p. 483).

Jejunum and ileum; situation, connections.

The *jejunum* and *ileum* (fig. 141) begin on the left side of the second lumbar vertebra, without any distinct mark of separation from the duodenum. Two fifths belong to the jejunum, and the remaining three fifths to the ileum.

This part of the intestinal tube forms many convolutions in the umbilical, hypogastric, lumbar and iliac regions of the abdomen; and it descends oftentimes, but more frequently in the female, into the cavity of the pelvis. In front of the convolutions is the great omentum. Beyond the duodenum the intestine is fixed posteriorly to the spine by a process of peritoneum named the mesentery, which contains the vessels and nerves. Surrounding the jejunum and ileum is the large intestine or colon; but on the left side of the body the colon is concealed by the small intestine.

Large intestine how distinguished. Course and extent.

The *large intestine* or the colon (fig. 140), is sacculated, and is more fixed than the jejunum and ileum. It begins in the right iliac region in a rounded part or head (caput cæcum coli), and ascends to the liver through the right iliac, lumbar, and hypochondriac regions. Crossing then the abdomen below the stomach, it reaches the left hypochondriac region; and it lies in this transverse part of its course between the epigastric and umbilical regions, or altogether in the latter. Finally, it descends, on the left side, through the regions corresponding with those it occupied on the right, and forms a remarkable bend (sigmoid flexure) in the left iliac fossa; then

becoming straighter (rectum) it passes through the pelvis to end on the surface of the body.

Divisions. It is divided into six parts, viz. cæcum, ascending colon, transverse colon, descending colon, sigmoid flexure, and rectum.

Cæcum, or head of colon: situation and connections. The *cæcum* (fig. 140, *f*) (caput cæcum) or the commencement of the colon, is placed in the right iliac fossa, in which it is fixed by the peritoneum being stretched over it. In front usually are convolutions of the small intestine, but when it is distended it touches the abdominal wall. Behind, it rests on the iliac fascia, only fatty and areolar tissues intervening. On the inner side it is joined by the small intestine; and it presents inferiorly a worm-like piece—the vermiform appendix.

Sometimes the peritoneum surrounds the cæcum, and attaches it by a process to the abdominal wall.

Ascending colon. Parts around. The *ascending colon* (fig. 140, *g*) reaches from the cæcum to the under surface of the liver, on the right of the gall bladder. It lies against the quadratus lumborum inferiorly, but higher up it is placed in front of the kidney. To its inner side are the convolutions of the small intestine. The peritoneum fixes the colon immovably to the wall of the abdomen, and surrounds commonly about two thirds of the circumference; but it may encircle the tube, and form a fold behind, as in the cæcum.

Connections of the transverse colon: The *transverse colon* (fig. 140, *h*) passes obliquely upwards and to the left, along the curvature of the stomach, as far as the spleen; in this course it is deeper at each end than in the middle, and forms the arch of the colon by being thus bent.

Above the arch are placed the liver and the gall bladder, the stomach, and the spleen: and below, is the small intestine. In front lies the great omentum; and behind is a long process of peritoneum, the transverse meso-colon, which attaches it to the back of the abdomen, and contains its vessels and nerves.

is most movable. The transverse colon is more movable than any other part of the large intestine,—its peritoneal fold allowing it to be raised on the margin of the ribs. Small pieces of peritoneum, containing fat, the *appendices epiploïcæ*, are attached along it.

Descending colon: situation, and peritoneum. The *descending colon* (fig. 140 *i*) commences below the spleen, and reaches to the left iliac fossa. At first it is placed deeply in the left hypochondriac region; and its whole course is deeper than that of the right colon. In front of it are the convolutions of the small intestine; and behind it are the diaphragm, the outer part of the kidney, and the quadratus lumborum.

This part of the intestine is smaller than either the right or the transverse portion, and is less surrounded, commonly, by the peritoneum; but its upper end is attached to the diaphragm by a firm process (pleuro-colic) of that membrane.

Sigmoid flexure is in left iliac fossa. The *sigmoid flexure* of the colon (fig. 140, *k*) is lodged in the left iliac fossa, to which it is attached by a process of the peritoneum, the sigmoid meso-colon, but it often hangs in the cavity of the pelvis. The intestine makes two turns like the letter S, and has obtained its name from that circumstance. Its extent is from the

crest of the hip bone to the sacro-iliac articulation, where it ends in the rectum. It is concealed by the small intestine, which is directed more to the left than the right side.

Rectum. The *rectum*, or the termination of the large intestine, which is contained in the pelvis, will be examined in the dissection of that cavity.

Position of the liver. The *liver* (fig. 140, *c. d*) is situate in the right hypochondriac, and epigastric regions, and reaches slightly into the left hypochondriac. Pieces of peritoneum (ligaments) retain it in place.

Surfaces, upper and under. The upper surface, convex, is turned to the vault of the diaphragm, and is divided into two by the suspensory ligament (*e*); the right portion, more prominent than the left, reaches to the level of the fifth intercostal space. The under surface is in contact with the stomach and the duodenum, with the ascending colon, and with the right kidney and suprarenal body; attached to this surface is a fold of the peritoneum (small omentum), containing the hepatic vessels and nerves.

Borders, anterior and posterior. The anterior border is thin, and lies in the adult male usually within the margin of the ribs, but in women and children it reaches below that line. The gall bladder projects beyond this edge. The posterior border is thick, and is connected to the diaphragm by certain ligaments or pieces of the peritoneum; it lies on the large vessels (aorta and cava) and on the pillars of the diaphragm.

Position is changed by diaphragm, by posture of body, The liver changes its situation with the ascent and descent of the diaphragm in respiration; for in inspiration it descends, and in expiration it regains its former level. In the upright and sitting postures, too, this viscus descends lower than in the horizontal condition of the body; so that when the trunk is erect, the anterior border may be felt underneath the edge of the ribs, but when the body is reclined it is withdrawn within the margin of the thorax.

and by disease in other parts. The connections of the liver with the surrounding parts may be changed by the growth of tumours, by collections of fluid in the chest or in the abdomen, or by constricting the space for its lodgment, as in tight lacing.

Situation of the spleen. The *spleen* (fig. 140, *m*) lies deeply in the left hypochondrium, between the stomach and the ribs, and is connected by peritoneum to the great end of the stomach on the one side, and to the diaphragm on the other. Its position is almost vertical.

Surfaces, outer, and inner. The outer surface is convex, and touches the diaphragm opposite the ninth, tenth, and eleventh ribs. At the inner surface, which is concave, the vessels enter (fig. 506), and to it is attached a process of peritoneum, the gastro-splenic omentum: the part in front of the vessels touches the stomach; and the part behind them is in contact with the tail of the pancreas, the suprarenal capsule, and the left crus of the diaphragm.

Below it. Below the spleen is a transverse piece of the peritoneum (pleuro-colic fold), the kidney, and the beginning of the descending colon. When the stomach is distended the spleen is somewhat behind it.

Kidney, The *kidney* should be examined on the left side of the body, so that the duodenum may not be displaced. In order that it may be

seen, the descending colon and the peritoneum must be separated from the abdominal wall, and its casing of fat should be torn through with the fingers.

occupies lumbar region.

This viscus is surrounded with fat, and is situate in the lumbar region opposite the last dorsal, and the upper two or three lumbar vertebræ. Its position is somewhat oblique, and the upper end is nearer than the lower to the spinal column.

Connections.

In front of the kidney are the peritoneum and the colon; and behind it are the quadratus lumborum and psoas muscles, with the diaphragm and the last rib. Above each kidney and resting on it, is the suprarenal capsule. The inner border looks to the spine and receives the vessels.

Right highest.

Difference on opposite sides. The right kidney is placed rather lower than the left; it reaches as high as the lower border of the eleventh rib, whilst its fellow is opposite the upper border of the

Different parts before and above.

corresponding rib. In front of the right, besides the common connections before specified, is the duodenum; and before the left one is the lower end of the spleen. Above the right is the liver, and above the left the spleen.

Pancreas after.

The *connections* of the *pancreas* may be omitted for the present. This viscus is described at page 484.

THE PERITONEUM.

Peritoneum

This is the largest serous membrane in the body. Like other membranes of the kind it is a closed sac in the male, but in the female its cavity is continuous with the canals of the Fallopian

consists of a parietal and visceral layer,

tubes. One part of it lines the wall of the abdomen (parietal layer), and another is reflected over the different viscera (visceral layer) except where the vessels enter. The inner surface is smooth; but the outer is rough, when it is detached from the

and forms folds on vessels.

parts with which it is naturally in contact. The membrane forms processes or folds as it passes from viscus to viscus along the vessels; and the folds attaching the viscera to the abdominal wall consist for the most part of two layers, one on each side of the vessels.

The continuity of the sac may be traced in a horizontal and a vertical direction.

Circle of the membrane opposite umbilicus.

Horizontal circle around the abdomen. The membrane, when followed outwards from the umbilicus, surrounds partly the large intestine on the left side, and fixes it to the abdominal wall. From the colon it may be traced over the kidney as far as the middle line, where it is reflected along the front of the vessels supplying the small intestine, thence around the intestine, and back to the spine along the same vessels. Lastly, it may be pursued outwards to the right kidney, to the colon which it encircles like the left, and along the wall of the abdomen to the umbilicus.

The piece of membrane fixing the colon on each side to the abdominal wall, is named meso-colon; and that attaching the small intestine is the mesentery.

Vertical circle from above downwards. From the under surface of the liver the peritoneum may be followed along the hepatic vessels, one piece before and the other behind them to the upper border of the stomach, the two forming the small omentum. At the stomach the two pieces disunite, one passing before, and the other behind it; but beyond that viscus they are applied to each other to form the great omentum or epiploon. After descending in contact to the lower part of the abdomen they bend backwards, separating to enclose the transverse colon like the stomach; and they are then continued to the spine, giving rise to the transverse meso-colon. At the attachment of the transverse meso-colon to the abdominal wall, the two companion pieces part from each other,—one passing upwards, the other downwards.* Circle from above down: forms omentum,

The ascending piece is continued in front of the pancreas and the pillars of the diaphragm, and blends with the peritoneum on the under surface of the liver. the ascending layer;

The descending piece or layer may be followed from the transverse meso-colon over the duodenum and the great vessels on the spine (aorta and cava), till it meets with the artery to the small intestine, along which it is continued to form the mesentery, as before explained in tracing the peritoneum in a circular direction. descending layer passes to pelvis.

From the root of the mesenteric artery the peritoneum descends to the pelvis, and covers partly the viscera in that cavity. For instance, surrounding the upper part of the rectum, it attaches this to the abdominal wall by the meso-rectum: next, it is continued forwards between the rectum and the bladder in the male, or between the rectum and the uterus in the female, where it forms a pouch. Thence it passes from the pelvis over the back and sides of the bladder. In the pelvic cavity,

Lastly, the serous membrane is continued to the inguinal region, where it presents the fossæ before alluded to (p. 462); and it can be traced upwards on the wall of the abdomen, and over the diaphragm and upper surface of the liver, to the under surface of this viscus. on the front of abdomen.

FOLDS OF THE PERITONEUM. After tracing the continuity of the serous sac over the viscera, the student is to learn the chief processes or folds of the membrane in connection with the alimentary tube. The pieces of the peritoneum fixing the liver will be examined afterwards; and the processes of the viscera of the pelvis will be seen with the dissection of that cavity. Chief folds of the peritoneum.

Folds on the stomach. The processes connected with the stomach are named omenta. They are three in number:—one, small omentum, is attached to the upper curve; another, great omentum, to the lower curve; and the third, splenic omentum, is fixed to the great end of the viscus. On the stomach omenta:

* Sometimes the two pieces ascend over the transverse colon, being slightly attached to it and the transverse meso-colon, as high as the pancreas before they separate. In that case the descending layer would form a distinct mesentery for the transverse colon, like that for the small intestine.

Small omentum: situation, attachments.

The *small* or *gastro-hepatic omentum* is stretched between the under surface of the liver and the upper border of the stomach, and contains the vessels and nerves of the liver. It is formed by two pieces of the peritoneum, as before explained, and presents a free border on the right side. Behind it is the space called foramen of Winslow. Its lower edge is fixed to the small curve of the stomach; whilst its upper border is attached to the transverse fissure, as well as to the posterior half of the longitudinal fissure of the liver, blending behind with the left lateral ligament of this viscus.

Great omentum: attachments.

The *gastro-colic* or *great omentum* is the largest fold of the peritoneum, and consists of two pieces. It is attached above to the spleen and the lower border of the stomach, and descends in front of the large intestine, but lower on the left than the right side of the body. At the lower part of the abdomen the process is bent backwards, and returns to the spine, the pieces of which it is composed separating to enclose the transverse colon. The anterior part of the omental fold is separated from the posterior by a space (cavity of the omentum).

Consists of two layers.

Between its layers are contained some fat, vessels and nerves; and the power of detaching the one layer from the other diminishes with the increase of the distance from the stomach, until below they are not to be separated, and the membrane they form is thin and net-like.

Sac of the omentum: boundaries, opens into general cavity by foramen of Winslow.

Cavity of the omentum. When an opening is made through the great omentum near the stomach, and this viscus is raised, a space is seen to extend upwards to the liver, and downwards into the omentum: this is the omental cavity. In front the space is bounded by the small omentum, the stomach, and the anterior part of the great omentum. Behind it, are the posterior part of the great omentum, the transverse colon, and the ascending layer of the transverse meso-colon. This space communicates with the rest of the peritoneal cavity, through a hole (foramen of Winslow), behind the small omentum.

How vessels reach viscera.

If the sac of the omentum were perfect, it could be inflated through the foramen of Winslow. Supposing it to be detached and removed, there would not be any membrane in the way of the vessels reaching the different viscera; and it may be readily conceived how the peritoneum could be replaced on the viscera, and around the vessels without being perforated by them.

Foramen of Winslow.

The *foramen of Winslow* is the space behind the small omentum, through which the omental bag opens into the general cavity of the peritoneum. In front of it is the small omentum, and behind, are the vena cava and the spine. Above it is the liver (lobulus Spigelii); and below is the duodenum.

Splenic omentum.

The *splenic omentum* reaches from the great end of the stomach to the concave surface of the spleen, and does not consist usually of two strata or pieces, like the other omenta. It covers the vessels passing between the two viscera, and is continued inferiorly into the great omentum.

Peritoneum,

Folds on the large intestine. The large intestine is connected to

the wall of the abdomen by processes of the peritoneum (meso-colic), which are formed of two pieces, like the other folds, though they are at some distance from each other. Each part of the colon has a separate meso-colon attaching it, thus there is an ascending, a transverse, a descending, and a sigmoid meso-colon. The cæcum is fixed by a meso-cæcum, and the rectum by a meso-rectum. attaching large intestine forms

The *meso-cæcum* attaches the caput cæcum coli to the right iliac fossa. Usually the peritoneum does not surround the gut so as to form a fold behind it, but in some bodies the serous membrane furnishes a suspensory process to this part of the intestine. meso-cæcum;

By the *ascending* and the *descending meso-colon* the ascending and the descending parts of the colon are kept in place. In the folds, as in that of the cæcum, the peritoneum does not commonly surround the intestine, though it may meet behind the gut and form processes of some length. ascending, descending, meso-colon;

The upper end of the left colon has a distinct fold—*pleuro-colic*, fixing it to the wall of the abdomen. Attached by a wide end to the diaphragm opposite the eleventh or tenth rib, it passes transversely below the spleen, and forms the lower boundary of a hollow in which the spleen rests. pleuro-colic fold;

The *transverse meso-colon* is a more perfect fold than either of the others connected with the large intestine, and serves as a partition between the small intestine and the stomach, liver, and spleen. By one side it is fixed to the colon, and by the other to the abdominal wall below the pancreas. It encloses the vessels of the colon between its layers. transverse meso-colon

The *sigmoid meso-colon* is a long process of the serous membrane, and attaches the sigmoid flexure of the colon to the left iliac fossa. and sigmoid meso-colon;

The *meso-rectum* contains the hæmorrhoidal vessels and connects the rectum to the front of the sacrum. meso-rectum.

Small processes of the peritoneum are attached along the tube of the great intestine, chiefly to the transverse colon; they are the *appendices epiploïcæ*, and contain fat. Appendices epiploicæ.

Folds to the small intestine. The small intestine is not enveloped by the peritoneum after the same manner throughout. For whilst the jejunum and ileum are attached to the abdominal wall by one process (mesentery), the duodenum has special connections with the serous membrane. Peritoneal covering of small intestine.

Serous covering of the duodenum. The first part of the duodenum is surrounded by peritoneum, like the stomach. The second part is covered only in front. And the last part, which crosses the aorta, is but slightly in contact with the serous membrane; for it lies at first between the strata of the transverse meso-colon, and then beneath the superior mesenteric vessels. Peritoneum on duodenum.

Fold of the jejunum and ileum. The *mesentery* supports the rest of the small intestine, and is stronger than any other piece of the serous membrane. Its inner end is narrow, and is attached to the spine from the left side of the second lumbar vertebra to the junction of the right hip bone with the sacrum. The other end of the fold is wide, and is connected with the intestine. Between its two layers Mesentery; form, attachments.

are the superior mesenteric vessels and nerves, with lymphatic glands and lacteals.

Peritoneal folds of the liver.

Ligaments of the liver. Along the upper surface is a suspensory process of the peritoneum; and there is a wide piece along the posterior border.

Suspensory ligament:

The *suspensory* or *falciform ligament* is placed between the upper convex surface of the liver and the parietes of the abdomen. It is

shape,

triangular in shape, with its base forwards. The lower border is

attachments,

concave, and is attached to the liver; whilst the upper border is

contains

convex, and is connected to the abdominal wall on the right of the linea alba, and to the under surface of the diaphragm. In its base or free part is the remains of the umbilical vein, which is named the *round ligament.*

round ligament:

how formed.

This fold allows the umbilical vein to reach the liver without piercing the peritoneum; and with a little care the dissector will be able to detach the serous membrane from the vein, and to trace it on each side into the suspensory ligament.

Coronary ligament

The *coronary ligament* is a short but wide process of the peritoneum, which connects the hinder edge of the liver to the diaphragm. It reaches all across the liver, but at each side it is enlarged, and forms a triangularly-shaped piece; to these larger portions of it the terms right and left lateral ligaments have been applied.

gives rise to left and

The *left lateral ligament* is attached to the liver above the edge of the left lobe, and is formed by two pieces of peritoneum, which are in contact; it lies in front of the œsophagean opening in the diaphragm.

right lateral ligament.

The *right lateral ligament* lies deeply in the hypochondriac region, in front of the vena cava inferior: it consists of two pieces of peritoneum not touching each other.

MESENTERIC VESSELS AND SYMPATHETIC NERVE.

Examine first vessels to intestine.

Directions. The vessels and nerves (mesenteric) which are distributed to the greater part of the alimentary tube, may be first dissected. After these have been examined, and the connections of the aorta and vena cava have been learnt, most of the intestine can be taken out to give room for the display of the viscera in the upper part of the abdomen.

Mesenteric vessels.

MESENTERIC VESSELS. The superior and inferior mesenteric arteries are two large branches of the aorta, which supply the intestine, except a part of the duodenum and the lower end of the rectum. Each is accompanied by a vein, and by a plexus of the sympathetic nerve.

Dissection of superior mesenteric,

Dissection. (fig. 141). For the dissection of the superior mesenteric vessels and nerves, the transverse colon and the great omentum are to be placed on the margin of the ribs, and one layer (anterior) of the mesentery is to be removed. Whilst tracing the branches of the artery to the small intestine, corresponding veins,

veins,

and offsets of the sympathetic nerve on the arteries, will be met

with ; these last are removed in cleaning the vessels. Mesenteric glands and a few lacteal vessels will come into view at the same time.

The branches from the right side of the vessel to the large intestine are to be next followed under the peritoneum : and after all the branches have been cleaned, the trunk of the artery should be traced back beneath the pancreas. The plexus of surrounding nerves should be also defined. and nerves.

The *superior mesenteric artery* (fig. 141, *a*) supplies branches Superior mesenteric artery,

Fig. 141.*

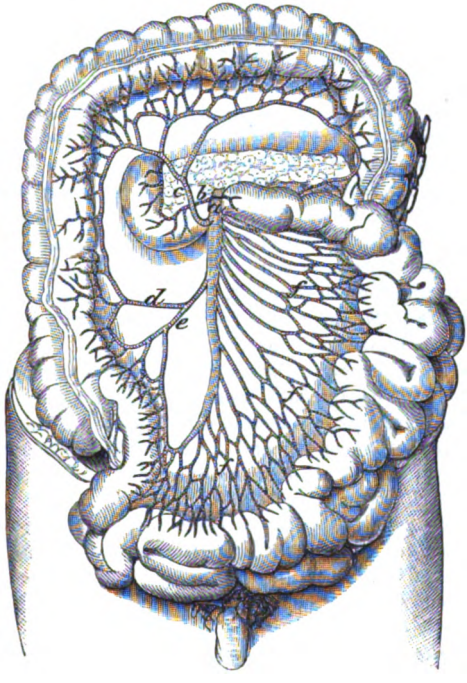

wholly to the small intestine beyond the duodenum, and to half the large intestine, viz., as far as the end of the transverse colon.

Arising from the aorta near the diaphragm, the vessel is directed downwards between the layers of the mesentery, forming an arch with the convexity to the left side, and terminates in offsets to the cæcum and the end of the small intestine. At first the artery lies beneath the pancreas and the splenic vein ; and as it descends to the mesentery it is placed in front of the duodenum and the left courses to intestine in the mesentery, connections

* Superior mesenteric artery and its branches (Tiedemann). *a*. Superior mesenteric. *b*. Inferior pancreatico-duodenal. *c*. Middle colic. *d*. Right colic. *e*. Ileo-colic. *f*. Intestinal branches to the jejunum and ileum.

renal vein. This vessel is surrounded by the mesenteric plexus of nerves, and is accompanied by the vein of the same name.

and branches. *Branches.* Whilst the vessel is covered by the pancreas it gives a small branch to that body and the duodenum. Its other branches are intestinal: those from the left or convex side of the vessel (rami intestinales) are furnished to the jejunum and ileum; and those from the opposite side supply the colon, and are named colic arteries.

Pancreatico-duodenal. *a.* The *pancreatico-duodenal branch* (inferior) is of small size (fig. 141, *b*); after giving twigs to the pancreas, it runs to the right along the concavity of the duodenum, and anastomoses with the other duodenal branch (p. 486).

Branches to small intestine: number and arrangement in arches, *b.* The *intestinal branches* for the jejunum and ileum (fig. 141, *f*) are about twelve in number, and pass from the left side of the artery between the layers of the mesentery. About two inches from their origin the branches bifurcate, and the resulting pieces unite with similar offsets from the collateral arteries, so as to form a series of arches. From the convexity of the arches other branches take origin, which divide and unite as before. This process is repeated four or five times between the origin and the distribution, but at each branching the size of the vessels diminishes. From the distribution on the gut. last set of arches twigs are sent to the intestine on both aspects of the tube, and anastomose round it.

Arteries of large gut. The *branches to the large intestine* are three in number, ileo-colic, right colic, and middle colic arteries.

Ileo-colic branch ends on cæcum. *c.* The *ileo-colic* artery (*o*) arises from the right side of the trunk, and divides at the cæcum into branches which encircle the head of the colon. A descending offset is distributed to the lower end of the ileum, and to the cæcum and the vermiform appendix; whilst an ascending offset supplies the beginning of the ascending colon, and anastomoses with the right colic artery.

Right colic branch supplies ascending colon. *d.* The *right colic artery* (*d*) is commonly an offset of the preceding, instead of a separate branch from the trunk. Near the ascending colon it divides into ascending and descending pieces, which anastomose with the ileo-colic artery on the one side, and with the middle colic on the other.

Middle colic branch passes to transverse colon; *e.* The *middle colic branch* (*c*) springs from the upper part of the artery, and entering between the layers of the transverse mesocolon divides into two diverging branches: the right one anastomoses with the artery to the ascending colon, and the left inosculates on the descending colon with a left colic branch (fig. 142, *c*) of the branches form arches. inferior mesenteric artery. The intestinal twigs are united in arches before entering the gut, like those to the small intestine.

Superior mesenteric vein, The *superior mesenteric vein* (fig. 144, *b*) commences in that part of the intestinal tube to which the artery is distributed. Its radicles unite into one trunk, which accompanies the artery beneath the pancreas, and there joins the splenic vein to form the vena portæ.

and branches. At the lower border of the pancreas it receives the right gastro-epiploic branch of the stomach, and the pancreatico-duodenal veins (fig. 144, *c*.)

The *mesenteric lymphatic glands* are numerous between the layers of the mesentery. An upper group lies by the side of the artery, and contains the largest glands; and a lower group, near the intestine, is lodged in the intervascular spaces. The chyliferous vessels of the small intestine, and the absorbents of the part of the large intestine supplied by the superior mesenteric artery, pass through the mesenteric glands in their course to the thoracic duct.

Mesenteric glands: lymphatics entering them.

Fig. 142.*

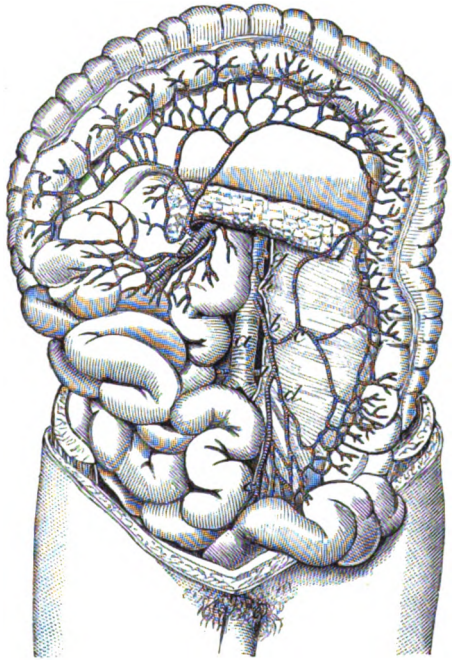

Along the side of the ascending and the transverse colon are a few other small lymphatic glands *meso-colic*, which receive some absorbents of the large intestine.

Meso-colic glands.

Dissection (fig. 142). By drawing the small intestine over to the right side, the dissector will observe the inferior mesenteric artery on the front of the aorta a little above the bifurcation. The peritoneum should be removed from its surface, and the branches should be traced outwards to the remaining half of the large intestine: a part of the artery enters the pelvis, but this will be dis-

Dissection of inferior mesenteric artery,

* The lower mesenteric artery, and the aorta, seen by turning aside the upper mesenteric artery and the small intestine (Tiedemann). *a.* Aorta. *b.* Inferior mesenteric artery. *c.* Left colic. *d.* Sigmoid, and *e*, Superior hæmorrhoidal branches. *f.* Upper mesenteric. *g.* Renal. *h.* Spermatic of the left side.

sected afterwards. On the artery and its branches the inferior mesenteric plexus of nerves ramifies.

and vein: The mesenteric vein is to be followed upwards, away from the trunk of the artery, to its junction with the splenic, or with the superior mesenteric vein.

aortic plexus. On the aorta the dissector will meet with a plexus of nerves, which is to be left uninjured.

Inferior mesenteric artery, The *inferior mesenteric artery* (fig. 142, *b*) supplies branches to the large intestine beyond the transverse colon, and communicating with the superior mesenteric, assists to maintain the chain of anastomosis along the intestinal tube.

origin, This vessel is of smaller size than the superior mesenteric, and arises from the aorta, from one to two inches above the bifurcation.

course, At first the vessel descends on the aorta, and crosses the left common iliac artery, as it courses to the pelvis to end in branches for the rectum (superior hæmorrhoidal). The following

and branches. *branches* are furnished by it to the descending colon and the sigmoid flexure.

Left colic branch to the descending colon. *a.* The *left colic artery* (*c*) ascends in front of the left kidney, and divides into an ascending and a descending branch for the supply of the descending colon: by the ascending offset it anastomoses with the middle colic branch of the superior mesenteric.

Sigmoid branch *b.* The *sigmoid artery* (*d*) is distributed to the sigmoid flexure, and divides into offsets which anastomose above with the preceding

to sigmoid flexure. colic, and below with the hæmorrhoidal branch. Here, as in the rest of the intestinal tube, arches are formed by the arteries before they reach the intestine.

Branch to rectum. *c.* The *superior hæmorrhoidal artery* (*e*) enters between the layers of the meso-rectum, and is distributed to the lower end of the great intestine: it will be described in the dissection of the pelvis.

Inferior mesenteric vein. The *inferior mesenteric vein* (fig. 144, *d*) begins in the part of the great intestine to which its companion artery is distributed, and ascends along the psoas muscle to open into the splenic vein beneath the pancreas. Occasionally it joins the superior mesenteric vein.

Veins no valves. Both mesenteric veins are without valves, and may be injected from the trunk to the branches, like an artery.

Lymphatic glands. *Lymphatic glands* are ranged along the descending colon and the sigmoid flexure. The absorbents of the intestine, after passing through those glands, enter the left lumbar lymphatic glands.

Plexuses of the sympathetic to the viscera. SYMPATHETIC NERVE. The following plexuses of the sympathetic on the vessels, viz., superior mesenteric, aortic, spermatic, and inferior mesenteric, are derived from the solar plexus beneath the stomach. The remaining portion of the sympathetic nerve in the abdomen will be subsequently referred to (p. 489.).

Dissection of *Dissection.* On the two mesenteric arteries the dissector will have made out, already, the plexuses of nerves distributed to the intestinal tube beyond the duodenum.

aortic plexus, and He has now to trace on the aorta the connecting nerves between the mesenteric plexuses, by taking the peritoneum from the aorta

between the mesenteric vessels. From the upper part of the aortic plexus an offset is to be followed along the spermatic artery; this may be done, on the left side, where the vessel is partly laid bare.

By detaching the peritoneum from the front of the sacrum, and following downwards, over the iliac arteries, the nerves from the aortic plexus and the lumbar ganglia, the dissector will arrive at the hypogastric plexus, opposite the top of the sacrum. hypogastric plexus.

The *superior mesenteric plexus* is a large bundle of nerves, and is distributed to the same extent of the intestinal tube as the mesenteric artery. The nerves surround closely the artery with a sheath, but near the intestine some of them leave the vessels, and divide and communicate before entering the gut. *Branches.* The offsets form plexuses around the arterial branches, viz., intestinal nerves to the small intestine; and an ileo-colic, a right colic, and a middle colic plexus to the large intestine. Superior mesenteric plexus is on artery of same name; secondary plexuses.

The *aortic plexus* is the network of nerves covering the aorta below the superior mesenteric artery; it is stronger on the sides than the front of the aorta, in consequence of its receiving accessory branches from the lumbar ganglia, especially the left. Above, the plexus derives an offset, on each side of the aorta, from the solar and renal plexuses. It ends inferiorly, on each side, in branches which cross the common iliac artery, and enter the hypogastric plexus of the pelvis. From it offsets are furnished to the spermatic and inferior mesenteric arteries. Aortic plexus is derived from solar: offsets.

The *spermatic plexus*, formed by roots from both the aortic and the renal plexus, runs on the spermatic artery to the testicle; in the cord it joins other filaments on the vas deferens. Spermatic plexus:

In the female, the nerves on the ovarian (spermatic) artery are furnished to the ovary and the uterus. in female.

The *inferior mesenteric plexus* supplies the part of the intestinal tube to which its artery is distributed. This plexus is furnished from the left side of the aortic plexus; and the nerves composing it are whiter and larger than in either of the preceding plexuses of the sympathetic. Near the intestine (sigmoid flexure) the branching of the nerves and the union of contiguous twigs are well marked. *Branches.* Its offsets (plexuses) are named from the arteries they accompany, viz., left colic, sigmoid, and superior hæmorrhoidal: they ramify on those vessels, and have a like distribution. Inferior mesenteric plexus; nerves join like the vessels; secondary plexuses.

The *hypogastric plexus*, or the large prevertebral centre for the supply of sympathetic nerves to the viscera of the pelvis, is situate in front of the upper part of the sacrum. It is developed more on the sides than in the centre; and the nerves, which are large and flat, have a plexiform arrangement, but without any intermixed ganglionic masses. Hypogastric plexus: situation,

By its upper part it receives the nerves on the aortic, and is joined by some filaments from one or two of the upper sacral ganglia. Inferiorly the plexus ends in two portions, right and left, the last being the largest: each is continued forwards by the side of the internal iliac artery to the pelvic plexus of the same side, and to the viscera. receives aortic plexus and ends in pelvic viscera.

CONNECTIONS OF AORTA AND VENA CAVA.

Aorta and cava.

Before the viscera are removed from the body, the connections of the *abdominal aorta* and *vena cava* may be learnt.

Dissection of aorta,

Dissection. To see the aorta above the origin of the superior mesenteric artery, it will be necessary to detach the great omentum from the stomach, without injuring the gastro-epiploïc artery along the great curve; and after raising the stomach and the spleen, to remove the peritoneum from the surface of the pancreas. A short arterial trunk (cœliac axis) above the pancreas is not to be quite cleaned now, otherwise the nerves about it would be destroyed.

and vena cava.

The vena cava on the right side of the aorta may be followed as far as the posterior border of the liver, where it disappears. The connections of its upper end can be better observed after the dissection of the vessels of the liver.

Aorta lies on middle of spine.

The *aorta* enters the abdomen between the pillars of the diaphragm, and divides into iliac arteries opposite the left side of the fourth lumbar vertebra. At its beginning the vessel occupies the middle line of the spine, but gradually inclines to the left as it descends.

Parts around.

In the abdomen the aorta lies behind all the viscera; but it is crossed more immediately by the pancreas and duodenum, which touch it without the intervention of peritoneum. Its connections are the following: at first it is covered by the solar plexus, and by the pancreas and the splenic vein; still lower (beyond the superior mesenteric artery) by the left renal vein and the duodenum; and thence to its termination by the peritoneum and the aortic plexus. The vessel lies on the lumbar vertebræ, with the pillars of the diaphragm embracing it at the beginning. To its right side is the vena cava. For its relation to other deep parts see p. 533.

Vena cava; extent;

The *vena cava inferior* commences on the right side of the fifth lumbar vertebra by the union of the common iliac veins, and reaches thence to the heart.

connections; is by the side of the aorta, except above.

The venous trunk is placed on the right side of the vertebral column. It lies close to the aorta, and is concealed by the same viscera as high as the crus of the diaphragm; but above that spot it is inclined away from the artery, and ascending on the right of the crus of the diaphragm, is imbedded in the posterior edge of the liver for an inch or more. Lastly, it leaves the abdomen by an aperture in the tendinous centre of the diaphragm, on the right of, and higher than the aortic opening.

Arteries crossing it; vein and nerves.

Its connections with vessels are not the same as those of the aorta. Beneath it are the right lumbar, renal, capsular, and diaphragmatic arteries; and crossing over it below the kidney is the spermatic. Superficial to it beneath the pancreas is the beginning of the vena portæ. Offsets of the solar plexus of nerves descend on it, as on the aorta.

CONNECTIONS OF THE DUODENUM AND PANCREAS.

Dissection. To see satisfactorily the duodenum and the pancreas the intestinal tube, beyond the duodenum, is to be removed in the following way:—a double ligature is to be placed on the upper part of the jejunum, another on the lower end of the sigmoid flexure of the colon, and the gut is to be cut through between the pieces of string where it is tied. The detached piece of the intestinal tube is to be taken away by cutting through the vessels, and the peritoneum connecting it to the wall of the abdomen. After it has been separated, it is to be set aside for future study whilst the body is turned. Remove intestine

The student should moderately inflate the stomach and duodenum from the cut extremity of the latter, and remove the loose peritoneum and the fat; whilst cleaning them, he should lay bare the larger vessels and nerves. to see the duodenum,

On turning upwards the stomach the pancreas may be traced from the spleen on the one hand to the duodenum on the other (fig. 143). By pulling forwards the duodenum, the common bile duct may be found, posteriorly, between the intestine and the head of the pancreas; and some of the pancreas may be removed, to show its duct entering the duodenum. and pancreas, with duct.

DUODENUM (fig. 143, D). The first part of the small intestine, or the duodenum, begins at the pyloric end of the stomach, and crossing the spinal column, ends on the left side of the second lumbar vertebra. It makes a curve around the head of the pancreas, and occupies the right hypochondriac, right lumbar, and umbilical regions of the abdomen. From its winding course around the pancreas it is divided into three portions—superior transverse, vertical, and inferior transverse. Extent of duodenum; course and situation. Division.

The *superior transverse part* is free and moveable, like the stomach; it measures about two inches in length, and is directed from the pylorus to the neck of the gall bladder, ascending slightly between the one point and the other. In front it is overlapped by the liver, as well as by the gall bladder when this is distended; and behind it are the bile duct and the vena portæ. First part is shortest, and is moveable.

The *vertical part* is fixed almost immoveably by the peritoneum and the pancreas. It is nearly three inches in length, and descends from the gall bladder as far as the third lumbar vertebra. Superficial to it is the right bend of the colon; and beneath it are the kidney and vessels. On its inner side is the head of the pancreas, with the common bile-duct. The ducts of the liver and pancreas open into this portion of the duodenum. Second part is fixed, and rests on the kidney.

The *inferior transverse part* is the longest of the three, and is continued across the spinal column to end in the jejunal portion of the small intestine. As it crosses the spine, it ascends from the third to the level of the second lumbar vertebra, and lies between the layers of the transverse meso-colon. It has the following connections with things around:— The third part is the longest, and is moveable:

parts around it. In front of it are the superior mesenteric vessels with their plexus of nerves. Beneath it lie the vena cava and the aorta, with the pillars of the diaphragm; and the left renal vein is sometimes between it and the aorta. Above it is the pancreas.

Form and situation of the pancreas. PANCREAS (fig. 143, E). The pancreas is situate behind the stomach, and has numerous and complicated connections. Of an elongated form, it extends across the spine from the spleen to the duodenum, and occupies the left hypochondriac, the umbilical, and the right lumbar region of the abdomen.

Its connections by the surfaces, The gland is covered anteriorly by the ascending layer of the transverse meso-colon. It is in contact posteriorly with the aorta, the vena cava, and the pillars of the diaphragm; and it conceals the splenic vein and the beginning of the vena portæ.

borders, Projecting above the upper border, near the centre, is the arterial trunk of the cœliac axis: to the left of that vessel, along the same border, is placed the splenic artery; whilst to the right of it, lie the hepatic artery and the first part of the duodenum. At the lower border the superior mesenteric vessels emerge opposite the cœliac axis; to the right of that spot the third part of the duodenum is found, and to the left, the inferior mesenteric ascending to join the splenic vein.

and extremities. The left end or the tail of the pancreas touches the spleen, and is placed over the left kidney. The right extremity or the head is received into the concavity of the duodenum, the two being partly separated by the common bile duct and the pancreatico-duodenal arteries. This part projects above and below the body of the gland, like the head of a hammer beyond the handle; and the lower projecting piece is directed to the left along the duodenum beneath the superior mesenteric vessels.

CŒLIAC AXIS AND VENA PORTÆ.

Arteries of viscera. A short branch of the aorta,—the cœliac axis, furnishes arteries to the stomach and duodenum, the liver, pancreas, and spleen; it subdivides into three chief branches, coronary, hepatic, and splenic.

Veins. The veins corresponding with the arteries (except the hepatic) are collected into one trunk—the vena portæ.

How to dissect cœliac axis and coronary, *Dissection.* The vessels have been in part laid bare by the previous dissection, and in tracing them out fully the student should spare the plexuses of nerves around each. Supposing the liver well raised, he may first follow to the left side the small coronary artery, and show its branches to the œsophagus and the

hepatic, stomach. Next the hepatic artery, with the vena portæ and the bile duct, may be traced to the liver and the gall bladder; and a considerable branch of it should be pursued beneath the pylorus to

and splenic. the stomach, duodenum, and pancreas. Lastly, the splenic artery, which lies along the upper border of the pancreas, is to be cleaned; and its branches to the pancreas, stomach, and spleen should be

defined; this is a difficult task without the aid of some one to hold aside the stomach and spleen.

The veins will have been dissected for the most part with the arteries; but the origin of the vena portæ is to be made out beneath the pancreas, and in front of the vena cava. Veins.

The CŒLIAC AXIS (fig. 143, *c*) is the first visceral branch of the abdominal aorta, and arises between the pillars of the diaphragm. It is a short thick trunk, about half an inch long, which projects above the upper border of the pancreas, and is surrounded by the solar plexus of the sympathetic. Its branches—coronary, hepatic, and splenic—radiate from the trunk (whence the name axis) to their distribution to the surrounding viscera. Cœliac axis supplies the three following:—

a. The *coronary artery* (*d*) is the smallest of the three, and passes between the layers of the little omentum to the left end of the stomach. At that spot it furnishes some œsophageal branches, and turns from left to right, along the upper border of the stomach, to anastomose with a branch (pyloric, *o*) from the hepatic artery. Its offsets to the œsophagus and the stomach are thus distributed:— Coronary, which gives

Œsophageal branches ascend on the gullet through the opening in the diaphragm, supplying that tube; and they anastomose on it with branches of the thoracic aorta. offsets to the œsophagus

Gastric branches are given to both sides of the stomach, and those on the left end communicate with twigs (vasa brevia) of the splenic artery. and the stomach.

b. The *splenic artery* (*e*) is the largest branch of the cœliac axis in the adult. It is a tortuous vessel, and runs almost horizontally to the spleen, along the upper border of the pancreas. Near the spleen it divides into terminal branches, about seven in number (from four to ten), which enter that viscus by the surface towards the stomach. It is accompanied by the splenic vein, which is below it, and it distributes branches to the pancreas and the stomach. Splenic artery supplies the spleen,

Pancreatic branches. Numerous small branches are supplied to the gland; and one of these, *art. pancreatica magna*, arises near the left end, and runs to the right in the substance of the viscus with the duct. the pancreas by large and small twigs,

Branches for the stomach arise from the divisions of the artery near the spleen. Some of these, *vasa brevia*, turn upwards to the left end of the stomach, beneath the gastro-splenic omentum and ramify in the coats of that organ. and the stomach by vasa brevia,

Another longer branch. *art. gastro-epiploïca sinistra* (*f*) turns to the right between the layers of the great omentum along the great curve of the stomach, and inosculates with the right gastro-epiploïc branch of the hepatic artery. This artery distributes twigs to both surfaces of the stomach, and between the pieces of peritoneum forming the great omentum. and left gastro-epiploïc.

c. The *hepatic artery* (*g*) is intermediate in size between the other two, and is encircled by the largest plexus of nerves. In its course to the liver the vessel is bent first to the right towards the small end of the stomach, where it supplies its principal branches (superior Hepatic artery; courses to the liver,

in which it ends, pyloric and gastro-epiploïc). It ascends then between the layers of the little omentum, on the left side of the bile duct and vena portæ, and divides near the transverse fissure of the liver into two—the

and supplies right and left hepatic. *Branches* are distributed not only to the liver, but freely to the stomach, the duodenum, and the pancreas, as below :—

offsets to the stomach, The *superior pyloric branch* (*o*) descends to the upper border of the stomach, and running from right to left anastomoses with the

Fig. 143.*

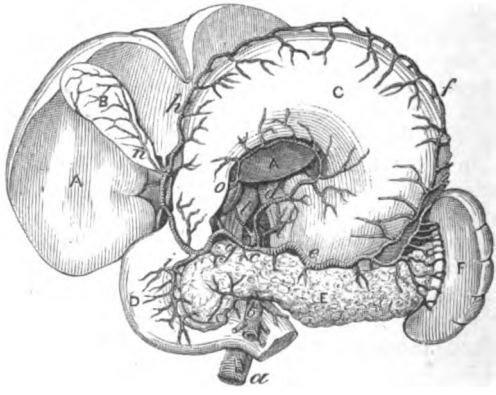

coronary artery ; it distributes small arterial twigs on both surfaces of the stomach.

to the stomach and duodenum, viz. :— The *right gastro-epiploïc branch* †(*h*) (art. gast. epiploïca dextra) descends beneath the duodenum near the pylorus, and turning to the left along the great curvature of the stomach, inosculates with the left gastro-epiploïc of the splenic artery. To the surfaces of the stomach some offsets are given ; and others descend between the layers of the omentum. It furnishes the following named branches to the stomach, and the pancreas and duodenum :—

inferior pyloric, Small *inferior pyloric* branches end in the small extremity of the stomach.

and pancreatico-duodenal. The *pancreatico-duodenal branch* (*i*, superior) arises opposite the duodenum, and runs between the intestine and the pancreas ; it anastomoses below with the pancreatico-duodenal branch (inferior) of the superior mesenteric (fig. 141, *b*): both the duodenum and the pancreas receive offsets from this vessel. On the posterior aspect

* View of the cœliac axis, and of the viscera to which its branches are supplied (Tiedemann). A. Liver. B. Gall-bladder. C. Stomach. D. Duodenum. E. Pancreas. F. Spleen. *Vessels : a.* Aorta. *b.* Upper mesenteric. *c.* Cœliac axis. *d.* Coronary. *e.* Splenic. *f.* Left gastro-epiploïc. *g.* Hepatic. *h.* Right gastro-epiploïc. *i.* Superior, and *k,* inferior pancreatico-duodenal. *l.* Diaphragmatic arteries. *n.* Cystic. o. Superior pyloric.

† This artery is named commonly gastro-duodenal as far as to the spot where it gives off the branch to the duodenum and pancreas.

of the same viscera is another small artery of the pancreatico-duodenal with a similar position and distribution.

The *hepatic branches* (right and left) sink into the liver at the transverse fissure, and ramify in its substance :— Branches to the liver,

The *right branch* is divided when about to enter the transverse fissure, and supplies the following small artery to the gall bladder ; one for the right lobe and gall bladder,

Fig. 144.*

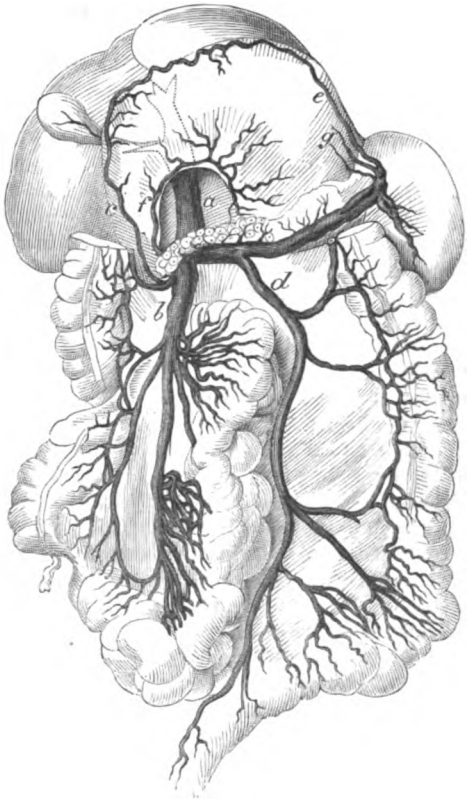

the *cystic* artery (*n*) bifurcates on reaching the neck of the gall bladder, and its two twigs ramify on the opposite surfaces.

The *left branch* is smaller than the other, and enters the liver at the left end of the transverse fissure : a branch to the Spigelian lobe of the liver arises from this piece of the artery. and one for the left lobe.

PORTAL VEINS. The veins of the intestinal tube, and of the spleen Portal veins :

* Vena portæ and the veins joiniug it (Henle : Anatomie des Menschen).
a. Trunk of the vena portæ. *b*. Upper mesenteric. *c*. Right gastro-epiploïc.
d. Inferior mesenteric. *e*. Left gastro-epiploïc. *f*. Coronary of the stomach.
g. Vasa brevia.

and pancreas, pour their blood into the vena portæ. The two mesenteric veins and their branches have been referred to (p. 478); and the two following, with the trunk of the portal vein, remain to be noticed.

coronary from the stomach;

The *superior coronary vein* (fig. 144, *f*) lies along the upper border of the stomach. It begins in the œsophagus and the left end of the stomach and joins the vena portæ at the pylorus.

splenic from the spleen,

The *splenic vein* (fig. 144) is large in size, and is formed by the union of branches from the spleen. It takes much the same course as the artery, but below that vessel, and runs beneath the pancreas to the front of the vena cava, where it joins the superior mesenteric vein (*b*) to form the vena portæ.

stomach, pancreas, and intestine.

Between its origin and termination it receives branches corresponding with the following arteries:—vasa brevia (*g*), left gastro-epiploïc (*e*), and pancreatic. The inferior mesenteric vein (*d*) opens into it about its middle.

Vena portæ: its origin,

The *vena portæ* (fig. 144, *a*) is formed by the union of the splenic and superior mesenteric veins. Its origin is placed in front of the vena cava, but beneath the pancreas and two inches from the right

length, and termination.

end. The vessel is about four inches long, and is directed upwards in the small omentum, behind the bile duct and the hepatic artery, to the transverse fissure of the liver, where it divides into a right and a left branch.

Accessory

In its course it is joined by the coronary vein (*f*), and by the cystic vein near the liver.

and terminal branches.

The *right branch* enters the transverse fissure to ramify in the right lobe of the liver.

The *left branch* is distributed to the left half of the liver, and gives a small branch to the Spigelian lobe.

Vena portæ wants valves; resembles an artery.

This vein commences by roots in some viscera of the abdomen, like any other vein, but it is deficient in valves; and it ramifies through the structure of the liver in the same manner as an artery. Its radicles communicate with the systemic veins on some parts of the intestinal tube, but more particularly on the rectum.

Hepatic duct.

BILE DUCTS. Two *hepatic ducts* issue at the transverse fissure of the liver (fig. 156), one from the right and another from the left lobe, and unite to form the following:—

Common hepatic duct.

The *common hepatic duct* is an inch and a half long, and receives at its termination the duct of the gall bladder, the union of the two giving origin to the common bile duct.

Common bile duct; length and course.

The *common bile duct* (ductus communis choledochus) is about three inches long. It descends almost vertically beneath the upper transverse portion of the duodenum; then passing between the

Termination:

pancreas and the vertical piece of the duodenum, it opens into this portion of the intestine at the inner side, and above the middle. Whilst in the small omentum the duct lies to the right of the hepatic artery, and somewhat before the portal vein.

joined by pancreatic.

Before piercing the coats of the intestine it is joined commonly by the pancreatic duct, but the two may enter the duodenum separately.

SYMPATHETIC AND VAGUS NERVES.

SYMPATHETIC NERVE. In the abdomen, as in the thorax, the sympathetic nerve consists of a gangliated cord on each side of the vertebral column; and of prevertebral centres or plexuses, which furnish branches to the viscera. General disposition of nerves.

Two prevertebral plexuses exist in the abdomen. One of these, the epigastric, is placed behind the stomach, and supplies nerves to all the viscera above the cavity of the pelvis. The other, the hypogastric plexus, is situate in the pelvis, and distributes nerves to the pelvic viscera. Two large centres, solar and hypogastric.

The knotted or gangliated cord will be met with in a subsequent stage of the dissection; and only the great solar plexus with its offsets is to be now examined.

Dissection. To denude the epigastric plexus, the following dissection is to be made:—After the air has been let out of the stomach and duodenum, the portal vein, the common bile duct, and the gastro-epiploïc vessels are to be cut through near the pylorus; and the stomach, duodenum, and pancreas are to be drawn over to the left side. On raising the liver the vena cava appears: the vein is to be cut across above the junction of the renal vein with it, and the lower end is to be drawn down with hooks. How to lay bare solar plexus,

Beneath the vein the dissector will find the large reddish semilunar ganglion; and mixed up with the nerves of the plexus are numerous lymphatic glands, with a dense tissue, which require to be removed with care. From its inner part he can trace the numerous nerves and ganglia around the cœliac and superior mesenteric arteries, and the secondary plexuses on the branches of those arteries. From the outer part of the ganglion offsets are to be followed to the kidney, the suprarenal body, and the diaphragmatic arteries. At its upper end the junction with the large splanchnic nerve may be seen; and deeper than the last, one or two smaller splanchnic nerves may be observed in a fissure of the diaphragm, which throw themselves into the cœliac and renal plexuses. and the semilunar ganglia.

The student should then trace the ending of the pneumogastric nerves on the stomach. The left nerve will be found at the upper border in front near the œsophagus; and the right nerve will be seen at a corresponding point on the opposite aspect. Branches from the right nerve are to be followed to the plexus of the sympathetic by the side of the cœliac axis; and from the left, to the hepatic plexus. Follow the ending of the vagus nerves.

The EPIGASTRIC or SOLAR PLEXUS is a large network of nerves and ganglia, which lies in front of the aorta and the pillars of the diaphragm: it fills the space between the suprarenal capsules of opposite sides, and extends downwards to the pancreas, surrounding the cœliac axis and the superior mesenteric artery. The plexus is connected on each side with the large and small splanchnic nerves; and it is joined also by an offset of the right pneumo-gastric nerve. Large branches are furnished to the different viscera along the vessels. Solar plexus; appearance, extent; gives offsets on blood-vessels.

Semilunar ganglia: situation; form.

The *semilunar ganglia*, one on each side, are the largest in the body, and each is joined at the upper end by the great splanchnic nerve. Each is situate at the outer part of the plexus, close to the suprarenal body, and on the pillar of the diaphragm: the ganglion on the right side is beneath the vena cava. Irregular in shape, the mass is oval, or divided into smaller ganglia: from its outer side nerves are directed to the kidney and the suprarenal capsule.

Several offsets of the plexus.

Offsets of the plexus. The nerves supplied to the viscera form plexuses around the vessels; thus there are cœliac, mesenteric, renal, spermatic, diaphragmatic, &c.

Plexus to the diaphragm has a ganglion on right side.

Diaphragmatic plexus. This plexus comes from the upper end of the semilunar ganglion, but it soon leaves the artery to enter the substance of the diaphragm: a communication takes place between the phrenic nerve of the cervical plexus (p. 73) and these branches of the sympathetic. On the right side is a small ganglion where the plexus is joined by the spinal nerve; and from it filaments are supplied to the vena cava and the suprarenal body: this ganglion is absent on the left side. (Swan.)

Suprarenal nerves.

The *suprarenal nerves* are very large and numerous, in comparison with the size of the viscus supplied, and are directed outwards to the suprarenal body. One of the splanchnic nerves communicates with this plexus.

Renal plexus joins spermatic.

The *renal plexus* is derived from the semilunar ganglion and outer side of the plexus, and is joined by the smallest splanchnic nerve. The nerves surround the renal artery, having small ganglia on them, and enter the kidney with the vessels. An offset is given from the renal to the spermatic plexus (p. 481).

Cœliac plexus divides like the artery, into coronary, splenic, and hepatic:

The *cœliac plexus* is a direct continuation of the plexus around its artery: it is joined by the small splanchnic nerve on each side, and by an offset from the right pneumo-gastric nerve. The plexus divides like the artery into three offsets—coronary, splenic, and hepatic.

a. The *coronary plexus* accompanies the vessel of the same name to the upper border of the stomach, where it ends: it communicates with the left vagus nerve.

b. The *splenic plexus* furnishes nerves to the pancreas, and to the stomach along the left gastro-epiploïc artery: and it is joined by an offset from the right pneumo-gastric nerve.

c. The *hepatic plexus* is continued on the vena portæ, the hepatic artery, and the bile duct into the liver, and ramifies on those vessels: in the small omentum the plexus is joined by offsets from the left vagus. The following secondary plexuses are furnished around the branches of the hepatic artery, and have the same name and distribution as the vessels:

the last has secondary plexuses, viz.: pyloric, gastro-epiploïc, and duodenal: cystic.

A *pyloric* plexus is distributed along the upper border of the stomach.

Two other plexuses—*gastro-epiploïc* (right) and *pancreatico-duodenal*, correspond in distribution with the branches of each artery.

A *cystic* plexus ramifies in the coats of the gall bladder with the artery.

The remaining offsets of the plexus, viz., superior and inferior mesenteric, aortic, and spermatic, have been already noticed (p. 481); but the derivation of the superior mesenteric and aortic plexuses from the epigastric centre can be now seen.

Ending of large splanchnic nerve,

Ending of the splanchnic nerves. The *large nerve* perforates the crus of the diaphragm, and generally ends altogether in the semi-lunar ganglion.

small,

The *small nerve* comes through the same opening in the diaphragm as the preceding, and joins the cœliac plexus.

and smallest.

The *smallest nerve*, which is often absent, throws itself into the renal plexus.

Ending of the vagus nerve. The pneumo-gastric nerves end in the stomach:—

Ending of left vagus

The *left* nerve divides into branches, which extend along the small curvature, and over the front of the stomach; these send offsets to the hepatic plexus.

and right.

The *right* nerve is distributed to the posterior surface of the stomach near the upper border; it communicates with its fellow, and with the cœliac and splenic plexuses.

Prepare for turning the body by

Dissection. Most of the viscera are now to be removed from the abdomen, in order that the body may be turned for the dissection of the Back and lower limbs.

removing the viscera.

The stomach and the spleen, with the duodenum and the pancreas, are to be taken away together by cutting through the œsophagus near the diaphragm, as well as the vessels and nerves they receive. The liver is to be removed from the abdomen by dividing its ligaments, and incising the vena cava between the posterior border and the diaphragm.

At the same time the left testicle, and the right kidney with the suprarenal body, should be removed for examination whilst the body is turned; the former can be taken out by cutting through the spermatic cord, and the latter by dividing its vessels about the middle.

Directions for the dissector.

Directions. Supposing the body to be now turned for the dissection of the Back, and to lie with the face downwards for the usual time, the dissector may look first to the fascia lumborum, which is described in the Dissection of the Back, p. 385.

The rest of the time should be occupied in learning the viscera included in the following Section.

Section IV.

ANATOMY OF THE VISCERA OF THE ABDOMEN.

THE STOMACH.

Definition,

The stomach is the dilated part of the alimentary tube between the œsophagus and the small intestine, into which the masticated food is received to be changed into chyme.

Separate and blow up the stomach.

Dissection. To see the form, the stomach must be blown up moderately, and the surface cleaned; but, previously, let the student detach the spleen, and cut through the duodenum close to the pylorus.

Form, direction, size, divisions.

Form and Divisions. The stomach is somewhat conical in form (fig. 145). Its size varies much in different bodies, and is sometimes much diminished by a constriction in the centre: when it is moderately distended, it is about twelve inches long and four wide. There are two ends, two orifices, two surfaces, and two borders or curves to be examined.

Left end and right.

Extremities. The left end or tuberosity (fundus ventriculi) is the largest part of the stomach, and projects about three inches to the left of the opening of the œsophagus. The right or pyloric end, much smaller than the other, is cylindrical, and forms the apex of the cone to which the stomach is likened.

Cardiac and pyloric openings; last has a valve.

Openings. The left opening (cardiac), which communicates with the œsophagus, is at the highest point of the stomach, and is funnel-shaped towards the cavity of the organ. The right or pyloric orifice opens into the duodenum, and is guarded internally by a muscular band (pylorus): at the same spot the stomach is slightly constricted externally, where a firm circular ring may be felt.

Surfaces.

Surfaces. The surfaces (anterior and posterior) are somewhat flattened when the viscus is empty, but rounded when it is distended: the parts in contact with them have been referred to (p. 467).

Upper border; lower border, difference in outline.

Borders. The upper border or small curve is concave towards the left opening, but convex at the opposite end; and the lower border or large curve is convex, except near the right end, where it is concave—the concavity of the one border corresponding with the convexity of the other. An arterial arch, and a piece of peritoneum (omentum), are fixed to each border.

Four strata in stomach.

STRUCTURE. In the wall of the stomach are four coats, viz. serous, muscular, fibrous, and mucous; and belonging to these there are vessels, nerves, and lymphatics.

The serous coat is thin and adherent.

Serous coat. The peritoneum gives a covering to the stomach, and is adherent to the surface except at each margin, where an interval exists corresponding with the attachment of the small and large omentum: in those spaces are contained the vessels, nerves, and lymphatics. During distension of the stomach the spaces above mentioned are much diminished.

The muscular coat is made up of

The *muscular coat* will be laid bare by the removal of the serous covering. It consists of three sets of fibres,—longitudinal, circular, and oblique; these lie from without inwards in the order mentioned, and are unstriated or involuntary.

longitudinal,

The *longitudinal fibres* (fig. 145, *a*) are derived from the œsophagus; they spread over the surfaces, and are continued to the pylorus and the small intestine. The fibres are most marked along the borders, particularly at the smaller one; and at the pylorus they are stronger than in the centre of the stomach.

The *circular fibres* (fig. 145, *b*) form the middle stratum, and will be best seen by removing the longitudinal fibres near the pylorus. They reach from the left to the right end of the stomach ; but at the pylorus they are most numerous and strongest, and form a ring or sphincter (*c*) around the opening. circular,

The *oblique fibres* (fig. 145, *e*) are continuous with the circular or deep layer of the œsophagus. On the left and right of the cardiac orifice they are so arranged as to form a kind of sphincter (*d* and *e*) . and oblique fibres.

Fig. 145.*

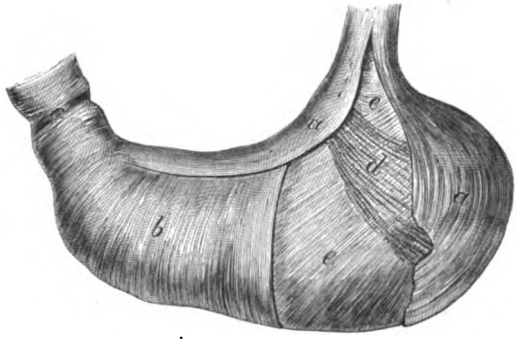

(Henle) ; but those on the left (*e*), the strongest, arch over the great end of the stomach, and spread out on the anterior and posterior surfaces, gradually disappearing on them.

Fibrous coat. By removing the muscular layer over a small space, the fibrous coat will appear as a white shining stratum of areolar tissue. This coat gives strength to the stomach, and serves as a bed in which the larger vessels and nerves ramify before their distribution to the mucous layer. If a small opening is made in this membrane, the mucous coat will project through it, supposing the stomach to be distended with air. The fibrous coat is thin but firm.

The *mucous coat* will come into view on cutting open the stomach, but the appearances now described can be recognised only in a recent stomach. Mucous coat;

This coat is a softish layer, of a pale rose colour soon after death in the healthy condition. In the empty state of the stomach the membrane is less vascular than during digestion ; and in infancy the natural redness is greater than in childhood or old age. When the stomach is contracted the membrane is thrown into numerous wavy ridges or *rugæ*, which become longitudinal along the great curve, towards the pylorus. feel, colour, folds.

* Diagram representing the arrangement of the muscular fibres of the stomach. Part of each of the two external coats is removed. *a*. External or longitudinal fibres. *b*. Middle or circular. *c*. Sphincter of the pylorus. *d*. Oblique fibres on the left of the cardiac opening. *e*. Oblique fibres, more numerous, on the right of the cardiac orifice, and covering the great end of the stomach.

Thickness: disposition at pylorus.

The thickness of the mucous membrane is greatest near the pylorus; and at that spot it forms a fold, opposite the muscular ring, which assists in closing the opening. If this membrane and its submucous layer are removed from the pyloric part of the stomach, the ring of muscular fibres (sphincter of the pylorus) will be more perfectly seen.

On the surface are pits or alveoli; their size, shape, and appearance.

Microscopic structure of the mucous membrane. With the aid of a lens, the surface of the mucous membrane, when well washed, may be seen to be covered by shallow depressions or alveoli (fig. 146), which measure from $\frac{1}{200}$th to $\frac{1}{100}$th of an inch across. Generally hexagonal or polygonal in outline, the hollows become larger and more elongated towards the small end of the stomach; and near the pylorus the margins of the alveoli project, and become irregular. In the bottom of each depression are the apertures of minute tubes.

The texture made up of tubules;

By means of a thin section under the microscope the membrane may be observed to be composed almost altogether of minute

Fig. 146.*

Fig. 147.†

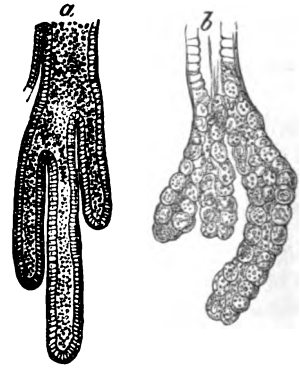

vertical tubes, which lie side by side, and project into the submucous tissue. Measuring from $\frac{1}{60}$th to $\frac{1}{30}$th of an inch in length, the tubes are closed at the deep end; but they open on the surface of the stomach both in the alveoli (fig. 146) and in the interalveolar spaces. They are formed of a homogeneous membrane, and are for the most part straight, but towards the pylorus they increase in length, and are somewhat sacculated at the deep extremity; some are divided into two or more pieces (fig. 147).

closed at deep end;

lined by epithelium;

At the cardiac extremity of the stomach the tubes are lined at the

* Alveolar depressions of the mucous membrane of the stomach, magnified 32 diameters, with the minute tubes opening into them. (Sprott Boyd.)

† Enlarged representation of the tubes of the stomach. *a*. Gastric tube from the pyloric end lined, throughout, by columnar epithelium (Kölliker). *b*. Gastric tube from the cardiac end, with a columnar epithelium lining near the mouth, and flattened nucleated granular cells beyond (Thomson).

mouth by columnar epithelium (fig. 147, *b*); but in the closed end by flattened and granular nucleated cells, which are named *peptic glands*, and are supposed to give origin to the gastric fluid. Towards the pylorus the tubes are clothed throughout by columnar epithelium (fig. 147, *a*), and secrete mucus. some secrete gastric juice, some mucus.

A columnar *epithelium* covers the surface of the mucous membrane, and enters the small tubules. Epithelial covering.

On the attached surface of the mucous membrane is a thin layer of involuntary muscular fibres, separating it from the fibrous coat: it is said to send offsets amongst the tubules. Submucous muscular layer.

Bloodvessels. The *arteries* of the stomach, after supplying the muscular coat, ramify in the submucous tissue; from this anastomosis fine twigs are continued on the tubes to the inner surface of the mucous membrane, where they form a network. The *veins* begin in the mucous membrane, receive branches from the muscular coat, and deliver their blood into the portal system. Arteries, veins,

Lymphatics. Two layers of absorbents, superficial and deep, exist in the stomach: the latter begin in a plexus beneath the tubules, and form a network in the fibrous layer. Both sets leave the stomach with the bloodvessels. lymphatics,

Nerves. The nerves are derived from the pneumo-gastric and sympathetic (p. 490), and can be followed to the fibrous coat: small ganglia have been observed on them. and nerves.

SMALL INTESTINE.

The three portions into which the small intestine is divided, have the following characters:— Characters.

The *duodenum* measures as much as the breadth of twelve fingers, viz. about ten inches, and is more fixed than the rest of the intestinal tube. It is wider than either the jejunum or the ileum, and its muscular coat is also thicker. Into it the common bile and pancreatic ducts pour their contents. Length, size, and thickness. Ducts entering it.

The *jejunum* and the *ileum* together measure about twenty feet in length, and are connected with the mesentery. There is not any perceptible difference between the termination of the one and the commencement of the other, but two fifths of the length are assigned to the jejunum, and three fifths to the ileum. Between the ends, however, a marked difference may be perceived; for the upper part of the jejunum is thicker and more vascular than the lower end of the ileum, and its width is also greater. Length. Division. Differences at the ends.

STRUCTURE. In the small intestine the wall is formed by the same number of layers as in the stomach, viz. serous, muscular, fibrous, mucous, and submucous. Structure.

Dissection. The different layers are to be examined on pieces, about three inches long, taken from the duodenum, the upper part of the jejunum, and the lower end of the ileum. After the pieces have been cut off, they are to be distended with air; and the serous covering is to be torn off for a short distance, to show the muscular Dissection for it.

coat, but in doing this, the external longitudinal fibres will be taken away without great care.

Serous coat like that of the stomach, except in the duodenum.

The *serous coat* is closely connected with the subjacent muscular layer. To the jejunum and ileum it furnishes a covering, except at the attached side where the vessels enter: at this spot the peritoneum is reflected off to form the mesentery, and a space exists resembling that at the borders of the stomach. The peritoneum surrounds the duodenum only partly; this peculiarity has been described at p. 475.

Muscular coat is formed by longitudinal and a circular layer.

The *muscular coat* is constructed of two sets of fibres, a superficial or longitudinal, and a deep or circular. The fibres are pale in colour, and are not striated.

The *longitudinal fibres* form a thin covering, which is most marked at the free border of the gut.

The *circular fibres* are much more distinct than the others, and give the chief strength to the muscular coat: they do not form complete rings around the intestine.

Dissect fibrous coat.

Dissection. On the removal of some of the muscular stratum from the jejunum or the ileum, the submucous fibrous layer will come into view.

Fibrous coat like that in stomach.

The *fibrous coat* has the same position and use as the corresponding layer in the stomach.

Seek glands of Brunner:

Dissection. In the upper part of the duodenum the student is to seek some small compound glands—those of Brunner, which are imbedded in the submucous tissue. They lie beneath the mucous membrane, and will be seen shining through the fibrous layer, when the muscular coat has been taken away.

show mucous coat.

The pieces of intestine may be opened and washed to show the mucous coat, but the gut should be cut along the line of attachment of the mesentery, so as to avoid Peyer's glands on the opposite side.

Mucous coat, thickness, folds, villous surface, and epithelium.

Mucous coat. The lining membrane is thicker and more vascular at the beginning than at the ending of the small intestine. It is marked by numerous prominent folds (valvulæ conniventes); and the surface of the membrane is covered with small processes (villi) like the pile of velvet. Occupying the substance of the mucous coat are numerous glands; and covering the whole, is a columnar epithelium.

Submucous muscular layer.

A thin layer of non-striated muscular fibres (*muscularis mucosæ*) covers the outer surface of this coat (fig. 152, *d*), and sends inwards prolongations between the tubules into the villi.

Folds; arrangement, length, size and depth; how formed

The *valvulæ conniventes* (fig. 148, valves of Kerkring) are permanent ridges of the mucous membrane, which are arranged circularly in the intestine and project into the alimentary mass. Crescentic in form, they extend round the intestine for half or two thirds of its circle, and some end in bifurcated extremities. Larger and smaller folds are met with, sometimes alternating; and the larger are about two inches long, with one third of an inch in depth towards the centre. Each is formed of a doubling of the mucous membrane, which encloses vessels between the layers.

They begin in the duodenum, about one or two inches beyond the pylorus, and are continued in regular succession to the middle of the jejunum; but beyond that point they become smaller and more distant from one another, and finally disappear about the middle of the ileum, having previously become irregular and rudimentary. The folds are largest and most uniform beyond, and not far from the opening of the bile duct. extent on the intestine.

The *aperture* of the *common bile* and *pancreatic ducts* (fig. 148, *e*) is a narrow orifice, from three to four inches from the pylorus, and Opening of bile duct;

Fig. 148.*

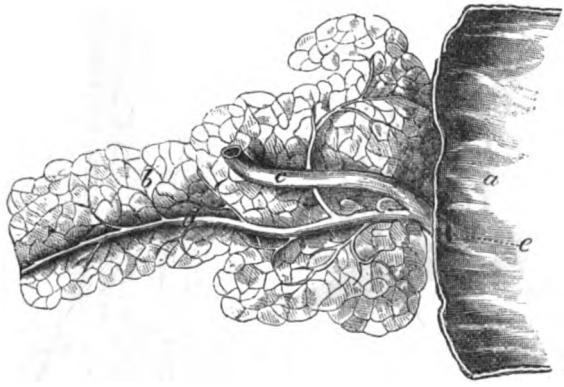

is situate in a small prominence of the mucous membrane, at the inner and posterior part of the duodenum (p. 483). A probe passed into the bile duct will show the oblique course (half an inch) under the mucous coat. Sometimes the pancreatic duct opens by a distinct orifice. where situate.

Microscopic structure of the mucous membrane. With the use of the microscope, and with pieces of fresh intestine, the student will be able to make out the nature of the villi, the glandular bodies, and the epithelium. Parts to be learnt in the intestine.

Villi. When a piece of the lower part of the duodenum, from which the mucus is washed away, is examined in water, the mucous membrane will be seen to be studded over thickly with small projections, like those on velvet. These bodies exist along the whole of the small intestine, and are irregular in form (fig. 151, A) some being triangular, others conical or cylindrical with a large end. Their length is from $\frac{1}{40}$th to $\frac{1}{20}$th of an inch; and they are best marked where the valvulæ conniventes are largest. In the duodenum their number is estimated at 50 to 90 in a square line, but in The villi cover the surface; their shape, size, and number.

* The duodenum opened showing the valvulæ conniventes, and the opening of the bile duct. The duct of the pancreas is also represented in greater part of its course. *a*. Duodenum. *b*. Pancreas. *c*. Common bile duct. *d*. Pancreatic duct. *e*. Opening of the common duct in the intestine (Henle).

the lower end of the ileum at only 40 to 70 on the same surface (Krause).

composition of villus. artery and vein, lacteals,

Each villus is an extension of the mucous coat, and is covered by columnar epithelium. One or sometimes two arterial twigs form a capillary network beneath the mucous covering (fig. 149, A), and end generally in a single emerging vein. A single lacteal, or two forming a loop with cross branches (fig. 149, B), occupies the centre, and communicates with a plexus below the villus. Around the

Fig. 149.*

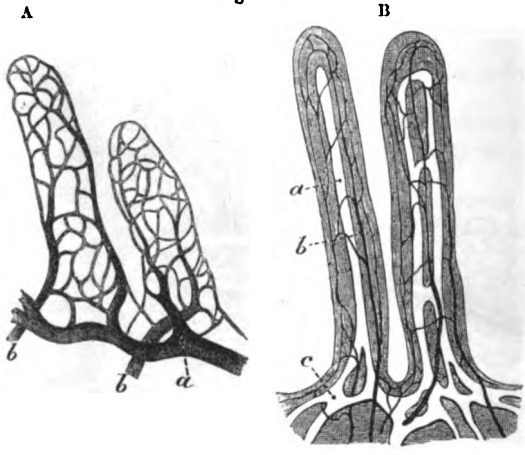

muscular layer.

lacteals a thin layer of unstriated muscular fibre is arranged longitudinally (Brücke). Nerves have not been detected in the villus.

Several kinds of glands.

Glands. In the glandular apparatus of the small intestine are included the crypts of Lieberkühn, solitary glands, and Peyer's and Brunner's glands.

Simple tubes as in the stomach, but not so close;

The *crypts of Lieberkühn* (fig. 152, *a*) are minute simple tubes, similar to those in the stomach, though not so closely aggregated, which exist throughout the small intestine. They open on the surface of the mucous membrane by small orifices between the villi, and around the larger glands; they are closed at the opposite end, where they project into the submucous layer, and are seldom branched. Their length is from $\frac{1}{70}$th to $\frac{1}{50}$th of an inch; they are filled with a translucent fluid containing granules, and are lined by a columnar epithelium.

their size, and contents.

Solitary follicles; size and situation.

The so-called *solitary glands* (fig. 151, B) are roundish white eminences, about the size of mustard seed if distended, which are scattered along the small intestine, but in greatest number in the

* A. Vessels of the villi in the mouse, injected by Gerlach (Kölliker). *a*. Artery, and *b*, vein. B. Lacteals and plexus of vessels in two villi, injected by Teichman. *a*. Lacteal vessel, single in one villus, double in the other. *b*. Plexus of vessels. *c*. Plexus of lacteals below the villi. (Quain's Anatomy.)

ileum. Placed on all parts of the intestine, and even on or between the valvulæ conniventes; they are covered by the villi of the mucous membrane, and are surrounded at their circumference by apertures of the crypts of Lieberkühn. They are closed lymph follicles beneath the mucous coat, which project into the gut; and Composition.

Fig. 150.*

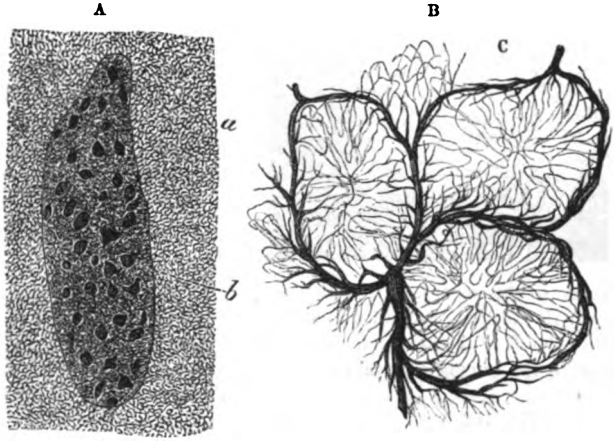

they are formed of a network of reticular connective tissue with lymph-corpuscles between the meshes. Fine capillary vessels permeate the mass; and it is surrounded by a plexus of lymphatic vessels.

The *glands of Peyer* (fig. 151, A, glandulæ agminatæ) exist chiefly in the ileum, in the form of oval patches, which measure from half an inch to two inches or more in length, and about half an inch in width. They are situate on the part of the intestine opposite to the attachment of the mesentery, and their direction is longitudinal in the gut: usually they are from twenty to thirty in number. In the lower end of the ileum they are largest and most numerous; but they decrease in number and size upwards from that spot, till at the lower part of the jejunum they become irregular in form, and may consist only of small roundish masses. Patches of Peyer; size: situation; number; peculiarities.

The mucous membrane over them is hollowed into pits (fig. 150, *b*), and is generally destitute of villi on the subjacent follicles (fig. 151, A), but between the pits it has the same characters as in other parts.

A patch, when examined by the microscope, appears to be but a collection of lymph follicles like the "solitary glands" (fig. 151), Composition of a patch:

* A. Patch of Peyer's glands four times enlarged. *a*. Surface of the mucous membrane covered with villi. *b*. Pits over the follicles where the villi are absent. B. Magnified representation of an injection in the rabbit, by Frey, of the vessels surrounding and penetrating the follicles in a patch of Peyer (Kölliker).

a collection of follicles.

which are round or oval in form, and are covered by the mucous membrane. Around each follicle is a ring of apertures of the crypts before described. The follicles have the same composition as the scattered "solitary glands."

Arteries.

Fine arterial twigs (fig. 150, B) ramify on the follicles, and send inwards capillary offsets which form a network in the interior, and

Fig. 151.*

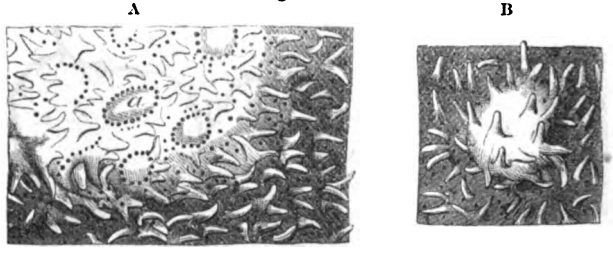

Lacteals.

converge to the centre. Lacteal vessels form plexuses around and beneath the follicle, but do not penetrate the wall.

Glands of Brunner;

The *Glands of Brunner* (fig. 152, *b*) are small compound bodies, similar to the buccal and labial glands of the mouth, which exist in the duodenum. For a few inches near the pylorus they are most numerous, and there they are visible without a lens, being nearly as large as hemp seed. The glands consist of lobules, with appertaining excretory tubes: and each ends on the surface of the mucous membrane by a duct (*c*), whose aperture is slightly larger than the mouths of the contiguous crypts of Lieberkühn; they secrete mucus.

Fig. 152.†

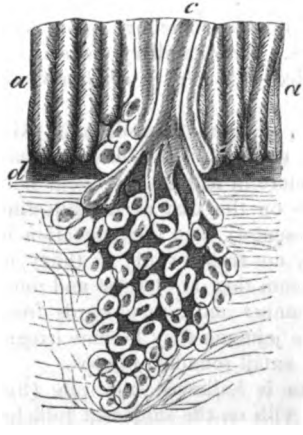

composition:

apertures of their ducts.

The epithelium is columnar.

Epithelium. The epithelial lining of the mucous membrane of the small intestine is of the columnar or cylindrical kind. On the villi it forms a distinct covering of elongated pieces. It sinks into the crypts of Lieberkühn, and into the ducts of the glands of Brunner, and gives them a lining.

* A. A piece of mucous membrane enlarged, with its villi and tubules. Part of a patch of Peyer's gland is also represented with the follicles (*a*), each having a ring of tubes at the circumference. B. A "solitary gland" of the small intestine, also enlarged, covered by villi (Boehm).

† Magnified view of the mucous membrane of the duodenum with the tubules of Lieberkühn, and a gland of Brunner. *a*. Tubules. *b*. Gland of Brunner. *c*. Duct of the gland. *d*. Submucous layer of muscular fibres (Kölliker).

Dissection. To demonstrate the areolar tissue between the coats of the intestine, a piece of the bowel turned inside out is to be inflated forcibly; and to ensure the success of the attempt, a few cuts may be previously made through the peritoneal coat. The air enters the wall of the intestine where the peritoneal covering is injured, and spreads through the whole gut; but opposite the solitary glands, and the patches of Peyer, the mucous coat is more closely connected with the contiguous structures, and the subjacent portion will not be distended with the air. The piece of the intestine may be examined when it is dry. How to see the areolar tissue.

Vessels of the intestine. The branches of *arteries* ramify in the submucous layer, and end in a network of small twigs in the mucous membrane, which supplies the folds, the villi, and the glands. Opposite Peyer's patches the intestine is most vascular; and the vessels form circles around the follicles, before supplying offsets to them. The *veins* have their usual resemblance to the companion arteries. Arteries of the intestine: veins;

The *absorbents* consist of a superficial set (lymphatics) in the muscular coat; and of a deep plexiform set (lacteals) in both the mucous and submucous layers. The two sets join, and all end in larger trunks in the mesentery. absorbents.

Nerves of the small intestine come from the upper mesenteric plexus, and entering the coats by the side of the arteries, form plexuses with interspersed ganglia. One such plexus is contained in the muscular coat between the longitudinal and circular fibres (Auerbach); and another is placed in the submucous layer (Meissner): they join freely by branches through the intestinal coats, and reach from the pylorus to the extremity of the alimentary tube. Nerves form plexuses with ganglia.

Structure of the common bile duct. The bile duct consists of an external or strong fibrous layer, and of an internal or mucous coat which is lined by columnar epithelium. On the surface of the inner membrane are the openings of numerous branched mucous glands, which are imbedded in the fibrous coat; some of them are aggregated together, and are visible with a lens. Two coats in the bile duct; epithelium and glands.

LARGE INTESTINE.

The large intestine is the part of the alimentary canal between the termination of the ileum and the anus. Its division, and its attachment by peritoneum to the abdominal wall, have been described (p. 470). Extent of the gut;

In length this portion of the alimentary canal measures about five or six feet,—one fifth of the length of the intestinal tube. The diameter of the colon is largest at the commencement of the cæcum, and gradually decreases as far as the rectum, where there is a dilatation near the end. length: size.

When compared with the small intestine, the colon is distinguished by the following characters:—It is of greater capacity, being in some places as large again, and is more fixed in its position: it is Compared with small gut, larger;

more fixed: also free from convolution, except in the left iliac fossa, where it forms the sigmoid flexure. Instead of being a smooth cylindrical

not coiled; sacculated with bands, tube, the colon is sacculated, and is marked by three longitudinal muscular bands, which alternate with as many rows of dilatations;

not in the rectum. but at the lower end of the large intestine (rectum), the surface is smooth, and the longitudinal bands disappear. Attached to the

Append-ages. surface, especially along the transverse colon, are separate pieces of peritoneum containing fat,—the appendices epiploïcæ.

Take pieces of the large intestine. *Dissection.* For the purpose of examining the large intestine the student should cut off and blow up the cæcum, with part of the ileum entering it; he should prepare in a similar way a piece of the transverse colon, and a piece of the sigmoid flexure (about four inches of each). The areolar tissue and the fat are to be removed with care from each, after it has been inflated.

Definition of cæcum; The CÆCUM, or the head of the colon (fig. 153, *a*, caput cæcum coli) is the rounded end of the large intestine which projects, in the form of a pouch, below the junction of the ileum with it. It measures about two inches and a half in length, and though gradually narrowing inferiorly, the cæcum is the widest part of the colon,—hence the name caput coli. At its inner side it is joined by the small intestine (*b*); and still lower there is a small worm-like projection (*c*)—the vermiform appendix.

length and width;

receives ileum and appendix.

Fig. 153.*

Vermiform appendix: attach-ment: *Appendix vermiformis* (fig. 153, *c*). This little convoluted tube is attached to the lower and hinder part of the cæcum, of which it was a continuation in the embryo at one period.

dimensions. From three to six inches in length, the appendix is rather larger than a goose-quill, and is connected to the inner side of the cæcum by a fold of peritoneum.

It is hollow. Its hollow has an aperture of communication with the intestine (*d*). In structure it resembles the rest of the colon.

Dry the cæcum, open it to see the valve. *Dissection.* To examine the interior of the cæcum, and the valve between it and the small intestine, the specimen should be dried, and the following cuts should be made in it:—One oval piece is to be taken from the ileum near its termination; another from the side of the cæcum, opposite the entrance of the small intestine.

* Interior of a cæcum dried and laid open. *a*. Cæcum. *b*. Small intestine. *c*. Vermiform appendix, and *d*, its aperture. *e*. Ileo-colic piece of the valve at the junction of the small intestine. *f*. Ileo-cæcal piece of the valve. *g*. Retinaculum of the valve on each side.

Ileo-cæcal valve (fig. 153). This valve is situate at the entrance of the ileum into the cæcum. It is composed of two pieces, each with a different inclination, which project into the interior of the cæcum, and bound a narrow, nearly transverse aperture of communication between the two differently-sized portions of the alimentary canal.

Situation of the valve; two pieces in it.

The upper piece of the valve, *ileo-colic* (*e*), projects horizontally into the large intestine, opposite the junction of the ileum with the colon. And the lower piece, *ileo-cæcal* (*f*), which is the larger of the two, has a vertical direction between the ileum and the cæcum. At each extremity of the opening the pieces of the valve are blended together; and the resulting prominence (*g*) extends transversely on each side of the intestine, forming the *frœna* or *retinacula* of the valve.

One ileo-colic; the other ileo-cæcal; these are joined at the ends, and form frœna.

The size of the opening is altered by the distension of the intestine; for when the retinacula of the valve are stretched the margins of the aperture are approximated, and may be made to touch.

Opening in the valve.

Each piece of the valve is formed by circular muscular fibres of the intestinal tube, covered by mucous membrane; as if the ileum was thrust obliquely through the wall of the cæcum, after being deprived of its peritoneal coat and the layer of longitudinal fibres. This construction is easily seen on a fresh specimen by dividing the peritoneum and the longitudinal fibres, and gently drawing out the ileum from the cæcum.

The valve a prolongation of the wall of the gut.

The *opening of the appendix* into the cæcum (*d*) is placed below that of the ileum. The mucous membrane partly closes the aperture, and acts as a valve.

Appendix opens into cæcum.

Folds or *ridges* are directed transversely in the interior of the gut, and correspond with depressions on the outer surface: these folds result from the doubling of the wall of the intestine, and the largest enclose vessels.

Ridges in the cæcum; how formed.

STRUCTURE OF THE COLON. The coats of the large are similar to those of the small intestine, viz., serous, muscular, fibrous, and mucous.

Four strata in the wall of the gut.

Serous coat. The peritoneum does not clothe the large intestine, throughout, in the same degree. It covers the front of the cæcum, and the front and sides of the ascending and descending colon; but in neither does it reach commonly the posterior aspect (p. 475). The transverse colon is incased like the stomach, and has intervals along the borders, where the transverse meso-colon and the great omentum are attached.

Serous coat differs along the intestine.

The *muscular coat* is formed by longitudinal and circular fibres, as in the small intestine.

Two layers of fleshy fibres;

The *longitudinal* fibres may be traced as a thin layer over the surface, but most are collected into three longitudinal bands, about a quarter of an inch in width. On the vermiform appendix the fibres form a uniform layer; but they are continued thence into the bands on the cæcum and colon: on the rectum they are diffused over the surface. When the bands are divided the intestine

longitudinal in three bands, which are spread out on appendix and rectum;

elongates,—the sacculi, and the ridges in the interior of the gut, disappearing at the same time.

and circular. The *circular fibres* are spread over the whole surface, but are most marked in the folds projecting into the intestine. In the rectum (to be afterwards seen) they form the band of the internal sphincter muscle.

Fibrous coat as in small gut. The *fibrous coat* resembles that of the small intestine. It will be exposed by removing the peritoneal and muscular coverings.

Mucous coat is without folds and villi. The *mucous coat*, which may be examined on opening the intestine, is smooth, and of a pale yellow colour; and it is not thrown into special folds, except in the rectum. The surface is free from villi; and by this circumstance the mucous membrane of the large, can be distinguished from that of the small intestine. This difference in the two portions of the alimentary tube is well marked on the ileo-cæcal valve; for the surface looking to the small intestine is studded with villi, whilst the surface, continuous with the mucous lining of the cæcum, is free from those small eminences.

Structure like that of small gut. *Microscopic appearances.* In a piece of fresh intestine the microscope will show the mucous membrane to possess small tubes or crypts, and some larger solitary follicles; with an epithelial covering on the free surface, and a thin muscular layer (*muscularis mucosæ*) on the other, whose arrangement is similar to that of the small intestine.

Tubes or crypts more numerous and longer than those of small intestine. The *tubules* (fig. 154, B) occupy the whole length of the large gut, and resemble those of the small intestine, but are more numerous, and closer together. Their orifices on the surface are circular (1), and are more uniformly diffused than the apertures of the tubules in the small gut. A vertical section of the membrane (2) will show the tubes to extend vertically from the surface into the submucous coat, and to be longer than the crypts of Lieberkühn in the jejunum and ileum; they measure from $\frac{1}{50}$th to $\frac{1}{40}$th of an inch in length.

Fig. 154.*

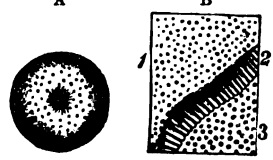

Solitary glands most in the cæcum; size and form: The so called *solitary glands* (fig. 154, A) are scattered here and there through the large intestine: but they are in greatest number in the cæcum and vermiform appendix. They are whitish rounded bodies from $\frac{1}{20}$th to $\frac{1}{10}$th of an inch in diameter, and are situate in the submucous layer amongst the tubules. They are lymph follicles with a structure like those in the small intestine.

epithelium. The *epithelium* is of the columnar kind, and enters the tubules.

Vessels, *Vessels.* The distribution of the vessels in the wall of the large intestine is the same as in the smaller bowel.

nerves, and *Nerves.* In the coats of the large intestine the nerves have a plexiform arrangement like that in the small gut.

* Enlarged view of a "solitary gland," and of the tubules of the mucous coat (Boehm). A. Gland of the large intestine. B. Tubules of the mucous membrane. 1. Surface openings. 2. Side view of the tubes. 3. Pits for the closed ends of the tubes in the submucous tissue.

The *absorbent vessels* consist of two sets as in the small intestine; after leaving the gut they join the lymphatic glands along the side of the colon. Absorbents.

THE PANCREAS.

The pancreas (fig. 143, *e*) is a narrow flattened gland, from six to eight inches in length, which has some resemblance to a dog's tongue. It is larger at the right than the left end; and it is divided into head, tail, and body. Form and length; divisions.

The *head*, or the right extremity, occupies the concavity of the duodenum; and the left extremity, or the *tail*, is rounded, and touches the spleen. Situation. The head and tail;

The *body* of the gland is narrowest a little to the right of the vertebral column, and is thickest at the upper border; it measures about one inch and a half in breadth, and from half an inch to an inch in thickness. The connections of the pancreas with surrounding parts are described at p. 484. and the body.

Dissection. Let the pancreas be placed on the anterior surface, and let the excretory duct be traced from the head to the tail by cutting away the substance of the gland. The small duct will be recognised by its whiteness. Trace out the duct.

STRUCTURE. The pancreas consists of separate lobules, and is provided with a special duct. It is destitute of a distinct capsule; but it is surrounded by areolar tissue, which projects into the interior, and connects together its smaller pieces. The fluid secreted by it assists in the digestion of the aliment. It is a compound gland, without a distinct capsule.

The lobules are soft and loose, and of a grayish white colour, and are united into larger masses by areolar tissue, vessels, and ducts. Each consists ultimately, as in the parotid, of the fine branchings of the excretory duct, which end in closed vesicular extremities, and are surrounded by a plexus of vessels. In the vesicles the epithelium is spheroidal. Texture and colour; constitution like the salivary glands.

The *duct* of the pancreas (fig. 148, *d*, canal of Wirsung) extends the entire length of the gland, and is somewhat nearer the lower than the upper border. It begins in the tail of the pancreas, where it presents a bifurcated extremity; and as it continues onwards to the head, it receives many branches. It finally ends by opening into the duodenum, either in union with, or separate from the common bile duct (p. 497). Of the tributary branches, the largest is derived from the head of the pancreas. The duct of the gland: extent; branches:

The duct measures from $\frac{1}{15}$th to $\frac{1}{10}$th of an inch in diameter near the duodenum. It is formed of a *fibrous* and a *mucous* coat: the latter is lined by a cylindrical *epithelium*, and is provided with small glands in the duct and its largest branches. size and structure. Epithelium and glands.

Vessels, lymphatics, and nerves. The arteries and veins have been described (p. 485); and the lymphatics join the lumbar glands. The nerves are furnished by the solar plexus. Vessels and nerves.

THE SPLEEN.

Consistence and colour. The spleen is a vascular spongy organ of a bluish or purple colour, sometimes approaching to gray. Its texture is friable, and easily broken under pressure.

Use. The use of the spleen is unknown.

Form and position. The viscus is somewhat elliptical in shape, and is placed vertically against the great end of the stomach.

Size and weight. Its size varies much. In the adult it measures commonly about five inches in length, three or four inches in breadth, and one inch to one inch and a half in thickness. Its weight lies between four and ten ounces, and is rather less in the female than the male.

Surfaces. At the outer aspect it is convex towards the ribs. The inner surface is marked by a longitudinal ridge, nearer the posterior than the anterior border, into which the vessels plunge to ramify in the interior. Before and behind the ridge, the surface is flattened or somewhat hollowed. The spot where the vessels enter is named the hilum of the spleen.

Borders. Extremities. The anterior border is thinner than the posterior, and is often notched. Of the two extremities, the lower is more pointed than the upper.

Sometimes accessory spleens. Small masses or *accessory spleens* (splenculi), varying in size from a bean to a moderate-sized plum, are found occasionally, near the fissure of the spleen, in the gastro-splenic omentum, or in the great omentum.

Two coats and special material. STRUCTURE. Enveloping the spleen are two coverings, a serous and a fibrous. It is formed by a network of fibrous or trabecular tissue, which contains in its meshes the splenic pulp, with the Malpighian corpuscles. Throughout the mass the bloodvessels and the nerves ramify. No duct exists in connection with this organ.

Serous coat nearly complete. The *serous* or *peritoneal coat* incases the spleen, covering the surface except at the hilum and the posterior border. It is closely connected to the subjacent fibrous coat.

Fibrous coat sends inwards processes, structure, The *fibrous coat* (tunica propria) gives strength to the spleen, and forms a complete case for it. At the fissure on the inner surface this investment passes into the interior with the vessels, to which it furnishes sheaths: and if an attempt is made to detach this coat, numerous fibrous processes will be seen to be connected with its inner surface. Its colour is whitish; and its structure is made up of areolar and elastic tissues.

Interior of spleen, *Dissection.* The spongy or trabecular structure will best appear, by washing and squeezing a piece of fresh bullock's spleen under water, so as to remove the inner grumous-looking material.

disposition of fibrous tissue to form an areolar structure. The *trabecular tissue* (fig. 155) forms a network through the whole interior of the spleen, similar to that of a sponge, which is joined to the external casing, and forms sheaths around the vessels. Its processes or threads are white, flattened or cylindrical, and average from $\frac{1}{100}$th to $\frac{1}{30}$th of an inch: they consist of fibrous and elastic tissues, with a few muscular fibres. The interstices communicate freely together, and contain the proper substance of the spleen, and the vessels.

Microscopic appearances. The characters of the spleen substance cannot be ascertained without the aid of the microscope.

The *splenic pulp* is a soft red-brown mass which is lodged in the areolæ of the trabecular structure. Under the microscope this material is seen to be composed of a fine network of ramifying connective tissue corpuscles, with blood-cells in its meshes. Splenic pulp; colour, and composition.

The *Malpighian corpuscles* are small rounded whitish bodies, about $\frac{1}{60}$th of an inch in diameter, and are connected with the outer coat of the smallest branches of the arteries; they project into the pulp of the spleen, and are surrounded by it. In structure they are like the lymph follicles of the intestine, consisting of reticular tissue, with lymph corpuscles in its meshes, through which blood-capillaries pass. Malpighian bodies; size; structure.

Fig. 155.*

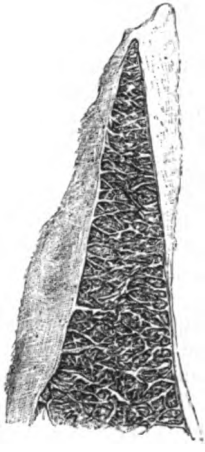

Bloodvessels. The larger *branches* of the *splenic artery* are surrounded by sheaths of fibrous tissue in the trabeculæ; but the smallest branches leave the sheathing, and break up into tufts of capillaries, which are said to open into the fine meshes of the spleen substance. In the smallest branches, with which the Malpighian corpuscles are united, the outer coat is thickened by lymphoid tissue, and is directly continuous with those bodies in structure. Splenic artery. Ending. Peculiarity in smaller branches.

The *splenic vein* is supposed to begin in the meshes of the splenic pulp by open channels. From the union of these radicles arise small branches, which unite into trunks larger than the accompanying arteries, and issue by the fissure of the spleen; in their course they receive accessory branches, some joining at a right angle. Vein begins by open spaces. Branches.

Nerves and lymphatics. The *lymphatics* are superficial and deep, and enter the glands in the gastro-splenic omentum. In the spleen they begin in the corpuscles of Malpighi, and in the outer coat of the smallest arteries; they are conveyed to the hilum of the spleen on the vessels. The *nerves* come from the solar plexus, and surround the artery and its branches. Lymphatics. Nerves.

THE LIVER.

The liver secretes the bile, and is the largest gland in the body. Its duct opens into the duodenum with that of the pancreas. Office of the liver.

Dissection (fig. 156). Preparatory to examining the liver, the vessels at the under surface should be dissected out. This proceeding will be facilitated by distending the vena cava and vena portæ with tow or cotton wool, and the gall-bladder with air through its Clean vessels on under surface;

* A drawing of the trabecular structure of the spleen of the ox, at some distance from the hilum.

duct. The several vessels and the ducts are then to be defined, and the gall-bladder to be cleaned.

follow left piece of vena portæ.

On following outwards the left branch of the vena portæ to the longitudinal or antero-posterior fissure, it will be found united anteriorly with the round ligament (*c*) or the remains of the umbilical vein, and posteriorly with the thin fibrous remnant of the ductus venosus (*d*).

Colour and consistence; weight; measurements.

The *liver* is of a red-brown colour and firm consistence; and weighs commonly in the adult from three to four pounds (fifty to sixty ounces). Transversely the gland measures from ten to twelve inches; from front to back between six and seven inches: and in thickness, at the right end, about three inches, but this last measurement varies with the spot examined.

Form and divisions.

In shape the liver is somewhat square. It has many named parts, viz., two surfaces, two borders, and two extremities: and the under surface is further marked by lobes and fossæ, and by fissures which contain vessels.

The connections and the ligaments of the liver are described at p. 471 and p. 476.

Upper surface smooth; under surface irregular.

Surfaces. On the upper aspect the liver is convex: extending from front to back is the suspensory ligament, which divides the upper surface into two unequal parts, of which the right is the larger. The under surface is rendered irregular by lobes, fissures, and fossæ: in contact with it is the gall-bladder; and a longitudinal sulcus divides it into a right and a left lobe.

Anterior border thin and notched, posterior thicker, and also notched.

Borders. The anterior border is thin, and is marked by two notches: one is opposite the longitudinal sulcus on the under surface before alluded to, and the other is over the large end of the gall-bladder. The posterior border is much thicker at the right than at the left end; and where it is thickened it touches the right kidney and the diaphragm. Opposite the vertebral column is a hollow in this border; and the vena cava is partly imbedded in it on the right of the spine.

Extremities.

Extremities. The right extremity is thick and rounded; and the left is thin and flattened.

Lobes on under surface are five, viz.:

Lobes. On the under surface the liver is divided primarily into two lobes, a right and a left, by the antero-posterior or longitudinal fissure; and occupying the right lobe are three others, viz. the square, the Spigelian, and the caudate lobe.

left,

The left lobe, B, is smaller and thinner than the right, and there is a slight depression inferiorly where it touches the stomach.

right; last subdivided into

The right lobe, A, forms the greater part of the liver, and is separated from the left by the longitudinal fissure on the one aspect, and by the suspensory ligament on the other. To it the gall-bladder is attached below; and the following lobes are projections on its under surface:—

square,

The square lobe, C, (lobulus quadratus), is situate between the gall-bladder and the longitudinal fissure. It reaches anteriorly to the margin of the liver, and posteriorly to the fissure (transverse) by which the vessels enter the interior of the viscus.

The Spigelian lobe, D, lies behind the transverse fissure, and forms a roundish projection on the surface. On its left side is the longitudinal fissure; and on its right, the vena cava inferior. Spigelian,

The caudate lobe, E, is a slight, elongated eminence, which is directed from the Spigelian lobe behind the transverse fissure, so as to form the posterior boundary of that sulcus. Where the fissure terminates this projection subsides in the right lobe. and caudate lobe.

Fissures. Extending horizontally half across the right part of the liver between the Spigelian and caudate lobes on the one hand, and the square lobe on the other, is the *transverse* or *portal* fissure. Three fissures, viz.

Fig. 156.*

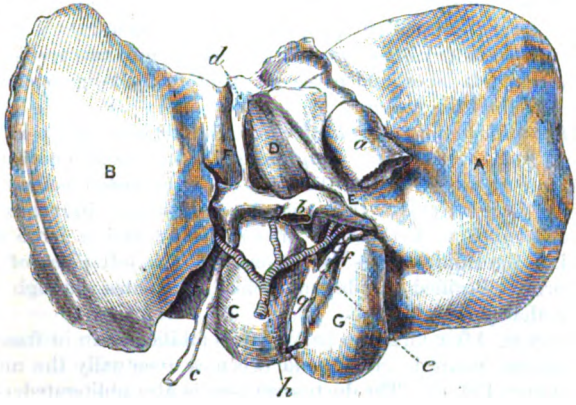

It is situate nearer the posterior than the anterior border, and contains the vessels, nerves, ducts, and lymphatics of the liver. At the left end it is united at a right angle with the longitudinal fissure. portal or transverse,

The *longitudinal* fissure, F, extends from the front to the back of the liver, between the right and left lobes. In it anterior to the transverse fissure lies the remnant of the umbilical vein (*c*), which is called round ligament, and is oftentimes arched over by a piece of the hepatic substance (pons hepatis). In it behind that fissure is contained a small obliterated cord (*d*), the remains of the vessel named ductus venosus in the fetus. longitudinal;

The *groove* for the vena cava is placed on the right side of the Spigelian lobe, and is frequently bridged over by the liver. If the cava (*a*) be opened, two large and some smaller hepatic veins will be observed entering it. one for the vena cava.

Fossæ. On the under surface of the right lobe are three depres- Fossæ beneath.

* Under surface of the liver. A. Right, and B, left lobe. C. Quadrate lobe. D. Spigelian, and E, caudate lobe. F. Longitudinal fissure. G. Gall-bladder. *a.* Vena cava. *b.* Vena portæ. *c.* Round ligament. *d.* Obliterated ductus venosus. *e.* Common hepatic duct. *f.* Cystic duct. *g.* Common bile duct. *h.* Hepatic artery.

sions:—one for the gall-bladder to the right of the square lobe; another for the colon, near the anterior edge; and a third for the kidney near the posterior border.

Vessels in the transverse fissure.

Vessels of the transverse fissure. The vessels in the transverse fissure, viz. vena portæ, hepatic artery and duct, have the following position:—the duct is anterior, the portal vein posterior, and the artery between the other two.

Hepatic duct.

The *hepatic duct* (fig. 156, *e*) is formed by two branches—one from the right, and one from the left lobe, which soon blend in a common tube. After a distance of one inch and a half it is joined by the duct of the gall-bladder (*f*); and the union of the two gives rise to the common bile duct (*g*).

Hepatic artery.

The *hepatic artery* (*h*) is divided into two for the chief lobes, and its branches are surrounded by nerves and lymphatics.

Vena portæ.

The *vena portæ* (*b*) branches, like the artery, into two trunks for the right and left lobes, and gives an offset to the Spigelian lobe; its left branch is the longest.

Umbilical vein in the fetus;

Fetal condition of the umbilical vein. Before birth the pervious umbilical vein occupies the longitudinal fissure, and opens posteriorly into the vena cava; the portion of the vessel behind the transverse fissure receives the name *ductus venosus*. Branches are supplied from it to both lobes of the liver; and a large one, directed to the right lobe, is continuous with the left piece of the vena portæ. Purified or placental blood circulates through the vessel at that period.

condition after birth.

Adult state. After birth the part of the umbilical vein in front of the transverse fissure is closed, and becomes eventually the round ligament (fig. 156, *c*). The ductus venosus is also obliterated, only a thin cord (*d*) remaining in its place. Whilst the lateral branches, which are in the same line as, and continuous with the left branch of the vena portæ, remain open, and subsequently form the left division of the vena portæ. Occasionally the ductus venosus is found more or less pervious.

Lobular structure; incased by two coats.

STRUCTURE OF THE LIVER. The substance of the liver consists of small bodies called lobules or acini; together with vessels which are concerned both in the production of the secretion, and in the nutrition of the organ. The whole is surrounded by a fibrous and a serous coat.

Serous coat,

Serous coat. The peritoneum invests the liver almost completely, and adheres closely to the subjacent coat. At certain spots intervals exist between the two, viz. in the fissures occupied by vessels, along the line of attachment of the ligaments, and at the surface touching the gall-bladder.

where deficient.

Fibrous covering is prolonged to the interior.

The *fibrous covering* is very thin, but it is rather stronger where the peritoneum is not in contact with it. It invests the liver, and is continuous at the transverse fissure with the fibrous sheath (capsule of Glisson) surrounding the vessels in the interior. When the membrane is torn from the surface, it will be found connected with fine shreds entering into the liver.

Lobules of the liver;

Size and form of the lobules. The lobules (fig. 159, *l*) constitute

the proper secreting substance, and can be seen either on the exterior of the liver, on a cut surface, or by means of a rent in the mass. As thus observed, these bodies are about the size of a pin's head, and measure from $\frac{1}{20}$th to $\frac{1}{10}$th of an inch in diameter. Closely massed together they possess a dark central point; and there are indications of lines of separation between them, though they communicate by vessels. By means of transverse and vertical sections of the lobules, their form will appear flattened on the exterior, but many sided in the interior of the liver. They are clustered around the smallest divisions of the hepatic vein, to which each is connected by a small twig issuing from the centre, something like the union of the stalk with the body of a small fruit.

size and appearance; form. Position to veins.

To study the minute structure of the lobules, a microscope will be necessary; and the different vessels of the liver should be minutely injected.

Constituents of the lobules. Each lobule is composed of minute hepatic cells, which are arranged web-like amongst the ducts and vessels; and it is provided with a capillary network of vessels, and with a plexus of the bile duct.

A lobule is a distinct gland.

Fig. 157.*

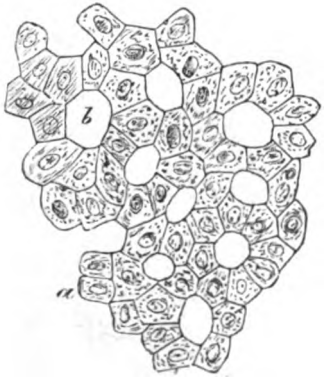

Cells of the lobules. The hepatic or *biliary* cells (fig. 157, *a*) form the chief part of the lobule; they are irregular in form, being rounded or many sided, and possess a bright nucleus, or even more than one. In size they vary from $\frac{1}{1000}$th to $\frac{1}{800}$th of an inch. They are of a yellowish colour, and enclose granular particles, together with fat and yellow colouring matter. These nucleated cells adhere together by their surfaces so as to form rows radiating from the centre, with spaces (*b*) between them for the bloodvessels and ducts. The cells are concerned in the secretion of the bile.

Biliary cells of the lobule, form: size, and contents; arrangement.

Vessels of the lobule (fig. 158, B). The smallest branches of the *vena portæ*, after uniting in a circle around the lobule, where they are named *interlobular* (*a*), enter its substance, and form therein a network of capillaries (*c*) near the circumference.

Its vessels, viz. vena portæ,

A small branch of the *hepatic vein* (*d*) occupies the centre of the lobule; its radicles communicate with the portal network, and it issues from the base of the lobule as the *intralobular vein.*

hepatic vein,

The *radicles* of the *bile duct* (fig. 158, A) begin within the lobule in a fine intralobular plexus of ducts (*g*) between the hepatic

and bile duct:

* A magnified representation of the hepatic cells with their arrangement in the lobule. *a.* Cells. *b.* Intercellular space (Henle).

cells (Chrzonszczewsky); they leave the lobule at the circumference, and are joined together outside it in the smallest interlobular branches (*f*).

Use of the vessels.

From the arrangement of the vessels, it appears that the portal vein conducts the blood from which bile is secreted; that the hepatic vein carries away the superfluous blood; and that the secreted bile is received by the plexus of the biliary duct.

Vessels in the liver.

VESSELS OF THE LIVER. Two sets of bloodvessels ramify in the liver:—One enters the transverse fissure, and is directed transversely in spaces (portal canals) where it is enveloped by areolar tissue. The other set (hepatic veins) run from the anterior to the posterior border of the liver without a like sheath. The ramifications of these different vessels are to be followed in the liver.

Fig. 158.*

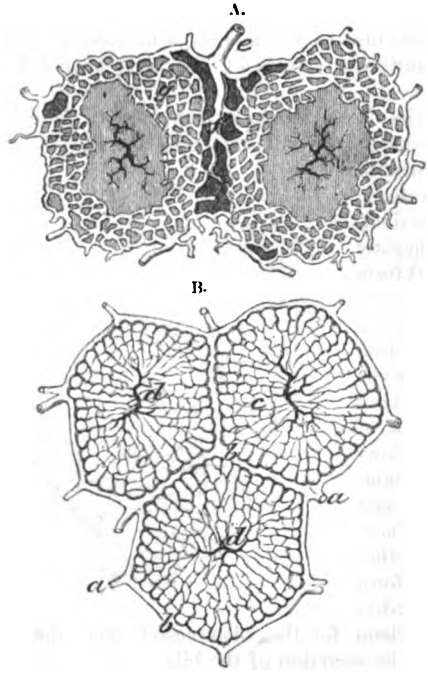

Capsule of Glisson.

The *capsule of Glisson* is a layer of areolar tissue, which envelops the vessels and the ducts in the transverse fissure. In this sheath the vessels ramify, and in it are minutely divided before their termination in the lobules. If a transverse section is made of a portal canal, the vessels will retract somewhat into the loose surrounding tissue.

Vena portæ

The *vena portæ* ramifies in the liver like an artery; and the blood circulates through it in the same manner, viz., from trunk to branches. After entering the transverse fissure the vein divides into large branches; these lie in the portal canals or spaces, with offsets of the hepatic artery, the hepatic duct, and the nerves and lymphatics (fig. 159, p). The

occupies portal canals,

* A. Two lobules of the liver showing the plexus of ducts in the interior, near the circumference (Kiernan); recent inquiries demonstrate the existence of a plexus throughout the lobule. *g*. Intralobular plexus. *f*. Interlobular ducts. *e*. Small branches of the hepatic ducs.

B. Lobules of an injected liver to show the arrangement of the veins. *a*. Smallest branches of the vena portæ ending in the interlobular veins, *b*. *c*. Plexus of portal veins within the lobule. *d*. Intra-lobular commencement of the hepatic vein joining the plexus of the portal vein.

division is repeated again and again until the last branches of the vein (*interlobular*, fig. 158, *b*) penetrate between the lobules; there they unite, and end in the interior as before explained. and supplies branches;

In the portal canals the offsets of the *vena portæ* are joined by small *vaginal* and *surface veins*, which convey blood from branches of the hepatic artery. receives vaginal branches.

The *hepatic artery* (fig. 159, *c*), whilst surrounded by the capsule, furnishes *vaginal* branches, which ramify in the sheath, giving it a red appearance in a well-injected liver; and supply twigs to the coats of the vena portæ and biliary ducts, and to the areolar tissue: from the vaginal branches a few offsets (*capsular*) are given to the coat of the liver. Finally the artery ends in fine interlobular branches, from which offsets enter the lobule, and convey blood into the network between the branches of the vena portæ and hepatic vein (Chrzonszczewsky). Hepatic artery nourishes the vessels, and joins vena portæ: ending in lobules.

Fig. 159.*

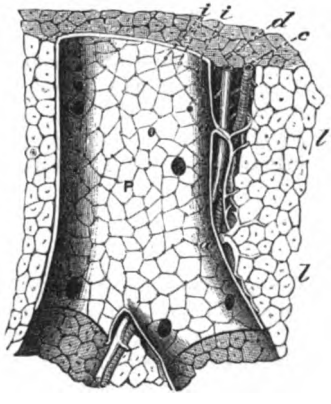

The *hepatic vein* (venæ cavæ hepaticæ) begins by a plexus in the interior of each lobule (fig. 158, *d*), and its smallest radicle issues from the base of the lobule as the *intralobular* vein; these are received into the *sublobular* branches, which anastomose together, and unite into larger vessels. Finally, uniting with neighbouring branches to produce larger trunks, the hepatic veins are directed from before backwards to the vena cava inferior, into which they open by large orifices. The venæ cavæ hepaticæ may be said to be without a sheath, except in the larger trunks: so that when they are cut across the ends remain patent, in consequence of their close connection with the liver structure. Hepatic veins without a sheath begin in the lobules, and end in the vena cava.

Hepatic duct (fig. 158, *e*). The duct commences in the biliary plexus within the lobules. On leaving the lobules the radicles communicate by the interlobular branches (*f*); and the smaller ducts soon unite into larger *vaginal* branches (*d*), which lie in the portal canals with the other vessels. Lastly, the ducts are collected into a right and a left trunk (fig. 156, *e*), and leave the liver at the transverse fissure.† Bile duct, beginning, branches.

* Vessels in a portal canal, and the lobules of the liver (Kiernan). *l*. Lobules of the liver. P. Branch of the vena portæ, with *a*, *a*, vaginal branches which supply interlobular offsets. *c*. Hepatic artery. *d*. Hepatic duct. *i*, *i*. Openings of the interlobular branches of the portal vein.

† Aberrant ducts exist between the pieces of the peritoneum in the left lateral ligament of the liver, and in the pons bridging over the vena portæ and vena cava; they anatomose together, and are accompanied by branches of the vessels of the liver, viz., vena portæ, hepatic artery, and hepatic vein.

Structure of medium-sized and smallest ducts.

Structure. The moderately-sized hepatic ducts consist of a fibrous coat, lined by a mucous layer with cylindrical epithelium ; and penetrating the wall is a longitudinal row of openings, on each side, leading iuto sacs, and into branched tubes which sometimes communicate. In the fine interlobular ducts the coat is formed by a homogeneous structure, with columnar epithelium (Henle).

Lymphatics. Superficial, deep.

Lymphatics of the liver are superficial and deep. The superficial of the upper surface join the lymphatics in the thorax by piercing the diaphragm, and end for the most part in the sternal glands ; those on the under surface enter chiefly the glands by the side of the abdominal aorta, a few uniting with the deep lymphatics, and the coronary of the stomach.

The deep lymphatics accompany the vessels through the liver, and communicate with one of the large contributing trunks of the thoracic duct.

Nerves, source.

Nerves come from the sympathetic and the pneumo-gastric, and ramify with the vessels ; but their mode of ending is not ascertained.

THE GALL-BLADDER.

Use and situation ; form ;

The gall-bladder (fig. 156) is the receptacle of the bile. It is situate in a depression on the under surface of the right lobe of the liver, and to the right of the square lobe. It is pear-shaped, and its larger end (*fundus*) is directed forwards beyond the margin of the liver ; whilst the smaller end (neck) is turned in the opposite direction, and bends downwards to terminate in the cystic duct by a zigzag part (fig. 160).

size ;

In length the gall-bladder measures three or four inches, and in breadth rather more than an inch at the widest part. It holds rather more than an ounce.

connections.

By one surface it is in contact with the liver, and on the opposite it is covered by peritoneum. The larger end touches the abdominal wall opposite the tip of the cartilage of the tenth rib, where it is contiguous to the transverse colon ; and the small end is in contact with the duodenum.

Structure of wall.

Structure. The gall-bladder possesses a peritoneal, a fibrous and muscular, and a mucous coat.

Serous coat.

The *serous coat* is stretched over the under or free surface of the gall-bladder, and surrounds the large end.

Fibrous and muscular stratum.

The *fibrous coat* is strong, and forms the framework of the sac ; intermixed with it are some involuntary *muscular fibres*, the chief being longitudinal, but others circular.

Mucous layer is areolar on surface,

The *mucous coat* is marked internally by numerous ridges and intervening depressions, which give an areolar or honeycomb appearance to the surface. On laying open the gall-bladder this condition will be seen, with the aid of a lens, to be most developed about the centre of the sac, and to diminish towards each extremity. In the bottom of the larger pits are depressions leading to recesses.

The surface of the mucous membrane is covered by a columnar epithelium. with a columnar epithelium :

Where the gall-bladder ends in the cystic duct (fig. 160) its coats project into the interior, and give rise to ridges resembling those in the sacculated large intestine. projections of the wall.

Fig. 160.*

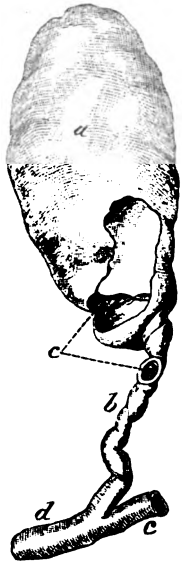

The *cystic duct* (*b*) joins the hepatic duct at an acute angle, to form the ductus communis choledochus. It is about an inch and a half long, and is distended and somewhat sacculated near the gall-bladder. Duct of gall-bladder :

Structure. The coats of the duct are formed like those of the sac from which it leads, but the muscular fibres are very few. The mucous lining is provided with glands, as in the hepatic and common bile ducts (p. 514). structure same as sac, and is provided with glands.

On opening the duct the mucous membrane may be observed to form about twelve semilunar projections (fig. 160, *c*), which are arranged obliquely around the tube, and increase in size towards the gall-bladder. This structure is best seen on a gall-bladder which has been inflated and dried ; as in this state the parts of the duct between the ridges are most stretched. Mucous coat like a screw.

Bloodvessels and nerves. The vessels of the gall-bladder are named *cystic*. The artery is a branch of the hepatic ; and the cystic vein opens into the vena portæ near the liver. The *nerves* are derived from the hepatic plexus, and entwine around the vessels. The *lymphatics* follow the cystic duct, and join the deep lymphatics on the spinal column. Artery and vein, nerve and lymphatics.

THE KIDNEY AND THE URETER.

The kidney has a characteristic form :—flattened on the sides, it is larger at the upper than the lower extremity, and is hollowed out at one part of its circumference. For the purpose of distinguishing between the right and left kidneys, let the excavated margin be turned to the spinal column, with the ureter or the excretory tube behind the other vessels ; and let that end of the viscus be directed downwards, towards which the ureter is naturally inclined. Use and form. To distinguish right from left.

With the special form above mentioned, the kidney is of a deep red colour, with an even surface. Its average length is about four inches ; its breadth two ; and its thickness about one inch ; but the left is commonly longer and more slender than the right kidney. Colour, size,

* Gall bladder and its duct. *a*. Gall bladder. *b*. Bile duct sacculated. *c*. Ridges in the interior. *d*. Common bile duct. *e*. Common hepatic duct.

and weight. Its usual weight is about five ounces and a half in the male, and rather less in the female.

Extremities; The upper extremity of the kidney is rounded, is thicker than the lower, and is surmounted by the suprarenal body. The lower end is flat, and more pointed. The position with respect to the spinal column has been before detailed (p. 472).

surfaces; On the anterior surface the viscus is rounded, but on the opposite surface it is generally flattened.

borders. The outer border is convex; but the inner is excavated, and is

Contents of the fissure; marked by a longitudinal fissure,—*hilum*. In the fissure the vessels

their position. are thus placed with respect to one another:—The divisions of the renal vein are in front, the ureter is behind, and the branches of the artery lie between the two. On the vessels the nerves and lymphatics

Sinus. ramify; and areolar tissue and fat surround the whole. Opposite the fissure is a hollow in the interior of the kidney, named *sinus*, in which the vessels and the duct are contained before they pierce the renal substance.

Open the kidney, and clean the vessels. *Dissection.* To see the interior it will be necessary to cut through the kidney from the inner to the outer border; and to remove the loose tissue from the vessels, and from the division of the excretory duct. The hollow or sinus containing the bloodvessels now comes completely into view.

Renal substance divided into cortical and pyramidal. The *interior of the kidney* (fig. 161) appears on a section to consist of two different materials, viz., of an external granular or cortical portion; and of internal, darker coloured, pyramidal masses, which converge towards the centre. But these dissimilar-looking parts are constructed of urine tubes, though with a different arrangement.

Fig. 161.*

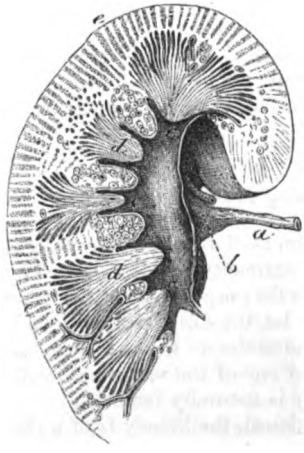

Pyramids: The *pyramidal masses* (*d* pyramids of Malpighi), are twelve or eighteen in number, and converge to the sinus of the kidney. The

number, apex, apex of each mass, which is free from cortical covering, is directed to the sinus, and ends in a smooth, rounded part, named *mamilla* or

ends in papilla: *papilla* (*c*). In it are the openings of the urine tubes, which are about twenty in number, some being situate in a central depression and the others on the surface; and it is surrounded by one of the divisions (calyx) of the excretory tube. Occasionally two of the

base. masses are united in one papillary termination. The base is em-

* Section through a piece of the kidney, showing the medullary and cortical portions, and the beginning of the ureter. *a*. Ureter. *b*. Pelvis of the ureter. *c*. Calyx of the excretory tube. *d*. Pyramidal portions; *e*. Cortical portion of the kidney (Henle).

bedded in the cortical substance, and is resolved into bundles of tubes which are prolonged into the cortical covering.

Each pyramidal mass is constructed of uriniferal tubes (tubes of Bellini) which open below at the apex of the papilla (fig. 162, *a*); and the cut surface has a grooved appearance indicatory of its construction. If the mass is compressed, urine will exude from the tubes through the apertures in the apex. Composition.

The *cortical* or investing *part* (fig. 161, *e*) forms about three-fourths of the kidney; it covers the pyramidal masses with a layer about two lines in thickness, and sends prolongations between the same nearly to their apices. Its colour is of a light red, unless the kidney is blanched; and its consistence is so slight that the mass gives way beneath the finger. In the injected kidney red points (Malpighian bodies) are scattered through the cortex, giving it a granular appearance. Extent of cortical substance; colour; consistence.

STRUCTURE OF THE KIDNEY. The mass of the kidney consists of minute convoluted tubes, intermixed with bloodvessels, lymphatics, nerves, and an intertubular matrix. The whole is incased by a fibrous coat. Kidney incased by a fibrous coat.

The *fibrous coat* is a white layer, which is connected with the kidney by fine processes and vessels, and is readily detached from it by slight force. At the inner margin of the kidney it sinks into the sinus, and sends processes on the entering vessels and excretory duct. Fibrous coat sends in offsets.

Stroma or *matrix*. Between the tubules and the vessels of the kidney is a uniting material, which surrounds and isolates them, and is most abundant in the cortical substance. It somewhat resembles areolar tissue in its nature, and is fibrous at some spots. Matrix of kidney.

To obtain a knowledge of the anatomy of the secreting tubes, and of the bloodvessels, the dissector will require a microscope, and good fine injections of the kidney.

Secretory tubules. The *uriniferous tubes* (tubuli uriniferi) occupy successively the cortical substance, and the Malpighian pyramids; but they have a different arrangement in each, as is delineated below (fig. 162, *a*). Uriniferous tubes; their arrangement.

In the *Malpighian pyramid* the tubes are straight, and ascend from the apertures in the apex, bifurcating repeatedly, as far as the base, and forming a cone which resembles the stem and branches of a tree. At the wide end of the pyramid they are collected into bundles which reach nearly to the surface of the kidney, and become convoluted as they enter the cortex, but some unite in arches (Henle). Near the apex they measure $\frac{1}{300}$th of an inch across, but the last subdivisions are only half that size, or $\frac{1}{600}$th of an inch. In the Malpighian pyramid: size and ending,

Descending between the straight tubes are the small "looped tubes" of Henle (fig. 162, *g*). These run down from the cortical substance nearly to the apex of the pyramid, where they turn upwards, forming loops with the convexity down, and ascend to open into the straight tubes: their size is about a third of the others. mixed with loops of Henle, which are small.

In the *cortical substance* the tubes are more numerous and very convoluted (fig. 163); they have an average width of $\frac{1}{600}$th of an In the cortical substance

are convoluted, and end; inch, and are surrounded by a capillary plexus of bloodvessels (fig. 164 A). At the one end (farther) each tube is dilated into the Malpighian corpuscle (*b*); and at the other it passes into a straight tube or joins an "arch" at the base of the pyramid. The "looped

Fig. 162.*

Fig. 163.†

mixed with looped tubes: tubes" of Henle (fig. 162) have the same arrangement in the cortical substance as the larger tubuli uriniferi.

structure. The wall of the convoluted tubes consists of a thin basement membrane, and is lined by a thick, nucleated, and granular epithelium.

Malpighian bodies, *Malpighian corpuscles* (fig. 164, A). These small bodies are connected with the free ends of the convoluted tubes, one to each:

position; and are arranged in double rows in the cortical substance between the pyramids, one row being on each side of an interpyramidal branch of artery, from which they receive twigs; each measures

size and composition. about $\frac{1}{140}$th of an inch, and consists of an incasing capsule with an enclosed tuft of bloodvessels (glomerulus).

The capsule; The capsule (*b*) is the dilated end of the convoluted tube, and is

how formed. perforated at the extremity by two small bloodvessels. Its wall consists of a thin basement membrane, and is lined by a transparent laminar epithelium.

The bloodvessels, The glomerulus (fig. 164, B) is formed by the intercommunications

* Plan of the arrangement of the uriniferal tubes. *a*. Tube at its ending in the pyramid. *b*. Divisions of the same tube in the pyramid. *d*. Arches of Henle. *c*. Twisted tubes joining the "arches." *g*. Looped tube of Henle, with its convoluted part, *f*, and Malpighian corpuscle, *e*, in the cortical substance.

† Plan of contorted urine tubes ending in Malpighian corpuscles, which are connected with the small arteries (*d*). *a*. Urine tube. *b*. Malpighian corpuscles. *c*. Interpyramidal branch of renal artery (Bowman).

of two vessels piercing the capsule, and is clothed with epithelium. One of the two, the afferent vessel (*d*), is an offset of the renal artery, and divides into convoluted loops of the fineness of capillaries, which form the exterior of the tuft. The other, the efferent vessel (*f*), begins in the interior of the tuft by the union of the loops on the outer surface; and passing out is distributed in a close network of capillaries (*g*) on the convoluted urine tubes, and in one with elongated meshes on the straighter tubes near the pyramids. The office of the glomerulus is to secrete the watery part of the urine.

two, afferent, and efferent, which unite. Use of glomerulus.

BLOODVESSELS. The artery and vein distributed to the kidney are very large in proportion to the size of the organ they nourish.

Blood-vessels of kidney.

Renal artery. As the artery enters the kidney it divides into four or five branches, which are invested by sheaths of the fibrous capsule, and reach the bases of the pyramids of Malpighi, where they form arches. From those arches arise small interpyramidal

Branches of the artery supply Malpighian bodies,

Fig. 164.*

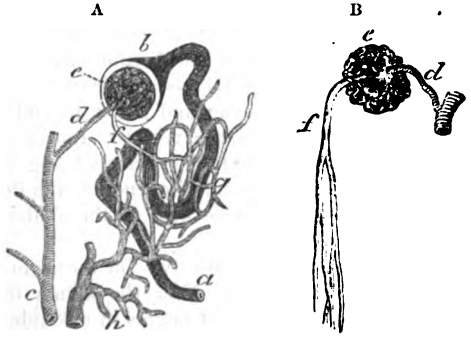

branches, which ascend towards the surface, and furnish the afferent twigs to the Malpighian bodies, whose arrangement has been referred to. Other offsets are supplied to the capsule and matrix of the kidney; the former anastomose with the subperitoneal branches of the lumbar arteries.

and texture of the kidney:

Straight vessels descend amongst the tubes in the pyramids of Malpighi, and some form loops like the tubes of Henle.

straight vessels in pyramids.

Renal vein. This vein begins in the capillary plexuses on the convoluted urine tubes; and its small branches, receiving twigs from the matrix and the fibrous coat, unite into larger veins, which anastomose freely around the bases of the pyramids of Malpighi. At this spot they are joined by offsets from capillary plexuses in

Veins begin around tubules; anastomose around pyramids,

* Plan of the vessels connected with the urine tubes. A. *a.* Urine tube. *b.* End-dilatation. *c.* Interpyramidal artery. *d.* Afferent branch. *e.* Glomerulus. *f.* Efferent vessel. *g.* Plexus of capillaries around the urine tube. *h.* Radicles of the veins.

B. *e.* Glomerulus. *d.* Afferent and *f*, efferent vessel of the glomerulus. Bowman.

and unite into one. the pyramids; and the larger trunks then accompany the arteries to the sinus of the kidney. Finally all are united into one trunk, which opens into the vena cava.

Nerves. *Nerves.* The ramifications of the sympathetic nerve may be traced to the smaller branches of the artery.

Absorbents. The *absorbents* are superficial and deep:—The deep absorbents are supposed to begin in a plexus between the urine tubes. Both unite at the hilum of the kidney, and join the lumbar glands.

Ureter; office; length. Size varies. The URETER is the tube by which the fluid secreted in the kidney is conveyed to the bladder. Between its origin and termination the canal measures from sixteen to eighteen inches in length. Its size corresponds commonly with that of a large quill. Near the kidney it is dilated into a funnel-shaped part, named *pelvis;* and near the bladder it is again somewhat enlarged, though the lower aperture by which it terminates is the narrowest part of the tube. Its relative anatomy must be studied afterwards, when the body is in a suitable position.

Course, and connections. In its course from the one viscus to the other, the ureter is close beneath the peritoneum, and is directed obliquely downwards and inwards along the posterior wall of the abdomen as far as the pelvis; here it changes its direction, and becomes almost horizontal. At first the ureter is placed over the psoas, inclining on the right side towards the inferior vena cava; and about the middle of the muscle it is crossed by the spermatic vessels. Lower down it lies over the common or the external iliac artery, being beneath the sigmoid flexure on the left side, and the end of the ileum on the right side. Lastly, it lies below the level of the obliterated hypogastric artery (p. 553).

Sometimes double. Sometimes the ureter is divided into two for a certain distance.

Ureter dilated near the kidney, has calices, which embrace pyramids. *Part in the kidney* (fig. 161, *b*). Near the kidney the ureter is dilated into a pouch called *pelvis*. It begins in the kidney by a set of cup-shaped tubes, named *calices* or infundibula, which vary in number from seven to thirteen. Each cup-shaped process embraces the rounded end of a pyramidal mass, and receives the urine from the apertures in that projection; sometimes a calyx surrounds two or more masses. The several calices are united together to form two or three larger tubes; and these are finally blended in the ureter.

Two coats in ureter, muscular and mucous. *Structure.* Besides an external fibrous layer, the ureter possesses a muscular and a mucous coat.

The *muscular* covering is composed of an external or longitudinal, and of an internal or circular stratum.

Epithelium many layers. The *mucous* coat is thrown into longitudinal folds during the contracted state of the ureter. Its epithelium consists of layers of cells of different shapes; thus, at the free surface they are squarish, at the attached surface rounded, whilst in the intermediate strata they are cylindrical (Kölliker).

The calices also two coats. The *calices* resemble the rest of the duct in having a fibrous, a muscular, and a mucous coat. Around the base of the pyramid the calyx is continuous with the enveloping tunic of the kidney; and

at the apex the mucous lining is prolonged into the uriniferal tubes through the small openings.

Vessels. The *arteries* are numerous but small, and are furnished by the renal, spermatic, internal iliac, and inferior vesical. The *veins* correspond with the arteries. Vessels.

The *lymphatics* are received into those of the kidney. Lymphatics.

THE SUPRARENAL BODY.

This small body, whose use is unknown, has received its name from its position to the kidney. Its vessels and nerves are numerous, but it is not provided with any excretory duct. Use unknown. No duct.

One on each side, it is situate on the upper end, and the fore part of the kidney; and without care it may be removed with the surrounding fat, which it resembles. Its colour is a brownish yellow. Situation.

It is like a cocked hat in form, with the upper part convex, and the base or lower part hollowed, where it touches the kidney. Form and colour.

In the adult it measures about one inch and a half in depth, and rather less in width; and its weight is between one and two drachms, but the left is commonly larger than the right. Size and weight.

Areolar tissue attaches the suprarenal body to the kidney; and large vessels and nerves retain it in place. The connections with the surrounding parts are the same as those of the upper end of the kidney. Thus it rests on the diaphragm on both sides; whilst above the right is the liver, and above the left the pancreas and the spleen. On the inner side of the right capsule is the vena cava, with part of the solar plexus; and internal to the left is the aorta, with the same plexus of nerves. Connections.

Structure (fig. 165). A perpendicular section shows the suprarenal body to be formed of a firm or external (cortical) layer, and of an internal (medullary) soft and dark material. With the microscope this body may be seen to consist of cells, which are lodged in spaces formed by a stroma of areolar tissue, with vessels and nerves. Two different structures: each has stroma, with cells.

The whole is surrounded by a thin *fibrous capsule* (*a*), which sends processes into the interior, and along the bloodvessels. Surrounded by a capsule.

The *cortical* part, yellowish in colour and striated, makes about two thirds of the thickness of the whole body. Its *stroma* of areolar tissue (*a*) forms a thin surface layer, and is connected internally with processes or septa, which are so arranged as to build up spaces elongated from without inwards, and arranged vertically around the centre; but near the surface there are smaller oval spaces, some of them crossing the deeper and larger. The spaces or loculi (*b*) are filled by columnar masses of cells, but slight force readily removes these from their containing hollows. Cortical part. Thickness: its tissue forms spaces for masses of cells.

The *central* or medullary portion (*c*) is rather red in colour, or it may be dark brown or black from the presence of blood. About half as thick as the cortical part, it possesses internally small round or oval spaces, on a section, which are vein trunks cut across. The areolar tissue of its *stroma* is very fine, and forms a network with Medullary part. Thickness. Spaces in it.

Its tissue forms a net-work for cells.

small but regular meshes; and the medullary is separated generally from the cortical portion by a layer of areolar tissue. Cells fill the meshes.

Characters of the cells in cortex, size; in medullary part.

Cells. The cells filling the loculi of the stroma in the cortex, are nucleated with oil globules and fine granules; and being packed in masses, they take on a polygonal form: they measure about the $\frac{1}{1700}$th of an inch. In the medullary portion the cells resemble those of the cortex, except that they do not contain oil particles; and they are rather larger and more granular, measuring about $\frac{1}{1000}$th of an inch.

Fig. 165.*

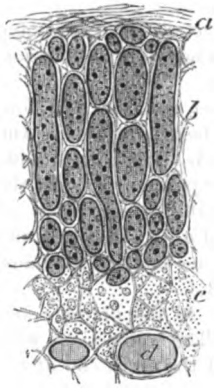

Arteries.

Bloodvessels. Numerous *arteries* are furnished to the suprarenal body from the diaphragmatic and renal vessels, and from the aorta. In the interior the arteries ramify in the cortex along the septa between the cell masses; and, frequently anastomosing together, end in a fine capillary network, with elongated meshes, around the loculi. In the medullary part the fine arteries are distributed through the stroma.

Veins.

The *veins* originate in capillary plexuses; and the several radicles, uniting in large branches which pass through the centre of the medullary part, are collected finally into one trunk; this opens on the right side into the vena cava, and on the left into the renal vein. Other smaller veins pass out through the cortex to the renal vein and the vena cava.

Nerves.

Nerves. The nerves are very numerous and large, and pass inwards along the septa of the cortical part. Branching, they extend between the cortical and medullary parts in the layer of areolar tissue; and in the medullary substance they form a network in the areolar structure, but their ending is unknown.

Lymphatics are superficial and deep, and both join those of the kidney; the arrangement of the deep is undetermined.

THE TESTES.

Testes situated in the scrotum,

The testes are the glandular organs for the secretion of the semen. Each is suspended in the scrotum by the spermatic cord and its coverings (p. 452), but the left is usually lower than the right; and each is provided with an excretory duct named vas deferens. A serous sac partly surrounds each organ.

To see the serous sac.

Dissection. For the purpose of examining the serous covering of the testicle (tunica vaginalis), make a small aperture into it at the

* Vertical section of the suprarenal body. *a.* Surface layer of stroma. *b.* Cells in the cortex. *c.* Medullary portion. *d.* Spaces in the medullary part (Harley).

upper part, and inflate it. The sac and the spermatic cord are then to be cleaned; and the vessels of the latter are to be followed to their entrance into the testicle.

The *tunica vaginalis* (fig. 166, *d*) is a serous bag, which is continuous in the fetus with the peritoneal lining of the abdomen, but becomes subsequently a distinct sac through the obliteration of the part connecting the two (p. 452). Tunica vaginalis

It invests the testicle after the manner of other serous membranes; for the testicle is placed behind it, so as to be partly enveloped by it. The sac, however, is larger than is necessary for covering the testicle, and projects some distance above it. Like other serous membranes, it has an external rough, and an internal secerning smooth surface; and like them it has a visceral and a parietal part. To examine its disposition the sac should be opened. partly covers the testicle, and lines scrotum.

Fig. 166.*

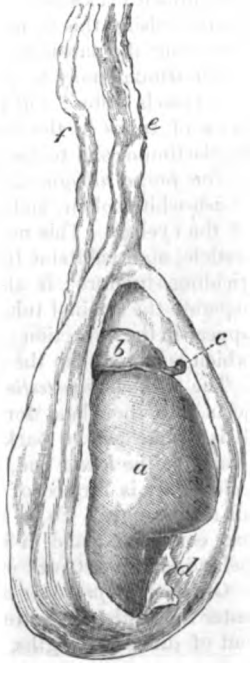

The visceral layer (tunica vaginalis testis) covers the testicle, except posteriorly where the vessels lie. On the outer side it extends farther back than on the inner, and forms a pouch between the testis and the arched body (epididymis) on this aspect of the organ. Its visceral part,

The parietal part of the sac (tunic. vagin. scroti) is more extensive than the piece covering the testicle, and lines the contiguous layer of the scrotum. and parietal.

Form and position of the testis (fig. 166). The testicle is oval in shape, with a smooth surface, and is flattened on the sides. The anterior margin is convex; and the posterior, which is flattened, is pierced by the spermatic vessels and nerves. Stretching like an arch along the outer side is the epididymis (*b*). Attached to the upper end of the testis is a small body (*c*) two or three lines in length, (corpus Morgagni,) which is the remains of the upper end of the fetal duct of Müller; and occasionally other smaller projections of the tunica vaginalis are connected with the top of the epididymis. Testicle oval. Margins. Corpus Morgagni.

The testis is suspended obliquely, so that the upper part is directed forwards and somewhat outwards, and the lower end backwards and rather inwards. Suspended obliquely.

Size and weight. The length of the testis is an inch and a half or two inches; from before backwards it measures rather more than an inch, and from side to side rather less than an inch. Its weight Dimensions, and weight.

* The testis with the tunica vaginalis laid open. *a*. Testicle. *b*. Head of the epididymis. *c*. Corpus Morgagni. *d*. Parietal part of the tunica vaginalis. *e*. Vessels of the spermatic cord. *f*. Vas deferens.

is nearly an ounce, and the left is frequently larger than the other.

A dense tunic contains small secreting tubes.

STRUCTURE. The substance of the testicle is composed of minute secerning tubes, around which the bloodvessels are disposed in plexuses. Surrounding and supporting the delicate seminiferal tubes is a dense covering—the tunica albuginea. Its excretory or efferent duct is named vas deferens.

How to see the structure of the testis.

Dissection. With the view of examining the investing fibrous coat, let the testis be placed on its outer side, viz. that on which the epididymis lies, and let it be fixed firmly in that position with pins. The fibrous coat is to be cut through along the anterior part, and thrown backwards as far as the entrance of the bloodvessels. Whilst raising this membrane a number of fine bands will be seen traversing the substance of the testicle, and a short septal piece (mediastinum) may be perceived at the back of the viscus, where the vessels enter; but it will be expedient to remove part of the mass of tubes in the interior, to bring more fully into view the mediastinum, and to trace back some of the finer septa to it.

Fibrous coat; characters; use.

The *tunica albuginea*, or the fibrous coat of the testicle, is of a bluish-white colour, and resembles in appearance the sclerotic coat of the eyeball. This membrane protects the secreting part of the testicle, and maintains the shape of the organ by its dense and unyielding structure: it also sends inwards processes to support and separate the seminal tubes. These several offsets of the membrane appear in the dissection; and one of them at the back of the testicle, which is larger than the rest, is the mediastinum.

Sends inwards processes, as the mediastinum

The *mediastinum testis* (fig. 167, *d*) (corpus Highmorianum) projects into the gland for a third of an inch with the bloodvessels. It is situate at the back of the testis, extending from the upper nearly to the lower end, and is rather larger and deeper above than below. It is formed of two pieces, which are united anteriorly at an acute angle. To its front and sides the finer septal processes are connected; and in its interior are contained the bloodvessels behind, and a network of seminal ducts in front (rete testis).

and finer septa:

Of the *finer processes* of the tunica albuginea (fig. 167, *b*) which enter the testis, there are two kinds. One set round and cord-like, but of different lengths, is attached posteriorly to the mediastinum, and serves to maintain the shape of the testis. The other set forms delicate membranous septa, which divide the mass of seminal tubes into lobes, and join the mediastinum, like the rest.

a vascular layer lines it (tunica vasculosa).

Within the tunica albuginea is a thin vascular layer, *tunica vasculosa* (Sir A. Cooper), which lines the fibrous coat, covering the different septa in the interior of the gland. It is formed of the ramifications of the bloodvessels, united by areolar tissue, like the pia mater of the brain: in it the arteries are subdivided before they are distributed on the secerning tubes, and the small veins are collected into larger trunks.

Seminal tubules; appearance and

Form and length of the seminal tubes (tubuli seminiferi). The secerning or seminal tubes are very convoluted, and are but slightly held together by fine areolar tissue and surrounding blood-

vessels, so that they may be readily drawn out of the testis for some distance : their length is said by Lauth to be two feet and a quarter. length.

Ending, size and structure. Within the lobes of the testis some tubes end in distinct closed extremities ; but the rest communicate, forming loops or arches. The diameter of the tubules varies from $\frac{1}{200}$th to $\frac{1}{150}$th of an inch. The wall of the tubule is formed of a thin translucent membrane, but it has considerable strength. Lining the interior in the child is a nucleated granular epithelium, with polygonal cells ; but in the adult the tube is filled by cells of the spermatic corpuscles in different stages of development. On the exterior is a plexus of bloodvessels. Communications ; size ; structure ;

Names from the arrangement of the tubes. To different parts of the seminal tubes, the following names have been applied. Where the tubules are collected into masses, they form the lobes of the testis. As they enter the fibrous mediastinum they become straight, and are named tubuli recti. Communicating in the mediastinum, they produce the rete testis. And, lastly, as they leave the upper end of the gland they are convoluted, and are called coni vasculosi, or vasa efferentia. Tubes change their name.

Fig. 167 *

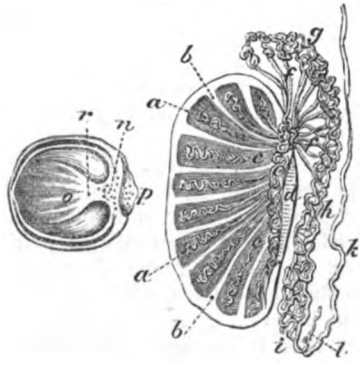

The *lobes of the testis* (fig. 167, *a*) are formed by bundles of the seminiferal tubes, and are situate in the intervals between the processes of the tunica albuginea : their number is differently stated :—according to one authority (Berres) they are 250 ; but according to another (Krause) 400 or more. They are conical in form, with the base of each at the circumference, and the apex at the mediastinum testis ; and those in the centre of the testicle are the largest. They form the lobes : number, shape,

Each is made up of one, two or more tortuous seminal tubules ; and the minute tubes in one lobe are united with those in the neighbouring lobes. Towards the apex of each lobe the tubules become less bent, and are united together ; and the tubuli of the several lobes are further joined at the same spot into larger canals —the tubuli recti. tubes in them, and arrangement.

Tubuli recti (fig. 167, *c*). The seminal tubes uniting together Tubes next

* Vertical and horizontal sections of the testis to show the arrangement of the seminal tubes, and septa. *a*. Lobes of the testis. *b*. Septa between the lobes. *c*. Tubuli recti. *d*. Mediastinum testis. *e*. Rete testis. *f*. Vasa efferentia. *g*. Globus major. *h*. Body, and *i*, globus minor of the epididymis. *k*. Vas deferens. *l*. Vas aberrans. *n*. Rete testis, cut. *o*. Finer septa. *p*. Epididymis, cut across. *r*. Mediastinum, cut across.

become straight (tubuli recti);

become larger ($\frac{1}{60}$th of an inch) and straighter in direction, and are named tubuli recti or vasa recta: they are about twenty in number, and piercing the fibrous mediastinum enter into the rete testis.

afterwards join together (rete testis),

Rete testis (fig. 167, *e*). In the mediastinum the seminal tubes have very thin walls, and are situate in the anterior part, in front of the bloodvessels; they communicate freely so as to form a network.

and leave the gland as vasa efferentia.

Vasa efferentia (fig. 167, *f*). About twelve or twenty seminal tubes issue from the top of the rete, and leave the upper end of the testicle as the vasa efferentia: these are larger than the tubes with which they are continuous, and end in the common excretory duct. Though straight at first they soon become convoluted, and have been named *coni vasculosi*. In the natural state they are about half an inch in length, but when unravelled they measure six inches; and they join the excretory duct at intervals of about three inches.

Structure.

They have a muscular coat of longitudinal and circular fibres; and the epithelium of the mucous lining is columnar and ciliated.

Excretory duct

The EXCRETORY DUCT receives the vasa efferentia from the upper part of the gland, and extends thence to the urethra. Its first part, which is in contact with the testis, is very flexuous, and forms the epididymis: but the remainder is straight, and is named vas deferens.

is bent on the testicle forming epididymis:

The *epididymis* (fig. 167, *h*) extends in the form of an arch along the outer side of the testis, from the upper to the lower end, and receives its name from its situation. Opposite the upper part of the testicle it presents an enlarged portion or head, the *globus major* (*g*); and at the lower end of that organ it becomes more pointed

named parts.

or tail-like—*globus minor* (*i*), before ending in the vas deferens. The intervening narrow part of the epididymis is called the *body* (*h*). Its head is attached to the testis by the vasa efferentia; and its lower part is fixed to the tunica albuginea by fibrous tissue, and by the reflection of the tunica vaginalis.

Is but a single tube:

The epididymis is formed of a single tube, bent in a zigzag way, whose coils are united into a solid mass by fibrous tissue. After the removal of the serous membrane and some fibrous tissue this

length and size.

part of the tube may be uncoiled; it will then measure twenty feet in length. The diameter of its canal is about $\frac{1}{170}$th of an inch, though there is a slight diminution in size towards the globus minor, but it is increased finally in the vas deferens.

Where it is straight it is the vas deferens:

The *vas deferens* (fig. 167, *k*) begins opposite the lower end of the testis, at the termination of the globus minor of the epididymis. At first the excretory duct is slightly wavy, but afterwards it becomes for the most part a firm round tube: near its termination it is enlarged again and sacculated, but this condition will be referred to with the viscera of the pelvis.

this opens into the urethra;

In its course to the urethra it ascends on the inner side of the testicle, and along the bloodvessels of the spermatic cord with which it enters the internal abdominal ring; it is then directed over the side of the bladder, and through the prostate to open into the

urethra. The length of this part of the excretory duct is about two feet, and the width of its canal about $\frac{1}{30}$th of an inch. length and size.

Opening sometimes into the vas deferens, at the angle of union with the epididymis, is a small narrow cæcal appendage, the *vas aberrans* of Haller (fig. 167, *l*). It is convoluted, and projects upwards for one or two inches amongst the vessels of the cord. Like the epididymis, it is longer when it is uncoiled: its capacity is greatest at the free end. Its use is unknown. Vas aberrans occasionally present: situation and size

Structure. The excretory duct of the testis has a thick muscular coat, which is covered externally by fibrous tissue, and lined internally by mucous membrane. To the feel the duct is firm and wiry, like whip-cord. On a section its wall is dense and of a rather yellow colour, but it is thinnest at the head of the epididymis. Two coats form the duct:

The *muscular coat* is composed of longitudinal and circular fibres arranged in strata. Both externally and internally is a longitudinal layer, the latter being very thin; and between them is the layer of circular fibres. a muscular,

The *mucous membrane* is marked by longitudinal folds in the straight part of the canal, and by irregular ridges in the sacculated portion. A columnar epithelium, though not ciliated, covers the inner surface; but in the epididymis it is ciliated (Becker). and a mucous.

*Organ of Giraldès.** In the spermatic cord of the fetus and child, close above the epididymis, is a small whitish granular-looking body ("Corps Innominé," Giraldès), about half an inch long—the remains of the lower part of the Wolffian body of the embryo. With slight magnifying power its component white granules are resolved into small vesicles, and convoluted tubes of varying shape, filled with a clear thick fluid; their wall consists of a thin membrane, lined by flattened epithelium, with plexuses of bloodvessels ramifying on the exterior. Organ of Giraldès: remains of Wolffian body, constituents, structure.

Bloodvessels and nerves of the testicle. The branches of the *spermatic artery* supply offsets to the epididymis, and pierce the back of the testicle to enter the posterior part of the mediastinum. The vessels are finely divided in the vascular structure lining the interior of the tunica albuginea; and offsets are continued on the fine septa to the seminal tubules, on which they are distributed in capillary plexuses. Spermatic artery.

The *spermatic vein* begins by radicles in the plexuses around the seminal tubes, and issues from the gland at the back, being there joined by veins from the epididymis. As it ascends along the cord its branches form the spermatic plexus; it joins the vena cava on the right side, and the renal vein on the left (p. 537). Spermatic vein.

The arrangement of the *lymphatics* in the testicle is unknown; external to that body they ascend on the bloodvessels, and join the lumbar glands. Lymphatics

The *nerves* are derived from the sympathetic, and accompany the arteries to the testis: their ending has not been seen. and nerves.

* Sur un Organe placé dans le Cordon Spermatique, et dont l'existence n'a pas été signalée par les Anatomistes. Par F. Giraldès. Proceedings of the Royal Society for May, 1858.

Vessels of the duct.

Vessels of the vas deferens. A special *artery* is furnished to the excretory duct from the upper or lower vesicle, and reaches as far as the testis, where it anastomoses with the spermatic artery. *Veins* from the *epididymis* enter the spermatic vein. The *nerves* are derived from the hypogastric plexus.

SECTION V.

DIAPHRAGM WITH AORTA AND VENA CAVA.

Dissect blood vessels and muscles.

Directions. After the body is replaced in its former position on the Back, the student should prepare first the diaphragm, next the large vessels and their branches, and then the deep muscles of the abdomen.

To see the diaphragm.

Dissection. For the dissection of the diaphragm it will be necessary to remove the peritoneum, defining especially the central tendinous part, and the fleshy processes or pillars which are fixed to the lumbar vertebræ. Whilst cleaning the muscle the student should be careful of the vessels and nerves on the surface, and of others in and near the pillars.

Define arches.

On the right side two aponeurotic bands or arches, near the spine, which give attachment to the muscular fibres, should be dissected: —one curves over the internal muscle (psoas); the other extends over the external muscle (quadratus), and will be made more evident by separating from it the fascia covering the quadratus.

Diaphragm, situation and form.

The DIAPHRAGM (fig. 168, A) forms the vaulted moveable partition between the thorax and the abdomen. It is fleshy externally, where it is attached to the surrounding ribs and the spinal column, and has its tendon in the centre.

Origin at the circumference.

The *origin* of the muscle is at the circumference, and is similar on each side of the middle line. Thus, it is connected by fleshy slips with the inner surface of the xiphoid cartilage, and of the six lower ribs; with two aponeurotic arches between the last rib and the spinal column—one being placed over the quadratus lumborum, and the other over the psoas muscle; and, lastly, it is connected with the lumbar vertebræ by a thick muscular piece or pillar. From this extensive origin the fibres are directed inwards, with different degrees of obliquity and length, to the central tendon, but some have a peculiar disposition in the pillars which will be afterwards noted (page 530).

Insertion of fibres into a central tendon.

Parts in contact with the under surface,

The abdominal surface is concave, and is covered for the most part by the peritoneum. In contact with it on the right side are the liver and the kidney; and on the opposite side, the stomach, the spleen, and the left kidney: in contact also with the pillars is the pancreas, together with the solar plexus and the semilunar ganglia. The thoracic surface is covered by the pleura of each side and the pericardium, and is convex towards the thorax (p. 369).

and with the upper.

Attachment of border.

At the circumference of the midriff the fleshy processes of origin

alternate with like parts of the transversalis muscle ; but a slight interval separates the slips to the xiphoid cartilage and seventh rib, and a second space exists sometimes between the fibres from the last rib and the arch over the quadratus lumborum muscle. In it are certain apertures for the transmission of things from the thorax to the abdomen. Intervals in the muscle. Apertures.

The muscle is convex towards the chest, and concave to the abdomen. Its arch reaches higher on the right than the left side Arch.

Fig. 168.*

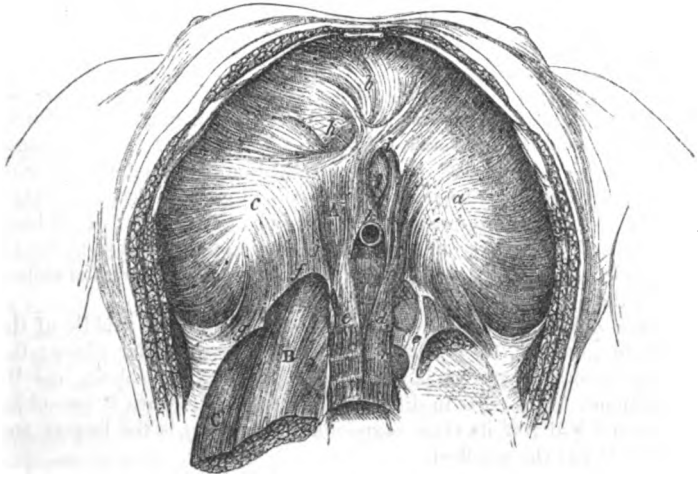

(p. 327), and is constantly varying during life in respiration. In forced expiration the muscle ascends, and reaches as high as the upper border of the right fourth rib at the sternum, and the upper edge of the fifth rib on the left side, close to the sternum. In forced inspiration it descends, and its slope would be represented by a line drawn from the middle of the ensiform cartilage to the eleventh rib. Height in forced expiration and inspiration.

Action. As the muscle moves up and down during respiration, it is depressed by the contraction of the fleshy fibres which are attached to the ribs and spine ; and it is raised during their relaxation. Use in respiration.

When the diaphragm descends it changes its shape. The central tendon, which moves but slightly, remains the highest point of the arch, whilst the sides which contract freely are sloped from the tendon to the wall of the thorax. During the ascent the midriff retains nearly the same form as in a state of rest, for the tendon is Form in inspiration and in expiration.

* Under surface of the diaphragm. A. Diaphragm, B. Psoas magnus. C. Quadratus lumborum. *a*. Left piece of the tendon of the diaphragm ; *b*. middle, and *c*, right piece. *d*. Left, and *e*, right crus. *f*. Inner, and *g*, outer arched ligament. *h*. Opening for vena cava ; *i*, for œsophagus, *k*, for aorta, *j*, for sympathetic nerves.

the lowest part of the arch, and the bulges on the sides reach rather higher.

Effect on thorax and abdomen,

With the movement of the diaphragm the size of the cavities of the abdomen and thorax will be altered. In inspiration the thorax is enlarged, and the abdomen diminished ; and the viscera in the

on viscera,

upper part of the latter cavity, viz., liver, stomach, and spleen, are partly moved from beneath the ribs. In expiration the cavity of the thorax is lessened, and that of the abdomen is restored to its former size ; and the displaced viscera return to their usual place.

and on apertures.

By the contraction of the fibres the aperture for the œsophagus will be rendered smaller, and that tube may be compressed ; but the other openings for the vena cava and aorta do not experience change.

State in muscular efforts.

Preparatory to the making of a great muscular effort, the midriff contracts, and descends for the purpose of permitting a full quantity of air to enter the thorax. Till the effort is over the diaphragm

Action involuntary.

remains in a depressed position. Its action is commonly involuntary, but the movement can be controlled by the will at any stage.

Special parts to be examined.

Parts of the diaphragm. The following named parts, which have been noticed shortly in describing the muscle, are now to be referred to more fully, viz., the central tendon, the pillars, the arches, and the apertures.

Central tendon,

The *central tendon* (cordiform tendon) occupies the middle of the diaphragm (fig. 168), and is surrounded by muscular fibres ; the large vena cava pierces it. It is of a pearly white colour, and its tendinous fibres cross in different directions. In form it resembles

like a trefoil leaf.

a trefoil leaf ; of its three segments the right (*c*) is the largest, and the left (*a*) the smallest.

Two pillars,

The *pillars* (crura) are two large muscular and tendinous processes (*d* and *e*), one on each side of the abdominal aorta. They

with certain resemblances :

are pointed and tendinous below, where they are attached to the upper lumbar vertebræ, but large and fleshy above ; and between them is a tendinous arch over the aorta.

arrangement of fibres in each,

In each pillar the fleshy fibres pass upwards and forwards, diverging from each other : the greater number join the central tendon without intermixing, but the inner fibres of the two crura cross one another in the following manner :—Those of the right (*e*) ascend

as they ascend to tendon :

by the side of the aorta, and pass to the left of the middle line decussating with the fibres of the opposite crus between that vessel and the opening of the œsophagus. The fibres of the other crus (*d*) may be traced in the same way, to form the right half of the œsophagean opening. In the decussation the fasciculus of fibres from the right crus is generally larger than that from the left, and is commonly anterior to it.

differences in the pillars.

The pillars differ somewhat on opposite sides. The right (*e*) is the larger of the two, and is fixed by tendinous processes to the bodies of the first three lumbar vertebræ, and their intervertebral substance, reaching to the disc between the third and fourth vertebræ. The left pillar *d* (sometimes absent) is situate more on the side of the spine, is partly concealed by the aorta, and does not

reach so far as the right by the depth of a vertebra, or of an intervertebral substance.

The *arches* (ligamenta arcuata) are two fibrous bands on each side over the quadratus lumborum and psoas muscles, which give origin to fleshy fibres. Two arches,

The arch over the psoas (lig. arcuat. internum *f*) is the strongest, and is connected by the one end to the tendinous piece of the pillar of the diaphragm, and by the other to the transverse process of the first or the second lumbar vertebra. internal

The arch over the quadratus lumborum (lig. arcuat. externum *g*) is only a thickened piece of the fascia covering that muscle, and extends from the same transverse process (first or second lumbar) to the last rib. and external.

Apertures. There are three large openings for the aorta, the vena cava, and the œsophagus; with some smaller fissures for nerves and vessels. Apertures are—

The opening for the aorta (*k*) is rather behind, than in the diaphragm, for it is situate between the pillars of the muscle and the spinal column: it transmits the aorta, the thoracic duct, and the vena azygos. For the aorta; its contents.

The opening for the œsophagus and the pneumo-gastric nerves (*i*) is rather above and to the left of the aortic aperture; it is placed in the muscular part of the diaphragm, and is bounded by the fibres of the pillars as above explained. For œsophagus and nerves.

The opening for the vena cava (*h* foramen quadratum) is situate in the right division of the central tendon; and its margins are attached to the vein by tendinous fibres, except at the inner side. For the vena cava.

There is a *fissure* (*j*) in each pillar for the three splanchnic nerves; and through that in the left crus the small azygos vein also passes. Fissures in the pillars.

Dissection. After the diaphragm has been learnt, the ribs that support it on each side may be cut through, and the pieces of the ribs with the fore part of the diaphragm may be taken away, to make easier the dissection of the deeper vessels and muscles. But the posterior third of the diaphragm with its pillars and arches should be left; and the vessels ramifying on it should be followed back to their origin. Take away greater part of the diaphragm.

The large vessels of the abdomen, viz., the aorta and the vena cava, are to be cleaned by removing the fat, the remains of the sympathetic, and the lymphatic glands; and their branches are to be followed to the diaphragm, to the kidney and suprarenal body, and to the testicle. In like manner the large iliac branches of the aorta and cava are to be laid bare as far as Poupart's ligament. The ureter and the spermatic vessels are to be cleaned as they cross the iliac artery; and on the iliac bloodvessel near the thigh, branches of a small nerve (genito-crural) are to be sought. Clean aorta, cava, and branches, also iliac vessels.

The muscles are to be laid bare on the right side, but on the left side the fascia covering them is to be shown; and the fat is to be cleared away from the kidney. Dissect muscles:

The psoas muscle, the most internal of all, lies on the side of the psoas and

nerves of lumbar plexus:

spine, with the small psoas superficial to it occasionally. On its surface, and in the fat external to it, the following branches of the lumbar plexus will be found:—The genito-crural nerve lies on the

Fig. 169.*

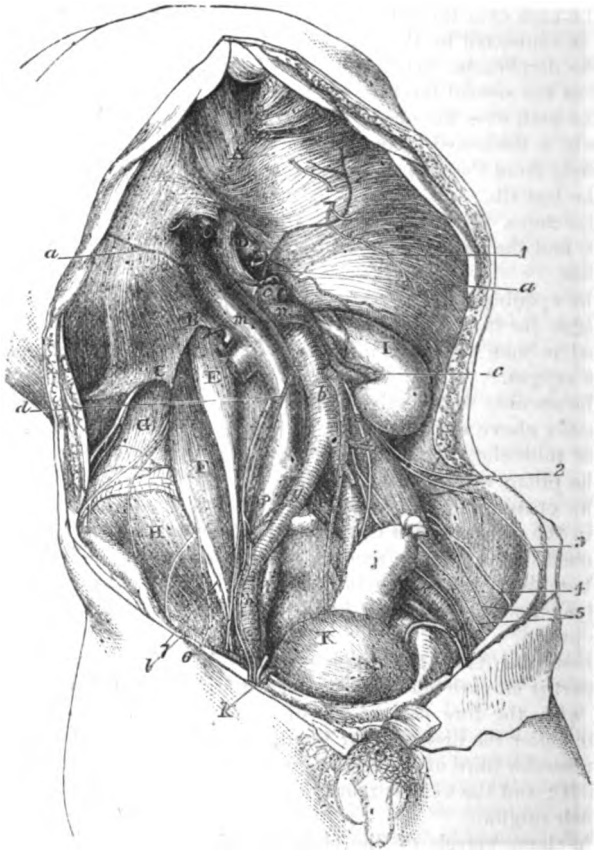

front. Four other nerves issue at the outer border—the ilio-hypogastric and ilio-inguinal near the top, the external cutaneous about the centre, and the large anterior crural at the lower part. Along

* Deep view of the muscles, vessels, and nerves of the abdominal cavity (Illustrations of Dissections). *Muscles* and *viscera:* A. Diaphragm with B, internal, and C, external arched ligament. D. End of the œsophagus, cut. E. Small psoas. F. Large psoas. G. Quadratus lumborum. H. Iliacus. I. Kidney. J. Rectum. K. Bladder. *Vessels: a.* Diaphragmatic artery. *b.* Aorta. *c*, Renal. *d.* Spermatic. *e.* Upper mesenteric, cut. *f.* Lower mesenteric. *g.* Common iliac, and *h*, external iliac artery. *k.* Epigastric artery, cut; by its side is the vas deferens, bending into the pelvis. *l.* Circumflex iliac, *m.* Vena cava. *n.* Renal vein. *o.* Right spermatic vein, *p*,

the inner border of the psoas the gangliated cord of the sympathetic is to be sought, along with a chain of lumbar lymphatic glands; and somewhat below the pelvic part of the muscle the obturator nerve may be recognised. External to the psoas is the quadratus lumborum, and crossing it near the last rib is the last dorsal nerve, with an artery. In the hollow of the hip-bone is the iliacus muscle which unites below with the large psoas.

quadratus lumborum

and iliacus.

The ABDOMINAL AORTA (fig. 169, *b*) extends from the last dorsal vertebra to the left side of the body of the fourth lumbar vertebra, where it divides into the common iliac arteries. Its commencement is between the pillars of the diaphragm, and its termination is placed on the left side of the umbilicus, and nearly on a level with the highest point of the crest of the hip-bone.

Extent of the aorta.

The chief connections of the vessel with surrounding parts have been before referred to (p. 482), but some deep vessels in relation with it come now into view. As the aorta lies on the spine it rests on the left lumbar veins, which end in the inferior cava. And between it and the right crus of the diaphragm lie the vena azygos major, and the thoracic duct. Along the sides of the vessel are the lumbar lymphatic glands, from which large vessels run beneath it to end in the beginning of the thoracic duct.

Connections

with deep vessels.

The *branches* of the aorta are numerous, and arise in the following order:—First, are the diaphragmatic arteries, two in number, which leave the sides of the vessel immediately it appears in the abdomen. Close to the tendinous ring of the diaphragm, the single trunk of the cœliac axis arises from the front; and about a quarter of an inch lower down, also on the front, the trunk of the superior mesenteric artery begins. Half an inch lower the renal arteries, right and left, take origin from the sides of the aorta. On the lateral part of the vessel, close above each renal, is the small capsular branch; and below the renal is the spermatic artery. From the front of the arterial trunk, one or two inches above the bifurcation, springs the inferior mesenteric artery; and from the angle of division the small middle sacral artery runs downwards. Four small lumbar branches on each side come from the posterior aspect of the vessel, opposite the bodies of the lumbar vertebræ.

Place of origin of the branches;

The branches may be classified into two sets—one to the viscera of the abdomen (visceral), and another to the abdominal wall (parietal).

their classification.

The *visceral branches* are cœliac axis, superior and inferior mesenteric, renal, capsular, and spermatic. This set has been examined, except the renal, capsular, and spermatic.

Some visceral branches.

The *renal arteries* (fig. 169, *c*) leave the aorta nearly at a right angle, and are directed outwards, one on each side. Near the kidney each divides into four or five branches, which enter the renal substance between the vein and the ureter. Each artery lies beneath

Renal artery,

is beneath its vein;

common iliac vein, and *r*, external iliac (this letter is put on the left artery instead of the *vein* just below it). *s*. Ureter. *Nerves:* 1. Phrenic. 2. Ilio hypogastric. 3. Ilio-inguinal. 4. External cutaneous of the thigh. 5 and 6. Genito-crural. 7. Anterior crural.

gives offsets: its companion vein, being surrounded by a plexus of nerves, and supplies small twigs to the suprarenal body (inferior capsular), to the ureter, and to the fatty layer about the kidney.

difference between left and right. The arteries of opposite sides have some differences. The left is the shortest, owing to the position of the aorta: the right crosses the spine, and passes beneath the vena cava.

Capsular artery. The *middle capsular artery* is a small branch which runs almost transversely outwards to the suprarenal body: this offset anastomoses with the other branches of the suprarenal body from the renal and diaphragmatic arteries. It is of large size in the fetus.

Spermatic artery is remarkable. The *spermatic artery* of the testicle (fig. 169, *d*) is remarkable for its small size in proportion to its length; for leaving the cavity of the abdomen; and for having the part in the abdomen straight, but that in the cord tortuous.

Course to the testicle: From its origin below the renal, the vessel passes downwards along the posterior wall of the abdomen to the internal abdominal ring, where it enters the spermatic cord (p. 452). In its course beneath the peritoneum the vessel runs along the front of the psoas, crossing over the ureter; and on the right side it passes over the vena cava. It is accompanied by the spermatic vein, and the spermatic plexus of nerves. In the fetus before the testicle leaves the abdomen the spermatic artery is very short, but the vessel elongates as the testis is removed from its former site.

condition in the fetus.

In the female. In the female the corresponding artery (ovarian) descends into the pelvis to end in the ovary and the uterus.

Branches to wall of abdomen. The *parietal branches* of the aorta are the diaphragmatic, lumbar, and middle sacral.

Inferior phrenic; course of left and right: distribution. The *diaphragmatic arteries* (inferior phrenic) (fig. 169, *a*) are directed outwards along the under surface of the diaphragm near the posterior part, the left artery passing behind the œsophageal opening, and the right behind the vena cava. Each ends in two branches:—One (internal) passes onwards towards the front of the diaphragm, and anastomoses with its fellow, and with the branch (superior phrenic) to the diaphragm from the internal mammary (p. 253). The other (external) is larger, and is directed outwards to the side of the muscle, where it communicates with the musculo-phrenic and intercostal arteries.

Small offsets. *Branches.* Small offsets to the suprarenal body from the external division of this artery are named *superior capsular.* Some twigs are given by the left artery to the œsophagus, and by the right to the vena cava.

Other arteries to diaphragm. On the under surface of the diaphragm are two branches of the internal mammary artery; one (superior phrenic, p. 253) accompanies the phrenic nerve, and ramifies over the middle of the muscle; the other (musculo-phrenic, p. 253) appears opposite the ninth rib, and passing along the edge of the thorax, gives offsets to the lower intercostal spaces.

The other parietal branches, viz., lumbar and middle sacral, are not learnt in this stage: the former will be seen after the lumbar plexus (p. 543), and the latter in the pelvis (p. 565).

The COMMON ILIAC ARTERY (fig. 169, *g*) is directed outwards from the bifurcation of the aorta, and divides into two large trunks opposite the fibro-cartilage between the base of the sacrum and the last lumbar vertebra:—one of these (external iliac) supplies the lower limb, and the other (internal iliac) enters the pelvis. Placed obliquely on the vertebral column, the vessel measures about two inches in length. It is covered by the peritoneum, and is crossed by branches of the sympathetic nerve, and sometimes by the ureter. It is accompanied by a vein of the same name. Usually it does not furnish any named branch, but it may give origin to the ilio-lumbar, or a renal artery. On opposite sides the vessels have some differences.

Common iliac: extent and termination. Connections. Branches.

The right artery is rather the longest, in consequence of the position of the aorta on the left side of the spine. To its outer side at first is the vena cava, and near its termination is the psoas muscle. The companion vein (*p*) is at first beneath, but becomes external to the artery at the upper part; and beneath the right artery also is the left common iliac vein. The left artery is crossed by the colon and the inferior mesenteric vessels; and its companion vein is situate below it.

Difference between right and left vessel.

The *length* of the common iliac ranges from less than half an inch (in one case) to four inches and a half; but in the majority of instances it varies between one inch and a half and three inches (Quain).

Length.

The EXTERNAL ILIAC ARTERY (fig. 169, *h*) is the first part of the vessel leading to the lower limb, and is contained in the cavity of the abdomen. Its extent is from the bifurcation of the common iliac to the lower border of Poupart's ligament, where it becomes femoral. And its direction would be indicated, on the surface of the abdomen, by a line from the left of the umbilicus to the middle of the space between the symphysis pubis and the front of the iliac crest.

External iliac leads to lower limb: extent and direction.

The vessel lies above the brim of the pelvis in its course to Poupart's ligament, and is covered closely throughout by the peritoneum and the subperitoneal fat. To its outer side is the psoas, except at its termination under Poupart's ligament where the muscle lies beneath it. A chain of lymphatic glands is placed along the front and the inner side of the artery.

Connections with parts around,

Near its origin it is crossed sometimes by the ureter; and near Poupart's ligament the vas deferens bends down along its inner side, whilst the spermatic vessels, and part of the genito-crural nerve lie on it for a short distance.

with other vessels, and nerve,

The position of the external iliac vein (*r*) is not the same on both sides. The left vein is altogether internal to the artery; whilst the right, though internal in position on the pubes, afterwards lies beneath the arterial trunk. The circumflex iliac vein crosses it nearly an inch above Poupart's ligament.

and veins.

Branches. Two branches, epigastric and circumflex iliac, arise about a quarter of an inch from the end of the artery, and are distributed to the wall of the abdomen (p. 454).

Two branches.

Unnamed offsets. Some small unnamed twigs are given to the psoas muscle and the lymphatic glands.

Origin of branches varies. *Peculiarities in usual branches.* The epigastric and circumflex branches may wander over the lower inch and a half or two inches of the artery.

Occasional branches from it. *In unusual branches.* Though the trunk of the vessel is commonly free from any unusual branch, it may be occupied between the middle and the end by the obturator artery, or by the internal circumflex artery of the thigh.

Veins of the abdomen except vena portæ. ILIAC VEINS AND VENA CAVA (fig. 169). The larger veins of the abdomen correspond so closely with the arteries, both in number, extent, and connections, as to render unnecessary much detail in their description. As the veins increase in size from the circumference towards the centre of the body, those most distant from the heart will be first referred to.

Anatomy of external iliac: The *external iliac* (*r*) is a continuation of the femoral vein beneath Poupart's ligament. It has an extent like the artery of the same name, and ends by uniting with the vein from the pelvis (internal iliac), to form the common iliac vein. On the pubes it is inside its

position to artery. companion artery, and lies between the psoas and pectineus muscles; the left vein remains internal to, but the right slips beneath its artery.

Branches. The veins opening into it are the epigastric and circumflex iliac (p. 455).

Common iliac veins form cava: The *common iliac vein* (fig. 169 *p*) ascends by the side of its accompanying artery, the right almost vertically, and the left obliquely, to the right side of the body of the fifth lumbar vertebra, where it blends with its fellow in one trunk—the vena cava.

difference in length and connections. The right vein is the shortest, and lies at first behind, but afterwards outside the artery of the same name. The left is altogether below the artery of its own side, and crosses beneath the right common iliac artery.

Veins to it. Each vein receives the ilio-lumbar, and the lateral sacral branch; and the common iliac of the left side is joined by the middle sacral vein.

Lower cava is by side of the aorta: The VENA CAVA INFERIOR (fig. 169, *m*) collects and conveys to the heart the blood of the lower half of the body. Taking origin on the right side of the fifth lumbar vertebra, below the bifurcation of the aorta, this large vein ascends on the right side of the vertebral column, and reaches the heart by perforating the diaphragm. Its

extent and connections. connections with the surrounding parts have been already noticed (p. 482), but the description may be referred to, as the position of the branches of the aorta to it can be better seen now.

Branches from abdomen, *Branches.* The cava receives parietal branches (lumbar and diaphragmatic), from the wall of the abdomen and the diaphragm; and visceral branches from the testicle, the kidney, the suprarenal body, and the liver.

except those of digestive apparatus. The veins belonging to the digestive apparatus, viz., the intestinal canal, the spleen, and the pancreas, are united to form the vena portæ (p. 488); and the blood contained in those veins reaches the cava by the venæ cavæ hepaticæ, after it has circulated through the liver.

Spermatic vein

The *spermatic vein* (fig. 169, *o*) enters the abdomen by the internal abdominal ring, after forming the spermatic plexus in the cord (p. 527). At first there are two branches in the abdomen, which lie on the sides of the spermatic artery ; but these soon join into one trunk. On the left side it opens into the renal vein at right angles, and a small valve exists sometimes over the aperture ; on the right side it enters the inferior cava below the renal vein. As the vein ascends to its destination, it receives one or more branches from the wall of the abdomen, and the fat about the kidney.

ends differently on left and right sides: branches.

Vein in the female.

In the female this vein (ovarian) has the same ending as in the male, and it forms a plexus in the broad ligament of the uterus. Valves are absent from the vein and its branches, but occasionally there is one at its union with the renal.

Renal vein; position to artery;

The *renal* or *emulgent vein* (fig. 169, *n*) is of large size, and joins the vena cava at a right angle. It commences by many branches in the kidney ; and the trunk resulting from their union is superficial to the renal artery.

difference on two sides.

The right is the shortest, and joins the cava higher up usually than the other. The left vein crosses the aorta close to the origin of the superior mesenteric artery : it receives separate branches from the left spermatic and suprarenal veins.

Suprarenal ends differently on each side.

The *suprarenal vein* is of considerable size when it is compared with the body from which it comes. The right opens into the cava, and the left into the renal vein.

Hepatic veins, before noticed.

The *hepatic veins* enter the vena cava where it is in contact with the liver. These veins are described in the dissection of the liver (p. 509).

Lumbar veins.

The *lumbar veins* correspond in number and course with the arteries of the same name (p. 544) : they will be dissected after.

Phrenic veins.

The *diaphragmatic veins* (inferior), two with each artery, spring from the under surface of the diaphragm. They join the cava either as one trunk or two.

DEEP MUSCLES OF THE ABDOMEN.

The deep muscles in the interior of the abdomen are the psoas, iliacus, and quadratus lumborum.

Psoas magnus: situation.

The PSOAS MAGNUS (fig. 169, F) reaches from the lumbar vertebræ to the femur, and is situate partly in the abdomen and partly in the thigh.

Origin:

The muscle *arises* from the front of the transverse processes of the lumbar veretebræ ; from the bodies and intervertebral discs of the last dorsal and all the lumbar vertebræ by five fleshy pieces—each piece being connected with the intervertebral substance and the borders of two contiguous vertebræ, and with tendinous bands over the bloodvessels opposite the middle of the vertebræ. The fibres give rise to a roundish belly, which gradually diminishes towards Poupart's ligament, and ends inferiorly in a tendon on the outer aspect, which receives fibres of the iliacus, and passes beneath

insertion. Poupart's ligament to be *inserted* into the small trochanter of the femur.

Connections in front, behind. The abdominal part of the muscle has the following connections:—In front are the internal arch of the diaphragm, the kidney with its vessels and duct, the spermatic vessels and the genito-crural nerve, and, near Pouparts's ligament, the ending of the external iliac artery. Posteriorly the muscle is in contact with the transverse processes, with the quadratus lumborum, and with the innominate bone.

Of outer border, of inner border, along pelvis. The outer border touches the quadratus and iliacus; and branches of the lumbar plexus issue from beneath it. The inner border is partly connected to the vertebræ, and is partly free along the margin of the pelvis:—along the attached part of this border lies the sympathetic nerve, with the cava on the right, and the aorta on the left side; along the free or pelvic part are the external iliac artery and vein.

Use to bend the hip-joint with iliacus, or to bend trunk on the limb. *Action.* If the femur is free to move it is raised towards the belly; and as the flexion proceeds, the limb is rotated out by the attachment of the muscle to the trochanter minor. The psoas is always combined with the iliacus in flexion of the hip-joint.

When the lower limbs are fixed the two muscles will draw down the lumbar part of the spine, and bend the hip-joints, as in stooping to the ground. One muscle under the same circumstances can incline the spine laterally.

Psoas parvus; origin. The PSOAS PARVUS (fig. 169, E) is a small muscle with a long and flat tendon, which is placed on the front of the large psoas, but is rarely present. Its fibres *arise* from the bodies of the last dorsal and first lumbar vertebræ, with the intervening fibro-cartilage. Its

Insertion; often absent. tendon becomes broader inferiorly, and is *inserted* into the ilio-pectineal eminence and the brim of the pelvis, joining the fascia over the iliacus muscle.

Use on spine and pelvis. *Action.* If the spine is immoveable the two muscles will make tense the pelvic fascia. The pelvis being fixed they may assist in bending the lumbar region of the spinal column.

Iliacus has the form of the iliac fossa: origin; The ILIACUS MUSCLE (fig. 169, H) occupies the iliac fossa on the inner aspect of the hip-bone, and is blended inferiorly with the psoas. It is triangular in form, and has a fleshy *origin* from the iliac fossa and the ilio-lumbar ligament, from the base of the sacrum, and from the capsule of the hip-joint in front. The fibres pass inwards to the tendon of the psoas, uniting with it even to its

insertion. *insertion* into the femur, but some reach separately the femur near the small trochanter.

Parts covering it on opposite sides. Beneath it. Above Poupart's ligament the muscle is covered by the iliac fascia; but over the right iliacus is placed the cæcum, and over the left, the sigmoid flexure. Beneath it are the innominate bone and the capsule of the hip-joint; and between it and the grooved anterior margin of the bone, above the joint, is a bursa. The inner margin is in contact with the psoas and the anterior crural nerve. The connections of the united psoas and iliacus below Poupart's ligament are given with the dissection of the thigh (p. 636).

Action. The iliacus flexes the hip-joint with the psoas when the femur is moveable, and bends forwards the pelvis when the limb is fixed. In consequence of its union with the psoas, the two are described as the flexor of the hip-joint by Theile. Use to bend hip and pelvis.

The QUADRATUS LUMBORUM (fig. 169, [G]) is a short thick muscle between the crest of the hip-bone and the last rib. About two inches wide inferiorly, it arises from the ilio-vertebral ligament, and from the iliac crest of the hip-bone behind, and an inch outside that band. The fibres ascend to be inserted by distinct fleshy and tendinous slips into the apices of the transverse processes of the four upper, or all the lumbar vertebræ; and into the body of the last dorsal vertebra, and the lower border of the last rib for a variable distance. Quadratus lumborum. Origin. Insertion.

This muscle is encased in a sheath derived from the fascia lumborum. Crossing the surface are branches of the lumbar plexus, together with the last dorsal nerve and its vessels. Beneath the quadratus is the mass of the erector spinæ muscle. It is contained in a sheath.

Action. Both muscles keep straight the spine (one muscle antagonising the other); and by fixing the last rib they aid in the more complete contraction of the diaphragm. Use of both muscles,

One muscle will incline laterally the lumbar region of the spine to the same side, and depress the last rib. of one.

Fascia of the quadratus. Covering the surface of the quadratus is a thin membrane, which is derived from the hinder aponeurosis of the transversalis abdominis (fascia lumborum, p. 385); it passes in front of the quadratus to be fixed to the tips and borders of the lumbar transverse processes, to the ilio-lumbar ligament below, and to the last rib above. This fascia forms the thickened band called ligamentum arcuatum externum, to which the diaphragm is connected (p. 531). Fascia of the quadratus.

Fascia of the iliacus and psoas. A fascia covers the two flexor muscles of the hip-joint, and extends in different directions as far as their attachments. Over the iliacus muscle the membrane is thickest; and a strong accession is received from the tendon of the small psoas. Its disposition at Poupart's ligament, and the part that it takes in the formation of the crural sheath, have been before explained (p. 464). Iliac fascia joined by tendon of small psoas. Attachments below;

Opposite the pelvis the membrane is inserted into the brim of that cavity for a short distance, and into the hip bone along the edge of the psoas. Opposite the spinal column it becomes thin, and is fixed on the one side to the lumbar vertebræ and the ligamentum arcuatum internum, but is blended, on the other, with the fascia on the quadratus. The fascia should be divided over the psoas on the left side, and reflected towards the brim of the pelvis. Internally to pelvis and the vertebræ.

Dissection. The student is now to clean the lymphatic glands lying along the vertebræ, and to trace upwards some lymphatic vessels to the thoracic duct. Trace the lymphatics,

To show the origin of the duct, the diaphragm is to be divided over the aorta, and its pillars are to be thrown to the sides; a piece may be cut out of the aorta opposite the first lumbar vertebra. The

and the receptaculum, and

beginning of the duct (chyli receptaculum), and of the vena azygos, may be well seen; and the two may be followed upwards into the thorax.

splanchnic nerves.

On the left side the student may trace the splanchnic nerves and the small vena azygos through the pillar of the diaphragm; and may show the knotted cord of the sympathetic nerve entering the abdomen beneath the arch over the psoas muscle.

Lumbar lymphatics

Lymphatic glands. A chain of glands is placed along the side of the external iliac artery, and along the front and sides of the lumbar vertebræ; they are connected by short tubes, which increase in size and diminish in number, and opposite the first lumbar vertebra three or four trunks unite in the thoracic duct. Into the glands the lymphatics of the lower limbs, and those of the viscera and wall of the abdomen are received.

end in one duct: lymphatics enter glands.

Beginning of the thoracic duct,

Receptaculum chyli (Pecquet). The thoracic duct begins in the abdomen by the union of three or four large lymphatic vessels. Its commencement is marked by a dilatation, which is placed on the right side of the aorta, about opposite the first lumbar vertebra. The duct enters the thorax by passing through the diaphragm with the aorta.

at first lumbar vertebra.

Large azygos vein; entrance into thorax.

Beginning of the azygos veins. The right vein (vena azygos major) begins at the first or second lumbar vertebra by a small branch, which is united with a lumbar vein. It enters the thorax with the thoracic duct and the aorta, to the right of which it lies.

Small azygos vein.

The left or small azygos vein begins on the left side of the spine, joining one of the lumbar veins, and passes through the pillar of the diaphragm, or through the aortic opening.

The anatomy of these veins is given in the description of the thorax, p. 363.

Section VI.

SPINAL AND SYMPATHETIC NERVES.

The spinal nerves of the loins are united in a plexus, and supply the limb and the contiguous portions of the trunk.

Dissection. The lumbar nerves and their plexus are to be learnt on the left side, although the woodcut shows them on the right side; and to bring them into view, the dissector should cut through the external iliac vessels, and afterwards scrape away the psoas. For the most part the fleshy fibres may be removed freely; but a small branch (accessory of the obturator) should be first looked for at the inner border of the muscle. In the substance of the quadratus lumborum a communication may be sometimes found between the last dorsal and the first lumbar nerve.

Dissection of the lumbar plexus on left side,

with sympathetic.

The cord of the sympathetic nerve lies along the edge of the psoas, and offsets of it join the spinal nerves; these are to be followed back along the lumbar arteries.

On the right side the psoas is to be left untouched, in order that the place of emergence of the different nerve branches from it may be noticed.

LUMBAR SPINAL NERVES. The anterior primary branches of the lumbar nerves enter the lumbar plexus, with the exception of the last. Five in number, they increase in size from the first to the last, and are joined by filaments of the sympathetic near the intervertebral foramina. Before entering the plexus they supply branches to the psoas and quadratus lumborum muscles.

Four lumbar nerves enter plexus,

Fig. 170.*

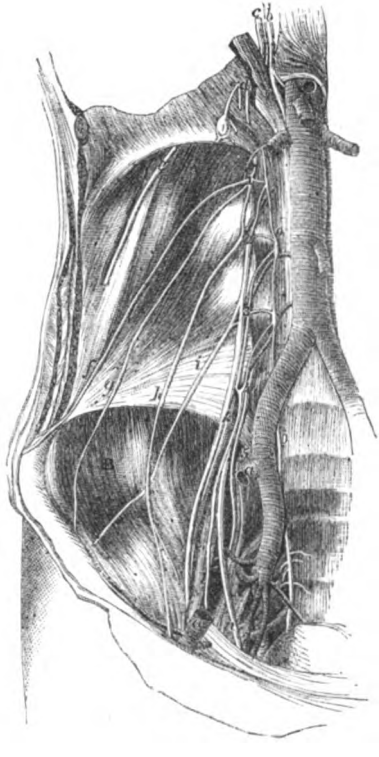

and supply muscles:

The fifth nerve (fig. 175) receives a communicating branch from the fourth, and is to be followed into the pelvis to its junction with the sacral plexus. After the two are united, the name *lumbo-sacral* is applied to the common trunk; and from this, before it enters the sacral plexus, arises the superior gluteal nerve (1).

fifth to the sacral plexus.

The LUMBAR PLEXUS (fig. 170) is formed by the intercommunication of the first four lumbar nerves. Contained in the substance of the psoas near the posterior surface, it consists of communicating loops between the several nerves, and increases in size from above downwards, like the individual nerves.

Plexus how formed:

situation,

Superiorly it is sometimes united by a small branch with the last dorsal nerve; and inferiorly it joins the sacral plexus through the large lumbo-sacral cord.

connections with nerves.

The *branches* of the plexus are six in number, and supply the lower part of the abdominal wall and the muscular covering of the

Six branches, viz.:

* Dissection of the lumbar plexus and its branches. (Illustrations of Dissections.) *a.* External iliac artery, cut across. *b.* Thoracic duct. *c.* Azygos vein. *Nerves:* The figures 1 to 5 mark the trunks of the five lumbar nerves. *d.* Splanchnic nerves. *e.* Last dorsal. *f.* Ilio-hypogastric. *g.* Ilio-inguinal. *h.* Genito-crural. *i.* External cutaneous. *k.* Anterior crural. *l.* Accessory to obturator. *n.* Obturator. *o.* Gangliated cord of the sympathetic.

spermatic cord, the fore part of the thigh, and the inner side of the leg.

Two cutaneous branches.

The first two branches (ilio-hypogastric and ilio-inguinal) end as cutaneous nerves of the buttock, lower part of the abdomen, and the scrotum.

Ilio-hypogastric:

a. The *ilio-hypogastric branch* (fig. 170, *f*) is derived from the first nerve, and appears at the outer border of the psoas muscle, near the upper end. It is directed over the quadratus lumborum to the iliac crest, and enters the wall of the abdomen by penetrating the transversalis abdominis. Its termination in the integuments of the buttock and abdomen, by means of an iliac and a hypogastric branch, has been already mentioned (p. 450).

course in abdomen.

Ilio-inguinal arises with preceding,

b. The *ilio-inguinal branch* (*g*) arises with the preceding from the first nerve, and issues from the psoas nearly at the same spot. Of smaller size than the ilio-hypogastric, this branch courses outwards over the quadratus and iliacus muscles towards the front of

and accompanies it.

the crest of the hip bone, where it pierces the transversalis abdominis. The farther course of the nerve in the abdominal wall, and its distribution over the scrotum and the groin, are before noticed (p. 451).

Genito-crural

c. The *genito-crural nerve* (*h*) is distributed to the cremaster muscle and the limb. It arises from the second lumbar nerve, and from the connecting loop between the first two; it pierces the fibres

pierces psoas,

of the psoas, and descending on the surface of the muscle divides

and divides into

into the two following pieces. Sometimes the nerve is divided in the psoas, and the pieces perforate separately the muscle.

genital and

The *cremasteric branch* descends on the external iliac artery, and furnishes offsets around it: it passes from the abdomen with the spermatic vessels, and is distributed in the cremaster muscle. In the female the nerve is lost in the round ligament.

crural branch.

The *crural branch* issues beneath Poupart's ligament to supply the integument of the thigh (p. 608).

Course of external cutaneous

d. The *external cutaneous nerve* of the thigh (*i*) arises from the second nerve of the plexus, or from the loop between it and the third, and appears about the middle of the outer border of the psoas. The nerve then crosses the iliacus to the interval between

to the thigh.

the anterior iliac spinous processes, and leaves the abdomen beneath Poupart's ligament, to be distributed on the outer aspect of the limb (p. 609).

Origin of anterior crural:

e. The *anterior crural nerve* (*k*) is the largest offset of the plexus, and supplies branches mainly to the extensor muscles of the knee joint, and to the teguments of the front of the thigh and inner side of the leg. Taking origin from the third and fourth nerves, and receiving a fasciculus also from the second, this large trunk appears

position in the abdomen; its branches

towards the lower part of the psoas, where it lies between that muscle and the iliacus. It passes from the abdomen beneath Poupart's ligament; but before the final branching in the thigh (p. 628), the nerve sends off the following twigs:—

to iliacus,

Some small *branches* are furnished to the *iliacus* from the outer side of the nerve.

A *branch to the femoral artery*, whose place of origin varies much, is distributed around the upper part of that vessel. — to femoral artery.

f. The *obturator nerve* (*n*) appertains to the adductor muscles of the thigh (p. 633). Derived from the third and fourth nerves in the plexus, it is directed beneath the psoas to the inner border; escaped from beneath the muscle the nerve crosses the pelvis below the external iliac, but above the obturator vessels, and enters the thigh through the aperture at the top of the thyroid foramen. Occasionally the obturator gives origin to the following branch:— — Obturator in the abdomen; — ends in the thigh;

The *accessory obturator nerve* (*l*) arises from the trunk of the obturator, or from the third and fourth nerves of the plexus. Its course is along the inner border of the psoas beneath the investing fascia, and over the hip bone to the thigh, where it ends by joining the obturator nerve, and supplying the hip joint. — its accessory branch — supplies hip joint.

GANGLIATED CORD OF THE SYMPATHETIC. The lumbar part of the gangliated cord of the sympathetic in the abdomen is placed on the side of the spinal column (fig. 170); it lies along the inner border of the psoas muscle, nearer the front of the vertebræ than in the thorax, and is somewhat concealed on the right side by the vena cava. The cord possesses four or five oblong ganglia opposite the bodies of the vertebræ, which supply connecting and visceral branches. — Sympathetic cord in the abdomen — joins that in thorax; — has four or five ganglia;

Connecting branches. From each ganglion two small branches are directed backwards along the centre of the body of the vertebra, with the lumbar artery; these unite with one or two spinal nerves near the intervertebral foramen. The connecting branches are long in the lumbar region in consequence of the gangliated cord being raised by the psoas muscle nearer the front of the vertebræ. — branches to the spinal nerves,

Branches of distribution. Most of the internal branches throw themselves into the aortic and hypogastric plexuses, and so reach the viscera indirectly. Some filaments enter the vertebræ and their connecting ligaments. — and supplies the viscera.

Last dorsal nerve (fig. 170 *e*). The anterior primary branch of the last dorsal resembles the intercostal nerves in its distribution, but differs from them in not being contained in an intercostal space. Lying below the last rib, the nerve is directed outwards across the upper part of the quadratus lumborum, and beneath the fascia covering that muscle, as far as the aponeurosis of the transversalis abdominis (fascia lumborum); here it enters the wall of the abdomen, and ends in an abdominal and a cutaneous branch (p. 450). The lowest intercostal artery accompanies it. — Last dorsal nerve, — course in wall of the abdomen,

Near the spine it furnishes a small branch to the quadratus muscle; and it may communicate by means of this with the first lumbar nerve. — branch to muscle.

The LUMBAR ARTERIES of the aorta (p. 533), are furnished to the Back, the spinal canal, and the wall of the abdomen: they resemble the aortic intercostals in their course and distribution. Commonly four in number on each side, they arise opposite the centre of the lumbar vertebræ, and the vessels of opposite sides are sometimes joined in a common trunk; they then pass backwards beneath the — Lumbar arteries — five in number on each side: — course:

and termination in

pillar of the diaphragm and the psoas, to reach the interval between the transverse processes, where each ends in an abdominal and a dorsal branch. The arteries of the right side lie beneath the vena cava.

a branch to the back,

The *dorsal branch* continues to the Back between the transverse processes, and supplies an offset to the spinal canal (pp. 398, 415).

and a branch to the wall of the abdomen.

The *abdominal branches* are directed outwards beneath the quadratus lumborum, and enter the posterior part of the abdominal wall, where they anastomose with the lower intercostal above, and with the circumflex iliac and ilio-lumbar arteries below: these branches supply the psoas and quadratus muscles; and the last furnishes an offset to the teguments with the ilio-hypogastric nerve.

The veins resemble the arteries,

The LUMBAR VEINS are the same in number, and have the same course as the arteries. Commencing by the union of a dorsal and an abdominal branch at the root of the transverse process, each trunk is directed forwards to the vena cava. They open into the back of the cava, either singly, or conjointly with those of the opposite side. On the left side the veins are longer than on the right, and pass beneath the aorta.

and open into the cava; left longest.

A plexus around the transverse processes.

Around the transverse processes, and beneath the psoas muscle, the lumbar veins communicate freely with one another, with the ilio-lumbar, and sometimes with the common iliac, so as to form a plexus of veins. Issuing above from the plexus is a small branch, the *ascending lumbar vein*, which joins the azygos vein of the corresponding side of the body.

CAVITY OF THE PELVIS.

THE cavity of the pelvis is a part of the general abdominal space (p. 466), and is situate below the brim of the true pelvis. Definition and situation.

Boundaries. The space is surrounded by the firm bony ring of the pelvic bones: it is bounded behind by the sacrum and coccyx, with the pyriformis muscles and the sacro-sciatic ligaments; and laterally and in front, by the innominate bones covered by the obturator muscles. Boundaries. Behind and before.

Inferiorly, or towards the perinæum, the cavity is limited by the fascia reflected from the wall to the viscera, and by the levatores ani and coccygei muscles: only in this last direction, where the bounding structures are moveable, can alterations be made in the size of the space. Below.

Contents. In the pelvis are contained the urinary bladder, the lower end of the large intestine or the rectum, and some of the generative organs, according to the sex. All the viscera possess vessels, nerves, and lymphatics; and the serous membrane is reflected over them. Contents.

SECTION I.

PELVIC FASCIA AND MUSCLES OF THE OUTLET.

On the wall of the pelvis is a thin fascia (pelvic), which extends from the brim to the outlet, and covers the obturator muscle. Outline of the fascia of the pelvis.

Dissection. To bring into view the pelvic fascia, the internal iliac vessels, and the psoas (if this has not been removed in the dissection of the lumbar plexus), are to be taken away on the left side of the body. The obturator vessels and nerve are to be cut through on the same side; and the peritoneum being detached from the wall of the pelvis, the fascia will be seen on scraping away with the handle of the scalpel a large quantity of fat. By this proceeding the membrane is dissected in its upper half, or as low as the situation of a piece of fascia (recto-vesical) which is attached to it, and is directed inwards to the viscera. Steps to define the pelvic fascia: in the pelvis,

To display the lower half, the student must raise the outlet of the pelvis; and, should the perinæum be undissected, the fat must be taken from the ischio-rectal hollow. The lower part of the pelvic and the perinæum,

fascia will now appear on the outer side of that fossa, as it covers the obturator muscle.

An additional step for showing the arrangement of the fascia may be taken, by removing the external obturator muscle and the

and outside pelvis.

obturator membrane, and then scraping away through the thyroid hole the obturator internus muscle, so as to look at the fascia through that aperture.

Fascia of the wall of the pelvis.

The PELVIC FASCIA is a thin membrane in close contact with the obturator muscle, and is fixed to the bone around the attachment of the fleshy fibres, so that it might be called the special fascia (obturator) of that muscle.

Its attachment above;

Superiorly it is fixed into the brim of the pelvis for a short distance at the lateral aspect of the cavity. In front of that spot it does not extend so high as the brim, but is inserted into the bone around the attachment of the obturator muscle, except opposite the hole for the obturator vessels and nerve, where it is united with the

and below;

obturator membrane. Inferiorly the fascia is attached to the hip bone along the side of the pubic arch, and to the margin of the great sacro-sciatic ligament where the obturator internus issues from the pelvis.

connections.

The outer surface of the fascia is in contact with the obturator muscle. The inner surface corresponds above with the cavity of the pelvis, and below, with the ischio-rectal fossa. With this surface the thin membrane (recto-vesical) supporting the viscera of the pelvis is united ; the place of union being indicated, on looking into the pelvis, by a whitish line near to, and on a level with the ischial spine. At the posterior border of the obturator muscle the fascia is joined by a thin membrane (fascia of the pyriformis), which covers the pyriformis muscle and the sacral plexus but is beneath the iliac vessels by branches of which it is perforated.

Recto-vesical layer after.

The *recto-vesical fascia* may be now seen in part ; but it will be better displayed after the hip bone has been taken away.

To remove hip bone, detach fascia; saw the bone,

Dissection. To obtain a side view of the pelvis (fig. 171) it will be necessary to detach the left innominate bone. The pelvic fascia is first to be separated from the bone and the obturator muscle. The innominate bone is next to be sawn through, in front, rather external to the symphysis, and, behind, at the articulation with the sacrum. After the bone has been pulled somewhat away from the rest of the pelvis, the ischial spine with the recto-vesical fascia attached to it may be cut off with a bone-forceps ; and the piece of

and divide soft parts:

the bone may be then removed by cutting through the pyriformis muscle, the vessels and nerves passing through the sacro-sciatic notch, and any other structure that may retain it.

then blow up bladder and distend other parts.

A block is afterwards to be placed beneath the pelvis. The bladder is to be moderately distended with air through the ureter, and the urethra is to be tied. Some tow is to be introduced into the rectum, also into the vagina if it is a female pelvis ; and a small piece is to be placed in the pouch of peritoneum between the bladder and the rectum. After the viscera are thus made prominent without distension, the ischial spine and the recto-vesical fascia

should be raised with hooks whilst the levator ani, D, and coccygeus muscle, C, below it are cleaned.

Parts closing the pelvis below. In addition to the recto-vesical fascia, the following parts close the pelvic cavity on each side, between the sacrum and the pubic symphysis. Outlet of pelvis is closed by

Behind, the student will meet with the pyriformis passing through the great sacro-sciatic notch, with the gluteal vessels and nerve above it. Next comes the coccygeus muscle, C, on the small sacro-sciatic ligament, between the ischial spine and the coccyx : one pyriformis, by coccygeus, and sacro-sciatic ligaments,

Fig. 171.*

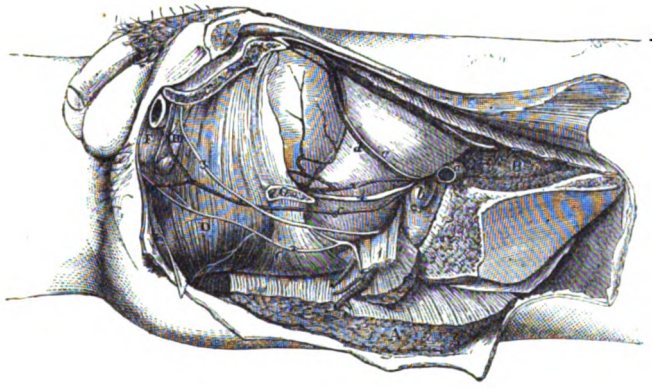

border of the muscle reaches towards the pyriformis, the other to the levator ani ; and between its hinder border and the pyriformis lie the sacral plexus of nerves (1), and the sciatic and pudic vessels. with vessels, and nerves :

The greater part of the pelvic outlet is closed by the levator ani, D, which extends forwards from the coccygeus to the symphysis pubis. It meets its fellow inferiorly, but the muscles of opposite sides are separated in front by the urethra, with the vagina in the female ; and the interval between them is closed by the triangular ligament of the perinæum, H. by levator ani, and by ligament below the pubes.

The COCCYGEUS MUSCLE (fig. 171, C) is flat and triangular, and assists to close the outlet of the pelvis. It *arises* from the upper part of the ischial spine, and some fibres are attached to the small sacro-sciatic ligament. Widening as it passes inwards the muscle is *inserted* into the side, and the contiguous anterior surface of the coccyx, and into the side of the lower piece of the sacrum. Coccygeus ; origin and insertion.

The inner surface looks to the pelvis, and is in contact with the rectum on the left side : the opposite surface rests on the small Connections of surfaces

* Side view of the muscles in the outlet of the pelvis (Illustrations of Dissections). *Muscles :* A. Gluteus maximus, cut. B. Psoas and Iliacus, cut. C. Coccygeus. D. Levator ani. E. External anal sphincter. F. Ejaculator urinæ. G. Ischial spine, cut off. H. Triangular ligament. *Arteries : a* External iliac artery, cut ; *b*, its accompanying vein. *c*. Obliterated hypogastric cord. *d*. Upper vesical, and *e*, lower vesical. *f*. Internal pudic. *Nerves :* 1. Sacral plexus. 2. Inferior hæmorrhoidal. 3. Pudic.

and borders. sacro-sciatic ligament. The hinder border is contiguous to the pyriformis muscle, vessels and nerves intervening; and the anterior border is parallel with the levator ani muscle.

Use on the coccyx. *Action.* Uniting in its action with the hinder fibres of the levator ani, the muscle will draw slightly forwards the coccyx.

Levator ani; situation. The LEVATOR ANI (fig. 171, D) is a thin flat muscle, which is attached above to the side of the pelvis, and descends into the outlet of the cavity, where it joins its fellow and supports the viscera.

Origin partly from bone, and partly from membrane. It *arises* anteriorly by fleshy fibres from an oblique line above the obturator internus; lower down from the fascia on that muscle, and from the back of the triangular ligament. Posteriorly it is fixed to the lower and inner surface of the ischial spine. And between those osseous attachments the muscle takes origin from the under surface of the recto-vesical fascia, but not in a straight line.

Insertion along middle line of the perinæum. All the fibres are directed downwards to be *inserted* after the following manner:—The anterior, the longest, descend by the side of the prostate, and join, in front of the rectum, with the muscle of the opposite side in the central point of the perinæum: the middle fibres blend with the side of the rectum; whilst the posterior meet the opposite muscle behind the gut, and are attached in part to the side of the coccyx (p. 421).

Borders and surfaces. The anterior fibres of the levator are in contact with the triangular perinæal ligament;* and there is an interval between the two muscles which allows the urethra, with the vagina in the female, to pass from the pelvis. The posterior border is parallel to the coccygeus muscle. The upper surface is contiguous to the recto-vesical fascia; and the under surface looks to the perinæum (ischio-rectal fossa).

Two muscles form a fleshy diaphragm. The two muscles, by their union, form a fleshy layer or diaphragm across the outlet of the pelvis, similar to that which separates the abdomen from the chest: this partition is convex below and concave above, and gives passage to the rectum.

Use on the urethra, in micturition, and passage of semen; *Action.* By the union of the muscles of opposite sides below the urethra this tube can be raised, and compressed during their contraction. Whilst the urine is flowing the fibres are passive, but towards the end of micturition they contract suddenly, and help the other muscles in clearing the passage.

As the levatores descend by the side of the vesiculæ seminales, and the prostate, they will compress and evacuate the contents of those viscera.

on coccyx. The hindmost fibres, which are fixed to the coccyx, will assist the coccygeus in moving forwards that bone.

Dissection for the recto-vesical fascia. *Dissection.* The recto-vesical fascia will be seen by detaching the fleshy fibres of the levator ani and the coccygeus at their origin, and throwing both downwards. The thin membrane descends on the levator ani to the side of the bladder and the rectum, and sends downwards sheaths around the prostate and the gut. To demon-

* The anterior part of the muscle which descends by the side of the prostate, and unites with its fellow below the membranous part of the urethra, thus supporting that canal as in a sling, is named sometimes *levator seu compressor prostatæ.*

strate those sheaths one incision is to be made along the prostate, and another along the lower end of the rectum, below the fascia; and the tubes are to be isolated from the viscera.

Recto-vesical fascia

The *recto-vesical fascia* supports and partly invests the viscera of the pelvis. Covering the pelvic surface of the levator ani it is fixed above, like that muscle, to the wall of the pelvis in front and behind, and between those attachments it joins the pelvic fascia. Below it meets the fascia of the opposite side, in the centre of the pelvis, and forms a partition across the cavity, like that of the levatores ani, which is perforated by the bladder and the rectum. The partition is supported anteriorly by being fixed to the pubes, and posteriorly, where it blends with the fascia on the coccygeus, by being inserted into the coccyx: it is concave above and convex below, and divides the cavity of the pelvis from the perinæal space. This septum is attached to the viscera which pierce it, forming ligaments for them; and from the under surface tubes are prolonged on the rectum and the prostate.

forms the floor of the pelvis,

septum,

and use; prolongations are,

The sheath on the rectum incloses the lower three inches of the intestine, and gradually becomes very thin towards the anus; between it and the intestine are interposed the branches of the upper hæmorrhoidal vessels with a layer of fat.

sheath on the rectum,

On the prostate the sheath is thinner than on the rectum, and not loose; and is continued forwards to the apex of that body, where it blends with the triangular ligament of the urethra: it is separated from the capsule of the prostate by a plexus of veins, and by some small arteries.

and on prostate.

In the female the fascia has much the same arrangement as in the male; but the vagina perforates the membrane, and receives a tube from it, like the prostate.

Fascia in the female.

The *true ligaments of the bladder* are two on each side, anterior and lateral, and are portions of the recto-vesical fascia.

Ligaments of the fascia,

The *anterior* reaches from the back of the pubes to the upper surface of the prostate, and the neck of the bladder; it is a narrow white band, and encloses some muscular fibres of the bladder. Between the ligaments of opposite sides, the recto-vesical fascia descends to reach the triangular ligament of the perinæum, and closes the pelvis between the levatores ani.

form the anterior ligaments,

The *lateral ligament* is a side piece of the fascia, which is fixed to the upper border of the prostate gland, to the side of the bladder close above the vesicula seminalis, and to the back of the bladder between the vesiculæ; from it an offset is continued downwards over the vesicula seminalis, so as to join a like piece from the other side, and form a sheath for those bodies.

and lateral of the bladder.

There are other ligaments of the bladder (false ligaments), which are derived from the peritoneum investing it, and will be described in the following Section.

False ligaments of bladder.

Ligament of the rectum. On each side of the rectum is a strong wide piece of the recto-vesical fascia, which is connected externally to the ischial spine of the hip bone, and supports that viscus like the bladder.

Ligament of rectum.

Section II.

CONNECTIONS OF THE VISCERA IN THE MALE.

Directions. If the student dissects a female pelvis, he will find the description of it at page 556.

Contents of the pelvis.

Contents and *position* (fig. 172). The viscera in the cavity of the male pelvis are, the lower end of the large intestine (rectum); the bladder with its excretory tube—the urethra; together with some generative organs. These have the following relative situation :—

Outline of their position.

The rectum (*k*) is behind all, and takes a curved course, with the convexity backwards, along the front of the sacrum and coccyx. The bladder (*a*) is placed in the concavity of the rectum, its neck being surrounded by the prostate gland (*b*); and the urethra (*d*) curves forwards from it above the intestine. Beneath the bladder —between it and the rectum—are the little seminal sacs (*g*) with the vasa deferentia, *f*. Some of these organs are partly surrounded by the peritoneum.

Take away fascia, and clean vessels.

Dissection. All the recto-vesical fascia, except the anterior true ligament of the bladder, may be taken from the prostate and rectum. The obliterated (hypogastric) cord from the internal iliac artery should be followed forwards along the bladder from the back of the pelvis; and the branches of the same artery to the bladder should be cleaned. When the fat has been cleared from the rectum without injuring its arteries, the pouch of the peritoneum, in which tow has been placed, will be brought into view, with the ureter (*h*) passing to the bladder across its side.

The several viscera are to be cleaned.

The bladder below the peritoneum is to be cleaned; and the vas deferens (*f*), which lies on the lateral aspect of the viscus is to be followed down to the seminal sac. Take away with care the remains of the sheath of the vesicula seminalis, defining at the same time the vas deferens inside the latter.

Clean prostate and vesicula.

The peritoneum covers partly the rectum;

The *peritoneum* does not envelop the viscera in the pelvis so completely as in the upper part of the abdomen. After surrounding the upper portion of the rectum, and fixing it by a process—*meso-rectum*, the membrane clothes the back of the bladder, projecting for some way between this viscus and the rectum, where it forms the recto-vesical pouch: on each side the serous membrane is arrested by the obliterated hypogastric artery, and gives rise to a fold,

and partly the bladder,

the posterior ligament of the bladder. It covers the posterior surface, and each lateral region of the bladder as far forwards as the obliterated hypogastric; but at that cord it is reflected to the wall of the pelvis and abdomen. All the anterior surface of the bladder is therefore uncovered by peritoneum; and when the bladder is distended it rises above the pubes, so as to allow of its being punctured in front without injury to the serous membrane.

leaving front and lower part uncovered.

Pouch between the rectum and bladde :

The *recto-vesical pouch* is wide behind, where it corresponds with the interval between the iliac arteries, and is narrow in front

between the rectum and the bladder. Anteriorly it extends slightly into the interval between the vesiculæ seminales, and ends usually about one inch and a half from the tip of the coccyx. The distance of the pouch from the anus is commonly about four inches ; but it will vary with the state of the bladder, for if this viscus is distended the peritoneum will be raised, and removed farther from the end of the intestine.

extent and distance from the anus vary

False ligaments of the bladder. Where the peritoneum is reflected from the bladder to the pelvic wall, it gives rise to a wide piece of membrane, which constitutes the false ligaments of that viscus,

False ligaments of the bladder, viz.,—

Fig. 172.*

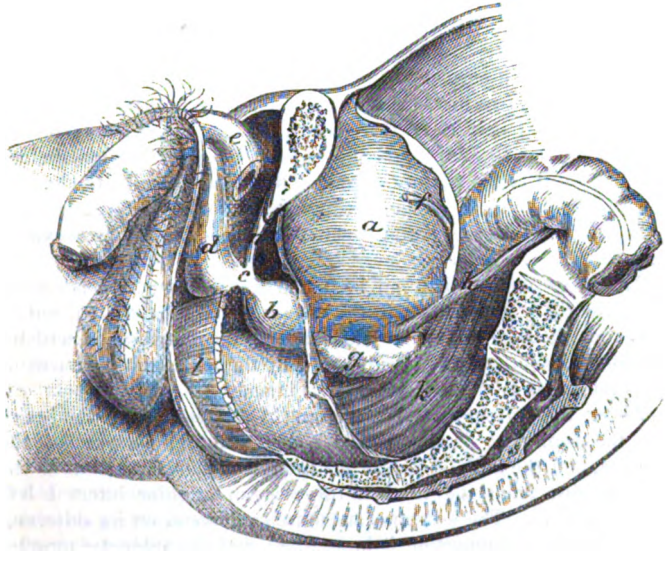

though without any subdivision of it into pieces. These are said to be five in number :—two posterior, two lateral, and one superior.

The *posterior ligament* (one on each side) reaches from the back of the pelvis to the bladder, and contains the obliterated hypogastric artery, the ureter, and smaller vessels, and nerves. Between these is the hollow of the recto-vesical pouch.

two posterior,

The *lateral ligament*, also one on each side, the widest, is reflected from the side of the bladder to the iliac-fossa and the wall of the pelvis. Along its line of attachment to the bladder is the obliterated hypogastric artery.

two lateral,

The *superior ligament* is prolonged from the top of the bladder

and one superior

* Side view of the dissected male pelvis. *a.* Urinary bladder. *b.* Prostate. *c.* Membranous part of the urethra. *d.* Spongy part of the urethra. *e.* Crus penis, detached. *f.* Vas deferens. *g.* Vesicula seminalis. *h*, Ureter. *i.* Recto-vesical fascia. *k.* Rectum. *l.* Levator ani, cut.

to the abdominal wall, along the remains of the obliterated hypogastric vessels.

Extent of the rectum, The RECTUM, or the lower part of the great intestine (fig. 172, *k*) extends from the articulation between the sacrum and the left hip bone to the anus, and is kept in place by the peritoneum, the recto-vesical fascia, and the levatores ani. The intestine is about eight inches long, and has a winding course, for it follows the curve of the sacrum and coccyx : it is divided into three parts—upper, middle, and lower.

length, and divisions.

First piece The *upper portion*, longer than the others, extends obliquely from the sacro-iliac articulation to the centre of the third piece of the sacrum. Surrounded almost entirely by the peritoneum, it lies against the sacrum, and on the pyriformis muscle and sacral plexus of the left side. In contact with it, are branches of the left internal iliac artery, and the left ureter. In some bodies the intestine is much curved to the right side.*

most covered by peritoneum.

Middle piece The *middle piece* lies beneath the bladder, and reaches to the tip of the coccyx : it is about three inches is length, and is covered by peritoneum on the front and sides above, but only in front below. Resting on it is the triangular part of the bladder, with the back of the prostate and the vesiculæ seminales and vasa deferentia ; and beneath it are the sacrum and coccyx. On each side is the coccygeus muscle.

covered in front.

Last piece is uncovered, The *lower part* is about an inch and a half long, and is curved from the tip of the coccyx to the anus : at first it is dilated, but at the anus it is contracted. This end of the intestine is without peritoneal covering, and is supported by the triangular ligament of the urethra, and by the levatores ani muscles.

connections with parts around : Above the extremity of the rectum (in this position of the body) are the fore part of the prostate, the membranous part of the urethra, and the bulb of the corpus spongiosum urethræ ; but as the gut recedes from the urethra there is an angular interval left between them. The levatores ani muscles descend on its sides, and unite beneath it, supporting it in a sling ; and the sphincter muscles surround the aperture. Sometimes the end of the intestine within the anus is very much enlarged, especially in women and old men ; and in that condition in the male it rises up on each side of the prostate.

sometimes dilated.

Bladder is in pelvis when empty, The URINARY BLADDER (vesica urinaria) is situate in the fore part of the pelvis (fig. 172, *a*), and is the receptacle for the fluid secreted by the kidneys.

When the bladder is contracted it is flattened, and of a triangular form, and lies against the anterior wall of the pelvis ; but when

* It is not uncommon to see the rectum on the right side of the sacrum. In the dissecting-room of University College in one Winter (1854—1855) I saw three examples of the rectum in that situation. In two bodies the lower end of the left colon crossed the spine at the top of the sacrum, and the rectum descended through the pelvis, on the right of the middle line, to the end of the coccyx. In the third the large intestine crossed the spine twice, once at the top of the sacrum, and again about the middle of that bone.

distended it becomes of a conical shape, with the larger part towards the rectum, and the apex to the abdominal wall. In distension during life it is slightly curved forwards over the pelvis, as it projects above the bone; and if a line through its centre were prolonged, it would touch the abdominal wall anteriorly somewhere (according to the distension) between the umbilicus and the pubes, and the end of the sacrum or the coccyx posteriorly. and projects above when full. Axis.

The position and form of the bladder are not the same in early life as in the adult. For in the child this viscus rises above the brim of the pelvis into the hypogastric region of the abdomen, and the cervix is the lowest part. But in the adult the bladder is contained within the space enclosed by the pelvic bones, and the base projects inferiorly. Position in pelvis varies with age.

The organ is maintained in position by the recto-vesical fascia and the peritoneum, which form its ligaments (pp. 549 and 551). The connections of the bladder moderately full are the following:—

The *summit* or apex is rounded, and from its anterior part three ligamentous cords are prolonged to the umbilicus; the central one of these is the remains of the urachus; and the two lateral are formed by the obliterated hypogastric arteries. If the bladder is distended the apex is above, but otherwise below the pubes. All the surface behind the obliterated vessels is covered by peritoneum. Apex has cords on it.

The *base* (fundus) is large, and rests on the middle piece of the rectum: in the state of emptiness of the bladder the base is scarcely prominent, but in distension of the viscus, it extends lower, and becomes widened. Connected with the fundus are the vesiculæ seminales and the vasa deferentia; and between these is a *triangular space*, from which the peritoneum is mostly absent. Base alters in shape; parts in contact with it.

Surfaces of the body. The front of the body is in contact with the posterior surface of the symphysis pubis, and with the abdominal wall if it is distended, and is altogether free from peritoneum; whilst the posterior surface is entirely covered by the serous membrane, and is touched often by the small intestine. Surfaces; anterior and posterior.

Extending along the upper part of each lateral region is the obliterated hypogastric vessel: and running down behind this is the vas deferens, which passes internal to the ureter. Near the base the ureter enters the bladder. All the side of the bladder behind the hypogastric vessel is covered by peritoneum, but the rest is uncovered. Lateral surface.

The *neck* (cervix) is the narrow anterior part of the bladder that joins the urethra: in the state of contraction it is the lowest point of the viscus, but in distension it is above the level of the fundus. It is surrounded by the prostate gland. Neck.

The *ureter* (fig. 172, *h*) crosses the common or the external iliac artery, and forms an arch below the level of the obliterated hypogastric vessel; it enters the bladder near the base, and somewhat on the side, at the distance of one inch and a half or two inches from the prostate gland. Ureter in pelvis, enters bladder.

THE PROSTATE GLAND (fig. 172, *b*) surrounds the neck of the Position of

the prostate; form; axis.

bladder. It is placed about an inch below the level of the symphysis pubis, and is supported by the rectum. Its shape is conical with the base turned backwards, and its size equals nearly that of a large chestnut. In the present position of the pelvis, a line from the apex through the middle of the gland would be directed obliquely downwards and backwards towards the end of the sacrum; but in the erect state of the body, upwards and backwards from the triangular ligament.

Upper surface;

The *upper surface* is about an inch below the symphysis pubis, and is connected to it by the anterior true ligaments of the bladder. On this surface are branches of the dorsal vein of the penis.

under surface.

The *under surface* has the greatest extent, and is contiguous to the rectum; this is the part that is felt by the finger introduced into the bowel through the anus.

Apex and base.

The *apex* touches the posterior layer of the triangular ligament; and the base surrounds the neck of the bladder, and the common seminal ducts.

It is contained in a sheath;

The prostate is enveloped by a sheath obtained from the recto-vesical fascia (p. 549), and a plexus of veins (prostatic) surrounds it. Through the gland the urethra takes its course to the penis; and the ejaculatory ducts pierce it obliquely to open into the urethra (fig. 178, *f*). The size of the prostate alters much, and in old men it may acquire a considerable magnitude.

size may increase.

Seminal vesicles, their connections.

The VESICULÆ SEMINALES (fig. 172 *g*) are two small sacculated bodies, each about two inches long, between the under part of the bladder and the rectum. Each is pyramidal in form, and has the larger end turned backwards towards the ureter, whilst the smaller touches the prostate. Along the inner side is the vas deferens. At the prostate gland the vesiculæ approach one another, only the vasa deferentia intervening; but farther backwards they diverge, and enclose with the pouch of the peritoneum the *triangular space* at the under aspect of the bladder. The vesiculæ are contained in a membranous sheath, which is derived from the recto-vesical fascia, and is lined by involuntary muscular fibres.

Vas deferens; course; unites with duct from vesicula.

The VAS DEFERENS or the excretory duct of the testis (fig. 172, *f*) in its course to the urethra enters the abdomen by the internal abdominal ring; and crossing the obliterated hypogastric artery, is directed inwards along the side and fundus of the bladder to the base of the prostate, where it forms the common ejaculatory duct by joining with the duct from the vesicula seminalis. The position of this tube to the external iliac artery has been noticed; on the bladder it passes internal to the ureter and the vesicula of the same side. By the side of the vesicula the duct is much enlarged, and is sacculated.

The urethra; length; curve,

The URETHRA is the excretory passage for the urine and semen (fig. 172), and reaches from the bladder to the end of the penis. In length it measures about eight inches, and it presents one or two curves according to the state of the penis. At first the canal is directed forwards through the triangular ligament of the perinæum to the body of the penis, forming a large curve with the

concavity to the pubes. Thence to its termination the urethra is applied to the penis; and whilst this body remains pendent the canal forms a second bend with the concavity downwards, but if the penis is raised the tube makes but one curve. The canal is divided into three parts,—prostatic, membranous, and spongy. its division.

The *prostatic part* (*b*) is contained in the prostate gland, and receives its name from that circumstance. Its length is about one inch and a quarter, and in the erect posture of the body it is inclined downwards to the triangular perinæal ligament. Its connections are the same as those of the gland (p. 553). Prostatic.

The *membranous part* (*c*), about three quarters of an inch long, intervenes between the apex of the prostate and the front of the perinæal triangular ligament. It slants downwards in the erect posture to the fore part of the triangular ligament; and as the bulb of the next portion of the urethral tube is directed backwards below it, the under surface measures only half an inch. Membranous:

This division of the urethra is the weakest; but it is supported by the triangular ligament (*n*). Surrounding it are the muscular fibres of the constrictor urethræ; and close below it are Cowper's glands with the rectum. connections.

The *spongy part* (*d*) is so named from its being surrounded by a cellulo-vascular structure. It is applied to and assists to form the body of the penis, and terminates anteriorly in the orifice named meatus urinarius in the end of the glans. It is the longest part of the urethra, and measures about six inches. At its commencement this division of the excretory canal is covered for two inches by the ejaculator urinæ muscle (fig. 130). Spongy.

The *curve of the urethra* is the fixed bend at the inner extremity, which lies below the pubes. It extends from the bladder to an inch and a half in front of the triangular ligament, and consists of the prostatic and membranous portions, with a fourth of the spongy part. Its convexity, which is turned downwards, is greatest at the front of the triangular ligament in the erect posture of the body: and from this point it curves up and back to the bladder, and up anteriorly to the penis. Fixed curve of urethra: extent, where greatest.

It is surrounded by voluntary and involuntary muscular fibres: thus, behind the ligament, by the involuntary muscular tissue of the prostate; within the ligament by the voluntary constrictor urethræ, with a thin involuntary layer inside that muscle; and before the ligament by the voluntary ejaculator urinæ. Voluntary and involuntary muscles surround it.

Its size is smallest where the tube pierces the perinæal ligament (*n*), and lies between the layers; and is largest in the middle of the prostate. Size.

Dissection. The tegumentary covering of the penis may be removed, to see the components of that body; and after its removal the spongy part of the urethra will be better seen. The teguments should be replaced after the penis has been learnt. Dissection.

The PENIS is attached to the fore part of the pelvis, and hangs in front of the scrotum. It is constructed of two firm fibrous bodies (fig. 172, *e*) named corpora cavernosa, which are filled with Constituents and situation of the penis:

a plexus of vessels. Below these is a soft spongy substance (corpus spongiosum) which surrounds the urethra, and forms the head or the glans penis. The tegumentary investment, which covers the whole, is noticed at p. 440.

form and attachment.

The *body* of the penis is grooved above and below along the middle line, and is covered anteriorly by the glans penis ; along its under surface the urethra is conducted. Besides the attachment of the corpora cavernosa to the bone, the body of the penis is connected with the front of the symphysis pubis by the suspensory ligament.

Corpus spongiosum surrounds urethra, and swells into

The *corpus spongiosum urethræ* encloses the urethral canal in front of the triangular ligament, and forms the head of the penis. It is a vascular and erectile texture, like the corpora cavernosa, but is much less strong. Commencing posteriorly by a dilated part—the bulb, it extends forwards around the urethra to the extremity of the penis, where it swells into the conical glans penis.

the bulb,

The *bulb* (fig. 172, *d*) is directed backwards, slightly, below the membranous part of the urethra, and is fixed by fibrous tissue to the front of the triangular ligament. The ejaculator urinæ muscles cover it. This enlargement presents usually a central depression, with a bulging on each side, and is subdivided into two lobes.

which is lobed ;

and the conical glans penis.

The *glans penis* (fig. 179, *l*) is somewhat conical in form, and covers the truncated ends of the corpora cavernosa. Its base is directed backwards, and is marked by a slightly prominent border —the *corona glandis ;* it is sloped obliquely along the under aspect, from the apex to the base. In the apex is a vertical slit, in which the urethral canal terminates ; and below that aperture is an excavation, which contains the piece of the teguments named *frænum preputii.*

Section III.

CONNECTIONS OF THE VISCERA IN THE FEMALE.

Contents of the female pelvis,

In the pelvis of the female are contained the rectum and the bladder and urethra, as in the male ; but there are in addition the uterus with its accessories, and the vagina.

and their situation.

Position. The rectum is posterior to the rest as in the male pelvis, and forms a like curve. In the concavity of the bent intestine lie the uterus with its appendages, and the tube of the vagina. And in front of all are the bladder and the urethral canal. Thus there are three tubes connected with the viscera in this sex, viz., the urethra, the vagina, and the rectum ; and all are directed forwards, one above another, to the surface.

Use description of male pelvis,

Directions. The description in Section I. (p. 545) must be used for instructions respecting the removal of the innominate bone, and the distension of the viscera ; also for the muscles of the pelvic outlet and the anatomy of the fasciæ. After the student has learnt the muscles and the fascia, p. 546, which are nearly alike in both

sexes, he may make the following special dissection of the viscera of the female pelvis.

Dissection. On taking away the recto-vesical fascia and much fat, the viscera will come into view. To maintain the position of the uterus, raise it up with a piece of string passed through the upper end. The reflections of the peritoneum on the viscera are to be preserved; and a piece of cotton wool is to be placed between the rectum and the uterus. Then clean the viscera of the female pelvis for

The obliterated cord of the internal iliac artery is to be followed on the bladder; and the ureter is to be traced forwards by the side of the uterus to the bladder. Afterwards the urethra, the vagina, and the rectum are to be cleaned and separated a little from one another at the anterior part of the pelvis; but the arteries on the rectum are to be preserved. vessels, isolate viscera.

The *peritoneum* gives a partial covering to the viscera, as in the male pelvis. Investing the upper part of the rectum, and forming behind it the meso-rectum, the membrane is continued to the posterior aspect of the vagina, and the back of the uterus. It covers the posterior, and most of the anterior surface of the uterus, and can be traced to the bladder without again touching the vagina: on each side of the uterus it forms a wide fold (broad ligament), which attaches that viscus to the wall of the abdomen. As the peritoneum is followed upwards it may be observed to cover the posterior surface of the bladder, and the lateral surface behind the position of the obliterated hypogastric artery. Reflections of the peritoneum.

In the pelvis the serous membrane forms the following ligaments for the uterus and bladder.

The *broad ligament of the uterus* (fig. 173) passes from the side of the uterus to the wall of the abdomen, and supports that organ. By its position across the pelvis, it divides the cavity into an anterior and a posterior space: in the former are placed the bladder, urethra, and vagina; in the latter the upper part of the rectum, and the small intestine when it reaches the pelvis. Broad ligament of the uterus, which is sub-divided into three parts.

Each ligament shows traces of a subdivision into three pieces, corresponding with the bodies contained between its two layers. Thus there is a posterior piece belonging to the ovary and its ligament, L; an anterior, near the upper edge, which is appropriated to the round ligament, N; and a middle piece, the highest of all, surrounds the Fallopian tube, M.

Anterior and posterior ligaments of the uterus. As the peritoneum is reflected from the rectum to the uterus, and from the uterus to the bladder, it forms two anterior and two posterior folds or ligaments. The anterior or *vesico-uterine* pair is smaller than the posterior or *recto-uterine.* Anterior and posterior of uterus.

The *recto-uterine pouch* corresponds with the recto-vesical in the male. On each side it is bounded by the obliterated hypogastric artery: and below, it reaches beyond the uterus, so as to touch the back of the vagina. Recto-uterine pouch.

The *false ligaments of the bladder* are the same as in the male, and are five in number, viz., two posterior, two lateral, and a superior: Five ligaments of the bladder.

they are all blended in one large piece of peritoneum that reaches from the bladder to the side and front of the pelvis. In the female the posterior ligament, containing the vessels of the bladder, is less marked than in the male.

Connections of the rectum, viz., The RECTUM (fig. 173, K) is not so curved in the female as in the male, and is generally larger. Descending along the middle of the

Fig. 173.*

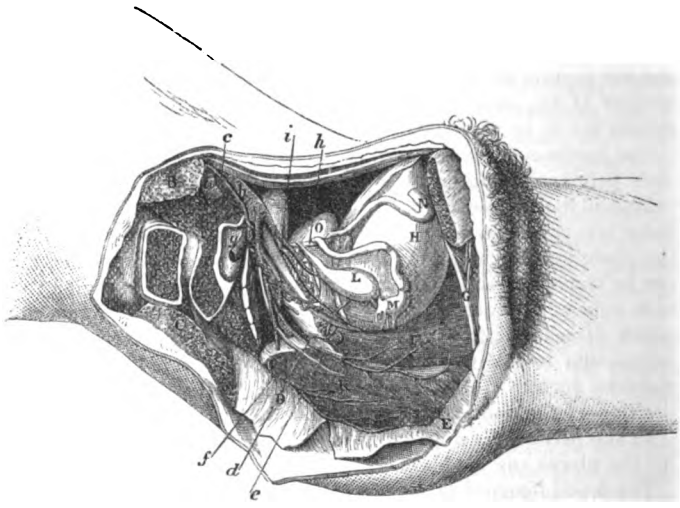

sacrum and coccyx to the anus, the intestine is divided into three parts :—

of up The *first part* ends over the third piece of the sacrum, and is enveloped by the peritoneum, except posteriorly : its connections are similar to those of the rectum in the male, p. 552.

middle, The *middle portion* reaches to the tip of the coccyx, and has the vagina above and in contact with it. The peritoneum extends on the front for a short distance.

and lower part. The *lower piece* curves to the anus away from the vagina so as to leave between the two a space which corresponds, on the surface of the body, with the perinæum between the anus and the vulva. The levatores ani are on the sides, and unite below it, and the sphincter muscles surround the extremity.

Uterus; The UTERUS (fig. 173, O) is somewhat conical in shape, and flattened

* Side view of the female pelvis. (Illustrations of Dissections.) *Muscles* and *Viscera :* A, Pyriformis muscle, cut. B. Large psoas, cut. C. Gluteus maximus, cut. D. Coccygeus, and E, Levator ani, thrown down. F. Sphincter vaginæ. G. Urethra. H. Urinary bladder. I. Vagina. K. Rectum. L. Ovary and its ligament. M. Fallopian tube. N. Round ligament. O. Uterus. *Arteries : a.* External iliac. *b.* Internal iliac. *c.* Middle sacral. *d.* Uterine. *e.* Vaginal. *f.* Upper hæmorrhoidal. *g.* Gluteal, cut. *h.* Obliterated hypogastric. *i.* Inferior vesical.

from before backwards. Unless enlarged, it lies below the brim of the pelvis, between the bladder and the rectum ; and it is retained in place by the ligaments. Its wider end is free and placed upwards and the lower end communicates with the vagina. form and situation :

This viscus is directed forwards, so that its position is oblique in the cavity of the pelvis ; and a line through its centre would correspond with the axis of the inlet of the pelvic cavity. position to the brim of pelvis. Axis.

The *anterior flattened surface* is covered by peritoneum, except in the lower fourth where it is in contact with the bladder. The *posterior surface*, rounded, is invested altogether by the serous membrane. Surfaces.

The *upper end* (fundus) is the largest part of the organ, and is in contact with the small intestine. The *lower end*, or the neck (cervix) is received into the vagina. Extremities.

To each *side* are attached the broad ligament with the Fallopian tube, the round ligament, and the ovary. On the side are—

The *Fallopian tube*, M, four inches long, is contained in the upper or free border of the ligament. One end is connected to the uterus close to the fundus, whilst the other is loose in the cavity of the pelvis. At the uterine end the tube is of small size, but at the opposite extremity it is dilated like a trumpet, and fringed, forming the *corpus fimbriatum*. Fallopian tube,

The *round* or suspensory *ligament*, N, is a fibrous cord about five inches long, which is directed outwards through the internal abdominal ring and the inguinal canal to end in the groin. This cord lies over the obliterated hypogastric, and the external iliac artery ; and it is surrounded by the peritoneum, which accompanies it a short way into the canal. round ligament

The *ovary*, L, is placed nearly vertically, and bulges at the posterior aspect of the broad ligament ; it is connected to the uterus at the inner end by a special fibrous band, one inch and a half in length, the *ligament* of the ovary. Its form is oval, and its margins are turned forwards and backwards. Its size is very variable. and the ovary and its ligament.

The VAGINA (fig. 173, I) is the tube by which the uterus communicates with the exterior of the body. It is somewhat cylindrical in shape, though flattened from above down ; and its length is about five inches. As it follows the bend of the rectum it is slightly curved ; and its axis corresponds below with the centre of the outlet, but higher up with that of the cavity of the pelvis. Vagina : extent and form ; length ; axis.

Above the vagina are the base of the bladder, and the urethra ; and beneath or below it is the rectum. It is transmitted through an opening in the recto-vesical fascia, which sends a sheath along the lower half of the tube. The upper end receives the neck of the uterus by an aperture in the anterior or upper wall ; and the lower end, the narrowest part of the canal, is encircled by the sphincter vaginæ muscle. A large plexus of veins surrounds the vagina. In children, and in the virgin, the external aperture is partly closed by the hymen. Connections.

The BLADDER (fig. 173, H) is placed at the front of the pelvis, above the vagina and in contact with the back of the pubes. Bladder

resembles that of the male.

Its position and connections so closely resemble those of the bladder in the male body, as to render unnecessary any further description of them (p. 552). The chief differences in the bladder of the two sexes are the following:

Differences in the two sexes.

In the female the bladder is larger than in the male, and its transverse exceeds its vertical measurement. The base is of less extent, and is in contact with the vagina and the neck of the uterus: and it does not reach below the orifice of the urethra. On the side of the viscus there is not any vas deferens; and the prostate does not project around the neck.

Course of ureter.

The *ureter* has a longer course in the female than the male pelvis before it reaches the bladder. After crossing the internal iliac vessels, it passes by the neck of the uterus ere it arrives at its destination.

Urethra: length and form;

The *urethra* (fig. 173, G) is a small narrow tube about one inch and a half long, which curves slightly below the symphysis pubis, the concavity being upwards. Its situation is above the vagina, and its external opening is placed within the vulva.

connections with parts around.

In its course to the surface it is embedded in the tissue of the vaginal wall, and perforates the triangular ligament of the perinæum. It is surrounded by the muscular fibres of the constrictor and orbicularis urethræ (p. 430); and corresponds with the two divisions (prostatic and membranous) of the male urethra. A plexus of veins surrounds the urethra as well as the vagina.

Section IV.

VESSELS AND NERVES OF THE PELVIS.

Vessels and nerves of the pelvis.

In the pelvis are contained the internal iliac vessels, and their branches to the viscera; the sacral plexus and its nerves; and the sympathetic nerve. This section is to be used by the dissectors of both the male and female pelvis.

Directions. The internal iliac vessels are to be dissected on the right side. But the air should be previously let out of the bladder; and this viscus and the rectum, with the uterus and the vagina in the female, should be drawn aside from their situation in the centre of the pelvis.

To dissect the vessels of the pelvis,

Dissection. The loose tissue and fat are to be removed from the trunks of the vessels, as well as from the branches of the artery that leave the pelvis, or supply the viscera; and the obliterated cord of the hypogastric artery is to be traced on the bladder to the umbilicus.

nerves,

With the vessels are offsets of the hypogastric plexus of nerves, but these will probably not be seen; but in dissecting the vessels to the bladder and rectum, branches of the sacral spinal nerves will

veins.

come into view. The veins may be removed in a general dissection, to make clean the arteries.

When the vessels are prepared the bladder may be again distended, and the viscera replaced.

The INTERNAL ILIAC ARTERY (fig. 174, *g*) is one of the trunks resulting from the division of the common iliac artery, and furnishes branches to the viscera and wall of the pelvis, to the generative and genital organs, and to the limb. Internal iliac artery,

In the adult the vessel is a short trunk of large capacity, which measures about an inch and a half in length. Directed downwards as far as the sacro-sciatic notch, the artery terminates generally in two large pieces, from which the several offsets are furnished. From the extremity a partly obliterated vessel (hypogastric) extends forwards on the bladder. size and length; termination;

In entering the pelvis the artery lies in front of the lumbo-sacral nerve. It is accompanied by the internal iliac vein, which is posterior to it, and somewhat external on the right side. connections, position of vein.

The *branches* of the artery are numerous, and arise usually in the following manner:—From the posterior piece of the trunk three arise, viz., the ilio-lumbar, lateral sacral, and gluteal. And from the anterior portion come the vesical (upper and lower), hæmorrhoidal, obturator, sciatic, and pudic: in the female there are in addition the uterine and vaginal branches. Branches.

Artery in the fœtus. In the fœtus the *hypogastric artery* takes the place of the internal iliac, and leaves the abdomen by the umbilicus. At that time it is larger than the external iliac artery; and, entering but slightly into the cavity of the pelvis, it is directed forwards to the back of the bladder, and along the side of that viscus to the apex. Hypogastric artery in the fœtus, on the bladder,

Beyond the bladder the artery ascends along the posterior aspect of the abdominal wall with the urachus, converging to its fellow. Finally at the umbilicus, the vessels of opposite sides come in contact with the umbilical vein, and, passing from the abdomen through the aperture at that spot, enter into the placental cord, and receive the name *umbilical.* and beyond

In the fœtus, branches similar to those in the adult are furnished by the artery, though their relative size at the two periods is very different. branches.

Change to adult state. When uterine life has ceased the hypogastric artery diminishes in consequence of the arrest of the current of blood through it, and finally becomes obliterated, more or less completely, as far back as an inch and a half of its commencement. The part of the trunk which is unobliterated becomes the internal iliac; and commonly a portion of the vessel remains pervious as far as the top of the bladder, and gives origin to some vesical arteries. Transformation into that of the adult.

Peculiarities. The *length* of the internal iliac artery varies from half an inch to three inches, its extreme measurements; but in two thirds of a certain number of bodies (Quain) it ranged from an inch to an inch and a half. Trunk varies in length.

Size. When the femoral trunk is derived from the internal iliac, and is placed at the back of the thigh, the parent vessel is larger than the external iliac. Size.

Branches of the posterior part.

A. The three branches arising from the posterior piece of the internal iliac may be first examined.

Ilio-lumbar has an

The *ilio-lumbar branch* (fig. 174, *h*) passes outwards beneath the psoas muscle and the obturator nerve, but in front of the lumbo-sacral nerve, and divides into an ascending and a transverse branch in the iliac fossa :—

ascending and

The ascending or *lumbar* branch which is beneath the psoas, supplies that muscle and the quadratus lumborum, and anastomoses

Fig. 174.*

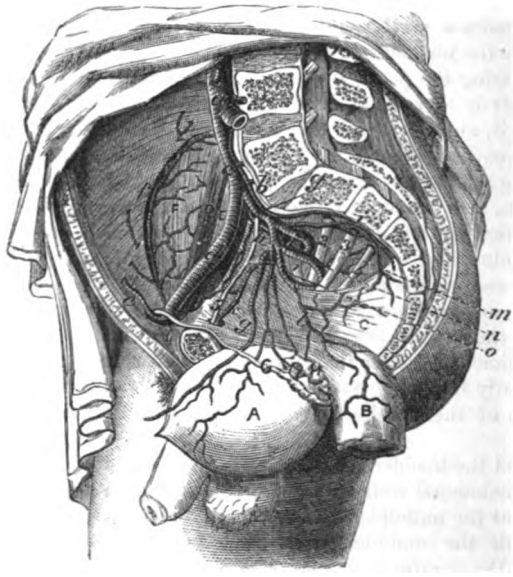

with the last lumbar artery : it sends a small *spinal* branch through the foramen between the sacrum and the last lumbar vertebra.

a transverse branch.

The transverse or *iliac* offset divides into branches that ramify in the iliacus muscle, some running over and some beneath it. At the iliac crest these branches anastomose with the lumbar and circumflex iliac arteries ; some deep twigs communicate with the obturator artery, and enter the innominate bone.

Lateral sacral arteries

The *lateral sacral arteries* (fig. 174, *i*) are two in number, superior and inferior, but the upper is the larger ; they correspond in situa-

* Dissection of the internal iliac artery (Tiedemann). A. Bladder. G. Vas deferens. H. Vesicula seminalis. B. Lower end of the rectum. C. Levator ani. D. Psoas magnus. E. Psoas parvus. F. Iliacus. *Arteries : a.* Aorta splitting into the common iliacs. *b.* Middle sacral branch. *c.* Common iliac. *d.* External, and *g*, internal iliac trunk continued by an impervious part along the bladder. *e.* Epigastric, and *f*, circumflex iliac. *h.* Ilio lumbar. *i.* Lateral sacral. *l.* Middle hæmorrhoidal. *k.* Obturator. *m.* Gluteal. *n.* Sciatic. *o.* Pudic. *Nerves :* 1, 2, 3, 4. Four highest sacral nerves. 5. Obturator.

tion with the lumbar arteries, and form a chain of anastomoses by the side of the apertures in the sacrum. These arteries supply the pyriformis and coccygeus muscles, and anastomose with each other, as well as with the middle sacral. A small *spinal branch* enters each aperture in the sacrum. supply spinal branches.

The *gluteal artery* (fig. 174, *m*) is a short thick trunk, which appears to be the continuation of the posterior division of the internal iliac. Its destination is to the gluteal muscles on the dorsum of the hip bone; and it is transmitted from the pelvis above the pyriformis muscle, with its accompanying vein, and the superior gluteal nerve. In the pelvis the artery gives small *branches* to the contiguous muscles, viz., iliacus, pyriformis, and obturator, and a nutritious artery to the hip bone. Gluteal artery: small offsets.

B. The branches of the anterior portion of the internal iliac artery are the following:— Branches of anterior part.

The *vesical arteries*, superior and inferior, are distributed to the coats of the bladder. Vesical arteries;

The *upper*, three or four in number, arise at intervals from the partly obliterated hypogastric trunk; the lowest of these is sometimes called *middle vesical* branch. Offsets are furnished from those branches to the body and upper part of the bladder. upper, middle,

The *lower* artery arises from the internal iliac in common with a branch to the rectum, or with one to the vagina in the female. It is distributed to the base of the bladder, the vesiculæ seminales, and the prostate. A small offset from this artery, or from the upper vesical, is furnished to the vas deferens. and lower,

The *branch to the rectum* (middle hæmorrhoidal) is commonly supplied by the inferior vesical. It is spent on the anterior and lower part of the rectum, and on the vagina in the female, and anastomoses with the hæmorrhoidal arteries. with an offset to the rectum.

The *obturator artery* (fig. 174, *k*). This branch is directed forwards below the brim of the pelvis to the aperture in the top of the thyroid foramen: passing through that opening it ends in two branches, which ramify on the membrane closing the thyroid foramen, and lie beneath the muscle in that situation. In the pelvis the artery has its companion nerve above, and vein below it; and it gives origin to the following small branches. Obturator artery courses across pelvis. Offsets in pelvis;

Iliac branch: this small offset enters the iliac fossa to supply the bone and the iliacus muscle; it anastomoses with the ilio-lumbar artery. iliac branch,

The *pubic branch* (fig. 139, *f*) ascends on the posterior aspect of the pubes, and communicates with the corresponding branch of the opposite side, and with an offset from the epigastric artery. pubic branch.

Sometimes the obturator may take origin from the external iliac artery.

The *sciatic artery* (fig. 174, *n*) is the next largest branch to the gluteal, and is continued over the pyriformis muscle and the sacral plexus to the sacro-sciatic notch, where it issues between the pyriformis and the coccygeus muscles. External to the pelvis it divides into branches beneath the gluteus maximus, and is distri- Sciatic artery in the pelvis, and outside it.

buted to the buttock: in the pelvis it supplies the pyriformis and coccygeus muscles.

Pudic artery in the pelvis:

The *pudic artery* (fig. 174, *o*) supplies the perinæum and the genital organs, and has nearly the same connections in the pelvis as the sciatic, from which it often springs. It accompanies the sciatic, though external to it, and leaves the pelvis between the pyriformis and coccygeus. At the back of the pelvis it winds over the ischial spine of the hip bone, and enters the perinæal space (p. 422). The

some small offsets.

artery gives some unimportant offsets in the pelvis, and frequently the middle hæmorrhoidal branch arises from it.

An accessory pudic branch.

Accessory pudic (Quain). The pudic artery is sometimes smaller than usual, and fails to supply some of its ordinary perinæal branches, especially the terminal for the penis. In those cases the deficient branches are derived from an accessory artery, which takes origin from the internal iliac (mostly from the trunk of the pudic), and courses forwards on the side of the bladder and the prostate gland, to perforate the triangular perinæal ligament. It furnishes branches to the penis to supply the place of those that are wanting.

Branches in the female.

c. The branches of the internal iliac artery which are peculiar to the female are two, the uterine and vaginal.

Uterine artery supplies uterus:

The *uterine artery* (fig. 173, *d*) passes inwards between the layers of the broad ligament to the neck of the uterus, where the vessel changes its direction, and ascends to the fundus. Numerous branches enter the substance of the uterus, and ramifying in it, are remarkable for their tortuous condition.

offsets to vagina,

At the neck of the uterus some small twigs are supplied to the vagina and the bladder; and opposite the ovary a branch bends

joins ovarian.

outwards to anastomose with the ovarian artery (spermatic) of the aorta.

Vaginal artery.

The *vaginal artery* (fig. 173, *e*) seldom arises separately from the internal iliac. Combined with the preceding, or with the branch to the rectum, this artery extends along the vagina, and ramifies in its wall as low as the outer orifice.

Branches of the aorta.

Other arteries in the pelvis. The remaining arteries in the pelvis, which are not derived from the internal iliac, are the ovarian, superior hæmorrhoidal, and middle sacral.

Ovarian artery:

The *ovarian artery* (p. 534), after passing the brim of the pelvis, becomes tortuous, and enters the broad ligament to be distributed

offsets.

to the ovary: it supplies an offset to the Fallopian tube, and another to the round ligament; and a large branch anastomoses internally with the uterine artery.

Superior hæmorrhoidal

The *superior hæmorrhoidal artery*, the continuation behind the rectum of the inferior mesenteric (p. 480), divides into two branches near the middle of the sacrum. From the point of division the branches are continued along the rectum, one on each side, and each ends finally in about three branches, which pierce the muscular

ends in loops.

layer of the gut three inches from the anus; they terminate opposite the inner sphincter in anastomotic loops beneath the mucous membrane, and anastomose with the middle and inferior hæmorrhoidal arteries.

The *middle sacral artery* of the aorta (p. 533), (fig. 174, *b*) descends along the middle of the last lumbar vertebra, the sacrum, and the coccyx. The artery gives small branches laterally, opposite each piece of the sacrum, to anastomose with the lateral sacral arteries, and to supply the nerves, and the bones with the periosteum. Sometimes a small branch is furnished by it to the lower end of the rectum, to take the place of the middle hæmorrhoidal artery. Middle sacral, which has lateral offsets.

The INTERNAL ILIAC VEIN receives the blood from the wall of the pelvis, and the pelvic viscera, by branches corresponding for the most part with those of the arteries. The vein is a short thick trunk, which is situate at first on the inner side of the internal iliac artery; but as it ascends to join the external iliac, it passes behind, and to the outer aspect of its companion artery on the right side. Internal iliac vein: position to its artery:

Branches. Most of the branches entering the trunk of the internal iliac vein, have the same anatomy as the arteries; but the following visceral branches,—the pudic and dorsal of the penis, the vesical and hæmorrhoidal, the uterine and vaginal, have some peculiarities. its branches that are peculiar are

The *pudic vein* receives roots corresponding with the branches of the pudic artery in the perinæum (p. 431), but not those corresponding with the offsets of the artery on the dorsum of the penis. pudic,

The *dorsal vein* of the penis (p. 441) receives veins from the corpora cavernosa and corpus spongiosum of the penis, and piercing the triangular ligament of the urethra, divides into two, a right and a left branch, which enter a plexus around the prostate. dorsal vein of penis,

The *middle hæmorrhoidal vein* communicates with a large plexus (hæmorrhoidal) around the lower end of the rectum beneath the mucous membrane (p. 583). hæmorrhoidal,

The *vesical veins* begin in a plexus about the fundus of the bladder, and anastomose with the prostatic and hæmorrhoidal veins. vesical,

The *uterine veins* are numerous, and form a plexus in and by the side of the uterus: this plexus inosculates above with the ovarian plexus, and below with one on the vagina. uterine, and

The *vaginal veins* surround their tube with a large vascular plexus (p. 587). vaginal veins.

Parietal veins of the pelvis. Three veins of the wall of the pelvis, viz., ilio-lumbar, lateral sacral, and middle sacral, open into the common iliac vein. Parietal veins.

Dissection (fig. 175). To dissect the nerves of the pelvis, on the right side, it will be necessary to detach the triangular ligament with the urethra from the arch of the pubes; and to cut through, on the right side, the recto-vesical fascia and the levator ani, together with the visceral arteries, in order that the viscera may be drawn somewhat from the side of the pelvis. If the bladder is distended let the air escape from it. Dissection of the nerves of the pelvis.

By means of the foregoing dissection the sacral nerves may be found as they issue from the sacral foramina. The dissector should follow the first four into the sacral plexus, and some branches from First four sacral,

last and coccygeal, the fourth to the viscera. The last sacral and the coccygeal nerve are of small size, and will be detected coming through the coccygeus muscle, close to the coccyx: these are to be dissected with care; and the student will succeed best by tracing the connecting filaments which pass from one to another, beginning above with the offset from the fourth nerve.

sympathetic. Opposite the lower part of the rectum, bladder, and vagina is a large plexus of the sympathetic (pelvic plexus), which sends branches to the viscera along the arteries. This plexus is generally destroyed in the previous dissection; but if any of it remains the student may trace the offsets distributed from it, and its communicating branches with the spinal nerves.

Sacral nerves are five; SACRAL SPINAL NERVES (fig. 175). The anterior primary branches of the sacral nerves are five in number, and decrease suddenly in size from above downwards. Issuing by the apertures in the front of the sacrum (the fifth nerve excepted) they receive short filaments of communication from the gangliated cord of the sympathetic.

those that are peculiar are The first three nerves and part of the fourth enter the sacral plexus, but the fifth ends on the back of the coccyx.

The coccygeal nerve, and the peculiarities of the fourth and fifth sacral, will be noticed before the plexus is described.

fourth, The *fourth nerve* (4 *S*) divides into two pieces:—one communicates with the sacral plexus; the other joins the fifth nerve, and

which gives distributes the following branches to the viscera and the surrounding muscles:—

visceral, The *visceral branches* (3) supply the bladder and the vagina, and communicate with the sympathetic nerve to form the pelvic plexus. Sometimes these branches come from the third sacral nerve.

and muscular offsets. The *muscular branches* are three in number. One (2) rather long branch enters the levator ani on the visceral aspect; another (4) supplies the coccygeus; and the third (5) reaches the perinæum by piercing the levator ani muscle (p. 423).

Fifth is below apertures in sacrum: The *fifth nerve* (5 *S*) comes forwards between the sacrum and coccyx, and receives the communicating branch from the fourth nerve; it is then directed downwards in front of the coccygeus, where it is joined by the coccygeal nerve, and perforates that

ends on coccyx. muscle, the sacro-sciatic ligament, and the gluteus maximus, to end on the posterior surface of the coccyx.

Coccygeal nerve. The *coccygeal nerve* (1 *c.*) after issuing by the lower aperture of the spinal canal, appears through the coccygeus muscle, and joins the fifth sacral nerve as above stated.

Sacral plexus; SACRAL PLEXUS (fig. 175). This plexus is formed by the lumbo-sacral cord, the first three sacral nerves, and part of the fourth

situation, sacral. It is situate on the pyriformis muscle, beneath the sciatic and pudic branches of the internal iliac artery; and the nerves entering it converge towards the large sacro-sciatic notch, to unite

and form. in a flat band. From that spot the plexus becomes gradually smaller towards the outer end; and, leaving the pelvis below the pyriformis, terminates in branches for the limb at the lower border of that muscle.

Branches. Most of the branches arise outside the pelvis, and are distributed to the back of the lower limb; for, only two internal pelvic muscles (pyriformis and obturator internus) receive nerves from it.

Branches to muscles inside the pelvis:

The *nerve of the obturator internus* springs from the part of the plexus formed by the union of the lumbo-sacral with the first sacral nerve; it leaves the pelvis with the pudic artery, and winding over the ischial spine of the hip bone and through the small sacro-sciatic notch, enters the muscle on the perinæal surface.

one to obturator,

Fig. 175.*

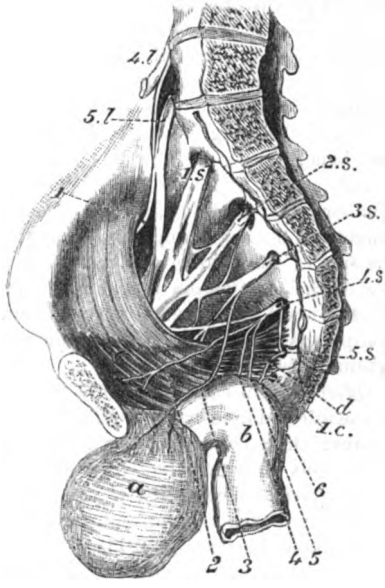

The *nerves of the pyriformis* are commonly two in number, and arise from separate points of the plexus: they enter the muscle at its visceral aspect.

two to pyriformis.

The *pudic nerve*, like the artery of the same name, supplies the perinæum, and the genital organs. The nerve arises in the lower part of the plexus, and courses over the small sacro-sciatic ligament, to accompany its artery through the small sacro-sciatic notch.

Pudic nerve.

now seen at its origin.

The remaining branches of the plexus, viz., the small and great sciatic nerves, and muscular offsets to the gluteus, gemelli, and quadratus femoris, are described with the lower limb. (Dissection of the Buttock, p. 646.)

Branches to the lower limb after.

Dissection. The gangliated cord of the sympathetic that lies in front of the sacrum may be examined now: its several ganglia (three or four), and their branches, will come into view on the removal of the areolar tissue.

Trace out the sympathetic.

Sympathetic Nerve. In the pelvis the sympathetic nerve consists of a gangliated cord, and of a plexus on each side.

Sympathetic in the pelvis.

The Gangliated Cord (fig. 175) lies on the front of the sacrum and internal to the series of apertures in that bone. Inferiorly it

The gangliated cord

* Dissection of the sacral nerves and plexus (altered from Henle). *a.* Urinary bladder. *b.* Rectum. *c.* Levator ani. *d.* Coccygeus. *Nerves:* 4 *l* and 5 *l*, the last two lumbar nerves, which form by their union the lumbo-sacral cord. 1 *S* to 5 *S*, the five sacral nerves, forming the sacral plexus. 1 *c.* Coccygeal nerve. 1. Upper gluteal nerve. 2. Branch of levator ani. 3. Branch to the bladder. 4. Branch of coccygeus. 5. Branch to the perinæum. 6. Common branch of 4 *S*, 5 *S*, and 1 *c*, for the back of the coccyx.

joins that of opposite side below in a ganglion: converges to its fellow, and is united with it by a loop in front of the coccyx, on which is situate a single median ganglion (*gang. impar*). Each cord is marked by ganglia at intervals, the number

offsets of the ganglia varying from three to five: from them branches of communication pass outwards to the spinal nerves, and some filaments are directed inwards in front of the sacrum.

to the spinal nerves: The *connecting branches* are two to each ganglion, gray and white, and are very short: the gray cord unites the ganglion with the spinal nerve, but the white one is continued over the ganglion to the visceral plexus (Beck).

to the hypogastric plexus and the viscera. The *internal branches* are small, and communicate around the middle sacral artery with the branches of the opposite side. From the first, or first two ganglia, some filaments are furnished to the hypogastric plexus; and from the terminal connecting branches, and from the ganglion in front of the coccyx, offsets descend over that bone.

Plexuses of the sympathetic: The PELVIC PLEXUSES (lateral inferior hypogastric) are two in number, right and left, and are continuous with the lateral prolongations of the hypogastric plexus (p. 481). Each is situate by

situation: the side of the bladder and rectum in the male, and by the side of

how formed. the uterus and vagina in the female, and is united with offsets of the third and fourth sacral nerves. Numerous ganglia are found in the plexus, especially at the points of union of the spinal and sympathetic nerves.

Offsets to the viscera of the male, viz.— *Offsets.* From each plexus offsets are furnished along the branches of the internal iliac artery to the viscera of the pelvis, and the genital organs: these form secondary plexuses, and have the same name as the vessels on which they are placed.

to the rectum; The *inferior hæmorrhoidal plexus* is an offset from the back of the plexus to the rectum, and joins the sympathetic on the superior hæmorrhoidal artery (p. 481).

to the bladder; The *vesical plexus* contains large offsets, with many white fibred or spinal nerves, and passes forwards to the side and neck of the bladder. It gives one plexus to the vesicula seminalis, and another to the vas deferens.

to the prostate gland and the penis. The *prostatic plexus* leaves the front of the pelvis plexus, and is distributed chiefly to the substance of the prostate. At the front of the prostate an offset (cavernous) is continued onwards to the dorsum of the penis, to supply the cavernous structure. On the penis the cavernous nerves join the pudic nerve (p. 441).

Offsets in the female: In the female there are the following additional plexuses for the supply of the viscera peculiar to that sex:—

to the ovary; *Ovarian plexus.* The chief nerves to the ovary are derived from the renal and aortic plexuses (p. 481), and accompany the artery of that body; but the uterine nerves supply some filaments to it.

to the vagina; *Vaginal plexus.* The nerves of the vagina are large, and are not plexiform, but consist in greater part of spinal nerve fibres; they end in the lower part of the tube.

and to the uterus: The *uterine nerves* are furnished to the uterus without direct admixture with the spinal nerves: they ascend along the side of the

uterus, and consist of long slender filaments without ganglia or communications. The Fallopian tube receives its branches from the uterine nerves. no ganglia,

Some few nerves surrounding the arteries of the uterus are plexiform and ganglionic. except on vessels.

The *lymphatic glands* of the pelvis form one chain in front of the sacrum, and another along the internal iliac artery : their efferent ducts join the lumbar glands. Into these glands the deep lymphatics of the penis, those of the genital organs in the female, and the lymphatics of the viscera and wall of the pelvis are collected. Chain of pelvic glands; lymphatics entering them.

Section V.

ANATOMY OF THE VISCERA OF THE MALE PELVIS.

Directions. The bladder and the bodies at its base, viz., the vesiculæ seminales, and the prostate gland, are to be taken first for examination.

Dissection. To study the form and structure of the viscera, it will be necessary to remove them from the pelvis. For this purpose the student should carry the scalpel around the pelvic outlet, close to the osseous boundary, so as to detach the crus of the penis from the bone, and the end of the rectum from the parts around. When the viscera are removed, the rectum is to be separated from the other organs ; but the bladder, the penis, and the urethra are to remain united. Take out the viscera. Separate rectum,

After the bladder has been distended with air, the areolar tissue is to be removed from the muscular fibres. The prostate gland and the vesiculæ seminales are to be then cleaned ; and the duct of the latter, with the vas deferens, is to be followed to the gland. clean the bladder,

If any of the integument has been left on the penis and the urethra it is to be taken away. and penis.

THE PROSTATE GLAND AND SEMINAL VESICLES.

Prostate gland (fig. 176). This is a firm muscular body, with glands in it secreting a special fluid, which surrounds the neck of the bladder and the beginning of the urethra. Its connections have been enumerated (p. 553). Prostate gland; use and situation.

The prostate is conical in form like a chestnut, with the base or larger end directed backwards. Its dimensions in different directions are the following :—Transversely at the base it measures about an inch and a half ; from apex to base an inch and a quarter ; and in depth about three quarters of an inch or an inch : so that an incision directed obliquely outwards and backwards laterally, from the apex to the base, will be the longest that can be practised in the half of this body. Its weight is about an ounce, but in this respect it varies greatly. Form, dimensions, and weight.

Surfaces; The upper surface of the prostate is narrow and rounded. The under surface, which is larger and flatter, is marked by a median hollow which indicates the division into lateral lobes.

base, and apex. The posterior part, or the base, is thick, and in its centre is a notch which receives the common seminal ducts. The fore part or apex is pierced by the urethra.

Three lobes; two lateral and a central. Three lobes are described in the prostate, viz., a middle and two lateral, though there is no fissure in the firm mass. The *lateral* lobes (fig. 176, *b*, *c*) are similar on both sides, and are separated only by the hollow on the under surface; they form the chief part of the prostate, and are prolonged back, on each side, beyond the notch in the base. The *middle* lobe (*d*) will be brought into view by detaching the vesiculæ seminales and the vasa deferentia from the bladder; it is the piece of the gland between the neck of the bladder and the seminal ducts, which extends across between the lateral lobes. Oftentimes the middle lobe is enlarged in old people, and projects upwards into the bladder, so as to interfere with the flow of the urine from that viscus, or the passage of a catheter into it.

Gland contains three tubes. The urethra and the two common seminal ducts are contained in the substance of the prostate (fig. 178). The former is transmitted through the gland from base to apex; and the latter perforate it obliquely to terminate in the urethral canal.

Structure. *Structure.* On a section the gland appears reddish gray in colour, is very firm to the feel, and is scarcely lacerable. It is made up of a mass of unstriated muscular and fibrous tissues, with interspersed glandular structure; and the whole is enveloped by a fibrous coat.

Fibrous case distinct from pelvic fascia. *Fibrous covering.* This forms a thin investment for the gland, and sends offsets into the interior. It is quite distinct from the denser sheath derived from the pelvic fascia, and is separated from that sheath by a plexus of veins.

Muscular and fibrous tissue; how arranged. *Muscular tissue.* The firm mass of the gland consists of involuntary muscular fibres, intermixed with elastic and fibrous tissues. The muscular fibres are arranged circularly around the tube of the urethra: they are continuous behind with the annular fibres of the bladder, and in front with a thin layer of circular fibres around the membranous part of the urethra.

At the lower and outer parts the texture is looser and more spongy, especially where the glands are situate, and the larger vessels enter (Roy. Med. Chir. Trans., 1856). This arrangement will be better seen when the urethra has been opened.

Glands only few, ending of ducts; on vesicles are vessels: open into urethra. *Glandular structure.* Small branched glands project from the tube of the urethra amongst the muscular fibres; they form but a small portion of the prostate, and are most numerous in the middle lobe. The final radicles of the ducts end in small sessile vesicles: on the exterior of the vesicles and ducts the bloodvessels ramify. Lining the interior of the tubes is an epithelium of the columnar kind. The ducts of the glands vary in number from twelve to twenty, and open into the prostatic part of the urethra (p. 577).

Bloodvessels. The *arteries* are rather small, and are furnished by the inferior vesical and middle hæmorrhoidal (p. 563). The *veins* form a plexus around the gland, which communicates in front with the dorsal vein of the penis, and behind with the venous plexus at the base of the bladder. In old men this vascular intercommunication gives rise to considerable hæmorrhage in the operation of lithotomy. Arteries. Veins form a plexus.

The *nerves* are supplied by the hypogastric plexus. The *lymphatics* of this body and of the vesiculæ seminales are received into the glands by the side of the internal iliac artery. Nerves. Lymphatics.

VESICULÆ SEMINALES (fig. 176, *e*). These vesicles are two membranous sacs, which secrete a fluid to mix with the semen. They Seminal vesicles:

Fig. 176.*

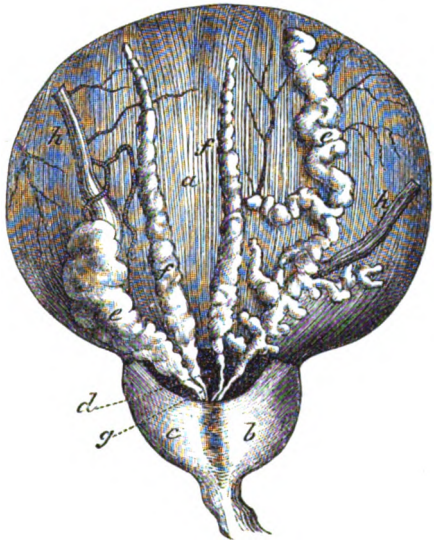

are placed on the under surface of the bladder behind the prostate, and diverge from one another so as to limit laterally a triangular space in that situation: their form and connections have been already described (p. 554). Though sacculated and bulged behind, the vesicula becomes straight and narrowed in front (duct); and at the base of the prostate it blends with the vas deferens to form the common seminal or ejaculatory duct (*g*). definition, situation, sacculated.

The vesicula seminalis consists, like the epididymis, of a tube bent into a zigzag form, so as to produce lateral sacs or pouches Formed of a coiled tube:

* View of the under surface of the bladder with the vesiculæ seminales and vasa deferentia (slightly altered from Haller). *a*. Bladder. *b* and *c*, right and left lateral lobes of the prostate. *d*. Middle lobe. *e*. Vesicula seminalis, the right one unravelled. *f*. Vas deferens. *g*. Common seminal duct, formed by the union of the vas deferens with the duct of the vesicula. *h*. Ureter.

whose bends are bound together by fibrous tissue; this cell structure will be shown by means of a cut into it. When the bends of the vesicle are undone, its formative tube, which is about the size of a quill, measures from four to six inches, and ends posteriorly in a closed extremity: connected with the tube at intervals, are lateral cæcal appendages (fig. 176).

length and size.

Vesicle has usual coats;

Structure. The wall of the seminal vesicle has the same number of layers as the vas deferens (p. 527); but the muscular coat is thinner.

a covering of muscular fibres;

Within the casing of the recto-vesical fascia, the vesiculæ and vasa deferentia are covered by a layer of transverse and longitudinal plain muscular fibres. The transverse are the more superficial (the base of the bladder being upwards), are strongest near the prostate, and act most on the vasa deferentia. The longitudinal fibres, placed chiefly on the sides of the vesiculæ, are continued forwards with the common seminal ducts to the urethra. (Roy. Med. Chir. Trans. 1856.)

and a mucous coat.

The *mucous membrane* is thrown into ridges by the bending of the tube, and presents an areolar or honeycomb appearance; it is provided with tubular glands, as in the vas deferens, and is covered by a flattened epithelium.

End of vas deferens:

End of vas deferens (fig. 176). Opposite the vesicula the vas deferens is increased in capacity, and is rather sacculated like the contiguous vesicle: but before it joins the tube of that body to form the common seminal duct, it diminishes in size, and becomes straight. In the mucous lining are numerous tubular glands like those of the intestine (Henle); and the epithelium is columnar as in the rest of the tube.

glands and epithelium.

Seminal ducts, how formed:

Common seminal ducts (fig. 178, *f*). These tubes (right and left) are formed by the junction of the narrowed part or the duct of the vesicula seminalis with the vas deferens of the same side. They

extent,

begin opposite the base of the prostate, and are directed upwards

course,

and forwards through an aperture in the circular prostatic fibres, and along the sides of the hollow (vesicula prostatica), to open into

length,

the urethral tube. Their length is rather less than an inch, and their

and termination.

course is convergent to their termination close to each other in the floor of the urethra (p. 576).

Structure:

Structure. The wall of the common duct is thinner than that of the vesicula seminalis; but it possesses similar coats. It is surrounded by longitudinal involuntary muscular fibres, which blend in the urethra with the submucous stratum. It possesses the same

glands and epithelium

glands and epithelium as the dilated part of the vas deferens; but at the end of the tube the mucous membrane wants glands and is smooth (Henle).

THE BLADDER.

Bladder out of the body.

After the bladder has been removed from the cavity of the pelvis, its form, and the extent of its different regions, can be more conveniently studied.

Form.

Whilst the bladder is in the body, it is conical in shape, and rather

flattened from before backwards; but out of the body it is more circular than when in its natural position, and it loses that arched form by which it adapts itself in distension to the curve of the pelvis.

If this viscus is moderately dilated, it measures about five inches in length, and three inches across (Huschke). Its capacity is greatly influenced by the age and sex, and by the habits of the individual. Ordinarily the bladder holds about a pint without inconvenience during life, though it can contain much more when distended. As a general rule it is larger in the female than in the male. Dimensions.

Fig. 177.*

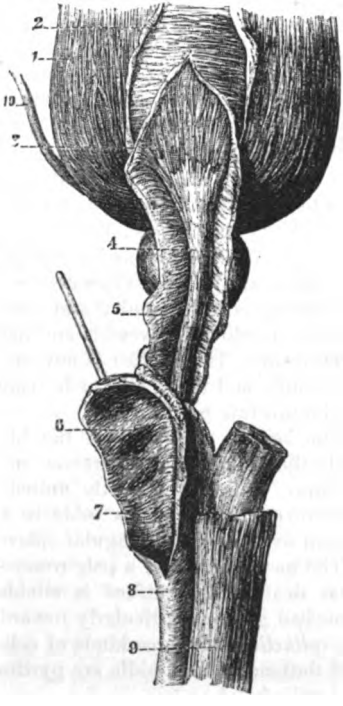

Coats of the bladder.

Peritoneal.

Muscular has three strata.

External or longitudinal attachments:

STRUCTURE. A muscular and a mucous coat, with an intervening fibrous layer, exist in the wall of the bladder: at certain parts the peritoneum may be also enumerated as a constituent of the wall. The vessels and nerves are large.

The imperfect covering of *peritoneum* has been described (p. 550).

The *muscular* coat is formed of thin layers of unstriated muscular fibres, viz. an external or longitudinal, a middle or circular, and an internal or submucous.

The *longitudinal* fibres (fig. 177, [1]) form a continuous covering, with the usual plexiform disposition of the muscular bundles, and extend from apex to base. Above, some are connected with the urachus, and the subperitoneal fibrous tissue. Below, the posterior and lateral fibres enter the prostate; whilst the anterior are attached to the fascia covering the prostate, but a fasciculus on each side is united to the back of the pubes through the anterior true ligament of the bladder. On the front and back of the bladder the muscular layer is stronger, and its fibres more vertical than on the sides. Sometimes this outer

* Muscular fibres of the bladder, prostate, and urethra. 1. External or longitudinal fibres of the bladder. 2. Circular fibres of the middle coat. 3. Submucous layer. 4. Muscular layer around the urethra. 5. Circular fibres of the prostate and urethra continuous with the circular of the bladder. 6, 7. Septum of the corpus spongiosum. 8. Corpus spongiosum. 9. Corpus cavernosum. 10. Ureter.

forms detrusor urinæ; layer of fibres is called *detrusor urinæ* from its action in the expulsion of the urine.

internal continuous with prostate. The *circular* fibres (fig. 177, [2]) are thin and scattered on the body of the bladder; but around the cervix they are collected into a thick bundle, the *sphincter vesicæ*, and are continuous below with the fibres of the prostate. When the fibres are hypertrophied, they project into the interior of the organ, forming the fasciculated bladder; and in some bodies the mucous coat may be forced outwards here and there between them, in the form of sacs, producing the sacculated bladder.

Sub-mucous layer: extent, fibres, addition to it. The *submucous* stratum (fig. 177, [3]) forms a continuous layer over the lower half of the bladder, but its fibres are scattered above. In the lower third of the viscus the fibres are longitudinal, and are continued around the urethra; but they become oblique above that point. At the back of the bladder the layer is increased in strength by the longitudinal fibres of the ureters blending with it. The projection of the uvula vesicæ is due to this submucous stratum.

Strata are joined. The muscular strata communicate freely, so that one cannot be separated from another without division of the connecting bundles of fibres. In both sexes the disposition of the fibres is similar (Roy. Med. Chir. Trans., 1856).

Fibrous coat. *Fibrous coat.* A fibrous layer is placed between the muscular and mucous strata, and is enumerated as one of the coats of the bladder; it is composed of areolar and elastic tissues as in other hollow viscera, in which the vessels and nerves ramify.

Open the bladder. *Dissection.* The bladder is now to be opened by an incision down the front; and the cut is to be continued along the upper surface of the prostate gland.

Mucous coat has folds except on one spot. The *mucous membrane* of the bladder is continuous posteriorly with the lining of the ureters, and anteriorly with that of the urethra. It is very slightly united to the muscular layer; and it is thrown into numerous folds in the flaccid state of the viscus, except over a small triangular space behind the urethral opening.

Glands. The membrane is of a pale rose colour in the healthy state soon after death. Its surface is studded with mucous follicles and branched glands, particularly towards the neck of the bladder. In

Epithelium. the *epithelium* are three kinds of cells:—the superficial are roundish and flattened; the middle are pyriform; and the deeper are conical and cylindrical.

Interior of the bladder. *Objects inside the bladder.* Within the bladder are the following named parts, viz., the orifices of the ureters and urethra, with the triangular surface (fig. 179).

Opening of urethra, with the uvula. *Orifices.* At the anterior part of the bladder is the orifice of the urethra, surrounded by the prostate gland. The mucous membrane presents here some longitudinal folds; and the aperture is partly closed by a small elongated prominence below, *uvula vesicæ*, occasioned by a thickening of the submucous muscular and fibrous layers. This eminence is placed in front of the middle lobe of the prostate; and from its anterior end a slight ridge is continued on the floor of the urethra.

About an inch and a half behind the orifice of the urethra, and rather more than that distance apart, are the two narrow openings of the ureters (fig. 179). These excretory tubes for the urine perforate the wall of the bladder obliquely, lying in it for the distance of one third of an inch, so that the reflux of fluid through them towards the kidney is prevented as the bladder is distended. Each terminates by a slit-like opening in a prominence of the subjacent muscular fibres. Openings of the ureters.

Triangular surface. Immediately behind the orifice of the urethra is a smooth triangular surface, which is named *trigone* (trigonum vesicæ, fig. 179). Its apex reaches the prostate, and its base the ureters. Its boundaries may be marked out by a line on each side from the urethra to the ureter, and by a transverse one, behind, between the openings of the ureters. This surface corresponds with the triangular space externally at the base of the bladder, between the prostate in front and the vesiculæ and vasa deferentia on the sides. Over it the mucous coat is more closely united to the fibrous and muscular, so as to prevent the accidental folds occurring in the other parts of the empty bladder. Trigone of the bladder: how bounded; part corresponding externally.

Dissection. The arrangement of the fleshy fibres of the ureters will come into view on the removal of the mucous membrane from the lower third of the bladder. To expose muscles of ureters.

Ending of the fibres of the ureter. As soon as the ureter pierces the outer and middle coats of the bladder, its longitudinal fibres are thus disposed :—the more internal and strongest are directed transversely, and join the corresponding fibres of the other urine tube; whilst the remainder are continued down over the triangular surface, and blend with the submucous layer. Muscular fibres of ureters.

Bloodvessels and nerves. The source of the vesical *arteries*, and the termination of the *veins* have been detailed (p. 563). The vessels are disposed in greatest number about the base and neck of the bladder. Most of the *nerves* distributed to the bladder, though supplied from the pelvic plexus of the sympathetic (p. 568), are derived directly from the spinal nerves. The *lymphatics* enter the glands by the side of the internal iliac artery. Arteries; veins; nerves of the bladder. Lymphatics.

THE URETHRA AND PENIS.

URETHRA (fig. 179). The tube of the urethra extends from the neck of the bladder to the end of the penis, and has an average length of about eight inches; but it is shorter by one inch during life (Thompson). It is supported by the prostate, the triangular ligament, and the spongy structure of the penis. The tube is divided, as before said (p. 555), into a prostatic, a membranous, and a spongy part. Urethra: extent and length; no special coat. Division into parts.

Dissection. To open the urethra, let the incision through the prostate be continued onwards to the extremity of the penis along the line of union of the urethral canal with that body. How to open the urethra.

The *prostatic* part (fig. 179) is nearer the upper than the lower surface of the muscular mass surrounding it. It is one inch and a Prostatic part:

dimensions and shape; diameter.

quarter in length, and is altogether the widest portion of the urethral canal. Its form is spindle-shaped, for it is larger in the middle than at either end. Its transverse measurement at the neck of the bladder is a quarter of an inch; at its centre a line or two more; and at the front rather less than at the back.

On the floor is a crest:

Separating this part of the passage from the bladder is the eminence of the uvula vesicæ with its slight ridge. In front of this is a central longitudinal eminence of the mucous lining (*d*), about three quarters of an inch in length, and larger behind than before, which is prolonged anteriorly towards the membranous part of the canal, and is named *crest* of the urethra (veru montanum, caput gallinaginis): it is formed like the uvula by a bundle of the sub-

in the crest is a pouch.

mucous muscular and fibrous tissues. In that crest of the mucous membrane, near its posterior extremity, is a slight hollow (*e*) named *vesicula prostatica* or *sinus pocularis*.

Vesicula projects into the prostate

The *vesicula prostatica* or *utricle* (fig. 178, *g*) is directed backwards and downwards in the prostate, for a quarter of an inch,

Fig. 178.*

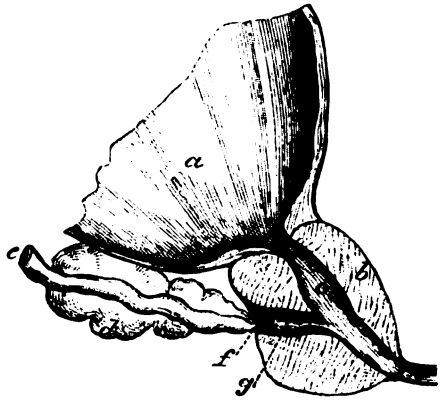

passing beneath the middle and between the lateral lobes. Its orifice in the urethra is about a line wide, and its closed extremity

and by its sides are the ejaculatory ducts.

is about as large again. Along the wall, on each side, is placed the common seminal duct (*f*), which terminates on or within the margin of the mouth of the sac; and if bristles are introduced into the common seminal duct behind the prostate, they will render evident the apertures. Small glands open on the surface of the mucous membrane lining the utricle. The vesicula is the remains of the united lower ends of the ducts of Müller in the fetus, and represents the uterus in the female.

* Section through the bladder, prostate, and urethra, to show the vesicula prostatica and the common seminal duct. *a*. Bladder. *b*. Prostate, and *c*, prostatic part of the urethra. *d*. Vesicula seminalis. *e*. Vas deferens. *f*. Common ejaculatory duct. *g*. Vesicula prostatica.

On each side of the central crest is an excavation, which is named the *prostatic sinus* (fig. 179, *f*). Into this hollow the greater number

Prostatic sinuses also in floor.

Fig. 179.*

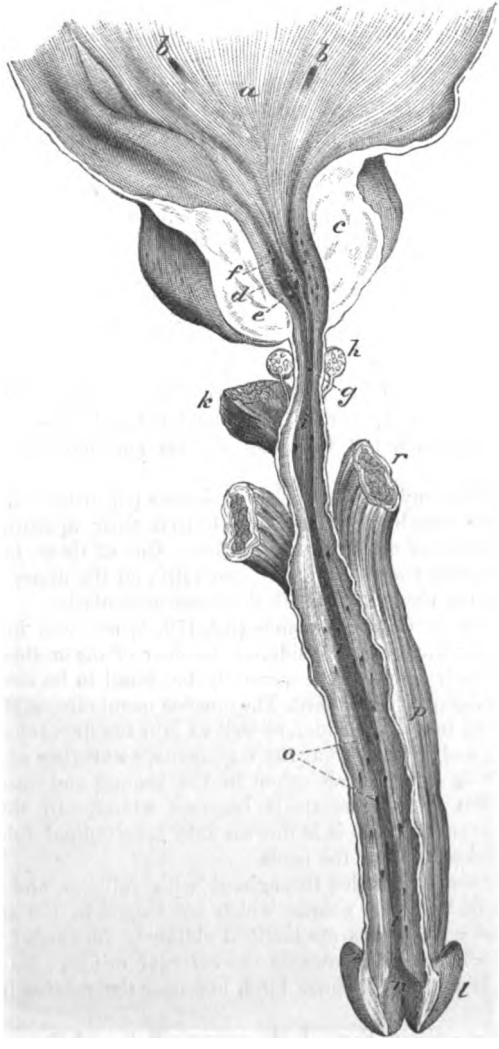

of the ducts in the prostate open: but the apertures of some are seen at the back of the central eminence.

* View of the lower part of the bladder and of the urethra laid open. *a*. Triangular surface of the bladder. *b*. Openings of the ureters. *c*. Prostate, cut. *d*. Caput gallinaginis. *e*. Sinus pocularis. *f*. Prostatic sinus, with

Membranous part: The *membranous part* of the urethra (fig. 179, *g*) is three quarters of an inch in length, and intervenes between the apex of the prostate gland and the bulb (*k*) of the corpus spongiosum urethræ. In its interior are slight longitudinal folds. This is the narrowest piece of the whole tube, with the exception of the outer orifice, and measures rather less than a quarter of an inch across. It is the weakest of the three portions of the canal, and is supported by a thin stratum of erectile tissue, by a thin layer of unstriated circular fibres (p. 430), and outside all by the constrictor urethræ muscle.

dimensions, parts around.

Spongy part: The *spongy part* (fig. 179, *i*) reaches to the end of the penis. It is about six inches in length. And its strength depends upon a surrounding material named corpus spongiosum urethræ.

dimensions, The average size of the canal is about a quarter of an inch in diameter, though at the vertical slit (meatus urinarius), by which it terminates on the glans penis, the tube is smaller than elsewhere. On a cross section it appears as a transverse slit, but in the glans, as a vertical interval. Two dilatations exist in the floor of the spongy portion :—One is close to the triangular ligament, being contained in the bulb or bulbous part of the urethra, and is named *sinus* of the bulb ; the other is an elongated hollow, situate in the glans penis, which has been called *fossa navicularis* (*n*) from its shape.

two dilatations : one in bulb, one in glans;

lacunæ, There are many small pouches or *lacunæ* (*o*) in the canal, as far back as the membranous part, which have their apertures turned towards the outer orifice of the urethra. One of these, larger than the rest, *lacuna magna*, is placed, generally, on the upper boundary or roof of the urethra, opposite the fossa navicularis.

one larger than the rest.

Ducts of glands of Cowper. The ducts of Cowper's glands (fig. 179, *h*) are two in number, and terminate, one on each side, on the floor of the urethra near the bulb, but their openings are generally too small to be recognised.

Mucous membrane: extent; *Mucous lining of the urethra.* The mucous membrane of the urethra is continued into the bladder, as well as into the ducts opening into the canal, and joins in front the tegumentary covering of the glans penis. It is of a reddish colour in the spongy and membranous portions, but in the prostate it becomes whiter. In the spongy and membranous parts it is thrown into longitudinal folds during the contracted state of the penis.

colour ; folds ;

glands ; Its surface is studded throughout with follicles, and with the apertures of branched glands, which are lodged in the submucous tissue, and whose ducts are inclined obliquely forwards ; and it is provided with papillæ towards the external orifice. Its *epithelial* covering is of the columnar kind, but near the meatus it becomes laminar.

epithelium.

Submucous tissue ; *Submucous tissue.* Beneath the mucous lining of the urethra is a

openings of the glands of the prostate. *g*. Membranous part of the urethra. *h*. Cowper's glands, a duct from each opening into the urethra. *i*. Spongy part of the urethra. *k*. Bulb of the urethra. *l*. Glans penis, and *n*, fossa navicularis. *o*. Openings of lacunæ and glands. *r*. Corpus cavernosum of the penis.

stratum of longitudinal unstriated muscular fibres, mixed with elastic and fibrous tissues. It is continuous behind with the submucous fibres of the bladder, and is joined in the prostate by the muscular fibres accompanying the common seminal ducts. The stratum differs at spots:—It is most developed in the prostate, where it forms the projection of the crest; in the membranous portion the muscular structure is less abundant; and in the spongy part fibrous tissue forms most of the submucous layer.

nature; arrangement in urethra.

Around the membranous and prostatic divisions of the urethra there is, in addition, a thin enveloping layer of vascular or erectile tissue, which is continued backwards from the corpus spongiosum urethræ to the neck of the bladder.

Erectile tissue throughout.

STRUCTURE OF THE PENIS. The form and the connections of the penis having been described in page 555, the tissues of which it is composed remain to be noticed. If a section is made along one side of the penis, it will show this body to be composed of two masses of spongy and vascular tissue (corpora cavernosa) incased in a fibrous covering, with an imperfect septum between them.

Penis formed of two vascular erectile bodies.

Corpora cavernosa (fig. 179, *r*). These bodies form the bulk of the penis, and are two dense cylindrical tubes of fibrous tissue, containing erectile structure. Each is fixed behind by a pointed process, *crus penis*, to the pubic arch for about an inch; and blends with its fellow in the body of the penis, after a distance of an inch and a half. There is a slight swelling on the crus, called the bulb of the corpus cavernosum (Kobelt).

Corpora cavernosa, attached behind separately, blend together in front; bulb.

Each corpus cavernosum is composed of a fibrous case with a cavernous or trabecular structure inside, with vessels in the intervals

The structures of which it consists.

Fig. 180.*

of the spongy mass. An incomplete median septum exists along the body of the penis.

The *fibrous case* is a white, strong, elastic covering (fig. 180),

A case

* View of the fibres of the case of the corpus cavernosum. *b*. The external or longitudinal layer. *a*. Inner or circular fibres. 1. The pectiniform septum.

from half a line to a line in thickness. Along the middle of the penis a septal process is sent inwards from it; and numerous other finer threads,—the trabeculæ of the spongy structure, are connected with its inner surface.

that sends in processes:

It is formed of white shining fibres which are disposed in two layers, outer and inner. The outer stratum (fig. 180, *b*) is formed of longitudinal fibres with close meshes. The inner stratum (fig. 180, *a*) consists of circular fibres, with a like plexiform disposition; and the circular fibres of each cavernous body meeting in the middle line give rise to the septum penis. Both strata are inseparably united by communicating bundles.

fibres form strata.

The *septal process* (fig. 181) is placed vertically along the body of the penis, and is thicker and more perfect behind than in front. Near the junction of the crura this partition divides the enclosed cavity into two; but as it reaches forwards it becomes less strong, and is pierced by elongated apertures, which give it the appearance of a comb, from which the name *septum pectiniforme* is derived. Through the intervals in the septum the vessels in the corpora cavernosa communicate. It is formed by the circular fibres of the fibrous case.

One septal piece,

which is imperfect;

how formed;

Fig. 181.*

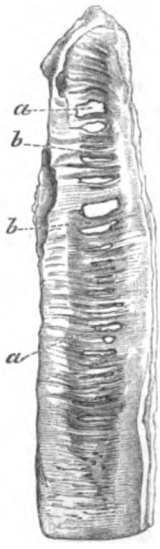

The cavernous or *trabecular structure* is a network of fine threads, which fills the interior of the corpora cavernosa. Its processes are thinner towards the centre than at the circumference; and the areolar spaces are larger in the middle and at the fore part of the contained cavity, than at the circumference or in the crura of the penis. In addition to white fibrous tissue, the trabeculæ contain elastic fibres, and unstriated muscular fibres (Müller). The spongy structure may be demonstrated by sections of the penis, after it has been distended with air and dried.

and numerous bands and cords to form a network.

In the cords some muscular fibres.

Bloodvessels. The bloodvessels of the penis are large in size, and serve to nourish as well as to minister to the function of the organ. Having entered the cavernous mass, they ramify in the trabecular structure.

Vessels.

Source of the arteries;

The *arteries* of the corpora cavernosa are offsets of the pudic: the chief branch (art. corp. cavernosi, p. 431) enters at the crus, and runs forwards through the middle of the cavernous structure, distributing offsets; and the rest, coming from the dorsal artery (p. 441), pierce the fibrous case along the dorsum of the penis.

termination in dilated veins, and

In the interior they divide into branches, which ramify in the trabeculæ (fig 182, *a*), becoming finer, until they terminate in very minute branches, which open into the veins in the intertrabecular

* Pectiniform septum of the penis. *a*. Apertures in the partition. *b*. Separate fibrous processes like the teeth of a comb, which are formed by the circular fibres.

spaces without the intervention of capillaries. Some of the finest twigs end in tufts of short, slightly curled and dilated vessels—the *helicine* arteries of Müller (fig. 182, *e*), which project into the inter-trabecular spaces, and are imbedded in the thin coat of the veins (*f*): with the extremities of these twisted vascular bodies fine fibrous processes are connected. The helicine arteries exist in greatest number at the back of each corpus cavernosum. helicine arteries.

The *veins* fill the interstices of the areolar structure, and anastomose freely together to form venous plexuses; and into them the terminal branches of the arteries pour their contents. By means Veins are dilated and form plexuses:

Fig. 182.*

of the apertures in the septum the veins of opposite sides communicate freely. The erectile condition of the corpus cavernosum is produced by the distension of the plexuses.

The chief veins of the corpus cavernosum escape at the crus penis with the artery, and join the pudic vein; but others issue along the upper and under aspects, to end in the dorsal vein and the prostatic plexus (p. 565). ending of them.

Corpus spongiosum urethræ (fig. 177). This constituent part of the penis surrounds the urethra, but not equally on all sides; for at the bulb only a thin stratum is above the canal, whilst at the glans penis (fig. 179, *l*) it is placed chiefly above the urethral tube. Posteriorly an offset of the corpus spongiosum is continued beyond the bulb around the urethra. Spongy material of the penis;

Structure. The tissue of the corpus spongiosum is similar to that of the corpus cavernosum: thus it consists of a fibrous tunic enclosing a trabecular structure with bloodvessels. its structure like cavernous.

The *fibrous covering* is less dense and strong than in the corpora cavernosa, and consists only of circular fibres. A *septal piece* (fig. The fibrous case:

* Magnified view of the trabecular structure and arteries of the penis. *a*. Branch of an artery and its ramifications in the bands of the spongy structure of the penis, *b*. *c*. Trabecular structure. *d*. A fine arterial twig ending in *e*, a tuft of the twisted or helicine arteries. The dark shadowing, *f*, represents a vein incasing the bundle of vessels (Müller).

imperfect septum, 177, [6]) projects inwards from it in the middle line, opposite the tube of the urethra ; this is best marked for a short distance in front of the bulb, and assists in dividing that part into two lobes. The trabeculæ. *trabecular bands* are much finer, and more uniform in size than in the corpora cavernosa.

Blood-vessels: *Bloodvessels.* The arrangement of the bloodvessels in the erectile structure of the corpus spongiosum is similar in the bulb to that in the corpora cavernosa ; but in the rest of the spongy substance the helicine arteries, arteries are said to end in capillaries in the usual way. The helicine terminations of the arteries are absent from the glans penis, where the veins form a very close and regular plexus.

source of arteries ; The *arteries* are derived from the pudic on each side :—one, artery of the bulb (p. 431), enters the bulb behind ; and several in front, offsets of the dorsal artery (p. 441), penetrate into the glans. Kobelt describes another branch to the bulb at the upper aspect.

termination of the veins. Most of the *veins*, including those of the glans, end in the large dorsal vein of the penis, some communicating with veins of the cavernous body : others issue from the bulb, and terminate in the pudic vein.

Nerves. *Nerves and lymphatics.* The *nerves* of the penis are large and are supplied by both the spinal and sympathetic nerves : on the glans penis they are furnished with Pacinian bodies. The superficial Lymphatics. *lymphatics* of the integuments, and those beneath the mucous membrane of the urethra, join the inguinal glands ; the deep accompany the veins beneath the arch of the pubes, to end in the lymphatic glands in the pelvis.

THE RECTUM.

To prepare the gut. *Dissection.* The rectum is to be washed out, and then distended with tow ; and the peritoneum and the loose fat are to be removed from it.

Rectum is smooth. The lower end of the large intestine, which is contained in the pelvis, is not sacculated like the colon, but is smooth on the surface, the longitudinal bands of the colon being absent from it.

Length ; dimensions. It is about eight inches in length ; and its average diameter is that of the sigmoid flexure of the colon. Its size is uniform as far as the lower extremity, where it is dilated, particularly in old people ; but at the aperture of termination in the anus the gut is smaller than elsewhere.

Same coats as in the rest of the intestine. *Structure.* The rectum contains in its wall a peritoneal, a muscular, a mucous, and a submucous stratum ; and the muscular and mucous layers have certain characters which distinguish this part of the intestinal tube.

Peritoneum. The *peritoneum* forms but an incomplete covering, and its arrangement is referred to in the description of the connections of the pelvic viscera (p. 552).

Muscular coat The *muscular* coat consists of two planes of pale or unstriated fibres, viz., a superficial or longitudinal, and a deep or circular.

The *longitudinal*, continuous with those in the bands on the colon, are here diffused to form a stratum around the gut. The *circular* describe arches around the intestine, and become thicker and stronger towards the anus, where they are collected in the band of the internal sphincter muscle (p. 421). has longitudinal and circular fibres.

The *mucous* coat is more moveable than in the colon, and resembles in this respect the lining of the œsophagus; it is also thicker and more vascular than in the rest of the large intestine. Mucous coat, thick and vascular:

When the bowel is contracted the mucous lining is thrown into numerous accidental folds; but some near the anus are longitudinal, enclosing submucous muscular fibres, and form the *columns* of Morgagni. There are other three permanent folds (Houston) which are half an inch or less in depth, and contain circular fibres of the gut. The most constant of these is about three inches from the anus, on the front of the rectum, opposite the base of the bladder; another is placed on the right side of the intestine, towards the top; and the third is on the left side, midway between the other two. These folds will be seen by laying open the gut along the side, provided it is tolerably fresh. folds in it; some are permanent.

The mucous membrane has the same general structure as in the colon, but towards the anus the secretory apparatus gradually disappears. Structure.

Bloodvessels. The *arteries* are supplied from three different sources, viz., superior hæmorrhoidal of the inferior mesenteric, middle hæmorrhoidal of the internal iliac, and inferior hæmorrhoidal of the internal pudic. All three sets anastomose on the lower end of the gut; but only the upper hæmorrhoidal, which is the largest, requires further notice. The final branches of this artery (p. 564), about six in number, pierce the muscular layer three inches from the anus, and descend between the mucous and muscular coats as far as the internal sphincter, where they unite in loops just within the anus. Arteries, arrangement of superior hæmorrhoidal.

The *veins* are deficient in valves, and communicate freely, like the arteries, in a plexus between the muscular and mucous coats, around the lower end of the gut. Above, they join the inferior mesenteric vein, and through it reach the vena portæ; and, posteriorly, they pour some blood into the internal iliac vein by the middle hæmorrhoidal branch. Veins are without valves.

Nerves and lymphatics. The nerves of the intestine are obtained from the sympathetic; and those of the sphincter come from the spinal cord. The lymphatics terminate in the chain of glands on the sacrum. Nerves. Lymphatics.

Section VI.

ANATOMY OF THE FEMALE VISCERA.

In the pelvis are contained the viscera, alike in both sexes, viz., the bladder, urethra, and rectum: and those special to the female, or the organs of generation. Viscera in the pelvis.

To remove the viscera,

Dissection. The contents of the pelvis are to be removed, together with the genital organs. For this purpose the student should keep the scalpel close to the osseous boundary of the pelvic outlet, to avoid injuring the end of the rectum ; and he should also detach the crus of the clitoris from the bone.

and prepare them.

After the parts are taken from the body, the rectum is to be separated from the uterus and the vagina, but the rest of the viscera may remain united until after the genital organs are examined. The bladder and rectum may be moderately distended ; and the fat and areolar tissue are to be removed from the viscera.

GENITAL ORGANS.

External organs.

The genital organs consist of the following parts :—the mons Veneris and external labia, the clitoris and internal labia, and the vestibule with the meatus urinarius. Within the external labia is the aperture of the vagina, with the hymen. Sometimes the term vulva or pudendum is applied to these parts as a whole.

Mons Veneris,

Mons Veneris and labia pudendi. In front of the pubes the integument is covered with hair, and is raised into a slight eminence,—mons Veneris, by a mass of subjacent fat.

and labia majora.

Extending downwards from the prominence are two folds of integument, the *labia pudendi* (labia majora), which correspond with the scrotum in the male. Above and below, the labia are united, the points of junction being named commissures ; and between them is an interval called rima. The labia decrease in thickness inferiorly ; they are covered externally with a few hairs, but are lined internally with mucous membrane. In them is a dartoid tissue resembling that in the male scrotum.

Fourchette and fossa navicularis.

Within the lower commissure of the labia is a small thin transverse fold of integuments named *fourchette*, or *frænulum ;* and between this fold and the lower commissure is an interval—the *fossa navicularis.*

Clitoris ;

Clitoris and nymphæ. Beneath the upper commissure of the labia majora is the projection of the clitoris, with the nymphæ or smaller labia descending from it.

dissection to see it.

Dissection. To see the clitoris, the integuments forming the upper commissure must be removed ; and, after the body of the organ has been laid bare, the crura, one on each side, are to be followed outwards.

It is like the penis ;

The *clitoris* (fig. 183, *b*) is a small erectile body, and is the representative of the penis. It has the same composition as the penis, except that the urethra is not continued along it. Its anterior extremity is terminated by a rounded part or glans (*c*), and is

has a glans and prepuce.

covered by a fold of the skin corresponding with the prepuce of the male.

Composition,

In its structure this organ resembles the penis in the following particulars :—it consists of corpora cavernosa, which are attached

corpora cavernosa,

by crura (one on each side *a*) to the pubic arch, and are blended in the body. Along the middle is an imperfect pectiniform septum.

Further, it possesses a portion of corpus spongiosum, but this structure is limited to the glans clitoridis (*c*). corpus spongiosum,

Structure. The outer fibrous casing and the septum are alike in and erectile tissue.

Fig. 183.*

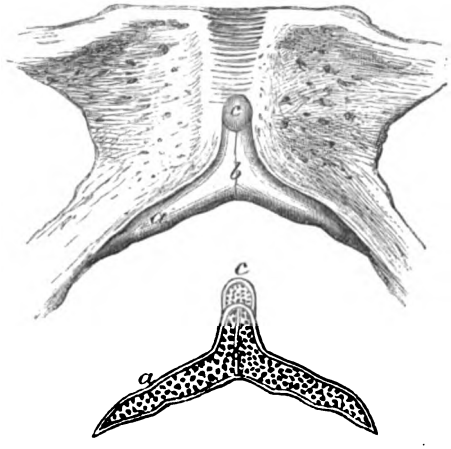

both penis and clitoris; and in the interior of the clitoris is an erectile tissue, like that in the male organ (p. 580).

The *bloodvessels* of the corpus cavernosum are like those of the penis; and the glans receives the ending of the dorsal artery (p. 441).

The *nymphæ* (fig. 184, C labia minora) are two folds of mucous membrane, which descend from the end of the clitoris, one on each side of the orifice of the vagina; they are continuous above with the preputial covering of the glans, and extend down about one inch and a half. The inner surface is continuous with the lining of the vestibular space and vagina, and the outer, with the external labium. Bloodvessels are contained in each fold. Labia minora descend from prepuce.

Vestibule and orifice of the urethra. Within the nymphæ, between the clitoris above and the vagina below, is an interval, about one inch and a half deep, which is called the vestibule. In the middle line of the vestibular space is the round orifice of the urethra, which is placed in a median eminence about one inch below the clitoris, and near the aperture of the vagina. Vestibule. Opening of the urethra.

Orifice of the vagina (fig. 184), *and the hymen.* The aperture of the vagina is close below the meatus urinarius, and varies much in size. In the child, and in the virgin, it is partly closed below by a thin semilunar fold of mucous membrane, named the *hymen.* After the destruction of that membrane small irregularly-shaped projections, *carunculæ myrtiformes*, exist around the opening of the vagina. Aperture of the vagina. Hymen and carunculæ.

* Representation of the clitoris. *a.* Crus, and *b*, body of the corpus cavernosum. *c.* Glans clitoridis. The lower figure shows the structure on a vertical section; the same letters refer to like parts.

Mucous layer over genitals: its papillæ, epithelium, and glands.

Mucous membrane. The mucous covering of the external genitals is furnished throughout with papillæ, but these are largest on the labia minora and the clitoris. Its epithelium is laminar.

Sebaceous glands open on the contiguous surfaces of the labia majora and minora, and beneath the prepuce; and mucous glands and follicles exist on the vestibule, and on the inner surface of the nymphæ.

GENERATIVE ORGANS.

The generative organs are the uterus and vagina, and the ovaries with the Fallopian tubes.

Separate vagina and uterus: clean vagina.

Dissection. The viscera are now to be separated, so that the bladder and the urethra may be together, and the vagina and the uterus remain united. The bladder is to be set aside for subsequent use. The surface of the vagina and the lower part of the uterus should be cleaned; but the peritoneal investment of the latter is to be left untouched for the present.

THE VAGINA.

Vagina: extent and curved course.

The tube of the vagina is connected with the uterus at one end, and with the vulva at the other (fig. 173, [1]). It has a curved course between the two points mentioned; and the anterior and posterior walls are not equal in length, for the former measures about four inches, and the latter five or six.

Form and size.

In the body the vagina is flattened from above downwards, so that the opposite surfaces may be in contact, but the upper end is rounded where it is joined to the uterus. Its size varies at different spots:—thus the external orifice which is surrounded by the constrictor vaginæ muscle is the narrowest part; the middle portion is the largest; and the upper end is intermediate in dimensions between the other two.

Interior has columns and rugæ. Thickness.

After the vagina has been laid open by an incision along the upper wall, the position of the uterus in that wall, instead of the extremity of the passage, may be remarked; and the tube may be seen to extend higher on the posterior than the anterior aspect of the cervix uteri. On the inner surface, towards the lower part, is a slight longitudinal ridge both in front and behind, named columns of the vagina. Before the tissue of the vagina has been distended, other transverse ridges or rugæ pass between the columns. The wall of the vagina is thicker anteriorly around the urethra than at any other part of the canal.

An erectile structure in the wall.

Structure. The vaginal wall is formed by a spongy erectile tissue, covered externally by a layer of unstriated muscle, and lined by mucous membrane. At its lower end the tube is surrounded by a band of the fibres of the sphincter vaginæ muscle (p. 434).

Erectile tissue forms semi-bulbs:

The *erectile* tissue is more abundant at the ends than the middle of the vagina, and is greatest in quantity below where it gives increased thickness to the wall. Two masses, one on each side of

the opening of the vagina, have been described as the *semi-bulbs* by Taylor (*bulbi vestibuli*, Kobelt, fig. 184, *a*). These are elongated bundles of plexiform veins, enclosed in fibrous membrane ; they are about an inch in length from above down, and are situate one on each side of the vestibule, where they are covered on the outer side by the constrictor vaginæ (A). At the upper end each is pointed, and communicates with the vessels of the clitoris : and at the lower rounded extremity it joins the venous plexus of the vagina. connections ;

These bodies would answer to the divided bulb of the corpus spongiosum urethræ in the male, each lateral half being thrust aside they correspond with the bulb of the male.

Fig. 184.*

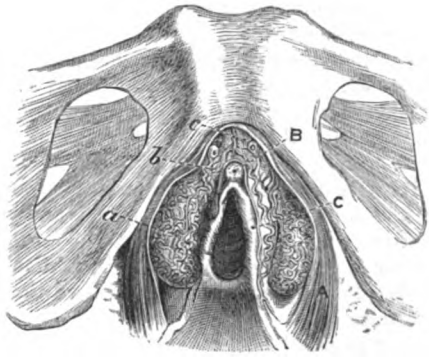

n the female towards the crus clitoridis by the large aperture of the vagina.

The *muscular* layer is outside the erectile structure and consists of longitudinal fibres. Some reach all along the vagina ; others, and these are the strongest, only as far upwards as the recto-vesical fascia, to which they are attached on each side. Above they end in the superficial layer of the uterus, and in the subperitoneal fibrous tissue ; and below in the subdermic tissue. Muscular stratum.

The *mucous membrane* is continued through the lower aperture to join the integument on the labia majora, and through the os uteri, at the opposite end, to the interior of the uterus. Many muciparous glands and follices open on the surface, but these are in greatest abundance at the upper part. Conical and filiform papillæ exist on the membrane ; and a laminar *epithelium* gives a covering to it. Mucous membrane of the vagina.

Bloodvessels and nerves. The *arteries* are derived from the vaginal, uterine, and vesical branches of the internal iliac (p. 563). The *veins* form a plexus around the vagina, as well as in the genital organs, and open into the internal iliac vein. For a description of the *nerves*, see page 568. Arteries. Veins are plexiform. Nerves.

* Venous plexuses of the genital organs, and opening of the vagina (Kobelt). A. Sphincter vaginæ muscle. B. Clitoris. C. Nymphæ. *a*. Semi-bulbs or bulbi vestibuli. *b*. Venous plexus continuous with veins of the clitoris (pars intermedia, Kobelt). *c*. Dorsal vein of the clitoris.

Lymphatics. The *lymphatics* accompany the bloodvessels to the glands by the side of the internal iliac artery.

Two glands analogous to Cowper's. *Glands of Bartholin.* Outside the vagina, near the lower end, are two small yellowish glandular bodies, one on each side, which represent Cowper's glands in the male. Each is about as large as a small bean ; and its duct is directed forwards to open on the inner aspect of the nympha of the same side. The duct resembles that of Cowper's gland in its structure (p. 430).

THE UTERUS.

Uterus. The uterus or womb is formed chiefly of unstriated muscular fibres. Its office is to receive the ovum, and to retain for a fixed period the developing fetus.

Form ; This viscus in the virgin state is somewhat pear-shaped, the body being flattened (fig. 185), and possesses inferiorly a rounded narrow neck.

dimensions. Before impregnation the uterus measures about three inches in length, two in breadth at the upper part, and an inch in greatest thickness. Its weight varies from an ounce to an ounce and a half. But after gestation its size and volume exceed always the measurements here given.

Upper end. The *upper* end is convex, and is covered by peritoneum : the term *fundus* is applied to the part of the organ above the attachment of the Fallopian tubes (*e*).

The lower end is small ; has an opening. The *lower* end is small and rounded, and in it is a transverse aperture of communication between the uterus and the vagina, named *os uteri* (*os tincæ*) : its margins or lips (labia) are smooth, and anterior and posterior in situation, but the hinder one is the longest. Towards the lower part the uterus is constricted, and this

Neck. diminished portion is called the neck (*b*) of the uterus (*cervix uteri*) ; it is surrounded by the vagina, and is covered by this tube to a greater extent behind than in front. The neck is about half an inch in length, and gradually tapers towards the extremity.

Body : The *body* (*a*) of the uterus is more convex posteriorly than anteriorly, and decreases in size down to the neck. It is covered on both aspects by the peritoneum, except inferiorly in front (about half an

sides and attached parts. inch), where it is connected to the bladder. To each side, which is straight, the parts contained in the broad fold of the peritoneum are attached (fig. 173) :—viz., the Fallopian tube at the top (M) ; the round ligament (N), rather below and before it ; and the ovary (L), and its ligament below and behind the others.

Open the uterus. *Dissection.* To examine the interior of the uterus, a cut is to be made along the anterior wall from the fundus to the os uteri ; and then some of the thick wall is to be removed on each side of the middle line to show the contained cavity.

Its thickness. The *thickness* of the uterine wall is greatest opposite the middle of the body. It is greater at the centre than at the extremities of the fundus (fig. 185), the wall becoming thinner towards the attachment of the Fallopian tubes.

Interior of the uterus (fig. 185). Within the uterus is a small space, which is divided artificially into two—that of the body, and that of the neck. In the interior

The space occupying the body of the viscus (*c*) is triangular in form, and is larger than the other. Its base is at the fundus, where it is convex towards the cavity, and the angles are prolonged towards the Fallopian tubes. The apex is directed downwards, and joins the cavity in the cervix by a narrowed circular part, *isthmus*, which may be narrower than the opening of the uterus into the vagina. is a triangular space in the body, which is narrowed below;

The space within the neck (*d*) terminates inferiorly at the os uteri, and is continuous above with the cavity within the body. It is larger at the middle than at either end, being spindle-shaped, and a spindle-shaped space in the neck.

Fig. 185.*

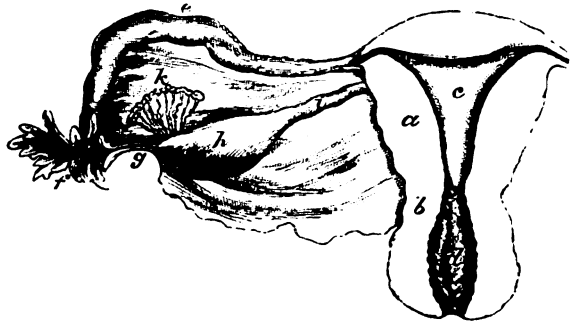

and is somewhat flattened like the cavity of the body. Along both the anterior and the posterior wall is a longitudinal ridge; and other ridges (*rugæ*) are directed obliquely from these on each side: this appearance has been named *arbor vitæ uterinus*. In the intervals between the rugæ are mucous follicles, which sometimes become distended with fluid, and give rise to rounded clear sacs. In the neck are ridges of the arbor vitæ.

STRUCTURE. The dense wall of the uterus is composed of layers of unstriated muscular fibre, intermixed with areolar and elastic tissues, and large bloodvessels. On the exterior is the peritoneum; and lining the interior is a thin mucous membrane. Uterus is a muscular organ.

The *muscular fibres* can be demonstrated at the full period of gestation to form three strata in the wall of the uterus, viz., external, internal, and middle:— There are three strata:

The external layer contains fibres which are mostly transverse; but at the fundus and sides they are oblique, and are more marked than along the middle of the organ. At the sides the fibres converge towards the broad ligament; some are inserted into the sub- external,

* Interior of the uterus, with a posterior view of the broad ligament and the uterine appendages. *a*. Body, and *b*, neck of the uterus. *c*. Cavity of the body, and *d*, of the neck. *e*. Fallopian tube, and *f*, its trumpet-shaped end. *g*. The fimbria attached to the ovary. *h*. Ovary, and *i*, ligament of the ovary. *k*. Parovarium.

peritoneal fibrous tissue ; and others are continued into the Fallopian tube, the round ligament, and the ligament of the ovary.

internal, The internal fibres describe circles around the openings of the Fallopian tubes, and spread from these apertures till they meet at the middle line. At the neck of the uterus they are arranged in a transverse direction.

and middle. The middle or intervening set of fibres are more indistinct than the others, and have a less determinate direction.

Mucous lining is The *mucous* lining of the uterus is continued into the vagina at one end, and into the Fallopian tubes at the other.

In the body of the uterus it is of a reddish-white colour, and is thin, smooth, and adherent, but without papillæ. Like the mucous

covered with glands. membrane of the intestine, it possesses tubular *glands*, which may be either straight and simple, or twisted and branched ; they are lined by ciliated epithelium, and their minute apertures are scattered over the surface.

Follicles in the neck. In the cervix uteri, between the rugæ, mucous *follicles* and glands are collected, and near the outer opening are papillæ.

Epithelium. The *epithelial* covering of the mucous membrane consists of a single layer of cells, which are columnar and ciliated throughout the cavity and neck of the uterus.

Vessels are large. The *bloodvessels* of the uterus are large and tortuous, and occupy canals in the uterine substance, in which they communicate freely

Arteries ; together. The *arteries* are furnished from the uterine and ovarian branches (p. 564).

veins ; The *veins* correspond with the arteries ; they are large in size, and form plexuses in the uterus (p. 565).

nerves. The *nerves* are derived from the sympathetic (p. 568), and are very small in proportion to the size of the uterus : in the cervix they are traced to the papillæ.

Lymphatics, two sets ; *Lymphatics.* One set accompanies the uterine vessels to the glands on the iliac artery. Another set issues from the fundus, enters the

the ending. broad ligament, and accompanies the ovarian artery to the glands on the aorta : the last are joined by lymphatics of the ovary and Fallopian tube.

Round ligament ends in groin ; *Round ligament of the uterus* (fig. 173, N). This firm cord sup-

attachment to uterus ; ports the uterus, and is contained partly in the broad ligament, and partly in the inguinal canal. It is about five inches in length, and is attached to the upper end of the uterus close below, and anterior to the Fallopian tube. A process of the peritoneum accompanies it in the inguinal canal, and remains pervious sometimes for a short distance.

how formed. The ligament is composed of unstriated muscular fibres, derived from the uterus, together with vessels and areolar tissue.

OVARIES AND FALLOPIAN TUBES.

Ovary : position, OVARY (fig. 185). The ovaries are two bodies, corresponding with the testes of the male. They are contained in the broad ligaments of the uterus, one in each.

Each ovary is of an elongated form, and somewhat flattened from side to side. It is of a whitish colour, with either a smooth or a scarred surface. Its volume is variable ; but in the virgin state it is about one inch and a half in length, half that size in width, and a third of an inch in thickness. Its weight varies from one to two drachms. form and colour, dimensions and weight.

The ovary is placed at the back of the broad ligament, and is attached to that membrane by its anterior margin, where the vessels enter the stroma. Its outer end (*g*) is rounded, and is connected with one of the fimbriæ at the mouth of the Fallopian tube. The inner extremity is narrowed, and is fixed to the side of the uterus by a fibrous cord (*i*),—the ligament of the ovary, below the level of the Fallopian tube and round ligament. Connections.

Structure. The ovary consists of a stroma of areolar tissue containing small sacs named Graafian, and the whole is enclosed within a fibrous tunic. The peritoneum surrounds it except at the attached margin. Structure.

The *fibrous* coat is adherent to the contained stroma. Along the attached margin of the ovary is a slit (hilum), by which the vessels and nerves enter. Sometimes a yellow spot (corpus luteum), or some cicatrices, may be seen in this covering. A fibrous coat surrounds stroma.

Stroma (fig. 186). The substance of the ovary is spongy, vascular, and fibrous. At the centre the fibres radiate from the hilum towards the circumference. But at the exterior is a granular material (cortical layer) which contains very many small cells, about $\frac{1}{100}$th of an inch in size ;—the nascent Graafian vesicles. Stroma, fibrous and granular, with cells.

The *Graafian vesicles* or ovisacs (fig. 186) are round and transparent cells, scattered through the stroma of the ovary below the cortical layer. During the child-bearing period some are larger than the rest (*a*) ; and of this larger set ten to thirty, or more, may be counted at the same time, which vary in size from a pin's head to a pea. The largest are situate at the circumference of the organ, and sometimes they may be seen projecting through the fibrous coat. Graafian vesicles,

Fig. 186.*

size and number.

Each consists of a transparent coat with a fluid inside. The coat of the vesicle named *ovi-capsule* (tunica fibrosa), is formed of fine areolar tissue, and is united to the stroma of the ovary by bloodvessels, which ramify in the wall. Lining it is a layer of nucleated granular cells—the *membrana granulosa*, which is thickened at one spot, and surrounds the ovum as the *discus proligerus* (Von Baer), fixing it to the wall. The fluid in the interior is transparent and albumi- coat ; contents

* Ovary during the child-bearing period laid open. *a*. Graafian vesicles in different stages of growth. *b*. Plicated body remaining after the escape of the ovum (Farre).

nous; it contains the minute ovum, together with molecular granules.

Shedding of an ovum; and corpus luteum.

When the Graafian vesicle is matured it bursts on the surface of the ovary, and the contained ovum escapes into the Fallopian tube. After the shedding of the ovum the ruptured vesicle gives origin to a yellow substance, *corpus luteum*, which finally changes into a cicatrix (*b*).

Artery; veins; nerves.

Bloodvessels and nerves. The ovarian *artery* pierces the ovary at the anterior or attached border, and its branches run in zigzag lines through the stroma, to which and the Graafian vesicles they are distributed. The *veins* begin in the vesicles and the texture of the ovary, and after escaping from its substance, form a plexus (*pampiniform*) within the fold of the broad ligament. The *nerves* are derived from the sympathetic on the ovarian and uterine vessels.

Appendage to ovary: situation, form, structure,

Appendage to the ovary (fig. 185, *k* Parovarium, Organ of Rosenmüller). On holding up the broad ligament of the uterus to the light, a collection of small tortuous tubules will be seen between the ovary and the Fallopian tube. This is the remnant of the upper part of the Wolffian body of the fetus; it is about one inch broad, with its base to the Fallopian tube, and apex to the attached border of the ovary. The small tubes are from twelve to twenty in number; at the wider end they are joined more or less perfectly by a tube crossing the rest, which is prolonged sometimes a short way into the broad ligament. Each tube is a closed fibrous capsule with a clear fluid within, and a lining of epithelium.

Fallopian tubes.

FALLOPIAN TUBES (fig. 185, *e*). Two in number, one on each side, they convey the ova from the ovaries to the uterus, and correspond in their office with the vasa deferentia in the male.

Length, and form: it is dilated externally, and fimbriated:

Each is about four inches in length: cord-like at the inner end, where it is attached to the upper part of the uterus, it increases in size towards the outer end, and terminates in a wide extremity (*f*), like the mouth of a trumpet. This dilated end is fringed, and the pieces are called *fimbriæ*. When the fimbriated end is floated out in water, one of the processes (*g*) may be seen to be connected with the outer end of the ovary. In the centre of the fimbriæ is a groove leading to the orifice of the Fallopian tube.

Size of the tube is least at the ends.

On opening the tube with care, the size of the contained space, and its small aperture into the uterus can be observed. Its canal varies in size at different spots:—the narrowest part is at the orifice into the uterus (ostium uterinum), where it scarcely gives passage to a fine bristle; towards the outer end it increases a little, but it is rather diminished in diameter at the outer aperture (ostium abdominale).

A muscular structure:

Structure. This excretory tube has the same structure as the uterus with which it is connected, viz., a muscular layer covered externally by peritoneum, and lined by mucous membrane.

fibres prolonged from uterus.

The *muscular* coat is formed of an external or longitudinal, and an internal or circular layer; both these are continuous with similar strata in the wall of the uterus.

Mucous coat

The *mucous membrane* forms some longitudinal folds, particularly

at the outer end. At the inner extremity of the canal it is continued into the mucous lining of the uterus, but at the outer end it joins the peritoneum. A columnar and ciliated *epithelium* covers the surface, as in the uterus, and is said by Henle to be detected on the outer surface of the fimbriæ. Is continuous with peritoneum.

The *bloodvessels* and *nerves* are furnished from those supplied to the ovary and uterus. Vessels.

THE BLADDER, URETHRA, AND RECTUM.

BLADDER. The peculiarities in the form and size of the female bladder have been detailed in the description of the connections of the viscera of the female pelvis (p. 560). For a notice of its structure, the anatomy of the male bladder is to be referred to (p. 573). Anatomy of bladder.

Dissection. To prepare the bladder, distend it with air, and remove the peritoneal covering and the loose tissue from the muscular fibres. Preparation of it,

After the external anatomy of the bladder and urethra has been learnt, they are to be slit open along the upper part. open it.

URETHRA. The length and the connections of the excretory tube are given in page 560. Length Urethra.

The average diameter of the urethra is rather more than a quarter of an inch, and the canal is enlarged and funnel-shaped towards the neck of the bladder: near the external aperture is a hollow in the floor. In consequence of not being surrounded by resistant structures, the female urethra is much more dilatable than the corresponding passage in the male. Size; it can be much dilated.

Structure. Like the urethra of the male, it consists of a mucous coat, which is enveloped by a plexus of bloodvessels, and by muscular fibre. Tube like that in the male.

The *muscular* layer extends the whole length of the urethra. Its fibres are circular, corresponding with those in the prostatic enlargement of the other sex, and continuous behind with the middle layer of the bladder. In the perinæal ligament this stratum is covered by the constrictor urethræ as in the male (p. 435). Muscular coat of circular fibres.

The *mucous* coat is pale except near the outer orifice. It is marked by longitudinal folds; and one of these, in the floor of the canal, resembles the median crest in the male urethra (p. 576). Around the outer orifice are some mucous *follicles;* and towards the inner end are tubular mucous *glands*, whose apertures are arranged in lines between the folds of the membrane. A laminar *epithelium* is spread over the surface, and beneath it are deeper conical cells as in the bladder. Mucous coat: a fold in the floor; follicles and glands, epithelium.

A *submucous* stratum of longitudinal elastic and muscular tissues lies close beneath the mucous membrane, as in the male. Submucous tissue.

Dissection. The rectum may be prepared for examination by distending it with tow, and by removing the peritoneal covering and the areolar tissue from its surface. Preparation of rectum.

RECTUM. The structure of the rectum is similar in the two sexes; and the student may use the description in the Section on the viscera of the male pelvis (p. 572). Rectum like that of the male.

SECTION VII.

INTERNAL MUSCLES AND LIGAMENTS OF THE PELVIS.

Two muscles.

Two muscles, the pyriformis and obturator internus, have their origin within the cavity of the pelvis.

Define the muscles

Dissection. Take away any fascia or areolar tissue which may remain on the muscles; and define their exit from the pelvis,—the pyriformis passing through the great sacro-sciatic notch, and the obturator through the small notch of the same name. On the right side the dissector may look to the attachment of the levator ani muscle to the pubic part of the hip-bone.

and the levator ani.

Pyriformis.

The PYRIFORMIS MUSCLE is directed outwards through the great sacro-sciatic notch to the great trochanter of the femur. The muscle has received its name from its form.

Origin in the pelvis.

In the pelvis the pyriformis *arises* by three slips from the second, third, and fourth pieces of the sacrum, between the anterior apertures, and from the surface of the bone external to those holes; as it passes from the pelvis, it takes origin also from the surface of the hip-bone forming the upper boundary of the large sacro-sciatic notch, and from the great sacro-sciatic ligament. From this origin

Insertion.

the fibres converge to the tendon of *insertion* into the trochanter. (Dissection of the Buttock, p. 647.)

Its connections with parts around.

The anterior surface is in contact with the sacral plexus, with the sciatic and pudic branches of the internal iliac vessels, and with the rectum on the left side. The opposite surface rests on the sacrum, and is covered by the great gluteal muscle outside the pelvis. The upper border is near the hip-bone, the gluteal vessels and the superior gluteal nerve being between; and the lower border is contiguous to the coccygeus muscle, the sacral plexus, and the sciatic and pudic vessels intervening.

Use as an external rotator of hip joint.

Action. The pyriformis belongs to the group of external rotators of the hip-joint; and its use will be given with the description of the rest of the muscle in the dissection of the Buttock (p. 647).

Obturator muscle

The OBTURATOR INTERNUS MUSCLE has its origin in the pelvis, and insertion at the great trochanter of the femur, like the preceding;

is bent over pelvis.

but the part outside is almost parallel in direction with that inside the pelvis.

Origin in the pelvis,

The muscle *arises* by a broad fleshy attachment from the obturator membrane, except a small part behind; from the pelvic fascia covering its surface; slightly from the bone anterior to the thyroid hole, but from all the smooth inclined surface of the pelvis behind and above that aperture, though opposite the small sacro-sciatic foramen a thin layer of fat separates the fleshy fibres from the bone.

arching of its tendons over the hip bone.

The fibres are directed backwards and somewhat downwards, and end in three or four tendinous pieces, which turn over the sharp edge of the hip-bone corresponding with the small sacro-sciatic notch. Outside the pelvis the tendons blend into one, which is

Insertion.

inserted into the great trochanter (p. 647).

The muscle is in contact by one surface with the wall of the pelvis and the obturator membrane ; by the other surface with the pelvic fascia, and towards its lower border with the pudic vessels and nerve. Part of muscle is in pelvic cavity.

Action. The muscle draws the trochanter towards the back of the hip-bone over which it bends, and rotates out the hip-joint. For further notice of its use, see p. 648. Use as external rotator.

Coccygeus Muscle. The position and the connections of this muscle may be studied with advantage in the interior of the pelvis. The muscle is described at p. 547. Coccygeus muscle.

LIGAMENTS OF THE PELVIS.

The following are the articulations between the bones of the pelvis :—The several pieces of the sacrum and coccyx are united with one another. The sacrum is joined at its base to the last lumbar vertebra, at its apex to the coccyx, and laterally to the two innominate bones. And the innominate bones are connected together in front, as well as to the sacrum and the spinal column posteriorly. Outline of the articulations.

Union of Pieces of Sacrum and Coccyx. Whilst the pieces of the sacrum and coccyx remain moveable they are articulated as in the other vertebræ by an anterior and posterior common ligament, with a disc of intervertebral substance for the bodies ; and by other ligaments for the neural arch and processes (p. 372). Ligaments of pieces, separate,

After the sacral vertebræ have coalesced, only rudiments of the ligaments of the bodies are to be recognised ; but when the pieces of the coccyx unite by bone, those ligaments disappear in the adult male. and joined.

Sacro-vertebral Articulation. The base of the sacrum is articulated with the last lumbar vertebra by ligaments similar to those uniting one vertebra to another (p. 373) ; and by one special ligament—the sacro-vertebral. Sacrum with last vertebra.

Dissection. For the best manner of bringing these different ligaments into view, the dissector may consult the directions given for the dissection of the ligaments of the vertebræ (p. 372). Dissection.

The *common ligaments* for the bodies of the two bones are an anterior and a posterior, with an intervening fibro-cartilaginous substance. Between the neural arches lie the ligamenta subflava ; and between the spines the supra and interspinous bands are situate. The articular processes are united by capsular ligaments with synovial membranes. By ligaments as in the vertebræ.

The *sacro-vertebral* ligament is a rather strong bundle of fibres, which reaches from the under surface of the tip of the transverse process of the last lumbar vertebra to the lateral mass at the base of the sacrum. Widening as it descends, the ligament joins the fibres in front of the articulation between the sacrum and the innominate bone. and by special band, sacro-vertebral.

Sacro-coccygeal Articulation. The sacrum and coccyx are united at the centre by a fibro-cartilage, and by an anterior and posterior Union of sacrum and coccyx.

common ligament. And there is a separate articulation for the cornua of the bones.

Dissection. *Dissection.* Little dissection is needed for these ligaments. When the areolar tissue has been removed altogether from the bones, the ligaments will be apparent.

An anterior and a posterior ligament, The *anterior ligament* (sacro-coccygeal) consists of a few fibres that pass between the bones in front of the fibro-cartilage.

The *posterior ligament* is wide at its attachment to the last piece of the sacrum, but narrows as it descends to be inserted into the coccyx.

with a fibro-cartilage. The *fibro-cartilage* resembles that between the bodies of the other vertebræ, and is attached to the surfaces of the bones.

Union of the cornua. *Articulation of the cornua.* The cornua of the first piece of the coccyx are united with the cornua of the last sacral vertebra by ligamentous bands, and not by joints as in the articular processes of the other vertebræ.

Motion. *Movement.* Whilst the coccyx remains unossified to the sacrum, a slight antero-posterior movement will take place between them.

Union between the sacrum and hip bone. SACRO-ILIAC ARTICULATION. The irregular surfaces by which the sacrum and the innominate bone articulate, are united by cartilage (synchondrosis), and are maintained in contact by anterior and posterior sacro-iliac ligaments. Inferiorly the bones are further connected, without being in contact, by the strong sacro-sciatic ligaments.

To dissect the ligaments. *Dissection.* To see the posterior ligaments, the mass of muscle at the back of the sacrum is to be removed on the side on which the innominate bone remains. The thin anterior bands will be visible on the removal of some areolar tissue. The small sacro-sciatic ligament will be brought into view by removing the coccygeus ; and the large ligament is dissected with the lower limb.

Anterior ligament. The *anterior sacro-iliac* ligament consists of a few thin scattered fibres between the bones, near their articular surfaces.

Posterior ligaments ; The *posterior ligaments* (sacro-iliac) are much stronger than the anterior, and the fibres are collected into bundles : these ligaments pass from the rough inner surface, at the hinder end of the innominate bone, to the first two pieces of the sacrum. One bundle, one more distinct, the oblique. which is distinct from the others, and more superficial, is named the *oblique* or *long posterior* ligament ; it is attached to the posterior upper iliac spinous process, and descends almost vertically to the third piece of the sacrum.

Articular cartilage. *Articular cartilage.* Between the irregular surfaces of the bones is a thin uneven layer of cartilage (fig. 187, *a*). It fits into the inequalities of the osseous surfaces, uniting them very firmly together. On separating the bones after the other ligaments are examined, the cartilage may be detached with a knife.

Motion is very slight, *Movement.* There is scarcely any appreciable motion in the sacro-iliac articulation, even when the hip-bone is seized by the hand, and pulled forcibly in different directions. The articulation seems as security required ; designed for security and little movement, inasmuch as the surfaces are not in contact, are very irregular, and have a firm and in-

extensible piece of cartilage interposed between them. In some instances, and especially during pregnancy, there is a greater degree of motion perceptible. sometimes more.

Two *sacro-sciatic ligaments* pass from the side of the sacrum and coccyx to the hinder border of the os innominatum, across the space Sacro-sciatic ligaments are two;

Fig. 187.*

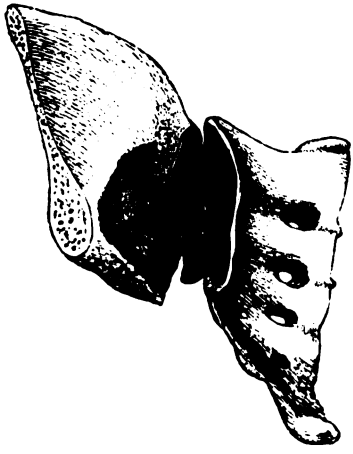

Fig. 188.†

between those bones at the back of the pelvis: they are named large and small.

The *large* ligament (fig. 188, *a*) reaches from the back of the hip bone, and the side of the sacrum and coccyx to the ischial tuberosity. As this may have been cut in the examination of the gluteal region, no further notice is given here; but if it remains entire, see p. 650 for its description. Large.

The *small* ligament (fig. 188, *b*) is attached internally by a wide piece to the border of the sacrum and coccyx, where it is united with the origin of the preceding band. The fibres are directed outwards, and are inserted as a narrow band into the ischial spine of the hip bone. Its pelvic surface is covered by the coccygeus muscle; and by the opposite surface it is in contact with the great sacro-sciatic ligament. Above it is the large sacro-sciatic foramen; and below it is the small foramen of the same name, which is bounded by the two ligaments. Small; attachments and connections.

By their position these ligaments convert into two foramina (sacro-sciatic), the large sacro-sciatic excavation in the dried bones: the openings, and the things they give passage to, are described with the Buttock, p. 650. Apertures formed by them.

* This figure shows the irregular piece of cartilage (*a*) in the sacro-iliac articulation.

† Sacro-sciatic ligaments. *a*. Large or posterior ligament. *b*. Small or anterior ligament.

Special ligaments of hip bones.

LIGAMENTS OF THE INNOMINATE BONES (fig. 189). The innominate bones are united in front, at the pubic symphysis, by an interposed piece of cartilage and special ligaments; and behind, each is connected with the transverse process of the last lumbar vertebra by a separate band (ilio-lumbar). In the centre of the bone is a membranous structure closing the thyroid aperture.

Ilio-lumbar

The *ilio-lumbar* or *ilio-vertebral ligament* is triangular in form, and is divided into fasciculi. Internally it is attached to the tip of the transverse process of the last lumbar vertebra; externally the

Fig. 189.*

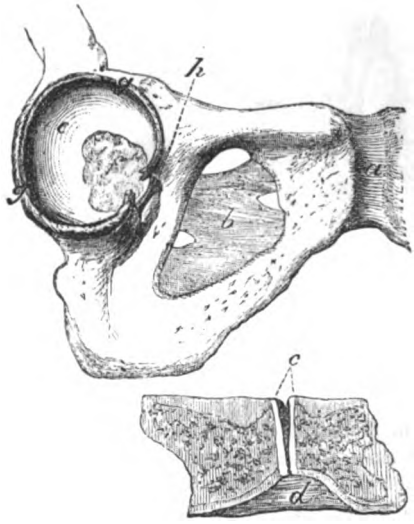

fixes the bone behind.

fibres spread out, and are inserted into the iliac-crest for about an inch, opposite the posterior part of the iliac fossa. To the upper border of the ligament the fascia lumborum is attached: its posterior surface is covered by the quadratus lumborum, and its anterior by the iliacus muscle.

Obturator membrane closes an aperture in front.

The *thin obturator membrane* (fig. 189, *b*) closes almost entirely the thyroid foramen, and is composed of fibres crossing in different directions. It is attached to the bony margin of the foramen, except above where the obturator vessels pass through; and towards the lower part of the aperture it is connected to the pelvic aspect of the hip-bone. The surfaces of the ligament give attachment to the

* Ligaments of the symphysis pubis, thyroid hole, and acetabulum. *a*. Anterior ligament of the symphysis; *d*, inferior, and *c*, cartilage of the symphysis, with a slit in the middle. *b*. Obturator membrane. *e*. Surface of the acetabulum covered with cartilage. *f*. Fatty substance in the acetabulum. *g*. Cotyloid ligament, which is cut where it forms part of the transverse band over the notch. *h*. Deep part of the ligament over the cotyloid notch.

obturator muscles. Branches of the obturator vessels and nerve perforate it.

PUBIC ARTICULATION (fig. 189, *a*) (symphysis pubis). The oval pubic surfaces of the hip bones are united by cartilage, and by fibres in front of, and above the bones: they are also connected by a strong subpubic ligament. Union at the pubes.

The *anterior pubic ligament* (fig. 189, *a*) is very strong and is formed of different layers of fibres. The superficial are oblique, and cross one another, joining with the aponeurosis of the external oblique muscle of the abdomen; but the deeper fibres are transverse between the surfaces of the bones. Cartilage cells are mixed with some of the deepest fibres. Anterior band.

There is not any strong posterior band; but the periosteum is thickened by a few scattered fibres, which are in contact with the articular cartilage. Few fibres behind.

The *superior ligamentous* fibres fill the interval between the bones above the cartilage. Upper band.

The *subpubic ligament* (fig. 189, *d*, ligam. arcuatum) is a strong triangularly-shaped band below the symphysis, and occupies the upper part of the pubic arch. The apex of the ligament touches the articular cartilage, and the base, contained within the triangular perinæal ligament, is turned towards the membranous portion of the urethra. Subpubic ligament.

Dissection. The cartilage will be best seen by a transverse section of the pubes, which will show the disposition of the anterior ligament of the articulation, and the thickness of the cartilage, with its toothed mode of insertion into the bone; but when another opportunity offers, a vertical section may be made. Cartilage, how seen.

Cartilage (fig. 189, *c*). The cartilage is firmly fixed to the ridged bony surfaces in the symphysis: it is wider above than below, and is generally as thick again before as behind. Variations in its size depend on the shape of the bones. Disposition in the symphysis.

Towards the posterior part of the cartilage there is a narrow fissure with uneven walls; and a fibrous structure with large interspersed compound cells is to be recognised in the wall. It extends usually the whole depth of the cartilage and through a half or a third of the thickness: it is said to increase in pregnancy. In some bodies it reaches through the cartilage so as to divide this into two collateral pieces. Hollow in it: variations in size.

Movement. As the bones are not in contact in the pubic symphysis, but are united by an intermediate cartilage, the motion is usually very slight. The kind of movement of the hip bone is inward and outward, so as to increase or diminish the pelvic cavity. Motion small; hip-bone moved in and out:

When the pubic cartilage is divided into two by a larger central space than usual, greater freedom of motion is present in the symphysis; and in pregnancy the looseness of the innominate bone is sometimes so great as to interfere seriously with locomotion. when greater, and in pregnancy.

TABLE OF THE ARTERIES OF THE ABDOMEN.

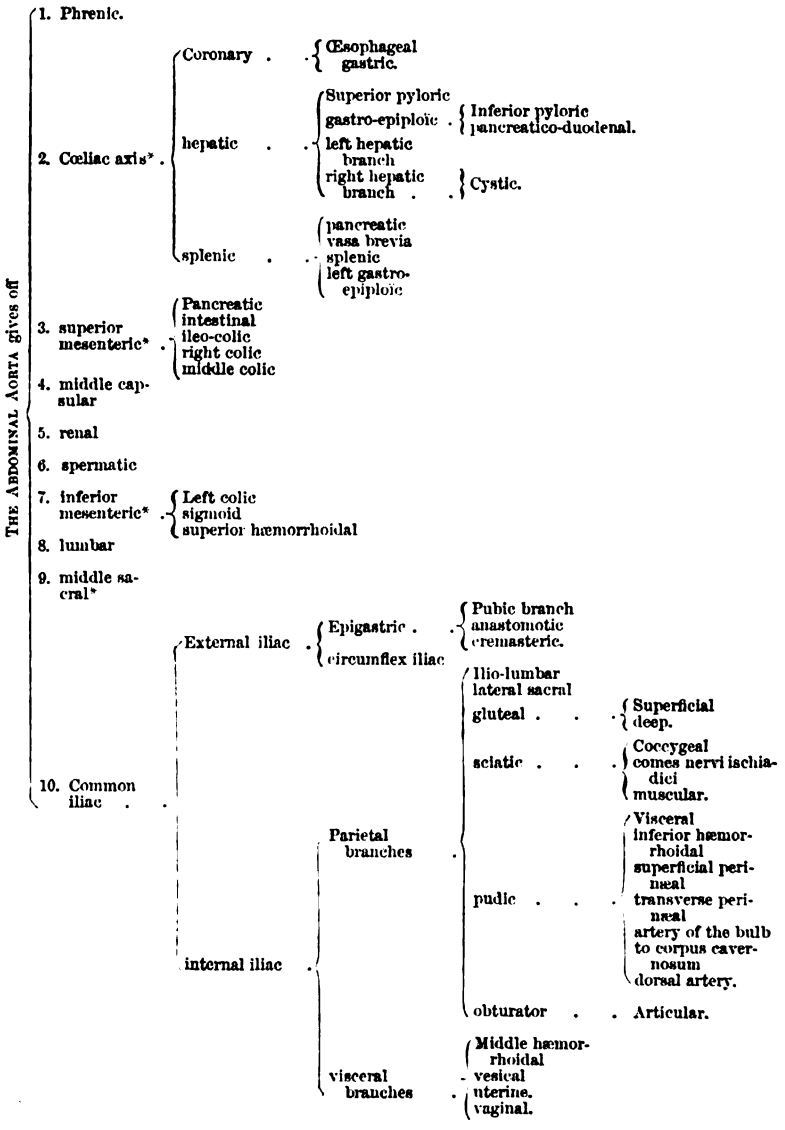

* The branches marked with an asterisk are single.

TABLE OF THE VEINS OF THE ABDOMEN.

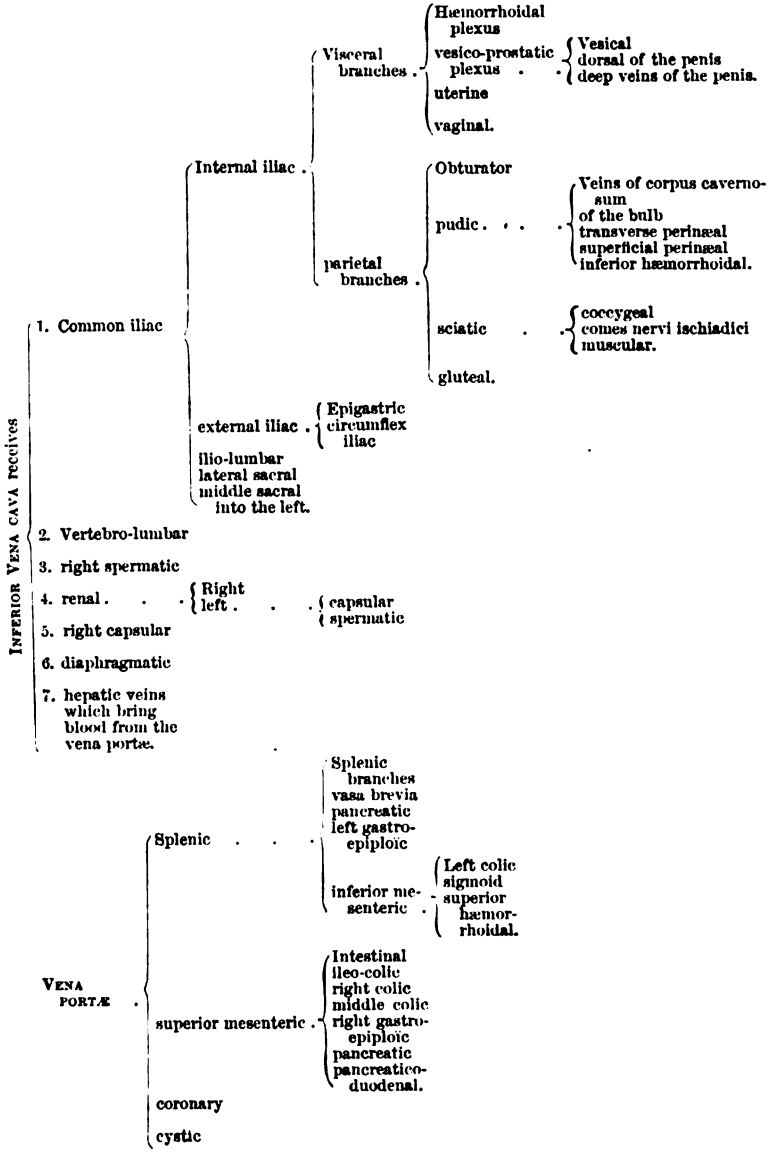

TABLE OF THE SPINAL NERVES IN THE ABDOMEN.

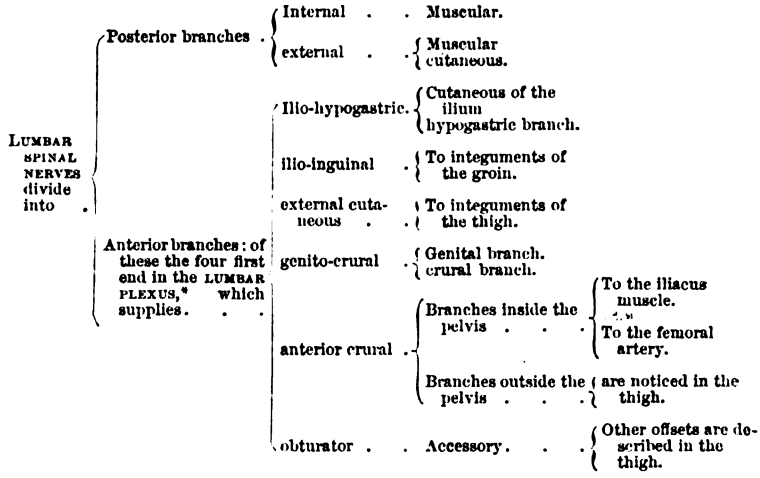
LUMBAR SPINAL NERVES divide into
Posterior branches
Internal . . Muscular.
external . . Muscular
cutaneous.
Anterior branches: of these the four first end in the LUMBAR PLEXUS,* which supplies . .
Ilio-hypogastric.
Cutaneous of the ilium
hypogastric branch.
ilio-inguinal
To integuments of the groin.
external cutaneous . .
To integuments of the thigh.
genito-crural
Genital branch.
crural branch.
anterior crural
Branches inside the pelvis . . .
To the iliacus muscle.
To the femoral artery.
Branches outside the pelvis . .
are noticed in the thigh.
obturator . . Accessory. . .
Other offsets are described in the thigh.

* The lumbo-sacral gives off the superior gluteal nerve.

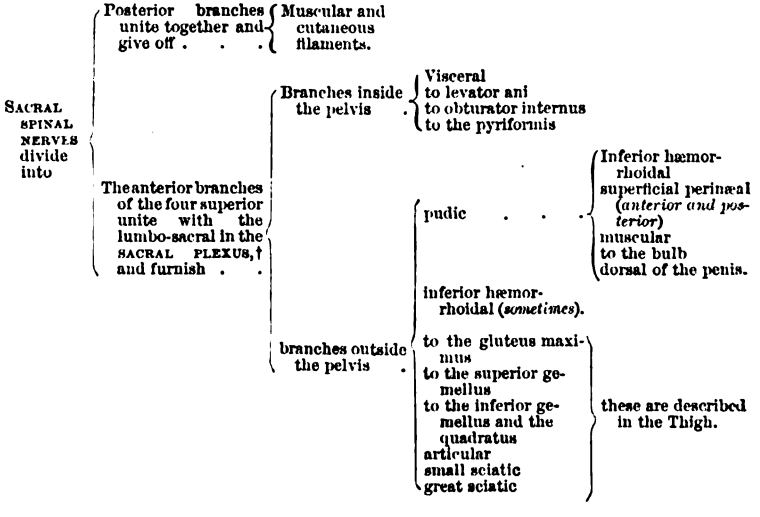
SACRAL SPINAL NERVES divide into
Posterior branches unite together and give off . . .
Muscular and cutaneous filaments.
The anterior branches of the four superior unite with the lumbo-sacral in the SACRAL PLEXUS,† and furnish . .
Branches inside the pelvis
Visceral
to levator ani
to obturator internus
to the pyriformis
pudic . . .
Inferior hæmorrhoidal
superficial perinæal (anterior and posterior)
muscular
to the bulb
dorsal of the penis.
inferior hæmorrhoidal (sometimes).
branches outside the pelvis
to the gluteus maximus
to the superior gemellus
to the inferior gemellus and the quadratus
articular
small sciatic
great sciatic
these are described in the Thigh.

† The other sacral nerves are described at p. 566.

TABLE OF THE SYMPATHETIC NERVE OF THE ABDOMEN.

Solar Plexus* or pre-vertebral centre of the abdomen, furnishes the following plexuses:

- Diaphragmatic
- cœliac
  - Coronary plexus
  - hepatic
    - Pyloric
    - right gastro epiploïc
    - pancreatico-duodenal
    - cystic.
  - splenic
    - Left gastro-epiploïc
    - pancreatic.
- superior mesenteric — Offsets to small and large intestine.
- suprarenal
- renal — Spermatic plexus, filaments to the.
- aortic — Hypogastric.
- spermatic
- inferior mesenteric
  - Offsets to the large intestine
  - Superior hæmorrhoidal.

* This receives
- Great splanchnic nerves.
- part of small splanchnic.
- offset of pneumo-gastric.

Hypogastric Plexus† ends in the pelvic plexus on each side, which gives the following plexuses

- inferior hæmorrhoidal
- vesical
  - Prostatic
  - cavernous
  - deferential
  - to vesiculæ seminales.
- uterine
- vaginal.

Gangliated cord of the sympathetic in the abdomen supplies

- External branches — To the lumbar and sacral spinal nerves.
- internal
  - To aortic plexus
  - to hypogastric plexus
  - to join round middle sacral artery
  - between the cords on the coccyx, in the *ganglion impar*.

† This is joined above by
- The aortic plexus
- filaments from the lumbar ganglia.

PNEUMO-GASTRIC NERVE IN THE ABDOMEN.

Pneumo-gastric

- Right
  - Coronary branches to the back of the stomach
  - filaments to join the cœliac and splenic plexuses.
- left
  - Coronary branches to the front of the stomach,
  - and to the hepatic plexus.

CHAPTER IX.

DISSECTION OF THE LOWER LIMB.

SECTION I.

THE FRONT OF THE THIGH.

Directions.

ALL the parts described in Section I. (p. 637) are to be examined before the time for turning the body arrives.

Position of the body.

Position. During the dissection of the front of the thigh the body lies on the back, with the buttocks resting on the edge of the table, and with a block of suitable size beneath the loins. The lower limb should be supported in a half-bent position by a stool beneath the foot, and should be rotated outwards to make evident a hollow at the top of the thigh.

Objects on the surface.

Surface marking. Before any of the integument is removed from the limb, the student is to observe the chief eminences and hollows on the surface of the thigh.

Prominences limiting the thigh above.

The limit between the thigh and abdomen is marked, in front, by the firm band of Poupart's ligament reaching from the crest of the hip bone to the pubes. On the outer side, the separation is indicated by the convexity of the iliac crest of the hip bone, which subsides behind in the sacrum and coccyx. On the inner side is the projection of the pubes, from which a line of bone (pubic arch) may be traced backwards along the inner and upper parts of the limb to the ischial tuberosity.

Hollow of Scarpa's space.

On the anterior aspect of the thigh, and close to Poupart's ligament, is a slight hollow, corresponding with the triangular space of Scarpa, in which the larger vessels of the limb are contained; and extending thence obliquely towards the inner side of the limb, is a slight depression marking the situation of the femoral artery beneath.

Groove over femoral artery.

The position of the arterial trunk may be ascertained by a line from the centre of the interval between the symphysis pubis and the crest of the hip bone, to the inner condyle of the femur.

Position of great trochanter.

At the outer side of the thigh, about four inches below and behind the anterior part of the iliac crest, the well-marked projection of the great trochanter of the femur will be recognised. In a

Head of the femur.

thin body the head of the femur may be felt by rotating the limb inwards and outwards, whilst the thumb of one hand is placed in the hollow below Poupart's ligament, or the fingers behind the great trochanter.

At the knee the outline of the several bones entering into the formation of the joint may be traced with ease. In front of the joint, when it is half-bent, the rounded prominent patella may be perceived; this bone is firmly fixed whilst the limb is kept in the same position, but is moved with great freedom when the joint is extended, so as to relax the muscles inserted into it. On each side of the patella is the projection of the condyle of the femur, but that on the inner side is the largest. If the fingers are passed along the sides of the patella whilst the joint is half bent, they will be conducted to the tuberosities of the head of the tibia, and to a slight hollow between it and the femur.

Bony eminence of knee. Patella. Condyles of the femur. Tuberosities of the tibia.

Behind the joint is a slight depression over the situation of the ham or popliteal space; and on its sides are firm boundaries, which are formed by the tendons (hamstrings) of the flexor muscles of the leg.

The ham behind.

Dissection. With the position of the limb the same as before directed, the student begins the dissection with the examination of the subcutaneous fatty tissue with its nerves and vessels.

Dissection.

At first the integument is to be reflected only from the hollow on the front of the thigh close below Poupart's ligament. To raise the skin over it, an incision about four inches in length, and only skin deep, is to be made from the pubes along the inner border of the thigh. At the lower end of the first incision, another cut is to be directed outwards across the front of the limb to the outer aspect; and at the upper end the knife is to be carried along the line of Poupart's ligament as far as the crest of the hip bone. The piece of skin included by these incisions is to be raised and turned outwards, without taking with it the subcutaneous fat.

Take up skin at the top of the thigh.

The subcutaneous fatty tissue, or the *superficial fascia*, forms a general investment for the limb, and is constructed of a network of areolar tissue, with fat or adipose substance amongst the meshes. As a part of the common covering of the body, it is continuous with that of the neighbouring regions, consequently it may be followed inwards to the scrotum or the labium according to the sex, and upwards on the abdomen.

Superficial fascia, how formed.

Its thickness varies in different bodies, owing to the quantity of fat in it; and at the upper part of the thigh it is divisible into two strata (superficial and deep) by some cutaneous vessels and inguinal glands. The superficial of the two layers is apparent after the removal of the skin, but its connections will be made more evident by the following dissection.

Thickness varies; it is divided into two strata by vessels.

Dissection. To reflect the superficial stratum of the fascia, incisions similar to those in the skin are to be employed, though the transverse one is not to reach so low on the thigh by a couple of inches; and the separation from the subjacent structures is to be begun below, where the large saphenous vein, and a condensed or membranous appearance on the under surface, will mark the depth of the stratum. This layer of the fat may be thrown upwards readily by a few touches of the knife, along the middle line of the limb; but where vessels and glands are not found, viz., along the

To raise the superficial stratum.

outer and inner borders of the thigh, the separation of the superficial fascia into two layers cannot be easily made.

Subcutaneous layer

The *subcutaneous layer* of the fat decreases in thickness near Poupart's ligament, becoming more fibrous at the same spot; and

ununited with Poupart.

at its under aspect is a smooth and membranous surface. It conceals the superficial vessels and the inguinal glands, and is separated by these from Poupart's ligament.

Dissection:

Dissection (fig. 191). The inguinal glands and the superficial vessels are to be next laid bare by the removal of the surrounding fat; but the student is to be careful not to destroy the deeper, very thin layer of the superficial fascia, which is beneath them, and is visible chiefly on the inner side of the centre of the limb. Three

to see the superficial vessels,

sets of vessels are to be dissected out:—One set (artery and vein) is directed inwards to the pubes, and is named external pudic; another, superficial epigastric, ascends over Poupart's ligament; and the third, or the superficial circumflex iliac, appears at the outer border of the limb. The large vein in the middle line of the thigh to which the branches converge, is the internal saphenous.

lymphatics,

Some of the small lymphatic vessels may be traced from one inguinal gland to another.

and nerves.

A small nerve, the ilio-inguinal, is to be sought on the inner side of the saphenous vein, close to the pubes; and the branch of the genito-crural nerve, or an offset of it, may be found a little outside the vein.

The arteries from the femoral.

SUPERFICIAL VESSELS. The small cutaneous arteries at the top of the thigh are the first branches of the femoral trunk; they pierce the deep fascia (fascia lata), and are distributed to the integuments and the glands of the groin.

One external pudic artery;

The *external pudic* artery (*b* superior) crosses the spermatic cord in its course inwards, and ends in the integuments of the penis and scrotum, where it anastomoses with offsets of the internal pudic artery.

another beneath the fascia.

Another external pudic branch (inferior, p. 619) pierces the fascia lata at the inner border of the thigh, and ramifies also in the scrotum. In the female both branches supply the labium pudendi.

Superficial epigastric.

The *superficial epigastric* artery (*c*) passes over Poupart's ligament to the abdomen (p. 439), and communicates with branches of the deep epigastric artery.

Superficial circumflex iliac.

The *superficial circumflex iliac* artery (*d*) is the smallest of the three branches: appearing as two or more pieces on the outer border of the thigh near the iliac crest, it is distributed in the integuments: it supplies an offset with the external cutaneous nerve.

Veins join the saphenous.

A *vein* accompanies each artery, having the same name as its companion vessel, and ends in the upper part of the saphenous vein, with the exception of that with the inferior pudic artery: these veins will be noticed subsequently (p. 608).

Inguinal glands; two sets,

The *superficial inguinal glands* (*e*) are arranged in two lines. One set lies across the thigh, near Poupart's ligament; and the other is situate along the side of the saphenous vein. In the lower or femoral group the glands are larger than in the upper, and the

lymphatic vessels from the surface of the lower limb enter them. The upper or abdominal group is joined by the lymphatics of the penis, by those of the surface of the abdomen, and by those of the buttock. The glands vary much in number and size ; and not unfrequently some of the longitudinal set by the side of the vein are blended together.

which receive different lymphatics.

Dissection. The deeper layer of the superficial fascia is to be detached from the subjacent fascia lata. Internal to the saphenous vein a thin membrane can be raised by transverse cuts above and below, and by a longitudinal one on the inner side of the thigh ; but external to that vessel there exists scarcely a continuous layer. The handle of the scalpel may be employed in the separation ; and the dissector is to avoid injuring the nerves and vessels. In reflecting the stratum the margin of an aperture (saphenous) in the fascia lata will become apparent.

Raise the deep stratum of the superficial fascia.

The *deeper layer* of the *superficial fascia* is a very thin membraniform stratum, which is most evident near Poupart's ligament, and on the inner side of the saphenous vein. About one inch below the ligament it conceals the large saphenous opening in the fascia lata ; and as it stretches across the aperture it is attached to the circumference,—internally by loose areolar tissue, but externally by firm fibrous bands ; it is also connected with the loose crural sheath of the subjacent vessels in the aperture.

Deep part of the superficial fascia

covers saphenous opening,

The part of the stratum over the saphenous opening is perforated by many small apertures for the transmission of the lymphatics ; and it has been named *cribriform fascia* from its sieve-like appearance. In a hernial protrusion through that opening the cribriform portion is projected forwards by the tumour, and forms one of the coverings.

where it is named cribriform fascia.

Dissection. Now the student has observed the disposition of the superficial fascia near Poupart's ligament, he may proceed to examine the remainder of the subcutaneous covering of the thigh, together with the vessels and nerves in it.

Dissection of the front of the thigh.

To raise the skin from the front of the thigh, a cut is to be carried along the centre of the limb, over the knee joint, to rather below the tubercle of the tibia. At the extremity a transverse incision is to be made across the front of the leg, but this is to reach farthest on the inner side. The skin may be reflected in flaps inwards and outwards ; and as it is raised from the front of the knee a superficial bursa between it and the patella will be opened.

Take away the skin,

The saphenous vein is first to be traced out in the fat as far as the skin is reflected, but in removing the tissue from it the student should be careful of branches of the internal cutaneous nerve.

and follow saphenous vein.

The cutaneous nerves of the front of the thigh (fig. 190) are to be sought in the fat, with small cutaneous arteries, in the following positions :—On the outer margin, below the upper third, is placed the external cutaneous nerve. In the middle of the limb, below the upper third, lie the two branches of the middle cutaneous nerve. At the inner margin are the ramifications of the internal cutaneous

Seek cutaneous nerves of front of thigh,

nerve,—one small offset appearing near the upper part of the thigh; one or more about half way down; and one of the terminal branches (anterior) about the lower third.

and on side of the knee.

On the inner side of the knee three other cutaneous nerves are to be looked for:—One, a branch of the great saphenous, is directed outwards over the middle of the patella. Another, the trunk of the great saphenous nerve, lies by the side of the vein of the same name, close to the lower edge of the surface now dissected. And the third is a terminal branch (inner) of the internal cutaneous nerve, which is close behind the preceding, and communicates with it.

Superficial veins.

VESSELS. All the cutaneous veins on the anterior and inner aspects of the thigh are collected into one; and this trunk is named saphenous from its manifest appearance on the surface.

Internal saphenous vein in thigh

The *internal saphenous* vein (fig. 191, *a*) is the cutaneous vessel of the inner side of the lower limb, and extends from the foot to the top of the thigh. In the part of its course now dissected, the vessel lies inferiorly somewhat behind the knee joint; but as it ascends to its termination, it is directed along the inner side and

pierces fascia lata to join the femoral.

the front of the thigh. Near Poupart's ligament it pierces the fascia lata by a special opening named saphenous, and enters the deep vein (femoral) of the limb.

Veins joining it

Superficial branches join it both externally and internally; and near Poupart's ligament the three veins corresponding with the arteries in that situation, viz., external pudic (*b*), superficial epigastric (*c*), and circumflex iliac (*d*), terminate in it. Towards the

may form three trunks at the top of the thigh.

upper part of the limb the veins of the inner side and back of the thigh are most frequently united into one branch, which enters the saphenous trunk near the aperture in the fascia lata; and sometimes those on the outer side of the thigh are collected together in a similar way. When this arrangement exists three large veins will be present on the front of the thigh, near the saphenous opening. On the side of the knee the vein receives a deep branch from the joint.

Cutaneous arteries.

Some unnamed *cutaneous arteries* are distributed to the integuments along with the nerves; and the superficial branch of the anastomotic artery (p. 624) accompanies the saphenous nerve and its branches near the knee.

Cutaneous nerves.

NERVES. The cutaneous nerves of the thigh are derived from branches of the lumbar plexus, and in greater number on the inner than the outer side.

Ilio-inguinal is near scrotum.

Ilio-inguinal. This nerve (p. 542) is small in size, and reaches the surface by passing through the external abdominal ring (fig. 191, [1]); it supplies the scrotum, and ends on the contiguous surface of the thigh, internal to the saphenous vein.

Genito-crural reaches the middle of thigh:

The *Genito-crural.* The *crural* branch of this nerve (p. 542) pierces the fascia lata near Poupart's ligament (fig. 190, [6]), rather external to the line of the femoral artery. After or before the nerve has become superficial it communicates with the middle cutaneous nerve; and it extends on the anterior aspect of the thigh as far as midway between the knee and the pelvis.

Occasionally this branch is of large size, and takes the place of the external cutaneous nerve on the outer side of the limb. unusual state.

The *external cutaneous* nerve (p. 542) ramifies on the outer aspect of the limb (fig. 190, [1]). At first it is contained in a prominent ridge of the fascia lata on the outer margin of the thigh, where it divides into an anterior and a posterior branch. External cutaneous,

The posterior branch subdivides into two or three others, which arch backwards to supply the integuments of the outer side of the thigh as low as the middle. posterior, and

Fig. 190.*

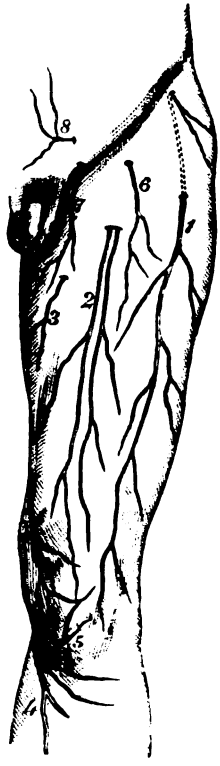

anterior branches.

The anterior branch appears on the fascia lata about four inches from Poupart's ligament and is continued to the knee below the other; it distributes branches laterally, but those towards the posterior surface are the most numerous, and the largest in size.

Middle cutaneous (fig. 190, [2]). The nerve of the centre of the thigh is a cutaneous offset of the anterior crural (p. 542), and divides into two branches. It is transmitted through the fascia lata about three inches from Poupart's ligament, and its branches are continued to the knee. In the fat this nerve is united with the genito-crural and internal cutaneous nerves. Middle cutaneous reaches the knee.

Internal cutaneous. Derived from the anterior crural trunk, this nerve is furnished to all the inner side of the thigh. It is divided into two branches (anterior and inner), which perforate the fascia in separate places. Internal cutaneous:

The *anterior* branch becomes cutaneous in the lower third of the thigh, in the line of the inner intermuscular septum (fig. 190, [3]), along which it is continued to the knee. This branch is distributed in the lower third of the thigh, as well as over the patella and the inner side of the knee-joint, and is united with the patellar branch of the internal saphenous nerve. the anterior branch extends to knee;

The *inner* branch (fig. 205, [6]) perforates the fascia inside the knee behind the internal saphenous nerve, with which it communicates; it furnishes offsets over the knee, and to the upper half of the leg on the inner surface. the inner ends in the leg:

Other small offsets of the nerve supply the inner side of the thigh, other small twigs to the thigh.

* Cutaneous nerves on the front of the thigh. 1. External cutaneous. 2. Middle cutaneous. 3. Internal cutaneous. 4. Internal saphenous. 5. Patellar branch of saphenous. 6. Genito-crural. 7. Ilio-inguinal. 8. Ilio-hypogastric on the belly.

and appear by the side of the saphenous vein. One or two come into view near the top of the vein, and reach as far as the middle of the thigh; and one, larger in size than the rest, becomes cutaneous where the others cease, and extends as far as the knee.

Internal saphenous passes to the leg:

The *internal saphenous* (fig. 190, 4), a branch of the anterior crural, is continued to the foot, but only a small part of it is now visible. The nerve pierces the fascia on the inner side of the knee; and after communicating with the inner branch of the internal cutaneous, gives forwards some offsets over the knee joint. Finally it accompanies the saphenous vein to the leg and foot.

a branch on patella

Its *patellar* branch (fig. 190, 5) appears on the inner side of the knee above the preceding, and is soon joined by the internal cutaneous nerve. It ends in many branches over the patella; these communicate with offsets from the middle and external cutaneous nerves, and form on interlacement—*plexus patellæ*—over the joint.

forms a plexus.

Clean the fascia lata,

Dissection. Let the fat and the inguinal glands be now removed from the surface of the fascia lata, the cutaneous nerves being thrown aside to be traced afterwards to their trunks.

and define saphenous opening.

At the upper part of the thigh the student is to define the saphenous opening in the fascia lata by detaching the superficial fascia. The inner side is easily shown. But the outer border is blended with the superficial fascia and with the subjacent crural sheath; and it is only after the uniting fibrous bands are broken or cut through that its semilunar edge comes into view.

Fascia lata surrounds limb;

The *fascia lata* is the deep aponeurosis of the thigh. It surrounds the limb with a firm sheath, and sends inwards septa between the different muscles. This membranous investment is of a bluish white colour, but in fat bodies is sometimes so slight as to be taken away with the subcutaneous fat.

strength varies:

It is much stronger on the outer than the inner aspect of the limb, where it receives the insertion of the tensor vaginæ femoris, and most of the gluteus maximus muscle. This thickened part

ilio-tibial band.

(ilio-tibial band) is attached above to the hip-bone and below to the bones of the leg, and helps the extensor muscle to keep the knee-joint straight in standing.

Apertures in it.

Numerous apertures exist in the fascia for the transmission of the cutaneous nerves and vessels; and the largest hole is near Poupart's ligament, to permit the passage of the internal saphenous vein.

Processes between the muscles.

Processes prolonged from the under surface form septa between, and fibrous sheaths around the several muscles. Two of the processes are larger than the rest, and are named outer and inner intermuscular septa of the thigh: they are fixed to the femur, so as to limit on the sides the extensor of the knee. The position of these partitions is marked by white lines on the surface.

Connected with bone at upper part of thigh:

At the top of the thigh the fascia is fixed to the prominent borders of the pelvis. Thus it is connected externally with the iliac crest, and internally with the pubes and the pubic arch. In the middle line behind it is joined to the lower end of the sacrum and coccyx; and in front, to Poupart's ligament between the pubes and the iliac crest. Behind the knee-joint the fascia passes uninterruptedly to

the leg; but in front of the articulation it blends with an expansion from the extensor muscle, and is continued over the joint and the patella, though separated from that bone by a bursa, to be inserted into the heads of the tibia and fibula. difference at lower part.

On each side of the patella is a band of almost transverse fibres (retinaculum) which is attached to and supports the knee-cap. Bands on sides of patella,

Fig. 191.*

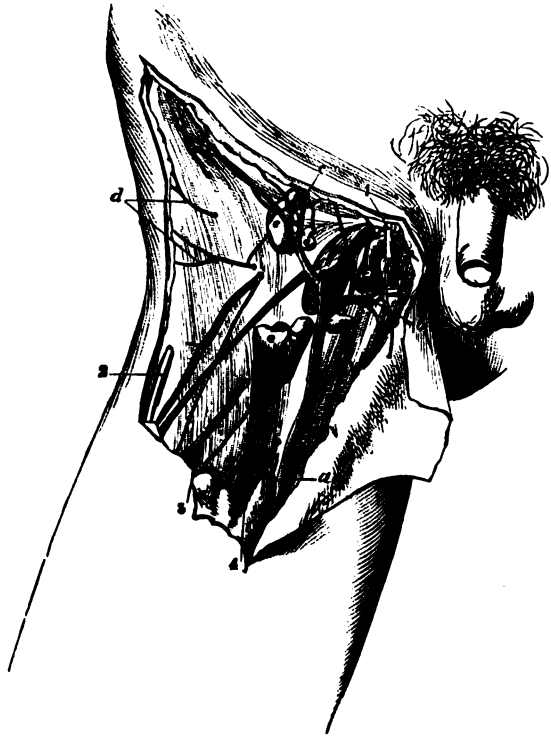

The outer, thick and strong, is continuous externally with the ilio-tibial band, and joins the insertion of the vastus externus at its attachment to the patella: it guides the patella outwards when the joint is bent. The inner band, of slight strength, is fixed to the patella lower than the other, and unites with the insertion of the inner vastus. outer strong. inner weak.

Directions. The flaps of skin which were removed from the front Replace flaps of skin.

* Dissection of the superficial parts of the thigh (Illustrations of Dissections). *Vessels:* *a.* Saphenous vein. *b.* Superficial pudic. *c.* Superficial epigastric. *d.* Superficial circumflex iliac. *e.* Inguinal glands. *f.* Saphenous opening. *Nerves:* 1. Ilio-inguinal. 2. External cutaneous. 3. Genito-crural. 4. Middle cutaneous. Small unnamed vessels accompany the different nerves to the tegumenta.

of the thigh, to follow the cutaneous vessels and nerves, are to be now stitched together to keep moist the subjacent parts; and the saphenous opening is to be learnt.

Saphenous opening: situation, and size.

The *saphenous opening* in the fascia lata (fig. 191, *f*) is a narrow semilunar slit, which is situate rather internal to the middle line of the thigh. It measures about a third of an inch in width, and one inch and a half in length. Its upper extremity (superior cornu) is at Poupart's ligament; and its lower extremity (inferior cornu) is distant from that structure about one inch and a half, and presents a well-defined margin.

Inner margin sharp below;

The inner side of the opening is posterior to the level of the femoral vessels, and is flattened over the subjacent muscle (pectineus); but it is marked below by a thin and sharp border.

outer is firm,

The outer boundary is much stronger, and has a semilunar border when detached, whose concavity is turned downwards and inwards. This edge is named from its shape *falciform* margin of the saphenous opening (falciform process of Burns); it is superficial to the femoral vessels, and is connected by fibrous bands to the crural sheath, and

and joins Gimbernat; femoral ligament.

to the deeper layer of the superficial fascia. Traced upwards, the outer edge blends with the base of Gimbernat's ligament (part of Poupart): the upper end of this border, where it is internal to the subjacent femoral vein, has been named the *femoral* ligament.

Tenseness of the margins varies.

The rigidity of the margin of the opening is much influenced by the position of the limb; for with the finger beneath the upper part of the falciform border, whilst the thigh is moved in different directions, this band will be perceived to be most unyielding when the limb is extended and rotated out, and most relaxed when the thigh is bent and turned in the opposite direction.

Parts transmitted through the opening.

Through the lower cornu of the opening the saphenous vein is transmitted: and through the upper part, close to the falciform edge, a femoral hernia projects. Lymphatics and one or two superficial vessels also pass through it.

Parts concerned in Femoral Hernia.

Anatomy of femoral hernia.

To obtain a knowledge of the hernial protrusion in the thigh, the dissector has to study the undermentioned parts, viz., the crural arch and Gimbernat's ligament, the crural sheath with its crural canal and ring, together with a partition (septum crurale) between the thigh and the abdomen.

Dissection for femoral sheath.

Dissection (fig. 192). To examine Poupart's ligament and a loose membranous sheath around the femoral vessels, the piece of the fascia lata outside the saphenous opening is to be reflected inwards by the following incisions. One cut is to be begun near the edge of the falciform border, and to be carried outwards for one inch and a half, parallel and close to Poupart's ligament. Another is to be directed obliquely downwards and inwards from the termination of the first, to a little below the inferior cornu of the opening. When the fascia marked out by those incisions has been raised and

turned inwards, and the fat removed, the tube on the vessels (crural sheath) will be brought into view as it descends beneath Poupart's ligament.

With the handle of the scalpel the crural sheath is to be separated carefully from the fascia lata beneath, from Poupart's ligament in front, and from Gimbernat's ligament on the inner side. Define sheath.

Poupart's ligament (fig. 192, C), or the crural arch, is the firm band of the aponeurosis of the external oblique muscle of the abdomen, which stretches from the front of the iliac crest to the pubes (p. 444). When viewed on the surface, the arch is curved downwards towards the limb, whilst the fascia lata remains on the thigh. The outer half is oblique. But the inner half is almost horizontal, and widens as it approaches the pubes, where it is inserted into the pubic spine and pectineal line of the hip bone, forming Gimbernat's ligament. The crural arch; attachments form:

The space between the crural arch and the innominate bone is larger in the female than in the male, and is closed by parts passing from the abdomen to the thigh. The outer half of the interval is filled by the fleshy psoas and iliacus muscles, to which the arch is closely bound by fascia; and the inner half is occupied by the femoral vessels and their sheath. parts closing hollow beneath.

Gimbernat's ligament, or the piece of the tendon of the external oblique muscle which is inserted into the pectineal line, is about three-fourths of an inch in length, and is triangular in shape. Its apex is at the pubic spine; whilst its base is in contact with the crural sheath, and is joined by the fascia lata. By one margin (anterior) it is continuous with the crural arch, and by the opposite it is fixed to the pectineal line. In the erect position of the body the ligament is almost horizontal. Gimbernat's ligament; form and connections.

The *crural sheath* (fig. 192, B) is a loose tube of membrane around the femoral vessels. It has the form of a funnel, sloped unequally on the sides. The wide part or base of the tube is upwards; and the narrow part ceases about two inches below Poupart's ligament, by blending with the common areolar sheath of the bloodvessels. Its outer border is nearly straight, and is perforated by the genito-crural nerve (1). Its inner border is oblique, and is pierced by lymphatics, superficial vessels, and the saphenous vein (*f*); this part of the sheath appears in the saphenous opening, and is connected to the falciform margin and the superficial fascia. In front of the crural sheath and behind it is the fascia lata of the thigh. Crural sheath: shape and connections,

The sheath is continuous with the fasciæ lining the abdomen in this way;—the anterior part is prolonged beneath Poupart's ligament into the fascia transversalis, and the posterior half is continued into the fascia iliaca (p. 464). how formed

Crossing the front of the sheath beneath the arch of Poupart's ligament, is a fibrous band, the *deep crural* arch. A notice of it is included in the description of the fascia transversalis (p. 453). Deep crural arch.

Dissection (fig. 192). The student is to open the sheath by an incision across the front, and to raise the loose anterior part with hooks. Inside the tube are contained the femoral vessels, each Open the crural sheath.

Vessels have areolar sheath.

surrounded by its covering of areolar tissue, together with an inguinal gland; and if a piece of the areolar casing be cut out over both the artery and the vein, there will be an appearance of two thin partitions, the one being situate on the inner side of the vein, separating this vessel from the gland, and the other (‡) between the vein and the artery. A fatty stratum stretches over the upper aperture of the sheath, closing it towards the abdomen.

Contents of crural sheath.

Interior of the crural sheath (fig. 192). The sheath is said to be divided into three compartments by two partitions; and the posi-

Fig. 192.*

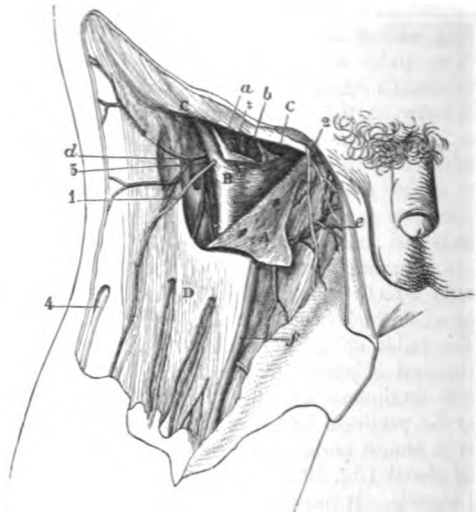

tion of the so-called septa has been before referred to,—one being internal to the femoral vein, and the other between the two large vessels. In the outer compartment is contained the femoral artery (*a*), lying close to the side of the sheath; in the middle one is placed the femoral vein (*b*); and in the inner space (crural canal) only a lymphatic gland (*c*) is situate.

Space divided into three:

the inner is the crural canal,

The *crural canal* (fig. 192) is the innermost space in the interior of the crural sheath:—Its length is about a third of an inch, and it reaches from the base of Gimbernat's ligament to the upper cornu of the saphenous opening. It decreases rapidly in size from above down, and is closed below. The aperture by which the space communicates with the cavity of the abdomen is named the crural ring.

* Dissection of the crural sheath (Illustrations of dissections). A. Fascia lata reflected. B. Crural sheath opened. C. Poupart's ligament. D. Fascia lata of the thigh in place. ‡ Two septa dividing the space of the crural sheath into three compartments. *Vessels: a.* Femoral artery. *b.* Femoral vein, and *c*, a lymphatic gland, all in the crural sheath. *d.* Superficial circumflex iliac. *e.* Superficial pudic. *f.* Saphenous vein. *Nerves:* 1. Genito-crural. 2. Ilio-inguinal. 4. External cutaneous.

Anterior to the canal, are Poupart's ligament and the upper end of the falciform margin of the saphenous opening; whilst behind it is the pectineus muscle, covered by fascia lata. On the outer side of the canal, but in the sheath, is the femoral vein. Through this channel the intestine passes from the abdomen in femoral hernia. parts around it.

The *crural ring** is the upper opening of the crural canal. It is on a level with the base of Gimbernat's ligament (fig. 140, D), and is larger in the female than in the male. Oval in shape, its greatest measurement is from side to side, in which direction it equals about half an inch; and it is filled by a lymphatic gland. Crural ring situation and form,

The structures around the ring, outside the crural sheath, are similar to those bounding the canal, viz. in front the superficial and the deep crural arch, and behind, the pubes covered by the pectineus muscle and the fascia lata. Internally is Gimbernat's ligament with the conjoined tendon; and externally (but within the sheath) is the femoral vein. The position of vessels on the several sides of the ring is stated at page 464. structures around.

Septum crurale. That part of the subperitoneal fatty layer which is placed over the opening of the crural ring, has been named crural septum from its position between the thigh and abdomen (Cloquet). The situation of the septum is now visible, but its characters are ascertained in the dissection of the abdomen (p. 463). Crural septum; position; how formed.

FEMORAL HERNIA. In this kind of hernia there is a protrusion of intestine into the thigh beneath Poupart's ligament. And the gut descends in the crural sheath, being placed on the inner side of the vein. Femoral hernia. Definition.

Course. At first the intestine takes a vertical direction in its progress from the abdomen, and passes through the crural ring, and along the crural canal as far as the saphenous opening. At this spot it changes its course, and is directed forwards to the surface of the thigh, where it becomes elongated transversely; and should the gut protrude still farther, the tumour ascends on the abdomen, in consequence of the resistance being less in this direction than on the front of the thigh. Course; first vertical, next forwards and then upwards.

The winding course of the hernia may suggest to the dissector the direction in which attempts should be made to replace the intestine in the abdominal cavity. With the view of making the bowel retrace its course, it will be necessary if the protrusion is small to direct it backwards and upwards; but if the hernia is large it must be pressed down first to the saphenous opening, and afterwards backwards and upwards towards the crural canal and ring. How it is to be pushed back.

During the manipulation to return the intestine to its cavity the thigh is to be raised and rotated inwards, in order that the margin of the saphenous opening and the other structures may be relaxed.

Coverings. As the intestine protrudes it is clothed by the follow- Coverings from peritoneum,

* Gimbernat used the name crural ring, and Mr. Lawrence proposes to call it femoral aperture. Might not the nomenclature be made to resemble more that used in describing inguinal hernia, by calling this opening the internal crural aperture, and the saphenous opening the external crural aperture?

ing layers, which are elongated and pushed before it from within outwards. First is a covering of the peritoneum lining the abdomen, which forms the hernial sac. Next one from the septum crurale across the crural ring. Afterwards comes a stratum from the crural sheath, unless the hernia bursts through an aperture in the side. Over this is spread a layer of the cribriform fascia. And, lastly, there is an investment of the superficial fat or fascia, together with the skin.

crural septum, crural sheath,

cribriform fascia, fat and skin.

The coverings may vary, or may be conjoined in different degrees according to the condition of the hernia. In some instances the prolongation from the crural sheath is wanting. Further, in an old hernia the covering derived from the septum crurale is united usually with that from the crural sheath, so as to form one layer, the *fascia propria* (Cooper). In general, in an operation for the relief of the strangulated bowel, the surgeon, after dividing the subcutaneous fat, can recognise but little of the coverings enumerated by anatomists until he meets with that of the subperitoneal fat or septum crurale.

The coverings may be altered.

Diagnosis. This hernial tumour is generally smaller than inguinal, and does not extend into the scrotum in the male, or the labium in the female; and if its neck can be traced below Poupart's ligament, it can be distinguished certainly from an inguinal hernia.

Tumour, how known.

Seat of stricture and division of it. The strangulation of a femoral hernia may be situate either outside or inside the neck of the sac.

Place of stricture.

The external stricture may be found opposite the margin of the saphenous opening, or deeper in, opposite Poupart's ligament. It may be removed by cutting down on the neck of the tumour at the inner side, and dividing the constricting band arching over the neck of the hernia in this situation, without opening the sac.

How to cut the external

The stricture inside the neck of the sac is occasioned by the thickening of the peritoneum. For its relief the neck of the sac is to be laid bare, as if there was an external stricture; and if the intestine cannot be passed into the abdomen after division of all resisting bands on the exterior of the neck, the sac of the peritoneum is to be opened; and a director having been introduced through the constriction, a cut is to be made horizontally inwards for the extent of one or two lines. The several vessels that may be wounded in attempting to relieve the deep stricture are enumerated at page 465.

and the internal stricture.

SCARPA'S TRIANGULAR SPACE.

This hollow is situate on the front of the thigh, and lies beneath the depression observable near Poupart's ligament. It corresponds with the axilla in the upper limb.

Triangular space.

Dissection (fig. 193). The space will appear on removing the fascia lata near Poupart's ligament. The muscular boundaries on the sides may be first dissected, and the muscle on the outer side (sartorius) should be fixed in place with stitches. Afterwards the remains of the crural sheath are to be taken away; and the femo-

Clean out Scarpa's space.

Follow vessels,

ral vessels are to be followed downwards as far as the sartorius muscle. On the outer side of the vessels clean the divisions of the anterior crural nerve, together with the branches of an artery (profunda), which are buried in the fat. In removing the fat from beneath the femoral artery, the student is to look for one or two small nerves to the pectineus muscle. seek nerves, take away fat.

This *intermuscular space* (fig. 193) contains the trunks of the blood-vessels of the thigh, and the anterior crural nerve, with lymphatics Contents,

Fig. 193.*

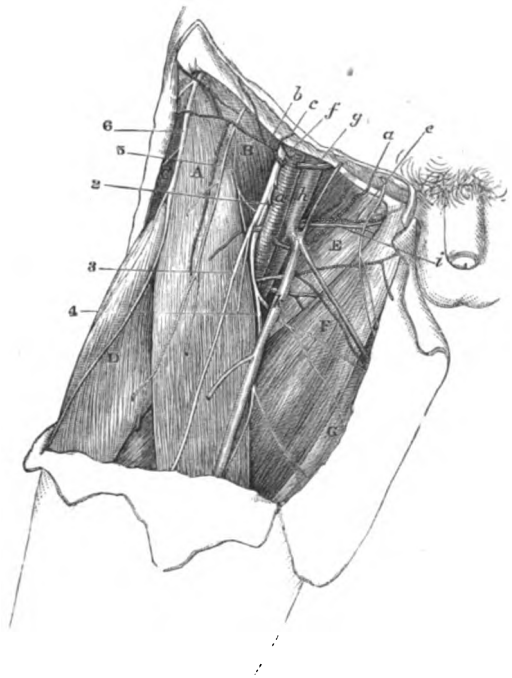

and fat. It measures commonly three inches from above down; but the length varies with the breadth of the sartorius, and the height at which this muscle crosses inwards. extent,

* Dissection of Scarpa's triangular space (Illustrations of Dissections) *Muscles:* A. Sartorius. B. Iliacus. C. Tensor fasciæ latæ. D. Rectus femoris. E. Pectineus. F. Adductor longus. G. Gracilis. *Vessels: a.* Femoral artery. *b.* Superficial circumflex iliac. *c.* Superficial epigastric. *e.* Superficial pudic (inferior), and *i*, the accompanying veins. *f.* Deep circumflex iliac. *g.* Deep epigastric. *h.* Femoral vein. *i.* Inferior external pudic vein. *k.* Saphenous vein. *Nerves:* The large anterior crural is close outside the artery. 2. Offset from the same to the pectineus. 3. Middle cutaneous. 4. Internal cutaneous. 5. Genito-crural. 6. External cutaneous.

boundaries, The base of the space is at Poupart's ligament; and the apex is at the meeting of the sartorius with the adductor longus muscle.

roof and floor. Towards the surface it is covered by the fascia lata, and by the teguments with inguinal glands and superficial vessels. The floor slopes towards the middle, where it is deepest; it is constructed externally by the sartorius, A, and by the conjoined psoas and iliacus, B, for about two inches: and internally by the pectineus and adductor longus muscles, E and F; and between and beneath these, near the large vessels, is a small piece of the adductor brevis.

Position of femoral artery. The femoral artery runs through the centre of the hollow, and supplies small cutaneous offsets, as well as a large deep branch, the profunda: a small offset (external pudic) is directed from it to the scrotum across the inner boundary. On the inner side of the artery and close to it is placed the femoral vein, which is here joined by the saphenous and profunda branches. About a third of an inch external to the vessel is situate the large anterior crural nerve, which lies deeply at first between the iliacus and psoas, but becomes afterwards more superficial and divides into branches.

Vein.

Anterior crural nerve.

Lymphatics. Deep lymphatics accompany the femoral vessels, and are continued into the iliac glands in the abdomen; they are joined by the superficial lymphatics.

Femoral artery; extent, FEMORAL ARTERY (fig. 195). This vessel is a continuation of the external iliac, and reaches from the lower border of Poupart's ligament to the margin of the opening in the adductor magnus muscle; at that spot it passes into the ham, and takes the name popliteal.

course, Occupying two thirds of the thigh, the course of the vessel will be indicated, during rotation outwards of the limb with the knee-joint half bent, by a line drawn from a point midway between the symphysis pubis and the front of the iliac crest, to the inside of the inner condyle of the femur.

position to femur and parts around: In the upper part of its course the artery lies rather internal to the head of the femur, and is comparatively superficial, being uncovered by muscle; but, lower down, it is placed along the inner side of the shaft of that bone, and is beneath the sartorius muscle.

division into two. This difference in its connections allows of a division of the arterial trunk into two portions, superficial and deep.

Superficial portion: The *superficial part of the artery* (fig. 193, *a*), which is now laid bare, is contained in Scarpa's triangular space, and is about three inches long. Its position in that hollow may be ascertained by the line before mentioned.

connection with parts around, Incased at first in the crural sheath for about two inches, it is covered by the skin and the superficial fascia, and by the fascia lata and some inguinal glands. At its beginning the artery rests on the psoas muscle; and it is subsequently placed over the pectineus, E, though at some distance from it in this position of the limb, and separated from it by fat, and the profunda and femoral veins.

position of vein and Its companion vein (*h*) is on the inner side and close to it at the pubes, but is placed behind the artery at the apex of the space.

nerves. The anterior crural nerve lies on the outer side, being distant

about a third of an inch near Poupart's ligament; and the internal cutaneous branch of the nerve approaches the artery, or lies on it, near the apex of the containing space. Crossing beneath the vessels is the nerve of the pectineus (2).

Unusual position. Some examples of transference of the main artery of the limb from the front to the back of the thigh have been recorded. In these cases the vessel passed from the pelvis through the great sacro-sciatic notch, and accompanied the great sciatic nerve to the popliteal space. Unusual position.

The *branches* of the artery in Scarpa's space are the superficial epigastric and circumflex iliac, two external pudic, and the deep femoral branch. The cutaneous offsets have been seen (p. 606), with the exception of the following, which lies at first beneath the fascia lata. Branches.

The inferior *external pudic* artery (fig. 193, ϵ) arises separately from, or in common with the other pudic branch (superior). It courses inwards over the pectineus muscle to end in the teguments of the scrotum or the labium pudendi, according to the sex, and it perforates the fascia lata at the inner border of the thigh to reach its destination: in the fat it anastomoses with branches of the superficial perinæal artery. An external pudic.

The *deep femoral* branch (fig. 195, 2) or the *profunda*, is the largest offset of the femoral artery, and arises from the outer side of that trunk one or two inches (Quain) below Poupart's ligament. It is consumed in the muscles of the thigh, and its distribution will be afterwards ascertained. In the present dissection it may be seen to lie over the iliacus muscle, where it gives the external circumflex artery to the outer part of the thigh; and then to turn, with a large vein, beneath the trunks of the femoral vessels to the inner side of the limb.* Profunda. Origin and position in Scarpa's triangle.

Variation in origin. The origin of the profunda may approach nearer to Poupart's ligament until it arrives opposite that band; or may even go beyond, and be fixed to the external iliac artery (one example, Quain). And the branch may recede farther and farther from the ligament, till it leaves the parent trunk at the distance of four inches from the commencement; but in this case the circumflex branches usually arise separately from the femoral. In applying a ligature to the femoral artery in the upper part of the thigh, the thread should be placed four inches below Poupart's ligament, in order that the spot chosen may be free from the disturbing influence of so large an offset. Origin of profunda varies.

FEMORAL VEIN (fig. 193, *h*). The principal vein of the limb, whilst in the triangular space, has almost the same relative anatomy as the artery: its position to that vessel, however, is not the same throughout. Beneath Poupart's ligament it is on the inner side of the arterial trunk, and on the same level, and is supported on the pubes between the psoas and pectineus muscles; but it soon winds beneath the artery, and appears on the outer side opposite the upper border of the adductor longus muscle. Occasionally it is inside the artery Femoral vein; first inside the artery, afterwards outside it.

* Sometimes the term common femoral is applied to the trunk above the origin of the profunda, and the names superficial and deep femoral to the nearly equal pieces into which it divides.

throughout. In this space it receives the internal saphenous and deep femoral veins, and a small branch (*i*) with the inferior external pudic artery.

DEEP PARTS OF THE FRONT OF THE THIGH.

Muscles on the front of the thigh.

The muscles on the front of the thigh are to be learnt next: they are the sartorius, and the extensor of the knee; and at the top of the thigh is the small tensor of the fascia lata. Three muscles are combined in the extensor, viz. rectus, vastus externus, and vastus internus.

Vessels. Nerve.

The external circumflex branch of the profunda artery lies amongst the muscles and supplies them with branches; and a large nerve, the anterior crural, furnishes offsets to them.

Take the fascia from the front of the thigh.

Dissection. To proceed with the deep dissection, the limb is to be retained in the same position as before, and the flaps of skin on the front of the thigh are to be thrown aside. The fascia lata is to be cut along the middle line of the thigh and knee, and to be reflected to each side nearly to the same extent as the skin. Over the knee-joint the student is to note its attachment to the edges of the patella, and its union with a prolongation from the tendon of the extensor muscle of the leg.

Follow out sartorius, and fix it,

In raising the inner piece of the fascia the narrow muscle appearing (sartorius) should be followed to its insertion into the tibia: and to prevent its displacement, it should be fixed with stitches along both edges. Care should be taken of the small nerves in contact with the sartorius;—viz. a plexus beneath it at the middle of the thigh from the saphenous, internal cutaneous, and obturator; two branches of the internal cutaneous below its middle,—one crossing the surface, and the other lying along the inner edge of the muscle; and the trunk of the great saphenous escaping from beneath it near the knee, with the patellar branch of the same perforating it rather higher.

and preserve nerves in contact with it.

Dissect the adductors,

Internal to the sartorius some strong muscles (adductors) are inclined downwards from the pelvis to the femur. The student is to lay bare the fore part of those muscles; and beneath the most superficial (adductor longus), near where it touches the sartorius, he is to seek a branch of the obturator nerve to the plexus before mentioned in the middle of the thigh. On the outer side of the sartorius is the large extensor of the knee. For its dissection the knee is to be bent, to make tense the fibres: and an expansion below from the common tendon to the fascia lata and the knee-joint is not to be removed now,—its arrangement will be noticed after.

and clean the extensor muscle.

Dissect tensor of fascia.

The little muscle at the upper and outer part of the thigh,—tensor of the fascia lata, is to be cleaned; and a strip of the fascia, corresponding with its width, should be left along the outer aspect of the limb. After this slip has been detached, the rest of the fascia on the outer side of the thigh is to be divided by one or two transverse cuts, and is to be followed backwards to its insertion into the femur.

The SARTORIUS (fig. 194, A) is the longest muscle in the body, and extends from the pelvis to the leg. It arches over the front of the thigh, passing from the outer to the inner side of the limb, Sartorius;

Fig. 194.*

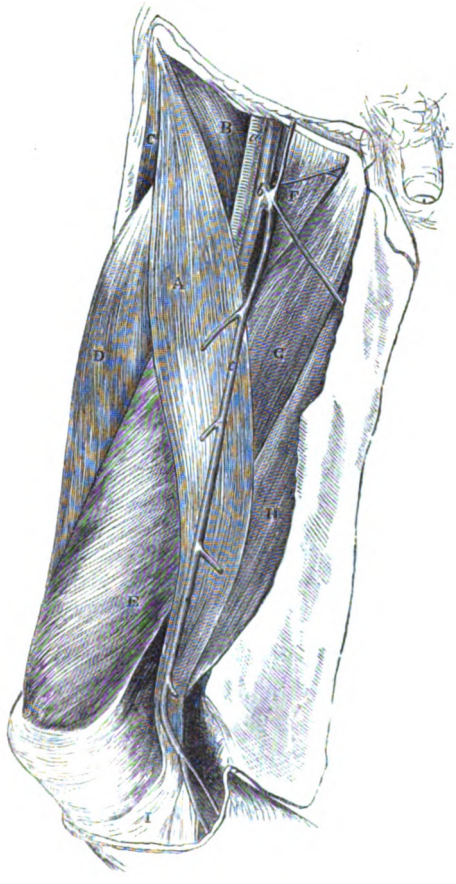

and lies in a hollow between the extensor on the one side, and the adductors on the other.

Its *origin* is tendinous from the upper anterior iliac spinous process of the hip bone, and from about half the interval between this and the inferior process. The fibres constitute a riband-like muscle, origin; course over the thigh;

* Surface view of the front of the thigh, the teguments and fascia lata being removed (Illustrations of Dissections). *Muscles:* A. Sartorius. B. Iliacus. C. Tensor fasciæ latæ. D. Rectus femoris. E. Vastus internus. F. Pectineus. G. Adductor longus. H. Gracilis. I. Tendon of Sartorius. *Vessels:* *a.* Femoral artery. *b.* Femoral vein. *c.* Saphenous vein.

Insertion. which ends in a thin tendon below the knee, and is *inserted* into the inner surface of the tibia,—mainly into a slight depression by the side of the tubercle for an inch and a half, but also, by its upper edge, as far back as the internal lateral ligament of the knee-joint.

Connections of the first or oblique portion; The muscle is superficial throughout, and is perforated by some cutaneous nerves and vessels. Its upper part is oblique, and forms the outer boundary of the triangular space containing the femoral artery: it rests on the following muscles, iliacus, B, rectus, D, and adductor longus, G, as well as on the anterior crural nerve and the femoral vessels.

of the middle; The middle portion is vertical, and lies in a hollow between the vastus internus E and the adductor muscles, as low as the opening for the femoral artery: but beyond that aperture, where it bounds the popliteal space, it is placed between the vastus with the great adductor in front, and the gracilis, H, with the inner hamstrings behind. The femoral vessels and their accompanying nerves are concealed by this portion of the muscle.

and of the lower part. The lower or tendinous piece, I, rests on the internal lateral ligament of the knee-joint, being superficial to the tendons of the gracilis and semi-tendinosus, and separated from them by a prolongation of their synovial bursa: from its upper border there is an aponeurotic expansion to join that from the extensor over the knee; and from its lower border is given off another which blends with the fascia of the leg. Below the tendon the great saphenous nerve appears with vessels; and piercing it is the patellar branch of the same nerve.

Use; the limb free *Action.* The tibia and femur being free to move, the muscle bends the knee and hip-joints over which it passes, giving rise to rotation inwards of the tibia; and makes tense finally the fascia of the thigh.

and fixed: With the limbs fixed, the two muscles will support the pelvis in standing, and will assist in bringing forwards the pelvis is stooping and walking.

standing on one leg. When standing on one leg the muscle will help to rotate the body, so as to turn the face to the opposite side.

Divide the sartorius, *Dissection* (fig. 195). The sartorius is to be turned aside, or cut through if it is necessary, to follow the remaining part of the femoral artery.

show aponeurosis, Beneath the muscle is an aponeurosis between the adductor and extensor muscles; this is thin above, and when it is divided the internal saphenous nerve will come into view.

and dissect the nerves Parallel to the saphenous nerve above but outside it, is the nerve to the vastus internus muscle, which sends an offset on the surface of the vastus to the knee-joint: this may be traced now, lest it should be destroyed afterwards. The plexus of nerves on the inner side of the thigh may be more completely dissected in this stage.

and vessels. The femoral vessels and their branches are to be nicely cleaned. Where the femoral artery passes to the back of the limb its small anastomotic branch arises: this branch is to be pursued through the fibres of the vastus internus, and in front of the adductor

magnus tendon to the knee ; an offset of it is to be followed with the saphenous nerve.

The *aponeurotic covering* over the femoral vessels (fig. 195, 7) exists only where these are covered by the sartorius. It is thin Aponeurosis over the femoral artery;

Fig. 195.*

* Deep part of the femoral artery and its branches, with muscles of the thigh (Quain's Arteries). — 1. Femoral artery. 2. Profunda artery. 3. Internal circumflex. 4. External circumflex. 5. Superficial circumflex iliac and epigastric branches. 6. External pudic artery. 7. Aponeurosis over the lower part of the femoral artery. 8. Anterior crural nerve. 9. Pectineus muscle. 10. Adductor longus. 11. Gracilis. 12. Vastus internus. 13. Rectus femoris. 14. Sartorius cut across.

above, but below it is formed of strong fibres, which are directed transversely between the vastus internus and the tendons of the adductor muscles. Inferiorly the membranous structure ceases at the opening in the adductor magnus by a defined border, beneath which the saphenous nerve and its vessels escape.

ends below by a free border.

Deep part of femoral artery:

The *deep part* of the *femoral artery* (fig. 195, [1]) lies in a hollow between muscles (Hunter's canal) until it reaches the opening in the adductor magnus. Here it is covered by the sartorius muscle and the subjacent aponeurosis, in addition to the integuments and the superficial and deep fasciæ. Beneath it are the pectineus, the adductor brevis in part, the adductor longus, and a small piece of the adductor magnus. On the outer side is the vastus internus.

connections,

position of veins and

External to the artery and close to it is the femoral vein; and in the integuments oftentimes an offset of the saphenous passes across the line of the arterial trunk.

saphenous nerve.

Crossing over the artery from the outer to the inner side is the internal saphenous nerve, which is beneath the aponeurosis before noticed, but is not contained within the areolar sheath of the vessels.

The femoral artery may be divided.

Splitting of the artery. Occasionally the femoral artery is split into two below the origin of the profunda. Four examples of this peculiarity have been met with; but, in all, the trunks were blended into one above the opening in the adductor muscle.

Branches.

Branches. One named branch—anastomotic, and muscular offsets, spring from this part of the artery.

Anastomotic;

The *anastomotic branch* (fig. 196, *k* arter. anastomotica magna) arises close to the opening in the adductor muscle, and divides at once into two pieces, superficial and deep:—

superficial and

The superficial offset (*n*) continues with the saphenous nerve to the lower border of the sartorius, and piercing the fascia lata, ramifies in the integuments.

deep piece.

The deep branch (*l*) is concealed in the fibres of the vastus internus, and descends in front of the tendon of the adductor magnus to the inner side of the knee-joint, where it anastomoses with the articular branches of the popliteal and anterior tibial arteries. A branch passes outwards from it in the substance of the vastus, and forms an arch in front of the lower end of the femur with an offset of the upper external articular artery; from this loop twigs descend to the joint.

Muscular branches.

Muscular branches. Branches for the supply of the muscles come mostly from the outer side of the femoral artery; they enter the sartorius, the vastus internus, and the adductor longus.

Femoral vein.

The FEMORAL VEIN corresponds closely with the femoral artery in its connections and in its branches.

To expose muscles on front of the femur.

Dissection. The femoral artery and vein are to be cut across below the origin of the profunda, and are to be thrown downwards preparatory to the deeper dissection. Afterwards all the fat, and all the veins, are to be carefully removed from amongst the branches of the profunda artery and anterior crural nerve. Unless this dissection is fully carried out, the upper part of the vastus internus will not be prepared for learning.

The TENSOR VAGINÆ FEMORIS (fig. 196, [L]) occupies the upper third of the thigh, and is the smallest and most external of the outer set of muscles. It takes *origin* from the front of the crest of the hip bone at the outer aspect; from the anterior upper iliac spine, and from the notch between this and the inferior spine as far as the attachment of the sartorius. Its fibres form a fleshy belly about two inches wide, and are *inserted* into the fascia lata about three inches below, and rather in front of the line of the great trochanter of the femur.

Tensor vaginæ femoris arises from pelvis, ends in fascia lata.

At its origin the muscle is situate between the sartorius and the gluteus medius. Beneath it are the ascending offsets of the external circumflex artery; and a branch of the superior gluteal nerve enters its under surface. A strong sheath of fascia surrounds the muscle.

Parts around.

Action. Supposing the limb moveable the muscle abducts the thigh, making tense at the same time the fascia lata; and finally it will help in rotating inwards the femur.

Use on limb;

When the limb is fixed it will support the pelvis, and assist in balancing the same on the femur in walking.

on pelvis.

Dissection. After the tensor has been learnt, the slip of fascia extending from it to the knee may be cut through; and when it is detached from the muscles around, the head of the rectus may be followed upwards to the pelvis.

Cut through the muscle.

The TRICEPS EXTENSOR of the knee (fig. 195) consists of three fleshy parts or heads, outer (vastus externus), inner (vastus internus), and middle (rectus), which are united below in a common tendon.

Muscle on front of thigh.

The RECTUS FEMORIS gives rise to a fleshy prominence on the front of the thigh (fig. 195, [13]). At its *origin* from the pelvis the muscle consists of two tendinous pieces:—one arises from the anterior inferior iliac spinous process; the other (to be afterwards seen) is fixed into a depression on the back of the hip bone, close above the acetabulum. The fleshy fibres terminate inferiorly in another tendon, which joins the aponeuroses of the other two muscles in the common tendon.

Rectus has origin at the pelvis, double, insertion into common tendon.

The rectus is larger at the middle than at the ends; and its fibres are directed from the centre to the sides, as in a quill, giving rise to that condition called penniform. It is subcutaneous, except above where it is overlaid by the sartorius. It conceals branches of the external circumflex artery and anterior crural nerve, and rests on the vasti. The upper tendon of the rectus reaches farthest on the anterior surface where the sartorius touches, whilst the lower tendon is most extensive on the posterior aspect, or towards the subjacent vasti.

The muscle is penniform, and superficial, except above.

Dissection. To see the remaining muscles, cut across the rectus near the lower end, and raise it without injuring the branches of vessels and nerves beneath. The muscular mass on the front of the femur is to be divided into two, above, along the situation of some descending vessels and nerves: the part external to the vessels is the vastus externus, and the larger mass, internal to them, is vastus internus.

Cut the rectus, and separate the vastus externus above,

and below from inner vastus.

To make the lower separation of the two, look to the outer aspect of the thigh about half way down, where the vertical fibres of the vastus externus cross others (deeper) of the inner vastus, which pass obliquely inwards: sink here the handle of the scalpel between these till it meets the line of division above.

Vastus externus is thin at the origin;

The VASTUS EXTERNUS has a very narrow attachment to the femur in comparison with its size. It takes *origin* along the upper half of the femur, by a piece from half an inch to an inch thick, which is attached to the root of the neck of the femur, and the fore and outer parts of the root of the great trochanter; to the line connecting the trochanter with the linea aspera; and to the upper half of the linea aspera, and the contiguous external intermuscular septum. Inferiorly the fibres of the muscle end in an aponeurosis which blends with the tendons of the rectus and vastus internus in the common tendon, and sends a slip to the outer edge of the patella.

but is thicker below.

The muscle is pointed at the upper end; but enlarged below where it produces the prominence on the outer side of the thigh.

Parts in contact with the surfaces.

Its cutaneous surface is aponeurotic above, and is covered by the rectus, tensor vaginæ femoris, and gluteus muscles. The deep surface rests on the vastus internus, and receives branches of the external circumflex artery and anterior crural nerve.

Vastus internus and crureus.

The VASTUS INTERNUS (fig. 194, E) forms the large head of the extensor.* The fleshy mass arises from the anterior and two lateral surfaces of the shaft of the femur, except where the vastus externus is attached, and its limits may be thus indicated:—Upwards it reaches as far as the anterior intertrochanteric line; downwards, in the middle, to about two inches from the articular end of the femur; and laterally to both intermuscular septa. At the lower end of the muscle the fibres terminate in an aponeurosis, which blends in the common tendon of insertion, and is attached to the patella lower than the vastus externus.

One mass.

Its origin:

insertion by a common tendon.

Upper part deep, lower superficial.

The muscular mass is buried above beneath the sartorius and rectus muscles; but the lower part is superficial, and projects more than the vastus externus: some of the lowest fibres are almost transverse, and will be able to draw inwards the patella. The adductor muscles are almost inseparably joined with this vastus along the attachment to the linea aspera.

Lay bare common tendon of the extensor.

Dissection. The tendon of the extensor will appear by dividing along the middle line of the patella and knee joint a thin aponeurotic layer, which is derived from the lower fleshy fibres of the muscle, and covers the joint. On reflecting inwards and outwards that fibrous layer the tendon will be laid bare to its insertion into the tibia.

Tendon of the extensor:

attachments,

The *tendon* of the *extensor muscles* of the leg is common to the rectus, the vastus externus, and vastus internus. It is placed in front of the knee joint, to which it serves the office of an anterior ligament. Wide above where the muscular fibres terminate, it

* Sometimes the part of the mass, inside a line continued upwards from the inner border of the patella, is named *crureus*: naturally there is not any separation at that spot.

narrows as it descends over the joint, and is inserted inferiorly into the prominence of the tubercle of the tibia, and into the bone below it for an inch : close to its attachment to the tibia a synovial bursa is beneath it. In it the patella is situate, some few scattered aponeurotic fibres passing over the cutaneous surface, but none being continued over the articular surface of the bone. (See Ligament of the Patella, p. 700.)

bursa beneath,

From the lower part of the muscle a superficial aponeurotic expansion is derived : this prolongation, which is strongest on the inner side, is united with the fascia lata and the other tendinous offsets to form a capsule in front of the joint, and is fixed below to the heads of the tibia and fibula.

expansion over it.

Subcrureus muscle. Beneath the strong fibres of the vastus, near the knee joint, is a thin layer of pale fibres, which is but a part of the inner vastus, separated from the rest by areolar tissue. Attached to the femur in the lower fourth, and often by an outer and inner slip, it ends in aponeurotic fibres on the synovial sac of the knee joint.

Small subcrureus muscle ; ends on the synovial sac.

Action. All three heads of the triceps extend the knee joint when the tibia is moveable ; and the rectus can flex the hip joint over which it passes. The fleshy bellies are strong enough to break the patella transversely over the end of the femur, or to rupture sometimes the common tendon.

Use with tibia moveable :

When the tibia is fixed the vasti will bring forwards the femur, and straighten the knee, as in walking or standing ; and the rectus will prop the pelvis on the femur, or assist in moving it forwards in stooping.

with tibia fixed :

The subcrureus contracts in extension of the knee, and elevates the synovial membrane above the patella.

how subcrureus acts.

Intermuscular septa. The processes of the fascia lata, which limit laterally the extensor muscle of the knee, are thus named, and are fixed to the linea aspera and the lines leading to the condyles of the femur.

Intermuscular septa are two.

The *external* septum is the strongest, and reaches from the outer condyle of the femur to the insertion of the gluteus maximus. It is situate between the vastus internus and externus on the one side, and the short head of the biceps on the other, to which it gives origin ; and it is perforated near the outer condyle by the upper external articular vessels and nerve.

The outer is the strongest ;

The *inner* partition is very thin along the side of the vastus internus ; and its place is supplied by the strong tendon of the adductor magnus between the inner condyle and the linea aspera : the internal articular vessels are transmitted through it to the front of the knee joint.

the inner is indistinct.

The EXTERNAL CIRCUMFLEX ARTERY (fig. 195, [4]) is the chief vessel for the supply of the muscles of the front of the thigh. It arises from the outer side of the profunda (deep femoral) artery, but often from the femoral trunk. It is directed outwards through the divisions of the anterior crural nerve, and beneath the sartorius and rectus muscles to the outer part of the thigh, where it ends in branches. Offsets are given from it to the rectus and sartorius ;

External circumflex artery.

Its branches are—

and its terminal muscular branches consist of ascending, transverse, and descending :—

ascending, The *ascending branch* is directed beneath the tensor vaginæ femoris to the back of the hip bone, where it anastomoses with the gluteal artery, and supplies the contiguous muscles.

transverse, The *transverse*, the smallest in size, divides into two which perforate the vastus externus, and anastomose with arteries on the back of the thigh.

and descending. The *descending branch* is the largest, and ends in pieces which are distributed to the vasti muscles. One considerable branch enters the outer part of the vastus internus, and reaching the knee, anastomoses on this joint with the external articular arteries; a small offset courses over the muscle with a nerve to the joint.

Nerve of the front of the thigh is divided. The ANTERIOR CRURAL NERVE (fig. 195, [8]) of the lumbar plexus (p. 542) supplies the muscles, and most of the teguments of the front of the thigh, and the integuments of the inner side of the leg. Soon after the trunk of the nerve leaves the abdomen it is flattened, and is divided into superficial and deep pieces.

From its superficial part arise— A. The *superficial* part ends in three tegumentary branches :—the middle, and internal cutaneous of the thigh, and great saphenous.

middle cutaneous. The *middle cutaneous nerve* (fig. 190, [2]) perforates the fascia lata, sometimes also the sartorius, about three inches below Poupart's ligament, and extends to the knee (p. 609).

Internal cutaneous, which has The *internal cutaneous nerve* (fig. 190, [3]) sends two or more small twigs through the fascia lata to the integument of the upper third of the thigh, and then divides in front of the femoral artery, or on the inner side, into the two following branches, anterior and inner. Sometimes these branches arise from the anterior crural trunk at separate spots :—

anterior and inner branch. The anterior branch ([3]) is directed to the inner side of the knee. As far as the middle of the thigh it lies over the sartorius, but it then pierces the fascia lata, and ramifies in the integuments (p. 609).

The inner branch remains beneath the fascia lata as far as the knee (p. 609). Whilst underneath the fascia the nerve lies along the inner border of the sartorius and joins in a plexus, about the middle of the thigh, with offsets of the obturator, and nearer the knee, with a branch of the internal saphenous nerve.

Internal saphenous nerve becomes cutaneous at the knee; has a communicating The *internal saphenous nerve* (fig. 195) is the largest of the three superficial branches. In the thigh the nerve takes the course of the deep blood-vessels, and is continued along their outer side, beneath the aponeurosis covering the same, as far as the opening in the adductor magnus muscle. At that spot the nerve passes from beneath the aponeurosis, and is prolonged under the sartorius muscle to the upper part of the leg, where it becomes cutaneous (fig. 190, [4]). It supplies two offsets whilst it is beneath the fascia in the thigh :—

A communicating branch arises about the middle of the thigh, and crosses inwards beneath the sartorius to join in the plexus of the internal cutaneous and obturator, or with the internal cutaneous nearer the knee : this branch is often absent.

The patellar branch springs from the nerve near the knee joint, and perforating the sartorius muscle and the fascia lata, ends in the integument over the knee (fig. 190, [5]). and a patellar offset.

B. The *deep* or *muscular* part of the anterior crural nerve (fig. 195) gives branches to all the muscles of the front of the thigh, except the tensor vaginæ femoris; and it supplies also an offset to one of the adductor muscles, viz., the pectineus. From the deep part arise

A slender *nerve* (fig. 193, [2]) crosses beneath the femoral artery, and enters the anterior surface of the *pectineus:* sometimes there are two. branches to pectineus;

Branches to the *sartorius* are furnished by the middle, or by the internal cutaneous nerve, whilst it is in contact with that muscle. sartorius;

A *nerve* enters the under surface of the *rectus*, and divides into branches as it is about to penetrate the fibres. rectus;

The *nerve* to the *vastus externus* separates into two or more pieces as it enters the muscle. From one of these an *articular* filament is continued downwards to the knee joint, which it enters on the anterior aspect. vastus externus and knee joint;

The *nerve* to the *vastus internus* (fig. 195) is nearly as large in size as the internal saphenous, in common with which it often arises. To the upper end of the vastus it furnishes one or more branches, and is then continued as far as the middle of the thigh, where it ends in offsets to the muscle and the knee joint. and vastus internus,

Its articular branch is prolonged on or in the vastus, and on the tendon of the adductor magnus to the inner side of the knee joint; and it is distributed over the synovial membrane on the front of the articulation. This small nerve accompanies the deep branch of the anastomotic artery (p. 624). with articular offset to knee.

A *branch* of nerve to the *tensor vaginæ femoris* is derived from the superior gluteal (p. 644); it enters the under surface of the muscle, and extends nearly to the lower end. Nerve of tensor vaginæ.

Directions. After the examination of the muscles of the front of the thigh, with their vessels and nerves, the student is to learn the adductor muscles, and the vessels and nerves which belong to them. Take next the adductors.

PARTS ON THE INNER SIDE OF THE THIGH.

The muscles in this position are the three adductors,—longus, brevis, and magnus, with the gracilis and pectineus; these have the following position with respect to one another. Internal to all and the longest, is the gracilis. Superficial to the others, are the pectineus and the adductor longus; and beneath the last two are the short adductor and the adductor magnus. The adductor muscles and their position.

In connection with the muscles, and supplying them are the profunda artery (of the femoral) and its branches, with the accompanying vein. Vessels.

The obturator nerve lies amongst the adductor muscles, and furnishes branches to them. Nerve.

Dissection. For the preparation of the muscles, the investing Dissection

of adductor muscles.

fascia and tissue are to be taken away; and the two superficial adductors are to be separated from one another.

Nerves.

Let the student be careful of the branches of the obturator nerve in connection with the muscles, viz., those entering the fleshy

Fig. 196.*

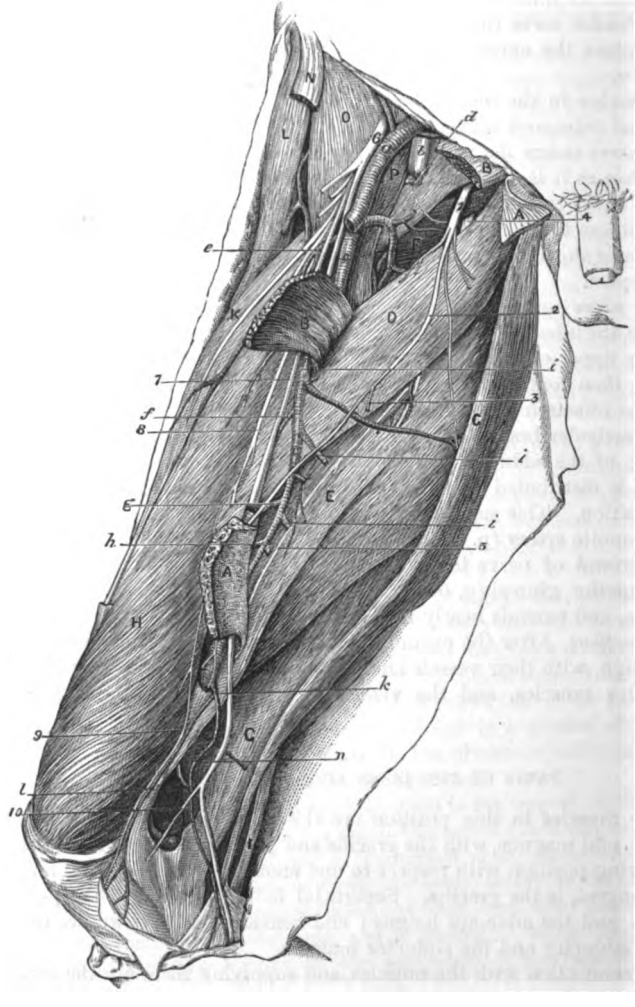

* Deep dissection of the adductor muscles with their vessels and nerves. (Illustrations of Dissections.) *Muscles:* A. Adductor longus, cut. B. Pectineus, cut. C. Gracilis. D. Adductor brevis. E. Adductor magnus. F. Obturator externus. G. Semimembranosus. H. Vastus internus. K. Rectus femoris. L. Tensor fasciæ latæ. N. Piece of the Sartorius. O. Iliacus.

fibres, and one issuing beneath the adductor longus, to join the plexus at the inner side of the thigh.

Lastly, should any fat and veins be left with the profunda and its branches, they must be removed. Remove veins.

The GRACILIS reaches from the pelvis to the tibia (fig. 196, C), and is fleshy and ribbon-like above, but tendinous below. The muscle *arises* by a thin aponeurosis, two or three inches in depth, from the pubic border of the hip bone close to the margin, viz., opposite the lower half of the symphysis, and the upper part of the pubic arch. Inferiorly it is *inserted* by a flat tendon, about one third of an inch wide, into the inner surface of the tibia, beneath and close to the sartorius. Gracilis takes origin from the pelvis, is inserted into tibia.

The muscle is superficial throughout. For two thirds of the thigh it is flattened against the adductors brevis and magnus, so as to have its borders directed forwards and backwards; and in the lower third, it intervenes between the sartorius and semi-membranosus muscles, and helps to form the inner boundary of the popliteal space. At its insertion the tendon is nearer the knee than that of the semitendinosus, though at the same depth from the surface, and both lie over the internal lateral ligament; and from the tendon an expansion is continued to the fascia of the leg, like the sartorius. A bursa separates the tendon from the ligament, and projects above it to the sartorius. Position to other muscles.

Action. It bends the knee joint if the tibia is not fixed, rotating in that bone; and then brings the moveable femur towards the middle line with the other adductors. Use on knee joint and femur,

Supposing the foot resting on the ground the gracilis will aid in propping the pelvis on the limb. on pelvis.

The PECTINEUS (fig. 194, F) is the highest of the muscles directed from the pelvis to the inner side of the femur. It has a fleshy origin from the ilio-pectineal line of the hip-bone, and from the triangular smooth surface in front of that line; and it is *inserted* inferiorly by a tendon, about two inches in width, into the femur behind the small trochanter, and into the upper part of the line which extends from that process to the linea aspera. Pectineus. Origin from pubes, inserted into femur.

The muscle is twisted, so that the surfaces which are directed forwards and backwards near the pelvis, are turned inwards and outwards at the femur. One surface is in contact with the fascia lata; and the opposite touches the obturator muscle and nerve, and the adductor brevis. The pectineus lies between the psoas and the adductor longus; and the internal circumflex vessels pass between its outer border and the psoas. Muscle is twisted; surfaces; parts on the sides.

P. Psoas. *Vessels:* *a.* Femoral artery, and *b*, femoral vein. *c.* Trunk of the profunda. *d.* Internal, and *e*, external circumflex. *f.* First, *g*, second, and *h*, third perforating. *i.* Muscular and anastomotic of the profunda. *k.* Anastomotic of the femoral, with *l*, the articular, and *n*, the cutaneous piece. *Nerves:* 1. Obturator, joined by the accessory obturator nerve, with 2, the superficial, and 4, the deep part. 3. Cutaneous branch of the obturator. 5. Articular branch to the knee from the deep piece. 6. Anterior crural nerve. 7. Internal saphenous, and 10, its patellar branch. 8. Nerve to the vastus internus, and 9, its articular branch to the knee.

Use on femur free and fixed.

Action. It adducts the limb and bends the hip joint. When the femur is fixed it can support the pelvis in standing; or it can draw forwards the pelvis in stooping.

Adductor longus extends from pelvis to femur.

The ADDUCTOR LONGUS lies below the pectineus (fig. 194, [G]), and is triangular in form, with the apex at the pelvis and the base at the femur. It *arises* by a narrow tendon from the front of the pubes below the angle of union of the crest and the symphysis; and it is *inserted* into the inner edge of the linea aspera.

Its connections with muscles and vessels.

This muscle is situate between the gracilis and the pectineus, and forms part of Scarpa's triangular space. Its anterior surface is covered near the femur by the femoral vessels and the sartorius: the posterior rests on the other two adductors, on part of the obturator nerve, and on the deep femoral artery. Aponeurotic bands connect the tendon of insertion with the adductor magnus and vastus internus.

Use on femur,

Action. With the femur moveable, it will flex the hip-joint, and with the aid of the other adductors will carry inwards the limb, so as to cross the thigh bones. In walking it helps the other adductors to project the limb.

on pelvis.

With the femur fixed, the muscle props and tilts forwards the pelvis.

Dissection of accessory obturator nerve:

Dissection. The adductor brevis muscle, with the obturator nerve and the profunda vessels, will be arrived at by reflecting the two last muscles. On cutting through the pectineus near the pubes, and throwing it down, the dissector may find occasionally the small accessory nerve of the obturator which turns beneath the outer border; if this is present, its branches to the hip joint and the obturator nerve are to be traced out. The adductor longus is then to be divided near its origin, and raised with care, so as not to destroy the branches of the obturator nerve beneath: its tendon is to be detached from that of the adductor magnus beneath it, to see the branches of the profunda artery.

cut adductor longus,

adductor brevis:

Now the adductor brevis will be laid bare. A part of the obturator nerve crosses over this muscle to the femoral artery, and sends an offset to the plexus at the inner side of the thigh: a deeper part of the same nerve lies beneath this adductor. The muscle should be separated from the subjacent adductor magnus, where the lower branch of the nerve with an artery issues. In this last step of the dissection the student should follow on and in the fibres of the adductor magnus a slender articular branch of the obturator nerve; this will be traced after to the knee (p. 655).

trace obturator nerve;

and nerve to knee joint.

Accessory obturator nerve.

The *accessory obturator nerve* * (Schmidt) is derived from the trunk of the obturator, near the lumbar plexus (p. 543), and passes from the abdomen over the brim of the pelvis. In the thigh it turns beneath the pectineus, and joins the superficial branch of the obturator nerve; it supplies an offset to the hip joint with the

* This small nerve is often absent; it was found only four or five times in nine or ten bodies which were examined by its discoverer. The name given to it by Schmidt refers to this irregularity, viz., nerv. ad obturatorem accessorius inconstans. Commentarius de Nervis Lumbalibus.

articular artery, and occasionally one to the under surface of the pectineus.

The ADDUCTOR BREVIS (fig. 196, D) has a thin fleshy and aponeurotic attachment, about two inches in depth, to the front of the hip bone with the gracilis. The muscle *arises* from the pubic border of the bone close to and outside the gracilis, reaching upwards as high as the adductor longus, and not quite so low as the gracilis. It is *inserted*, behind the pectineus, into all the line leading from the linea aspera to the small trochanter.

Adductor brevis is thin at the origin

and wide at the insertion.

In front of the muscle are the pectineus and the adductor longus, with the superficial piece of the obturator nerve, and the profunda artery; but it is gradually uncovered by the adductor longus below, and the contiguous borders of the two are side by side at their insertion into the femur. Behind the muscle is the adductor magnus, with the deep piece of the obturator nerve and a branch of the inner circumflex artery. In contact with the upper border lies the obturator externus, F, and the internal circumflex artery passes between the two.

Parts in front,

behind,

and at upper border.

Action. This muscle adducts the limb with slight flexion of the hip joint, like the pectineus. And if it acts from the femur it will balance and move forwards the pelvis.

Use on femur free, and fixed.

The OBTURATOR NERVE (fig. 196, 1) is a branch of the lumbar plexus (p. 543), and supplies the adductor muscles of the thigh, as well as the hip and knee joints. The nerve issues from the pelvis through the aperture in the upper part of the thyroid foramen; and it divides in that opening into two pieces, which are named superficial and deep from their position with respect to the adductor brevis muscle.

Obturator nerve

is divided into two.

A. The *superficial* part (1) of the nerve is directed over the adductor brevis, but beneath the pectineus and the adductor longus, to the femoral artery, on which it is distributed; at the lower border of the last muscle it furnishes an offset or two to join in a plexus with the internal cutaneous and saphenous nerves (p. 628), and supply the teguments.*

The superficial part ends on femoral artery, and joins plexus in the thigh:

In the aperture of exit, this piece of the nerve sends outwards an *articular* twig to the hip joint with the joint-artery.

branches are to hip joint,

Muscular branches are furnished to the adductor longus, the adductor brevis, and the gracilis.

muscular to adductors.

B. The *deep piece* (4) of the obturator nerve pierces the fibres of the external obturator muscle, and, continuing beneath the adductor brevis, is consumed chiefly in the adductor magnus. The following offsets are supplied by it:—

Deep part of the nerve

Muscular branches enter the obturator externus as the nerve pierces it; others are furnished to the large, and sometimes to the short adductor.

ends in adductor magnus,

A slender *articular* branch (fig. 196, 5) enters the fibres of the adductor magnus, and passes through this near the linea aspera to

and gives branch to knee joint.

* In some bodies the superficial part of the nerve is of large size, and has a distribution similar to that of the inner branch of the internal cutaneous nerve, whose place it takes: in such instances it joins freely in the plexus.

reach the popliteal artery, by which it is conducted to the back of the knee joint: its termination is seen in the dissection of the popliteal space (p. 655).

Dissect profunda.

Dissection. To prepare the profunda artery and its branches, as far as they occupy the front of the thigh, it will be requisite to follow back the internal circumflex artery above the upper border of the adductor brevis, and to trace the perforating branches to the apertures in the adductors near the femur.

Profunda artery, origin, course, and ending.

The PROFUNDA (fig. 196, *c*) is the chief muscular artery of the thigh, and arises from the femoral about one inch and a half below Poupart's ligament (p. 619). At its origin the vessel is placed on the outer side of the parent trunk; but it is soon directed inwards beneath the femoral vessels to the inner side of the femur, and ends at the lower third of the thigh in a small branch that pierces the adductor magnus.

Parts around.

Where the vessel lies in the triangular space of the thigh it rests on the iliacus muscle. But on the inner side of the femur it is parallel to the femoral artery, though deeper in position; and it is placed first over the pectineus and adductor brevis, and thence to its termination between the adductors longus and magnus.

Branches to muscles of the thigh join freely.

Its branches are numerous to the surrounding muscles on the front and back of the thigh, and maintain free anastomoses with other vessels of the thigh and leg (p. 659): through these communications the blood finds its way to the lower part of the limb when the chief artery is obliterated either above or below the origin of the profunda. The named *branches* are these:—

The named branches are—

The *external circumflex* artery (fig. 196, *e*) has been described in the dissection of the muscles of the front of the thigh (p. 627).

External circumflex,

The *internal circumflex* branch (fig. 196, *d*) arises from the inner and posterior part of the profunda, and turns backwards between the psoas and pectineus, but above the adductor brevis and magnus. Opposite the small trochanter it ends in two branches, which will be seen in the dissection of the buttock (p. 648). It supplies the undermentioned offsets to the inner side of the thigh:—

Internal circumflex,

ends on back of thigh,

supplies hip joint and muscles.

An articular artery may enter the hip joint through the notch in the acetabulum.

At the border of the adductor brevis two muscular branches arise:—one ascends to the obturator and the superficial adductor muscles; the other, which is larger, descends with the deep piece of the obturator nerve beneath the adductor brevis, and ends in this and the largest adductor.

Three perforating branches.

The *perforating branches*, three in number, pierce the tendons of some of the adductor muscles close to the linea aspera of the femur: they supply muscles on the back of the thigh, and wind round the thigh-bone to end in the vasti (p. 659).

First.

The *first* (*f*) begins opposite the lower border of the pectineus, and perforates the short and large adductors.

Second gives nutritious artery.

The *second* branch (*g*) arises below the middle of the adductor brevis, and passes through the same muscles as the preceding: from it a *nutritious* vessel is supplied to the shaft of the femur.

The *third* artery (*h*) springs from the deep femoral trunk below the adductor brevis, and is transmitted through the adductor magnus. Third.

The terminal branch of the profunda (fourth perforating) pierces the adductor magnus near the aperture for the femoral artery. And the ending is a fourth.

Muscular or *anastomotic branches* (*i*) to the back of the thigh (three or four in number) pass through the adductor magnus at some distance from the linea aspera, and end in a chain of anastomoses in the ham-strings (p. 659). Anastomotic branches.

The PROFUNDA VEIN results from the union of the different branches corresponding with the offsets of its companion artery. It accompanies closely the artery of the same name, to which it is superficial, and ends above in the femoral vein. Profunda vein.

Dissection. To bring into view the remaining muscles, viz., adductor magnus, obturator externus, and the psoas and iliacus insertion, the adductor brevis is to be cut through near the pelvis, and to be thrown down. Then the investing layer of fascia and areolar tissue is to be removed from each muscle. Cut through adductor brevis.

After the adductor magnus has been learnt, detach a few of the upper fibres to examine the obturator externus.

The ADDUCTOR MAGNUS (fig. 126, E) is narrow at the pelvis, and wide at the femur. It is triangular in form, with its base directed upwards, one side being attached to the femur, and the other free at the inner side of the thigh. Adductor magnus;

The muscle arises along the pubic arch of the innominate bone outside the other adductors, reaching from the symphysis to the lower part of the ischial tuberosity. The anterior fibres diverge from their origin, being horizontal above but more oblique below, and are *inserted* (from above down) into the line from the great trochanter to the linea aspera; into the linea aspera; and into the line leading from that crest of bone to the inner condyle for about an inch. The posterior fibres from the ischial tuberosity are vertical in direction, and end at the lower third of the thigh in a tendon, which is inserted into the inner condyle of the femur, and is connected by a fibrous expansion to the inner condyloid ridge. origin is narrow; fibres diverge to their insertion, some being horizontal, others vertical.

The muscle consists of two parts, which differ in their characters. The anterior one, thin and fleshy, forms a septum between the other adductors and the muscles on the back of the thigh; but the posterior piece, partly fleshy and partly tendinous, constitutes the inner thick margin of the muscle. On the anterior surface are the other two adductors and the pectineus, with the obturator nerve and the profunda vessels. The posterior surface touches the ham-string muscles and the great sciatic nerve. In contact with the upper border are the obturator externus and the quadratus femoris, with the internal circumflex vessels; and along the inner border lie the gracilis and the sartorius. At its attachment to the femur the muscle is closely united with the other adductors, particularly the adductor longus, and is there pierced by apertures for the passage of the femoral and perforating arteries. and form two parts. Connections of surfaces, and borders. Insertion into femur.

Action. This muscle is used as an adductor, but chiefly as a pro- Use on femur

jector forwards of the femur in walking: in the last office it receives help from the other adductors internally, and from the gluteus medius and minimus externally.

and pelvis. The femur being fixed it will act powerfully in keeping the pelvis erect on the head of the thigh bone.

Opening for the vessels; The *opening* in the adductor for the transmission of the femoral vessels into the popliteal space is tendinous at the anterior, but fleshy at the posterior aspect. It is situate at the point of junction of the middle with the lower third of the thigh, and is larger than is necessary for the passage of the vessels. On the boundaries. outside it is bounded by the vastus internus; and on the inside by the tendon of the adductor magnus, with some fibres added from the tendon of the long adductor.

Psoas and iliacus in the thigh. The PSOAS and ILIACUS (fig. 196) arise separately in the abdomen (p. 537), but are united in the thigh,—the conjoined portion of the muscles lying beneath Poupart's ligament. The psoas, P, is in- Insertion into femur. *serted* by tendon into the small trochanter of the femur; and the fleshy iliacus, O, joins partly the tendon of the psoas, but the rest of its fibres are fixed into a special triangular surface of bone in front of and below the trochanter.

Parts around. Beneath the ligament the muscles occupy the interval between the ilio-pectineal eminence and the anterior superior iliac spinous process,—the iliacus resting on a small bursa; and below the pelvis the mass covers the capsule of the hip joint, and a larger intervening bursa. On the front of the psoas is the femoral artery, and between the two muscles lies the anterior crural nerve. The pectineus and the internal circumflex vessels are contiguous to the inner border; and the sartorius and vastus internus touch the outer edge.

Use. *Action.* These muscles act as flexors of the hip joint; and their use on the spinal column is given with the description in the abdomen (p. 538).

Obturator externus; The OBTURATOR EXTERNUS (fig. 196, F) is triangular in form, with the base at the pelvis and the apex at the femur. The fibres of origin, the muscle take *origin* from the outer surface of the obturator membrane for the anterior half; and from the bony circumference of the thyroid foramen for the anterior half or more,—the attachment being an inch wide opposite the symphysis pubis. The fibres insertion. are directed obliquely backwards to be *inserted* by a tendon into the pit at the root of the great trochanter.

The adductors cover it, This muscle is concealed by the pectineus, and adductor brevis and magnus. It covers the obturator membrane and vessels, and is pierced by a branch of the obturator nerve. As it winds back it and it touches hip joint. is in contact with the inner and lower surfaces of the hip joint. The insertion of the muscle will be seen in the dissection of the Buttock (p. 648).

Use. *Action.* The muscle is an external rotator of the thigh: and its action will be given in full with the other muscles of the same group in the Buttock (p. 649).

Detach obturator. *Dissection.* By detaching a small piece of the obturator muscle

from the pelvis, the branches of the artery and nerve of the same name will be seen amongst its fibres. A better view will be obtained if the dissection of the vessel and nerve is deferred till after the limb is detached.

The *obturator artery* is a branch of the internal iliac (p. 563), and enters the thigh through the top of the thyroid foramen. In the aperture the artery divides into two pieces, which form a circle on the obturator membrane beneath the muscle :— Obturator artery divides into two, upper and

The upper branch extends along the inner half of the membrane; and the lower, perforating the membrane below the level of the other, turns downwards and forms a circle by uniting with the upper branch. An *articular* twig to the hip joint is supplied from the lower branch. lower branch: this gives articular twig, and

Muscular offsets of the artery are furnished to the obturator muscles, and some small twigs reach the upper end of the adductors. muscular.

Branches of *nerve* to the external obturator muscle come from the deep portion of the obturator, and perforate the membrane with the lower branch of the artery. Branches of the nerve.

Section II.

THE BUTTOCK, OR THE GLUTEAL REGION.

Directions. Both this Section and the following one (to p. 665), are to be completed by the student in the time appointed for the body to lie in the prone position. Directions.

Position. During the dissection of the back of the thigh the body is placed with the face down ; and the pelvis is to be raised by blocks, until the lower limbs hang almost vertically over the end of the dissecting table. When the body is turned, the points of bone marking posteriorly the limit between the thigh and the abdomen can be better ascertained. Position of the body.

Dissection. The integument is to be raised from the buttock by means of the following incisions :—One is to be made along the iliac crest of the hip bone, and is to be continued in the middle line of the sacrum to the tip of the coccyx. Another is to be begun where the first terminates, and is to be carried outwards across the thigh till it is about six inches below the great trochanter. The flap of skin thus marked out is to be thrown down. Take up the skin :

Many of the cutaneous nerves of this region will be found in the fat along the line of the iliac crest (fig. 197). Thus in front, but rather below the crest, are branches of the external cutaneous, if these have not been cut in the dissection of the thigh. Crossing the crest towards the fore part is a large offset of the last dorsal nerve ; and usually farther back, but close to the bone, a smaller branch from the ilio-hypogastric nerve. In a line with the outer border of the erector spinæ, are two or three branches of the lumbar nerves. seek cutaneous nerves on the crest.

and by side of sacrum: By the side of the sacrum and coccyx two or three offsets of the sacral nerves are to be looked for beneath the fat.

other nerves of small sciatic below, The remaining cutaneous nerves are derived from the small sciatic, and must be sought beneath the fat along the line of the lower incision, where they come from underneath the gluteus maximus. A few turn upwards over that muscle; the rest are directed down the thigh, and one (inferior pudendal, (fig. 197, 5), bends below the ischial tuberosity to reach the perinæal space.

cutaneous arteries. Cutaneous arteries accompany all the nerves, and will serve as guides to their situation.

Sources of the cutaneous nerves. CUTANEOUS NERVES (fig. 197). The nerves distributed in the integuments of the buttock are small but numerous, and are derived from the last dorsal nerve; from branches of the lumbar and sacral plexuses; and from the spinal nerves (posterior primary pieces).

From last dorsal nerve. The *last dorsal nerve* (8) supplies the buttock by means of its lateral cutaneous branch (p. 450). This offset perforates the muscles of the abdomen, and crosses the front of the iliac crest to be distributed over the fore part of the gluteal region, as low as the great trochanter.

From lumbar plexus, *Nerves of the lumbar plexus.* Parts of two nerves of the lumbar plexus (p. 541), viz. ilio-hypogastric and external cutaneous, are spent in the integuments of this region.

through ilio-hypogastric, and The *iliac branch* of the ilio-hypogastric (7) crosses the iliac crest in front of the branches from the lumbar nerves, lying generally in a groove in the bone, and extends only a short distance below the crest.

external cutaneous. *Offsets* of the *external cutaneous* nerve of the thigh bend backwards to the integuments above the great trochanter, and cross the ramifications of the last dorsal nerve.

From lumbar *Branches of the lumbar nerves* (6). The offsets of the posterior primary pieces of the *lumbar nerves* (p. 396) are two or three in number, and cross the crest of the hip bone near the anterior edge of the erector spinæ: they ramify in the integuments of the middle of the buttock, and some branches may be traced nearly to the trochanter major.

and sacral nerves. The *branches* of the *sacral nerves* (5) perforate the gluteus maximus near the sacrum and coccyx, and are then directed outwards for a short distance in the integuments over the muscle. These offsets are usually two in number: the largest is opposite the lower end of the sacrum, and the other by the side of the coccyx.

From sacral plexus, through small sciatic. *Small sciatic* (1). This nerve of the sacral plexus (p. 566) sends superficial branches to the buttock. Its cutaneous offsets appear along the lower border of the gluteus maximus, accompanied by superficial branches of the sciatic artery: two or three ascend round the edge of the muscle, and are lost in the integuments of the lower part of the buttock; the remaining branches (2) descend to the thigh, and will be afterwards noticed on it (p. 646).

Clean *Dissection.* The thin and unimportant deep fascia of this region

may be disregarded, in order that the great gluteal muscle, which is the most difficult in the body to clean, may be well displayed. To lay bare the muscle, let the student turn aside the cutaneous

gluteus maximus:

Fig. 197.*

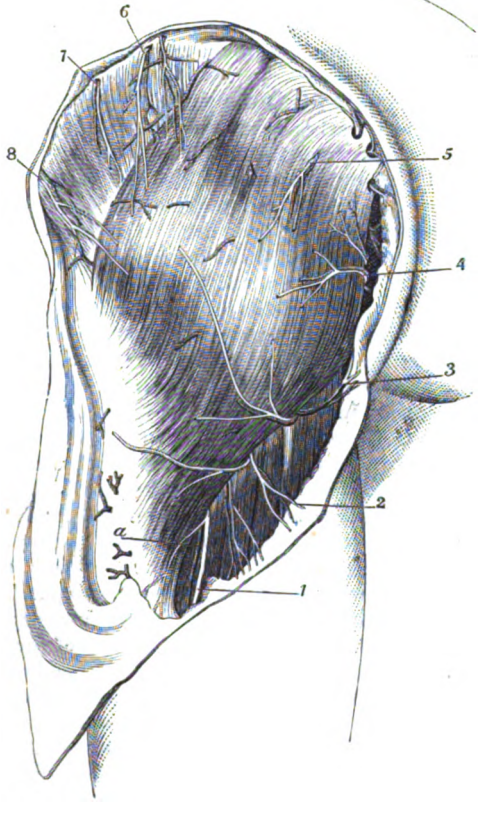

nerves, and adduct and rotate inwards the limb to make tense the muscular fibres. Having cut through the fat and fascia from the origin to the insertion, let him carry the scalpel along one bundle

mode of proceeding.

* Superficial view of the buttock of the left side (Illustrations of Dissections). A. Gluteus maximus muscle, with the gluteus medius projecting above it. *a*. Continuation of small sciatic artery along the back of the thigh. *Nerves* and *vessels*, most of them cut from the teguments: 1. Small sciatic nerve—the trunk; 2, its cutaneous thigh branches; and 3, inferior pudendal. 4. Small sciatic offsets in the perinæum. 5. Cutaneous of the sacral. 6. Offsets of the lumbar nerves. 7. Ilio-hypogastric. 8. Branch of the last dorsal.

of fibres at a time in the direction of a line from the sacrum to the femur, until all the coarse fasciculi are cleaned. If the student has a right limb, it will be more convenient to begin the dissection at the upper border; but if a left limb, at the lower margin of the muscle.

Fascia of the buttock is thin and unimportant.

The *fascia of the buttock* is a prolongation of that enveloping the thigh, and is fixed to the crest of the hip bone, and to the sacrum and coccyx. It is much thicker in front of, than on the gluteus maximus, and gives attachment anteriorly to the gluteus medius which it covers. At the edge of the gluteus maximus, the fascia splits to incase the muscle.

Gluteus maximus.

The GLUTEUS MAXIMUS (fig. 197, A) is the most superficial muscle of the buttock, and reaches from the pelvis to the upper part of the femur.

Origin above from pelvis;

Its *origin* from the pelvis is fleshy, and is connected with bone and with aponeurosis:—Thus, the muscle is attached, from above down, to the posterior third of the iliac crest, and to a special impression on the hip bone below it; next, to the aponeurosis covering the multifidus spinæ muscle; then to the back of the lowest piece of the sacrum, and the back of the coccyx; and lastly to the great sacro-sciatic ligament. From this extensive origin the fibres are directed outwards to their *insertion*:—About two thirds of the upper fibres, and a few of the lowest, end in the fascia lata of the outer side of the thigh: and the remainder are fixed for three inches into the lower part of the line leading from the linea aspera to the great trochanter of the femur.

Inserted below into the femur.

Connections of the surfaces

The gluteus forms the prominence of the buttock, and resembles the deltoid muscle of the arm in the situation, and in the coarseness of its texture. Its cutaneous surface is covered by the common teguments and the investing fascia of the limb, and by the superficial nerves and vessels. The things in contact with the under surface will be seen when the muscle is cut through. The upper border overlays the gluteus medius. And the lower edge, which is longer and thicker than the upper, forms the fold of the nates, and bounds posteriorly the perinæal space; beneath the lower border the ham-string muscles and the sciatic vessels and nerves issue.

and borders.

Use on femur free,

Action. With the femur hanging the muscle extends the hip joint by putting back that bone, and abducts and rotates out the limb.

and fixed.

When the limb is fixed, and the body is raised from a sitting into a standing posture, the gluteus acts as an extensor of the articulation by moving back the pelvis.

In standing, and stooping;

In standing both muscles assist in keeping the pelvis balanced on its props; and in rising from stooping they are the active agents in bringing upright the pelvis. When the body is supported on one leg the muscle can draw the sacrum towards the femur, so as to turn the face to the opposite side.

standing on one leg.

Divide the gluteus maximus,

Dissection (fig. 198). The gluteus maximus is to be cut across near the pelvis, and without injury to the subjacent sacro-sciatic ligament to which the lower fibres are closely joined. The depth of the muscle will be ascertained by the fascia and some vessels beneath it. When this intermuscular layer is arrived at, the outer

piece of the gluteus is to be thrown towards its insertion, and the sciatic artery and nerves are to be detached from its under surface, though the branches of the gluteal vessels entering the muscle must be cut.

clean parts beneath,

The loose fat is to be taken away from the hollow between the pelvis and the trochanter, without injuring the vessels and nerves; and the several muscles are to be cleaned, the fibres of each being made tense at the time of its dissection by rotating the femur. The vessels, nerves, and muscles, which are to be defined, may be ascertained by referring to the enumeration below of the parts beneath the gluteus. In removing the areolar tissue from the ischial tuberosity and the great trochanter, the bursa on each prominence of bone will be observed.

dissect out sacral nerves.

Lastly the origin of the muscle is to be removed; and the sacral nerves are to be dissected out of the fleshy fibres, and to be followed to the surface of the great sacro-sciatic ligament, where they will be afterwards seen.

Parts covered by gluteus at its origin

Parts beneath the gluteus (fig. 198). At its origin the gluteus maximus rests on the pelvis, and conceals part of the hip bone, sacrum, and coccyx, also the ischial tuberosity with the origin of the hamstring muscles, L, and the great sacro-sciatic ligament, K.

and insertion;

At its insertion it covers the upper end of the femur, with the great trochanter, and the origin of the vastus externus, I. Between the muscle and each prominence of bone, viz. the tuberosity and the trochanter, is a large, loose synovial membrane; and between it and the vastus externus is another synovial sac.

and by the intervening piece of the muscle.

In the hollow between the pelvis and the femur the muscle conceals, from above downwards, the undermentioned parts:— First, a portion of the gluteus medius, A; and below it the pyriformis, B, with the superficial branch (*a*) of the gluteal vessels between the two. Coming from beneath the pyriformis are the sciatic vessels (*b*), and the large and small sciatic nerves ([3], [6]), which descend to the thigh between the great trochanter and the ischial tuberosity; and internal to the sciatic are the pudic vessels and nerve (*d*, [5]), and the nerve to the obturator internus muscle ([4]) with its vessels, which are directed inwards through the small sacro-sciatic notch. Still lower down is the tendon of the obturator internus muscle, D, with a fleshy fasciculus—the gemellus, C and E, —above and below it. Next comes the thin quadratus femoris muscle, G, with the upper part of the adductor magnus, H: at the upper border of the quadratus is the tendon of the obturator externus, F; and at the lower border, between it and the adductor, issues one of the terminal branches of the internal circumflex artery (*c*) with its veins.

Trace sacral nerves.

Dissection. Tracing back the offsets of the sacral nerves which perforate the gluteus, and removing a fibrous stratum which covers them, the looped arrangement of the first three nerves on the great sacro-sciatic ligament will appear. Finally the nerves may be followed inwards beneath the multifidus spinæ to the posterior sacral foramina.

The sacral nerves are united beneath gluteus:

Sacral nerves. The external pieces of the posterior primary branches of the first three sacral nerves, after passing outwards beneath the multifidus spinæ (p. 402), are joined by loops on the surface of the great sacro-sciatic ligament (fig. 120).

cutaneous offsets.

Two or three cutaneous offsets are derived from this intercom-

Fig. 198.*

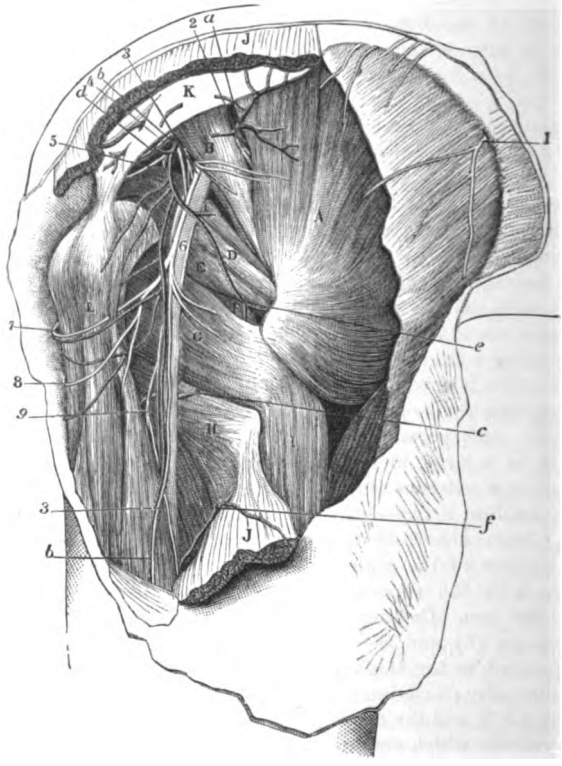

munication, and pierce the fibres of the gluteus maximus to be distributed on the surface (p. 638).

Gluteus medius

The GLUTEUS MEDIUS (fig. 198, A) is triangular in form, with its base at the innominate bone, and apex at the femur. It *arises* from

* Second view of the dissection of the buttock (Illustrations of Dissections). *Muscles:* A. Gluteus medius. B. Pyriformis. C. Upper gemellus. D. Obturator internus. E. Gemellus inferior. F. Obturator externus. G. Quadratus femoris. H. Adductor magnus. I. Vastus externus. J. Gluteus maximus, cut. K. Great sacro-sciatic ligament. L. Hamstring muscles. *Arteries:* *a*. Gluteal. *b*. Sciatic. *c*. Internal circumflex. *d*. Pudic. *e*. Anastomotic branch of sciatic. *f*. First perforating. *Nerves:* 1. Last dorsal. 2. Upper gluteal. 3. Small sciatic. 4. Nerve to the obturator internus. 5. Pudic. 6. Great sciatic. 7. Inferior pudendal. 8. Cutaneous of the thigh of small sciatic. 9. Muscular branch of great sciatic.

the outer surface of the hip bone between the crest and the superior curved line, except behind where there is a surface of bone free from muscular fibres; and many superficial fibres come from the strong fascia covering the front of the muscle. The fibres converge to a tendon, which is *inserted* into an impression across the outer surface of the great trochanter, extending from the tip behind to the root in front.

arises from hip bone,

and inserted into trochanter.

The superficial surface is concealed in part by the gluteus maximus; and the deep is in contact with the gluteus minimus, and the gluteal vessels and nerve. The anterior border lies over the gluteus minimus, and is in contact with the tensor of the fascia lata. The posterior is contiguous to the pyriformis, only the gluteal vessels intervening. A small bursa is interposed between the tendon of insertion and the trochanter.

Connections.

Action. The whole muscle abducts the hanging femur; and the anterior fibres rotate in the limb. In walking it is combined with the adductors in moving forwards the femur.

Use with limb hanging,

Both limbs resting on the ground the muscles assist in fixing the pelvis. In standing on one leg this gluteus will aid in balancing the pelvis on the top of the femur.

both limbs fixed: standing on one leg.

Dissection. When the gluteus medius is detached from the pelvis, and partly separated from the gluteus minimus beneath, the gluteal vessels and nerve will come into view. The two chief branches of the artery,—one being near the iliac crest, and the other lower down,—are to be traced through the fleshy fibres as the reflection of the gluteus is proceeded with; and the main piece of the nerve is to be followed forwards to the tensor vaginæ femoris muscle. The branches of the artery and nerve to the gluteus medius will be cut in removing that muscle.

Detach gluteus medius to see gluteal vessels and nerve.

The *gluteal artery* (fig. 198, *a*) is the largest branch of the internal iliac (p. 563), and issues from the pelvis above the pyriformis muscle. On the dorsum of the hip bone it ends in offsets which supply the gluteal muscles and the bone. Its named branches are superficial and deep:—

Gluteal artery is divided into two.

The *superficial branch* supplies offsets to the integuments, and some deeper twigs over the sacrum; it ends in the gluteus maximus, which it penetrates on the under surface.

Superficial branch.

The *deep branch* (fig. 199, *a*) is the continuation of the artery, and subdivides into two pieces which run between the two smaller glutei. One (*b*, superior) courses along the origin of the gluteus minimus (supplying mostly the medius) to the front of the iliac crest, where it anastomoses with the ascending branch of the external circumflex artery. The other portion (*c*, inferior) is directed forwards over the middle of the smallest gluteal muscle, with the nerve, towards the anterior lower iliac spine where it enters the tensor of the fascia lata, and communicates with the external circumflex branch (p. 628): many offsets are furnished to the gluteus minimus, and some pierce that muscle to supply the hip joint.

Deep branch: this has an upper and a lower piece.

Vein. The companion vein with the artery enters the pelvis, and ends in the internal iliac vein.

Gluteal vein.

Superior gluteal nerve is muscular.

The *superior gluteal nerve* (fig. 199,[1]) is a branch of the lumbo-sacral cord (p. 541). It accompanies the gluteal artery, and divides into two for the supply of the two smallest gluteal muscles: its lowest branch terminates anteriorly in the tensor vaginæ femoris, B.

Gluteus minimus.

The GLUTEUS MINIMUS (fig. 199, c) is triangular in shape, and *arises* from the dorsum of the hip bone between the superior and inferior curved lines, extending backwards as far as to a level with the middle of the hip joint. Its tendon is *inserted* into an impression along the fore part of the great trochanter, where it is united inferiorly with the gluteus medius: some fibres are attached to the capsule of the hip joint.

Attachments.

It is next the bone,

its borders.

One surface is in contact with the gluteus medius, and the gluteal vessels and nerve; the other with the hip bone, the hip joint, and the outer head of the rectus femoris muscle. The anterior border lies by the side of the other gluteus; and the posterior is covered by the pyriformis muscle. A bursa is placed between the tendon and the bone.

Use on femur hanging,

Action. It acts as an abductor, and rotator out of the femur when this bone is hanging; and in walking it and the medius will be employed in bringing forwards the limb.

and fixed: standing on one leg.

Both legs being fixed, the muscles are used in balancing the pelvis. In standing on one leg the gluteus pitches the pelvis over the supporting limb with the preceding muscle.

Divide smallest gluteus,

Dissection. Cut through the smallest gluteal muscle near the innominate bone, and define the tendinous portion of the rectus femoris underneath it, close above the hip joint. Whilst detaching the gluteus from the parts underneath, the student cannot fail to notice the connection between its tendon and the capsule of the joint.

trace deep vessels.

The deep vessels to the articulation may be observed and followed as the muscle is removed.

Outer head of the rectus.

The *outer head* of the *rectus femoris* is a tendon as wide as the little finger, and about two inches long, which is fixed into the groove above the margin of the acetabulum. In front it joins the other tendinous piece of the rectus, which is attached to the anterior inferior iliac spine: and its lower border is connected with the capsule of the hip joint.

Origin of pyriformis.

The PYRIFORMIS (fig. 198 B) *arises* in the pelvis from the front of the sacrum (p. 594), and leaves that cavity through the great sacro-sciatic notch. Outside the pelvis it ends in a rounded tendon,

Insertion:

which is *inserted* into the upper edge of the great trochanter, between the two smaller glutei.

lies in sacro-sciatic notch:

As the muscle passes through the large sacro-sciatic notch it divides that space into two:—The upper giving passage to the gluteal vessels and nerve, and the lower transmitting the sciatic and pudic

position to other parts.

vessels and the sacral plexus. Its upper border is contiguous to the gluteus medius; and its lower, to the gemellus superior. Like the other rotator muscles in this situation, it is covered by the gluteus maximus, and by the gluteus medius at the insertion; it

rests on the gluteus minimus, which separates it from the hip joint. Its tendon is united by fibrous tissue to that of the obturator and gemelli.

Action. The use of this and the other external rotators is altered by the position of the femur. If that bone hangs the pyriformis rotates it out; but if the hip joint is bent the muscle abducts the limb from its fellow. Use with femur hanging and raised.

Both limbs being fixed the muscles balance the pelvis, and help to make the trunk erect after stooping to the ground. In standing on one leg, besides assisting to support the trunk, the pyriformis turns the face to the opposite side. Both limbs on ground, only one.

Dissection (fig. 199). The pyriformis may be cut across and raised towards the sacrum, to allow the dissector to follow upwards the sciatic and pudic vessels, and to trace the accompanying nerves to their origin in the lower part of the sacral plexus. Dissect out the chief vessels and nerves,

Some small nerves to the obturator internus ([5]), the gemellus superior ([7]), and the hip joint, are to be sought in the fat at the lower border of the plexus. A branch to the inferior gemellus and the quadratus ([6]) will be found by raising the trunk of the great sciatic nerve; but it will be followed to its termination after the muscles it supplies have been seen. and muscular branches.

SCIATIC AND PUDIC VESSELS. The vessels on the back of the pelvis, below the pyriformis muscle, are branches of the internal iliac (p. 563). The vessels come from the iliac.

The *sciatic artery* (fig. 198, *b*) supplies the buttock below the gluteal. After escaping from the pelvis below the pyriformis, it descends with the small sciatic nerve over the gemelli and obturator muscles, as far as the lower border of the gluteus maximus: here the artery gives off many branches with the superficial offsets of its companion nerve; and much reduced in size, it is continued with that nerve along the back of the thigh. In this course it furnishes the following named branches:— Sciatic artery; course and ending. Branches.

a. The *coccygeal branch*, arising close to the pelvis, perforates the great sacro-sciatic ligament and the gluteus maximus, and ramifies in this muscle, and on the back of the sacrum and coccyx. Coccygeal branch.

b. The *branch* to the great *sciatic nerve* (comes nervi ischiadici) is very slender, and entering the nerve near the pelvis, ramifies in it along the thigh. Branch to the sciatic nerve.

c. Muscular branches enter the gluteus maximus, the upper gemellus, and obturator internus; and by means of a branch to the quadratus, which passes with the nerve of the same name beneath the gemelli and obturator internus, it gives offsets to the hip joint and the inferior gemellus. Muscular branches. Branch to the quadratus.

d. Anastomotic branch (fig. 198, *e*). Varying in size this artery is directed outwards to the root of the great trochanter, where it anastomoses with the gluteal and internal circumflex. Anastomotic branch.

The *pudic artery* (fig. 198, *d*) belongs to the perinæum and the genital organs; it is smaller than the sciatic, internal to which it lies. Only the small part of the vessel, which winds over the ischial spine, is seen on the back of the pelvis, for it enters the perinæal Pudic artery crosses the ischial spine.

space through the small sacro-sciatic notch, and is there distributed (p. 422).

Offsets. It supplies a small branch over the back of the sacrum, which anastomoses with the gluteal and sciatic vessels; and a twig from it accompanies the nerve to the obturator internus muscle.

Veins. The *veins* with the sciatic and pudic arteries receive contributing twigs corresponding with the branches of those arteries at the back of the pelvis, and open into the internal iliac vein.

Nerves come from sacral plexus. SCIATIC AND PUDIC NERVES. The nerves appearing at the back of the pelvis, below the pyriformis, are branches of the sacral plexus to the lower limb (p. 566); they are furnished mostly to parts beyond the gluteal region, but a few are distributed to the muscles at the back of the pelvis.

Small sciatic is chiefly a cutaneous nerve: The *small sciatic* (fig. 198, [3]) is a cutaneous nerve of the back of the thigh, for it supplies only one muscle of the buttock. It springs from the lower end of the sacral plexus, generally by two pieces, and takes the course of the sciatic artery as far as the lower border of the great gluteus, where it gives many cutaneous branches: much diminished in size at that spot, the nerve is continued along the back of the thigh beneath the fascia, and ends below the knee in

ends in the leg; the integuments of the back of the leg (p. 658). The branches distributed to, or near the buttock, are muscular and cutaneous:—

gives branches to gluteus: The *muscular branches* (inferior gluteal) enter the under surface of the gluteus maximus near the lower border.

cutaneous, The *cutaneous branches* are directed upwards and downwards at the border of the gluteus:—

ascending, The ascending set (fig. 197) are distributed in the fat over the lower third of the muscle.

descending; The descending set (fig. 197, [3]) supply the integuments of the upper third of the thigh at the inner and posterior aspects. One of these branches ([3]), which is larger than the others, is distributed to

inferior pudendal branch. the genital organs, and is named *inferior pudendal* (p. 426); as it courses to the perinæum, it turns below the ischial tuberosity, and perforates the fascia lata at the inner side of the thigh to end in the scrotum.

Great sciatic nerve; outline of. The *great sciatic* (fig. 198, [6]) is the largest nerve in the body. It is the source of all the muscular, and most of the cutaneous branches to the limb beyond the knee, as well as of the muscular branches at the back of the thigh.

Course in the buttock, At its origin it appears to be a prolongation of the sacral plexus. It is directed through the buttock to the back of the thigh, and rests on the external rotator muscles below the pyriformis. Commonly

no branch in this region. it does not supply any branch to the buttock, but it may give origin to one or two filaments to the hip joint. Frequently the nerve is divided into two large trunks at its origin, and one of them pierces the fibres of the pyriformis muscle.

Pudic nerve. The *pudic nerve* (fig. 198, [5]) winds over the small sacro-sciatic ligament by the side of its companion artery, and is distributed with this vessel to the perinæum and the genital organs (p. 422). No branch is supplied to the buttock.

Muscular branches of the *sacral plexus* are furnished to the gluteus maximus, and to the external rotators except the obturator externus. Muscular branches.

Branches of gluteus. One or more branches of the plexus enter the upper fibres of the gluteus maximus (fig. 198).

Two *branches* for the *pyriformis* enter the under surface, and are learnt with the sacral plexus in the pelvis (p. 567). Branches of pyriformis.

The *nerve* to the *obturator internus* (fig. 199, [5]) arises from the upper part of the plexus, and is directed to its muscle through the small sacro-sciatic notch with the pudic nerve : its termination is seen in the dissection of the pelvis (p. 567). Nerve of obturator,

The *nerve* to the *superior gemellus* (fig. 199, [7]) is a very small twig, and arises separately from the following ; it enters the inner end of the muscle on the superficial surface. of superior gemellus.

The *nerve* to the *inferior gemellus* and the *quadratus* (fig. 199, [6]) is a slender branch, which passes with a companion artery beneath the gemelli and the obturator internus, to end in the two muscles from which it receives its designation. This nerve will be seen more fully in a subsequent dissection, when *articular* filaments from it to the hip joint may be recognised. Nerve to gemellus and quadratus, and hip joint.

Dissection. To see the remaining small rotator muscles, hook aside the great sciatic nerve, and take away the branches of the sciatic artery if it is necessary. In cleaning these muscles the limb should be rotated inwards. The gemelli are to be separated from the tendon of the obturator internus. Clean rotator muscles.

The SUPERIOR GEMELLUS (fig. 198, [C]) is the highest of the two muscular slips along the sides of the tendon of the obturator muscle. Internally it is attached to the outer and lower part of the ischial spine, and externally it is *inserted* with the obturator into the great trochanter. Oftentimes the muscle is absent. Superior gemellus.

The INFERIOR GEMELLUS (fig. 198, [E]) is larger than its fellow. Its *origin* is connected with the upper part of the ischial tuberosity, along the lower edge or lip of the groove for the obturator internus muscle ; and its *insertion* is the same as that of the obturator tendon. This muscle is placed between the obturator internus and quadratus, but near the femur the tendon of the obturator externus comes into contact with its lower border. Inferior gemellus. Inserted with obturator.

Action. These small fleshy slips seem to be but accessory pieces of origin to the internal obturator, with which they combine in use. Use to help obturator.

The OBTURATOR INTERNUS (fig 198, [D]) arises from the innominate bone inside the pelvis (p. 594), and passes to the exterior through the small sacro-sciatic notch. The tendon of the muscle is directed outwards over the hip joint, and is *inserted* with the gemelli into the top of the great trochanter, in front of the pyriformis, as well as into the contiguous portion of the neck of the femur. Obturator internus, outside pelvis,

Outside the pelvis the obturator is mostly tendinous, and is embraced by the gemelli muscles in the following way : near the pelvis the gemelli meet beneath, but near the trochanter they cover the tendon. Beneath the obturator is a synovial sac. Crossing the muscle are the large and small sciatic nerves and the sciatic vessels ; lies over hip joint.

Its tendon is divided on the edge of the pelvis.

and covering the whole is the gluteus maximus. On cutting through the tendon and raising the inner end, it will be found divided into three or four pieces as it turns over the margin of the pelvis (fig. 199, H); at this spot the pelvis is marked by ridges of fibro-cartilage, which correspond with the intervals between the tendons, and the surfaces are lubricated by a synovial membrane.

Use like pyriformis on limb, pelvis; and in rotation.

Action. Acting from the hinder border of the pelvis round which it turns, it rotates out or abducts the femur according as this bone may be hanging or raised. It will erect the pelvis after stooping, and will balance the same in standing; and it will rotate to the opposite side the trunk supported on one limb.

Quadratus femoris; origin; insertion:

The QUADRATUS FEMORIS (fig. 198, G) has the form expressed by its name, and is situate between the inferior gemellus and the adductor magnus. Internally it *arises* from the outer border of the tuber ischii for two inches, along the origin of the semi-membranosus and adductor magnus; externally it is *inserted* into a tubercle in the posterior intertrochanteric ridge, and slightly into the neck of the femur; and into a line on the upper end of that bone for about two inches, above the attachment of the great adductor.

parts over and beneath it, and at lower border.

By one surface it is in contact with the sciatic vessels and nerves, and the gluteus. By the other it rests on the obturator externus, the internal circumflex vessels, and its small nerve and vessels. Between its lower border and the adductor magnus one of the terminal branches of the internal circumflex artery issues. Between it and the small trochanter is a bursa, which is common also to the upper part of the adductor magnus.

Use with limb free, and fixed.

Action. Though the muscle has but slight power, it will be associated with the other muscles on the back of the pelvis in rotation out of the pendent femur, and in abduction of the femur when the hip joint is bent.

And its femoral attachment being fixed, it will help in supporting the pelvis; or it will turn the face to the opposite side, the body being supported on one limb.

Dissect circumflex artery.

Dissection (fig. 199). The quadratus and the gemelli muscles may be now cut across, in order that their small nerve and artery, the ending of the internal circumflex artery, and the obturator externus may be dissected out.

Internal circumflex artery ends in two branches.

The *internal circumflex* branch (fig. 199, *f*) of the profunda artery (p. 634) divides finally into two pieces. One (*g*) ascends beneath the quadratus (in this position of the body) to the pit of the trochanter, where it anastomoses with the gluteal and sciatic arteries, and supplies the bone. The other (*h*) passes between the quadratus and adductor magnus to the hamstring muscles, and communicates with a branch of the profunda artery.

Obturator externus is inserted into pit of trochanter.

The OBTURATOR EXTERNUS (fig. 199, L) has been dissected at its origin in the front of the thigh (p. 636). The part of the muscle now laid bare, winds below the hip joint, and ascends to be *inserted* into the pit at the root of the great trochanter.

Connections.

On the back of the pelvis the obturator externus is covered by the quadratus, except near the femur where the upper border is in

contact with the inferior gemellus. As it turns back to its insertion it supports the hip joint.

Action. Like the other muscles of the same group it rotates out Use on

Fig. 199.*

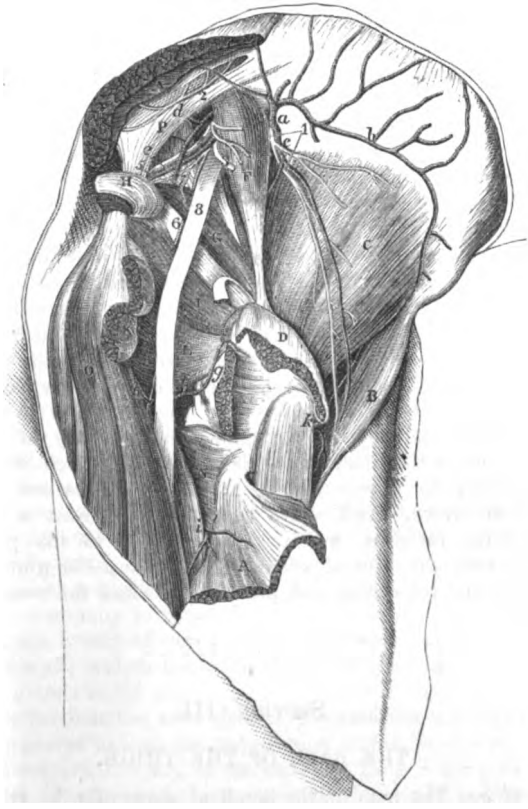

the hanging limb; but it differs from them in having the same action even when the hip joint is bent. hanging and bent limb.

With the limb fixed, Theile supposes it to help in bending the Limb immoveable.

* Third view of the dissection of the buttock (Illustrations of Dissections). *Muscles:* A. Gluteus maximus, cut. B. Tensor fasciæ latæ. C. Gluteus minimus. D. Gluteus medius, cut. F. Pyriformis. G. Gemellus superior. H. Obturator internus, cut. I. Gemellus inferior. K. Quadratus femoris, cut. L. Obturator externus. N. Adductor magnus. O. Hamstrings. P. Great sacro-sciatic ligament. *Arteries:* *a.* Gluteal. *b.* Its upper, and *c*, its lower piece. *d.* Sciatic. *e.* Pudic. *f.* Internal circumflex; *g*, its ascending, and *h*, its transverse offset. *i.* First perforating. *k.* External circumflex. *Nerves:* 1. Superior gluteal. 2. Sacral. 3. Small sciatic, cut. 4. Pudic. 5. Nerve to obturator internus. 6. Nerve to quadratus and inferior gemellus. 7. Nerve to upper gemellus. 8. Large sciatic nerve.

hip joint in stooping, instead of extending it and raising the trunk like the other external rotator muscles.

Sacro-sciatic ligaments.

The SACRO-SCIATIC LIGAMENTS pass from the innominate bone to the sacrum and the coccyx ; they are two in number, and are named large and small.

Attachments of the large one.

Form ;

gives a prolongation.

The *large* or *posterior* ligament (fig. 199, P) is attached internally to the posterior end of the hip bone, and to the side of the sacrum and coccyx ; and externally it is inserted into an impression on the inner and anterior part of the ischial tuberosity, sending upwards a prolongation along the pubic arch. It is wide next the sacrum, but is contracted towards the middle, and is expanded again at the tuberosity. On the cutaneous surface are the branches of the sacral nerves ; and the gluteus maximus conceals and takes origin from it. Branches of the gluteal and sciatic arteries perforate it.

Small ligament attachments.

The *small ligament* will be seen on dividing the other near the hip bone. At the sacrum and coccyx it is united with the large band, but at the opposite end it is inserted into the ischial spine. It is less strong than the superficial ligament, by which it is concealed ; and it rests on the coccygeus muscle.

They give rise to two notches :

small, with contents :

large, and parts passing through it.

By their attachments these ligaments convert the large sacro-sciatic notch of the dried pelvis into two apertures or foramina. Between their insertion into the spine and tuberosity of the innominate bone, is the small sacro-sciatic foramen, which contains the internal obturator muscle with its nerve and vessels, and the pudic vessels and nerve. And above the smaller ligament is the large sacro-sciatic foramen, which gives passage to the pyriformis muscle, with the gluteal vessels and the superior gluteal nerve above it, and the sciatic and pudic vessels and the sacral plexus below it.

SECTION III.

THE BACK OF THE THIGH.

Directions.

Directions. The ham or the popliteal space may be taken after the buttock, in order that it may be seen in a less disturbed state than if it was dissected after the examination of the muscles at the back of the thigh. When this space has been learnt the student will return to the dissection of the thigh.

Position.

Position. The limb is to remain in the same position as in the dissection of the buttock.

Take the skin from over the ham.

Dissection (fig. 200). To remove the skin from the popliteal region let an incision be made behind the knee for the distance of six inches above, and four inches below the joint. At each extremity of the longitudinal cut make a transverse incision, and raise the skin in two flaps, the one being turned outwards and the other inwards.

Seek the

In the fat are some small cutaneous nerves and vessels, viz., one

or two twigs in the middle line of the limb from the small sciatic nerve and artery beneath the fascia; and some offsets of the internal cutaneous nerve towards the inner side. After the subcutaneous fat is removed, the special fascia of the limb will be brought into view. cutaneous nerves.

Fascia lata. Where this fascia covers the popliteal space it is strengthened by transverse fibres, particularly on the outer side; and it is connected laterally with the tendons bounding that interval. The short saphenous vein perforates it sometimes opposite the knee, but usually at a spot lower down. Fascia of the limb over the ham.

Dissection (fig. 200). The fascia over the ham is now to be removed without injuring the small sciatic nerve and artery, and the short saphenous vein, which are close beneath it. A large quantity of fat may be next taken out of the space, but without injury to the several small vessels and nerves in it. Remove fascia, and take the fat from the ham.

In cleaning the space the student will come upon the large internal popliteal nerve in the middle line; and nearer the outer side, on the external popliteal. Both nerves give branches; and the numerous offsets of the inner will be recognized more certainly by tracing them from above down along the trunk of the nerve, than by proceeding in the opposite direction: in fat bodies the two small nerves from the inner popliteal trunk to the knee joint are difficult to find. Under cover of the outer boundary, and deep in the space, is an articular nerve from the external popliteal, which sometimes arises from the great sciatic. Seek the nerves in the space.

In the bottom of the space are the popliteal vessels, the vein being more superficial than the artery. The student is to seek an articular branch (superior), on each side, close above the condyle of the femur; and to clean numerous other branches of the vessels to the muscles around, especially to those of the leg. On the upper part of the artery, the branch of nerve from the obturator to the knee joint is to be found: and on the sides of the artery are three or four lymphatic glands in the fat. Clean the vessels; find obturator nerve, and glands.

After the ham has been cleaned, the sartorius and the gracilis are to be replaced in their natural position on the inner side.

The POPLITEAL SPACE, or the ham (fig. 200), is the hollow behind the knee: it allows of the free flexion of the joint, and contains the large vessels of the limb. When dissected, this interval has the form of a lozenge, and extends upwards along one third of the femur, and downwards along one sixth of the tibia; but in the natural condition the muscles on the sides are approximated by the fascia of the limb, and the space is limited, apparently, almost to the region of the joint. The ham: situation and extent.

This hollow is situate between the muscles on the back of the limb; and the lateral boundaries are therefore formed by the muscles of the thigh (hamstrings), and leg. Thus, on the outer side, is the biceps muscle (6) as far as the joint; and the plantaris and the external head of the gastrocnemius (8) beyond that spot. On the inner side, as low as the articulation, are the semimembranosus (4) and semitendinosus (5) muscles with the gracilis and Boundaries; outer and inner.

sartorius between them and the femur; and beyond the joint is the inner head of the gastrocnemius (7). The upper point of the ham is limited by the apposition of the inner and outer hamstrings; and at the lower point the heads of the gastrocnemius touch each other.

Limit above and below.

Superficial and deep boundaries.

Stretched across the cavity are the fascia lata and the teguments. Forming the deep boundary, or the floor, are the following things,—the posterior surface of the femur included between the lines to the condyles, the posterior ligament of the knee joint, and part of the popliteus muscle with the upper end of the tibia.

Fig. 200.*

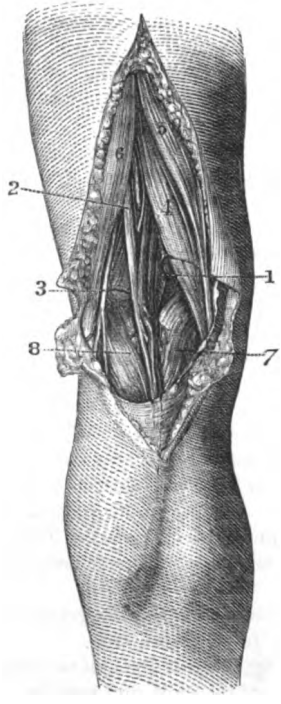

Greatest width and depth.

The popliteal space is widest opposite the femoral condyles, where the muscles are most drawn to the sides; and is deepest above the articular end of the femur. Above and below it communicates, beneath the muscles, with the back of the thigh and leg.

Contents.

In the hollow are contained the popliteal vessels with their branches, and the ending of the external saphenous vein; the popliteal trunks of the great sciatic nerve, and some of their branches; together with lymphatic glands, and a large quantity of fat. The small sciatic nerve and its vessels are placed superficially in the ham; and a branch of the obturator nerve lies on the artery in the bottom of the space.

Popliteal artery; extent;

The POPLITEAL ARTERY (fig. 200, [1]) is the continuation of the femoral, and reaches from the opening in the adductor magnus to the lower border of the popliteus muscle, where it terminates by bifurcating into the anterior and posterior tibial vessels. A portion of the artery lies in the ham, and is not crossed by muscle; but the rest is beneath the gastrocnemius, and beyond the limits of the popliteal space as above defined. The description of the artery may be divided therefore into two parts, corresponding with this difference in the connections.

part is in the ham.

and part beyond.

The part in the space;

In the ham the vessel is inclined obliquely from the inner side of

* View of the popliteal space (Quain's Arteries). 1. Popliteal vessels. 2. Internal popliteal nerve. 3. External popliteal nerve. 4. Semimembranosus muscle. 5. Semitendinosus muscle. 6. Biceps muscle. 7, 8, Inner and outer heads of the gastrocnemius muscle. The superficial vein on the gastrocnemius is the short saphenous, which enters the popliteal.

the limb to the interval between the condyles of the femur; and is then directed along the middle of the space over the knee joint. As far as the inner condyle the artery is overlaid by the belly of the semimembranosus muscle; but thence onwards it is situate between the heads of the gastrocnemius, and is covered only by the fascia lata and the integuments. Beneath it is the femur with the posterior ligament of the knee joint. course and connections.

In contact with the vessel, and somewhat on the outer side at first, lies the popliteal vein, so that, on looking into the space, the arterial trunk is almost covered; but in the interval between the heads of the gastrocnemius, the vein and its branches conceal altogether the artery. Below the knee the short saphenous vein (fig. 201, *i*), and the muscular branches of the artery, are laid over the popliteal trunk. Position of veins

More superficial than the large vessels, and slightly external to them in position, is placed the internal popliteal nerve, which with its branches lies over the artery, like the vein, between the heads of the gastrocnemius. In the bottom of the hollow the small obturator nerve runs on the artery to the joint. and of the nerves.

Dissection. To see the deep part of the artery the inner head of the gastrocnemius should be cut through and raised. On removing the areolar tissue the vessels and nerves will appear. The lower articular branches of the vessels and nerve are now brought into view;—the inner artery is below the head of the tibia, and the outer, higher up, between the tibia and fibula, each with a vein; and the first has a companion nerve. Cut the head of the gastrocnemius.

Beyond the ham. Whilst the *artery* is *beneath* the *gastrocnemius* (fig. 206) it sinks deeply into the limb; here it is crossed by a small muscle—the plantaris C, and the ending is concealed by the soleus B. It rests on the popliteus muscle. Artery beyond ham.

Both the companion vein and the internal popliteal nerve change their position to the artery, and gradually cross over it, so as to lie on its inner side at the lower border of the popliteus. Position of vein and nerve.

Sometimes the artery is divided as high as the back of the knee joint; and then the anterior tibial artery may lie beneath the popliteus muscle.

Branches (fig. 201) are furnished by the artery to the surrounding muscles and to the articulation;—those that belong to the joint are five in number, and are called articular, viz., two superior, inner and outer; two inferior, also inner and outer; and a central or azygos branch. Branches.

a. The *muscular branches* are upper and lower. The upper set, three or four in number, arise above the knee, and end in the semimembranosus and biceps muscles, communicating with the perforating and muscular branches of the profunda. The lower set (sural) are furnished to the muscles of the calf, viz., gastrocnemius soleus, and plantaris. Muscular branches

b. A superficial or cutaneous *branch* arises near the knee joint, and accompanies the external saphenous nerve over the muscles of the leg to end in the teguments (fig. 201). and cutaneous.

Branches to the joint are five.

c. The *superior articular* arteries arise from the popliteal trunk, one from the inner and one from the outer side, above the condyles of the femur; they are directed almost transversely beneath the

Two superior,

hamstring muscles, and turn round the bone to the front of the joint.

external;

The *external* one (*k*) perforates the intermuscular septum, and divides in the substance of the vastus internus. Some of the branches end in that muscle, and anastomose with the external circumflex (of the profunda): others descend to the joint; and one offset forms an arch across the fore part of the bone with the anastomotic artery.

internal.

The *internal* artery (*l*), oftentimes very small, winds beneath the tendon of the adductor magnus, and terminates in the vastus internus; it supplies this and the knee joint, and communicates with the anastomotic artery.

Two inferior;

d. The *inferior articular* branches (fig. 206) lie beneath the gastrocnemius, but are not on the same level on opposite sides of the limb; for the inner one descends below the head of the tibia, whilst the outer one is placed above the fibula. Each lies beneath the lateral ligament of its own side.

external,

The *external* branch (*c*) supplies the outer side of the knee joint, anastomosing with the other vessels on the articulation, and with the recurrent branch of the anterior tibial artery: it sends an offset beneath the ligament of the patella to join a twig from the lower internal branch.

internal;

The *internal artery* (*b*) ascends at the anterior border of the internal lateral ligament, and after taking its share in the free anastomoses over the joint, ends in offsets for the articulation and the head of the tibia.

and one central artery.

e. The *azygos* branch enters the back of the joint through the posterior ligament, and is distributed to the ligamentous structures, the fat, and the synovial membrane of the interior.

Popliteal vein.

The POPLITEAL VEIN (fig. 201, *h*) originates in the union of the venæ comites of the anterior and posterior tibial vessels, and has the same extent and connections as the artery it accompanies. At

Position to the artery.

the lower border of the popliteus muscle the vein is internal to the arterial trunk; between the heads of the gastrocnemius it is superficial to that vessel; and thence to the opening in the adductor magnus it lies to the outer side, and close to the artery. It is

Branches.

joined by branches corresponding with those of the artery, as well as by the short saphenous vein (fig. 201).

Popliteal nerves are two,

The POPLITEAL NERVES (fig. 200) are the two large trunks derived from the division of the great sciatic in the thigh (p. 658); they

inner and outer.

are named internal and external from their relative position. In the popliteal space each furnishes cutaneous and articular offsets, but only the inner one supplies branches to muscles.

The internal nerve in the space.

The INTERNAL POPLITEAL NERVE (2) is larger than the external, and occupies the middle of the ham: its connections are similar to those of the artery, that is to say, it is partly superficial, and partly covered by the gastrocnemius. Like the vessel it extends through

the back of the leg, and retains the name popliteal only to the lower border of the popliteus muscle. Its position to the vessels has been already noticed. The branches arising from it here are the following :— Branches are

a. Two small *articular* twigs (fig. 201, [9]) are furnished to the knee joint with the vessels. One which accompanies the lower internal articular artery to the front of the articulation, is the largest ; and another takes the same course as the azygos artery, and enters the back of the joint with it. two articular :

b. *Muscular* branches arise from the nerve between the heads of the gastrocnemius. One supplies both heads of the gastrocnemius and the plantaris. Another descends beneath the gastrocnemius, and enters the cutaneous surface of the soleus. And a third penetrates the popliteus at the under aspect, after turning round the lower border. muscular ;

c. The *external saphenous* nerve (fig. 205, [5], ram. communicans tibialis) is the largest branch, and is a cutaneous offset to the leg and foot. It lies on the surface of the gastrocnemius, but beneath the fascia, as far as the middle of the leg, where it becomes cutaneous, and will be afterwards seen (p. 668). external saphenous nerve.

The EXTERNAL POPLITEAL NERVE (fig. 200,[3], peroneal) lies along the outer boundary of the ham as far as the knee joint ; at that level it leaves the space and follows the edge of the biceps muscle for two inches, till it is below the head of the fibula. There it enters the fibres of the peroneus longus, and divides beneath that muscle into three,—musculo-cutaneous, anterior tibial, and recurrent articular. Its branches whilst in the popliteal space are cutaneous and articular. External popliteal nerve. Branches :

a. The *articular* nerve, arising high in the space, runs with the upper external artery to the outer side of the knee, where it sends a twig along the lower articular artery : both enter the joint. articular,

b. The *peroneal communicating* branch (fig. 205, [4], ram. communicans fibularis) joins the external saphenous branch of the internal popliteal about the middle of the leg. It soon becomes cutaneous, and offsets are given by it to the back of the leg. communicating branch,

c. One or two *cutaneous* nerves are furnished by the external popliteal to the integument on the outer side of the leg in the upper half. cutaneous offsets.

The *articular branch* of the *obturator nerve* (fig. 201, [7]) perforates the adductor magnus (p. 633), and is conducted by the popliteal artery to the back of the knee. After supplying filaments to the vessels, the nerve enters the articulation through the posterior ligament. Articular nerve of the obturator.

The *lymphatic glands* of the popliteal space are situate around the large arterial trunk. Two or three are ranged on the sides ; whilst one is superficial to, and another beneath the vessel : they are joined by the deep lymphatic vessels, and by the superficial set with the saphenous vein. Lymphatic glands around the artery.

THE BACK OF THE THIGH.

Dissect the back of the thigh.

Dissection (fig. 201). Now the popliteal space has been examined, the student may proceed with the dissection of the back of the thigh. The piece of skin between the buttock and the popliteal space should be divided, and reflected to the sides. In the fat on the sides of the limb fine offsets of the internal and external cutaneous nerves of the front of the thigh may be found; and along the middle line some filaments from the small sciatic nerve pierce the fascia.

Seek out cutaneous nerves,

clean muscles and nerves.

Remove the deep fascia of the limb, taking care of the small sciatic nerve and its artery. Lastly, clean the hamstring muscles; trace the perforating and anastomotic arteries to the front of the thigh; and clean the branches of the great sciatic nerve and profunda artery to the muscles.

Three muscles on back of thigh.

MUSCLES. The muscles behind the femur act mainly as flexors of the knee joint. They extend from the pelvis to the bones of the leg, and are named hamstrings from their cord-like appearance on the sides of the ham: they are three in number, viz., biceps, semitendinosus, and semimembranosus. The first of these lies on the outer, and the others on the inner side of the popliteal space.

Situation.

Biceps arises by a long

and a short head;

The BICEPS (fig. 201, D) has two heads of origin, long and short, which are attached to the pelvis and the femur. The long head *arises* from an impression on the back of the ischial tuberosity, in common with the semitendinosus muscle. The short head is fixed to the femur below the gluteus maximus, viz., to all the linea aspera, to nearly the whole of the line leading inferiorly to the outer condyle, and to the external intermuscular septum. The fibres end inferiorly in a tendon, which is *inserted* into two prominences on the head of the fibula by slips which embrace the external lateral ligament; and a slight piece is prolonged to the head of the tibia.

is inserted into the fibula and tibia.

Connections of the muscle.

The muscle is superficial, except at the origin, where it is covered by the gluteus; it rests on the upper end of the semimembranosus, and on the great sciatic nerve and the adductor magnus muscle. On the inner side is the semitendinosus as far as the ham. Its tendon gives offsets to the deep fascia of the limb.

Use on knee and hip joints;

Action. It can bend the knee if the leg-bones are not fixed, and afterwards rotate out the tibia; and the long head, which passes upwards beyond the femur, will extend the bent hip joint when the knee is straight.

on pelvis and femur.

The leg being supported on the ground, the long head will assist in balancing and erecting the pelvis; and the short head will draw down the femur so as to bend the knee in stooping.

Semi-tendinosus is attached to pelvis and tibia.

The SEMITENDINOSUS (fig. 201, E) is a slender muscle and receives its name from its appearance. It *arises* from the tuberosity of the hip bone with the long head of the biceps, and by fleshy fibres from the tendon of that muscle. Inferiorly it is *inserted* into the inner surface of the tibia, close below the gracilis, and for a similar extent.

This muscle, like the biceps, is partly covered by the gluteus maximus. About its middle a tendinous intersection may be observed. It rests on the semimembranosus, and on the internal lateral ligament of the knee-joint. The outer border is in contact with

Surrounding parts in contact with it.

Fig. 201.*

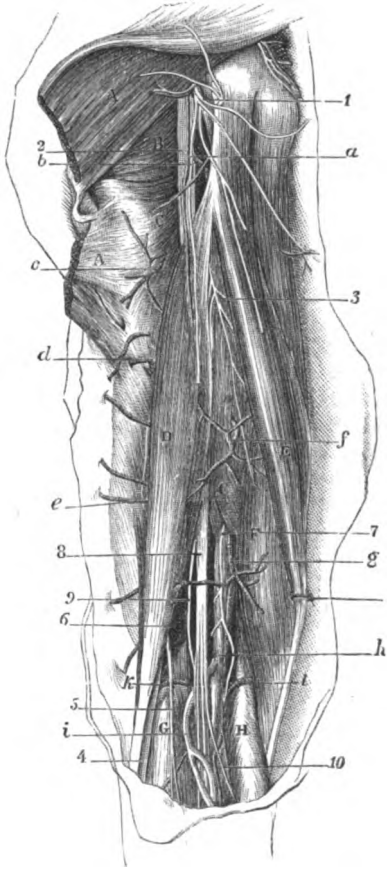

* Dissection of the back of the thigh (Illustrations of Dissections). *Muscles:* A. Gluteus maximus, cut below, and partly raised. B. Quadratus femoris. C. Adductor magnus. D. Biceps. E. Semitendinosus. F. Semimembranosus. G. Outer, and H, inner head of the gastrocnemius. *Arteries: a.* Small sciatic, cut. *b.* Ending of internal circumflex to hamstrings. *c.* First, *d*, second, and *e*, third perforating of profunda. *f.* Muscular branch of profunda. *g.* Popliteal trunk. *h.* Popliteal vein. *i.* Short saphenous vein. *k.* Upper external, and *l*, upper internal articular artery, *Nerves:* 1. Small sciatic. 2. Large sciatic. 3. Branch to hamstrings from large sciatic. 4. External popliteal, and, 5, communicating peroneal. 7. Articular branch of obturator to knee. 8. Internal popliteal. 9. Articular branch to knee of the internal popliteal. 10. Short saphenous.

the biceps as far as the popliteal space. As the tendon turns forwards to its insertion, an expansion is continued from it to the fascia of the leg; and it is attached, with the gracilis, below the level of the tubercle of the tibia, the two being separated from the tendon of the sartorius by a bursa (p. 622).

Use on knee and hip joints; *Action.* If the leg is moveable the muscle bends the knee; and continuing to contract, rotates inwards the tibia. Supposing the knee-joint straight but the hip-joint bent, the femur can be depressed, and the hip extended by this and the other hamstrings.

on the pelvis. Should the limbs be fixed on the ground, the muscle will assist in balancing the pelvis, or in erecting the trunk from a stooping posture.

Semimembranosus reaches from pelvis to tibia. The SEMIMEMBRANOSUS muscle (fig. 201, [F]) is tendinous at both ends, and its name is given from the membraniform appearance of the upper tendon. The muscle is attached above to the highest impression on the back of the tuber ischii, above and external to the semitendinosus and biceps; and it is *inserted* below into the inner and hinder part of the head of the tibia.

Parts around it. The muscle is thick and fleshy inferiorly, where it bounds the popliteal space. On it lies the semitendinosus, which is lodged in a hollow in the upper tendon; and beneath it is the adductor magnus. Along the outer border lie the great sciatic, and internal popliteal nerves. Between its tendon and the inner head of the gastrocnemius is a large bursa. The insertion of the muscle will be dissected with the knee-joint (p. 699).

Use on knee, and hip joints; *Action.* This hamstring is united with the preceding in its action, for it bends the knee and rotates in the tibia; and with the knee straight it will limit flexion of the hip, or extend this joint after the femur has been carried forwards.

on pelvis. When the foot rests on the ground, the semimembranosus acts altogether on the pelvis.

Great sciatic nerve in the thigh The GREAT SCIATIC NERVE (fig. 201, [2]) lies on the adductor magnus muscle below the buttock, and divides into the two popliteal nerves about the middle of the thigh, though its point of bifurcation may be carried upwards as far as the pelvis. In this extent the nerve lies along the outer border of the semimembranosus, and is crossed by the long head of the biceps.

supplies muscles. *Branches.* Near the buttock it supplies large branches to the flexor muscles, and a small one to the adductor magnus.

Small sciatic in the thigh; SMALL SCIATIC NERVE (fig. 201, [1]). Between the gluteus maximus and the ham this small nerve is close beneath the fascia; but it becomes cutaneous below the knee, and accompanies the external saphenous vein for a short distance.

cutaneous offsets. Small *cutaneous* filaments pierce the fascia; and the largest of these arises near the popliteal space.

Detach the hamstrings. *Dissection.* To see the posterior surface of the adductor magnus, and the branches of the perforating and anastomotic arteries, the hamstring muscles must be detached from the hip bone and thrown down; and the branches of arteries and nerves they receive are to be dissected out with care. All the parts are to be cleaned.

ADDUCTOR MAGNUS MUSCLE (fig. 201, C). At its posterior aspect the large adductor is altogether fleshy, even at the opening for the femoral artery; and the fibres from the pubic arch appear to form a part almost distinct from those connected with the tuberosity of the hip bone. In contact with this surface are the hamstring muscles and the great sciatic nerve.

Posterior surface of adductor magnus.

Ending of the perforating arteries (fig. 201, *c*, *d*, *e*). These branches of the profunda appear through the adductor magnus close to the femur, and are directed out through the short head of the biceps and the outer intermuscular septum to the vasti muscles; but as the first branch is placed higher than the attachment of the biceps, it pierces the gluteus maximus in its course. In the vasti they anastomose together, and with the descending branches of the external circumflex artery.

Perforating arteries. Course to vasti, and ending;

Muscular branches are furnished by the perforating arteries to the heads of the biceps; and a cutaneous offset is given by each to the teguments of the outer side of the thigh, along the line of the outer intermuscular septum.

offsets to biceps and the skin.

Anastomotic branches of the profunda (fig. 201, *f*) pierce the adductor magnus internal to the preceding, and at some distance from the femur (p. 635). Three or four in number, the highest appears about five inches from the pelvis, and the rest in a line at intervals of about two inches from one another: they are distributed to the hamstring muscles, especially the semimembranosus, and communicate below with offsets of the popliteal trunk.

Anastomotic branches: number and course.

The HIP JOINT (fig. 202). This articulation is a ball and socket joint, the head of the femur being received into the acetabulum of the innominate bone. Connecting the bones are the following ligaments:—one to deepen the receiving cavity, which is named cotyloid; another between the articular surfaces of the bones,—the interarticular; and a capsule around all.

Hip joint, how formed; its ligaments.

Dissection. The muscles are to be taken away from the back of the hip joint, and the areolar tissue is to be removed from the upper and lower attachments of the capsular ligament.

Lay bare the capsule behind,

Next, the front of the joint should be cleaned with the body turned over for a short time, if this change in position does not interfere with the other dissections.

and in front,

In the capsule itself the student has to define a wide thick part in front, and a transverse band near the neck of the femur behind.

define its fibres.

The *capsular ligament* (fig. 202) is a thick fibrous case, which is strong enough to check the movements of the joint. Its upper margin is attached to the circumference of the acetabulum at a short distance from the edge, as well as to a transverse ligamentous band over the notch at the inner side of the cavity. Its lower margin is inserted in front into the anterior intertrochanteric line (fig. 202); behind, by a very thin piece, into the neck of the femur about a finger's breadth from the small trochanter and the posterior intertrochanteric line (fig. 203); and above, into the neck, near the great trochanter. The capsule differs much in strength, and in the arrangement of the fibres at the fore and hinder surfaces.

Capsule.

Attachments above and below.

Capsule thickened in front by a central band,

On the front it is strengthened by a wide layer of longitudinal fibres (fig. 202, *a*, *b*, *c*). The central portion,—the *ilio-femoral ligament* (*a*), is fixed above by a narrow piece to the lower anterior iliac spinous process, and below where it widens, into the anterior intertrochanteric line. By its strength it can arrest extension of the joint; and the femur being fixed, it will prop the pelvis. The outer edge (*c* ilio-trochanteric band) extends from the hip bone opposite the outer head of the rectus, to the upper and fore part of

use;

by an outer slip,

Fig. 202.*

the great trochanter and neck of the femur; its use is to check adduction of the femur. The inner edge (*b*, pubio-femoral band) is attached superiorly to the prominent pubic portion of the hip bone inside the acetabulum, and inferiorly to a roughened surface at the lower part of the neck of the femur on a level with, and in front of the small trochanter: this band controls the abductory movement of the joint.

use;

and by inner slip,

use.

At back of capsule is a transverse band:

At the back of the capsule close to the neck of the femur is a band of transverse fibres (fig. 203, *b*), about as wide as the little finger, which arches like a collar over the neck of the bone. By its lower edge it is united to the cervix femoris by a thin layer (*c*) of fibrous tissue and synovial membrane; at the upper edge it is joined by the longitudinal capsular fibres (*a*). It gives insertion to the longitudinal fibres of the capsule, and prevents that restriction

arrangement of its fibres.

* Fore part of the capsule of the hip-joint. *a*. Ilio-femoral ligament. *b*. Pubio-femoral edge or band. *c*. Ilio-trochanteric band.

of the swinging movement which would result from their insertion into the hinder part of the neck. Use.

Posteriorly the joint is covered by the external rotator muscles ; and anteriorly by the psoas and iliacus, a bursa being between it Muscles around.

Fig. 203.*

and them. Above is the gluteus minimus, whose tendon is united with the upper and outer band of the capsule; and below is the obturator externus.

Dissection (fig. 204). The capsular ligament is to be now divided over the prominence of the head of the femur, and this bone being disarticulated but not detached, the cotyloid and interarticular ligaments inside it will appear. Cut open the capsule.

The interarticular or round ligament is attached to the acetabulum by two pieces ; and to bring these into view, the synovial membrane and areolar tissue must be removed. The transverse ligament over the notch is also to be defined. Define round ligament.

The *cotyloid ligament* (fig. 189, *g*) is a narrow band of fibro-cartilage, which is fixed to the margin of the acetabulum, and is prolonged across the notch on the inner side, so as to form part of the transverse ligament. Its fibres are not continued around the acetabulum, but are fixed to the margin of the cavity, and cross one another in the band. It is thickest at its attachment to the Cotyloid ligament attached around acetabulum.

* Hinder part of the hip-joint capsule. *a*. Longitudinal fibres. *b*. Transverse band. *c*. Thin piece attached to the neck of the femur about half way down.

bone, and becomes gradually thinner towards the free margin, where it is applied to the head of the femur.

Use. This ligament fills up the hollows in the rim of the acetabulum, and deepens the socket for the femur, in the same manner as the glenoid ligament increases the surface for the reception of the head of the humerus.

Transverse ligament, The *transverse ligament* (fig. 189, *h*) is a firm but narrow band, which reaches across the upper part of the notch at the inner side of the acetabulum. It consists partly of deep special fibres (*h*) which are attached to the margins of the notch; and partly of a

forms a hole with bone. superficial bundle from the cotyloid ligament (*g*). Beneath it is an aperture by which vessels and nerves enter the acetabulum to supply the synovial membrane and the fat in the bottom of that hollow.

Round ligament The *interarticular* or *round ligament* (fig. 204, *b*, ligam. teres) is a slight band about an inch long, connecting the femur with the innominate bone.

One extremity is roundish, and is inserted into the pit in the head of the femur.

is divided internally. The other is flattened, and divides into two opposite the transverse ligament. The anterior piece (*c*, pubic) is attached with the transverse ligament to the pubic edge of the cotyloid notch. The

Attachments. posterior part (*d*, ischial) is inserted behind the transverse ligament into the ischial border of the notch.

How to see its action. *Dissection.* To see its condition in the different movements of the articulation, it should be examined in a joint in which the capsule is entire, and the bottom of the acetabulum has been cut out with a chisel inside the pelvis.

State in extension, When the joint is in the extended state, the ligament is generally lax, the two end attachments being near each other; but if the femur is adducted, the ischial part of the ligament is rendered tight because the head of the femur rises.

and flexion and adduction. In flexion of the joint the ligament is tighter than in extension, as the femoral insertion is removed from the acetabular; and if, in the bent state, the femur be rotated out or adducted, the round ligament will be most stretched.

Synovial membrane. A *synovial membrane* lines the capsular ligament, and is continued along it to the acetabulum and the head of the femur. In the bottom of the cotyloid cavity it is reflected over the fat in that situation; and it surrounds the ligamentum teres.

Detach the limb. *Dissection.* To see the surface of the acetabulum the lower limb is to be separated from the trunk by dividing the interarticular ligament, and by cutting through any parts that connect it to the pelvis: at this stage the pelvic attachments of the round ligament can be better displayed.

Articular surfaces of *Surfaces of bone.* The articular surfaces of the bones are not completely covered with cartilage.

femur, In the head of the femur is a pit into which the round ligament is inserted.

acetabulum, The acetabulum is coated with cartilage at its circumference,

except opposite the cotyloid notch, and touches the head of the femur by this part: this articular surface is deep above, but gradually decreases towards the notch. cartilaginous externally.

Within the cartilage and close to the notch, is a mass of fat (fig. 189, *f*) covering about one third of the area of the cotyloid Fat in the bottom.

Fig. 204.*

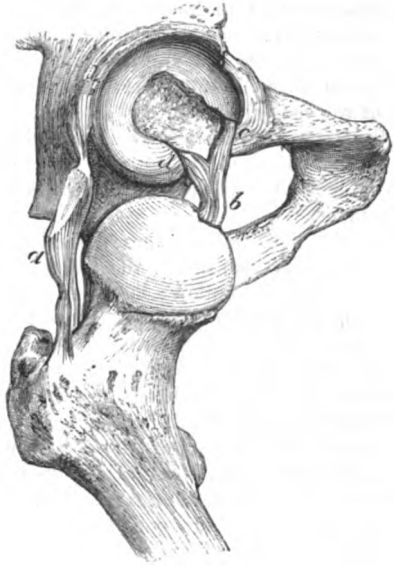

cavity, which constitutes the gland of Havers: it communicates with the fat of the thigh beneath the transverse ligament.

Movement. In this ball and socket joint, there are the same kinds of movement as in the shoulder, viz., flexion and extension, abduction and adduction, circumduction, and rotation. Kinds of motion.

Flexion and extension. In the swinging movement flexion is freer than extension, the thigh being capable of such elevation as to touch the belly. Swinging movement:

During swinging the head of the femur revolves in the bottom of the acetabulum, rotating around a line corresponding with the axis of the head and neck; and the rapidity and extent of the movements do not endanger the security of the joint, the head of the bone not having any tendency to escape. motion of head of femur,

In flexion, the back of the capsule and the ilio-trochanteric band are put on the stretch; and in extension, the strong ilio and pubio-femoral bands are tightened. state of ligaments.

In *abduction* and *adduction* the femur is removed from, or brought Lateral movement:

* Hip joint opened, to show the interarticular or round ligament. *a*. Part of the capsule. *b*. Ligamentum teres: *c*, its pubic, and, *d*, its ischial attachment.

towards the middle line of the body. Of the two, abduction is the most extensive, because the limb may soon meet its fellow when it is moved inwards, though, if it is carried in front of the other, adduction is considerable.

motion of the head, In both states the head moves in the opposite direction to the shaft. Thus, as the femur is abducted, the head descends, and the greater part of the articular surface projects below the acetabulum; and when the limb is raised to its utmost, the great trochanter comes to rest on the margin of the acetabulum, so as to limit farther motion. As the limb descends and approaches the other, the head rises into the socket of the joint, and is securely lodged, finally, in the deepest part of the cavity.

state of the ligaments. In abduction, the inner band of the capsule is tightened over the projecting head of the femur, the upper part being relaxed. And in adduction, the outer band of the capsule is rendered tense enough to arrest the movement.

How dislocation is produced in the lateral movements; Dislocation may take place in both these lateral movements, the edge of the cotyloid cavity serving as the fulcrum by which the femur can be lifted out of the hollow; in the one case (adduction) the neck of the femur rests on the brim of the acetabulum, and in the other (abduction) the great trochanter is supported on the margin of the joint-socket. After a dislocation has been reduced, the state of adduction, with the knees fastened together, is the securest position in which the limb can be placed, inasmuch as the head of the femur then occupies the deepest part of the acetabulum.

position after reduction.

Circumduction, In *circumduction*, the four kinds of angular motion above noticed take place in succession, viz., flexion, abduction, extension, and adduction; and the limb describes a cone, whose base is at its extremity, and apex at the union of the neck with the shaft of the femur. This movement is less free than in the shoulder-joint, because of the greater bend between the neck and shaft of the femur.

less free than in shoulder.

What rotation is. There are two kinds of *rotation*, internal and external: in the former, the great toe is turned in; and in the latter, the more extensive of the two, it is moved outwards.

Rotation in: In rotation inwards, the head of the femur rolls backwards horizontally across the acetabulum, the great trochanter being put forwards; and the shaft of the bone revolves around a line inside it, which passes from the head to the inner condyle. During this movement the posterior half of the capsule is put on the stretch, and the anterior is relaxed.

motion of bone,

state of ligament.

Rotation out: In rotation out the head of the bone rolls forwards across the cotyloid cavity, and the great trochanter is brought backwards, whilst the shaft of the femur moves round the line on its inner side before noticed. The fore part of the capsule is now put on the stretch, and the hinder is rendered loose.

motion of bone;

state of ligament;

The movement of rotation is destroyed by fracture of the neck of the bone. Its degree is proportioned to the length of the neck, and is therefore greater in the femur than in the humerus.

why greatest.

Use of bend of femur: *Use of bend of femur.* By means of the angle at the union of the neck with the shaft, the pelvis is more firmly propped than it would

be if the neck was in a line with the rest of the femur. It permits also greater surface contact between the head of the femur and the hip bone, since the whole head can be lodged in the cotyloid cavity in progression. It gives greater security to the joint in flexion and extension, for if the neck and shaft of the bone were in a line, only half of the articular surface could enter the socket of the innominate bone in walking, and running. The important movement of rotation is also due to this angle; and greater space is obtained through it for the location of the adductor muscles on the inner side of the femur.

greater surface-contact; gives security; rotation; and greater space for muscles.

Dissection. After the limb is removed, the attachments of all the muscles in the thigh are to be examined more minutely before the dissection of the leg is undertaken. The muscles should not be removed from the femur, but about two inches of each should be left for after study.

Examine attachment of muscles.

Section IV.

THE BACK OF THE LEG.

Directions. Before the dissection of the leg is begun, the student should make himself acquainted, as in the thigh, with the prominences of bone and muscle on the surface, and with the markings which indicate the position of the larger vessels.

Surface marking.

Prominences of bone. The bones of the leg can be traced beneath the skin from the knee to the ankle joint. On the inner side is the tibia, which is subcutaneous in all its extent, and is limited in front and behind by a sharp ridge: above, it presents in front a prominent tubercle into which the ligament of the patella is inserted; and below, it ends on the inner side of the ankle in the internal malleolar projection. On the outer side of the leg the lower half of the fibula may be felt with ease, but the upper half with more difficulty in consequence of the prominence of the muscles of the calf. The head of this bone may be recognised below the knee; and the lower end forms the eminence (malleolus) on the outer side of the ankle joint.

In the leg the tibia and fibula are superficial.

On the side of the ankle joint are the prominent malleoli; and when the joint is extended, the head of the astragalus can be felt below the tibia.

Ankle-joint.

Muscles and vessels of the leg. On the back of the leg is the swell of the calf: this is formed by the superficial muscles, and from it descends the firm band of the tendo Achillis, by which those muscles are connected with the heel. Between the tendon and the edge of the tibia, but nearest the former, is placed the superficial part of the posterior tibial artery. In front between the tibia and fibula are the flexor muscles of the ankle and the extensors of the toes, amongst which the anterior tibial artery lies deeply; the position of the vessel will be indicated by a line from the centre of the ankle-joint to the inner side of the head of the fibula.

Behind is calf of the leg, tendo Achillis, and tibial vessels.

Line of anterior tibial vessels.

Inner border of the foot.

Prominences of the foot. At the inner border of the foot, about an inch in front of the internal malleolus, is the prominent scaphoid bone pointing out the spot at which an amputation (Chopart's) is practised; whilst one inch and a half farther forwards is a slight depression marking the articulation between the internal cuneiform and the metatarsal bone of the great toe. About the centre of the

Outer border.

outer border of the foot is the eminence of the tarsal end of the fifth metatarsal bone. A line over the dorsum of the foot, from

Dorsal artery.

the centre of the ankle joint to the interval between the inner two toes, will lie over the position of the main artery.

Position of the part.

Position. For the dissection of the back of the leg, the limb is to be placed on its front, with the foot over the side of the dissecting-table; and the muscles of the calf are to be put on the stretch by fastening the foot.

Take away the skin,

Dissection. For the removal of the skin, one cut may be made along the middle of the leg to the sole of the foot, where a transverse incision is to be carried over the heel. The two resulting flaps of skin may be raised,—the outer one as far as the fibula, and the other as far as the inner margin of the tibia.

seek cutaneous nerves in the fat.

In the fat the cutaneous nerves and vessels are to be followed. On the inner side, close to the tibia, is the internal saphenous vein with the nerve of the same name, together with twigs of the internal cutaneous near the knee. In the centre of the leg lies the external saphenous vein, with the small sciatic nerve as its companion above, and the external saphenous nerve below the middle of the leg. On the outer side, in the upper third, cutaneous offsets of the external popliteal nerve will be met with.

Superficial fascia.

The *superficial fascia*, or the fatty layer of the back of the leg, is least thick over the tibia. Over the line of the superficial vessels it may be separated into two layers.

Two superficial veins.

SUPERFICIAL VEINS. Two veins appear in the dissection of the back of the leg, which are named saphenous—inner and outer.

Internal saphenous,

The *internal saphenous* vein (fig. 206, *d*) begins in an arch on the dorsum of the foot (p. 689). Ascending along the leg in front of the inner ankle, and then behind the inner edge of the tibia, it reaches the thigh (p. 608). In the leg the vein is joined by superficial branches, and by deep roots from the tibial veins.

external saphenous.

The *external saphenous* vein (fig. 205, *c*) begins at the outer end of the arch on the dorsum of the foot, and appears below the outer ankle. The vein then courses along the back of the leg to the ham, where it ends in the popliteal vein. It receives large branches about the heel, and others on the back of the leg, communicating with the internal saphenous.

Cutaneous arteries.

Cutaneous arteries accompany the superficial veins and nerves of the leg.

Cutaneous nerves.

CUTANEOUS NERVES (fig. 205). The nerves in the fat of the back of the leg are prolongations of branches already met with, viz., the internal and external saphenous, external popliteal, small sciatic, and internal cutaneous of the thigh.

Internal saphenous.

The *internal saphenous* nerve (fig. 205, [7]), accompanies the vein of

the same name beyond the knee (p. 628), and terminates at the middle of the inner border of the foot. In the leg the nerve gives

termination.

Fig. 205.*

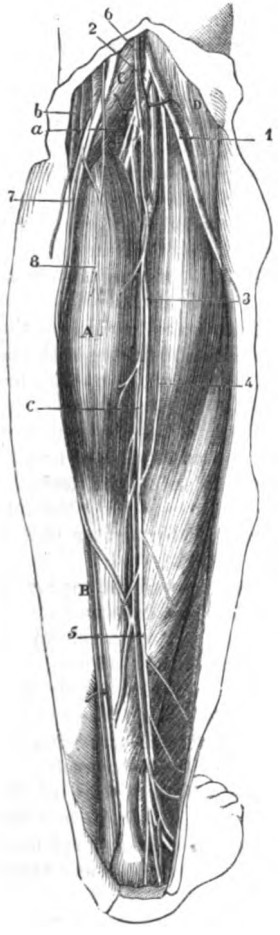

Fig. 206.†

* First view of the back of the leg (Illustrations of Dissections). *Muscles:* A. Gastrocnemius. B. Soleus. C. Semimembranosus. D. Biceps. *Vessels:* *a*. Popliteal artery. *b*. Inner saphenous vein. *c*. External saphenous vein. *Nerves:* 1. External, and 2, internal popliteal. 3. Short saphenous. 4. Communicating peroneal. 5. Common trunk of short saphenous. 6. Small sciatic. 7. Internal saphenous. 8. Internal cutaneous (inner piece).

† Second view of the back of the leg (Illustrations of Dissections). *Muscles:* A. Gastrocnemius, cut. B. Soleus. C. Plantaris. D. Semimembranosus. E. Semitendinosus. F. Tendo Achillis. *Vessels:* *a*. Popliteal artery. *b*. Inner lower articular. *c*. External lower articular. *d*. Internal saphenous vein. *e*. External saphenous vein. *Nerves:* 1. External popliteal. 2. Internal popliteal. 3. Short saphenous, cut. 4. Cutaneous plantar branch.

off lateral cutaneous offsets, and some of these turn over the tibia to the anterior aspect.

External saphenous ends on the foot;

The *external saphenous* nerve (fig. 205, [5]) is a branch of the internal popliteal (p. 655). Perforating the deep fascia about the middle of the leg, it is continued with the external saphenous vein below the outer ankle, and is distributed to the outer side of the foot and little toe. As soon as the nerve enters the fat it is joined by the communicating branch of the external popliteal; and near the heel

branches to the leg.

it gives large and long branches to the integuments.

Branches of the popliteal; communicating and cutaneous.

Cutaneous nerves of the external popliteal. One branch of the external popliteal trunk, viz. *communicating peroneal* (fig. 205, [4]), joins the external saphenous nerve about the middle of the leg: but not uncommonly this branch extends as a distinct nerve as far as the heel. One or two other small *cutaneous* offsets of the external popliteal terminate over the fore part and outer side of the leg in the upper half.

Termination of small sciatic.

The *small sciatic* nerve (fig. 205, [6]) perforates the fascia near the popliteal space, and reaches to about the middle of the leg with the external saphenous vein: it ramifies in the integuments, and joins the external saphenous nerve.

Termination of internal cutaneous.

Offset of the internal cutaneous (fig. 205, [3]). The inner branch of the internal cutaneous of the thigh (p. 609), extends to the middle of the leg, and communicates with the internal saphenous nerve.

Take away the fat.

Dissection. The deep fascia will be seen by removing the fat. The superficial vessels and nerves may be either cut or turned aside.

Deep fascia.

The special or *deep fascia* on the posterior aspect of the leg covers the muscles, and sends a thick process between the deep and superficial layers. Above, it is continuous with the investing membrane of the thigh, and receives offsets from the tendons about the knee; and

Continuation.

and attachments.

below, it joins the two annular ligaments (p. 690). Externally it is continued uninterruptedly from the one aspect of the limb to the other, but internally it is fixed to the edge of the tibia. Veins are transmitted through it from the deep to the superficial vessels.

Take away the fascia.

Dissection. The fascia is to be divided along the centre of the leg as far as the heel, and is to be taken from the surface of the gastrocnemius muscle. By fixing with a stitch the inner cut head of the gastrocnemius, the fibres of the muscle will be more easily cleaned.

Muscles in superficial layer.

Superficial Layer of Muscles. In the calf of the leg there are three muscles, gastrocnemius, soleus, and plantaris, which extend the ankle. The two first are large, giving rise to the prominence on the surface, and end below by a common tendon; but the last, inconsiderable in size, is chiefly tendinous.

Gastrocnemius

The Gastrocnemius (fig. 205, [A]), the most superficial muscle, is tendinous along the middle, and has above two distinct pieces or heads, which connect it with the condyles of the femur. The inner

arises by two heads from the femur,

head of *origin* is attached by a large tendon to an impression at the posterior aspect of the inner condyle, behind the insertion of the adductor magnus; and by fleshy fibres to the line above the condyle.

The outer head is fixed by tendon to a pit on the outer surface of the corresponding condyle, above the attachment of the popliteus muscle, and to the upper and hinder part of the same condyle. The fleshy fibres of the two heads are united along the middle line by a narrow thin aponeurosis, and terminate inferiorly with the soleus in the common tendon of insertion.

ends below in tendo Achillis.

One surface is covered by the fascia. The other is in contact with the soleus and plantaris, and with the popliteal vessels and the internal popliteal nerve. The heads, by which the muscle arises, assist to form the lateral boundaries of the popliteal space : and the fleshy inner one descends lower than the outer. In the outer head a piece of fibro-cartilage or a sesamoid bone may exist.

Parts covered by it.

Action. When the foot is unsupported, the gastrocnemius extends the ankle ; and when the toes rest on the ground, it raises the os calcis and the weight of the body, as in standing on the toes, and in progression.

Use with the foot free, and fixed.

Taking its fixed point at the os calcis, the muscle draws down the femur so as to bend the knee-joint.

Acting from below.

Dissection. To see the soleus, the gastrocnemius is to be reflected by cutting across the remaining head (fig. 206), and the vessels and nerves it receives. After the muscle has been thrown down, the soleus and plantaris must be cleaned.

Detach gastrocnemius.

The SOLEUS (fig. 206, B) is a large flat muscle, which is attached to both bones of the leg. It *arises* from the head, and the upper third or half of the posterior surface of the shaft of the fibula ; from the oblique line across the tibia, and from the posterior edge of this bone in the middle third ; and between the bones from an aponeurotic arch over the large bloodvessels. Its fibres are directed downwards to the common tendon.

Soleus is attached to the bones of the leg, and joins the tendon below.

The superficial surface of the soleus is in contact with the gastrocnemius ; and where the two touch they are aponeurotic. Beneath the soleus lie the bones of the leg, the deep layer of muscles, and the vessels and nerves.

Parts over and under it.

Action. In its action on the foot the soleus, like the gastrocnemius, extends the ankle and points the toes when the foot is free to move ; and raises the heel if the toes rest on the ground. By the sudden and powerful contraction of the fibres of both muscles, the common tendon is sometimes broken across.

Use, the foot free, and fixed : rupture of tendon.

If it acts from the os calcis, it will draw back the bones of the leg into a vertical position over the foot, as the body is raised to the erect posture after stooping.

Acting from below.

TENDO ACHILLIS (fig. 206, F). The *common tendon* of the gastrocnemius and soleus is one of the strongest in the body. About three inches wide above, it commences at the middle of the leg, though it receives fleshy fibres on the under surface nearly to the lower end : below it is narrowed, and is *inserted* into the lower half of the tuber calcis at the posterior aspect. A bursa intervenes between it and the upper part of the tuberosity. The tendon is close beneath the fascia ; and lying along its outer side, but superficial to it, are the external saphenous vein and nerve.

Tendo Achillis : extent, and insertion.

Plantaris. The PLANTARIS (fig. 206, [c]) is remarkable in having the longest tendon in the body, which takes the appearance of a riband when

Origin. it is stretched laterally. About three-quarters of an inch wide, the muscle *arises* from the line above the outer condyle of the femur, and from the posterior ligament of the knee-joint; and the tendon

Insertion. is *inserted* into the os calcis with or by the side of the tendo Achillis, or into the fascia of the leg.

Position of the muscle. The belly of the muscle, about three inches in length, is concealed by the gastrocnemius, but the tendon appears on the inner side of the tendo Achillis about the middle of the leg. This little muscle crosses the popliteal vessels, and lies on the soleus.

Use like gastrocnemius. *Action.* It assists slightly the gastrocnemius in extending the ankle if the foot is not fixed; and in bending the knee-joint if the foot is immoveable.

Detach soleus, *Dissection* (fig. 207). The soleus is to be detached from the bones of the leg, and the muscles and nerves entering it are to be divided; but in raising it, the student should take care not to injure the thin deep fascia and the vessels and nerves beneath. The superficial muscles may be next removed by cutting through their tendons near the os calcis; and the bursa between the tendo Achillis and the os calcis should be opened.

and clean the deep fascia. The piece of fascia between the muscles of the superficial and deep layers is next to be cleaned; and the integuments between the inner ankle and the heel are to be taken away to lay bare the annular ligament, but a cutaneous nerve to the sole of the foot, which pierces the ligament, is to be preserved.

Deep part of the fascia of the leg. *Deep part of the fascia.* This intermuscular piece of the fascia of the leg is fixed to the tibia and fibula, and binds down the deep layer of flexor muscles. Beneath the soleus it is thin and indistinct; but lower in the limb it is much stronger, and is marked by some transverse fibres near the malleoli, which give it the appearance and office of an annular ligament in that situation. Inferiorly it joins the internal annular ligament between the heel and the inner ankle.

Clean the deep muscles: *Dissection.* The deep layer of muscles, the posterior tibial nerve, and the trunk and offsets of the posterior tibial vessels, will be laid bare by the removal of the fascia and the areolar tissue. A muscle between the bones (tibialis posticus) is partly concealed by an aponeurosis which gives origin to the two lateral muscles (flexor communis and flexor pollicis); and it will not fully appear until after the membrane covering it has been divided longitudinally, and reflected to the sides.

dissect peroneal artery. To prepare the peroneal artery, evert and partly divide the flexor pollicis in which it is contained; then define branches of it to the front of the leg, the outer side of the foot, and to join the posterior tibial artery.

Four muscles in the deep layer. DEEP LAYER OF MUSCLES (fig. 207). The deep muscles at the back of the leg are four in number, viz., popliteus, flexor longus pollicis, flexor longus digitorum, and tibialis posticus. The first of these is close to the knee-joint; it crosses the bones, and is covered

Position and by a special aponeurosis. The flexors lie on the bones, the one of

the great toe resting on the fibula, and that of the other toes on the tibia. And the tibialis covers the interosseous membrane. With the exception of the popliteus, all enter the sole of the foot; and have a fleshy part parallel to the bones of the leg, and a tendinous part beneath the tarsus. destination.

Fig. 207.*

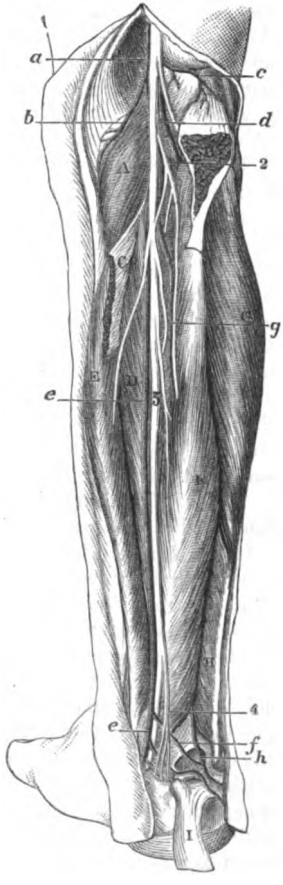

Popliteus arises within knee-joint.

Inserted into tibia.

Parts around it.

Use with tibia free,

and fixed.

Flexor longus pollicis is attached to fibula.

The POPLITEUS (fig. 207 A) arises by tendon, within the capsule of the knee-joint, from the front of an oblong depression on the outer surface of the external condyle of the femur; and external to the capsule of the joint, some fleshy fibres arise from the posterior ligament. The tendon gives rise to fibres, which are *inserted* into the tibia above the oblique line on the posterior surface.

The muscle rests on the tibia, and is covered by a fascia derived in great part from the tendon of the semimembranosus muscle: on it lie the popliteal vessels and nerve, and the gastrocnemius and plantaris. Along the upper border are the lower articular vessels and nerve of the inner side of the knee; and the lower border corresponds with the attachment of the soleus on the tibia. The origin will be seen with the dissection of the ligaments of the knee-joint.

Action. The leg being free, the muscle bends the knee-joint, and then rotates inwards the tibia. The foot resting on the ground, it will support the knee. According to the view of Theile, it retracts the external semilunar fibro-cartilage.

The FLEXOR LONGUS POLLICIS (fig. 207, F) arises below the soleus from the lower half or two thirds of the posterior surface of the fibula; from the intermuscular septum between it and the peronei muscles; and from the aponeurosis over

* Deep dissection of the back of the leg (Illustrations of Dissections). *Muscles:* A. Popliteus. B. Outer, and C, inner part of soleus, cut. D. Tibialis posticus. E. Flexor digitorum. F. Flexor pollicis. G. Peroneus longus. H. Peroneus brevis. I. Tendo Achillis. *Arteries:* *a.* Popliteal. *b.* Inferior internal, and *c*, inferior external articular. *d.* Anterior tibial. *e.* Posterior tibial, and *f*, its communicating branch to peroneal. *g.* Peroneal artery. *h.* Continuation of peroneal to outer side of the foot. *Nerves:* 1. Internal popliteal. 2. Muscular branch of posterior tibial. 3. Posterior tibial. 4. Cutaneous plantar.

the tibialis. Inferiorly the tendon of the muscle enters a groove in the astragalus, and crosses the sole of the foot to its insertion into the great toe.

Connections. Above, the muscle is covered by the soleus; but below, it is superficial, and is in contact with the fascia. It lies on the fibula and lower end of the tibia, and conceals the peroneal vessels. Along the inner side are the posterior tibial nerve and vessels: and contiguous to the outer margin, but separated by fascia, are the peronei muscles.

Use, the foot being free, *Action.* The foot being unsupported, the flexor bends the last phalanx of the great toe, and extends then the ankle.

and fixed. The foot resting on the ground, the muscle raises the heel; and it moves back the fibula as the body rises from stooping.

Flexor longus digitorum. The FLEXOR LONGUS DIGITORUM (fig. 207, E flexor perforans) *arises*

Origin. from the posterior surface of the tibia, extending from the attachment of the soleus to about three inches from the lower extremity; and from the aponeurosis covering the tibialis posticus. Its tendon

Enters annular ligament. enters a partition in the annular ligament, which is superficial to the sheath of the tibialis; and it divides in the sole of the foot into tendons for the four outer toes.

Part is superficial below soleus. The muscle is narrow and pointed above, and is placed beneath the soleus; but in the lower half it is in contact with the fascia, and the posterior tibial vessels and nerve lie on it. The deep surface rests on the tibia and the tibialis posticus.

Use, with foot free, *Action.* The muscle bends the farthest phalangeal joints of the four smaller toes, and then extends the ankle.

and fixed. If the toes are in contact with the ground, the flexor helps to raise the heel in walking; and to move back the tibia in the act of rising from stooping.

Tibialis posticus. The TIBIALIS POSTICUS (fig. 207, D) occupies the interval between

Origin. the bones of the leg, but it crosses over the tibia inferiorly to reach the inner side of the foot. The muscle *arises* from an aponeurosis superficial to it, and from the interosseous membrane, except about one inch below; from an impression along the outer border of the tibia, which reaches from the head of the bone to rather beyond the attachment of the flexor longus digitorum; and from the adjacent inner surface of the shaft of the fibula as far down as the lowest fifth. In the lower part of the leg the muscle is directed beneath the flexor digitorum; and its tendon, entering the inner space in the annular ligament, reaches the inner side of the foot to be in-

Insertion. serted into the scaphoid and other bones (p. 687).

Muscles and vessels in connection with it. The tibialis is concealed by the aponeurosis before mentioned, and is overlapped by the neighbouring muscles; but in the lower part of the leg it is placed between the tibia and the long flexor of the toes. On the muscle are the posterior tibial vessels and nerve. The upper end presents two pointed processes of attachment—that to the tibia being the highest—between which the anterior tibial vessels are directed forwards.

Use, with foot free, *Action.* Its action on the moveable foot is to shorten the inner border by drawing down the scaphoid bone, and to extend the ankle

joint. The toes resting on the ground, it will aid the muscles of the calf in raising the heel in the progression of the body. and fixed:

In standing, the muscle can raise the inner border of the foot with the tibialis anticus, so as to throw the weight of the body on the outer edge. in standing,

As the body rises from stooping, the tibialis draws back the bones of the leg, with the soleus. in rising up.

The *aponeurosis* covering the tibialis is attached laterally to the bones, but has a defined border inferiorly over the muscle. By one surface it gives origin to the flexors of the toes, and by the other to the tibialis. The muscle covered by an aponeurosis.

The POSTERIOR TIBIAL ARTERY (fig. 207, *e*) is one of the branches resulting from the bifurcation of the popliteal trunk (p. 652). The vessel extends from the lower border of the popliteus muscle to the lower edge of the internal annular ligament, where it ends in two plantar branches for the sole of the foot. Posterior tibial artery, extent,

At its origin the artery lies midway between the tibia and fibula, but as it approaches the lower part of the leg it gradually inclines inwards; and at its termination it is placed below the tibia, internal to the centre of the hollow between the heel and the inner ankle. course.

As far as the middle (in length) of the leg the vessel is concealed by two muscles of the calf, viz., gastrocnemius and soleus; but below that spot, as it lies between the tendo Achillis and the inner edge of the tibia, it is covered only by the teguments and the deep fascia. At its termination it is placed beneath the annular ligament. For its upper half the trunk lies over the tibialis posticus, but afterwards on the flexor digitorum, and on the lower end of the tibia and the ankle-joint. On the outer side is the flexor pollicis. Parts covering the upper and lower half: parts beneath it.

Between the heel and the ankle, the artery is placed between the tendons of the common flexor of the digits and special flexor of the great toe. Beneath annular ligament.

Venæ comites closely surround the vessel. The posterior tibial nerve is at first internal to the artery; but at the distance of one inch and a half it crosses to the outer side, and retains that position throughout. Veins. Nerve.

This artery supplies *branches* to the muscles and the tibia, and a large peroneal trunk to the outer side of the leg. Branches.

a. Muscular branches enter the deep layer of muscles, and the soleus; and an offset from the branch to the soleus pierces the attachment of that muscle to the tibia, and ascends to the knee-joint. Muscular.

b. A *nutritious artery* of the shaft of the tibia is uncertain in its place of origin: penetrating the tibialis, it enters the canal on the posterior surface of the bone, and ramifies in the interior. Nutritious to tibia.

c. A *communicating* branch (*f*) arises opposite the lower end of the tibia, and passes outwards beneath the flexor pollicis, to unite in an arch with a corresponding offset of the peroneal artery. Communicating.

d. Articular branches arise from the artery opposite the ankle-joint, and enter the articulation. Articular branches.

e. Cutaneous offsets appear through the fascia in the lower half Cutaneous offsets.

of the leg; the largest of these pierces the annular ligament, and accompanies the cutaneous plantar nerve to the sole of the foot.

Size of tibial changes.

Peculiarities. If the *posterior tibial artery* is smaller than usual, or absent, its deficiencies in the foot will be supplied by a large communicating branch from the peroneal artery, which is directed inwards at the lower end of the tibia, and either joins the small tibial vessel, or runs alone to the sole of the foot.

Peroneal artery

The PERONEAL ARTERY (fig. 207, *g*) is often as large as the posterior tibial, and arises from that vessel about one inch and a half from the beginning. It takes the fibula as its guide, and lying close

is contained in flexor pollicis.

to that bone in the fibres of the flexor pollicis, reaches the lower part of the interosseous membrane. At this spot it sends forwards a branch to the front of the leg (anterior peroneal); and it is directed onwards over the articulation between the tibia and fibula

Termination.

to the outer side of the heel (*h*), where it terminates in branches, which anastomose with offsets of the posterior tibial, and with the tarsal and external plantar arteries.

Veins and nerve.

Two companion veins surround the artery: and the nerve to the flexor pollicis lies on it generally.

Branches.

Branches. Besides the anterior peroneal, it furnishes muscular, nutritious, and communicating offsets.

Muscular.

a. Muscular branches are distributed to the soleus, tibialis posticus, and flexor pollicis; and some turn round the fibula to the peronei muscles, lying in grooves in the bone.

Nutritious to fibula.

b. The *nutritious* artery is smaller than that to the tibia, and is transmitted through the tibialis posticus to the aperture about the middle of the fibula.

Anterior peroneal to front of foot.

c. The *anterior peroneal* branch passes forwards through an opening in the lower end of the interosseous membrane, and is continued to the dorsum and outer part of the foot; on the front of the leg and foot it anastomoses with the external malleolar and tarsal branches of the anterior tibial artery.

Communicating.

d. A *communicating* offset near the ankle joins in an arch with a similar branch of the posterior tibial. Sometimes there is a second arch between the same vessels.

Peculiarities. The anterior branch of the peroneal may take the place of the anterior tibial artery on the dorsum of the foot.

Substitutions.

A compensating principle may be observed amongst the arteries of the foot as in those of the hand, by which the deficiency in one is supplied by an enlarged offset of another.

Posterior tibial veins.

The POSTERIOR TIBIAL VEINS begin on the inner side of the foot by the union of the plantar: they ascend, one at each side of the artery, and unite with the anterior tibial at the lower border of the popliteus to form the large popliteal vein. They receive the peroneal veins, and branches corresponding with the offsets of the artery: branches connect them with the saphenous veins.

Posterior tibial nerve.

The POSTERIOR TIBIAL NERVE (fig. 207, [3]) a continuation of the internal popliteal (p. 654), reaches, like the artery, from the lower border of the popliteus muscle to the interval between the os calcis

and the inner malleolus. Whilst beneath the annular ligament, or somewhat higher than it, the nerve divides into the internal and external plantar branches of the foot. extent,

Its connections with surrounding muscles are the same as those of the artery ; but its position to the vessel changes, for it lies on the inner side above the origin of the peroneal offset, but thence to the termination, on the outer side. Its branches are muscular and cutaneous. and connections. Branches.

Muscular branches enter the deep flexors, and arise either separately along the trunk, or together from the upper end of the nerve. There is an offset for each of the muscles except the popliteus ; but the branch of the tibialis is the largest, and that for the flexor pollicis lies on the peroneal artery. Muscular to the deep flexors.

A *cutaneous nerve* of the *sole* of the *foot* (fig. 207, 4) begins above the os calcis, and piercing the internal annular ligament as two or more pieces, ends in the integuments of the inner and under parts of the heel : this nerve will be followed to its termination in the dissection of the foot (fig. 208). Cutaneous of the foot.

The *internal annular ligament* stretches between the heel and the inner ankle, and serves to confine the tendons of the deep layer of muscles of the foot and toes. Attached by a pointed piece to the internal malleolus, the fibres diverge, and are inserted into the os calcis. One border (upper) is continuous with the fascia of the leg ; and the opposite gives attachment to the abductor pollicis muscle of the foot. Internal annular ligament: attachments.

Beneath it are sheaths for the tendons. The innermost incloses the tibialis posticus, lodged in a groove in the malleolus. Immediately behind this is another space for the flexor digitorum. And about three quarters of an inch nearer the os calcis is the flexor pollicis, resting in a groove in the astragalus. Each sheath is lined by a synovial membrane. Sheaths: their position.

Between the tendons of the two flexors of the digits are placed the tibial vessels and nerve.

Section V.

SOLE OF THE FOOT.

Position. The foot is to be placed over a block of moderate thickness with the sole towards the dissector ; and the part is to be made tense by fixing the heel with hooks, and by separating, and fastening apart the toes. Position of the part.

Dissection. The skin is to be raised as two flaps, inner and outer, by means of one incision along the centre of the sole from the heel to the front ; and by another across the foot at the root of the toes. Afterwards the skin is to be removed from each toe, and the digital vessels and nerves on the sides are to be dissected out at the same time. Raise the skin

and dissect cutaneous nerves.

In the fat near the heel the student should follow the cutaneous nerve of the sole (p. 675); and he may trace out, at a little distance from each border of the foot, some small branches of the plantar nerves and arteries.

Subcutaneous fat.

The *subcutaneous fat* is very abundant, and forms a thick cushion over the points that press most on the ground in standing, viz., over the os calcis, and the metatarso-phalangeal articulations.

Lay bare the plantar fascia,

Dissection. The fat should be now removed, and the plantar fascia laid bare. Beginning the dissection near the heel, follow forwards the fascia towards the toes, to each of which a process is to be traced. In the intervals between those processes the digital nerves and arteries will be detected amongst much fatty and fibrous tissues; but the vessels and nerves to the inner side of the great toe and outer side of the little toe, pierce the fascia farther back than the rest.

and the digital vessels and nerves:

define the ligament of the toes.

The student is next to define a transverse fibrous band across the toes, over the digital vessels and nerves; and when this has been displayed, he may remove the superficial fascia from the toes to see the sheaths of the tendons.

Plantar fascia:

PLANTAR FASCIA. The special fascia of the sole of the foot is of a pearly white colour and great strength, and sends septa between the muscles. Its thickness varies in different parts of the foot: and from this circumstance, and the existence of longitudinal depressions over the two chief intermuscular septa, the fascia is divided into a central and two lateral pieces.

division into parts.

Central part

The central part, which is much the thickest, is pointed at its attachment to the os calcis, but widens and becomes thinner as it extends forwards. A slight depression, corresponding with an intermuscular septum, marks its limit on each side: and opposite the heads of the metatarsal bones it divides into five processes, which send fibres to the teguments near the web of the foot, and are continued onwards to the toes, one to each. Where the pieces separate from each other, the digital vessels and nerves and the lumbricales muscles become superficial, and are arched over by transverse fibres.

divides into five pieces:

termination of the pieces.

If one of the digital processes be divided longitudinally, and its parts reflected to the sides, it will be seen to join the sheath of the flexor tendons, and to be fixed laterally into the margins of the metatarsal bone, and into the transverse metatarsal ligament.

Inner piece of the fascia;

outer piece.

The lateral pieces of the fascia are thinner than the central one. On the inner margin of the foot the fascia has but little strength, and is continued to the dorsum; but on the outer side it is increased in thickness, and presents a strong band between the os calcis and the projection of the fifth metatarsal bone.

Expose the septa.

Dissection. To examine the septa, a longitudinal incision may be made along the middle of the foot through the central piece of the fascia, and a transverse one near the calcaneum. On detaching the fascia from the subjacent flexor brevis digitorum, by carrying the scalpel from before backwards, the septal processes will appear on the sides of that muscle.

The *intermuscular septa* pass down on the sides of the flexor brevis digitorum, and a piece of fascia reaches across the foot from the one septum to the other, beneath that flexor, so as to isolate it. Two intermuscular septa.

The *inner* septum lies between the short flexor and the abductor pollicis; and the internal plantar nerve and vessels, and the tendon of the flexor pollicis longus, pass through it. Inner

The *outer* partition, between the short flexor and the abductor minimi digiti, is pierced by the digital nerve and vessels for the outer side of the little toe. and outer.

The *superficial transverse ligament* crosses the roots of the toes, and is contained in the skin forming the rudimentary web of the foot. It is attached at the ends to the sheath of the flexor tendons of the great and the little toe, and is connected with the sheaths of the others as it lies over them. Beneath it the digital nerves and vessels issue. Transverse ligament of the toes.

The *sheaths* of the *flexor tendons* (fig. 209, G) are similar to those of the fingers, though not so distinct, and serve to confine the tendons against the grooved bones. The sheath is weak opposite the articulations between the phalanges, but is strong opposite the centre of both the metatarsal and the next phalanx. Each is lubricated by a synovial membrane, and contains the tendons of the long and short flexor muscles. Sheaths of flexor tendons.

Dissection (fig. 208). In the sole of the foot the muscles are numerous, and have been arranged in four layers. To prepare the first layer all the fascia must be taken away; but this dissection must be made with some care, lest the digital nerves and vessels, which become superficial to the central muscle towards the toes, should be injured. Dissect first layer of muscles.

The tendons of the short flexor muscle are to be followed to the toes, and one or more of the sheaths in which they are contained should be opened.

FIRST LAYER OF MUSCLES. In this layer are three muscles, viz., the flexor brevis digitorum, the abductor pollicis, and abductor minimi digiti. The short flexor of the toes lies in the centre of the foot; and each of the others is in a line with the toe on which it acts. Muscles in the first layer.

The ABDUCTOR POLLICIS (fig. 208, A), the most internal muscle of the superficial layer, takes *origin* from the inner side of the larger tubercle on the under surface of the os calcis: from the plantar fascia; and from the lower border of the internal annular ligament, and the inner border of the foot as far as the scaphoid bone. In front the muscle ends in a tendon, which is joined by fibres of the short flexor, and is *inserted* into the inner side of the base of the metatarsal phalanx of the great toe. Abductor pollicis; origin; insertion:

The cutaneous surface of the muscle is in contact with the plantar fascia; and the other touches the tendons of the tibial muscles, the plantar vessels and nerves, and the tendons of the long flexors of the toes with the accessorius muscle. connections

Action. This abductor acts chiefly as a flexor of the metatarso-phalangeal joint of the great toe, but it will abduct slightly that toe from the others. Use, as flexor and abductor.

Flexor brevis digitorum

The FLEXOR BREVIS DIGITORUM (fig. 208, B, flexor perforatus) *arises* posteriorly by a pointed process from the inner part of the larger tubercle of the os calcis, and from the plantar fascia and the septa. About the centre of the foot the muscle ends in four small tendons, which are directed forwards over the tendons of the long flexor, and entering the sheaths of the four smaller toes, are *inserted* into the middle phalanges. In the sheath of the toe the tendon of this muscle lies at first, (in this position of the foot) on the long flexor ; opposite the centre of the metatarsal phalanx it is slit for the passage of the other, and is attached by two processes to the sides of the middle phalanx.

divides into tendons for four toes.

Insertion.

Connections.

The short flexor of the toes is contained in a sheath of the plantar fascia, and occupies the middle of the foot. It conceals the tendon of the long flexor of the toes, the accessory muscle, and the external plantar vessels and nerve.

Use on the phalangeal joints.

Action. It bends the nearest phalangeal joint of the four smaller toes, like the flexor sublimis in the upper limb, and approximates the toes at same time.

Abductor of the little toe.

The ABDUCTOR MINIMI DIGITI (fig. 208, C) has a wide *origin* behind from the small outer tubercle of the os calcis, from the front of the inner tubercle, and from the plantar fascia and the external intermuscular septum.

Origin and insertion.

It ends anteriorly in a tendon which is *inserted* into the outer side of the base of the metatarsal phalanx of the little toe.

Is at side of the foot.

The muscle lies along the outer border of the foot, and conceals the flexor accessorius, and the tendon of the peroneus longus. On its inner side are the external plantar vessels and nerve. Sometimes a part of the muscle is fixed into the projection of the fifth metatarsal bone.

Use as abductor and flexor.

Action. Though it can abduct the little toe from the others, as the name signifies, its chief use is to bend the metatarso-phalangeal joint.

Dissect the next muscular layer, and

Dissection. To bring into view the second layer of muscles and the plantar vessels and nerves, the muscles already examined must be reflected (fig. 209). Cut through the flexor brevis at the os calcis, and as it is raised, notice a branch of nerve and artery to it. Dividing the abductor minimi digiti near its origin, and turning it to the outer side of the foot, seek its nerve and vessel close to the calcaneum. The abductor pollicis can be drawn aside if it is necessary, but it may remain uncut till afterwards.

plantar vessels and nerves.

Next the internal plantar vessels and nerve are to be followed forwards to their termination, and backwards to their origin ; and the external plantar vessels and nerve, the tendons of the long flexors of the toes, the accessory muscle, and the small lumbricales, should be freed from fat.

Two plantar arteries ; inner and outer.

The PLANTAR ARTERIES (fig. 209) are the terminal branches of the posterior tibial trunk, and supply digital offsets to the toes. They are two in number, and are named external and internal from their relative position in the sole of the foot. Of the two the external is the larger, and forms the plantar arch of arteries.

The *internal* artery (*b*) is inconsiderable in size, and accompanies the internal plantar nerve, under cover of the abductor pollicis, as far as the middle of the foot, where it ends in four superficial digital branches. (Illustrations of Dissections, p. 437.) Internal small; course and ending.

Fig. 208.*

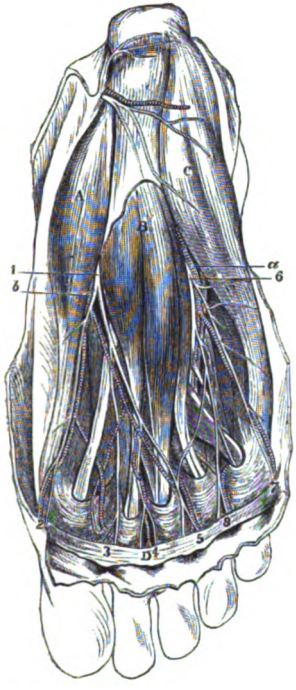

Fig. 209.†

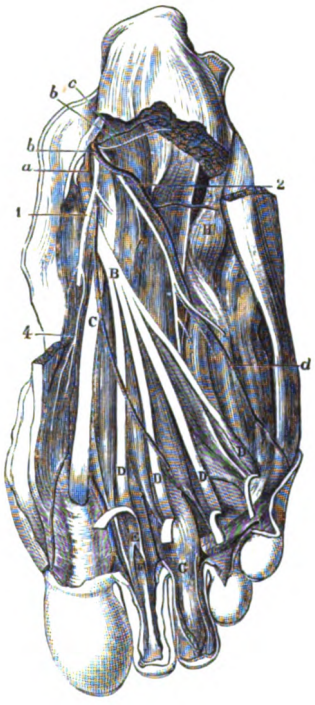

Branches. The artery furnishes muscular branches, like the nerve, to the abductor pollicis and flexor digitorum perforatus, and to the flexor brevis pollicis and the two internal lumbricales. Its super- Branches to muscles; and superficial digital;

* First view of the sole of the foot (Illustrations of Dissections).—*Muscles:* A. Abductor pollicis. B. Flexor brevis digitorum. C. Abductor minimi digiti. D. Ligament of the toes. *Arteries*: *a*. External plantar, *b*. Internal plantar. *Nerves:* 1. Internal plantar, with its four branches, 2, 3, 4 and 5, for three toes and a half. 6. External plantar nerve, with two digital branches, 7 and 8, for one toe and a half.

† Second view of the sole of the foot (Illustrations of Dissections). *Muscles:* A. Musculus accessorius. B. Tendon of flexor digitorum longus. C. Tendon of flexor longus pollicis. D, marks the four lumbricales muscles, but the letters are put on the tendons of the flexor digitorum perforans. E. Tendon of flexor perforatus. F. Tendon of flexor perforans. G. Sheath of flexor tendons. H. Tendon of peroneus longus. *Arteries:* *a*. Internal plantar. *b*. External plantar. *c*. Branch to abductor minimi digiti. *d*. Branch to outer side of little toe. *Nerves:* 1. Internal, and 2, External plantar. 4. Branch to flexor brevis pollicis.

ficial digital branches accompany the digital nerves of the internal plantar (fig. 208), and are thus disposed of:—

first, second, third, fourth.

The *first* is distributed to the inner side of the foot and great toe; the *second* lies over the first interosseous space; the *third* corresponds with the second space; and the *fourth* is placed over the third space. At the root of the toes the last three join the deeper digital arteries in those spaces.

External artery has curved course;

The *external* artery (*a*) takes an arched course in the foot, with the concavity of the arch turned inwards. The vessel is first directed outwards across the sole, and then obliquely inwards towards the root of the great toe, so that it crosses the foot twice. In the first half of its extent, viz. from the inner side of the calcaneum to the base of the metatarsal bone of the little toe, the artery is comparatively superficial; in the other half, between the little and the great toe, it lies deeply in the foot, and forms the plantar arch.

partly superficial, partly deep.

Superficial part:

Only the first part of the artery is now laid bare; the remaining portion, supplying the digital branches, will be noticed after the examination of the third layer of muscles (p. 685).

connections,

As far as the metatarsal bone of the little toe, the vessel is concealed by the abductor pollicis and the flexor brevis digitorum; but for a short distance near its termination it lies in the interval between the last muscle and the abductor minimi digiti. In this extent it is placed on the os calcis, and the flexor accessorius: and it is accompanied by venæ comites, and the external plantar nerve.

veins and nerve.

Branches.

It supplies offsets to the muscles between which it lies, and others to the outer side of the foot for anastomosis with the peroneal artery.

Plantar nerves also two.

The PLANTAR NERVES (fig. 209) are derived from the bifurcation of the posterior tibial trunk behind the inner ankle. They are two in number, like the arteries, and have the same anatomy as those vessels, for each accompanies a plantar artery: but the larger nerve lies with the smaller bloodvessel.

Internal nerve to three toes and a half:

The *internal plantar* nerve (1) courses between the short flexor of the toes and the abductor pollicis, and giving but few muscular offsets, divides into four digital branches (fig. 208 2, 3, 4, 5,) for the supply of both sides of the inner three toes, and half the fourth; it resembles thus the median nerve of the hand in the distribution of its branches.

muscular branches.

Muscular offsets are given by it to the short flexor of the toes (perforatus) and the abductor pollicis; and a few superficial twigs perforate the fascia.

Digital nerves are divided except first;

The four *digital* nerves have a numerical designation, and the first is nearest the inner border of the foot. The branch (2) to the inner side of the great toe is undivided, but the others are bifurcated at the cleft between the toes.

muscular branches;

Muscular branches are furnished by these nerves before they reach the toes; thus, the first (most internal) supplies the flexor brevis pollicis; the second gives a branch to the inner lumbrical muscle; and the third, to the next lumbricalis.

Digital nerves on the toes. Each of the outer three nerves, being divided at the spot mentioned, supplies the contiguous sides of two toes, whilst the first belongs altogether to the inner side of the great toe; all give offsets to the teguments, and the cutis beneath the nail, and articular filaments are distributed to the joints as in the fingers. give cutaneous and articular offsets.

The *external plantar* nerve (fig. 209, [2]) is spent chiefly in the deep muscles of the sole of the foot, but it furnishes digital nerves to both sides of the little toe, and the outer side of the next. It corresponds in its distribution with the ulnar nerve in the hand. External plantar to one toe and a half;

It has the same course as the external plantar artery, and divides at the outer margin of the flexor brevis digitorum into a superficial and a deep portion:—the former gives origin to two digital nerves; but the latter accompanies the arch of the plantar artery into the foot, and will be dissected afterwards. has superficial and deep parts.

Whilst the external plantar nerve is concealed by the short flexor of the toes, it gives muscular branches to the abductor minimi digiti and the flexor accessorius. Branches.

The *digital branches* of the external plantar nerve (fig. 208) are two. One ([7]) is undivided; it is distributed to the outer side of the little toe, and gives offsets to the flexor brevis minimi digiti, and oftentimes to the interosseous muscles of the fourth space. The other ([8]) bifurcates at the cleft between the outer two toes, and supplies their collateral surfaces: this nerve communicates in the foot with the last digital branch of the internal plantar nerve. Two digital branches: one single, one divided

On the sides of the toes the digital nerves have the same distribution as those from the other plantar trunk, and end like them in a tuft of fine branches at the extremity of the digit. distribution like others.

Dissection (fig. 209). To complete the preparation of the second layer of muscles, the origin of the abductor pollicis should be detached from the os calcis, and the muscle should be turned inwards. The internal plantar nerve and artery, and the superficial portion of the external plantar nerve, are to be cut across and thrown forwards; but the external plantar artery and the nerve with it are not to be injured. All the fat, and the loose tissue and fascia, are then to be taken away near the toes. Lay bare second layer of muscles.

SECOND LAYER OF MUSCLES (fig. 209). In this layer are the tendons of the two flexor muscles at the back of the leg, viz., flexor longus digitorum and flexor longus pollicis, which cross one another. Connected with the former, soon after it enters the foot, is an accessory muscle; and at its division into pieces four fleshy slips (lumbricales) are added to it. Second layer.

The tendon of the FLEXOR LONGUS DIGITORUM (fig. 209, [B]), whilst entering the foot beneath the annular ligament, lies on the internal lateral ligament of the ankle joint. In the foot it is directed obliquely towards the centre, where it is joined by the tendon of the flexor longus pollicis and the accessory muscle, and divides into tendons for the four outer toes. Tendon of the flexor of the toes divides into four:

Each tendon enters the sheath of the toe with, and beneath a these pierce

the other tendons: tendon from the flexor brevis, E. About the centre of the metatarsal phalanx the tendon of the long flexor, F, is transmitted through the other, and passes onwards to be *inserted* into the base of the ungual phalanx. Uniting the flexor tendons with the two nearest phalanges of the toes are ligamentous bands (lig. brevia). one to each, as in the hand: and the one fixing the flexor perforans is anterior (p. 295).

ligaments to tendons.

Use on the digits with others, and without. *Action.* It flexes the last phalangeal joint, and combines with the short flexor in bending the metacarpo-phalangeal joint. If it acted by itself it would tend to bring the toes somewhat inwards, in consequence of its oblique position in the foot.

Four lumbricales. The *lumbricales* (fig. 209, D) are four small muscles between the tendons of the flexor longus digitorum. Each *arises* from two tendons, with the exception of the most internal, and this is connected with the inner side of the tendon to the second toe. Each is *inserted* by a slip into the tibial side of the base of the metatarsal phalanx in the four outer toes, and sends an expansion to the aponeurotic covering on the dorsum of the phalanx. The muscles decrease in size from the inner to the outer side of the foot.

Attachment to toes and long flexor.

Use on the phalanges. *Action.* If the metatarso-phalangeal joint of the four outer toes is bent, the small muscles will assist the flexors; and through their union with the long extensor tendon they may aid that muscle in straightening the two phalangeal joints.

Flexor accessorius The *accessorius muscle* (fig. 209, A) has two heads of origin:—One is mostly tendinous, and is attached to the under or the outer surface of the os calcis, and to the ligamentum longum plantæ; the other is large and fleshy, and springs from the inner concave surface of the calcaneum. The fibres end in aponeurotic bands, which join the tendon of the flexor longus digitorum about the centre of the foot, and contribute slips to the pieces of that tendon going to the second, third, and fourth digits (Turner).

is joined with flexor longus.

Connections. The muscle is bifurcated behind, and the heads of origin are separated by the long plantar ligament. On it lie the external plantar vessels and nerve; and the flexor brevis digitorum conceals it.

Use on the toes, *Action.* By means of its offsets to the tendons of certain digits the muscle helps to bend those toes.

on long flexor. And from its position on the outer side and behind the long flexor to which it is united, it will oppose the inward action of that muscle, and will assist the other flexors in bending the toes directly back.

Insertion of tendon of flexor pollicis. The tendon of the FLEXOR LONGUS POLLICIS (fig. 209, C) is deeper in the sole of the foot than the flexor longus digitorum; and, directed to the root of the great toe, it enters the digital sheath, to be *inserted* into the base of the ungual phalanx. It is united to the long flexor tendon by a strong tendinous process which, joined by bands of the accessorius, is continued into the pieces of that tendon belonging to the second and third toes (Turner).

Connections. Between the calcaneum and the internal malleolus this tendon lies in a groove in the astragalus; and in the foot it occupies a

hollow below the inner projection (sustentaculum tali) of the os calcis, being enveloped by a synovial membrane.

Action. For the action of this muscle on the great toe, see page 671. Through the slip that it gives to the tendons of the flexor longus going to the second and third toes, it may bend those digits with the great toe. Use on first and other toes.

Dissection (fig. 210). For the dissection of the third layer of muscles, the accessorius and the tendons of the long flexor are to be cut through near the calcaneum, and turned towards the toes. Whilst raising the tendons the external plantar nerve and artery are not to be interfered with; and two small nerves and vessels to the outer two lumbricales are to be looked for. Afterwards the areolar tissue is to be taken from the muscles now brought into view. Dissect third layer of muscles.

THIRD LAYER OF MUSCLES (fig. 210). Only the short muscles of the great and little toes enter into this layer. On the metatarsal bone of the great toe the flexor brevis pollicis lies, and external to it is the adductor pollicis; on the metatarsal bone of the little toe is placed the flexor brevis minimi digiti. Crossing the heads of the metatarsal bones is the transversalis pedis muscle. Third layer of muscles consists of

The fleshy mass between the adductor pollicis and the short flexor of the little toe consists of the interossei muscles of the next layer.

The FLEXOR BREVIS POLLICIS muscle (fig. 210, A) is tendinous and pointed posteriorly, but bifurcated in front. It is attached behind to the inner part of the under surface of the cuboid bone, and to a prolongation from the tendon of the tibialis posticus. Near the front of the metatarsal bone of the great toe it divides into two heads, which are inserted into the sides of the base of the metatarsal phalanx. Flexor brevis pollicis. Origin. Insertion.

Resting on the muscle at one part, and in the interval between the heads at another, is the tendon of the flexor longus pollicis. The inner head joins the abductor, and the outer is united with the adductor pollicis. A sesamoid bone is developed in the tendon connected with each head. Connections.

Action. By its attachment to the first phalanx it flexes the metatarso-phalangeal joint of the big toe. Use on the digit.

The ADDUCTOR POLLICIS (fig. 210, B), which is larger than the preceding muscle and external to it, *arises* from the sheath of the tendon of the peroneus longus, and from the bases of the second, third, and fourth metatarsal bones. Anteriorly the muscle is united with the outer head of the short flexor, and is *inserted* with it into the base of the metatarsal phalanx of the great toe. Adductor pollicis joins outer head of short flexor.

To the inner side is the flexor brevis; and beneath the outer border the external plantar vessels and nerve are directed inwards. Covers plantar arch.

Action. Its first action will be to adduct the great toe to the others, and it will help afterwards in bending the metatarso-phalangeal joint of the toe. Use on toe.

The TRANSVERSALIS PEDIS (fig. 210, D) is placed transversely over the heads of the metatarsal bones. Its *origin* is by fleshy bundles Transversalis pedis: origin,

Insertion.

from the capsule of the metatarso-phalangeal articulations of the four outer toes (frequently not from the little toe), and from the fascia covering the interossei muscles. Its *insertion* into the great toe is united with that of the adductor pollicis.

Fig. 210.*

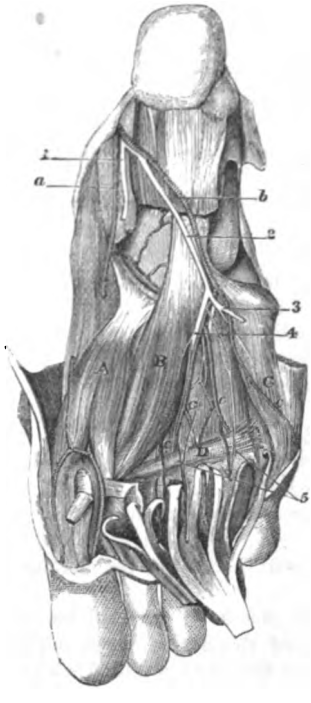

Fig. 211.†

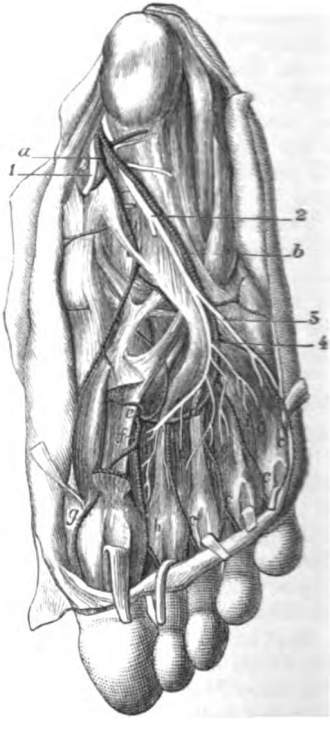

Connections.

The cutaneous surface is covered by the tendons and the nerves of the toes ; and the opposite surface is in contact with the interossei muscles and the digital vessels.

* Third view of the sole of the foot (Illustrations of Dissections). *Muscles :* A. Flexor brevis pollicis. B. Adductor pollicis. C. Flexor brevis minimi digiti. D. Transversalis pedis. *Arteries : a.* Internal plantar, cut. *b.* External plantar, and, *c*, its four digital branches. *Nerves :* 1. Internal plantar. 2. External plantar ; 3, its superficial part, cut ; 4, the deep part, with the plantar arch. 5. Two offsets to the outer two lumbricales muscles.

† Fourth view of the sole of the foot (Illustrations of Dissections). *Muscles :* 0. Three plantar interossei. 1. Four dorsal interossei. *Arteries : a.* Internal plantar, cut. *b.* External plantar : *c*, its four digital branches. *d.* Plantar arch. *e.* Anterior tibial entering the sole. *f.* Arteria magna pollicis. *g.* Branch to inner side of great toe. *h.* Branch for the supply of great toe and the next. *Nerves :* 1. Internal plantar, cut. 2. External plantar ; 3. its superficial, and, 4, its deep part, both cut : the latter supplying offsets to the interossei muscles.

Action. It will adduct the great toe to the others, and then approximate the remaining toes. Use on the toes.

The FLEXOR BREVIS MINIMI DIGITI (fig. 210, C) is a small narrow muscle on the metatarsal bone of the little toe, and resembles one of the interossei. *Arising* behind from the metatarsal bone and the sheath of the peroneus longus, it blends with the inferior ligament of the metatarso-phalangeal articulation, and is *inserted* into the base of the metatarsal phalanx of the toe ; it is united also by fleshy fibres with the front of the metatarsal bone. Flexor minimi digiti is like an interosseus.

Action. Firstly it bends the metatarso-phalangeal joint, and nextly it draws down and adducts the fore part of the fifth metatarsal bone. Use.

Dissection (fig. 211). In order that the deep vessels and nerves may be seen, the flexor brevis and adductor pollicis are to be cut through behind, and thrown towards the toes ; but the nerves supplying them are to be preserved. Beneath the adductor lie the plantar arch, and the external plantar nerve, with their branches ; and through the first interosseous space the dorsal artery of the foot enters the sole. All these vessels and nerves with their branches require careful cleaning. Dissect the deep vessels and nerves.

The muscles projecting between the metatarsal bones are the interossei ; the fascia covering them should be removed.

The PLANTAR ARCH (fig. 211, *d*) is the portion of the external plantar artery which reaches from the base of the metatarsal bone of the little toe to the back of the first interosseous space : internally the arch is completed by a communicating branch from the dorsal artery of the foot (*e*, p. 686). It is placed across the tarsal ends of the metatarsal bones, in contact with the interossei, but under the flexor tendons, and the adductor pollicis to which it gives many branches. Arch of the plantar artery. Extent and connections with muscles.

Venæ comites lie on the sides of the artery, and the external plantar nerve accompanies it. veins and nerve.

From the front or convexity of the arch the digital branches are supplied, and from the opposite side small nutritive branches arise. Branches.

Three small arteries, the *posterior perforating*, leave the under part : these pass to the dorsum of the foot through the three outer metatarsal spaces, and anastomose with the dorsal interosseous branches of the anterior tibial artery (p. 695). Posterior perforating.

The *digital branches* (*c*) are four in number, and supply both sides of the three outer toes and half the next. One to the outer side of the little toe is single ; but the others lie over the interossei in the outer three metatarsal spaces, but beneath the transversalis pedis (fig. 210), and bifurcate in front to supply the contiguous sides of two toes. They give fine offsets (fig. 210) to the interossei, to some lumbricales, and the transversalis pedis ; and at the point of division they send small communicating branches—*anterior perforating*, to join the interosseous arteries on the dorsum of the foot (p. 695). Digital branches to three toes and a half. Muscular and anterior perforating offsets.

The *first digital* runs on the outer side of the little toe, supplying First,

the flexor brevis minimi digiti, and distributes small arteries to the teguments of the outer border of the foot.

second, The *second* belongs to the sides of the fifth and fourth toes, and furnishes a branch to the outer lumbrical muscle.

third, The *third* is distributed to the contiguous sides of the fourth and third toes, and emits a branch to the third lumbricalis.

fourth digital The *fourth*, or most internal, corresponds with the second interosseous space, and ends like the others on the third and second digits; it may assist in supplying the third lumbricalis.

join inner plantar. The last two are joined by superficial digital branches of the internal plantar at the root of the toes.

Distribution on the toes. On the sides of the toes the disposition of the arteries is like that of the digital in the hand. They extend to the end, where they unite in an arch, and give offsets to the sides and ball of the toe; and the artery on the second digit anastomoses at the end of the toe with a branch from the anterior tibial artery. Near the front of both the metatarsal and the next phalanx, they form anastomotic loops beneath the flexor tendons, from which the phalangeal articulations are supplied.

Ending of the dorsal artery of the foot; The DORSAL ARTERY OF THE FOOT (fig. 211, *e*) enters the sole at the posterior part of the first (inner) metatarsal space, and ends by inosculating with the plantar arch. By a large digital artery it furnishes branches to both sides of the great toe and half the next, in the same manner as the radial artery in the hand is distributed to one digit and a half.

its digital branches, The *digital branch* (*f*, art. magna pollicis) extends to the front of the first interosseous space, and divides into collateral branches (*h*) for the contiguous sides of the great toe and the next. Near the head of the metatarsal bone it sends inwards, beneath the flexor muscles, a digital branch (*g*) for the inner side of the great toe.

on the digits. The arteries have the same arrangement along the toes as the other digital branches; and that to the second digit anastomoses at the end with a branch of the plantar arch.

External plantar nerve ends in the deep muscles: EXTERNAL PLANTAR NERVE (fig. 211, [3]). The *deep branch* ([4]) of this nerve accompanies the arch of the artery, and ends internally in the adductor pollicis. It furnishes branches to all the interossei; to the transversalis pedis; and to the two external lumbrical muscles.

like ulnar nerve. The nerve corresponds with the deep portion of the ulnar nerve in the hand.

Dissection. *Dissection.* It will be needful to remove the transversalis pedis muscle, to see a ligament across the heads of the metatarsal bones.

Transverse metatarsal ligament. The *transverse metatarsal ligament* is a strong fibrous band, like that in the hand (p. 299), which connects together all the metatarsal bones at their anterior extremity. A thin fascia covering the interossei muscles is attached to its hinder edge. It is concealed by the transversalis pedis, and by the tendons, vessels, and nerves of the toes.

Dissect the last layer of the muscles. *Dissection.* To complete the dissection of the last layer of muscles, the flexor brevis minimi digiti may be detached and

thrown forwards. Dividing then the metatarsal ligament between the bones, the knife is to be carried directly backwards for a short distance in the centre of each interosseous space, except the first, in order that the two interossei muscles may be separated from each other. All the interossei are visible in the sole of the foot.

The fascia covering the muscles should be taken away if any remains, and the branches of the external plantar nerve to them should be dissected out.

Fourth layer of muscles.

FOURTH LAYER OF MUSCLES (fig. 211). In the fourth and last layer of the foot are contained the interossei muscles, and the tendons of the tibialis posticus and peroneus longus.

Interossei.

The INTEROSSEI MUSCLES (fig. 211) are situate in the intervals between the metatarsal bones: they consist of two sets, plantar and dorsal, like the interossei in the hand. Seven in number, there are three plantar and four dorsal; and two are found in each space, except the innermost.

Three plantar for three outer toes.

The *plantar interossei*, O, belong to the three outer metatarsal bones (fig. 211), and are slender fleshy slips. They *arise* from the under and inner surfaces of those bones; and are *inserted* partly into the tibial side of the base of the metatarsal phalanx of the same toes, and partly by an expansion from each to the extensor tendons on the dorsum of the phalanx. These muscles are smaller than the dorsal, and are placed more in the sole of the foot.

Four dorsal between the bones.

Attachments.

The *dorsal interossei*, I, one in each space, *arise* by two heads from the lateral surfaces of the bones between which they lie; and are *inserted* like the others into the side, and on the dorsum of the metatarsal phalanx of certain toes:—Thus, the inner two muscles belong to the second toe, one to each side; the next appertains to the outer side of the third toe; and the remaining one to the outer side of the fourth toe.

Connections.

The interossei are crossed by the external plantar artery and nerve, and their digital branches, and lie beneath the transversalis pedis and the metatarsal ligament. The posterior perforating arteries pierce the hinder extremities of the dorsal set.

Use as flexors, and extensors;

Action. Like the interossei of the hand (p. 299) they will contribute to the bending of the metatarso-phalangeal joints by the flexors; and they may help the extensors to straighten the last two phalangeal joints.

as adductors, and abductors.

They can act also as abductors and adductors of the toes. Thus the plantar set will bring the three outer towards the second toe; and the dorsal muscles will abduct from the middle line of the second toe—the two attached to that digit moving it to the right and left of the said line.

Trace out the deep tendons.

Dissection. Following the tendon of the tibialis posticus muscle from its position behind the inner malleolus to its insertion into the scaphoid bone, trace the numerous processes that it sends forwards and outwards. Open also the fibrous sheath of the tendon of the peroneus longus, which crosses from the outer to the inner side of the foot.

Insertion of

The tendon of the TIBIALIS POSTICUS is continued forwards over

tendon of tibialis posticus

the internal lateral ligament of the ankle joint, and over the astragalo-scaphoid articulation to be *inserted* into the prominence of the scaphoid bone. From its insertion processes are continued to many

into tarsus

of the other bones of the foot:—One is directed backwards to the margin of the groove in the os calcis for the tendon of the flexor longus pollicis. Two offsets are directed forwards:—one to the internal cuneiform bone; the other, much the largest, is attached to the middle and outer cuneiform, to the os cuboides, and to the

and metatarsus.

bases of the second, third, and fourth metatarsal bones. In other words, pieces are fixed into all the tarsal bones except one (astragalus); and into all the metatarsal bones except two (first and fifth).

Where the tendon is placed beneath the articulation of the astragalus, it contains a sesamoid bone, or a fibro-cartilage.

Insertion of tendon of peroneus longus.

The tendon of the PERONEUS LONGUS MUSCLE winds round the cuboid bone, and is continued inwards in the groove on the under surface, to be *inserted* into the internal cuneiform bone, and the base of the metatarsal bone of the great toe; and sometimes by a slip into the base of the second metatarsal bone.

Connections.

In the sole of the foot (fig. 211), it is contained in a sheath which is crossed, towards the outer part, by the fibres of the long plantar ligament prolonged to the tarsal ends of the third and fourth metatarsal bones; but it is formed internally only by areolar tissue. A separate synovial membrane lubricates the sheath.

Where the tendon turns round the cuboid bone it is thickened, and contains fibro-cartilage or a sesamoid bone.

SECTION VI.

THE FRONT OF THE LEG.

Position of the limb.

Position. The limb is to be raised to a convenient height by blocks beneath the knee, and the foot is to be extended in order that the muscles on the front of the leg may be put on the stretch.

Raise the skin.

Dissection. To enable the dissector to raise the skin from the leg and foot, one incision should be made along the middle line from the knee to the toes, and this should be intersected by cross cuts at the ankle and the root of the toes.

Seek the cutaneous nerves in the leg:

After the flaps of skin are reflected, the cutaneous vessels and nerves are to be looked for. At the upper and inner part of the leg are some filaments from the great saphenous nerve; and at the outer side others, still smaller, from the external popliteal nerve. Perforating the fascia in the lower third, on the anterior aspect, the musculo-cutaneous nerve may be found, whose branches should be pursued to the toes.

on the foot both vessels and nerves:

On the dorsum of the foot is a venous arch, which ends laterally in the saphenous veins. On the outer side lies the external saphenous nerve; and about the middle of the instep the internal saphenous

nerve ceases. In the interval between the great toe and the next the cutaneous part of the anterior tibial nerve appears.

The digital nerves should be traced to the ends of the toes by removing the integuments: and after the several vessels and nerves are dissected, the fat is to be taken away, in order that the fascia may be seen. clean the fascia.

Fig. 212.*

The *venous arch on the dorsum of the foot* has its convexity turned forwards, and receives digital branches from the toes; at its concavity it is joined by small veins from the instep. Internally and externally it unites with the saphenous veins. Cutaneous veins:

The *internal saphenous vein* begins at the inner side of the great toe, and in the arch. It ascends along the inner part of the foot, and in front of the inner ankle to the inside of the leg (p. 666). Branches enter it from the inner border and sole of the foot. internal saphenous,

The *external saphenous vein* begins on the outside of the little toe and foot, as well as in the venous arch; and it is continued below the outer ankle to the back of the leg (p. 666). external saphenous.

Cutaneous Nerves (fig. 212). The superficial nerves on the front of the leg and foot are derived mainly from branches of the popliteal trunks, viz. from the musculo-cutaneous and anterior tibial nerves of the external popliteal, and from the external saphenous nerve of the internal popliteal. Some inconsiderable offsets ramify on the front of the leg from the internal saphenous and external popliteal. Source of the cutaneous nerves.

The *musculo-cutaneous nerve* (2) ends on the dorsum of the foot and toes. Perforating the fascia in the lower third of the leg with a cutaneous artery, it divides into two principal branches (inner and outer), which give dorsal digital nerves to the sides of all the toes, except the outer part of the little toe and the contiguous sides of the great toe and the next. The branches may be traced in the integument as far as the end of the last phalanx :— Musculo-cutaneous supplies certain toes: divides into

The *inner branch* (3) communicates with the internal saphenous nerve, and supplies the inner side of the foot and great toe: it joins also the anterior tibial nerve. inner and

The *outer branch* (4) divides into three nerves; these lie over the three outer interosseous spaces, and bifurcate at the web of the foot for the contiguous sides of the four toes corresponding with those outer branch.

* Cutaneous nerves of the front of the leg and foot. 1. Anterior tibial. 2. Musculo-cutaneous, with 3, its inner, and, 4, its outer piece; the usual distribution is not shown in the woodcut. 5. Internal saphenous. 6. Offsets of external popliteal.

spaces; it joins the external saphenous nerve on the outer border of the foot.

Anterior tibial, where found.

The *anterior tibial nerve* (1) becomes cutaneous in the first inter-osseous space, and is distributed to that space, and to the opposed sides of the great toe and the next. The musculo-cutaneous nerve joins it, and sometimes assists in supplying the same toes.

External saphenous.

The *external saphenous nerve* (fig. 205, 5) comes from the back of the leg below the outer ankle, and is continued along the foot to the outside of the little toe; all the outer margin of the foot receives nerves from it, and the offsets towards the sole are larger than those to the dorsum. Occasionally it supplies both sides of the little toe and part of the next.

Internal saphenous.

Internal saphenous nerve (5). This nerve is continued along the vein of the same name to the middle of the instep, where it ceases mostly in the integuments, but some branches pass through the deep fascia to end in the tarsus.

Deep fascia of the leg; attachments:

The *fascia of the front of the leg* is thickest near the knee joint, where it gives origin to muscles. It is fixed laterally into the tibia and fibula. Intermuscular septa are prolonged from the deep surface; and one of these, which is attached to the fibula, separates the muscles on the front from those on the outer side of the leg. Superiorly the fascia is connected to the heads of the leg bones, but inferiorly it is continued to the dorsum of the foot.

transverse fibres at the ankle.

Above and below the ankle joint it is strengthened by some transverse fibres, and gives origin to the two parts of the anterior annular ligament; and below the end of the fibula it forms another band, the external annular ligament.

Take away the fascia,

Dissection. The fascia is to be removed from the front of the leg and the dorsum of the foot, but the thickened band of the annular ligament above and below the end of the tibia is to be left. In separating the fascia from the subjacent muscles, let the edge of the scalpel be directed upwards.

leave ligamentous bands,

In like manner the fascia may be taken from the peronei muscles on the outside of the fibula, but without destroying the band (external annular ligament) below that bone.

clean nerves and vessels.

On the dorsum of the foot the dorsal vessels with their nerve are to be displayed, and the tendons of the short and long extensors of the toes are to be traced to the ends of the digits. In the leg the anterior tibial nerve and vessels are to be followed from the dorsum into their intermuscular space, and are then to be cleaned as high as the knee.

Anterior annular ligament; its upper and lower piece.

The *anterior annular ligament* consists of two pieces, upper and lower, which confine the muscles in their position:—the former serving to bind the fleshy bellies to the bones of the leg, and the latter to keep down the tendons on the dorsum of the foot:—

The *upper part* (fig. 213, 3), above the level of the ankle-joint, is attached laterally to the bones of the leg; it possesses one sheath with synovial membrane for the tibialis anticus.

The *lower part* is situate in front of the tarsal bones. It is inserted externally by a narrow piece into the upper surface of the os

calcis, in front of the interosseous ligament; and internally, where it is thin and widened, into the plantar fascia and the inner malleolus. In this piece of the ligament there are three sheaths:—an inner one for the tibialis anticus; an outer for the extensor longus digitorum and peroneus tertius; and an intermediate one for the extensor pollicis. Separate synovial membranes line the sheaths. Sheaths differ in each.

The *external annular ligament* is placed below the fibula, and is attached on the one side to the outer malleolus, and on the other to the os calcis. Its lower edge is connected by fibrous tissue to the sheaths of the peronei muscles on the outer side of the os calcis. It contains the two lateral peronei muscles in one compartment; and this is lined by a synovial membrane, which sends two offsets below into the sheaths of the peronei muscles. External annular ligament.

The MUSCLES ON THE FRONT OF THE LEG (fig. 213) are three in number. The large muscle next the tibia is the tibialis anticus; that next the fibula, the extensor longus digitorum; whilst a small muscle, apparently the lower end of the last with a separate tendon to the fifth metatarsal bone, is the peroneus tertius. The muscle between the tibialis and extensor digitorum, in the lower half of the leg, is the extensor pollicis. Muscles on the front of the leg

On the dorsum of the foot only one muscle appears, the extensor brevis digitorum. and foot.

The TIBIALIS ANTICUS (fig. 213, [1]) reaches the tarsus: it is thick and fleshy in the upper, but tendinous in the lower part of the leg. Tibialis anticus;

It *arises* from the outer tuberosity and the upper half or more of the tibia; from the contiguous part of the interosseous ligament; and from the fascia of the leg and the intermuscular septum between it and the next muscle. origin,

Its tendon begins below the middle of the leg, and passes through compartments in both pieces of the annular ligament, to be *inserted* into the internal cuneiform bone, and the metatarsal bone of the great toe. insertion.

The muscle is subaponeurotic. It lies at first outside the tibia, resting on the interosseous membrane, but it is then placed, successively, over the end of the tibia, the ankle joint, and the inner tarsal bones. The outer border touches the extensor muscles of the toes, and conceals the anterior tibial vessels. Parts in contact.

Action. Supposing the foot not fixed, the tibialis bends the ankle, moves the great toe towards the middle line of the body, and raises the inner border of the foot. Use on the foot, free

If the foot is fixed it can lift the inner border with the tibialis posticus, and support the foot on the outer edge. and fixed;

If the tibia is slanting backwards, as when the advanced limb reaches the ground in walking, it can bring forwards and make steady that bone. on the tibia in walking.

The EXTENSOR PROPRIUS POLLICIS (fig. 213) is deeply placed at its origin between the former muscle and the extensor longus digitorum, but its tendon becomes superficial on the dorsum of the foot. Extensor pollicis

The muscle *arises* from the middle three fifths of the anterior narrow part on the inner surface of the fibula, and from the interosseous ligament for the same distance. attached to fibula,

At the ankle it ends in a tendon, which comes

and great toe: to the surface through a sheath in the lower piece of the annular ligament, and continues over the tarsus to be *inserted* into the base of the last phalanx of the great toe.

it crosses the vessels. The anterior tibial vessels lie on the inner side of the muscle as low as the sheath in the ligament, but afterwards on the outer side of its tendon, so that they are crossed by it beneath the ligament.

Use on great toe; *Action.* It straightens the great toe by extending the phalangeal joints, and afterwards bends the ankle.

on tibia. When the foot is fixed on the ground and the tibia slants backwards, the muscle can draw forwards that bone.

Extensor longus The EXTENSOR LONGUS DIGITORUM (fig. 213, [2]) is fleshy in the leg, and tendinous on the foot, like the tibial muscle. Its *origin* is from

arises from fibula; the head and three fourths of the narrow part of the inner surface of the fibula; from the external tuberosity of the tibia, and about an inch (above) of the interosseous membrane; and from the fascia of the leg and the intermuscular septum on each side. The tendon enters its sheath in the annular ligament with the peroneus tertius,

inserted into four outer toes: and divides into four pieces. Below the ligament these slips are continued to the four outer toes, and are *inserted* into the middle and ungual phalanges:—

arrangement of the tendons on the toes. On the metatarsal phalanx the tendons of the long and short extensor join with prolongations from the interossei and lumbricales to form an aponeurosis; but a tendon from the short extensor is not united to the expansion on the little toe. At the further end of this phalanx the aponeurosis is divided into three parts—a central and two lateral; the central piece is inserted into the base of the middle phalanx, while the lateral unite at the front of the middle, and are fixed into the ungual phalanx.

Connections of the muscle. In the leg the muscle is placed between the peronei on the one side, and the tibialis anticus and extensor proprius pollicis on the other. It lies on the fibula, the lower end of the tibia, and the ankle joint. On the foot the tendons rest on the extensor brevis digitorum; and the vessels and nerve are internal to them.

Use on toes, and ankle, *Action.* The muscle extends the joints of the four outer toes from root to tip, as in the fingers; and still acting, bends the ankle joint.

on the tibia. If the tibia is inclined back, as when the foot reaches the ground in walking, it will be moved forwards by this and the other muscles on the front of the leg.

Peroneus tertius. The *peroneus tertius* is situate below the extensor longus digitorum, from which it is seldom separate. It *arises* from the lower

Origin. fourth of the narrow part of the inner surface of the fibula, from the lower end of the interosseous ligament, and from the intermuscular septum between it and the peroneus brevis muscle. And

Insertion. it is *inserted* into the tarsal end (upper surface) of the metatarsal bone of the little toe.

This muscle has the same connections in the leg as the lower part of the long extensor, and is contained in the same space in the annular ligament.

Use on ankle, *Action.* The muscle assists the tibialis in bending the ankle, and

in drawing forwards the fibula when the leg is advanced to make a step in walking. and leg.

The ANTERIOR TIBIAL ARTERY (fig. 213, 4) extends from the bifur- Anterior tibial artery;

Fig. 213.*

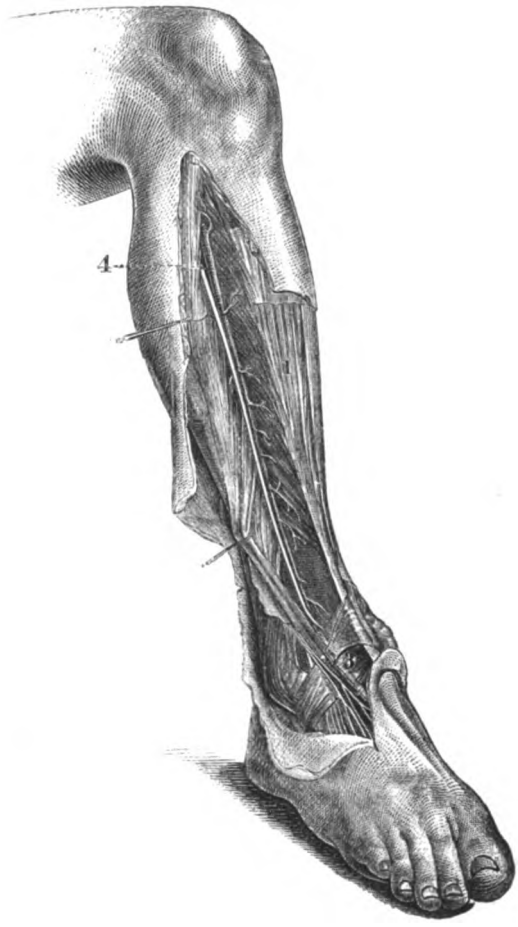

cation of the popliteal trunk to the front of the ankle joint. At this spot it becomes the dorsal artery of the foot.

The course of the artery is forwards through the aperture in the upper part of the interosseous membrane, along the front of that cours and exten

* Anterior tibial vessel and muscles (Quain's Arteries). 1. Tibialis anticus muscle. 2. Extensor pollicis and extensor longus digitorum drawn aside. 3. Part of the anterior annular ligament. 4. Anterior tibial artery : the nerve outside it is the anterior tibial.

direction. membrane, and over the tibia to the foot. A line from the inner side of the head of the fibula to the centre of the ankle will mark the position of the vessel.

Connections with parts around. For a short distance (about two inches) the artery lies between the tibialis anticus and the extensor longus digitorum; afterwards it is placed between the tibial muscle and the extensor proprius pollicis till near the lower end, where the last muscle becomes superficial, and crosses to the inner side. The vessel rests on the interosseous membrane in two thirds of its extent, being overlapped by the fleshy bellies of the contiguous muscles, so that it is at some depth from the surface; but it is placed in front of the tibia and the ankle joint in the lower third, and is comparatively superficial between the tendons of the muscles.

Position of veins and nerve. Venæ comites entwine around the artery, covering it very closely with cross branches on the upper part. The anterior tibial nerve approaches the tibial vessels about the middle third of the leg, and continues with them, crossing once or twice: at the lower end of the artery the nerve lies on the outer side.

Branches. *Branches.* In the leg the anterior tibial artery furnishes mostly

Muscular. *muscular* offsets, but near the knee and ankle the following named branches take origin.

Cutaneous. *a. Cutaneous branches* arise at intervals; and the largest accompanies the musculo-cutaneous nerve, and supplies the contiguous muscles.

Recurrent. *b.* A *recurrent branch* arises as soon as the trunk appears above the interosseous membrane, and ascends in the tibialis anticus to the knee joint: on the joint it anastomoses with the other articular arteries.

Malleolar; *c. Malleolar arteries* (internal and external) spring near the ankle joint, and are distributed over the ends of the tibia and fibula. The

inner and outer. internal is the least regular in size and origin; the external anastomoses with the anterior peroneal artery (p. 674).

Articular. *d.* Some small *articular branches* are supplied from the lower end of the artery to the ankle joint.

Dorsal artery, extent and course. The DORSAL ARTERY of the foot is the continuation of the anterior tibial, and extends from the front of the ankle joint to the posterior part of the first interosseous space: at this interval it passes downwards between the heads of the interosseous muscle, to end in the sole (p. 686).

Connections. The artery is supported by the inner row of the tarsus, viz., the astragalus, and the scaphoid and cuneiform bones; and it is covered by the integuments and the deep fascia, and by the inner piece of the extensor brevis muscle. The tendon of the extensor pollicis lies on the inner side, and that of the extensor longus digitorum on the outer, but neither is near the vessel.

Position of veins and nerve. The veins have the same position with respect to the artery as in the leg; and the nerve is external to it.

Varieties in dorsal artery. *Peculiarities.* On the dorsum of the foot the artery is often removed farther outwards than the line from the centre of the ankle to the back of the first interosseous space. Further, the place of the artery may be taken by a large anterior peroneal branch.

Branches. Offsets are given to the bones and ligaments of the foot: those from the outer side of the vessel are named tarsal and metatarsal from their distribution. A small interosseous branch is furnished to the first metatarsal space. Branches.

a. The *tarsal branch* arises opposite the scaphoid bone, and runs beneath the extensor brevis digitorum to the outer border of the foot, where it divides into twigs that inosculate with the metatarsal, plantar, and anterior peroneal arteries: it supplies offsets to the extensor muscle beneath which it lies. Tarsal.

b. The *metatarsal branch* takes an arched course to the outer side of the foot, near the base of the metatarsal bones and beneath the short extensor muscle, and anastomoses with the external plantar and tarsal arteries. Metatarsal,

c. From the arch of the metatarsal branch three *dorsal interosseous* arteries are furnished to the three outer metatarsal spaces; and the external of these sends a branch to the outer side of the little toe. They supply the interossei muscles, and divide at the cleft of the toes into two small dorsal digital branches. which gives interosseous,

At the fore part of the metatarsal space each interosseous branch joins a digital artery in the sole of the foot by means of the *anterior perforating twig;* and from the beginning of each a small branch, *posterior perforating*, descends to the plantar arch. and perforating.

d. The *first interosseous branch* (art. dorsalis pollicis) arises from the trunk of the artery as this is about to leave the dorsum of the foot; it extends forwards in the space between the first two toes, and is distributed by dorsal digital pieces like the other dorsal interosseous offsets. First interosseous.

The ANTERIOR TIBIAL VEINS have the same extent and connections as the vessel they accompany. They take their usual position along the artery, one on each side, and form loops around it by cross branches; they end in the popliteal vein. The branches they receive correspond with those of the artery; and they communicate with the internal saphenous vein. Anterior tibial veins.

Dissection. To examine the extensor brevis digitorum on the dorsum of the foot, cut through the tendons of the extensor longus and peroneus tertius below the annular ligament, and throw them towards the toes. The hinder attachment of the muscle to the os calcis is to be defined. Divide extensor longus.

The EXTENSOR BREVIS DIGITORUM *arises* from the outer surface of the os calcis in front of the sheath for the peroneus brevis muscle, and from the lower band of the anterior annular ligament. At the back of the metatarsal bones the muscle ends in four tendons, which spring from as many fleshy bellies, and are *inserted* into the four inner toes. The tendon of the great toe has a distinct attachment to the base of the metatarsal phalanx; but the rest are united to the outer side of the long extensor tendons, and assist to form the expansion on the metatarsal phalanx (p. 692). Extensor brevis

sends tendons to four inner toes.

The muscle lies on the tarsus, and is partly concealed by the tendons of the long extensor. Its inner belly crosses the dorsal artery of the foot. Connections.

Use on the toes.

Action. Assisting the long extensor, it straightens the four inner toes, separating them slightly from each other.

Cut through extensor brevis,

Dissection. The branches of artery and nerve which are beneath the extensor brevis will be laid bare by cutting across that muscle near its front, and turning it upwards.

and annular ligament:

By dividing the lower band of the annular ligament over the tendon of the extensor pollicis, and throwing outwards the external half of it,—the different sheaths of the ligament, the attachment to the os calcis, and the origin of the extensor brevis digitorum from it may be observed.

follow up the nerves.

The anterior tibial and musculo-cutaneous nerves are now to be followed upwards to their origin from the external popliteal: and a small branch to the knee-joint from the same source is to be traced through the tibialis anticus.

Nerves of the front of the leg.

NERVES TO THE FRONT OF THE LEG. Between the fibula and the peroneus longus muscle the external popliteal nerve divides into recurrent articular, musculo-cutaneous, and anterior tibial branches.

Recurrent.

The *recurrent articular branch* is small, and takes the course of the artery of the same name through the tibialis anticus muscle to the knee joint.

Musculo-cutaneous

The *musculo-cutaneous nerve* is continued between the extensor longus digitorum and the peronei muscles to the lower third of the leg, where it pierces the fascia, and is distributed to the dorsum of the foot and the toes (p. 689). Before the nerve becomes cutaneous it furnishes branches to the two larger peronei muscles.

supplies peronei.

Anterior tibial is with the artery:

The *anterior tibial nerve* (fig. 213, interosseous) is directed beneath the extensor longus digitorum, and reaches the tibial artery about the middle third of the leg. From this spot it takes the course of the vessel along the foot to the first interosseous space (p. 690). In the leg it crosses the anterior tibial vessels once or more, but on the foot it is generally external to the dorsal artery.

branches to muscles.

Branches. In the leg the nerve supplies the anterior tibial muscle, the extensors of the toes, and the peroneus tertius. On the dorsum of the foot it furnishes a considerable branch to the short extensor; this is enlarged, and gives offsets to the articulations of the foot.

External muscles of the leg.

MUSCLES ON THE OUTER SIDE OF THE LEG (fig. 207). Two muscles occupy this situation, and are named peronei from their attachment to the fibula; they are distinguished by the terms longus and brevis. Intermuscular processes of fascia, which are attached to the fibula, isolate these muscles from others.

Peroneus longus.

The PERONEUS LONGUS (fig. 207, G), the more superficial of the two muscles, passes into the sole of the foot round the outer border.

Origin from the fibula;

It *arises* from the head, and the anterior surface of the shaft of the fibula for two thirds of the length, gradually tapering downwards; from the external border nearly to the malleolus; and from the fascia and the intermuscular septa. Inferiorly it ends in a tendon which is continued through the external annular ligament, with the peroneus brevis, lying in the groove at the back of the external malleolus; and it passes finally in a separate sheath below the peroneus brevis, along the side of the os calcis and through the

groove in the outer border of the cuboid bone, to the sole of the foot. Its position in the foot, and its *insertion* are described before (p. 688). insertion into bones of the foot.

In the leg the muscle is immediately beneath the fascia, and lies on the peroneus brevis. Beneath the annular ligament it is placed over the middle piece of the external lateral ligament of the ankle with the peroneus brevis, and is surrounded by a single synovial membrane common to both. The extensor longus digitorum and the soleus are fixed to the fibula laterally with respect to it, one being on each side. Position in the leg.

Action. With the foot free the muscle extends the ankle; then it can depress the inner, and raise the outer border of the foot in the movement of eversion. Use on foot free,

When the foot rests on the ground it assists to lift the os calcis, and the weight of the body as in standing on the toes, or in walking. And in rising from a stooping posture it draws back the fibula. and fixed; on the leg.

The PERONEUS BREVIS (fig. 207, H) reaches the outer side of the foot, and is smaller than the preceding muscle, and inferior in position to it. It *arises* from the anterior surface of the shaft of the fibula for about the lower two thirds, extending upwards by a pointed piece internal to the other peroneus; and from the intermuscular septum in front. Its tendon passes with that of the peroneus longus through the external annular ligament, and is placed next the fibula as it turns below this bone. Escaped from the ligament, the tendon enters a distinct fibrous sheath, which conducts it along the tarsus to its *insertion* into the projection at the base of the metatarsal bone of the little toe. Peroneus brevis is attached to fibula, and bone of the little toe.

In the leg the muscle projects in front of the peroneus longus. On the outer side of the os calcis it is contained in a sheath above the tendon of the former muscle; and each sheath is lined by a prolongation from the common synovial membrane behind the outer ankle. Connections.

Action. If the foot is unsupported this peroneus extends the ankle, and moves the foot upwards and outwards in eversion. Use on foot. free,

Like the long muscle, it is able if the foot is supported to raise the heel, and to bring back the fibula as the body rises from stooping. and fixed, and on the leg.

SECTION VII.

LIGAMENTS OF THE KNEE, ANKLE, AND FOOT.

Directions. In examining the remaining articulations of the limb, the student may take first the knee-joint, unless this has become dry; in that case the ligaments of the leg, ankle-joint, and foot may be dissected whilst the knee is being moistened. Examine first the knee-joint.

Dissection. For the preparation of each ligament of the knee-joint, it is sufficient to detach the muscles and tendons from around it, and to remove the areolar tissue or fibrous structure which may Dissection to see knee,

capsule, and tendons.

obscure or conceal the ligamentous band. A kind of aponeurotic capsule is to be defined on the front of the joint: and some tendons, namely, those of the biceps, popliteus, adductor magnus, and semimembranosus, are to be followed to their insertion, a part of each being left.

Bones in the knee-joint.

ARTICULATION OF THE KNEE. The knee is the largest hinge joint in the body, and is formed by the contiguous ends of the tibia and femur, with the patella. The articular surfaces of the bones are covered with cartilage, and are maintained in apposition by strong and numerous ligaments.

Capsule,

The *capsule* (fig. 214) is an aponeurotic covering on the front of the joint, which closes the wide intervals between the anterior and

Fig. 214.*

Fig. 215.†

how formed,

the lateral ligaments ; and it is derived from the fascia lata united with fibrous offsets of the extensor and flexor muscles. It covers the anterior and the external lateral ligament, being inserted below

arrangement.

into the heads of the tibia and fibula; and it blends on the inner side with the internal lateral ligament. It is not closely applied to the synovial membrane, but it is united below with the interarticular fibro-cartilages.

The external ligaments.

Dissection. Four external ligaments, anterior and posterior, internal and external, are situate at opposite points of the articulation.

To define the ligaments; how to proceed.

The posterior and the internal lateral ligament will appear on the removal of the areolar tissue from their surfaces ; but the anterior and the external lateral are covered by the aponeurosis on the front of the joint, and will not be laid bare till this has been cut

* External ligament of the knee joint (Bourgery).—1. Anterior ligament. 2. External lateral ligament. 3. Interosseous ligament. 4. Part of the capsule.

† Internal ligament of the knee joint (Bourgery).—1. Tendon of the extensor muscle ending below in the ligament of the patella, 2. 3. Internal lateral ligament. 4. Lateral part of the capsule.

through. If there is a second external lateral band present, it is not concealed by the aponeurosis.

The *external lateral ligament* (fig. 214, [2]) is round and cord-like. It is attached to the outer condyle of the femur below the tendon of the gastrocnemius, and descends vertically between two pieces of the tendon of the biceps to a depression on the upper and outer part of the head of the fibula. Beneath the ligament are the tendon of the popliteus, and the external lower articular vessels and nerve. External lateral ligament is small:

A second fasciculus is sometimes present behind the other, but it is not attached to the femur; it is connected above with the gastrocnemius, and below with the posterior prominence of the head of the fibula. occasional band.

The *tendon* of the *biceps* is inserted by two pieces into the points on the head of the fibula; and from the anterior of these there is a prolongation to the head of the tibia. The external lateral ligament passes between the pieces into which the tendon is split. Tendon of the biceps is divided.

The *tendon* of the *popliteus* may be followed by dividing the posterior ligament. It arises from the fore part of the oblong depression on the outer surface of the external condyle of the femur. In its course to the outside of the joint, it crosses the external semilunar fibro-cartilage and the upper tibio-peroneal articulation. When the joint is bent, the tendon lies in the hollow on the condyle; but slips out of that groove when the limb is extended. Tendon of the popliteus,

The *tendon* of the *adductor magnus* is inserted into a tubercle on the internal condyle of the femur, above the attachment of the internal lateral ligament. and of adductor magnus.

The *internal lateral ligament* (fig. 215, [3]) is attached to the condyle of the femur, where it blends with the capsule; but becoming thicker below, and separate from the rest of the capsule, it is fixed for about an inch into the inner surface of the tibia, below the level of the ligamentum patellæ. Internal lateral ligament; attachments;

The tendons of the sartorius, gracilis, and semitendinosus muscles lie over the ligament; and the tendon of the semimembranosus, and the internal lower articular vessels and nerve are beneath it. To the posterior edge some fibres of the tendon of the semimembranosus are added. is joined by semimembranosus.

The *tendon* of the *semimembranosus* muscle is inserted beneath the internal lateral ligament into an impression at the back of the inner tuberosity of the head of the tibia: between it and the bone is a synovial bursa. The tendon sends some fibres to the internal lateral ligament, a prolongation to join the fascia on the popliteus muscle, and another to the posterior ligament of the knee-joint. Insertion of the semimembranosus.

The *posterior ligament* (ligament of Winslow), wide and membranous, covers the back of the joint between the two lateral, and is joined by fibres from the tendon of the semimembranosus, which are directed across the joint to the outer side. It is fixed below to the head of the tibia behind the articular surface, and above to the femur, but by strongest fibres opposite the intercondyloid notch. Numerous apertures exist in it for the passage of the vessels and Posterior ligament. Two sets of fibres.

nerves to the interior of the articulation; and the tendon of the popliteus pierces it.

Anterior ligament, tendon of the extensor.

The *anterior ligament* (ligamentum patellæ, fig. 215, [2]), part of the tendon of insertion of the extensor muscle of the knee (p. 626), is two inches long. Superiorly it is attached to the lower point of the patella, and to the depression on the inner surface of the apex; and inferiorly it is inserted into the tubercle of the head of the tibia, and into an inch of the bone below it. An expansion of the triceps extensor covers it; and a bursa intervenes between it and the top of the tubercle of the tibia.

Open the knee-joint

Dissection (fig. 216). To see the reflections of the synovial membrane raise the knee on blocks, and open the joint by an incision

Fig. 216.*

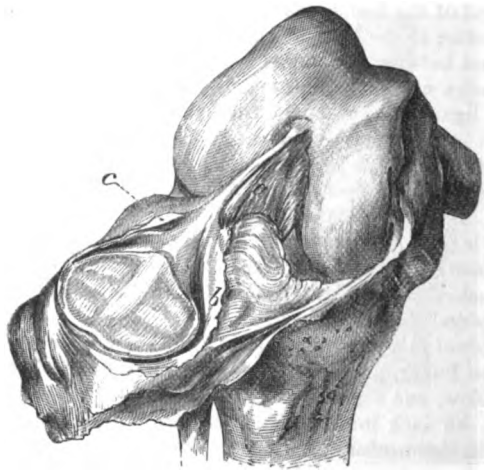

on each side, above the patella. When the anterior portion of the capsule with the patella is thrown down, a fold (mucous ligament) will be seen extending from the intercondyloid fossa of the femur to a mass of fat below the patella. On each side of the knee-pan is a similar fold (alar ligament) over some fat.

and dissect crucial ligaments.

The limb may be laid flat on the table, and some of the posterior ligament may be removed, to show the pouches of the synovial membrane which project behind over the condyles of the femur; but the limb is to be replaced in the former position before the parts are learnt.

Synovial membrane

The *synovial membrane* (fig. 216) lines the interior of the capsule, and is continued to the articular ends of the bones. It invests the interarticular cartilages after the manner of serous membranes, and

* The capsule of the knee-joint cut across, and the patella thrown down, to show the named folds of the synovial sac. *a*. Mucous ligament. *b*. Internal, and *c*, external alar ligament.

sends a pouch between the tendon of the popliteus and the external fibro-cartilage and the head of the tibia: it is also reflected over the strong crucial ligaments at the back of the joint.

thrown into folds named ligaments.

There are three named folds of the synovial membrane. One in the centre of the joint is the mucous ligament (*a*), which contains small vessels and some fat, and extends from the interval between the condyles to the fat below the patella. Below and on each side of the patella is another fold—alar ligament (*b* and *c*), which is continuous with the former below the patella, and is placed over a mass of fat: the inner (*b*) is prolonged farther than the outer by a semilunar piece of the serous membrane.

Pouches, two behind and one before.

At the back and front of the articulation pouches are prolonged beneath the tendons of muscles. Behind there are two, one on each side, between the condyle of the femur and the tendinous head of the gastrocnemius. On the front, the sac projects under the extensor muscle one inch above the articular surface; and if it communicates with the bursa in that situation, it will reach two inches above the joint-surface of the femur. When the joint is bent there is a greater length of the serous sac above the patella.

Articular fat

Fat around the joint. Two large masses are placed above and below the patella, and some fat is located around the crucial ligaments.

below the patella; use;

The infra-patellar mass, the largest of all, fills the interval between the patella with its ligament and the head of the tibia, and gives origin to the ridges of the synovial membrane. From it a piece is continued around the patella; but it is larger at the inner margin than on the outer, and overhangs the inner perpendicular facet of that bone. During extension of the joint the infra-patellar pad is applied to, and lubricates the articular surfaces of the femur.

above the patella.

The supra-patellar pad is interposed between the triceps extensor and the femur around the top of the synovial sac, and is greater on the outer than the inner side.

Dissect internal ligaments.

Dissection (fig. 217). The ligamentous structures within the capsule will be brought into view, whilst the limb is still in the same position, by throwing down the patella and its ligament, and clearing away the fat behind it. In this step the student must be careful of a small transverse band which connects anteriorly the interarticular cartilages.

The remains of the capsule and other ligaments, and the synovial membrane, are next to be cleared away from the front and back of the crucial ligaments, and from the interarticular cartilages. Whilst cleaning the posterior crucial the limb is to be placed flat on the table with the patella down; and the student is to be careful of a band in front of it from the external fibro-cartilage, or of two bands, one before and the other behind it.

Ligaments within the capsule.

Ligaments within the capsule. The ligamentous structures within the capsule consist of the central crucial ligaments, and of two plates of fibro-cartilage on the head of the tibia.

Two crucial ligaments.

The *crucial ligaments* (fig. 217) are two strong fibrous cords

between the ends of the tibia and femur, which maintain in contact the bones. They cross one another somewhat like the legs of the letter X, and have received their name from that circumstance. One is much anterior to the other at the attachment to the tibia.

Anterior is oblique, its attachments.

The *anterior* ligament (*f*) is most oblique in its direction, and is smaller than the posterior. Inferiorly it is attached in front of the spine of the tibia, close to the inner articular surface, reaching back to the inner point of the spine; superiorly it is inserted by its posterior shorter fibres into the back of the outer condyle of the femur, and by the anterior or longer into the hinder part of the intercondyloid fossa.

Fig. 217.*

Posterior is vertical;

its attachments.

The *posterior* ligament (*e*) is almost vertical between the bones at the back of the joint. By the lower end it is fixed to the hindermost impression of the hollow behind the spine of the tibia, near the margin of the bone; and above, its posterior shorter fibres are inserted into the inner condyle along the side of the oblique curve, whilst the anterior and longer reach the fore part of the intercondyloid fossa.

The use.

The *use* of these ligaments in the movements of the joint, after the external ligaments have been cut through, may now be studied.

Both unite the bones.

As long as both ligaments are whole the bones cannot be separated from each other.

Rotation checked by anterior.

Rotation in of the tibia is stopped by the anterior crucial. Rotation out is not checked by either ligament; for the bands uncross in the execution of the movement, and will permit the tibia to be put hind foremost.

Use of anterior,

Supposing the tibia to move, as in straightening of the limb, the anterior prevents that bone being carried too far forwards by the extensor tendon, or by force; and the ligament is brought into action at the end of extension, because the tibia is being put in front of the femur. Its use is shown by cutting it across, and leaving the posterior entire, as then the tibial articulating surfaces can be placed in front of the femoral in the half bent state of the joint.

and posterior crucial.

The posterior crucial arrests the too great movement backwards

* Interarticular ligaments of the knee-joint. *a*. Internal, and *b*, external semilunar fibro-cartilage; the latter rather displaced by the bending of the joint. *e*. Posterior crucial ligament, with *d*, the ascending ligamentous band of the external fibro-cartilage. *f*. Anterior crucial ligament. *g*. Patellar surface of the femur.

of the tibia by the flexors or by force; and it is stretched in extreme flexion, in which the tibia is being drawn back from the femur. This use will be exemplified by cutting across the posterior (in another joint or in another dissection) and leaving entire the anterior; when this has been done the articular surfaces of the tibia can be carried nearly altogether behind the condyles of the femur.

Semilunar cartilages are two.

The two *interarticular* or *semilunar fibro-cartilages* (fig. 218) cover partly on each side the articular surface of the tibia.

Common characters.

They are thick at the outer margin, where they are united by fibres to the capsule, and are thin at the inner edge; they are hollowed on the upper surface, so as to assist in giving depth to the fossæ for the reception of the condyles of the femur, but are flattened below. Inserted into the tibia at their extremities, they are coarsely fibrous at their attachment to the bone, like the crucial ligaments; and they become cartilaginous only where they lie between the articular surfaces. The synovial membrane is reflected over them.

Fig. 218.*

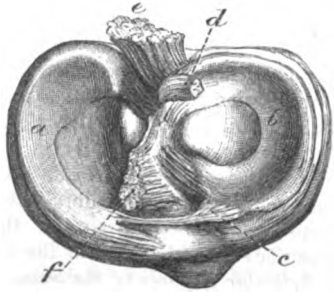

Internal is ovoid.

The *internal* cartilage (*a*) is ovoid in form, and is a segment of a larger circle than the external. In front it is attached by a pointed end to the anterior margin of the head of the tibia, in front of the anterior crucial ligament. At the back, where it is much wider, it is fixed to the inner lip of the hollow behind the spine of the tibia, between the attachment of the other cartilage and the posterior crucial ligament.

External nearly circular in form:

The *external* cartilage (*b*) is nearly circular in form, and is connected to the bone within the points of attachment of its fellow. Its anterior part is fixed in front of the spine of the tibia, close to the outer articular surface, and opposite the anterior crucial ligament which it touches; and its posterior extremity is inserted behind and between the two osseous points of the spine. This fibro-cartilage is less closely united to the capsule than the internal, for the fore part is in the centre of the joint, and the tendon of the popliteus muscle separates it behind from that membrane.

The outer fibro-cartilage is provided with two accessory bands, one before, the other behind.

its transverse and

The anterior or *transverse ligament* (*c*) is a narrow band of fibres between the semilunar cartilages at the front of the joint. Sometimes it is scarcely perceptible.

posterior band.

The *posterior* or ascending *band* (*d*), thicker and stronger than the

* View of the head of the tibia with the fibro-cartilages attached: the crucial ligaments have been cut through. *a*. Inner, and *b*, outer semilunar fibro-cartilage. *c*. Transverse, and *d*, ascending or posterior band (cut) of the external cartilage. *e*. Posterior, and *f*, anterior crucial ligament.

other, springs from the back of the outer fibro-cartilage, and is inserted into the femur as a single band (fig. 217, *d*) in front of the posterior crucial, or as two bands—one being before, and the other behind that ligament.

Use of fibro-cartilages

Use. The fibro-cartilages deepen the sockets of the tibia for the reception of the condyles of the femur, and fill the interval between the articular surfaces of the bones at the circumference of the joint; they moderate the injurious effect of pressure of the one bone on the other; and cause the force of shocks to be diminished in transmission.

in flexion and extension,

In flexion and extension they move forwards and backwards with the tibia. During flexion they recede somewhat from the fore part of the joint, and surround the condyles of the femur; but in extension they are flattened out on the surface of the tibia. Of the two cartilages the external moves the most in consequence of its ends being less attached to the capsule.

and in rotation:

In rotation the fibro-cartilages follow the tibial movements, but the external is most displaced by the projecting outer condyle of the femur.

use of accessory bands.

The accessory bands in front and behind serve to retain in place the least fixed external fibro-cartilage; thus the anterior ligament keeps forwards the front of that cartilage in flexion, and the posterior secures the back of the same from displacement in rotation.

Surfaces of bone.

Articular surfaces of the bones. The end of the femur is marked by a patellar and two tibial surfaces.

On femur, patellar

The patellar is placed in the middle line above the others; it is hollowed along the centre, with a slanting surface on each side, the outer being the larger of the two.

and tibial: characters of tibial:

The surfaces for contact with the tibia, two in number, occupy the ends of the condyles, and are separated from the patellar impression by an oblique groove on each side. On the centre of each is a somewhat flattened surface, which is in contact with the tibia in standing; and at the posterior third is a more convex portion, which touches the tibia in rotation.

peculiarities of inner.

The inner condyle of the femur is curved at its anterior third, the concavity being directed out: this has been named the "oblique curvature." Close to the curve is a semilunar facet, which touches the perpendicular surface of the patella in extreme flexion.

Articular surfaces of tibia.

On the head of the tibia are two slight articular hollows, the inner being the deeper and larger, which rise towards the middle of the bone, on the points of the tibial spine.

Subdivision of joint-surface of patella.

The joint-surface of the patella is marked by the following impressions. Close to the inner edge is a narrow perpendicular facet, and along the lower border is a similar transverse mark. Occupying the rest of the bone is a squarish surface, which is subdivided by a vertical and a transverse line into two pairs of marks—upper and lower. (Goodsir, Edinb. Med. Jour., 1855.)

Kinds of movement.

Movements of the joint. The chief movements of the knee are two in number, bending and straightening, like the elbow; but there is, in addition, rotation of the tibia when the joint is bent.

Flexion and extension. Each of these movements may be divided into stages for the purpose of particularizing changes in its direction.

In *flexion* the tibia with its fibro-cartilages moves backwards round the end of the femur; and its extent is limited by the extensor muscle, and by the meeting of the calf of the leg with the thigh. Flexion. Movement of tibia;

For the anterior third of the movement the tibia is directed down and in along the oblique curve of the inner condyle, giving rise to rotation inwards of that bone; but for the posterior two thirds, the tibia passes straight back over both condyles. change in direction.

All the external ligaments are relaxed, except the anterior; and both crucials are put on the stretch towards the end of flexion. State of ligaments.

In *extension* the tibia is carried forwards until it comes into a straight line with the femur, when the uniting ligaments prevent its farther progress. Extension, movement of tibia;

In the hinder two thirds of the movement the tibia has a straight course over the condyles of the femur; but in the anterior third the leg-bone is directed up and out over the oblique curve of the inner condyle, and is rotated out. course changes.

All the external ligaments except the anterior are tightened, and the crucial cords help to limit extreme extension. State of the ligaments.

Rotation. A half bent state of the knee is necessary for this movement, for the purpose of relaxing the anterior crucial and the external ligaments; and the foot must be free. Then, the tibia with its fibro-cartilages rotates around a vertical axis, the great toe being turned in and out. Two kinds of rotation.

During *rotation in* the inner articular surface of the tibia touches the inner condyle of the femur and moves backwards; and the outer articular surface, separated by a slight interval from the thigh bone, passes forwards. Rotation in. Movement of tibia,

Both lateral ligaments are loose; but the anterior crucial is gradually tightened, and stops the motion finally. state of ligaments.

In *rotation out* the opposite movement of the tibia takes place,—the inner articular surface being directed forwards, and the outer backwards. Rotation out,

The internal lateral ligament controls the movement by its fibres being made tense. The crucials have not any influence on the motion (p. 702). state of ligaments.

Movement of the patella. When the knee passes from flexion to extension the patella crosses it obliquely from the outer to the inner side, touching in succession different parts of the femoral articular surfaces. Movement of patella.

In complete flexion the knee-pan lies on the outer side of the joint below the femur, where it is scarcely perceptible, and is fixed in its situation. It touches the semilunar surface on the inner condyle by its perpendicular facet; and the under part of the outer condyle by the upper and outer mark on its square surface. In flexion, what it touches;

When the joint is passing from flexion to extension the upper pair of impressions on the square surface of the patella, and the lower pair rests successively on the pulley-surface of the femur. and straightening.

In extension, position to femur.

In complete extension, the patella is situate at the upper and inner part of the knee joint, where it is very prominent, with its apex and the ligament of the patella directed down and out to the tibia. For the most part the knee-pan articular surface is raised above the trochlea of the femur, which it touches only at the upper edge by its lower transverse facet.

Articulation of tibia and fibula.

PERONEO-TIBIAL ARTICULATIONS. The tibia and fibula are united by ligamentous bands at the extremities, where they touch; and by an interosseous ligament between the shafts of the bones.

Dissection of the ligaments.

Dissection. The muscles are to be taken away from the front and back of the interosseous ligament; and the loose tissue is to be removed from a small band in front of, and behind the upper and lower ends of the tibia and fibula.

Upper articulation, by anterior and posterior band.

The UPPER ARTICULATION has very slight movement, and the structures between the ends of the bones are two small bands, anterior and posterior.

The *anterior ligament* extends over the joint from the outer tuberosity of the tibia to the head of the fibula. The *posterior* ligament, thinner than the anterior, is attached to the bones behind the joint: it is covered by the tendon of the popliteus muscle and a prolongation of the synovial membrane of the knee joint.

Synovial sac.

The articular surfaces are covered with cartilage: and a *synovial membrane* lining the articulation projects backwards so as to touch that of the knee joint.

Lower articulation has anterior, posterior, and inferior ligament.

The LOWER ARTICULATION possesses an anterior and a posterior band, together with an inferior ligament between the ends of the bones.

The *anterior ligament* reaches obliquely from the lower end of the tibia to the fibula; and the *posterior* has attachments behind the articulation similar to those of the band in front.

The *inferior ligament* closes the space between the contiguous ends of the tibia and fibula, and consists of transverse yellowish fibres distinct from the posterior ligament. It is fixed on one side to the end of the fibula above the pit; and on the other it is inserted into the contiguous part of the tibia, and into the posterior edge of the articular surface so as to assist in deepening the hollow into which the astragalus is received.

Interosseous ligament between the bones.

The *interosseous ligament* fills the interval between the bones of the leg, and serves as an aponeurotic partition between the muscles on the front and back of the limb. Its fibres are directed downwards chiefly from the tibia to the inner surface of the fibula: but some few cross in the opposite direction.

Attachments.

Internally it is fixed to the outer edge of the tibia: and externally, to the oblique line on the inner surface of the fibula along the upper three fourths, but to the posterior border along the lower fourth of that bone.

Apertures.

Both superiorly and inferiorly is an aperture which transmits vessels. The upper opening, about an inch in length, lies along the neck of the fibula, and gives passage to the anterior tibial vessels. The lower aperture is close to the fibula, about an inch

above the lower end, and is only large enough for the small anterior peroneal vessels.

Some strong irregular bundles of fibres,—the *inferior interosseous ligament*, extend between the bones below the aperture for the anterior peroneal vessels. It may be seen after the examination of the ankle joint by sawing longitudinally the lower ends of the leg bones. Inferior ligament.

Movement. Very little movement is allowed in the tibio-peroneal articulations, as the chief use of the fibula is to give security to the ankle joint and attachment to muscles of the leg. Motion slight,

In the upper joint there is a slight gliding from before back. In the lower articulation the ligaments permit some yielding of the fibula to the pressure of the astragalus, as when the weight of the body is thrown on the inner side of the foot; but if the force is violent, that bone will be fractured in the lower fourth sooner than the ligaments. In upper joint and lower articulation.

ARTICULATION OF THE ANKLE (fig. 219). Like the knee, the ankle is a hinge or ginglymoid joint. In this joint the upper surface of Bones in the ankle joint.

Fig. 219.*

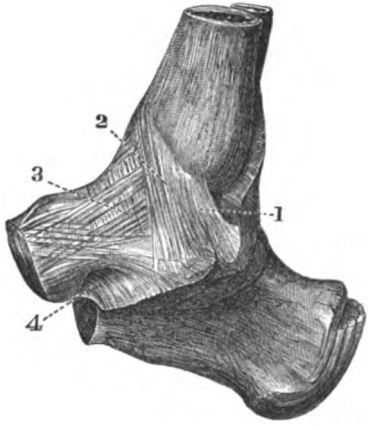

the astragalus is received into an arch formed by the lower ends of the tibia and fibula; and the four ligaments belonging to this kind of articulation connect together the bones.

Dissection. To make the dissection required for the ligaments of the ankle joint, the muscles, and the fibrous tissue and vessels must be removed from the front and back of the articulation. Dissection of the ankle joint.

For the purpose of defining the lateral ligaments, the limb must be placed first on one side and then on the other. The internal ligament is wide and strong, and lies beneath the tendon of the

* Internal lateral ligament of the ankle (altered from Bourgery).—1. Posterior piece. 2. Middle piece. 3. Anterior piece of the inner ligament. 4. Inferior calcaneo-scaphoid ligament.

tibialis posticus. The external is divided into three separate pieces; and to find these the peronei muscles, and the remains of the annular ligament below the outer malleolus, should be taken away.

Anterior ligament is thin and imperfect.

The *anterior* or tibio-tarsal *ligament* is a thin fibrous membrane, which is attached to the tibia close to the articular surface; and to the upper part of the astragalus near the articulation with the scaphoid bone. In the ligament are some rounded intervals and apertures for vessels. On the sides it joins the lateral ligaments.

Posterior ligament.

The *posterior ligament* is thinner internally than externally; and it is inserted into the tibia and astragalus, close to the articular surfaces of the bones. Towards the outer side it consists of transverse fibres, which are fixed into the hollow on the inner surface of the external malleolus.

Internal or deltoid; attachments.

The *internal lateral* or deltoid *ligament* (fig. 219) is attached by its upper or pointed end to the inner malleolus, and by its base to the astragalus, the os calcis, and the scaphoid bone, by fibres which radiate to their insertion in this manner:—The posterior (1) are directed to the hinder part of the inner surface of the astragalus; the middle (2) pass vertically to the sustentaculum tali of the os calcis; and the anterior (3), which are thin and oblique, join the inferior calcaneo-scaphoid ligament and the inner side of the scaphoid bone. The tendons of the tibialis posticus and flexor longus digitorum are in contact with this ligament.

External has three pieces; anterior,

The *external lateral ligament* (fig. 220) consists of three separate pieces, anterior, middle, and posterior, which are attached to the astragalus and the os calcis. The *anterior* piece (1) is a short flat band, which is directed from the fore part of the malleolus to the side of the astragalus in front of the lateral articular surface. The

middle,

middle portion (3) is flattened and descends from the tip of the malleolus to the outer surface of the os calcis, about the middle.

and posterior:

The *posterior* (2) is the strongest, and is almost horizontal in direction; it is connected externally to the pit on the inner surface of the malleolus, and is inserted into the posterior part of the astragalus behind the upper articular surface, extending to the groove for the flexor pollicis tendon.

connections.

The posterior and middle fasciculi are placed beneath the peronei muscles. The middle piece is but slightly in contact above with the synovial membrane of the ankle joint; and both it and the posterior piece touch the synovial membrane between the astragalus and the os calcis.

Open the ankle joint.

Dissection. Dividing the ligaments of the ankle joint, separate the astragalus from the bones of the leg, to see the osseous surfaces entering into the joint.

Synovial sac.

The *synovial membrane* of the joint lines the capsule, and is simple in its arrangement.

Surfaces of the bones in the joint.

Articular surfaces. On the tibia there are two articular faces, one of which corresponds with the end of the shaft, and the other with the malleolus. On the fibula the surface of the malleolus which is turned to the astragalus is tipped with cartilage.

The astragalus has a central articular surface, wider before than

behind and trochlear-shaped, which touches the end of the tibia: and on its sides are articular impressions for contact with the malleoli, but the outer one is the largest.

Movement. Only the movements of flexion and extension are permitted in the ankle: in the former state the toes are raised towards the fore part of the leg; and in the latter, they are pointed towards the ground. Kinds of motion.

In *flexion* the astragalus moves backwards so as to project behind; and all further motion is arrested by the meeting of the anterior edge of the tibia with that bone. Flexion, moving bone,

The posterior ligament is stretched over the projecting head of the astragalus, and the posterior and middle parts of the external state of ligaments.

Fig. 220.*

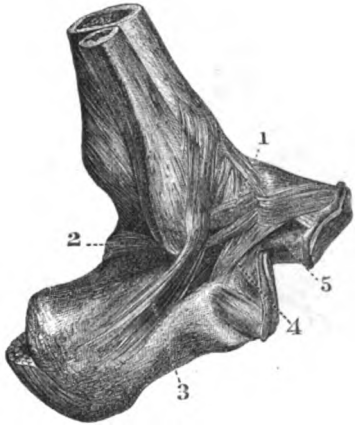

lateral, and the posterior piece of the internal lateral ligament, are made tense.

In *extension* the astragalus moves forwards over the end of the tibia, and projects anteriorly. A limit to the movement is imposed by the meeting of the astragalus with the tibia behind. Extension, moving bone,

The lateral ligaments are partly made tight as in flexion, for instance the anterior piece of the external, and the fore and middle portions of the internal. state of ligaments;

When the joint is half extended so that the small hinder part of the astragalus is brought into the arch of the leg bones, a slight movement of the foot inwards and outwards may be obtained; but if the foot is forcibly extended the portions of the lateral ligaments, attached to the astragalus, prevent this lateral movement by their tightness. slight lateral motion.

* External lateral ligament of the ankle (altered from Bourgery). — 1. Anterior part. 2. Posterior part. 3. Middle part of the outer ligament. 4. Interosseus of astragalus and os calcis. 5. External calcaneo-scaphoid ligament.

Dissection for the joints of the foot.

Dissection. The joints of the foot will be demonstrated by removing from both the dorsum and the sole all the soft parts which have been examined. Between the different tarsal bones bands of ligament extend, which will be defined by removing the areolar tissue from the intervals between them (fig. 221).

It will be more advantageous for the student to clean all the ligaments before he proceeds to learn any, than to prepare only the bands of one articulation at a time.

Astragalus with os calcis by

ARTICULATION OF THE ASTRAGALUS AND OS CALCIS. These bones are kept together by two joints, and a strong interosseous ligament; and there are also thin bands at the outer side and behind.

posterior,

The *posterior ligament* (fig. 221, *a*) consists of a few fibres between the bones, where they are grooved by the tendon of the

external, and

flexor pollicis; and the *external ligament* (*b*) is connected to the

Fig. 221.*

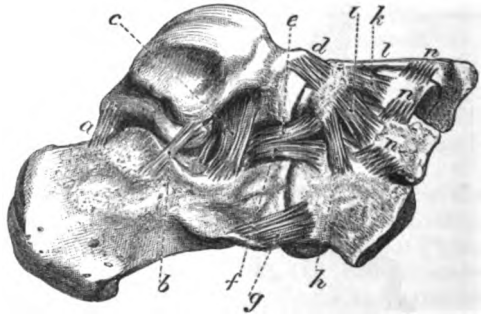

sides of the astragalus and os calcis, near the middle piece of the external lateral ligament of the ankle joint.

interosseous ligament.

The *interosseous ligament* (fig. 221, *c*) consists of strong vertical and oblique fibres, which are attached above and below to the depressions on the contiguous surfaces of the two bones. This band extends across the bones, and its depth is greatest at the outer side.

Articular surfaces,

synovial membranes.

In a subsequent stage of the dissection (p. 713) articular surfaces will be seen between the bones, viz., one behind the interosseous ligament, and one in front of it, with two *synovial membranes*.

Motion in standing,

Movement. Under the influence of the weight of the body, as in standing, the astragalus moves down and in (not straight forwards) with flattening of the arch of the foot, so that its head projects against the inferior calcaneo-scaphoid ligament. In this state the interosseous ligament is put on the stretch.

* View of the dorsal ligaments of the tarsus. *a*. Posterior, *b*, external and *c*, interrosseous ligaments between astragalus and os calcis. *d*. Astragalo-scaphoid. *e*. External calcaneo-scaphoid. *f*. Internal, and *g*, upper calcaneo-cuboid ligaments. *h*. Dorsal scapho-cuboid band. *i*, *k*, *l*. Dorsal external, middle, and internal scapho-cuneiform longitudinal bands. *n*. Dorsal transverse bands between the cuneiforms and cuboid bones.

When the pressure of the leg is removed the astragalus is carried up and out by the tightened ligaments and muscles, and the arch of the foot is restored. and when pressure removed.

ASTRAGALUS WITH THE SCAPHOID BONE. The head of the astragalus is received into the hollow of the scaphoid bone, and is united to it by a dorsal ligament; but the place of plantar and external lateral ligaments is supplied by strong bands between the os calcis and the scaphoid bone, which will be noticed below. Astragalus with scaphoid bone.

The *dorsal* or *astragalo-scaphoid ligament* (fig. 221, *d*) is attached to the astragalus close to the articulation, and to the dorsal surface of the scaphoid bone: its attachments will be better seen when it is cut through. Dorsal ligament.

Dissection. The external ligament of the articulation may be seen on the dorsum of the foot in the hollow between the os calcis and the scaphoid bone. Supposing the tendon of the tibialis posticus removed, the inferior ligament will be defined in the sole of the foot by cutting some fibro-cartilaginous substance from it. To lay bare the other ligaments.

The *inferior ligament* (fig. 223, *c*, calcaneo-scaphoid) is attached behind to the fore part of the sustentaculum tali of the os calcis, and in front, to the hollow on the under surface of the scaphoid bone. In the upright posture of the body the tendon of the tibialis posticus is beneath it in the sole of the foot; and on it the head of the astragalus rests. Inferior and

The *external calcaneo-scaphoid* (fig. 221, *e*) is placed outside the head of the astragalus, and serves as a lateral ligament to the astragalo-scaphoid articulation; it is about three quarters of an inch deep. Behind, it is fixed to the upper part of the os calcis, between the articular surfaces for the cuboid bone and astragalus; and in front it is inserted into the outer side of the os scaphoides. external ligament.

A *synovial membrane* serves for this articulation, and sends back a prolongation to the joint between the front of the os calcis and the astragalus. Synovial sac.

Articular surfaces. The head of the astragalus has two articular faces; a smaller, below, for the os calcis; and a larger one, elongated transversely and larger externally than internally, for the scaphoid bone. The scaphoid bone is hollowed, and is widest externally. Surfaces of bone.

Movement. The scaphoid moves down and in over the transversely elongated head of the astragalus, or up and out in the opposite direction. Movement:

As the bone is forced downwards, the upper and external ligaments of the joint are made tight; and when the scaphoid is moved in the opposite way the strong inferior ligament is put on the stretch. state of ligaments.

THE OS CALCIS WITH THE CUBOID BONE. The ligaments in this articulation are plantar and dorsal, the former being much the strongest; and there is also an internal band. Os calcis with cuboid bone, by

The *dorsal ligament* (fig. 221, *g*, superior calcaneo-cuboid) is a rather thin fasciculus of fibres, which is attached near to the contiguous ends of the os calcis and the cuboid bone; it is sometimes dorsal,

divided into two pieces, or it may be situate at the outer border of the foot.

internal, At the inner side of the os cuboides is a stronger *internal band* (fig. 221, *f*) from the os calcis; this is fixed behind to the upper part of the os calcis, external to the band to the scaphoid bone, and in front to the contiguous inner side of the os cuboides.

and inferior ligaments. The *inferior calcaneo-cuboid ligament* in the sole of the foot (fig. 222) is much the strongest, and is divided into a superficial and a deep part:—

The last is strongest, and divided into two parts: The superficial portion, *ligamentum longum plantæ* (1), is attached to the under surface of the os calcis from near the posterior to the

Fig. 222.* Fig. 223.†

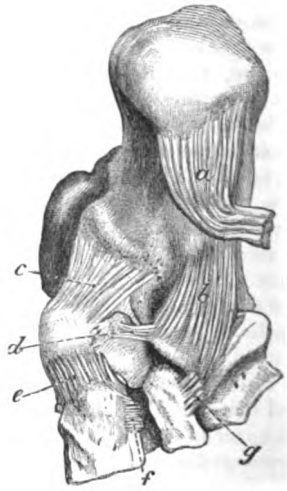

anterior tubercle; its fibres pass forwards to be connected with the

superficial and ridge on the under surface of the cuboid bone; but the most internal are continued over the tendon of the peroneus longus muscle, assisting to form its sheath, and are inserted into the bases of the third and fourth metatarsal bones.

deep band. The deep piece of the ligament (fig. 223, *b*), seen on division of the superficial (*a*), extends from the tubercle and the hollow on the fore part of the under surface of the os calcis, to the cuboid bone internal or posterior to the ridge.

* Plantar ligaments of the foot (Bourgery).—1. Long plantar ligament. 2. Deep portion of the inferior calcaneo-cuboid ligament. 3. Tendon of the peroneus longus muscle.

† View of the inferior ligaments of the tarsal bones. *a*. Long plantar, cut. *b*. Short or deep inferior calcaneo-cuboid ligament. *c*. Inferior calcaneo-scaphoid. *d*. Plantar transverse scapho-cuboid ligament. *e*. Dorsal inner scapho-cuneiform extending into the sole of the foot. *f*. Plantar transverse ligament between the inner and middle cuneiform bones. *g*. Plantar transverse band between the cuboid and outer cuneiform.

A simple *synovial membrane* belongs to the articulation. Synovial sac.

Articular surfaces. Both bones are flattened towards the outer part of the articulation; but at the inner side the os calcis is hollowed from above down, and the os cuboides is convex to fit into it. Surfaces of bone.

Movement. In this joint the cuboid bone possesses two movements, viz. an oblique one, down and in, and up and out. Movement:

In the downward movement the internal lateral and the upper ligament are made tight; and in the upward, the calcaneo-cuboid ligaments of the sole are stretched. state of ligaments.

TRANSVERSE TARSAL ARTICULATION (fig. 221). The joints of the astragalus with the scaphoid, and os calcis with the cuboid bone, form a transverse articulation across the foot in which the movements of inversion and eversion take place. Transverse joint of tarsus.

In *inversion* the great toe is adducted; the inner border of the foot is shortened, and is raised from the ground so that the sole looks inwards. Inversion,

The scaphoid bone passes down and in over the head of the astragalus, being approximated near to the inner malleolus; and the cuboid bone moves down and in on the os calcis. The cuneiform bones are raised at the same time and contribute to the movement of inversion (p. 715). movement of bones,

The ligaments connected with both joints on the dorsum of the foot are tightened. state of ligaments.

In *eversion* the inner border of the foot descends and lengthens, the outer border is raised, and the great toe is abducted from the middle line of the body. Eversion:

The same two tarsal bones are directed up and out, and the cuneiforms sink. bones and

The ligaments in the sole of the foot of both joints now come into use to prevent over movement. ligaments.

Dissection. Saw through the astragalus in front of the attachment of the interosseous ligament between it and the os calcis, and remove the head of the bone for the purpose of observing the lower and outer calcaneo-scaphoid ligaments. Dissection.

Then the interosseous ligament uniting the astragalus and the os calcis is to be cut through, to demonstrate its attachments, the articular surfaces of the bones, and the synovial sacs (p. 710).

Articular surfaces of the two hinder tarsal bones. There are two articular surfaces, anterior and posterior, to both the astragalus and the os calcis. The hinder one of the os calcis is convex transversely and the anterior is concave; but sometimes the last is subdivided into two. The surfaces of the astragalus will have a form exactly the reverse of that of the os calcis, viz. the hinder one concave and the anterior convex; the anterior is seated on the head of the astragalus. Surfaces of os calcis and astragalus.

Dissection. The calcaneo-cuboid joint may be opened to see the articular surfaces: and the student is to keep in mind that all the other articulations of the foot are to be opened for the like purpose, even should directions not be given.

Union of the scaphoid bone

ARTICULATIONS OF THE SCAPHOID BONE. The scaphoid bone articulates in front with the three cuneiform bones, and laterally with the os cuboides.

to the cuneiform:

In the *articulation* with the *cuneiform bones* (fig. 221) there are three longitudinal *dorsal ligaments* (*i*, *k*, *l*), one to each bone; but the innermost is the strongest and widest, and extends round the inside of the articulation into the sole of the foot (fig. 223, *e*).

The place of *plantar* bands is supplied by processes of the tendon of the tibialis posticus.

synovial sac.

A *synovial membrane* (common of the tarsus) lines the articulation, and sends forwards prolongations between the cuneiform bones.

To the cuboid bone:

In the *articulation* with the *os cuboides* there is a *dorsal* oblique band of fibres (fig. 221, *h*) between the contiguous surfaces of the bones; a *plantar* transverse band (fig. 223, *d*), which is concealed by the tendon of the tibialis posticus; and a strong *interosseous* ligament.

synovial sac.

When the bones touch the surfaces are tipped with cartilage, and are furnished with a prolongation from the common *synovial membrane* of the tarsus.

Union of the cuneiform bones

ARTICULATIONS OF THE CUNEIFORM BONES. These bones are united to one another by cross bands; and the external one articulates with the os cuboides after a similar manner.

one with another,

The three *cuneiform bones* are connected together by short transverse *dorsal* bands (fig. 221, *n*) between the upper surfaces. Similar *plantar* ligaments are wanting, except one between the two innermost (fig. 223, *f*). There are also *interosseous* ligaments between the contiguous surfaces of the bones. Laterally there are *articular surfaces* between the bones, with offsets of the common synovial membrane.

and with the cuboid bone:

Where the external cuneiform touches the cuboid bone the surfaces are covered with cartilage. A *dorsal* ligament (fig. 221, *n*) passes transversely between the two; and a *plantar* ligament (fig. 223, *g*) takes a similar direction. Between the bones there is also an *interosseous* ligament.

synovial sac.

This joint is furnished either with a distinct synovial sac, or with a prolongation of the common tarsal synovial membrane.

Common synovial sac.

The *synovial membrane* of the articulations of the cuneiform bones is common to many of the bones of the tarsus. Placed between the scaphoid and the three cuneiforms it sends one prolongation forwards between the inner and middle cuneiform to the joints with the second and third metatarsal bones; another, outwards, to the articulation of the scaphoid with the cuboid bone; and sometimes a third to the joint between the external cuneiform and the os cuboides.

Surfaces of bones.

Articular surfaces. On the scaphoid are three articular faces, the inner being rounded, and the other two flattened. The three cuneiforms unite in a shallow elliptical hollow, which is most excavated internally.

Motion in inversion

Movement. The cuneiform bones glide up and out on the scaphoid

in inversion of the foot, and down and in in eversion ; and the inner one moves more than the others in consequence of the shape of the articular surfaces, and the attachment to it of the tibialis anticus. and eversion :

When the bones pass down the dorsal ligaments are made tight : and as they rise the interrosseous and transverse plantar bands will keep them united. state of the ligaments,

In standing and in progression these bones are separated somewhat from each other with diminution of the arch of the foot, and stretching of the transverse ligaments which connect them. and joints in progression.

ARTICULATION OF THE METATARSAL BONES. The bases of the four outer metatarsal bones are connected together by dorsal, plantar, and interrosseous ligaments ; and where their lateral parts touch, they are covered with cartilage, and have offsets of a synovial sac. Union of the metatarsus by

Fig. 224.*

The *dorsal ligaments* (fig. 224) are small transverse bands from the base of one metatarsal bone to the next. The *plantar* ligaments (fig. 222) are similar to the dorsal. The *interosseous* ligaments are short, transverse fibres between the contiguous rough lateral surfaces : they may be afterwards seen by forcibly separating the bones. dorsal, plantar, and interosseous ligaments.

Lateral union. The four outer bones touch one another laterally ; the second metatarsal lies against the internal and external cuneiforms ; and the fourth is in contact internally with the outer cuneiform. Those articulating surfaces are covered with cartilage ; and are provided with synovial membrane, which is derived from the sacs serving for the articulation of the same four metatarsal with the tarsal bones. Lateral union : synovial sacs.

The metatarsal bone of the great toe, like that of the thumb, is not united to the others at its base by any intervening bands. Great toe separate.

The digital ends of the five metatarsal bones are united by the *transverse metatarsal ligament ;* this has been described in page 686. Anterior ends.

TARSAL WITH METATARSAL BONES. These articulations resemble the like parts in the hand, as there is a separate joint for the great toe, and a common one for the four outer metatarsals. Tarsus and metatarsus.

Articulation of the great toe. The articular ends of the bones are incased by a *capsule*, and are provided with an *upper* and a *lower longitudinal band* to give strength to the joint : the lower band is placed between prolongations from the tendons of the tibialis anticus and peroneus longus. Joint of great toe separate from rest :

A simple *synovial membrane* serves for the articulation. synovial sac.

* Dorsal ligaments uniting the tarsus to the metatarsus, and the metatarsal bones to each other behind (Bourgery).

Form of bones.

The *articular surfaces* are oval from above down, curved inwards, and constricted in the middle; that of the great toe is excavated, and the other is convex.

Motion up and down,

Movement. There is an oblique movement of the metatarsal bone down and in and up and out, like that of the internal cuneiform with the scaphoid bone; and this will contribute some motion to inversion and eversion of the foot.

and lateral motion.

The joint possesses likewise slight abductory and adductory movement.

Joints of four outer toes:

Articulation of the four outer toes. The three outer tarsal bones of the last row correspond with four metatarsals;—the middle cuneiform being opposite the second metatarsal bone, the external cuneiform touching that of the third toe, and the os cuboides carrying the two outer bones. The surfaces in contact are tipped with cartilage, and have longitudinal dorsal, plantar, and lateral ligaments, with some oblique in the sole.

dorsal ligaments,

The *dorsal ligaments* (fig. 224) are thin bands of fibres, which are more or less longitudinal as they extend from the tarsal to the metatarsal bones. Each metatarsal bone receives one ligament, except that of the second toe, to which there are three;—the three bands to the second coming from all the cuneiform bones, one from each. The third bone obtains a ligament from the external cuneiform; and the fourth and fifth have a fasciculus to each from the os cuboides.

plantar,

Plantar ligaments (fig. 222). There is one *longitudinal band* from each of the two outer cuneiform to the corresponding metatarsal bone; but between the cuboid and its metatarsal bones there are only some scattered fibres.

lateral ligaments:

The *lateral ligaments* are longitudinal; they lie deeply between the bones, and are connected with the second and third metatarsals: they will be better seen by cutting the transverse bands joining the bases of the bones. To the bone of the second toe there are two bands, one on each side:—the inner is strong and is attached to the internal cuneiform; and the outer is fixed into the middle or the outer cuneiform bone. The metatarsal bone of the third toe is provided with one lateral slip on its outer side, which is inserted behind into the external cuneiform bone.

oblique plantar.

Oblique plantar ligaments. A fasciculus of fibres extends across from the front of the internal cuneiform to the second and third metatarsals; and from the external cuneiform there is another slip to the metatarsal bone of the little toe.

Line of the articulation across the foot.

Line of the articulation. The line of the articulation between the tarsus and metatarsus is zigzag, in consequence of the unequal lengths of the cuneiform bones. To open the articulation, the knife should be carried obliquely forwards from the tuberosity of the fifth to the base of the second metatarsal bone; then about two lines farther back for the union of the second metatarsal with the middle cuneiform; and finally, half an inch in front of the last articulation, for the joint of the internal cuneiform with the first metatarsal bone.

Two *synovial membranes* are present in these tarso-metatarsal articulations. Two synovial membranes.

There is one between the cuboid and the two outer metatarsals, which serves for the adjacent lateral articular surfaces of the bones: this is not always separate from the following.

The second is placed in the joint between the external and middle cuneiforms with their metatarsal bones (third and second), and is an offset of the common synovial membrane belonging to the articulation of the scaphoid with the cuneiform bones (p. 714): prolongations from it are furnished to the lateral articular faces of the second, third, and fourth (inner side) metatarsals.

Articular surfaces. The osseous surfaces are not flat; for the metatarsal bones are undulating, and the tarsal are uneven to fit into the others. Form of the bones.

Movement. From the wedge-shaped form of the metatarsal bones a slight movement from above down is obtainable; and this is greatest in the little toe and the next. Motion from above down

In the little toe there is an abductory and adductory motion; and a small degree of the same exists in the fourth toe. with abduction and adduction.

Dissection. All the superficial ligaments having been taken away, the interosseous ligaments of the tarsus and metatarsus may be seen by separating forcibly the cuneiform bones from one another and from the os cuboides; the latter bone from the os scaphoides; and the bases of the metatarsals from one another. The dissector will find that, in using force, the bones will sometimes tear sooner than the ligaments. Separate the bones for interosseous.

METATARSUS WITH PHALANGES. These are condyloid joints, in which the head of the metatarsal bone is received into the cavity of the phalanx. Union of metatarsus and phalanges, by

Each articulation has two *lateral* and an *inferior ligament*, as in the hand; and the joint is further strengthened above by an expansion derived from the tendons of the extensors of the toes. A distinct *synovial membrane* exists in each joint. two lateral ligaments, and inferior:

In the articulation of the great toe there are two sesamoid bones, which are connected with the inferior and lateral ligaments. synovial sac.

All these structures are better seen in the hand, where they are more distinct; and their anatomy is more fully described with the dissection of that part. (See page 322.)

Surfaces of bone. The metatarsal bone has a rounded head, which is longest from above down, and reaches farthest on the plantar surface. On the end of the phalanx is a cup-shaped cavity. Form of bones.

Movement. In this condyloid joint as in the hand, there is angular motion in four different directions, with circumduction. Kind of motion.

Flexion and extension. When the joint is bent the phalanx passes under the head of the metatarsal bone; and when it is extended the phalanx moves back beyond a straight line with the metatarsal bone. Bending and extending,

A limit to flexion is set by the meeting of the bones, by the stretching of the fore part of the lateral ligaments, and by the extensor tendon; and to extension, by the tightness of the inferior, state of ligaments:

and the hinder part of each lateral ligament, and by the flexor tendons.

lateral motion: *Lateral movement.* The phalanx passes from side to side across the end of the metatarsal bone. Its motion is checked by the lateral ligament of the side from which it moved, and by the contact with the other digits.

circular motion limited. *Circumduction*, or the revolving of the phalanx over the rounded head of the metatarsal bone, is least impeded in the great toe joint; but these movements in the foot are not so free as in the hand.

ARTICULATIONS OF THE PHALANGES. There are two phalangeal joints to each toe, except the first.

Union of the phalanges, Ligaments similar to those in the metatarso-phalangeal joints, viz., two *lateral* and an *inferior*, are to be recognised in these articulations. The joint between the last two phalanges is least distinct; and oftentimes the small bones are immoveably united by osseous substance. These ligaments receive a more particular notice with the dissection of the hand (p. 323).

synovial sac. A simple *synovial membrane* exists in each phalangeal articulation.

Form of bones. *Articular surfaces.* In both phalangeal joints, the nearest phalanx presents a trochlear surface; and the distal one is marked by two lateral hollows or cups with a median ridge.

Kind of motion, *Movement.* Only flexion and extension are permitted in the two phalangeal joints of the toes, as in the hand.

movement of bone, In *flexion* the farther phalanx glides under the nearer; and in *extension* the two are brought into a straight line.

state of ligaments. The bending is checked by the lateral ligaments and the extensor tendon; and the straightening is limited by the inferior ligament and the flexor tendons.

TABLE OF THE ARTERIES OF THE LOWER LIMB.

The Femoral Artery gives off

- External pudic — Superior; inferior.
- superficial epigastric
- superficial circumflex iliac
- Profunda
  - External circumflex — Ascending; descending; transverse.
  - internal circumflex
    - Muscular
    - articular
    - ascending — final branches
    - transverse — final branches
  - first perforating
  - second perforating — nutritious.
  - third perforating
  - terminal branch.
- Muscular
- Anastomotic — Superficial; deep branch.
- Popliteal
  - Muscular
  - upper internal, upper external — articular
  - lower internal, lower external — articular
  - azygos articular
  - sural.
  - Anterior tibial
    - Recurrent
    - cutaneous
    - muscular
    - internal malleolar
    - external malleolar
    - articular
    - tarsal
    - metatarsal — three interosseous.
    - first interosseous communicating to deep arch
    - digital — To great toe and half the next.
  - Posterior tibial
    - Peroneal — Muscular; nutritious to fibula; anterior peroneal.
    - nutritious to tibia
    - communicating to peroneal
    - articular
    - internal plantar
    - external plantar
      - Muscular
      - plantar arch — Muscular; posterior perforating; digital, for three toes and a half; anterior perforating.

N.B. The branches of the internal iliac artery which end in the limb, will be found in the Table of the arteries of the abdomen.

TABLE OF THE VEINS OF THE LOWER LIMB.

- The Femoral Vein, continued from the popliteal, receives
  - Popliteal
    - Posterior tibial
      - External plantar
        - Muscular
        - plantar arch
          - Posterior perforating digital from three toes and a half
          - anterior perforating.
      - internal plantar
      - articular
      - communicating to saphenous
      - nutritious
      - peroneal
        - Anterior peroneal
        - muscular
        - nutritious.
    - Anterior tibial
      - Communicating to deep arch
        - Digital from great toe and half the next.
      - interosseous
      - metatarsal
        - Three interosseous.
      - tarsal
      - malleolar
      - communicating to saphenous
      - muscular
      - recurrent.
    - External saphenous.
      - Branch from dorsal arch of foot
      - plantar
      - veins from outer side of os calcis
      - cutaneous in the leg.
    - sural
    - articular
    - muscular.
  - Anastomotic
    - Superficial
    - deep branch.
  - Muscular
  - Profunda
    - Terminal branch
    - first perforating
    - second perforating — Nutritious.
    - third perforating.
    - External circumflex
      - Ascending
      - transverse
      - descending.
    - Internal circumflex
      - Muscular
      - articular.
  - Internal saphenous.
    - Branch from dorsal arch of the foot
    - plantar
    - veins about os calcis
    - communicating with posterior and anterior tibial
    - communicating with deep veins of thigh
    - cutaneous from outer and inner parts of thigh
    - external pudic
    - superficial epigastric
    - superficial circumflex iliac

TABLE OF THE NERVES OF THE LOWER LIMB.

Nerves of the Lumbar Plexus in the Limb.

- 1. external cutaneous — Posterior and anterior branches.
- 2. Obturator
  - Accessory — to obturator trunk; to pectineus; to hip joint.
  - to obturator externus
  - to articulation
  - superficial division
    - Muscular — To gracilis; to adductor longus.
    - to plexus in the thigh and artery
  - deep division — To adductor brevis and magnus; articular.
- 3. Anterior crural
  - Superficial portion
    - Muscular — To sartorius; to pectineus.
    - middle cutaneous
    - internal cutaneous — Anterior and inner branches.
  - deep part
    - Muscular — To rectus; to vastus externus—articular; to vastus internus and crureus — articular
    - internal saphenous — Branch to plexus over patella; to leg and foot.
- 4. Branch of genito-crural — To integuments.

Nerves of the Sacral Plexus in the Limb.

- 1. Small sciatic — Inferior gluteal; inferior pudendal; cutaneous to gluteal region, thigh, and leg.
- 2. Great sciatic
  - Articular to hip
  - to hamstrings.
  - external popliteal
    - Articular
    - cutaneous
    - peroneal communicating
    - recurrent articular
    - musculo-cutaneous — To peronei; cutaneous to foot and toes.
    - anterior tibial — Muscular; articular; cutaneous to two toes.
  - internal popliteal
    - Articular
    - muscular
    - short saphenous
    - posterior tibial
      - Muscular to flexors
      - internal plantar — Cutaneous of the sole; muscular; four digital; communicating branch; articular to the toes.
      - external plantar
        - Superficial part — Muscular; two digital; articular.
        - deep part. — Muscular; articular.
- 3. To gluteus
- 4. To quadratus and gemelli — Articular.
- 5. Superior gluteal — To glutei; to tensor vaginæ femoris.

CHAPTER X.

DISSECTION OF THE EYE.

Situation of the eyeball; surrounding sheath.

THE eyeball is the organ of vision, and is lodged in the orbit. Supported in that hollow on a mass of fat, it is surrounded by muscles which impart movement to it; and a thin membrane (tunica vaginalis oculi) isolates the ball, so as to allow free movement.

Parts in front of it.

Two lids protect the eye from external injury, and moderate the degree of light admitted into the interior; and the anterior or exposed surface is covered by a mucous membrane (conjunctiva).

The dissection to be made on the eye of the ox.

Directions. In the absence of specimens of the human eye, the structure may be learnt on the eye of the pig or ox. Let the student procure half a dozen eyes of the ox for the purpose of dissection. One or two shallow basins will be needed; and some wax or tallow in the bottom of one, or in a deep plate, may be useful.

Detach the muscles.

Dissection. To see the general form of the ball of the eye, and the outer surface of the external coat, the attachments of the different muscles are to be taken away; and the loose mucous membrane is to be removed from the front.

Form of the ball.

The *ball of the eye* (fig. 225) is roundish in form and consists of two parts, which differ in appearance, viz., an opaque posterior portion, forming five-sixths of the whole, and a smaller transparent piece (cornea) in front; these two parts are segments of different sized spheres, the anterior belonging to the smaller sphere. To the back of the eye the optic nerve is attached, rather to the inner side of the axis of the ball; and around it nutritive vessels and the nerves enter.

Position of optic nerve.

Diameter;

The antero-posterior diameter of the ball amounts to nearly an inch ($\frac{9}{10}$ths), but the transverse measures an inch.

Composition; number of coats, and central parts.

The organ of vision is composed of central transparent parts, with enclosing membranes or coats. The coats, posited one within another, are named sclerotic, choroid, and retina. The transparent media in the interior are likewise three, viz., the lens, the aqueous humour and the vitreous body.

Dissection.

Dissection. To obtain a general idea of the structures to be dissected, the student may destroy one eyeball by cutting through it circularly: he will then be able to recognise the arrangement of the parts mentioned above, with their strength and appearance; and will be better prepared to follow the directions that are afterwards given.

FIBROUS COAT OF THE EYEBALL. The outer casing of the eye consists of an opaque hinder part called sclerotic, and of an anterior transparent portion, the cornea. Fibrous coat.

The SCLEROTIC (cornea opaca) is the firm, whitish, and opaque portion of the external stratum of the eyeball, which supports the more delicate structures within. Sclerotic part.

Dissection. To examine the inner and outer surfaces of this layer it will be necessary to cut circularly with a scissors through the cornea close to the sclerotic, and to remove the cornea from the front of the eyeball ; on piercing the cornea the aqueous fluid escapes Dissection to see the interior.

Fig. 225.*

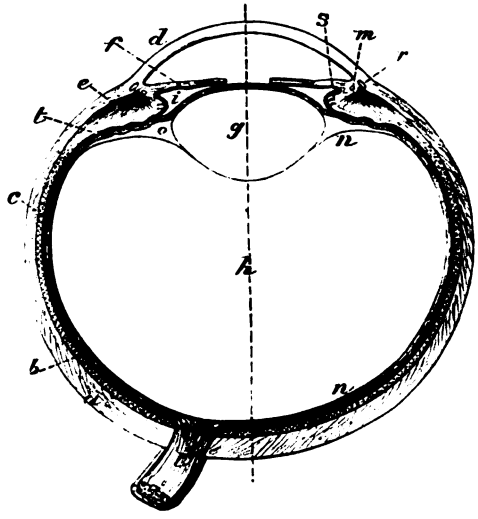

from the containing chamber. The other structures may be then abstracted from the interior of the sclerotic covering, and may be set aside with the cornea for subsequent use.

The *sclerotic* tunic of the eye (fig. 225, *a*) is bell-shaped, and extends from the entrance of the optic nerve to the margin of the cornea, forming about five-sixths of the ball. Form and extent.

At its back, and a little to the inner side of the centre (one tenth of an inch), the optic nerve (*l*) is transmitted through an aperture in it : this opening decreases in size from without inwards, and is cribriform when the nerve is drawn out—the lattice-like condition Apertures behind.

* Diagram of a horizontal section of the eyeball. *a*. Outer or sclerotic coat, and *d*, the cornea. *b*. Middle or choroidal coat. *m*. Ciliary ligament. *s*. Ciliary process. *e*. Ciliary muscle, and *f*, iris. *c*. Inner coat or retina, continuous with the optic nerve behind, with a dark layer outside it. *g*. Lens. *t*. Suspensory ligament of the lens. *h*. Vitreous body. *n*. Hyaloid membrane. *i*. Posterior chamber. *o*. Canal of Petit. *r*. Sinus circularis iridis. *l*. Optic nerve. The dotted line through the centre is the longitudinal axis of the ball.

being due to the bundles of fibrous tissue between the funiculi of the nerve. Small apertures for the passage of vessels and nerves are situate around the optic nerve; and there are others for vessels at the front and the centre of the ball. Anteriorly the sclerotic is continuous with the transparent cornea.

and before.

Ending in front.

Outer and inner surface.

On the outer surface this coat is smooth, except where the muscles are attached; on the inner aspect it is of a dark colour with flocculi or fine areolar tissue (membrana fusca) uniting it to the next coat, and with the ends of ruptured vessels and nerves.

Thickness.

The sclerotic covering is thickest at the back of the eyeball, but it becomes thinner and whiter about a quarter of an inch from the cornea, where it is visible as the "white of the eye." Where it joins the cornea it becomes again somewhat thickened. In its substance near the union with the cornea is a small flattened venous space, the canal of Schlemm (sinus circularis iridis, fig. 233, r).

Sinus circularis.

Formed of white and yellow fibres with cells.

Structure. The sclerotic coat is formed of layers of white fibrous tissue, collected into bundles, with a fine network of yellow or elastic fibres. In it are scattered nucleated cells, fusiform in shape, or possessing rays, and some with pigment. Though interlaced with one another, the fibres have rather a longitudinal direction towards the back of the ball, and a transverse one at the outer surface near the cornea. Only a few vessels ramify in the membrane, and end in capillaries with large meshes. The presence of nerves in it is a subject for inquiry.

Vessels and nerves.

Cornea: size, extent, form.

CORNEA (fig. 225, *d*). This firm transparent membrane (cornea pellucida) forms about one-sixth of the eyeball, and measures about half an inch transversely, but rather less from above down. Its shape is circular; though, when viewed in front, it appears largest in the transverse direction, in consequence of the opaque sclerotic structure encroaching further on it above and below than on the sides.

Curve.

Surfaces.

It is convex anteriorly, but concave posteriorly; and it is $\frac{1}{30}$th to $\frac{1}{30}$th of an inch in thickness. Its anterior is of rather less extent than its posterior surface. At the circumference it is thinned, and is blended with the sclerotic coat by continuity of tissue.

Action on the rays of light.

Supported by the aqueous humour, it deflects the light transmitted to the eye, and influences by its greater or smaller convexity degrees of sight at different distances. After death it becomes flaccid from the transudation of the aqueous humour; or, if the eye is immersed in water, it is rendered opaque by infiltration of the tissue by that fluid.

Composition.

Structure (fig. 226). The cornea is laminar in texture. It is constructed of a special thick part called *cornea proper:* in front of this is the conjunctiva, and behind is the membrane of Demours.

Cornea proper is formed of layers; its tissue continued into that of the sclerotic.

The *cornea proper*, A (lamellated cornea), is made up of a series of superposed layers, about sixty in number, which join one another at numerous points, and cannot therefore be detached for any distance. The laminæ are formed of fibres, continuous with those of the sclerotic, which are flattened into membranous layers, arranged one over another. This structure possesses great toughness; and

its transparency is destroyed by disturbance of the position of the strata. The tissue when boiled gives chondrin.

Between the corneal layers are flattened irregular spaces, which join freely with one another; and these intervals are occupied by nucleated stellate cells, called *corneal corpuscles*. Corneal spaces, and cells.

In the healthy condition *bloodvessels* do not permeate it, but cease in capillary loops at the circumference. *Nerves* ramify in it, after losing their opacity at the circumference: they are said to form a subepithelial plexus on the anterior surface, from which varicose fibrils are prolonged amongst the pieces of the epithelium. Has not blood-vessels. Nerves.

The membrane at the back of the cornea (fig. 226)—*membrane of Demours*—consists of a basement layer covered by epithelium. Layer behind cornea.

The *basement layer*, E (posterior elastic lamina, Bowman), may be peeled off after a cut has been made across the cornea. It is dense, hard and elastic, measuring $\frac{1}{3000}$th to $\frac{1}{2000}$th of an inch in thickness; it is very brittle, tearing readily when an attempt is made to separate it, and curls up when it is free, with the attached surface innermost. Though very elastic, the structure is destitute of fibres. It is always transparent, and remains so after boiling, after the action of acids, and even after maceration. Basement layer; characters;

Fig. 226.*

attachment at margin;

At the edge of the cornea this lamina breaks up into processes ("pillars of the iris") which blend with the outer margin of the iris, and with the sclerotic and choroid coats.

A luminar *epithelium*, G, like that on serous membranes, clothes its free surface (fig. 226). has an epithelium.

The *conjunctiva* in front of the cornea (fig. 226) consists chiefly of epithelium cells, though there is a subjacent basement-like stratum. Conjunctiva

The *basement layer*, B (ant. elastic lamina, Bowman), is transparent, and only from $\frac{1}{2000}$th to $\frac{1}{1000}$th of an inch thick. It seems to be a somewhat hardened piece of the cornea, without corneal spaces and corpuscles. From it fine threads are prolonged into the proper corneal layers, as in the woodcut. Basement layer

The *epithelium*, D, is formed of three or four layers of scales, the deeper being columnar, but the superficial laminar in form. has an epithelium.

Vascular Coat of the Eyeball (fig. 229). The next covering is situate within the sclerotic, and is formed chiefly of blood-vessels Choroid coat is vascular.

* Vertical section A of the cornea.—B. Basement layer of cornea, with D, the conjunctival epithelium on it. C. Oblique fibres from it to the layers of the cornea. E. Basement lamina, with F, epithelium on it of the membrane of Demours. G. Surface view of the epithelium of the membrane of Demours.

and pigment cells: the muscles in the interior of the ball are connected with it.

Components. It is constructed of three parts: a posterior (choroid) corresponding with the sclerotic; an anterior (iris) opposite the cornea; and an intermediate ring (ciliary muscle) on a level with the union of the sclerotic and cornea.

Dissection to see the choroid portion. *Dissection.* Supposing the cornea of an eye cut through circularly, as before directed (p. 723), it will be necessary to take away the sclerotic to lay bare the choroid coat. With the point of the scalpel, or with a shut scissors, detach the fore part of the sclerotic from the front of the choroid by breaking through a soft whitish structure uniting them. Then, the eye being put into water, the outer coat is to be removed by cutting it away piece-meal with a scissors; in taking it off the slender vessels and nerves beneath are to be preserved. The white ring around the eye in front, which comes into view during the dissection, is the ciliary muscle.

To show the ciliary processes For the purpose of obtaining an anterior view of the ciliary processes, which are connected with the anterior termination of the choroid coat, let the cornea be removed as before on another eyeball. Detach next the fore part of the sclerotic from the choroid; and after two or three cuts have been made in it towards the optic nerve, the resulting flaps may be pinned out, so as to support the eye in an upright position. On removing with care the iris, taking it away from the centre towards the circumference, the ciliary processes beneath will be displayed. A posterior view of the processes may be prepared on another ball by cutting through it circularly with a scissors, about one-third of an inch behind the cornea, so that the anterior can be removed from the posterior half; on taking away the portion of the vitreous mass adherent to the anterior part of the ball, and wiping off the pigment from the back of the iris, the small processes will be made manifest. By means of this last dissection the interior of the choroid coat may be seen.

by an anterior and a posterior view.

To make a vertical section. If a vertical section is made of another eyeball, it will show the ciliary processes in their natural position, and will demonstrate the relative situation of all the parts. This section, which is made with difficulty, should be attempted in water with a sharp large knife, and on a surface of wax or wood, after the cornea and sclerotic have been cut with a scissors. When the eye has been divided, the halves should remain in water.

Form and extent: The CHOROID COAT (fig. 225, *b*) is a thin membrane of a dark colour, and extends from the optic nerve to the fore part of the eyeball.

anterior termination, When viewed on the eye in which the ciliary muscle is entire, it appears to terminate there; but it may be seen in the other dissections to bend inwards behind that muscle, and to end in a series of projections (ciliary processes) at the back of the iris.

This covering is rather thicker and stronger behind than in front. It is supported at the bottom of the eyeball by its close connection

opening. to the sclerotic coat, and in front by the ciliary muscle. Posteriorly it is pierced by a round aperture for the passage of the optic nerve; and anteriorly it is united with the iris.

The outer surface (fig. 229) is flocculent, and is covered by the remnants of a thin membranous layer (membrana fusca, supra-choroidea) between it and the sclerotic coat: on it may be seen small veins arranged in arches, and the ciliary arteries and nerves. The inner surface is smooth, and touches the thin dark pigmentary layer of the retina (fig. 225). Outer surface rough; inner smooth.

The *ciliary processes* (fig. 227, *b*) are solid projections on the inner surface of the choroidal coat, and are arranged in a circle. About 85 in number, they lie side by side, and consist of larger and smaller eminences; at their inner extremity they are united by transverse ridges. Ciliary processes, position, two kinds.

About $\frac{1}{10}$th of an inch in length, they increase in depth internally and projecting around the lens, bound circumferentially by their free Connections with parts around.

Fig. 227.*

Fig. 228.†

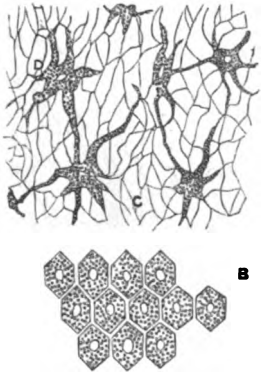

ends the space (fig. 225, *i*, posterior chamber) behind the iris. In front they correspond with the back of the iris towards their inner end, but are separated from it by pigment; and behind they are closely connected with the membrane (*t* suspensory ligament) on the front of the vitreous body, and fit into hollows between eminences on the anterior surface of that membrane.

Structure. The choroid coat and its ciliary processes are formed principally of bloodvessels. Ramified pigment cells make up most of the rest of the coat. Structure of choroid.

The *stroma* or web of the choroid is formed by the outrunners of special pigment cells (fig. 228, C) which unite together, and construct, with fine areolar tissue, a fibrous network. Its meshes are finer towards the inner than the outer surface of the choroid. On Its stroma.

* Inner view of the front of the choroid coat with its ciliary processes, and the back of the iris. *a*. Anterior piece of the choroid coat. *b*. Ciliary processes. *c*. Iris. *d*. Sphincter of the pupil. *e*. Bundles of fibres of the dilator of the pupil.

† Pigment cells of the eyeball (Kölliker).—A. Ramified pigment cells of the choroid coat. B. Front view of the hexagonal cells of the pigmentary membrane.

the exterior and interior of the fibrous web the vessels ramify, with the following difference in their arrangement.

Blood-vessels, with large meshes and pigment cells externally: capillaries internally.

At the outer part (fig. 229) the larger branches of both arteries and veins are situate; and the veins (*h*) form curves (*vasa vorticosa*) as they end in four or five chief efferent trunks. In the interspaces of the vessels are the ramified pigment cells (fig. 228, A), which contain a nucleus and molecular grains of dark brown colouring matter. At the interior of the fibrous web the vessels form a network of capillaries without pigment cells, and with meshes smaller than elsewhere, whose interstices are rather less towards the back than the front of the eyeball: this part of the choroidal coat is described sometimes as a separate layer (*tunica Ruyschiana*).

Structure of ciliary processes.

In the ciliary processes there is a similar texture of ramified bloodvessels, though with larger capillary meshes than in the

Fig. 229.*

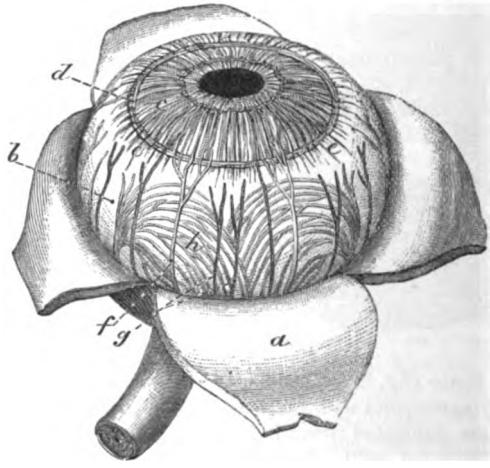

choroid; and towards the free ends the intermixed pigment cells lose their colouring matter.

Ciliary muscle.

CILIARY MUSCLE (fig. 229). In the eye from which the sclerotic coat has been removed, the white band of the ciliary muscle (*e*) (*annulus albidus*), may be seen in its natural position outside the front of the choroid coat.

It consists of unstriated fibres, and forms a grayish layer, about $\frac{1}{10}$th of an inch wide, on the surface of the choroid coat (fig. 229, *e*); there are two sets of fibres in it, radiating and circular:—

Radiating and

The *radiating* or superficial, *arise* in front from the sclerotic coat (fig. 225, *a*), and the fibres of the posterior elastic layer of the

* View of the front of the choroidal coat and iris—external surface (Zinn). —*a*. Sclerotic, cut, and reflected. *b*. Choroid coat. *c*. Iris. *d*. Circular. *e*. Radiating fibres of ciliary muscle. *f*. Ciliary nerves, and *g*. ciliary arteries between the two outer coats. *h*. Veins of the choroid coat.

cornea; its fibres are directed backwards, and are *inserted* into the choroid coat opposite to, and rather behind the ciliary processes. The nerves to the iris pierce it.

The *circular fibres* (ciliary ligament, fig. 229, *d*) are internal to the radiating, and form a ring about $\frac{1}{40}$th of an inch wide around the edge of the iris: they are not attached to the sclerotic or the cornea. circular fibres.

Use. The radiating fibres of the muscle draw forwards the fore part of the choroid coat, and the ciliary processes, and thereby relax the suspensory ligament of the lens. The circular fibres are said to compress the outer part of the lens. Action.

The IRIS (fig. 229, *c*) is a vascular and muscular structure, about half an inch in diameter, whose vessels are continuous with those of the choroidal coat. Its position and connections may be observed in the different dissections that have been prepared. Iris is vascular and muscular.

Placed within the ring of the ciliary muscle, it is suspended in front of the lens (fig. 225, *f*), and is pierced by an aperture for the transmission of the light. It is circular in form, is variously coloured in different persons, and is immersed in the aqueous humour. By its circumference, it is connected with the choroid coat and the posterior elastic layer of the cornea. The anterior surface is free in the aqueous humour, and is marked by lines converging towards the pupil. The posterior surface is covered with a thick layer of pigment (fig. 225), to which the term *uvea* has been applied. Situation. Form. Attachment. Anterior surface, posterior.

The aperture in it (fig. 229) is the *pupil* of the eye; this is slightly internal to the centre, and is nearly circular in form, but its size is constantly varying (from $\frac{1}{25}$th to $\frac{1}{5}$ of an inch) by the contraction of the muscular fibres, according to the degree of light acting on the retina. The pupil.

Membrane of the pupil. In the fetus the aperture of the pupil is closed by a vascular transparent membrane, which is attached to the edge of the iris, and divides into two distinct chambers the space in which the iris is suspended. The vessels in it are continuous behind with those of the iris and the case of the lens. About the eighth month the vessels become impervious, and at the time of birth only fragments of the structure remain. Membrane of the pupil in the fetus. Situation; time of disappearance.

Structure (fig. 227). The stroma of the iris is composed of fibres of areolar tissue, arranged circularly at the circumference; and as radiating bundles passing like rays towards the pupil. In it are involuntary muscular fibres, both circular and radiating, together with pigment cells. Vessels and nerves ramify through the tissue. Component structures.

Muscular fibres. The *sphincter of the pupil* (fig. 227, *d*) is a narrow band about $\frac{1}{30}$th of an inch wide, which is close to the pupil, on the posterior aspect of the iris. The *dilator of the pupil* (*e*) is said to begin at the outer border of the iris, and to consist of bundles of fibres which join one another, and end internally in the sphincter. Sphincter and dilator of pupil.

Action. Enlargement of the pupil is effected by shortening of the radiating fibres; and diminution, by contraction of the circular ring. The movements of the iris are involuntary and regulate the admission of light into the ball. How they act.

Position and form of pigment cells.

The *pigment cells* are spread out in the stroma, and are disposed also on both surfaces. In the stroma they are ramified and irregular, as in the choroid (fig. 228, A), and may contain yellow, brown, or very dark pigment. On the front they are ovalish or rounded, but still ramified; and behind, where there is a thick layer (uvea), the cells are round without outrunners, and are filled with granules. The colour of the iris is dependent upon the tint, and the position of the pigment.

Pigment gives colour.

Arteries are looped.

The *arteries* of the iris (fig. 230, B) have a looped arrangement: they are derived chiefly from the long and the anterior ciliary branches (*d*, p. 46), but some come from the vessels of the ciliary processes. On arriving at the ciliary muscle the long ciliary arteries form a circle (*e*) around the margin of the iris; from this loop other anastomotic branches are directed towards the pupil, near which they join in a second arterial circle (*f*). From the last circle capillaries run to the pupil, and end in veins.

Fig. 230.*

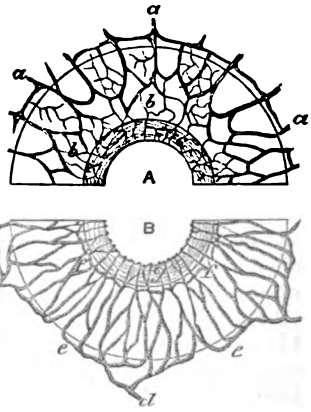

Veins.

The *veins* resemble the arteries in their arrangement in the iris, and terminate in the veins of the choroidal-coat.

Nerves of the iris.

The *nerves* of the iris (fig. 230, *a*) divide into branches which communicate, and extend towards the pupil; they are without dark outline, and their ending is not known.

Arteries of the eyeball are

CILIARY VESSELS AND NERVES (fig. 229). The ciliary arteries are offsets of the ophthalmic (p. 46), and supply the choroid, the ciliary processes, and the iris. They are classed into posterior and anterior, and two of the first set are named long ciliary; but they will not be seen without a special injection of the vessels of the eye.

posterior ciliary;

The *posterior ciliary* branches (*g*) pierce the sclerotic coat around and close to the optic nerve, and running forwards on the choroid, enter its substance at different points.

two of them named long ciliary.

Two of this set (long ciliary) are directed forwards, one on each side of the eyeball, and form a circle around the iris in the ciliary muscle, as before explained. In the ball the outer one lies rather above, and the inner, rather below the middle.

Anterior ciliary.

The *anterior ciliary* arteries, five or six in number, are smaller than the posterior, and arise at the front of the orbit from muscular

* Distribution of the nerves and vessels of the iris. A. Half of the iris representing the nerves. *a*. Nerves entering the membrane, and uniting in a plexus, *b*, within it (Kölliker). B. Half of the iris with a plan of the vessels. *d*. Ciliary arteries. *e*. Arch of vessels at the outer edge of the iris. *f*. Inner circle of vessels in the iris. *g*. Sphincter of the iris.

branches (p. 46) ; they pierce the sclerotic coat about a line behind the cornea, supply the ciliary processes, and join the circle of the long ciliary vessels. In inflammation of the iris these vessels are enlarged, and offsets of them form a ring round the cornea.

Posterior ciliary veins;

The *posterior ciliary veins* (fig. 229) are commonly four in number, and the branches entering these trunks form arches (*h*, vasa vorticosa) on the surface of the choroid coat : they perforate the sclerotic layer at separate spots, midway between the cornea and the optic nerve, and end in the ophthalmic vein.

anterior ciliary veins.

Anterior ciliary veins begin in a plexus within the ciliary muscle, and accompany the arteries through the sclerotic to end in the ophthalmic (p. 46) : they communicate with the venous space of the sinus circularis iridis (p. 724).

Ciliary nerves

The *ciliary nerves* (fig. 229, *f*) are derived from the lenticular ganglion, and the nasal nerve (p. 45). Entering the back of the eyeball with the arteries, they are continued with the vessels between the sclerotic and choroid, nearly as far as the ciliary muscle : at this spot the nerves send offsets to the cornea, and piercing the fibres of the ciliary muscle, enter the iris, but their manner of ending is unknown. Offsets from the nerves supply the ciliary muscle and the choroid.

end in iris and ciliary muscle.

Space containing aqueous humour;

Chamber of the Aqueous Humour (fig. 225). The space between the cornea in front and the lens behind, in which the iris is suspended, contains a clear fluid named the aqueous humour. In the fetus before the seventh month this interval is separated into two by the iris and the pupillary membrane, but in the adult it is only partly divided, for the two communicate through the pupil. The boundaries of the two chambers may be seen in the eye on which a vertical section has been made.

is partly divided into two by the iris.

Anterior part.

The anterior chamber is the larger of the two ; it is limited in front by the cornea, and behind by the iris.

Posterior; its boundaries.

The posterior chamber (*i*) is a narrow interval behind the iris at the circumference, which is bounded in front by the iris ; behind by the lens capsule, and by a piece of the membrane (suspensory ligament of the lens) on the front of the vitreous humour ; and at the circumference by the ciliary processes.

Aqueous humour.

The *aqueous humour* is quite transparent, and consists nearly of pure water. A small quantity of chloride of sodium, with some extractive matter, is in solution in it.

Retina continuous with optic nerve.

The Retina (fig. 225, *c*). This layer (tunica nervea) is in part continuous with the optic nerve, and is the most delicate of all the coats of the eyeball. On it the image of objects is received in the bottom of the eye.

Dissection to see the retina.

Dissection. The retina can be satisfactorily examined only on an eye which is obtained within forty-eight hours after death. To bring it into view on the eyeball in which the choroid coat was dissected, the choroidal covering must be torn away carefully with two pair of forceps, whilst the eye is immersed in fluid.

Situation in eyeball.

The *retina* is the most internal of the three concentric strata in the globe of the eye, and is situate between the choroid coat and

Form and extent.

the transparent mass (vitreous) in the interior. It is moulded upon, and supported by the vitreous body: and its form is that of a segment of a sphere, with a large aperture in front. Beginning behind at the optic nerve (fig. 225, *c*), the thin layer extends forwards to the ciliary processes (their outer extremities), where it ends in a wavy border—the *ora serrata*.

Cells prolonged in front.

Where the retina ceases in front, a thin gray layer (*ciliary part* of the retina) composed of elongated nucleated cells, which are not nerve elements, is continued on as far as the tips of the ciliary processes (fig. 233, *j*) on which it ends.

Colour

The retina is of a pinkish gray colour, and is semitransparent when fresh, so that an image can be seen on it when the two external coats of the eye have been removed; but it soon loses this translucency, and is moreover rendered opaque by the action of water and other substances. Its thickness is greater at the posterior than the anterior part of the eyeball, being $\frac{1}{50}$th of an inch in the former, and $\frac{1}{100}$th in the latter situation.

transparency and thickness.

Outer surface is flocculent.

On the inner surface are seen

On the outer surface of the dissected retina are some fine fragments of a structure (Jacob's membrane) to be noticed presently, which float in the fluid in which the preparation may be placed. The inner surface is smooth: it is covered with folds in a preparation of an eye cut in two, but these are accidental, in consequence of the membrane having lost its proper support. At the spot where the optic nerve expands (porus opticus) is the central artery of the retina (fig. 231).

Fig. 231.*

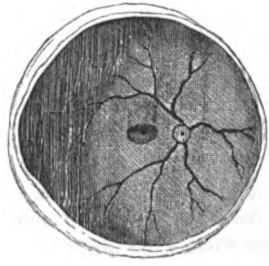

porus opticus,

yellow spot.

fovea centralis,

In the interior of the human eye, in the axis of the ball, is a slightly elliptical yellow part (fig. 231, $\frac{1}{12}$th of an inch in diameter, which is named the *yellow spot* (limbus luteus of Sömmerring). Almost in the centre of that spot is a minute hollow, the *fovea centralis*, which appears black in consequence of the thinness of the wall allowing the dark pigment outside to be seen.

Layers in the retina

Structure (fig. 232). In the retina are layers or strata with blood-vessels: viz., an inner (3), composed of nerve elements; an outer (1, Jacob's membrane), formed of peculiar bodies; an intermediate or granular layer (2); and outside all is a pigmentary stratum. Passing through the layers of the retina except Jacob's and the pigmentary, are minute threads—fibres of Müller.

One of nerve substance has two strata;

The *layer of nerve substance* (3) is made up of nerve fibres, and of a molecular matrix containing different-sized nerve cells; these constituents have the following arrangement:—

The tubules of the optic nerve (*h*), having become solid in texture

* Objects on the inner surface of the retina. In the centre of the ball is the yellow limbus luteus, here represented by shading: and in its middle the dark spot. To the inner side is the nerve, with its accompanying artery (Sömmerring).

and gray in colour from the absence of the white substance of Schwann, radiate in bundles from the end of the optic trunk, and communicate together to construct a thin web at the inner aspect of the nervous layer; this delicate network with lengthened meshes diminishes in strength as it is followed forwards.

an inner of altered nerve fibres;

Outside the nerve fibres is a stratum of molecular material (*f*), with large pale pyriform and roundish nucleated nerve cells (*g*) with offsets: this layer begins at the entrance of the optic nerve, and becomes thinner as it extends forwards. Around the optic nerve the cells are arranged in a layer one deep, but over the yellow spot they are about six or eight deep; near the ora serrata they are scattered in clusters. An offset from each cell is supposed to join internally the nerve fibres; and other offsets are prolonged externally into the molecular material (*f*) and seem lost in it.

and an outer of molecules and nerve cells.

Fig. 232.*

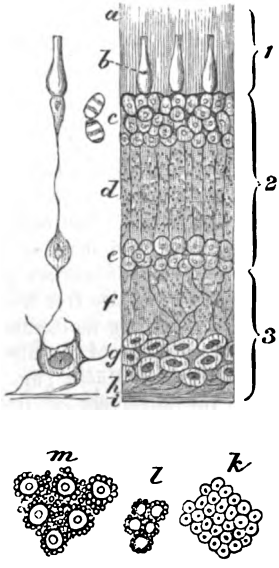

Outer layer has special parts.

Rods,

with fibres.

The *outer* or *columnar stratum* (1) (Jacob's membrane) consists of two different elements—rods and cones, which are arranged with their ends inwards and outwards.

The *rods* (*a*) are elongated solid and grooved particles, which are pointed at the inner end, and are more numerous than the other elements; from their inner ends fine threads (rod-fibres) are prolonged through the outer set of granules (*c*), and are there connected with elliptical transversely striated bodies. The *cones* (*b*) are shaped like a flask with a long neck, and have the larger end turned inwards: they do not project so far out as the rods. When viewed on the outer surface, they form large isolated

Cones, form,

* Magnified vertical section of the retina (altered from Kölliker)—1. Columnar layer with rods, *a*. and cones, *b*. 2. Granular layer with outer, *c*, and inner granules, *e*, and intermediate non-granular part, *d*. 3. Nervous layer with *g*, nerve cells, and *h*, nerve fibres: outside the cells is a finely granular part, *f*, and inside the fibres a limiting layer, *i*, formed by fibres of Müller.

On the left of the vertical section is an ideal plan of the connection of the several parts. Thus the nerve cell, *g*, unites internally with nerve fibres, and externally with the inner granular layer; and the inner granular layer is further joined by a thread (fibre of Müller) to the outer granular layer.

k. Microscopic appearance of the outer surface of the retina over the yellow spot, where there are only cones. *l*. Appearance of the retina near the yellow spot—a single circle of rods surrounding each cone; *m*, appearance of the middle of the retina, a large number of the rods surrounding each cone. In all three figures the larger rings represent the cones, and the smaller ones the rods seen endwise.

and ending of fibres. swellings (*m*) amongst the ends of the rods, and at a deeper level. By their inner ends they are united with a pear-shaped cell (fig. 232) in the outer part of the granular layer; and fibres from them are said to reach as far as the molecular material (*d*) between the two sets of granules.

Characters. In the fresh state both are soft, clear, and homogeneous, with a glistening appearance, but these characters are soon destroyed by water and other fluids: their structure is not ascertained.

Granular layer. The *granular* layer ([2]) consists of innumerable rounded and ovalish bodies with nuclei, which are collected into two sets (*c* and *e*), with an intervening fine molecular material (*d*).

Inner set of cells: In the inner set (*e*) there are several kinds of cells, whose nature is unknown. Two sets, which are oval and nucleated, are said to have this arrangement:—One is connected with the fibres of Müller; and the other has a fibre at each end, like a bipolar ganglion-cell, which is continued outwards and inwards into the molecular material (*d* and *f*).

outer set. In the outer set (*c*) two kinds of nucleated cells are to be recognized, which are connected with the fibres from the rods and cones in Jacob's layer. The cells of the rod-fibres, the most numerous, are elliptical, and marked by cross striæ (Henle, fig. 232). The cells of the cone-fibres are pyriform in shape, with the base turned to the cone, but are free from cross stripes.

Molecular material. The intervening molecular portion (*d*) has a striated appearance, from the passage of the fibres of Müller through it.

Fibres of Müller. The *fibres of Müller* (fig. 232) are extremely fine threads, which pierce the substance of the retina, supporting and uniting the several layers, as with a framework of areolar tissue: they reach

Extent. from Jacob's layer to the inner surface.

Connections. As they pass through the granular layer they are connected with very fine threads amongst both sets of granules (*c* and *e*); and in the inner set (*e*) each possesses an oval nucleated cell.

Inner ending. At the inner surface of the retina they are dilated and joined to each other, so as to construct a bounding stratum (*i*, *membrana limitans interna*); and at the outer part they are united in another boundary line at the bases of the cones (*membrana limitans externa*).

Structure of yellow spot. *Structure of the yellow spot.* The strata of the retina undergo modifications in the yellow spot, the chief of which are the following:—externally, the rods of Jacob's layer ([1]) are absent, and the cones become less bulged and longer towards the centre. Internally, the nerve cells (*g*) of the layer ([3]) are six to eight deep, but the nerve fibres (*h*) gradually cease at the edge of the central fovea. The intermediate strata thin gradually towards the fovea centralis, where they are so blended as to render difficult their identification.

Colour. The yellow colour is due to pigment diffused through the substance, except through Jacob's membrane and the outer set of cells (*c*) of the granular layer. Water removes it easily.

Vessels. Capillary vessels occupy the yellow spot, whilst the larger branches pass around on each side.

The *pigmentary layer* (fig. 225) covers the outer surface of the retina, and is connected thereto by fine processes.* It consists of a single stratum of six-sided nucleated cells, with granular contents (fig. 228, B) which are applied to each other by the edges. Each possesses a nucleus towards the outer surface, and much pigment towards the inner. From the inner surface of the cells project very fine threads, which penetrate between the rods and cones of Jacob's layer. The pigmentary layer is constituted thus as far as the ora serrata of the retina ; but in front of that line, viz., on the ciliary portion of the retina, the cells are rounded and full of pigment, and are continuous with the pigment of the ciliary processes and back of the iris.

Pigmentary layer; how formed; characters of cells; extent.

Vessels of the retina. The central artery of the retina, accompanied by its vein, enters the eyeball through the optic nerve (p. 46). Inside the retina the vessel divides into four or five branches ; these pierce the stratum of fibres (fig. 232, *h*), and end in a network of capillaries amongst the ganglion cells (*g*), and in the molecular material (*f*) outside them. In the yellow spot only capillaries exist.

Vessels of retina; at yellow spot.

In the fetus a branch of the artery passes through the centre of the vitreous mass to supply the lens capsule.

Branch in fetus.

VITREOUS BODY. A transparent mass fills the greater part of the space within the coats of the eyeball (fig. 225, *h*), which has been named vitreous body from its resemblance to glass ; it consists of a clear aqueous fluid, contained in a translucent membrane, and has the consistence of soft jelly.

Vitreous body.

Dissection. The vitreous body may be seen on the eye on which the retina was dissected, by taking away the retina, the iris, and the ciliary muscle and processes.

To obtain a view of it,

To obtain a view of its anterior part, with the lens in situation, an eyeball should be fixed upright ; the sclerotic and choroid coats are to be cut through about a quarter of an inch behind the cornea ; and on removing carefully the cornea, ciliary muscle and processes with the iris, the vitreous body will be apparent.

and of its front.

The *vitreous body* (fig. 225, *h*) is globular in form, and fills four-fifths of the ball, supporting the retina. In front it is slightly hollowed, and receives the lens with its capsule (*g*), to which it is closely united. The *fluid* of the vitreous body has nearly the same composition as the aqueous humour with some salts and albumen. Enveloping the whole is a thin membrane named hyaloid.

Part of the globe filled by it. Composition.

The *hyaloid membrane* (*n*) is the fine transparent covering of the vitreous body. It passes continuously over the surface ; and in the fetus it is connected with fibres which penetrate the mass. On the inner aspect are a few delicate nuclei.

Hyaloid membrane. Connections: in front, and behind.

At the fore part it is joined by the membrane (*t*) supporting the lens ; and it ends by uniting with the back of the lens capsule.

* In the dissection of the retina this pigmentary layer is removed with the choroid through the rupture of the uniting processes ; and it has therefore been commonly described as a part of the choroid coat.

At the bottom of the ball the membrane is closely connected with the retina.

Structure. *Structure of the vitreous mass.* From the slow escape of the fluid after puncture of the hyaloid membrane it has been supposed that Fibrous, there are membranous partitions, dividing the vitreous mass into with a central compartments which communicate with each other. In the centre canal. of the vitreous body is a fibrous canal, which reaches to the back of the lens, and transmits a branch from the central artery of the retina to the lens capsule in the fetus.

How nourished. The vitreous mass and the hyaloid membrane are extra-vascular, and receive their nutritive material from the vessels of the ciliary processes and retina.

Suspensory ligament, extent, *Suspensory ligament of the lens* (Zonule of Zinn). This is a transparent membranous structure (fig. 233, *t*), placed around the lens capsule, which joins externally the hyaloid membrane opposite the

Fig. 233.*

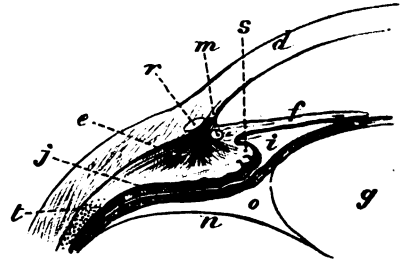

anterior termination (ora serrata) of the retina. After the ciliary processes of the choroid coat are detached from it, dark lines of pigment cover the surface ; and when these are washed away, plaits (*ciliary processes*) come into view, which are less prominent and longer than the processes of the choroid coat, and do not quite reach the lens capsule internally. The two sets of prominences are dovetailed together,—the projections of one being received into hollows between the other. In this membrane are stiff longitudinal and elastic fibres. The tenseness or laxness is influenced by the state of the ciliary muscle, for during its contraction the membrane is rendered lax by the drawing forwards of the ciliary processes.

is marked by folds called ciliary processes.

Condition how altered.

Canal of Petit: situation: anterior part saccu-lated. *Canal of Petit.* Around the margin of the lens capsule is a small canal (fig. 233, *o*) about one-tenth of an inch across, which is situate between the suspensory ligament and the front of the hyaloid membrane. When the canal has been opened, and filled with air by means of a blowpipe, it is sacculated at regular intervals, like the

* Enlarged representation of the parts of the eyeball on one side opposite the lens: the letters refer to the same parts as in the woodcut, 255. *d.* Cornea. *e.* Ciliary muscle. *f.* Iris. *g.* Lens. *i.* Posterior chamber. *j.* Ciliary part of the retina. *m.* Ciliary ligament. *n.* Hyaloid membrane. *o.* Canal of Petit. *r.* Sinus circularis iridis. *s.* Ciliary process. *t.* Suspensory ligament of the lens.

large intestine, by the inflation of the plaits of the anterior boundary. The margin of the capsule of the lens projects into the space.

Lens of the eyeball.

LENS AND ITS CAPSULE. The lens is situate behind the pupil of the eye (fig. 225, *g*), and brings to a focus on the retina the rays of light entering through that aperture.

Capsule of the lens, situation and connections.

The *capsule* is a firm and very elastic transparent case, which is permeable to fluid, and closely surrounds the lens : it is seated in a hollow on the front of the vitreous body. The anterior surface projects towards the pupil ; whilst the posterior is received on the vitreous mass, to which it is inseparably united. The circumference of the case corresponds with the canal of Petit (*o*).

Its anterior part;

Its anterior surface (fig. 225) is free, and touches the iris (*f*), but is separated from it by a slight space at the outer edge (posterior chamber, *i*) ; it gives attachment towards the circumference to the suspensory ligament (*t*).

very thick;

The fore part of the capsule is four or five times thicker than the posterior, as far outwards as the attachment of the suspensory ligament, and supports itself after the removal of the lens ; it is firm and quite transparent, and remains clear for some time when immersed in spirit, acids, and boiling water, like the elastic layers of the cornea. The posterior part of the capsule is thin and membranous, and decreases in thickness towards the centre : it is joined by the hyaloid membrane (*n*) of the vitreous body.

is firm and transparent.

Posterior thin and fibrous.

Vessels to it.

In the adult human eye the capsule of the lens is not provided with bloodvessels ; but in the fetus a branch of the central artery of the retina supplies it (p. 735).

Open capsule of lens.

Dissection. The lens will be obtained by cutting across the thin membranous capsule in which it is inclosed.

Surfaces are curved unequally;

The *lens* is a solid and transparent doubly convex body ; but the curves are unequal on the two surfaces (fig. 225, *g*), the posterior being greater than the anterior. Its margin is somewhat rounded ; and the measurement from side to side is one third of an inch, but from before back about one fourth of an inch. The density increases from the circumference to the centre ; for whilst the superficial layers may be rubbed off with the finger, the deeper portion is firm, and is named the *nucleus*.

dimensions;

density.

Lines on the surfaces.

On each surface are three lines or stellæ diverging from the centre, and reaching towards the margin ; they are the edges of planes or septa, and are so situate that those on one side are intermediate in position to those on the other. In the human eye they are not distinctly seen, because they bifurcate repeatedly as they extend outwards.

A layer of cells joins it to the capsule.

Covering the anterior surface of the lens, and connecting it with the capsule, is a layer of very transparent nucleated polygonal cells, which can be recognised only in a fresh eye : these become elongated towards the circumference of the lens, and seem to pass into the superficial lens-fibres.

Lens is laminar.

Structure. After the lens has been hardened by spirit or boiling, it may be demonstrated to consist of a series of layers (fig. 234) arranged one within another, like those in an onion. Under the

microscope each layer may be seen to be constructed of minute parallel fibres. It consists mostly of albumen, and no bloodvessels are found in its texture.

Form of the laminæ.

The *laminæ* of each surface have their apices in the centre, where the septa meet; they may be detached from one another at that spot, and may be turned outwards towards the equator of the lens.

Fibres

The constituent *fibres* of the laminæ are about $\frac{1}{6000}$th of an inch in diameter, solid, and flattened at the margin of the lens; and the deeper fibres are narrowed and less distinct. In the superficial softer fibres are contained granular nuclei (fig. 235, *a*).

Fig. 235.†

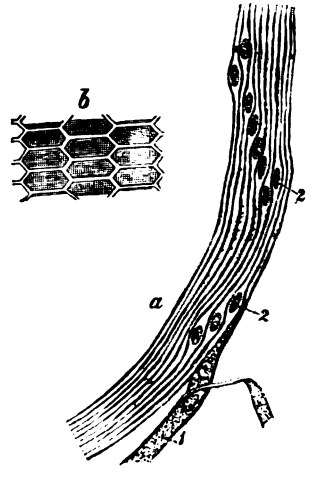

are wavy at the edge, and six-sided,

The edges are slightly wavy; and each fibre touches six others (fig. 235, *b*), viz. two on each side, with one above, and another below: contiguous fibres are

Fig. 234.*

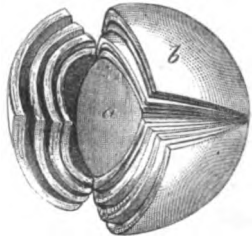

dovetailed together, and this interlocking is best seen in the lens of the codfish.

and attached to the septa by their ends.

The ends are soft and not well defined, and are connected with the partitions on the opposite surfaces of the lens in this way:—those attached at the union of two septa on the one aspect, are fixed to the extremity of a septum on the other aspect: and the fibres passing between two septa are nearer to the pole at one end, and farther from it at the other, while the middle ones are at the same distance from the ends of the septa on both aspects.

Change in form

Changes in the lens with age. The form of the lens is nearly spherical in the fetus; but its convexity decreases with age, particularly on the anterior aspect, until it becomes flattened in the adult.

colour, and consistence of lens with age.

In the fetus it is soft, is reddish in colour, and is not quite transparent; in mature age it is firm and clear; and in old age it becomes flatter on both surfaces, denser, and of a yellowish colour.

* A representation of the laminæ in a hardened lens. *a*. The nucleus. *b*. Superficial laminæ.

† Views of the lens fibres—after Henle.—*a*. Surface fibres with their nuclei. in the equatorial region of the lens. *b*. Transverse section of the fibres of the surface of the lens, showing their union with others.

CHAPTER XI.

DISSECTION OF THE EAR.

THE organ of hearing is made up of complex bodies, which are lodged in, and attached to the surface of the temporal bone. Constituents.

The fundamental structure, as in the eyeball, is an expansion of a special nerve over a membrane containing fluid. This delicate apparatus is enclosed in bone for its protection; and it is surrounded by certain accessory structures which convey to it the vibrations produced by the sonorous undulations of the air. Outline of organ of hearing.

The auditory apparatus may be arranged into the parts outside, and those within the substance of the temporal bone. Arrangement into two sets.

In the EXTERNAL SET which may be first examined, are included the pinna or auricle, and the auditory canal: the former has been noticed at p. 33, and the latter is described below. Outer set.

The AUDITORY CANAL (fig. 236) (*meatus auditorius externus*) is the passage which leads from the pinna to the cavity (tympanum) in the temporal bone, and transmits inwards sonorous undulations of the air. Auditory canal.

Dissection. To obtain a view of this canal, a recent temporal bone is to be taken, to which the cartilaginous pinna remains attached. After the removal of the soft parts, the squamous piece of the bone in front of the Glaserian fissure is to be sawn off; and the front of the meatus, except a ring at the inner end which gives support to the thin membrana tympani, is to be cut away with a bone forceps. How to obtain a view of it.

The *canal* (fig. 236) is about one inch and a quarter in length, and is formed partly by bone, and partly by cartilage. It is directed forwards somewhat obliquely. In shape it is rather flattened from before backwards; and it is narrowest in the osseous portion. The outer extremity is continuous with a hollow (concha) of the external ear, and the inner is closed by the membrana tympani. Length, direction, size and shape.

The *cartilaginous* part (*a*) is largest. It is about half an inch in length, and is formed chiefly by the pinna of the outer ear which is attached to the margin of the meatus; but at the upper and posterior aspect the cartilage is deficient, and the tube is closed by fibrous tissue. One or two fissures (fissures of Santorini) cross the cartilage. Cartilaginous part is deficient above.

The *osseous* piece (*b*) is about three quarters of an inch long in the adult, and is constricted sometimes about the middle. Its outer Osseous part;

outer end, extremity is dilated, and the posterior edge projects farther than the anterior; the greater portion of the margin is rough, and gives attachment to the cartilage of the pinna. The inner end is smaller, and is marked in the dry bone by a groove for the insertion of the membrane of the tympanum; it is so sloped that the anterior wall juts beyond the posterior by about two lines.

inner end.

Condition in the fetus. In the fetus the osseous part of the meatus is absent. After birth it grows out of the osseous ring (tympanic bone) which supports the membrana tympani.

Lining membrane of the skin. *Lining of the meatus.* A prolongation of the integument lines the auditory passage, and is united more closely to the osseous than

Fig. 236.*

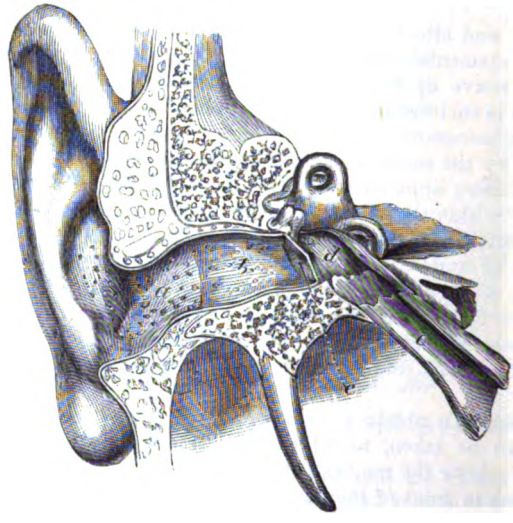

the cartilaginous portion; it is continued over the membrane of the tympanum in the form of a thin pellicle. At the entrance of the meatus are a few hairs. In the subcutaneous tissue over the cartilage of the meatus lie some ceruminous glands of a yellow-brown colour, resembling in form and arrangement the sweat glands of the skin; these secrete the ear wax, and open on the surface by separate orifices: they are absent in the osseous part, and are most abundant in that small portion of the tube which is formed by fibrous tissue.

Ceruminous glands.

Vessels. *Vessels and nerves.* The meatus receives its *arteries* from the posterior auricular, the internal maxillary, and the temporal branch of the external carotid (p. 80). Its *nerves* are derived from the auriculo-temporal branch of the fifth nerve, and enter the auditory passage between the bone and the cartilage (p. 91).

Nerves.

* Vertical section of the meatus auditorius and tympanum (Scarpa). *a.* Cartilaginous part of the meatus. *b.* Osseous portion. *c.* Membrana tympani. *d.* Cavity of the tympanum. *e.* Eustachian tube.

INNER PARTS OF THE EAR. The internal constituents of the organ of hearing are enclosed within the temporal bone, and consist of two large spaces,—tympanum and labyrinth, with their accessory bodies. Internal set of auditory parts.

The TYMPANUM, or drum of the ear (fig. 236, *d*), is a hollow interposed between the meatus auditorius and the labyrinth. It communicates with the pharynx by a tube (*e* Eustachian), through which the air has access; and it is traversed by a chain of small bones, with which special muscles and ligaments are connected. Minute vessels and nerves are contained in the space. Tympanum.

Dissection. The tympanic cavity should be examined in both a dried and a recent bone.

On the dry temporal bone, after removing most of the squamous portion by means of a vertical cut of the saw through the root of the zygoma and the Glaserian fissure, the tympanum will be brought into view by cutting away with the bone forceps some of the upper surface of the petrous portion, and the anterior part of the meatus auditorius. Open it in the dry bone,

In the recent bone prepare the dissection as above, but without doing injury to the membrana tympani, the chorda tympani nerve, and the chain of bones with its muscles. and in the recent bone.

Form. The cavity of the tympanum has the form of a slice of a small cork, about a quarter of an inch thick, the outer and inner boundaries being flattened and the circumference circular. Its size is greater across the space, than from without inwards; in the former direction it measures about half an inch, but in the latter not more than a quarter of an inch. Form and dimensions.

The *inner boundary* (fig. 237) is of greater extent than the outer, and on it the following objects are to be noticed. Occupying nearly the whole surface is the large projection of the *promontory* (*a*); this is pointed posteriorly, and is marked by two or three minute grooves (*d*) which lodge the nerves in the anastomosis of Jacobson. Above and below the narrowed end of the promontory is a large aperture; both lead into the labyrinth. Inner wall is marked by promontory and its grooves;

The upper opening (*b*) semicircular in shape, with the convexity placed upwards, is named *fenestra ovalis:* into it the inner bone (stapes) of the osseous chain is fixed. The lower aperture (*c*),—*fenestra rotunda*, is rather triangular in shape, and leads into the cochlea; it is situate within a hollow, which is somewhat semi-elliptical in form. In the recent state it is closed by a thin membrane, the *secondary membrane* of the tympanum. fenestra ovalis, and fenestra rotunda.

The *outer boundary* of the cavity is formed by the membrana tympani (fig. 236, *c*), and the surrounding bone. Above and in front of the membrane, is the *Glaserian* or glenoid fissure, which is occupied in the fresh condition by the long process of one of the small bones (malleus); by a small muscle, the laxator tympani; and by tympanic vessels. Crossing the membrane towards the upper part is the chorda tympani nerve, which issues also through the Glaserian fissure. On outer boundary, membrana tympani and Glaserian fissure.

The *circumference* of the tympanum is circular, and is rough and Circumference;

uneven on the surface here and there; around it the student may observe the following things.

the roof; the floor. The roof is flattened, and consists of the thin osseous plate separating the tympanic cavity from the cranium. The floor is narrower than the roof, and is curved over the subjacent jugular fossa; it has more or less of an areolar condition, and some small apertures communicate with the fossa beneath.

At back, At the posterior part of the circumference, towards the roof, is one large, with other small apertures, leading into the mastoid cells (fig. 237). Below these apertures, but near the inner wall, and on a level with the narrowed part of the promontory, is the small conical hollow projection (*e*) of the *pyramid*; this is perforated by

opening of mastoid cells; pyramid;

Fig. 237.*

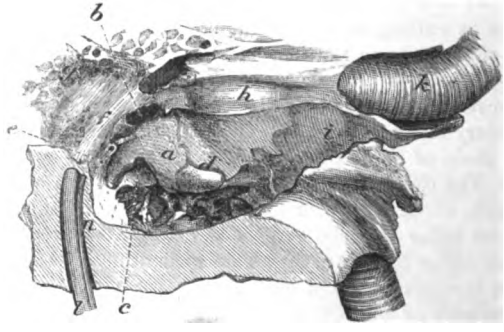

an aperture, and lodges the stapedius muscle. A minute canal connects its cavity with the aqueduct of Fallopius; and sometimes a small round spiculum of bone attaches the pyramid to the promontory. In a line with the pyramid, and arching upwards above the fenestra ovalis, is a bony ridge (*f*) marking the situation of the aqueduct of Fallopius.

aqueduct of Fallopius.

In front canals for tensor tympani and Eustachian tube. The front of the tympanic cavity corresponds with the carotid artery, only a thin piece of bone intervening. In it are the apertures of two canals which lie on the outer side of the passage for the vessel: the upper (*h*) contains the tensor tympani muscle; and the lower (*i*) is the Eustachian tube. Between the two canals is a thin osseous lamina, which is hollowed above and dilated at the inner end, and is named *processus cochleariformis*.

Some objects that have been referred to above, viz. the membrana tympani, the Eustachian tube, and the secondary tympanic membrane, require separate notice.

Membrana The *membrana tympani* (fig. 238, *a*) is a thin translucent stratum

* View of the inner wall of the tympanum enlarged (Bowman). *a*. Promontory. *b*. Fenestra ovalis. *c*. Fenestra rotunda. *d*. Nerve grooves on the promontory. *e*. Pyramid. *f*. Prominence of aqueduct of Fallopius. *g*. Openings of mastoid cells. *h*. Canal of tensor tympani. *i*. Osseous part of Eustachian tube. *k*. Internal carotid artery. *l*. Facial nerve.

between the meatus auditorius and the cavity of the tympanum. It measures one third of an inch across, is oval in form, and is attached by its circumference to a groove at the inner end of the auditory passage. In the fetus it is fitted into a separate osseous ring, the tympanic bone. The membrane is placed very obliquely so that it forms with the floor of the meatus an angle of 45 degrees, and the outer surface is directed downwards. Towards the auditory canal the surface is concave; but in the tympanum it is convex, and attached to its upper half is the handle of the malleus (*b*),—one of the ossicles.

tympani; state in the adult and the fetus. Situation; surfaces.

Structure. The membrane is formed of three strata,—external, internal, and middle. The outer one is continuous with the integuments of the meatus auditorius; and the inner is derived from the mucous membrane of the tympanum. The middle layer is formed of white and yellow fibrous tissues, and is fixed to the groove in the bone. From its centre, where it is connected with the handle of the malleus, fibres radiate towards the circumference; and near the margin, at the inner surface, lies a band of stronger circular fibres (fig. 238, *c*), which bridges across the notch at the upper part of the tympanic bone.

It is formed of a cuticular, epithelial, and fibrous stratum.

Fig. 238.*

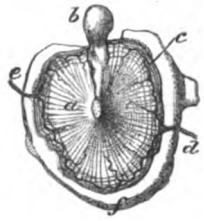

The *Eustachian tube* (fig. 236, *e*) is the channel through which the tympanic cavity communicates with the fauces. It is about an inch and a half in length, and is directed downwards and inwards to the pharynx. Like the meatus auditorius, it is partly osseous and partly cartilaginous in texture.

Eustachian tube has

The *osseous* part is rather more than half an inch in length, and is narrowed at the middle. Its course in the temporal bone is along the angle of union of the squamous and petrous portions, outside the passage for the carotid artery. Externally it ends in a dilated and somewhat oval opening, with an irregular margin, which gives attachment to the cartilage.

an osseous part; situation and termination:

The *cartilaginous* piece of the tube is nearly an inch in length, and extends from the temporal bone to the interior of the pharynx (p. 126).

cartilaginous part.

Through this tube the mucous membrane of the drum of the ear is continuous with that of the pharynx; and through it the mucus escapes.

Use of the tube.

The *secondary membrane of the tympanum* is placed within the fenestra rotunda, and is rather concave towards the tympanum, but convex towards the cochlear passage which it closes.

Membrane in fenestra rotunda:

It is formed of three strata, like the membrane on the opposite side of the cavity, viz. an external or mucous, derived from the

construction

* Inner view of the membrana tympani in the fetus with the malleus attached. *a.* Membrane or drum of the tympanum. *b.* Malleus. *c.* Band of circular fibres at the circumference. *d.* Inferior, and *e*, superior tympanic artery. *f.* Tympanic bone.

of three layers. lining of the tympanum; an internal, continuous with that clothing the cochlea; and a central layer of fibrous tissue.

Ossicles of the tympanum are three. OSSICLES OF THE TYMPANUM (fig. 240). Three in number, they are placed in a line across the tympanic cavity. The outer one is named malleus from its resemblance to a mallet; the next, incus, from its similitude to an anvil; and the last, stapes, from its likeness to a stirrup. For their examination the student should be provided with some separate ossicles.

Malleus has The *malleus* (fig. 239) is the longest bone, and is twisted and bent. It is large at one end (*a* head) and small and pointed at the other (*c* handle); and it has two processes, with a narrowed

head, part or neck. The *head* or capitulum (*a*) is free in the cavity, is oval in shape, and is smooth except at the back, where there is a

neck, depression for articulation with the next bone. The *neck* (*b*) is the slightly twisted part between the head and the processes. The

handle: *handle* or manubrium (*c*) decreases in size towards the tip, and is flattened from before backwards; but at the extremity it is compressed from within outwards: to its outer margin the special fibrous stratum of the membrana tympani is connected.

The *processes* of the bone are two in number, long and short. The

short *short* one (*e*) springs from the root of the handle on the outer side,

and long process. and touches the membrane of the tympanum. The *long* process—processus gracilis (*d*), is a flattened slender piece of bone, which projects from the neck of the malleus at the anterior aspect, and extends into the Glaserian fissure: in the adult this process is joined with the surrounding bone, and cannot be separated from it.

Incus, The *incus* is a flattened bone (fig. 239), and possesses a body and

its body; two processes. The *body* (*b*) is hollowed at the upper and anterior

Fig. 239.*

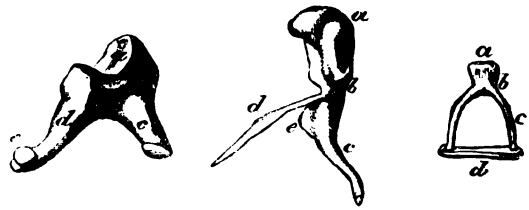

processes; short and long. part to articulate with the malleus. The two *processes* (short and long) extend from the side opposite to the articulation:—The *shorter* process (*c*) is somewhat conical, and is received into the large aperture of the mastoid cells: the *long* process (*d*) decreases towards the extremity, where it curves, and ends in a rounded part (*e*), the *orbicular* process.

* The three ossicles of the tympanum: the central bone is the malleus, the left-hand bone, incus, and the right-hand one stapes. Malleus: *a*, head; *b*, neck; *c*, long handle: *d*, long, and *e*, short process. Incus: *a*. Head, *b*, body, *c*, short process, *d*, long process, *e*, orbicular process. Stapes: *a*, head, *b*, neck, *c*, crus, *d*, base.

The *stapes* (fig. 239) has a base or wider portion, and a head, with two sides or crura, like a stirrup. The *base* (*d*) is formed by a thin osseous plate, which is convex at one margin and almost straight at the other, corresponding with the shape of the fenestra ovalis: the surface turned to the vestibule is convex, while the opposite is excavated. The *head* (*a*) is marked by a superficial depression which receives the orbicular process of the incus; and below it is a constricted part (*b*), the *neck* of the bone. The *crura* (*c*) extend from the neck to the base, and are grooved on the inner surface: the anterior crus is shorter and straighter than the other.

Stapes: base; head; crura.

Position of the ossicles (fig. 240). The *malleus* (*d*) is placed vertically in the tympanum, with the head upwards, and the joint surface turned backwards to articulate with the incus. Its handle is inserted externally into the membrana tympani between the mucous and fibrous layers; and its long process is directed forwards into the Glaserian fissure.

Position of the malleus,

The *incus* (*e*) is also upright, so that the long process is vertical, and the short one horizontal. Externally it is united with the malleus; the short process is received into the large aperture of the mastoid cells; and the long one descends, like the handle of the malleus, but rather posterior to it and nearer the inner wall of the cavity, to join inferiorly with the stapes.

of the incus, and of the stapes.

The *stirrup* bone (*f*) has a horizontal position, with the crura directed forwards and backwards: its base is fixed over the fenestra ovalis, and its head is united with the long process of the incus.

Ligaments of the ossicles. The small bones of the tympanic cavity are united into one chain by joints, and are further kept in position by ligaments fixing them to the surrounding wall.

The bones have two sets of ligaments;

Joints of the bones. Where the ossicles touch they are connected together by articulations corresponding with the joints of larger bones; for the osseous surfaces are covered with *cartilage*, are surrounded by a thin *capsular ligament* of fibrous tissue, and lubricated by a *synovial sac*. One articulation of the nature above described exists between the heads of the malleus and incus, and a second between the extremity of the long process of the incus and the head of the stapes.

either to unite one to another by joints,

Union of the bones to the wall. The bones are kept in place by the reflection of the mucous membrane over them, and by special ligaments. From the head of the malleus a short *suspensory* band of fibres is directed upwards to the roof of the tympanum. Another ligamentous band (*posterior*) passes backwards from the incus, near the end of its short process, to the bone supporting it. And the base of the stapes is connected to the margin of the fenestra ovalis by fibres constituting an *orbicular* ligament.

or to fix them to the tympanic wall.

In the recent bone the thin mucous membrane closes the interval between the crura of the stapes, and is attached to the groove on the inner aspect.

Membrane of stapes.

Muscles of the ossicles (fig. 240). Three muscles which possess

Three

muscles to the ossicles. transversely striated fibres are connected with the chain of bones; two of these are attached to the malleus, the other to the stapes.

Tensor tympani. The *tensor tympani* (fig. 240, *h*, internal muscle of the malleus) is the largest and most distinct of the muscles of the tympanum, and takes the shape of its containing tube, which must be laid open

Origin. to see it completely. The muscle *arises* from the surface of its bony canal, also slightly in front from the cartilage of the Eustachian tube. Posteriorly it ends in a tendon which is reflected over the end of the cochleariform process,

Insertion. and is *inserted* into the inner border of the handle of the malleus near its base.

Fig. 240.*

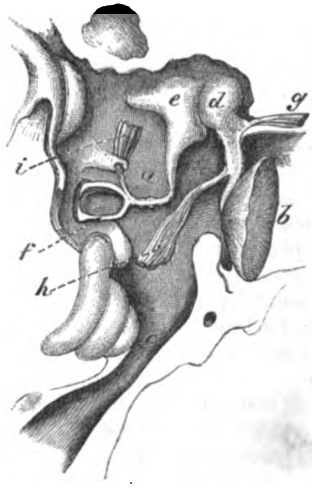

Use. *Action.* The muscle draws inwards the handle of the malleus towards the inner wall of the tympanic cavity, and tightens the membrane of the tympanum; and as the long process of the incus is moved inwards with the malleus the base of the stapes will be pressed into the fenestra ovalis.

Laxator tympani. *Laxator tympani* (fig. 240, *g*, external muscle of the malleus).

Origin. It is connected externally with the spinous process of the sphenoid bone; and passing through

Insertion. the Glaserian fissure, it is attached to the neck of the malleus above the processus gracilis.

Use. *Action.* The muscle draws inwards and forwards the upper end of the malleus, and tilts outwards the handle, so as to relax the membrana tympani; and on the cessation of the contraction of the tensor, it can move out the bony chain.

Stapedius The *stapedius* (fig. 240, *i*) is lodged in the canal hollowed in the interior of the pyramid. Arising inside the tube, the muscle ends

attached to stapes. in a small tendon, which issues from the pyramid, and is *inserted* into the back of the neck of the stapes.

Use. *Action.* By directing the neck of the stapes backwards the muscle raises the fore part of the base out of the fenestra ovalis, diminishing the pressure on the fluid in the vestibule; and supposing it to contract simultaneously with the tensor, it would prevent the sudden jar of the stapes on that fluid.

Lining of tympanum. *Mucous membrane of the tympanum.* The mucous lining of the tympanic cavity adheres closely to the wall; it is continuous with

* Plan of the ossicles in position in the tympanum with their muscles. *a.* Cavity of the tympanum. *b.* Membrana tympani. *c.* Eustachian tube. *d.* Malleus. *e.* Incus. *f.* Stapes. *g.* Laxator tympani muscle. *h.* Tensor tympani. *i.* Stapedius.

that of the pharynx through the Eustachian tube, and is prolonged into the mastoid cells through the apertures leading into them.

Arrangement in cavity.

It assists to form part of the membrana tympani, and of the secondary membrane in the fenestra rotunda; it is reflected also over the chain of bones, the muscles, ligaments, and chorda tympani nerve. In the tympanum the membrane is thin, not very vascular, and secretes a watery fluid; but in the lower end of the Eustachian tube it is thick and more vascular, is provided with numerous glands, and its epithelium is laminated.

In Eustachian tube.

Epithelium.

Its surface is covered with a columnar ciliated *epithelium*, but on the membrana tympani and the ossicula it is laminar and unciliated.

Arteries are branches of carotids.

Veins.

BLOODVESSELS. The *arteries* of the tympanum are furnished from the following branches of the external carotid, viz., internal maxillary, posterior auricular, ascending pharyngeal; and some offsets come from the internal carotid in the temporal bone. The *veins* join the large meningeal and pharyngeal branches.

From internal maxillary,

The internal maxillary artery supplies an *inferior tympanic branch* (fig. 238, *d*, p. 88), which enters the cavity through the Glaserian fissure, and distributes a branch to the membrane of the tympanum.

posterior auricular,

The stylo-mastoid branch of the posterior auricular artery (p. 80), entering the lower end of the aqueduct of Fallopius, gives twigs to the back of the cavity, and the mastoid cells. One of this set, *superior tympanic* (fig. 238, *e*), anastomoses with the tympanic branch of the internal maxillary artery, and forms a circle around the membrana tympani, from which offsets are directed inwards.

inferior palatine.

Other branches from the ascending pharyngeal, or from the inferior palatine artery, enter the fore part of the space by the Eustachian tube.

Nerves from several sources.

NERVES. The lining membrane of the tympanum is supplied from the plexus (tympanic) between Jacobson's and the sympathetic nerve: but the muscles derive their nerves from other sources. Crossing the cavity is the chorda tympani branch of the facial nerve.

Dissection to prepare the nerves;

Dissection (fig. 241). The preparation of the tympanic plexus will require a separate fresh temporal bone, which has been softened in diluted hydrochloric acid, and in which the nerves have been hardened afterwards in spirit.

The origin of Jacobson's nerve from the glosso-pharyngeal is first to be sought close to the skull; and the fine auricular branch of the pneumo-gastric may be looked for at the same time (p. 111).

outside tympanic cavity,

Supposing the nerve to be found, the student should place the scalpel on the outer side of the Eustachian tube, and carry it backwards through the vaginal and styloid processes of the temporal bone, so as to take away the outer part of the tympanum, but without opening the lower end of the aqueduct of Fallopius.

and inside cavity.

After the tympanum has been laid open, Jacobson's nerve is to be followed in its canal; and the branches in the grooves on the surface of the promontory are to be pursued:—one of these arching forwards joins in the carotid plexus; and two others directed

upwards, unite with the large superficial petrosal, and the facial nerve.

The connections of the chorda tympani nerve can be seen on the preparation used for the muscles.

Tympanic nerve supplies membrane and other branches, viz.:

The *tympanic branch* of the glosso-pharyngeal nerve (fig. 241,) nerve of Jacobson (p. 109) enters a special aperture in the temporal bone, to reach the inner wall of the tympanum. In this cavity the nerve supplies filaments to the lining membrane and the fenestra

Fig. 241.*

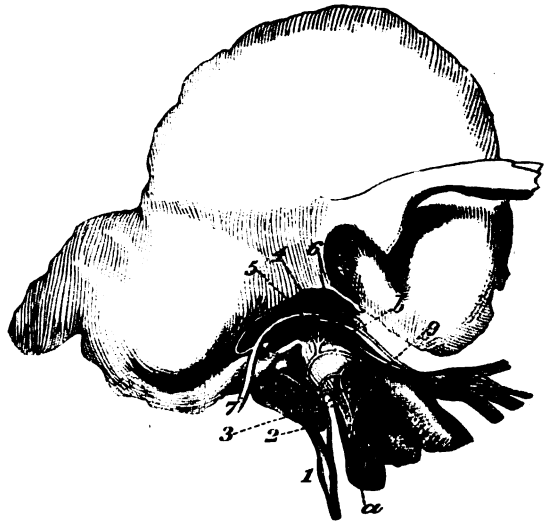

rotunda; and it terminates in the three undermentioned branches, which are contained in grooves on the promontory, and connect this nerve with others.†

One to the sympathetic.

Branches. One branch is arched forwards and downwards, and enters the carotid canal to communicate with the sympathetic (3) on the artery (p. 115).

Another to petrosal nerve.

A second (5) is directed upwards to join the large superficial petrosal nerve in the hiatus Fallopii (p. 143).

And a third to otic ganglion:

And the third (4) has the following course:—It ascends in front of the fenestra ovalis, and near the gangliform enlargement on the

* Jacobson's nerve in the tympanum (Breschet).—*a*. Carotid artery. *b*. Tensor tympani muscle. *c*. Inferior maxillary trunk of the fifth nerve. *d*. Otic ganglion, Nerves: 1. Petrous ganglion of the glosso-pharyngeal. 2. Nerve of Jacobson. 3. Sympathetic on the carotid. 4. Small superficial petrosal nerve. 5. Offset to join large petrosal nerve. 6. Branch to Eustachian tube. 7. Facial nerve; 8. chorda tympani branch. 9. Nerve of the otic ganglion to the tensor tympani muscle.

† Instead of viewing these filaments as offsets of the nerve of Jacobson, they may be supposed to come from the other nerves: according to this view the *tympanic plexus* would be derived from several sources.

facial nerve, to which it is connected by filaments (fig. 35). Beyond the union with the facial, the nerve is named *small superficial petrosal*, and is continued forwards through the substance of the temporal bone, to end in the otic ganglion (p. 146). this called small petrosal.

Nerves to muscles. The tensor tympani muscle is supplied by a branch from the otic ganglion (fig. 241, [9]): the stapedius receives an offset from the facial trunk; and the laxator tympani from the chorda tympani nerve (?). Nerves for the muscles.

The *chorda tympani* (fig. 241, [8]) is a branch of the facial nerve (p. 146). Entering the cavity behind, it crosses the membrana tympani, and issues from the space by an aperture in, or internal to the Glaserian fissure; it joins the gustatory nerve, and its farther course to the tongue is described at page 92. Chorda tympani crosses cavity.

The *auricular branch* of the vagus nerve, though not a nerve of the tympanum, is an offset to the outer ear, and may be now traced in the softened bone. Arising in the jugular fossa (p. 111), the nerve enters a special canal, and crosses through the substance of the temporal bone to the back of the ear. Branch of vagus to the outer ear.

THE LABYRINTH. The inner portion of the organ of hearing is so named from its complexness. It consists of three spaces surrounded by dense bone; and of sacs containing fluid for the expansion of the auditory nerve, which are included within the former. Labyrinth formed of osseous and membranous parts.

The OSSEOUS LABYRINTH comprises the vestibule, the semicircular canals, and the cochlea: these communicate externally with the tympanum, and internally, through the meatus auditorius internus, with the cranial cavity. Constituents of the osseous part.

The VESTIBULE (fig. 242), or the central cavity of the osseous labyrinth, is placed behind the cochlea, but in front of the semicircular canals. Vestibule.

Dissection. This space may be seen on the dry bone which has been used for the preparation of the tympanum. The bone is to be sawn through vertically close to the inner wall of the tympanum, so as to lay bare the fenestra ovalis leading into the vestibule. By enlarging the fenestra ovalis a very little in a direction upwards and forwards, the vestibular space will appear; and the end of the superior semicircular canal will be opened. Dissection to see it.

Other views of the cavity may be obtained by sections of the temporal bone in different directions, according to the knowledge and skill of the dissector.

The *vestibular space* (fig. 242) is ovoidal in form, and the extremities are directed forwards and backwards. The larger end is turned back, and the under part or floor is more narrowed than the upper part or roof. It measures about $\frac{1}{8}$th of an inch in length, but it is narrower from without inwards. The following objects are to be noted on the boundaries of the space. Form and dimensions.

In front, close to the outer wall, is a large aperture (*g*) leading into the cochlea; and behind are five round openings of the three semi-circular canals (*d*, *e*, *f*). Apertures before and behind.

The outer wall corresponds with the tympanum, and in it is the In outer wall.

Crest on inner wall; fossa in front of it; aperture of the fenestra ovalis. On the inner wall, nearer the front than the back of the cavity, is a vertical ridge or *crista* (*b*). In front of the ridge is situate a circular depression, *fovea hemispherica* (*a*), which is pierced by minute apertures for nerves and

Fig. 242.*

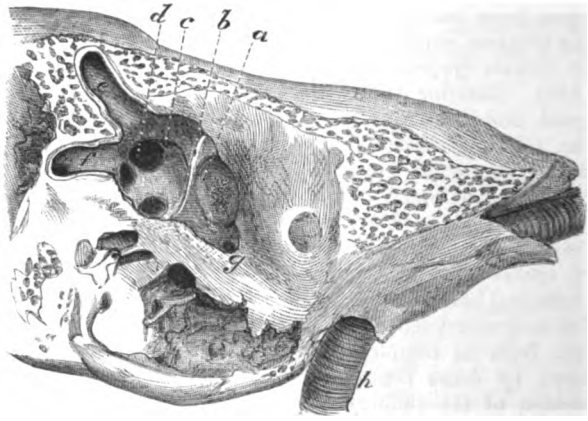

vessels, and corresponds with the bottom of the meatus auditorius internus. Behind the crest of bone, near the common opening of two of the semicircular canals, is the small aperture of the aqueduct of the vestibule (*c*), which ends on the posterior surface of the petrous portion of the temporal bone.

and aqueduct behind.

Roof has a fossa. The roof is occupied by a slight transversely oval depression, *fovea semi-elliptica;* this is separated from the fovea hemispherica by a prolongation of the crista (*b*) on the inner wall before mentioned.

Three semicircular canals; preparation of them. The SEMICIRCULAR CANALS (fig. 243) are three osseous tubes, which are situate behind the vestibule, and are named from their form.

Dissection. These small canals will be easily brought into view by the removal of the surrounding bone by means of a file or bone forceps. Two may be seen opening near the aperture made in the vestibule, and may be followed thence; but the third is altogether towards the posterior aspect of the petrous portion of the temporal bone.

Length. The *canals* are unequal in length, and each forms more than half an ellipse. They communicate at each end with the vestibule, but the contiguous ends of two are blended together so as to give only five openings into that cavity. Each is marked by one dilated

Termination by five openings: one end dilated.

* View of the vestibule obtained by cutting away the outer boundary in a fetus, enlarged three times. *a*. Fovea hemispherica. *b*. Crista vestibuli. *c*. Aperture of aqueduct of the vestibule. *d*. Common opening of two semicircular canals. *e*. Upper vertical semicircular canal partly laid open. *f*. Horizontal semicircular canal, partly opened. *g*. Opening of the scala vestibuli.

extremity which is called the *ampulla*. When a tube is cut across it is not circular, but is compressed laterally, and measures about $\frac{1}{10}$th of an inch, though in the ampulla the size is as large again. Form and size.

From a difference in the direction of the tubes, they have been named superior vertical, posterior vertical, and horizontal. They are named

The *superior* vertical canal (*a*) crosses the upper border of the petrous part of the temporal bone, and forms a projection on the surface. Its outer end is marked by the ampulla, whilst the inner is joined with the following. superior vertical,

The *posterior* vertical tube (*b*) is directed backwards from its junction with the preceding towards the posterior surface of the temporal bone; the upper end is united with the superior vertical canal, and the lower end is free and dilated. posterior vertical,

Fig. 243.*

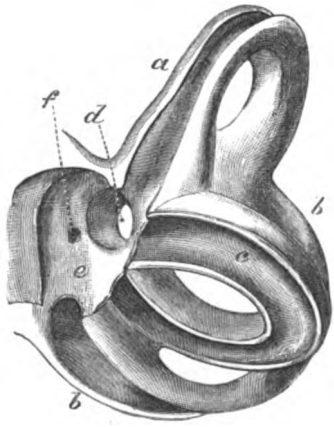

The *horizontal* canal (*c*) has separate apertures, and is the shortest of the three. Deeper in position than the superior vertical, it lies in the substance of the bone nearly on a level with the fenestra ovalis; its dilated end is at the outer side close above that aperture. and horizontal.

Lining membrane of the osseous labyrinth. A thin fibrous periosteal membrane lines the vestibule and the semicircular canals, and is continuous with the fibrous process in the aqueduct of the vestibule. On the outer wall of the cavity it stretches over the fenestra ovalis; and in front it is prolonged into the cochlea through the aperture of the scala vestibuli (fig. 242, *g*). Fibrous membrane lines the labyrinth;

The outer surface of the membrane is adherent to the bone; but the inner is covered by a single layer of flattened epithelium. It is supplied by the vestibular vessels; and it secretes a thin serous fluid, *liquor Cotunnii*, or *perilymph*, which surrounds the membranous labyrinth, and occupies for a short distance the aqueduct: this fluid also fills the scalæ of the cochlea. has an epithelium, and contains a fluid.

Cochlea. This part of the osseous labyrinth has a position anterior to the vestibule, and has received its name from its resemblance to a spiral shell. Cochlea.

Dissection. To obtain a view of the cochlea it will be needful to cut or file away the bone between the promontory of the tympanum and the meatus auditorius internus, on the preparation before used Dissection for it in dry

* Representation of the semicircular canals enlarged (from a model in University College Museum). *a*, Upper vertical; *b*, posterior vertical; and *c*, horizontal canal. *d*. Common opening of the two vertical canals. *e*. Part of the vestibular cavity. *f*. Opening of the aqueduct of the vestibule.

for displaying the vestibule; or this section may be made on another temporal bone in which the semicircular canals are not laid bare. For the like dissection in the recent state, a softened bone should be used.

and recent bone.

Form and situation;

The *cochlea* (fig. 244) is conical in form, and is placed almost horizontally in front of the vestibular space. The base of this body is turned to the meatus auditorius internus, and is perforated by small apertures; whilst the apex is directed to the inner wall of the tympanum, opposite the canal for the tensor tympani muscle.

size;

resembles a snail-shell in some respects.

Its length is about a quarter of an inch, and its width at the base is about the same. Resembling a spiral shell, the cochlea consists of a tube wound round a central part or axis; but it differs from the shell in having its tube subdivided by a partition.

A central pillar or axis;

The *axis* or *modiolus* (fig. 244, *a*) is the central stem which supports the windings of the spiral tube. Conical in shape, its size

Fig. 244.*

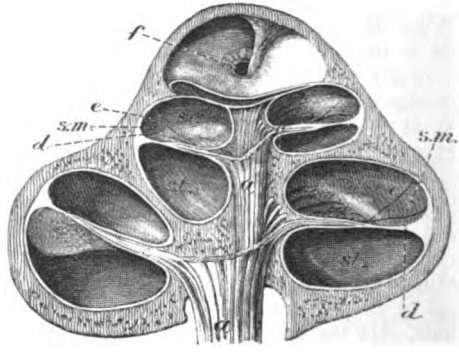

is conical;

and porous.

diminishes rapidly towards the last half turn of the tube, but it enlarges at the tip of the cochlea, forming a second small cone (*b*), which is bent. The axis is perforated by canals as far as the contracted part in the last half turn, and the central one is larger than the others; these transmit vessels and nerves in the fresh state.

A spiral tube closed at one end forms 2½ turns;

The *spiral tube* forms two turns and a half around the stem, and terminates above in a closed extremity named the *cupola*. When measured along the outer side, it is about one inch and a half long. Its diameter at the beginning is about one tenth of an inch, but it diminishes gradually to half that size towards the opposite end.

measurement;

Of the coils that the tube makes, the first is much the largest; this projects towards the tympanum, and gives rise to the eminence of the promontory on the inner wall of that cavity. The second

coils.

turn is included within the first coil. The last half turn bends

* Section through the cochlea (Breschet). *a*. Axis with its canals. *b*. Infundibulum or enlarged upper end of the axis. *c*. Septum of the cochlea. *d*. Membrane of Corti. *e*. Membrane of Reissner. *f*. Hiatus or helicotrema. *s.t.* Scala tympani. *s.v.* Scala vestibuli.

sharply round, and presents a free margin, *b*—the edge of the axis.

In the recent bone the tube is divided into two main passages (scalæ) by the septum (fig. 244, *c*). In the dry bone a remnant of this partition is seen in the form of a thin osseous plate,—lamina spiralis, projecting from the axis; and on the outer wall is a slight groove, opposite the ridge of bone. Tube divided into two.

Septum of the spiral tube (fig. 245). The partition in the recent state dividing the tube of the cochlea into two passages, consists of an osseous and a membranous portion :— Septum bony and membranous.

The *osseous* part (3), formed by the lamina spiralis, extends about half way across the tube. Inferiorly it begins in the vestibule, where Osseous part;

Fig. 245.*

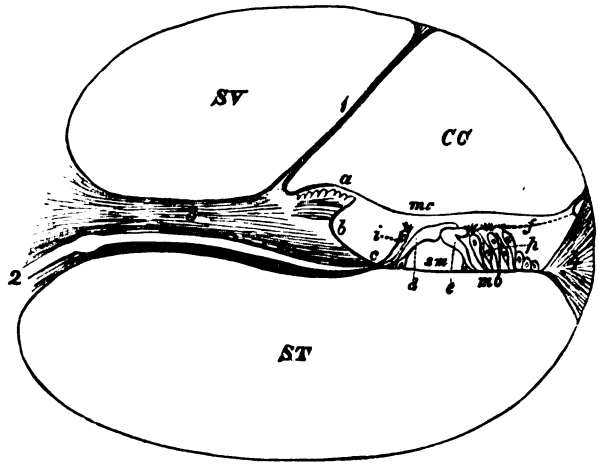

it is wide, and is attached to the outer wall so as to shut out the fenestra rotunda from that cavity; and diminishing in size ends above in a point,—the *hamulus*, opposite the last half turn of the cochlea. Between the hamulus and the axis is a space, which is converted by the membranous piece of the septum into a foramen (fig. 244, *f*, hiatus, helicotrema), and allows the intercommunication of the two chief passages of the cochlear tube. ends above in a point over an aperture.

The lamina spiralis is formed by two plates of bone, which enclose canals for vessels and nerves, and are separated farthest from Lamina spiralis

* A diagram of a section of the tube of the cochlea enlarged (modified from Henle). SV. Scala vestibuli. ST. Scala tympani. CC. Canal of the cochlea. 1. Membrane of Reissner. 2. Cochlear branch of the auditory nerve. 3. Lamina spiralis ossea. 4. Ligamentum spirale. *a*. Lamina denticulata. *b*. Sulcus spiralis. *c*. Tympanic lip of the sulcus spiralis. *d*. Inner rods of Corti. *e*. Outer rods of Corti. *f*. Lamina reticularis. *i*. Inner hair cells. *m b*. Membrana basiliaris. *m c*. Membrane of Corti. *p*. Outer hair cells. *s m*. Central space between the rods.

differs on two surfaces; each other at the axis. The surface of the lamina which is turned to the lower of the two cochlear passages (ST) is most pierced by apertures. The opposite surface is covered in the outer fifth of its

denticulate structure. extent by a border or *limbus* of fibrous structure (*a*), which ends in wedge-shaped teeth near the margin of the bony plate, (*denticulate lamina*, Bowman).

Sulcus spiralis. Between the teeth and the underlying bone is a channel (*b*), lined by flat epithelium, which is called *sulcus spiralis*; its edges are named vestibular (*a*) and tympanic (*c*).

Membranous part: width and extent. The *membranous* part of the septum (membrana basilaris, fig. 245, *m b*) reaches from the lower edge (*c*) of the lamina spiralis to the groove in the outer wall of the cochlear tube. Its width varies:—near the base of the cochlea it forms half of the partition across the tube, but at the apex, where the lamina spiralis is wanting, it constructs the septum altogether.

Is glassy looking, with transverse lines. This membrane is firm and stiff, and possesses fine radiating lines, which cause it to split in shreds. At its outer attachment there is

Spiral ligament. a fibrous band ([4] ligamentum spirale, Kölliker) fixing it to the bone.

Scalæ of the cochlear tube. *Scalæ of the cochlea* (fig. 244). The tube of the cochlea is divided by the septum into two primary passages, of which one is the scala tympani (ST) and the other scala vestibuli (SV); but the latter is rendered smaller by two canals being cut off from it by membranes.

Position, extent; joined above, separate below. These passages are placed one above another, the scala vestibuli (SV) being nearest the apex of the cochlea. Above they communicate through the aperture named helico-trema (*f*). Below they end differently, as the names express:—the scala vestibuli opens into the front of the vestibule (fig. 242, *g*); but the scala tympani is shut out from the vestibular cavity by the lamina spiralis of the septum cochleæ, and is closed below by the membrane of the fenestra rotunda, though in the dry bone it opens into the tympanum.

They differ in extent and size: opening in lower. Each has certain peculiarities. The vestibular scala extends into the apex of the cochlea; whilst the tympanic scala is largest near the base. Connected with the last is the small *aqueduct of the cochlea*, which begins close to a ridge near the lower end of the scala, and opens at the lower border of the petrous portion of the temporal bone.

Lining membrane, The scalæ are clothed with a thin fibrous membrane, continuous with that in the vestibule: in the scala tympani it helps to close the fenestra rotunda, forming the inner layer of the secondary membrane of the tympanum, and joins the fibrous process in the

and contents. aqueduct of the cochlea. The fluid of the vestibular space fills both scalæ.

Subdivision of scala by, SMALLER PARTITIONS OF THE COCHLEA (fig. 245). Two thin membranes are prolonged from the septum to the outer wall, across the vestibular scala. One is called membrane of Reissner, and the other membrane of Corti.

Membrane of Reissner. The *membrane of Reissner* ([1]), which is easily torn, is prolonged obliquely from the upper surface of the septum cochleæ, where the

limbus ends, to the outer side of the tube of the cochlea, so as to cut off a small channel,—the canal of the cochlea (cc). It is formed by a very thin layer of fine connective tissue with blood capillaries, and is covered by the epithelial lining of the two spaces between which it intervenes.

Membrane of Corti.

The *membrane of Corti* (*mc* membrana tectoria) stretches horizontally across the tube of the cochlea near, and parallel to the membrana basilaris. Internally it is attached to the limbus of the septum cochleæ, and externally to the wall of the cochlear tube. It is a thin elastic transversely-fibred layer, which is thicker internally than externally. Between it and the membrana basilaris (*mb*) is a narrow channel for the reception of the organ of Corti.

Small spaces of cochlea.

SMALLER PASSAGES OF THE COCHLEA (fig. 245). The spaces resulting from the subdivision of the scala vestibuli by the membranes above noticed are two in number, viz., canal of the cochlea, and space for the organ of Corti.

Duct of the cochlea, boundaries, extent,

The *canal* or *duct* of the *cochlea* (cc) is the narrow interval towards the outer part of the cochlear tube, between the membrane of Reissner ([1]), and the membrane of Corti (*mc*). It extends from apex to base of the cochlea like the larger scalæ; it is lined by epithelium, and contains a fluid (endolymph).

closed above, joined by duct below.

Above it reaches into the cupola and is closed. Below it is joined by a very small tube (fig. 246, *c* canalis reuniens Hensen), with the saccule in the vestibule.

Smallest space, boundaries,

The *space* for the *organ* of *Corti* is a narrow interval corresponding in depth with the sulcus spiralis, and is placed between the membrane of Corti (*mc*) and the membrana basilaris (*mb*). It contains the organ of Corti and is filled with fluid.

Organ of Corti.

The ORGAN OF CORTI (fig. 245) rests on the membrana basilaris (*mb*), and occupies the narrow space between this and the membrane of Corti; it consists of rods and cells placed vertically on each side of a median space (*sm*).

Two rows of rods, position and characters.

The *rods* are firm peculiar bodies, which are arranged in two rows (*d* and *e*) over an intervening triangular space; they slant towards each other above, and are separated below like the rafters in a roof. The inner row, the more numerous, are in contact with each other on the sides, and the outer set touch only by the upper end. Where they touch above they are flattened and directed out, the inner (*d*) overlapping the outer (*e*); and where they rest on the membrana basilaris each is provided with a nucleus-like body.

Cells in organ of Corti.

The *cells*, somewhat like columnar epithelium, (fig. 245) are nucleated, and are arranged vertically on the sides of the rods. The lower end is furnished with a process which is directed to the membrana basilaris; and the other, placed upwards, is provided with stiff filaments or hairs.

Inner set, and outer set.

The inner set (*i*) stand in a single line between the sulcus spiralis and the inner row of rods. The other set (*p*) four deep, are flattened and riband-like, and bulged below, and are placed outside the external row of rods; the filaments at the upper end project through apertures in the layer (*f*) above them.

Lamina reticularis.

Lamina reticularis (*f* Kölliker). A very thin layer of flattened particles (phalanges) is continued over the outer half of the organ of Corti; in it are apertures, through which pass the filaments at the end of the cells. Around the upper ends of the inner cells is a similar uniting material. It is supposed to fix and keep in place the cells.

Epithelium.

An *epithelial* layer, consisting of cubical cells, covers the floor of the space outside and inside the organ of Corti.

Two sacs float in fluid of labyrinth.

The MEMBRANOUS LABYRINTH (fig. 246) is constituted of sacs, containing fluid, in which the auditory nerve is expanded. The sacs are two in number, viz., utricle and saccule, and have the general shape of the surrounding bone; they are confined to the vestibule and the semicircular canals. They are immersed in the perilymphic fluid.

Dissection of them in a fresh bone.

Dissection. The delicate internal sacs of the ear, with their nerves, cannot be dissected except on a temporal bone which has been softened in acid, and afterwards put in spirit. The previous instructions for the dissection of the osseous labyrinth will guide the student to the situation of the membranous structures within it, but the surrounding softened material must be removed with great care.

A microscope will be needed for the complete examination of the sacs. For the display of the blood-vessels a minute injection will be required.

The utricle, situation,

The *utricle* (fig. 246, *d*), or the common sinus, is the larger of the two sacs, and is situate at the posterior and upper part of the vestibule, opposite the fovea semi-elliptica in the roof. It is transversely oval in form, and connected with it posteriorly are three looped tubes, which are prolonged into the semicircular canals.

and form.

It sends tubes into the arched canals;

These prolongations (*g*) are smaller than the osseous canals, being only one third of their diameter; and the interval between the bone and the membrane is filled by fluid—the perilymph. In

they are dilated

form they resemble the bony cases, for they are marked at one end by a dilatation (*f*), corresponding with the ampulla of the osseous

at one end,

canal; and, further, two are blended at one end, like the canals they occupy: they communicate with the utricle by five openings,

and contain a fluid.

and are filled with the fluid of that sac. At each ampullary enlargement there is a transverse projection into the interior of the tube; and at that spot a branch of the auditory nerve enters the wall.

Endolymph

The utricle and its tubes are filled with a clear fluid, like water, which is named *endolymph;* and in the wall of the sac is a small

and otolith.

calcareous deposit (otolith, *e*) opposite the entrance of the nerve into it.

Smaller sac is before the other,

The *saccule* (fig. 246, *a*) is a smaller and rounder cyst than the utricle, and is placed in front of it in the hollow of the fovea hemispherica. It is separate from the other; but it is continuous

joins canal of cochlea:

below, by a short and small duct (*c*, ductus reuniens), with the canal of the cochlea.

fluid in it.

Like the larger sac it has a translucent wall, in which is an

otolith (*b*) opposite the entrance of the nerve ; it is also filled by endolymph, which is continued into the canal of the cochlea through the ductus reuniens (*c*).

Structure of the sacs. The wall of the sacs of the membranous labyrinth is translucent and firm ; but it is more opaque where the vessels and nerves enter it. Three strata enter into its construction, together with blood-vessels and nerves. Wall of the sac has three strata :

The outer fibrous covering is loose and flocculent, is easily detached, and contains irregular pigment cells with ramifying outer,

Fig. 246.*

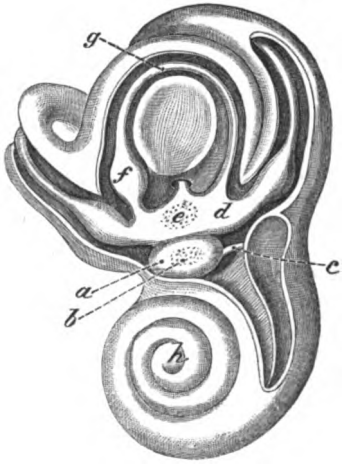

blood-vessels. The middle stratum (tunica propria) is clear and tough, like the hyaloid membrane in the interior of the eyeball : its inner surface is irregular owing to slight eminences ; and in the ampulla of the semicircular tubes this layer forms the transvêrse projection. The inner one is formed by a layer of flattened nucleated cells, which are continued over the eminences in the interior. In the region of the nerve, both in the ampulla of the semicircular tube and in the sacs, the epithelium is said to become columnar, and to have intermixed spindle-shaped nucleated cells (like the olfactorial), which possess hair-like processes at their free ends. middle, inner.

The small calcareous masses, or the *otoliths*, consist of minute, elongated, six or eight-sided particles of carbonate of lime, which are pointed at the ends, and are situate in the inner part of the wall of the utricle and saccule. Within the enlargement of each semicircular tube there is also a calcareous material. Otoliths are grains of lime.

* Petrous bone partly removed to show the membranous labyrinth in place (Breschet). *a*. Small sac ; *b*, its otolith ; *c*. Ductus reuniens. *d*. Large sac, or utricle ; *e*, its otolith. *f*. Ampullary enlargement on a semicircular tube. *g*. Semicircular tube.

Blood-vessels of the membranes.

BLOOD-VESSELS. The membranes of the labyrinthic cavity receive their blood mostly from an artery which enters the internal auditory meatus with the nerve; but some offsets from the posterior auricular blood-vessel supply them behind.

Internal auditory artery

The *internal auditory* artery arises from the basilar trunk within the skull (p. 183), and enters the internal meatus with the auditory nerve. In the bottom of that hollow it divides into two branches —one for the vestibule, the other for the cochlea.

has a branch to membranous sacs; termination;

The *branch* of the *vestibule*, after piercing the wall of the cavity, subdivides into small offsets, which supply the lining membrane, and ramify over the sacs, and the tubes occupying the semicircular canals. The vessels end in a network of capillaries on the exterior of the special layer of the sacs; and this is most developed about the termination of the nerves.

and another to the cochlea; mode of termination:

The *branch* of the *cochlea* subdivides into twigs which enter the canals in the modiolus. Small offsets from these are directed outwards through channels in the lamina spiralis, and communicate together in loops near the margin of that osseous zone. From this anastomosis vessels are supplied to the basement layer and the membrane lining the scalæ; but the septum cochleæ prevents the communication of the vessels of the two passages.

joins a longitudinal vessel.

A longitudinal vessel is placed on that surface of the membranous portion of the septum cochleæ which is turned to the scala tympani, and is opposite the outer rods of Corti; it communicates here and there with the arterial loops before mentioned.

Vein to petrosal sinus.

The *vein*. One branch of vein is derived from the cochlea, and another from the membranous labyrinth: the two are united near the cochlea, and the trunk ends in the superior petrosal sinus in the base of the skull (p. 15).

Auditory nerve divides into two.

NERVE OF THE LABYRINTH (fig. 247). Only one special nerve, *auditory* (p. 188), is distributed to the labyrinth. Entering the internal auditory meatus, the nerve divides into two branches, like the artery, viz., an anterior for the cochlea, and a posterior for the membranous labyrinth. In the trunk and in both branches nerve-cells are contained: in the branch to the labyrinth they form a swelling (*intumescentia ganglioformis* of Scarpa).

A cochlear branch, runs at first in the bone, and then enters the membrane. Ending unknown.

The *cochlear branch* divides at the base of the modiolus into twigs, which enter it, and are directed outwards with the vessels into the canals in the lamina spiralis (fig. 245, ²). As they enter the lamina they form a plexus with ganglion cells, and are continued onwards near the scala tympani, being still plexiform, as far as the edge of the bone. At this spot they leave the bone and are arranged in conical bundles, which pass through apertures at the junction of the bone with the lamina basilaris of the septum cochleæ: consisting now of axis cylinders they are directed towards the cells of the organ of Corti, but their ending is unknown.

Vestibular branch divides into three.

The *vestibular branch* ends in three nerves for the membranous labyrinth: these pierce the cribriform plate in the bottom of the meatus, and are thus distributed:—One appertains to the utricle (*c*), and to the enlargements on the tubes contained in the superior

vertical and horizontal semicircular canals (fig. 247) ; a second ends in the saccule (*a*) ; and the third belongs to the ampullary swelling (*b*) on the tube in the posterior vertical semicircular canal.

On the *sacs* the nerve divides, and its filaments separate, some fibrils passing through the otolith and others outside it, and pierce the middle layer of the wall. Now becoming axis cylinders they

Termination on the sacs, probable ending.

Fig. 247.*

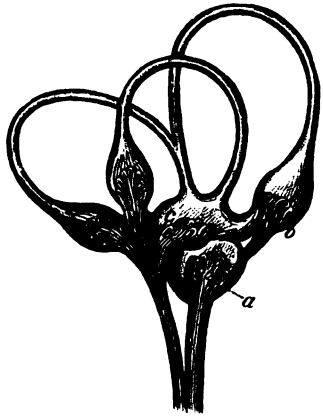

divide, and unite in a plexus beneath the epithelium, and are thought to be united with the deep ends of the spindle-shaped cells with hair-like processes.

On the *ampullary enlargement* of the semicircular tubes the nerve enters the external side, where it forms a forked eminence (Steifensand), corresponding with the projection in the interior. The nerve divides at first into two chief pieces, which are directed to the sides ; and it is doubtful whether branches extend into the tube beyond those eminences. Finally filaments pierce the wall of the tube, and forming a sub-epithelial plexus of nerve-fibres, as in the utricle, are supposed to be connected with similar auditorial cells.

In the tubes they form projections, and, branching, end inside.

* Distribution of nerves to the membranous labyrinth (Breschet). *a*. Nerve to the saccule. *b*. Nerve entering the ampullary enlargement on a semicircular tube. *c*. Branch of nerve entering the large sac or utricle.

INDEX.

The letter (o) refers to the origin, (c) to the course, and (d) to the distribution of a nerve or vessel which is described in different pages.

ABDOMEN, 466.
surface of, 436.
Abdominal aorta, 482, 533.
cavity, 466.
hernia, 455.
regions, 467.
ring, external, 443.
internal, 451, 456.
Abducens nerve, (o) 188, (d) 47, (c) 18.
Abductor minimi digiti, 297.
pedis, 678.
pollicis manûs, 295.
pedis, 678.
Accessorius muscle, 682.
ad sacro-lumbalem, 391.
Accessory nerve of the obturator, (o) 543, (d) 632.
pudic artery, 432, 564.
spleens, 506.
Acini of the liver, structure, 511.
Acromial artery inferior, 248.
cutaneous nerves, 256.
thoracic artery, 247.
Acromio-clavicular articulation, 261.
Adductor brevis, 633.
longus, 632.
magnus, 635, 659.
minimi digiti, 298.
oculi, 47.
pollicis manûs, 296.
pedis, 683.
Air-cells of the lung, 360.
Alar ligaments of the knee, 701.
Alveolar plexus, 144.
Ampullæ, membranous, 756.
of the semicircular canals, 751.
Amygdaloid lobe of cerebellum, 225.
Anastomotic artery of brachial, 270.
femoral, 624.
Anconeus muscle, 304.
Angular artery, 28.
vein, 28.
Ankle joint, 708.
Annular ligament of ankle, anterior, 690.
external, 691.
internal, 675.
of wrist, anterior, 300.
posterior, 301, 309.
Annular protuberance, 196.
Annulus of Vieussens, 338.
Anterior elastic layer of cornea, 725.
commissure, 217.
medullary velum, 226.
Anti-helix, 34.
Anti-tragus, 34.
muscle, 34.
Anus, 417.
Aorta, 343, 349.
abdominal, 482, 533.
thoracic, 349, 361.
Aortic arch, 350.
opening, 531.
plexus, 481.
sinus, 350.
Aperture of the aorta, 343.
of the cavæ, 338.
of Eustachian tube, 126.
for the femoral artery, 636.
of the heart, 338, 343.
larynx, 127.
mouth, 127.
nares, 126.
œsophagus, 128.
of the pulmonary artery, 341.
veins, 342.
thorax, 118.
Aponeurosis, epicranial, 3.
of external oblique, 442.
over femoral artery, 623.
of internal oblique, 445.
lumbar, 385.
palmar, 290.
of the pharynx, 123.
plantar, 676.
of the soft palate, 129.
temporal, 4.
of the transversalis muscle, 448
vertebral, 389.
Appendages of the eye, 31.
Appendices epiploïcæ, 470.
Appendix auriculæ, 338, 342.
cæci, 502.
vermiformis, 502.
Aqueduct of the cochlea, 754.
of Sylvius, 217.
of the vestibule, 750.

Aqueous humour, 781.
Arachnoid membrane of the brain, 178.
of the cord, 406.
Arbor vitæ cerebelli, 227.
Arch of aorta, 350.
crural or femoral, 613.
of diaphragm, 531.
palmar deep, 298.
superficial, 291.
plantar, 685.
of soft palate, 126.
Arciform fibres, 194.
Areola of the mamma, 239.
Arm, dissection of, 263.
veins of, 264.
Arter. acromialis inferior, 248.
anastomotica brachialis, 270.
magna, 624.
angularis facici, 28.
aorta abdominalis, 482, 533.
thoracica, 349, 361.
articulares inferiores, 654.
superiores, 654.
articularis azygos, 654.
auricularis posterior, 6, 80.
auditoria, 183, 758.
axillaris, 245.
basilaris, 181.
brachialis, 268.
brachio-cephalica, 351.
bronchiales, 361, 362.
buccalis, 89.
capsularis inferior, 534.
media, 522, 534.
superior, 534.
carotis communis dextra, 74.
sinistra, 118, 351.
externa, 77.
interna, 19, 103, 182.
carpi ulnaris anterior, 286.
posterior, 286.
radialis anterior, 283.
posterior, 308.
centralis retinæ, 46, 735.
cerebelli inferior, 181.
inferior anterior, 182.
superior, 182.
cerebri anterior, 182,
media, 183.
posterior, 182.
cervicalis ascendens, 71.
profunda, 71, 397.
choroidea cerebri, 182, 183.
ciliares anteriores, 46, 730.
posteriores, 46, 730.
circumflexa anterior, 248, 258.
externa, 627.
ilii interna, 454, 535, 648.
superficialis, 439, 606.
interna, 634, 648.
posterior, 248, 258.
coccygea, 645.
cochlearis, 758.
cœliaca, 485.
colica dextra, 478.
media, 478.
sinistra, 408.
comes nervi ischiadici, 645.
Arter. comes nervi phrenici, 354.
communicans cerebri anterior, 183.
posterior, 183.
palmaris, 292.
plantaris, 685.
coronaria dextra, 336.
labii inferioris, 27.
superioris, 27.
sinistra, 336.
ventriculi, 485.
corporis bulbosi, 431, 582.
cavernosi, 431, 585.
cremasterica, 453, 454.
crico-thyroidea, 79.
cystica, 487.
deferentialis, 563.
dentalis anterior, 102.
inferior, 88, 92.
superior, 89, 102.
diaphragmatica, 534.
digitales manûs, 292.
pedis, 685.
dorsales pollicis, 308.
dorsalis carpi radialis, 308.
carpi ulnaris, 286.
indicis, 309.
linguæ, 97.
pedis, 686, 694.
penis, 431, 441.
pollicis, 308.
scapulæ, 248, 263.
epigastrica, 454, 535.
superficialis, 439, 606.
ethmoidalis, anterior, 46, 144.
posterior, 46, 144.
facialis, 27, 79.
femoralis, 618, 624.
frontalis, 5, 46.
gastricæ, 485, 495.
gastro-epiploica dextra, 486.
sinistra, 485.
glutea, 563, 643.
hæmorrhoidalis inferior, 422.
hæmorrhoidalis media, 563.
superior, 480, 564, 583.
helicinæ, 581.
hepatica, 485, 513.
hyoidea lingualis, 97.
thyroideæ, 79.
hypogastrica, 561.
iliaca communis, 535.
externa, 535.
interna, 561.
ileo-colica, 478.
lumbalis, 562.
incisoria, 92.
infra-orbitalis, 89, 102.
scapularis, 248, 256.
innominata, 351.
intercostales anteriores, 254, 362,
rami anteriores, 362, 453.
posteriores, 397, 410.
intercostalis superior, 71, 363.
interossea, 286.
anterior, 288.
posterior, 307.
interosseæ manûs, 298, 308.

Arter. interosseæ pedis, 695.
intestinales, 478.
intra-spinales, 415.
ischiadica, 563, 645.
labialis inferior, 27.
lachrymalis, 33, 45.
laryngealis inferior, 162.
superior, 79, 162.
lingualis, 77, 97.
lumbales, 543.
rami anteriores, 543.
posteriores, 398.
magna pollicis manûs, 299.
pedis, 686.
malleolares, 694.
mammaria, externa, 248.
interna, 70, 253, 354, 454.
masseterica, 89.
maxillaris interna, 70, 87, 143.
mediana, 289.
mediastinæ, 253, 362.
meningea magna, 15, 88.
parva, 15, 88.
meningeæ, anteriores, 15.
posteriores, 15, 80, 181.
mesenterica inferior, 480.
superior, 476.
metacarpa radialis, 308.
ulnaris, 286.
metatarsea, 695.
musculo-phrenica, 253, 534.
mylo-hyoidea, 88.
nasalis, 46, 144.
lateralis, 28.
septi, 28.
nutritia femoris, 634.
fibulæ, 674.
humeri, 270.
tibiæ, 673.
obturatoria, 563, 637.
occipitalis, 6, 79, 397.
œsophageales, 362, 485.
ophthalmica, 19, 45.
ovariana, 534, 564.
palatina inferior, 79.
superior, 143.
palmaris profunda, 291.
palpebralis inferior, 33, 46.
superior, 33, 46.
pancreaticæ, 485.
pancreatico-duodenalis, 478, 486.
perforantes femorales, 634, 659.
mammariæ internæ, 253.
manûs, 298.
pedis, 685, 695.
pericardiacæ, 362.
perinæi superficialis, 425.
peronea, 674.
anterior, 674.
petrosa, 15.
pharyngea ascendens, 106.
phrenicæ inferiores, 534.
superiores, 354, 534.
plantaris externa, 680, 685.
interna, 679.
poplitea, 652.
princeps cervicalis, 397.
pollicis, 299.

Arter. profunda cervicis, 71, 397.
femoris, 619, 634.
inferior, 270.
superior, 270, 274.
pterygoideæ, 89.
pterygo-palatina, 144.
pudenda externa, 606, 619.
interna, 422, 431, 441, 564.
pulmonalis, 341, 348, 360.
dextra, 349.
sinistra, 349.
pylorica inferior, 486.
superior, 486.
radialis, 282, 298, 308.
indicis, 299.
ranina, 97.
receptaculi, 19.
recurrens interossea posterior, 307.
radialis, 283.
tibialis, 694.
ulnaris anterior, 286.
posterior, 286.
renales, 519, 533.
sacra media, 533, 565.
sacro-lateralis, 562.
scapularis posterior, 70, 263, 387.
sciatica, 563, 645.
sigmoidea, 480.
spermatica, 527, 534.
spheno-palatina, 143.
spinales posteriores, 180, 410.
spinalis anterior, 180, 410.
splenica, 485, 507.
sterno-mastoidea, 79.
stylo-mastoidea, 80.
subclavia dextra, 68.
sinistra, 117, 352.
sublingualis, 97.
submentalis, 79.
subscapularis, 248.
superficialis cervicalis, 387.
perinæi, 425.
volæ, 283.
supra-orbitalis, 5, 46.
scapularis, 70, 262, 387.
spinalis, 263.
tarsea, 695.
temporales profundæ, 88.
temporalis, 80.
anterior, 5.
media, 80.
posterior, 6.
superficialis, 5, 80.
thoracica acromialis, 247.
alaris, 248.
longa, 248.
suprema, 247.
thyroidea ima, 120.
inferior, 70, 120.
superior, 78, 120.
tibialis antica, 692.
postica, 673.
tonsillaris, 79.
transversalis colli, 70, 387.
faciei, 28, 80.
perinæi, 425.
pontis, 182.
pubis, 454.

Arter. tympanica, 88.
tympanica inferior, 747.
superior, 747.
ulnaris, 284, 291.
umbilicalis, 561.
uterina, 564.
vaginalis, 564.
vertebralis, 70, 171, 180.
vesicalis inferior, 563, 575.
superior, 563.
vestibuli, 758.
vidiana, 144.
Articular popliteal arteries, 654.
nerves, 655.
Articulation, acromio-clavicular, 250.
astragalo-scaphoid, 711.
astragalus to os calcis, 710.
atlo-axoidean, 172, 175.
of bones of the tympanum, 745
calcaneo-cuboid, 711.
scaphoid, 711.
of carpal bones, 318.
carpo-metacarpal, 320.
of cervical vertebræ, 172.
chondro-costal, 372.
sternal, 372.
of coccygeal bones, 595.
coraco-clavicular, 250.
of costal cartilages, 372.
costo-clavicular, 176.
vertebral, 369.
crico-arytænoid, 166.
thyroid, 165.
of cuneiform bones, 714.
cuneiform to cuboid, 714.
cuneiform to scaphoid, 714.
of dorsal vertebræ, 372.
femoro-tibial or knee, 697.
humero-cubital or elbow, 312.
ilio-femoral or hip, 659.
of lower jaw, 85.
of lumbar vertebræ, 372.
of the metacarpal bones, 320.
metacarpo-phalangeal, 322.
metatarsal, 715.
metatarso-phalangeal, 717.
occipito-atloidean, 172.
axoidean, 174.
os calcis to cuboid, 711.
to scaphoid, 711.
peroneo-tibial, 706.
phalangeal of fingers, 322.
of toes, 718.
of pubic symphysis, 599.
radio-carpal or wrist, 316.
cubital inferior, 317.
superior, 314.
sacro-coccygeal, 595.
iliac, 596.
vertebral, 595.
scaphoid to cuboid, 714.
to cuneiform, 714.
scapulo-humeral, 309.
sterno-clavicular, 176.
sternum, pieces of, 372.
tarsal transverse, 713.
tarso-metatarsal, 715.
temporo-maxillary, 85.
Articulation, thyro-arytænoid, 167.
of the thumb, 320.
tibio-tarsal or ankle, 707.
of vertebræ, 372.
Arcus externus diaphragmatis, 531.
internus diaphragmatis, 531.
Arytæno-epiglottidean folds, 161.
Arytænoid cartilages, 164.
glands, 132.
muscle, 166.
Ascending cervical artery, 71.
vein, 70.
colon, 470.
pharyngeal artery, 106.
vein, 107.
Attollens aurem, 2.
Attrahens aurem, 2.
Auditory artery, 183, 758.
tube, external, 739.
nerve, (o) 188, (d) 758.
nucleus, 196.
Auricle of the ear, 33.
Auricles of the heart, 335,
left, 342.
right, 338.
structure of, 345.
Auriculæ, 338, 342.
Auricular artery, posterior, (d) 6, (o) 80.
nerves, anterior, 8.
great, 8, 57.
inferior, 91.
posterior, 8, 36.
Auricular vein, 6, 80.
nerve of vagus, (o) 111, (d) 709.
Auriculo-temporal nerve, 8, 91
ventricular aperture, left, 343.
right, 340.
rings, 344.
Auricularis magnus nerve, 8, 57.
Axilla, 240.
dissection of, 240.
Axillary artery, 245.
glands, 243.
plexus, 249.
vein, 248.
Axis, cœliac, of artery, 485, 533.
of cochlea, 752.
thyroid, of artery, 70.
Azygos, artery, 654.
veins (o) 544, (d) 363, 640.
uvulæ muscle, 131.

Back, dissection of, 380.
Base of brain, 198.
the skull, arteries of, 15, 19.
dissection of, 12.
nerves of, 16, 20.
Basilar artery, 181.
membrane, 754.
sinus, 15.
Basilic vein, 264.
Biceps femoris muscle, 656, 699.
flexor cubiti, 267, 289, 310.
Bicuspid teeth, 133.
Bile ducts, 488, 497, 513.
structure, 501, 514.
Biventral lobe, 225.
Bladder, 572, 559

Bladder, interior of, 574.
connections of, 552, 559.
ligaments of, 549, 551.
structure of, 573.
Bones of the ear, 744.
ligaments of, 745.
muscles of, 745.
Brachial aponeurosis, 266.
artery, 268.
plexus, 72, 249.
veins, 270.
Brachialis anticus, 272, 289.
Brachio-cephalic artery, 351.
vein, left, 352.
right, 352.
Brain, base of, 198.
examination of interior, 208.
membranes of, 9, 12, 178.
origin of nerves, 184.
preservation of, 11.
removal of, 10.
vessels of, 180.
Breast, 238.
Broad uterine ligament, 557.
Bronchial arteries, (o) 362, (d) 361.
glands, 365.
veins, 361, 362.
Bronchus, left, 358.
right, 358.
structure of, 359.
Brunner's glands, 500.
Buttock, dissection of, 637.
muscles, 640.
vessels and nerves, 643, 645.
Buccal artery, 89.
nerve, 91.
Buccinator muscle, 26.
Bulb of the urethra, 555.
artery of, 431, (d) 582.
nerve of, 432.
Bulbi vestibuli, 587.
Bulbous part of the urethra, 556, 578.
Bulbus olfactorius, 185.

Cæcum coli, 502.
connections of, 470.
structure of, 503.
Calamus scriptorius, 228.
Calices of the kidney, 520.
Calciform papillæ, 149.
Canal of cochlea, 755.
of Petit, 736.
of spinal cord, 413.
of the tensor tympani, 742.
Canine teeth, 133.
Capsular arteries, inferior, 534.
middle, 522, 534.
superior, 534.
ligament of the hip, 659.
knee, 698.
shoulder, 310.
thumb, 320.
Capsule of crystalline lens, 737.
of Glisson, 510.
suprarenal, 521.
Caput coli, 502.
gallinaginis, 576.
Cardiac nerve, inferior, (o) 115, (d) 357.
Cardiac nerve, middle, (o) 115 (d) 357.
of pneumo-gastric (o) 111, 355, (d) 357.
superior, (o) 115, (d) 337, 357,
plexus, 337, 356.
veins, 336.
Carneæ columnæ, 340, 343.
Carotid artery, external, 77.
internal,(d) 19, 182,(c) 103.
left common, 118, 351.
right common, 74.
plexus, 20.
Carpal artery, radial anterior, 283.
posterior, 308.
ulnar anterior, 286.
posterior, 286.
Carpo-metacarpal articulation, 320.
Cartilage, arytænoid, 164.
cricoid, 163.
cuneiform, 164.
of the ear, 35.
thyroid, 163.
triangular of the nose, 135.
Cartilages of the eyelids, 32.
of the nose, 30.
of Santorini, 164.
of trachea, 167.
Caruncula lachrymalis, 33.
Carunculæ myrtiformes, 585.
Cauda equina, 409.
Cava, inferior, 339, 482, 536.
superior, 339.
Cavernous body, 555, 579.
artery of, (o) 431, (d) 582.
plexus, 20.
sinus, 14.
structure, 580.
Cavity of the omentum, 474.
Central artery of the retina, (o) 45, (d) 735.
ligament of cord, 407.
lobe of brain, 203.
pillar of cochlea, 752.
point of the perinæum, 426.
Centrum ovale cerebri, 208.
Cephalic vein, 265.
Cerebellar arteries, inferior, 181.
superior, 182.
Cerebellum, form of, 222.
lobes of, 224.
structure of, 226.
Cerebral artery, anterior, 182.
middle, 183.
posterior, 182.
Cerebrum, division into lobes, 202.
convolutions, 204.
form of, 198.
interior, 208.
structure, 219.
Cervical fascia, 53, 59.
ganglion, inferior, 116.
middle, 115.
superior, 114.
glands, 74.
nerves, anterior branches, 72, 170.
posterior, 170, 394.
plexus of nerves, 73.
deep branches, 73.

Cervical plexus of nerves, superficial, 57, 59, 73.
Cervicalis, ascendens artery, 71.
muscle, 391.
vein, 71.
profunda artery, (o) 71, (d) 397.
vein, 70, 398.
superficialis nerve, 57, 59.
Cervico-facial nerve, 38.
Cervix uteri, 588.
vesicæ, 553.
Chamber of the eye, anterior, 781.
posterior, 781.
Check ligaments, 174.
Cheeks, 133.
Chiasma of the optic nerves, 186.
Chondro-costal articulations, 372.
glossus muscle, 151.
sternal articulations, 372.
Chorda tympani nerve, (o) 709, (d) 92, 98.
Chordæ tendineæ, 341, 343.
vocales, 160.
Willisii, 19.
Choroid artery of the brain, 182.
coat of the eye, 726.
plexuses of the brain, 216, 230.
veins of the eye, 731.
brain, 216.
Cilia, 31.
Ciliary arteries, (o) 45, (d) 730.
ligament, 729.
muscle, 728.
processes of the choroid, 727.
of the suspensory ligament, 736.
nerves of nasal, (o) 44, (d) 731.
of lenticular ganglion, 45, 731.
Circle of Willis, 183.
Circular sinus, 14.
Circumflex artery, anterior, 248, 258.
external, 627.
internal, 634, 648.
posterior, 248, 258.
iliac artery, deep, 454, 535.
superficial, 606, 619.
nerve (o) 249, (d) 258.
Clavicular cutaneous nerves, 57, 73.
Clitoris, 584.
Coccygeal artery, 645.
muscle, 547.
nerve, 566.
Cochlea, 751.
canal of, 755.
nerve of, 758.
vessels of, 758.
Cœliac artery, 485.
plexus, 490.
Colic artery, left, 480.
middle, 478.
right, 478.
Colon, 469, 501.
course of, 470.
structure of, 503.
Columnar layer of retina, 793.
Columnæ carneæ, 340, 343.
Columns of the cord, 412.
Columns of the vagina, 586.
Comes nervi ischiatici artery, 643.
phrenici artery, 354.
Commissure, anterior, 217.
of the cerebellum, 223, 227.
of the cord, 413.
great, 209.
of the optic nerves, 186.
posterior, 217.
soft, 217.
Commissural fibres of the medulla, 194.
Communicating artery of anterior cerebral, 183.
of posterior cerebral, 183.
in the palm, 291.
peroneal nerve, 668.
Complexus muscle, 392.
Compressor of the bulb, 427.
of the nose, 21.
Conarium, 218.
Concha, 34.
Cones of the retina, 733.
Congenital hernia, 459.
Coni vasculosi, 526.
Conical papillæ, 148.
Conjoined tendon, 448.
Conjunctiva, 33.
Conoid ligament, 250.
Constrictor inferior, 123.
of the fauces, 130.
middle, 123.
superior, 124.
urethræ, 430, 435.
Conus arteriosus, 340.
Convolutions of the brain, 203, 208.
of hemisphere, 204.
of longitudinal fissure, 206.
Coraco-brachialis muscle, 268.
clavicular articulation, 250.
humeral ligament, 310.
Cordiform tendon, 530.
Cords of the abdominal wall, 462.
Cornea, 724.
structure, 724.
Cornicula laryngis, 165.
Cornua of gray crescent, 413.
of lateral ventricle, 210.
Corona glandis, 555.
radiata, 220.
Coronary vessels of the heart, 336.
of the lips, 37.
artery of the stomach, 486.
ligament of the liver, 476.
plexus of the stomach, 490.
plexuses of the heart, 337.
sinus, 336, 353.
vein of the stomach, 488.
Corpora albicantia, 200.
Arantii, 341, 344.
cavernosa, 555, 579.
geniculata, 208, 222.
Malpighiana, 507, 515.
mamillaria, 200.
olivaria, 191, 193.
pyramidalia anteriora, 191, 192.
posteriora, 191, 194.
quadrigemina, 219.

Corpora restiformia, 191, 194.
Corpus callosum, 201, 209.
dentatum cerebelli, 227.
medullæ, 193.
fimbriatum uteri, 592.
geniculatum externum, 218.
internum, 218.
Highmori, 524.
luteum, 592.
olivare, 191, 193, 219.
spongiosum urethræ, 556, 581.
striatum, 213, 222.
thyroideum, 119.
Corpuscles of Malpighi, 507, 516.
Corrugator cutis ani, 420.
supercilii muscle, 23.
Cortex of the tongue, 151.
Cortical substance of the kidney, 517.
Costo-clavicular ligament, 176.
coracoid membrane, 245.
transverse ligaments, 371.
Cotunnius, nerve of, 141.
Cotyloid ligament, 661.
Covered band of Reil, 208.
Cowper's glands, 430.
Cranial aponeurosis, 3.
nerves, 16, (o) 134.
Cremaster muscle, 446.
Cremasteric artery, 453, 454.
fascia, 446.
Cribriform fascia, 607.
Crico-arytænoid articulation, 166.
muscle, lateral, 156.
posterior, 155.
thyroid articulation, 165.
membrane, 166.
muscle, 155.
Cricoid cartilage, 163.
Crista vestibuli, 750.
Crucial ligaments, 701.
Crura cerebelli, 226.
cerebri, 198, 222.
of the diaphragm, 530.
of the fornix, 212.
Crural arch, 613.
deep, 453, 613.
canal, 614.
hernia, 465, 615.
nerve, (o) 542, (d) 628.
ring, 464, 615.
sheath, 464, 613.
Crypts of Lieberkühn, 498.
Crystalline capsule, 737.
lens, 737.
structure, 737.
Cuneiform cartilages, 165.
Cupola cochleæ, 752.
Curve of the urethra, 555.
Cutaneous nerves of the abdomen, 438.
of the arm, 265.
of the back, 381.
of the buttock, 638.
of the face, 38.
of the foot, back, 689.
sole, 676.
of the forearm, 278.
of the hand, back, 278.
of the hand, palm, 290.
Cutaneous nerves of the head, 6.
of the leg, back, 666.
front, 689.
of the neck, behind, 381.
fore part, 59.
of the perinæum, 422, 425.
of the shoulder, 256.
of the thigh, front, 608.
of the thorax, 238.
Cystic artery, 487.
duct, 515.
plexus of nerves, 490.

Dartoid tissue, 440.
Decussation of the oblong medulla, 194.
Deep cervical artery, (o) 71, (d) 397.
crural arch, 453, 613.
transverse muscle of perinæum, 427, 434.
Deferential artery, 583.
Deltoid ligament, 708.
muscle, 257.
Dens sapientiæ, 133.
Dental artery, anterior, 102.
inferior, 88, 92.
superior, 89, 102.
nerve, anterior, 101.
inferior, 91.
posterior, 101.
Dentate, lamina, 214.
ligament, 407.
Denticulate lamina, 754.
Depressor anguli oris, 26.
epiglottidis, 157.
labii inferioris, 25.
alæ nasi, 22.
Descendens noni nerve, 76, 113.
Descending colon, 470.
Diaphragm, 327, 528.
arteries of, 534.
plexus of, 400.
Digastric muscle, 75.
nerve, 36.
Digital arteries of plantar, 685.
of radial, 299.
of tibial, anterior, 686.
of ulnar, 292.
nerves of median, 293.
of plantar, 680.
of radial, 278.
of ulnar, 292.
Dilator of the nose, 22.
of the pupil, 729.
Discus proligerus, 591.
Dissection of the abdomen, 436.
of the abdominal cavity, 466.
of the anterior commissure, 217.
of the arm, 236, 263.
of the axilla, 240.
of the back, 380.
of the base of the skull, 12.
of the brain, membranes, and nerves, 179.
of the buttock, 637.
of the cardiac plexus, 356.
of the carotid artery, internal, 103.

Dissection of the carotid plexus, 20.
of the cerebellum, 222.
of the cerebrum, 198.
of the corpus callosum, 201, 209.
of the corpus striatum, 213, 222.
of the crus cerebri, 198.
of the external ear, 33, 739.
of the internal ear, 741.
of the eighth nerve, 107.
of the eye, 722.
lids, 31.
of the face, 20.
of fascia lumborum, 385.
of femoral hernia, 463, 612.
of the fifth ventricle of the brain, 212.
of the foot, back, 689.
sole, 675.
of the forearm, 276.
back, 301.
front, 276.
of the fourth ventricle, 227.
of the glosso-pharyngeal nerve, 109.
of the hand, back, 277.
palm, 289.
of the head, external parts, 1.
internal parts, 9.
of the heart, 333.
of the hypogastric plexus, 481.
of the inferior maxillary nerve, 89.
of the inguinal hernia, 455.
of the internal maxillary artery, 87.
of Jacobson's nerve, 109, 747.
of the labyrinth, 749.
of the larynx, 154.
cartilages, 162.
muscles, 154.
nerves, 161.
of the lateral ventricles, 209.
of the left side of the neck, 116.
of the leg, back, 665.
front, 688.
of the ligaments of atlas and axis, 172.
of the ligaments of atlas and occiput, 172.
of the ligaments of axis and occiput, 174.
of the ligaments of clavicle and scapula, 260.
of the ligaments of hip joint, 659.
of the ligaments of jaw, 85.
of the ligaments of lower limb, 697.
of the ligaments of pelvis, 595.
of the ligaments of ribs, 276.
of the ligaments of shoulder, 309.
of the ligaments of upper limb, 309.
of the ligaments of the vertebræ, 373.
of the lower limb, 697.
of Meckel's ganglion, 139.
of the medulla oblongata, 189.
of the neck, 51.
Dissection of the neck, anterior triangle, 59.
left side, 116.
posterior triangle, 53.
of the ninth nerve, 112.
of the nose, 134.
of the ophthalmic of the fifth nerve, 18, 40.
of the orbit, 39.
of the otic ganglion, 146.
of the pelvis, female, 556.
side view, 557.
of the pelvis, male, 545.
side view, 546.
of the perinæum, female, 433.
male, 417.
of the pharynx, 121.
of the pneumo-gastric nerve, 107, 354, 491.
of the pons, 196.
of the popliteal space, 651.
of the portio dura nerve, 36, 144.
of the prevertebral muscles, 168.
of the pterygoid region, 82.
of the sacral plexus, 566.
of the saphenous opening, 612.
of the semilunar ganglia, 489.
of the shoulder, 256.
of the soft palate, 128.
of the solar plexus, 489.
of the spinal cord, 409.
accessory nerve, 107.
of the subclavian artery, 65.
of the submaxillary region, 93.
of the superior maxillary nerve, 100.
of the testis, 523.
of the thigh, back, 650, 656.
front, 604.
of the third ventricle, 216.
of the thorax, 326.
of the tongue, 148.
of the triangular space of the thigh, 616.
of the tympanum, 741.
vessels and nerves, 747.
of the upper limb, 236.
of the vena cava inferior, 482, 536.
of the vidian nerve, 142.
Dorsal artery of the foot, 686, 694.
of the penis, 431, (d) 441.
of the tongue, 97.
of the scapula, (o) 248, (d) 263.
nerves, anterior branches, 253, 368, 409.
posterior branches, 396, 409.
cutaneous of the hand, 278.
of the penis, (o) 432, (d) 441.
Ductus ad nasum, 51.
arteriosus, 349.
communis choledochus, 488, 497, 501.
cysticus, 515.
ejaculatorius, 572.
hepaticus, 488, 514.
lymphaticus, 71, 366.
pancreaticus, 505.
reuniens, 756.

Ductus Riviniani, 99.
Stenonis, 29.
thoracicus, 117, 365, 540.
venosus, 510.
Whartonii, 93, 99.
Duodenum, connections, 482.
peritoneum of, 475.
Dura mater, 9, 12.
of the cord, 404.
nerves of, 16, 407.
vessels of, 15, 407.

Ear, external, 33, 739.
internal, 741.
Eighth nerve, 19, (o) 188.
Ejaculator urinæ, 426.
Elastic layers of cornea, 725.
Elbow joint, 312.
Eminentia collateralis, 211.
teres, 229.
Encephalon, 179.
Endocardium, 348.
Endolymph, 756.
Ependyma, ventriculorum, 210.
Epididymis, 526.
Epigastric artery, 454, 535.
superficial, 439, 619.
region of the abdomen, 467.
veins, 464.
Epiglottidean gland, 161.
Epiglottis, 165.
Erector clitoridis, 434.
penis, 426.
spinæ, 391.
Ethmoidal arteries, 46.
Eustachian tube, cartilaginous part, 126.
osseous part, 743.
valve, 339.
Extensor carpi radialis brevis, 303.
longus, 302.
carpi ulnaris, 304.
digiti minimi, 304.
digitorum brevis, 695.
communis, 303.
longus pedis, 692.
indicis, 305.
ossis metacarpi, 305.
proprius pollicis, 691.
primi internodii pollicis, 305.
secundi internodii pollicis, 305.
External cutaneous nerves of arm, 266, 278.
of thigh, (o) 542, (d) 609.
saphenous nerve, 655, 668, 690.
vein, 466, 689.
Eye-ball, 722.
brows, 31.
lashes, 31.
lids, 31.
muscles of, 32.
nerves of, 33.
structure, 31.
vessels, 33.

Face, dissection of, 20.
Facial artery, (d) 27, (o) 79.
nerve, (d) 36, (c) 645, (o) 188.
Falciform ligament of the liver, 478.
Falciform border of saphenous opening, 612.
Fallopian tube, 559, 592.
Falx cerebelli, 12.
cerebri, 10.
Fascia, axillary, 237.
brachial, 266.
cervical, deep, 53, 59.
costo-coracoid, 245.
cremasteric, 446.
cribriform, 607.
of the forearm, 279.
iliac, 464, 539.
intermuscular of the humerus, 274.
of the thigh, 627.
lata, 610, 651.
of the leg, 668, 690.
lumborum, 385.
obturator, 546.
palmar, 290.
pelvic, 546.
perinæal, deep, 428,
superficial, 425.
plantar, deep, 676.
propria, 616.
recto-vesical, 549.
spermatic, 458.
temporal, 4.
transversalis, 451, 463.
Fasciculus teres, 229.
Femoral artery, 618, 624.
hernia, 463, 615.
ligament, 612.
vein, 619, 624.
Femoro-tibial articulation, 697.
Fenestra ovalis, 741.
rotunda, 741.
Fibres of the cerebrum, 220.
of the cerebellum, 227.
of Müller, 734.
Fibro-cartilage. See Interarticular.
of heart, 345.
of tongue, 150.
Fibrous coat of eye, 723.
Fifth nerve, 17, 187.
ventricle of brain, 212.
Filiform papillæ, 148.
Fillet of the corpus callosum, 209.
of the olivary body, 194, 197, 210.
Filum terminale, 407.
Fimbriæ of the Fallopian tube, 592.
First nerve, (o) 135, (c) 16, (d) 138.
Fissure, longitudinal, 201.
parieto-occipital, 203, 207.
of Rolando, 203.
of Sylvius, 202.
transverse of brain, 214.
Fissures of Santorini, 35.
of the cord, 412.
of the cerebrum, 202.
Flexor accessorius muscle, 682.
brevis minimi digiti, 298.
pedis, 685.
carpi radialis, 281, 301.
ulnaris, 282.
digitorum brevis pedis, 678.
longus pedis, 672, 681
profundus, 288, 294.
sublimis, 284, 294.

Flexor pollicis longus, 288, 295.
pedis, 671, 682.
brevis, 296.
pedis, 683.
Flocculus cerebelli, 225.
Follicles, Meibomian, 32.
ceruminous, 740.
solitary, 493, 504.
Foot, dorsum, 688.
sole, 675.
Foramen of Monro, 213.
ovale, 338.
for vena cava, 531.
of Winslow, 474.
Foramina Thebesii, 338.
Forearm, dissection of, 276.
cutaneous nerves, 278.
veins, 277.
Fornix, 212.
Fossa, ischio-rectal, 419.
navicular of the urethra, 578.
of the pudendum, 584.
ovalis, 338.
Fossæ of abdominal wall, 462.
Fourth nerve, (o) 187, (c) 16, (d) 40.
ventricle, 227.
Fovea, centralis, 732.
hemispherica, 750.
semi-elliptica, 750.
Foveæ of fourth ventricle, 229.
Frænulum labii, 584.
Frænum linguæ, 148.
præputii, 555.
Frontal artery, 5, 46.
nerve, 40.
lobe, 203.
vein, 6.
Fungiform papillæ, 148.
Funiculus gracilis, 191.
lateralis, 191.

Galactophorus ducts, 239.
Galen, veins of, 216.
Gall bladder, 514.
structure, 514.
Ganglia, cervical, inferior, 116, 121.
middle, 115, 121.
superior, 114, 121.
lumbar, 543.
sacral, 568.
semilunar, 490.
of spinal nerves, 409.
thoracic, 365.
Ganglion of the vagus, 110.
Gasserian, 18.
impar, 568.
jugular, 109.
lenticular, 45.
Meckel's, 141.
ophthalmic, 45.
otic, 146.
petrosal, 109.
spheno-palatine, 141.
submaxillary, 97.
thyroid, 115.
Gastric arteries, 485.
vein, 488.
Gastro-colic omentum, 474.
Gastro-epiploïc arteries, 485, 486.
vein, 488.
hepatic omentum, 474.
Gastrocnemius muscle, 668.
Gemellus inferior muscle, 647.
superior muscle, 647.
Geniculate bodies, 208, 222.
Genio-hyo-glossus, 96, 151.
hyoid muscle, 96.
Genital organs, 555, 584.
Genito-crural nerve, (o) 542, (d) 453, 609.
Gimbernat's ligament, 444, 613.
Gland, lachrymal, 40.
parotid, 28.
prostate, 553, 569.
sublingual, 99.
submaxillary, 93.
Glands, arytænoid, 132.
axillary, 243.
Bartholine's, 588.
bronchial, 365.
Brunner's, 500.
cardiac, 365.
ceruminous, 740.
cervical, 57, 58.
concatenate, 58.
Cowper's, 430, 653.
Haver's, 663.
inguinal, 440, 606.
intercostal, 365.
intestinal, 480.
labial, 133.
laryngeal, 161.
lingual, 152.
lumbar, 540.
mammary, 238.
mediastinal, 365.
Meibomian, 32.
mesenteric, 479.
molar, 30.
œsophageal, 365.
of Pacchioni, 9.
pelvic, 569.
Peyer's, 499.
popliteal, 655.
solitary, 498, 504.
sternal, 365.
tracheal, 365.
Glans of the clitoris, 584.
of the penis, 555.
Glaserian-fissure, 741.
Glenoid ligament, 310.
Glisson's capsule, 510.
Globus major epididymis, 526.
minor epididymis, 526.
Glomerulus, 518.
Glosso-pharyngeal nerve, (o) 188, (d) 109, 153.
nucleus, 196.
Glottis, 158.
Gluteal artery, (o) 563, (d) 643.
nerve, superior, 541, 644.
nerves, inferior, 646.
Gluteus maximus muscle, 640.
medius muscle, 642.
minimus muscle, 644.
Graafian vesicles, 591.
Gracilis muscle, 631.

Granular layer of retina, 734.
Gray commissure of the cord, 413.
crescent of the cord, 413.
substance of the corpus striatum, 213.
of the medulla oblongata, 194, 229.
of the third ventricle, 217.
tubercle of Rolando, 195.
Great omentum, 474.
Gustatory nerve, 92, (d) 97, 155.
Gyrus fornicatus, 206.

Hæmorrhoidal artery, inferior, 422.
middle, 563.
superior, (o) 480, 564, (d) 583.
nerve, inferior, 422.
plexus, 568.
veins, 565.
Ham, 651.
Hamulus laminæ spiralis, 753.
Hand, dissection of, 289.
Head, dissection of, 1.
Heart, 333.
constituents, 334.
dissection of, 338.
position, 334.
structure of, 344.
Helicine arteries, 581.
Helicis major muscle, 34.
minor muscle, 34.
Helicotrema, 753.
Helix, 34.
Hepatic artery, 485, (d) 513.
cells, 511.
ducts, 488, (o) 511.
plexus, 490.
veins, 513, 537.
Hernia, crural or femoral, 465, 615.
inguinal, external, 456.
internal, 400.
umbilical, 451.
Hiatus cochleæ, 753.
Hip joint, 659.
Hippocampus major, 214.
minor, 214.
Hollow before elbow, 280.
Humero-cubital articulation, 312.
Hunter's canal, 624.
Hyaloid membrane, 735.
Hymen, 585.
Hyo-glossus muscle, 95, 151.
glossal membrane, 150.
Hyoid bone, 163.
Hypochondriac region of abdomen, 467.
Hypogastric artery, 561.
plexus of nerves, 481.
region of the abdomen, 467.
Hypoglossal nerve, (o) 189, (c) 112, (d) 76, 99.
nucleus, 195.

Ileo-cæcal valve, 503.
Ileo-colic artery, 478.
valve, 503.
Ileum intestine, connections of, 469.
structure of, 495.
Iliac artery, common, 535.
external, 535.
Iliac artery, internal, 561.
fascia, 539.
region of the abdomen, 467.
vein, common, 536.
external, 536.
internal, 565.
Iliacus muscle, 538, 636.
Ilio-costalis, 391.
femoral articulation, 659.
hypogastric nerve, (o) 542, 450, 638.
inguinal nerve, (o) 542, (d) 451, 608.
lumbar artery, 562.
Incisor branch of nerve, 92.
teeth, 133.
Incus, 744.
Indicator muscle, 306.
Infantile hernia, 459.
Inferior cornu of the lateral ventricle, 211.
maxillary nerve, (o) 18, (d) 89.
Infra-costal muscles, 368.
orbital artery, 89, 102.
nerves, 38, 101.
vein, 102.
scapular artery, 248, 256.
trochlear nerve, 44.
Infra-spinatus muscle, 259.
Infundibulum of the brain, 200.
Inguinal canal, 456.
glands, 440, 606.
hernia, external, 456.
internal, 459.
region of the abdomen, 467.
Innominate artery, 351.
veins, 352.
Interarticular cartilage of the jaw, 85.
of the hip, 662.
of the knee, 703.
of the ribs, 370.
of the scapula, 261.
sacro-iliac, 596.
sterno-clavicular, 176.
of the symphysis pubis, 599.
of the vertebræ, 374.
of the wrist, 317.
Interclavicular ligament, 176.
Intercolumnar fascia, 443.
fibres, 443.
Intercostal arteries, anterior branches, 254, 362, 453.
posterior branches, 397, 415.
artery, superior, (o) 71, (d) 353.
muscle, external, 251, 368.
internal, 252, 368.
nerves, 253, 368, 450.
cutaneous, anterior, 238.
lateral, 238.
veins, superior, 363.
Intercosto-humeral nerve, (o) 369, (d) 238, 266.
Intermediate tract, 414.
Intermuscular septa of the arm, 274.
of the foot, 677.
of the thigh, 627.
Internal cutaneous nerve of arm, 249, 266, 271.

Internal cutaneous nerve of thigh, (o) 628, (d) 609.
saphenous vein, 608, 689.
nerve, 655, 668, 690.
Interosseous arteries of the foot, 695.
of the hand, 298, 308.
artery, anterior, 258, 288.
posterior, 307.
ligament of the arm, 314.
of the leg, 706.
muscles of the foot, 687.
of the hand, 299.
nerve, anterior, 275, 289.
posterior, 308.
Interspinal muscles, 399.
Intertransverse muscles, 170, 400.
Intervertebral ganglia, 409.
substance, 374.
Intestinal arteries, 478.
canal divisions, 469.
structure, 495, 503.
Intestine, large, 469, 501.
small, 469, 495.
Intra-spinal arteries, 415.
veins, 416.
Iris, 729.
nerves of, 730.
structure of, 729.
vessels of, 730.
Ischio-rectal fossa, 419.
Island of Reil, 203.
Isthmus faucium, 127.
of the thyroid body, 119.
of the uterus, 589.
Iter a tertio ad quartum ventriculum, 217.
ad infundibulum, 217.

Jacob's membrane, 732.
structure, 733.
Jacobson's nerve, (o) 109, (d) 748.
Jejunum, connections of, 469.
structure, 495.
Joint, ankle, 707.
elbow, 312.
great toe, 715.
hip, 659.
knee, 697.
lower jaw, 85.
shoulder, 309.
thumb, 320.
wrist, 316.
Jugular ganglion, 109.
vein, anterior, 62.
external, 29, 53.
internal, 75, 106.

Kidney, 515.
connections of, 471.
structure, 517.
vessels of, 519.
Knee of the corpus callosum, 201.
joint, 697.

Labia pudendi externa, 584.
interna, 585.
Labial glands, 133.
artery, inferior, 27.
nerve, 92.
Labyrinth, 749.
lining of, 751.
membranous, 756.
osseous, 749.
Lachrymal artery, 33, 45.
canals, 50.
duct, 51.
gland, 40.
nerve, 41.
point, 31, 50.
sac, 51.
Lactiferous ducts, 239.
Lacunæ of the urethra, 578.
Lamina cinerea, 201.
dentata, 214.
reticularis, 756.
spiralis cochleæ, 753.
Laminæ of cerebellum, 224.
of the lens, 738.
Large intestine, connections, 459.
structure and form of, 501.
Laryngeal arteries, 162.
nerve, external, 111.
inferior, (o) 112, 355, (d) 161.
superior, (o) 111, (d) 162
pouch, 159.
Larynx, 154.
aperture of, 127, 158.
cartilages of, 163.
interior of, 158.
ligaments, 165.
muscles, 154.
nerves, 161.
ventricle, 159.
vessels, 162.
Lateral column of the medulla, 191, 193.
of the cord, 413.
Lateral sinus, 13.
ventricles, 210.
Latissimus dorsi, 250, 384.
Laxator tympani, 746.
Leg, dissection of the back, 665.
front, 688.
Lens of the eye, 737.
structure of, 737.
Lenticular ganglion, 45.
Levator anguli oris, 26.
scapulæ, 386.
ani, 421, 548.
glandulæ thyroideæ, 119.
labii superioris, 25.
alæque nasi, 22.
inferioris, 25.
palati, 129.
palpebræ superioris, 42.
Levatores costarum, 403.
Lieberkühn's crypts, 498.
Ligament of the lung, 328.
Ligaments of the bladder, 549, 551.
of the larynx, 165
of the ovary, 559.
of the pinna, 35.
of the uterus, 557.
Ligament, acromio-clavicular, 261.
alar of the knee, 701.
annular, anterior of the ankle, 690.

Ligament, annular, external of the ankle, 691.
internal of the ankle, 675.
anterior of the wrist. 300.
posterior of the wrist, 301, 309.
anterior, special, of ankle, 708.
of elbow joint, 313.
of knee joint, 700.
of wrist joint, 316.
of carpus, 318.
astragalo-scaphoid, 711.
atlo-axoid, anterior, 172.
posterior, 172.
transverse, 175.
calcaneo-astragaloid, 710.
cuboid, 710.
scaphoid, 711.
capsular of the hip, 659.
of the knee, 698.
of the shoulder, 310.
of the thumb, 320.
carpal, dorsal, 318.
palmar, 318.
carpo-metacarpal, 320.
chrondo-sternal, 372.
common, anterior, of vertebræ, 373.
common posterior, 373.
conoid, 260.
coraco-acromial, 260.
clavicular, 260.
humeral, 310.
costo-clavicular, 176.
coracoid, 245.
transverse, anterior, 371.
middle, 371.
posterior, 371.
vertebral, 370.
xiphoid, 372.
cotyloid, 661.
crico-thyroid, 166.
crucial, 701.
deltoid, 708.
dorsal of the carpus, 318.
of Gimbernat, 444, 613.
glenoid, 310.
ilio-femoral, 660.
lumbar, 598.
interarticular, of the clavicle, 176.
of the hip, 662.
of the jaw, 85.
of the knee, 703.
of the pubes, 599.
of the ribs, 370.
of the wrist, 317.
interclavicular, 176.
interosseous of astragalus, and os calcis, 701.
of carpus, 318.
of cuneiform bones, 714.
Ligament, interosseous of metacarpal bones, 320.
of metatarsal bones, 715.
of radius and ulna, 314.
of the scaphoid and cuboid, 714.
of the tibia and fibula, 706.
interosseous, inferior, of the tibia and fibula, 707.
interspinal, 377.
intertransverse, 377.
intervertebral, 374.
lateral, external of the ankle, 708.
internal, 708.
external of the carpus, 319.
internal, 319.
external of the elbow, 312.
internal, 312.
phalangeal of the foot, 718.
phalangeal of the hand, 323.
external of the jaw, 85.
internal, 85.
external of the knee, 699.
internal, 699.
external of the wrist, 316.
internal, 316.
long plantar, 712.
metacarpal, dorsal, 320.
palmar, 320.
metatarsal, dorsal, 715.
plantar, 715.
mucous, 701.
obturator, 598.
occipito-atloid, anterior, 172.
posterior, 173.
occipito-axoid, 174.
odontoid, 174.
orbicular of the radius, 314.
of the patella, 700.
palmar of carpus, 318.
peroneo-tibial, 706.
of Poupart, 444, 613.
posterior of ankle, 708.
of carpus, 318.
of elbow, 313.
of knee, 699.
of scapula, 262.
of wrist, 316.
proper of the scapula, 262.
pubic anterior, 599.
superior, 599.
round of the hip, 662.
round of the radius and ulna, 315.
sacro-coccygeal, anterior, 596.
posterior, 596.
sacro-iliac, anterior, 596.
posterior, 596.
sacro-sciatic, large, 597, 650.
small, 597, 650.
sacro-vertebral, 595.
of the scapula, anterior, 262.
posterior, 262.

Ligament, sterno-clavicular, 176.
stylo-hyoid, 103.
maxillary, 85.
subpubic, 599.
supraspinous, 377.
suspensory of penis, 440.
tarso-metatarsal, dorsal, 716.
lateral, 716.
plantar, 716.
thyro-arytænoid, 167.
epiglottidean, 167.
hyoid, 165.
tibio-tarsal, 708.
transverse of the atlas, 175.
of the fingers, 291.
transverse of the hip, 662.
of the knee, 703.
of metacarpus, 299.
of metatarsus, 686.
of the toes, 677.
trapezoid, 260.
triangular of the abdomen, 444.
of the urethra, 428.
of Winslow, or posterior, 699.
Ligamentum arcuatum, 531.
denticulatum, 406.
ductûs arteriosi, 345.
latum pulmonis, 328.
longum plantæ, 712.
mucosum, 701.
nuchæ, 383.
patellæ, 700.
spirale, 754.
subflavum, 376.
teres, 662.
Limb, upper, 236.
lower, 604.
Limbus cochleæ, 754.
luteus, 732.
Limiting membrane of retina, 734.
Linea alba, 443.
semilunaris, 450.
Lineæ transversæ, 449.
Lingual artery, 77, 97.
glands, 152.
nerve, 92, 97, 153.
vein, 97.
Lingualis muscles, 152.
Lips, 133.
Liquor Cotunnii, 751.
Lithotomy, parts cut, 432.
Liver, 507.
connections of, 471.
ligaments, 476.
structure, 510.
vessels, 512.
Lobes of the cerebellum, 224.
of the cerebrum, 203.
Lobules of the testis, 525.
of the liver, 510.
Lobulus auris, 34.
caudatus, 509.
quadratus, 508.
Spigelii, 509.
Locus niger, 200.
perforatus anticus, 201.
posticus, 200.
Longissimus dorsi, 391.
Longitudinal fibres of the brain, 201.
fissure of the liver, 509.
sinus, inferior, 13.
superior, 10.
Longus colli muscle, 168.
Lumbar aponeurosis, 385.
arteries, 543.
anterior branches, 544.
posterior branches, 398.
ganglia, 543.
glands, 540.
nerves, anterior branches, 541.
posterior branches, 398, 415.
plexus, 541.
region of the abdomen, 467.
veins, 537, 544.
Lumbo-sacral nerve, 541.
Lumbricales of the foot, 682.
of the hand, 295.
Lungs, 358.
connections, 330.
physical characters, 358.
structure, 359.
vessels and nerves, 360.
Lymphatic duct, 117, 365.
right, 71, 366.
Lymphatics of the arm, 265.
of the axilla, 243.
of the groin, 440, 606.
of the lungs, 361.
of the mesentery, 479.
of the neck, 58.
of the pelvis, 569.
of the popliteal space, 655.
of the thorax, 365.
Lyra, 212.

Malleolar arteries, 694.
Malleus, 744.
muscles of, 745.
Malpighian corpuscles of spleen, 507.
of kidney, 518.
Mamillæ of the kidney, 516.
Mamma, 238.
structure of, 239.
Mammary artery, internal, (o) 70, (c) 253, 354, 454.
gland, 238.
Masseter muscle, 81.
Masseteric artery, 89.
nerve, 90.
Mastoid cells, 742.
Maxillary artery, internal, 87, 143.
nerve, inferior, (o) 18, (d) 89.
superior, 18, 100.
vein, internal, 89.
Meatus auditorius externus, 739.
nerves of, 740.
vessels of, 740.
urinarius, 578.
Meatuses of the nose, 135.
Meckel's ganglion, 141.
Median basilic vein, 264.
cephalic vein, 264.
nerve, (o) 249, (c) 270, (d) 287, 292.
vein, 264, 277.
Mediastinal arteries, 253, 362.
Mediastinum of thorax, 328.

Mediastinum of testis, 524.
Medulla oblongata, 190.
gray matter of, 194, 229.
Medulla spinalis, 411.
Medullary substance of the kidney, 516.
velum, anterior, 226.
posterior, 226.
Meibomian follicles, 32.
Membrana basilaris, 754.
granulosa, 591.
pigmenti, 735.
pupillaris, 729.
reticularis, 756.
sacciformis, 318.
tympani, 743.
Membrane of Corti, 755.
of Demours, 725.
hyaloid, 735.
Jacob's, 732.
of the labyrinth, 751.
of Reissner, 754.
Membranes of the brain, 9, 178.
of spinal cord, 404.
Membranous labyrinth, 756.
part of the cochlea, 754.
part of the urethra, 578.
Meningeal artery, anterior, 15.
middle, 15, 88.
posterior, 15, 80, 181.
small, 15, 88.
nerves, 16.
Mesenteric artery, inferior, 480.
superior, 477.
glands, 479.
plexus, inferior, 481.
superior, 481.
vein, inferior, 480.
superior, 478.
Mesentery, 475.
Meso-cæcum, 475.
colon, left, 475.
right, 475.
transverse, 475.
rectum, 475, 550.
Metacarpal arteries, 286, 308.
Metatarsal artery, 695.
Mitral valve, 343.
Modiolus of the cochlea, 752.
Molar teeth, 133.
glands, 30.
Mons Veneris, 584.
Motor oculi nerve, (o) 187, (c) 16, (d) 43, 47.
Mouth, cavity of, 132.
Mucous ligament, 701.
Multifidus spinæ muscle, 400.
Muscularis mucosæ, 496.
Musculi papillares, 340, 343.
pectinati, 338, 342.
Musculo-phrenic artery, 253, 534.
cutaneous nerve, (o) 696, (d) 689.
of the arm, (o) 249, (c) 272, (d) 278.
spiral nerve, 249, 275.
Musc. abductor digiti minimi, 297.
digiti minimi pedis, 678.
indicis, 299.
pollicis, 295.
Musc. abductor pollicis pedis, 677.
accessorius pedis, 682.
ad sacro-lumbalem, 391.
adductor brevis, 633.
digiti minimi, 298.
longus, 632.
magnus, 635, 659.
pollicis manûs, 296.
pedis, 683.
anconeus, 304.
anti-tragicus, 34.
arytænoideus, 156.
attollens aurem, 2.
attrahens aurem, 2.
azygos uvulæ, 131.
biceps femoris, 656, 699.
flexor, cubiti, 267, 289, 310.
brachialis anticus, 272, 289.
buccinator, 26.
cervicalis ascendens, 391.
chondro-glossus, 151.
ciliaris, 728.
circumflexus palati, 129.
coccygeus, 547.
complexus, 392.
compressor naris, 21.
constrictor inferior, 123.
isthmi faucium, 130.
medius, 123.
superior, 124.
urethræ, 430, 435.
coraco-brachialis, 268.
corrugator cutis ani, 420.
supercilii, 23.
cremastericus, 446.
crico-arytænoideus lateralis, 156.
posticus, 155.
thyroideus, 156.
deltoides, 257.
depressor anguli oris, 26.
epiglottidis, 157.
depressor labii inferioris, 25.
alæ nasi, 22.
diaphragma, 528, 369.
digastricus, 75.
dilatator naris, 22.
pupillæ, 729.
ejaculator urinæ, 426.
erector clitoridis, 434.
penis, 426.
spinæ, 391.
extensor carpi radialis brevior, 303.
longior, 302.
ulnaris, 304.
brevis digitorum pedis, 695.
digiti minimi, 304.
digitorum communis, 303.
indicis, 306.
longus digitorum pedis, 692.
ossis metacarpi pollicis, 305.
pollicis proprius, 691.
primi internodii pollicis, 306.
secundi internodii pollicis, 306.
flexor accessorius, 682.
brevis digiti minimi, 298.
brevis digiti minimi pedis, 685.
carpi radialis, 281, 301.

Musc. flexor carpi ulnaris, 282.
digitorum brevis pedis, 678.
longus pedis, 672, 681.
profundus, 287, 294.
sublimis, 284, 294.
pollicis longus, 288, 295.
pedis, 671, 682.
pollicis brevis, 296.
pedis, 683.
gastrocnemius, 668.
gemellus inferior, 647.
superior, 647.
genio-hyo-glossus, 96, 151.
hyoideus, 96.
glosso-pharyngeus, 152.
gluteus maximus, 640.
medius, 642.
minimus, 644.
gracilis, 631.
helicis major, 35.
minor, 35.
hyo-glossus, 95, 189.
iliacus, 538, 636.
ilio-costalis, 391.
indicator, 306.
infra-costalis, 368.
infra-spinatus, 259.
intercostales externi, 251, 368.
interni, 252, 368.
interossei manûs dorsales, 299.
palmares, 299.
pedis dorsales, 687.
plantares, 687.
interspinales, 399.
intertransversales, 170, 399.
kerato-cricoideus, 156.
latissimus dorsi, 250, 384.
laxator tympani, 746.
levator anguli oris, 26.
scapulæ, 386.
ani, 421, 548.
glandulæ thyroideæ, 119.
labii superioris, 25.
alæ nasi, 22.
labii inferioris, 25.
palati, 129.
palpebræ, 42.
uvulæ, 131.
levatores costarum, 402.
linguales, 152.
longissimus dorsi, 391.
longus colli, 168.
lumbricales manûs, 295.
pedis, 682.
mallei externus, 746.
internus, 746.
massetericus, 81.
multifidus spinæ, 400.
mylo-hyoideus, 93.
obliquus abdominis externus, 441.
internus, 445.
capitis inferior, 399.
superior, 399.
oculi inferior, 48.
superior, 42.
obturator externus, 636, 648.
internus, 594, 647.
Musc. occipito-frontalis, 2.
omo-hyoideus, 64, 386.
opponens digiti minimi, 298.
pollicis, 296.
orbicularis oris, 24.
palpebrarum, 23.
orbitalis, 50.
palato-glossus, 130, 151.
pharyngeus, 130.
palmaris brevis, 290.
longus, 282.
pectineus, 631.
pectoralis major, 243, 244.
minor, 244.
peroneus brevis, 697.
longus, 688, 696.
tertius, 692.
plantaris, 670.
platysma myoides, 52, 58.
popliteus, 671, 699.
pronator quadratus, 288.
radii teres, 280.
psoas magnus, 537, 636.
parvus, 538.
pterygoideus externus, 84.
internus, 84.
pyramidalis abdominis, 450.
nasi, 21.
pyriformis, 594, 644.
quadratus femoris, 648.
lumborum, 539.
rectus abdominis, 448.
capitis anticus major, 169.
minor, 169.
lateralis, 113.
posticus major, 398.
minor, 398.
femoris, 625, 644.
oculi externus, 47.
inferior, 47.
internus, 47.
superior, 42.
retrahens aurem, 2.
rhomboideus major, 386.
minor, 386.
risorius Santorini, 26.
rotatores dorsi, 401.
sacro-lumbalis, 391.
salpingo-pharyngeus, 125.
sartorius, 621.
scalenus anticus, 67.
medius, 67.
posticus, 67.
semi-spinalis colli, 399.
dorsi, 399.
semi-membranosus, 658, 699.
semi-tendinosus, 656.
serratus magnus, 250.
posticus inferior, 388.
superior, 388.
soleus, 699.
sphincter ani externus, 421.
internus, 421.
pupillæ, 729.
vaginæ, 434.
spinalis dorsi, 390.
splenius capitis, 389.
colli, 389.

Musc. stapedius, 746.
sterno-cleido-mastoideus, 62.
hyoideus, 64.
thyroideus, 64.
stylo-glossus, 95, 151.
hyoideus, 76.
pharyngeus, 102.
subanconeus, 275.
subclavius, 245.
subcrureus, 627.
subscapularis, 255.
supinator radii brevis, 307.
longus, 301.
supraspinatus, 262.
temporalis, 4, 82.
tensor palati, 129.
tarsi, 49.
tympani, 746.
vaginæ femoris, 625.
teres major, 259.
minor, 259.
thyro-arytænoideus, 157.
hyoideus, 65.
tibialis anticus, 691.
posticus, 672, 687.
trachelo-mastoideus, 391.
tragicus, 34.
transversalis abdominis, 447.
colli, 391.
transversus auris, 35.
linguæ, 152.
pedis, 683.
perinæi, 427, 434.
alter, 427.
profundus, 429, 434.
trapezius, 382.
triangularis sterni, 252.
triceps extensor cruris, 625.
cubiti, 273.
vastus externus, 626.
internus, 626.
zygomaticus major, 26.
minor, 26.
Mylo-hyoid artery, 88.
muscle, 93.
nerve, 92.

Nares, 30, 126.
Nasal artery, internal, 46, 144.
artery, lateral, 28.
cartilages, 30.
duct, 51.
fossæ, 134.
nerve, (d) 43, (c) 143, (o) 46.
Naso-palatine nerve, 141.
artery, 143.
Neck, anterior triangle of, 60.
posterior, 53.
dissection of, 51.
Nerve of Jacobson, 109, 748.
Wrisberg, (o) 249, (d) 266, 271.
Nerve to the inferior gemellus and quadratus, 647.
latissimus, 250.
levator anguli scapulæ, 72.
obturator internus, 567, 647.
pectineus, 629.
pterygoid, internal, 147.
Nerve to the pyriformis, 567.
rhomboid muscle, 72, 367.
scaleni, 73.
serratus muscle, (o) 72, (d) 250.
subclavius, 72.
superior gemellus, 647.
tensor palati, 147.
tympani, 147.
vaginæ femoris, 629.
teres major, 250.
minor, 259.
vastus externus, 629.
internus, 629.
Nervous tunic of eyeball, 781.
Nerv. abducens, (o) 188, (c) 18, (d) 47.
accessorius obturatorius, 643, 632.
spinalis, 112, 188, 383.
acromiales cutanei, 73, 256.
articulares poplitei, 655.
articularis poplitei, obturatorius, 633, 655.
auditorius, 188, 750.
auriculares anteriores, 8.
auricularis magnus, 8, 57.
pneumogastricus, (o) 111, (d) 749.
auricularis inferior, 91.
posterior, 8, 36.
auriculo-temporalis, 8, 91.
buccales, 38, 90.
buccinatorius, 90.
cardiacus inferior, (o) 115, 121, (d) 357.
cardiacus medius, (o) 115, 121, (d) 357.
cardiacus pneumogastricus, 111, 355, (d) 357.
cardiacus superior, (o) 115, 121, (d) 337, 357.
cervicales nervi facialis, 59.
rami anteriores, 72, 170.
posteriores, 170, 394.
cervicalis superficialis, 57, 59.
cervico-facialis, 38.
chorda tympani, 92, 146.
ciliares ganglii ophthalmici, 45, 731.
ciliaris nasalis, 44, (d) 731.
circumflexus, 249, 258.
claviculares cutanei, 57.
coccygealis, 462, 566.
cochlearis, 758.
communicans fibularis, 668.
corporis bulbosi, 432.
cruralis, (o) 542, (d) 628.
cutanei abdominis, anteriores, 439.
laterales, 438.
cutaneus externus brachialis, (o) 249, (c) 272, (d) 278.
lumbalis, (o) 542, (d) 609.
musculo-spiralis, 266, 275, 278.
cutaneus internus brachialis, major, 249, 271, 278.
brachialis minor, 249, 266, 271.
femoris, (d) 609, (o) 628.

Nerv. cutaneus internus musculo-spiralis, 266, 275.
cutaneus medius femoris, (o) 628, (d) 609.
cutaneus musculo-cutaneus, 266.
palmaris, 287, 290.
plantaris, 675.
radialis, 278.
dorsalis manûs, 287.
dentales posteriores, 101.
dentalis, anterior, 101.
inferior, 91.
descendens noni, 76, 113.
diaphragmaticus, (o) 73, (d) 354.
digastricus, 36.
digitales mediani, 293.
plantares, 680.
radiales, 278.
ulnares, 292.
dorsales, rami anteriores, 253, 368, 409.
posteriores, 396, 409.
dorsalis penis, 432, 441.
ulnaris, 278, 287.
facialis, 35, 145.
frontalis, 40.
genito-cruralis, 562, 608.
cruralis, ramus femoralis, 609.
ramus genitalis, 453.
glosso-pharyngeus, 109, 153, 188.
glutei inferiores, 646.
gluteus superior, 541, 644.
gustatorius, 92, 97, 153.
hæmorrhoidales superiores, 481.
hæmorrhoidalis inferior, 422.
hypoglossus, 76, 99, 112, 153.
ilio-hypogastricus, 450, 542, 638.
inguinalis, 451, 542, 608.
incisorius, 92.
infra-maxillares faciales, 38, 59.
orbitales nervi facialis, 38.
orbitalis, 50, 101.
trochlearis, 44.
intercostales, 253, 450.
intercosto-cutanei anteriores, 238, 439.
cutanei laterales, 238, 438.
humeralis, 269, 238, 266.
interosseus anticus, 289.
posticus, 308.
labialis, 92.
lachrymalis, 41.
laryngeus externus, 111.
inferior, (o) 355, (d) 112, 161.
laryngeus superior, (o) 111, (d) 162.
lumbales, rami anteriores, 541.
posteriores, 398, 415.
lumbo-sacralis, 541.
malares nervi facialis, 38.
massetericus, 90.
maxillaris inferior, (o) 18, (d) 89.
superior, 18, 100.
medianus, 249, 270, 287, 292.
meningei, 16.
molles, 115.
motor oculi, (o) 187, (c) 18, (d) 43, 47.
musculo-cutaneus brachii, 249, 272, 278.
Nerv. musculo-cutaneus cruris, 696, (d) 689.
musculo-spiralis, (o) 249, (d) 275.
mylo-hyoideus, 92.
nasalis, (o) 40, (d) 43, 46, 143.
naso-palatinus, 141.
obturatorius, (o) 542, (d) 633.
articularis, 633, 655.
occipitalis, major, 395.
minor, (d) 8, (o) 57.
œsophageales, 355.
olfactorius, (c) 16, (d) 138, (o) 185.
ophthalmicus, 18, 40.
opticus, 46, 138, 185, 218.
orbitalis, (d) 50, (o) 101.
palatinus magnus, 141.
medius, 142.
minor, 142.
palpebrales, 33, 101.
palmaris cutaneus, 290.
ulnaris profundus, 299.
superficiales, 292.
patellaris, 610, 629.
perforans Casserii, (o) 249, (c) 272, (d) 278.
perinæales superficiales, 422, 426.
peronealis, 654.
petrosus superficialis externus, 20.
magnus, 20, 143.
parvus, 20, 749.
pharyngei, 109, 115.
pharyngeus, 111.
phrenicus, 73, 354.
plantaris externus, 681.
externus profundus, 686.
internus, 680.
pneumo-gastricus, 110, 188, 354, 491.
popliteus externus, 654.
internus, 654.
portio dura, 35, 144, 188.
mollis, (o) 188, (d) 758.
pterygoidei, 91.
pterygoideus internus, 91, 147.
pudendus inferior, (o) 646, (d) 426, 439.
internus, (o) 567, (d) 422, 432, 441.
pulmonares anteriores, 355.
posteriores, 355.
radialis, 278, 287.
recurrens, 112, 355, (d) 161.
articularis, 696.
sacrales, rami anteriores, 566.
posteriores, 401, 638.
saphenus externus, 668, (d) 690.
internus, (o) 628, (d) 610, 628, 690.
sciaticus magnus, 567, 646, 658.
parvus, 567, 638, 641, 658.
spermatici, 481.
spheno-palatini, 101.
splanchnicus major, (o) 367, 491.
minor, (o) 368, (d) 491.
minimus, (o) 368, (d) 491.
splenici, 490.
stylo-hyoideus, 37.
suboccipitalis, ramus anterior, 113.

Nerv. suboccipitalis ramus posterior, 397.
subscapulares, 249.
superficialis cordis dexter, (o) 115, (d) 356.
sinister, (o) 121, (d) 337.
supra-maxillares nervi facialis, 38.
orbitalis, 6, 40.
scapularis, 73, 263, 378.
trochlearis, 7, 41.
sympatheticus abdominis, 481, 489, 543.
cervicis, 113.
pelvis, 567.
thoracis, 356, 367.
temporales nervi facialis, 38.
profundi, 90.
superficiales, (d) 8, (o) 38.
temporo-facialis, 37.
malaris, 50, 101.
thoracici, anteriores, 249.
laterales, 238.
thoracicus posterior, 72, 250.
tibialis anticus, 690, (d) 696.
posticus, 674.
trigeminus, 17, 187.
trochlearis, 17, 40, 187.
tympanicus, (o) 109, (d) 748.
ulnaris, 271, 286, 293.
uterini, 568.
vaginales, 568.
vestibularis, 758.
vidianus, 142.
Ninth nerve, (o) 189, (c) 112, (d) 76, 99.
Nipple of the breast, 238.
Nodule, 224.
Nose, cartilages, 30.
cavity of, 134.
meatuses of, 135.
nerves and vessels of, 141, 143.
Nuclei of medulla oblongata, 195.
Nucleus caudatus, 213.
lenticularis, 213.
Nutritious artery of fibula, 674.
of femur, 634.
of humerus, 270.
of tibia, 673.
Nymphæ, 584.

Obliquus abdominis externus, 441.
internus, 445.
capitis inferior muscle, 399.
superior muscle, 399.
oculi inferior, 48.
superior, 42.
Obturator artery, (o) 563, (d) 637.
fascia, 546.
ligament, 598.
membrane, 598.
muscle, external, 636, 648.
internal, 594, 649.
nerve, (o) 543, (d) 633.
Occipital artery, (o) 79, (c) 397, (d) 6.
lobe, 203.
vein, 6, 50.
sinus, 13.
Occipito-atloid articulation, 172.
ligaments, 172.
Occipito-axoid ligament, 174.
frontalis muscle, 2.
Odontoid ligaments, 174.
Œsophagus, connections of, 120, 364.
structure, 132, 364.
Œsophageal arteries, 362, 485.
nerves, 355.
opening of diaphragm, 531.
Olfactory bulb, 185.
cells, 138.
nerve, (o) 185, (d) 138.
region, 137.
Olivary body, 191, 193.
commissure, 194.
fasciculus, 194, 197, 219.
Omentum, great, 474.
small, 474.
splenic, 474.
Omo-hyoid muscle, 64.
Ophthalmic artery, 19, 45.
ganglion, 45.
nerve, (o) 18, (c) 18, (d) 40.
vein, 46.
Opponens pollicis muscle, 296.
Optic commissure, 186.
nerve, (o), 185, 218, (c) 46, (d) 732.
thalamus, 217, 222.
tract, 186.
Ora serrata, 732.
Orbicular ligament of the radius, 314.
Orbicularis oris, 24.
palpebrarum, 23.
Orbit, 39.
muscles of, 42, 47.
nerves, 40.
periosteum of, 39.
vessels, 45.
Orbital branch of nerve, (d) 50, (o) 101.
Organ of Corti, 755.
of Giraldès, 527.
Orifice of the urethra, 578.
of the uterus, 588.
of the vagina, 585.
Os hyoides, 163.
Ossicles of the tympanum, 744.
Os tincæ, 588.
Os uteri externum, 588.
Otic ganglion, 146.
Otoliths, 756.
Outlet of the pelvis, 418.
Ovaries, 559, 590.
appendage to, 592.
arteries of, 534, 564.
Ovicapsule, 591.
Ovisacs, 591.
Ovum, 591.

Palate (soft), 128.
Palatine, arteries, superior, 143.
artery, inferior, 79.
nerve, external, 142.
large, 141.
small, 142.
Palato-glossus, 130, 151.
Palato-pharyngeus, 130.
Palm of the hand, 289.
cutaneous nerves of, 290

Palmar arch, deep, 298.
superficial, 291.
nerve of the ulnar, deep, 299.
superficial, 292.
cutaneous nerves, 290.
fascia, 290.
Palmaris brevis muscle, 290.
longus muscle, 282.
Palpebræ, 31.
Palpebral arteries, 33, 46.
ligament, 32.
nerves, 33.
veins, 33.
Pancreas, 505.
connections, 484.
structure of, 505.
Pancreatic arteries, 485.
duct, 497, 505.
veins, 488.
Pancreatico-duodenal arteries, 478, 486.
Papilla lachrymalis, 31.
Papillæ of the tongue, 148.
Parietal lobe, 203.
Parovarium, 592.
Parotid gland, 28.
arteries, 80.
Patellar nerve, 629.
plexus, 610.
Pectineus muscle, 631.
Pectoralis major muscle, 243, 244.
minor muscle, 244.
Peduncle of the cerebellum, inferior, 227.
middle, 227.
superior, 226.
of the cerebrum, 198, 222.
of the pineal body, 218.
Peduncular fibres, 219.
Pelvis, female, dissection of, 555.
male, 545.
dissection of, 545.
Pelvic cavity, 545.
fascia, 546.
plexus, 568.
Penis, 555.
integument of, 440.
structure of, 579.
vessels of, 582.
Peptic glands, 495.
Perforating arteries of the femoral, 634, 659.
of internal mammary, 253.
of the palm, 298.
of the sole, 685, 695.
Perforans Casserii nerve, (o) 249, (c) 272, (d) 278.
Pericardium, 332.
vessels of, 333, 362.
Perilymph, 751.
Perinæum, female, 433.
male, 417.
Perinæal artery, superficial, 425.
fascia, deep, 428.
superficial, 424.
nerves, superficial, 422, 425, 432.
Periosteum of the orbit, 39.
Peritoneal prolongation on the cord, 451.
Peritoneum, 472.
of female pelvis, 557.
Peritoneum of male pelvis, 550.
Peroneal artery, 674.
anterior, 674.
nerve, 655.
Peroneus brevis muscle, 697.
longus muscle, 688, 696.
tertius muscle, 692.
Peroneo-tibial articulations, 706.
Pes hippocampi, 214.
Petrosal ganglion, 109.
sinus, inferior, 15.
superior, 15.
nerve, large, 20, 143.
small, 20, 749.
external, 20.
Peyer's glands, 499.
Pharynx, 123.
interior, 125.
muscles of, 123.
openings of, 126.
Pharyngeal ascending artery, 106.
nerve, 111.
vein, 109.
Pharyngeo-glossal muscle, 152.
Phrenic artery, 354, 534.
nerve, 73, 354.
Pia mater of the brain, 179.
of the cord, 406.
Pigmentary layer of retina, 735.
Pigment cells of choroid, 727.
iris, 730.
Pillars of the abdominal ring, 443.
of the fornix, 218.
of the iris, 725.
of the soft palate, 128.
Pineal body, 218.
Pinna, or auricle of the ear, 33.
Pituitary body, 200.
Plantar aponeurosis, 676.
arch of the artery, 685.
arteries, 678, 685.
ligament, long, 712.
nerve, external, 681, 686.
internal, 680.
Plantaris muscle, 670.
Platysma myoides muscle, 52, 58.
Pleura, 328.
Plexus, aortic, 481.
brachial, 72, 249.
cardiac, superficial, 337.
deep, 350.
carotid, 20.
cavernous, 20.
cervical, 73.
posterior, 396.
choroides cerebri, 216.
cerebelli, 250.
cœliac, 490.
coronary, anterior, 337.
posterior, 337.
coronary of the stomach, 490.
diaphragmatic, 490.
gulæ, 355.
hepatic, 490.
hæmorrhoidal, 568.
hypogastric, 481.
lumbar, 541.
mesenteric, inferior, 481

Plexus, mesenteric superior, 481.
œsophageal, 355.
ovarian, 568.
patellar, 610.
pelvic, 568.
pharyngeal, 111.
prostatic, 568.
pterygoid of veins, 89.
pulmonary, anterior, 355.
posterior, 355.
renal, 490.
supra, 490.
sacral, 566.
solar, 489.
spermatic of nerves, 481.
of veins, 537.
splenic, 490.
tympanic, 748.
uterine, 568.
vaginal, 568.
vesical, 568.
vertebral, 116, 171.
Plica semilunaris, 33.
Pneumo-gastric nerve, (o) 188, (d) 110, 188, 354, 491.
Pons Tarini, 200.
Varolii, 196.
structure of, 191.
Popliteal artery, 652.
glands, 655.
nerve, external, 655.
internal, 654.
space, 651.
vein, 654.
Popliteus muscle, 671, 699.
Portal veins, 487.
Portio dura, (c) 145, (d) 35, (o) 188.
mollis, (o) 188, (d) 758.
Porus opticus, 732.
Posterior commissure, 217.
elastic layer of cornea, 725.
ligament of knee, 699.
medullary velum, 226.
pyramid, 191, 194.
triangle of the neck, 53.
vesicular column, 414.
Poupart's ligament, 444, 613.
Pouch, laryngeal, 158.
of the auricula, 338, 342.
Prepuce, 640.
Princeps cervicalis artery, 397.
pollicis artery, 299.
of the foot, 686.
Processus cochleariformis, 742.
vermiformis, 223, 227.
Profunda artery, inferior, 270.
of the neck, (o) 71, (d) 397.
of the thigh, 619, 634.
superior, (o) 270, (d) 274.
Promontory, 741.
Pronator quadratus muscle, 288.
radii teres muscle, 280.
Prostate gland, 569.
connections, 553.
structure, 570.
Prostatic part of the urethra, 575.
sinuses, 577.
Psoas magnus muscle, 537, 636.
Psoas parvus muscle, 538.
Pterygoid arteries, 89.
nerve, external, 91.
internal, 91, 147.
plexus of veins, 89.
Pterygoideus externus muscle, 84.
internus muscle, 84.
Pterygo-maxillary ligament, 125.
region, 81.
palatine artery, 144.
Pubic region of the abdomen, 467.
symphysis, 599.
Pudendal inferior nerve, (o) 646, (d) 426.
Pudic arteries, external, 606, 609.
artery, internal, (d) 441, (c) 422, 431, (o) 564.
nerve, internal, (o) 567, (d) 422, 432, 441.
Pulmonary artery, (d) 341, 348, 360.
nerves, 355.
veins, 342, 353, 360.
Puncta lachrymalia, 31, 50.
Pupil, muscles of, 729.
Pylorus, 492.
Pyloric arteries, 486.
Pyramid, anterior, 191, 192.
decussation of, 194.
of the cerebellum, 224.
of the thyroid body, 119.
of the tympanum, 742.
posterior, 191, 194.
Pyramidal fibres of the medulla, 192.
masses of kidney, 516.
Pyramidalis abdominis muscle, 450.
nasi muscle, 21.
Pyramids of Malpighi, 517.
Pyriformis muscle, 594, 644.

Quadratus femoris muscle, 648.
lumborum muscle, 539.

Radial artery, 282, (d) 298, 308.
nerve, 278, 287.
veins, 283.
cutaneous, 277.
Radialis indicis artery, 299.
Radio-carpal articulation, 316.
Radio-ulnar articulations, 314, 317.
Ranine artery, 97.
vein, 97.
Raphé of the corpus callosum, 209.
of the medulla, 194.
of the perinæum, 417.
Receptaculum chyli, 540.
Recto-vesical fascia, 549.
pouch, 550.
Rectus abdominis muscle, 448.
capitis anticus major, 169.
minor, 169.
posticus major, 398.
minor, 398.
lateralis, 113.
femoris, 625, 644.
Rectus oculi externus, 47.
inferior, 47.
internus, 47.
superior, 42.
Rectum, connections of, in the female, 558.

Rectum, connections of, in the male, 552.
structure, 582.
Recurrent interosseous artery, 307.
radial, 283.
tibial, 694.
ulnar, anterior, 286.
posterior, 286.
Recurrent nerve of pneumo-gastric, (o) 112, 355, (d) 161.
nerve of popliteal, 696.
Renal artery, (d) 519, (o) 533.
plexus, 490.
vein, (o) 519, (c) 537.
Restiform body, 191, 194.
Rete testis, 526.
Retina, 731.
structure, 732.
Retrahens aurem, 2.
Rhomboideus major muscle, 386.
minor, 386.
Rima of the glottis, 158.
Ring, abdominal, external, 443.
internal, 451, 456.
Risorius Santorini muscle, 26.
Rods of retina, 733.
Root of the lung, 329, 331.
Roots of the nerves, 408, 414.
Rotatores dorsi, 401.
Round ligament of the hip joint, 662.
of the liver, 509.
of the uterus, 452, 559, 590.

Saccule of the ear, 756.
Sacculus laryngis, 158.
vestibuli, 756.
Sacral artery, lateral, 562,
middle, 533, 565.
ganglia, 568.
nerves, anterior branches, 566.
posterior branches, 401, 638, 642.
plexus, 566.
Sacro-coccygeal articulation, 595.
iliac, 596.
vertebral, 595.
lumbalis muscle, 391.
sciatic ligament, large, 597, 650.
small, 597, 650.
Salpingo-pharyngeus muscle, 125.
Salvatella vein, 277.
Saphenous vein, external, 666, 689.
internal, 608, 628, 666, (o) 689.
opening, 612.
nerve, external, 668, (d) 690.
internal, (o) 628, (d) 610, 690.
Sartorius muscle, 621.
Scala tympani, 754.
vestibuli, 754.
Scalenus anticus muscle, 67.
medius, 67.
posticus, 67.
Scapular artery, posterior, 70, 263, 387.
ligaments, 262.
muscles, 255, 259.
Scapulo-clavicular articulation, 260.
humeral, 309.
Scarpa's triangle, 616.
Schneiderian membrane, 136.
Sciatic artery, (o) 563, (d) 645.
nerve, large, 567, 646, 658.
small, 567, 638, 646, 658.
Sclerotic coat of the eye, 723.
structure, 724.
Scrotum, 440.
Second nerve, (o) 185, (c) 46, (d) 732.
Secondary membrane of the tympanum, 741, 743.
Segments of the cord, 412.
Semicircular canals, 750.
Semilunar cartilages, 703.
ganglia, 490.
valves of aorta, 344.
of pulmonary artery, 341.
Semi-bulbs of vagina, 587.
Semi-membranosus muscle, 658, 699.
Seminal ducts, 572.
Seminiferal tubes, 524.
Semi-spinalis colli muscle, 399.
dorsi muscle, 399.
Semi-tendinosus muscle, 656.
Septum auricularum, 345.
cochleæ, 753.
crurale, 463, 615.
intermuscular, of the arm, 274.
of the thigh, 627.
lucidum, 211.
nasi, 135.
pectiniforme, 580.
scroti, 440.
of the tongue, 150.
ventriculorum, 348.
Serratus magnus muscle, 250.
posticus inferior, 388.
superior, 388.
Seventh nerve, (o) 188, (c) 144, (d) 36.
Sheath of the fingers, 291.
of the rectus, 449.
of the toes, 677.
Shoulder joint, 309.
Sigmoid artery, 480.
flexure of the colon, 470.
valves, 341, 344.
Sinus, basilar, 15.
of the bulb, 578.
cavernous, 14.
circular, of Ridley, 14.
coronary, 336.
lateral, 13.
longitudinal, inferior, 13.
superior, 10.
occipital, 13.
petrosal, inferior, 15.
superior, 15.
pocularis, 576.
prostaticus, 577.
straight of the skull, 13.
torcular, 13.
transverse, 15.
of Valsalva, 344.
Sixth nerve, (o) 188, (c) 18, (d) 47.
Small intestine, 469, 495.
omentum, 474.
Socia parotidis, 29.
Soft commissure, 217.

Soft palate, 128.
muscles of, 129.
Solar plexus, 489.
Sole of the foot, dissection of, 675.
Soleus muscle, 669.
Solitary glands, 498, 504.
Spermatic artery, (o) 534, (d) 527.
cord, 452.
fascia, 458.
plexus, 481.
veins, (o) 527, (c) 537.
Spheno-palatine artery, 143.
ganglion, 141.
nerves, 101.
Sphincter ani externus, 421.
internus, 421.
of the pupil, 729.
vaginæ, 434.
vesicæ, 574.
Spigelian lobe, 509.
Spinal accessory nerve, (o) 189, (d) 112.
nucleus, 195.
arteries, 180, 410.
cord, 411.
membranes of, 404.
structure, 413.
nerves, 408.
filaments of origin, 414.
roots of, 408.
veins, 416.
Spinalis dorsi muscle, 390.
Spiral tube of the cochlea, 752.
Splanchnic nerve, large, 367, (d) 491.
small, 367, (d) 491.
smallest, 367, (d) 491.
Spleen, 506.
connections, 471.
structure, 506.
Splenic artery, 485, 507.
omentum, 474.
plexus of nerves, 490.
vein, 488.
Splenius capitis muscle, 389.
colli, 389.
Spongy bones, 135.
part of the urethra, 578.
Stapedius muscle, 746.
Stapes bone, 745.
Stellate ligament, 370.
Stenson's duct, 29.
Sterno-clavicular articulation, 176.
cleido-mastoid muscle, 62.
hyoid muscle, 64.
thyroid, 64.
Stomach, form and divisions, 491.
connections of, 467.
structure of, 492.
Straight sinus, 13.
Striate body, 213, 222.
Stylo-hyoid ligament, 103.
muscle, 76.
nerve, 37.
glossus muscle, 95, 151.
mastoid artery, 89.
maxillary ligament, 85.
pharyngeus muscle, 102.
Subanconeus muscle, 275.
Subarachnoid space, 406.
Subarachnoid space, of the cord, 406.
Subclavian artery, left, 116, (o) 352.
right, 68.
vein, 71.
Subclavius muscle, 245.
Subcrureus, 627.
Subcutaneous malar nerve, 50, 101.
Sublingual artery, 97.
gland, 99.
Submaxillary ganglion, 97.
gland, 93.
region, 93.
Submental artery, 79.
Suboccipital nerve, anterior branch, 113.
posterior branch, 397.
Subpeduncular lobe, 225.
Subperitoneal fat, 451, 615.
Subpubic ligament, 599.
Subscapular artery, 248.
nerves, 249.
Subscapularis muscle, 255.
Substantia gelatinosa, 413.
perforata antica, 201.
Sulci of brain, 202, 224.
Sulcus, longitudinal, of the liver, 509.
spiralis, 754.
transverse, 509.
Superficial fascia of the abdomen, 438.
of the perinæum, 424.
of the thigh, 606, 607.
Superficialis cervicalis, artery, 387.
volæ artery, 283.
Supinator radii brevis, 307.
longus, 301.
Supra-orbital artery, 5, 46.
nerve, 6, 40.
renal capsule, 521.
plexus, 490.
scapular artery, 70, 263, 387.
nerve, 73, 263, 387.
spinal artery, 263.
spinatus muscle, 262.
trochlear nerve, 7, 41.
Suspensory ligament of the lens, 736.
of the liver, 476.
of the penis, 440.
Sympathetic nerve in the abdomen, 480, 490.
in the head, 20.
in the loins, 543.
in the neck, 113.
in the pelvis, 567.
in the thorax, 367.
Symphysis pubis, 599.
Synovial gland of Havers, 663.

Tænia hippocampi, 214.
semicircularis, 213.
Tarsal artery, 695.
articulation, 713.
cartilages, 32.
Tarso-metatarsal articulations, 715.
Taste buds, 149.
Teeth, 133.
Tegmentum, 200.
Temporal aponeurosis, 4.
artery, 80.
deep, 89.
middle, 80.

Temporal artery, superficial, 5.
fascia, 4.
muscle, 4, 82.
nerves, deep, 90.
superficial, 8, 38.
vein, 6, 81.
Temporo-facial nerve, 37.
malar nerve, 50.
maxillary articulation, 85.
sphenoidal lobe, 203.
Tendo Achillis, 669.
palpebrarum, 32.
Tendon of triceps extensor, 620.
Tensor palati muscle, 129.
tarsi, 49.
tympani, 746.
vaginæ femoris, 625.
Tentorium cerebelli, 12.
Teres major muscle, 259.
minor, 259.
Testes, 522.
Thalamus opticus, 217, 222.
Thebesian foramina, 338.
valve, 339.
Thigh, dissection of, back, 650, 656.
front, 604.
Third nerve, (o) 187, (d) 43, 47, (c) 16.
ventricle, 216.
Thoracic duct, 117, 365, 540.
ganglia, 365.
Thoracic-acromial artery, 247.
alar, 248.
humeral, 248.
long, 248.
superior, 247.
Thorax, boundaries of, 326.
parietes of, 251, 368.
Thymus body, 329.
Thyro-arytænoid articulation, 167.
ligaments, 160.
arytænoideus muscle, 157.
epiglottidean ligament, 167.
hyoid membrane, 165.
muscle, 65.
Thyroid artery, inferior, 70, 120.
superior, 78, 120.
axis of artery, 70.
body, 119.
cartilage, 163.
plexus of veins, 120.
vein, inferior, 71, 120.
middle, 75.
superior, 79.
Tibial artery, anterior, 693.
posterior, 673.
nerve, anterior, 696, (d) 690.
posterior, 674.
veins, anterior, 695.
posterior, 674.
Tibialis anticus muscle, 691.
posticus, 672, 687.
Tibio-tarsal articulation, 708.
Tongue, 148.
muscles of, 150.
nerves of, 153.
vessels of, 97.
Tonsil, 131.
Tonsillitic artery, 79.
Torcular Herophili, 13.
Trachea, connections of, 120, 357.
structure of, 167.
Trachelo-mastoid muscle, 391.
Tractus intermedio-lateralis, 414.
Tragus, 34.
muscle, 34.
Transverse colon, 470.
fissure of the cerebrum, 214.
of the liver, 509.
ligament of the acetabulum, 662.
of the atlas, 175.
of the fingers, 291.
of the knee, 703.
of the metacarpus, 299.
of the metatarsus, 686.
of the toes, 677.
perinæal artery, 425.
sinus, 15.
tarsal articulation, 713.
Transversalis abdominis muscle, 447.
cervicalis artery, (o) 70, (d) 387.
colli muscle, 391.
faciei artery, (o) 80, (d) 28.
fascia, 451, 463.
Transversus auriculæ muscle, 35.
linguæ, 152.
pedis, 683.
perinæi, 427, 434.
deep, 429, 434.
Trapezius muscle, 382.
Trapezoid ligament, 250.
Triangle of the neck, anterior, 60.
posterior, 53.
Triangular cartilage of the nose, 135.
fibro-cartilage of wrist, 317.
ligament of groin, 444.
of the urethra, 428.
space of the thigh, 616.
surface of the bladder, 575.
Triangularis sterni muscle, 252.
Triceps extensor cruris, 625.
cubiti, 273.
Tricuspid valve, 340.
Trigeminal nerve, (o) 187, (c) 17.
Trigonum vesicæ, 575.
Trochlea, 42.
Trochlear nerve, infra, 44.
supra, 7, 41.
Tube of the cochlea, 752.
Tuber cinereum, 208.
Tubercle of Rolando, 195.
Tubules of the stomach, 494.
of small intestine, 498.
of large intestine, 504.
Tubuli seminiferi, 524.
uriniferi, 517.
Tunica albuginea testis, 524.
Ruyschiana, 728.
vaginalis, 523.
oculi, 722.
vasculosa testis, 524.
Turbinate bones, 135.
Twelfth intercostal nerve, 450, 543, 638.
Tympanic artery, 88.
Tympanum, 741.
arteries of, 747.

Tympanum, lining membrane, 746.
nerves of, 747.

Ulnar artery, 284, 291.
nerve, (o) 249, (c) 271, (d) 286, 293.
veins, 285.
cutaneous anterior, 277.
posterior, 277.
Umbilical hernia, 461.
region of the abdomen, 467.
vein, 510.
Umbilicus, 436.
Ureter, 520, 553, 575.
Urethra, female, 593.
connections, 560.
orifice of, 585.
structure, 593.
male, interior, 575.
connections, 554, 575.
structure, 578.
Uterine arteries, 564, 590.
plexus of nerves, 568.
veins and sinuses, 565.
Uterus, 588.
interior of, 589.
ligaments of, 557.
connections of, 558.
structure of, 589.
Utricle of the ear, 756.
Uvea iridis, 729.
Uvula cerebelli, 224.
palati, 128.
vesicæ, 574.

Vagina, connections, 559, 586.
structure and form, 586.
Vaginal arteries, 564, 587.
plexus, 568.
veins, 565.
Vagus nerve, 110, 188, 354, 491.
nucleus, 196.
Vallecula, 223.
Valve Eustachian, 339.
of cæcum, 503.
mitral, 343.
semilunar, 341, 344.
of Thebesius, 339.
tricuspid, 340.
of Vieussens, 226.
Valvulæ conniventes, 496.
Vas deferens, 452, 526, 572.
aberrans, 527.
Vasa aberrantia, 270.
brevia, 485.
efferentia testis, 526.
rete testis, 526.
vorticosa, 728.
Vascular coat of eye, 726.
Vastus externus muscle, 626.
internus muscle, 626.
Vein, alveolar, 144.
angular, 6.
ascending cervical, 71.
lumbar, 544.
pharyngeal, 107.
auditory, 758.
auricular, posterior, 6.
axillary, 248.

Vein, azygos, large, 363, 540.
small, 364, 540.
superior, left, 364.
basilic, 265.
brachial, 270.
brachio-cephalic, left, 352.
right, 352.
bronchial, left, 361, 362.
right, 361, 362.
cardiac, anterior, 337.
great, 336.
small, 337.
cava, inferior, 353, 482, 536.
superior, 352.
cephalic, 265.
cerebellar, 184.
cerebral, 183.
choroid, 216.
ciliary, anterior, 731.
posterior, 731.
circumflex iliac, 455, 535.
coronary of the heart, 336.
of the stomach, 488.
of the corpus cavernosum, 581.
striatum, 216.
deep cervical, 70, 398.
diaphragmatic inferior, 537.
dorsal, of the penis, 565.
dorsi-spinal, 398.
emissary, 6.
emulgent, 519, 536.
epigastric, deep, 454, 535.
superficial, 439, 608.
facial, 28, 79.
femoral, 619, 624.
frontal, 6.
of Galen, 216.
gastro-epiploic, left, 488.
hæmorrhoidal, 565, 583.
hepatic, 513, 537.
iliac, common, 536.
external, 536.
internal, 565.
infraorbital, 28, 102.
innominate, 352.
intercostal, 363.
posterior branch, 398, 416.
superior, left, 363.
right, 363.
intraspinal, 416.
interlobular, 513.
intralobular, 513.
jugular, anterior, 62.
external, 29, 53,
internal, left, 118.
right, 75, 106.
laryngeal, 162.
lingual, 97.
longitudinal, of the spine, anterior, 416.
lumbar, 398, 544.
mammary, internal, 253, 353.
maxillary, internal, 89, 353.
anterior, internal, 28, 144.
median, of the arm, 264, 277.
basilic, 264.
cephalic, 264.
mesenteric, inferior, 480.

Vein, mesenteric, superior, 478.
occipital, 6, 80, 398.
ophthalmic, 46.
ovarian, 537.
palpebral, inferior, 28.
pancreatic, 488.
perinæal, superficial, 425.
pharyngeal, 107.
phrenic, inferior, 536.
popliteal, 654.
portal, 488, 512.
posterior, spinal plexus of, 416.
profunda of the thigh, 635.
pterygoid plexus, 89.
pudic external, 608.
internal, (o) 582, (c) 432.
pulmonary, 342, 353.
radial cutaneous, 277.
ranine, 97.
renal, 519, 536.
sacral, lateral, 565.
middle, 565.
saphenous, external, 666, (o) 689.
internal, 608, (o) 689.
spermatic, 527, 537.
spinal, 410.
splenic, 488.
subclavian, 71.
sublobular, 513.
supra-orbital, 6.
renal, 522, 536.
scapular, 71, 263, 387.
temporal, 6, 81.
superficial, 6.
thyroid, inferior, 71, 120, 353.
middle, 75.
superior, 79.
tibial anterior, 695.
posterior, 674.
transverse cervical, 71, 387.
ulnar, 285.
cutaneous, anterior, 277.
posterior, 277.
umbilical, 510.
uterine, 565.
vaginal, 565.
vertebral, 70, 171.
of the vertebræ, 416.
vesical, 565.
Velum interpositum, 215.
pendulum palati, 128.
Vena cava, inferior, 482, 536.
superior, 352.
portæ, 488, (d) 512.
Venæ cavæ hepaticæ, 513.
Venous arch of the foot, 689.
of the hand, 277.
Ventricles of the brain, 20.
fifth, 212.
fourth, 227.
lateral, 210.
third, 216.
of the heart, 335.
left, 343.
right, 340.
structure of, 344.
of the larynx, 159.
Vermiform appendix, 470, 502.
processes, 223, 227.
Vertebral artery, (o) 70, (c) 171, (d) 180.
plexus, 116, 171.
vein, 70, (o) 171.
Veru montanum, 576.
Vesica urinaria, 573.
Vesical artery, inferior, 563.
superior, 563.
plexus of nerves, 568.
veins, 565.
Vesicula prostatica, 576.
Vesicular column of cord, 414.
Vesiculæ seminales, connections, 554.
structure, 571.
Vessels of the brain, 180.
of the dura mater, 15, 407.
Vestibule of the ear, 749.
artery of, 758.
nerve of, 758.
of the vulva, 585.
Vestigial fold of pericardium, 333.
Vidian artery, 144.
nerve, 142.
Villi, intestinal, 497.
Vitreous body, 735.
fluid, 735.
Vocal cords, 160.
Vulva, 584.

Wharton's duct, 93, 99.
White commissure of the cord, 413.
Winslow's foramen, 474.
Wrisberg's nerve, 249, 266, 271.
Wrist joint, 316.

Yellow spot of eyeball, 732, 734.

Zonule of Zinn, 736.
Zygomaticus major muscle, 26.
minor muscle, 26.

THE END.

BRADBURY, AGNEW, & CO., PRINTERS, WHITEFRIAR